

Artificial Intelligence–Assisted Endoscopic Diagnosis of Early Upper Gastrointestinal Cancer: A Systematic Review and Meta-Analysis

De Luo^{1†}, Fei Kuang^{2†}, Juan Du^{3†}, Mengjia Zhou⁴, Xiangdong Liu⁵, Xinchen Luo⁶, Yong Tang⁷, Bo Li¹ and Song Su^{1*}

¹ Department of Hepatobiliary Surgery, The Affiliated Hospital of Southwest Medical University, Luzhou, China, ² Department of General Surgery, Changhai Hospital of The Second Military Medical University, Shanghai, China, ³ Department of Clinical Medicine, Southwest Medical University, Luzhou, China, ⁴ Department of Ultrasound, Seventh People's Hospital of Shanghai University of Traditional Chinese Medicine, Shanghai, China, ⁵ Department of Hepatobiliary Surgery, Zigong Fourth People's Hospital, Zigong, China, ⁶ Department of Gastroenterology, Zigong Third People's Hospital, Zigong, China, ⁷ School of Computer Science and Engineering, University of Electronic Science and Technology of China, Chengdu, China

OPEN ACCESS

Edited by:

William Karnes, University of California, Irvine, United States

Reviewed by:

Bogdan Silviu Ungureanu, University of Medicine and Pharmacy of Craiova, Romania Peter Klare, Agatharied Hospital GmbH, Germany

*Correspondence:

Song Su 13882778554@163.com

[†]These authors have contributed equally to this work

Specialty section:

This article was submitted to Gastrointestinal Cancers: Gastric & Esophageal Cancers, a section of the journal Frontiers in Oncology

> Received: 14 January 2022 Accepted: 28 April 2022 Published: 10 June 2022

Citation:

Luo D, Kuang F, Du J, Zhou M, Liu X, Luo X, Tang Y, Li B and Su S (2022) Artificial Intelligence–Assisted Endoscopic Diagnosis of Early Upper Gastrointestinal Cancer: A Systematic Review and Meta-Analysis. Front. Oncol. 12:855175. doi: 10.3389/fonc.2022.855175 **Objective:** The aim of this study was to assess the diagnostic ability of artificial intelligence (AI) in the detection of early upper gastrointestinal cancer (EUGIC) using endoscopic images.

Methods: Databases were searched for studies on AI-assisted diagnosis of EUGIC using endoscopic images. The pooled area under the curve (AUC), sensitivity, specificity, positive likelihood ratio (PLR), negative likelihood ratio (NLR), and diagnostic odds ratio (DOR) with 95% confidence interval (CI) were calculated.

Results: Overall, 34 studies were included in our final analysis. Among the 17 imagebased studies investigating early esophageal cancer (EEC) detection, the pooled AUC, sensitivity, specificity, PLR, NLR, and DOR were 0.98, 0.95 (95% Cl, 0.95–0.96), 0.95 (95% Cl, 0.94–0.95), 10.76 (95% Cl, 7.33–15.79), 0.07 (95% Cl, 0.04–0.11), and 173.93 (95% Cl, 81.79–369.83), respectively. Among the seven patient-based studies investigating EEC detection, the pooled AUC, sensitivity, specificity, PLR, NLR, and DOR were 0.98, 0.94 (95% Cl, 0.91–0.96), 0.90 (95% Cl, 0.88–0.92), 6.14 (95% Cl, 2.06– 18.30), 0.07 (95% Cl, 0.04–0.11), and 69.13 (95% Cl, 14.73–324.45), respectively. Among the 15 image-based studies investigating early gastric cancer (EGC) detection, the pooled AUC, sensitivity, specificity, PLR, NLR, and DOR were 0.94, 0.87 (95% Cl, 0.87– 0.88), 0.88 (95% Cl, 0.87–0.88), 7.20 (95% Cl, 4.32–12.00), 0.14 (95% Cl, 0.09–0.23), and 48.77 (95% Cl, 24.98–95.19), respectively.

Conclusions: On the basis of our meta-analysis, AI exhibited high accuracy in diagnosis of EUGIC.

Systematic Review Registration: https://www.crd.york.ac.uk/PROSPERO/, identifier PROSPERO (CRD42021270443).

Keywords: artificial intelligence, upper gastrointestinal tract, early detection of cancer, endoscopy, systematic review

INTRODUCTION

Upper gastrointestinal cancer (UGIC) is among the most common malignancies and causes of cancerrelated deaths worldwide, which presents a major challenge for health-care system (1). A majority of UGIC patients are detected at a late stage and have a poor prognosis. In contrast, with early detection, the 5-year overall survival can be more than 90% (2, 3). Thus, the early detection of UGIC is essential to improve patient prognosis.

Endoscopy remains the most optimal approach of UGIC detection (4, 5). However, endoscopic features of early upper gastrointestinal cancer (EUGIC) lesions are subtle and easily missed. Moreover, diagnostic accuracy depends on the expertise of endoscopists (2). One report revealed that EUGIC misdiagnosis can be high regardless of the number of patients, developed or underdeveloped locations, or in countries performing a remarkably high volume of endoscopies (6).

Artificial intelligence (AI) is gaining much popularity in the field of medicine, including gastrointestinal endoscopy (7–11). Owing to its good pattern recognition ability, AI is a promising candidate for detection of upper gastrointestinal lesions (12, 13). However, the data on AI-assisted EUGIC diagnosis are still lacking. Hence, we conducted this study to assess the diagnostic accuracy of AI in the detection of EUGIC using endoscopic images.

METHODS

This systematic review and meta-analysis was reported in line with PRISMA guidelines and was registered with the international prospective register of systematic reviews PROSPERO (CRD42021270443).

Search Strategy and Study Selection

Two authors (FK and JD) separately searched electronic databases (PubMed, Medline, Embase, Web of Science, Cochrane library, and Google scholar) from the date of establishment until November 2021 using the following prespecified search terms: "endoscopy", "endoscopic", "early gastric cancer", "early esophageal cancer", "early esophageal squamous cell carcinoma", "early Barrett's neoplasia", "early esophageal adenocarcinoma", "artificial intelligence", "AI", "machine learning", "deep learning", "artificial neural network", "support vector machine", "naive bayes", and "classification tree". Potentially relevant studies (based on title and abstract) were then read completely to ensure eligibility in the meta-analysis. In addition, we also reviewed the reference lists of relevant studies to search for eligible studies.

Study Eligibility Criteria

Studies meeting the following criteria were included in the meta-analysis: (1) studies that evaluated AI diagnostic performance for EUGIC using endoscopic images; (2) true positive (TP), false positive (FP), false negative (FN), and true

negative (TN) values could be extracted directly or calculated from the original studies. The following studies were excluded from our meta-analysis: (1) reviews, (2) meta-analyses, and (3) comments or protocols. We followed a strict exclusion policy that any study meeting one of the abovementioned exclusion criteria was excluded.

Data Extraction

Two authors (MZJ and XDL) separately extracted data from the included studies, namely, author, publication year, study design, imaging type, AI model, sample size, TP, FP, FN, and TN. TP, FP, FN, and TN were extracted with the histology as the reference standard. Intramucosal carcinoma, T1 cancer, and Barrett's esophagus (BE) with high-grade dysplasia were considered as positive. Normal tissue, BE without high-grade dysplasia, and non-cancerous lesions were considered as negative. The authors of the studies were contacted for missing information, if necessary. Discrepancies were decided through discussion.

Methodological Quality Assessment

Two authors (XDL and XCL) evaluated the quality and potential bias risk of eligible studies based on the Quality Assessment of Diagnostic Accuracy Studies (QUADAS-2) (14). Disagreements were resolved through discussion. The QUADAS-2 tool was composed of four domains: "patient selection", "index test", "reference standard", and "flow and timing". In addition, the "patient selection", "index test", and "reference standard" were further tested for "applicability". Each domain was then stratified into high, low, or unclear bias risk.

Statistical Analysis

Statistical analysis was performed using the Meta-Disc software (version 14). To assess AI performance in EUGIC diagnosis, the pooled sensitivity, specificity, positive likelihood ratio (PLR), negative likelihood ratio (NLR), and diagnostic odds ratio (DOR) with 95% confidence interval (CI) were computed. In addition, we plotted a summary receiver operating characteristic (SROC) curve. The area under the curve (AUC) was computed to predict precision in diagnosis. We evaluated AI diagnostic performance based on images (image-based analysis) and patients (patient-based analysis). The forest plot was constructed. The inconsistency index (I^2) test determined presence or absence of heterogeneity among studies using sensitivity (15). A fixed-effects model was used if the I^2 value < 50%; otherwise, a random-effects model was selected. The Spearman correlation coefficient (SCC) between sensitivity and false positive rate was calculated, and a value > 0.6 indicated a threshold effect.

RESULTS

Literature Screening and Bias Evaluation

The primary screening uncovered 1,812 eligible studies. Upon removal of duplicates and other studies that were irrelevant to

this study (based on title, abstract, and full article), 34 studies (16–49) investigating AI-assisted early esophageal cancer (EEC) and early gastric cancer (EGC) detection were included in the final meta-analysis. Among 34 studies, 18 and 17 studies assessed the diagnostic ability of AI in the detection of EEC (16–33) and EGC (29, 34–49), respectively. An overview of the eligible studies screening process is illustrated in **Figure 1**. **Table 1** presents the characteristics of all eligible studies. Overall, the included studies showed high methodological quality. The quality assessment and risk of bias for each eligible study are summarized in **Figure 2**.

AI-Assisted EEC Diagnosis Using Endoscopic Images

Meta-Analysis of AI-Assisted EEC Diagnosis Using Endoscopic Images [White-Light Imaging (WLI)/ Narrow-Band Imaging (NBI) Images]

Eigtheen studies (16–33) reported the AI-assisted EEC diagnosis performance using endoscopic images. Moreover, 17 and 7 studies reported the AI-assisted EEC diagnosis performance based on per image (16–26, 28–33) and per patient (17, 18, 21, 24, 27, 31, 33), respectively. Among the 17

image-based studies, a total of 13,091 images (4,310 positive vs. 8,781 negative) were identified. Specifically, the positive group composed of the early esophageal squamous cell carcinoma (EESCC), early esophageal adenocarcinoma (EEAC), and EEC images, whereas the negative group consisted of normal, Barrett's esophagus, and non-cancerous images. In most studies, the AI algorithm type was convolutional neural network (CNN). However, single-shot multibox detector (SSD) (25) and support vector machine (SVM) (29, 31) were also employed. Among the seven patient-based studies, a total of 1,380 patients (316 positive vs. 1,064 negative) were identified. Specifically, EESCC and EEAC constituted the positive group, whereas normal, Barrett's esophagus, and non-cancerous comprised of the negative group. Most studies used the CNN algorithm. However, SVM was used in one study (31).

In the 17 image-based studies investigating AI-assisted EEC diagnosis, the pooled AUC, sensitivity, specificity, PLR, NLR, and DOR were 0.98, 0.95 (95% CI, 0.95–0.96), 0.95 (95% CI, 0.94–0.95), 10.76 (95% CI, 7.33–15.79), 0.07 (95% CI, 0.04–0.11), and 173.93 (95% CI,81.79–369.83), respectively (**Figures 3A–F**). In addition, the SCC and p-values were –0.10 and 0.70 (>0.05),

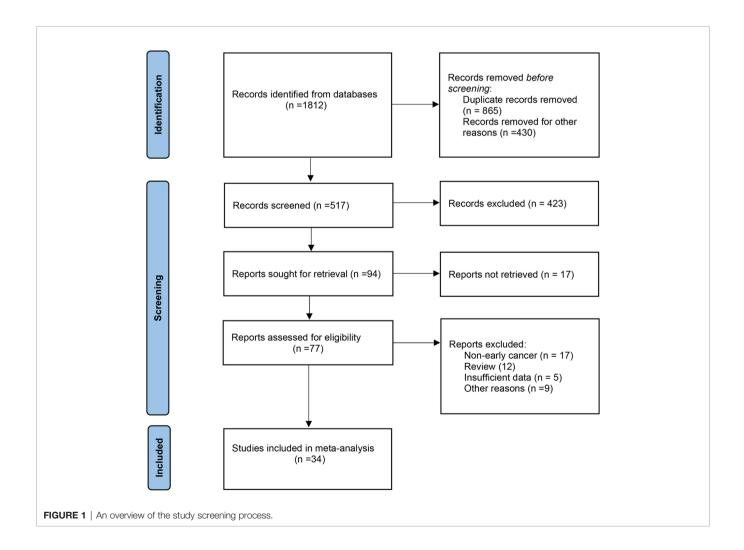

TABLE 1 | Clinical characteristics of the included studies.

Author/year	Study design	Imaging type	AI model	No. of imag lesions in the	TP	FP	FN	TN	Endoscopist control		
				Positive	Negative						
Cai, 2019 (16)	Retrospective			EESCC:91	Normal:96	89	14	2	82	Yes	
de Groof, 2019 (17)	Prospective	WLI	CNN	EEAC:40/40*	BE:20/20*	38/38*	3/3*	2/2*	17/17*	No	
de Groof, 2020 (1) (18)	Prospective	WLI	CNN	EEAC:33/10*	BE:111/10*	25/9*	15/1*	8/1*	96/9*	No	
de Groof, 2020 (2) (19)	Prospective	WLI	CNN	EEAC:209	BE:248	186	31	23	217	No	
Ebigbo, 2019 (1) (20)	Retrospective	WLI	CNN	EEAC:36	BE:26	30	0	6	26	No	
Ebigbo, 2019 (2) (21)	Retrospective	WLI/NBI	CNN	EEAC:83 [®] /33 [®] /33 [®] */33 [®] *	BE:91 [®] /41 [®] /41 [®] */41 [®] *	78 [®] /31 [®] /32 [®] */	5 [®] /8 [®] /5 [®] */	5 ^① /2 ^② /1 ^{①*} /	86 ^{0/} 33 [©] /36 ⁰ */	No	
						31 [©] *	8®*	2 [@] *	33 [©] *		
Mendel, 2017 (22)	Prospective	WLI	CNN	EEAC:50/22*	BE:50/17*	47	6	3	44	No	
Everson, 2019 (23)	Retrospective	NBI	CNN	EESCC:775/ 10*	Normal:891/7*	770	24	5	867	No	
Fukuda, 2020 (24)	Retrospective	NBI	CNN	EESCC:45/45*	NC:49/99*	39/41*	5/48*	6/4*	44/51*	Yes	
Ghatwary, 2019 (25)	Retrospective	WLI	SSD	EEAC:50/22*	BE:50/17*	48	4	2	46	No	
Guo, 2020 (26)	Retrospective	NBI	CNN	EESCC:1,480	NC:5,191	1,451	258	29	4,933	No	
Iwagami, 2021 (27)	Retrospective	WLI+NBI	CNN	EEAC:36*	NC:43*	34*	25*	2*	18*	No	
Li, 2021 (28)	Retrospective	WLI/NBI	CNN	EESCC:133 [®] / 133 [®]	Normal:183 [®] / 183 [®]	131 [®] / 121 [®]	31 [®] / 6 [®]	2 [®] / 12 [®]	152 [®] / 177 [®]	Yes	
Liu, 2016 (29)	Retrospective	WLI	SVM	EEC:150	Normal:250	140	27	10	233	No	
Hashimoto, 2020 (30)	Retrospective	WLI/NBI	CNN	EEAC:146 [®] / 79 [®]	BE:107 ¹ /126 ²	144 [®] / 73 [®]	12 [®] / 1 [®]	2 [®] /6 [®]	95 [®] / 125 [®]	No	
van der Sommen, 2016 (31)	Retrospective	WLI	SVM	EEAC:60/21*	BE:40/23*	50/18*	7/3*	10/3*	33/20*	Yes	
Wang, 2021 (32)	Retrospective	WLI/NBI	CNN	EEAC:95 [®] / 115 [®]	Normal:17 [®] / 37 [®]	90 [®] / 112 [®]	4 [®] / 12 [®]	5 [®] /3 [®]	13 [®] /25 [®]	No	
Yang, 2021 (33)	Retrospective	WLI	CNN	EESCC:474/ 98*	Normal:964/ 787*	419/94*	9/13*	55/4*	955/ 774*	No	
Wang, 2018 (34)	Retrospective	WLI	CNN	EGC:232	NC + normal:478	206	49	26	429	Yes	
Horiuchi, 2020 (35)	Retrospective	NBI	CNN	EGC:151	NC:107	144	31	7	76	No	
Ikenoama, 2021 (36)	Retrospective	WLI	CNN	EGC:209	NC:2,731	122	347	87	2,384	Yes	
Kanesaka, 2018 (37)	Retrospective	NBI	SVM	EGC:61	NC:20	59	1	2	19	No	
Li, 2020 (38)	Retrospective	NBI	CNN	EGC:170	NC:171	155	16	15	155	No	
Liu, 2016 (29)	Retrospective	WLI	SVM	EGC:130	Normal:270	118	25	12	245	No	
Namikawa, 2020 (39)	Retrospective	WLI+NBI	CNN	EGC:100*	GU:120*	99*	8*	1*	112*	No	
Shibata, 2020 (40)	Retrospective	WLI	CNN	EGC:533	Normal:1,208	404	127	129	1,081	No	
Tang, 2020 (41)	Retrospective	WLI	CNN	EGC:4,810	NC:6,120	4,555	1,074	255	5,046	No	
Ueyama, 2021 (42)	Retrospective	NBI	CNN	EGC:1,430	NC:870	1,401	0	29	870	No	
Wu, 2021 (43)	Prospective	WLI	CNN	EGC:3#	NC:191 [#]	3#	30#	O [#]	161#	No	
Sakai, 2018 (44)	Retrospective	WLI	CNN	EGC:4,653	Normal:4,997	3,723	262	930	4,735	No	
Yoon, 2019 (45)	Retrospective	WLI	CNN	EGC:330	NC:330	300	8	30	322	No	
Wu, 2019 (46)	Retrospective	WLI	CNN	EGC:100	NC:100	94	9	6	91	No	
Zhang, 2020 (47)	Retrospective	WLI	CNN	EGC:333	NC:311	285	189	48	122	No	
Cho, 2019 (48)	Retrospective	WLI	CNN	EGC:46	NC:126	13	15	33	111	No	
Cho, 2020 (49)	Retrospective	WLI	CNN	EGC:179	NC:217	111	75	68	142	No	

EESCC, early esophageal squamous cell carcinoma; EEAC, early esophageal adenocarcinoma; BE, Barrett's esophagus; EEC, early esophageal cancer; GU, gastric ulcers; SVM, support vector machine; CNN, convolutional neural network; SSD, single-shot multibox detector; WLI, white-light imaging; BNI, narrow-band imaging; NC, non-cancerous; TP, true positive; FP, false positive; FN, false negative; TN, true negative; WLI/NBI indicates that one study included WLI and BNI images, and the numbers of TP, FP, FN, and TN for EEC/EGC diagnosis with WLI or NBI images were reported or could be calculated; WLI + NBI indicates that one study included WLI and BNI images, but the numbers of TP, FP, FN, and TN for EEC/EGC diagnosis with WLI or NBI images were not reported or could not be calculated.

① indicates the number of WLI images; ③ indicates the number of NBI images; *indicates the number of patients; #indicates the number of lesions.

respectively, suggesting no significant threshold effect among these studies.

Among the seven patient-based studies investigating AI-assisted EEC diagnosis, the pooled AUC, sensitivity, specificity, PLR, NLR, and DOR were 0.98, 0.94 (95% CI, 0.91–0.96), 0.90 (95% CI, 0.88–0.92), 6.14(95% CI, 2.06–18.30), 0.07 (95% CI, 0.04–0.11), and 69.13 (95% CI, 14.73–324.45), respectively (**Figures 4A–F**). The SCC and p-values were –0.071 and 0.879 (>0.05), respectively, indicating no significant threshold effect among these studies.

AI-Assisted EGC Diagnosis Using Endoscopy Images

Meta-Analysis of AI-Assisted EGC Diagnosis Using Endoscopic Images (WLI/NBI Images)

Seventeen studies (29, 34–49) reported the AI diagnosis performance of EGC using endoscopic images. Fifteen studies (29, 34–38, 40–42, 44–49), one study (39), and one study (43) evaluated the AI diagnosis performance based on per image, per patient, and per lesion, respectively.

Risk o					Appl	Applicability Concerns		
	Patient Selection	Index Test	Reference Standard	Flow and Timing	Patient Selection	Index Test	Reference Standard	
Cai 2019	•	•	•	•	•	•	•	
Cho 2019	•	•	•	•	•	•	•	
Cho 2020	•	•	•	•	•	•	•	
de Groof 2019	?	•	•	•	•	•	•	
de Groof 2020 (1)	•	•	•	•	•	•	•	
de Groof 2020 (2)	?	•	•	•	•	•	•	
Ebigbo 2019 (1)	•	•	•	•	•	•	•	
Ebigbo 2019 (2)	•		•	•	•	•	•	
Everson 2019	•	•	•	•	•	•	•	
Fukuda 2020	•	•	•	•	•	•	•	
Ghatwary 2019	•	•	•	•	•	•	•	
Guo 2020	•	•	•	•	•	•	•	
Hashimoto 2020	•	•	•	•	•	•	•	
Horiuchi 2020	•	•	•	•	•	•	•	
Ikenoama 2021	•	•	•	•	•	•	•	
Iwagami 2021	•	•	•	•	•	•	•	
Kanesaka 2018	•	•	•	•	•	•	•	
Li 2020	•	•	•	•	•	•	•	
Li 2021	•		•	•	•	•	•	
Liu 2016	•		•	•	•	•	•	
Mendel 2017	?	-	•	•	•	•	•	
Namikawa 2020		-	•	•	•	•	•	
Sakai 2018	?	•	•	•	•	•	•	
Shibata 2020		•	•	•	•	•	•	
Tang 2020			•	•	•	•	•	
Ueyama 2021			•	•	•	•	•	
van der Sommen 2016			•	•	•	•		
Wang 2018			•	•	•	•	•	
Wang 2021	-		•	•	•	•	•	
Wu 2019				•	•	•	•	
Wu 2021				•	•	•	•	
Yang 2021			•	•	•	•		
Yoon 2019				•	•	•		
Zhang 2020			•	•	•	-		
		<u> </u>						
- High	(<mark>?</mark> Un	clear			t Lo	N	

FIGURE 2 | The quality assessment and risk of bias for each eligible study.

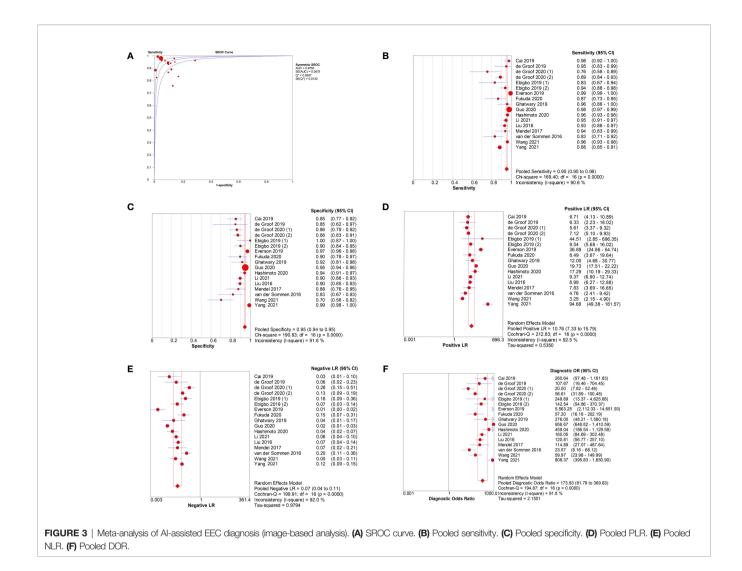

Among the 15 image-based studies, a total of 31,423 images (13,367 positive vs. 18,056 negative) were identified. Only the EGC images were categorized in the positive group, whereas the normal and non-cancerous images were categorized in the negative group. A majority of the studies used CNN algorithm. However, the SVM algorithm was also used (29, 37). Among the two patient/lesion-based studies, a total of 414 patients/lesions (103 positive vs. 311 negative) were identified. Only the EGC were placed in the positive group, whereas the gastric ulcers and non-cancerous were placed in the negative group. Both studies utilized CNN algorithm.

Among the 15 image-based EGC detection studies, the pooled AUC, sensitivity, specificity, PLR, NLR, and DOR were 0.94, 0.87 (95% CI, 0.87–0.88), 0.88 (95% CI, 0.87–0.88), 7.20 (95% CI, 4.32–12.00), 0.14 (95% CI, 0.09–0.23), and 48.77 (95% CI, 24.98–95.19), respectively (**Figures 5A–F**). The SCC and p-values were -0.44 and 0.10 (>0.05), respectively, suggesting no significant threshold effect among these studies.

Only two patient-based studies evaluated AI in the diagnosis of EGC, so meta-analysis was not performed. In Namikawa's

study, the sensitivity and specificity were 0.99 and 0.93, respectively. In Wu's study, the sensitivity and specificity were 1.00 and 0.8429, respectively.

Subgroup Analysis Based on Imaging Type

To compare the AI diagnostic performance of EEC and EGC detection using WLI and NBI endoscopic images, we performed a subgroup analysis based on imaging type. On the basis of the results of subgroup analysis, the NBI mode showed a better diagnostic performance than the WLI mode. The results are summarized in **Table 2**.

Meta-Analysis of AI-Assisted EGC Diagnosis Using WLI Endoscopic Images

Fourteen studies (16–22, 25, 28–33) reported the performance of AI-assisted EEC detection using WLI endoscopic images. Among the 14 image-based studies, the pooled AUC, sensitivity, specificity, PLR, NLR, and DOR were 0.97, 0.92 (95% CI, 0.90–0.93), 0.93 (95% CI, 0.91–0.94), 9.11 (95% CI, 6.04-13.75), 0.09 (95% CI, 0.06–0.13), and 136.06 (95% CI, 67.20–275.49), respectively. The SCC and

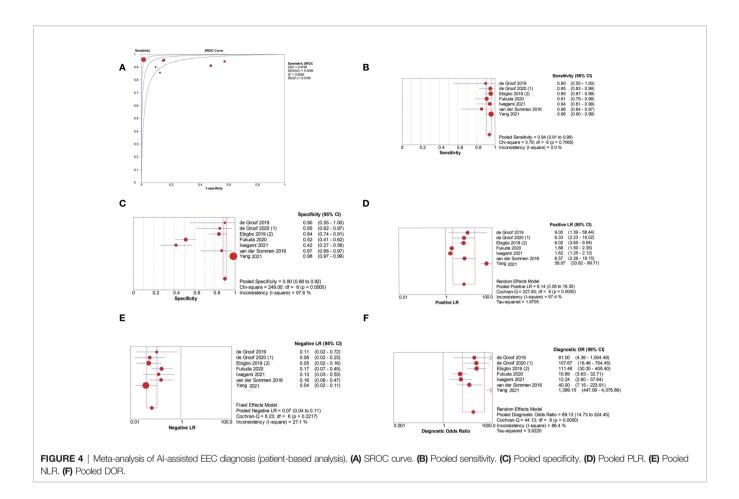

p-values were 0.24 and 0.40 (>0.05), respectively, indicating no significant threshold effect among these studies.

Among the five patient-based studies (17, 18, 21, 31, 33), the pooled AUC, sensitivity, specificity, PLR, NLR, and DOR were 0.95, 0.95 (95% CI, 0.92–0.98), 0.82 (95% CI, 0.74–0.88), 4.7 (95% CI, 3.32–6.65), 0.07 (95% CI, 0.04–0.12), and 86.48 (95% CI, 39.04–191.57), respectively. The SCC and p-values were 0.5 and 0.39 (>0.05), respectively, indicating no significant threshold effect among these studies.

Meta-Analysis of AI-Assisted EEC Diagnosis Using NBI Endoscopic Images

Seven studies (21, 23, 24, 26, 28, 30, 32) reported the AI-assisted EEC detection performance using NBI endoscopic images. Among the seven image-based studies, the pooled AUC, sensitivity, specificity, PLR, NLR, and DOR were 0.99, 0.98 (95% CI, 0.97–0.98), 0.95 (95% CI, 0.95–0.96), 14.00 (95% CI, 6.71–29.20), 0.05 (95% CI, 0.02–0.11), and 363.56 (95% CI, 108.47–1218.26), respectively. The SCC and p-values were -0.04 and 0.94 (>0.05), respectively, indicating no significant threshold effect among these studies. Only two patient-based studies evaluated AI for the diagnosis of EEC, so meta-analysis was not performed. In the study by Ebigbo et al., (21) the

sensitivity and specificity were 0.94 and 0.80, respectively. In the study by Fukuda et al. (24), the sensitivity and specificity were 0.91 and 0.52, respectively.

Meta-Analysis of AI-Assisted EGC Diagnosis Using WLI Endoscopic Images

Twelve studies (29, 34, 36, 40, 41, 43–49) reported the AI diagnosis performance of EGC detection using WLI endoscopic images. Eleven studies (29, 34, 36, 40, 41, 44–49) reported the AI diagnosis performance based on per image. In addition, only Wu's study (43) reported the AI diagnosis performance based on per lesion. Among the 11 image-based EGC detection studies, the pooled AUC, sensitivity, specificity, PLR, NLR, and DOR were 0.92, 0.86 (95% CI, 0.85–0.87), 0.87 (95% CI, 0.87–0.88), 6.12 (95% CI, 3.53–10.63), 0.21 (95% CI, 0.12–0.35), and 29.92 (95% CI, 14.23–62.90). The SCC and p-values were –0.35 and 0.30 (>0.05), respectively, indicating no significant threshold effect among these studies.

Meta-Analysis of AI-Assisted EGC Diagnosis Using NBI Endoscopic Images

Four studies (35, 37, 38, 42) reported the AI diagnosis performance for EGC using endoscopic NBI images based on per image. In

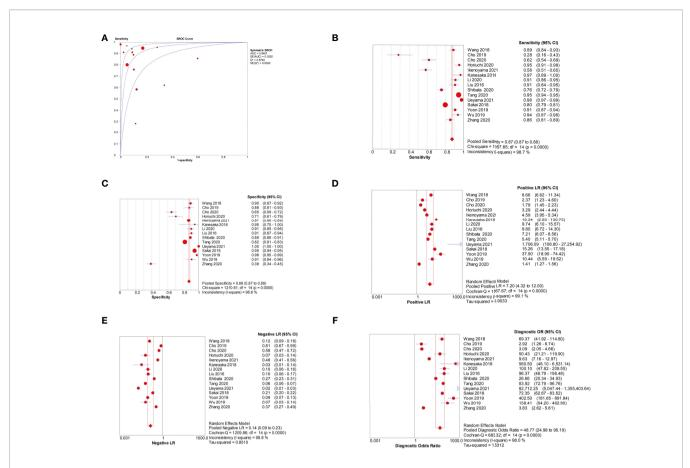

FIGURE 5 | Meta-analysis of Al-assisted EGC diagnosis (image-based analysis). (A) SROC curve. (B) Pooled sensitivity. (C) Pooled specificity. (D) Pooled PLR. (E) Pooled NLR. (F) Pooled DOR.

addition, no studies reported the AI diagnosis performance based on per lesion or per patient. Among the four image-based EGC detection studies, the pooled AUC, sensitivity, specificity, PLR, NLR, and DOR were 0.99, 0.97 (95% CI, 0.96–0.98), 0.96 (95% CI, 0.95-0.97), 25.92 (95% CI, 1.63–413.31), 0.05 (95% CI, 0.02–0.12), and 523.76 (95% CI, 37.39–7336.36), respectively. The SCC and p-values were -0.8 and 0.2 (>0.05), respectively, suggesting no significant threshold effect among these studies.

 TABLE 2 | Summary of subgroup analysis based on imaging type.

Subgroup	Number of included studies	Sensitivity (95% CI)	Specificity (95% CI)	PLR (95% CI)	NLR (95% CI)	DOR (95% CI)	AUC
EEC							
WLI							
image-based analysis	14	0.92 (0.90–0.93)	0.93 (0.91–0.94)	9.11 (6.04-13.75)	0.09 (0.06–0.13)	136.06 (67.20–275.49)	0.97
patient-based analysis BNI	5	0.95 (0.92-0.98)	0.82 (0.74–0.88)	4.70 (3.32–6.65)	0.07 (0.04–0.12)	86.48 (39.04–191.57)	0.95
image-based analysis	7	0.98 (0.97–0.98)	0.95 (0.95–0.96)	14.00 (6.71–29.20)	0.05 (0.02–0.11)	363.56 (108.47– 1218.26)	0.99
EGC						,	
WLI							
image-based analysis	11	0.86 (0.85–0.87)	0.87 (0.87–0.88)	6.12 (3.53–10.63)	0.21 (0.12–0.35)	29.92 (14.23–62.90)	0.92
NBI image-based analysis	4	0.97 (0.96–0.98)	0.96 (0.95–0.97)	25.92 (1.63–413.31)	0.05 (0.02–0.12)	523.76 (37.39–7336.36)	0.99

Subgroup Analysis Based on Pathologic Type in Esophagus

We also performed a subgroup analysis between early esophageal squamous cell carcinoma (EESCC) and early esophageal adenocarcinoma (EEAC). On the basis of the results of subgroup analysis, AI showed a better diagnostic performance in EESCC than EEAC. The results are summarized in **Table 3**.

Meta-Analysis of AI-Assisted EESCC Diagnosis Using Endoscopic Images (WLI/NBI Images)

Six studies (16, 23, 24, 26, 28, 33) reported the AI-assisted EESCC diagnosis performance using endoscopic images based on per image. Among the six image-based studies, the pooled AUC, sensitivity, specificity, PLR, NLR, and DOR were 0.99, 0.96 (95% CI, 0.96–0.97), 0.95 (95% CI, 0.95–0.96), 18.21 (95% CI, 10.07–32.93), 0.04 (95% CI, 0.01–0.11), and 491.74 (95% CI, 170.20–1420.71), respectively. The SCC and p-values were –0.20 and 0.70 (>0.05), respectively, indicating no significant threshold effect among these studies. Only two patient-based studies (24, 33) evaluated AI for the diagnosis of EESCC, so meta-analysis was not performed. In the study by Yang et al. (33), the sensitivity and specificity were 0.97 and 0.99, respectively. In the study by Fukuda et al. (24), the sensitivity and specificity were 0.91 and 0.52, respectively.

Meta-Analysis of AI-Assisted EEAC Diagnosis Using Endoscopic Images (WLI/NBI Images)

Ten studies (17–22, 25, 30–32) reported the AI-assisted EEAC diagnosis performance using endoscopic images based on per image. Among the 10 image-based studies, the pooled AUC, sensitivity, specificity, PLR, NLR, and DOR were 0.96, 0.93 (95% CI, 0.91–0.94), 0.89 (95% CI, 0.87–0.91), 7.41 (95% CI, 5.09–10.77), 0.10 (95% CI, 0.06–0.15), and 87.66 (95% CI, 44.40–173.08), respectively. The SCC and p-values were –0.03 and 0.93 (>0.05), respectively, indicating no significant threshold effect among these studies.

Among the five patient-based studies (17, 18, 21, 27, 31), the pooled AUC, sensitivity, specificity, PLR, NLR, and DOR were 0.96, 0.94 (95% CI, 0.89–0.97), 0.75 (95% CI, 0.68–0.81), 4.76 (95% CI, 1.69–13.38), 0.09 (95% CI, 0.05–0.17), and 51.94 (95% CI, 20.89–129.11), respectively. The SCC and p-values were 0.6 and 0.29 (>0.05), respectively, indicating no significant threshold effect among these studies.

DISCUSSION

In this study, we conducted a comprehensive literature search and included all studies that assessed diagnostic performance of AI in EUGIC using endoscopic images. Next, we conducted a metaanalysis to explore the diagnostic performance of AI in EUGIC detection. On the basis of our results, AI demonstrated an excellent diagnostic ability, with high accuracy, sensitivity, specificity, PLR, and DOR, and with low NLR in detecting EUGIC, suggesting the feasibility of AI-assisted EUGIC diagnosis in clinical practice. To the best of our knowledge, this is the first systematic review and metaanalysis that explored the AI-assisted detection of EUGIC based on upper gastrointestinal endoscopic images.

Endoscopy is the primary tool used in the diagnosis of UGIC (50, 51). However, EUGIC lesions manifest as indistinct mucosal alterations under the classic WLI images. Therefore, EUGIC detection is often highly dependent on endoscopist's experience and expertise (52). Previous studies also revealed that WLI-based EGC diagnosis is possible, but with poor sensitivity or specificity (36, 47, 48). More recently, AI-assisted image recognition makes remarkable breakthroughs in the field of medical imaging diagnosis and is gaining popularity in clinical practice (7-11, 53, 54). Traditional AI algorithms like SVM and decision trees require experts to manually design the image features, before the algorithm extracts the feature from images (53, 55). This results in the detection of only specific lesions, and in case the features are insufficient, satisfactory identification results cannot be obtained. Simultaneously, manual design is highly dependent on the previous knowledge of designers. Thus, it is not feasible to work with large amounts of data. At present, many studies on medical image recognition adopt deep learning algorithm based on CNN. The deep learning can automatically learn the most predictive characteristics from a large image data file with no requirement of previous knowledge and classify these images. In our study, most included studies used the CNN algorithm, so we did not compare the AI diagnostic ability between the different algorithms. Many studies demonstrated excellent AI performance in detecting early esophageal and stomach cancers with the CNN algorithm. Consistent with these studies, in our study, AI exhibited an excellent diagnosis performance for EUGIC with high accuracy, sensitivity, and specificity.

Although several advanced technologies like NBI, confocal laser endomicroscopy, and blue laser imaging have shown great promise

Subgroup Number of included stu		Sensitivity (95% CI)	Specificity (95% CI)	PLR (95% CI)	NLR (95% CI)	DOR (95% CI)	AUC
EESCC image-based analysis	6	0.96 (0.96–0.97)	0.95 (0.95–0.96)	18.21 (10.07–32.93)	0.04 (0.01–0.11)	491.74 (170.20– 1420.71)	0.99
EEAC						1420.71)	
image-based analysis	10	0.93 (0.91–0.94)	0.89 (0.87–0.91)	7.41 (5.09–10.77)	0.10 (0.06–0.15)	87.66 (44.40–173.08)	0.96
patient-based analysis	5	0.94 (0.89-0.97)	0.75 (0.68–0.81)	4.76 (1.69–13.38)	0.09 (0.05–0.17)	51.94 (20.89–129.11)	0.96

in the endoscopic detection of EUGIC, endoscopists still need extensive specialized training and substantial experience to identify early cancer lesions accurately. NBI endoscopy is an optical image-enhanced technology that better visualizes surface structures and blood vessels than does WLI (56). Multiple studies have demonstrated NBI has a high sensitivity in detecting EUGIC (37, 57, 58). To compare the AI diagnostic performance for EUGIC detection using WLI and NBI endoscopic images, we performed a subgroup analysis based on imaging type. On the basis of our results, the NBI imaging mode has a superior diagnostic performance for both EEC and EGC detection, with higher AUC, sensitivity, specificity, PLR and DOR, and lower NLR.

There are limitations to this study. First, most studies were based on the retrospective review of selected images. At the same time, the number of positive images and negative images included in some included studies was significantly different. All retrospective studies were considered at high risk for selection bias, so those studies might overestimate the diagnostic accuracy of AI. Second, few studies compared the diagnostic efficacy between AI and endoscopists, so we could not perform meta-analysis to compared the diagnostic efficacy between AI and endoscopists.

In conclusion, on the basis of our meta-analysis, AI achieved high accuracy in diagnosis of EUGIC. Further prospective studies comparing the diagnostic performance between AI and endoscopists are warranted.

REFERENCES

- Siegel RL, Miller KD, Jemal A. Cancer Statistics, 2020. CA Cancer J Clin (2020) 70:7–30. doi: 10.3322/caac.21590
- Veitch AM, Uedo N, Yao K, East JE. Optimizing Early Upper Gastrointestinal Cancer Detection at Endoscopy. *Nat Rev Gastroenterol Hepatol* (2015) 12:660–7. doi: 10.1038/nrgastro.2015.128
- Soetikno R, Kaltenbach T, Yeh R, Gotoda T. Endoscopic Mucosal Resection for Early Cancers of the Upper Gastrointestinal Tract. J Clin Oncol (2005) 23:4490–8. doi: 10.1200/JCO.2005.19.935
- Ono H, Yao K, Fujishiro M, Oda I, Uedo N, Nimura S, et al. Guidelines for Endoscopic Submucosal Dissection and Endoscopic Mucosal Resection for Early Gastric Cancer. *Dig Endosc* (2016) 28:3–15. doi: 10.1111/den.12518
- Mannath J, Ragunath K. Role of Endoscopy in Early Oesophageal Cancer. Nat Rev Gastroenterol Hepatol (2016) 13:720–30. doi: 10.1038/nrgastro. 2016.148
- Menon S, Trudgill N. How Commonly is Upper Gastrointestinal Cancer Missed at Endoscopy? A Meta-Analysis. *Endosc Int Open* (2014) 2:E46–50. doi: 10.1055/s-0034-1365524
- Mori Y, Kudo SE, Mohmed HEN, Misawa M, Ogata N, Itoh H, et al. Artificial Intelligence and Upper Gastrointestinal Endoscopy: Current Status and Future Perspective. *Dig Endosc* (2019) 31:378–88. doi: 10.1111/den.13317
- Hassan C, Spadaccini M, Iannone A, Maselli R, Jovani M, Chandrasekar VT, et al. Performance of Artificial Intelligence in Colonoscopy for Adenoma and Polyp Detection: A Systematic Review and Meta-Analysis. *Gastrointest Endosc* (2021) 93:77–85.e6. doi: 10.1016/j.gie.2020.06.059
- Chahal D, Byrne MF. A Primer on Artificial Intelligence and its Application to Endoscopy. Gastrointest Endosc (2020) 92:813–20.e4. doi: 10.1016/j.gie.2020.04.074
- Esteva A, Kuprel B, Novoa RA, Ko J, Swetter SM, Blau HM, et al. Dermatologist-Level Classification of Skin Cancer With Deep Neural Networks. *Nature* (2017) 542:115–8. doi: 10.1038/nature21056
- Liang H, Tsui BY, Ni H, Valentim CCS, Baxter SL, Liu G, et al. Evaluation and Accurate Diagnoses of Pediatric Diseases Using Artificial Intelligence. *Nat Med* (2019) 25:433–8. doi: 10.1038/s41591-018-0335-9

DATA AVAILABILITY STATEMENT

The original contributions presented in the study are included in the article/supplementary material. Further inquiries can be directed to the corresponding author.

AUTHOR CONTRIBUTION

DL designed the study. FK and JD screened electronic databases. MZ and XDL extracted data from the selected articles. XDL and XCL evaluated eligible study quality and potential bias risk. Statistical analyses were performed by YT and BL. DL wrote the manuscript. SS supervised the study. All authors contributed to the article and approved the submitted version.

FUNDING

This study is supported by the Key Research and Development Project of Science & Technology Department of Sichuan Province (20ZDYF1129) and the Applied Basic Research Project of Science & Technology Department of Luzhou city (2018-JYJ-45).

- Zhu Y, Wang QC, Xu MD, Zhang Z, Cheng J, Zhong YS, et al. Application of Convolutional Neural Network in the Diagnosis of the Invasion Depth of Gastric Cancer Based on Conventional Endoscopy. *Gastrointest Endosc* (2019) 89:806–15.e1. doi: 10.1016/j.gie.2018.11.011
- Ebigbo A, Messmann H. Artificial Intelligence in the Upper GI Tract: The Future is Fast Approaching. *Gastrointest Endosc* (2021) 93:1342–3. doi: 10.1016/j.gie.2021.01.012
- Whiting PF, Rutjes AW, Westwood ME, Mallett S, Deeks JJ, Reitsma JB, et al. QUADAS-2: A Revised Tool for the Quality Assessment of Diagnostic Accuracy Studies. Ann Intern Med (2011) 155:529–36. doi: 10.7326/0003-4819-155-8-201110180-00009
- Higgins JP, Thompson SG, Deeks JJ, Altman DG. Measuring Inconsistency in Meta-Analyses. BMJ (2003) 327:557–60. doi: 10.1136/bmj.327.7414.557
- Cai SL, Li B, Tan WM, Niu XJ, Yu HH, Yao LQ, et al. Using a Deep Learning System in Endoscopy for Screening of Early Esophageal Squamous Cell Carcinoma (With Video). *Gastrointest Endosc* (2019) 90:745–53.e2. doi: 10.1016/j.gie.2019.06.044
- de Groof J, van der Sommen F, van der Putten J, Struyvenberg MR, Zinger S, Curvers WL, et al. The Argos Project: The Development of a Computer-Aided Detection System to Improve Detection of Barrett's Neoplasia on White Light Endoscopy. United Eur Gastroenterol J (2019) 7:538–47. doi: 10.1177/ 2050640619837443
- de Groof AJ, Struyvenberg MR, Fockens KN, van derPutten J, van derSommen F, Boers TG, et al. Deep Learning Algorithm Detection of Barrett's Neoplasia With High Accuracy During Live Endoscopic Procedures: A Pilot Study (With Video). *Gastrointest Endosc* (2020) 91:1242–50. doi: 10.1016/j.gie.2019.12.048
- de Groof AJ, Struyvenberg MR, van der Putten J, van derSommen F, Fockens KN, Curvers WL, et al. Deep-Learning System Detects Neoplasia in Patients With Barrett's Esophagus With Higher Accuracy Than Endoscopists in a Multistep Training and Validation Study With Benchmarking. *Gastroenterology* (2020) 158:915–29.e4. doi: 10.1053/j.gastro.2019.11.030
- Ebigbo A, Mendel R, Probst A, Manzeneder J, Prinz F, de Souza LA Jr., et al. Real-Time Use of Artificial Intelligence in the Evaluation of Cancer in Barrett's Oesophagus. *Gut* (2020) 69:615–6. doi: 10.1136/gutjnl-2019-319460

- Ebigbo A, Mendel R, Probst A, Manzeneder J, Souza LA, Papa JP, et al. Computer-Aided Diagnosis Using Deep Learning in the Evaluation of Early Oesophageal Adenocarcinoma. *Gut* (2019) 68:1143–5. doi: 10.1136/gutjnl-2018-317573
- Mendel R, Ebigbo A, Probst A, Messmann H, Palm C. Barrett's Esophagus Analysis Using Convolutional Neural Networks. In: *Bildverarbeitung Für Die Medizin 2017* (2017). (Berlin, Heidelberg: Springer Vieweg). p. 80–5. doi: 10.1007/978-3-662-54345-0_23
- 23. Everson M, Herrera L, Li W, Luengo IM, Ahmad O, Banks M, et al. Artificial Intelligence for the Real-Time Classification of Intrapapillary Capillary Loop Patterns in the Endoscopic Diagnosis of Early Oesophageal Squamous Cell Carcinoma: A Proof-of-Concept Study. United Eur Gastroenterol J (2019) 7:297–306. doi: 10.1177/2050640618821800
- 24. Fukuda H, Ishihara R, Kato Y, Matsunaga T, Nishida T, Yamada T, et al. Comparison of Performances of Artificial Intelligence Versus Expert Endoscopists for Real-Time Assisted Diagnosis of Esophageal Squamous Cell Carcinoma (With Video). *Gastrointest Endosc* (2020) 92:848–55. doi: 10.1016/j.gie.2020.05.043
- Ghatwary N, Zolgharni M, Ye X. Early Esophageal Adenocarcinoma Detection Using Deep Learning Methods. Int J Comput Assist Radiol Surg (2019) 14:611–21. doi: 10.1007/s11548-019-01914-4
- 26. Guo L, Xiao X, Wu C, Zeng X, Zhang Y, Du J, et al. Real-Time Automated Diagnosis of Precancerous Lesions and Early Esophageal Squamous Cell Carcinoma Using a Deep Learning Model (With Videos). *Gastrointest Endosc* (2020) 91:41–51. doi: 10.1016/j.gie.2019.08.018
- Iwagami H, Ishihara R, Aoyama K, Fukuda H, Shimamoto Y, Kono M, et al. Artificial Intelligence for the Detection of Esophageal and Esophagogastric Junctional Adenocarcinoma. J Gastroenterol Hepatol (2021) 36:131–6. doi: 10.1111/jgh.15136
- Li B, Cai SL, Tan WM, Li JC, Yalikong A, Feng XS, et al. Comparative Study on Artificial Intelligence Systems for Detecting Early Esophageal Squamous Cell Carcinoma Between Narrow-Band and White-Light Imaging. World J Gastroenterol (2021) 27:281–93. doi: 10.3748/wjg.v27.i3.281
- Liu DY, Gan T, Rao NN, Xing YW, Zheng J, Li S, et al. Identification of Lesion Images From Gastrointestinal Endoscope Based on Feature Extraction of Combinational Methods With and Without Learning Process. *Med Image Anal* (2016) 32:281–94. doi: 10.1016/j.media.2016.04.007
- Hashimoto R, Requa J, Dao T, Ninh A, Tran E, Mai D, et al. Artificial Intelligence Using Convolutional Neural Networks for Real-Time Detection of Early Esophageal Neoplasia in Barrett's Esophagus (With Video). *Gastrointest Endosc* (2020) 91:1264–71.e1. doi: 10.1016/j.gie.2019.12.049
- van der Sommen F, Zinger S, Curvers WL, Bisschops R, Pech O, Weusten BL, et al. Computer-Aided Detection of Early Neoplastic Lesions in Barrett's Esophagus. *Endoscopy* (2016) 48:617–24. doi: 10.1055/s-0042-105284
- 32. Wang YK, Syu HY, Chen YH, Chung CS, Tseng YS, Ho SY, et al. Endoscopic Images by a Single-Shot Multibox Detector for the Identification of Early Cancerous Lesions in the Esophagus: A Pilot Study. *Cancers (Basel)* (2021) 13:321. doi: 10.3390/cancers13020321
- 33. Yang XX, Li Z, Shao XJ, Ji R, Qu JY, Zheng MQ, et al. Real-Time Artificial Intelligence for Endoscopic Diagnosis of Early Esophageal Squamous Cell Cancer (With Video). *Dig Endosc* (2021) 33:1075–84. doi: 10.1111/ den.13908
- 34. Wang ZJ GJ, Meng QQ, Yang T, Wang ZY, Chen XC, Wang D, et al. Application of Artificial Intelligence for Automatic Detection of Early Gastric Cancer by Training a Deep Learning Model. *Chin J Dig Endosc* (2018) 35:6. doi: 10.3760/cma.j.issn.1007-5232.2018.08.004
- 35. Horiuchi Y, Aoyama K, Tokai Y, Hirasawa T, Yoshimizu S, Ishiyama A, et al. Convolutional Neural Network for Differentiating Gastric Cancer From Gastritis Using Magnified Endoscopy With Narrow Band Imaging. *Dig Dis Sci* (2020) 65:1355–63. doi: 10.1007/s10620-019-05862-6
- 36. Ikenoyama Y, Hirasawa T, Ishioka M, Namikawa K, Yoshimizu S, Horiuchi Y, et al. Detecting Early Gastric Cancer: Comparison Between the Diagnostic Ability of Convolutional Neural Networks and Endoscopists. *Dig Endosc* (2021) 33:141–50. doi: 10.1111/den.13688
- Kanesaka T, Lee TC, Uedo N, Lin KP, Chen HZ, Lee JY, et al. Computer-Aided Diagnosis for Identifying and Delineating Early Gastric Cancers in Magnifying Narrow-Band Imaging. *Gastrointest Endosc* (2018) 87:1339–44. doi: 10.1016/j.gie.2017.11.029

- Li L, Chen Y, Shen Z, Zhang X, Sang J, Ding Y, et al. Convolutional Neural Network for the Diagnosis of Early Gastric Cancer Based on Magnifying Narrow Band Imaging. *Gastric Cancer* (2020) 23:126–32. doi: 10.1007/s10120-019-00992-2
- Namikawa K, Hirasawa T, Nakano K, Ikenoyama Y, Ishioka M, Shiroma S, et al. Artificial Intelligence-Based Diagnostic System Classifying Gastric Cancers and Ulcers: Comparison Between the Original and Newly Developed Systems. *Endoscopy* (2020) 52:1077–83. doi: 10.1055/a-1194-8771
- Shibata T, Teramoto A, Yamada H, Ohmiya N, Saito K, Fujita H. Automated Detection and Segmentation of Early Gastric Cancer From Endoscopic Images Using Mask R-CNN. *Appl Sci* (2020) 10:3842. doi: 10.3390/app10113842
- 41. Tang D, Wang L, Ling T, Lv Y, Ni MH, Zhan Q, et al. Development and Validation of a Real-Time Artificial Intelligence-Assisted System for Detecting Early Gastric Cancer: A Multicentre Retrospective Diagnostic Study. *EBioMedicine* (2020) 62:103146. doi: 10.1016/j.ebiom.2020.103146
- 42. Ueyama H, Kato Y, Akazawa Y, Yatagai N, Komori H, Takeda T, et al. Application of Artificial Intelligence Using a Convolutional Neural Network for Diagnosis of Early Gastric Cancer Based on Magnifying Endoscopy With Narrow-Band Imaging. J Gastroenterol Hepatol (2021) 36:482–9. doi: 10.1111/jgh.15190
- 43. Wu L, He X, Liu M, Xie HP, An P, Zhang J, et al. Evaluation of the Effects of an Artificial Intelligence System on Endoscopy Quality and Preliminary Testing of its Performance in Detecting Early Gastric Cancer: A Randomized Controlled Trial. *Endoscopy* (2021) 53:1199–207. doi: 10.1055/a-1350-5583
- 44. Sakai ST Y, Hori K, Nishimura M, Ikematsu H, Yano T, Yokota H. Automatic Detection of Early Gastric Cancer in Endoscopic Images Using a Transferring Convolutional Neural Network. 40th Annu Int Conf IEEE Eng Med Biol Soc (2018), 2018: 4138–41. doi: 10.1109/EMBC.2018.8513274
- Yoon HJ, Kim S, Kim JH, Keum JS, Oh SI, Jo J, et al. A Lesion-Based Convolutional Neural Network Improves Endoscopic Detection and Depth Prediction of Early Gastric Cancer. J Clin Med (2019) 8:1310. doi: 10.3390/jcm8091310
- Wu L, Zhou W, Wan X, Zhang J, Shen L, Hu S, et al. A Deep Neural Network Improves Endoscopic Detection of Early Gastric Cancer Without Blind Spots. *Endoscopy* (2019) 51:522–31. doi: 10.1055/a-0855-3532
- Zhang L, Zhang Y, Wang L, Wang J, Liu Y. Diagnosis of Gastric Lesions Through a Deep Convolutional Neural Network. *Dig Endosc* (2020) 33:788– 96. doi: 10.1111/den.13844
- Cho BJ, Bang CS, Park SW, Yang YJ, Seo SI, Lim H, et al. Automated Classification of Gastric Neoplasms in Endoscopic Images Using a Convolutional Neural Network. *Endoscopy* (2019) 51:1121–9. doi: 10.1055/a-0981-6133
- Cho BJ, Bang CS, Lee JJ, Seo CW, Kim JH. Prediction of Submucosal Invasion for Gastric Neoplasms in Endoscopic Images Using Deep-Learning. J Clin Med (2020) 9:1858. doi: 10.3390/jcm9061858
- Hamashima C. Update Version of the Japanese Guidelines for Gastric Cancer Screening. Jpn J Clin Oncol (2018) 48:673–83. doi: 10.1093/jjco/hyy077
- di Pietro M, Canto MI, Fitzgerald RC. Endoscopic Management of Early Adenocarcinoma and Squamous Cell Carcinoma of the Esophagus: Screening, Diagnosis, and Therapy. *Gastroenterology* (2018) 154:421–36. doi: 10.1053/ j.gastro.2017.07.041
- Yamazato T, Oyama T, Yoshida T, Baba Y, Yamanouchi K, Ishii Y, et al. Two Years' Intensive Training in Endoscopic Diagnosis Facilitates Detection of Early Gastric Cancer. *Intern Med* (2012) 51:1461–5. doi: 10.2169/internalmedicine.51.7414
- Orrù G, Pettersson-Yeo W, Marquand AF, Sartori G, Mechelli A. Using Support Vector Machine to Identify Imaging Biomarkers of Neurological and Psychiatric Disease: A Critical Review. *Neurosci Biobehav Rev* (2012) 36:1140– 52. doi: 10.1016/j.neubiorev.2012.01.004
- Tang Y, Zheng Y, Chen X, Wang W, Guo Q, Shu J, et al. Identifying Periampullary Regions in MRI Images Using Deep Learning. *Front Oncol* (2021) 11:674579. doi: 10.3389/fonc.2021.674579
- Erickson BJ, Korfiatis P, Akkus Z, Kline TL. Machine Learning for Medical Imaging. *Radiographics* (2017) 37:505–15. doi: 10.1148/rg.2017160130
- 56. Zhang Q, Wang F, Chen ZY, Wang Z, Zhi FC, Liu SD, et al. Comparison of the Diagnostic Efficacy of White Light Endoscopy and Magnifying Endoscopy With Narrow Band Imaging for Early Gastric Cancer: A Meta-Analysis. *Gastric Cancer* (2016) 19:543–52. doi: 10.1007/s10120-015-0500-5
- Zhao YY, Xue DX, Wang YL, Zhang R, Sun B, Cai YP, et al. Computer-Assisted Diagnosis of Early Esophageal Squamous Cell Carcinoma Using Narrow-Band Imaging Magnifying Endoscopy. *Endoscopy* (2019) 51:333–41. doi: 10.1055/a-0756-8754

 Horiuchi Y, Hirasawa T, Ishizuka N, Tokai Y, Namikawa K, Yoshimizu S, et al. Performance of a Computer-Aided Diagnosis System in Diagnosing Early Gastric Cancer Using Magnifying Endoscopy Videos With Narrow-Band Imaging (With Videos). *Gastrointest Endosc* (2020) 92:856–65.e1. doi: 10.1016/j.gie.2020.04.079

Conflict of Interest: The authors declare that the research was conducted in the absence of any commercial or financial relationships that could be construed as a potential conflict of interest.

Publisher's Note: All claims expressed in this article are solely those of the authors and do not necessarily represent those of their affiliated organizations, or those of the publisher, the editors and the reviewers. Any product that may be evaluated in this article, or claim that may be made by its manufacturer, is not guaranteed or endorsed by the publisher.

Copyright © 2022 Luo, Kuang, Du, Zhou, Liu, Luo, Tang, Li and Su. This is an openaccess article distributed under the terms of the Creative Commons Attribution License (CC BY). The use, distribution or reproduction in other forums is permitted, provided the original author(s) and the copyright owner(s) are credited and that the original publication in this journal is cited, in accordance with accepted academic practice. No use, distribution or reproduction is permitted which does not comply with these terms.