Total Hip Arthroplasty in Ochronotic Arthropathy: A Case Report

Sujoy Bhattacharjee¹, Akhil Ahlawat¹, Avijeet Prasad¹, Rajib Kumar Das¹

Learning Point of the Article:

THA with dual mobility cup (DMC) is a promising solution for ochronotic arthropathy, as it enhances joint stability, mobility, and durability, and reduces implant failure and dislocation risk.

Abstract

Introduction: Total hip arthroplasty (THA) is a common procedure used to treat various hip conditions. However, patients with ochronotic arthropathy, a rare genetic disorder characterized by the abnormal accumulation of homogentisic acid, are at a higher risk of post-surgical dislocation and instability due to poor bone quality and joint degeneration.

Case Report: This case study features a 52-year-old male patient diagnosed with ochronotic arthropathy who underwent bilateral THA with the use of a dual mobility cup (DMC). Ochronotic arthropathy had caused significant joint degeneration and stiffness, leading to considerable functional impairment.

Conclusion: The application of a DMC in THA for patients with ochronotic arthropathy has shown promising outcomes. The DMC offers increased range of motion and improved stability, effectively reducing the risk of post-surgical dislocation and implant failure. This case study highlights the potential of DMC as a viable solution for addressing the challenges posed by poor bone quality in patients with ochronotic arthropathy undergoing THA.

Keywords: Total hip arthroplasty, ochronotic arthropathy, dislocation, dual mobility cup, range of motion.

Introduction

Total hip arthroplasty (THA) is widely acknowledged as a highly successful surgical procedure that effectively alleviates pain and enhances the functional capacity of patients who suffer from end-stage hip arthritis that has not responded to non-operative treatments [1].

Ochronotic arthropathy is a rare musculoskeletal condition associated with alkaptonuria, which is a rare genetic disorder caused by a deficiency of the enzyme homogentisate 1,2dioxygenase [2]. This enzyme is responsible for the breakdown of aromatic amino acids, including tyrosine and phenylalanine, resulting in the accumulation of homogentisic acid in the body,

lending the development of ochronotic arthropathy [3]. Ochronotic arthropathy is inherited in an autosomal recessive pattern, and its prevalence ranges from 1 in 1,000,000 to 1 in 250,000 [4].

The pathogenesis of ochronotic arthropathy is due to the abnormal accumulation of homogentisic acid, which is a strong reducing agent that converts to a dark pigment upon oxidation [5]. This pigment deposits in the cartilage, tendons, ligaments, capsule, and articular cartilage of peripheral joints, leading to loss of elasticity and poor resistance to mechanical strain [6]. Ochronotic arthropathy is typically asymptomatic until the third or fourth decade of life, and symptoms include low back pain,

	Author's Photo Gallery			
Access this article online				
Website: www.jocr.co.in	Dr. Sujoy Bhattacharjee	Dr. Akhil Ahlawat	Dr. Avijeet Prasad	Dr. Rajib Kumar Das
DOI: https://doi.org/10.13107/jocr.2023.v13.i12.4090	¹ Department of Orthopaedics, Sarvodaya Hospital Re Address of Correspondence: Dr. Sujoy Bhattacharjee, Department of Orthopaedics, Robotic Joint Replacen E-mail: propesi2020@gmail.com			
Submitt	ed: 17/09/2023; Review: 04/10/20 <mark>23; Acce</mark>	epted: November 2023;	Published: December 202	23

DOI: https://doi.org/10.13107/jocr.2023.v13.i12.4090

This is an open access journal, and articles are distributed under the terms of the Creative Commons Attribution-NonCommercial-ShareAlike 4.0 License https://creativecommons.org/licenses/by-ncsa/4.0/, which allows others to remix, tweak, and build upon the work non-commercially, as long as appropriate credit is given and the new creations are licensed under the identical terms



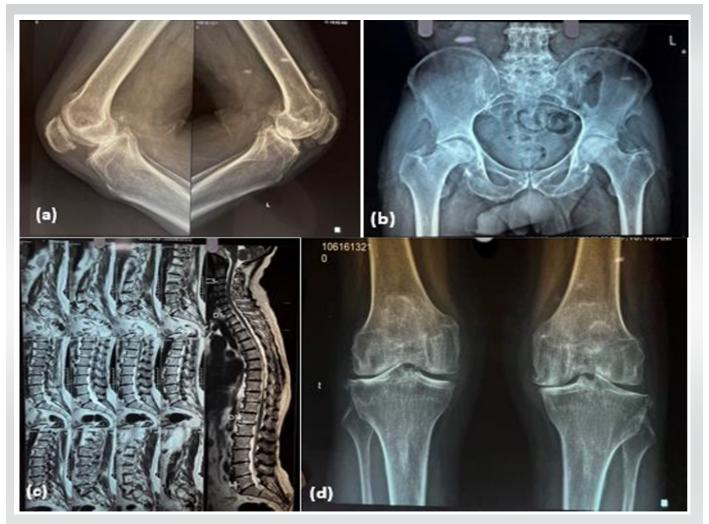

Figure 1: (a) Lateral Radiographic view of knee with fixed flexion deformity (b) x ray pelvis with bilateral hip showing osteoarthritis both hip © MRI spine findings: Disc herniation at multiple levels (C4-5,C5-6,C6-7,T12-L1,L5-S1). (d) Osteoarthritis both knee.

stiffness, and degenerative arthritis of the knee, hip, and shoulder [7].

Treatment options for ochronotic arthropathy are limited, and THA poses unique challenges due to the deposition of homogentisic acid in connective tissues, resulting in joint degeneration and stiffness [8]. However, the dual mobility cup (DMC) has emerged as a promising solution for THA in ochronotic arthropathy, providing increased range of motion (ROM) and stability to help reduce the risk of dislocation and implant failure [9].

Case Report

A 52-year-old male patient reported to the department of joint replacement Sarvodaya Hospital, a tertiary care hospital. He presented with chief complaints of stiffness in the back and bilateral painful hip joints, causing a limp. The pain was dull aching in nature, non-radiating, and localized to the hip region. The patient gave a positive medical history of similar pain for the past 2 years, which had flared up in the past 4 months, to the extent that he failed to perform daily activities. The patient also complained that his urine would turn brown on standing for some time after voiding. Later, the urine analysis showed the presence of HGA with an elevation factor of 2637.00, which is suggestive of Alkaptonuria. The family history of similar complaints was negative. However, the stiffness of the back was medically intervened through regular physiotherapy and was alleviated.

On physical examination, stiffness of the spine was tested with SCHOBERS, which was negative (test to determine if there is a decrease in lumbar spine ROM due to any chronic condition). Fixed flexion deformities were found 5° and 10° noted in right and left knee respectively with a further flexion possible up to 120° bilaterally. Further evaluation showed that both the anterior superior iliac spine of the hip was at the same level



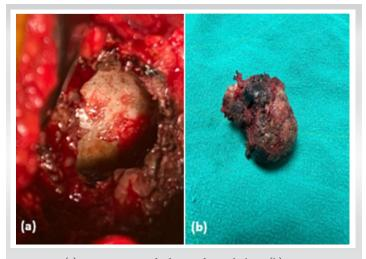

Figure 2: (a) Intraoperative findings of acetabulum (b) post-operative extracted capsular femoral head.

without any increase in lumbar lordosis. Bilateral Hip joint flexion of up to 90° degrees was possible with painful restriction of internal and external rotation of the hips when the hips and knees were extended and in 90° of flexion. Radiological examination revealed severe degenerative changes of both knee and hip joint with tendinous calcification of the pelvis; spinal Xray reveals ankylosis straightening of the lumbar lordosis with striking calcification of the intervertebral disc. Magnetic resonance imaging of the spine showed widespread involvement of the cervical and lumbar vertebrae with disc herniation at multiple levels (C4-5,C5-6,C6-7, T12-L1,L5-S1) (Fig. 1) without canal compromise at both cervical and lumbar spine with relative sparing of the dorsal vertebrae.

The patient was admitted to the hospital for the complaint of painful hip joints, causing a limp, and so underwent THA bilaterally in 2 sittings with an interval of 17 days, by

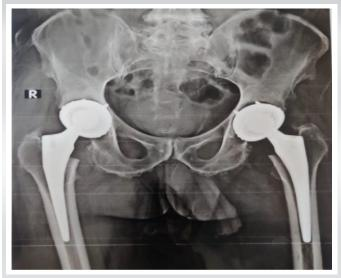

Figure 4: Post-op X-ray showing implant insitu.

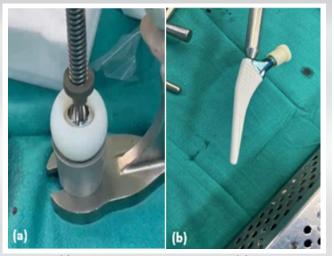

Figure 3: (a) Assembled dual mobility liner (b) porous-coated uncemented femoral stem.

posterolateral approach (Moores aka Southern approach) where the skin was incised 10 cm distal to the posterior superior iliac approach and was extended distally and laterally to the greater trochanter. The approach is considered safe and provides easy access to the hip joint without any disruption to the abductor mechanism. Intraoperatively, the soft tissues, the articular cartilage, and the acetabulum with capsule were found to be brown to dark in color, while the femoral head was observed to be brownish to black in color (Fig. 2) The pigmented cartilaginous surface, bone, and hypertrophied synovium were sent for histopathological evaluation (Fig. 2b). Hydroxyapatite-coated spiked titanium acetabular cup with a dual mobility liner and porous-coated uncemented femoral stem was used for fixation, as it provides durable osseointegration (Fig. 3 and 4). On the 1st post-operative day, complete weight bearing was allowed. The patient was discharged on the 3rd post-operative day, and walking was allowed with support due to the pathological involvement of the bilateral knee joint. Significant improvements were seen in R.O.M and joint stability at 6 months' follow-up (Table 1). Marked improvements when dealing with day-to-day activities

Category	Right Hip	Left Hip
Flexion	0°–105°	0°–95°
Abduction	0°–30°	0°–30°
Adduction	0°–30°	0°–20°
Extension	0°–10°	0°–10°
Medial Rotation	0°–20°	0°–7°
Lateral Rotation	0°–18°	0°–8°

Table 1: Post-operative improvement in the range of motion.



Activities of Daily Living Assessment	Pre-operative	Post-operative
Pain	10 points	44 points
Support devices	5 points (Needed support)	11 points (No support needed)
Distance walked	2 points (Walking indoors only)	11 points (Unlimited walking)
Limp	0 points (Severe)	8 points (Slight Limp)
Put on shoes and socks	2 points (Difficulty in putting)	4 points (Ease in putting)
Stairs	1 point (Climbs with difficulty)	2 points (Climbs normally)
Enter public transportation	0 points (Unable to enter)	1 point (Able to use)
Sitting	3 points (Able to sit on chair for 30 mins)	5 points (Can sit for an hour)
Absence of deformity	4 points (No marked deformity)	4 points (No marked deformity)
Total degrees of flexion	3.6 points (80–90° of flexion)	3.9 points (100–110° of flexion)
Total degrees of external rotation	0 points (0° of external rotation)	0.3 points (10–15° of external rotation)
	Total Harris Hip Score: 30.60%	Total Harris Hip Score: 95%

Table 2: Improvements in the Harris Hip Score before and after the treatment.

were also observed, and the pre-operative and post-operative differences were evaluated through the Harris Hip Score (Table 2).

Discussion

Patients with ochronotic arthropathy who also display complications such as spinal stenosis or vertebral prolapse, causing unilateral or bilateral buttock or lower extremity pain, heaviness, numbness, or weakness and which aggravates on walking, in cases as such treatment with THA show paramount clinical improvements (Fig. 1c). However, in the Asian culture, squatting is a common activity that can increase the risk of implant failure and dislocation after THA. Squatting involves deep flexion of the hip joint, which can cause the femoral head to move out of the socket of the implant, leading to instability and dislocation. In addition, the uneven distribution of forces on the implant during squatting can cause it to wear out or loosen over time. One successful option of this is the use of a DMC approach, as supported by multiple studies [10, 11]. In a retrospective study, the outcomes of 23 patients with ochronotic arthropathy who underwent THA with DMC has been shown to provide excellent stability and a low rate of dislocation, with no instances of aseptic loosening or implant fracture, which are common drawbacks of conventional surgical approaches [12].

Based on previously published data, DMC demonstrated greater efficacy compared to other implants in patients who underwent THA. In addition, a study found that the dual mobility group had a significantly lower rate of dislocation than the conventional group (1.5% vs. 6.7%) [13]. Moreover, in another study consisting of 28 patients with ochronotic arthropathy, the DMC provided excellent stability and a low rate of dislocation, with no instances of component revision or dislocation. These findings have significant implications for future surgical procedures, particularly in terms of improving patient outcomes and reducing the risk of complications [14].

In patients at high risk of dislocation after primary THA, the DMC resulted in better outcomes than using fixed bearing THA. The study recommends the use of contemporary DM-bearing Vitamin-E-infused highly cross-linked polyethylene (VEPE) for patients with high life expectancy and early compelling hip stability. However, longer follow-up periods are necessary to assess the overall outcomes. This study highlights the importance of selecting the appropriate implant for THA in high-risk patients [15].

Overall, the use of a DMC in THA for ochronotic arthropathy appears to be a promising solution to the increased risk of dislocation associated with this condition. However, further



research is needed to fully evaluate the long-term outcomes and potential complications of this approach.

Conclusion

The successful use of a DMC in THA for patients with ochronotic arthropathy improves joint stability, mobility, and decreases the risk of implant failure and dislocation. This treatment option has the potential to benefit patients with different degenerative diseases, including osteoarthritis, osteoporosis, and ochronotic arthropathy. However, patients must be informed about the possibility of consecutive replacement surgeries and recurrent postoperative effusions, which are frequently encountered in these patients. THA remains an effective and preferred treatment option for patients with ochronotic arthropathy, and the use of DMC can improve their quality of life.

Clinical Message

The use of DMC in THA is increasing worldwide, with the primary aim of reducing dislocation rates. DMC offers the benefit of increased stability without compromising clinical outcomes and implant longevity. However, there may be potential complications such as postoperative infection and recurrent postoperative effusions. It is important to review the evidence for the indications for dual-mobility implants in both primary and revision THA.

Declaration of patient consent: The authors certify that they have obtained all appropriate patient consent forms. In the form, the patient has given the consent for his/ her images and other clinical information to be reported in the journal. The patient understands that his/ her names and initials will not be published and due efforts will be made to conceal their identity, but anonymity cannot be guaranteed.

Conflict of interest: Nil Source of support: None

References

1. Austin MS, Higuera CA, Rothman RH. Total hip arthroplasty at the rothman institute. HSS J 2012;8:146-50.

2. Khan AH, Afroze B, Majid H, Zaidi Y, Jamil A, Jafri L. Musculoskeletal manifestations in Alkaptonuria: A cross-sectional study. Medicine (Baltimore) 2021;100:e28241.

3. Bernini A, Spiga O, Santucci A. Structure-function relationship of homogentisate 1,2-dioxygenase: Understanding the genotype-phenotype correlations in the rare genetic disease alkaptonuria. Curr Protein Pept Sci 2023;24:380-92.

4. Couto A, Sá Rodrigues A, Oliveira P, Seara M. Ochronotic arthropathy-a rare clinical case. Oxf Med Case Reports 2018;2018:omy069.

5. Inoue S, Iwata Y, Yoh K, Nakamura Y, Maruo S. A case of ochronotic arthropathy treated with total hip arthroplasty. Mod Rheumatol 2003;13:270-6.

6. Hughes JH, Keenan CM, Sutherland H, Edwards HR, Wilson PJ, Ranganath LR, et al. Anatomical distribution of ochronotic pigment in alkaptonuric mice is associated with calcified cartilage chondrocytes at osteochondral interfaces. Calcif Tissue Int 2021;108:207-18.

7. Gil JA, Wawrzynski J, Waryasz GR. Orthopedic manifestations of ochronosis: Pathophysiology, presentation, diagnosis, and management. Am J Med 2016;129:536.e1-6.

8. Pachore JA, Shah VI, Upadhyay S, Shah K, Sheth A,

Kshatriya A. Primary hip arthroplasty for the treatment of alkaptonuric hip arthritis: 3- to 24-year follow-ups. Arthroplasty 2019;1:8.

9. Kreipke R, Rogmark C, Pedersen AB, Kärrholm J, Hallan G, Havelin LI, et al. Dual mobility cups: Effect on risk of revision of primary total hip arthroplasty due to osteoarthritis. J Bone Joint Surg 2019;101:169-76.

10. Lee WC, Tan TL, Chan YH. Total knee arthroplasty in ochronosis arthropathy: A case report and systematic review. Case Rep Orthop 2019;2019:1871856.

11. Harada S, Hamai S, Gondo H, Higaki H, Ikebe S, Nakashima Y. Squatting after total hip arthroplasty: Patient-reported outcomes and in vivo three-dimensional kinematic study. J Arthroplasty 2022;37:734-41.

12. de l'Escalopier N, Dumaine V, Auberger G, Babinet A, Courpied JP, Anract P, et al. Dual mobility constructs in revision total hip arthroplasty: Survivorship analysis in recurrent dislocation versus other indications at three to twelve-year follow-up. Int Orthop 2020;44:253-60.

13. Aguado-Maestro I, de Blas-Sanz I, Sanz-Peñas AE, Campesino-Nieto SV, Diez-Rodríguez J, Valle-López S, et al. Dual mobility cups as the routine choice in total hip arthroplasty. Medicina (Kaunas) 2022;58:528.

14. Lunebourg A, Mouhsine E, Cherix S, Ollivier M, Chevalley F, Wettstein M. Treatment of type B periprosthetic femur



fractures with curved non-locking plate with eccentric holes: Retrospective study of 43 patients with minimum 1-year followup. Orthop Traumatol Surg Res 2015;101:277-82.

15. Moon NH, Do MU, Kim JS, Seo JS, Shin WC. The

Conflict of Interest: Nil **Source of Support:** Nil

Consent: The authors confirm that informed consent was obtained from the patient for publication of this case report

usefulness of dual mobility cups in primary total hip arthroplasty patients at a risk of dislocation. Sci Rep 2022;12:774.

How to Cite this Article

Bhattacharjee S, Ahlawat A, Prasad A, Das RK. Total Hip Arthroplasty in Ochronotic Arthropathy: A Case Report. Journal of Orthopaedic Case Reports 2023 December; 13(12): 86-91.