



REVIEW

Open Access

Endoscopic rendez-vous after damage control surgery in treatment of retroperitoneal abscess from perforated duodenal diverticulum: a technical note and literature review

Ivan Barillaro¹, Veronica Grassi^{1,6*}, Angelo De Sol¹, Claudio Renzi², Giovanni Cochetti³, Francesco Barillaro³, Alessia Corsi², Alban Cacurri¹, Adolfo Petrini⁴, Lucio Cagini⁵, Carlo Boselli², Roberto Cirocchi¹ and Giuseppe Noya²

Abstract

Introduction: The duodenum is the second seat of onset of diverticula after the colon. Duodenal diverticulosis is usually asymptomatic, but duodenal perforation with abscess may occur.

Case presentation: Woman, 83 years old, emergency hospitalised for generalized abdominal pain. On the abdominal tomography in the third portion of the duodenum a herniation and a concomitant full-thickness breach of the visceral wall was detected. The patient underwent emergency surgery. A surgical toilette of abscess was performed passing through the perforated diverticula and the Petzer's tube drainage was placed in the duodenal lumen; the duodenostomic Petzer was endoscopically removed 4 months after the surgery.

Discussion: A review of medical literature was performed and our treatment has never been described.

Conclusion: For the treatment of perforated duodenal diverticula a sequential two-stage non resective approach is safe and feasible in selected cases.

Keywords: Duodenum, Diverticula, Complications, Perforation, Surgical treatment

Introduction

The duodenum is the most common site for diverticula after the colon [1]. Duodenal diverticula, which can be single or multiple, are found in 5-10% of radiologic and endoscopic exams [2]. In over 70% of cases they are localized in the second portion of the duodenum, less frequently in the third or the fourth one, exceptionally in the first one [2,3]. They are usually asymptomatic; on the other hand they can determine abdominal postprandial pain, dyspeptic disorders or colic-like pains [2]; diverticulitis, bleeding, perforation may rarely occur [4,5]. The first case report of duodenal diverticulosis, describing a diverticulum containing 22 gallstones, was performed in 1710 by Chomel [6]. Surgery is necessary only if symptoms are

persistent or if complications arise [7]: the diagnosis of perforated diverticula of the third duodenal portion is late and the management is still matter of debate [8-12]. In this technical note we report a new sequential treatment of perforated duodenal diverticula.

Case presentation

Woman, 83 years old, emergency hospitalised for generalized abdominal pain. She reported some alimentary vomiting episodes and diarrheic bowel had occurred during the 3 days before admission and a history of colonic diverticular disease. In the physical examination globular abdomen and pain after deep palpation of the epi-mesogastric region were observed. Laboratory tests resulted within the normal range: leukocytes were 4720/mm³ (normal range 4500-10800/mm³), hematocrit was 50,5% (normal range 38-46%), haemoglobin was 11.4 g/dl (normal range 12-16 g/dl). The patient underwent plain abdominal X-Ray, which revealed neither free sub-diaphragmatic

* Correspondence: veronicagrassi@hotmail.it

¹General and Emergency Surgical Clinic. S. Maria Hospital, University of Perugia, Terni, Italy

⁶General and Emergency Surgical Clinic. S. Maria Hospital, University of Perugia, Via Tristano di Joannuccio 1, Terni, Italy

Full list of author information is available at the end of the article

air nor air-fluid levels. Computed tomography (CT) scans, taken in emergency, showed a densitometric alteration in the periduodenal adipose tissue for the presence of multiple pools which extended along the right lateroconal fascia and occupied the anterior pararenal space, which includes the second and the third portion of the duodenum (Figure 1). At this exam a subtle perihepatic effusion layer was also detected. Within the third day from admission, after the onset of fever, leukocytosis, because of the increase of abdominal pain and the progressive clinical worsening a second abdominal CT scan was performed (Figure 2). This last radiological exam allowed to definitively exclude pneumoperitoneum; a wall herniation in the third portion of the duodenum containing endoluminal material and a breach in the medial wall of the same bowel segment were observed. Furthermore, contiguously to the duodenal breach, within the adipose tissue, in the context of an underlying fluid layer, air bubbles were detected. Being these findings strongly suggestive of a locally confined perforation, the patient in sepsis (temperature 39°C, increased heart rate, leukocytes 16400/mm³) underwent emergency surgery. A partial coloepiploic detachment, Kocher manoeuvre to the proximal half of the II duodenal portion and subsequent isolation of the III one were performed; at this level, on the upper edge, a perforated diverticulum occupied the retroperitoneal space and it was partly surrounded by an abscess. The large implant base of the diverticulum prevented both the resection and the direct suture, being the laceration too jagged, thickened and oedematous (Figure 3). The septic condition of the patient prevented a derivation surgery, which would have been time consuming, demolitive and hazardous. A surgical toilette of abscess was performed passing through the

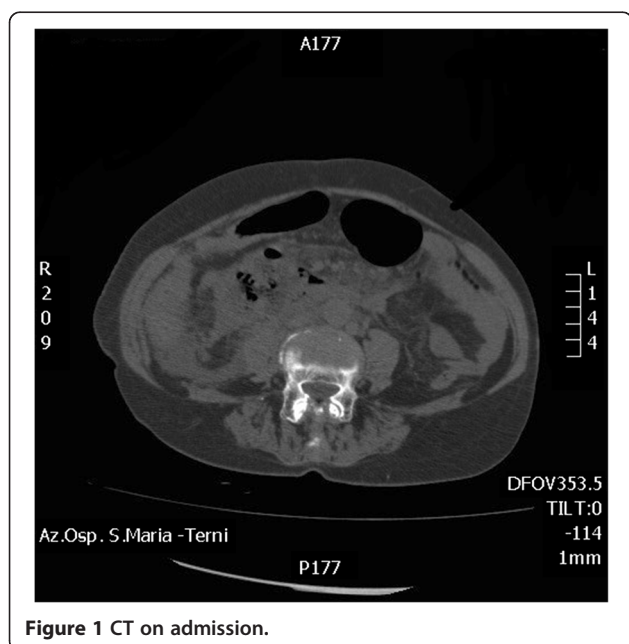

Figure 1 CT on admission.

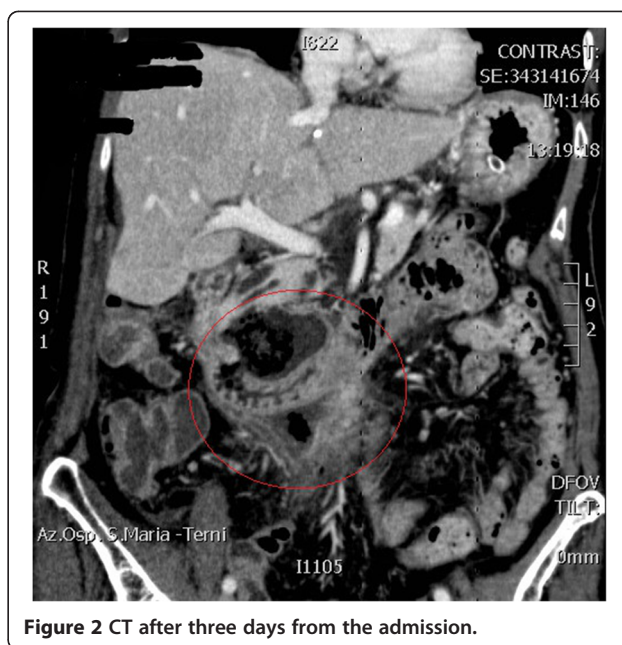

Figure 2 CT after three days from the admission.

perforated diverticula and the Petzer's tube drainage was placed in the duodenal lumen (Figure 4). On the first postoperative week the patient was fed with parenteral nutrition, on the second week the patient started a liquid diet and on the 15th postoperative day the patient got a solid diet. No postoperative complications occurred and the patient was discharged on the 30th postoperative day. The duodenostomic Petzer was endoscopically removed 4 months after the surgery. The Petzer's drainage tube was grasped by endoscopic transgastric way and then removed outside by oral way. In relation to the general condition of the patient was necessary to insert a nasogastric tube into the duodenum for 15 days to reduce the possibility of leak. During the procedure a nasogastric tube, previously anchored on the cutaneous edge of the Petzer, was pulled in the duodenum without effort, being the former on guide of the latter. A drainage tube was percutaneously positioned in the fistulous tract with its distal extremity outside the duodenum. Radiologic follow up with Gastrographin® confirmed the right position both of the nasogastric tube in the duodenum at the level of the fistulous orifice and of the drainage tube inside the tract, at about 4 cm from the wall of the duodenum. The drainage tube was left in place for 15 days (Figure 5). This procedure ensures less trauma and fewer potential complications in the subjects strongly debilitated. Fourteen days after, the patient underwent transit X-Ray with Gastromiro® which showed a normal passage of the contrast medium without any sign of spillages or fistulous tracts. Check-up carried out after 12 months shows normal results.

Discussion

In our technical note we reported a new surgical treatment of retroperitoneal abscess from diverticular perforation of

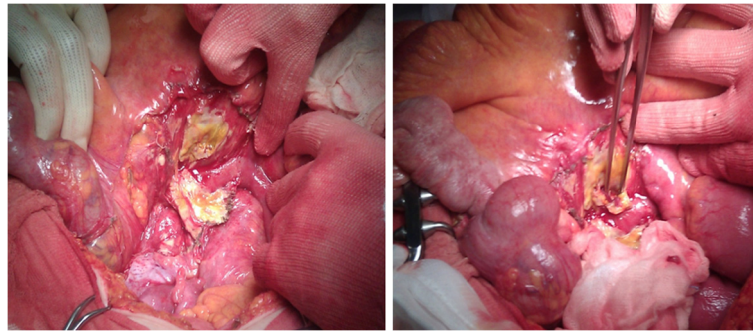

Figure 3 Intraoperative finding.

the III duodenal portion with endoscopic rendez-vous after damage control surgery. The advantage of this technique consists in performing a non-resective approach with no post operative complication rate. Duodenal diverticula located in the first portion have a low incidence; their site is on the anterior face or on the external right curve edge of the duodenum and their surgical management do not present remarkable technical difficulties. Duodenal diverticula are usually asymptomatic, surgery is needed in less than 3% of cases [8], when clinical manifestations or complications are observed. In about 10% of cases duodenal diverticula are symptomatic (bleeding, pain and nausea caused by distension or inflammation) [13,14] and they enter in the differential diagnosis of the acute abdomen [15-17]. Complications of duodenal diverticula are rare, but they could be devastating; the most frequent one is diverticulitis with perforation. Since diverticula of third portion are usually located in the retroperitoneal space, the onset of symptoms is often insidious and diagnosis is often delayed [18]. Even if several cases are described in which a conservative management with antibiotics and percutaneous drainage is preferred [19,20], this treatment should be taken only after a careful consideration. In

literature, several types of treatments are described, both surgical or conservative, according to the patient's condition and the localization of the duodenal diverticulum: segmental duodenectomies, pylorus-preserving pancreaticoduodenectomy (p-p Whipple), diverticulectomies [11]. At the moment, the conventional treatment is diverticulectomy with duodenal closure and drainage positioning, especially when they are located in the retroperitoneal space [21-23]. The revision of the medical literature does not reveal any surgical treatment equal to ours for complicated diverticula in the third duodenal portion. A review of medical literature was performed; the research was restricted to studies published between September 1985 and December 2012. We reviewed 40 studies producing 64 cases. We considered the treatment of the perforated duodenal diverticulum; the results of this review was reported in Table 1. Perforations were most commonly located in the second (78% of cases) and in the third portion of the duodenum (17% of cases). The most common approach is surgical (80% of cases), although only few reports of conservative management with antibiotics and percutaneous drainage are available (3% of cases). The indications to a surgical intervention and eventually the choice of the correct surgical

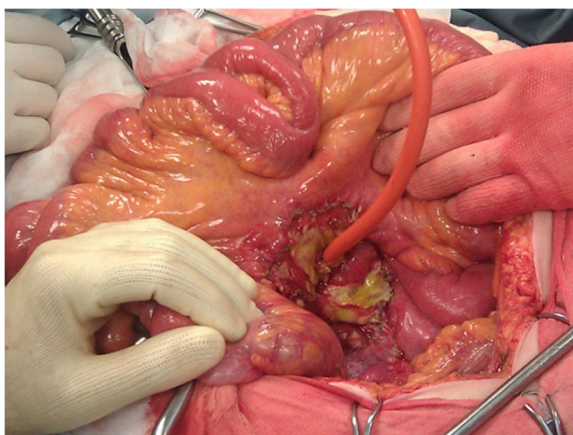

Figure 4 Petzer's tube drainage placement.

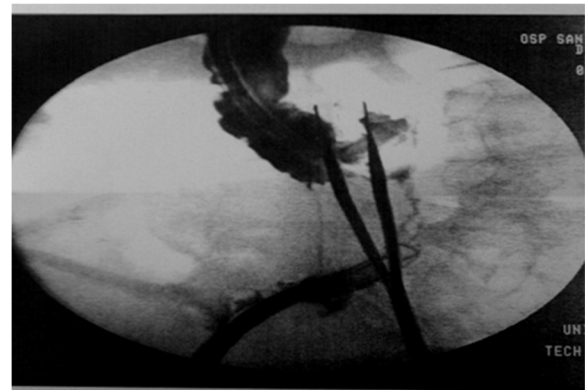

Figure 5 Nasogastric tube positioned in front of the diverticulum, anchored with a thread outside the drainage tube.

Table 1 Kind of treatment of perforated duodenal diverticulum reported in medical literature

Author	Pz	Duodenal portion	Year	Kind of treatment performed	Type of treatment	
					Surgical	Non-surgical
Thorson CM et al. [11]	4	II portion	2012	Non operative management		Bowel rest antibiotics
Metcalfe MJ et al. [24]	1	II portion	2010	Surgical treatment	Diverticulectomy	
Gottschalk U et al. [25]	1	II portion	2010	Endoscopic treatment		
Lee HH et al. [23]	1	II portion	2010	Surgical treatment	Laparoscopic Diverticulectomy	
Volchok J et al. [26]	1	II portion	2009	Surgical treatment	Diverticulectomy	
Lopez-Zarraga F et al. [27]	1	II portion	2009	Surgical treatment	Diverticulectomy	
Ames JT et al. [28]	8	II portion III portion	2009	Surgical treatment and nonoperative management	NR	Bowel rest antibiotics
Guinier D et al. [29]	1	II portion	2008	Surgical treatment	Diverticulectomy	NR
Schnueriger B et al. [10]	5	II Portion III Portion IV Portion	2008	Surgical treatment and nonoperative management	-Segmental duodenectomy -Pylorus-preserving duodeno-pancreatectomy (pp-Whipple) -Diverticulectomy	PTC tube, Bowel rest, Antibiotics
Martinez-Cecilia D et al. [19]	1	II Portion	2008	Conservative treatment	NR	Bowel Rest, Antibiotics and percutaneous drainage
Huang RY et al. [20]	1	II Portion	2007	Surgical treatment	Diverticulectomy	NR
Hirota S et al. [30]	1	II portion	2007	Surgical treatment	NR	NR
Andromanos N et al. [31]	1	II Portion	2007	Surgical treatment	Subtotal gastrectomy and antecolic anastomosis and retroperitoneal drainage	NR
Valenzuela Martínez MJ et al. [32]	1	II Portion	2006	Surgical treatment	Diverticulectomy	
Safioleas M et al. [33]	1	II portion	2006	Surgical treatment	Gastrojejunostomy, drenage	
Castellví J et al. [34]	1	III Portion	2006	Surgical treatment	Gastroenteroanastomosis and biliary drainage with Kehr, gastrojejunostomy	NR
Miller G et al. [8]	3	II Portion III Portion	2005	Surgical treatment and nonoperative management	Diverticulectomy, diversion (pyloric exclusion, gastrojejunostomy)	Antibiotics, bowel rest
Papalambros E et al. [35]	1	III Portion	2005	Surgical treatment	Diverticulectomy and duodenostomy at the second duodenal portion	
Lee VT et al. [36]	1	II Portion	2005	Surgical treatment	Roux -en- Y duodenojejunostomy.	
Bergman S et al. [22]	1	II portion	2005	Surgical treatment	Diverticulectomy and duodenotomy	
Marhin WW et al. [37]	2	II portion	2005	Surgical and conservative treatment	Diverticulectomy	Antibiotics therapy
Yokomuro S et al. [7]	1	II portion	2004	Surgical treatment	Primary closure with drainage	
Sakurai Y et al. [6]	1	II portion	2004	Surgical treatment	Diverticulectomy	
Yarze JC et al. [38]	1	II portion	2002	Surgical treatment	Diverticulectomy	
Franzen D et al. [16]	1	II portion	2002	Surgical treatment	Diverticulectomy	
Atmani A et al. [39]	2	II portion	2002	Surgical treatment	Diverticulectomy lateral duodenostomy, T tube	
Gulotta G et al. [40]	1	II portion	2001	Surgical treatment	Diverticulo-jejunostomy on a Roux-en-Y	
Eeckhout G et al. [41]	1	II portion	2000	Percutaneous and endoscopic management		

Table 1 Kind of treatment of perforated duodenal diverticulum reported in medical literature (Continued)

Tsakamoto T et al. [42]	2	II portion	1999	Surgical treatment and nonoperative management	Diverticulectomy	Antibiotics, percutaneous abscess drainage.
Rao PM et al. [15]	1	III portion	1999	Surgical treatment	NR	
Poostizadeh A et al. [43]	1	III portion	1997	Surgical treatment	Diverticulectomy, Gastrostomy	
Ido K et al. [44]	1	II portion	1997	Surgical treatment	Diverticulectomy	
Cavanagh JE et al. [45]	1	II portion	1996	Surgical treatment	Malecot drainage in diverticulum	
Mehdi A et al. [46]	2	II portion III portion	1994	Surgical treatment	Diverticulectomy	
Guglielmi A et al. [47]	2	II portion	1993	Surgical treatment	Diverticulectomy, diversion	
Pugash RA et al. [48]	2	II portion	1990	Surgical treatment	Aspiration, drainage, T tube	
Steinman E et al. [49]	2	II portion III portion	1989	Surgical treatment	Drainage	
Beech RR et al. [50]	1	II portion	1985	Surgical treatment	Tube duodenostomy	
Stebbing WS et al. [51]	2	I portion	1985	Surgical treatment	Diverticulectomy, primary closure with drainage	

approach, depend on the patient's clinical situation and intraoperative findings. If the inflammation didn't severely impair the access to the interested structures and their integrity, the treatment of choice is, after Kocher manoeuvre, diverticulectomy with single or double-layer duodenal closure (45% of cases). It is important to place drainage tubes, especially in the retroperitoneum, if affected. A slice of the greater omentum can be patched over the closure. Injury to the pancreatic or distal common bile duct can be avoided by placing a tube into the ampulla of Vater before dissecting the diverticulum. When there is substantial inflammation of the duodenum, a diversion should be performed by a subtotal gastrectomy followed by Billroth II reconstruction, or a Roux-en-Y gastroenteroanastomosis (12% of cases). Only patients with mild disease are likely to benefit from non-operative management. In the case described above, the demolition of the duodeno-cephalo-pancreatic region, as well as the confectioning of a bilio-digestive anastomosis of hepatic type or a choledochal jejunostomy for bypass purpose, were not affordable because of the septic conditions caused by the purulent peritonitis. Our treatment, to our knowledge, has never been described, and we propose it as a new and innovative treatment for patients whose general conditions do not allow demolitive invasive surgery.

Conclusion

Our two-stage technique consisting in damage control surgery and endoscopic review enabled us to treat a patient with retroperitoneal abscess from the third portion of the duodenum for which a more demolishing surgical procedure was not recommended. This method implies a close multidisciplinary relation between the surgeon, the endoscopist and the interventional radiologist.

Consent

Written informed consent was obtained from the patient for publication of this Case report and any accompanying images. A copy of the written consent is available for review by the Editor-in-Chief of this journal.

Abbreviation

CT: Computed tomography.

Competing interests

The authors declare that they have no competing interests.

Authors' contributions

RC, AD, IB, AC were involved in pre-operative diagnosis and postoperative care. RC and CB conceived the study and participated in the design of the study. IB and VG wrote the manuscript. CR and FB participated in preparation of the figures. AC, LC, AP, GC helped in literature research and critically revised the manuscript. RC and GN coordinated the study. All authors contributed and approved the final version of the manuscript.

Author details

¹General and Emergency Surgical Clinic. S. Maria Hospital, University of Perugia, Terni, Italy. ²General and Oncological Surgical Clinic. S. Maria della Misericordia, University of Perugia, Perugia, Italy. ³Urological Andrological Surgery and Minimally Invasive Techniques. S. Maria Hospital, University of Perugia, Terni, Italy. ⁴General Surgical Clinic. S. Maria della Misericordia, Perugia, Italy. ⁵Thoracic Surgery Unit. S. Maria della Misericordia, University of Perugia, Perugia, Italy. ⁶General and Emergency Surgical Clinic. S. Maria Hospital, University of Perugia, Via Tristano di Joannuccio 1, Terni, Italy.

Received: 2 March 2013 Accepted: 7 June 2013

Published: 16 July 2013

References

1. Knoefel WT, Rattner DW: **Duodenal diverticula and duodenal tumours**, 1. In *Oxford Text Book of Surgery*. Edited by Morris PJ, Malt RA. New York: Oxford University Press; 1994:943-946.
2. Evers BM: **Small intestine**. In *Sabiston textbook of surgery: the biological basis of modern surgical practice*. 18th edition. Edited by Townsend CM, Beauchamp RD, Evers BM, Mattox KL. Philadelphia: WB Saunders Company; 2008:1318-1319.

3. Dionigi R, Mosca F, Dominioni L, Dionigi G: **Stomaco e duodeno.** In *Chirurgia: basi teoriche e chirurgia generale*. 3rd edition. Edited by Dionigi R. Milano: Elsevier Masson; 2002:503.
4. Evers BM, Townsend CM, Thompson JC: **Small intestine.** In *Schwartz's principles of surgery*. 7th edition. Edited by Shwartz SI, Shires GT, Spencer FC, Daly JM, Fischer JE, Galloway AC. New York: MCGraw-Hill; 1999:1247.
5. Chomel JB: **Report of a case of duodenal diverticulum containing gallstones.** *Histoire Acad R Sci Paris* 1710:48–50.
6. Sakurai Y, Miura H, Matsubara T, et al: **Perforated duodenal diverticulum successfully diagnosed preoperatively with abdominal CT scan associated with upper gastrointestinal series.** *J Gastroenterol* 2004, **39**:379–383.
7. Yokomuro S, Uchida E, Arima Y, et al: **Simple closure of a perforated duodenal diverticulum: "a case report".** *J Nihon Med Sch* 2004, **71**:337–339.
8. Miller G, Mueller C, Yim D, et al: **Perforated duodenal diverticulitis: a report of three cases.** *Dig Surg* 2005, **22**:198–202.
9. Chen CF, Wu DC, Chen CW, et al: **Successful management of perforated duodenal diverticulitis with intra-abdominal drainage and feeding jejunostomy: a case report and literature review.** *Kaohsiung J Med Sci* 2008, **24**:425–429.
10. Schnueriger B, Vorburger SA, Banz VM, et al: **Diagnosis and management of the symptomatic duodenal diverticulum: a case series and a short review of the literature.** *J Gastrointest Surg* 2008, **12**:1571–1576.
11. Thorson CM, Paz Ruiz PS, Roeder RA, et al: **The perforated duodenal diverticulum.** *Arch Surg* 2012, **147**:81–88.
12. Lida F: **Transduodenal diverticulectomy for periampullar diverticula.** *World J Surg* 1979, **3**(103–6):135–136.
13. Pearl MS, Hill MC, Zeman RK: **CT findings in duodenal diverticulitis.** *AJR Am J Roentgenol* 2006, **187**:392–395.
14. Donald JW: **Major complications of small bowel diverticula.** *Ann Surg* 1979, **190**:183–188.
15. Rao PM: **Case 11: perforated duodenal diverticulitis.** *Radiology* 1999, **211**:711–713.
16. Franzen D, Gürtler T, Metzger U: **Solitary duodenal diverticulum with enterolith as a rare cause of acute abdomen.** *Swiss Surg* 2002, **8**:277–279.
17. Miller RE, McCabe RE, Salomon PF, Knox WG: **Surgical complications of small bowel diverticula exclusive of Meckel's.** *Ann Surg* 1970, **171**:202–210.
18. Van Beers B, Trigaux JP, De Ronde T, Melange M: **CT findings of perforated duodenal diverticulitis.** *J Comput Assist Tomogr* 1989, **13**:528–530.
19. Martinez-Cecilia D, Arjona-Sanchez A, Gomez-Alvarez M, et al: **Conservative management of perforated duodenal diverticulum: a case report and review of the literature.** *World J Gastroenterol* 2008, **14**:1949–1951.
20. Huang RY, Romano AE, Stone ME, Nathanson N: **Diagnosis and treatment of a perforated duodenal diverticulum.** *Emerg Radiol* 2007, **13**:285–287.
21. Lotveit T, Skar V, Osnes M: **Juxtapapillary duodenal diverticula.** *Endoscopy* 1988, **20**:175–178.
22. Bergman S, Koumanis J, Stein LA, et al: **Duodenal diverticulum with retroperitoneal perforation.** *Can J Surg* 2005, **48**:332.
23. Lee HH, Hong JY, Oh SN, et al: **Laparoscopic diverticulectomy for a perforated duodenal diverticulum: a case report.** *J Laparoendosc Adv Surg Tech A* 2010, **20**:757–760.
24. Metcalfe MJ, Rashid TG, Bird RR: **Isolated perforation of a duodenal diverticulum following blunt abdominal trauma.** *J Emerg Trauma Shock*. 2010, **3**:79–81.
25. Gottschalk U, Becker C, Stöhr M, et al: **Duodenal diverticulum—a therapeutic challenge.** *Gastroenterol*. 2010, **48**:551–554.
26. Volchok J, Massimi T, Wilkins S, et al: **Duodenal diverticulum: case report of a perforated extraluminal diverticulum containing ectopic pancreatic tissue.** *Arch Surg* 2009, **144**:188–190.
27. López Zárrega F, Saenz De Ormijana J, Díez Orive M, et al: **Abdominal pain in a young woman.** *Eur Radiol* 2009, **19**:2783–2786. Nov.
28. Ames JT, Federle MP, Pealer KM: **Perforated duodenal diverticulum: clinical and imaging findings in eight patients.** *Abdom Imaging* 2009, **34**:135–139. Mar-Apr.
29. Guinier D, Kovacs R: **Spontaneous perforation of a retroperitoneal duodenal diverticulum.** *J Chir (Paris)* 2008, **145**:287–288. May-Jun.
30. Hirota S, Tsujikawa T, Kitoh K, et al: **An elderly woman with duodenal perforation difficultly diagnose.** *Nihon Ronen Igakkai Zasshi* 2007, **44**:752–755.
31. Andromanakos N, Filippou D, Skandalakis P, et al: **An extended retroperitoneal abscess caused by duodenal diverticulum perforation: report of a case and short review of the literature.** *Am Surg* 2007, **73**:85–88.
32. Valenzuela Martínez MJ, Bonasa E, Sánchez JM, et al: **Traumatic perforation of a duodenal diverticulum.** *Cir Esp* 2006, **80**:224–226.
33. Safioleas M, Stamatakos MK, Mouzopoulos GJ, et al: **Pancreatic abscess due to perforation of duodenal diverticulum.** *Chirurgia (Bucur)* 2006, **101**:523–524. Sep-Oct.
34. Castellví J, Pozuelo O, Vallet J, et al: **Perforated duodenal diverticulum.** *Cir Esp* 2006, **80**:174–175.
35. Papalambros E, Felekouras E, Sigala F, et al: **Retroperitoneal perforation of a duodenal diverticulum with colonic necrosis - report of a case.** *Zentralbl Chir* 2005, **130**:270–273.
36. Lee VT, Chung AY, Soo KC: **Mucosal repair of posterior perforation of duodenal diverticulitis using roux loop duodenojejunostomy.** *Asian J Surg* 2005, **28**:139–141.
37. Marhin WW, Amson BJ: **Management of perforated duodenal diverticula.** *Can J Surg* 2005, **48**:79–80.
38. Yarze JC: **Duodenoscopic diagnosis of perforated periampullary diverticulitis.** *Am J Gastroenterol* 2002, **97**:769.
39. Atmani A, Lachachi F, Sodji M, et al: **Perforated juxta-papillary duodenal diverticula: two cases.** *Gastroenterol Clin Biol* 2002, **26**:285–288.
40. Gulotta G, Agosta G, Romano G: **Perforated duodenal diverticulum: report of a case.** *Chir Ital* 2001, **53**:255–258. Jan-Feb.
41. Eeckhout G, Vanstiphout J, Van Pottelbergh I, et al: **Endoscopic treatment of a perforated duodenal diverticulum.** *Endoscopy* 2000, **32**:991–993.
42. Tsukamoto T, Ohta Y, Hamba H, et al: **Perforated duodenal diverticulum: report of two cases.** *Hepatogastroenterology* 1999, **46**:1755–1758. May-Jun.
43. Poostizadeh A, Gow KW, Al-Mahmeed T, et al: **Traumatic perforation of duodenal diverticulum.** *J Trauma* 1997, **43**:370–371.
44. Ido K, Agata H, Toshimitsu K, et al: **Preoperative diagnosis of perforated duodenal diverticulum with ultrasonography.** *Clin Ultrasound* 1997, **25**:149–153. Mar-Apr.
45. Cavanagh JE Jr: **Iatrogenic perforation of perivaterian duodenal diverticulum: report of a case.** *Can J Surg* 1996, **39**:336–338.
46. Mehdi A, Closset J, Houben JJ, et al: **Duodenal diverticula—diagnosis and management of complicated forms: report of two clinical cases and review of the literature.** *Acta Chir Belg* 1994, **94**:311–313. Nov-Dec.
47. Guglielmi A, Veraldi GF, Leopardi F, et al: **The perforation of a para-Vater's duodenal diverticulum (a report of 2 clinical cases)** *Ann Ital Chir. May-Jun; 1993*, **64**:309–312. discussion 313.
48. Pugash RA, O'Brien SE, Stevenson GW: **Perforating duodenal diverticulitis.** *Gastrointest Radiol* 1990, **15**:156–158.
49. Steinman E, Utiyama EM, Bevilacqua RG, et al: **[Perforated duodenal diverticulum: a report of 2 cases].** *Rev Hosp Clin Fac Med Sao Paulo* 1989, **44**:121–123. May-Jun.
50. Beech RR, Friesen DL, Shield CF: **Perforated duodenal diverticulum: treatment by tube duodenostomy.** *Curr Surg* 1985, **42**:462–465. Nov-Dec.
51. Stebbings WS, Thomson JP: **Perforated duodenal diverticulum: a report of two cases.** *Postgrad Med J* 1985, **61**:839–840.

doi:10.1186/1749-7922-8-26

Cite this article as: Barillaro et al: Endoscopic rendez-vous after damage control surgery in treatment of retroperitoneal abscess from perforated duodenal diverticulum: a technical note and literature review. *World Journal of Emergency Surgery* 2013 **8**:26.

Submit your next manuscript to BioMed Central and take full advantage of:

- Convenient online submission
- Thorough peer review
- No space constraints or color figure charges
- Immediate publication on acceptance
- Inclusion in PubMed, CAS, Scopus and Google Scholar
- Research which is freely available for redistribution

Submit your manuscript at
www.biomedcentral.com/submit

