Case Report

Diagnosis and prediction of prognosis for Bickerstaff's brainstem encephalitis using auditory brainstem response: a case report

Toru Kurihara,¹ Yutaka Igarashi,¹ Kaori Kobai,² Taiki Mizobuchi,¹ Hiromoto Ishii,¹ Noriko Matsumoto,³ Shoji Yokobori,¹ and Hiroyuki Yokota¹

¹Department of Emergency and Critical Care Medicine, Nippon Medical School Hospital, Tokyo, Japan, ²Department of Anesthesiology, Wakayama Medical University, Wakayama, Japan, and ³Department of Neurology, Nippon Medical School Hospital, Tokyo, Japan

Background: It is difficult to diagnose Bickerstaff's brainstem encephalitis (BBE) in the acute phase, and emergency physicians could diagnose BBE as an unknown cause of consciousness disturbance.

Case presentation: A 75-year-old woman presented with dizziness and weakness in both arms 1 week after an upper respiratory infection. She experienced gradual worsening of consciousness, had dilated pupils and no light reflex. She was suspected of brainstem dysfunction at the upper part of the brainstem; however, there were not significant findings on magnetic resonance imaging, cerebrospinal fluid, or electroencephalography. The auditory brainstem response demonstrated a low voltage, but there was no prolonged latency. At a later date, she was diagnosed with BBE based on serum immunoglobulin G anti-GQ1b antibody. She was discharged home without any neurological sequelae.

Conclusion: It is necessary to analyze serum immunoglobulin G anti-GQ1b antibodies to diagnose BBE. Auditory brainstem response would be helpful in detecting lesions and predicting functional recovery.

Key words: Bickerstaff's brainstem encephalitis, brain stem, encephalitis, evoked potential, intensive care unit

INTRODUCTION

CONSCIOUSNESS DISORDER IS a symptom frequently encountered in the emergency department; however, it is difficult to diagnose this condition in the acute phase. Herein, we describe a case of a patient with progressive consciousness impairment and deep coma who was finally diagnosed with Bickerstaff's brainstem encephalitis (BBE). We also found that the auditory brainstem response (ABR) is helpful in detecting lesions and predicting functional recovery.

Corresponding: Yutaka Igarashi, MD, PhD, Department of Emergency and Critical Care Medicine, Nippon Medical School, 1-1-5, Sendagi, Bunkyo-ku, Tokyo 113-8603, Japan. E-mail: igarashiy@nms.ac.jp. Received 25 Mar, 2020; accepted 30 Apr, 2020 Funding Information No funding information provided.

CASE REPORT

75 -year-old woman presented with dizziness and weakness in both arms 1 week after an upper respiratory infection. She was transferred to the emergency department due to difficulty in moving. Her medical history showed that she had breast cancer. Magnetic resonance imaging (MRI) did not reveal any intracranial lesions. Examination of her blood sample and cerebrospinal fluid (CSF) also did not show any abnormalities that caused her symptoms. She was admitted to the hospital for further evaluation. She experienced gradual worsening of consciousness after admission, and on the 6th hospital day, Glasgow Coma Scale E1V1M4, dilated pupils, loss of light reflex, and escape of only both upper limbs were observed; therefore, no reaction was observed in both lower limbs. Tracheal intubation was carried out, followed by ventilator management. A second MRI examination also revealed no significant findings on fluid-attenuated inversion recovery and diffusion-weighted imaging. The CSF showed a cell count of 6/µL and a total protein content of 39 mg/dL.

© 2020 The Authors. *Acute Medicine & Surgery* published by John Wiley & Sons Australia, Ltd on behalf of Japanese Association for Acute Medicine 1 of 4

This is an open access article under the terms of the Creative Commons Attribution-NonCommercial-NoDerivs License, which permits use and distribution in any medium, provided the original work is properly cited, the use is non-commercial and no modifications or adaptations are made.

Electroencephalogram (EEG) occasionally revealed a slow wave of 2-3 Hz. The ABR demonstrated a low voltage, but there was no prolonged interval of latency between I and V wave (Fig. 1). The somatosensory evoked potential showed bilateral N20. Based on these neurological findings, we supposed the lesion for this neurological deficit was located at the upper part of the brainstem, including the midbrain. On the 10th hospital day, the patient was able to respond to easy verbal commands, and her paralysis was slightly improved. She was considered to be more likely to have Guillain-Barré syndrome (GBS) or its related disorders, and steroid pulse therapy (1 g/day for 3 days) was initiated. On the 15th hospital day, we noticed left vocal cord paralysis, for which we undertook tracheostomy. The patient's consciousness recovered, and on the 20th day she was transferred for rehabilitation. At a later date, she showed a positive result for serum immunoglobulin G (IgG)-type GQ1b antibody; on this basis, we made a diagnosis of BBE. After rehabilitation, the patient was discharged home on the 103rd hospital day without any particular neurological sequelae.

DISCUSSION

Who gradually experienced consciousness disorder but recovered completely after deep coma. The patient was initially diagnosed with brainstem dysfunction at the upper part of the brainstem, including the midbrain, based on her symptoms of bilateral pupil dilation, loss of light reflex, and other neurological examinations. There were no significant findings in the MRI, EEG, or CSF examinations. Table 1 shows the differential diagnoses of consciousness impairment that physicians find difficult to diagnose in the acute phase.¹ We also analyzed anti-GQ1b antibody levels for diagnosing BBE in this patient.² Finally, we established a diagnosis of BBE in our patient.

Bickerstaff's brainstem encephalitis is an autoimmune disease with the primary lesion in the brainstem. It is believed to be triggered by some type of preinfection, and IgG-type GQ1b antibodies are detected in the majority of cases. Symptoms are primarily characterized by oculomotor disorders, ataxia, and impaired consciousness. Approximately 20% of cases require ventilator management.^{2,3} Table 2 shows the diagnostic criteria for BBE. Bickerstaff's brainstem encephalitis is a rare disease; almost 100 cases are reported every year in Japan, with 120 million habitants.⁴ It is considered a variant of GBS and these are related conditions that form a continuous range. Miller-Fisher syndrome is also a variant of GBS and characterized by acute onset of tendon reflexes.

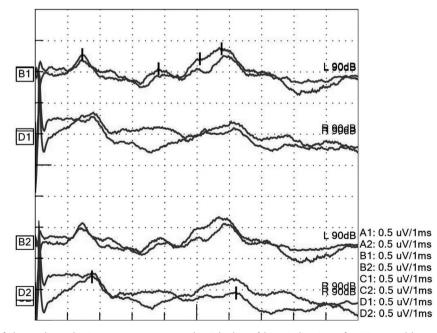

Fig. 1. Waveform of the auditory brainstem response on the 7th day of hospitalization of a 75-year-old woman with Bickerstaff's brainstem encephalitis, revealing 2.36 ms in the interval of I–III wave, 1.95 ms in III–V wave, 4.31 ms in I–V wave on the left, and 4.46 ms in I–V wave on the right.

© 2020 The Authors. *Acute Medicine & Surgery* published by John Wiley & Sons Australia, Ltd on behalf of Japanese Association for Acute Medicine

Table 1. Causes of impaired consciousness that can be difficult to diagnose in emergency care		
Pathology	Disease	Diagnosis
Cerebrovascular disorder	Stroke (cerebral infarction, cerebral hemorrhage, subarachnoid hemorrhage)	Brain imaging (CT/MRI)
	Pituitary stroke	
Autoimmune disease	Myasthenia gravis	Serology
	Multiple sclerosis, neuromyelitis optica	
	Behçet disease, Sweet syndrome	
	Acute disseminated encephalomyelitis	Oligoclonal band in CSF
	Anti-GQ1b antibody syndrome (GBS, MFS, BBE)	Serology (GQ1b-IgG or IgA)
	Autoimmune encephalitis (anti-NMDA receptor encephalitis, Hashimoto encephalopathy)	Serology
Infection	Poliomyelitis	Virology (PCR)
	Viral encephalitis	Virology (PCR)
Trauma	Diffuse axon injury	Brain imaging (MRI)
Tumor	Oncology of the brain	Brain imaging (CT/MRI)
	Paraneoplastic neurological syndrome	Serology
Dural disease	Hypertrophic pachymeningitis	Enhanced MRI
Myelitis	Acute transverse spondylitis	CSF test, spinal MRI
Metabolic disease	Trace element deficiency (Wernicke's encephalopathy, carnitine deficiency)	Serology
Others	Vasculitis	Serology
	Non-convulsive status epilepticus	EEG
	Toxic (e.g. botulinum toxin, drug addiction)	Serology, urinalysis

BBE, Bickerstaff's brainstem encephalitis; CSF, cerebrospinal fluid; CT, computed tomography; EEG, electroencephalography; GBS, Guillain-Barré syndrome; Ig, immunoglobulin; MFS, Miller-Fisher syndrome; MRI, magnetic resonance imaging; NMDA, N-methyl-D-aspartic acid; PCR, polymerase chain reaction.

Table 2. Diagnostic criteria for Bickerstaff's brainstem encephalitis

"Defined" Bickerstaff's brainstem encephalitis must meet the requirements of (1), (2), and (4).

"Probable" Bickerstaff's brainstem encephalitis must meet the requirements of (1) and (4) or (2), (3), and (4).

- (1) Acute progressive external ophthalmoplegia,[†] ataxia, and impaired conscious level by 4 weeks, followed by spontaneous recovery within 12 weeks after onset.
- (2) Positive for serum IgG anti-GQ1b antibodies.
- (3) Incomplete agreement on (1) because of one or more of the following reasons:
 - -It is impossible to evaluate ataxia because of severe limb weakness or consciousness disturbance.
- -Unconfirmed recovery of symptoms.
- -Remarkable laterality of external ophthalmoplegia.

-Long tract sign (hemisensory disturbance, pyramidal sign, or spasticity) instead of impaired level of consciousness.

(4) Other conditions are excluded in laboratory and imaging tests. The excluded conditions are Wernicke's encephalopathy, cerebrovascular disorder, multiple sclerosis, neuromyelitis optica, neuro-Behçet disease, neuro-Sweet disease, pituitary apoplexy, viral brainstem encephalitis, myasthenia gravis, brainstem tumor, vasculitis, botulism, Hashimoto encephalopathy.

Ig, immunoglobulin.

 $^\dagger L$ ateral symmetry is the rule, but mild laterality is also permitted. Features other than the incomplete item(s) must meet (1).

The criteria do not include electrophysiological examinations such as EEG, ABR, or somatosensory evoked potential. Auditory brainstem response is presumed to reflect the activation from the cochlea to the midbrain and can detect small lesions especially in the pons.⁵ This patient was suspected to have brainstem lesions based on neurological

© 2020 The Authors. Acute Medicine & Surgery published by John Wiley & Sons Australia, Ltd on behalf of Japanese Association for Acute Medicine

examinations and was finally diagnosed with BBE. In fact, the ABR did not show prolonged interval of latency between I and V wave. There were differences between ABR findings and neurological examinations. Some studies have described the characteristics of ABR for patients with BBE. Ogawara et al.⁶ reported that ABR did not reveal prolonged interval of latency between I and V wave, and the low potential in their study patient with BBE and that of our patient were similar. We built a hypothesis that neural cells with an epitope of anti-GO1b antibody were damaged, but neural cells without an epitope of anti-GQ1b antibody had normal nerve conduction.⁷ Bickerstaff's brainstem encephalitis would not affect the latency of ABR because of several neural cells with normal nerve conduction. However, the potentials of ABR are decreased because the number of normal neural cells decreases. The discrepancy between ABR findings and neurological examinations could be useful for identifying BBE.

CONCLUSION

I T IS POSSIBLE that emergency physicians could diagnose a patient with BBE as an unknown cause of consciousness disturbance. Neurological examinations are important to detect lesions and suspect BBE. It is also necessary to analyze serum IgG anti-GQ1b antibodies to diagnose BBE. Auditory brainstem response would be helpful in detecting lesions and predicting functional recovery.

ACKNOWLEDGEMENTS

W E WOULD LIKE to thank the following doctors as well as nurses and other medical staff for patient treatment: Dr. Tetsuro Sekine, Dr. Kentaro Toyama, Dr. Masaaki Inoue, Dr. Megumi Tomita, and Dr. Kazuma Miura (Nippon Medical School Hospital, Tokyo, Japan); Dr. Shizuka Kitajima (Matsue Hospital, Tokyo, Japan); and Professor Susumu Kusunoki, Dr. Motoi Kuwahara, Dr. Keisuke Yoshikawa, Dr. Masaki Yamana, and Dr. Yuta Fukumoto for measurement of serum antibody (Department of Neurology, Kinki University, Osaka, Japan).

DISCLOSURE

Approval of the research protocol: N/A.

Informed consent: Written informed consent was obtained from the patient.

Registry and the registration no. of the study/trial: N/A.

Animal studies: N/A.

Conflict of interest: None.

REFERENCES

- Cooksley T, Rose S, Holland M. A systematic approach to the unconscious patient. Clin Med (Lond) 2018; 18: 88–92.
- 2 Koga M, Kusunoki S, Kaida K *et al.* Nationwide survey of patients in Japan with Bickerstaff brainstem encephalitis: epidemiological and clinical characteristics. J Neurol Neurosurg Psychiatry 2012; 83: 1210–5.
- 3 Yoshikawa K, Kuwahara M, Morikawa M *et al.* Varied antibody reactivities and clinical relevance in anti-GQ1b antibodyrelated diseases. Neurol Neuroimmunol Neuroinflamm. 2018; 5: e501.
- 4 Okda M, Yuki N, Hirata K. Anti-GQ1b IgG antibody syndrome: clinical and immunological range. J Neurol Neurosurg Psychiatry 2001; 70: 50–5.
- 5 Davis H. Principles of electric response audiometry. Ann Otol Rhinol Laryngol 1976; 85(SUPPL 28(3 Pt3)): 1–96.
- 6 Ogawara K, Kuwabara S, Yuki N. Fisher syndrome or Bickerstaff brainstem encephalitis? Anti-GQ1b IgG antibody syndrome involving both the peripheral and central nervous systems. Muscle Nerve 2002; 26: 845–9.
- 7 Chiba A, Kusunoki S, Obata H *et al.* Serum anti-GQ1b IgG antibody is associated with ophthalmoplegia in Miller Fisher syndrome and Guillan-Barre syndrome: clinical and immunohistochemical studies. Neurology 1993; 43: 1911–7.

© 2020 The Authors. *Acute Medicine & Surgery* published by John Wiley & Sons Australia, Ltd on behalf of Japanese Association for Acute Medicine