

HHS Public Access

Author manuscript Lab Invest. Author manuscript; available in PMC 2020 December 14.

Published in final edited form as:

Lab Invest. 2018 May; 98(5): 656–669. doi:10.1038/s41374-018-0040-9.

Bioluminescence and second harmonic generation imaging reveal dynamic changes in the inflammatory and collagen landscape in early osteoarthritis

Carrie K. Hui Mingalone^{1,#}, Zhiyi Liu^{2,#}, Judith M. Hollander¹, Kirsten D. Garvey³, Averi L. Gibson¹, Rose E. Banks³, Ming Zhang⁴, Timothy E. McAlindon⁴, Heber C. Nielsen¹, Irene Georgakoudi², Li Zeng^{1,3,5,*}

¹Program in Cell, Molecular, and Developmental Biology, Sackler School of Graduate Biomedical Sciences, Tufts University, Boston, MA 02111, USA

²Department of Biomedical Engineering, Tufts University, Medford, MA 02155, USA

³Department of Immunology, Tufts University School of Medicine, Boston, MA 02111, USA.

⁴Division of Rheumatology, Tufts Medical Center, Boston, MA 02111, USA

⁵Department of Orthopaedics, Tufts Medical Center, Boston, MA 02111, USA

Abstract

Osteoarthritis (OA) is a leading cause of chronic disability whose mechanism of pathogenesis is largely elusive. Local inflammation is thought to play a key role in OA progression, especially in injury-associated OA. While multiple inflammatory cytokines are detected, the timing and extent of overall inflammatory activities in early OA and the manner by which joint inflammation correlates with cartilage structural damage are still unclear. We induced OA via destabilization of the medial meniscus (DMM) in NF κ B luciferase reporter mice, whose bioluminescent signal reflects the activity of NF κ B, a central mediator of inflammation. Bioluminescence imaging data showed that DMM and Sham control joints had a similar surge of inflammation at 1-week postsurgery, but the DMM joint exhibited a delay in resolution of inflammation in subsequent weeks. A similar trend was observed with synovitis, which we found to be mainly driven by synovial cell density and inflammatory infiltration rather than synovial lining thickness. Interestingly, an association between synovitis and collagen structural damage was observed in early OA. Using Second Harmonic Generation (SHG) imaging, we analyzed collagen fiber organization in articular cartilage. Zonal differences in collagen fiber thickness and organization were observed as soon as OA initiated after DMM surgery, which persisted over time. Even at 1 week-post surgery, the DMM joint showed a decrease in collagen fiber thickness in the deep zone and an increase in

Users may view, print, copy, and download text and data-mine the content in such documents, for the purposes of academic research, subject always to the full Conditions of use:http://www.nature.com/authors/editorial_policies/license.html#terms

Corresponding Author: Li Zeng, Ph.D., Li.Zeng@tufts.edu, Telephone: (617) 636-2107, Fax: (617) 636-3676. #Equal contribution

CONFLICT OF INTERESTS

Author TM serves as a consultant for Sanofi Aventis, Flexion Therapeutics, and Seikogaku. TM also serves on the advisory and safety monitoring board of Samumed, Pfizer, Astellas, and Regeneron. Additionally, TM lectures at Orthogen. All other authors have no conflict of interest to disclose.

collagen fiber disorganization in the superficial zone. Since we were able detect and quantify collagen structural changes very early in OA development by SHG imaging, we concluded that SHG imaging is a highly sensitive tool to evaluate pathological changes in OA. In summary, this study uncovered a dynamic profile of inflammation and joint cartilage damage during OA initiation and development, providing novel insights into OA pathology.

INTRODUCTION

Osteoarthritis (OA) is a widespread debilitating disease that has no cure (1-3). OA is characterized by joint cartilage destruction and loss of cartilage matrix, as well as pathological changes of other joint tissues, such as synovial inflammation and subchondral bone sclerosis (4,5). Current treatments generally rely on symptom relief, rather than disease modification. To design strategies to slow down OA, it is important to understand the mechanisms that underlie the initiation and progression of this disease. However, pathological changes in early stages of OA tend to be subtle and often elude investigation. In recent years, some of these changes have been discovered with the use of advanced imaging technology (6). For example, fibrillation of cartilage surface that was not visible by eye could be observed using optical coherence tomography, and alterations in mechanical properties were discovered using atomic force microscopy (AFM) (7–10). Additionally, loss of glycosaminoglycan (GAG) content and water retention could be detected by AFM or magnetic resonance imaging and Fourier transformed infrared imaging (11-13). Quantitative polarized light microscopy has been employed to visualize collagen, taking advantage of collagen's birefringence (7,14–17). However, collagen structural changes in early stages of OA have not been systematically investigated, even though collagen is a key component of the cartilage matrix.

Parallel to structural alterations, biochemical changes take place in early OA (16–18). One such aspect of biochemical change is inflammation, which is especially pronounced in injury-induced OA (8,20). Inflammation has been associated pathological changes in the extracellular matrix in many diseases causing extracellular matrix (ECM) remodeling, including fibrosis and matrix degradation (22–25). In cartilage, pro-inflammatory cytokines, such as IL-1 β and TNF α , can initiate a cascade of catabolic events (26). A key step to this cascade involves the activation of the nuclear factor kappa B (NF κ B) pathway. NF κ B subsequently induces the expression of catabolic genes, such as matrix metalloproteinases. These metalloproteinases cleave cartilage ECM components, thus causing cartilage destruction and OA (27,28). On the other hand, cytokines known to have anti-inflammatory activities, such as IL-10 and IL-1Ra, are also induced following joint injury (29–32). The overall inflammatory activity from these stimuli during the course of early OA development and the effects on joint pathology are still not clearly understood.

In this study, we employed two imaging tools to investigate early inflammatory and collagen changes of the joint in a widely used mouse experimental OA model, the destabilization of the medial meniscus (DMM). We tracked the activity of NF κ B, a key mediator of inflammation (33), through live bioluminescence imaging of luciferase activity in NF κ B reporter mice during early OA development. In addition to evaluating synovial inflammation

and cartilage GAG loss, we also studied collagen fiber structural changes by Second Harmonic Generation (SHG) imaging, which is a powerful two-photon imaging technique ideal for imaging of non-centrosymmetric molecules such as collagen fibers (34–36). SHG imaging allows for high-resolution assessment of several collagen fiber properties, including thickness and orientation (34,37,38). It involves the simultaneous interaction of two photons with a molecule, leading to the scattering of a single photon which possesses twice the energy, and therefore, half the wavelength, of the incident photons. This is a coherent process, which requires that the scattering molecule lacks a center of symmetry for net second harmonic signal generation. This is the reason for which collagen fibers are specific sources of particularly strong SHG signal in cartilage ECM. By using bioluminescence and SHG imaging in this study, we observed a dynamic change of NF κ B activity and synovial inflammation as well as distinct zonal alteration of collagen organization in articular cartilage in the early stages of OA development.

MATERIALS AND METHODS

Experimental animals.

All animal care and experimental procedures were approved by the Institutional Animal Care and Use Committee at Tufts University (B2016–177). Mice were caged under standard light-dark cage conditions. The NF κ B (Balb/C) reporter mouse NF κ B-RE-luc consisting of 6 NF κ B response elements was purchased from Taconic (NY, USA). Destabilization of the medial meniscus (DMM) surgery was performed on 8-week-old male mice according to established protocol (39–41). Briefly, the right knee joint was opened along the medial border of the patellar ligament and the medial meniscotibial ligament was severed. The left knee joint received a sham surgery, in which the ligament was exposed, but not severed.

In vivo NF_xB bioluminescence imaging.

For visualizing NFκB bioluminescence, the mouse knee (i.e. stifle) was shaved and a skin incision was created. Mice were serially imaged using the Xenogen IVIS 200 Biophotonic Imager (PerkinElmer) at the same hour of the day at 1-, 3-, 7-, 11-, 13-, 15-, 17-, and 19- weeks post-surgery with 3–4 mice per time point. Before each imaging session, a baseline bioluminescent signal was measured. Then, 50ng of Luciferin (Goldbio) was intra-articularly injected through the patellar ligament with a 30-gauge needle, and another bioluminescent image was acquired 5 min later. As controls, non-surgery age-matched mice were also imaged. Signal intensity was quantified using Living Imaging (PerkinElmer). A region of interest was drawn over each knee and the mean signal radiance was measured. The pre-injection signal was subtracted as background from the signal detected following luciferin injection.

Histological analysis.

Isolated knee joints were fixed in 4% paraformaldehyde overnight and then decalcified in 10% EDTA. Samples were embedded in paraffin and sagittally sectioned at 5µm thickness. Sections were stained with 0.1% Safranin O (Sigma-Aldrich) to assess glycosaminoglycan (GAG) content and counterstained with Gill's hematoxylin (Ricca Chemical Company) and 0.02% fast green (Sigma-Aldrich). Articular cartilage damage was blindly scored using a

modified Mankin system accounting for Safranin O staining loss and articular cartilage structural damage (42–44). With respect to Safranin O staining loss, a score of 0 indicates no staining loss. Scores of 1 to 6 indicate partial staining loss in varying areas of cartilage (less than or greater than $\frac{1}{2}$ of the cartilage surface, less than or greater than $\frac{1}{2}$ of the cartilage depth), while scores 7 to 12 indicate complete loss of staining in varying percentage areas of cartilage (less than or greater than $\frac{1}{2}$ of the cartilage surface, less than or greater than $\frac{1}{2}$ of the cartilage depth). With respect to cartilage structural damage, a score of 1 to 6 indicates minor damage of the structure in less than half of the articular surface in varying percentage areas of cartilage (less than or greater than $\frac{1}{2}$ of the cartilage surface, less than or greater than ¹/₂ of the cartilage depth), while higher scores (i.e. 7 to 12) indicate severe and widespread damage of the structure (42,44). Then scores of cartilage matrix loss and structural damage were added. While tidemark duplication, fibrocartilage, chondrocyte clones, hypertrophic chondrocyte, and subchondral bone changes are all part of OA pathology, these features were less obvious in our time frame of study (42,44). Thus, OA score was mainly driven by Safranin O and articular cartilage damage scores. Synovitis severity in anterior and posterior part of the joint was determined following established methods, in which factors contributing to synovitis (resident cell density, inflammatory cell infiltrates, and synovial lining thickness) were each assigned a specific point from 0 to 3, with 3 being the most severe (38,39). The sum of all three categories was calculated as the total synovitis score.

Immunohistochemistry (IHC) for collagen I, collagen II, collagen X, and macrophages (F4/80) was performed on serial sections from the same joints used for Safranin O staining (40,46,47). For antibodies used and antigen retrieval methods, refer to supplemental table 1. The percentage of F4/80(+) cells in the inner synovial lining (3–4 layers) were scored blindly and quantified (ImageJ, NIH). Sections without primary antibody incubation served as negative controls for staining.

Light microscopy.

Bright field or fluorescent images were taken on an Olympus IX-71 microscope, using the Olympus DP70 or DP80 digital cameras. The optical parameters and camera exposure time were kept constant among samples of the same experiment.

Second harmonic generation (SHG) imaging and two-photon excited fluorescence (TPEF) imaging

Joints were embedded in OCT without fixation or decalcification, and cryo-sectioned at 40µm thickness. Sections were collected with cryofilm type-IIc-(10) (Section-Lab Co, Japan) to preserve tissue integrity. Sections were rehydrated for 15 minutes in PBS before imaging. SHG and TPEF imaging were performed at the same time using a Leica TCS SP2 confocal microscope equipped with a tunable (710–920nm) titanium-sapphire laser (Mai Tai; Spectra Physics). For both imaging procedures, an excitation of 800nm was used. For SHG imaging, photons emitted at 400±10nm were detected using a non-descanned photomultiplier tube detector. Endogenous TPEF emitted by chondrocytes was detected at 525±25nm (48–52). A water-immersion 63x objective (NA 1.2; 220µm working distance)

was used for articular cartilage imaging. Both forward and backward SHG signals were collected for analysis in MATLAB.

Each SHG cartilage image was separated into the superficial, transitional, and radial zones. These zones were delineated based on the following well-established notion: in the superficial zone, fibers and the long axis of chondrocytes lie parallel to the articular surface; in the radial zone, fibers and the long axis of chondrocytes lie perpendicular to the articular surface; in the transitional zone, fibers are sinusoidal (53–56). The demarcation of the radial zone and the calcified cartilage zone was determined by the presence of the endplate, which presented itself as a dark line under SHG imaging. To assess relative thickness of the collagen fibers, the forward/backward ratio of SHG intensity was calculated following established methods (17, 34-38). To quantify the orientation and organization of the collagen fibers, we used algorithms we established previously (57) to analyze the FSHG images. A weighted vector summation approach was used first to assign a dominant orientation of the fiber(s) crossing each pixel. This orientation information could thus be displayed on a per pixel basis as a distribution for a given field of view to characterize the overall organization of the fibers and identify the presence of any dominant orientation angles. These distributions were then used to calculate the directional variance of the fibers within a field, as a quantitative metric of fiber organization. The value of the directional variance varies between 0 and 1, with 0 indicating perfectly parallel fibers, and 1 corresponding to completely random organization (48,58).

Statistical analysis.

Data are shown as mean ±SEM. Non-parametric data from Mankin scoring and synovitis analysis were evaluated via Kruskal-Wallis analysis followed by Dunn's multiple comparison test. All other experiments were evaluated with ANOVA followed by Bonferroni's multiple comparison test. Spearman's correlation was performed for correlation analysis. All statistical analysis was performed using Prism (version 5.01; GraphPad). Significant outliers (>3 standard deviation away from the mean) were detected using the QuickCalcs outlier calculator (GraphPad) for parametric data, and R custom code for box plot detection of outliers (>1.5 interquartile range) for non-parametric data (R 3.3.2, R foundation) and removed from analysis. A p-value of 0.05 or less was considered significant.

RESULTS

A dynamic inflammatory profile in early OA development

To directly track inflammatory activity in the early stages of OA, we performed DMM surgery on NF κ B-RE-luc reporter mice, and monitored luciferase intensity in the knee joint in live mice from 1- to 19-weeks post-surgery as a readout for inflammation (59–61). For each mouse, the right knee was subjected to DMM surgery; the left knee was subjected to Sham surgery, which served as an internal control for NF κ B activity. High levels of bioluminescent signals were observed at 1-week following surgery, but there was no difference in signal intensity between the Sham and the DMM joints (Fig. 1A–1B), suggesting that the initial surge of inflammation likely resulted from the knee incision itself

during both DMM and Sham surgery. By 3-weeks post-surgery, signals from the Sham joint returned to levels similar to those of the non-surgery age matched controls; in contrast,

returned to levels similar to those of the non-surgery age matched controls; in contrast, signals from the DMM joint, although reduced, remained higher than the Sham signals until 7-weeks post-surgery. This indicates destabilization of the knee joint through ligament transection induces a prolonged inflammatory phase, likely from the trauma of ambulation with the destabilized joint. After 7 weeks, the bioluminescent signals of both the DMM and the Sham joints were further reduced to levels similar to those in non-operated controls (Fig. 1A–1C), suggesting eventual resolution of acute inflammation after joint injury.

Increased synovitis and subsequent induction of cartilage damage in early OA

Since synovitis is known to be associated with inflammation and OA, we determined the level of synovitis in the weeks after surgery using an established synovitis scoring system (45,46,62). This system accounts for the synovial resident cell population, the infiltrating inflammatory cells and the thickness of the synovial lining. Our results showed in the first three weeks following surgery in both the DMM and Sham joints, resident cell density was higher and there were more inflammatory infiltrates than at subsequent weeks (Fig. 2A), an observation consistent with an early phase of inflammation that eventually resolves. Additionally, the DMM joint generally had higher levels of resident cell density, inflammatory infiltrates, and thicker synovial lining compared to Sham (Fig. 2A). Furthermore, the anterior region of the synovium had higher synovitis scores than the posterior region, which is likely related to the fact that the open knee surgery took place in the anterior area of the joint (Fig. 2A) (39).

Since macrophages are known to contribute significantly to joint inflammation, we evaluated macrophage presence in the synovium after OA induction. We used an F4/80 antibody that broadly recognizes activated resident and infiltrating macrophages (63). In both the DMM and the Sham joint, there was a significant increase in macrophage presence at 3- and 7-weeks post-surgery, but no significant difference was noted for macrophage presence in the synovium between the Sham and DMM joints (Fig. 2B–C). This result indicates that there is a delay in the surge of macrophage population compared to the NF κ B activity and inflammatory infiltrates following surgery.

Progressive GAG loss and articular structural damage in the DMM mouse

To investigate the cartilage structural loss following DMM surgery, we performed Safranin O staining to evaluate GAG content and assessed cartilage structural integrity by examining articular surface alterations such as fibrillation and clefts. Cartilage damage, reflected by the loss of surface integrity and Safranin O staining, was then quantified using the established modified Mankin system, where a higher score indicates increased damage (42). As expected, a progressive increase in joint cartilage destruction was observed in the DMM knees, but not the Sham knees (Fig. 3A–3B). By 7- and 10-weeks post-surgery, the DMM knees showed much higher scores in contrast to Sham, indicating significant cartilage damage (Fig. 3A–3B). In addition to GAGs, collagen II is a major matrix component in articular cartilage (64). Thus, we evaluated collagen II protein levels via immunohistochemistry (IHC) (Fig. 3C, and Supplemental Fig. 1 for "no primary antibody" control). While no obvious changes in collagen II protein levels were found between the

DMM and Sham joints (Fig. 3C), further detailed quantification of collagen II protein level is needed. It has been widely reported that in late OA, fibrosis takes place; the development of fibrosis is exemplified by the appearance of collagen I protein, which is not normally present in articular cartilage (65,66). Although collagen I protein was present in the bone and lateral meniscus in our IHC analysis, no collagen I was observed in the articular surface of the DMM joint up until 10-weeks post-surgery; however, collagen I protein was clearly present in the articular surface at 21-weeks post-surgery (Supplemental Fig. 2). Thus, our data suggests that fibrosis is not present in early OA, but does take place in late OA, which is consistent with prior observations (65).

Second Harmonic Generation imaging indicates reduced collagen fiber thickness in early OA

In addition to collagen content, collagen structure is known to change in late OA (14,36,67). Second harmonic generation (SHG) imaging is widely accepted as an advanced approach to resolve fine structures of non-centrosymmetric structures such as fibrillar collagen (68,69). Thus, we performed SHG imaging to investigate changes in collagen fibers in OA progression. To visualize chondrocytes, we performed two-photon excited fluorescence microscopy imaging at the same time, in which endogenous fluorescence from the coenzyme FAD could be obtained, indicating cells within the matrix (48,49,53–56) (Fig. 4A). Since different zones of articular cartilage (superficial, transitional, and radial) consist of collagen fibers with different thicknesses (53–56), we analyzed fiber thickness in distinct zones. These zones were delineated based on their different alignment of collagen fibers and chondrocytes observed under the microscope (Fig. 4A). H&E staining confirmed the presence of all three zones in the DMM, indicating the mildness of OA in these early stages (Supplemental Fig. 3). Based on established works that assessed collagen fiber thickness using SHG imaging (9,37,68), we calculated the ratio of the SHG signal collected in forward (FSHG) and backward (BSHG) directions. Thicker collagen fibers result in significantly increased FSHG signals as compared to the BSHG signals (17). Then, based on the forward SHG images and backward SHG images of articular cartilage, we generated FSHG/BSHG signal ratio maps (Fig. 4B).

Our results show that there were significant changes of the FSHG/BSHG ratio in the DMM and Sham joint cartilage at multiple time points (Fig. 4C–4D), while the FSHG/BSHG ratio in the cartilage of the non-surgery joint remained the same over time (Fig. 4E). This suggests that knee surgery has indeed altered collagen fiber thickness. Interestingly, there were no differences in the FSHG/BSHG ratio in the superficial and transitional zones prior to 7-weeks post-surgery, but the FSHG/BSHG ratios of the DMM knees in the radial zone were significantly different than the Sham at 1-, 3-, and 7-weeks post-surgery (Fig. 4C). When all articular cartilage zones were considered, the FSHG/BSHG ratios of the DMM knees were lower than those of the Sham knees at all time points (Fig. 4C), suggesting that the collagen fibers were thinner after DMM surgery. This trend started from the deep zone early in OA development, and extended through all the zones as OA progressed.

Second Harmonic Generation imaging indicates increased variability of collagen fiber orientation in early OA

We next evaluated collagen fiber orientation in the DMM and Sham joints. First, the angle of the fibers in reference to the articular surface was determined using a previously established method (48,57), with 0° and 180° being parallel to the surface, and 90° being perpendicular to the surface (Fig. 5A). Consistent with published data (48,70,71), SHG showed clear differences in fiber orientation in the three zones of articular cartilage. In the superficial zone, the hues of collagen are mainly red or magenta, revealing that the majority of these fibers aligned parallel to the surface. In the radial zone, the fibers are mainly blue and green, showing that these fibers were typically perpendicular to the surface. In the transitional zone, the hues of the fibers were broadly distributed, indicating more randomly oriented fibers (Fig. 5A). To compare the state of collagen fiber orientation among different cartilage layers, we calculated the "directional variance" (48). This parameter measures the variability of fiber orientation with respect to neighboring fibers, indicating the spread of the data (Fig. 5A). A igher directional variance value indicates a higher variance in collagen fiber orientation and more disorganized fibers, while a lower directional variance value indicates fibers that are more aligned with respect to each other (48). This is reflected by the "directional variance heat map" (Fig. 5A). Representative images of "directional variance heat maps" for the Sham, DMM, and non-surgery control samples are shown in Fig. 5B.

Both the superficial and radial zones showed notable differences at multiple time points in the directional variance of collagen fibers between the Sham and DMM joints; however, no significant difference in directional variance was found in the transitional zone, or between the non-surgery left and right knees (Fig. 5C–5D). In the superficial zone, the DMM joint showed significantly higher directional variance of collagen fibers compared to that of the Sham joint, and increased over time (Fig. 5C). Interestingly, we detected opposite changes in the radial zone, where the DMM joint showed decreased directional variance relative to the Sham joint (Fig. 5C), suggesting that the collagen fibers in the deep zone became more organized in OA. Thus, changes in collagen fibers take place not only in the superficial layer but also in the deep layer of the articular cartilage during early OA development.

We further confirmed the authenticity of SHG imaging in reflecting collagen by using sections stained with an anti-collagen II antibody, since collagen II is the major collagen in articular cartilage (72,73). Confocal imaging of Col II immunofluorescence signals showed good agreement of collagen II fiber signals with SHG imaging (Supplemental Fig. 4), supporting the notion that collagen II fibers are a major contributor to SHG signals. However, confocal imaging was not able to resolve fine details of collagen fiber alignment as SHG imaging (Supplemental Fig. 5–6). This is probably related to the fact that confocal imaging relies on indirect signals from exogenous proteins (i.e. antibodies) binding to the collagen proteins; uneven binding of antibodies will result in distortion of the shape of the fibers as viewed by confocal imaging. In contrast, SHG imaging relies directly on signals from the endogenous collagen fibers, and truthfully reflects the collagen landscape.

DISCUSSION

In this study, we used advanced imaging analysis to uncover novel pathological changes in the joint in early phases of experimental OA, including inflammation and zonal collagen structural alterations. Bioluminescence imaging analysis using NF_xB-RE-luc reporter mice indicated an initial surge in inflammation that gradually resolved over time; but compared to the sham, OA mice showed a significant delay in resolution of inflammation. Although NF κ B activity eventually returned to the basal level in our study, it is not clear whether its activity may alter when OA becomes even more severe. In human radiographic OA, which likely represents stages later than those in our study, IHC analysis still detected a significantly higher level of synovial NF κ B, indicating chronic inflammation (74). Chronic inflammation is known to associate with pain in multiple tissues (75,76). One study used a pain OA model that shows acute joint destruction via the monosodium iodoacetate (MIA) injection. There, a surge of NF κ B activity was observed immediately after MIA injection, accompanied by an immediate increase in pain (59). We focused on early pathological changes prior to pain development during chronic OA development using the DMM model, in which pain only developed 12 weeks later (77). But based on the demonstrated association of NF κ B activity with pain, it will be interesting to correlate early NF κ B activity with the level of pain developed at later stages in chronic OA.

Our detailed synovitis analysis corroborated with the NF κ B imaging analysis. Regarding regions of the synovium that exhibit inflammatory changes, one prior study evaluated overall synovitis in the DMM mice, and showed a higher level of synovitis in the anterior compartment (78). Our data is consistent with the report, even though this finding is not entirely surprising, since the ligament severed in the DMM surgery is located at the anterior area of the joint (39). However, there is a paucity of prior studies that separately analyzed various contributors of synovitis in different compartments of the joint in early OA progression. Our data showed an intriguing dynamic of synovitis in the DMM joint, which is mostly driven by cell density and inflammatory infiltrates, rather than the thickness of synovial lining. Despite that, synovial lining thickness was overall higher in the DMM joint. It is not clear how the levels of the three contributors to synovitis will change in later stages in our system. But at least in humans, a study showed that the amounts of inflammatory infiltrates actually increased in late OA compared to early radiographic OA, suggesting inflammatory cells may participate in the manifestation of chronic pathogenesis (74). Since macrophages have also been known to be present in OA, we examined the presence of activated macrophages by performing F4/80 staining. The level of activated macrophages was low at 1-week post-surgery, but significantly increased afterward. Interestingly, the trend of activated macrophage presence did not follow the same trend as synovitis. On the other hand, since the F4/80 antibody that we used can detect pro-inflammatory macrophages (M1), pro-resolution macrophages (M2), and synovial resident macrophages, the dynamic presence of each type of macrophages is still unclear (79–82). Thus, further studies are needed to determine the specific contributions of different subpopulations of inflammatory cells in early OA. Nevertheless, since inflammation is known to induce cartilage-degrading enzymes such a MMPs, it is possible that this prolonged period of inflammation sustains

catabolic activities to a point of irreversibility, constituting a critical window for OA progression.

Profiles of cartilage structural changes are also dynamic. In the early stages of OA, we found structural damage, such as fibrillation and clefts, was relatively trivial, which is consistent with other studies (40,83). It has been generally regarded that collagen experiences fewer changes in OA than GAG, based on the 14C labeling analysis of human cartilage that indicated a higher turnover rate of GAG than collagen (14,84). By using SHG imaging, however, we discovered that collagen organization did in fact change rapidly upon OA initiation, beginning from the earliest time point post DMM surgery and in different layers of the articular cartilage, reflecting the dynamics of ECM during OA pathogenesis.

In terms of collagen fiber thickness, at 1-week post-surgery, collagen fibers in the radial zone were already thinner, while collagen fibers in the superficial and transitional zones did not become thinner until 7-weeks post-surgery, suggesting that the change in fiber thickness in cartilage matrix begins in the deep layer rather than the superficial layer during OA progression. While no reports on collagen fiber thickness have been carried out at very early OA time points, as in our work, previous studies examined later stages of OA. In these studies, both an increase and decrease in collagen fiber thickness was found (7,8,37,85-87). The discrepancy could be due to the balance of damaged collagen II fibers naturally found in articular cartilage and the occurrence of collagen I fibers, which are thicker than collagen II fibers, in later stage OA (88). In the time frame of our study (1 to 10 weeks), however, no collagen I expression was detected (Supplemental Fig. 2). Thus, we do not believe that fibrosis interfered with our interpretation of the SHG signals. Collagen X is another collagen type that has also been found to be elevated in OA articular cartilage (89,90). However, since collagen X is not a fibrillar collagen, it does not interfere with SHG signal interpretation (72,73). Additionally, we did not observe an increase in collagen X in the time frame of our study, which is consistent with the study indicating collagen X upregulation only takes place in later stages of OA (Supplemental Fig. 7) (90).

While changes in collagen fiber thickness may first take place in the deep zone, changes in collagen orientation seem to first take place in the superficial zone, showing an upward trajectory in directional variance following DMM surgery. This study is consistent with prior studies on human cartilage using polarized light microscopy and on sheep cartilage using MRI (14,91), supporting that the mouse DMM model recapitulates collagen structural changes in human OA, even though these prior studies were focused on later time points of OA pathogenesis. A recent report using AFM-based nano-indentation demonstrated a significant reduction of mouse cartilage modulus in the superficial zone starting from 1week post-DMM surgery (92). However, the underlying cause for this reduction is not known. Our study provides a mechanistic explanation for the change in biomechanical properties of cartilage matrix in OA, which may be caused by a combination of altered directional variance and thickness in collagen fibers. Contrary to the superficial zone, however, the deep zone showed more organized collagen fibers in OA (Fig. 6). Whether this change results in alteration of biomechanical properties of the deep zone remains to be discovered. The notion of inhomogeneity of articular cartilage has previously been raised concerning normal cartilage (93). Here, we showed that inhomogeneity is also present in

collagen fibers under the pathological condition of OA, and may even exhibit opposite trends in different layers.

The dynamic profiles of joint inflammation and collagen structure changes in our OA studies suggest that cartilage structural changes may be independent of inflammatory changes at the onset of the disease. Specifically, joint inflammation and synovitis were equally pronounced in the DMM and Sham joints at the first week post OA-induction surgery; at the same time points, collagen fibers were already thinner and more disorientated. On the other hand, this does not exclude the possibility that the prolonged inflammatory phase that follows sustains the collagen fiber changes over the course of early OA development, due to the gradual induction of MMP activities. In fact, in humans, synovitis strongly correlates and predicts human radiographic OA (94–96). Interestingly, we found an association between the trend of collagen fiber thickness changes in the deep zone with that of synovitis in both the DMM and Sham knees; however, DMM surgery leads to an overall shift toward higher synovitis and thinner collagen fibers (Supplemental Fig. 8A). It is also interesting to note that the trend of collagen directional variance in the superficial zone follows that of the Mankin score in OA progression, indicating a coordinated change between different components of cartilage matrix (Supplemental Fig. 8B). As the biological rationale behind such observations is still elusive, it is too early to conclude whether such correlation is causative or not.

In summary, by using the bioluminescence imaging and SHG imaging approaches, we were able to take a first look at inflammatory activities and detailed collagen structural changes in OA at much earlier time points than previously reported and obtained significant and intriguing results. While SHG imaging has been used to visualize collagen in cartilage (34–38,97), our study uniquely quantified the properties of collagen fiber thickness and directional organization. The sensitive nature of these imaging approaches will not only be powerful for evaluating early pathology in other subtypes of OA or in human OA specimens, but it will also enable us to assess changes in the joint more effectively to evaluate interventions in developing OA treatment options.

Supplementary Material

Refer to Web version on PubMed Central for supplementary material.

ACKNOWLEDGEMENTS

We thank the Tufts Small Animal Imaging Facility for their support with *in vivo* imaging. We are also thankful to Dr. David Rowe (University of Connecticut) and his lab for sharing their cryosectioning technique with cryofilm. Finally, we are thankful to all members of the Zeng laboratory for their helpful discussions.

REFERENCES

- Bitton R The economic burden of osteoarthritis. Am J Manag Care. 2009 9;15:S230–235. [PubMed: 19817509]
- Le TK, Montejano LB, Cao Z, et al. Health care costs in US patients with and without a diagnosis of osteoarthritis. J Pain Res. 2012;5:23–30. [PubMed: 22328832]
- 3. Le TK, Montejano LB, Cao Z, et al. Healthcare costs associated with osteoarthritis in US patients. Pain Pract Off J World Inst Pain. 2012;12:633–40.

- 4. Poole AR. Osteoarthritis as a Whole Joint Disease. HSS J. 2012 2;8(1):4-6. [PubMed: 23372516]
- 5. Loeser RF, Goldring SR, Scanzello CR, et al. Osteoarthritis: A Disease of the Joint as an Organ. Arthritis Rheum. 2012;64:1697–707. [PubMed: 22392533]
- Novakofski KD, Pownder SL, Koff MF, et al. High-Resolution Methods for Diagnosing Cartilage Damage In Vivo. Cartilage. 2016;7:39–51. [PubMed: 26958316]
- Desrochers J, Amrein MW, Matyas JR. Viscoelasticity of the articular cartilage surface in early osteoarthritis. Osteoarthritis Cartilage. 2012;20:413–21. [PubMed: 22313971]
- Thambyah A, Zhao J-Y, Bevill SL, et al. Macro-, micro- and ultrastructural investigation of how degeneration influences the response of cartilage to loading. J Mech Behav Biomed Mater. 2012;5:206–15. [PubMed: 22100095]
- 9. Chu CR, Williams AA, Coyle CH, et al. Early diagnosis to enable early treatment of preosteoarthritis. Arthritis Res Ther. 2012;14:212. [PubMed: 22682469]
- Lim NH, Vincent TL, Nissim A. In vivo optical imaging of early osteoarthritis using an antibody specific to damaged arthritic cartilage. Arthritis Res Ther. 2015;17:376. [PubMed: 26703223]
- Casula V, Nissi MJ, Podlipská J, et al. Elevated adiabatic T1ρ and T2ρ in articular cartilage are associated with cartilage and bone lesions in early osteoarthritis: A preliminary study. J Magn Reson Imaging JMRI. 2017;46:678–89. [PubMed: 28117922]
- 12. Wirth W, Maschek S, Eckstein F. Sex- and age-dependence of region-and layer-specific knee cartilage composition (spin-spin-relaxation time) in healthy reference subjects. Ann Anat Anat Anz Off Organ Anat Ges. 2017;210:1–8.
- Nia HT, Gauci SJ, Azadi M, et al. High-bandwidth AFM-based rheology is a sensitive indicator of early cartilage aggrecan degradation relevant to mouse models of osteoarthritis. J Biomech. 2015;48:162–5. [PubMed: 25435386]
- 14. Saarakkala S, Julkunen P, Kiviranta P, et al. Depth-wise progression of osteoarthritis in human articular cartilage: investigation of composition, structure and biomechanics. Osteoarthr Cartil OARS Osteoarthr Res Soc. 2010;18:73–81.
- Rieppo J, Hyttinen MM, Halmesmaki E, et al. Changes in spatial collagen content and collagen network architecture in porcine articular cartilage during growth and maturation. Osteoarthr Cartil OARS Osteoarthr Res Soc. 2009;17:448–55.
- 16. Hyttinen MM, Arokoski JP, Parkkinen JJ, et al. Age matters: collagen birefringence of superficial articular cartilage is increased in young guinea-pigs but decreased in older animals after identical physiological type of joint loading. Osteoarthritis Cartilage. 2001;9:694–701. [PubMed: 11795988]
- 17. Chu S-W, Tai S-P, Chan M-C, et al. Thickness dependence of optical second harmonic generation in collagen fibrils. Opt Express. 2007;15:12005–10. [PubMed: 19547564]
- Zhang Q, Li H, Zhang Z, et al.et al F Serum metabolites as potential biomarkers for diagnosis of knee osteoarthritis. Dis Markers. 2015;2015:684794. [PubMed: 25861152]
- Yarmola EG, Shah Y, Arnold DP, et al. Magnetic Capture of a Molecular Biomarker from Synovial Fluid in a Rat Model of Knee Osteoarthritis. Ann Biomed Eng. 2016;44:1159–69. [PubMed: 26136062]
- Frisbie DD, Al-Sobayil F, Billinghurst RC, et al. CE Changes in synovial fluid and serum biomarkers with exercise and early osteoarthritis in horses. Osteoarthritis Cartilage. 2008;16:1196–204. [PubMed: 18442931]
- 21. Friel NA, Chu CR. The role of ACL injury in the development of posttraumatic knee osteoarthritis. Clin Sports Med. 2013 1;32:1–12. [PubMed: 23177457]
- 22. Rosenberg GA. Extracellular matrix inflammation in vascular cognitive impairment and dementia. Clin Sci Lond Engl 1979. 2017;131:425–37.
- Suthahar N, Meijers WC, Silljé HHW, et al. From Inflammation to Fibrosis-Molecular and Cellular Mechanisms of Myocardial Tissue Remodelling and Perspectives on Differential Treatment Opportunities. Curr Heart Fail Rep. 2017;14:235–50. [PubMed: 28707261]
- 24. Wight TN, Frevert CW, Debley JS, et al. Interplay of extracellular matrix and leukocytes in lung inflammation. Cell Immunol. 2017;312:1–14. [PubMed: 28077237]
- 25. Goldring MB, Otero M, Tsuchimochi K, et al. K Defining the roles of inflammatory and anabolic cytokines in cartilage metabolism. Ann Rheum Dis. 2008;67 Suppl 3:75–82.

- 26. Wojdasiewicz P, Poniatowski Ł, Szukiewicz D. The Role of Inflammatory and Anti-Inflammatory Cytokines in the Pathogenesis of Osteoarthritis. Mediators Inflamm [Internet]. 2014 [cited 2017 Mar 20];2014. Available from: https://www.hindawi.com/journals/mi/2014/561459/abs/
- Glasson SS, Askew R, Sheppard B, et al. Deletion of active ADAMTS5 prevents cartilage degradation in a murine model of osteoarthritis. Nature. 2005 3 31;434:644–8. [PubMed: 15800624]
- Goldring MB, Otero M, Plumb DA, et al. Roles of inflammatory and anabolic cytokines in cartilage metabolism: signals and multiple effectors converge upon MMP-13 regulation in osteoarthritis. Eur Cell Mater. 2011;21:202–20. [PubMed: 21351054]
- Lieberthal J, Sambamurthy N, Scanzello CR. Inflammation in joint injury and post-traumatic osteoarthritis. Osteoarthritis Cartilage. 2015;23:1825–34. [PubMed: 26521728]
- Irie K, Uchiyama E, Iwaso H. Intraarticular inflammatory cytokines in acute anterior cruciate ligament injured knee. The Knee. 2003;10:93–6. [PubMed: 12649034]
- van Meegeren MER, Roosendaal G, Jansen NWD, et al. IL-4 alone and in combination with IL-10 protects against blood-induced cartilage damage. Osteoarthritis Cartilage. 2012;20:764–72. [PubMed: 22503813]
- 32. Helmark IC, Mikkelsen UR, Børglum J, et al. Exercise increases interleukin-10 levels both intraarticularly and peri-synovially in patients with knee osteoarthritis: a randomized controlled trial. Arthritis Res Ther. 2010;12:126. [PubMed: 20602812]
- 33. Chen LX, Lin L, Wang HJ, et al. Suppression of early experimental osteoarthritis by in vivo delivery of the adenoviral vector-mediated NF-kappaBp65-specific siRNA. Osteoarthr Cartil OARS Osteoarthr Res Soc. 2008;16:174–84.
- Campagnola P Second Harmonic Generation Imaging Microscopy: Applications to Diseases Diagnostics. Anal Chem. 2011;83:3224–31. [PubMed: 21446646]
- Matcher SJ. What can biophotonics tell us about the 3D microstructure of articular cartilage? Quant Imaging Med Surg. 2015;5:143–58. [PubMed: 25694964]
- 36. Mansfield JC, Winlove CP, Moger J, et al. Collagen fiber arrangement in normal and diseased cartilage studied by polarization sensitive nonlinear microscopy. J Biomed Opt. 2008;13:44020.
- Houle M-A, Couture C-A, Bancelin S, et al. Analysis of forward and backward Second Harmonic Generation images to probe the nanoscale structure of collagen within bone and cartilage. J Biophotonics. 2015;8:993–1001. [PubMed: 26349534]
- Chen X, Nadiarynkh O, Plotnikov S, et al. Second harmonic generation microscopy for quantitative analysis of collagen fibrillar structure. Nat Protoc. 2012;7:654–69. [PubMed: 22402635]
- 39. Glasson SS, Blanchet TJ, Morris EA. The surgical destabilization of the medial meniscus (DMM) model of osteoarthritis in the 129/SvEv mouse. Osteoarthr Cartil OARS Osteoarthr Res Soc. 2007 9;15:1061–9.
- 40. Leahy AA, Esfahani SA, Foote AT, et al. Analysis of the trajectory of osteoarthritis development in a mouse model by serial near-infrared fluorescence imaging of matrix metalloproteinase activities. Arthritis Rheumatol Hoboken NJ. 2015;67:442–53.
- Gibson AL, Hui Mingalone CK, Foote AT, et al. Wnt7a Inhibits IL-1β Induced Catabolic Gene Expression and Prevents Articular Cartilage Damage in Experimental Osteoarthritis. Sci Rep. 2017;7:41823. [PubMed: 28165497]
- 42. McNulty MA, Loeser RF, Davey C, et al. A Comprehensive Histological Assessment of Osteoarthritis Lesions in Mice. Cartilage. 2011;2:354–63. [PubMed: 26069594]
- Mankin HJ, Johnson ME, Lippiello L. Biochemical and metabolic abnormalities in articular cartilage from osteoarthritic human hips. III. Distribution and metabolism of amino sugarcontaining macromolecules. J Bone Joint Surg Am. 1981;63:131–9. [PubMed: 7451514]
- Furman BD, Strand J, Hembree WC, et al. Joint degeneration following closed intraarticular fracture in the mouse knee: A model of posttraumatic arthritis. J Orthop Res. 2007;25:578–92. [PubMed: 17266145]
- Krenn V, Morawietz L, Häupl T, et al. Grading of chronic synovitis--a histopathological grading system for molecular and diagnostic pathology. Pathol Res Pract. 2002;198:317–25. [PubMed: 12092767]

- 46. Uchimura T, Foote AT, Smith EL, et al. Insulin-Like Growth Factor II (IGF-II) Inhibits IL-1β-Induced Cartilage Matrix Loss and Promotes Cartilage Integrity in Experimental Osteoarthritis. J Cell Biochem. 2015;116:2858–69. [PubMed: 26015264]
- Kurth TB, De Bari C. Immunostaining of skeletal tissues. Methods Mol Biol Clifton NJ. 2012;816:321–34.
- 48. Liu Z, Pouli D, Sood D, et al. Automated quantification of three-dimensional organization of fiberlike structures in biological tissues. Biomaterials. 2017;116:34–47. [PubMed: 27914265]
- 49. Abbott RD, Borowsky FE, Quinn KP, et al. Non-invasive assessments of adipose tissue metabolism in vitro. Ann Biomed Eng. 2016;44:725–32. [PubMed: 26399988]
- Bayan C, Levitt JM, Miller E, et al. Fully automated, quantitative, noninvasive assessment of collagen fiber content and organization in thick collagen gels. J Appl Phys. 2009;105:102042. [PubMed: 24803683]
- 51. Quinn KP, Sullivan KE, Liu Z, et al. Optical metrics of the extracellular matrix predict compositional and mechanical changes after myocardial infarction. Sci Rep [Internet]. 2016 [cited 2017 Mar 20];6. Available from: http://www.ncbi.nlm.nih.gov/pmc/articles/PMC5098140/
- 52. Yildirim M, Quinn KP, Kobler JB, et al. Quantitative differentiation of normal and scarred tissues using second-harmonic generation microscopy. Scanning. 2016;38:684–93. [PubMed: 27111090]
- Benninghoff A Form und bau der gelenkknorpel in ihren beziehungen zur funcion. II. Z Zellforsch Mikrosk Anaomie. 1925;2:783–862.
- Korhonen RK, Herzog W. Depth-dependent analysis of the role of collagen fibrils, fixed charges and fluid in the pericellular matrix of articular cartilage on chondrocyte mechanics. J Biomech. 2008;41:480–5. [PubMed: 17936762]
- Choi JB, Youn I, Cao L, et al. Zonal changes in the three-dimensional morphology of the chondron under compression: The relationship among cellular, pericellular, and extracellular deformation in articular cartilage. J Biomech. 2007;40:2596–603. [PubMed: 17397851]
- 56. F Greco, Specchia N, Falciglia F, et al. Ultrastructural analysis of the adaptation of articular cartilage to mechanical stimulation. Ital J Orthop Traumatol. 1992;18:311–21. [PubMed: 1308876]
- 57. Quinn KP, Georgakoudi I. Rapid quantification of pixel-wise fiber orientation data in micrographs. J Biomed Opt. 2013;18:46003.
- Quinn KP, Golberg A, Broelsch GF, et al. An automated image processing method to quantify collagen fibre organization within cutaneous scar tissue. Exp Dermatol. 2015;24:78–80. [PubMed: 25256009]
- Bowles RD, Mata BA, Bell RD, et al. In vivo luminescence imaging of NF-κB activity and serum cytokine levels predict pain sensitivities in a rodent model of osteoarthritis. Arthritis Rheumatol Hoboken NJ. 2014;66:637–46.
- 60. Spengler ML, Kuropatwinski KK, Comas M, et al. Core circadian protein CLOCK is a positive regulator of NF-κB-mediated transcription. Proc Natl Acad Sci U S A. 2012;109:2457–65.
- Badr C, Niers JM, Tjon-Kon-Fat L-A, et al. Real-time monitoring of NF-kappaB activity in cultured cells and in animal models. Mol Imaging. 2009;8:278–90. [PubMed: 19796605]
- 62. Krenn V, Morawietz L, Burmester G-R, et al. Synovitis score: discrimination between chronic lowgrade and high-grade synovitis. Histopathology. 2006;49:358–64. [PubMed: 16978198]
- 63. Gordon S, Plüddemann A, Martinez Estrada F. Macrophage heterogeneity in tissues: phenotypic diversity and functions. Immunol Rev. 2014;262:36–55. [PubMed: 25319326]
- 64. Eyre D Collagen of articular cartilage. Arthritis Res. 2002;4:30–5. [PubMed: 11879535]
- 65. Tsai M-R, Chen C-H, Sun C-K. Third and second harmonic generation imaging of human articular cartilage. In 2009 [cited 2017 Feb 21]. p. 71831V-71831V-10. Available from: 10.1117/12.809968
- 66. Miosge N, Hartmann M, Maelicke C, et al. Expression of collagen type I and type II in consecutive stages of human osteoarthritis. Histochem Cell Biol. 2004;122:229–36. [PubMed: 15316793]
- Felka T, Rothdiener M, Bast S, et al. Loss of spatial organization and destruction of the pericellular matrix in early osteoarthritis in vivo and in a novel in vitro methodology. Osteoarthritis Cartilage. 2016 7;24:1200–9. [PubMed: 26879798]
- 68. Liu Z, Quinn KP, Speroni L, et al. Rapid three-dimensional quantification of voxel-wise collagen fiber orientation. Biomed Opt Express. 2015;6:2294–310. [PubMed: 26203362]

- Williams RM, Zipfel WR, Webb WW. Interpreting second-harmonic generation images of collagen I fibrils. Biophys J. 2005 2;88:1377–86. [PubMed: 15533922]
- Hughes LC, Archer CW, ap Gwynn I. The ultrastructure of mouse articular cartilage: collagen orientation and implications for tissue functionality. A polarised light and scanning electron microscope study and review. Eur Cell Mater. 2005;9:68–84. [PubMed: 15968593]
- Nieminen MT, Rieppo J, Töyräs J, et al. T2 relaxation reveals spatial collagen architecture in articular cartilage: a comparative quantitative MRI and polarized light microscopic study. Magn Reson Med. 2001;46:487–93. [PubMed: 11550240]
- Mouw JK, Ou G, Weaver VM. Extracellular matrix assembly: a multiscale deconstruction. Nat Rev Mol Cell Biol. 2014;15:771–85. [PubMed: 25370693]
- Sutmuller M, Bruijn JA, de Heer E. Collagen types VIII and X, two non-fibrillar, short-chain collagens. Structure homologies, functions and involvement in pathology. Histol Histopathol. 1997;12:557–66. [PubMed: 9151143]
- 74. Ostojic M, Soljic V, Vukojevic K, et al. Immunohistochemical characterization of early and advanced knee osteoarthritis by NF-κB and iNOS expression. J Orthop Res Off Publ Orthop Res Soc. 2017;35:1990–7.
- 75. Niederberger E, Geisslinger G. The IKK-NF-kappaB pathway: a source for novel molecular drug targets in pain therapy? FASEB J Off Publ Fed Am Soc Exp Biol. 2008;22:3432–42.
- 76. Shih R-H, Wang C-Y, Yang C-M. NF-kappaB Signaling Pathways in Neurological Inflammation: A Mini Review. Front Mol Neurosci. 2015;8:77. [PubMed: 26733801]
- 77. Inglis JJ, McNamee KE, Chia S-L, et al. Regulation of pain sensitivity in experimental osteoarthritis by the endogenous peripheral opioid system. Arthritis Rheum. 2008;58:3110–9. [PubMed: 18821665]
- 78. Jackson MT, Moradi B, Zaki S, et al. Depletion of Protease-Activated Receptor 2 but Not Protease-Activated Receptor 1 May Confer Protection Against Osteoarthritis in Mice Through Extracartilaginous Mechanisms. Arthritis Rheumatol. 2014;66:3337–48. [PubMed: 25200274]
- Fitzgibbons TP, Czech MP. Emerging evidence for beneficial macrophage functions in atherosclerosis and obesity-induced insulin resistance. J Mol Med Berl Ger. 2016;94:267–75.
- Hall KL, Volk-Draper LD, Flister MJ, et al. New model of macrophage acquisition of the lymphatic endothelial phenotype. PloS One. 2012;7:31794.
- Misharin AV, Morales-Nebreda L, Mutlu GM, et al. Flow cytometric analysis of macrophages and dendritic cell subsets in the mouse lung. Am J Respir Cell Mol Biol. 2013;49:503–10. [PubMed: 23672262]
- Utomo L, Bastiaansen-Jenniskens YM, Verhaar J a. N, et al. Cartilage inflammation and degeneration is enhanced by pro-inflammatory (M1) macrophages in vitro, but not inhibited directly by anti-inflammatory (M2) macrophages. Osteoarthritis Cartilage. 2016;24:2162–70. [PubMed: 27502245]
- Loeser RF, Olex AL, McNulty MA, et al. Disease progression and phasic changes in gene expression in a mouse model of osteoarthritis. PloS One. 2013;8:54633.
- Heinemeier KM, Schjerling P, Heinemeier J, et al. Radiocarbon dating reveals minimal collagen turnover in both healthy and osteoarthritic human cartilage. Sci Transl Med. 2016;8:346ra90– 346ra90.
- 85. Stolz M, Gottardi R, Raiteri R, et al. Early detection of aging cartilage and osteoarthritis in mice and patient samples using atomic force microscopy. Nat Nanotechnol. 2009;4:186–92. [PubMed: 19265849]
- 86. Xu L, Flahiff CM, Waldman BA, et al. Osteoarthritis-like changes and decreased mechanical function of articular cartilage in the joints of mice with the chondrodysplasia gene (cho). Arthritis Rheum. 2003;48:2509–18. [PubMed: 13130470]
- Kumar R, Grønhaug KM, Romijn EI, et al. Polarization second harmonic generation microscopy provides quantitative enhanced molecular specificity for tissue diagnostics. J Biophotonics. 2015;8:730–9. [PubMed: 25363416]
- Lodish H, Berk A, Zipursky SL, et al. Collagen: The Fibrous Proteins of the Matrix [Internet].
 2000 [cited 2014 Mar 6]. Available from: http://www.ncbi.nlm.nih.gov/books/NBK21582/

- Kronenberg HM. Developmental regulation of the growth plate. Nature. 2003;423:332–6. [PubMed: 12748651]
- 90. Oliveria SA, Felson DT, Reed JI, et al. Incidence of symptomatic hand, hip, and knee osteoarthritis among patients in a health maintenance organization. Arthritis Rheum. 1995;38:1134–41. [PubMed: 7639811]
- 91. Koff MF, Shah P, Pownder S, et al. Correlation of meniscal T2* with multiphoton microscopy, and change of articular cartilage T2 in an ovine model of meniscal repair. Osteoarthritis Cartilage. 2013;21:1083–91. [PubMed: 23680878]
- Doyran B, Tong W, Li Q, et al. Nanoindentation modulus of murine cartilage: a sensitive indicator of the initiation and progression of post-traumatic osteoarthritis. Osteoarthritis Cartilage. 2017;25:108–17. [PubMed: 27568574]
- McLeod MA, Wilusz RE, Guilak F. Depth-dependent anisotropy of the micromechanical properties of the extracellular and pericellular matrices of articular cartilage evaluated via atomic force microscopy. J Biomech. 2013;46:586–92. [PubMed: 23062866]
- 94. Felson DT, Niu J, Neogi T, et al. Synovitis and the risk of knee osteoarthritis: the MOST Study. Osteoarthritis Cartilage. 2016;24:458–64. [PubMed: 26432512]
- 95. Guermazi A, Hayashi D, Roemer FW, et al. Synovitis in knee osteoarthritis assessed by contrastenhanced magnetic resonance imaging (MRI) is associated with radiographic tibiofemoral osteoarthritis and MRI-detected widespread cartilage damage: the MOST study. J Rheumatol. 2014;41:501–8. [PubMed: 24429179]
- 96. Ayral X, Pickering EH, Woodworth TG, et al. Synovitis: a potential predictive factor of structural progression of medial tibiofemoral knee osteoarthritis -- results of a 1 year longitudinal arthroscopic study in 422 patients. Osteoarthritis Cartilage. 2005;13:361–7. [PubMed: 15882559]
- Kiyomatsu H, Oshima Y, Saitou T, et al. Quantitative SHG imaging in osteoarthritis model mice, implying a diagnostic application. Biomed Opt Express. 2015;6:405–20. [PubMed: 25780732]

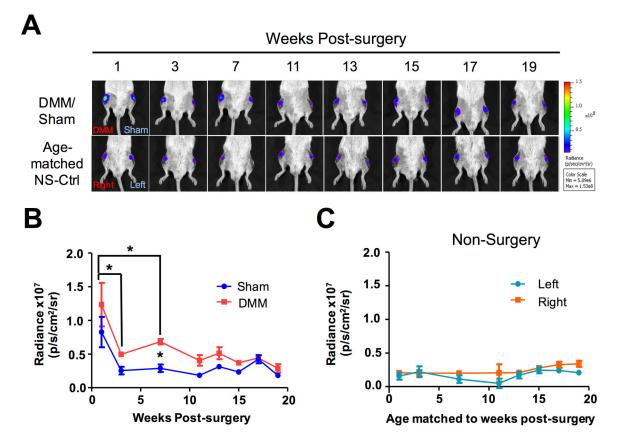

Figure 1. Bioluminescence imaging demonstrating dynamic changes of NF κ B activity in NF κ B-RE-luc reporter mice following osteoarthritis-inducing surgery.

A) Images of *in vivo* bioluminescence imaging at multiple time points following DMM and Sham surgery on the right and left knees of the mice, respectively. As controls, left and right knees of age-matched non-surgery mice were also imaged as controls. At least 3 mice were used for each group. B) Quantification of NF κ B signal detected from serial bioluminescence imaging. C) Quantification of NF κ B signal detected from serial bioluminescence imaging in age-matched non-surgery controls. For statistics, ANOVA analysis was conducted, followed by Bonferroni post-hoc test. The value at 1-week post-surgery was significantly higher than those of 3- and 7-weeks post-DMM. Additionally, the value at 3 weeks in the DMM sample was significantly higher than that of the Sham. * denotes p 0.05.

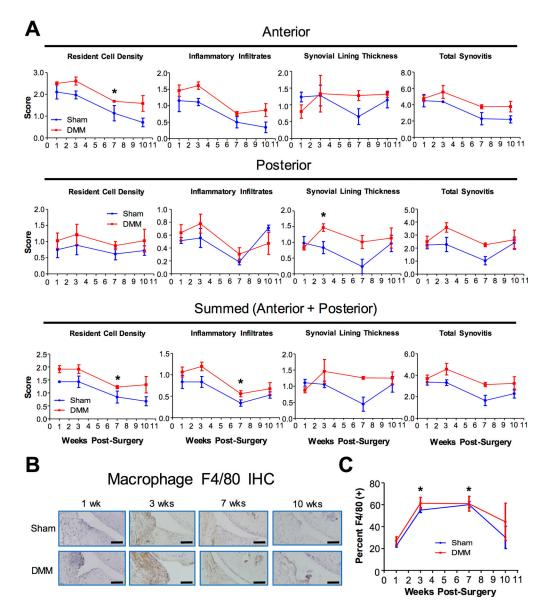

Figure 2. Analysis of synovitis and macrophage presence in osteoarthritic mice.

The synovium of NF κ B-RE-luc reporter mice were analyzed after DMM and Sham surgery at 1-, 3-, 7-, and 10-weeks. A) Quantification of synovitis based on the following categories: resident cell density, presence of inflammatory infiltrates, and synovial lining. Anterior and posterior synovitis were scored separately and summed for total score. Kruskal-Wallis statistical analysis followed by Dunn's test was conducted. B) Images of immunohistochemical (IHC) analysis using the F4/80 antibody to detect activated macrophages. Scale bar = 50 μ m. C) Quantification of macrophages detected from IHC images in B. At least 3 mice were used for each time point. Values at 1-week post-DMM were used as a reference to be compared with values from the DMM samples at subsequent time points in statistical analysis. ANOVA analysis was conducted, followed by Bonferroni's post-hoc test. * denotes p 0.05.

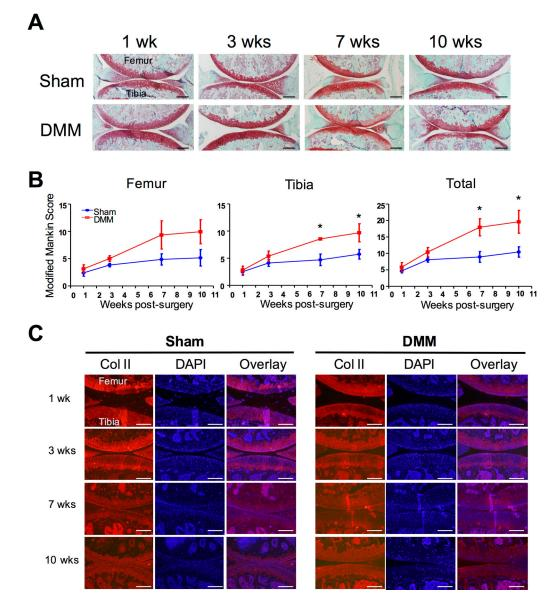

Figure 3. Histological assessment of joint structure damage in osteoarthritic mice.

A) Safranin O/fast green staining of mouse knee sections at 1-, 3-, 7-, and 10-weeks postsurgery, indicating structural changes and matrix loss. B) Cartilage structure and matrix loss were quantified using the modified Mankin scoring system. Separate scores were obtained for the femur and the tibia, and these scores were combined as "total scores". Values at 1 week post-DMM were used as a reference to be compared with values at subsequent time points in statistical analysis. At least 3 mice were used for each time point. Kruskal-Wallis statistical analysis was conducted, followed by Dunn's test. * denotes p 0.05. C) Collagen II staining of mouse knees joints at 1-, 3-, 7-, and 10-weeks post-surgery. DAPI staining served as a counter staining to indicate nuclei. Images of Collagen II IHC and DAPI staining were overlaid. Scale bar = 400 μ m.

1011

Superficial Zone

2 3 4 5 6 7 8 9 Weeks Post-Surgery

Transitional Zone

2 3 4 5 6 7 8 9 10 11

3 4 5 6 7 8 9 10 11

Weeks Post-Surgery

Radial Zone

Weeks Post-Surgery

Age-Matched Time Point

Sham

ò

Ò

ò 2 1

2.0

DMM

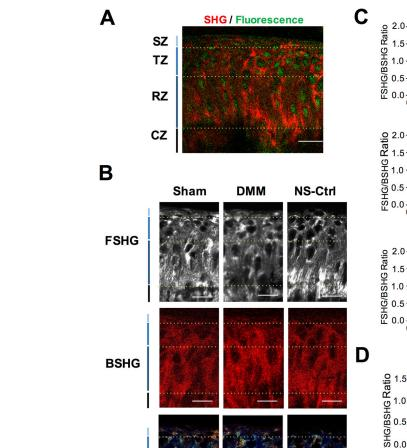

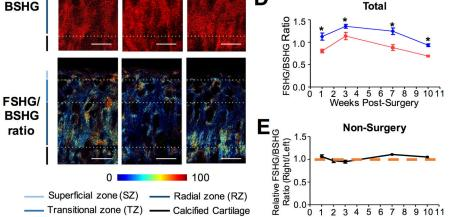

Figure 4. Second Harmonic Generation (SHG) imaging assessment of collagen fiber thickness in osteoarthritic mice.

Zone (CZ)

Cartilage of the tibial plateau of NFkB-RE-luc reporter mice were analyzed after DMM and Sham surgery at 1-, 3-, 7-, and 10-weeks. A) Illustration of the delineation of various zones after SHG imaging. SZ: Superficial zone. TZ: Transitional zone. RZ: Radial Zone. CZ: calcified cartilage zone. B) Representative images of the forward signal (FSHG), backward signal (BSHG), and forward/backward signal ratio (FSHG/BSHG) acquired for DMM, Sham, and non-surgery control samples from 3-weeks post-surgery. C) Quantification of FSHG/BSHG signal ratios in the superficial, transitional, and radial zones of DMM and Sham joints (n 5 for each time point). D) Quantification of average FSHG/BSHG signal for all zones in DMM and Sham joints. E) Quantification of average FSHG/BSHG signal for all zones in age-matched non-surgery controls. Data is presented as right knee signal relative to left knee signal. Comparisons were made between DMM and Sham values using ANOVA

statistical analysis followed by Bonferroni's post-hoc test. * denotes p 0.05. Scale bars = $25 \mu m$.

Hui Mingalone et al.

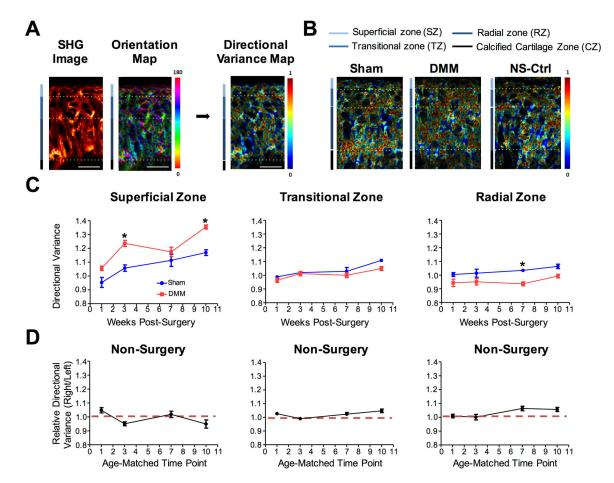

Figure 5. Second Harmonic Generation (SHG) imaging assessment of collagen fiber orientation in osteoarthritic mice.

Cartilage of the tibial plateau of NF κ B-RE-luc reporter mice were analyzed after DMM and Sham surgery at 1-, 3-, 7-, and 10-weeks. A) Illustration of analysis on SHG image to calculate the directional variance of collagen fibers. Scale bar = 25µm. B) Representative images of the directional variance heat maps for Sham, DMM, and age-matched non-surgery control. C) Quantification of collagen fiber directional variance in the superficial, transitional, and radial zones (n 5 for each time point). D) Quantification of directional variance of collagen fibers for age-matched non-surgery controls (right knee/ left knee) in the superficial, transitional, and radial zones. Comparisons were made between DMM and Sham values using ANOVA statistical analysis followed by Bonferroni's post-hoc test. * denotes p 0.05.

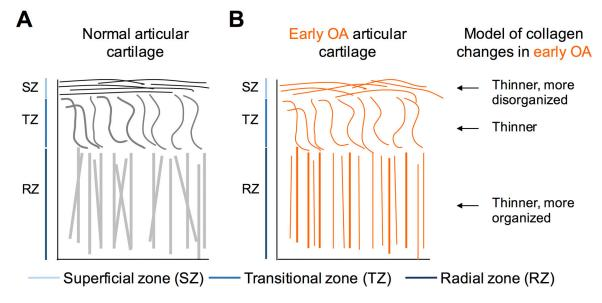

Figure 6. Model of collage fiber changes in articular cartilage in early OA development.

A) Normal articular cartilage consists of three zones: the superficial zone, where collagen fibers lie parallel to the articular surface; the transitional zone, where collagen fibers are sinusoidal; and the radial zone, where collagen fibers lie perpendicular to articular surface.B) Model of collagen fiber landscape alterations in early OA: collagen fiber thinning and changes in directional variance across all zones of articular cartilage.