



# Structural, Microstructural, and Metabolic Alterations in Primary Progressive Aphasia Variants

Alexandre Routier <sup>1,2</sup>, Marie-Odile Habert <sup>3,4,5</sup>, Anne Bertrand <sup>2,6,7†</sup>, Aurélie Kas <sup>3,4</sup>, Martina Sundqvist <sup>1,2</sup>, Justine Mertz <sup>2</sup>, Pierre-Maxime David <sup>8</sup>, Hugo Bertin <sup>3,4,5</sup>, Serge Belliard <sup>9,10</sup>, Florence Pasquier <sup>11</sup>, Karim Bennys <sup>12</sup>, Olivier Martinaud <sup>9,13</sup>, Frédérique Etcharry-Bouyx <sup>14</sup>, Olivier Moreaud <sup>15</sup>, Olivier Godefroy <sup>16</sup>, Jérémie Pariente <sup>17,18</sup>, Michèle Puel <sup>17</sup>, Philippe Couratier <sup>19</sup>, Claire Boutoleau-Bretonnière <sup>20</sup>, Bernard Laurent <sup>21</sup>, Raphaëlla Migliaccio <sup>1,22</sup>, Bruno Dubois <sup>1,22,23</sup>, Olivier Colliot <sup>2,24,25</sup> and Marc Teichmann <sup>1,22,23\*</sup> on behalf of the CAPP Study Group

# **OPEN ACCESS**

#### Edited by:

Freimut Dankwart Juengling, St. Claraspital Basel, Switzerland

#### Reviewed by:

Jordi A. Matias-Guiu, Hospital Clínico San Carlos, Spain Cristian E. Leyton, University of Sydney, Australia

#### \*Correspondence:

Marc Teichmann marc.teichmann@psl.aphp.fr

<sup>†</sup>Deceased, March 2nd 2018

#### Specialty section:

This article was submitted to Applied Neuroimaging, a section of the journal Frontiers in Neurology

Received: 11 June 2018 Accepted: 23 August 2018 Published: 18 September 2018

#### Citation:

Routier A, Habert M-O, Bertrand A,
Kas A, Sundqvist M, Mertz J,
David P-M, Bertin H, Belliard S,
Pasquier F, Bennys K, Martinaud O,
Etcharry-Bouyx F, Moreaud O,
Godefroy O, Pariente J, Puel M,
Couratier P, Boutoleau-Bretonnière C,
Laurent B, Migliaccio R, Dubois B,
Colliot O and Teichmann M (2018)
Structural, Microstructural, and
Metabolic Alterations in Primary
Progressive Aphasia Variants.
Front. Neurol. 9:766.
doi: 10.3389/fneur.2018.00766

<sup>1</sup> Institut du Cerveau et de la Moelle épinière, ICM, Inserm U 1127, CNRS UMR 7225, Sorbonne Université, FrontLab, Paris, France, <sup>2</sup> Inria, Aramis Project-Team, Paris, France, <sup>3</sup> Laboratoire d'Imagerie Biomédicale, Sorbonne Université, Inserm U 1146. CNRS UMR. Paris, France, <sup>4</sup> AP-HP, Hôpital Pitié-Salpêtrière, Department of Nuclear Medicine, Paris, France, <sup>5</sup> Centre Acquisition et Traitement des Images, Paris, France, 6 Institut du Cerveau et de la Moelle épinière, ICM, Inserm U 1127, CNRS UMR 7225, Sorbonne Université, AP-HP, Paris, France, 7 AP-HP, Hôpital Saint Antoine, Department of Radiology, Paris, France, <sup>8</sup> Department of Nuclear Medicine, European Hospital Georges Pompidou, Paris, France, <sup>9</sup> Normandie University, UNICAEN, EPHE, INSERM, U1077, Neuropsychologie et Imagerie de la Mémoire Humaine, Caen, France, 10 Department of Neurology, Memory Research and Resource Center for Alzheimer's Disease, University Hospital Pontchaillou, Rennes, France, 11 Department of Neurology, University Hospital of Lille, Lille, France, 12 Department of Neurology, Memory Research and Resource Center for Alzheimer's Disease, University Hospital of Montpellier, Montpellier, France, 13 Department of Neurology, University Hospital of Rouen, Rouen, France, 14 Department of Neurology, Memory Research and Resource Center for Alzheimer's Disease, University Hospital of Angers, Angers, France, 15 Department of Psychiatry, Neurology and Rehabilitation University Hospital of Grenoble, Memory Research and Resource Center for Alzheimer's Disease, Grenoble, France, 16 Department of Neurology and Laboratory of Functional Neurosciences (EA 4559), University Hospital of Amiens, Amiens, France, 17 CHU Toulouse, Neurology Department, Toulouse, France, 18 INSERM/UPS, UMR 1214-ToNIC, Toulouse NeuroImaging Center, University of Toulouse III, Toulouse, France, 19 Department of Neurology, University Hospital of Limoges, Limoges, France, 20 Department of Neurology, University Hospital of Nantes, Nantes, France, <sup>21</sup> Department of Neurology, University Hospital of Saint-Etienne, Saint-Etienne, France, <sup>22</sup> Department of Neurology, Institute for Memory and Alzheimer's Disease, Pitié-Salpêtrière Hospital, AP-HP, Paris, France, 23 National Reference Center for "PPA" and rare dementias", Institute for Memory and Alzheimer's Disease, AP-HP, Paris, France, 24 Institut du Cerveau et de la Moelle épinière, ICM, Inserm U 1127, CNRS UMR 7225, Sorbonne Université, Paris, France, 25 AP-HP, Departments of Neuroradiology and Neurology, Hôpital de la Pitié-Salpêtrière, Paris, France

Neuroimaging studies have described the brain alterations in primary progressive aphasia (PPA) variants (semantic, logopenic, nonfluent/agrammatic). However, few studies combined T1, FDG-PET, and diffusion MRI techniques to study atrophy, hypometabolism, and tract alterations across the three PPA main variants. We therefore explored a large early-stage cohort of semantic, logopenic and nonfluent/agrammatic variants (N=86) and of 23 matched healthy controls with anatomical MRI (cortical thickness), FDG PET (metabolism) and diffusion MRI (white matter tracts analyses), aiming at identifying cortical and sub-cortical brain alterations, and confronting these alterations across imaging modalities and aphasia variants. In the semantic variant, there was cortical thinning and hypometabolism in anterior temporal cortices, with left-hemisphere predominance, extending toward posterior temporal regions, and affecting tracts projecting to the anterior temporal lobes (inferior longitudinal

1

fasciculus, uncinate fasciculus) and tracts projecting to or running nearby posterior temporal cortices: (superior longitudinal fasciculus, inferior frontal-occipital fasciculus). In the logopenic variant metabolic alterations were more extensive than atrophy affecting mainly the left temporal-parietal junction and extending toward more anterior temporal cortices. Metabolic and tract data were coherent given the alterations of the left superior and inferior longitudinal fasciculus and the left inferior frontal-occipital fasciculus. In the nonfluent/agrammatic variant cortical thinning and hypometabolism were located in the left frontal cortex but Broca's area was only affected on metabolic measures. Metabolic and tract alterations were coherent as reflected by damage to the left uncinate fasciculus connecting with Broca's area. Our findings provide a full-blown statistically robust picture of brain alterations in early-stage variants of primary progressive aphasia which has implications for diagnosis, classification and future therapeutic strategies. They demonstrate that in logopenic and semantic variants patterns of brain damage display a non-negligible overlap in temporal regions whereas they are substantially distinct in the nonfluent/agrammatic variant (frontal regions). These results also indicate that frontal networks (combinatorial syntax/phonology) and temporal networks (lexical/semantic representations) constitute distinct anatomo-functional entities with differential vulnerability to degenerative processes in aphasia variants. Finally, the identification of the specific damage patterns could open an avenue for trans-cranial stimulation approaches by indicating the appropriate target-entry into the damaged language system.

Keywords: primary progressive aphasias, cortical thickness, cortical metabolism, tracts, MRI, PET

# INTRODUCTION

Primary Progressive Aphasia (PPA) is a group of neurodegenerative diseases affecting language abilities. PPA have been classified intro three main variants (1): the semantic variant (sv-PPA) characterized by the impairment of the representations of word meanings, the logopenic variant (lv-PPA) surfacing with lexical disorder and a decrease of verbal short-term memory, and the non-fluent/agrammatic variant (nfv-PPA) characterized by phonological/phonetic and syntactic disorders. Several neuroimaging studies have explored the brain alterations in the three PPA variants. Cortical atrophy in sv-PPA is located in anterior temporal lobes with left predominance (2-5), and metabolic alterations of the cortex on FDG-PET usually overlap with these temporal regions (2, 6). White matter damage involves the uncinate fasciculus and the inferior longitudinal fasciculus bilaterally (7, 8). One study also found alterations of the left arcuate fasciculus and the left inferior fronto-occipital fasciculus (9). Lv-PPA is associated with cortical atrophy of the left temporo-parietal junction (3) extending in some studies to more anterior temporal regions (10-13). Hypometabolism is observed in the left temporo-parietal junction, and in left inferior, middle, and superior-posterior temporal cortices (10), which, in some studies, can extend to left prefrontal regions and to the right hemisphere (13-15). White matter alterations involve the left arcuate fasciculus/superior longitudinal fasciculus (7, 8) and the left inferior longitudinal fasciculus (9). Nfv-PPA patients exhibit atrophy in left frontal

regions although specific anatomical areas vary from study to study (5, 16, 17). Hypometabolism is found in the inferior frontal gyrus, the middle frontal gyrus and in the supplementary motor area (10, 18). White matter alterations involve the left superior longitudinal fasciculus (7). Involvement of the left uncinate fasciculus (8), the frontal aslant tract (19) or the left inferior frontal-occipital fasciculus (9) has also been described.

Despite the growing body of literature on brain damage in PPA only few studies combined MRI-T1, FDG-PET and MRIdiffusion-weighted-imaging to assess atrophy patterns, metabolic profiles and tract alterations in the three PPA variants. There is currently only one multimodal study on sv-PPA (2), one on lv-PPA (13), and one on nfv-PPA (20) but no investigation has directly compared the three PPA variants. In addition, previous studies often involved small sample sizes (2, 6, 9, 18, 21, 22), uncorrected statistics (18, 23) or cluster-level corrections (13) which are known to result in inflated false positives (24, 25). Finally, several investigations explored PPA patients at advanced disease stages in terms of disease duration which can lead to mixed and non-pure PPA types (7, 22, 26). Thus, a comprehensive multimodal imaging investigation on a large PPA cohort including the three main variants is needed to provide a reliable and full-blown picture of brain damage. The present investigation addressed these issues studying structural (cortical thickness), microstructural (tract parameters) and metabolic alterations in a large population of early-stage patients of the three PPA variants using structural MRI, diffusion-weighted

imaging (DWI) and FDG-PET imaging, while applying a rigorously corrected statistical approach.

## **METHODS**

# **Participants**

Participants were consecutively recruited and included within the French multicenter investigation on primary progressive aphasias ("PHRC-CAPP"). The PPA variant diagnoses were established by expert neurologists following the current international diagnostic criteria (1). PPA variant diagnosis was exclusively based on language disorders, which allowed for characterizing, diagnosing and distinguishing the three main variants. The cognitive and language data of all PPA cases were revised and categorized by the investigators of the 12 centers of the "PHRC-CAPP" investigation to provide a precise and reliable PPA variant diagnosis, based on the international consensus criteria (1). In addition, all the data and the PPA variant classifications were subsequently checked by the principal investigator/coordinator of the "PHRC-CAPP" (M.T.).

One hundred and fourteen participants were included (47 sv-PPA, 28 lv-PPA, 16 nfv-PPA, and 23 healthy controls). PPA patients were at an early stage of the disease as reflected by aphasia severity scores  $\geq 3$  (normal = 5) in the Boston Diagnostic Aphasia Examination (27). Patients did not present any neurological/psychiatric disease other than PPA. All participants were native French speakers. The French multicenter investigation "PHRC-CAPP" from which the patients were recruited is an investigation promoted, funded and monitored by the "Assistance Publique des Hôpitaux de Paris" (AP-HP). Accordingly, and in line with French legislation, the investigation was therefore approved by an ethics committee of Paris and informed written consent was obtained from the participants.

# **Image Acquisition**

Imaging was conducted at 12 sites across France. Imaging centers belong to the harmonized national network of the Centre d'Acquisition et de Traitement d'Images (CATI) (http://cati-neuroimaging.com/) (28, 29). MRI and FDG-PET sequences were harmonized by the CATI in order to minimize differences between centers. The CATI performs onsite visits for the setup of imaging protocols and regular follow-up. Systematic quality checks of acquired images were performed by the CATI using a dedicated software program with quantitative and qualitative indices, which allowed checking for (1) protocol consistency, (2) presence and localization of artifacts, and (3) overall image quality.

T1-weighted images were acquired with a 3D gradient echo sequence (240  $\times$  256 acquired matrix; voxel size = 1.0  $\times$  1.0  $\times$  1.0 mm³; inversion time = 900 ms; repetition time 2,300 ms; echo time = 2.98 ms; flip angle = 9°). Diffusion-weighted images (DWI) were acquired using an echo-planar imaging sequence (EPI) (128  $\times$  128 acquired matrix, voxel size: 2.0  $\times$  2.0  $\times$  2.0 mm³). Seventy separate images were extracted from each DWI scan: 10 T2-weighted images with no dedicated diffusion sensitization (b0 images) and 60 diffusion-weighted images

 $(b = 1500 \text{ s/mm}^2)$ . A fieldmap image was acquired to correct for geometrical distortions induced by the EPI sequence.

FDG-PET scans were obtained 30 min after injection of 2 MBq/kg of 2-deoxy-2-(18F)fluoro-D-glucose (with a minimum dose of 125 MBq and a maximum dose of 250 MBq). PET acquisitions consisted of 3 × 5 min frames. Images were reconstructed using a conventional 3D iterative algorithm, with a post-reconstruction filter in a 128\*128 matrix. Acquisition parameters were harmonized for 12 different scanners. Voxel size range from 2 to 3.27 mm. Attenuation, scatter and random coincidence corrections were integrated in the reconstruction. Algorithms with spread function modeling were discarded, even if available. Finally, frames were realigned, averaged and quality-checked by the CATI.

One hundred and one participants had both T1 MRI and FDG-PET that passed the quality control procedure (41 sv-PPA, 26 lv-PPA, 12 nfv-PPA patients, and 22 healthy controls). This population formed the T1-PET cohort for which demographical information is summarized in Table 1. Seventyseven participants had both T1 and diffusion MRI of sufficient quality (32 sv-PPA, 19 lv-PPA, 6 nfv-PPA patients, and 18 healthy controls). This population formed the T1-DWI cohort for which demographical information is summarized in Table 1. Age, gender, years of education, and disease duration did not differ between the groups (univariate ANOVAs using post-hoc analysis with Tukey's test for continuous variables, Chi-square test for categorical variables). In summary, a total number of 86 patients (45 sv-PPA, 28 lv-PPA, 13 nfv-PPA) and of 23 healthy controls was included in the study. The inclusion centers of the participants and their recruitment volume is summarized in the Supplementary Table 1.

# Cognitive/Language Assessment

The general cognitive assessment included the Mini Mental State Examination (30), the Mattis Dementia Rating Scale (31), and the Frontal Assessment Battery (32). The language assessment was based on the Boston Diagnostic Aphasia Evaluation (27) including an evaluation of the severity of aphasia, taking into account spontaneous speech and the description of the "cookies theft picture," a sentence repetition task, and a single-word comprehension task requiring pointing to pictures upon auditory word presentation. We also applied a picture naming test (DO80) (33), and a verbal fluency test comprising phonemic and category fluency (34). We assessed differences between the four groups using univariate ANOVAs and differences for each possible pair of groups using post-hoc analysis with Tukey's test. Significance levels were set at P < 0.05. Cognitive/language scores for the T1-PET cohort and the T1-DWI cohort, along with the statistical test results, are presented in Table 1. ANOVA showed significant differences for all scores except the MDRS. The three PPA groups did not differ regarding the severity of aphasia. Impairment for the different scores was consistent with the typical patterns expected for the three PPA variants.

# Structural MRI Analyses

Structural T1 MRI data were studied with surface-based cortical thickness analysis using the following procedure, based on

TABLE 1 | Demographic information and standard cognitive/language assessment of the T1-PET and the T1-DWI cohorts.

Demographics	Controls	sv-PPA	Iv-PPA	nfv-PPA	
T1-PET COHORT					
Number of subjects	22	41	26	12	
Gender (male/female)	11F/11M	21F/20M	11F/15M	7F/5M	
Handedness (right/left)	1L/21R	1L/40R	4L/22R	1L/11R	
Symptom duration (years)	/////	$2.63 \pm 1.72$	$2.58 \pm 1.69$	$2.50 \pm 1.89$	
Age (years)	$65.86 \pm 7.61$	$66.41 \pm 6.62$	$68.54 \pm 5.35$	$68.42 \pm 5.51$	
Years of education	$13.00 \pm 2.11$	$11.98 \pm 4.96$	$12.85 \pm 4.43$	$11.58 \pm 3.68$	
Cognitive/language assessment					Normal threshold
MMSE	$27.55 \pm 1.41$	$24.73 \pm 2.52^*$	$24.88 \pm 3.61$	$24.67 \pm 2.98$	≥27
FAB	$17.00 \pm 0.85$	$14.78 \pm 1.79$	$13.46 \pm 2.78^*$	$11.17 \pm 4.91^{*,SV}$	≥16
MDRS	$141.23 \pm 2.50$	$117.66 \pm 12.10$	$120.58 \pm 15.08$	$111.58 \pm 17.75$	≥137
LANGUAGE TESTS					
Severity of aphasia (BDAE)	$5.00 \pm 0.00$	$3.66 \pm 0.47^*$	$3.58 \pm 0.57^*$	$3.33 \pm 0.47^*$	> 4
Single-word comprehension (BDAE)	$71.68 \pm 0.55$	$61.37 \pm 7.89^{*,lv,nfv}$	$69.50 \pm 2.96$	$68.58 \pm 5.31$	≥68
Sentence repetition (BDAE)	$15.86 \pm 0.34$	$14.66 \pm 1.76$	$10.92 \pm 4.16^{*,SV}$	$14.25 \pm 1.69^*$	≥14
DO80-Global (Picture naming)	$79.68 \pm 0.55$	43.46 ± 19.89*,lv,nfv	$65.46 \pm 14.46$	$75.25 \pm 3.17$	≥75
DO80-Number of non-answers	$0.05 \pm 0.21$	17.80 ± 14.67*,nfv	$11.46 \pm 14.89$	$3.92 \pm 3.20$	////
DO80-Phonemic paraphasias	$0.00 \pm 0.00$	$0.22 \pm 0.61$	$0.96 \pm 1.53$	$4.67 \pm 1.97^*$	/////
DO80-Semantic paraphasias	$0.05 \pm 0.21$	11.22 ± 9.14*,lv,nfv	$2.42 \pm 1.96$	$0.42 \pm 0.49$	/////
Letter fluency ("P"/2 min)	$25.36 \pm 7.06$	11.44 ± 5.64*	13.27 ± 8.00*	$8.92 \pm 5.28^*$	≥15
Category fluency ("fruits"/2 min)	$21.55 \pm 5.09$	8.17 ± 4.67*	9.62 ± 5.21*	$9.67 \pm 5.39^*$	≥15
T1-DWI COHORT					
Number of subjects	18	32	19	6	
Gender (male/female)	11F/7M	14F/18M	9F/10M	3F/3M	
Handedness (right/left)	0L/18R	1L/31R	4L/15R	1L/5R	
Symptom duration (years)	////	$2.56 \pm 1.60$	$2.26 \pm 1.48$	$1.83 \pm 1.07$	
Age (years)	$64.67 \pm 6.18$	$66.91 \pm 6.82$	$68.53 \pm 6.53$	$70.50 \pm 5.62$	
Years of education	$13.06 \pm 2.15$	$12.62 \pm 5.15$	$14.42 \pm 4.18$	$12.67 \pm 2.43$	
Cognitive/language assessment					Normal threshold
MMSE	$27.56 \pm 1.34$	24.81 ± 2.58*	$25.21 \pm 2.89$	$25.67 \pm 3.09$	≥27
FAB	$17.06 \pm 0.85$	$14.66 \pm 1.93$	$13.58 \pm 2.62^*$	$13.00 \pm 3.65$	≥16
MDRS	$141.28 \pm 2.68$	$119.38 \pm 11.69$	$121.53 \pm 12.37$	$121.33 \pm 20.19$	≥137
LANGUAGE TESTS					
Severity of aphasia (BDAE)	$5.00 \pm 0.00$	$3.69 \pm 0.46^*$	$3.68 \pm 0.46^*$	$3.50 \pm 0.50^*$	≥4
Single-word comprehension (BDAE)	$71.67 \pm 0.58$	$61.28 \pm 7.88^{*,lv,nfv}$	$70.16 \pm 2.74$	$70.83 \pm 0.90$	≥68
Sentence repetition (BDAE)	$15.89 \pm 0.31$	$14.78 \pm 1.76$	$11.53 \pm 3.90^{*,sv}$	13.90 ± 1.38*	≥14
DO80-Global (Picture naming)	$79.61 \pm 0.59$	42.25 ± 19.14*,lv,nfv	65.74 ± 13.85	$76.00 \pm 3.61$	≥75
DO80-Number of non-answers	$0.06 \pm 0.23$	18.50 ± 14.30*,nfv	$11.47 \pm 14.36$	$3.17 \pm 3.62$	////
DO80-Phonemic paraphasias	$0.00 \pm 0.00$	$0.25 \pm 0.66$	$0.63 \pm 1.27$	5.17 ± 2.11*,sv	////
DO80-Semantic paraphasias	$0.06 \pm 0.23$	$12.12 \pm 9.90^{*,lv,nfv}$	$2.58 \pm 2.09$	$0.00 \pm 0.00$	////
Letter fluency ("P"/2 min)	$24.78 \pm 6.71$	11.62 ± 5.76*	12.32 ± 5.55*	11.17 ± 4.74*	≥15
Category fluency ("fruits"/2 min)	$20.78 \pm 4.96$	8.00 ± 5.07*	10.05 ± 5.85*	12.00 ± 6.43*	_ ≥15

Values are presented as means  $\pm$  standard deviations.

F, female; M, male; M, mal

FreeSurfer and SurfStat software. T1-weighted images were processed using t1-freesurfer-cross-sectional pipeline of the Clinica (http://www.clinica.run) platform. This pipeline is a wrapper of different tools of the FreeSurfer image analysis software (stable version 5.3; http://surfer.nmr.mgh.harvard.edu) (35). Briefly, the processing pipeline included non-uniformity and intensity correction, skull stripping, gray/white matter segmentation, reconstruction of the cortical surface, cortical thickness estimation, and spatial normalization onto the FreeSurfer surface template (FsAverage). After segmentation, all datasets were checked visually for segmentation errors (errors of GM/WM and GM/CSF boundaries).

Each patient group was compared to the group of healthy controls using surface-based analysis of cortical thickness using the statistics-surfstat command of Clinica. More precisely, a point-wise, vertex-to-vertex model based on the Matlab SurfStat toolbox (http://www.math.mcgill.ca/keith/surfstat/) was used to analyze cortical thickness. The data were smoothed using a Gaussian kernel with a full width at half maximum (FWHM) set to 20 mm. Statistical analysis was performed using general linear model with age and sex as covariates. Statistics were corrected for multiple comparisons using the random field theory for non-isotropic images (36) with family-wise error correction at the vertex level. A statistical threshold of P < 0.05 corrected for multiple comparisons was applied.

# **Diffusion MRI Analyses**

Diffusion MRI data were studied using region-of interest analysis of diffusion tensor imaging (DTI) metrics, using the following procedure that combines tools from FSL and ANTs software. Preprocessing of diffusion data was performed with Clinica. First, we aligned for each subject all raw DWI volumes to the average b0 image (DWI volume with no diffusion sensitization) with 6 degrees of freedom to correct for head motion, and the diffusion weighted directions were appropriately updated as recommended by Leemans and Jones (37). A registration with 12 degrees of freedom was used to correct for eddy current distortions. These registrations were done using the FSL flirt tool (www.fmrib.ox.ac.uk/fsl) . To correct for EPI-induced susceptibility artifacts, the fieldmap image was used as proposed by Jezzard and Balaban (38) with the FSL prelude/fugue tools. Finally, the DWIs were corrected for non-uniform intensity using ANTs N4 bias correction algorithm (39). A single multiplicative bias field from the averaged b0 image was estimated, as suggested by Jeurissen et al. (40).

A diffusion tensor model was fitted at each voxel to calculate Fractional Anisotropy (FA) and Mean Diffusivity (MD) maps. We then assessed the integrity of a set of anatomical white matter tracts defined in the *JHU* white-matter tractography atlas (41). This atlas contains 20 white matter tract labels that were identified probabilistically by averaging the results of deterministic tractography run on 28 subjects. Several thresholds of these probabilistic tracts are proposed (0, 25, 50%). After visual inspection, the 25% threshold was selected which was neither too noisy (compared to the 0% threshold) nor too selective (compared to the 50% threshold). For each subject, the FA map of the subject was registered onto the FA map of the *JHU* 

atlas template with the ANTs SyN algorithm (42). Then, the estimated non-linear deformation was applied to the MD maps so that both the FA and MD maps of each subject were put into correspondence with the atlas. The implementation of these different steps is available in the dwi-processing-dti pipeline of Clinica.

Differences in tract integrity (FA and MD measures in each tract) between each PPA variant and healthy controls were assessed using general linear model with age and sex as covariates. Statistics were corrected for multiple comparisons using the Bonferroni correction and a statistical threshold of P < 0.05 corrected for multiple comparisons was applied.

# **FDG-PET Analyses**

A voxel-based analysis of PET data from the three PPA variants and the healthy controls was performed using a pipeline developed by the CATI and SPM software. PET volumes were co-registered to their corresponding MRI volumes. MRI volumes were segmented into gray matter, white matter, and cerebrospinal fluid probability maps using SPM12 (http://www. fil.ion.ucl.ac.uk/spm). We then applied a partial volume effect correction algorithm that performs a region-based voxel-wise (RBV) correction of the entire image (43), using the anatomical parcellation of MRI scans and an accurate measure of the point spread function of the PET scanners. MRI volumes were spatially normalized to MNI space. PET co-registered images were spatially normalized applying the transformation parameters of MRI normalization. The PET images in the MNI space were then intensity normalized according to a reference region to obtain a standardized uptake value ratio (SUVR) map. The reference region was the pons, which is a known region to be preserved in Alzheimer's Disease and shown to adequately reflect interindividual variability (44). In particular, we used the pons region obtained after erosion from Pickatlas (http://fmri.wfubmc.edu/ software/pickatlas).

Finally, we performed a voxel-based analysis with SPM12. The normalized data were smoothed with an isotropic Gaussian kernel of 8 mm. Statistical analysis was performed using general linear model with age and sex as covariates. An explicit FDG-PET mask was created (45) by merging the different regions of the AAL2 atlas (46). Statistics were corrected for multiple comparisons with family-wise error (FWE) correction at the peak level. A statistical threshold of P < 0.05 FWE corrected was applied and significant clusters containing more than 100 voxels were taken into consideration.

#### **RESULTS**

#### Structural Alterations of the Cortex

Results from group comparisons for cortical thickness with vertex-level correction are illustrated in **Figure 1** (red/yellow colormap). Sv-PPA showed reduction of cortical thickness in the anterior temporal lobes predominating in the left hemisphere. Cortical thickness alterations extended toward left posterior temporal regions. Lv-PPA demonstrated small clusters of thickness reduction in the left middle posterior temporal gyrus and the left anterior temporal cortex. In nfv-PPA cortical

thinning was located in the left premotor cortex, the left supplementary motor area and the left primary motor area.

We also assessed a cluster-level correction which is known to be less conservative than vertex-level correction. A statistical threshold of P < 0.001 was first applied and a threshold of P < 0.05 corrected for multiple comparisons was then applied at the cluster level. The results are displayed in **Figure 1** (blue colormap). With cluster-level correction, cortical thickness reductions were more widespread in the three PPA variants: lv-PPA showed two clusters including the left temporal-parietal junction and the left anterior temporal cortex, sv-PPA exhibited clusters including large regions of the temporal lobes and some small portions the inferior frontal gyrus, nfv-PPA showed clusters including frontal regions and some portions of the temporal and parietal lobes.

## **Metabolic Alterations of the Cortex**

Results from group comparisons for FDG-PET metabolism are illustrated in Figure 2. Sv-PPA patients showed bilateral left-predominant hypometabolism in the anterior temporal cortices, extending to the left cingulate and toward middle/posterior temporal regions. Lv-PPA patients showed alterations in the left temporal-parietal junction and left inferior, middle, and superior temporal regions extending toward anterior temporal cortices. Nfv-PPA patients demonstrated hypometabolism in regions of the left inferior frontal gyrus (including the pars opercularis/triangularis of Broca's area [Brodmann area 44/45]), of the middle frontal gyrus and the supplementary motor area.

Results with less severe cluster-level corrections are shown in the **Supplementary Figure 1**.

# **Microstructural Tract Alterations**

Results from group comparisons for microstructural white matter tract alterations are illustrated in Figure 3, and p-values for MD and FA abnormalities are presented in Table 2. Sv-PPA showed bilateral alterations in tracts making connections with the anterior temporal cortex: the left and right inferior longitudinal fasciculus (ILF) for MD, and the left and right uncinate fasciculus (UF) for FA and MD. We also found alterations in tracts connecting or passing close to posterior temporal regions: the left superior longitudinal fasciculus (SLF) for FA and the left inferior frontal-occipital fasciculus (IFOF) for FA. In addition, the right anterior thalamic radiations (ATR) were altered for FA measures. Lv-PPA patients had alterations of the left SLF for MD and FA, the left IFOF for FA and MD, and the left ILF for MD. In addition, the forceps major was altered for FA, and the ATR were bilaterally altered for MD measures. Nfv-PPA patients demonstrated alterations for MD of the left UF, the left ATR and the temporal part of the right SLF.

# **Alterations Across Imaging Modalities**

We then aimed at visually comparing the spatial extent of alterations found in the three imaging modalities. To that purpose, we superimposed the areas of significant alterations for the three modalities on the single-subject MNI template (also known as Colin27 template). Mapping of FDG-PET and DWI

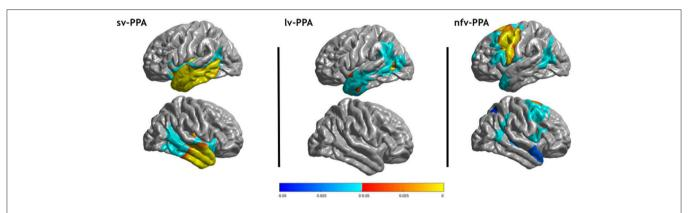

**FIGURE 1** Areas of significantly reduced cortical thickness in sv-PPA, Iv-PPA and nfv-PPA, compared to healthy controls. Corrected *p*-values at the vertex-level and the cluster-level are displayed with red/yellow and blue colors, respectively.

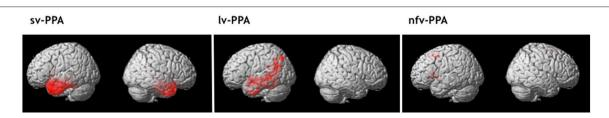

**FIGURE 2** | Areas of significant hypometabolism in sv-PPA, Iv-PPA and nfv-PPA, compared to healthy controls. The maps display *p*-values, corrected for multiple comparisons using peak-level FWE correction (*P* < 0.05).

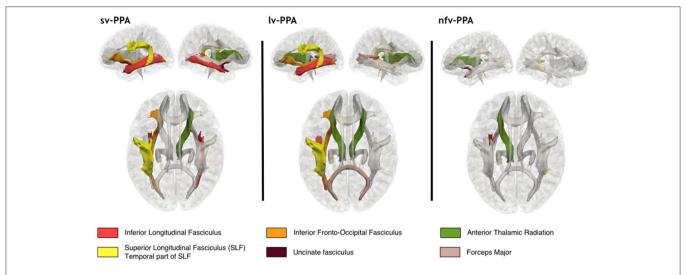

FIGURE 3 | Alterations of white matter tracts in sv-PPA, lv-PPA, and nfv-PPA, compared to healthy controls. Colored tracts are altered for FA and/or MD measures at Bonferroni corrected p-values < 0.05.

tracts was straightforward since results are in the MNI space. To map cortical thickness alterations, the areas were transported from the FsAverage template to the single-subject MNI. To this end, we combined different tools from FreeSurfer to transport vertices of cortical alterations (mri\_label2label command) and to generate the corresponding volume (mri\_label2label and mri\_aparc2aseg commands). One should note that some authors have compared imaging modalities through the comparison of corresponding Z-scores (47) or using Cohen's kappa scores (6), but such procedures rely on the computation of single-subject voxel-based statistics which have been shown to result in high false positive rates (25). We therefore used only group-level statistics with well-established and robust procedures.

The obtained visualization for sv-PPA is illustrated in **Figure 4A**. Alterations are highly coherent for the three modalities. The spatial extent of cortical thickness and metabolic alterations was similar: the anterior temporal lobes with left predominance extending toward middle/posterior temporal regions. Furthermore, FA/MD alterations involved tracts projecting to the hypometabolic and atrophic cortical areas: the ILF and UF projecting to the anterior temporal lobe, the SLF projecting to the posterior temporal cortex, and the IFOF passing close to posterior temporal regions. The right ATR were altered without corresponding areas of atrophy or hypometabolism.

Visualization for the lv-PPA group is presented in Figure 4B. PET alterations were more extensive than cortical thickness reductions when using the peak-level correction for both modalities (extensive cortical thickness alterations were only visible at the cluster-level). In particular, hypometabolism of the left temporal-parietal junction extended toward the left anterior temporal lobe. PET and tract measures displayed coherent alterations, i.e., hypometabolism in the left temporal-parietal junction and alterations of the SLF projecting to posterior temporal regions, and of the IFOF and ILF bordering this region. Finally, the forceps major, the left and right ATR were altered without corresponding to areas of hypometabolism.

Visualization for the nfv-PPA group is displayed in **Figure 4C**. Cortical thickness and PET alterations were both located in the left frontal cortex but they showed little overlap. Overlap was found in small regions of the primary motor cortex, the premotor cortex, and the supplementary motor area. Alterations of the primary motor and premotor cortex were more extensive on cortical thickness than on metabolic data. On the other hand, cortical alterations of Broca's area were found only on PET. Coherent abnormalities of tract parameters were found in the left UF connecting Broca's area with the anterior temporal cortex. Furthermore, alterations were found in the temporal part of the right SLF which does not connect with atrophic or hypometabolic areas.

## **Alterations Across PPA Variants**

In order to appreciate similarities and differences between the three PPA variants, their corresponding multimodal visualizations were displayed side-by-side (Figure 5). Sv-PPA and lv-PPA patients shared several alterations. Even though PET alterations have different epicenters (the left anterior temporal lobe for sv-PPA and the left temporal-parietal junction for lv-PPA), hypometabolism in lv-PPA extended toward the anterior temporal lobe, and hypometabolism/atrophy in sv-PPA extended to middle/posterior temporal cortices. Moreover, they shared common tract alterations with respect to the SLF, IFOF, and ILF. Sv-PPA and nfv-PPA patients shared no brain alterations except damage to the left UF. Finally, there were no common brain alterations in lv-PPA and nfv-PPA patients.

## DISCUSSION

This multimodal imaging study combined structural MRI, diffusion MRI and FDG-PET in a large cohort of the three early-stage main variants of PPA to identify cortical and sub-cortical brain alterations, and to confront them across imaging modalities and PPA variants. Rigorous statistical procedures allowed

TABLE 2 | Alterations of white matter tracts for each DTI metric (FA and MD) in sv-PPA, Iv-PPA and nfv-PPA compared to healthy controls.

Tracts	нс	sv-PPA	Iv-PPA	nfv-PPA
RESULTS FOR	FA			
L-ILF	0.372	0.348 (p = 1, T = -1.53)	0.358 (p = 1, T = -1.00)	0.357 (p = 1, T = -0.62)
R-ILF	0.402	0.384 (p = 1, T = -1.16)	0.392 (p = 1, T = -0.43)	0.396 (p = 1, T = -0.14)
L-SLF	0.377	0.340 ( $p = 0.0085$ , T = -3.81)	0.338 (p = 0.0225, T = -3.59)	0.343 (p = 0.81, T = -2.21)
R-SLF	0.405	0.371 (p = 0.19, T = -2.72)	0.370 (p = 0.143, T = -2.89)	0.376 (p = 1, T = -1.72)
L-TP-SLF	0.470	0.424 (p = 0.12, T = -2.89)	0.398 (p = 0.0273, T = -3.52)	0.455 (p = 1, T = -0.28)
R-TP-SLF	0.478	0.438 (p = 0.51, T = -2.32)	0.463 (p = 1, T = 0.19)	0.492 (p = 1, T = 1.93)
L-UF	0.363	$0.283 \ (p = 8.96e - 05, T = -5.20)$	0.325 (p = 0.36, T = -2.51)	$0.321 \ (p = 0.92, T = -2.15)$
R-UF	0.391	0.318 (p = 0.0060, T = -3.92)	0.376 (p = 1, T = -0.78)	0.354 (p = 1, T = -1.74)
L-IFOF	0.435	0.384 (p = 0.0182, T = -3.56)	0.392 (p = 0.0103, T = -3.87)	0.424 (p = 1, T = -0.50)
R-IFOF	0.437	0.401 (p = 0.075, T = -3.07)	0.407 (p = 0.302, T = -2.58)	0.424 (p = 1, T = -0.59)
L-ATR	0.375	0.340 (p = 0.35, T = -2.47)	0.344 (p = 0.0955, T = -3.05)	0.353 (p = 1, T = -1.26)
R-ATR	0.356	0.325 (p = 0.0147, T = -3.63)	0.325 (p = 0.156, T = -2.85)	0.316 (p = 0.94, T = -2.14)
FM	0.529	0.510 (p = 1, T = -0.91)	$0.470 \ (p = 0.0244, T = -3.56)$	0.478 (p = 1, T = -1.66)
Fm	0.374	0.338 (p = 0.23, T = -2.65)	0.347 (p = 1, T = -2.04)	0.345 (p = 1, T = -1.33)
L-CST	0.535	0.5192 (p = 1, T = -1.23)	0.523 (p = 1, T = -1.45)	0.524 (p = 1, T = -0.56)
R-CST	0.548	0.5305 (p = 1, T = -1.62)	0.524 (p = 0.30, T = -2.57)	0.495 (p = 1, T = -2.09)
L-CCG	0.422	0.364 (p = 0.14, T = -2.81)	0.354 (p = 0.87, T = -2.12)	0.343 (p = 1, T = -1.15)
R-CCG	0.360	0.323 (p = 0.93, T = -2.06)	0.326 (p = 1, T = -1.11)	0.343 (p = 1, T = 0.17)
L-CH	0.358	0.338 (p = 0.14, T = -0.43)	0.323 (p = 0.16, T = -2.84)	0.322 (p = 1, T = -1.17)
R-CH	0.370	0.323 (p = 0.054, T = -3.18)	0.327 (p = 0.33, T = -2.54)	0.316 (p = 1, T = -1.64)
<b>RESULTS FOR</b>	MD			
L-ILF	1.03	1.26 ( $p = 0.0018$ , T = 4.30)	1.15 ( $p = 0.0012$ , T = 4.61)	1.16 ( $p = 0.34$ , T = 2.62)
R-ILF	1.02	1.21 ( $p = 0.0183$ , T = 3.56)	1.08 (p = 1, T = 2.02)	1.09 (p = 1, T = 1.62)
L-SLF	1.04	1.09 (p = 1, T = 1.11)	1.11 ( $p = 0.0208$ , T = 3.61)	1.16 (p = 0.14, T = 3.02)
R-SLF	1.00	1.01 ( $p = 1, T = -0.32$ )	1.05 ( $p = 0.075$ , T = 3.14)	1.13 ( $p = 0.68$ , T = 2.30)
L-TP-SLF	1.06	1.10 (p = 1, T = 1.56)	1.13 ( $p = 0.81$ , $T = 2.15$ )	1.17 (p = 1, T = 2.07)
R-TP-SLF	1.05	1.09 (p = 1, T = 1.69)	1.09 (p = 0.012, T = 2.95)	1.14 ( $p = 0.0259$ , T = 3.76
L-UF	1.09	1.54 ( $p = 6.08e - 06$ , T = 5.98)	1.23 ( $p = 0.33$ , $T = 2.54$ )	1.30 ( $p = 0.0067$ , $T = 4.34$
R-UF	1.08	1.41 ( $\rho = 0.022$ , T = 3.49)	1.15 (p = 1, T = 1.58)	1.22 (p = 0.45, T = 2.49)
L-IFOF	1.13	1.19 (p = 1, T = 1.41)	1.21 ( $p = 0.0236$ , T = 3.57)	1.21 ( $p = 0.82$ , T = 2.20)
R-IFOF	1.08	1.15 (p = 0.71, T = 2.19)	1.14 (p = 0.705, T = 2.22)	1.14 (p = 1, T = 1.87)
L-ATR	1.02	1.20 (p = 0.78, T = 2.14)	1.20 ( $p = 0.0043$ , T = 4.17)	1.32 ( $p = 0.0143$ , T = 4.01
R-ATR	1.04	1.23 (p = 0.26, T = 2.60)	1.21 ( $p = 0.0183$ , T = 3.66)	1.33 ( $p = 0.25$ , T = 2.76)
FM	1.29	1.33 ( $p = 1, T = 0.65$ )	1.42 (p = 0.07, T = 3.16)	1.39 (p = 1, T = 1.28)
Fm	1.08	1.08 (p = 1, T = -0.45)	1.16 (p = 0.409, T = 2.46)	1.21 ( $p = 0.26$ , $T = 2.74$ )
L-CST	1.16	1.23 ( $p = 1, T = 0.58$ )	1.22 (p = 0.507, T = 2.36)	1.01 ( $p = 1, T = 1.26$ )
R-CST	1.16	1.15 ( $p = 1$ , $T = -0.34$ )	1.19 (p = 1, T = 1.19)	2.41 (p = 1, T = 1.35)
L-CCG	1.06	1.06 ( $p = 1$ , $T = -0.12$ )	1.09 (p = 1, T = 1.66)	1.12 (p = 1, T = 2.06)
R-CCG	0.975	0.990 (p = 1, T = -0.03)	1.02 (p = 0.319, T = 2.56)	1.05 (p = 1, T = 1.83)
L-CH	1.03	1.21 ( $p = 1, T = 1.81$ )	1.17 (p = 0.064, T = 3.20)	1.23 (p = 0.077, T = 3.29)
R-CH	1.04	1.17 ( $p = 0.82$ , T = 2.12)	1.07 (p = 1, T = 0.52)	1.14 (p = 1, 1, T = 1.77)

Mean DTI metric, Bonferroni corrected p-values and T values are displayed. Mean diffusivity values are measured in mm2/s x 10–3.

L, left; R, right; ILF, Inferior Longitudinal Fasciculus; SLF, Superior Longitudinal Fasciculus; TP-SLF, Temporal Part of the SLF; UF, Uncinate Fasciculus; IFOF, Inferior Fronto-Occipital Fasciculus; ATR, anterior thalamic radiations; CST, Corticospinal Tract; CCG, Cingulum (Cingulate Gyrus); CH, Cingulum (Hippocampus); FM, Forceps Major; Fm, Forceps minor. Significant p-values are indicated in bold.

for a robust demonstration of commonalities and differences between cortical thickness, metabolic and microstructural tract alterations, and of cerebral damage between PPA variants.

Brain damage predominated in the left hemisphere across imaging modalities and PPA variants. In sv-PPA, alterations were highly coherent for the three imaging modalities showing cortical thinning and hypometabolism in anterior temporal cortices, with left hemisphere predominance, extending toward more posterior left temporal regions, and affecting tracts projecting

to the anterior temporal lobes: the ILF and UF (48), and tracts projecting to or passing nearby the posterior temporal cortex: the SLF and the IFOF (48). In lv-PPA, metabolic PET alterations were more extensive than cortical thickness reductions affecting mainly the left temporal-parietal junction and extending toward more anterior left temporal cortices. PET and tract data displayed coherent alterations given the damage to the left SLF, left IFOF and left ILF. In nfv-PPA, both cortical thickness and metabolic PET findings demonstrated alterations in left frontal cortices

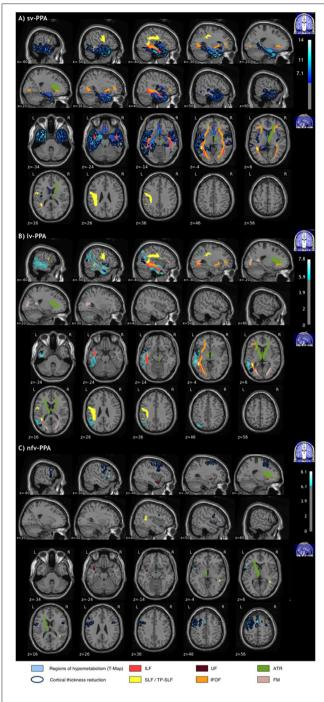

**FIGURE 4** Alterations across the three imaging modalities (T1-cortical thickness, FDG-PET, DWI-tracts) in **(A)** sv-PPA **(B)** Iv-PPA **(C)** nfv-PPA patients, compared to healthy controls. Significantly altered areas correspond to a corrected *p*-value of 0.05 for all modalities. The correction for multiple comparisons used FWE at vertex-level for T1, FWE at peak-level for PET, and Bonferroni for DWI.

which were more extensive for cortical thickness reduction. Thickness reduction affected mainly the premotor cortex and motor areas whereas metabolic alterations were primarily found in Broca's area, in addition to motor and premotor regions.

Tract alterations were coherent with PET findings as reflected by damage to the left UF which connects Broca's area with the anterior temporal cortex (48, 49). Finally, some additional tracts were altered without corresponding to areas of hypometabolism or atrophy in each PPA variant (ATR, forceps major).

Regarding the analysis across PPA variants, our findings demonstrate that sv-PPA and lv-PPA patients share numerous cortical and tract alterations but they differ by distinct epicenters of cortical damage which is located in left anterior temporal regions in sv-PPA and in posterior temporal and posterior-inferior parietal regions in lv-PPA. Furthermore, damage to the UF is specific to sv-PPA. In contrast, brain damage in nfv-PPA is substantially distinct from sv-PPA and lv-PPA, with the exception of damage to the left UF which is altered in both nfv-PPA and sv-PPA.

Our results are consistent with numerous findings of the literature but they crucially validate, enrich and extend them by providing a comprehensive picture of brain damage applying three-modal imaging with rigorous statistics to a large cohort of the three PPA main variants assessed in early disease stages. In sv-PPA, structural and metabolic alterations of the anterior temporal cortex, implementing semantics (50), is in line with most previous studies [e.g., (2, 3, 6)]. However, the extension of cortical damage toward the left anterior cingulate has not been reported. The involvement of middle/posterior temporal cortices, implementing lexical representations (51-53) has only been reported in smaller scale studies involving more advanced patients (2, 17). On the other hand, we did not find alterations of the orbitofrontal cortex which have been reported by Mesulam et al. (17). Furthermore, findings regarding tract alterations in sv-PPA are inconsistent across the literature which primarily highlighted damage to the ILF and the UF which project to anterior temporal cortices (2, 16, 54) whereas some investigations reported alterations of the SLF and the IFOF which run in the posterior temporal lobe (7, 9). Our large-cohort and statistically stringent approach clarifies this situation by showing damage to all four tracts, i.e., tracts connecting with anterior temporal cortices on the one side, and tracts connecting or passing nearby altered posterior temporal cortices, on the other side.

In lv-PPA, our findings are in line with numerous studies showing cortical damage to the temporal-parietal junction [e.g., (3, 10)]. However, early-stage extension to more anterior temporal cortices has not been evidenced in large-scale PPA studies but only in investigations which did not correct PET data for atrophy (13, 55) or which explored more advanced stages of lv-PPA (14, 15, 55). On the other hand, several studies found atrophy or hypometabolism extending to frontal regions and/or the right hemisphere (10, 13-16, 56). However, lv-PPA patients had longer disease duration in these studies. Besides, our findings in lv-PPA also show that metabolic alterations are more extensive than structural alterations, which is in line with clinical experience and with the results of one investigation conducted by Whitwell et al. (13). In addition, our findings show that tract alterations are not limited to the SLF and the ILF [e.g., (7)] but that they also involve the left IFOF. This finding is coherent with the fact that the IFOF runs nearby posterior temporal cortices and the temporal-parietal junction (48). The only study

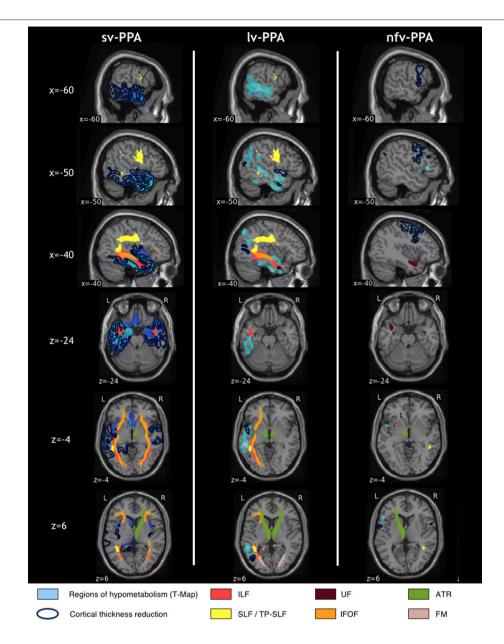

**FIGURE 5** | Side-by-side visualization of multimodal alterations in sv-PPA, Iv-PPA and nfv-PPA, compared to healthy controls. Significantly altered areas correspond to a corrected *p*-value of 0.05 for all modalities. The correction for multiple comparisons used FWE at the vertex-level for T1, FWE at peak-level for PET and Bonferroni for DWI.

which has suggested alterations of the IFOF (16) was not based on the current diagnostic criteria of lv-PPA (1) given that it started before the publication of them. Furthermore, the patient population had a longer symptom duration than those of our study, and displayed diffuse cortical damage.

In nfv-PPA the thinning of left motor and premotor cortices is consistent with previous studies (17, 57). However, our results show that metabolic PET is required in early stages of the disease to reliably demonstrate damage to Broca's area which crucially contributes to syntactic processing [e.g., (58)] and phonological encoding [e.g., (59)], specifically altered in nfv-PPA. This differential sensitivity of cortical thickness and metabolic

PET assessments has not been reliably demonstrated in previous studies given that the two investigations using PET and MRI either included small patient samples (6) or did not directly compare PET and cortical thickness data in early stages of nfv-PPA (20). In previous studies, alterations of Broca's area were observed using structural MRI (4, 17, 20, 60) but alterations in temporal or parietal regions were also detected. Only Spinelli et al. (12) found atrophy in Broca's area together with motor and premotor cortices which may indicate that atrophy of Broca's area appears after that of motor and premotor cortices. Regarding tract alterations in early stage nfv-PPA, we only found alterations in the UF while alterations of the SLF were reported in a previous

study (7). This discrepancy might be explained by the very small number of nfv-PPA patients explored with DWI in our study or by different disease stages.

Regarding alterations across PPA variants, our findings indicate that sv-PPA and lv-PPA affect similar brain structures whereas nfv-PPA demonstrates a substantially distinct anatomical pattern. Thus, brain language networks appear to have differential vulnerability to degenerative processes as a function of the initial cortical lesion site. Networks in frontal regions dedicated to combinatorial operations of syntax and phonological assembly (49, 58, 59) are primarily affected by nfv-PPA whereas language networks in temporal regions dedicated to stored lexical and semantic information (50-53, 59, 61) are affected by both ly-PPA and sy-PPA. Hence, the classification of lv-PPA vs. sv-PPA can be difficult and lead to a non-negligible number of so-called "mixed" or "unclassifiable" PPA cases (62, 63). To address this issue and differentiate ly-PPA from sy-PPA peak alterations of cortical thinning and/or hypometabolism as well as the intensity of lexical vs. semantic impairment should be carefully evaluated.

It should noted that anterior temporal anatomical/metabolic damage extension in lv-PPA and posterior temporal damage extension in sv-PPA might be interpreted as a clinical-imaging discrepancy. However, it has been shown that even early stage lv-PPA patients have subtle semantic disorders when tested with psycholinguistic paradigms (64), which is coherent with our imaging findings revealing the involvement of anterior portions of the temporal lobe contributing to semantics. Likewise, sv-PPA patients have, in addition to semantic breakdown, lexical disorders as revealed by psycholinguistic testing (64, 65), which is coherent with our imaging findings revealing the involvement of posterior portions of the temporal lobe implementing the mental lexicon.

Our study was devoted to group comparisons and not individual classification of patients. Nevertheless, our results may still bring interesting information on the respective usefulness of MRI and FDG-PET in the diagnosis of PPA variants. Our findings suggest different conclusions according to each PPA variant. In the sv-PPA variant, the ability of both modalities to detect alterations seems comparable which is supported by previous studies (2). In lv-PPA, PET imaging is overall more sensitive than structural MRI to detect alterations, a conclusion supported also by other studies (13, 15). In nfv-PPA, both modalities allowed to detect alterations but pointed to different anatomical areas, alterations of Broca's area being only detected with PET. Overall, our findings support those of Matias-Guiu et al. (66) reporting higher diagnostic accuracy for lv-PPA and nfv-PPA using FDG-PET imaging when compared to results of Sajjadi et al. (67) using structural MRI.

The main limitation of our study is the smaller sample size for the nfv-PPA variant (12 patients for T1-PET and 6 patients in the DWI cohort). This has led to reduced statistical power to detect alterations in this patient group. It is thus likely that additional alterations exist in nfv-PPA. This is particularly true for white matter alterations such as, for instance, tracts connecting frontal areas of atrophy. The unbalanced sample size between PPA variants may have led to detect only effects of large size in the

nfv-PPA group while effects of smaller size could be detected for sv-PPA and lv-PPA. This should lead us to interpret with caution the very limited overlap that we observed between nfv-PPA and the other two variants.

The full-blown and statistically robust picture of brain alterations in early-stage PPA variants revealed by our findings enriches knowledge in the PPA field and potentially provides clues for future therapeutic strategies. The identification of the different cortical and sub-cortical structures specifically altered in PPA might open an avenue for trans-cranial brain stimulation approaches, such as Transcranial Magnetic Stimulation (TMS) or transcranial Direct Current Stimulation (tDCS), which interact with cortical regions and related language networks. In this vein, our detailed findings could indicate the appropriate entry into the damaged language system and thus provide valuable cortical target sites for TMS or tDCS trials in the different variants of PPA.

# **CAPP STUDY GROUP**

Marc-Etienne Meyer, MD, Ph.D., Department of Nuclear Medicine, Amiens University Hospital, coordination of PET imaging; Pascal Bailly, Department of Nuclear Medicine, Amiens University Hospital, coordination of PET imaging; Hervé Deramond, MD, Ph.D., Department of Neuroradiology Amiens University Hospital, coordination of MRI imaging; Jean-Marc Constans, MD, Ph.D., Department of Neuroradiology Amiens University Hospital, coordination of MRI imaging; Candice Picard, MD, Department of Neurology Amiens University Hospital, participant recruitment; Martine Roussel, Ph.D., Department of Neurology Amiens University Hospital, participant recruitment; Charlotte Bigand, speech therapist, Department of Neurology Amiens University Hospital, cognitive testing; Pierre Vera, MD, Ph.D., Department of Nuclear Medicine, Henri Becquerel Cancer Center and Rouen University Hospital, coordination of PET imaging; Mathieu Chastan, MD, Department of Nuclear Medicine, Henri Becquerel Cancer Center and Rouen University Hospital, coordination of PET imaging; Emmanuel Gérardin, MD, Ph.D., Department of Neuroradiology Rouen University Hospital, coordination of MRI imaging; Carine Amossé, speech therapist, Department of Neurology Rouen University Hospital, cognitive testing; Sandrine Bioux, neuropsychologist, Department of Neurology Rouen University Hospital, cognitive testing; Léopoldine Deheinzelin, neuropsychologist, Department of Neurology Rouen University Hospital, cognitive testing; Evangéline Bliaux, neuropsychologist, Department of Neurology Rouen University Hospital, cognitive testing; Carole Girard, neuropsychologist, Department of Neurology Rouen University Hospital, cognitive testing; Dorothée Pouliquen, neuropsychologist, Department of Neurology Rouen University Hospital, cognitive testing; Pierre Payoux, MD, Ph.D., Department of Nuclear Medicine Toulouse University Hospital, coordination of PET imaging; Pierre Celsis, MD, Ph.D., Department of Neuroradiology Toulouse University Hospital, coordination of MRI imaging; Catherine Bezy, speech therapist, Department of Neurology Toulouse University Hospital, cognitive testing; Bérengère

Pages, MSc, neuropsychologist, Department of Neurology Toulouse University Hospital, cognitive testing; Céline Gallazzini Crépin, MD, Department of Nuclear Medicine Grenoble University Hospital, coordination of PET imaging; Alexandre Krainik, MD, Ph.D., Department of Neuroradiology Grenoble University Hospital, coordination of MRI imaging; Stéphanie Maurice, speech therapist, Department of Neurology Grenoble University Hospital, cognitive testing; Marie-Pierre Brutti-Mairesse, speech therapist, Department of Neurology Grenoble University Hospital, cognitive testing; Annik Charnallet, neuropsychologist, Ph.D., Department of Neurology Grenoble University Hospital, cognitive testing; Sabrina Iannuzzi, neuropsychologist, Department of Neurology Grenoble University Hospital, cognitive testing; Alexandra Juphard, neuropsychologist, Ph.D., Department of Neurology Grenoble University Hospital, cognitive testing; Delphine Lassus-Sangosse, neuropsychologist, Ph.D., Department of Neurology Grenoble University Hospital, cognitive testing; Jacques Monteil, MD, Ph.D., Department of Nuclear Medicine Limoges University Hospital, coordination of PET imaging; Marie Paule Boncoeur, MD, Department of Neuroradiology Limoges University Hospital, coordination of MRI imaging; Leslie Cartz Piver, MD, Department of Neurology, Limoges University Hospital, participant recruitment; Marianne Chouly, neuropsychologist, Department of Neurology Limoges University Hospital, cognitive testing; Marie Nicol, research assistant, Department of Neurology Limoges University Hospital, participant recruitment; Alicia Sanchez, MD, Department of Nuclear Medicine Saint Etienne University Hospital, coordination of PET imaging; Fabrice-Guy Barral, MD, Ph.D., Department of Neuroradiology Saint Etienne University Hospital, coordination of MRI imaging; Olivier Couturier, MD, Ph.D., Department of Nuclear Medicine Angers University Hospital, coordination of PET imaging; Anne Pasco-Papon, MD, Ph.D., Department of Neuroradiology Angers University Hospital, coordination of MRI imaging; Valérie Chauviré, MD, Department of Neurology Angers University Hospital, participant recruitment; David Delafuys, speech therapist, Department of Neurology Angers University Hospital, cognitive testing; Didier Le Gall, neuropsychologist, Ph.D., Department of Neurology Angers University Hospital, cognitive testing; Delphine Boussard, neuropsychologist, Department of Neurology Angers University Hospital, cognitive testing; Nathalie Chanson, neuropsychologist, Department of Neurology Angers University Hospital, cognitive testing; Claude Hossein-Foucher, MD, Department of Nuclear Medicine Lille University Hospital, coordination of PET imaging; Christine Delmaire, MD, Ph.D., Department of Neuroradiology Lille University Hospital, coordination of MRI imaging; Vincent Deramecourt, MD, Ph.D., Department of Neurology Lille University Hospital, participant recruitment; Stéphanie Bombois, MD, Ph.D., Department of Neurology Lille University Hospital, participant recruitment; Yaohua Chen, MD, Department of Neurology Lille University Hospital, participant recruitment; Melanie Leroy, research assistant, Department of Neurology Lille University Hospital, participant recruitment; Nathalie Bout, speech therapist, Department of Neurology Lille University Hospital, cognitive testing; Justine Boutantin, neuropsychologist, Department of Neurology Lille University Hospital, cognitive testing; Florence Lejeune, MD, Ph.D., Department of Nuclear Medicine Rennes University Hospital, coordination of PET imaging; Jean Christophe Ferré, MD, Ph.D., Department of Neuroradiology Rennes University Hospital, coordination of MRI imaging; Catherine Merck, neuropsychologist, Department of Neurology Rennes University Hospital, cognitive testing; Amandine Pallardy, MD, Department of Nuclear Medicine Nantes University Hospital, coordination of PET imaging; François-Xavier Bertrand, MD, Ph.D., Department of Neuroradiology Nantes University Hospital, coordination of MRI imaging; Claire Boutoleau Bretonniére, MD, Ph.D., Department of Neurology Nantes University Hospital, participant recruitment; Delphine De Verbizier Lonjon, MD, Department of Nuclear Medicine Montpellier University Hospital, Gui de Chauliac, coordination of PET imaging; Alain Bonafé, MD, Ph.D., Department of Neuroradiology Montpellier University Hospital, coordination of MRI imaging; Nicolas Manjot de Champfleur, MD, Ph.D., Department of Neuroradiology Montpellier University Hospital, coordination of MRI imaging; Emmanuelle Le Bars, Ph.D., Department of Neuroradiology Montpellier University Hospital, coordination of MRI imaging; Caroline Grasselli, MD, Department of Neurology Montpellier University Hospital, participant recruitment; Audrey Gabelle, MD, Ph.D., Department of Neurology Montpellier University Hospital, participant recruitment; Sylvie Moritz, Ph.D., neuropsychologist, Department of Neurology Montpellier University Hospital, cognitive testing; Inna Digay-Cochet, MD, Centre de Lutte contre le Cancer Georges François Leclerc, Dijon, coordination of PET imaging; Laurent Vervueren, MD, Angers University Hospital, coordination of PET imaging; Marie-Odile Habert, MD, Ph.D., Department of Nuclear Medicine, Pitié Salpêtrière Hospital Paris, coordination of PET imaging; Aurélie Kas, MD, Ph.D., Department of Nuclear Medicine, Pitié Salpêtrière Hospital Paris, coordination of PET imaging; Stéphane Léhéricy, MD, Ph.D., CENIR-ICM, coordination of MRI imaging; Bruno Dubois, MD, Ph.D., Department of Neurology Pitié Salpêtrière Hospital Paris, participant recruitment; Richard Levy, MD, Ph.D., Department of Neurology Pitié Salpêtrière Hospital Paris, participant recruitment; Agnès Michon, MD, Department of Neurology Pitié Salpêtrière Hospital Paris, participant recruitment; Isabelle Leber, MD, Ph.D., Department of Neurology Pitié Salpêtrière Hospital Paris, participant recruitment; Sophie Ferrieux, speech therapist, Department of Neurology Pitié Salpêtrière Hospital Paris, cognitive testing; Marie Nogues, speech therapist, Department of Neurology Pitié Salpêtrière Hospital Paris, cognitive testing; Céline Arbizu, speech therapist, Department of Neurology Pitié Salpêtrière Hospital Paris, cognitive testing; Richard Gnassounou, neuropsychologist, Department of Neurology Pitié Salpêtrière Hospital Paris, cognitive testing; Dalila Samri, neuropsychologist, Department of Neurology Pitié Salpêtrière Hospital Paris, cognitive testing; Tiffany Landuré, neuropsychologist, Department of Neurology Pitié Salpêtrière Hospital Paris, cognitive testing; Marie Chupin, engineer,

Ph.D., CATI neuroimaging platform, ICM and Neurospin, Image acquisition and quality control; Sonia Djobeir, clinical research associate, CATI neuroimaging platform, ICM and Neurospin, Image acquisition and quality control; Valérie Causse-Lemercier, Department of Nuclear Medicine, Pitié Salpêtrière Hospital Paris, radiopharmacy; Emmanuel Itti, MD, Ph.D., Department of Nuclear Medicine, Paris Est Creteil University Hospital Henri Mondor; Olivier Colliot, Ph.D., ARAMIS team, ICM, Paris, coordination of MR imaging and image analysis; Anne Bertrand, MD, Ph.D., ARAMIS team, ICM, Paris, image analysis; Alexandre Routier, MSc, ARAMIS and FrontLab team, ICM, image analysis and data management; Justine Mertz, MSc, FrontLab team, ICM, data management; Martina Sundqvist, MSc, ARAMIS and FrontLab team, ICM, data management and image analysis; Marc Teichmann, MD, Ph.D., Department of Neurology Pitié Salpêtrière Hospital Paris.

# **AUTHOR CONTRIBUTIONS**

AR has full access to all the data of the study and takes responsibility for the integrity of the data and the accuracy of the data analyses. MT, OC, M-OH, and AR: Study concepts and study design. All authors: Acquisition, analysis or interpretation of data interpretation, manuscript drafting or manuscript revision for important intellectual content, approval of final version of submitted manuscript. AR: Statistical analysis. MT, M-OH, and OC: Study supervision.

#### REFERENCES

- Gorno-Tempini ML, Hillis AE, Weintraub S, Kertesz A, Mendez M, Cappa SF, et al. Classification of primary progressive aphasia and its variants. *Neurology* (2011) 76:1006–14. doi: 10.1212/WNL.0b013e31821103e6
- Acosta-Cabronero J, Patterson K, Fryer TD, Hodges JR, Pengas G, Williams GB, et al. Atrophy, hypometabolism and white matter abnormalities in semantic dementia tell a coherent story. *Brain* (2011) 134:2025–35. doi: 10.1093/brain/awr119
- Gorno-Tempini ML, Dronkers NF, Rankin KP, Ogar JM, Phengrasamy L, Rosen HJ, et al. Cognition and anatomy in three variants of primary progressive aphasia. Ann Neurol. (2004) 55:335–46. doi: 10.1002/ana.10825
- 4. Mack JE, Chandler SD, Meltzer-Asscher A, Rogalski E, Weintraub S, Mesulam M-M, et al. What do pauses in narrative production reveal about the nature of word retrieval deficits in PPA? *Neuropsychologia* (2015) 77:211–22. doi: 10.1016/j.neuropsychologia.2015.08.019
- Rohrer JD, Clarkson MJ, Kittus R, Rossor MN, Ourselin S, Warren JD, et al. Rates of hemispheric and lobar atrophy in the language variants of frontotemporal lobar degeneration. *J Alzheimers Dis.* (2012) 30:407–11. doi: 10.3233/JAD-2012-111556
- Moodley KK, Perani D, Minati L, Della Rosa PA, Pennycook F, Dickson JC, et al. Simultaneous PET-MRI studies of the concordance of atrophy and hypometabolism in syndromic variants of Alzheimer's disease and frontotemporal dementia: an extended case series. *J Alzheimers Dis.* (2015) 46:639–53. doi: 10.3233/JAD-150151
- Galantucci S, Tartaglia MC, Wilson SM, Henry ML, Filippi M, Agosta F, et al. White matter damage in primary progressive aphasias: a diffusion tensor tractography study. *Brain* (2011) 134:3011–29. doi: 10.1093/brain/awr099
- Mahoney CJ, Malone IB, Ridgway GR, Buckley AH, Downey LE, Golden HL, et al. White matter tract signatures of the progressive aphasias. *Neurobiol Aging* (2013) 34:1687–99. doi: 10.1016/j.neurobiolaging.2012.12.002
- Mandelli ML, Caverzasi E, Binney RJ, Henry ML, Lobach I, Block N, et al. Frontal white matter tracts sustaining speech production

## **FUNDING**

This research has received funding from the *Programme Hospitalier de Recherche Clinique* (PHRC-CAPP, Assistance Publique des Hôpitaux de Paris, grant number P100137), the program *Investissements d'avenir* ANR-10-IAIHU-06 (*Agence Nationale de la Recherche-10-IA Agence* Institut Hospitalo-Universitaire-6), the European Union H2020 program (project EuroPOND, grant number 666992), and the joint NSF/NIH/ANR program Collaborative Research in Computational Neuroscience (project HIPLAY7, grant number ANR-16-NEUC-0001-01). OC is supported by a Contrat d'Interface Local from Assistance Publique-Hôpitaux de Paris (AP-HP). RM acknowledges the support of "France Alzheimer" and "Philippe Chatrier" foundations.

# SUPPLEMENTARY MATERIAL

The Supplementary Material for this article can be found online at: https://www.frontiersin.org/articles/10.3389/fneur. 2018.00766/full#supplementary-material

Supplementary Figure 1 | Areas of significant hypometabolism in sv-PPA, lv-PPA and nfv-PPA, compared to healthy controls. The maps display p-values, corrected for multiple comparisons using cluster correction and a FWHM (Full Width at Half Maximum) at 8 mm.

Supplementary Table 1  $\mid$  Repartition of participants across centers for the T1-PET the T1-DWI cohorts.

- in primary progressive aphasia. *J Neurosci.* (2014) 34:9754–67. doi: 10.1523/INEUROSCI.3464-13.2014
- Cerami C, Dodich A, Greco L, Iannaccone S, Magnani G, Marcone A, et al. The role of single-subject brain metabolic patterns in the early differential diagnosis of primary progressive aphasias and in prediction of progression to dementia. *J Alzheimer's Dis.* (2017) 55:183–97. doi: 10.3233/JAD-160682
- Ossenkoppele R, Cohn-Sheehy BI, La Joie R, Vogel JW, Möller C, Lehmann M, et al. Atrophy patterns in early clinical stages across distinct phenotypes of Alzheimer's disease. *Hum Brain Mapp.* (2015) 36:4421–37. doi: 10.1002/hbm.22927
- Spinelli EG, Mandelli ML, Miller ZA, Santos-Santos MA, Wilson SM, Agosta F, et al. Typical and atypical pathology in primary progressive aphasia variants. *Ann Neurol.* (2017) 81:430–43. doi: 10.1002/ana.24885
- Whitwell JL, Duffy JR, Strand EA, Machulda MM, Senjem ML, Schwarz CG, et al. Clinical and neuroimaging biomarkers of amyloid-negative logopenic primary progressive aphasia. *Brain Lang.* (2015) 142:45–53. doi: 10.1016/j.bandl.2015.01.009
- Lehmann M, Ghosh PM, Madison C, Laforce R, Corbetta-Rastelli C, Weiner MW, et al. Diverging patterns of amyloid deposition and hypometabolism in clinical variants of probable Alzheimer's disease. *Brain* (2013) 136:844–58. doi: 10.1093/brain/aws327
- Madhavan A, Whitwell JL, Weigand SD, Duffy JR, Strand EA, Machulda MM., et al. FDG PET and MRI in logopenic primary progressive aphasia versus dementia of the Alzheimer's type. PLOS ONE (2013) 8:e62471. doi: 10.1371/journal.pone.0062471
- Botha H, Duffy JR, Whitwell JL, Strand EA, Machulda MM, Schwarz CG, et al. Classification and clinicoradiologic features of primary progressive aphasia (PPA) and apraxia of speech. Cortex (2015) 69:220–36. doi: 10.1016/j.cortex.2015.05.013
- Mesulam M-M, Wieneke C, Thompson C, Rogalski E, Weintraub S. Quantitative classification of primary progressive aphasia at early and mild impairment stages. *Brain* (2012) 135:1537–53. doi: 10.1093/brain/ aws080

 Matías-Guiu JA, Cabrera-Martín MN, Pérez-Castejón MJ, Moreno-Ramos T, Rodríguez-Rey C, García-Ramos R, et al. Visual and statistical analysis of <sup>18</sup>F-FDG PET in primary progressive aphasia. Eur J Nucl Med Mol Imaging (2015) 42:916–27. doi: 10.1007/s00259-015-2994-9

- Catani M, Mesulam MM, Jakobsen E, Malik F, Martersteck A, Wieneke C, et al. A novel frontal pathway underlies verbal fluency in primary progressive aphasia. *Brain* (2013) 136:2619–28. doi: 10.1093/brain/awt163
- Tetzloff KA, Duffy JR, Clark HM, Strand EA, Machulda MM, Schwarz CG, et al. Longitudinal structural and molecular neuroimaging in agrammatic primary progressive aphasia. *Brain* (2018) 141:302–17. doi: 10.1093/brain/awx293
- Agosta F, Henry RG, Migliaccio R, Neuhaus J, Miller BL, Dronkers NF, et al. Language networks in semantic dementia. *Brain* (2010) 133:286–99. doi: 10.1093/brain/awp233
- Whitwell JL, Avula R, Senjem ML, Kantarci K, Weigand SD, Samikoglu A, et al. Gray and white matter water diffusion in the syndromic variants of frontotemporal dementia. *Neurology* (2010) 74:1279–87. doi: 10.1212/WNL.0b013e3181d9edde
- Gorno-Tempini ML, Brambati SM, Ginex V, Ogar J, Dronkers NF, Marcone A, et al. The logopenic/phonological variant of primary progressive aphasia. Neurology (2008) 71:1227–34. doi: 10.1212/01.wnl.0000320506.79811.da
- Eklund A, Nichols TE, Knutsson H. Cluster failure: Why fMRI inferences for spatial extent have inflated false-positive rates. *Proc Natl Acad Sci USA*. (2016) 113:7900–5. doi: 10.1073/pnas.1602413113
- Scarpazza C, Tognin S, Frisciata S, Sartori G, Mechelli A. False positive rates in Voxel-based Morphometry studies of the human brain: should we be worried? Neurosci Biobehav Rev. (2015) 52:49–55. doi: 10.1016/j.neubiorev.2015.02.008
- Agosta F, Ferraro PM, Canu E, Copetti M, Galantucci S, Magnani G, et al. Differentiation between subtypes of primary progressive aphasia by using cortical thickness and diffusion-tensor MR imaging measures. *Radiology* (2015) 276:219–27. doi: 10.1148/radiol.15141869
- Mazaux JM, Orgogozo JM. Echelle d'Évaluation de l'Aphasie Adaptée du Boston Diagnostic Aphasia Examination. Paris: EAP Editions Psychotechniques (1982).
- Habert MO, Marie S, Bertin H, Reynal M, Martini JB, Diallo M, et al. Optimization of brain PET imaging for a multicentre trial: the french CATI experience. EJNMMI Phys (2016) 3:6. doi: 10.1186/s40658-016-0141-8
- Operto G, Chupin M, Batrancourt B, Habert MO, Colliot O, Benali H, et al..
   CATI: a large distributed infrastructure for the neuroimaging of cohorts.
   Neuroinformatics (2016) 14:253–264. doi: 10.1007/s12021-016-9295-8
- Folstein MF, Folstein SE, McHugh PR. "Mini-mental state". A practical method for grading the cognitive state of patients for the clinician. J Psychiatr Res. (1975) 12:189–98.
- Mattis S. Mental status examination for organic mental syndrome in elderly patients. In: Bellak L, Karasu TB editors. *Geriatric Psychiatry*. New York, NY: Grune & Straton (1976). p. 77–121.
- 32. Dubois B, Slachevsky A, Litvan I, Pillon B. The FAB: a frontal assessment battery at bedside. *Neurology* (2000) 55:1621–6. doi: 10.1212/WNL.55.11.1621
- 33. Deloche G, Hannequin D. Test de Dénomination Orale d'images. Les Editions du Centre de Psychologie Appliquée. Paris: CDP (1997).
- Cardebat D, Doyon B, Puel M, Goulet P, Joanette Y. [Formal and semantic lexical evocation in normal subjects. Performance and dynamics of production as a function of sex, age and educational level]. Acta Neurol Belg. (1990) 90:207–17.
- Fischl B. FreeSurfer. NeuroImage (2012) 62:774–81. doi: 10.1016/j.neuroimage.2012.01.021
- Worsley KJ, Andermann M, Koulis T, MacDonald D, Evans A. Detecting changes in nonisotropic images. *Hum Brain Mapp*. (1999) 8:98–101. doi: 10.1002/(SICI)1097-0193(1999)8:2/3<98::AID-HBM5>3.0.CO;2-F
- Leemans A, Jones DK. The B-matrix must be rotated when correcting for subject motion in DTI data. Mag Reson Med. (2009) 61:1336–49. doi: 10.1002/mrm.21890
- Jezzard P, Balaban RS. Correction for geometric distortion in echo planar images from B0 field variations. Mag Reson Med. (1995) 34:65–73. doi: 10.1002/mrm.1910340111
- Tustison NJ, Avants BB. Explicit B-spline regularization in diffeomorphic image registration. Front Neuroinform (2013) 7:39. doi: 10.3389/fninf.2013.00039

 Jeurissen B, Tournier J-D, Dhollander T, Connelly A, Sijbers J. Multitissue constrained spherical deconvolution for improved analysis of multi-shell diffusion MRI data. *NeuroImage* (2014) 103:411–26. doi: 10.1016/j.neuroimage.2014.07.061

- 41. Mori S, Wakana S, Nagae-Poetscher L, van Zijl P. MRI Atlas of Human White Matter. Amsterdam: Elsevier (2005).
- Avants BB, Epstein CL, Grossman M, Gee JC. Symmetric diffeomorphic image registration with cross-correlation: Evaluating automated labeling of elderly and neurodegenerative brain. *Med Image Anal.* (2008) 12:26–41. doi: 10.1016/j.media.2007.06.004
- Thomas BA, Erlandsson K, Modat M, Thurfjell L, Vandenberghe R, Ourselin S, et al. The importance of appropriate partial volume correction for PET quantification in Alzheimer's disease. Eur J Nucl Med Mol Imaging (2011) 38:1104–19. doi: 10.1007/s00259-011-1745-9
- 44. Buchert R, Wilke F, Chakrabarti B, Martin B, Brenner W, Mester J, et al. Adjusted scaling of FDG positron emission tomography images for statistical evaluation in patients with suspected Alzheimer's disease. *J Neuroimaging* (2005) 15:348–55. doi: 10.1177/1051228405280169
- 45. Ridgway GR, Omar R, Ourselin S, Hill DLG, Warren JD, Fox NC. Issues with threshold masking in voxel-based morphometry of atrophied brains. *Neuroimage* (2009) 44:99–111. doi: 10.1016/j.neuroimage.2008.08.045
- Rolls ET, Joliot M, Tzourio-Mazoyer N. Implementation of a new parcellation of the orbitofrontal cortex in the automated anatomical labeling atlas. NeuroImage (2015) 122:1–5. doi: 10.1016/j.neuroimage.2015.07.075
- 47. Chételat G, Desgranges B, Landeau B, Mézenge F, Poline JB, de la Sayette V, et al. Direct voxel-based comparison between grey matter hypometabolism and atrophy in Alzheimer's disease. *Brain* (2008) 131:60–71. doi: 10.1093/brain/awm288
- Catani M, Howard RJ, Pajevic S, Jones DK. Virtual in vivo interactive dissection of white matter fasciculi in the human brain. Neuroimage (2002) 17:77–94. doi: 10.1006/nimg.2002.1136
- Friederici AD, Bahlmann J, Heim S, Schubotz RI, Anwander A. The brain differentiates human and non-human grammars: functional localization and structural connectivity. *Proc Natl Acad Sci USA*. (2006) 103:2458–63. doi: 10.1073/pnas.0509389103
- Patterson K, Nestor PJ, Rogers TT. Where do you know what you know? The representation of semantic knowledge in the human brain. *Nat Rev Neurosci*. (2007) 8:976–87. doi: 10.1038/nrn2277
- 51. Graves WW, Desai R, Humphries C, Seidenberg MS, Binder JR. Neural systems for reading aloud: a multiparametric approach. *Cereb Cortex* (2010) 20:1799–815. doi: 10.1093/cercor/bhp245
- Graves WW, Grabowski TJ, Mehta S, Gupta P. Left posterior superior temporal gyrus participates specifically in accessing lexical phonology. *J Cogn Neurosci.* (2008) 20:1698–710. doi: 10.1162/jocn.2008.20113
- Kotz SA, Cappa SF, von Cramon DY, Friederici AD. Modulation of the lexicalsemantic network by auditory semantic priming: an event-related functional MRI study. Neuroimage (2002) 17:1761–72. doi: 10.1006/nimg.2002.1316
- Schwindt GC, Graham NL, Rochon E, Tang-Wai DF, Lobaugh NJ, Chow TW, et al. Whole-brain white matter disruption in semantic and nonfluent variants of primary progressive aphasia. *Hum Brain Mapp*. (2013) 34:973–84. doi: 10.1002/hbm.21484
- Whitwell JL, Lowe VJ, Duffy JR, Strand EA, Machulda MM, Kantarci K, et al. Elevated occipital β-amyloid deposition is associated with widespread cognitive impairment in logopenic progressive aphasia. *J Neurol Neurosurg Psychiatry* (2013) 84:1357–64. doi: 10.1136/jnnp-2013-305628
- Rohrer JD, Caso F, Mahoney C, Henry M, Rosen HJ, Rabinovici G, et al. Patterns of longitudinal brain atrophy in the logopenic variant of primary progressive aphasia. *Brain Lang* (2013) 127:121–6. doi: 10.1016/j.bandl.2012.12.008
- Rohrer JD, Rossor MN, Warren JD. Syndromes of nonfluent primary progressive aphasia. Neurology (2010) 75:603–10. doi: 10.1212/WNL.0b013e3181ed9c6b
- Pallier C, Devauchelle A-D, Dehaene S. Cortical representation of the constituent structure of sentences. *Proc Natl Acad Sci USA*. (2011) 108:2522–7. doi: 10.1073/pnas.1018711108
- Papoutsi M, de Zwart JA, Jansma JM, Pickering MJ, Bednar JA, Horwitz
   B. From phonemes to articulatory codes: an fMRI study of the role

of Broca's area in speech production. Cereb Cortex (2009) 19:2156–65. doi: 10.1093/cercor/bhn239

- 60. Zahn R, Buechert M, Overmans J, Talazko J, Specht K, Ko C-W, et al. Mapping of temporal and parietal cortex in progressive nonfluent aphasia and Alzheimer's disease using chemical shift imaging, voxel-based morphometry and positron emission tomography. Psychiatry Res. (2005) 140:115–31. doi: 10.1016/j.pscychresns.2005. 08.001
- 61. Lau EF, Gramfort A, Hämäläinen MS, Kuperberg GR. Automatic semantic facilitation in anterior temporal cortex revealed through multimodal neuroimaging. *J Neurosci.* (2013) 33:17174–81. doi: 10.1523/JNEUROSCI.1018-13.2013
- 62. Mesulam M-M, Weintraub S. Is it time to revisit the classification guidelines for primary progressive aphasia?

  Neurology (2014) 82:1108–9. doi: 10.1212/WNL.0000000000 000272
- Wicklund MR, Duffy JR, Strand EA, Machulda MM, Whitwell JL, Josephs KA. Quantitative application of the primary progressive aphasia consensus criteria. *Neurology* (2014) 82:1119–26. doi: 10.1212/WNL.0000000000 000261
- Sanches C, Routier A, Colliot O, Teichmann M. The structure of the mental lexicon: what primary progressive aphasias reveal. *Neuropsychologia* (2018) 109:107–15. doi: 10.1016/j.neuropsychologia.2017. 12.018

- Wilson SM, Dehollain C, Ferrieux S, Christensen LEH, Teichmann M. Lexical access in semantic variant PPA: Evidence for a post-semantic contribution to naming deficits. *Neuropsychologia* (2017) 106:90–9. doi: 10.1016/j.neuropsychologia.2017.08.032
- Matias-Guiu JA, Cabrera-Martín MN, Matías-Guiu J, Carreras JL. FDG-PET/CT or MRI for the diagnosis of primary progressive aphasia? Am J Neuroradiol. (2017) 38:E63. doi: 10.3174/ajnr.A5255
- 67. Sajjadi SA, Sheikh-Bahaei N, Cross J, Gillard JH, Scoffings D, Nestor PJ. Can MRI visual assessment differentiate the variants of primary-progressive aphasia? *Am J Neuroradiol.* (2017) 38:954–60. doi: 10.3174/ajnr.A5126

**Conflict of Interest Statement:** The authors declare that the research was conducted in the absence of any commercial or financial relationships that could be construed as a potential conflict of interest.

Copyright © 2018 Routier, Habert, Bertrand, Kas, Sundqvist, Mertz, David, Bertin, Belliard, Pasquier, Bennys, Martinaud, Etcharry-Bouyx, Moreaud, Godefroy, Pariente, Puel, Couratier, Boutoleau-Bretonnière, Laurent, Migliaccio, Dubois, Colliot and Teichmann. This is an open-access article distributed under the terms of the Creative Commons Attribution License (CC BY). The use, distribution or reproduction in other forums is permitted, provided the original author(s) and the copyright owner(s) are credited and that the original publication in this journal is cited, in accordance with accepted academic practice. No use, distribution or reproduction is permitted which does not comply with these terms.