Contrast induced nephropathy in urology

Viji Samuel Thomson, Kumar Narayanan, J. Chandra Singh¹

Departments of Cardiology and ¹Urology, Christian Medical College, Vellore, India

ABSTRACT

Intravenous contrast agents have a distinct role in urological imaging: to study precise anatomical delineation, vascularity, and to assess the function of the renal unit. Contrast induced nephropathy (CIN) is a known adverse effect of intravenous contrast administration. The literature on incidence, pathophysiology, clinical features, and current preventive strategies available for CIN relevant to urologists was reviewed. A search of the PubMed database was done using the keywords nephropathy and media, prevention and control or prevention Contrast media (explode), all adverse effects, and kidney diseases (explode). An online search of the EMBASE database for the time ranging from 1977 to February 2009 was performed using the keywords ionic contrast medium, adverse drug reaction, major or controlled clinical study, human, nephrotoxicity, and kidney disease. Current publications and data most relevant to urologists were examined. CIN was the third most common cause of hospital-acquired renal failure. The incidence is less common with intravenous contrast administration as compared with intra-arterial administration. The pathogenesis of contrast mediated nephropathy is due to a combination of toxic injury to renal tubules and medullary ischemic injury mediated by reactive oxygen species. CIN most commonly manifests as a nonoliguric and asymptomatic transient decline in renal function. Patients who developed CIN were found to have increased mortality, longer hospital stay, and complicated clinical course. An overview of risk factors and risk prediction score for prognostication of CIN are elaborated. Preventive strategies including choice of contrast agents, maximum tolerated dose, role of hydration, hydration regime, etc. are discussed. The role of N- acetyl cysteine, Theophylline, Fenoldapam, Endothelin receptor antagonists, iloprost, atrial natriuretic peptide, and newer therapies such as targeted renal therapy (TRT) are discussed. A working algorithm based on current evidence is proposed. No current treatment can reverse or ameliorate CIN once it occurs, but prophylaxis is possible.

Key words: Fenoldopam, isoosmolar agents, N-acetylcysteine, radiocontrast-induced nephropathy, ultrafiltration

INTRODUCTION

Imaging is an integral component of a urological evaluation. Inaccessibility of most urogenital organs to clinical examination and the complex pathophysiological disorders affecting structural and functional aspects necessitate imaging in most patients. Though several imaging modalities are available, intravenous contrast agents have a distinct role - to study precise anatomical delineation, vascularity, and to assess the function of the renal unit. Nephrotoxicity associated with intravascular contrast agents is a known entity. Though the toxicity has not been completely overcome, newly available contrast media have a better safety and efficacy profile.

The incidence of hospital acquired renal failure is on

For correspondence: Dr. J. Chandra Singh, Department of Urology, Christian Medical College, Vellore 632 004, India. E-mail: chandrasingh@cmcvellore.ac.in the rise and contrast induced nephropathy (CIN) is the third most common cause of hospital-acquired renal failure after hypoperfusion-induced and drug-induced renal failure. CIN contributes to approximately 11% of hospital acquired renal failure.^[1] The development of contrast nephropathy not only increases the length of the hospital stay, it also increases in-hospital and long-term mortality as is evident in multiple studies.^[2–4]

CIN IN UROLOGICAL IMAGING

Most of the available literature regarding CIN follows intra-arterial administration of contrast media (CM) for angiography. Commonly performed urological investigations including intravenous pyelogram, contrast enhanced computed tomography (CT), multislice CT urography, and CT angiography involve intravenous contrast administration. In patients with and without pre-existing renal damage, earlier studies on patients who underwent intravenous urography reported CIN in 55% and 15% of the cases, respectively.^[5] With low osmolar contrast medium (LOCM) for IVP, none of the patients experienced a CM related increase in serum creatinine.^[6,7] In a recent study comparing iodixanol and ioversol for IVP, one out of 25 patients in each arm developed contrast nephropathy.^[8] A comparison between iodixanol and iomeprol for abdominal CT revealed a significantly lower incidence of CIN with iomeprol as compared with iodixanol (6.9% vs. 0%).^[9] Renal dysfunction was less common following intravenous route as compared with intra-arterial administration.^[10] Nevertheless, while the incidence of CIN after intravenous administration of CM may be half of that seen in similar patients at high risk who receive intra-arterial CM, it should be remembered that intravenous CM enhanced examinations are performed 10 to 20-fold more often than intra-arterial ones.^[11]

DEFINITION

The most widely accepted definition of CIN is that of the European Society of Urogenital Radiology, defined as an increase in serum creatinine by >25% or 44.2 mmol/L [0.5 mg/dL]) within 3 days after intravascular administration of contrast medium, without an alternative etiology.^[12] The incidence of CIN as quoted in the literature varies from 1.3% to 14.5% in view of the different criteria used to describe CIN.^[13] The incidence also varies with the presence or absence of baseline renal impairment. It varies from 0–10% in patients with normal renal function and may be as high as 25–50% in patients with preexisting renal impairment or certain risk factors [Table 1].^[14,15]

PATHOPHYSIOLOGY OF CONTRAST INDUCED NEPHROPATHY

The pathogenesis of contrast-medium induced nephropathy in humans is not clear. In vitro studies and studies in animals suggest a combination of toxic injury to the renal tubules and ischemic injury partly mediated by reactive oxygen species.^[16,17] Contrast media produces prolonged vasoconstriction and medullary ischemia.^[18,19] Low blood flow in the medulla, which has a high demand for oxygen, might result from increased perivascular hydrostatic pressure, high viscosity, or changes in vasoactive substances such as endothelin, nitric oxide, and adenosine.^[16,20] Delivery of a large osmotic load to the juxtaglomerular apparatus causes tubuloglomerular feedback and also causes disruption of the physiologic balance between the vasodilator and vasoconstrictor influences in the kidney.^[21]

Table 1: Risk factors for CIN

Non modifiable Risk factors	Modifiable Risk factors		
Age > 75 years	Per procedural volume depletion		
Pre existing renal impairment	IABP use in the setting of PCI		
Diabetes Mellitus	Volume of contrast used		
Ejection fraction less than 40%	Concomitant use of non steroidal anti-inflammatory drugs		
Hypotension/Shock	Type of contrast agent Recent contrast use		

The marked increase in proximal tubular pressure due to increased osmotic load is associated with a gradual decrease in renal blood flow and a moderate decrease in the glomerular filtration rate. Afferent vasodilation and an increase in renin release, probably associated with efferent vasoconstriction, counteracts the fall in the glomerular filtration rate. In patients who have a reduction in endogenous vasodilators like nitric oxide and prostaglandins (e.g., high-risk patients with diabetes and renal failure), the afferent vasodilation in response to the increase in proximal tubular pressure is affected, leading to a more pronounced decrease in renal blood flow and glomerular filtration rate.^[22] Adenosine has been found to enhance the renal hemodynamic effects of contrast media, resulting in local renal vasoconstriction promoting development of CIN. This is the rationale for using theophyllines for the prevention of CIN.^[23]

CLINICAL PRESENTATION OF CIN

CIN most commonly manifests as a nonoliguric and asymptomatic transient decline in renal function.^[24] The serum creatinine level begins to rise within 24 hrs of contrast administration, usually peaks within 3-5 days, and returns to baseline within 10–14 days.^[25] The frequency of acute renal deterioration requiring hemodialysis is small and occurs in less than 1% of the patients.^[26] Patients who developed Acute Renal Failure (ARF) following percutaneous coronary intervention after exposure to contrast media were found to have increased morbidity and mortality. Complications including hematoma formation, pseudoaneurysms, stroke, coma, adult respiratory syndrome, pulmonary embolism, etc. were more common in patients who developed CIN.^[2] Marenzi, et al. reported a 40% incidence of CIN in patients with Glomerular Filtration Rate (GFR) <60 ml per minute compared with 13% in patients with GFR >60 ml per minute in patients undergoing primary angioplasty for acute myocardial infarction. These patients were also found to have increased mortality, longer hospital stays, and complicated clinical course.^[27] Urinary epithelial cell casts, debris urate, and calcium oxalate crystals are nonspecific findings in CIN and are not pathognomonic of the condition.^[28]

MANAGEMENT OF CONTRAST INDUCED NEPHROPATHY

A simple risk score was formulated by Mehran, *et al.* for patients undergoing percutaneous coronary intervention to identify high risk subsets for focused preventive therapy and prognostication of CIN^[29] [Table 2]. Alternative imaging should be done whenever possible for patients with high risk [Figure 1]. Management starts with clinical suspicion and early identification of renal function impairment as evidenced by a serial rise in creatinine levels. Serum creatinine levels should be monitored serially for 5 days after contrast exposure. Once CIN has developed, the treatment

Table 2: Risk prediction after contrast exposure in patients			
undergoing percutaneous coronary intervention*			

Se Creatinine > 1.5 mg, or eGFR< 60 ml/min/1.73 40 - < 60 20 - 39 h < 20					
eGFR< 60 ml/min/1.73 40 - < 60 20 - 39 h < 20	2 4				
40 - < 60 20 - 39 h < 20	2 4				
20 - 39 h < 20	4				
20 - 39 h < 20	4				
h <20	-				
	6				
Total risk scoreRisk of Se Creatinine rise of >0.5 mg/dl or > 25% from baselineRisk of dialys in percentag					
7.5	0.04				
14	0.2				
26.1	1.09				
57.3	12.6				
nates CrCl (ml/min)					
ease (MDRD) estimates GFR (age)-0.176x (Se Ur x 2.801)-					
(7.5 14 26.1 57.3 ne clearance and GFR nates CrCl (ml/min) (if female) wease (MDRD) estimates GFR				

(S Alb x 0.1)0.318 x 1.180 (if black) x 0.762 (if female) (SCr, serum creatinine; SUr, serum urea; SAlb, serum albumin)

is the same as for any cause of acute renal failure, hence prevention is the key.

PREVENTION OF CIN

Several agents have been considered for the prevention of CIN. Some are found to be useful, others showed promise in a few studies and some are obsolete. The proven or potentially beneficial agents include intravenous hydration with normal saline or sodium bicarbonate infusion, N-Acetyl cysteine (both oral and intravenous forms), isosmolar contrast agents, and theophyllines. Dopamine infusion and Frusemide were found to be deleterious. The role of agents like statins, fenoldopam, Iloprost, atrial natriuretic peptide, endothelin receptor antagonists, calcium channel blockers, and hemofiltration has been debated and is of questionable benefit.

Role of hydration

Hydration with intravenous normal saline has consistently been shown to prevent or ameliorate contrast induced renal impairment in patients with and without existing renal disfunction.^[30-32] Hydration prevents CIN by increasing the glomerular filtration rate by plasma volume expansion and suppressing renin–angiotensin system, thereby down regulating the tubulo-glomerular feed back mechanism.^[33] Iodinated contrast agents increase urine flow and osmolar clearance resulting in a prolonged dehydrated state.^[34] Hydration prevents CIN by ameliorating the effect of

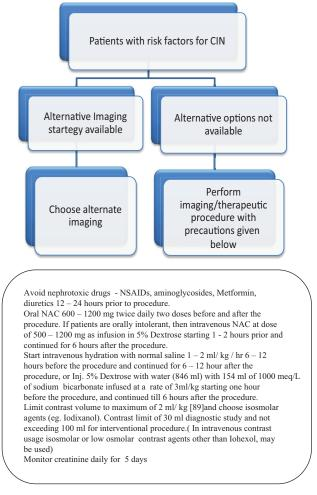

Figure 1: Proposed strategy for the management of Contrast Nephropathy

contrast agents. Studies comparing hydration with 0.9% and 0.45% saline have shown normal saline to be superior to half-normal saline. The advantage of isotonic saline is thought to be due to the increased sodium load, which produced more potent intravascular volume expansion and inhibition of the renin-angiotensin pathway compared with the half-isotonic saline.^[30] Recently, hydration with sodium bicarbonate was found to be better than hydration with isotonic saline or a combination of isotonic saline with oral N acetyl cysteine. The incidence of CIN was significantly lower in the sodium bicarbonate group (4.5%) compared with sodium chloride alone (13.6%, P = 0.036) and tended to be lower than in the combination group (12.5%, P = .059)The enhanced efficacy in preventing CIN with this protocol was attributed to the antioxidant free-radical scavenging properties of the sodium bicarbonate preparation. Freeradical generation is found to be more in acidic media and sodium bicarbonate by decreasing the acidification of urine reduces the generation of free radicals thus protecting the kidney from oxidant injury. In this trial, 154 ml of 1000 meq/L solution of sodium bicarbonate was added to 846 ml of 5% Dextrose, which was infused at 1 ml/kg/hr. Infusion was started 6 hours prior to the procedure and was

continued until 6 hours after the procedure.^[35] Another study by Merten, *et al.* also showed improved results with sodium bicarbonate compared with normal saline with CIN occurring in significantly fewer patients.^[36] Currently, the preferred hydration regime would be either sodium bicarbonate solution or isotonic saline infused at 1 ml/kg/ hour for a minimum period of 12 – 24 hours starting at least 6 hours prior to the procedure.

N- Acetyl Cysteine

N- Acetyl cysteine (NAC) is a thiol- containing antioxidant that increases the reducing capacity of the cell. The protective effects of this drug are due to its free-radical scavenging effect and ability to form reactive sulfhydryl compounds. It combines with nitric oxide (NO) to form S-nitrosothiol, which is a stable compound with potent vasodilatory capabilities. N- Acetyl cysteine competes with superoxide radical for NO and limits the production of damaging peroxinitrite radical. NAC has also been reported to block the expression of vascular cell adhesion molecule-1 and the activation of nuclear factor- $\kappa\beta$ in glomerular mesangial cells.^[37,38] NAC is also thought to increase the expression of NO synthase, thus enhancing endothelium dependent vasodilation and thereby increasing renal blood flow.^[39] Studies have been conducted both with oral and intravenous NAC preparations and favorable effects are seen with both. Intravenous preparations is used when the time to procedure is short since the oral preparations needs to be started 12-24 hours prior to contrast administration and also in situations were oral administration is not possible. Oral preparations are preferred in situations where congestive cardiac failure limits the extent of hydration. Studies with intravenous NAC preparations have shown consistent benefit though the number of studies is less compared with the number of studies with oral NAC.^[40]

Multiple meta-analyses have been done to assess the efficacy of NAC in CIN. In their meta-analysis, Alonso, et al. included 8 RCTs of which three showed significant benefit with NAC. The overall relative risk for CIN with the use of NAC was 0.41 (95% CI, 0.22 to 0.79; P = 0.007). The main limitation of this meta-analysis was that the studies included in this meta-analysis were heterogeneous with respect to patient population, definition of CIN, and type of radiological intervention. The degree of renal impairment was not uniform and a majority of the studies used oral NAC at varying doses.^[41] In a systematic review by Bagshaw and Ghali, which included 14 randomized controlled trials, the overall pooled odds ratio for development of CIN using random-effects model was 0.54 (95% CI, 0.32-0.91, p = 0.022), suggesting a significant reduction in CIN with NAC. However, similar to the meta-analysis by Alonso, et al., there was considerable heterogeneity in the included studies. The authors concluded that though the overall outcome seemed promising, the efficacy of NAC was not conclusively proven.^[42] In another meta-analysis of drugs used to prevent CIN by Kelly, et al., NAC significantly decreased the risk for contrast-induced nephropathy when compared with standard hydration (relative risk, 0.62 [95% CI, 0.44 to 0.88]). This meta-analysis included 30 studies involving NAC in the prevention of CIN and included both oral and IV preparations along with standard hydration protocols. In this meta-analysis, NAC was found to be the most effective agent to prevent CIN. The relative lack of adverse effects and inexpensiveness add to the value of this drug. The enhanced efficacy may partly be due to the outcome of weighing in by published studies with reportedly favorable outcomes with the drug, due to publication bias inherent with all meta-analysis. All included trials looked at CIN as the primary outcome; clinical endpoints of in-hospital mortality, morbidity, and dialysis dependency as a consequence of CIN were not measured.^[43] The recommended dosage for NAC schedules include 600 mg-1200 mg twice daily 12-24 hours prior to procedure and continued until 12-24 hours after the procedure, along with hydration. For intravenous preparations, the dosages vary from 500 mg to 1200 mg prior to procedure followed by oral 600 mg-1200 mg until 12-24 hours after the procedure.^[40,44]

Adenosine antagonists

The most studied drug in this group is theophylline. Theophylline, a nonspecific adenosine receptor antagonist, was effective in animal studies and prevented the decline of the glomerular filtration rate after contrast injection. Enhanced adenosine triphosphate hydrolysis along with tubuloglomerular feedback results in an increase in renal adenosine concentrations. Adenosine has been found to enhance the renal hemodynamic effects of contrast media, resulting in local renal vasoconstriction.^[23] In animal experiments, Arakawa had shown that in patients with impaired renal function Adenosine A1 receptors produce sustained aggravation of hemodynamics on exposure to contrast medium and theophylline, a non selective blocker of A1 and A2 receptors, causing amelioration of its effect.^[45] Huber, et al. in two separate studies had demonstrated the benefit of theophylline in prevention of CIN in patients with chronic kidney disease and in patients admitted to the intensive care unit with at least one risk factor.^[46,47] However, in a meta-analysis involving 6 RCTs evaluating the effects of theophylline on the prevention of CIN, though there was a favorable trend, the difference was not statistically significant (relative risk, 0.49 [CI, 0.23 to 1.06]). Hence, theophylline cannot be strongly recommended for the prevention of CIN. Among the various studies involving theophylline, the dose that showed maximal benefit was 200 mg twice daily 24 hours before and 48 hours after the procedure.^[48]

Contrast agents and risk of CIN

Data from animal studies have suggested that nonionic

contrast media are less nephrotoxic than ionic contrast media.^[49,50] Characteristics of commonly used contrast agents are summarized in Table 3. Nonionic (low-osmolality) contrast media have become increasingly popular for radiographic procedures requiring intravascular contrast because they are associated with lesser systemic and organ toxicity compared with conventional ionic (high-osmolality) contrast media.^[51] In their study comparing ionic contrast diatrizoate with low osmolar agent iohexol, Rudnick, et al. found that iohexol was associated with significantly less nephrotoxicity than the ionic contrast agent diatrizoate in high-risk azotemic patients undergoing elective cardiac angiography. However, in non-azotemic patients, regardless of the presence or absence of diabetes mellitus, there was no evidence of reduced nephrotoxicity using nonionic agents.^[52] Barrett, et al. in their meta-analysis found that among 25 trials comparing low osmolar contrast agents with high osmolar contrast agents the pooled odds ratio was 0.61 (95% CI; 0.48 - 0.77) in favor of low osmolar agents.^[53]

In their study comparing contrast agents iohexol (lowosmolar) and iodixanol (isosmolar), Aspelin, et al. found the odds of nephropathy to be 11 times higher with the low osmolar contrast agent compared with isosmolar agents in high risk patients (Se creatinine 1.5 to 3.5 mg/dl) undergoing coronary angiography.^[54] Iodixanol (isosmolar) was also found to be more cost effective than low osmolar iohexol in diabetic patients with impaired renal function undergoing angiography.^[55] The osmotic diuresis induced by low-osmolar media is generally greater than that induced by iso-osmolar media. This diuresis may enhance distal sodium delivery increasing medullary work and inducing hypoxia or volume depletion with consequent activation of vasoregulatory hormones. If these vasoregulatory mechanisms are impaired (e.g., in patients with diabetes, renal impairment, or both), renal damage may occur after exposure to contrast mediums and this could explain the relative non toxicity of isoosmolar contrast mediums.^[56,57] Retrospective analyses have suggested that a total dose of <30 ml for diagnostic studies and <100 ml for interventional procedures lessen the risk of CIN^[29] and in patients with high risk features for CIN, isosmolar agents are generally preferred. However, in patients receiving intravenous contrasts, the distinction between iso-osmolar agents and low-osmolar agents (other than iohexol) may not be as relevant.^[9,58,59]

Statins in CIN

Recent reports have suggested that statins reduce the incidence of CIN. The possible mechanism may be related to the amelioration of Angiotensin-2 mediated organ damage and increased expression of inducible nitric oxide synthase (i-NOS), which were demonstrated in animal studies.^[60] In a retrospective analysis of patients with impaired renal function, patients who started on statin therapy prior to the procedure were found to have lower creatinine levels and decreased incidence of acute renal failure following cardiac catheterization.^[61] Similar findings were also noted in a large registry data of 29,409 patients who underwent percutaneous coronary intervention. The incidence of CIN was 4.37% in patients who received statins compared with 5.93% who did not receive statin therapy.^[62] However, in a prospective randomized two center trial of simvastatin, at a dose of 40 mg administered 12 hours prior to coronary angiography and continued 12 hours after the procedure, the incidence of CIN was not reduced compared with placebo.^[63] In patients undergoing percutaneous coronary intervention, Patti, et al. found a lower incidence of CIN in those who were preteated with statins (3% vs. 27%; p = 0.0001). Long-term followup at 48 months revealed similar major cardiac events in patients who were statin-naïve without CIN and patients who developed CIN on statins.^[64] In a study by Zhao, et al., patients undergoing primary angioplasty who were on pretreatment with statin had a lower incidence of CIN than those patients who were not receiving statin. Statin pretreatment along with anterior myocardial infarction, baseline creatinine value, time-to reperfusion, and higher contrast volume were found to be independent predictors for development of CIN.[65]

Other agents

Agents that have been tried for prevention of CIN but not found to be useful or had deleterious outcomes include frusemide, fenoldopam, dopamine infusion, atrial natriuretic peptide, non specific endothelin receptor antagonists, prostaglandin E1, and calcium channel blockers.

Frusemide

Dussol, *et al.* in their study comparing saline hydration, oral theophylline, and intravenous frusemide at a dose of 3 mg/ kg just after the procedure found that patients receiving frusemide had a worse outcome than patients treated with saline hydration.^[66]

Table 3: Classification of Contrast media based on osmolarity and ionicity							
Property	High osmolar (1800 – 2100) mOsmol/kg H ₂ O	Low osmolar 600 mOsmol/kg H ₂ O	Low osmolar (700 – 840) mOsmol/kg H ₂ O	Isosmolar 280 mOsmol/ kg H ₂ O			
lonicity	lonic	lonic	Non ionic	Non ionic			
Benzene rings	Monomer	Dimer	Monomer	Dimer			
lodine to particle ratio	1.5	3	3	6			
Generic names	Datrizoate	loxaglate	lohexol	lodixanol			
Viscosity at 37°C	8.4	7.5	8 - 10.5	12			
Nephrotoxicity	+++	++	++	++			
lodine mg/ml	370	320	350	320			

Fenoldopam

Fenoldopam mesylate is a specific dopamine-1 receptor agonist that produces systemic, peripheral, and renal arterial vasodilatation.^[67,68] Hence, it was thought to be a favorable adjuvant in the prevention of CIN. However, four randomized controlled trials conducted with fenoldopam failed to show any added benefit compared with standard treatment strategies. The fenoldopam administration varied from 15 min to 4 hours before and 4 to 12 hours after intravenous administration of contrast media. In all studies, fenoldopam was administered as an infusion of 0.1 µg/kg⁻¹ min⁻¹.^[69-72] In view of the above findings, fenoldopam is not used as standard therapy for the prevention of CIN.

Dopamine

In the randomized control trial by Abizaid, *et al.* comparing hydration with 0.45% saline, aminophylline, and dopamine, the incidence of CIN was not significantly altered by the use of low-dose dopamine (2.5 mg/kg/min) beginning 2 hours before coronary angioplasty and continued for an additional 12 hours. In the same study, dopamine use after the development of CIN was found to be detrimental.^[73] In another study, Diez *et al.* found no difference between plain hydration compared with the addition of dopamine at a dose of 2 mcg/kg/min starting 30 minutes prior to contrast exposure and continuing until study termination.^[74] Based on the above studies, Dopamine infusion is not used for the prevention of CIN.

lloprost

Iloprost at a dose of 1 to 2 ng/mg/min started 30–90 min before the procedure and continued for 4 hours after the procedure was superior to placebo in preventing CIN in patients undergoing coronary angiography. However, significant hypotension was observed in patients receiving a higher dose of Iloprost.^[75]

Atrial Natriuretic Peptide

A large prospective trial conducted with atrial natriuretic peptide (ANP) failed to show any benefit compared with mannitol in decreasing the incidence of CIN. Renal blood flow was increased in both the groups but the incidence of acute renal failure was the same in both the groups. Hence, further studies are needed to define the role of atrial natriuretic peptide.^[76]

Endothelin receptor antagonist

Endothelin, a potent vasoconstrictor, was implicated in the pathogenesis of CIN. A prospective study comparing non selective endothelin receptor antagonist with placebo in patients with renal impairment undergoing coronary angiography showed an increased incidence of CIN in the group receiving the drug (56% vs. 29%; p = 0.002). The adverse finding was attributed to endothelin B receptor inhibition, which may cause vasoconstriction.^[77]

Calcium channel blockers

Three small trials of calcium channel blockers using nifedipine, amlodipine, and nitrendipine in patients with normal renal function did not show any difference between treatment groups.^[78-80]

Hemofiltration

Hemodialysis has been proposed as a prophylactic treatment for CIN owing to its ability to remove contrast media.[81-82] Marenzi, et al. studied the role of hemofiltration in patients with chronic kidney disease undergoing contrast exposure. There was a marked reduction in the incidence of CIN in patients undergoing hemofiltration (fluid replacement rate, 1000 ml per hour without weight loss) compared with standard saline hydration. In this study, hemofiltration was initiated 4 to 8 hours before the study and continued 18 to 24 hours after the study.^[83] However, in their study where hemodialysis was done immediately after contrast exposure, Vogt, et al. found that the incidence of CIN was higher than that of patients treated with the standard protocol of hydration.^[84] Marenzi, et al. compared two protocols of hemofiltration with the standard hydration regimen and found that patients who underwent hemofiltration before and after the procedure fared better than the groups allotted to either hemofiltration after procedure or standard hydration regime (control group).^[85] Frank, et al. studied the effect of simultaneous dialysis in patients with chronic renal failure undergoing coronary angiography. The peak plasma concentration of radiocontrast medium and the incidence of CIN were not different from that of the control population.^[86] Hemofiltration, though promising is invasive, costly, and not easily available. Hence, the benefits and reproducibility of the findings have to be ascertained in larger studies in multiple centers before advocating this therapy as a standard practice.

FUTURE DIRECTIONS

Targeted renal therapy (TRT) is a novel technique where continuous infusion of intra-arterial fenoldopam into renal arteries was achieved using a specialized catheter system (Benephit[™] Infusion System, FlowMedica, Inc., Fremont, CA). The Benephit System Renal Infusion Therapy (Be-RITe) registry patients who were undergoing coronary angiography / coronary intervention or cardiovascular surgery received fenoldopam (285 patients out of a total of 501) infusion showed a the 71% lower incidence of CIN than was predicted (8.1% actual CIN versus 28.0% predicted; p<0.0001).^[87] In a feasibility study of TRT in patients undergoing endovascular aneurysm repair (EVAR), Allie, et al. showed that renal function as assessed by creatinine clearance declined in only 1 patient out of total of 10 patients who had impaired renal function at baseline at 72 hours post EVAR.^[88] The beneficial effect of this modality is to be confirmed in large randomized trials.

CONCLUSION

An increase in diagnostic and interventional procedures using contrast agents contribute to a third of the cases of acute renal failure in the hospital setting. The pathogenesis of CIN in humans is still unclear. Use of risk prediction scores help in prognosticating and assessing risk of CIN in individual patients. Adequate hydration and limiting contrast volume have shown to limit the incidence of CIN. NAC and isosmolar contrast agents have been shown to be beneficial following intra-arterial administration and they may have a role in high risk individuals with intravenous administration.

REFERENCES

- Nash K, Hafeez A, Hou S. Hospital-acquired renal insufficiency. Am J Kidney Dis 2002;39:930-6.
- 2. Rihal CS, Textor SC, Grill DE, Berger PB, Ting HH, Best PJ, *et al.* Incidence and prognostic importance of acute renal failure after percutaneous coronary intervention. Circulation 2002;105:2259-64.
- Gruberg L, Mintz GS, Mehran R, Gangas G, Lansky AJ, Kent KM, *et al.* The prognostic implications of further renal function deterioration within 48 h of interventional coronary procedures in patients with preexistent chronic renal insufficiency. J Am Coll Cardiol 2000;36:1542-8.
- Dangas G, lakovou I, Nikolsky E, Aymong ED, Mintz GS, Kipshidze NN, *et al.* Contrast-induced nephropathy after percutaneous coronary interventions in relation to chronic kidney disease and hemodynamic variables. Am J Cardiol 2005;95:13-9.
- Teruel JL, Marcén R, Onaindía JM, Serrano A, Quereda C, Ortuño J. Renal function impairment caused by intravenous urography. A prospective study. Arch Intern Med 1981;141:1271-4.
- Newhouse JH, Landman J, Lang E, Amis ES, Goldman S, Khazan R, et al. Efficacy and safety of iopromide for excretory urography. Invest Radiol 1994;29:S68-73.
- Lundqvist S, Holmberg G, Jakobsson G, Lithner F, Skinningsrud K, Stegmayr B, *et al.* Assessment of possible nephrotoxicity from iohexol in patients with normal and impaired renal function. Acta Radiol 1998;39:362-7.
- Chuang FR, Chen TC, Wang IK, Chuang CH, Chang HW, Ting-Yu Chiou T, *et al.* Comparison of iodixanol and iohexol in patients undergoing intravenous pyelography: a prospective controlled study. Ren Fail 2009;31:181-8.
- Thomsen HS, Morcos SK, Erley CM, Grazioli L, Bonomo L, Ni Z, *et al*. The ACTIVE Trial: comparison of the effects on renal function of iomeprol-400 and iodixanol-320 in patients with chronic kidney disease undergoing abdominal computed tomography. Invest Radiol 2008;43:170-8.
- Moore RD, Steinberg EP, Powe NR, Brinker JA, Fishman EK, Graziano S, et al. Nephrotoxicity of high-osmolality versus low-osmolality contrast media: randomized clinical trial. Radiology 1992;182:649-55.
- Detrenis S, Meschi M, del Mar Jordana Sanchez M, Savazzi G. Contrast medium induced nephropathy in urological practice. J Urol 2007;178:1164-70.
- Thomsen HS, Morcos SK. Contrast media and the kidney: European Society of Urogenital Radiology (ESUR) guidelines. Br J Radiol 2003;76:513-8.
- McCullough PA, Adam A, Becker CR, Davidson C, Lameire N, Stacul F, et al. Epidemiology and prognostic implications of contrast-induced nephropathy. Am J Cardiol 2006;98:5K-13.
- 14. Morcos SK, Thomsen HS, Webb JA. Contrast-media-induced nephrotoxicity: a consensus report. Contrast Media Safety Committee,

European Society of Urogenital Radiology (ESUR). Eur Radiol 1999;9:1602-13. [PMID: 10525875]

- McCullough PA, Adam A, Becker CR, Davidson C, Lameire N, Stacul F, et al. Risk prediction of contrast-induced nephropathy. Am J Cardiol 2006;98:27K-36.
- Heyman SN, Reichman J, Brezis M. Pathophysiology of radiocontrast nephropathy: a role for medullary hypoxia. Invest Radiol 1999;34:685-91.
- 17. Thomsen HS, Morcos SK; Members of Contrast Media Safety Committee of European Society of Urogenital Radiology (ESUR). In which patients should serum creatinine be measured before iodinated contrast medium administration? Eur Radiol 2005;15:749-54.
- Bakris GL, Lass N, Gaber AO, Jones JD, Burnett JC Jr. Radiocontrast medium-induced declines in renal function: A role for oxygen free radicals. Am J Physiol 1990;258:F115-20.
- Bakris GL, Lass NA, Glock D. Renal hemodynamics in radiocontrast medium-induced renal dysfunction. Kidney Int 1999;56:206-10.
- 20. Solomon R. Contrast-medium-induced acute renal failure. Kidney Int 1998;53:230-42.
- 21. Gleeson TG, Bulugahapitiya S. Contrast-induced nephropathy. AJR Am J Roentgenol 2004;183:1673-89.
- Leyssac PP, Holstein-Rathlou NH, Skøtt O. Renal blood flow, early distal sodium, and plasma renin concentrations during osmotic diuresis. Am J Physiol Regul Integr Comp Physiol 2000;279:R1268-76.
- 23. Katholi RE, Taylor GJ, McCann WP, Woods WT Jr, Womack KA, McCoy CD, *et al*. Nephrotoxicity from contrast media: attenuation with theophylline. Radiology 1995;195:17-22.
- 24. Anderson RJ, Linas SL, Berns AS, Henrich WL, Miller TR, Gabow PA, *et al*. Nonoliguric acute renal failure. N Engl J Med 1977;296:1134-8.
- Fang LS, Sirota RA, Ebert TH, Lichtenstein NS. Low fractional excretion of sodium with contrast media-induced acute renal failure. Arch Intern Med 1980;140:531-3.
- 26. Gruberg L, Mehran R, Dangas G, Mintz GS, Waksman R, Kent KM, *et al*. Acute renal failure requiring dialysis after percutaneous coronary interventions. Catheter Cardiovasc Interv 2001;52:409-16.
- 27. Marenzi G, Lauri G, Assanelli E, Campodonico J, De Metrio M, Marana I, *et al.* Contrast-induced nephropathy in patients undergoing primary angioplasty for acute myocardial infarction. J Am Coll Cardiol 2004;44:1780-5.
- Tublin ME, Murphy ME, Tessler FN. Current concepts in contrast mediainduced nephropathy. AJR Am J Roentgenol 1998;171:933-9.
- 29. Mehran R, Aymong ED, Nikolsky E, Lasic Z, lakovou I, Fahy M, *et al.* A simple risk score for prediction of contrast-induced nephropathy after percutaneous coronary intervention: development and initial validation. J Am Coll Cardiol 2004;44:1393-9.
- Mueller C, Buerkle G, Buettner HJ, Petersen J, Perruchoud AP, Eriksson U, et al. Prevention of contrast media-associated nephropathy: randomized comparison of 2 hydration regimens in 1620 patients undergoing coronary angioplasty. Arch Intern Med 2002;162:329-36.
- Brown RS, Ransil B, Clark BA. Prehydration protects against contrast nephropathy in high risk patients undergoing cardiac catheterization. (abstr) J Am Soc Nephrol 1990;1:330A
- Eisenberg RL, Bank WO, Hedgock MW. Renal failure after major angiography can be avoided with hydration. AJR Am J Roentgenol 1985;136:859-63.
- 33. Erley CM. Does hydration prevent radiocontrast-induced acute renal failure? Nephrol Dial Transplant 1999;14:1064-6.
- Katzberg RW. Urography into the 21st century: new contrast media, renal handling, imaging characteristics, and nephrotoxicity. Radiology 1997;204:297-312.
- 35. Ozcan EE, Guneri S, Akdeniz B, Akyildiz IZ, Senaslan O, Baris N, *et al.* Sodium bicarbonate, N-acetylcysteine, and saline for prevention of radiocontrast-induced nephropathy. A comparison of 3 regimens for protecting contrast-induced nephropathy in patients undergoing

coronary procedures. A single-center prospective controlled trial. Am Heart J 2007;154:539-44.

- 36. Merten GJ, Burgess WP, Gray LV, Holleman JH, Roush TS, Kowalchuk GJ, *et al.* Prevention of contrast-induced nephropathy with sodium bicarbonate: a randomized controlled trial. JAMA 2004;291:2328-34.
- Safirstein R, Andrade L, Vieira JM. Acetylcysteine and nephrotoxic effects of radiographic contrast agents: a new use for an old drug. N Engl J Med 2000;343:210-2.
- Khachigian LM, Collins T, Fries JW. N-acetyl cysteine blocks mesangial VCAM-1 and NF-kappa B expression in vivo. Am J Pathol 1997;151:1225-9.
- Lopez BL, Snyder JW, Birenbaum DS, Ma XI. N-acetylcysteine enhances endothelium-dependent vasorelaxation in the isolated rat mesenteric artery. Ann Emerg Med 1998;32:405-40.
- 40. Baker CS, Wragg A, Kumar S, De Palma R, Baker LR, Knight CJ. A rapid protocol for the prevention of contrast-induced renal dysfunction: the RAPPID study. J Am Coll Cardiol 2003;41:2114-8.
- Alonso A, Lau J, Jaber BL, Weintraub A, Sarnak MJ. Prevention of Radiocontrast NephropathyWith N-Acetylcysteine in Patients With Chronic Kidney Disease: A Meta-Analysis of Randomized, Controlled Trials. Am J Kidney Dis 2004;43:1-9.
- 42. Bagshaw SM, Ghali WA. Acetylcysteine for prevention of contrastinduced nephropathy after intravascular angiography: a systematic review and meta-analysis. BMC Med 2004;2:38.
- Kelly AM, Dwamena B, Cronin P, Bernstein SJ, Carlos RC. Meta-analysis: effectiveness of drugs for preventing contrast-induced nephropathy. Ann Intern Med 2008;148:284-94.
- 44. Marenzi G, Assanelli E, Marana I, Lauri G, Campodonico J, Grazi M, *et al.* N-acetylcysteine and contrast-induced nephropathy in primary angioplasty. N Engl J Med 2006;354:2773-82.
- 45. Arakawa K, Suzuki H, Naitoh M, Matsumoto A, Hayashi K, Matsuda H, *et al.* Role of adenosine in the renal responses to contrast medium. Kidney Int 1996;49:1199-206.
- 46. Huber W, Ilgmann K, Page M, Hennig M, Schweigart U, Jeschke B, *et al*. Effect of theophylline on contrast material-nephropathy in patients with chronic renal insufficiency: controlled, randomized, double-blinded study. Radiology 2002;223:772-9. [PMID: 12034949]
- Huber W, Schipek C, Ilgmann K, Page M, Hennig M, Wacker A, *et al.* Effectiveness of theophylline prophylaxis of renal impairment after coronary angiography in patients with chronic renal insufficiency. Am J Cardiol 2003;91:1157-62. [PMID: 12745095]
- Kapoor A, Kumar S, Gulati S, Gambhir S, Sethi RS, Sinha N. The role of theophylline in contrast-induced nephropathy: A case-control study. Nephrol Dial Transplant 2002;17:1936-41. [PMID: 12401850]
- 49. Morris TW, Katzberg RW, Fischer HW. A comparison of the hemodynamic responses to metrizamide and meglumine/sodium diatrizoate in canine renal angiography. Invest Radiol 1978;13:74-8.
- 50. Thomsen HS, Dorph S, Mygind T, Hemmingsen L, Holm J, Larsen S, *et al*. Urine profiles following intravenous diatrizoate, iohexol, or ioxilan in rats. Invest Radiol 1988;23:S168-70.
- 51. McClennan BL, Stolberg HO. Intravascular contrast media. Ionic versus nonionic: Current status. Radiol Clin North Am 1991;29:437-54.
- 52. Rudnick MR, Goldfarb S, Wexler L, Ludbrook PA, Murphy MJ, Halpern EF, *et al.* Nephrotoxicity of ionic and nonionic contrast media in 1196 patients: a randomized trial: the lohexol Cooperative Study. Kidney Int 1995;47:254-61.
- 53. Barrett BJ. Contrast nephrotoxicity. J Am Soc Nephrol 1994;5:125-37.
- Aspelin P, Aubry P, Fransson SG, Strasser R, Willenbrock R, Berg KJ, *et al*. Nephrotoxic Effects in High-Risk Patients Undergoing Angiography. N Engl J Med 2003;348:491-9.
- Aspelin P, Aubry P, Fransson SG, Strasser R, Willenbrock R, Lundkvist J. Cost-effectiveness of iodixanol in patients at high risk of contrastinduced nephropathy. Am Heart J 2005;149:298-303.
- 56. Heyman SN, Reichman J, Brezis M Pathophysiology of radiocontrast

nephropathy: a role for medullary hypoxia. Invest Radiol 1999;34:685-91.

- 57. Brezis M, Rosen S. Hypoxia of the renal medulla its implications for disease. N Engl J Med 1995;332:647-55.
- Morcos SK. Contrast-induced nephropathy: are there differences between low osmolar and iso-osmolar iodinated contrast media? Clin Radiol 2009;64:468-72.
- Heinrich MC, H
 Häberle L, M
 üller V, Bautz W, Uder M. Nephrotoxicity of iso-osmolar iodixanol compared with nonionic low-osmolar contrast media: meta-analysis of randomized controlled trials. Radiology 2009;250:68-86.
- Park JK, Müller DN, Mervaala EM, Dechend R, Fiebeler A, Schmidt F, *et al.* Cerivastatin prevents angiotensin II-induced renal injury independent of blood pressure- and cholesterol-lowering effects. Kidney Int 2000;58:1420-30.
- 61. Attallah N, Yassine L, Musial J, Yee J, Fisher K. The potential role of statins in contrast nephropathy. Clin Nephrol 2004;62:273-8.
- 62. Khanal S, Attallah N, Smith DE, Kline-Rogers E, Share D, O'Donnell MJ, et al. Statin therapy reduces contrast-induced nephropathy: An analysis of contemporary percutaneous interventions. Am J Med 2005;118:843-9.
- 63. Jo SH, Koo BK, Park JS, Kang HJ, Cho YS, Kim YJ, *et al.* Prevention of radiocontrast medium-induced nephropathy using short-term highdose simvastatin in patients with renal insufficiency undergoing coronary angiography (PROMISS) trial--a randomized controlled study. Am Heart J 2008;155:499-8.
- 64. Patti G, Nusca A, Chello M, Pasceri V, D'Ambrosio A, Vetrovec GW, et al. Usefulness of statin pretreatment to prevent contrast-induced nephropathy and to improve long-term outcome in patients undergoing percutaneous coronary intervention. Am J Cardiol 2008;101:279-85.
- Zhao JL, Yang YJ, Zhang YH, You SJ, Wu YJ, Gao RL Effect of statins on contrast-induced nephropathy in patients with acute myocardial infarction treated with primary angioplasty. International Journal of Cardiology.2008;126:435–436.
- 66. Dussol B, Morange S, Loundoun A, Auquier P, Berland Y. A randomized trial of saline hydration to prevent contrast nephropathy in chronic renal failure patients. Nephrol Dial Transplant 2006;21:2120-6.
- Singer I, Epstein M. Potential of dopamine A-1 agonists in the management of acute renal failure. Am J Kidney Dis 1998;31:743-55.
- Mathur VS, Swan SK, Lambrecht LJ, Anjum S, Fellmann J, McGuire D, *et al*. The effects of fenoldopam, a selective dopamine receptor agonist, on systemic and renal hemodynamics in normotensive subjects. Crit Care Med 1999;27:1832-7.
- 69. Allaqaband S, Tumuluri R, Malik AM, Gupta A, Volkert P, Shalev Y, *et al.* Prospective randomized study of N-acetylcysteine, fenoldopam, and saline for prevention of radiocontrast-induced nephropathy. Catheter Cardiovasc Interv 2002;57:279-83.
- Briguori C, Colombo A, Airoldi F, Violante A, Castelli A, Balestrieri P, *et al*. N-Acetylcysteine versus fenoldopam mesylate to prevent contrast agent associated nephrotoxicity. J Am Coll Cardiol 2004;44:762-5.
- Tumlin JA, Wang A, Murray PT, Mathur VS.. Fenoldopam mesylate blocks reductions in renal plasma flow after radiocontrast dye infusion: a pilot trial in the prevention of contrast nephropathy. Am Heart J 2002;143:894-903.
- 72. Stone GW, McCullough PA, Tumlin JA, Lepor NE, Madyoon H, Murray P, *et al.* Fenoldopam mesylate for the prevention of contrast-induced nephropathy: a randomized controlled trial. JAMA 2003;290:2284-91.
- 73. Abizaid AS, Clark CE, Mintz GS, Dosa S, Popma JJ, Pichard AD, *et al.* Effects of dopamine and aminophylline on contrast-induced acute renal failure after coronary angioplasty in patients with preexisting renal insufficiency. Am J Cardiol 1999;83:260-3, A5.
- Diez T, Bagilet D, Ramos M, Jolly H, Diab M, Marcucci R, *et al.* [Evaluation of two methods to avoid the nephropathy associated with radiologic contrast]. Medicina (B Aires) 1999;59:55-8.
- 75. Spargias K, Adreanides E, Giamouzis G, Karagiannis S, Gouziouta

A, Manginas A, *et al.* lloprost for prevention of contrast-mediated nephropathy in high-risk patients undergoing a coronary procedure. Results of a randomized pilot study. Eur J Clin Pharmacol 2006;62:589-95.

- Kurnik BR, Allgren RL, Genter FC, Solomon RJ, Bates ER, Weisberg LS. Prospective study of atrial natriuretic peptide for the prevention of radiocontrast induced nephropathy. Am J Kidney Dis 1998;31:674-80.
- Wang A, Holcslaw T, Bashore TM, Freed MI, Miller D, Rudnick MR, *et al.* Exacerbation of radiocontrast nephrotoxicity by endothelin receptor antagonism. Kidney Int 2000;57:1675-80.
- Khoury Z, Schlicht JR, Como J, Karschner JK, Shapiro AP, Mook WJ, *et al*. The effect of prophylactic nifedipine on renal function in patients administered contrast media. Pharmacotherapy 1995;15:59-65.
- 79. Arici M, Usalan C, Altun B, Erdem Y, Yasavul U, Turgan C, *et al.* Radiocontrast-induced nephrotoxicity and urinary alpha-glutathione S-transferase levels: effect of amlodipine administration. Int Urol Nephrol 2003;35:255-61.
- Carraro M, Mancini W, Artero M, Stacul F, Grotto M, Cova M, *et al*. Dose effect of nitrendipine on urinary enzymes and microproteins following non-ionic radiocontrast administration. Nephrol Dial Transplant 1996;11:444-8.
- 81. Ueda J, Furukawa T, Higashino K, Takahashi S, Araki Y, Sakaguchi K. Elimination of iomeprol by hemodialysis. Eur J Radiol 1996;23:197-200.
- Furukawa T, Ueda J, Takahashi S, Sakaguchi K. Elimination of lowosmolality contrast media by hemodialysis. Acta Radiol 1996;37:966-71.
- Marenzi G, Marana I, Lauri G, Assanelli E, Grazi M, Campodonico J, *et al.* The prevention of radiocontrast-agent-induced nephropathy by hemofiltration. N Engl J Med 2003;349:1333-40.

- Vogt B, Ferrari P, Schönholzer C, Marti HP, Mohaupt M, Wiederkehr M, et al. Prophylactic hemodialysis after radiocontrast media in patients with renal insufficiency is potentially harmful. Am J Med 2001;111:692-8.
- 85. Marenzi G, Lauri G, Campodonico J, Marana I, Assanelli E, De Metrio M, *et al.* Comparison of two hemofiltration protocols for prevention of contrast-induced nephropathy in high-risk patients. Am J Med 2006;119:155-62.
- Frank H, Werner D, Lorusso V, Klinghammer L, Daniel WG, Kunzendorf U, *et al*. Simultaneous hemodialysis during coronary angiography fails to prevent radiocontrast-induced-nephropathy in chronic renal failure. Clin Nephrol 2003;60:176-82.
- Weisz G, Filby SJ, Cohen MG, Allie DE, Weinstock BS, Kyriazis D, *et al.* Safety and Performance of Targeted Renal Therapy. J Endovasc Ther 2009;16:1-12.
- Allie DE, Lirtzman MD, Wyatt CH, Keller VA, Mitran EV, Hebert CJ, *et al.* Targeted renal therapy and contrast-induced nephropathy during endovascular abdominal aortic aneurysm repair: results of a feasibility pilot trial. J Endovasc Ther 2007;14:520-7.
- Cigarroa RG, Lange RA, Williams RH, Hillis LD. Dosing of contrast material to prevent contrast nephropathy in patients with renal disease. Am J Med 1989;86:649-52.

How to cite this article: Thomson VS, Narayanan K, Singh JC. Contrast induced nephropathy in urology. Indian J Urol 2009;25:437-45. Source of Support: Nil, Conflict of Interest: None declared.