ORIGINAL ARTICLE



Novel FAP ligands enable improved imaging contrast in sarcoma patients due to FAPI-PET/CT

Stefan A. Koerber^{1,2,3} • R. Finck⁴ • K. Dendl⁴ • M. Uhl^{1,5} • T. Lindner⁴ • C. Kratochwil⁴ • M. Röhrich⁴ • H. Rathke⁴ • G. Ungerechts⁶ • S. Adeberg^{1,2,3} • K. Herfarth^{1,2,3,7} • D. Jaeger⁶ • J. Debus^{1,2,3,7,8,9} • U. Haberkorn^{4,8,10,11} • F. L. Giesel^{4,8,10,12}

Received: 13 January 2021 / Accepted: 18 April 2021 / Published online: 21 May 2021 © The Author(s) 2021

Abstract

Purpose A high expression of fibroblast activation protein (FAP) was observed in multiple sarcomas, indicating an enormous potential for PET/CT using ⁶⁸Ga-radiolabeled inhibitors of FAP (FAPI). Therefore, this retrospective study aimed to evaluate the role of the novel hybrid imaging probe for sarcomas as a first clinical evaluation.

Methods A cohort of 15 patients underwent ⁶⁸Ga-FAPI-PET/CT for staging or restaging. The acquisition of PET scans was performed 60 min after administration of 127 to 308 MBq of the tracer. The uptake of ⁶⁸Ga-FAPI in malignant tissue as well as in healthy organs was quantified by standardized uptake values SUVmean and SUVmax.

Results Excellent tumor-to-background ratios (> 7) could be achieved due to low background activity and high SUVmax in primary tumors (median 7.16), local relapses (median 11.47), and metastases (median 6.29). The highest uptake was found for liposarcomas and high-grade disease (range 18.86–33.61). A high SUVmax (> 10) was observed for clinically more aggressive disease.

Conclusion These preliminary findings suggest a high potential for the clinical use of ⁶⁸Ga-FAPI-PET/CT for patients diagnosed with sarcoma.

Keywords $FAPI \cdot PET \cdot Sarcoma \cdot Fibroblast activation protein \cdot SUV$

This article is part of the Topical Collection on Oncology - General

Stefan A. Koerber stefan.koerber@med.uni-heidelberg.de

- ¹ Department of Radiation Oncology, Heidelberg University Hospital, Im Neuenheimer Feld 400, 69120 Heidelberg, Germany
- ² Heidelberg Institute of Radiation Oncology (HIRO), Heidelberg, Germany
- ³ National Center for Tumor Diseases (NCT), Heidelberg, Germany
- ⁴ Department of Nuclear Medicine, Heidelberg University Hospital, Heidelberg, Germany
- ⁵ Department of Radiation Oncology, Klinikum Ludwigshafen, Ludwigshafen, Germany
- ⁶ Department of Medical Oncology, Heidelberg University Hospital and National Center for Tumor Diseases (NCT), Heidelberg, Germany

- ⁷ Heidelberg Ion-Beam Therapy Center (HIT), Department of Radiation Oncology, Heidelberg University Hospital, Heidelberg, Germany
- ⁸ German Cancer Consortium (DKTK), partner site Heidelberg, Heidelberg, Germany
- ⁹ Clinical Cooperation Unit Radiation Oncology, German Cancer Research Center (DKFZ), Heidelberg, Germany
- ¹⁰ Clinical Cooperation Unit Nuclear Medicine, German Cancer Research Center (DKFZ), Heidelberg, Germany
- ¹¹ Translational Lung Research Center Heidelberg (TLRC), German Center for Lung Research (DZL), Heidelberg, Germany
- ¹² Department of Nuclear Medicine, University Hospital Düsseldorf, Düsseldorf, Germany

Introduction

Nowadays, positron emission tomography (PET)/computed tomography (CT) is widely used for clinical cancer imaging. For many malignant tumors, ¹⁸F-fluorodeoxyglucose (¹⁸F-FDG) is highly suitable as a PET tracer. Although sarcomas are uncommon, the use of ¹⁸F-FDG-PET/CT for the detection, staging, and oncological management of sarcomas has increased considerably, leading to improved target volume delineation for radiooncological treatment approaches as well as evaluation of treatment response [1–4]. Moreover, ¹⁸F-FDG-PET/CT provides a useful predictive tool for patients with soft tissue and bone sarcoma. Due to a high mitotic count sustained by intense glycolytic activity, especially highgrade soft tissue sarcomas can be well displayed by hybrid imaging using ¹⁸F-FDG tracer [5]. Although ¹⁸F-FDG-PET/ CT represents a highly efficient staging and restaging probe for some sarcoma like rhabdomyosarcoma, physiological uptake within the brain limits the diagnostic value of the tracer, e.g., in the head and neck area [5].

Since the recent development of specific tracers that function as fibroblast activation protein inhibitors (FAPI) for hybrid imaging [6, 7], several studies demonstrated promising results with regard to imaging and tumor characterization. Although ⁶⁸Ga-FAPI-PET/CT also has a high potential for benign diseases [8], its main use continues to be in the imaging of cancers. Kratochwil et al. observed a very high average SUVmax of more than 12 in sarcomas [9]. This is of great interest due to the low uptake of ¹⁸F-fluorodeoxyglucose (FDG) in low-grade sarcoma, demonstrating one of the numerous limitations of conventional FDG-PET/CT [10]. Historically, fibroblast activation protein (FAP) expression was initially described by Rettig et al. in 1988 and was found in malignant cells of many sarcomas [11–13]. Thus, sarcomas seem to be ideal candidates for using FAPI ligands as a staging probe, for tumor characterization, or even radioligand therapy. Therefore, this retrospective analysis aimed to characterize ⁶⁸Ga-FAPI uptake in a cohort of 15 patients with different sarcomas.

Materials and methods

Patient cohort

We retrospectively analyzed 15 patients (6 females, 9 males) with the diagnosis of sarcoma. All patients gave written informed consent to undergo ⁶⁸Ga-FAPI-PET/CT on an individual patient basis following national regulations and the Declaration of Helsinki. The radiopharmaceutical was synthesized and labeled according to the German Pharmaceutical Act §13(2b) (approval of the local ethical committee S016/2018). All patients were referred for experimental

diagnostics by their treating oncologist supplementing standard diagnostic imaging. Examples of indications are inconclusive findings or insufficient tumor delineations. Four out of 15 patients were already part of the initial analysis performed by Kratochwil and colleagues [9].

Radiopharmaceuticals and ⁶⁸Ga-FAPI-PET/CT imaging

Chemical synthesis and labeling of ⁶⁸Ga-FAPI-04 (6), ⁶⁸Ga-FAPI-46 (5), and ⁶⁸Ga-FAPI-74 (4) followed the methods as described in previous publications [6, 7, 14]. The radiopharmaceutical was administered intravenously followed by image acquisition 60 min after tracer application. The injected activity ranged from 127 to 308 MBq (2-3 MBq per kg bodyweight). Patients were requested to self-report any new symptoms or abnormalities up to 30 min after the end of the examination. PET imaging was performed with a Biograph mCT Flow PET/CT Scanner (Siemens Medical Solutions). PET scans were conducted according to previously published protocols [9, 15]. Consequently, a low-dose CT without contrast was performed, followed by PET scans in 3-dimensional mode (matrix, 200×200). The emission data were corrected for random, scatter, and decay and subsequently reconstructed.

Image evaluation

The tracer biodistribution in all patients was quantified by mean and maximum standardized uptake values (SUVmean and SUVmax), at 1 h after application. Calculating the SUV, circular regions of interest were drawn around the tumors on transaxial slices and automatically adapted to a 3-dimensional VOI with e.soft software (Siemens) at a 60% isocontour. Evaluation of normal organs was conducted with a 1-cm diameter (for the small organs, thyroid, parotid gland, myocardium, oral mucosa, spinal cord) or 2-cm diameter (the brain, muscle, liver, pancreas, spleen, kidney, fat, aortic lumen content, lung) sphere placed inside the organ parenchyma. The ⁶⁸Ga-FAPI-PET/CT scans were analyzed by one boardcertified radiologist, one board-certified radiation oncologist, and two board-certified nuclear medicine physicians in consensus. For the determination of tumor-to-background analyses (TBR), the geometrical mean was used. In defining the SUVs, median and range were utilized.

Statistical analyses

Descriptive analyses of patients and their clinical and tumorspecific characteristics were performed.

All statistical analyses were conducted utilizing Excel (version 16.43 Microsoft) for Mac (Apple) and IBM SPSS Statistics 23.

Table 1 Patient characteristics

Total patients	<i>n</i> =15		
Median age	61		
Median MBq	261 (127-308)		
Sex			
Female	6		
Male	9		
Tumor stage			
Metastatic disease	8		
Local relapse	4		
Other	3		
Grading			
Low grade	8		
High grade	4		
Unknown	3		
Histology			
Liposarcoma	5		
UPS	3		
Leiomyosarcoma	2		
Ewing sarcoma	1		
Osteosarcoma	1		
Synovial sarcoma	1		
Sarcoma NOS	1		

UPS, undifferentiated pleomorphic sarcoma; *NOS*, not otherwise specified

Results

The patients included in the current analysis had a median age of 61 years. Our cohort consisted of several types of sarcoma including five liposarcomas, three undifferentiated pleomorphic sarcomas (UPS), and two leiomyosarcomas (Table 1). 8

Fig. 1 PET-based biodistribution analysis of 15 patients with ⁶⁸Ga-FAPI-PET, imaged 1 h after injection out of 15 patients (53.3%) had metastatic disease and local relapse was suspected in three patients. 2 out of the 8 patients with metastatic disease were already metastatic at first diagnosis. Most patients were diagnosed with low-grade sarcoma (80%). For three patients, the grading was not known. The time interval between the initial diagnosis and ⁶⁸Ga-FAPI-PET/CT ranged from 1 to 5 months.

There was a very low background activity with an average normal organ uptake of 2.00 (SUVmax) and 1.34 (SUVmean) for bloodpool; 1.48 (SUVmax) and 0.86 (SUVmean) for normal liver parenchyma; 0.92 (SUVmax) and 0.53 (SUVmean) for normal lung parenchyma; and 1.50 (SUVmax) and 1.02 (SUVmean) for myocardium. ⁶⁸Ga-FAPI-PET/CT detected four primary tumors with a median SUVmax and SUVmean of 7.16 (range 4.64-9.79) and 3.27 (range 2.28-5.51) as well as three local relapses with a median SUVmax and SUVmean of 11.47 (range 6.35-26.24) and 7.03 (range 3.00-13.08), respectively. For metastases, median SUVmax and median SUVmean of 6.29 (range 2.06-37.25) and 3.01 (range 1.45-19.44) were obtained, while the highest uptake was found for lung metastases (median SUVmax: 37.35; median SUVmean: 19.44). Thus, excellent tumor-to-background ratios of more than 7.00 (tumor-to-bloodpool, SUVmax and SUVmean) could be achieved (Fig. 1).

In subgroup analyses with regard to histology, the highest uptake was found for liposarcomas with a median SUVmax and SUVmean of 14.19 and 8.90, respectively. Moreover, ⁶⁸Ga-FAPI uptake was higher for high-grade sarcomas compared to low-grade disease (median SUVmax: 30.21 (range

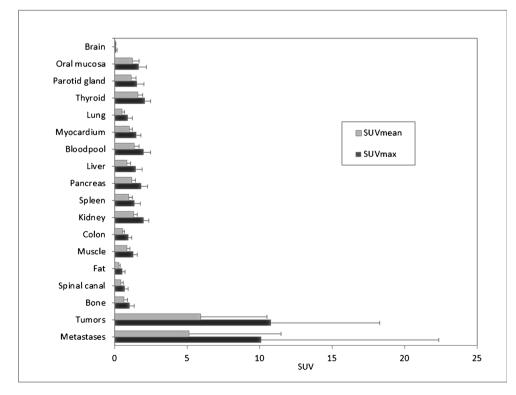

1

1

4

8

Diagnosis	n	Grading	SUVmax (lesions)	Range	SUVmean (lesions)	Range	n (metastases)
UPS	3	High grade	30.21	9.79-44.29	16.61	5.91-22.39	4
Liposarcoma	1	High grade	26.24	18.86-33.61	14.87	11.46-18.27	/
-	4	Low grade	7.59	4.64-14.05	3.56	2.28-10.01	1
Myxofibrosarcoma	1	Low grade	6.35	6.35	3.00	3.00	/
Leiomyosarcoma	2	Low grade	6.56	3.85-8.10	2.80	2.66-4.63	7
Synovial sarcoma	1	Low grade	2.06	1.89-2.23	1.45	1.20-1.69	2
Ewing sarcoma	1	Unknown	7.90	6.5-15.15	3.28	2.90-4.66	3

3.21

1.88

16.49

2.90

7.09

2.91-3.86

9.79-44.29

1.89-14.05

Table 2

UPS, undifferentiated pleomorphic sarcoma; NOS, not otherwise specified

Unknown

Unknown

High grade

Low grade

7.09

3.16

30.21

6.35

9.79-44.29) vs. 6.35 (1.89-14.05); median SUVmean: 16.49 (5.91-22.39) vs. 2.90 (1.2-10.01)) (Table 2; Fig. 2).

Discussion

Ewing sar Sarcoma NOS

Osteosarcoma

The current analysis reveals a high intratumoral ⁶⁸Ga-FAPI uptake for sarcomas and sarcoma metastases, indicating a promising clinical application of FAPI-PET/CT for this tumor entity. Compared to data obtained from conventional PET imaging, standardized uptake values probably reached higher levels than using ¹⁸F-FDG tracer: A preliminary report from a prospective trial evaluating the SUVmax of benign and malignant soft tissue lesions for patients undergoing¹⁸F-FDG-PET/CT resulted in a SUV range of 4.1-18.1 for sarcomas [16]. In a histological subgroup analysis of a large retrospective audit of 957 consecutive ¹⁸F-FDG scans of 493 patients, the highest uptake was observed for UPS, angiosarcoma, and leiomyosarcoma (each mean SUVmax <20) [17]. For the current FAPI cohort, the highest SUVmax was obtained for UPS

3.21

1.84-2.14

5.91-22.39

1.2 - 10.01

6

4

10

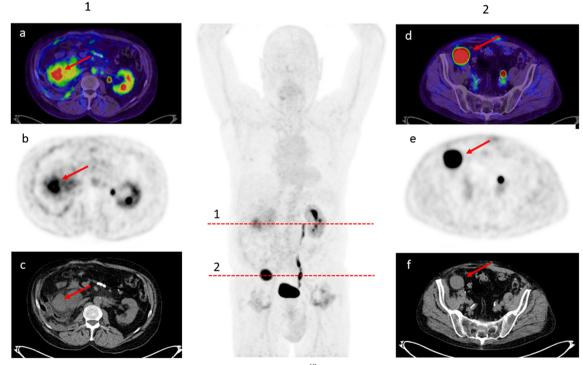

Fig. 2 69-year-old patient with a bi-focal relapse of a liposarcoma detected by ⁶⁸Ga-FAPI PET/CT (a, d FAPI PET/CT Dx; b, e FAPI-PET Dx; c, f CT Dx). (1) $SUV_{max} 8.98 SUV_{mean} 4.60$ (2) $SUV_{max} 19.39 SUV_{mean} 13.18$

Fig. 3 Local irradiation (**b**) of relapsed liposarcoma undergoing ⁶⁸Ga-FAPI PET/CT (**a**, **c**). SUV_{max} 33.61 SUV_{mean} 18.27

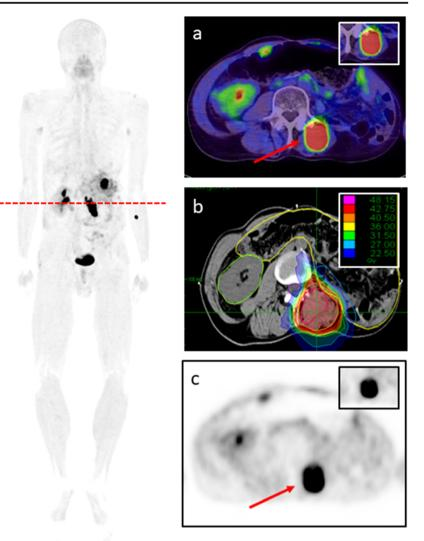

(median SUVmax: 30.21, mean SUVmax 28.10) and liposarcoma (median SUVmax: 26.24, mean SUVmax 26.24) (Table 2). For both, ⁶⁸Ga-FAPI and ¹⁸F-FDG, a significantly higher SUV was found for high-grade sarcoma independent of histological subtype [17]. Moreover, both tracers demonstrated similar intralesional uptake in metastases: the mean SUVmax ranged from 3.56 to 6.16 for ¹⁸F-FDG, which is comparable to intrametastatic ⁶⁸Ga-FAPI uptake (mean SUVmax: 10.5) [18]. Interestingly, Iagaru et al. reported on a very low FDG signal for lung metastases (mean SUVmax: 3.56), while for the current FAPI cohort, the highest uptake was observed for pulmonary lesions (mean SUVmax: 17.34) [18]. Confirmatory studies in this population are scarce; however, this various range of tracer uptake may be explained by different histological subtypes and/or grading as well as a possible increased activity of fibroblasts in the lung parenchyma.

Data obtained from histopathological studies are clearly consistent with our results. Dohi et al. reported on a consistently high expression of FAP in bone and soft tissue tumor cells analyzing various sarcoma types like osteosarcoma, Ewing sarcoma, and rhabdomyosarcoma [12]. In osteosarcoma cells, significant inhibition of cell proliferation, migration, and invasion was observed after a knockdown of the serine protease [19], representing the importance of FAP for the malignant behavior of these tumors after its upregulation. Hereby, FAP most probably affects tumor stage and prognosis as demonstrated in a recently published meta-analysis by Liu et al.: the authors observed that FAP expression was associated with an increased risk for nodal metastases, higher local tumor invasion, and poor survival [20]. Similar results were also obtained for sarcomas like osteosarcoma, for instance. A higher expression of the serine protease was associated with a high histological grade, a more advanced stage, presence of distant metastasis, and a worse progression-free and overall survival [21, 22].

Apart from a high tracer uptake in high-grade sarcoma, a high SUVmax of more than 10 was observed in four patients (2 patients with local relapse, 2 patients with multifocal metastatic disease), while only two of these patients were diagnosed with high-grade disease. After comparison with clinical data, both patients with local relapse showed aggressive courses of disease with multiple relapses (> 10). Although the subgroup was quite small, these results may indicate that ⁶⁸Ga-FAPI-PET/CT might be able to additionally provide a rough assessment of the course of the disease considering a possibly increased presence of cancer-associated fibroblasts within that area.

Within the last years, some advances could be achieved for sarcoma patients due to improved surgery or innovative systemic treatment approaches; however, median overall survival rates range between 18 and 24 months for metastatic disease [23, 24]. Therefore, the current clinical situation and the histopathological background make sarcomas very suitable candidates for FAPI ligands. Apart from diagnostic imaging for staging or restaging, FAPI ligands can be used for radioligand therapy, potentially improving oncological outcomes [25]. Moreover, for all 4 patients undergoing radiotherapy, tumor volume delineation was improved due to an excellent FAPI positivity within the primary tumor or local relapse (Fig. 3).

To the best of our knowledge, this is the first clinical study evaluating ⁶⁸Ga-FAPI uptake in a cohort of patients with sarcoma, although the number of patients included in this retrospective analysis was small and there is a lack of standard of reference to evaluate the performance of the novel tracer. Moreover, no patient received FDG-PET/CT which could be compared with the new hybrid imaging approach. However, the current study shows the potential of the new ligand as a diagnostic or even prognostic agent and may encourage prospective studies in the future.

Conclusion

The current study demonstrated that ⁶⁸Ga-FAPI-PET/CT is a very promising imaging probe for patients with sarcomas. This small case series suggests a high tracer uptake and excellent tumor-to-background ratios. FAPI ligands have the potential for improving the diagnostic and possibly the therapeutic approach for this malignancy; however, larger prospective studies will have to confirm the findings of this study.

Acknowledgments Open Access funding enabled and organized by Projekt DEAL. The authors gratefully acknowledge all participating patients.

Data availability The data used and/or analyzed during the current study are available from the corresponding author on reasonable request.

Declarations

Ethics approval This retrospective study was approved by the local institutional review board.

Consent to participate Patients provided written informed consent.

Consent for publication Patients provided written informed consent.

Conflict of interest SAK reports grants from Viewray Inc., outside the submitted work. CK, TL, UH, and FLG have a patent application for quinolone-based FAP-targeting agents for imaging and therapy in nuclear medicine. CK, TL, UH, and FLG also have shares of a consultancy group for iTheranostics. FLG is a medical advisor for ABX Advanced Biochemical Compound, Sofie Biosciences, and Telix Pharmaceuticals. SA received grants from Accuray International Sari, Merck Serono GmbH, AstraZeneca GmbH, and Novocure GmbH outside the submitted work. S.A. reports on Novocure GmbH, Actinium Pharmaceuticals, and Telix Pharmaceuticals shareholding. JD reports grants from Viewray Inc., grants from CRI (the Clinical Research Institute GmbH), grants from Accuray International Sari, grants from RaySearch Laboratories AB, grants from Vision RT Limited, grants from Merck Serono GmbH, grants from Astellas Pharma GmbH, grants from AstraZeneca GmbH, grants from Siemens Healthcare GmbH, grants from Solution Akademie GmbH, grants from Egomed PLC Surrey Research Park, grants from Quintiles GmbH, grants from Pharmaceutical Research Associates GmbH, grants from Boehringer Ingelheim Pharma GmbH&CoKG, grants from PTW-Freiburg Dr. Pychlau GmbH, and grants from Nanobiotix S.A, outside the submitted work.

Open Access This article is licensed under a Creative Commons Attribution 4.0 International License, which permits use, sharing, adaptation, distribution and reproduction in any medium or format, as long as you give appropriate credit to the original author(s) and the source, provide a link to the Creative Commons licence, and indicate if changes were made. The images or other third party material in this article are included in the article's Creative Commons licence, unless indicated otherwise in a credit line to the material. If material is not included in the article's Creative Commons licence and your intended use is not permitted by statutory regulation or exceeds the permitted use, you will need to obtain permission directly from the copyright holder. To view a copy of this licence, visit http://creativecommons.org/licenses/by/4.0/.

References

- Freebody J, Wegner EA, Rossleigh MA. 2-deoxy-2-((18)F)fluoro-D-glucose positron emission tomography/computed tomography imaging in paediatric oncology. World J Radiol. 2014;6(10):741– 55. https://doi.org/10.4329/wjr.v6.i10.741.
- Muheremu A, Junyi M, Amudong A, Ma Y, Niyazi M, Ou Y, et al. Positron emission tomography/computed tomography for osseous and soft tissue sarcomas: a systematic review of the literature and meta-analysis. Mol Clin Oncol. 2017;7(3):461–7. https://doi.org/ 10.3892/mco.2017.1329.
- Liu F, Zhang Q, Zhou D, Dong J. Effectiveness of 18 F-FDG PET/ CT in the diagnosis and staging of osteosarcoma: a meta-analysis of 26 studies. BMC Cancer. 2019;19(1):323. https://doi.org/10.1186/ s12885-019-5488-5.
- Elmanzalawy A, Vali R, Chavhan GB, Gupta AA, Omarkhail Y, Amirabadi A, et al. The impact of 18 F-FDG PET on initial staging and therapy planning of pediatric soft-tissue sarcoma patients. Pediatr Radiol. 2020;50(2):252–60. https://doi.org/10.1007/ s00247-019-04530-1.
- Gennaro N, Marrari A, Renne SL, Cananzi FCM, Quagliuolo VL, Di Brina L, et al. Multimodality imaging of adult rhabdomyosarcoma: the added value of hybrid imaging. Br J Radiol. 2020;93(1112): 20200250. https://doi.org/10.1259/bjr.20200250.

- Lindner T, Loktev A, Altmann A, Giesel F, Kratochwil C, Debus J, et al. Development of quinoline-based theranostic ligands for the targeting of fibroblast activation protein. J Nucl Med. 2018;59: 1415–22.
- Loktev A, Lindner T, Mier W, Debus J, Altmann A, Jäger D, et al. A tumor-imaging method targeting cancer-associated fibroblasts. J Nucl Med. 2018;59:1423–9.
- Siebermair J, Köhler MI, Kupusovic J, Nekolla SG, Kessler L, Ferdinandus J, et al. Cardiac fibroblast activation detected by Ga-68 FAPI PET imaging as a potential novel biomarker of cardiac injury/remodeling. J Nucl Cardiol. 2020. https://doi.org/10.1007/ s12350-020-02307-w.
- Kratochwil C, Flechsig P, Lindner T, Abderrahim L, Altmann A, Mier W, et al. ⁶⁸ Ga-FAPI PET/CT: tracer uptake in 28 different kinds of cancer. J Nucl Med. 2019;60(6):801–5. https://doi.org/10. 2967/jnumed.119.227967.
- Parghane RV, Basu S. Dual-time point 18 F-FDG-PET and PET/ CT for differentiating benign from malignant musculoskeletal lesions: opportunities and limitations. Semin Nucl Med. 2017;47(4): 373–91. https://doi.org/10.1053/j.semnuclmed.2017.02.009.
- Rettig WJ, Garin-Chesa P, Beresford HR, Oettgen HF, Melamed MR, Old LJ. Cell-surface glycoproteins of human sarcomas: differential expression in normal and malignant tissues and cultured cells. Proc Natl Acad Sci U S A. 1988;85(9):3110–4. https://doi.org/10. 1073/pnas.85.9.3110.
- Dohi O, Ohtani H, Hatori M, Sato E, Hosaka M, Nagura H, et al. Histogenesis-specific expression of fibroblast activation protein and dipeptidylpeptidase-IV in human bone and soft tissue tumours. Histopathology. 2009;55(4):432–40. https://doi.org/10.1111/j. 1365-2559.2009.03399.x.
- Ding L, Ye L, Xu J, Jiang WG. Impact of fibroblast activation protein on osteosarcoma cell lines in vitro. Oncol Lett. 2014;7(3): 699–704. https://doi.org/10.3892/ol.2014.1788.
- Giesel, F., Adeberg, S., Syed, M., Lindner T, Jimenez LD, Mavriopoulou E, Staudinger F, Tonndorf-Martini E, Regnery S, Rieken S, ElShafie R, Röhrich M, Flechsig P, Kluge A, Altmann A, Debus J, Haberkorn UA, Kratochwil C.: FAPI-74 PET/CT using either 18F-AlF or cold-kit 68Ga-labeling: biodistribution, radiation dosimetry and tumor delineation in lung cancer patients. J Nucl Med. 2020;jnumed.120.245084. https://doi.org/10.2967/jnumed. 120.245084.
- Giesel FL, Kratochwil C, Lindner T, Marschalek MM, Loktev A, Lehnert W, et al. 68Ga-FAPI PET/CT: biodistribution and preliminary dosimetry estimate of 2 DOTA-containing FAP-targeting agents in patients with various cancers. J Nucl Med. 2019;60(3): 386–92. https://doi.org/10.2967/jnumed.118.215913.
- Leal AL, Etchebehere M, Santos AO, Kalaf G, Pacheco EB, Amstalden EM, et al. Evaluation of soft-tissue lesions with (18)F-

FDG PET/CT: initial results of a prospective trial. Nucl Med Commun. 2014;35(3):252–9. https://doi.org/10.1097/MNM. 0000000000000041.

- Macpherson RE, Pratap S, Tyrrell H, Khonsari M, Wilson S, Gibbons M, et al. Retrospective audit of 957 consecutive 18 F-FDG PET-CT scans compared to CT and MRI in 493 patients with different histological subtypes of bone and soft tissue sarcoma. Clin Sarcoma Res. 2018;8:9. https://doi.org/10.1186/s13569-018-0095-9 eCollection 2018.
- Iagaru A, Quon A, McDougall IR, Ghambir SS. F-18 FDG PET/CT evaluation of osseous and soft tissue sarcomas. Clin Nucl Med. 2006;31(12):754–60. https://doi.org/10.1097/01.rlu.0000246846. 01492.31.
- Zhang L, Yang L, Xia ZW, Yang SC, Li WH, Liu B, et al. The role of fibroblast activation protein in progression and development of osteosarcoma cells. Clin Exp Med. 2020;20(1):121–30. https://doi. org/10.1007/s10238-019-00591-6.
- Liu F, Qi L, Liu B, Zhang H, Che DH, Cao JY, et al. Fibroblast activation protein overexpression and clinical implications in solid tumors: a meta-analysis. PLoS One. 2015;10(3):e0116683. https:// doi.org/10.1371/journal.pone.0116683.
- Yuan D, Liu B, Liu K, Zhu G, Dai Z, Xie Y. Overexpression of fibroblast activation protein and its clinical implications in patients with osteosarcoma. J Surg Oncol. 2013;108(3):157–62. https://doi. org/10.1002/jso.23368.
- 22. Busek P, Mateu R, Zubal M, Kotackova L, Sedo A. Targeting fibroblast activation protein in cancer prospects and caveats. Front Biosci (Landmark Ed). 2018;23:1933–68.
- Tap WP, Papai Z, Van Tine BA, Attia S, Ganjoo KN, Jones RL, et al. Doxorubicin plus evofosfamide versus doxorubicin alone in locally advanced, unresectable or metastatic soft-tissue sarcoma (TH CR-406/SARC021): an international, multicentre, open-label, randomised phase 3 trial. Lancet Oncol. 2017;18(8):1089–103. https://doi.org/10.1016/S1470-2045(17)30381-9.
- Lochner J, Menge F, Vassos N, Hohenberger P, Kasper B. Prognosis of patients with metastatic soft tissue sarcoma: advances in recent years. Oncol Res Treat. 2020;43(11):613–9. https://doi. org/10.1159/000509519.
- Kratochwil C, Giesel FL, Rathke H, Fink R, Dendl K, Debus J, et al. [153 Sm]Samarium-labeled FAPI-46 radioligand therapy in a patient with lung metastases of a sarcoma. Eur J Nucl Med Mol Imaging. 2021. https://doi.org/10.1007/s00259-021-05273-8.

Publisher's note Springer Nature remains neutral with regard to jurisdictional claims in published maps and institutional affiliations.