Original Article | Gastrointestinal Imaging

https://doi.org/10.3348/kjr.2018.19.5.930 pISSN 1229-6929 · eISSN 2005-8330 Korean J Radiol 2018;19(5):930-937



Role of CT in Differentiating Malignant Focal Splenic Lesions

Siwon Jang, MD¹, Jung Hoon Kim, MD^{1, 2}, Bo Yun Hur, MD³, Su Joa Ahn, MD¹, Ijin Joo, MD¹, Min Ju Kim, MD³, Joon Koo Han, MD^{1, 2}

¹Department of Radiology, Seoul National University Hospital, Seoul 03080, Korea; ²Institute of Radiation Medicine, Seoul National University College of Medicine, Seoul 03080, Korea; ³Department of Radiology, National Cancer Center, Goyang 10408, Korea

Objective: The purpose of this study was to asses the CT findings and clinical features differentiating malignant from benign focal splenic lesions.

Materials and Methods: Among 673 patients with splenectomy, we included 114 patients with pathologically confirmed focal splenic lesions (malignant = 66, benign = 48). Two radiologists retrospectively assessed CT findings including: size, number, solid component, margin, wall, calcification, contrast-enhancement, lymph node (LN) enlargement and possible malignancy. We assessed clinical features including age, sex, underlying malignancy, fever, and leukocytosis. Multivariate logistic regression analysis was performed to identify significant predictors of malignant lesion. We used receiver operating curve analysis for determination of diagnostic performance.

Results: Common findings of malignant lesions include enhanced, mainly solid, ill-defined margin, absence of splenomegaly, absence of the wall, absence of calcification, LN enlargement, and presence of underlying malignancy (p < 0.05). Among them, mainly solid features (odds ratio [OR], 39.098, p = 0.007), LN enlargement (OR, 6.326, p = 0.005), and presence of underlying malignancy (OR, 8.615, p = 0.001) were significant predictors of malignancy. The mean size of benign splenic lesions (5.8 ± 3.3 cm) was larger than that of malignant splenic lesions (4.0 ± 3.4 cm). Diagnostic performance of CT findings by two reviewers using receiver operating characteristic curve analysis for differentiation of malignant lesions was 0.856 and 0.893, respectively.

Conclusion: Solid nature of the splenic mass on CT images, LN enlargement, and presence of underlying malignancy are significant predictors of malignant splenic lesion.

Keywords: Spleen; Splenic diseases; Splenectomy; Computed tomography; Malignancy

Received August 23, 2017; accepted after revision March 2, 2018. **Corresponding author:** Jung Hoon Kim, MD, Department of Radiology and Institute of Radiation Medicine, Seoul National University College of Medicine, 101 Daehak-ro, Jongno-gu, Seoul 03080, Korea.

This is an Open Access article distributed under the terms of the Creative Commons Attribution Non-Commercial License (https://creativecommons.org/licenses/by-nc/4.0) which permits unrestricted non-commercial use, distribution, and reproduction in any medium, provided the original work is properly cited.

INTRODUCTION

A wide range of splenic lesions may be encountered in clinical practice. Although most of the incidentally detected splenic lesions are benign (1, 2), differential diagnosis of benign and malignant lesions is still a radiological challenge due to overlapping imaging features (3-5). According to previous reports, truly incidental splenic lesions in trauma patients were indeed mostly benign (6, 7). However, since most of the patients with splenic lesions

[•] Tel: (822) 2072-1969 • Fax: (822) 743-6385

[•] E-mail: jhkim2008@gmail.com

who undergo abdominal CT scans manifest various types of underlying disease including malignancy, it is essential to provide reasonable differential diagnosis for appropriate management. In addition, ultrasound-guided splenic biopsy may not always be an option because of the risk of bleeding or poor sonic window (8). Further, cost-effectiveness should be considered before suggesting additional imaging studies such as magnetic resonance (MR) imaging or positron emission tomography (PET). Therefore, optimal management plan requires the maximum possible information based on the CT scans and patient's medical records.

Several studies have investigated radiological findings of splenic lesions. A few studies focused on specific pathologies such as splenic cysts, hematologic malignancies or vascular tumors (9-12). Others assessed the value of supplemental MR imaging or PET/CT examination for the evaluation of splenic lesions (4, 13-15). Several studies have also discussed the role of CT findings of the spleen to establish guidelines for interpretation and management (1, 16). However, to our knowledge, no study has comprehensively reviewed both clinical and imaging findings with proven pathological diagnosis of focal splenic lesions. Therefore, the purpose of this study was to assess key CT findings and clinical features to differentiate malignant from benign focal splenic lesions in patients with pathologically confirmed focal splenic lesion.

MATERIALS AND METHODS

Study Population

This retrospective study was approved by the Institutional Review Boards of Seoul National University Hospital (IRB No. 1604-144-758) and National Cancer Center (NCC2016-0116), and the requirement for informed consent was waived. We reviewed medical, pathology, and radiology databases of two tertiary referral hospitals from August 2003 to May 2015 and found 673 patients who had undergone total splenectomy. We excluded 1) patients who did not have any pathological findings for spleen (n = 203); 2) patients whose splenic pathology was attributed to a direct extension of extrasplenic lesion (n = 205); 3) patients who had diffuse splenic lesion such as idiopathic thrombocytopenic purpura, hemolytic anemia, or hereditary spherocytosis (n = 137); and 4) patients who did not have any focal splenic lesion detected on CT scan (n = 14). Finally, a total of 114 patients who had pathologically proven focal splenic lesions detected on preoperative CT were included in the final cohort (male:female = 44:70; age range, 12–79 years; mean age, 51.8 years). CT scans were obtained at a mean of 38 days (range, 1-384 days) prior to surgery. Figure 1 shows the flowchart of this study population.

CT Examination

Various types of multidetector computed tomography

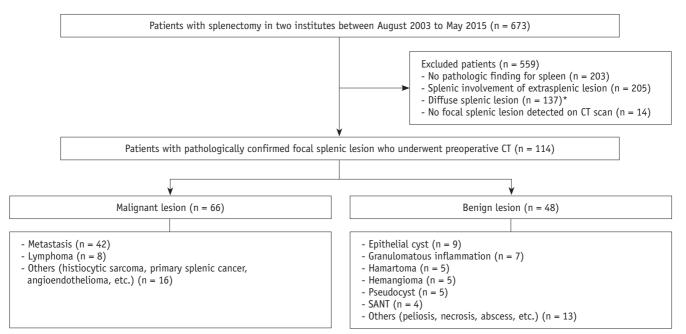

Fig. 1. Illustrated flow charts of patient enrollment. *Examples include idiopathic thrombocytic purpura, hemolytic anemia, hereditary spherocytosis, diffuse lymphoproliferative disease, etc. SANT = sclerosing angiomatoid nodular transformation

Korean Journal of Radiology

Table 1. Summary of CT Parameters of according to CT Scanners

-		-					
Parameter	Aquilion	Brilliance	LightSpeed VCT	Sensation	LightSpeed Pro	Mx8000	LightSpeed
	(n = 7)	(n = 22)	(n = 14)	(n = 18)	(n = 13)	(n = 7)	(n = 7)
No. of channels	320	64	64	16	16	16	8
Section collimation*	320 x 0.5	64 x 0.625	64 x 0.625	16 x 0.75	16 x 0.75	16 x 0.75	8 x 1.25
Section thickness (mm)	3–5	2.5-5	2.5-5	3–5	3–5	3–5	2.5-5
Reconstruction interval	2–3	2–3	2–3	2–3	2–3	2–3	2–3
Pitch	1	1	1	1-1.5	0.875	1-1.5	0.875
Rotation time (sec)	0.5	0.5	0.5	0.5	0.5	0.5	0.5
Tube voltage (kVp)	120	120	120	120	120	120	120
Matrix	512 x 512	512 x 512	512 x 512	512 x 512	512 x 512	512 x 512	512 x 512

Tube current is adjusted using automatic tube current modulation. *Number of detector rows times section thickness (mm).

scanners with 8-320 channels were used to screen patients in the two hospital databases. Commonly used multidetector CT scanners include: an 8-channel scanner (LightSpeed Ultra, GE Healthcare, Milwaukee, WI, USA, [n = 7]), a 16-channel scanner (Sensation 16, Siemens, Forchheim, Germany, [n = 18]; LightSpeed Pro 16, GE Healthcare, [n = 13]; Mx8000, Philips Medical Systems, Best, the Netherlands, [n = 7]), 64-channel and 320-channel scanners (Brilliance 64, Philips Medical Systems, [n = 22]; LightSpeed VCT, GE Healthcare, [n = 14]; Aquilion, Toshiba Medical Systems, Otawara, Japan, [n = 7]). Table 1 summarizes the CT parameters of popular CT scanners. All of the CT images included portal venous phase, which was used to evaluate splenic lesions. The portal venous scans were acquired at fixed delays (70-80 seconds) after the administration of 1.5–2.0 mL per kilogram of body weight of nonionic contrast material at a rate of 2.0–3.5 mL/sec with a pump (Multilevel CT; Medrad, Indianola, PA, USA) via an 18-gauge catheter placed in a peripheral vein.

CT Image Analysis

Two radiologists, each with seven and five years of experience in abdominal radiology, reviewed the CT images. The radiologists were aware of patient's clinical information including underlying history of malignancy, and were blinded to histopathological results. Initially, the following CT findings were independently determined by each reviewer: size of the spleen and size of the focal lesion, number of lesions, distinct margin (well-defined vs. ill-defined), nature of the mass (mainly solid vs. mainly cystic), presence of the wall, calcification, enhancement pattern (none vs. homogeneous vs. heterogeneous), and lymph node (LN) enlargement. Splenomegaly was defined as the longest splenic length exceeding 12 cm. Maximal diameter of the largest focal lesion was measured in two dimensions on axial images. The lesions were categorized into single, multiple (defined as two or more focal nodular lesions regardless of their size), and miliary (defined as wide dissemination of subcentimeter nodular lesions). The margin was regarded as well-defined if the focal lesion was sharply demarcated with an abrupt transition between the lesion and surrounding tissue. In order to fulfill the criteria, at least 75% of the margin must be distinct. Focal lesions were divided into mainly solid and cystic groups, based on 50% of the lesion volume as the standard. When assessing the nature of the focal lesion, we considered the proportion of solid and cystic portions in each axial image. When assessing LN enlargement, the short-axis diameter was measured and the cut-off value was 10 mm. For statistical analysis, another radiologist with 17 years of experience combined the two data sets and decided the results for further analysis after reviewing images. At the end of CT image analysis, each reviewer graded the possibility of malignancy on a 5-point scale. Reviewers were blinded to histopathological results, and scoring was based on their clinical experience and the patient's clinical information including underlying history of malignancy. Score 1 indicated definitely benign; score 2, probably benign; score 3, indeterminate; score 4, probably malignant; and score 5, definitely malignant. The diagnostic criteria for malignant splenic lesions were based on previous reports (5, 8, 11, 15, 17, 18), i.e., if a mass showed multiple, ill-defined, solid, hypovascular, heterogeneous or progressive enhancement patterns with LN enlargement and underlying history of malignancy, it was assigned a score of 5. If a splenic lesion showed only some of the features described above with underlying history of malignancy, it was scored 4. If a splenic lesion only showed some of the features including single, well-defined, mainly cystic, none or homogeneous contrast-enhancement patterns without underlying history of malignancy, it was rated 1 or 2, according to the subjective

judgment. In addition to CT images, patient's underlying history of malignancy, presence of fever (axillary or otic temperature \ge 37.2°C, or oral temperature \ge 37.7°C), and white blood cell count was determined according to the electronic medical records. Leukocytosis was diagnosed by white blood cell counts greater than 11000/mm³.

Statistical Analysis

Each of the different CT findings involving benign and malignant focal splenic lesions was compared using multivariate logistic regression analysis, followed by a series of univariate analyses to identify significant predictors of malignant focal splenic lesions. First, univariate analysis was performed with each clinical feature and CT finding, and only variables with p values < 0.05 were selected as input variables for multivariate analysis. Interobserver agreement was calculated using interobserver correlation coefficient, kappa and weighted Cohen's kappa statistics. Kappa values \leq 0.40 indicated poor agreement; 0.41–0.60, moderate agreement; 0.61-0.80, substantial agreement; and \geq 0.80, almost perfect agreement. Diagnostic performance was analyzed by these two reviewers using receiver operating characteristic analysis. All statistical analyses were performed using commercially available software (SPSS 21 for Windows; IBM Corp., Armonk, NY, USA). A p value of less than 0.05 indicated significant difference.

RESULTS

Of the 114 patients evaluated, 48 showed benign lesions including epithelial cysts (n = 9), granulomatous inflammation (n = 7), hamartomas (n = 5), hemangiomas (n = 5), pseudocysts (n = 5), sclerosing angiomatoid nodular transformation (n = 4), and others such as necrosis

Table 2. Types of Underlying Malignancy for Patients withBenign or Malignant Focal Splenic Lesions

Benign (n = 15)		Malignant (n = 59))
Hematologic malignancy*	4	Gynecologic cancer [†]	24
Gynecologic cancer [†]	3	AGC	6
AGC	2	HCC	6
Others	6	Colorectal cancer	5
		Lymphoma	5
		Lung cancer	2
		Others	11

*Includes acute myeloid leukemia, myelodysplastic syndrome, and idiopathic myelofibrosis, [†]Includes ovarian cancer, salpinx cancer, and endometrioid adenocarcinoma. AGC = advanced gastric cancer, HCC = hepatocellular carcinoma or abscess (n = 13). By contrast, 66 malignant lesions included splenic metastasis (n = 42), direct involvement of intraperitoneal seeding (n = 11), lymphoma (n = 8) and other types of malignancies (n = 5) including histiocytic

Table 3. Comparison of Clinical and CT Finding of Benign and Malignant Focal Splenic Lesions

Variables	Benign (n = 48)	Malignancy (n = 66)	Р	Kappa*
Clinical finding, n (%)				
Age			0.001	
Median (range)	45 (19–79)	57 (12–74)		
Sex		, ,	0.416	
Male	20 (41.7)	24 (36.4)		
Female	28 (58.3)	42 (63.6)		
Underlying malignancy	y		0.000	
Absence	33 (68.8)	7 (10.6)		
Presence	15 (31.3)	59 (89.4)		
Fever			0.489	
Absence	43 (89.6)	62 (93.9)		
Presence	5 (10.4)	4 (6.1)		
Leukocytosis	. ,		0.308	
Absence	45 (93.8)	65 (98.5)		
Presence	3 (6.3)	1 (1.5)		
CT findings, n (%)				
Splenomegaly			0.02	
Absence	29 (60.4)	53 (80.3)		
Presence	19 (39.6)	13 (19.7)		
Number	. ,		0.230	
Single	34 (70.8)	52 (78.8)		
Multiple	12 (25.0)	13 (19.7)		
Miliary	2 (4.2)	1 (1.5)		
Margin			0.014	0.490
Ill-defined	13 (27.1)	33 (50.0)		
Well-defined	35 (72.9)	33 (50.0)		
Wall			0.009	0.431
Absence	18 (37.8)	41 (62.1)		
Presence	30 (62.5)	25 (37.9)		
Nature			0.000	0.931
Mainly solid	19 (39.6)	63 (95.5)		
Mainly cystic	29 (60.4)	3 (4.5)		
Calcification			0.001	0.899
Absence	34 (70.8)	62 (93.9)		
Presence	14 (29.3)	4 (6.1)		
Enhancement	. ,		0.000	0.531
None	23 (47.9)	2 (3.0)		
Homogeneous	6 (12.5)	7 (10.6)		
Heterogeneous	19 (39.6)	57 (86.4)		
LN enlargement			0.000	0.954
Absence	39 (81.3)	23 (34.8)		
Presence	9 (18.8)	43 (65.2)		

*Unweighted kappa value. LN = lymph node



Jang et al.

Korean Journal of Radiology

sarcoma (n = 2), primary splenic cancer (n = 1), follicular dendritic cell tumor (n = 1), and angioendothelioma (n = 1).

Clinical Features of Benign and Malignant Focal Splenic Lesions

Among the 114 patients, 74 patients (64.9%) had underlying malignant disease. Presence of underlying malignancy was significantly more common in patients with malignant focal splenic lesions (p < 0.05). Underlying malignancy was detected in 59 patients (89.4%) carrying 66 malignant focal splenic lesions compared with only 15 patients (31.3%) harboring 48 benign focal splenic lesions. Table 2 summarizes underlying malignancy for patients with benign or malignant focal splenic lesions. Patient's age was a significant factor in differentiating benign from malignant splenic lesions (p = 0.001). However, sex, presence of fever or leukocytosis were not significant factors distinguishing benign from malignant splenic lesions (p = 0.416, p = 0.489, and p = 0.308, respectively).

CT Findings of Benign and Malignant Focal Splenic Lesions

Table 3 summarizes clinical and CT findings of benign and malignant focal splenic lesions. Common imaging findings diagnostic of malignant splenic lesions compared with benign lesions were absence of splenomegaly (80.3% vs. 60.4%, p = 0.02), ill-defined margin (50.0% vs. 27.1%, p = 0.014), absence of wall (62.1% vs. 37.8%, p = 0.009), mainly solid nature (95.5% vs. 39.6%, p = 0.000), absence of calcification (93.9% vs. 70.8%, p = 0.001), presence of contrast enhancement (97.0% vs. 52.1%, p = 0.001) (Fig. 2), and LN enlargement (65.2% vs. 18.8%, p = 0.000). Interobserver correlation coefficient for the length measurement was 0.957 (p < 0.001) for the spleen size and 0.992 (p < 0.001) for the lesion diameter. Kappa values for each CT imaging feature ranged from 0.431 to 0.954,

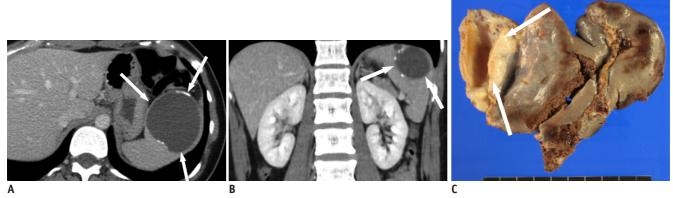

Fig. 2. 30-year-old female patient with epithelial cyst. She had incidental splenic lesion detected during routine examination. **A, B.** Axial and coronal contrast-enhanced CT images show 6.3 cm well-defined cystic mass (arrows) with surrounding wall and multifocal calcifications. Splenic size was 9.5 cm, and patient had no fever or leukocytosis. **C.** Surgical specimen shows smooth inner surface of epithelial cyst (arrows).

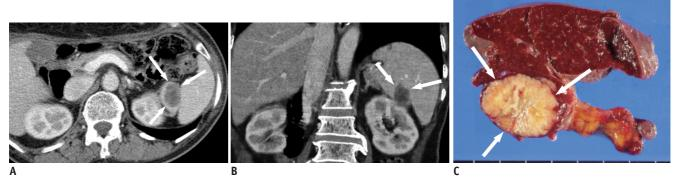

Fig. 3. 66-year-old female patient with splenic metastasis. She had history of subtotal gastrectomy due to advanced gastric cancer. **A, B.** Axial and coronal contrast-enhanced CT images show 2.9 cm ill-defined solid mass (arrows) with heterogeneous enhancement. There was no wall or calcification. Splenic size was 9.1 cm, and patient did not have fever or leukocytosis. **C.** Surgical specimen shows yellowish solid mass (arrows) in spleen.

Table 4. Important CT or Clinical Features for Prediction of Malignant Focal Splenic Lesions

Variables		Multivariable			
Variable	25	OR	95% CI	Р	
Nature	Mainly solid	39.098	2.680-570.392	0.007	
Combined LN enlargement	Presence	6.326	1.740-23.001	0.005	
Underlying malignancy	Presence	8.615	2.322-31.966	0.001	

CI = confidence interval, OR = odds ratio

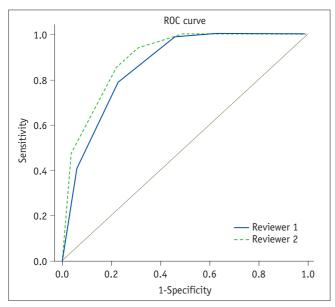

Fig. 4. Comparison of ROC curves predicting malignant focal splenic lesions according to reviewers 1 and 2. Areas under ROC curve were 0.856 with reviewer 1 and 0.893 with reviewer 2. ROC = receiver operating characteristic

suggesting moderate to very good agreement. Multivariate analysis using p < 0.25 revealed mainly solid nature (odds ratio [OR], 39.098, p = 0.007) (Fig. 3), LN enlargement (OR, 6.326, p = 0.005), and presence of underlying malignancy (OR, 8.615, p = 0.001) as significant predictors for malignant focal splenic lesions. Table 4 summarizes important features predicting malignant focal splenic lesions.

Benign focal splenic lesions were significantly larger than malignant focal splenic lesions (p = 0.004). The mean size of benign focal splenic lesions was 5.8 ± 3.3 cm. Conversely, the mean size of malignant focal splenic lesions was 4.0 ± 3.4 cm. A threshold of 4.25 cm yielded a sensitivity of 66.7% and specificity of 72.7% in distinguishing benign and malignant lesions.

Diagnostic performance for differentiation of malignant focal splenic lesions were 0.856 by reviewer 1 and 0.893 by reviewer 2 (Fig. 4) with no significant difference between the two reviewers (p > 0.05). Interobserver agreement in the evaluation of the splenic focal lesions was substantial, based on a 5-point scale (weighted $\kappa = 0.541-0.727$).

DISCUSSION

In our study, based on the CT features, the diagnostic performances of two observers for differentiation of malignant focal splenic lesions were 0.856 and 0.893. The common CT findings for the malignant splenic lesions were absence of splenomegaly, ill-defined margin, absence of wall, mainly solid nature, absence of calcification, and presence of contrast enhancement. Based on the clinical and CT features, the presence of underlying malignancy (OR, 15.017, p = 0.001) and mainly solid nature (OR, 7.428, p = 0.005) were two important features suggesting malignant splenic lesions.

According to previous reports, history of underlying malignancy and several image findings were useful for differentiation of malignant splenic lesions. Pugalenthi et al. (19) reported that up to 90% of the patients with malignant splenic lesions had a previous history of cancer, among patients who underwent a splenectomy. Another study suggested that hypodense, ill-defined, and contrastenhancing lesions on contrast-enhanced CT images in patients with known malignancies need to be regarded as splenic metastases until proven otherwise (17). Even though most of the multiple metastases suggest widespread disease before splenic involvement, a CT finding of multiple splenic masses was the sole manifestation of metastatic disease in 5% of cancer patients (20). Therefore, it is necessary to carefully review not only CT findings, but also the underlying malignancy in cases of splenic lesions. Our study results are consistent with previous studies, which demonstrated the importance of underlying malignancy when evaluating splenic lesions.

In our study, focal splenic lesions with solid portions constituting more than 50% of lesion volume were more likely to be malignant, which was consistent with previous studies. Warshauer and Hall (18) divided solitary splenic lesions into two groups: predominantly cystic and predominantly solid. The predominantly solid lesions

Korean Journal of Radiology

encompassed diverse pathologies, including malignant tumors. Malignant lesions also manifest as single or multiple cystic masses (21). However, most splenic cystic lesions are non-neoplastic lesions such as congenital cysts, post-traumatic pseudocysts, pancreatic pseudocyst and parasitic cysts (22).

In our study, the mean size of benign splenic lesions (5.8 \pm 3.3 cm) was larger than that of malignant splenic lesions $(4.0 \pm 3.4 \text{ cm})$. Although there is a paucity of literature regarding size criteria of focal splenic lesions, larger diameters usually represent aggressive nature. Heller et al. (1) suggests that in a patient with a history of primary neoplasm with a tendency to metastasize to the spleen, an incidentally discovered splenic lesion > 1 cm should be suspected as a metastasis. However, because our study included patients who had undergone total splenectomy, only benign lesions which were large enough to be symptomatic were resected, thus increasing the average diameter of benign splenic lesions. Further, a number of patients with underlying malignancy undergo routine followup CT imaging, which resulted in early detection of splenic metastasis before it was enlarged.

Our study has several limitations. First, CT scanners and examination protocols were not uniform. Although we standardized the scan phase to portal venous phase, differences between scanners and protocols remained. Second, we only included patients who had undergone total splenectomy. In fact, a few patients with splenic masses do not undergo surgical resection if imaging findings strongly suggest benign cystic lesions (23). Similarly, patients who have known malignancy do not necessarily undergo splenectomy if splenic lesions are likely to be metastases. In addition, traumatic injuries, vascular disorders, or inflammatory diseases, which do not mainly depend on surgical treatment, were not evaluated. Third, only focal splenic lesions were assessed, thus excluding diseases with diffuse splenic involvement or with isolated splenomegaly. In our study, frequencies of primary malignancies varied from previously reported data, with only a small number of lymphoma patients (n = 5). Lymphoma is the most common splenic malignancy, and the most common finding of splenic involvement in lymphoma is homogeneous enlargement (24). Since we only included focal splenic lesions in the study population, many cases of lymphomas, which only presented as splenomegaly may have been excluded from the beginning. It is also unusual that gynecologic cancers are the single most common type of primary malignancy

for splenic metastasis. Previous studies reported that common primary sources of splenic metastasis are breast, lung, colorectal, and ovarian carcinomas and melanomas in cases of multivisceral cancer, and colorectal and ovarian carcinomas in cases of solitary splenic lesion (25). This discrepancy may be due to different surgical indications for splenectomy among institutions. Fourth, only CT images were evaluated as the single imaging modality. MRI, fluorodeoxyglucose PET or microbubble-enhanced sonography facilitate improved characterization of splenic lesions (13, 26).

In conclusion, CT findings and clinical features are useful to differentiate benign from malignant splenic lesions, which are characterized by mainly solid nature of the splenic mass and presence of underlying malignancy. Our results can be used to predict malignancy of the focal splenic lesions detected on CT and facilitate further management and surgical planning.

REFERENCE

- 1. Heller MT, Harisinghani M, Neitlich JD, Yeghiayan P, Berland LL. Managing incidental findings on abdominal and pelvic CT and MRI, part 3: white paper of the ACR Incidental Findings Committee II on splenic and nodal findings. *J Am Coll Radiol* 2013;10:833-839
- Hegenscheid K, Seipel R, Schmidt CO, Völzke H, Kühn JP, Biffar R, et al. Potentially relevant incidental findings on research whole-body MRI in the general adult population: frequencies and management. *Eur Radiol* 2013;23:816-826
- Goerg C, Schwerk WB, Goerg K. Splenic lesions: sonographic patterns, follow-up, differential diagnosis. *Eur J Radiol* 1991;13:59-66
- Mainenti PP, Iodice D, Cozzolino I, Segreto S, Capece S, Sica G, et al. Tomographic imaging of the spleen: the role of morphological and metabolic features in differentiating benign from malignant diseases. *Clin Imaging* 2012;36:559-567
- 5. Robertson F, Leander P, Ekberg O. Radiology of the spleen. *Eur Radiol* 2001;11:80-95
- Paluska TR, Sise MJ, Sack DI, Sise CB, Egan MC, Biondi M. Incidental CT findings in trauma patients: incidence and implications for care of the injured. *J Trauma* 2007;62:157-161
- Ekeh AP, Walusimbi M, Brigham E, Woods RJ, McCarthy MC. The prevalence of incidental findings on abdominal computed tomography scans of trauma patients. *J Emerg Med* 2010;38:484-489
- Jang KM, Kim SH, Hwang J, Lee SJ, Kang TW, Lee MW, et al. Differentiation of malignant from benign focal splenic lesions: added value of diffusion-weighted MRI. AJR Am J Roentgenol



2014;203:803-812

- 9. Urrutia M, Mergo PJ, Ros LH, Torres GM, Ros PR. Cystic masses of the spleen: radiologic-pathologic correlation. *Radiographics* 1996;16:107-129
- Saboo SS, Krajewski KM, O'Regan KN, Giardino A, Brown JR, Ramaiya N, et al. Spleen in haematological malignancies: spectrum of imaging findings. *Br J Radiol* 2012;85:81-92
- 11. Ferrozzi F, Bova D, Draghi F, Garlaschi G. CT findings in primary vascular tumors of the spleen. *AJR Am J Roentgenol* 1996;166:1097-1101
- Abbott RM, Levy AD, Aguilera NS, Gorospe L, Thompson WM. From the archives of the AFIP: primary vascular neoplasms of the spleen: radiologic-pathologic correlation. *Radiographics* 2004;24:1137-1163
- Metser U, Miller E, Kessler A, Lerman H, Lievshitz G, Oren R, et al. Solid splenic masses: evaluation with 18F-FDG PET/CT. J Nucl Med 2005;46:52-59
- Gaetke-Udager K, Wasnik AP, Kaza RK, Al-Hawary MM, Maturen KE, Udager AM, et al. Multimodality imaging of splenic lesions and the role of non-vascular, image-guided intervention. *Abdom Imaging* 2014;39:570-587
- 15. Elsayes KM, Narra VR, Mukundan G, Lewis JS Jr, Menias CO, Heiken JP. MR imaging of the spleen: spectrum of abnormalities. *Radiographics* 2005;25:967-982
- Berland LL. Overview of white papers of the ACR incidental findings committee ii on adnexal, vascular, splenic, nodal, gallbladder, and biliary findings. J Am Coll Radiol 2013;10:672-674
- 17. Karlo CA, Stolzmann P, Do RK, Alkadhi H. Computed tomography of the spleen: how to interpret the hypodense lesion. *Insights Imaging* 2013;4:65-76

- Warshauer DM, Hall HL. Solitary splenic lesions. Semin Ultrasound CT MR 2006;27:370-388
- 19. Pugalenthi A, Bradley C, Gonen M, Do KG, Strong V, Jarnagin W, et al. Splenectomy to treat splenic lesions: an analysis of 148 cases at a cancer center. *J Surg Oncol* 2013;108:521-525
- Kamaya A, Weinstein S, Desser TS. Multiple lesions of the spleen: differential diagnosis of cystic and solid lesions. Semin Ultrasound CT MR 2006;27:389-403
- 21. Rabushka LS, Kawashima A, Fishman EK. Imaging of the spleen: CT with supplemental MR examination. *Radiographics* 1994;14:307-332
- Kaza RK, Azar S, Al-Hawary MM, Francis IR. Primary and secondary neoplasms of the spleen. *Cancer Imaging* 2010;10:173-182
- Johnson PT, Horton KM, Megibow AJ, Jeffrey RB, Fishman EK. Common incidental findings on MDCT: survey of radiologist recommendations for patient management. J Am Coll Radiol 2011;8:762-767
- 24. Palas J, Matos AP, Ramalho M. The spleen revisited: an overview on magnetic resonance imaging. *Radiol Res Pract* 2013;2013:219297
- Compérat E, Bardier-Dupas A, Camparo P, Capron F, Charlotte F. Splenic metastases: clinicopathologic presentation, differential diagnosis, and pathogenesis. *Arch Pathol Lab Med* 2007;131:965-969
- 26. Stang A, Keles H, Hentschke S, von Seydewitz CU, Dahlke J, Malzfeldt E, et al. Differentiation of benign from malignant focal splenic lesions using sulfur hexafluoride-filled microbubble contrast-enhanced pulse-inversion sonography. *AJR Am J Roentgenol* 2009;193:709-721