# Journal of Ayurveda and Integrative Medicine 8 (2017) 7-12

Contents lists available at ScienceDirect

# Journal of Ayurveda and Integrative Medicine

journal homepage: http://elsevier.com/locate/jaim

# Original Research Article (Experimental)

Evaluation of hepatoprotective potential of *Erythrina indica* leaves against antitubercular drugs induced hepatotoxicity in experimental rats



J-AIN

# Mohd Mujahid <sup>a, \*</sup>, Talib Hussain <sup>a, b, \*</sup>, Hefazat Hussain Siddiqui <sup>a</sup>, Arshad Hussain <sup>a</sup>

<sup>a</sup> Department of Pharmacology, Faculty of Pharmacy, Integral University, Lucknow 226026, Uttar Pradesh, India <sup>b</sup> Department of Pharmacology and Toxicology, College of Pharmacy, University of Hail, P.O. Box 2440, Hail, Saudi Arabia

#### ARTICLE INFO

Article history: Received 17 May 2016 Received in revised form 15 September 2016 Accepted 17 October 2016

AYURVEDA

TRANSDISCIPLINARY

Keywords: Erythrina indica Anti-tubercular drugs Hepatoprotective Anti-oxidant

# ABSTRACT

*Background: Erythrina indica* Lam. traditionally used in the treatment of laxative, diuretic, worm infestation, liver ailment and joints pain.

*Objective:* To evaluate the antihepatotoxic potential of *Erythrina indica* against isoniazid (INH) and rifampicin (RIF) induced hepatotoxicity in rats.

*Methods and material:* Liver toxicity was induced by antitubercular drugs (INH+ RIF) at dose level of 50 mg/kg each, p.o for 28 days. 50% methanolic extract of *Erythrina indica* (100 and 200 mg/kg) were administered orally once daily for 28 days. The hepatoprotective activity was assessed using various biochemical parameters SGOT, SGPT, ALP, bilirubin, total protein, albumin and LDH. Meanwhile, *in vivo* antioxidant activities as SOD, CAT, GSH and, LPO were measured in liver homogenate also histological examinations were carried out to assess hepatoprotective activity.

*Statistical analysis used:* The values were subjected to one way analysis of variance (ANOVA) followed by Tukey multiple compare test. Results were considered statistically significant when P < 0.05.

*Results:* Obtained results demonstrated that the treatment with *Erythrina indica* (*E. indica*) significantly prevented drug induced increase in serum levels of hepatic enzymes. Furthermore, *Erythrina indica* significantly reduced the lipid peroxidation (P < 0.01 tp P < 0.001) in the liver tissue and restored activities of defense antioxidant enzymes GSH ( $2.15 \pm 0.08$  to  $2.48 \pm 0.99$ ; P < 0.05), SOD ( $2.69 \pm 0.752$  to  $3.712 \pm 0.056$ ; P < 0.05 to P < 0.01) and CAT ( $10.20 \pm 0.58$  to  $12.59 \pm 0.42$ ; P < 0.05 to P < 0.001) towards normal. Histopathology of liver tissue showed that *Erythrina indica* attenuated the hepatocellular necrosis, regeneration and repair of cells toward normal.

*Conclusion:* The results of this study strongly indicate the protective effect of *Erythrina indica* against liver injury which may be attributed to its hepatoprotective activity, and there by scientifically support its traditional use.

© 2016 Transdisciplinary University, Bangalore and World Ayurveda Foundation. Publishing Services by Elsevier B.V. This is an open access article under the CC BY-NC-ND license (http://creativecommons.org/licenses/by-nc-nd/4.0/).

# 1. Introduction

*Erythrina indica* Lam. (Family: Papilionaceae) is a medium sized tree widely distributed throughout India. Traditionally, its leaves are used as laxative, diuretic, emmenagogue, galactagogue and also used in the treatment of worm infestation, liver ailment and joints pain [1-3]. Phytochemically, *E. indica* contain alkaloids

\* Corresponding authors. Department of Pharmacology, Faculty of Pharmacy, Integral University, Lucknow 226026, Uttar Pradesh, India.

E-mail address: mujahidiu@gmail.com (M. Mujahid).

(N-norprotosinomenine, protosinomenine, erysodienone, 3erythroidine, erysopine, erythraline, etc.), sterols (campesterol,  $\beta$ sitosterol,  $\beta$ -amyrin), isoflavones (indicanines D and E) and flavonoids include apigenin, genkwanin, iso-vitexin, swertisin, saponarin [4–6].

Earlier scientific investigation of *E. indica* showed that the crude extract has anti-osteoporotic, cytotoxic, cardiovascular, central nervous system effect, anthelmintic, analgesic, antiulcer, antioxidant, and diuretic activity [7].

Liver is the most important organ concerned with the biochemical activities in the human body. It regulates many important metabolic functions and hepatic injury is associated with alteration of these metabolic functions [8].

http://dx.doi.org/10.1016/j.jaim.2016.10.005

Peer review under responsibility of Transdisciplinary University, Bangalore.

<sup>0975-9476/© 2016</sup> Transdisciplinary University, Bangalore and World Ayurveda Foundation. Publishing Services by Elsevier B.V. This is an open access article under the CC BY-NC-ND license (http://creativecommons.org/licenses/by-nc-nd/4.0/).

Severe liver diseases are one of the most serious health problems in the world today and are characterized by a progressive evolution from steatosis to chronic hepatitis, fibrosis, cirrhosis, hepatocellular carcinoma and their prevention and treatment options still remain limited. Although viral infection is one of the main causes of hepatic injury, xenobiotics, hepatotoxins, excessive therapy, environmental pollutants, and chronic alcohol ingestions can also cause severe liver injury. Many traditional remedies employ herbal drugs for the treatment of liver ailments [9].

To the best of our knowledge there were no scientific reports available in support of traditional claim of hepatoprotective potential of *E. indica*. Therefore, present study was designed to demonstrate the hepatoprotective effects of methanolic extract of *E. indica* leaves against isoniazid and rifampicin induced liver damage in Sprague—Dawley rats. Isoniazid and rifampicin (INH and RIF), being the first line drugs used as anti-tuberculous chemotherapy, are known to be associated with hepatotoxicity [10,11].

#### 2. Materials and methods

#### 2.1. Chemicals and drugs

All the chemicals used were of analytical grade and were procured from Sigma Chemical Co., St. Louis, MO, USA, and Qualigens Fine Chemicals, Mumbai, India.

# 2.2. Preparation of plant extract

The fresh leaves of *E. indica* were collected from Pallavaram, Chennai, India and was authenticated by National Institute of Herbal Science, Plant Anatomy Research Center, Chennai, Tamilnadu (Voucher specimen no. PARC-2011/955). 500 g of the coarsely powdered and dried material of *E. indica* were packed in muslin cloth and subjected to a Soxhlet extractor for continuous hot extraction with methanol (50%) for 72 h at 30 °C. Thereafter methanolic extract of *E. indica* was filtered and concentrated under reduced pressure and finally vacuum dried at temperature 40 °C and the pressure 760 torr to 1 bar. The yield of the methanolic extract was 12.5% w/w.

## 2.3. Animals

Male Sprague–Dawley (SD) rats (150–200 g) and Swiss albino mice (25–30 g) were procured from Central Drug Research Institute, Lucknow, India. The animals were housed separately in polypropylene cage at temperature of  $22 \pm 2$  °C and 50–60% relative humidity, with a 12 h light:dark cycle respectively, for one week before and during the commencement of experiment. Animals were allowed to access standard rodent pellet diet (Dayal animal feed, India) and drinking water. Food was withdrawn 18–24 h before the experiment, though water was allowed *ad libitum* and allocated to different experimental groups. The study protocols were approved by Institutional Animal Ethics Committee (IAEC) of Integral University, Faculty of Pharmacy, Lucknow, India (Reg. No. 1213/ac/2008/CPCSEA/IU).

#### 2.4. Toxicity studies

Acute toxicity study was performed for the methanolic (50%) extract of leaves of *E. indica* according to the Organisation for Economic Co-operation and Development guidelines (OECD)-No. 423 (2001) for acute toxic classic method [12]. Three female Swiss albino mice were used for each step in this study. The animals were kept fasting for overnight only on water, after which the extracts were administered intragastrically at the different doses of 50 and

300 mg/kg. Food or water was withheld for a further 1-2 h after drug administration. Mice were closely observed for the initial 4 h after the administrations, and then once daily for 14 days to observe the mortality. If mortality occurred in two out of three animals at any dose, then this dose was assigned as toxic dose. If the mortality occurred in one animal, then this same dose was repeated to confirm the toxic dose. If mortality did not occur, the procedure was repeated for further higher dose, i.e., 2000 mg/kg. One-twentieth and one-tenth of the maximum tolerated dose of the extract tested (2000 mg/kg) for acute toxicity, did not indicate mortality was selected for evaluation of hepatopreventive effect of *E. indica*, i.e., 100 and 200 mg/kg.

#### 2.5. Anti-tubercular drugs induced hepatotoxicity

Male Sprague–Dawley rats (150–200 g) were divided into 5 groups comprising six animals (n = 6) in each group. Group I (NC) received 1% carboxy methyl cellulose (CMC) and served as healthy control. Group II rats were administered in a combination of two antitubercular drugs viz. INH and RIF (50 mg/kg body weight each, p.o.) for 28 days to produce hepatotoxicity [13], while group III (MEEI 100) and IV (MEEI 200) received orally 100 and 200 mg/kg body weight of *E. indica* for 28 days, prior to antitubercular drugs challenge as per group II. Group V received Silymarin (standard) the known hepatoprotective compound at a dose of 100 mg/kg, p.o., daily for 28 days, prior to antitubercular drugs challenge as per group II. All of the above drugs were prepared freshly every day and suspended in 1% CMC for the administration.

The experiment was completed at the end of 28 days of experimental period, the body weight of each rat was taken before sacrifice. The overnight fasted animals were anaesthetized and sacrificed 24 h after the last dose of the drug. Blood was collected by retro-orbital plexus followed by heart puncture and allowed to clot before centrifugation at  $2500 \times g$  for 15 min at 4 °C to separate serum. The liver tissue was washed twice with ice cold saline, blotted, dried, and weighed. The relative liver weight was calculated as the percentage ratio of liver weight to the body weight. A small portion of the tissue was fixed in formalin for histological examination. The remaining tissues were stored at -20 °C for not more than 12 h before analysis [14].

#### 2.6. Assessment of hepatoprotective activity

The serum was used for estimating the biochemical parameters viz., glutamic oxaloacetic transaminase (SGOT), glutamate pyruvate transaminase (SGPT), alkaline phosphatase (ALP), bilirubin (BL), lactate dehydrogenase (LDH), albumin, total protein (TP) and total bilirubin by using standard assay kit method.

#### 2.7. Assessment of antioxidant parameters

Hepatic tissues of rats were homogenized (10%) in phosphate buffer (pH 7.4) with a Potter-Elvenhjem glass homogenizer. The homogenate was centrifuged at 12,000 rpm for 20 min at 4 °C to obtain post mitochondrial supernatant (PMS) and it was used for the estimation of lipid peroxidation (LPO) [15]. The activity of catalase (CAT), superoxide dismutase (SOD), and reduced glutathione (GSH) in the PMS of liver was measured by the methods described by Aebi [16], Kakkar et al. [17], and Upadhyay [18].

#### 2.8. Histopathological studies

For histopathological studies, the slices of liver from each group were preserved in 10% buffered neutral formalin (pH 7.4). The tissues were mounted in the laboratory by embedding paraffin sections of 5–10  $\mu$  size. These sections were then stained with haemotoxyline and eosin dye. The degree of liver damage was examined by a pathologist of R. S. Diagnostic Centre, Lucknow. The degree of necrosis was expressed as the mean of 10 high power fields (HPFs), chosen at random and classified on a scale of 0–5 (no hepatocyte necrosis, 0; necrosis in few hepatocytes, 1; necrosis in more than 10% but less than 24% of hepatocytes, 2; necrosis in more than 25% but less than 39% of hepatocytes, 3; necrosis in more than 40% but less than 49% of hepatocytes, 4; and necrosis in more than 50% of hepatocytes, 5) as per Silva et al. [19].

# 2.9. Statistical analysis

A result of biochemical estimation has been expressed as mean  $\pm$  Standard Error of Mean (SEM). The values were subjected to One Way Analysis of Variance (ANOVA) using Graph Prism version 3.0. The variance in a set of data has been estimated by Tukey multiple compare test. The values of P < 0.05 were considered statistically significant.

# 3. Results

# 3.1. Acute toxicity study

Mice administered with 50% methanolic extract of *E. indica* up to 2000 mg/kg did not show any abnormal behavior, during initial 4 h after drug administration. No mortality was observed during 14 days after treatment. Thus two doses (100 and 200 mg/kg p.o.) were employed for further pharmacological studies.

# 3.2. Effect of E. indica on body weight, liver weight and relative liver weight

The results are presented in Fig. 1 Body weight (initial and final) of rats treated with rifampicin and isoniazid decreased significantly from control  $214 \pm 2.6$  to  $164 \pm 3.9$  g (P < 0.001).

However, administration of *E. indica* extract in doses of 100 mg and 200 mg/kg body weight significantly increased the weight of INH + RIF treated rat to  $184 \pm 7.11$  (P < 0.05) and  $204 \pm 5.36$  (P < 0.001) respectively as well as 100 mg/kg Silymarin significantly

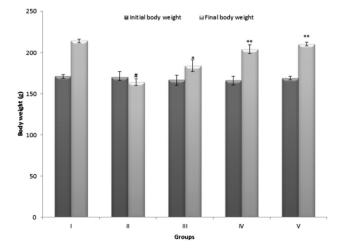

**Fig. 1.** Effect of *E. indica* on body weight of isoniazid (INH) and rifampicin (RIF) induced hepatotoxicity in experimental groups of rats. Group I – normal control, Group II – INH + RIF (50 mg/kg each), Group III – *E. indica* 100 mg/kg, Group IV – *E. indica* 100 mg/kg, and Group V – silymarin 100 mg. Values are expressed as mean  $\pm$  SEM of 6 rats in each group. P values:  $^{*}$ <0.001 compared with respective normal control group I P values:  $^{*}$ <0.001 compared with group II (INH + RIF).

increased the body weight to 210  $\pm$  2.2 (P < 0.001) when compared to control group I.

Liver weights and relative liver weight of rats (Fig. 2) treated with (INH + RIF) was increased significantly (P < 0.001) from control group I. Administration of 100 and 200 mg/kg of *E. indica* extract significantly reduced from P < 0.05 to P < 0.001.

# 3.3. Effect of E. indica extract on liver marker levels

The results of hepatoprotective effects of methanolic extract of *E. indica* on INH + RIF intoxicated rats are shown in Table 1. Administration of INH + RIF at a dose of 50 mg/kg body weight p.o. each significantly (P < 0.001) elevated SGPT, SGOT, ALP, LDH and, Serum Bilirubin (SBL) activities while TP and ALB were significantly decreased (P < 0.001) when compared to control group I.

Treatment of methanolic extract of *E. indica* at a dose of 100 and 200 mg/kg, 1 h prior to INH + RIF administration significantly reversed the elevation of transaminases and ALP activities towards normal. Serum bilirubin (SBL) and LDH were significantly reduced (P < 0.05 to P < 0.01) by administration of *E. indica* at a dose of 100 mg/kg and 200 mg/kg as compared to hepatotoxic group II rats. The protection was better on dose 200 mg/kg and a significant increase (P < 0.01) was observed in the levels of TP and albumin in the serum, against the hepatotoxic control group II. Administration of silymarin significantly reversed (P < 0.001) the altered liver markers levels when compared to hepatotoxic group II.

# 3.4. Effect of E. indica extract on anti-oxidant parameters

Activities of hepatic SOD, CAT, GSH and LPO are presented in Table 2. The GSH, SOD and CAT content had significantly increased (P < 0.05 to P < 0.001) in *E. indica* treated groups when compare to group II whereas antitubercular drugs intoxicated group II had shown significant decrease (P < 0.001) in these parameters compared to control group I. The results in Table 2 showed clear significant change in the antioxidant levels of MDA in antitubercular drugs intoxicated rats as (P < 0.001) compared to control group I. Treatment with *E. indica* at the doses of 100 and 200 mg/kg significantly prevented this elevation in levels in LPO were (P < 0.01 and P < 0.001) respectively. In different doses level of *E. indica* 200 mg/kg has shown maximum protection which was almost comparable to those of the normal control and silymarin.

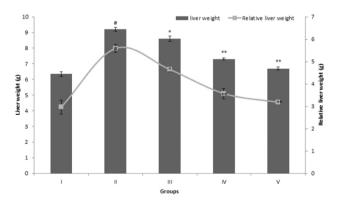

**Fig. 2.** Effect of *E. indica* on liver weight and relative liver weight of isoniazid (INH) and rifampicin (RIF) induced hepatotoxicity in experimental groups of rats. Group I – normal control, Group II – INH + RIF (50 mg/kg each), Group III – *E. indica* 100 mg/kg, Group IV – *E. indica* 100 mg/kg, and Group V – silymarin 100 mg. Values are expressed as mean  $\pm$  SEM of 6 rats in each group. P values: \*<0.001 compared with respective normal control group I P values: \*<0.05 and \*\*<0.001 compared with group II (INH + RIF).

Та	ble	1		

Effect of E. indica on biochemical parameters.

Groups and treatments	SGPT (IU/L)	SGOT (IU/L)	ALP (IU/L)	SBL (mg/dl)	LDH (U/L)	TP (g/L)	ALB (g/L)
Normal control INH + RIF (50 mg/kg each) <i>E. indica</i> 100 mg/kg <i>E. indica</i> 200 mg/kg Silymarin 100 mg/kg	$\begin{array}{l} 46.06 \pm 1.70 \\ 152.51 \pm 3.67^{\#} \\ 129.66 \pm 5.61^{**} \\ 102.0.33 \pm 5.08^{***} \\ 83.15 \pm 6.13^{***} \end{array}$	$\begin{array}{l} 86.16 \pm 1.01 \\ 158.33 \pm 1.03^{\#} \\ 127.16 \pm 7.24^{***} \\ 106.83 \pm 1.27^{***} \\ 88.61 \pm 2.43^{***} \end{array}$	$\begin{array}{l} 84.4.59 \pm 3.389 \\ 252.36 \pm 3.190^{\#} \\ 211.2 \pm 5.472^{*} \\ 134.8 \pm 12.351^{***} \\ 93.2 \pm 1.158^{***} \end{array}$	$\begin{array}{c} 0.71 \pm 0.01 \\ 1.72 \pm 0.247^{\#} \\ 1.10 \pm 0.04^{*} \\ 0.99 \pm 0.03^{**} \\ 0.81 \pm 0.02^{***} \end{array}$	$\begin{array}{l} 386.5 \pm 6.27 \\ 601.83 \pm 10.8^{\#} \\ 543.42 \pm 17.93^{*} \\ 426 \pm 10.80^{***} \\ 391.83 \pm 15.09^{***} \end{array}$	$\begin{array}{c} 6.98 \pm 0.345 \\ 2.98 \pm 0.170^{\#} \\ 3.97 \pm 0.33^{*} \\ 5.54 \pm 0.96^{**} \\ 5.67 \pm 0.22^{***} \end{array}$	$\begin{array}{c} 2.814 \pm 0.049 \\ 1.39 \pm 0.09^{\#} \\ 2.01 \pm 0.04^{*} \\ 2.3 \pm 0.14^{**} \\ 2.87 \pm 0.05^{***} \end{array}$

Values are expressed as mean  $\pm$  SEM of 6 rats in each group. P values: \*<0.05, \*\*<0.01, \*\*\*<0.001 compared with group II (INH + RIF).

P values: #<0.001 compared with respective normal control group I.

# Table 2

Effect of E. indica on SOD, CAT, GSH and LPO.

Groups and treatments	SOD (Units/mg tissue protein)	CAT ( $\mu$ mol H <sub>2</sub> O <sub>2</sub> /mg tissue protein)	GSH (μg/mg tissue protein)	LPO (µ mole/mg tissue protein)
Normal control INH + RIF (50 mg/kg each) <i>E. indica</i> 100 mg/kg <i>E. indica</i> 200 mg/kg Silymarin 100 mg/kg	$\begin{array}{l} 4.92 \pm 0.431 \\ 1.76 \pm 0.077^{\#} \\ 2.69 \pm 0.752^{*} \\ 3.712 \pm 0.056^{**} \\ 4.11 \pm 0.97^{***} \end{array}$	$\begin{array}{l} 17.08 \pm 0.21 \\ 8.03 \pm 0.34^{\#} \\ 10.20 \pm 0.58^{*} \\ 12.59 \pm 0.42^{***} \\ 14 \ 0.13 \pm 0.47^{***} \end{array}$	$\begin{array}{l} 5.21 \pm 0.072 \\ 1.90 \pm 0.16^{\#} \\ 2.15 \pm 0.083 \\ 2.48 \pm 0.99^{*} \\ 3.45 \pm 0.11^{***} \end{array}$	$\begin{array}{l} 27.44 \pm 1.42 \\ 82.6 \pm 0.16^{\#} \\ 63.12 \pm 5.39^{**} \\ 42.6 \pm 1.53^{***} \\ 36.4 \pm 1.63^{***} \end{array}$

Values are expressed as mean  $\pm$  SEM of 6 rats in each group.

P values: \*<0.001 compared with respective normal control group I. P values: \*<0.05, \*\*<0.01, \*\*\*<0.001 compared with group II (INH + RIF).

#### 3.5. Histopathological observations

# Table 3

Histopathologic grading of liver necrosis in experimental rats.

Microscopic examination on normal liver section shows intact
parenchymal cells. Mucosal glands are seen compactly arranged,
consisting of cells with vesicular nuclei with nucleoli and abundant
eosinophilic cytoplasm. Basement membrane is thick and intact
(Fig. 3A). The degeneration and necrosis of liver cells, presence of
pycnotic nuclei, granular cytoplasm and increase in intercellular
spaces with inflammatory collections and loss of cellular bound-
aries indicated with yellow circle (Fig. 3B). In rats group treated
with <i>E. indica</i> extract in two different doses (Fig. 3C and D), shows
marked changes at the periphery, granular cytoplasm and decrease
in intercellular spaces (indicated by circle) as compared to hepa-
totoxic control rats. Liver sections show minimal degenerative
changes of hepatocytes with minimal swelling.

The consequences of histopathologic grading were presented in Table 3. The treatment with extracts showed that there is a

Groups	Treatments	Histopathological grading
Group I Group II	normal control INH + RIF (50 mg/kg each)	$0.0 \pm 0.0$ $3.39 \pm 0.98^{\#}$
Group III Group IV Group V	<i>E. indica</i> 100 mg/kg <i>E. indica</i> 200 mg/kg Silymarin 100 mg/kg	$\begin{array}{l} 2.54 \pm 1.04 \\ 1.56 \pm 0.95^{*} \\ 1.28 \pm 0.78^{*} \end{array}$

Values are expressed as mean  $\pm$  SEM of 6 rats in each group.

P values: \*<0.001 compared with respective normal control group I. P values: \*<0.05 compared with group II (INH + RIF).

significant reduction in tissue damage along with minimal evidence of inflammation. Group V treated with silymarin 100 mg/kg, body weight as reference drug (Fig. 3E) shows intact parenchymal cells. Mucosal glands are seen compactly arranged without any abnormality or any degenerative changes of hepatocytes.

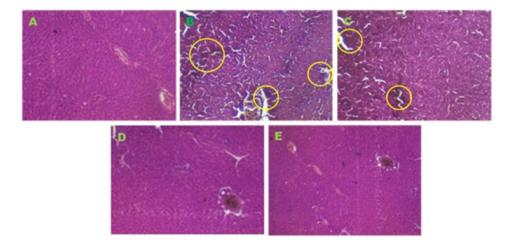

Fig. 3. Effect of methanolic extracts of E. indica against antitubercular drugs (INH + RIF) induced histopathological changes in experimental groups of rats (H&E staining @ 40X). (A) Normal rats, (B) Liver section of anti-tubercular drugs (INH + RIF) induced rat liver, (C and D) Liver section of rats treated with methanolic extract of E. indica 100 and 200 mg/kg, (E) Liver section of silymarin treated rats.

Histological examination of liver tissues in rats supplemented with *E. indica* extract at the dose of 200 mg/kg body weight showing nearly normal tissue architecture, absence of inflammatory cells in the central areas showing significant hepatoprotective effect.

# 4. Discussion

In the present investigation, *E. indica* was evaluated for the hepatoprotective activity using antitubercular drugs (INH + RIF) induced liver toxicity in rat. Drug-induced liver toxicity is a potentially serious adverse effect of the currently used antitubercular chemotherapeutic regimens containing isoniazid and rifampicin.

The combination of these two anti-tubercular drugs-induced hepatotoxicity, manifested mainly as hepatocellular steatosis and centrilobular necrosis, possibly associated with cholestasis, and it has been suggested that toxic isoniazid metabolites bind covalently to cell macromolecules in both animal and human case studies [20].

The conversion of monoacetyl hydrazine, a metabolite of isoniazid, to a toxic metabolite via cytochrome P450 leads to hepatotoxicity. Rifampicin induces cytochrome P450 enzyme causing an increased production of toxic metabolites from acetyl hydrazine (AcHz). Rifampicin can also increase the metabolism of Isoniazid to isonicotinic acid and hydrazine, both of which are hepatotoxic. The plasma half-life of AcHz (metabolite of I) is shortened by Rifampicin and AcHz is quickly converted to its active metabolites by increasing the oxidative elimination rate of AcHz, which is related to the higher incidence of liver necrosis caused by INH and RIF in combination [21].

In addition to these mechanisms; oxidative stress induced hepatic injury is one of the important mechanisms in hepatotoxicity produced by antitubercular drugs [22]. The combination of INH and RIF was reported as higher rate of inhibition of biliary secretion, an increase in liver cell lipid peroxidation and cytochrome P450 was thought to be involved the synergistic effects of RIF on INH. The serum levels of a number of studied hepatic enzymes behave as diagnostic indicators for hepatic injury. The present study revealed an increased level of SGPT, SGOT, LDH and ALP in serum of the INH + RIF induced animals certainly indicate liver damage. An increase in the levels of these marker enzymes in serum was due to the leakage of the enzymes from liver as a result of tissue damage [21].

On concurrent treatment with methanolic extract of *E. indica* at dose of 100 and 200 mg/kg respectively, the serum marker enzyme levels were near to normal indicating protection against liver damage (Table 1). This protective effect could be possibly due to the reduction in the tissue damage brought by the methanolic extract of *E. indica*. The results were compared with the standard silymarin. It is a general perception that, the serum bilirubin levels are elevated in hepatic injury. A marked elevation was observed in serum bilirubin (SBL) levels of INH + RIF induced rats, whereas total protein (TP) and albumin levels in the serum were markedly decreased. A reduction in synthesizing proteins was seen in the silymarin treated group and methanolic extract of *E. indica*, all studied parameters were restored to normal condition from the abnormal ones.

The body has an effective defense mechanism to prevent and neutralize the free radical induced damage. This is proficient by a set of endogenous antioxidant enzymes such as SOD, and catalase. Suppression of the anti-oxidant system in anti-tubercular drugs intoxicated rats has been reported earlier [22].

The significantly reduced activities of SOD and CAT observed point out the hepatic damage in the rats administered with antitubercular drugs but on treatment with 100, and 200 mg/kg of *E. indica* groups showed significant increase in the level of these enzymes due to the ability of the administered compounds to scavenge reactive oxygen species.

Increase in the level of lipid peroxides in liver reflected the hepatocellular damage. The depletion of antioxidant defenses and/or raise in free radical production deteriorates the prooxidantantioxidant balance, leading to oxidative stress-induced cell death [23]. Depletion of reduced glutathione (GSH) is known to result in enhanced lipid peroxidation and excessive lipid peroxidation can cause increased glutathione consumption [24], as observed in the present study which indicates the antioxidant activity of the *E. indica*.

Furthermore, on treatment with different doses of E. indica (100 and 200 mg/kg) significantly reduction in the level of lipid peroxidation an important cause of destruction and damage to hepatocellular membranes, and elevation in the level of GSH in liver. The increase in hepatic GSH level in the rats treated with *E. indica* may be due to de novo GSH synthesis or GSH regeneration. The hepatoprotective effect of the E. indica was further assessed by the histopathological examinations which could be only possible by the overall protective character of the extract. On phytochemical screening, E. indica revealed the presence of flavonoids, steroidal alkaloids, saponin, triterpenes and glycosides as the major chemical constituents. Hence, it is possible that the mechanism of hepatoprotection of *E. indica* may be due to its antioxidant property [25] present in these phytochemicals. Our finding also supports the previous hepatoprotective study carried out on E. Indica [3]. Also reducing the oxidative stress imposed by antitubercular drugs as well as others like analgesic and healing property [26], which may prevent hepatic damage. This study involved the determination of hepatoprotective activity of the *E. indica* extract against hepatotoxicity induced by antitubercular drugs. Further investigations are required for the identification of active constituents responsible for the hepatoprotectection.

# 5. Conclusion

The methanolic extract of *E. indica* has shown dose dependent activity against INH + RIF induced hepatic damage in experimental rats. The hepatoprotective effect of the *E. indica* was further corroborated by the histopathological examinations. Further investigation of these promising protective effects of *E. indica* against antitubercular drug induced hepatic injury may have a considerable impact on developing clinically feasible strategies to treat patients with hepatotixicity.

# **Conflicts of interest**

All authors have none to declare.

# Acknowledgements

The author(s) would like to acknowledge Honorable Vice Chancellor, Prof. S. W. Akhtar for providing necessary facilities in University premises for this research work. We also would like to extent our sincere thanks to Md. Sarfarj Hussain for technical help.

#### References

- Kirtikar KR, Basu BD. Indian medicinal plants. 2nd ed., vol. I. Dehradun, India: International Book Distributors; 1998. p. 111–5.
- [2] Nadkarni KM. The Indian materia medica, vol. I. Bombay, India: Popular Prakashan Publishers; 2002. p. 680–1.
- [3] Kamalraj R. Hepatoprotective effects of different fractions of *Erythrina indica* in alloxan induced diabetic rats. Int J Pharm Sci Rev Res 2011;11(1):29–31.
- [4] James HR, Christopher D, Mary J. Synthetic studies on the Erythrina alkaloids. Preparation of 2-epi-erythrinitol. Tetra Hedron Lett 1999;40:6887–90.

- [5] Ghosal S, Majumdar SK, Chakraborthi A. Erythrina alkaloids. Aust J Chem 1971;24:2733–5.
- [6] Yadava RN, Reddy KIS. A novel prenylated flavone glycoside from the seeds of Erythrina indica. Fitoterapia 1999;70(4):357–60.
- [7] Pingale R, Dash GK. A review on ethnopharmacology, phytochemistry and bioactivity of *Erythrina indica* Lam (fabaceae). Int J Pharm Phytopharm Res 2014;3(6):487–90.
- [8] Wolf PL. Biochemical diagnosis of liver disease. Indian J Biochem 1999;14:59.
- [9] Pundir R, Singh G, Pandey AA, Saraf SA. Demand of herbal hepatoprotective formulations in Lucknow e a survey. Pharm Res 2009;1:23–33.
- [10] Tasduq SA, Peerzada K, Koul S, Bhat R, Johri RK. Biochemical manifestations of anti-tuberculosis drugs induced hepatotoxicity and the effect of silymarin. Hepatol Res 2005;31:132–5.
- [11] Jehangir A, Nagi AH, Shahzad M, Azam Z. The hepatoprotective effect of *Cassia fistula* (amaltas) leaves in isoniazid and rifampicin induced hepatotoxicity in rodents. Biomedica 2010;26:25–9.
- [12] Organization for Economic Co-operation and Development. Guidelines on acute oral Toxicity. July 2001. https://ntp.niehs.nih.gov/iccvam/suppdocs/ feddocs/oecd/oecd-gd24.pdf.
- [13] Mujahid M, Siddiqui HH, Hussain A, Hussain MS. Hepatoprotective effects of Adenanthera pavonina (Linn.) against anti-tubercular drugs-induced hepatotoxicity in rats. Pharmacog J 2013;5:286–90.
- [14] Hussain T, Siddiqui HH, Fareed S, Vijayakumar M, Rao Chandana V. Chemopreventive evaluation of *Tephrosia purpurea* against NDEA induced hepatocarcinogenesis in Wistar rats. J Pharm Pharmacol 2012;64:1195–205.
- [15] Das D, Banerjee RK. Effect of stress on the antioxidant enzymes and gastric ulceration. Mol Cell Biochem 1993;1125:115-25.
- [16] Aebi H. Catalase in vitro. In: Methods in enzymologyvol. 105. New York: Academic Press; 1984. p. 121–6.

- [17] Kakkar P, Das B, Visvanathan PN. A modified spectrophotometric assay of superoxide dismutase. Indian J Biochem 1972;197:588–90.
- [18] Upadhyay SN. Therapeutic potential of immunomodulatory agents from plant products. In: Upadhyay SN, editor. Immunomodulation. New Delhi: Narosa Publishing House; 1997. p. 149–54.
- [19] Silva VM, Chen C, Hennig GE, Whiteley HE, Manautou JE. Changes in susceptibility to acetaminophen-induced liver injury by the organic anion indocyanine green. Food Chem Toxicol 2001;39:271–8.
- [20] Saraswathy SD, Suja V, Prema G, Shyamala DC. Effect of Liv. 100 against antitubercular drugs (isoniazid, rifampicin and pyrazinamide) induced hepatotoxicity in rats. Indian J Pharmacol 1998;30:233–8.
- [21] Hussain T, Gupta RK, Sweety K, Khan MS, Hussain MS, Arif M, et al. Evaluation of antihepatotoxic potential of *Solanum xanthocarpum* fruit extract against antitubercular drugs induced hepatopathy in experimental rodents. Asian Pac J Trad Biomed 2012;6:454–60.
- [22] Kale BP, Kothekar MA, Tayade HP, Jaju JB. Effect of aqueous extract of *Aza-dirachta indica* leaves on hepatotoxicity induced by antitubercular drugs in rats. Indian J Pharmacol 2003;35:177–80.
- [23] Sodhi CP, Rana SV, Mehta SK, Vaiphei K, Attari S, Mehta S. Study of oxidativestress in isoniazid-rifampicin induced hepatic injury in young rats. Drug Chem Toxicol 1997;20:255–69.
- [24] Onyema OO, Farombi EO, Emerole GO, Ukoha AI, Onyeze GO. Effect of vitamin E on monosodium glutamate induced hepatotoxicity and oxidative stress in rats. Indian J Biochem Biophys 2006;43:20–4.
- [25] Periyar RRS, Toda S, Murugesan K. Phytochemical screening and *In vitro* antioxidant activity of methanolic root extract of *Erythrina indica*. Asian Pac J Trop Biomed 2012:S1696–700.
- [26] Saket SS, Juvekar RA. Antiulcer activity of methanol extract of *Erythrina indica* Lam. Leaves in experimental animals. Pharmacog Mag 2009;6(1):396–401.