#### Check for updates

## OPEN ACCESS

EDITED BY Guoyi Gao, Shanghai General Hospital, China

### REVIEWED BY

Bharat Guthikonda, Louisiana State University Health Shreveport, United States Güven Bariş Cansu, Kutahya Health Sciences University, Turkey

\*CORRESPONDENCE Rongcai Jiang jiang116216@163.com

<sup>†</sup>These authors have contributed equally to this work and share first authorship

SPECIALTY SECTION This article was submitted to Neurotrauma, a section of the journal Frontiers in Neurology

RECEIVED 20 March 2022 ACCEPTED 24 June 2022 PUBLISHED 22 July 2022

#### CITATION

Xiang T, Zhang X, Wei Y, Feng D, Gong Z, Liu X, Yuan J, Jiang W, Nie M, Fan Y, Chen Y, Feng J, Dong S, Gao C, Huang J and Jiang R (2022) Possible mechanism and Atorvastatin-based treatment in cupping therapy-related subdural hematoma: A case report and literature review. *Front. Neurol.* 13:900145. doi: 10.3389/fneur.2022.900145

COPYRIGHT

© 2022 Xiang, Zhang, Wei, Feng, Gong, Liu, Yuan, Jiang, Nie, Fan, Chen, Feng, Dong, Gao, Huang and Jiang. This is an open-access article distributed under the terms of the Creative Commons Attribution License (CC BY).

The use, distribution or reproduction in other forums is permitted, provided the original author(s) and the copyright owner(s) are credited and that the original publication in this journal is cited, in accordance with accepted academic practice. No use, distribution or reproduction is permitted which does not comply with these terms.

# Possible mechanism and Atorvastatin-based treatment in cupping therapy-related subdural hematoma: A case report and literature review

Tangtang Xiang<sup>1,2†</sup>, Xinjie Zhang<sup>1,2†</sup>, Yingsheng Wei<sup>1,2†</sup>, Dongyi Feng<sup>1,2</sup>, Zhitao Gong<sup>1,2</sup>, Xuanhui Liu<sup>1,2</sup>, Jiangyuan Yuan<sup>1,2</sup>, Weiwei Jiang<sup>1,2</sup>, Meng Nie<sup>1,2</sup>, Yibing Fan<sup>1,2</sup>, Yupeng Chen<sup>1,2</sup>, Jiancheng Feng<sup>1,2</sup>, Shiying Dong<sup>1,2</sup>, Chuang Gao<sup>1,2</sup>, Jinhao Huang<sup>1,2</sup> and Rongcai Jiang<sup>1,2</sup>\*

<sup>1</sup>Department of Neurosurgery, Tianjin Medical University General Hospital, Tianjin, China, <sup>2</sup>Key Laboratory of Post Neuro-injury Neuro-repair and Regeneration in Central Nervous System, Ministry of Education and Tianjin, Tianjin, China

Subdural hematoma (SDH) is one of the most lethal types of traumatic brain injury. SDH caused by Intracranial Pressure Reduction (ICPR) is rare, and the mechanism remains unclear. Here, we report three cases of SDH that occurred after substandard cupping therapy and are conjected to be associated with ICPR. All of them had undergone cupping treatments. On the last cupping procedure, they experienced a severe headache after the cup placed on the occipital-neck junction (ONJ) was suddenly removed and were diagnosed with SDH the next day. In standard cupping therapy, the cups are not usually placed on the ONJ. We speculate that removing these cups on the soft tissue over the cisterna magna repeatedly created localized negative pressure, caused temporary but repeated ICPR, and eventually led to SDH development. The Monro-Kellie Doctrine can explain the mechanism behind this - it states that the intracranial pressure is regulated by a fixed system, with any change in one component causing a compensatory change in the other. The repeated ICPR promoted brain displacement, tearing of the bridging veins, and development of SDH. The literature was reviewed to illustrate the common etiologies and therapies of secondary ICPR-associated SDH. Despite the popularity of cupping therapy, its side effects are rarely mentioned. This case is reported to remind professional technicians to fully assess a patient's condition before cupping therapy and ensure that the cups are not placed at the ONJ.

#### KEYWORDS

cupping therapy, Atorvastatin, dexamethasone, subdural hematoma (SDH), Intracranial Pressure Reduction

# Introduction

Intracranial Pressure Reduction (ICPR) comprises decreased cerebrospinal fluid (CSF) volume and pressure with persistent orthostatic headache as the primary symptom and usually results from CSF leakage (1). Although ICPR is usually a temporary condition, it may progress and increase the risk of developing a rare and potentially fatal complication-ICPR -associated intracranial subdural hematoma (SDH) (1, 2). The mechanism behind this can be explained by the Monro-Kellie Doctrine. It states that the intracranial pressure is regulated by a fixed system, with any change in one component causing a compensatory change in the other (3, 4). Therefore, when the intracranial pressure drops, the subdural space expands, causing a caudal descent of the brain. A sudden shift of the brain may cause traction at the arachnoid mater and venous structures on the brain's surface, followed by the development of unilateral or bilateral SDH due to the tearing of these veins in the subdural space (4, 5) as the venous wall is small and weak and thus may be the predisposed location for rupture (5).

Cupping treatment, a traditional medicine practiced for approximately 3,000 years in which local suction is created on the skin by applying heated cups, has become a popular alternative approach for treating various ailments worldwide, including spinal pain and herpes neuralgia (6, 7). Some studies have shown its effects on both local and system, wherein cupping stretches the skin and underlying tissue and dilates the capillaries, eventually leading to capillary rupture and ecchymosis (8). Macrophages phagocytose the leaking hemoglobin and stimulate the production of Heme oxygenase-1 to metabolize these hemoglobins, and this enzyme catalyzes the hemoglobin heme into biliverdin, carbon monoxide, and iron (9). These substances have been shown to have antioxidant and anti-inflammatory effects and stimulate a shift of macrophages to the anti-inflammatory M2 phenotype (10-13). However, cupping treatment side effects and operational considerations are rarely mentioned in the literature.

Here, we identified three patients who developed SDH after receiving substandard Chinese cupping therapy. All three patients had no or only mild neurological symptoms before the cupping treatment, but they developed SDH after subsequent cupping treatment, during which the cup was applied on the occipital-neck junction (ONJ). In standard cupping therapy, the cups are usually placed on the area comprising muscle, vessels, and nerves and not on the ONJ (14–16). According to the literature, the negative pressure caused by cupping therapy may be as high as -225 and -375 mmHg (15). The tissue on the ONJ is typically soft, connected to the cisterna magna, and susceptible to physical effects. Therefore, we speculate that the localized negative pressure on the soft tissue over the cisterna magna caused instant secondary ICPR.

According to the Monro-Kellie Doctrine, instant ICPR promotes brain displacement, bridging vein tear, and SDH development (Figures 1A–C). The brain shift should become more severe if the intracranial pressure switches between low and normal multiple times. In traditional Chinese medicine, the most common anatomical sites of cupping therapy, including Yuzhen (near the external occipital protuberance), Fengchi (near the base of the occiput), and Dazhui (near the seventh cervical vertebra), are close to the ONJ, which may be the cause of this misoperation (Figure 1D).

This is the first report to elucidate the potential risk of this traditional cupping therapy for developing SDH if the cups are wrongly positioned. All patients, except one, were successfully treated with conservative Atorvastatin-based therapy (ATO). Moreover, we have reviewed the literature on the etiologies and therapies of secondary ICPR-associated SDH.

## Case description

## Case 1

A 54-year-old man was admitted to our hospital complaining of a severe headache one day after his 10th cupping procedure. Before that, He was administered cupping therapy once a week for approximately 3 months because of lumps on his neck. One of the cups was positioned on the ONJ. He clearly remembered that he experienced a sudden severe headache on the 10th cupping procedure when the cup placed on the ONJ was suddenly removed. He had no history of trauma but had a hypertension history, controlled with telmisartan.

After admission, potential brain diseases were excluded by the head MRA. CT of the head revealed a large SDH on the right side (Figure 2A). He walked to visit our clinic with a mild motor deficit (left muscle strength test, 3/5; right muscle strength test, 4/5). Blood examination results, including platelet count, PT, and activated partial thromboplastin time, were normal. He was not administered anticoagulation or antiplatelet therapy.

Considering the mild symptoms and his reluctance to undergo surgery, he was treated with a drug regimen comprising daily 20 mg of Atorvastatin combined with dexamethasone (DEX) with stepwise-decreasing dosing (2.25 mg daily for the first week, 1.5 mg daily for the next 2 weeks, and 0.75 mg daily for the last week) for a total of 4 weeks based on the modified protocol that we utilized previously (17). After 9 days of the treatment, the hematoma size was significantly reduced (Figure 2B), and the patient's symptoms were relieved. After 1 month of the treatment, the hematoma continued to decrease in size (Figure 2C). Three months after the treatment, the residual hematomas and all the neurological symptoms resolved (Figure 2D), and the patient was symptom-free. No side effects had been observed during the treatment.

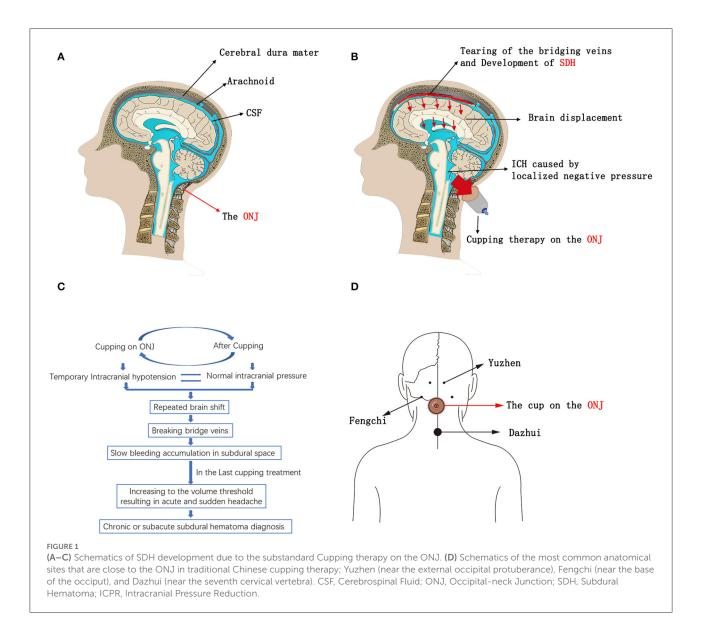

## Case 2

A 48-year-old woman visited our outpatient clinic complaining of persistent headache, nausea, and vomiting on the day after her fourth cupping procedure. She had an injury to the head a month prior and then experienced occipital discomfort. Furthermore, she received traditional Chinese cervical massage, acupuncture, and cupping therapy once a week. The discomfort was relieved slightly after these treatments. However, during the 4th cupping procedure, she suddenly had a severe headache when the cup was removed from the ONJ.

C.T. of the head revealed bilateral SDH (Figure 2E). The neurological tests were regular, as were the results of laboratory tests. No other treatment, such as antithrombotic or antiplatelet medications, was prescribed at that time. She was later treated with an ATO at the previously mentioned dose. One month later, she was re-examined at our outpatient service, showing significantly relieving symptoms and a reduction in the size of the right hematoma (Figure 2F). After 4 months of the combined treatment, CT showed that the residual hematomas resolved (Figure 2G). The patient had no complaints during the follow-up period.

## Case 3

A 44-year-old man with a five-year history of hypertension and gout was admitted to our hospital 1 day after his fourth cupping procedure. He was hit on the head by a heavy object a month previously. Ten days after the accident, he developed a mild headache and neck muscle spasms. He

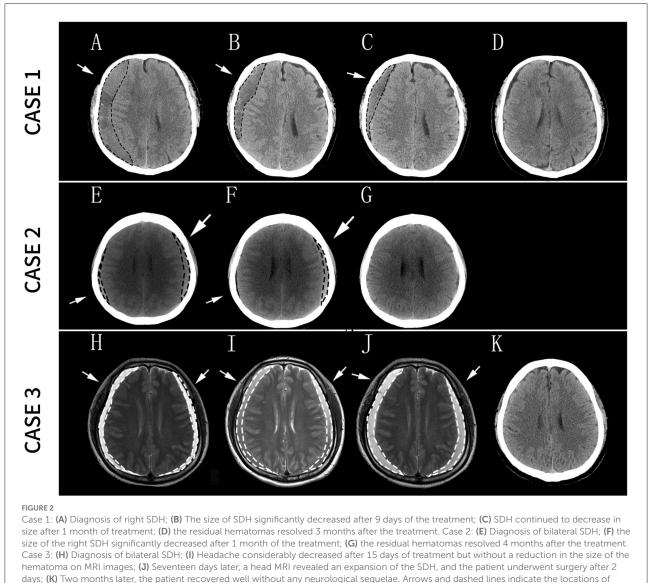

SDH. SDH, subdural hematoma: MRI, magnetic resonance imaging.

underwent traditional medical treatment, including cupping and acupuncture, once a week. One of the cups was positioned on the ONJ. The patient's neck discomfort was successfully alleviated after the treatment. However, after the third round of cupping therapy, his headache worsened, although it could be relieved by lying down. Furthermore, he clearly remembered an aggravating and constant headache with dizziness and vomiting after the cup on his ONJ was removed during the 4th cupping procedure.

An MRI of the head was conducted and showed bilateral SDH (Figure 2H), with slight delirium, but without other marked neurological impairment. The patient had not received coagulation-related medications prior to the onset of the headache. His PT, bleeding time and clotting time were within normal ranges. As mentioned previously, he rejected

surgical therapy and was treated with the ATO. After 15 days of the treatment, although there was no reduction in the hematoma size on MRI images (Figure 21), his headache considerably decreased, and he was discharged from the hospital with continuous oral administration of Atorvastatin and DEX. Seventeen days later, his headache had exacerbated. Head MRI revealed a slight expansion of the bilateral frontotemporal paroccipital chronic SDH (Figure 2]). A new round of combination therapy was restarted at the same dose with intensive monitoring of the patient's vital signs. However, 2 days later, his symptoms worsened, and the hematoma was surgically drained. Two months later, the patient recovered well without any neurological sequelae (Figure 2K).

## Discussion

This study presents three patients who had no or only mild neurological symptoms before the cupping treatment but were diagnosed with SDH after placing the cup on the ONJ. According to the previous literature describing the image features of subdural hematoma, the imaging signal strength of the hematoma is closely related to its types (18-21). Acute subdural hematoma normally features hyperdense in CT images and hyper signal in MRI T1 and T2. In this report, the signal of the hematomas of the first patient is low with some trabecular in CT images. The 2nd case has iso-density hematomas in the CT image. The CT image is not obtained in the 3rd case, while his hematomas display a mixed high and low intensity in T2. Thus, we tend to think of their hematoma as chronic subdural or subacute hematoma. In addition, according to a study by Nakaguchi et al., chronic subdural hematoma (CSDH) has a natural history. It develops initially as the homogeneous type sometimes progresses to the laminar type, matures in the separated stage, and eventually passes through the trabecular stage during absorption (19). In the first case, hematoma developed trabeculae with a moderately high density lying in a lowdensity to an iso-dense matrix, which suggested that it had been developing for a long time. The patient underwent 10 cupping treatments and had a long course of illness, consistent with his imaging findings.

How cupping therapy leads to SDH is a key issue in this study. The chronic and subacute hematoma indicated that the patients had SDH prior to the last cupping treatment. All three patients had multiple cupping experiences, and the second and third patients had a history of head trauma. Thus, it is reasonable to speculate that these patients developed SDH due to the early cupping therapy or head trauma, and they had an acute outbreak headache because the volume increased to the threshold size after the last cupping. The literature has described that the ICPR caused by spinal CSF leakage can lead to delayed neurological deterioration in a patient with SDH (22).

Noticeably, When the patient is cupping at the ONJ, ICPR occurs when the cups create a localized negative pressure and reach the maximum negative value when the cup is suddenly removed. Then, the ICP may gradually return to normal (or higher) without external intervention. This may explain why we did not find more specific symptoms of ICPR in these patients after hospitalization or in their history.

We also reviewed the literature on patients with SDH with secondary ICPR (Table 1). Although the risk of neurological complications following spinal anesthesia was evaluated to be only 1/20,000 to 1/30,000 (46), and to be only 0.8% following spinal surgery (47); in the reported cases, the leading causes of rupture of the dura mater before SDH were intravertebral anesthesia (2, 23-25, 32, 40, 43-45), and lumbar surgery (26-31, 34, 35, 37, 41, 42). Other causes of dura rupture include myelography and epidural steroid injection (36, 39, 41). The most common surgery procedures were laminectomy and microdiscectomy in the patients with SDH following spinal surgery (27-30, 34, 35, 37, 42). Moreover, most patients who received intravertebral anesthesia are pregnant women. This result is consistent with previous research showing that pregnancy increases the risk of rupture of the bridging veins following an abrupt pressure variation during labor and delivery (5, 48). According to the literature, other factors that increase the risk of ruptures of the dura mater and the development of ICPR are multiple dural punctures and the sharpness and size of the needle, and cerebral atrophy (34, 44, 49-51). We also found that although dural tears were present in most cases, data relevant to CSF leakage or ICPR (MRI, sign) were primarily unavailable, similar to that in the cases of the current study.

Management of these patients mainly includes treatment of the CSF leakage and handling of ICPR. An epidural blood patch is a preferred therapy for dural tear complications, and it comprises injecting autologous blood into the lumbar epidural space. Repair of the lumbar dura is also applied to treat diagnosed dural tears, usually detected during or after spinal cord surgery. They could theoretically be an alternative therapeutic measure in the case of ICPR if diagnosed early (2). However, it is the second-line treatment in everyday practice when conservative treatment fails (17). In the reported cases, ICPR remained untreated in most patients, while few other patients were treated with an epidural blood patch and repair of the lumbar dura (26, 27, 36, 37, 41, 42).

As for SDH, in general, surgical intervention is suggested if the thickness of the hematoma exceeds 10 mm, a midline shift of >5 mm, or neurological deterioration (52). Conservative treatments, including bed rest, administration of ICPR agents, analgesics, DEX, and phenytoin, have been applied to treat patients with mild-symptom ICPR-related SDH. Most patients who underwent surgery had a good prognosis, but one patient was reported to have died at the end of the surgery (43). As for conservative treatment, most patients have completely recovered, but two patients were reported to have deteriorated and subsequently underwent surgery (23, 24). As far as we know, Atorvastatin has never been reported to treat such patients with SDH. We have previously demonstrated that Atorvastatin may be a safe and efficacious non-surgical alternative for treating patients with CSDH (53) and that Atorvastatin and DEX combination treatment is more effective than Atorvastatinalone in eliminating CSDH (17). Here, our cases indicate that Atorvastatin combined with DEX may be an effective treatment for ICPR-related SDH. However, as one of the patients showed a poor response to this treatment, it is necessary to explore the reasons behind this further.

_	
0	
-	
Ħ	
<u> </u>	
6	
<u> </u>	
Ξ.	
_	
Z	
<u> </u>	
<u>بع</u>	
<u> </u>	
- 2	
<u> </u>	
5	
<u> </u>	
~	

## TABLE 1 Cases of secondary ICPR-related SDH.

Author	Case	Cause of ICPR	SDH time/d	Location of SDH	Symptoms	The treatment of ICPR	The treatment of SDH	Outcome
Bjärnhall et al. (23)	71/M	Spinal anesthesia	5	Right SDH	Headaches, nausea and vomiting	/	The conservative treatment	Operation after invalidation in conservative treatment
Bisinotto et al. (24)	48/F	Spinal anesthesia	2	Left SDH	Headaches and vomiting	/	The conservative treatment, analgesics, dexamethasone and hydantoin	Operation after invalidation in conservative treatment
Zeidan et al. (2)	39/F	Spinal anesthesia	30	Right SDH	Headaches, hemiparesis	/	The conservative treatment	CR
Vien et al. (25)	27/F	Epidural anesthesia	3	Right SDH	Headaches, bradycardia and vomiting.	Epidural blood patch	The conservative treatment	CR
Bhimani et al. (26)	10/M	Costoplasty, ect.	5	Right SDH	Drowsiness and convulsions	Repair of lumbar dura	The conservative treatment	CR
Beier et al. (27)	39/F	Microdiscectomy	28	Right SDH	Headaches, nausea	Repair of lumbar dura	The conservative treatment	CR
Watanabe et al. (28)	25/M	Laminectomy	16	Right SDH	Headaches, motor deficit, and dysphasia	/	The conservative treatment with bed rest and intracranial pressure reduction agents	CR
Martínez-lage et al. (29)	6/M	Laminectomy	6	Left SDH	Headaches, syncope, drowsiness and vomiting	1	The conservative treatment with bed rest, intravenous hydration, and dexamethasone	CR
Burkhard et al. (30)	71/M	Diskectomy	21	Bilateral SDH	Headaches, nausea, vomiting, dizziness, tinnitus, and syncope.	1	The conservative treatment with dexamethasone	CR
Magro et al. (31)	41/F	Implantation of intrathecal drug delivery system	42	Bilateral SDH	Headaches, vomiting, and coma	/	The hematoma evacuation	CR
Kelsaka et al. (32)	38/M	Spinal anesthesia.	40	Left SDH	Headache	/	The hematoma evacuation	CR
Kim et al., (33)	39/F	Epidural steroid injection	30	Left SDH	Headache	/	The hematoma evacuation with burr-hole drainage	CR
Lu et al. (34)	59/F	Laminectomy	11	Right SDH	Drowsiness, headaches, nausea, vomiting	/	The hematoma evacuation with burr-hole drainage	CR
Maugeri et al. (35)	57/F	Laminectomy	30	Left SDH	Headaches, hemiparesis	/	The hematoma evacuation with burr-hole drainage	CR
Vos et al. (36)	54/M	Cervical myelography	44	Left SDH	Headaches, dizziness, nausea and vomiting.	Epidural blood patch	The hematoma evacuation with burr-hole drainage	CR

(Continued)

Frontiers in Neurology

## TABLE 1 Continued

INDEE I CONTINUCU								
Author	Case	Cause of ICPR	SDH time/d	Location of SDH	Symptoms	The treatment of ICPR	The treatment of SDH	Outcome
Işik et al. (37)	81/M	Laminectomy	50	Bilateral SDH	Headaches, dysphasia, and	Repair of lumbar	The hematoma evacuation with	CR
					facial palsy	dura	burr-hole drainage	
Chiravuri et al. (38)	49/M	Placement of spinal cord	1	Right SDH	Headaches nausea, vomiting,	/	The hematoma evacuation with	CR
		stimulator			and altered mental status		craniotomy	
Suess et al. (39)	57/M	Lumbar myelography	7	Left SDH	Headaches and dizziness	/	The hematoma evacuation with	CR
							craniotomy	
Dawley et al. (40)	26/F	Spinal anesthesia.	1	Right SDH	Headaches nausea, vomiting,	/	The hematoma evacuation with	CR
					altered mental status,		craniotomy	
Rosario and Rajan (41)	62/M	Placement and removal of	8	Left SDH	Drowsiness, motor deficit	Epidural blood	The hematoma evacuation with	CR
		lumbar drain				patch	craniotomy	
Oktay et al. (42)	38/F	Microdiscectomy	21	Right SDH	Headache	Repair of lumbar	The hematoma evacuation with	CR
						dura	craniotomy	
Gioia et al. (43)	40/F	Spinal anesthesia	1.5	Left SDH	Headaches and coma	/	The hematoma evacuation with	Died
							craniotomy	
Machurot et al. (44)	53/F	Spinal anesthesia	2	Right SDH	Coma	/	The hematoma evacuation with	PR
							craniotomy	
Ramos-aparici et al. (45)	31/F	Spinal anesthesia	2	Right SDH	Headaches, visual	/	The hematoma evacuation with	PR
					disturbance, altered mental		craniotomy	
					status and hemiparesis			
This report	54/M	Cupping therapy	1	Right SDH	Headaches and motor deficit	/	The conservative treatment with ATO	CR
							and DEX	
This report	48/F	Cupping therapy	1	Bilateral SDH	Headaches, nausea, and	/	The conservative treatment with ATO	CR
					vomiting		and DEX	
This report	44/M	Cupping therapy	1	Bilateral SDH	Headaches, vomiting and	/	The conservative treatment with ATO	Operation after invalidation
					dizziness		and DEX	in conservative treatment

SDH, Subdural Hematoma; ICPR, Intracranial Pressure Reduction; M, Male; F, Female; ATO, Atorvastatin; DEX, Dexamethasone; CR, Complete Recovery; PR, Partial Recovery.

#### 10.3389/fneur.2022.900145

# Conclusions

Despite the popularity of cupping therapy, its side effects and dangers are rarely mentioned. We reported three cases of SDH that were possibly derived or aggravated by ICPR caused by substandard cupping therapy. From our experience, technicians should fully assess a patient's condition and medical history, and ensure not to place cups at ONJ to avoid injurious results or deterioration of an existing SDH. Moreover, the pathophysiology by which cupping causes SDH needs further investigations.

## Data availability statement

The original contributions presented in the study are included in the article/supplementary material, further inquiries can be directed to the corresponding author/s.

## **Ethics statement**

The studies involving human participants were reviewed and approved by the Ethical Committee of Tianjin Medical University General Hospital. Written informed consent was obtained from the individual(s) and/or minor(s)' legal guardian/next of kin for the publication of any potentially identifiable images or data included in this article.

# Author contributions

TX is responsible for the writing, data collection, drawing, and reviewing, while RJ is responsible for the review, direction,

## References

1. Sciubba DM, Kretzer RM, Wang PP. Acute intracranial subdural hematoma following a lumbar CSF leak caused by spine surgery. *Spine*. (2005) 30:E730-2. doi: 10.1097/01.brs.0000192208.66360.29

2. Zeidan A, Farhat O, Maaliki H, Baraka A. Does postdural puncture headache left untreated lead to subdural hematoma? Case report and review of the literature. *Int J Obstet Anesth.* (2006) 15:50–8. doi: 10.1016/j.ijoa.2005.07.001

3. Neff S, Subramaniam RP. Monro-Kellie Doctrine. J Neurosurg. (1996) 85:1195. doi: 10.3171/jns.1996.85.6.1195

4. Dickerman RD, Morgan J. Acute intracranial subdural hematoma following a lumbar CSF leak caused by spine surgery. *Spine.* (2006) 31:1513–4. doi: 10.1097/01.brs.000022023.81263.3c

5. Yamashima T, Friede RL. Why do bridging veins rupture into the virtual subdural space? *J Neurol Neurosurg Psychiatry.* (1984) 47:121–7. doi: 10.1136/jnnp.47.2.121

6. Eisenberg DM, Davis RB, Ettner SL, Appel S, Wilkey S, Van Rompay M, et al. Trends in alternative medicine use in the United States, 1990-1997: results of a follow-up national survey. *JAMA*. (1998) 280:1569–75. doi: 10.1001/jama.280.18.1569

7. Cao H, Li X, Liu J. An updated review of the efficacy of Cupping therapy. *PLoS One.* (2012) 7:e31793. doi: 10.1371/journal.pone.0031793

and financial support. Others are responsible for data collection. All authors contributed to the article and approved the submitted version.

# Funding

The staff received salary support from the General Hospital of Tianjin Medical University and the Neurological Institute of Tianjin. This study was supported by the National Natural Science Foundation of China (*via* grant no.82001323 to CG, grant no. 82071390 to RJ), the Tianjin Research Program of Application Foundation, and Advanced Technology (*via* grant no. 19YFZCSY00650 to RJ) and the Clinical Study of Tianjin Medical University (2017kylc007 to RJ).

# **Conflict of interest**

The authors declare that the research was conducted in the absence of any commercial or financial relationships that could be construed as a potential conflict of interest.

## Publisher's note

All claims expressed in this article are solely those of the authors and do not necessarily represent those of their affiliated organizations, or those of the publisher, the editors and the reviewers. Any product that may be evaluated in this article, or claim that may be made by its manufacturer, is not guaranteed or endorsed by the publisher.

8. Lowe DT. Cupping therapy: an analysis of the effects of suction on skin and the possible influence on human health. *Complement Ther Clin Pract.* (2017) 29:162–8. doi: 10.1016/j.ctcp.2017.09.008

9. Tenhunen R, Marver HS, Schmid R. Microsomal heme oxygenase. Characterization of the enzyme J Biol Chem. (1969) 244:6388– 94. doi: 10.1016/S0021-9258(18)63477-5

10. Weis N, Weigert A, von Knethen A, Brüne B. Heme oxygenase-1 contributes to an alternative macrophage activation profile induced by apoptotic cell supernatants. *Mol Biol Cell.* (2009) 20:1280–8. doi: 10.1091/mbc.e08-10-1005

11. Husseini M, Wang GS, Patrick C, Crookshank JA, MacFarlane AJ, Noel JA, et al. Heme oxygenase-1 induction prevents autoimmune diabetes in association with pancreatic recruitment of m2-like macrophages, mesenchymal cells, and fibrocytes. *Endocrinology.* (2015) 156:3937–49. doi: 10.1210/en.2015-1304

12. Tu TH, Joe Y, Choi HS, Chung HT Yu R. Induction of heme oxygenase-1 with hemin reduces obesity-induced adipose tissue inflammation via adipose macrophage phenotype switching. *Mediators Inflamm.* (2014) 2014:290708. doi: 10.1155/2014/290708

13. Ndisang JF, Mishra M. The heme oxygenase system selectively suppresses the proinflammatory macrophage M1 phenotype and potentiates insulin

signaling in spontaneously hypertensive rats. Am J Hypertens. (2013) 26:1123-31. doi: 10.1093/ajh/hpt082

14. Hou X, He X, Zhang X, Liao F, Hung YJ, Jan YK. Using laser doppler flowmetry with wavelet analysis to study skin blood flow regulations after Cupping Therapy. *Skin Res Technol.* (2021) 27:393–9. doi: 10.1111/srt.12970

15. Hou X, Wang X, Griffin L, Liao F, Peters J, Jan YK. Immediate and delayed effects of cupping therapy on reducing neuromuscular fatigue. *Front Bioeng Biotechnol.* (2021) 9:678153. doi: 10.3389/fbioe.2021.678153

16. Ghods R, Sayfouri N, Ayati MH. Anatomical features of the interscapular area where wet Cupping therapy is done and its possible relation to acupuncture meridians. *J Acupunct Meridian Stud.* (2016) 9:290–6. doi: 10.1016/j.jams.2016.06.004

17. Wang D, Gao C, Xu X, Chen T, Tian Y, Wei H, et al. Treatment of chronic subdural hematoma with atorvastatin combined with low-dose dexamethasone: phase ii randomized proof-of-concept clinical trial. *J Neurosurg.* (2020). 134:1–9. doi: 10.3171/2019.11.JNS192020

18. Khorasanizadeh M, Chang YM, Enriquez-Marulanda A, Mizuhashi S, Salem MM, Gomez-Paz S, et al. Morphological changes in chronic subdural hematomas following upfront middle meningeal artery embolization: sequence, timing, and association with outcomes. *J Neurosurg.* (2021). 137:1-14. doi: 10.3171/2021.8.JNS211691

19. Nakaguchi H, Tanishima T, Yoshimasu N. Factors in the natural history of chronic subdural hematomas that influence their postoperative recurrence. *J Neurosurg.* (2001) 95:256–62. doi: 10.3171/jns.2001.95.2.0256

20. Duhem R, Vinchon M, Tonnelle V, Soto-Ares G, Leclerc X. [Main temporal aspects of the MRI signal of subdural hematomas and practical contribution to dating head injury]. *Neurochirurgie.* (2006) 52:93–104. doi: 10.1016/S0028-3770(06)71203-6

21. Kurokawa Y, Ishizaki E, Inaba K. Bilateral chronic subdural hematoma cases showing rapid and progressive aggravation. *Surg Neurol.* (2005) 64:444–9. doi: 10.1016/j.surneu.2004.12.030

22. Mayanagi K, Nakatsukasa M, Inamasu J. cerebrospinal fluid leakage at the lumbar spine: a unique cause of delayed neurologic deterioration in a traumatic acute subdural hematoma patient. *Asian J Neurosurg.* (2019) 14:219–22. doi: 10.4103/ajns.AJNS\_185\_17

23. Bjärnhall M, Ekseth K, Boström S, Vegfors M. Intracranial subdural haematoma-a rare complication following spinal anaesthesia. *Acta Anaesthesiol Scand.* (1996) 40:1249–51. doi: 10.1111/j.1399-6576.1996.tb05559.x

24. Bisinotto FM, Dezena RA, Fabri DC, Abud TM, Canno LH. Intracranial subdural hematoma: a rare complication following spinal anesthesia: case report. *Rev Bras Anestesiol.* (2012) 62:88–95. doi: 10.1016/S0034-7094(12)70107-1

25. Vien C, Marovic P, Ingram B. epidural anesthesia complicated by subdural hygromas and a subdural hematoma. *Case Rep Anesthesiol.* (2016) 2016:5789504. doi: 10.1155/2016/5789504

26. Bhimani R, Bhimani F, Singh P. Subdural hemorrhage after scoliosis and detethering of cord surgery. *Case Rep Med.* (2018) 2018:5061898. doi: 10.1155/2018/5061898

27. Beier AD, Soo TM, Claybrooks R. subdural hematoma after microdiscectomy: a case report and review of the literature. *Spine J.* (2009) 9:e9-e12. doi: 10.1016/j.spinee.2009.06.012

28. Watanabe A, Takai H, Ogino S, Ohki T, Ohki I. Intracranial subdural hematoma after resection of a thoracic spinal cord tumor. *J Spinal Disord Tech.* (2002) 15:533–6. doi: 10.1097/00024720-200212000-00019

29. Martinez-Lage JF, Lopez-Guerrero AL, Piqueras C, Almagro MJ, Gilabert A. Intracranial hemorrhage following surgery for occult spinal dysraphism: a casebased update. *Childs Nerv Syst.* (2015) 31:837–42. doi: 10.1007/s00381-015-2682-x

30. Burkhard PR, Duff JM. Bilateral subdural hematomas following routine lumbar diskectomy. *Headache.* (2000) 40:480–2. doi: 10.1046/j.1526-4610.2000.00072.x

31. Magro E, Remy-Neris O, Seizeur R, Allano V, Quinio B, Dam-Hieu P. Bilateral subdural hematoma following implantation of intrathecal drug delivery device. *Neuromodulation*. (2011) 14:179– 81. doi: 10.1111/j.1525-1403.2011.00335.x

32. Kelsaka E, Sarihasan B, Baris S, Tur A. Subdural hematoma as a late complication of spinal anesthesia. *J Neurosurg Anesthesiol.* (2003) 15:47–9. doi: 10.1097/00008506-200301000-00008

33. Kim M, Park KS. Intracranial chronic subdural hematoma presenting with intractable headache after cervical epidural steroid

injection. J Korean Neurosurg Soc. (2015) 58:144-6. doi: 10.3340/jkns.2015. 58.2.144

34. Lu CH, Ho ST, Kong SS, Cherng CH, Wong CS. Intracranial subdural hematoma after unintended durotomy during spine surgery. *Can J Anaesth.* (2002) 49:100–2. doi: 10.1007/BF03020428

35. Maugeri R, Giugno A, Graziano F, Visocchi M, Giller C, Iacopino DG. Delayed chronic intracranial subdural hematoma complicating resection of a tanycytic thoracic ependymoma. *Surg Neurol Int.* (2016) 7:S20–2. doi: 10.4103/2152-7806.173563

36. Vos PE, de Boer WA, Wurzer JA, van Gijn J. Subdural hematoma after lumbar puncture: two case reports and review of the literature. *Clin Neurol Neurosurg.* (1991) 93:127–32. doi: 10.1016/0303-8467(91)90053-R

37. Işik S, Yilmaz B, Ekşi M, Özcan-Ekşi EE, Akakin A, Toktaş ZO, et al. Delayed onset intracranial subdural hematoma following spinal surgery. *J Craniofac Surg.* (2016) 27:e370–3. doi: 10.1097/SCS.00000000002632

38. Chiravuri S, Wasserman R, Chawla A, Haider N. Subdural hematoma following spinal cord stimulator implant. *Pain Phys.* (2008) 11:97–101.

39. Suess O, Stendel R, Baur S, Schilling A, Brock M. Intracranial haemorrhage following lumbar myelography: case report and review of the literature. *Neuroradiology*. (2000) 42:211–4. doi: 10.1007/s002340050049

40. Dawley B, Hendrix A. Intracranial subdural hematoma after spinal anesthesia in a parturient. *Obstet Gynecol.* (2009) 113:570–3. doi: 10.1097/AOG.0b013e318195c15b

41. Rosario LE, Rajan GR. Repeat subdural hematoma after uncomplicated lumbar drain discontinuation: a case report. *A A Pract.* (2019) 13:107–9. doi: 10.1213/XAA.00000000001005

42. Oktay K. Subdural hematoma related to dural tear during lumbar spine surgery: a case report and review of the literature. *Neurol India.* (2020) 68:903–5. doi: 10.4103/0028-3886.293459

43. Gioia S, Mirtella D, Lancia M, Suadoni F, Cingolani M. Fatal acute intracranial subdural hematoma after spinal anesthesia for cesarean delivery: case report and review of the literature. *Am J Forensic Med Pathol.* (2019) 40:381–5. doi: 10.1097/PAF.0000000000505

44. Machurot PY, Vergnion M, Fraipont V, Bonhomme V, Damas F. Intracranial subdural hematoma following spinal anesthesia: case report and review of the literature. *Acta Anaesthesiol Belg.* (2010) 61:63–6.

45. Ramos-Aparici R, Segura-Pastor D, Edo-Cebollada L, Vila-Sánchez M. Acute subdural hematoma after spinal anesthesia in an obstetric patient. *J Clin Anesth.* (2008) 20:376–8. doi: 10.1016/j.jclinane.2008.01.010

46. Moen V, Dahlgren N, Irestedt L. Severe neurological complications after central neuraxial blockades in Sweden 1990-1999. *Anesthesiology*. (2004) 101:950–9. doi: 10.1097/00000542-200410000-00021

47. Uto T, Yonezawa N, Komine N, Tokuumi Y, Torigoe K, Koda Y, et al. A delayed-onset intracranial chronic subdural hematoma following a lumbar spinal subdural hematoma: a case report. *Medicine*. (2018) 97:e12479. doi: 10.1097/MD.00000000012479

48. Sharshar T, Lamy C, Mas JL. Incidence and causes of strokes associated with pregnancy and puerperium. A study in public hospitals of ile de france stroke in pregnancy study group. *Stroke.* (1995) 26:930–6. doi: 10.1161/01.STR.26.6.930

49. Yousefshahi F. Dexamethasone Increases the Frequency of Post-Dural Puncture Headache (PDPH): an evidence based reality. *Anesth Pain Med.* (2017) 7:e42426. doi: 10.5812/aapm.42426

50. Evans RW, Armon C, Frohman EM, Goodin DS. Assessment: prevention of post-lumbar puncture headaches: report of the therapeutics and technology assessment subcommittee of the american academy of neurology. *Neurology.* (2000) 55:909–14. doi: 10.1212/WNL.55.7.909

51. Armon C, Evans RW. Therapeutics, Technology Assessment Subcommittee of the American Academy of N. Addendum to assessment: prevention of postlumbar puncture headaches: report of the therapeutics and technology assessment subcommittee of the american academy of neurology. *Neurology*. (2005) 65:510– 2. doi: 10.1212/01.wnl.0000173034.96211.1b

52. Gerard C, Busl KM. Treatment of acute subdural hematoma. *Curr Treat Options Neurol.* (2014) 16:275. doi: 10.1007/s11940-013-0275-0

53. Jiang R, Zhao S, Wang R, Feng H, Zhang J, Li X, et al. Safety and efficacy of atorvastatin for chronic subdural hematoma in chinese patients: a randomized clinicaltrial. *JAMA Neurol.* (2018) 75:1338–46. doi: 10.1001/jamaneurol.201 8.2030