An unusual case of fulminant leptospiral myocarditis: a case report

Chun Yuan Khoo (1) 1*, Choon Ta Ng¹, Shuwei Zheng (1) 2, and Loon Yee Teo¹

¹Department of Cardiology, National Heart Centre, 5 Hospital Drive, Singapore 169609, Singapore; ²Department of Infectious Diseases, Singapore General Hospital, Singapore 169608, Singapore

For the podcast associated with this article, please visit https://academic.oup.com/ehicr/pages/podcast

Received 3 February 2019; first decision 20 May 2019; accepted 25 September 2019; online publish-ahead-of-print 21 October 2019

Background	Fulminant myocarditis secondary to leptospirosis is rare and associated with poor outcomes.	
Case summary	We describe a 60-year-old gentleman with fulminant leptospiral myocarditis and profound cardiogenic shock requiring veno-arterial extracorporeal membrane oxygenator (VA-ECMO) support. He was given high-dose pulse steroids early on post-VA-ECMO implantation and achieved full recovery. To our knowledge, this is the first reported case of leptospiral myocarditis with multiorgan dysfunction successfully managed by VA-ECMO and high-dose pulse steroids.	
Discussion	This case report highlights the potential benefits of steroids in the management of leptospiral myocarditis which requires further validation. Early aggressive supportive management with ECMO should be considered in patients with fulminant leptospiral myocarditis.	
Keywords	Case report • Fulminant leptospirosis • Myocarditis • Extracorporeal membrane oxygenator • Pulse	

Learning points

 Fulminant leptospiral myocarditis requires early aggressive management including extracorporeal membrane oxygenation support if required.

steroids

Leptospiral myocarditis may benefit from steroid therapy. This
could be related to the immune-mediated pathogenesis of the
disease.

Introduction

Leptospirosis is a zoonosis caused by the spirochaetes of the genus Leptospira. Clinical course is variable. A myriad of organ dysfunction

may result. It runs a biphasic course characterized by an acute septicaemic phase followed by an 'immune' phase. ¹⁻³ Severe leptospirosis carries a high mortality rate. Myocarditis usually occurs beyond the first week of illness. ⁴ Myocardial involvement may be subclinical or may result in electrocardiogram abnormalities. ^{1,3,5} Severe cardiac dysfunction is rare. ⁶

We report a case of acute fulminant myocarditis with cardiogenic shock secondary to leptospirosis. Our patient required veno-arterial extracorporeal membrane oxygenation (VA-ECMO) support and was treated with high-dose pulse steroids and antimicrobial therapy early on. He achieved complete myocardial recovery and was discharged well.

Peer-reviewers: Lingwei Wang and Dan Octavian Nistor

Compliance Editor: Rahul Mukherjee

Supplementary Material Editor: Ross Thomson

© The Author(s) 2019. Published by Oxford University Press on behalf of the European Society of Cardiology.

This is an Open Access article distributed under the terms of the Creative Commons Attribution Non-Commercial License (http://creativecommons.org/licenses/by-nc/4.0/), which permits non-commercial re-use, distribution, and reproduction in any medium, provided the original work is properly cited. For commercial re-use, please contact journals.permissions@oup.com

^{*} Corresponding author. Tel: (65) 6704 8907, Email: khoo.chun.yuan@singhealth.com.sg Handling Editor: Matteo Cameli

C.Y. Khoo et al.

Timeline

	Events
2 weeks prior to	Contact with outdoor inflatable pool, likely the
admission	index exposure to Leptospira.
4–5 days prior to	Fever, myalgia, and cough. Flew to Singapore
admission	from Australia. Syncope on day of admission
Day of admission	Hypotensive on arrival which was fluid respon-
,	sive. Had Type 1 respiratory failure requiring
	non-rebreathable mask. Treated as respira-
	tory tract infection with antibiotics.
	Transthoracic echocardiogram (TTE) at
	admission showed left ventricular ejection
	fraction (LVEF) of 42%.
Day 2–3 of	Developed alternating bundle branch block and
admission	transient pulseless electrical activity.
udinission	Subsequently developed ventricular
	tachycardia (VT) which was terminated by
	amiodarone. Patient went into ventricular es-
	cape rhythm with recurrent non-sustained
	VT. Temporary pacing wire inserted.
	Coronary angiogram showed minor coronary
	, , , , , , , , , , , , , , , , , , , ,
	artery disease. Rapidly developed refractory
	cardiogenic shock. Veno-arterial extracor-
	poreal membrane oxygenator (VA-ECMO)
	inserted. Urgent endomyocardial biopsy is
D 4	done.
Day 4	No pulse pressure or cardiac rhythm while on
	VA-ECMO support. Bedside TTE showed se-
	verely depressed LVEF of <10%. Continuous
	renal replacement therapy initiated in view of
	acute kidney injury. Given pulse intravenous
	(IV) methylprednisolone. A total of 2 g of IV
	methylprednisolone was given over the first
	3 days followed by tapering doses of prednis-
5 5 44	olone in the following 7 days.
Days 5-11	Gradual return of cardiac rhythm and improve-
	ment in blood pressure. LVEF improved on
	serial TTE. Inotropes weaned off.
	Extracorporeal membrane oxygenation
	explanted on D11 of admission.
After 3 weeks	Transthoracic echocardiogram showed normal
	LV cavity size and LVEF 65%. Renal function
	normalized. Patient was discharged well after
	a period of rehabilitation.

Case presentation

A 60-year-old Chinese male visiting from Australia presented to our hospital with syncope. He had been having cough, fever, myalgia, and

malaise for the past 4–5 days. Past medical history included atrial fibrillation (AF) and hypertension. Drug history includes aspirin, perindopril, and atenolol. No history of illicit drug use. He reported contact with water from his outdoor inflatable pool 2 weeks ago in Australia.

Patient was hypotensive on arrival at the emergency department and required fluid resuscitation with improvement in blood pressure. He had Type 1 respiratory failure requiring non-rebreathable mask. Pulse was irregularly irregular, heart rate was 100 b .p.m. There were no audible murmurs. Coarse crepitations were heard in the left lung.

Laboratory investigations on admission were notable for elevated transaminases and elevated troponin T levels. Serum troponin T was 1041 ng/L. Serum alanine transaminase was 181 U/L while aspartate transaminase was 137 U/L. Chest radiograph showed cardiomegaly with bilateral infiltrates and a right pleural effusion. Ultrasound-guided pleural aspiration revealed haemorrhagic contents. Electrocardiogram showed AF with a right bundle branch block pattern (Figure 1A).

Transthoracic echocardiogram (TTE) on admission showed moderately depressed left ventricular ejection fraction (LVEF) of 42%.

Patient was initially treated as for respiratory tract infection and possible Type 2 myocardial infarction with intravenous (IV) ceftriax-one and doxycycline.

On Day 2 of admission, the patient's rhythm was noted to be in alternating right and left bundle branch block (*Figure 1B*). He then developed a transient episode of pulseless electrical activity. There was return of spontaneous circulation within seconds after resuscitation with a bolus dose of IV adrenaline 1 mg and cardio-pulmonary resuscitation. Monomorphic ventricular tachycardia (VT) followed. This was terminated within a minute with a bolus dose of IV amiodarone 150 mg. He subsequently developed recurrent runs of non-sustained VT (NSVT) and was given 100 mg of IV lignocaine.

Dual inotropes were required to maintain blood pressure. Patient was in bradycardia with ventricular escape rhythm and had recurrent runs of NSVT. Temporary pacing wire was inserted. Coronary angiogram showed minor coronary artery disease. Veno-arterial extracorporeal membrane oxygenator was implanted for refractory cardiogenic shock. A centrifugal ECMO pump system was used with cannulation of the right femoral artery and left femoral vein. A distal perfusion cannula was inserted at the right proximal superficial femoral artery to reduce risk of right lower limb ischaemia. Extracorporeal membrane oxygenation flow was maintained between 3 to 4 L per minute.

Urgent endomyocardial biopsy was performed to confirm the clinical diagnosis of fulminant myocarditis and to determine the underlying aetiology. Endomyocardial histology demonstrated features consistent with myocarditis with predominantly lymphocytic infiltrates.

After ECMO implantation, patient continued to have runs of monomorphic VT of varying morphologies. The recurrent runs of VT were not amenable to chemical and electrical cardioversion or overdrive pacing. Ablation was not considered in view of varying morphologies of VT and underlying aetiology was deemed secondary to myocardial inflammation.

Fulminant leptospiral myocarditis

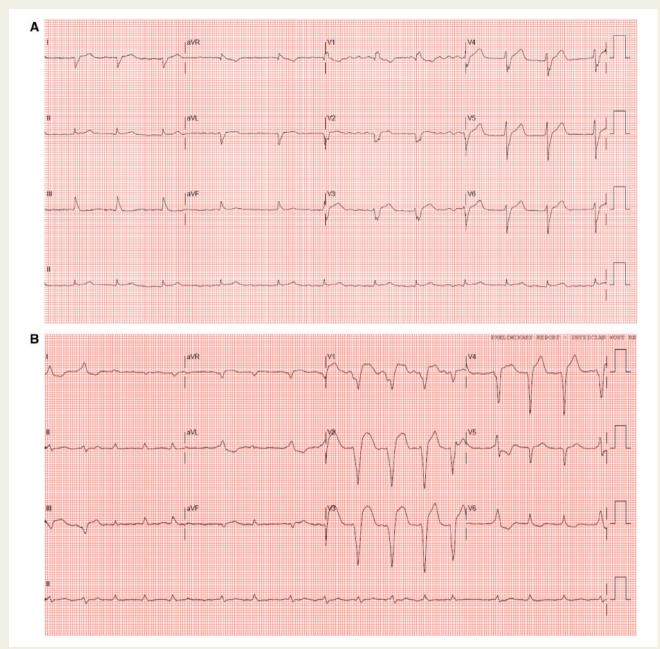

Figure I Electrocardiogram of patient. (A) On presentation, showing atrial fibrillation with right bundle branch block pattern. (B) Electrocardiogram when patient went into alternating right bundle branch block and left bundle branch block.

Repeat TTE showed severely depressed LVEF of <10%. There was subsequently no pulse pressure or cardiac rhythm while patient was on VA-ECMO support. Continuous renal replacement therapy was commenced for acute kidney injury. Decision was made to empirically pulse high -dose IV methylprednisolone as endomyocardial histology confirmed acute myocarditis without obvious pathogens or viral cytopathic features present. One gram of IV methylprednisolone was given, then 500 mg per day over the next 2 days, followed by tapering doses of prednisolone, 30 mg b.i.d. for 2 days, 25 mg b.i.d. for 2 days, 20 mg b.i.d. for 2 days, and then 15 mg b.i.d. for 2 days. Haemodynamic status improved over the following week. Inotropes

were weaned off by Day 6 of admission. Veno-arterial extracorporeal membrane oxygenator was successfully explanted after ten days of support. A total of 14 days of IV ceftriaxone and oral doxycycline was given.

He was extensively evaluated for an underlying infective aetiology. Multiple blood cultures were negative. Respiratory virus polymerase chain reaction test was negative. A search for evidence of parvovirus, Epstein–Barr virus, cytomegalovirus, herpes simplex virus, dengue virus, Zika virus, chikungunya virus, human immunodeficiency virus, hepatitis B/C virus, toxoplasma, rickettsia from blood, serum, and urine did not yield any

C.Y. Khoo et al.

positive results except for a paired convalescent leptospira enzyme-linked immunosorbent assay (ELISA). The initial leptospira IgM at admission was negative, but a convalescent repeat 2 weeks later returned positive, supporting the diagnosis of acute leptospirosis.

After recovery of haemodynamics, patient was started on heart failure treatment, including bisoprolol and hydralazine, isosorbide dinitrate combination. Angiotensin-converting enzyme inhibitors were not started, while renal function was recovering.

There were no further episodes of malignant arrhythmia. Transthoracic echocardiogram done before discharge showed normal LV cavity size and LVEF of 65%. He was discharged stable 3 weeks after admission.

Discussion

Fulminant leptospiral myocarditis is associated with a high mortality rate. Timely recognition and management including appropriate antimicrobial and supportive therapy are pivotal. Our patient had a clinical presentation and exposure history compatible with that of severe leptospirosis. Presence of bilateral pulmonary infiltrates and haemorrhagic pleural effusion with respiratory failure raise suspicion of pulmonary haemorrhage syndrome related to leptospirosis. Capillary damage in the lungs and pleurae caused by direct toxic effect of the organism have been thought to result in petechiae and ecchymoses accounting for the respiratory manifestations.⁸ This diagnosis is supported by exclusion of major causative pathogens and a supporting positive convalescent leptospira ELISA, which is highly specific at 93.4%. The gold standard for diagnosis includes the microscopic agglutination test and culture, both of which have their limitations in early diagnosis, and are not widely available. Over the years, molecular tests, including polymerase chain reaction and isothermal amplification techniques have emerged as reliable diagnostic modalities in the early diagnosis of leptospirosis, when tested on blood or urine specimens. 10 Such rapid tests, however, are limited by their lack of availability in many laboratories.

Benefit of steroids remains unestablished although there have been case reports and small series demonstrating the efficacy of steroids in severe leptospirosis, especially the pulmonary complications. ^{11,12} A descriptive study of the efficacy of bolus methylprednisolone in severe leptospirosis in Sri Lanka showed that steroids may improve survival outcomes in severe leptospirosis, specifically those with pulmonary complications. However, the benefit did not extend to those with established multiorgan dysfunction and comorbidities at the time of initiation of steroids in their study. All the study patients had received standard treatment with IV benzylpenicillin, with addition of IV ceftriaxone in patients who had severe leptospirosis. ¹²

Myocarditis usually occurs during the 5–7th day of leptospiral infection.⁴ This coincides with the 'immunogenic' phase of the disease. Anti-inflammatory properties of steroids have been postulated to reduce myocardial injury and oedema, thus improving chances of recovery.¹² Conversely, worsening of bacterial infection can occur if steroids were administered during the initial 'infective phase' of the disease.

In our patient, main complication was that of acute fulminant myocarditis with cardiogenic shock requiring VA-ECMO support. Rapid deterioration occurred after at least 4–5 days of initial infective symptoms. At time of initiation of pulse steroids, he had multi-organ dysfunction involving the hepatic, pulmonary, renal, and cardiac systems. He made significant improvements in his haemodynamic status with eventual complete recovery of myocardial function. We postulate that he was in the 'immunogenic' phase of the disease, accounting for his good response to steroids.

Management of haemodynamic instability associated with leptospiral myocarditis is primarily supportive. In our case, VA-ECMO therapy was used as a bridge to recovery. A similar reported case of a patient with fulminant leptospiral myocarditis complicated by cardiogenic shock and VT in Sri Lanka demised despite antimicrobials, pulse steroids, and inotropic support.⁴

Conclusion

Leptospirosis resulting in acute fulminant myocarditis should be considered in patients with risk factors such as occupational exposure, and those who stay in endemic areas. Although yet unvalidated, there may be potential benefits in the use of high -dose pulse steroids in the treatment of fulminant myocarditis caused by leptospirosis. More studies would be required to confirm the efficacy of pulsed steroids in this group of patients. Early initiation of appropriate antimicrobials and early supportive treatment such as VA-ECMO support, including consideration of high-dose pulse steroids where appropriate, can improve survival.

Lead author biography



Chun Yuan Khoo is currently an Associate Consultant in Cardiology practising in National Heart Centre Singapore. She is pursuing a fellowship in Heart Failure and has a special interest in echocardiography.

Supplementary material

Supplementary material is available at European Heart Journal - Case Reports online.

Slide sets: A fully edited slide set detailing this case and suitable for local presentation is available online as Supplementary data.

Consent: The author/s confirm that written consent for submission and publication of this case report including image(s) and associated text has been obtained from the patient in line with COPE guidance.

Conflict of interest: none declared.

References

- Bharti AR, Nally JE, Ricaldi JN, Matthias MA, Diaz MM, Levett PN, Gilman RH, Willig MR, Gotuzzo E, Vinetz JM; Peru-United States Leptospirosis Consortium. Leptospirosis: a zoonotic disease of global importance. *Lancet Infect Dis* 2003;3:757–771.
- Ranawaka N, Jeevagan V, Karunanayake P, Jayasinghe S. Pancreatitis and myocarditis followed by pulmonary hemorrhage, a rare presentation of leptospirosis—a case report and literature survey. BMC Infect Dis 2013;13:38.
- 3. Levett PN. Leptospirosis. Clin Microbiol Rev 2001;14:296–326.
- Pushpakumara J, Prasath T, Samarajiwa G, Priyadarshani S, Perera N, Indrakumar J. Myocarditis causing severe heart failure—an unusual early manifestation of leptospirosis: a case report. BMC Res Notes 2015;8:80.
- Dixon AC. The cardiovascular manifestations of leptospirosis. West J Med 1991; 154:331–334.
- Kinjal Shah GPA, Kamat RN, Deshpande JR. Cardiac findings in leptospirosis. J Clin Pathol 2010;63:119–123.

- Mona Shastri ND, Desai E, Chitara M, Bhatt A. Spectrum of radiological findings in leptospirosis on chest radiography and ultrasonography-study during epidemics in South Gujarat Region of India. Int J Anat Radiol Surg 2017;6: RO07–RO12.
- 8. Poh SC, Soh CS. Lung manifestations in leptospirosis. Thorax 1970;25:751.
- Signorini ML, Lottersberger J, Tarabla HD, Vanasco NB. Vanasco Enzyme-linked immunosorbent assay to diagnose human leptospirosis: a meta-analysis of the published literature. Epidemiol Infect 2013;141:22–32.
- Picardeau M, Bertherat E, Jancloes M, Skouloudis AN, Durski K, Hartskeerl RA. Rapid tests for diagnosis of leptospirosis: current tools and emerging technologies. Diagn Microbiol Infect Dis 2014;78:1–8.
- Shenoy VV, Nagar VS, Chowdhury AA, Bhalgat PS, Juvale NI. Pulmonary leptospirosis: an excellent response to bolus methylprednisolone. *Postgrad Med J* 2006;82:602–606.
- Kularatne SA, Budagoda BD, de Alwis VK, Wickramasinghe WM, Bandara JM, Pathirage LP, Gamlath GR, Wijethunga TJ, Jayalath WA, Jayasinghe C, Pinto V, Somaratne P, Kumarasiri PV. High efficacy of bolus methylprednisolone in severe leptospirosis: a descriptive study in Sri Lanka. Postgrad Med J 2011;87:13–17.