Original Article

Check for updates

A Case Series of Ingested Open Safety Pin Removal Using a Proposed Endoscopic Removal Technique Algorithm

Kaan Demiroren 💿

Department of Pediatric Gastroenterology, University of Health Sciences, Yuksek Ihtisas Teaching Hospital, Bursa, Turkey

ABSTRACT

Purpose: Safety pin ingestion is common in some regions of the world and may lead to severe morbidity and mortality. The aim of this study was to present some practical suggestions for ingested safety pins using an accompanying algorithm, presented for the first time in the literature to the best of our knowledge.

Methods: Twenty children with ingested safety pins during a 4-year period were retrospectively included in the study.

Results: Median age of patients was 9.5 months (interquartile range, 6.3–14 months), and 70% were girls. On endoscopic examination, safety pins were observed in the stomach (25%), duodenal bulb (20%), upper esophagus (15%), middle esophagus (10%), and second part of the duodenum (10%) but were not observed in 20% of the cases. Safety pins were removed using endoscopy in 15 cases (75%). In four cases (20%), no safety pin was observed on endoscopic examination. In one case (5%) involving a 6-month-old infant, the safety pin could not be removed although it was observed using endoscopy. No surgical intervention was needed for any patient. No complications such as perforation or deaths developed, except for erosions, due to the foreign body removal procedure.

Conclusion: Safety pins are easily removed endoscopically. The best option is to remove the safety pin using endoscopy while it is still in the esophagus and stomach. For this reason, endoscopic procedures should be performed as soon as possible in children who have ingested safety pins.

Keywords: Safety pin; Endoscopic, Foreign body; Algorithms

INTRODUCTION

Foreign body ingestion in children is a common public health problem worldwide. In the United States of America, foreign body ingestions cause approximately 1,500 deaths per year [1]. Of the 23,087 cases of foreign body ingestion reported by the American Association of Poison Control Centers in 2015, 64% involve children aged ≤5 years [2]. Although >80% of the gastrointestinal foreign bodies can be spontaneously excreted, some lead to severe morbidity and mortality [3].

OPEN ACCESS

Received: Nov 6, 2018 Revised: Jan 10, 2019 Accepted: Jan 31, 2019

Correspondence to

Kaan Demiroren

Department of Pediatric Gastroenterology, University of Health Sciences, Yuksek Ihtisas Teaching Hospital, Mimar Sinan, 16000, Yildirim, Bursa, Turkey. E-mail: kaandemiroren@yahoo.com

Copyright © 2019 by The Korean Society of

Pediatric Gastroenterology, Hepatology and Nutrition

This is an open-access article distributed under the terms of the Creative Commons Attribution Non-Commercial License (https:// creativecommons.org/licenses/by-nc/4.0/) which permits unrestricted non-commercial use, distribution, and reproduction in any medium, provided the original work is properly cited.

ORCID iDs

Kaan Demiroren (b) https://orcid.org/0000-0003-1137-1715

Conflict of Interest

The author has no financial conflicts of interest.

Safety pin ingestion has been reported in 1% of children with foreign body ingestions, but it is more common in some regions of the world [4]. In our country, ingested safety pins constitute 7.8–38.6% of all ingested foreign bodies in children [5,6]. The high frequency of safety pin ingestion is somehow our country's cultural phenomenon. Safety pins are mostly used to attach blue beads and other amulets believed to protect the baby against the evil eye or to attach gold jewellery gifts. Babies may usually pull and open these attachments and then swallow the open safety pin.

In the present study, children who had ingested safety pins and underwent endoscopic procedures were evaluated. The aim was to present some practical approaches for ingested safety pins. An algorithmic proposal of endoscopic removal for ingested safety pins was presented for the first time in the literature to the best of our knowledge.

MATERIALS AND METHODS

Patients

Data of 120 children who underwent flexible endoscopic intervention because of ingested foreign bodies during a 4-year period were collected retrospectively. Twenty of them who had ingested safety pins were included. Informed consent was obtained from the parents of all children prior to endoscopy. Principles outlined in the Declaration of Helsinki were followed.

Endoscopic procedure

All patients underwent neck, chest, and/or abdominal radiographies to detect the localization of the foreign body. The nil per os (NPO) status for 6–8 hours was provided prior to the procedure. Sedation was ensured with intravenous midazolam and propofol. Safety was ensured by endotracheal intubation.

Esophagogastroduodenoscopic procedures were performed using 5.9- and 9.4-mm-diameter flexible gastroscopes (Fujinon, 2500, Tokyo, Japan), and the foreign body was removed using rat tooth and alligator jaw grasping forceps. Immediately after the foreign body was removed, re-evaluation of the gastrointestinal mucosa in terms of complications was performed using endoscopy. Ingested safety pins that could not be removed or observed using endoscopy were followed up with radiography until spontaneous clearance was achieved.

RESULTS

The median age of patients was 9.5 months (interquartile range, 6.3–14 months), and 70% were girls. **Table 1** presents details regarding age, sex, localizations of the ingested safety pins during endoscopy, and results of the endoscopic interventions. All patients were admitted to the hospital with foreign body ingestion complaints. All foreign body ingestions were accidental. All patients ingested the safety pins themselves, and the reason why the parents brought the infants to the hospital was that the safety pins were lost. All suspicions were verified on X-ray images.

Endoscopic procedure results

Localizations of safety pins when first observed during endoscopy are presented in **Table 1**. Examples of endoscopic images of ingested safety pins are shown in **Fig. 1**. On endoscopic

Cases	Age (months)	Sex	Localizations of the ingested safety pins during endoscopic examination	Results of the endoscopic interventions
1	140	Female	Upper esophagus	Removed
2	6	Female	Second part of duodenum	Could not be removed
3	13	Male	Upper esophagus	Removed
4	48	Male	Upper esophagus	Removed
5	6	Female	Duodenal bulb	Removed
6	11	Female	Stomach	Removed
7	14	Female	Duodenal bulb	Removed
8	8	Female	Unseen (in middle abdomen at the X-ray)	Unseen
9	10	Female	Duodenal bulb	Removed
10	7	Female	Duodenal bulb	Removed
11	9	Female	Stomach	Removed
12	14	Female	Unseen (in middle abdomen at the X-ray)	Unseen
13	8	Male	Middle esophagus	Removed
14	6	Male	Middle esophagus	Removed
15	3, 5	Female	Stomach	Removed
16	20	Female	Second part of duodenum	Removed
17	8	Male	Stomach	Removed
18	5	Female	Stomach	Removed
19	10	Male	Unseen (in middle abdomen at the X-ray)	Unseen
20	17	Female	Unseen (in middle abdomen at the X-ray)	Unseen

Table 1. The features of the cases with ingested safety pins

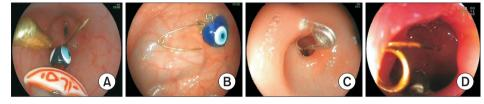

Fig. 1. Examples of endoscopic images of ingested safety pins. (A) A safety pin with an attached blue bead and amulet in the esophagus. (B) A blue bead separated from a safety pin in the stomach. (C) A safety pin with its pin part penetrated totally in the antral mucosa and head part that had entered the duodenal bulb through the pylorus. (D) A safety pin that had penetrated the mucosa of the duodenal bulb.

examination, safety pins were observed in the stomach (25%), duodenal bulb (20%), upper esophagus (15%), middle esophagus (10%), and second part of the duodenum (10%), but these were not observed in 20% of the cases.

Safety pins were removed using endoscopy in 15 cases (75%). In four cases (20%), no safety pin was observed on endoscopic examination. In one case (5%) involving a 6-month-old infant, the safety pin could not be removed although it was observed using endoscopy. The safety pin was in the duodenum, with its body part localized distally; therefore, it could not be held from its body part, and the procedure was terminated. Spontaneous clearance was achieved 2 days later. Thus, all cases wherein safety pins were not observed or removed using endoscopy involved spontaneous clearance.

No surgical intervention was needed for any patient. No complications such as perforations or deaths developed, except for erosions, due to the foreign body removal procedure.

DISCUSSION

Eighteen of the 20 cases of safety pin ingestion involved patients aged <2 years, and the youngest patient was 3.5 months old. The largest safety pin removed in our case series was

approximately 6-cm long. The North American Society for Pediatric Gastroenterology, Hepatology and Nutrition (NASPGHAN) suggests the removal of sharp foreign bodies (i) immediately if they are in the esophagus, (ii) immediately if they are in the stomach and intestines and are symptomatic, (iii) within 24 hours if they are in the stomach and intestines and are asymptomatic via endoscopy first, and (iv) by surgical intervention if endoscopy is not successful and no spontaneous clearance is achieved 3 days after ingestion [7]. The European Society of Gastrointestinal Endoscopy (ESGE) and European Society for Paediatric Gastroenterology Hepatology and Nutrition (ESPGHAN) recommend that if sharp-pointed objects are located in the esophagus, stomach, or proximal duodenum, the removal procedure must be performed within <2 hours, even in asymptomatic children [8]. As suggested by the NASPGHAN and ESGE/ESPGHAN, safety pins, as well as other sharppointed objects, should be removed as soon as possible.

Sarihan et al. [9] reported that they performed right esophagoscopy in 15 children who had ingested safety pins; nine safety pins were removed, five passed out with spontaneous clearance, and one open safety pin lodged at the duodenum required laparotomy. Kalayci et al. [10] reported seven cases of ingested open safety pins. They reported that all safety pins, including four lodged in the esophagus, two in the stomach, and one in the duodenum, were successfully removed.

In a series of 49 cases reported by pediatric surgeons [11], 5 of the 18 safety pins in the esophagus could not be removed using endoscopy; eighteen safety pins in the stomach were left for spontaneous passage, and 7 of these 18 safety pins required surgical intervention; five safety pins below the stomach were spontaneously excreted; and surgical intervention was required for 7 safety pins in the intestines and the last one in the colon. Both in the present study and in other studies, safety pins passing through the duodenum could be excreted spontaneously. However, Gün et al. [11] reported that they had operated on a patient with a safety pin in the colon. In the present study, all cases wherein safety pins were not observed or removed using endoscopy involved spontaneous clearance.

Rupture of the carotid artery [12], hemopericardium and cardiac tamponade [13], duodenocolic fistulas [14], and incarcerated umbilical hernia [15] have also been reported as serious complications. For this reason, endoscopic removal of an ingested safety pin should be immediately arranged following an NPO status. In the current case series, safety pins in the esophagus and stomach were removed easily, while in one case, wherein the safety pin was lodged in the second part of the duodenum, it could not be removed easily. Thus, the best option is to remove the safety pin using endoscopy while it is still in the esophagus and stomach.

An algorithmic proposal for the technique of endoscopic removal for ingested safety pins is presented in **Fig. 2**. This algorithm presents some suggestions on how to remove safety pins with different localizations.

In conclusion, safety pins are easily removed endoscopically. For this reason, endoscopic procedures should be performed as soon as possible in children who have ingested safety pins. To the best of our knowledge, an algorithmic proposal of endoscopic removal for ingested safety pins has not been presented in the literature. A limitation of the study is that this was a single-center study. Therefore, there is a need for multicenter studies to evaluate these presented proposals.

pghn

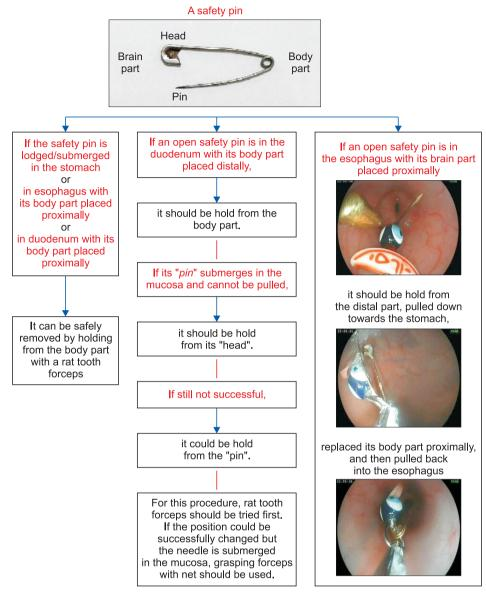

Fig. 2. An algorithmic proposal for the technique of endoscopic removal for ingested safety pins.

REFERENCES

- 1. Uyemura MC. Foreign body ingestion in children. Am Fam Physician 2005;72:287-91. PUBMED
- Mowry JB, Spyker DA, Brooks DE, Zimmerman A, Schauben JL. 2015 Annual Report of the American Association of Poison Control Centers' National Poison Data System (NPDS): 33rd Annual Report. Clin Toxicol (Phila) 2016;54:924-1109.
 PUBMED | CROSSREF
- ASGE Standards of Practice Committee, Ikenberry SO, Jue TL, Anderson MA, Appalaneni V, Banerjee S, et al. Management of ingested foreign bodies and food impactions. Gastrointest Endosc 2011;73:1085-91.
 PUBMED | CROSSREF
- Sink JR, Kitsko DJ, Mehta DK, Georg MW, Simons JP. Diagnosis of pediatric foreign body ingestion: clinical presentation, physical examination, and radiologic findings. Ann Otol Rhinol Laryngol 2016;125:342-50.
 PUBMED | CROSSREF

 Dereci S, Koca T, Serdaroğlu F, Akçam M. Foreign body ingestion in children. Turk Pediatri Ars 2015;50:234-40.

PUBMED | CROSSREF

- Aydoğdu S, Arikan C, Cakir M, Baran M, Yüksekkaya HA, Saz UE, et al. Foreign body ingestion in Turkish children. Turk J Pediatr 2009;51:127-32.
- Kramer RE, Lerner DG, Lin T, Manfredi M, Shah M, Stephen TC, et al.; North American Society for Pediatric Gastroenterology, Hepatology, and Nutrition Endoscopy Committee. Management of ingested foreign bodies in children: a clinical report of the NASPGHAN Endoscopy Committee. J Pediatr Gastroenterol Nutr 2015;60:562-74.
 PUBMED | CROSSREF
- 8. Thomson M, Tringali A, Dumonceau JM, Tavares M, Tabbers MM, Furlano R, et al. Paediatric gastrointestinal endoscopy: European Society for Paediatric Gastroenterology Hepatology and Nutrition and European Society of Gastrointestinal Endoscopy Guidelines. J Pediatr Gastroenterol Nutr 2017;64:133-53.

PUBMED | CROSSREF

- 9. Sarihan H, Kaklikkaya I, Ozcan F. Pediatric safety pin ingestion. J Cardiovasc Surg (Torino) 1998;39:515-8. PUBMED
- Kalayci A, Tander B, Kocak S, Rizalar R, Bernay F. Removal of open safety pins in infants by flexible endoscopy is effective and safe. J Laparoendosc Adv Surg Tech A 2007;17:242-5.
 PUBMED | CROSSREF
- Gün F, Salman T, Abbasoglu L, Celik R, Celik A. Safety-pin ingestion in children: a cultural fact. Pediatr Surg Int 2003;19:482-4.
 PUBMED | CROSSREF
- Bass RM, Hurshman LF, Winkler LF. Rupture of the carotid artery from a hypopharyngeal foreign body. Arch Otolaryngol 1978;104:471-3.
 PUBMED | CROSSREF
- Sugunan S, Ajith Krishnan AS, Devakumar VK, Arif AK. Safety-pin induced hemopericardium and cardiac tamponade in an infant. Indian Pediatr 2018;55:521-2.
 PUBMED | CROSSREF
- Cay A, Imamoğlu M, Sarihan H, Sayil O. Duodenocolic fistula due to safety pin ingestion. Turk J Pediatr 2004;46:186-8.
 PUBMED
- 15. Mirza B, Sheikh A. Open safety pin ingestion presenting as incarcerated umbilical hernia. APSP J Case Rep 2011;2:25.

PUBMED