CASE REPORT

Successful treatment of Becker's nevus with dermabrasion by sandpaper: A case report

Hossein Hafezi¹ | Hamid Galehdari^{1,2} | Mina Rezaie^{1,2} | Reza Moeini¹

Correspondence

Mina Rezaie, School of Medicine, Isfahan University of Medical Sciences, Isfahan, Iran.

Email: Miiinarezaee96@gmail.com

Funding information

None

Abstract

Lasers have been widely used for treatment of Becker nevus. Here, we report a case of Becker nevus which did not respond to laser therapy and was treated successfully by dermabrasion with sandpaper with no following complications.

KEYWORDS

Becker nevus, dermabrasion, sandpaper

1 | INTRODUCTION

Here, we report a case of Becker's nevus in a 19-year-old female patient who was initially treated with Q-switched laser for several times, which was ineffective. We tried dermabrasion with sterilized sandpaper, which led to full recovery of the lesion without any further complications.

Becker Melanosis was first described by Samuel William Becker in 1948¹ as unilateral melanosis and hypertrichosis and has been called Becker's nevus since then. Becker's nevus happens due to an overgrowth of the epidermis and can be congenital or acquired. The etiology and pathogenesis of Becker's nevus still remain uncertain; however, there is evidence that suggests the role of androgens in pathogenesis of Becker's nevus including male preponderance, peripubertal development, hypertrichosis, acneiform lesions within the patches, and an increase in androgen receptors.²⁻⁵ Becker's nevus is often described as tan-to-brown skin lesions with hypertrichosis mostly located on the shoulder, the chest, or the back.⁶ Various therapeutic methods

for Becker's nevus have been studied. Q-switched lasers have shown acceptable efficacy in treating hyperpigmentation in Becker's nevus but are followed by a considerable chance of recurrence.^{7,8} Here, we report a case of Becker's nevus in a 19-year-old female patient who was treated by dermabrasion following an unsuccessful laser therapy.

2 | CASE PRESENTATION

The patient was an otherwise healthy 19-year-old female patient who presented to our dermatology department with the chief complaint of an irregular color change on her right shoulder and scapula since she was 15 years old. The lesion had developed in size over time. By the time she was referred to our dermatology department, the lesion was 20×20 cm (Figure 1). She did not complain of itching, bleeding, or scaling. She denied having any systemic diseases or using any drugs, and she did not have hypertrichosis. After examining the patient, she was diagnosed with Becker's nevus, which was later

This is an open access article under the terms of the Creative Commons Attribution License, which permits use, distribution and reproduction in any medium, provided the original work is properly cited.

© 2021 The Authors. Clinical Case Reports published by John Wiley & Sons Ltd.

¹Department of Dermatology, Isfahan University of Medical Sciences, Isfahan, Iran

²School of Medicine, Isfahan University of Medical Sciences, Isfahan, Iran



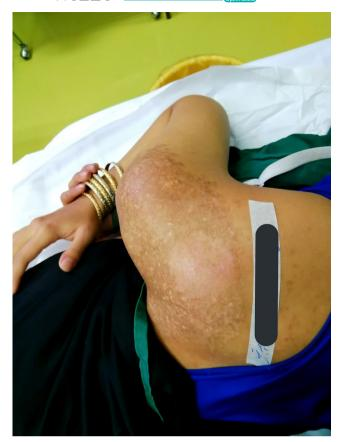

FIGURE 1 Becker nevus lesion on the shoulder

confirmed by biopsy. There were no findings to support the diagnosis of other conditions. Re-evaluation of the patient by another dermatologist confirmed the diagnosis. We initiated laser therapy by Q-switched ruby laser (694 nm, energy: 5 J, spot size: 3×3 mm), but there were no signs of improvement after three sessions. Since laser therapy was unsuccessful, we decided to use the dermabrasion method to remove the epidermis and upper dermis in the affected area by Becker's nevus. After injecting local anesthetics, we used a sterilized 180 grit sandpaper and removed epidermis and superficial dermis in a 10×10 cm surface manually in circular patterns. Prophylactic Cephalexin capsules and topical Mupirocin ointment were prescribed for the patient to use every 6 h for a week. We followed up the patient for 3 months afterward and the procedure was not followed by any complications including skin bleeding, infection, scarring or skin discoloration. The lesion was successfully removed after only one session of dermabrasion and did not recur afterward (Figure 2). After the improvement of the selected area of the lesion, we decided to use dermabrasion on the whole surface of the lesion using the same exact procedure. The patient was followed up for any complications, and the lesion was significantly improved after 3 months (Figure 3).



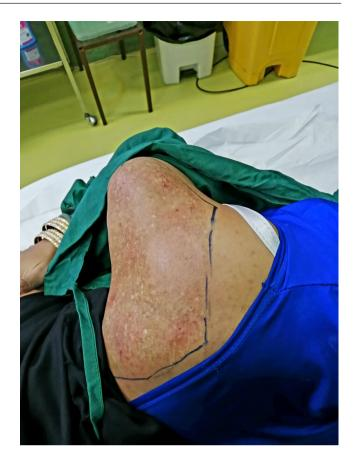

FIGURE 2 10×10 cm area that responded to previous dermabrasion

3 DISCUSSION

Becker's nevus is often characterized as an asymptomatic discoloration of the skin, which does not require primary treatment, but the cosmetic burden of hyperpigmentation or hypertrichosis in some patients makes the treatment necessary.

Different treatment modalities have been used to treat Becker's nevus including Q-switched ruby laser (694 nm) with variable success. Er:YAG laser has been found more effective than Q-switched Nd:YAG system in a study by Trelles et al, and the results of this study have been supported by a small case series in Saudi Arabia. Taheri et al reported a successful treatment by topical solution of flutamide, which also supports the role of androgens in the pathogenesis of Becker's nevus. In this case, despite three sessions of laser therapy by Q-switched ruby laser, there was no improvement so we decided to change our therapeutic method to dermabrasion by sandpaper.

Dermabrasion is a resurfacing technique, which removes the epidermis in order to promote re-epithelialization. It is a simple mechanical method, which has been used to treat hyperpigmented skin lesions long before the laser systems were available. It is often performed by a motorized hand



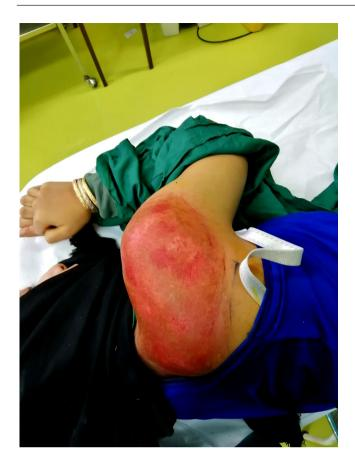

FIGURE 3 Dermabrasion of the whole lesion

piece, which rotates on the skin and penetrates to the papillary dermis. ¹⁵ Dermabrasion by sandpaper is an effective and inexpensive method that has been used for treating different types of skin conditions such as burn scars, acne scars, Hailey-Hailey disease, and hypertrophic scars. ^{16,17} It is a sterilized procedure that can be performed under local or general anesthesia. It is the simplest technique for dermabrasion but it is difficult to perform in finer areas like face.

Before starting the dermabrasion procedure, patients should be examined and questioned about any bleeding disorders, immunosuppression, prior herpes simplex infection, keloidal or hypertrophic scarring, and prior isotretinoin therapy. 18 Previous case reports have described delayed wound healing and keloid formation after dermabrasion in patients who were exposed to isotretinoin.¹⁹ Most frequent complications following dermabrasion are spot bleeding, erythema, milia formation, hypopigmentation, hyperpigmentation, and keloid formation. Hyperpigmentation is usually seen 4–6 weeks after the procedure, but it is mostly transient. Hyperpigmentation and hypopigmentation mostly affect the Fitzpatrick skin classification of IV and V.20 In our case, we followed the patient thoroughly after the procedure was performed. There were no complications including hypopigmentation,

hyperpigmentation, and keloid formation despite the fact that the patient had Fitzpatrick IV skin type and that the lesion was located on her shoulder making her more susceptible to complications.

4 | CONCLUSION

Dermabrasion by sandpaper is a cost-effective technique for removing skin lesions and can be used as an effective and practical method for treating Becker's nevus.

ACKNOWLEDGEMENTS

Special thanks to the staff of Alzahra dermatology clinic for their cooperation in the treatment and follow up of this patient.

CONFLICT OF INTEREST

None declared.

AUTHOR CONTRIBUTIONS

All the authors listed in the manuscript have participated actively in preparing the final version of this case report.

ETHICAL APPROVAL

Written consent was taken from the patient for publishing the case report and viewing the images. This case report was approved by the bioethics committee of Isfahan University of Medical Sciences.

DATA AVAILABILITY STATEMENT

No datasets were generated or analyzed during this case report.

ORCID

Hossein Hafezi https://orcid.org/0000-0003-2731-4870 Hamid Galehdari https://orcid. org/0000-0001-6829-8550

Mina Rezaie https://orcid.org/0000-0003-1729-6613

REFERENCES

- 1. Becker SW. Concurrent melanosis and hypertrichosis in a distribution of nevus uniuslateris. *Arch Dermatol*. 1948;60:155-160.
- Grande Sarpa H, Harris R, Hansen CD, CallisDuffin KP, Florell SR, Hadley ML. Androgen receptor expression patterns in Becker's nevi: an immunohistochemical study. *J Am AcadDermatol.* 2008;59(5):834-838.
- Person JR, Longcope C. Becker's nevus: an androgenmediated hyperplasia with increased androgen receptors. J Am AcadDermatol. 1984;10:235-238.
- 4. Formigon M, Alsina MM, Mascaró JM, Rivera F. Becker's nevus and ipsilateral breast hypoplasia: androgen-receptor study in two patients. *Arch Dermatol*. 1992;128:992-993.

- 5. Nirdé P, Dereure O, Belon C, Lumbroso S, Guilhou JJ, Sultan C. The association of Becker nevus with hypersensitivity to androgens. *Arch Dermatol.* 1999;135:212-214.
- 6. Dutt R, Dutt C. A Typical manifestation of birthmark-Becker's nevus syndrome. *J ClinNeonatol*. 2013;2(2):106-107. https://doi. org/10.4103/2249-4847.116414
- Rasi A, BerenjiArdestani H, Tabaie SM. Hypertrichosis is not so prevalent in Becker's nevus: analysis of 47 cases. ISRN Dermatol. 2014;2014:953747.
- 8. Trelles MA, Allones I, Moreno-Arias GA, Velez M. Becker's naevus: a comparative study between erbium: YAG and Q-switched neodymium:YAG; clinical and histopathological findings. *Br J Dermatol.* 2005;152(2):308-313.
- Kopera D, Hohenleutner U, Landthaler M. Quality-switched ruby laser treatment of solar lentigines and Becker's nevus: a histopathological and immunohistochemical study. *Dermatology*. 1997;194(4):338-343.
- Nelson JS, Applebaum J. Treatment of superficial cutaneous pigmented lesions by melanin-specific selective photothermolysis using the Q-switched ruby laser. *Ann Plast Surg*. 1992;29(3):231-237.
- Raulin C, Schönermark MP, Greve B, Werner S. Q-switched ruby laser treatment of tattoos and benign pigmented skin lesions: a critical review. *Ann Plast Surg.* 1998;41(5):555-565.
- Hafezi H, AsilianMahabadi A, Bemanalizadeh M, Mansouri V, Amiri A, Galehdari H. Becker's nevus in a 24-year-old female patient with rheumatoid arthritis: a case report of a laser therapy without recurrence. *J Skin Stem Cell*. 2020;6. e102387. https://doi.org/10.5812/jssc.102387
- 13. Al-Saif F, Al-Mekhadab E, Al-Saif H. Efficacy and safety of short-pulse erbium: yttrium aluminum garnet laser treatment of Becker's nevus in Saudi patients: a pilot study. *Int J Health Sci.* 2017;11(3):14-17.

- 14. Taheri A, Mansoori P, Sandoval LF, Feldman SR. Treatment of Becker nevus with topical flutamide. *J Am Acad Dermatol*. 2013;69(3):e147-e148. https://doi.org/10.1016/j.jaad.2013.03.026
- 15. Gold MH. Dermabrasion in dermatology. *Am J Clin Dermatol*. 2003;4(7):467-471. https://doi.org/10.2165/00128071-20030 4070-00003
- Emsen IM. An update on sandpaper in dermabrasion with a different and extended patient series [published online ahead of print, 2008 May 23]. *Aesthetic Plast Surg.* 2008. https://doi. org/10.1007/s00266-008-9175-1
- 17. LeBlanc KG Jr, Wharton JB, Sheehan DJ. Refractory Hailey-Hailey disease successfully treated with sandpaper dermabrasion. *Skinmed*. 2011;9(4):263-264.
- Roenigk HH Jr, Pinski JB, Robinson JK, Hanke CW. Acne, retinoids, and dermabrasion. *J Dermatol Surg Oncol*. 1985;11(4):396-398.
- Zachariae H. Delayed wound healing and keloid formation following argon laser treatment or dermabrasion during isotretinoin treatment. *Br J Dermatol*. 1988:118(5):703-706.
- Kim EK, Hovsepian RV, Mathew P, Paul MD. Dermabrasion. Clin Plast Surg. 2011;38(3):391-395.

How to cite this article: Hafezi H, Galehdari H, Rezaie M, Moeini R. Successful treatment of Becker's nevus with dermabrasion by sandpaper: A case report. *Clin Case Rep.* 2021;00:e04725. https://doi.org/10.1002/ccr3.4725