

G OPEN ACCESS

Citation: Martins VdA, Pinho JD, Teixeira Júnior AAL, Nogueira LR, Silva FF, Maulen VE, et al. (2018) P16^{INK4a} expression in patients with penile cancer. PLoS ONE 13(10): e0205350. https://doi. org/10.1371/journal.pone.0205350

Editor: Maria Lina Tornesello, Istituto Nazionale Tumori IRCCS Fondazione Pascale, ITALY

Received: May 3, 2018

Accepted: September 24, 2018

Published: October 12, 2018

Copyright: © 2018 Martins et al. This is an open access article distributed under the terms of the Creative Commons Attribution License, which permits unrestricted use, distribution, and reproduction in any medium, provided the original author and source are credited.

Data Availability Statement: The data set for this study has been uploaded to Open Science Framework and is available at the following links: (https://osf.io/3muv4/) (https://osf.io/v4su2/) (https://osf.io/mhfd9/).

Funding: The study was funded by the Foundation for Scientific Research and Development of Maranhão (FAPEMA) under grant number 00696/ 14 and coordination the author GEBS. FAPEMA website is: http://www.fapema.br. Lenders had no role in designing the study, collecting and analyzing RESEARCH ARTICLE

P16^{INK4a} expression in patients with penile cancer

Vicenilma de Andrade Martins¹, Jaqueline Diniz Pinho², Antonio Augusto Lima Teixeira Júnior³, Leudivan Ribeiro Nogueira⁴, Fábio França Silva⁵, Victor Eduardo Maulen⁶, André Salim Khayat², José de Ribamar Rodrigues Calixto⁷, Herikson Araújo Costa⁸, Leandra Naira Zambelli Ramalho⁹, Gyl Eanes Barros Silva⁹*

1 Postgraduate Program in Adult and Child Health (PPGSAC), Federal University of Maranhão (UFMA), São Luís, Brazil, 2 Postgraduate Program in Genetics and Molecular Biology (PPGBM), Federal University of Pará (UFPA), Belém, Brazil, 3 Postgraduate Program in Adult Health (PPGSAD), Federal University of Maranhão (UFMA), São Luís, Brazil, 4 Maranhense Institute of Oncology Aldenora Bello (IMOAB), São Luís, Brazil, 5 Northeast Network of Biotechnology Program (RENORBIO), State University of Ceará (UECE), Ceará, Brazil, 6 Presidente Dutra University Hospital (HUPD), São Luís, Brazil, 7 Department of Medicine II, Federal University of Maranhão (UFMA), São Luís, Brazil, 8 Department of Physical Education, Federal University of Maranhão (UFMA), Pinheiro, Brazil, 9 Department of Pathology, Ribeirão Preto Medical of School, University of São Paulo (USP), Ribeirao Preto, Brazil

* gyleanes@fmrp.usp.br

Abstract

Background

Infection with human papillomavirus (HPV) is reported to be present in 30–50% of penile cancer cases. The immunohistochemical test for p16^{INK4a} is used as an indicator of the presence of HPV and as a prognostic marker for squamous cell carcinomas in various sites. However, the role of this marker in penile carcinoma has not yet been completely elucidated. The aim of this study was to analyze whether the expression of p16^{INK4a} is associated with the presence of HPV, histological parameters, and survival in penile cancer.

Methods

A study was conducted from 2014 to 2016 that included 55 patients with penile carcinoma. HPV DNA was detected through PCR using fresh tumor tissue, and immunohistochemistry was performed for analysis of p16^{INK4a} protein using paraffin-embedded tissue. Evaluation of histological parameters was performed following complete embedding of the tumor tissue in paraffin.

Results

HPV DNA (low-risk and high-risk genotypes) was found in 49 (89.1%) cases, and 46/49 (93.9%) showed high-oncogenic risk HPV (HR-HPV). Of the 22 cases positive for p16^{INK4a}, HR-HPV DNA was present in 21 (95.5%) (p = 0.032). Regarding histological parameters, p16^{INK4a} and HR-HPV were significantly associated only with tumor subtype (p = 0.036 and p = 0.032, respectively); all carcinomas with basaloid characteristics were positive for



data, deciding to publish or preparing the manuscript.

Competing interests: The authors have declared that no competing interests exist.

Abbreviations: PC, Penile cancer; HPV, Human papillomavirus; HR-HPV, High-oncogenic risk HPV; pRb, Retinoblastomaprotein; DNA, Deoxyribonucleicacid; PCR, Polymerase chain reaction; AJCC, American Joint Committee on Cancer; LR-HPV, Low-oncogenic risk HPV; TMA, Tissue microarray. $p16^{INK4a}$. Although HPV+ patients had a higher disease-free survival (p <0.001), $p16^{INK4a}$ expression was not associated with patient survival.

Conclusions

Our study, using fresh tissue samples, showed the highest incidence of HPV compared to that observed in the literature. Expression of the p16^{INK4a} protein was significantly associated with the presence of HR-HPV and this expression may serve as a marker for the presence of the virus. The p16^{INK4a} protein was not associated with the histological prognostic parameters, with the exception of tumor subtype, nor with patient survival. In the results, we showed that the objective of the present study was reached.

Background

Penile cancer (PC) is considered a rare neoplasm in developed countries [1, 2]. However, in developing countries in Asia, Africa, and South America, it is considered a public health problem [3–5]. Unpublished data show that the northeastern region of Brazil, in particular the State of Maranhão, has the highest registered incidence of PC in the world.

Among several risk factors for the development of PC, infection with human papillomavirus (HPV) is one of the most highly associated factors reported in the literature. The incidence of HPV infection in penile carcinoma ranges from 30 to 50% [6–9], particularly for the highrisk oncogenic subtypes [6,10–12]. However, the biomolecular mechanisms underlying the association of HPV with PC are not fully understood; the mechanisms are believed to be similar to those in cervical and vulvar carcinoma, where the E6 and E7 viral proteins bind to and inactivate tumor suppressor gene products such as p53 protein and retinoblastoma protein (pRb), both of which are responsible for negative control of cell proliferation [13, 14]. E7 protein inhibits pRB activity, leaving the E2F transcription factor free and triggering DNA replication, thereby resulting in p16^{INK4a} protein overexpression by negative feedback in infected cells [15, 16].

Immunohistochemical expression of p16^{INK4a} is often used as an alternative marker for the presence of high-oncogenic risk HPV in cervical neoplasias as well as squamous cell carcinoma in other organs [17–19]. This test has also been used to aid in diagnosis of high-grade squamous intraepithelial lesions to predict the progression or regression of low-grade cervical intraepithelial neoplasia and as a marker of better cancer-specific survival (CSC) [20–24]. However, little is known about the association of HPV infection with p16^{INK4a} expression in patients with PC. Thus, the objective of the present study was to analyze if there was an association between the expression of P16^{INK4a} protein and: 1) histological parameters present in tumors that were totally included in paraffin; 2) the presence of HPV in patients with PC; and 3) patient survival.

Methods

The present study included analysis of 55 cases of penile carcinoma. Diagnosis was confirmed by anatomopathological diagnosis and all patients underwent a surgical procedure at the Presidente Dutra University Hospital or the Aldenora Bello Maranhense Institute of Oncology between 2014 and 2016. Data were collected from an interview with the patients, analysis of histopathological reports, and review of patient medical records. Samples of paraffin-embedded tumor tissues were selected for immunohistochemistry, and fresh tissue samples were used for the polymerase chain reaction (PCR) analysis.

Histological identification of HPV and other histological parameters

The histological diagnosis of HPV was defined by the presence of koilocytosis, with three obligatory criteria: a) perinuclear halo, b) nuclear atypia, and c) binucleation (Fig 1). To increase the reliability of the histological parameters, our protocol included the complete penectomy sample (including prepuce), except in cases with more than 50 cassettes. Macroscopic examination and histopathological evaluation were performed by a urologist with 15 years of experience (GEBS), who analyzed all slides and was blinded to the molecular results of HPV screening. The 7th edition of the American Joint Committee on Cancer (AJCC) Cancer Staging Manual was used to classify tumor staging [25].

HPV molecular analysis

To determine the presence or absence of HPV DNA in the PC samples, DNA extraction with phenol-chloroform was performed according to the protocol of Sambrook et al. (1989) [26]. Subsequently, nested PCR was performed in two stages. In the first stage, a set of generic primers called PGMY09/11, described by Gravitt et al. (2000) [27], were used. These primers produce a 450-bp fragment of the HPV L1 region. In the second stage, the primer GP5+/6+ [28] was used, generating a 170-bp amplicon, which corresponds to the L1 region of the viral capsid. In addition, a pool of HPV 18-positive HeLa cells was used as a control. The amplicons were separated on a 1.5% agarose gel, subjected to a constant voltage of 90 V for 40 min.

HPV genotyping was performed for the samples identified as HPV-positive by the sequencing reaction with the DYEnamic ET Terminator Cycle Sequencing Kit, according to the protocol suggested by the manufacturer (GE Healthcare, Little Chalfont, UK).

Immunohistochemistry for the expression of p16^{INK4a}

Immunohistochemistry to determine the expression of p16^{INK4a} was performed according to the manufacturer's protocol using a mouse monoclonal primary antibody p16^{INK4a} Clone G175-405 (Zeta Corporation, Arcadia, CA, USA) diluted at a ratio of 1:75 µc. Blade evaluation and image acquisition were performed using a Zeiss optical microscope (AxioCam MRC) and image acquisition software (Zen 2012) (Zeiss AG, Oberkochen, Germany). To define the expression patterns of p16^{INK4a}, the classification of Cubilla et al. (2011) was adapted [6], where the superficial portion of the epithelium was excluded and coloring topography (nuclear and cytoplasmic) was used. Accordingly, four p16^{INK4a} expression patterns were found and were categorized as follows: pattern 0, complete absence of staining in all neoplastic cells; pattern 2, a more extensive, although discontinuous, staining pattern with small clusters of positive neoplastic cells; and pattern 3, continuous and complete cytoplasmic and nuclear staining in all neoplastic cells. Only pattern 3 was considered positive for p16^{INK4a} expression (Fig 2).

Statistical analysis

Data were tabulated using Excel (Microsoft Office 2013) and analyzed with SPSS V22 (IBM Corp., Armonk, NY, USA). Relative and absolute frequency analyses were performed to verify the distribution of the categorical variables. A Kolmogorov-Smirnov test was used to analyze

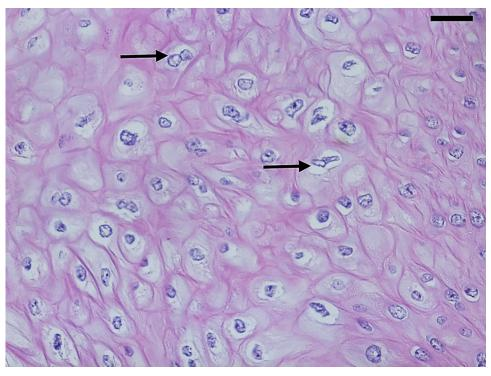

Fig 1. Histopathology of patient's penile tissue, stained with hematoxylin-eosin. Arrow indicates presence of koilocytosis. 1000× magnification.

https://doi.org/10.1371/journal.pone.0205350.g001

the normality of the quantitative variables with these variables expressed as mean and standard deviation. The association between HPV status and p16^{INK4a} protein expression was determined by the Chi-square test. Survival analysis was performed using the Kaplan-Meier method to determine disease-free survival and overall survival. The log-rank test was used to compare survival curves. The significance threshold used was p ≤ 0.05 .

Ethical aspects

The study was approved by the Scientific Commission—COMIC—HUUFMA with the opinion no. 2457/2014-60 and by the Research Ethics Committee of the University Hospital/ CEP-HUUFMA with approval number: 1.093.435. To meet the regulations for research with human subjects, established by Resolution no. 466/12 of the National Health Council, all duly guided participants provided a signed Free and Informed Consent Form (FICF).

Results

Clinicopathological characteristics

We analyzed 55 patients with PC, with a mean age of 61 ± 17.87 years at the date of surgery. Among these patients, 44 (80%) were married or in a stable relationship, 26 (47.3%) were farmers, 50 (90.9%) had a low educational level (illiteracy or elementary school), and 29 (52.7%) were smokers. Phimosis was present in 40 (72.7%) cases.

Among the cases included, 28(50.9%) were of subtypes of cancer associated with the presence of HPV, which include warty, basaloid, or mixed carcinomas with warty or basaloid components.

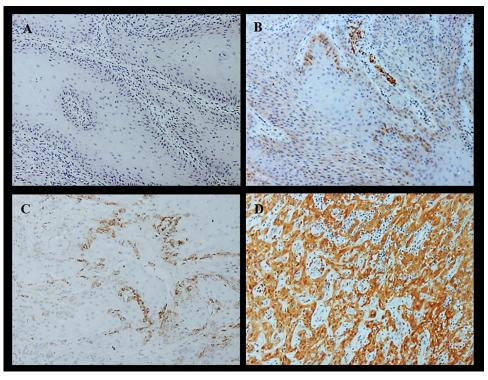

Fig 2. Patterns of p16 expression in penile carcinomas. (A) Pattern 0: complete absence of staining in all neoplastic cells. (B) Pattern 1: irregular and discontinuous individual staining in some of the neoplastic cells. (C) Pattern 2: a more extensive, although discontinuous, staining pattern with small clusters of positive neoplastic cells. (D) Pattern 3: continuous and complete cytoplasmic and nuclear staining in all neoplastic cells. Only pattern 3 was considered positive for p16.

https://doi.org/10.1371/journal.pone.0205350.g002

Pathological cancer staging with high metastatic potential (pT1b to pT3 stage) was observed in 44 cases (80%), and 43 (78.2%) were classified as tumors of low degree of differentiation (Broders degree GI-II). Perineural or lymphatic invasion was present in 19 (34.5%) and 16 (29.1%) cases, respectively. Histological evaluation revealed the presence of koilocytosis in 41 cases (74.5%). A more detailed description of the histological characteristics is presented in Table 1.

All patients underwent penectomy; 78.2% underwent partial penectomy and 21.8% total penectomy. The average time from onset of symptoms until the search for treatment was 21.3 months, and the follow-up period was 17.3 months. During the follow-up period, five patients died from cancer, eleven had lymph node metastases, 28 remained alive without disease, and four did not undergo follow-up, while seven experienced recurrence. Regarding the type of complementary treatment, two patients were administered chemotherapy and seven received radiotherapy.

HPV genotyping

HPV DNA was present in 49 cases (89.1%), of which 46 (93.9%) were classified as high-oncogenic risk HPV (HR-HPV) and 3 (6.1%) as low-oncogenic risk HPV (LR-HPV). Among the high-risk subtypes, the most frequent was HPV 16 (69.5%). The remaining HPV subtypes associated with high oncogenic risk were either observed alone or together with other subtypes. The low-risk subtypes included subtype HPV 11, HPV 6 and HPV 30. In addition, two cases of multiple infection with the HPV subtypes 35 and 59 was observed (Table 2).

	Variables	N	%
Histological type	Epidermoid carcinoma	55	100%
Tumor subtype	Usual	26	47.3%
	Warty	16	29.1%
	Basaloid	4	7.3%
	Mixed*	9	16.3%
Tumor size	\leq 0.5 cm	1	1.9%
	0.6–2 cm	7	12.7%
	2.1–5.0 cm	34	61.8%
	≥ 5.1 cm	13	23.6%
TNM (AJCC, 8° ed.)	pTx	3	1.8%
	pT1—pT1a	8	9.1%
	pT1b - pT3	44	80.0%
Broders degree	Degree I	9	16.4%
	Degree II	34	61.8%
	Degree III	12	21.8%
Perineural invasion	Present	19	34.5%
	Absent	36	65.5%
Lymphatic invasion	Present	16	29.1%
	Absent	39	70.9%
Phimosis	Present	40	72.3%
	Absent	15	27.3%
Koilocytosis	Present	41	74.5%
	Absent	14	25.5%
Lymphadenectomy	Present	17	30.9%
	Absent	38	69.1%

Table 1. Distribution of histological characteristics and HPV infection status.

N: Absolute frequency

%: Relative frequency

* Mixed: 2 usual and basaloid, 6 usual and warty, 1 usual and verrucous; DNA: deoxyribonucleic acid; HPV: human papilloma virus.

https://doi.org/10.1371/journal.pone.0205350.t001

P16^{INK4a} protein and HPV

The distribution of expression patterns of the $p16^{INK4a}$ protein is shown in Table 3. Among the cases, 33 (60%) were negative for the $p16^{INK4a}$ protein and 22 (40%) were positive. Among the $p16^{INK4a}$ positive cases, 11 (50%) were usual carcinomas and the other 11 (50%) were basaloid, warty, or mixed with warty or basaloid components. HR-HPV DNA was present in 21 (95.5%) of the $p16^{INK4a}$ -positive cases. Among the LR-HPV cases, only one was considered $p16^{INK4a}$ -positive.

Association of p16^{INK4a} expression with histological characteristics and high-risk HPV infection

After exclusion of LR-HPV cases from analyses and considering the histopathological characteristics of PC, an association was observed between $p16^{INK4a}$ positivity and tumor subtype (p = 0.036); 100% of basaloid or mixed basaloid carcinomas were $p16^{INK4a}$ positive. When basaloid or mixed basaloid carcinomas were excluded from analyses, no association with $p16^{INK4a}$ protein overexpression was found. Other histological characteristics of the tumors were not found to be significantly associated with $p16^{INK4a}$ (Table 4).

		N	%
HPV DNA	HPV-Positive	49	89.1%
	HPV-Negative	6	10.9%
HPV Genotype	HR-HPV	46	93.9%
	LR-HPV	3	6.1%
HR-HPV	16	26	56.5%
	16/6	1	2.1%
	16/74	2	4.4%
	16/30	1	2.1%
	16/66	1	2.1%
	16/44/74	1	2.1%
	35/59	2	4.4%
	*52, 53,58,(58/51), 59, (30/66),(66/59), (73/74), 74, (11/35/59)	10	22%
	56	2	4.3%
LR-HPV	11	1	33.3%
	11/6	1	33.3%
	30	1	33.3%

Table 2. HPV identification and genotyping.

N: Absolute frequency

%: Relative frequency

*Genotypes occurring only once.

https://doi.org/10.1371/journal.pone.0205350.t002

<u>Table 4</u> illustrates the presence of a significant association between $p16^{INK4a}$ and the presence of HPV DNA (p = 0.034). A significant association was also identified between HR-HPV DNA and $p16^{INK4a}$ (p = 0.032), with 21/46 cases of HR-HPV positive for $p16^{INK4a}$.

Survival analysis regarding HPV and p16^{INK4a} status

Regarding the analysis of overall survival and disease-free survival for HPV and $p16^{INK4a}$ status, it was observed that HPV-negative patients had a lower disease-free survival (log rank p< 0.001), whereas in relation to $p16^{INK4a}$ expression, there was no statistical difference in the analysis of overall survival and disease-free survival (Fig 3).

Discussion

The p16^{INK4a} protein is presently used as an alternative marker for HR-HPV infection in cervical and other carcinomas. Some studies have shown that the overexpression of p16^{INK4a}

	Expression pattern	N	%
P16	0	5	9.1%
	1	6	10.9%
	2	22	40%
	3	22	40%

Table 3. Distribution of p16^{INK4a} protein expression.

Expression pattern of p16^{INK4a}: 0—absence of immunostaining; 1—stained, irregular and discontinuous immunostaining; 2—more extensive, discontinuous immunostaining, small agglomerates; 3—continuous and complete cytoplasmic and nuclear staining.

https://doi.org/10.1371/journal.pone.0205350.t003

ible 4. Association between p16	protein, instological characteristics, and fix-fip v infection status.			
Characteristics	P16 +	P16 -	P value*	
Tumor subtype				
Basaloid	4	0	0.036	
Warty	3	12	_	
Mixed	4	5		
Usual	10	14		
Tumor size				
\leq 2 cm	2	6	0.335	
> 2 cm	19	25		
TNM				
pTx	2	1	0.631	
pT1 to pT1a	3	5	1	
pT1b to pT3	16	25	1	
Phimosis				
Present	15	22	0.971	
Absent	6	9		
Broders degree				
Degree 1	3	5	0.741	
Degree 2	12	20		
Degree 3	6	6		
Lymphatic invasion				
Present	3	11	0.091	
Absent	18	20		
Perineural invasion				
Present	4	12	0.132	
Absent	17	19		
Lymph node metastasis				
Yes	3	8	0.318	
No	18	23	- 0.010	
HPV DNA				
HPV +	22	27	0.034	
HPV -	0	6	0.00-1	
HPV Genotype				
HR-HPV	21	25	0.032	
No HPV	0	6		

Table 4. Association between p16^{INK4a} protein, histological characteristics, and HR-HPV infection status.

HPV: Human papillomavirus; HR-HPV: High-oncogenic risk; P16 +: overexpression of p16^{INK4a} protein; p16-: absence of overexpression of p16INK4a protein; DNA: deoxyribonucleic acid; HPV +: presence of HPV DNA; HPV -: absence of HPV DNA

*: Degree of significance of the associations performed by Chi-square test.

https://doi.org/10.1371/journal.pone.0205350.t004

protein in PC is related to HPV infection [6, 7]. However, other studies did not find such a relationship [29, 30]. Thus, the aim of the present study was to analyze whether expression of p16INK4a is associated with the presence of HPV, histological parameters, and survival in PC. Unlike in previous studies, the PCR technique used in this study was performed using fresh tissue rather than paraffin-embedded tissue, and the immunohistochemistry assays did not use tissue microarray (TMA) sections, which allowed for greater tumor sampling.

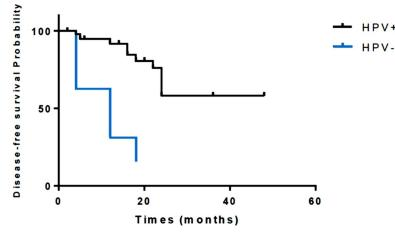

Fig 3. Disease-free survival analysis of HPV+ patients (N = 49) compared to HPV- patients (log-rank p < 0.001).

https://doi.org/10.1371/journal.pone.0205350.g003

In this study, HPV DNA was detected using PCR in 89.1% of cases. This is the highest HPV index ever detected in PC, as data from the literature reveal that only 30 to 50% of cases of PC present evidence of HPV infection [6, 8, 31, 32]. This high index can be explained by the use of fresh and non-paraffin embedded tumor tissue, because according to Iftner and Villa, paraf-fin-embedded samples are more difficult to analyze owing to greater DNA degradation when compared to fresh samples, in which the DNA is more intact [33]. This finding suggests that the index of cases associated with HPV may be greater than previously described in the literature, highlighting the role of HPV infection in the pathogenesis of PC lesions. HR-HPV was present in 93.9% of these cases, which is consistent with the results of other PC studies [6–8].

Most of the cases in the present study presented with an infection of HPV 16 subtype. The high frequency of this subtype in PC has been reported in previous studies, emphasizing its importance as the most common type of HPV associated with genital cancer [34–36]. In our study, the HPV18 subtype was not observed. It is important to emphasize that in other studies on PC, a low frequency of HPV 18 was found [34, 37].

In the current study, HPV was not found to be associated with any histological prognostic parameters, with the exception of the basal histological tumor subtype, in which all six cases (100%) were found to be high-oncogenic risk HPV. According to a study by Ferrándiz-Pulido et al., the usual HR-HPV-related penile carcinomas seem to have better prognoses compared to the carcinomas related to HR-negative HPV [7]. In our sample of usual carcinomas, 19 (70.4%) had HR-HPV, and there was no evidence regarding an association with histological factors.

HPV-negative patients had a lower disease-free survival compared to HPV-positive patients. This result agrees with the findings of Ferrándiz-Pulido et al. [7], and supports the hypothesis that there are two pathways related to carcinogenesis: one dependent on HPV infection and another independent [35]. HPV-related cancers are believed to have a distinct biology and often show better responses to treatment, making HPV identification critical to treatment efficacy or therapeutic response [38].

As seen in other neoplasms, several histological parameters have been associated with PC prognosis. These include HPV status, histological grade, tumor thickness, lymphatic or venous embolization, tumor subtype, clinical stage, and lymph node involvement [39-42]. In the present study, expression of the p16^{INK4a} protein was only associated with tumor subtype, with p16^{INK4a} overexpression observed in all cases. However, no association was observed with

other histological tumor characteristics such as size, clinical stage, histological grade, or lymphatic or perineural invasion. A study of 202 cases of penile carcinomas showed that p16^{INK4a} expression was more likely in tumors with basaloid morphological characteristics [6]. This finding suggested that the expression could be used as a tool in the differential diagnosis of penile carcinoma subtypes [6].

According to Cubilla et al., p16^{INK4a} positivity in PC is strongly related to the presence of the high-risk oncogenic HPV genotype [6, 8]. Therefore, negativity would indicate infection with a low-oncogenic risk genotype or absence of HPV infection [6, 8]. In the present study, a significant association was identified between the expression of p16^{INK4a} and the presence of HR-HPV. Among the LR-HPV cases, one of them was p16^{INK4a} positive. This fact may be explained by the possibility of non-HPV-related oncogenesis involving the pRb pathway, or the capability of some LR-HPV genotypes to induce complete malignant transformation in infected epithelial cells acting as HR-HPV [6]. Furthermore, among the HR-HPV cases, most (25/46) were p16^{INK4a} negative, which may be related to inactivation of the gene encoding p16^{INK4a} (*CDKN2A*), loss of heterozygosity, or promoter hypermethylation. In addition, studies on cervical carcinomas associated with HPV show maximum p16^{INK4a} expression in carcinoma *in situ*, and a reduction in expression as the carcinomas become invasive [6, 43].

As in other studies, some limitations to this research were noted. One of the challenges of this study was to identify which p16^{INK4a} staining pattern should be considered as a cutoff point for p16^{INK4a} positivity. Another limitation was the inability of some patients to undergo follow-up, because most included subjects lived in rural areas far from capital cities and may not have returned for follow-up after the surgery.

Conclusions

In this study, the expression of p16^{INK4a} protein was found to be associated with the presence of high-risk oncogenic HPV in penile carcinoma samples. Therefore, this protein may serve as an alternative marker for the presence of the virus. Results also showed that the p16^{INK4a} protein is associated with tumor subtype but not with other histological prognostic parameters. Although HPV+ patients exhibited a higher disease-free survival, p16^{INK4a} was not associated with patient survival. In addition, we found the highest incidence of HPV ever recorded in PC, with an absolute predominance of high-risk oncogenic HPV. This finding may be explained by the fact that this study was the first to use fresh tissue samples instead of paraffin-embedded tissues.

Supporting information

S1 Dataset. General Data of all study sets. <u>https://doi.org/10.17605/OSF.IO/3MUV4</u>. (XLSX)

S1 Protocol. Immunohistochemical of p16^{INK4a} protein. <u>https://doi.org/10.17605/OSF.IO/</u> V4SU2.

(DOCX)

S2 Protocol. HPV detection and genotyping method. <u>https://doi.org/10.17605/OSF.IO/</u> MHFD9. (DOCX)

Author Contributions

Conceptualization: Jaqueline Diniz Pinho, Leudivan Ribeiro Nogueira, Fábio França Silva, José de Ribamar Rodrigues Calixto, Gyl Eanes Barros Silva.

- **Data curation:** Vicenilma de Andrade Martins, Jaqueline Diniz Pinho, Antonio Augusto Lima Teixeira Júnior.
- Formal analysis: Vicenilma de Andrade Martins, Jaqueline Diniz Pinho, Antonio Augusto Lima Teixeira Júnior, André Salim Khayat, Herikson Araújo Costa, Gyl Eanes Barros Silva.
- **Funding acquisition:** Jaqueline Diniz Pinho, Leudivan Ribeiro Nogueira, Fábio França Silva, José de Ribamar Rodrigues Calixto, Gyl Eanes Barros Silva.
- Investigation: Vicenilma de Andrade Martins, Jaqueline Diniz Pinho, Antonio Augusto Lima Teixeira Júnior, Leudivan Ribeiro Nogueira, Victor Eduardo Maulen, André Salim Khayat, José de Ribamar Rodrigues Calixto, Herikson Araújo Costa, Leandra Naira Zambelli Ramalho, Gyl Eanes Barros Silva.
- Methodology: Jaqueline Diniz Pinho, Antonio Augusto Lima Teixeira Júnior, Victor Eduardo Maulen, Leandra Naira Zambelli Ramalho, Gyl Eanes Barros Silva.
- Project administration: Gyl Eanes Barros Silva.
- **Resources:** Jaqueline Diniz Pinho, Leudivan Ribeiro Nogueira, Fábio França Silva, Victor Eduardo Maulen, André Salim Khayat, José de Ribamar Rodrigues Calixto, Herikson Araújo Costa, Leandra Naira Zambelli Ramalho, Gyl Eanes Barros Silva.
- Supervision: Gyl Eanes Barros Silva.
- Validation: Vicenilma de Andrade Martins, Jaqueline Diniz Pinho, Antonio Augusto Lima Teixeira Júnior, Gyl Eanes Barros Silva.
- Writing original draft: Vicenilma de Andrade Martins, Jaqueline Diniz Pinho, Antonio Augusto Lima Teixeira Júnior, Gyl Eanes Barros Silva.
- Writing review & editing: Vicenilma de Andrade Martins, Jaqueline Diniz Pinho, Antonio Augusto Lima Teixeira Júnior, Leudivan Ribeiro Nogueira, Fábio França Silva, Victor Eduardo Maulen, André Salim Khayat, José de Ribamar Rodrigues Calixto, Herikson Araújo Costa, Leandra Naira Zambelli Ramalho, Gyl Eanes Barros Silva.

References

- 1. Velazquez EF, Cubilla AL. Penile squamous cell carcinoma: anatomic, pathologic and viral studies in Paraguay (1993–2007). Anal Quant Cytol Histol. 2007; 29(4):185–98. PMID: 17879626
- Micali G, Nasca MR, Innocenzi D, Schwartz RA. Penile cancer. J Am Acad Dermatol. 2006; 54(3):369– 391. https://doi.org/10.1016/j.jaad.2005.05.007 PMID: 16488287
- 3. Barocas DA, Chang SS. Penile cancer: clinical presentation, diagnosis, and staging. Urol Clin North Am. 2010; 37(3):343–52. https://doi.org/10.1016/j.ucl.2010.04.002 PMID: 20674691
- 4. Fonseca AGd, Pinto JASdA, Marques MC, Drosdoski FS, Fonseca Neto LORd. Estudo epidemiológico do câncer de pênis no Estado do Pará, Brasil. Revista Pan-Amazônica de Saúde. 2010; 1(2):85–90.
- Christodoulidou M, Sahdev V, Houssein S, Muneer A. Epidemiology of penile cancer. Curr Probl Cancer. 39(3):126–36. https://doi.org/10.1016/j.currproblcancer.2015.03.010 PMID: 26076979
- Cubilla AL, Lloveras B, Alejo M, Clavero O, Chaux A, Kasamatsu E, et al. Value of p16INK4a in the pathology of invasive penile squamous cell carcinomas: a report of 202 cases. Am j Surg Pathol. 2011; 35(2):253–61. https://doi.org/10.1097/PAS.0b013e318203cdba PMID: 21263246
- Ferrándiz-Pulido C, Masferrer E, de Torres I, Lloveras B, Hernandez-Losa J, Mojal S, et al.Identification and genotyping of human papillomavirus in a Spanish cohort of penile squamous cell carcinomas: Correlation with pathologic subtypes, p16 INK4a expression, and prognosis. J Am Acad Dermatol. 2013; 68(1):73–82. https://doi.org/10.1016/j.jaad.2012.05.029 PMID: 22863066
- Cubilla AL, Lloveras B, Alejo M, Clavero O, Chaux A, Kasamatsu E, et al. The basaloid cell is the best tissue marker for human papillomavirus in invasive penile squamous cell carcinoma: a study of 202 cases from Paraguay. Am J Surg Pathol. 2010; 34(1):104–14. https://doi.org/10.1097/PAS. 0b013e3181c76a49 PMID: 20035150

- Steinestel J, Al Ghazal A, Arndt A, Schnoeller TJ, Schrader AJ, Moeller P, et al. The role of histologic subtype, p16 INK4a expression, and presence of human papillomavirus DNA in penile squamous cell carcinoma. BMC Cancer. 2015; 15(1):220.
- Gil AO, Pompeo AC, Goldstein PJ, Saldanha LB, Mesquita JL, Arap S. Analysis of the association between Human Papillomavirus with penile carcinoma. Braz J Urol. 2001; 27(5):461–8.
- Ornellas A, Brown G, Ferreira C, Rocha J. Câncer urológico (câncer de pênis). Ferreira CG, Rocha JC Oncologia molecular São Paulo: Atheneu 2004:224–9.
- Tornesello ML, Buonaguro FM, Buonaguro L, Salatiello I, Beth-Giraldo E, Giraldo G. Identification and functional analysis of sequence rearrangements in the long control region of human papillomavirus type 16 Af-1 variants isolated from Ugandan penile carcinomas. J Gen Virol. 2000; 81(12):2969–82.
- Sarkar FH, Miles BJ, Plieth DH, Crissman J. Detection of human papillomavirus in squamous neoplasm of the penis. J urol. 1992; 147(2):389–92. PMID: <u>1310122</u>
- Singh S, Johnson J, Chellappan S. Small molecule regulators of Rb–E2F pathway as modulators of transcription. Biochimica et Biophysica Acta (BBA)-Gene Regulatory Mechanisms. 2010; 1799 (10):788–94.
- Vousden K. Interactions of human papillomavirus transforming proteins with the products of tumor suppressor genes. FASEB J. 1993; 7(10):872–9. PMID: 8393818
- Ferraz LdC, Santos ABR, Discacciati MG. Ciclo celular, HPV e evolução da neoplasia intraepitelial cervical: seleção de marcadores biológicos. J Health Sci Inst. 2012.
- Ferreux E, Lont AP, Horenblas S, Gallee MP, Raaphorst FM, von Knebel Doeberitz M, et al. Evidence for at least three alternative mechanisms targeting the p16INK4A/cyclin D/Rb pathway in penile carcinoma, one of which is mediated by high-risk human papillomavirus. J Pathol. 2003; 201(1):109–18. https://doi.org/10.1002/path.1394 PMID: 12950023
- Branca M, Ciotti M, Santini D, Di Bonito L, Giorgi C, Benedetto A, et al. p16INK4A Expression Is Related to Grade of CIN and High-risk Human Papillomavirus but Does not Predict Virus Clearance After Conization or Disease Outcome. Int J Gynecol Pathol. 2004; 23(4):354–65. PMID: 15381905
- Jordan RC, Lingen MW, Perez-Ordonez B, He X, Pickard R, Koluder M, et al. Validation of methods for oropharyngeal cancer HPV status determination in US cooperative group trials. Am JSurg Pathol. 2012; 36(7):945–54.
- Klaes R, Benner A, Friedrich T, Ridder R, Herrington S, Jenkins D, et al. p16INK4a immunohistochemistry improves interobserver agreement in the diagnosis of cervical intraepithelial neoplasia. Am J Surg Pathol. 2002; 26(11):1389–99. PMID: 12409715
- Wang SS, Trunk M, Schiffman M, Herrero R, Sherman ME, Burk RD, et al. Validation of p16INK4a as a marker of oncogenic human papillomavirus infection in cervical biopsies from a population-based cohort in Costa Rica. Cancer Epidemiol Prev. 2004; 13(8):1355–60.
- Bethune G, Campbell J, Rocker A, Bell D, Rendon R, Merrimen J. Clinical and pathologic factors of prognostic significance in penile squamous cell carcinoma in a North American population. Urology. 2012; 79(5):1092–7. https://doi.org/10.1016/j.urology.2011.12.048 PMID: 22386252
- 23. Carozzi F, Gillio-Tos A, Confortini M, Del Mistro A, Sani C, De Marco L, et al. Risk of high-grade cervical intraepithelial neoplasia during follow-up in HPV-positive women according to baseline p16-INK4A results: a prospective analysis of a nested substudy of the NTCC randomised controlled trial. Lancet Oncol. 2013; 14(2):168–76. https://doi.org/10.1016/S1470-2045(12)70529-6 PMID: 23261355
- 24. Gunia S, Erbersdobler A, Hakenberg OW, Koch S, May M. p16 INK4a is a Marker of Good Prognosis for Primary Invasive Penile Squamous Cell Carcinoma: A Multi-Institutional Study. J Urol. 2012; 187 (3):899–907. https://doi.org/10.1016/j.juro.2011.10.149 PMID: 22245329
- Edge SB, Compton CC. The American Joint Committee on Cancer: the 7th edition of the AJCC cancer staging manual and the future of TNM. Ann Surg Oncol. 2010; 17(6):1471–4. <u>https://doi.org/10.1245/</u> s10434-010-0985-4 PMID: 20180029
- Sambrook J, Fritsch EF, Maniatis T. Molecular cloning: a laboratory manual: Cold Spring Harbor Laboratory Press; 1989.
- Gravitt P, Peyton C, Alessi T, Wheeler C, Coutlee F, Hildesheim A, et al. Improved amplification of genital human papillomaviruses. J Clin Microbiol. 2000; 38(1):357–61. PMID: 10618116
- Jacobs MV, Snijders P, Van Den Brule A, Helmerhorst T, Meijer C, Walboomers J. A general primer GP5+/GP6 (+)-mediated PCR-enzyme immunoassay method for rapid detection of 14 high-risk and 6 low-risk human papillomavirus genotypes in cervical scrapings. J Clin Mcrobiol. 1997; 35(3):791–5.
- Senba M, Buziba N, Mori N, Wada A, Irie S, Toriyama K. Detection of human papillomavirus and cellular regulators p16INK4a, p53, and NF-κB in penile cancer cases in Kenya. Acta Virol. 2009; 53(4):43.

- Poetsch M, Hemmerich M, Kakies C, Kleist B, Wolf E, Vom Dorp F, et al. Alterations in the tumor suppressor gene p16INK4A are associated with aggressive behavior of penile carcinomas. Virchows Arch. 2011; 458(2):221–9. https://doi.org/10.1007/s00428-010-1007-4 PMID: 21085986
- Rubin MA, Kleter B, Zhou M, Ayala G, Cubilla AL, Quint WG, Pirog EC. Detection and typing of human papillomavirus DNA in penile carcinoma: evidence for multiple independent pathways of penile carcinogenesis. Am JPatho. 2001; 159(4):1211–18.
- 32. Faraj SF, Gonzalez-Roibon N, Munari E, Sharma R, Burnett AL, Cubilla AL, Netto GJ, Chaux A. Strong association of insulin-like growth factor 1 receptor expression with histologic grade, subtype, and HPV status in penile squamous cell carcinomas: a tissue microarray study of 112 cases. Virchows Arch. 2017; 1–7.
- 33. Iftner T, Villa LL: Human papillomavirus technologies. J Nati Cancer Inst Monogr. 2002(31):80-8.
- Alemany L, Cubilla A, Halec G, Kasamatsu E, Quirós B, Masferrer E, et al. Role of human papillomavirus in penile carcinomas worldwide. Eur Urol. 2016; 69(5):953–61. https://doi.org/10.1016/j.eururo.2015. 12.007 PMID: 26762611
- 35. Fernández-Nestosa MJ, Guimerà N, Sanchez DF, Cañete-Portillo S, Velazquez EF, Jenkins D, et al. Human Papillomavirus (HPV) Genotypes in Condylomas, Intraepithelial Neoplasia, and Invasive Carcinoma of the Penis Using Laser Capture Microdissection (LCM)-PCR: A Study of 191 Lesions in 43 Patients. Am J Surgl Pathol. 2017; 41(6):820–32.
- de Martel C, Plummer M, Vignat J, Franceschi S, Worldwide burden of cancer attributable to HPV by site, country and HPV type. IntJCancer. 2017.
- Hernandez BY, Goodman MT, Unger ER, Steinau M, Powers A, Lynch CF, et al. Human papillomavirus genotype prevalence in invasive penile cancers from a registry-based United States population. Front Oncol. 2014, 4.
- Flaherty A, Kim T, Giuliano A, Magliocco A, Hakky TS, Pagliaro LC, et al. Implications for human papillomavirus in penile cancer. In: Urologic Oncology: Seminars and Original Investigations: 2014: Elsevier; 2014: 53. e51–53. e58.
- Burgers J, Badalament R, Drago J. Penile cancer. Clinical presentation, diagnosis, and staging. Urol Clin North Am. 1992; 19(2):247–56. PMID: <u>1574815</u>
- Cubilla AL, Reuter V, Velazquez E, Piris A, Saito S, Young RH. Histologic classification of penile carcinoma and its relation to outcome in 61 patients with primary resection. Int Surg Pathol. 2001; 9(2):111–20.
- Emerson RE, Ulbright TM, Eble JN, Geary WA, Eckert GJ, Cheng L. Predicting cancer progression in patients with penile squamous cell carcinoma: the importance of depth of invasion and vascular invasion. Mod Pathol. 2001; 14(10):963–8. https://doi.org/10.1038/modpathol.3880419 PMID: 11598165
- 42. Lopes A, Bezerra ALR, Pinto CAL, Serrano SV, de Mello CA, Villa LL. p53 as a new prognostic factor for lymph node metastasis in penile carcinoma: analysis of 82 patients treated with amputation and bilateral lymphadenectomy. J urol. 2002; 168(1):81–6. PMID: 12050497
- **43.** Sano T, Oyama T, Kashiwabara K, Fukuda T, Nakajima T. Expression status of p16 protein is associated with human papillomavirus oncogenic potential in cervical and genital lesions. Am J Pthol. 1998; 153(6):1741–48.