REVIEW ARTICLE



OPEN ∂ ACCESS

Scapular Dyskinesia, the forgotten culprit of shoulder pain and how to rehabilitate

Andreas Christos Panagiotopoulos^{1,*}, and Ian Martyn Crowther²

¹ Royal Victoria Infirmary, Queen Victoria Road, Newcastle Upon Tyne NE1 4LP, United Kingdom

² Northumbria Specialist Emergency Care Hospital, Northumbria Way, Cramlington, Northumberland NE236 NZ, United Kingdom

Received 14 December 2018, Accepted 17 July 2019, Published online 20 August 2019

Abstract – The improper movement of the scapula during shoulder movement is termed scapular dyskinesis and is an often-forgotten cause of pain and dysfunction. The scapula is a key part of the upper limb kinematic chain and is a vital component of the glenohumeral rhythm; which is a major determinant of the efficiency and efficacy of the upper limb. We provide an overview of the complex regional anatomy of the shoulder girdle and how this allows the scapula to act as a both a dynamic and static stabilizer to the upper limb. We explore the normal biomechanics and the aetiology, epidemiology and pathological occurrences which can disrupt the normal function and lead to scapula dyskinesis. Scapula dyskinesis is a poorly understood condition and provides a challenge for the clinician in both diagnosis and management. We provide a summary of the clinical assessment which is most likely to identify the source of the pathology and guides the treatment which is largely rehabilitation of the musculature with focused and specialized physiotherapy.

Key words: Scapular Dyskinesis, Rehabilitation, Sports injury.

Introduction

The glenohumeral joint (GHJ) is the gateway between the axial skeleton and the upper limb. The glenoid fossa and the humeral head operate in a complex synergistic fashion to permit the multiplanar movements of the joint. The balance between joint stability and freedom of movement is regulated by static (bony shapes, ligaments) and dynamic (muscles) factors. The GHJ is a rather unstable joint compared to the other ball and socket joints in the body, but the aforementioned factors provide relative stability in multiple planes of motion. In disease, the majority of patients complain of loss of function and pain, with the rotator cuff, shoulder capsule and impingement being the most common culprits. In contrast disorders of the scapula are often neglected due to a lack of awareness and expertise in assessment. This review highlights scapula dyskinesis, "the abnormal anatomy and kinetics of the scapular" and with the aim to (a) improve the understanding of the biomechanical principles of the scapular function, (b) study related pathophysiology in different disease processes and (c) delineate the rehabilitation regimes available for the management of the disease.

Scapula anatomy

The scapula is a complex triangular bone on the posterior thoracic cage between the levels of T2 and T7. It is composed of:

- The Anterior (costal) surface Has a concave surface which serves as attachment for subscapularis and serratus anterior. The Coracoid process originates from the superior lateral anterior surface. This is a "finger-like" projection where Pectoralis Minor, Biceps Brachi (Short Head) and Coracobrachialis attach. At the superior aspect of the anterior surface is the attachment of Omohyoid, one of the strap muscles [1].
- The Lateral surface Contains the glenoid fossa, the scapula portion of the glenohumeral joint. Also located here are the Supraglenoid and Infraglenoid tubercles which provide attachment for Long head of Biceps Brachii and Triceps Brachii, respectively [1].
- The Posterior surface Contains the boney structures of the spine, acromion, supraspinous fossa and infraspinous fossa. The spine and acromion contain the attachment of trapezius and deltoid, whereas the supraspinous and infraspinous fossae serve as attachments for supraspinatus and infraspinatus, respectively. The inferior lateral posterior

^{*}Corresponding author: acpanagi@gmail.com

This is an Open Access article distributed under the terms of the Creative Commons Attribution License (http://creativecommons.org/licenses/by/4.0), which permits unrestricted use, distribution, and reproduction in any medium, provided the original work is properly cited.

surface also provides attachment for Teres Minor, Teres Major and Latissimus Dorsi [1].

The Medial Surface – Provides attachments for Levator Scapulae, Rhomboid Minor and Rhomboid Major [1].

In addition to the various muscle attachments there are two articulating joints. First is the acromioclavicular joint, supported by the Trapezoid and Conoid ligaments attaching to the coracoid process and the acromioclavicular joint capsule which incorporates the acromioclavicular ligament. The clavicle serves three roles:

- (A) Supports the arm, keeping the humerus away from the thorax;
- (B) Protects the cervicoaxillary canal;
- (C) Acts as a means of force transfer from the core to the arm [1].

The second joint is the glenohumeral joint which is stabilized by four anterior ligaments, the superior, middle and inferior glenohumeral ligaments and the coracohumeral ligament. Posterior stability is aided by the posterior capsule.

In addition to the articulating joints, there is the articulation between the scapula and thorax to consider. Although no boney articulation occurs here, it is allowing a vast degree of "gliding" movement in a 3-dimensional plane. The role of the scapular and its muscular attachments is to dynamically control the position of the glenoid to allow optimal biomechanical movement at the glenohumeral movement joint.

Scapular biomechanics

The scapula serves four biomechanical roles:

- It is the centre of rotation of the humerus.
- It is the anchor of the humerus onto the thoracic wall.
- It keeps the acromion from obstructing the movement of the humerus both in abduction and in flexion, thus there is no impingement.
- It is the means by which forces are transmitted from the core to the arm.

Given the scapula's integral part of the upper arm's kinematic chain, the scapular position and thus the glenoid position dictate the degrees of freedom within each plane of shoulder movement [2].

To permit this, the scapula can move in the following ways (Figure 1):

- Elevation/depression;
- Protraction/retraction;
- Internal/external rotation;
- Superior/inferior rotation;
- Anterior/posterior tilt.

Analysis of the key shoulder movements of the shoulder, flexion and abduction has provided a comprehensive appreciation of the movement stages involved. It is understood that for these movements to occur, the glenohumural joint and the

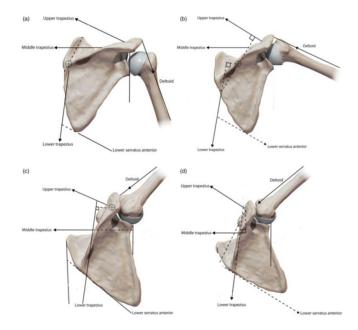

Figure 1. The scapular movement in relation to humeral abduction and the corresponding muscle vectors that affect it.

scapulothoracic articulation move in harmony. Inman et al. found that for the first 30 degrees of flexion and 60 degrees of abduction of the humerus, the scapula seeks to find a position of stability to optimize the power of these movements [3]. In some cases, either the scapula would remain fixed with the glenohumeral joint being the principle area of movement or the scapula would translate medially or laterally to assist the glenohumeral motion. The study concluded that for early degrees of movement, the movement of the scapula was person-specific, with variation seen [3]. The optimal position that the scapula found was termed the setting phase. Once flexion or abduction exceeded those levels, the behaviour of the scapula was much more uniform, with a ratio of movement between glenohumeral and scapulothoracic angle of 2:1, for instance for 15 degrees extension of the humerus, 10 degrees would occur at the glenohumeral joint, 5 degrees at the scapulothoracic.

More recent studies have suggested a less variable pattern of scapular movement, with the key component being upward rotation, followed by posterior tilt and external rotation. Research has highlighted that the upper and lower trapezius along with serratus anterior are the muscles that mostly affect scapular movement and cause dykinesia. When the scapula biomechanics are considered in relation to the anatomy, it becomes evident that the combination of movements, planes and muscles involved there is a vast array of combinations that could lead to abnormal movement function [3-5].

Scapular pathophysiology/pathomechanics

The causes of scapular dyskinesis can be split into three groups:

- (a) Shoulder-related;
- (b) Neck-related;
- (c) Posture-related [6].

a) Shoulder-related causes of scapular dykinesia

Shoulder related – The shoulder pathologies are the most common origin of complaints. Almost all shoulder pathologies are accompanied with a degree of dyskinesis . The most common pathologies that are associated with some form of scapular dyskinesis are: (1) acromioclavicular instability, (2) shoulder impingement, (3) rotator cuff injuries, (4) glenoid labrum injuries, (5) clavicle fracture and (6) nerve-related. The common characteristic of all these pathologies is the disturbance of the scapulohumeral rhythm [7, 8].

Shoulder impingement is associated with greater scapular protraction (in the resting positions), greater posterior tilt (during abduction) and greater internal rotation (during plane elevation). Furthermore, the scapula shows less upward rotation when the scapular plane is elevated [9].

The scapula has a different performance pattern in shoulder instability, with reduced rotation when the arm is elevated, but increased internal rotation when the scapular plane is raised [10].

In frozen shoulder, the scapula externally rotates earlier and at a greater degree compared to a normal scapula. But research has failed to show that the increased mobility of the scapula is a compensatory mechanism [10, 11].

As mentioned earlier in the Biomechanics section, the scapulohumeral rhythm can be disturbed either by inappropriate pattern of muscle activation (too slow or too fast) or inappropriate force of muscle contraction (too strong or too weak). Many muscles acting in different directions influence the scapula, and it is understandable that the timing and force of muscle activity dictates its movement [12, 13].

Fatigue is an important determinant of muscle performance. McQuade et al. have shown that with increasing fatigue the scapulohumeral rhythm is less effective. It would be interesting if the same experimental setup were extended to more complex activities, including more muscles. That way researchers could observe 1) muscle fatigue following real-life movements,

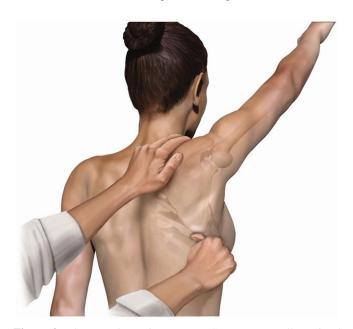

Figure 2. The scapular assistance test (SAT), a manually assisted examination manoeuvre.

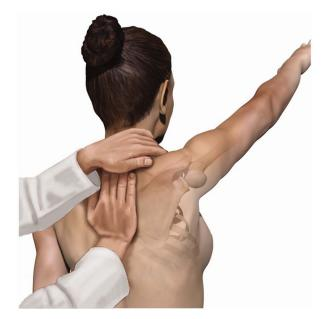

Figure 3. The scapular reposition (retraction) test (SRT) a manually assisted examination manoeuvre.

2) which muscles were more susceptible to fatigue and 3) if muscles assume dominance once the synergists are fatigued [2]. Other muscle problems, such as stiffness of the latissimus dorsi, have been reported to affect the rotation of the scapula, pulling the bone superiorly [14].

The trapezius and the serratus anterior muscles have been linked to the development of dyskinesis in both shoulder impingement and shoulder instability. In impingement, the upper and lower trapezius along with the serratus anterior have altered their activation pattern, with the trapeziae showing a greater strength of activation compared to the serratus anterior [15].

Rotator cuff arthropathy promotes the increased action from the rotator cuff muscles, supraspinatus and infraspinatus, and from the upper trapezius when compared to symptomatic patients [16].

The soft tissues that surround the shoulder have been linked to the development of altered scapular mechanics. Namely, both pectoral muscles (major and minor) and the glenohumeral capsule have been identified as important factors. The tightness of the muscles of the pectoral region promotes anterior translation of the shoulder girdle and consequently the scapula [17]. Furthermore, stiffness of the posterior aspect of the glenohumeral capsule shows an altered resting scapular position, further anteriorly compared to normal individuals, a similar pattern to shoulder impingement [18].

b) Neck-related

There are two subtypes of neck pathologies that can affect the shoulder: 1) "mechanical neck pain" syndromes and 2) cervical nerve root-related syndromes. "Mechanical neck pain" syndromes are defined as a group of pathologies affecting the joints (degenerative changes) and muscles (e.g. fatigue or imbalance) of the neck. It has not yet been established how the symptoms get referred to the shoulder, but one can appreciate the proximity of such structures to the area. It has been postulated that body

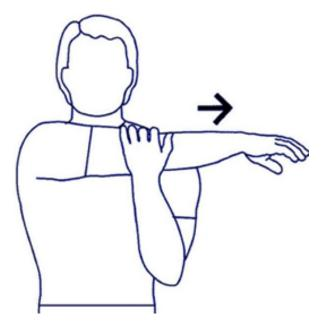

Figure 4. The "cross body stretch", a useful technique to relax the posterior capsule of the glenohumeral joint.

posture affects muscle strength. In fact, because of the western style of living and the extensive use of computers, patients acquire a "slouched" posture. As a result, the cervical and upper thoracic spines lose their naturally occurring curvatures [8].

Conversely, the link between *nerve pathologies* (e.g. nerve root compression or avulsion) at the neck and shoulder-related complaints is well established. All the nerves that provide sensory and motor supply to the shoulder originate from the brachial plexus, especially from the C5 and C6 roots, and the accessory nerve (it transverses from the upper portions of the spinal cord and the lower parts of the brain towards the sternocleidomastoid muscle) [7]. Pathologies arise when the nerves inappropriately activate one or more nerves around the scapula and consequently disorganize the rhythm of scapular movements relative to the main skeleton or the upper limb. The pattern of muscle activation is an important part of clinical assessment and rehab as explained later.

c) Posture-related causes of scapular dyskinesis

Excessive thoracic kyphosis and cervical lordosis alter the resting position of the scapula. Athletes are more susceptible to these changes. Depending on their sport, they develop core muscle imbalances that alter spinal curvatures and soft tissue tensions [13].

Epidemiology of scapula dyskinesis

The shoulder joint plays an important role in the function of the upper limb and in the activities of daily living. Shoulder pathologies are very common with the lifetime risk being between 40% and 60% [19]. In particular, athletes that principally use their arm over their head (e.g. volleyball, handball, swimming, tennis) are at a higher risk of injuring one of the structures of the shoulder [19, 20]. The other high-risk group are individuals who use personal computers [21].

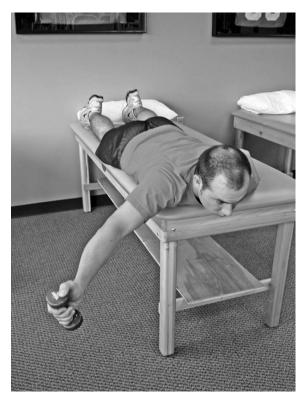

Figure 5. An example of open chain exercise that promotes engagement of the rhomboid and the supraspinatus.

Scapular dyskinesis has been detected in individuals with or without symptoms. It is closely linked with shoulder instability and shoulder impingement syndrome [18].

Clinical assessment

The clinical assessment of the scapula is divided into three stages: (1) Direct observation; (2) Manually Assisted Movements and (3) Assessment of surrounding structures [22, 23].

To perform *Direct observation of the scapula* the patient's resting scapular position is assessed followed by the observation of active movements; stands and holding a 1-kg bag and is asked to perform simple active movement; shoulder flexion and abduction, whilst the examiner observes for winging, early elevation, rapid downward rotation and shoulder shrugging. The findings are noted as a yes/no answer, followed with a description of the best performance [8, 12].

Manually assisted movements of scapula: two tests are involved in this step, the scapular assistance test (SAT) and the scapular reposition (retraction) test (SRT). The SAT involves the examiner pushing the inferior-medial border of the scapula outwards and upwards whilst stabilizing the upper medial border when the patient has his humerus elevated. This test assesses how different the pain is perceived. In a positive test the pain is reduced and it is usually positive in patients with painful arc or shoulder impingement.

There are no false positives in asymptomatic patients (Figure 2) [22–25]. In SRT the examiner has to position and

stabilize the medial scapular border with one hand, whilst the patient is asked to elevate his arm isometrically (no change in the angle of the joint) against the examiner's other hand. Again the test is positive when this manoeuvre reduces the pain felt by the patient. This test is also positive if the patient's strength is increased during the isometric elevation of the arm. The scapular reposition test is sufficiently specific and sensitive in rotator cuff injuries (Figure 3) [8].

3) Assessment of surrounding structures: the structures around the scapula (thoracic spine, the acromioclavicular joint, rotator cuff muscles, two heads of the biceps and the glenoid labrum) are assessed. It is important to assess these structures thoroughly in order to exclude or confirm alternative causes of the symptoms. The assessor is looking for symptoms (pain, loss of function) in other structures, soft tissue laxity and muscle power [8].

Treatment of scapular dyskinesis

Scapular rehabilitation should be part of a broader programme of shoulder physiotherapy to address the functional needs of the individual patient and the concurrent deficiencies of neighbouring structures, such as the shoulder or the neck. Physiotherapy can be either an adjunct to surgical repair of structural injuries or a standalone approach to the management of the patient's symptoms. The main goal of therapy is to improve the kinematic chain at different levels from the cervical and thoracic spine to the shoulder. The clinical assessment should identify if scapular dyskinesis is a deficit in soft tissue mobility or muscle action.

Deficits in flexibility include different muscle groups and joint components. The mainstay treatment is stretching of the affected structure to increase the working length. The pectoralis muscle is best stretched by the technique "unilateral corner stretch", a technique that involves the passive abduction of the humerus at 90 degrees from the resting position [25].

The posterior capsule of the glenohumeral joint best responds to techniques such as "sleep stretch" and "cross body stretch" which improve the mobility of the joint (Figure 4) [26].

Rehabilitation of musculature

The rehabilitation of muscle activation patterns is split into three stages: (1) "active conscious control", (2) "strength and control for daily activities" and (3) "control in athletic performance". The muscles involved are the serratous anterior and the three parts of the trapezius (superior, middle, inferior) [27]. The average prescribed duration of such programmes is 12 weeks with satisfactory functional outcomes [28]. Specific groups that have higher needs such as volleyball players should undergo longer programmes, around 3 months [29].

1. Active conscious control

The scapular musculature requires re-orientation in order to re-engage the correct pattern of activation. The inferior part of the trapezius can be orientated with "scapular orientation exercise" that promotes targeted re-engagement of the muscle under tactile feedback from the other limb [30]. Research has shown that conscious training of the muscles has definite improvements in the kinematic chain but the results can be reversed [31].

Further to the rehabilitation of the muscles, the surrounding structures need to be involved. Especially, the resting position of the spine needs to be addressed. The patient is taught how to maintain a neutral spinal position, respecting the curvatures of the spine at the different levels. This retraining begins from the lumbar spine, followed by the thoracic and finally the cervical spine. The effect is to re-engage the paraspinal stabilizing muscles to maintain a neutral spinal position. It is advised the patients practice this activity multiple times throughout the day [32].

2. Strength and control for daily activities

The main concept of this stage is concurrent activation of muscles in order to perform activities of daily life. The prescription should include both "open-chain" and "closed-chain" activities. The exercises should be repeated under different weight bearing conditions. "Open-Chain" activities include "low row", "inferior glide", "lawnmower" and "robbery" exercises, that re-engaged the rhomboid muscle (Figure 5). "Closed-Chain" activities aim to promote the awareness of the joint in space (proprioception) and coordination of the rotator cuff muscles [33]. Moreover, muscle strength can be achieved by engaging the deficient muscles in isolation whilst minimizing the activity of the stronger ones [34].

3. Control in athletic performance

Depending on the sport and the functional needs of the individual, a detailed prescription of muscle strengthening exercises should adhere to the principles of "scapular control" and "task specific muscle strength" [35].

Conclusion

The scapula is an under-appreciated component of the shoulder kinematic chain. The importance is highlighted by the significant improvements in functional ability after rehabilitation.

Clinical evaluation of the scapular resting position and function is paramount for the prescription of the necessary physical therapy exercises.

Conflicts of interest

ACP and IMC have no conflicts of interest to declare.

References

- 1. von Schroeder HP, Kuiper SD, Botte MJ (2001) Osseous anatomy of the scapula. Clin Orthop Relat Res 383, 131–139.
- 2. McQuade KJ, Borstad J, de Oliveira AS (2016) Critical and theoretical perspective on scapular stabilization: What does it really mean, and are we on the right track? Phys Ther 96(8), 1162–1169.

- Inman VT, Saunders JB, Abbott LC (1996) Observations of the function of the shoulder joint. Clin Orthop Relat Res, 330, 3–12.
- 4. Paine R, Voight ML (2013) The role of the scapula. Int J Sports Phys Ther 8(5), 617–629.
- Johnson GR, Spalding D, Nowitzke A, Bogduk N (1996) Modelling the muscles of the scapula morphometric and coordinate data and functional implications. J Biomech 29, 1039–1051.
- Van Der Windt DA, Koes BW, De Jong BA, Bouter LM. (1995) Shoulder disorders in general practice: incidence, patient characteristics, and management. Ann Rheum Dis 54, 959–964.
- Burkhart SS, Morgan CD, Kilber WB (2003) The disabled throwing shoulder: spectrum of pathology Part I: Pathoanatomy and biomechanics. Arthroscopy 19, 404–420.
- Kilber WB, Sciascia A (2010) Current concepts: scapular dyskinesis. British Journal of Sports Medicine. 44, 300–305.
- Keshavarz R, Bashardoust Tajali S, Mir SM, Ashrafi H (2017) Role of scapular kinematics in patients with different shoulder musculoskeletal disorders: A systematic review approach. J Bodyw Mov Ther. 21(2), 386–400.
- Mcclure PW, Michener LA, Sennett BJ, Karduna AR (2001) Direct 3-dimensional measurement of scapular kinematics during dynamic movements in vivo. J Should Elbow Surg 10, 269–277.
- Mattson JM, Russo SA, Rose WC, Rowley KM, Richards JG (2012) Identification of scapular kinematics using surface mapping: a validation study. J Biomech 45, 2176–2179.
- Mcquade KJ, Dawson J, Smidt GL (1998) Scapulothoracic muscle fatigue associated with alterations in scapulohumeral rhythm kinematics during maximum resistive shoulder elevation. J Orthop Sports Phys Ther 28, 74–80.
- Crosbie J, Kilbreath SL, Hollmann L, York S (2008) Scapulohumeral rhythm and associated spinal motion. *Clin Biomech* 23, 184–192.
- Laudner KG, Williams JC (2013) The relationship between latissimus dorsi stiffness and altered scapular kinematics Among asymptomatic collegiate swimmers. Phys Ther Sport 14(1), 50–53.
- Lopes AD, Timmons MK, Grover M, Ciconelli RM, Michener LA (2015) Visual scapular dyskinesis: kinematics and muscle activity alterations in patients with subacromial impingement syndrome. Arch Phys Med Rehabil 96(2), 298–306.
- Fayad F, Roby-Brami A, Yazbeck C, Hanneton S, Lefevre-Colau MM, Gautheron V, Poiraudeau S, Revel M (2008) Three dimensional scapular kinematics and scapulohumeral rhythm in patients with glenohumeral osteoarthritis or frozen shoulder. J Biomech 41(2), 326–332.
- 17. Borstad JD (2006) Resting position variables at the shoulder: evidence to support a posture-impairment association. Phys Ther 86(4), 549–557.
- McClure PW, Michener LA, Karduna AR (2006) Shoulder function and 3-dimensional scapular kinematics in people with and without shoulder impingement syndrome. Phys Ther 86(8), 1075–1090.
- Van Der Windt DA, Koes BW, De Jong BA, Bouter LM (1995) Shoulder disorders in general practice: incidence,

patient characteristics, and management. Ann Rheum Dis 54, 959-964.

- Lintner D, Noonan TJ, Kilber WB (2008) Injury patterns and biomechanics of the athlete's shoulder. *Clin Sports Med* 27, 527–551.
- Gerr F, Marcus M, Monteilh C (2004) Epidemiology of musculoskeletal disorders among computer users: lesson learned from the role of posture and keyboard use. J Electromyogr Kinesiol 14(1), 25–31.
- Kilber WB, Sciascia AD (2013) Introduction to the Second International Conference on Scapular Dyskinesis in Shoulder Injury – the "Scapular Summit" Report of 2013. Br J Sports Med 47, 874.
- Kilber WB, Mcullen J (2003) Scapular dyskinesis and its relation to shoulder pain. J Am Acad Orthop Surg 11, 142–151.
- 24. Kilber WB (2012) The scapula in rotator cuff disease. Med Sport Sci 57, 27–40.
- Borstad JD, Ludewig PM (2006) Comparison of three stretches for the pectoralis minor muscle. J Should Elbow Surg 15(3), 324–330.
- 26. Manske RC, Meschke M, Porter A, Smith B, Reiman M (2010) A randomized controlled single blinded comparison of stretching versus stretching and joint imobilization for posterior shoulder tightness measured by internal rotation motion loss. Sport Health 2(2), 94–100.
- Cools AMJ, Struyf F, De Mey K, Maenhout A, Castelein B, Cagnie B (2014) Rehabilitation of scapular dyskinesis: from the office worker to the elite overhead athlete. Br J Sports Med 48, 692–697.
- Van de Velde A, De Mey K, Maenhout A, Calders P, Cools AM (2011) Scapular-muscle performance: two training programs in adolescent swimmers. Journal AthleticTraining 46(2), 160–167; discussion 168–9.
- Merolla G, De Santis E, Sperling JW, Campi F, Paladini P, Porcellini G (2010) Infraspinatus strength assessment before and after scapular muscles rehabilitation in professional volleyball players with scapular dyskinesis. J Should Elbow Surg 19 (8), 1256–1264.
- Mottram SL (1997) Dynamic stability of the scapula. Manual Therapy 2(3), 123–131.
- Struyf F, Nijs J, Mollekens S, Jeurissen I, Truijen S, Mottram S, Meeusen R (2013) Scapular-focused treatment in patients with shoulder impingement syndrome: a randomized clinical trial. Clin Rheumatol 32(1), 73–85.
- 32. Falla D, O'Leary S, Fagan A, Jull G (2007) Recruitment of the deep cervical flexor muscles during a postural-correction exercise performed in sitting. Manual Ther 12(2), 139–143.
- 33. Myers JB, Lephart SM (2000) The role of the sensorimotor system in the athletic shoulder. J Athletic Ther 35(3), 351–363.
- Uhl TL, Carver TJ, Mattacola CG, Mair SD, Nitz AJ (2003) Shoulder musculature activation during upper extremity weightbearing exercise. J Orthop Sports Phys Ther 33(3), 109–117.
- Reinold MM, Escamilla RF, Wilk KE (2009) Current concepts in the scientific and clinical rationale behind exercises for glenohumeral and scapulothoracic musculature. J Orthop Sports Phys Ther 39(2), 105–117.

Cite this article as: Panagiotopoulos AC & Crowther IM (2019) Scapular Dyskinesia, the forgotten culprit of shoulder pain and how to rehabilitate. SICOT-J 5, 29