Revised: 17 July 2019

#### **RESEARCH ARTICLE**

WILEY

## Integrin α7 is overexpressed and correlates with higher pathological grade, increased T stage, advanced TNM stage as well as worse survival in clear cell renal cell carcinoma patients: A retrospective study

Yue Chen | Yang Wang | Zhixing Cai | Xiaoli Fan | Yi Zhang 🕩

Department of TCM, Tongren Hospital, Shanghai Jiao Tong University School of Medicine, Shanghai, China

#### Correspondence

Yi Zhang, Department of TCM, Tongren Hospital Shanghai Jiao Tong University School of Medicine, No. 1111 Xianxia road, Shanghai 200336, China. Email: zhangyee1@yeah.net

### Abstract

**Objective:** This study aimed to explore the association of integrin  $\alpha$ 7 with clinicopathological characteristics and overall survival (OS) in clear cell renal cell carcinoma (ccRCC) patients.

**Methods:** 179 ccRCC patients who underwent nephrectomy were included in this retrospective study. Tumor tissue and paired adjacent tissue specimens of patients were obtained. Immunohistochemistry assay was performed to detect integrin  $\alpha$ 7 expression. OS was calculated with the median follow-up duration of 91.0 months (range: 3.0-116.0 months).

**Results:** Integrin  $\alpha$ 7 was highly expressed in tumor tissue compared to paired adjacent tissue (*P* < .001), and tumor integrin  $\alpha$ 7 high expression was correlated with higher pathological grade (*P* = .004), increased T stage (*P* = .017), and advanced TNM stage (*P* = .033). Kaplan-Meier curve showed that patients with integrin  $\alpha$ 7 high expression (mean OS = 69.8, 95%Cl: 60.5-79.1 months) presented with worse OS compared to patients with integrin  $\alpha$ 7 low expression (mean OS = 101.8, 95%Cl: 96.0-107.7 months; *P* < .001). Multivariate Cox's regression analysis further disclosed that tumor integrin  $\alpha$ 7 high expression independently predicted poor OS (*P* < .001). **Conclusion:** Integrin  $\alpha$ 7 is upregulated and correlates with higher pathological grade, increased T stage, and advanced TNM stage, meanwhile it also acts as a valuable prognostic factor for worse survival in ccRCC patients.

#### KEYWORDS

clear cell renal cell carcinoma, clinicopathological characteristics, integrin  $\alpha$ 7, overall survival, prognosis

## 1 | INTRODUCTION

Renal cell carcinoma (RCC), the most common type of unitary malignancy, results in approximately 350 000 new cases and estimated 140 000 deaths per year worldwide.<sup>1</sup> Clear cell RCC (ccRCC) is considered as the predominant histological subtype accounting for 70%-80% of all RCC cases, which is insensitive to traditional radiotherapy or chemotherapy, leading to radical or partial nephrectomy to be optimized for ccRCC treatment.<sup>1-3</sup> Although great effectiveness of surgical resection on removing tumor has been reported,

This is an open access article under the terms of the Creative Commons Attribution License, which permits use, distribution and reproduction in any medium, provided the original work is properly cited.

© 2019 The Authors. Journal of Clinical Laboratory Analysis published by Wiley Periodicals, Inc.

there are still 20%-40% ccRCC patients developing local recurrence or distant metastasis after surgery.<sup>2,4</sup> Hence, investigation of additional biomarkers to supervise disease development and progression is imperative in ccRCC patients.

Integrins, one family of cell adhesion molecules, are heterodimers consisting of an alpha and a beta subunit, which play important roles in many physiological and pathological processes via regulating cell-cell or cell-matrix adhesion.<sup>5</sup> Integrin  $\alpha$ 7, belonging to the integrin family of adhesion molecule, is localized on chromosome 12p13 and consists of at least 27 exons spanning a region of about 22.5 kb.<sup>6</sup> According to accumulating evidences, integrin  $\alpha$ 7 serves as an important regulator in tumor progression of several carcinomas, including prostate cancer, esophageal squamous cell carcinoma (OSCC), and glioblastoma.<sup>5-8</sup> In addition, integrin  $\alpha$ 7 also has been described as a functional cancer stem cells (CSCs) surface marker, and its knockdown could effectively decrease the stemness of cancer cells, such as OSCC, whereas the information about the role of integrin  $\alpha$ 7 in RCC, particular in ccRCC, is still rarely known.<sup>6</sup> Considering the key role of integrin  $\alpha$ 7 in tumor progression and its effect on CSC properties in different carcinomas, we hypothesized that integrin  $\alpha$ 7 might play a critical role in ccRCC. Thus, this study aimed to explore the association of integrin  $\alpha$ 7 with clinicopathological characteristics and overall survival (OS) in ccRCC patients.

### 2 | MATERIALS AND METHODS

#### 2.1 | Patients

Between Jan 2008 and Dec 2010, 179 ccRCC patients who underwent nephrectomy in Tongren Hospital of Shanghai Jiaotong University School of Medicine, Shuguang Hospital affiliated to Shanghai University of Traditional Chinese Medicine and Yueyang Hospital affiliated to Shanghai University of Traditional Chinese Medicine were included in this retrospective study. The inclusion criteria consisted of: (a) diagnosed as primary ccRCC; (b) age ≥18 years old; (c) tumor tissue sample and paired adjacent tissue were completely preserved and accessible; and (d) medical records and follow-up data were complete and available. Following patients were excluded: (a) other types of RCC except for ccRCC, such as papillary, chromophobe, translocation, and Bellini duct (collecting duct) tumors; (b) secondary ccRCC; (c) with TNM stage IV or distant metastases; (d) had a history of malignant tumors other than ccRCC. The present study was approved by Institutional Review Board of Tongren Hospital Shanghai Jiao Tong University School of Medicine Hospital, and written informed consents were collected from all patients or their guardians.

#### 2.2 | Tissue specimens and data collection

Tumor tissue and paired adjacent tissue specimens of patients were obtained from Tumor Specimen storeroom of hospital. Baseline characteristics of patients were collected from medical records, which included age, gender, tumor location, pathological grade, tumor size, T stage, N stage, and TNM stage. In addition, survival data were also collected from patients' follow-up records, and the median follow-up duration was 91.0 months (range: 3.0-116.0 months).

### 2.3 | Immunohistochemistry assay

Firstly, formalin-fixed and paraffin-embedded specimens of tumor tissue and paired adjacent tissue were serially sectioned at 4 um thickness, and the sections were deparaffinized with xylene, rehydrated with ethanol, microwaved in 0.01 mol/L sodium citrate buffer (pH 6.0) for antigen retrieval, and incubated with H<sub>2</sub>O<sub>2</sub> at 37°C for 10 minutes. Then 1.5% normal goat serum was used for blocking under 37°C for 20 minutes. Subsequently, the sections were incubated overnight with Rabbit polyclonal to ITGA7 antibody (1:200 dilutions; Abcam). Next, the sections were incubated with horseradish peroxidase-conjugated goat anti-rabbit immunoglobulin G antibody (diluted with 3% bovine serum albumin/PBS; 1:1000 dilutions; Abcam) incubated at 37°C for an hour. 3,3'-Diaminobenzidine (DAB) and hematoxylin were used as chromogenic agents. After sealed with neutral tree gum sequentially, sections were prepared for visualization under microscope (Olympus). After staining, five randomly selected areas were evaluated in every tissue slide under the microscope (200 × original magnification). The intensity of positively stained cells was scored. After that, the numbers of positively stained cells were counted, and then, the percentages of positively stained cells were calculated and scored. The average intensity score and proportion score were used to calculate the total score. Two investigators blinded to the type of tissues performed these procedures. For staining in tumor tissue and paired adjacent tissue, it was visually scored and quantified according to a semiquantitative scoring system.<sup>9</sup> Briefly, the intensity of immunostaining was scored as: 0 = negative (no staining), 1 = weak (light yellow), 2 = moderate (yellow), and 3 = strong (brown); and the proportion of immune-positive cells was scored as: 1 = <10%, 2 = 10% ~ 50%, 3 = 51% ~ 75%, and 4 = more than 75%. The two scores of the corresponding sample were multiplied to obtain a total score ranging from 0 to 12 points. High expression of integrin  $\alpha$ 7 was defined as total score  $\geq$ 3, and low expression of integrin  $\alpha$ 7 was defined as total score <3. All procedures in this experiment were performed by one specialist from the Laboratory Department of our hospital who were blinded to the type of tissues and patients' information. In addition, the IHC was scored by two clinic pathologists with rich experience from the Pathological Department of our hospital who were blinded to the type of tissues and patients' information as well. When the opinion of these two clinic pathologists was different, the third clinic pathologist with rich experience from the Pathological Department of our hospital who were blinded to the type of tissues and patients' information would score the results of IHC.

#### 2.4 | Statistical analysis

Statistical analysis was performed by SPSS 19.0 software (IBM), and graph making was accomplished using GraphPad Prism 7.00

(GraphPad Inc). Normal distributed continuous variables were presented as mean value ± standard deviation; skewed distributed continuous variables were presented as median (25th-75th quantiles); and categorized variables were presented as count (percentage). Comparison of percentage was determined by Chi-square test or Wilcoxon rank sum test. Survival analysis was performed using Kaplan-Meier (K-M) curve and Log-rank test. Factors affecting OS were determined by univariate and multivariate Cox's proportional hazards regression analyses with Forward Stepwise (Conditional) method. *P* value < .05 was considered as significant.

## 3 | RESULTS

### 3.1 | Study flow

A total of 415 patients with RCC who underwent nephrectomy were screened, while 204 cases were excluded, among which 79 cases were with tissue samples unavailable, 65 cases were without complete medical records or follow-up data, 31 cases were with other types of RCC other than ccRCC, 18 cases were with TNM stage IV or distant metastasis, seven cases had a history of malignant tumors other than ccRCC, and four cases were with secondary ccRCC (Figure 1). Subsequently, 211 ccRCC cases were eligible, whereas 32 cases were excluded, including 28 cases who could not be contacted to get informed consents

415 patients with RCC who underwent nephrectomy were screened			
<ul> <li>204 excluded</li> <li>79 with tissue samples unavailable</li> <li>65 without complete medical records or follow-up data</li> <li>31 with other types of RCC other than ccRCC</li> <li>18 with TNM stage IV or distant metastasis</li> <li>7 had a history of malignant tumors other than ccRCC</li> <li>4 with secondary ccRCC</li> </ul>			
211 ccRCC patients were eligible			
<ul> <li>32 excluded</li> <li>28 could not be contacted to get informed consents</li> <li>4 were reluctant to provide the written informed consents</li> </ul>			
179 ccRCC patients were included in the analysis			

FIGURE 1 Study flow

and four cases who were reluctant to provide the written informed consents. Finally, the remaining 179 ccRCC cases were included in the analysis.

### 3.2 | Baseline characteristics

The mean age of 179 included ccRCC patients was  $59.8 \pm 12.3$  years, and there were 102 male (57.0%) and 77 females (43.0%; Table 1). The number of patients with pathological grade 1, 2, and 3 was 79 (44.1%), 78 (43.6%), and 22 (12.3%), respectively. The median tumor size was 5.0 (4.0-7.5) cm. In addition, 125 (69.8%), 36 (20.1%), and 18 (10.1%) patients were with TNM stage I, II, and III. Other characteristics were shown in Table 1.

# 3.3 | Expression of integrin $\alpha$ 7 in tumor tissue and paired adjacent tissue

Immunohistochemistry assay was used to detect the expression of integrin  $\alpha$ 7 in tumor tissue and paired adjacent tissue, and examples of integrin  $\alpha$ 7 high or low expression assessed by

TABLE 1 Baseline characteristics	; of	ccRCC	patients
----------------------------------	------	-------	----------

Items	ccRCC patients (N = 179)
Age (y)	59.8 ± 12.3
Gender	
Male (n/%)	102 (57.0)
Female (n/%)	77 (43.0)
Tumor location	
Right (n/%)	86 (48.0)
Left (n/%)	93 (52.0)
Pathological grade	
1 (n/%)	79 (44.1)
2 (n/%)	78 (43.6)
3 (n/%)	22 (12.3)
Tumor size (cm)	5.0 (4.0-7.5)
T stage	
T1 (n/%)	131 (73.2)
T2 (n/%)	38 (21.2)
T3 (n/%)	10 (5.6)
N stage	
N0 (n/%)	167 (93.3)
N1 (n/%)	12 (6.7)
TNM stage	
I (n/%)	125 (69.8)
II (n/%)	36 (20.1)
III (n/%)	18 (10.1)

Note: Data were presented as mean value ± standard deviation, count (percentage), or median (25th-75th quantiles). Pathological grade 1: well differentiated; Pathological grade 2: moderately differentiated; Pathological grade 3: poorly differentiated. ccRCC: clear cell renal cell carcinoma.

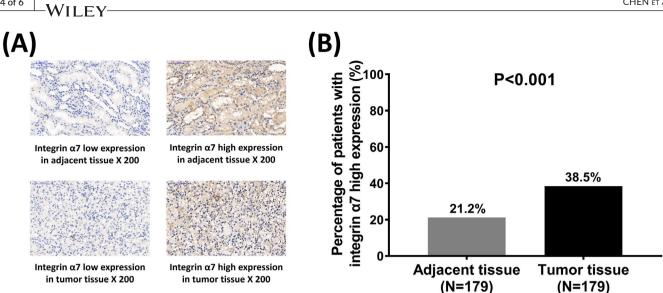

**FIGURE 2** Integrin  $\alpha$ 7 expression between tumor tissue and adjacent tissue. Immunohistochemistry assay revealed that integrin  $\alpha$ 7 was highly expressed in tumor tissue (A). The percentage of patients with integrin  $\alpha$ 7 high expression in tumor tissue was increased than that in adjacent tissue (B). Comparison was determined by Chi-square test. *P* < .05 was considered as significant

**TABLE 2** Correlation of tumor integrin  $\alpha 7$  expression with tumor characteristics

	Tumor integ expression	rin α7	
Characteristics	High	Low	P value
Tumor location			.333
Right (n/%)	30 (34.9)	56 (65.1)	
Left (n/%)	39 (41.9)	54 (58.1)	
Pathological Grade			.004
1 (n/%)	24 (30.4)	55 (69.6)	
2 (n/%)	29 (37.2)	49 (62.8)	
3 (n/%)	16 (72.7)	6 (27.3)	
Tumor size			.107
≤5 cm (n/%)	31 (33.0)	63 (67.0)	
>5 cm (n/%)	38 (44.7)	47 (55.3)	
T stage			.017
T1 (n/%)	44 (33.6)	87 (66.4)	
T2 (n/%)	18 (47.4)	20 (52.6)	
T3 (n/%)	7 (70.0)	3 (30.0)	
N stage			.146
N0 (n/%)	62 (37.1)	105 (62.9)	
N1 (n/%)	7 (58.3)	5 (41.7)	
TNM stage			.033
l (n/%)	42 (33.6)	83 (66.4)	
II (n/%)	17 (47.2)	19 (52.8)	
III (n/%)	10 (55.6)	8 (44.4)	

*Note*: Data were presented as count (percentage). Comparison was determined by Chi-square test or Wilcoxon rank sum test. *P* value < .05 was considered significant (in bold). Pathological grade 1: well differentiated; Pathological grade 2: moderately differentiated; Pathological grade 3: poorly differentiated.

semiquantitative scoring were shown in Figure 2A. Most importantly, integrin  $\alpha$ 7 expression was observed to be increasingly expressed in tumor tissue compared to paired adjacent tissue (*P* < .001; Figure 2B).

# 3.4 | Association of tumor integrin $\alpha$ 7 expression with tumor characteristics

Tumor integrin  $\alpha$ 7 high expression was correlated with higher pathological grade (*P* = .004), increased T stage (*P* = .017), and advanced TNM stage (*P* = .033; Table 2). However, no correlation was found between tumor integrin  $\alpha$ 7 expression and other characteristics (All *P* > .05).

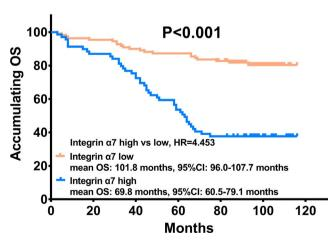

**FIGURE 3** Association between tumor integrin  $\alpha$ 7 and OS. Tumor integrin  $\alpha$ 7 high expression was correlated with worse OS in ccRCC patients. Kaplan-Meier curve and Log-rank test were used for survival analysis. *P* < .05 was considered as significant. OS: overall survival

# 3.5 | Correlation of tumor integrin $\alpha$ 7 expression with OS

K-M curve showed that mean OS was 101.8 months (95%CI: 96.0-107.7 months) in integrin  $\alpha$ 7 low expression group and 69.8 months (95%CI: 60.5-79.1 months) in integrin  $\alpha$ 7 high expression group (Figure 3). Tumor integrin  $\alpha$ 7 high expression was correlated with worse OS in ccRCC patients (*P* < .001).

### 3.6 | Factors influencing OS in ccRCC patients

Univariate Cox's regression revealed that tumor integrin  $\alpha$ 7 high expression (*P* < .001), age (>60 years vs ≤60 years; *P* = .001), higher pathological grade (*P* < .001), tumor size (>5 cm vs ≤5 cm; *P* = .006), higher T stage(*P* < .001), N stage (1 vs 0; *P* < .001), and higher TNM stage (*P* < .001) were associated with shorter OS (Table 3). Multivariate Cox's regression with Forward Stepwise (Conditional) method was further performed, which disclosed that tumor integrin  $\alpha$ 7 high expression (*P* < .001), higher pathological grade (*P* < .001), and higher TNM stage (*P* < .001), higher pathological grade (*P* < .001), and higher TNM stage (*P* < .001), could independently predict poor OS in ccRCC patients.

**TABLE 3** Factors affecting OS by Cox's proportional hazardsregression analysis

	odel					
			95% CI			
Items	P value	HR	Lower	Higher		
Univariate Cox's regression						
Tumor integrin α7 high expression	<.001	4.453	2.633	7.532		
Age (>60 y vs ≤60 y)	.001	2.446	1.451	4.125		
Gender (male vs female)	.538	0.857	0.525	1.400		
Tumor location (left vs right)	.815	1.061	0.649	1.733		
Higher pathological grade	<.001	2.915	2.012	4.222		
Tumor size (>5 cm vs ≤5 cm)	.006	2.041	1.229	3.389		
Higher T stage	<.001	2.859	1.991	4.106		
N stage (1 vs 0)	<.001	8.197	4.297	15.636		
Higher TNM stage	<.001	3.160	2.308	4.328		
Multivariate Cox's regression with Forward Stepwise (Conditional) method						
Tumor integrin α7 high expression	<.001	3.353	1.900	5.918		
Higher pathological grade	<.001	2.130	1.407	3.224		
Higher TNM stage	<.001	3.667	2.382	5.644		

*Note:* Factors affecting OS were determined by univariate and multivariate Cox's proportional hazards regression analyses with Forward Stepwise (Conditional) method. *P* value < .05 was considered significant (in bold). CI, confidence interval; HR, hazard ratio; OS, overall survival.

## 4 | DISCUSSION

In the present study, we observed that (1) Integrin  $\alpha$ 7 was highly expressed in tumor tissue, and its high expression was associated with advanced cancer features. (2) Tumor integrin  $\alpha$ 7 high expression independently predicted poor OS in ccRCC patients.

Integrin  $\alpha$ 7, a member of the extracellular matrix binding proteins, contributes to the interaction of relevant cell-cell and cell-extracellular matrix in a wide range of cellular processes, which also involves in the processes of tumorigenesis and tumor progression in different malignancies.<sup>5,7</sup> A majority of previous studies have focused on the function of integrin  $\alpha$ 7 on cell activities in different carcinomas and disclosed its tumor promoter role in these cancers. For example, integrin  $\alpha$ 7 interacts with S100P to promote cells migration and cells invasion in lung carcinoma.<sup>10</sup> Another mechanistic study discloses that integrin  $\alpha$ 7 induces cells migration and invasion abilities via the activation of epithelial-mesenchymal transition (EMT) in OSCC.<sup>6</sup> In addition, parts of previous studies have revealed that integrin  $\alpha$ 7 possesses effect on regulating stemness of cancer cells. For instance, integrin a7 effectively promotes the stemness of OSCC cells through regulating the focal adhesion kinase (FAK)-mediated pathway in OSCC.<sup>6</sup> Therefore, these previous evidences suggest that integrin  $\alpha$ 7 appears to be a promoter in the pathological processes of several carcinomas due to its effect on cell activities and stemness of cancer cells.

In clinical trials, there is limited information about the association of integrin  $\alpha$ 7 with disease conditions in carcinomas, among which one previous study reveals that integrin  $\alpha$ 7 is related to poor differentiation and lymph node metastasis in OSCC patients, while little is known about the participation of integrin  $\alpha$ 7 in RCC patients, particularly ccRCC patients.<sup>6</sup> In consideration of the underlying mechanism and influence of integrin  $\alpha$ 7 in different carcinomas as well as its correlation with the stemness of cancer cells, we suspected that integrin  $\alpha$ 7 might exert an influence on tumor progression in ccRCC patients. Thus, we evaluated the association of integrin a7 with clinicopatholgocial features in ccRCC patients, and we found that integrin  $\alpha$ 7 was highly expressed in tumor tissue, and its high expression was associated with higher pathological grade, increased T stage, and advanced TNM stage in ccRCC patients, which might have resulted from that: Firstly, integrin  $\alpha$ 7 contibuted to the activation of cell viabilities, including cell proliferation, differentiation, migration, or invasion, through inducing several onco-genesis signaling pathways (including EMT pathway), thereby promoting tumor growth and metastasis, thereby resulting in advanced tumor features in ccRCC patients. Secondly, integrin a7 was involved in stemness regulation and CSC maintenance via inducing several signal pathways (such as FAK/MAPK/ERK pathway) to strengthen abilities of self-renew, cell differentiation and cell motility, subsequently resulted in advanced clinical stage and metastasis, thereby caused worse disease conditions in ccRCC patients.

As for the prognostic value of integrin  $\alpha$ 7 in carcinomas, some studies illustrate that it correlates with better metastasis-free survival in prostate cancer patients as well as soft tissue leiomyosarcoma patients, while another previous study displays that integrin  $\alpha$ 7 is associated with worse OS in OSCC patients as well as glioblastoma 6 of 6

patients.<sup>6,7,11,12</sup> Therefore, there are controversial results related to the prognostic value of integrin  $\alpha$ 7 in patients with different carcinoma, which might be caused by different inclusion and exclusion criteria or different sample size and its function in different carcinomas. In the present study, we discovered that integrin  $\alpha$ 7 could independently predict shorter OS in ccRCC patients. The possible reasons were as follows: (a) Integrin  $\alpha$ 7 devoted in the exacerbation of disease conditions through increasing tumor growth and metastasis by mediating some pathways (such as EMT pathway), thereby led to shorter survival in ccRCC patients. (b) Integrin α7 might regulate multiple pathways (including the corresponding FAK/MAPK/ ERK pathway) to increase stemness of cancer cells, subsequently enhancing the abilities to self-renew, differentiate and chemoresistance, which caused poor survival in ccRCC patients.

Although some interesting results were discovered in this study, some limitations still existed. Firstly, this is a retrospective study, and we screened all patients who had completed records regarding OS, but not DFS, and the effect of integrin  $\alpha$ 7 on DFS in ccRCC patients was not investigated due to the loss of DFS records. Secondly, the sample size in this study was relatively small, which might cause poor statistical power. Thirdly, all patients enrolled in this study were from our hospital, which might result in regional bias.

In a word, integrin  $\alpha$ 7 is upregulated in tumor tissue, and it correlates with higher pathological grade, increased T stage, and advanced TNM stage; meanwhile, it also acts as a valuable prognostic factor for worse survival in ccRCC patients.

#### CONFLICT OF INTEREST

The authors declare that they have no conflicts of interest.

#### ORCID

Yi Zhang D https://orcid.org/0000-0001-7916-1752

#### REFERENCES

1. Powles T, Albiges L, Staehler M, et al. Updated European Association of Urology Guidelines Recommendations for the treatment of first-line metastatic clear cell renal cancer. Eur Urol. 2017:pii: S0302-2838(17)31001-1. https://doi.org/10.1016/j.eururo.2017.11. 016. [Epub ahead of print].

- 2. Ran L, Liang J, Deng X, et al. miRNAs in Prediction of prognosis in clear cell renal cell carcinoma. Biomed Res Int. 2017;2017:4832931.
- Krabbe LM, Bagrodia A, Margulis V, et al. Surgical management of 3. renal cell carcinoma. Semin Intervent Radiol. 2014;31(1):27-32.
- 4. Nakamura A, Osonoi T, Terauchi Y. Relationship between urinary sodium excretion and pioglitazone-induced edema. J Diabetes Investig. 2010;1(5):208-211.
- 5. Hynes RO. Integrins: bidirectional, allosteric signaling machines. Cell. 2002;110(6):673-687.
- 6. Ming XY, Fu L, Zhang LY, et al. Integrin alpha7 is a functional cancer stem cell surface marker in oesophageal squamous cell carcinoma. Nat Commun. 2016;7:13568.
- 7. Tan LZ, Song Y, Nelson J, et al. Integrin alpha7 binds tissue inhibitor of metalloproteinase 3 to suppress growth of prostate cancer cells. Am J Pathol. 2013;183(3):831-840.
- 8. Nunes AM, Barraza-Flores P, Smith CR, et al. Integrin alpha7: a major driver and therapeutic target for glioblastoma malignancy. Stem Cell Investig. 2017;4:97.
- 9. Abd El hafez A, & El-Hadaad HA. Immunohistochemical expression and prognostic relevance of Bmi-1, a stem cell factor, in epithelial ovarian cancer. Ann Diagn Pathol. 2014;18(2):58-62.
- 10. Hsu YL, Hung JY, Liang YY, et al. S100P interacts with integrin alpha7 and increases cancer cell migration and invasion in lung cancer. Oncotarget. 2015;6(30):29585-29598.
- 11. Ren B, Yu YP, Tseng GC, et al. Analysis of integrin alpha7 mutations in prostate cancer, liver cancer, glioblastoma multiforme, and leiomyosarcoma. J Natl Cancer Inst. 2007;99(11):868-880.
- 12. Haas TL, Sciuto MR, Brunetto L, et al. Integrin alpha7 Is a Functional Marker and Potential Therapeutic Target in Glioblastoma. Cell Stem Cell. 2017;21(1):35-50 e39.

How to cite this article: Chen Y, Wang Y, Cai Z, Fan X, Zhang Y. Integrin  $\alpha$ 7 is overexpressed and correlates with higher pathological grade, increased T stage, advanced TNM stage as well as worse survival in clear cell renal cell carcinoma patients: A retrospective study. J Clin Lab Anal. 2020;34:e23034. https://doi.org/10.1002/jcla.23034