Contents lists available at ScienceDirect

Urology Case Reports

journal homepage: www.elsevier.com/locate/eucr

Inflammation and infection

Minimmally invasive resolution of a left ureteral stenosis after *Schistosoma haematobium* infection



Urology Case Reports

Javier Lorca^{a,*}, Vital Hevia^a, Victor Diez Nicolás^a, Andres González^b, Clara Sánchez Guerrero^a, Francisco Javier Burgos Revilla^a

^a Hospital Universitario Ramón y Cajal, Urology Department, Hospital Universitario Ramón y Cajal, Madrid, Spain ^b Hospital Universitario Ramón y Cajal, Internal Medicine Department, Hospital Universitario Ramón y Cajal, Madrid, Spain

ABSTRACT

Genitourinary schistosomiasis is an acquired cause of urinary tract diseases, especially hematuria. *Schistosoma haematobium* can infect travelers after a single exposure. Bladder is the most frequent organ involved within the urinary tract, although upper tract can also be affected. Case report of 34-year-old woman with left upper urinary tract obstruction due to schistosomiasis is presented, as well as its diagnosis and minimally invasive surgical management through a laparoscopic ureteral reimplantation. After 1-year follow-up, she remains asymptomatic and without upper tract obstruction demonstrated by CT.

Introduction

Urinary tract obstruction remains a major clinical problem that can finally result in permanent renal damage or even end-stage renal disease (ESRD). Obstructive uropathy accounts for around 10% of all cases of renal failure. *Schistosoma haematobium* is an endemic parasite in Africa and Middle East that can affect travelers after a single exposure. It usually affects urinary system, especially the bladder, with hematuria as its main symptom and bladder squamous cell carcinoma as a severe complication.¹ However, although less frequent, it can also result in upper tract involvement causing ureteral dilation, calcifications, strictures, squamous metaplasia and squamous cell carcinoma.²

Case report

A 34-year-old healthy Spanish female complained about hematuria after a work trip to Myanmar in 2014, where was diagnosed of bladder schistosomiasis caused by *Schistosoma haematobium* and received successful treatment with praziquantel 1200 mg/8 h. During first year follow-up she remained asymptomatic and with microbiological resolution of schistosomiasis. However, 2 years later a routine abdominal ultrasound revealed an unknown grade 3 left hydronephrosis with normal renal function (Cr 0.7 mg/dl), so was referred to our Department. Uro-CT confirmed left hydronephrosis due to a left distal ureteral stricture (Fig. 1), and isotope renogram (Tc-99 m) confirmed left obstructive uropathy without spontaneous urine elimination. Cystoscopy was normal and ureteroscopy showed an impassable distal ureteral stricture. Biopsy of distal ureter was performed and

demonstrated fibrosis without parasite eggs in the bladder wall. Urine and blood serology were negative.

Laparoscopic extravesical ureteral reimplantation (ureteroneocystostomy) with 3 mm ports (Fig. 2) as well as distal ureter resection were performed, with uneventful postoperative course and discharged after 24 hours. Pathological assessment of the distal ureter specimen demonstrated inflammatory changes in ureteral wall secondary to granulomatous host response to schistosome eggs in the urinary tract.

After 1-year follow-up, the patient remains asymptomatic, with normal caliber of ureteral reimplantation and without obstructive uropathy (Fig. 3).

Discussion

According to the World Health Organization, schistosomiasis is one of the most widespread human parasitic infections, ranking second to malaria in terms of its effects on the socioeconomic status and health of populations living in tropical and subtropical regions. Schistosomiasis is a complex of parasitic infections that are caused by various trematodes of the genus *Schistosoma*, whose first hosts are aquatic or amphibious snail species that live in fresh water. Humans and other mammals may be infected through contact with water containing the parasites^{3.}

Diagnosis of schistosomiasis is based in parasites detection through its eggs isolation or antibodies/serology demonstration in peripheral blood. Molecular testing of specific DNA sequences of the *Schistosoma* genome via PCR is a promising qualitative diagnostic assay as well. Once diagnosis has been made and successful treatment completed,

* Corresponding author. Hospital Universitario Ramón y Cajal, Ctra. De Colmenar Viejo, km. 9,100, 28034, Madrid, Spain. *E-mail addresses:* javier.lorca.alavaro@gmail.com, javier.lorca@salud.madrid.org (J. Lorca).

https://doi.org/10.1016/j.eucr.2019.100889

Received 24 February 2019; Received in revised form 8 April 2019; Accepted 9 April 2019 Available online 09 April 2019

2214-4420/ © 2019 The Authors. Published by Elsevier Inc. This is an open access article under the CC BY-NC-ND license (http://creativecommons.org/licenses/BY-NC-ND/4.0/).



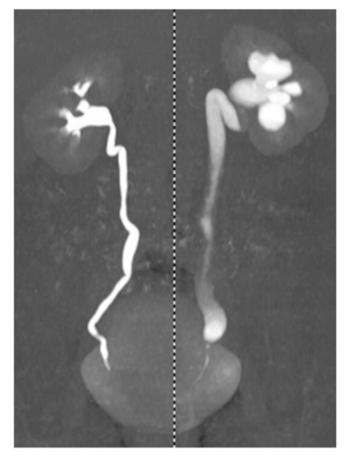

Fig. 1. Left distal ureteral stenosis in Uro-TC.

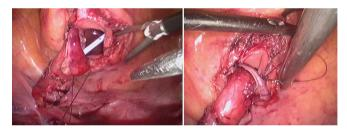

Fig. 2. Laparoscopic extravesical ureteral ureteroneocystostomy intraoperative images.

image monitoring remains important to prevent ore early diagnose subsequent bladder malignancy.

There is no established protocol for image follow-up in patients with past history of schistosomiasis. Biannual ultrasound during first couple of years seems to be reasonable if the intention is to diagnose early ureteral involvement. If hematuria or low urinary tract symptoms are present during follow up, cystoscopy is mandatory to rule out bladder squamous cell carcinoma.

Only *Schistosoma haematobium* affects genitourinary system. This trematode worm is endemic throughout Africa, Madagascar, Mauritius, the southern shore of the Mediterranean, and the Middle East, including Turkey. Despite being endemic in these places tourist can been infected after a single exposure.¹

Hematuria is the first symptom of genitourinary schistosomiasis related with the stage of egg deposition in the urinary tract, and appears 10–12 weeks after infection. In longstanding infections, a cellular reaction to dead ova produces calcification and fibrosis. Ureteral involvement in schistosomiasis has been reported up to 65% of the cases.⁴ The earliest change visible at urography is persistent filling of the distal

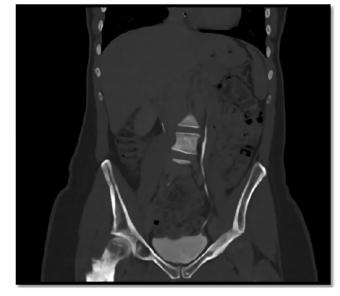

Fig. 3. Postoperative Uro-CT 6-months after surgery. The patient presented a total resolution of left upper urinary tract obstruction, with proper contrast draining to bladder through the ureteroneocystostomy.

ureteral segment of the ureter, followed by distal ureteral dilation (Fig. 1). Early-stage ureteral dilation results from ureteral dysfunction, is generally unilateral, and ranges from slight to severe. At a later stage, ureteral fibrosis resulting from tissue healing may lead to ureteral strictures. More than 80% of earliest ureteral strictures involve the intramural portion of the distal ureter (Fig. 1); second most common location is 2–5 cm above the orifice. The part of the ureter affected by fibrosis extends above and below the stenotic ureteral segment. As fibrosis progresses, the entire length of the ureter may be involved, with multiple strictures.³

Distal ureteral stenosis has been conventionally treated by open ureteral reimplantation. Several surgical techniques for ureteral reimplantation have been described; the most widely adopted are extravesical (Lich-Gregoir) or intravesical (Politano-Leadbetter). Regarding endourological approach, pneumatic dilation with or without stents are also possible.⁴ However, laparoscopic extravesical ureteral reimplantation was the earliest reported and most commonly used minimally invasive approach to treat distal ureteral strictures, reaching overall success rates similar to open surgery.⁵

Conclusion

Genitourinary schistosomiasis is an acquired cause of urinary tract diseases. Travelers can be infected by a single exposure. Ureteral involvement is not infrequent and distal intramural segment is the most commonly involved. Laparoscopic extravesical ureteral reimplantation is a feasible minimally invasive approach with comparable results to open surgery.

Declaration of interest

The authors declare no conflict of interest.

References

- Cetron MS, Chitsulo L, Sullivan JJ, et al. Schistosomiasis in lake Malawi. Lancet. 1996;348:1274–1278.
- Honeycutt J, Hammam O, Fu CL, Hsieh MH. Controversies and challenges in research on urogenital schistosomiasis-associated bladder cancer. *Trends Parasitol.* 2014;30:324–332.
- Shebel HM, Elsayes KM, Abou El Atta HM, Elguindy YM, El-Diasty TA. Genitourinary schistosomiasis: life cycle and radiologic-pathologic findings. *Radiographics*.

- 2012;32(4):1031–1046.
 Taille A, Ravery V, Hoffmann P, et al. Treatment of ureteral stenosis using high pressure dilatation catheters. *Prog Urol.* 1997 Jun;7(3):408–414.
- 5. Symons S, Kurien A, Desai M. Laparoscopic ureteral reimplantation: a single center experience and literature review. *J Endourol.* 2009;23:274.