CASE REPORT

Open Access



Successful hepatectomy for hepatic abscess with chronic granulomatous disease: a case report

Ryo Muranushi¹, Makoto Suzuki², Kenichiro Araki^{1*}, Norio Kubo¹, Sayaka Otake², Yutaka Nishida³, Takashi Ishige³, Hirokazu Arakawa³, Hiroyuki Kuwano⁴ and Ken Shirabe¹

Abstract

Background: Chronic granulomatous disease (CGD), a rare inherited disorder, is characterized by impaired ability of phagocytic cells to kill certain bacteria and fungi. Although liver abscess is a common manifestation of CGD, its optimal management in these patients is unknown. Here, we present a case of successful hepatectomy for hepatic abscess in a patient with CGD.

Case presentation: An adolescent patient with previously diagnosed CGD presented to the pediatrics department of our institution with fever. Blood tests showed high concentrations of inflammatory markers. A computed tomography (CT) scan showed a multilocular mass measuring 52 mm \times 34 mm in hepatic segment 4 (S4). Blood cultures were negative. Despite administration of antibiotics and γ -globulin, his fever and high concentrations of inflammatory markers persisted and the mass did not change on CT scan images. Because the medications had proved ineffective and percutaneous drainage would have been difficult because of the honeycombing in the abscess, we performed hepatic S4a + S5 anatomic resection and cholecystectomy. Culture of the excised specimen was negative. The patient's postoperative course was uneventful. On day 62, CT showed no abscess around the resection stump. On day 81, he was transferred to undergo bone marrow transplantation.

Conclusions: Surgical treatment for hepatic abscess can be effective when medical treatment has failed.

Keywords: Hepatectomy, Hepatic abscess, Chronic granulomatous disease

Background

Chronic granulomatous disease (CGD), a form of inherited primary immunodeficiency (PID), is characterized by the inability of phagocytes to produce reactive oxygen intermediates because of a defect in the nicotinamide adenine dinucleotide phosphate (NADPH) oxidase complex. Five distinct genetic forms affect the components of nicotinamide adenine dinucleotide phosphate oxidase—gp91^{phox}, p22^{phox}, p47^{phox}, p67^{phox}, and p40^{phox}—resulting in diminished phagocyte respiratory bursts [1]. Patients with CGD characteristically have recurrent and life-threatening infections. Although prophylactic antibiotics, antifungals, and interferon (IFN)- γ have improved

¹Department of Hepatobiliary and Pancreatic Surgery, Gunma University Graduate School of Medicine, Gunma University, 3-39-33, Showa-Machi, Maebashi, Gunma 371-8511, Japan outcomes, bone marrow transplantation (BMT) is the only curative treatment identified thus far. It is important to control infections prior to performing BMT.

Although hepatic abscess is a common manifestation of this disease, its optimal management has not been clearly defined in published reports. Additionally, general guidelines for treating pyogenic hepatic abscesses do not necessarily apply in patients with CGD. Surgery can reportedly be effective; however, careful consideration of surgical treatment is necessary because of its invasiveness and high rate of complications [2, 3]. Here, we present a case of successful hepatectomy for hepatic abscess in a patient with CGD.

Case presentation

This adolescent patient had been diagnosed as having CGD with repeated pneumonia at 10 years of age and



© The Author(s). 2017 **Open Access** This article is distributed under the terms of the Creative Commons Attribution 4.0 International License (http://creativecommons.org/licenses/by/4.0/), which permits unrestricted use, distribution, and reproduction in any medium, provided you give appropriate credit to the original author(s) and the source, provide a link to the Creative Commons license, and indicate if changes were made.

^{*} Correspondence: karaki@gunma-u.ac.jp

Full list of author information is available at the end of the article

been followed up by the pediatrics department of our hospital. He was receiving prophylactic trimethoprim-sulfamethoxazole and minomycin and had received IFN-y. At age 15 years old, he presented to the pediatrics department with fever. On physical examination, the abdomen was soft and flat with epigastric tenderness and there were old and new patches of impetigo on the trunk and limbs. Blood tests showed white blood cell count $9.0 \times 10^9/L$ (normal range, 3.0×10^9 to $9.0 \times 10^9/L$), C-reactive protein (CRP) 15.52 mg/dL (normal range, 0 to 0.3 mg/dL), procalcitonin (PCT) 0.78 ng/mL (normal range, 0 to 0.3 ng/mL), aspartate aminotransferase 18 U/L (normal range, 5 to 30 U/L), alanine phosphatase 16 U/L (normal range, 10 to 30 U/L), alkaline phosphatase 527 U/L (normal range, 100 to 350 U/L), total bilirubin 1.0 mg/dL (normal range, 0.2 to 1.2 mg/dL), and prothrombin time 56% (normal range, 85 to 125%). Computed tomography (CT) showed a multilocular mass measuring 52 mm × 34 mm in hepatic segment 4a and 5 (S4a + 5) (Fig. 1a). Blood cultures were negative. We considered performing a liver biopsy to identify the pathogenic bacteria. However, because previous studies have shown that cultures of hepatic abscesses in patients with CGD are often negative and percutaneous drains seem to be a focus of secondary liver infection, we did not perform a liver biopsy considering his immunologically deficient state [2, 4]. Meropenem, vancomycin, and voriconazole were administered, but his remittent fever and high concentrations of inflammatory markers (CRP 15.52 mg/dL, PCT 0.78 ng/mL) persisted.

On day 20 after admission, a CT scan showed the mass had enlarged, now measuring 83 mm × 59 mm; accordingly, γ -globulin was administered and amphotericin B substituted for voriconazole. However, his fever and high concentrations of inflammatory markers (CRP 15.52 mg/dL, PCT 0.78 ng/mL) persisted, and on day 28, the mass had not changed on CT imaging

(Fig. 1b). Because the medications had proved ineffective and percutaneous drainage would have been difficult because of the honeycombing in the abscess, surgical treatment for his liver abscess was considered. Preoperative examinations showed an indocyanine green retention rate of 15 min (ICG R15) 3.8%, Child– Pugh grade A, liver damage grade A, and estimated remnant liver volume after hepatectomy 1799 mL (94.0%). Given that sufficient hepatic reserve could be preserved, a decision was made to perform a hepatectomy. Accordingly, on day 30, we performed anatomic resection and cholecystectomy.

Broad, inflammation-related adhesions were found around the liver, which was enlarged, and a solid mass was palpated in S4. The resection line was identified with intraoperative ultrasound guidance and S4a + S5 anatomic resection performed. The resected liver weighed 290 g (Fig. 2a). The abscess was multiloculated and full of light green, malodorous, and viscous pus, culture of which was negative. Histopathological examination showed epithelioid cell granuloma with caseous necrosis, which is consistent with the diagnosis of CGD (Fig. 2b). Postoperatively, meropenem and voriconazole were administered. On postoperative day 4, he started oral ingestion, and on day 5, the percutaneous drain was removed. On day 20, inguinal lymphadenitis was noted and managed by incision and drainage. Subsequently, although mildly increased concentrations of inflammatory markers persisted, they improved with addition of vancomycin. On day 62, a CT scan showed no abscess around the resection stump, and on day 81, he was transferred to undergo bone marrow transplantation.

Discussion

Abnormalities in numbers or function of phagocytes account for 20% of cases of PID. CGD is the most frequent of the phagocytic disorders, its prevalence being 1/220,000. In patients with CGD, the functional activity of NADPH oxidase is significantly diminished or

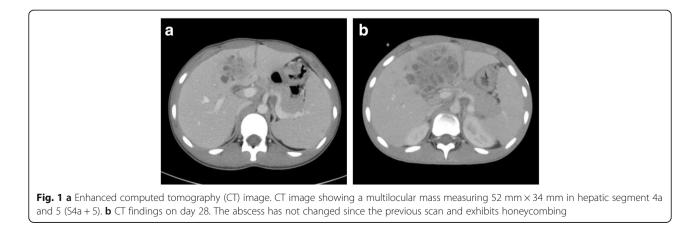

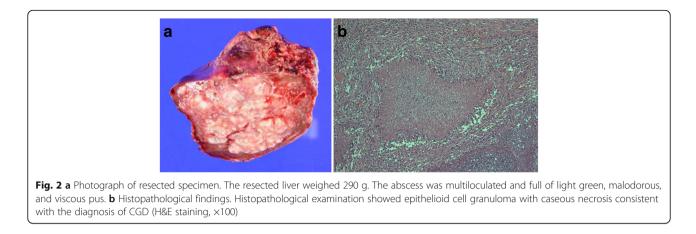

completely absent, resulting in no production of superoxide derivatives. Affected patients have recurrent infections involving the lymph nodes, lungs, soft tissue, and liver, the causative organisms being catalase-positive bacteria and fungi such as *Staphylococcus aureus*, *Klebsiella pneumoniae*, *Escherichia coli*, *Aspergillus* species, and *Candida* species, which cannot be killed because of the absence of reactive oxygen [4].

The other clinical characteristic of CGD is granuloma formation associated with excessive inflammation; these can form in the gastrointestinal tract, lung, and genitourinary organs. Such granulomas are believed to form as a result of persistent activation of intracellular inflammatory signals by reactions to microorganisms, production of inflammatory cytokines because apoptotic calls are not eliminated, and persistence of activated inflammasomes attributable to abnormal autophagy [5–8].

Hepatic abscesses develop in 14–51% of patients with CGD [2, 9]. More than half of them are due to *S. aureus*; *Serratia* spp. and *Nocardia* spp. are also frequently isolated [10]. However, cultures of hepatic abscesses are often negative and blood cultures are rarely positive, resulting in resistance to antimicrobials [2].

There is a high rate of recurrence of hepatic abscesses in patients with CGD [9]. Hepatic dysfunction with portal venopathy and nodular regenerative hyperplasia (NRH) is reportedly strongly associated with liver abscesses and is a major predictor of mortality in patients with CGD [11]. The mechanism is presumed to be noncirrhotic portal hypertension caused by microvascular insults from repeated abscesses [11]. It is possible that hepatic regeneration after surgery causes venopathy and NRH [12].

Although there are a few published case reports and retrospective discussions of treatment of hepatic abscesses in patients with CGD, their management is not well-defined. Corticosteroids or long-term administration of antibiotics are reportedly effective forms of medical treatment [4]. Corticosteroids are considered effective against the granuloma formation that characterizes CGD. In the present case, however, because the presence of active infection was not ruled out, we avoided corticosteroids because they may have masked or favored dissemination of the pathogen. The patient's inflammatory findings improved postoperatively; therefore, corticosteroids were unnecessary.

However, many cases are resistant to these approaches because of the difficulty in detecting pathogenic bacteria and characteristic granuloma formation, as mentioned previously. Consistent with this, in our case, blood cultures and culture of the resected specimen were negative. We believe that the failure in medical treatment was attributable to the hepatic abscess being aseptic.

To our knowledge, this is the first reported case of successful hepatectomy for hepatic abscess in a patient with CGD in Japan. Previous cases of CGD successfully treated by surgery were reported in the English language literature. Some researchers have recommended surgical treatment. Roback et al. in 1971 outlined treatment options gathered from their management of 6 hepatic abscesses in 25 patients with CGD [13]. They recommended partial hepatic lobectomy for peripheral abscesses and full and extensive debridement for central abscesses. Mouy et al. managed 14 hepatic abscesses in 48 patients with CGD over a 16-year period. Nine cases required operation; 2 were managed successfully with percutaneous drainage [14]. Lublin et al. reported the efficacy of surgery and percutaneous drainage in a retrospective study of 61 cases of hepatic abscess in patients with CGD [2]. These authors pointed out that pyogenic abscesses are generally filled with homogenous purulent material, whereas abscesses in patients with CGD are characteristically dense, septated masses with fibrous pseudocapsules containing thick, inspissated fluid. Because abscesses in patients with CGD can rarely be treated by percutaneous drainage, they recommended aggressive surgical management [2]. Chen et al. emphasized that primary hepatic resection is preferable to

percutaneous drainage because it can be curative and is associated with shorter hospitalization [3].

However, the complication rate is higher in standard hepatic surgery because these patients are immunodeficient. The complication rate is reportedly 50–56%, complications including persistent hepatic abscess, wound dehiscence, pancreatitis, and pneumonia [2]. In patients who develop wound dehiscence, steroids are paradoxically effective because the slow wound healing is considered to be related to granuloma formation [2].

Based on the above findings, hepatectomy is considered appropriate for patients in whom medical treatment and percutaneous drainage have failed or are contraindicated, the abscess is surgically resectable, and a hepatic reserve can be ensured. Assessment of hepatic function is particularly important because transplantation may be necessary due to the progression of hepatic fibrosis or repeated bouts of inflammation.

Because peritonitis may occur by spillage of the purulent content during hepatectomy for liver abscesses, it is important to perform en bloc resection without perforation of the abscess. Although dissecting along the pseudocapsule plane effectively minimizes injury to major vessels, the most appropriate method must be determined by the location of the abscess. For deep abscesses, the liver can be split along its intersegmental planes to expose the pseudocapsule for enucleation. Preservation of the hepatic parenchyma is especially important in patients with CGD because of the high frequency of abscess recurrence. This minimizes the loss of hepatic parenchyma and leaves the vascular anatomy intact for future excisions. Additionally, minimal hepatic resection rather than major hepatectomy may be sufficient to control these abscesses while likely minimizing postoperative complications. Furthermore, adequate perioperative management is required.

In the present case, because the abscess was close to the root of Glisson's sheath of S4a and S5, we performed S4a + 5 anatomical hepatic resection instead of limited nonanatomic resection to ensure that complete resection was achieved. Additionally, because it was necessary to resect the liver while exposing Glisson's sheath from the first ramification to the anterior segment, we selected laparotomy instead of laparoscopic surgery in consideration of the complexity of the surgical procedure. We plan to apply a laparoscopic approach for peripheral small lesions in the future. In the present case, the abscess was completely resected by this procedure.

In our case, hepatectomy succeeded in controlling a hepatic abscess in a patient with CGD and enabling him to undergo BMT. It is important to control infection before subjecting patients with CGD to this radical treatment. Surgery should be carefully considered in patients whose abscesses prove resistant to medical treatment.

Conclusions

We herein present a case of successful hepatectomy for a hepatic abscess in a patient with CGD. Surgical treatment for hepatic abscess can be effective when medical treatment has failed.

Abbreviations

BMT: Bone marrow transplantation; CGD: Chronic granulomatous disease; CRP: C-reactive protein; CT: Computed tomography; IFN-γ: γ-interferon; NADPH: Nicotinamide adenine dinucleotide phosphate; NRH: Nodular regenerative hyperplasia; PCT: Procalcitonin; PID: Primary immunodeficiency

Acknowledgements

None.

Funding

No grant support or funding from public institutions or private enterprises was received for this case report.

Authors' contributions

RM reported the case and wrote the manuscript. NK, SO, YN, TI, and HA were involved in treating the patient. MS, KA, HK, and KS participated in revising the manuscript critically. All authors declare that they contributed to this article and that they have read and approved the final manuscript.

Competing interests

The authors declare that they have no competing interests.

Consent for publication

Written informed consent was obtained from the patient and his parents for the publication of this case report and the accompanying images.

Publisher's Note

Springer Nature remains neutral with regard to jurisdictional claims in published maps and institutional affiliations.

Author details

¹Department of Hepatobiliary and Pancreatic Surgery, Gunma University Graduate School of Medicine, Gunma University, 3-39-33, Showa-Machi, Maebashi, Gunma 371-8511, Japan. ²Division of Pediatric Surgery, Integrative Center of Surgery, Gunma University Hospital, Gunma, Japan. ³Department of Pediatrics, Gunma University Graduate School of Medicine, Gunma University, Gunma, Japan. ⁴Department of General Surgical Science, Gunma University Graduate School of Medicine, Gunma University, Gunma, Japan.

Received: 2 February 2017 Accepted: 21 April 2017 Published online: 26 April 2017

References

- Marciano BE, Spalding C, Fitzgerald A, Mann D, Brown T, Osgood S, et al. Common severe infections in chronic granulomatous disease. Clin Infect Dis. 2015;60(8):1176–83.
- Lublin M, Bartlett DL, Danforth DN, Kauffman H, Gallin JI, Malech HL, et al. Hepatic abscess in patients with chronic granulomatous disease. Ann Surg. 2002;235(3):383–91.
- Chen LE, Minkes RK, Shackelford PG, Strasberg SM, Kuo EY, Langer JC. Cut it out: managing hepatic abscesses in patients with chronic granulomatous disease. J Pediatr Surg. 2003;38(5):709–13.
- Shin KS, Lee MS. Concomitant use of corticosteroid and antimicrobials for liver abscesses in patients with chronic granulomatous disease. Korean J Pediatr. 2016;59(4):196–201.
- Segal BH, Han W, Bushey JJ, Joo M, Bhatti Z, Feminella J, et al. NADPH oxidase limits innate immune responses in the lungs in mice. PLoS One. 2010;5(3):e9631.
- Meissner F, Seger RA, Moshous D, Fischer A, Reichenbach J, Zychlinsky A. Inflammasome activation in NADPH oxidase defective mononuclear phagocytes from patients with chronic granulomatous disease. Blood. 2010; 116(9):1570–3.

- Frasch SC, Berry KZ, Fernandez-Boyanapalli R, Jin HS, Leslie C, Henson PM, et al. NADPH oxidase-dependent generation of lysophosphatidylserine enhances clearance of activated and dying neutrophils via G2A. J Biol Chem. 2008;283(48):33736–49.
- de Luca A, Smeekens SP, Casagrande A, Iannitti R, Conway KL, Gresnigt MS, et al. IL-1 receptor blockade restores autophagy and reduces inflammation in chronic granulomatous disease in mice and in humans. Proc Natl Acad Sci U S A. 2014;111(9):3526–31.
- Garcia-Eulate R, Hussain N, Heller T, Kleiner D, Malech H, Holland S, et al. CT and MRI of hepatic abscess in patients with chronic granulomatous disease. AJR Am J Roentgenol. 2006;187(2):482–90.
- Winkelstein JA, Marino MC, Johnston RB, Boyle J, Curnutte J, Gallin JI, et al. Chronic granulomatous disease. Report on a national registry of 368 patients. Medicine (Baltimore). 2000;79(3):155–69.
- Feld JJ, Hussain N, Wright EC, Kleiner DE, Hoofnagle JH, Ahlawat S, et al. Hepatic involvement and portal hypertension predict mortality in chronic granulomatous disease. Gastroenterology. 2008;134(7):1917–26.
- Leiding JW, Freeman AF, Marciano BE, Änderson VL, Uzel G, Malech HL, et al. Corticosteroid therapy for liver abscess in chronic granulomatous disease. Clin Infect Dis. 2012;54(5):694–700.
- Roback SA, Weintraub WH, Good RA, Lindsay WG, Quie PG, Park B, et al. Chronic granulomatous disease of childhood: surgical considerations. J Pediatr Surg. 1971;6(5):601–11.
- Mouy R, Fischer A, Vilmer E, Seger R, Griscelli C. Incidence, severity, and prevention of infections in chronic granulomatous disease. J Pediatr. 1989; 114(4 Pt 1):555–60.

Submit your manuscript to a SpringerOpen[™] journal and benefit from:

- Convenient online submission
- Rigorous peer review
- Immediate publication on acceptance
- Open access: articles freely available online
- ► High visibility within the field
- ► Retaining the copyright to your article

Submit your next manuscript at > springeropen.com