

Cutaneous tuberculosis, different clinical spectrum of the same disease: the importance of pre-test probability

Carla Rosero,^{1,2*} Lucy Baldeón,^{3,4*} Valeria Alulema,³ Adriana Rueda,³ Lorena Vaca,² Daniela Galarza,² Cesar Prócel⁵

¹Dermatology Postgraduate, Faculty of Medical Sciences, Central University of Ecuador, Quito; ²Department of Dermatology, Calderón General Hospital, Quito; ³Biomedicine Research Institute, Central University of Ecuador, Quito; ⁴Faculty of Medical Sciences, Central University of Ecuador, Quito; ⁵Internal Medicine Department, Metropolitan Hospital, Quito, Ecuador

*These authors share first authorship

Abstract

This report presents three cases of cutaneous tuberculosis that were identified at the Calderon Hospital in Quito, Ecuador. The first case involved a 44-year-old man who had tuberculosis verrucosa cutis, characterized by circinate erythematous areas, ulcerated nodules, and verruciform plaques extending from the right lower limb to the hip. In the second case a 50-year-old woman with a 1-year history of pruritic dermatosis in the left ciliary area was diagnosed with lupus vulgaris. In the third case, a 23-year-old man with erythema-

Correspondence: Valeria Elizabeth Alulema Noroña, Biomedicine Research Institute, Central University of Ecuador, Calderon General Hospital, Av. Giovanni Calles and Derby, CEGEMED Building, ground floor, Quito, Pichincha, 170201, Ecuador. Tel.: +593.982798197.

E-mail: vealulema@uce.edu.ec

Key words: cutaneous tuberculosis; tuberculosis verrucosa cutis; lupus vulgaris, scrofuloderma, diagnostic methods.

Acknowledgments: this work was supported by the Calderón Hospital and the Biomedicine.

Contributions: CR, LV, DG, evaluation and diagnosis of patient; LB, VA, AR, draft of the manuscript, CP, review and correction of the article. All the authors read and approved the final version to be published.

Conflict of interest: the authors declare no potential conflict of interest.

Availability of data and materials: data and materials are available for the authors.

Consent for publication: written informed consent was obtained from the patients.

Received: 12 June 2023. Accepted: 16 July 2023.

This work is licensed under a Creative Commons Attribution-NonCommercial 4.0 International License (CC BY-NC 4.0).

©Copyright: the Author(s), 2024 Licensee PAGEPress, Italy Dermatology Reports 2024; 16:9770 doi:10.4081/dr.2024.9770

Publisher's note: all claims expressed in this article are solely those of the authors and do not necessarily represent those of their affiliated organizations, or those of the publisher, the editors and the reviewers. Any product that may be evaluated in this article or claim that may be made by its manufacturer is not guaranteed or endorsed by the publisher. tous nodules draining caseous material at the neck, thorax, and axillary region was diagnosed with scrofuloderma. It was discovered that nearly every laboratory test that was accessible had drawbacks as a diagnostic technique. Correlating clinical and epidemiological features with the pretest probability is crucial for optimizing indicators and confirming or ruling out the diagnosis in immunocompromised and high-risk individuals with atypical lesions.

Introduction

Tuberculosis (TB) is a public health problem because of its widespread prevalence, severe morbidity, and high mortality. In 2020, TB was diagnosed in 9.9 million persons worldwide.¹

Cutaneous TB (CTB) is a rare form of extrapulmonary TB that accounts for 1-1.5% of cases, the majority described in immunocompromised and high-risk populations living in developing countries.^{2,3} Mycobacterium Tuberculosis (MTB), Mycobacterium Bovis (M. bovis), and occasionally bacille Calmette-Guerin (BCG) vaccine (an attenuated strain of *M. bovis*) are the etiological agents.^{2,3} CTB can resemble several inflammatory and neoplastic disorders and due to its high clinical polymorphism and non-specific primary skin lesions, it is difficult to diagnose.4,5 Several diagnostic techniques have been used to directly or indirectly detect MTB. In the majority of developing nations, conventional solid-phase culture (Lowenstein-Jensen) remains the gold standard to diagnose TB; nevertheless, its usage in CTB is restricted due to the pathogens' lengthy development period.⁴ To address this limitation, new and more straightforward techniques, such as the automated liquid colorimetric culture (TK medium), can be used to accelerate the diagnosis.⁶ Another direct diagnosis technique is pathogen identification via microscopy based on Ziehl-Neelsen and auramine-rhodamine staining.⁷ The indirect methods, such as the tuberculin skin test (TST), and interferon-g (IFN-g) release assays (IGRAs) challenge the immune system to determine if lymphoid T cells have been exposed to MTB. TST includes antigens that are present in MTB as well as M. bovis-BCG and other mycobacteria. As a result, this test has low specificity compared to the immunodiagnostic tests (IGRAs), which demonstrated to be capable of identifying MTB with high specificity.8 Histopathology exhibits non-specific features of inflammation, characterized by granulomas, which are collections of histiocytes with multinuclear giant cells and other inflammatory cells like macrophages, lymphocytes, and plasma cells.9

Finally, genetic diagnostic techniques such as polymerase chain reaction (PCR), restriction fragment length polymorphism (RFLP) and mycobacterial interspersed repetitive unit variable number tandem repeats (MIRU-VNTR) have emerged as important tools to diagnose infections, demonstrating enough discriminatory power to detect efficiently specific pathogens in tissues, secretions or fluids.^{2,4,5} The lack of a rapid, sensitive, and accurate diagnostic test to demonstrate the etiologic agent in skin, which is aggravated in developing countries for different reasons beyond the technical ones, demands the integration of clinical and epidemiological likelihood (pre-test) for on-time treatment decisions using the best institutional guidelines and accessible multidrug approaches.¹⁰

Case Report #1

A 44-year-old male farmer presented at our outpatient department with a two-year history of ulcerated nodules and circinate erythematous areas, giving a verruciform appearance in the right lower limb. Over a year, the vertucous plaque gradually progressed and coalesced into a big lesion, which expanded to the hip (Figure 1A, B). He denied constitutional symptoms including fever or weight loss. There was no history of skin problems or TB among close contacts. The diagnostic tests for MTB including TST, bacilloscopy (BAAR), MTB culture, and PCR of skin were negative. Other tissue investigations including bacterial gram staining and fungal culture were negative. His blood test for venereal disease (VDRL) and the human immunodeficiency virus (HIV) showed negative results. A chest radiograph was performed to rule out the primary pulmonary and active TB, which showed no signs of infection. Histopathology revealed pseudoepitheliomatous hyperplasia, hyperkeratosis with granulomatous process and necrotic areas (Figure 1C). Periodic acid-Schiff staining (PAS) was negative. However, the presence of acid-fast bacilli (AFB) could be detected by Zielh-Neelsen test in the skin (Figure 1D). Epidemiology, clinical characteristics of the lesions, and histopathology supported the presumptive diagnosis of tuberculosis verrucosa cutis (TVC) that was treated according to the



standard recommendations of the World Health Organization (WHO).^{10,11} After a month of treatment, a favorable evolution was observed (Figure 1E).

Case Report #2

A 50-year-old female health worker presented a one-year history of pruritic dermatosis in the left ciliary region. On physical examination, an infiltrated erythematous plaque with irregular edges with desquamation and central atrophy in the ciliary arch was observed (Figure 2A). Diascopy revealed the appearance of apple jelly (Figure 2B). She denied constitutional symptoms including fever or weight loss. The patient had antecedents of hypertension but neither skin diseases nor close contact with TB. All diagnosis tests for MTB including PAS stain, AFB stain, TST, TB culture, PCR, and chest radiograph were negative. Histopathology revealed diffuse dermal lymphocytic infiltrate, granulomas with multinucleated giant cells sparing the hair follicles, and negative Zielh-Neelsen (Figure 2C, D). The strong clinical suspicion (pre-test probability) supported the presumptive diagnosis of lupus vulgaris (LV) and was treated according to the standard WHO recommendations.10,11 At the end of the treatment, a favorable evolution was observed (Figure 2E).

Case Report #3

A 23-year-old man with a two-year history of erythematous nodules at the right neck, chest, and axilla, presented at the emergency room in poor general condition. He had antecedents of alcoholism and drug addiction, significant weight loss, diarrheal stools, and melenas. The nodules worsened in

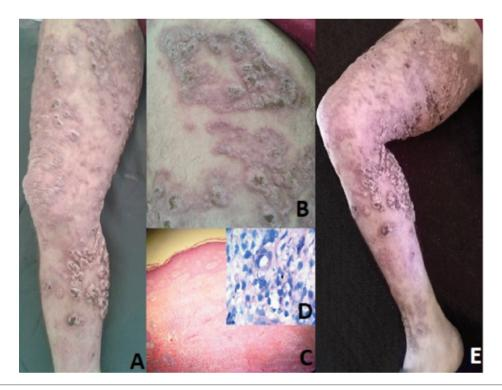

Figure 1. A) Verruciform dermatosis on the right lower limb; B) approach granulomatous appearance, verruciform; C) hematoxylin/eosin at $10 \times$ shows a granulomatous process; D) Zielh Neelsen stain positive for acid-fast bacilli (arrow); E) verrucous tuberculosis decreased size and lesion hyperkeratosis after 1 month of treatment.





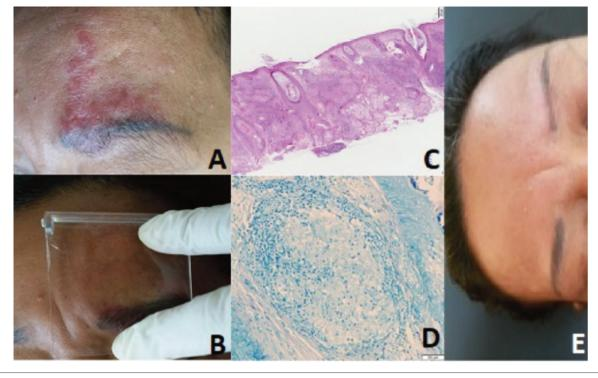

Figure 2. A) Erythematous plaque with irregular borders, desquamation on the ciliary arch; B) diascopy positive; C) dermis, numerous granulomas with epithelioid cells surrounded by abundant lymphocytic infiltrate and Langhans-type multinucleated giant cells. No necrosis is evident; D) Zielh-Neelsen negative; E) lesion resolution 6 months post-treatment.

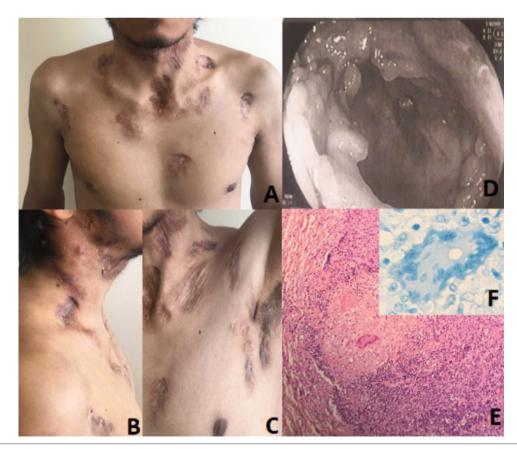

Figure 3. A) Fibrotic scars and erythematous nodules that drain caseous material from the neck and anterior chest; B) neck scars; C) lesions in the left axillary hollow; D) nodules in colon and cecum in colonoscopy; E) granulomas with Langhans-type giant cells, surrounded by a crown of lymphocytes with foci of necrosis; F) Zielh-Neelsen negative.

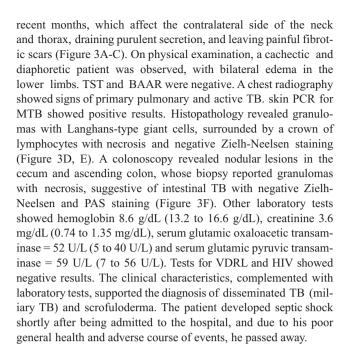

Discussion

MTB-related skin lesions are challenging to distinguish from other dermatological disorders. The primary non-specific skin lesions may appear in the form of papules, vesicles, ulcers or



plaques which frequently resemble other skin conditions such as granulomatous syphilis, leishmaniasis, discoid lupus erythematosus, psoriasis, Wegener's granulomatosis, tuberculoid leprosy, sarcoidosis, actinomycosis, mycetoma and other skin infections, making the diagnosis difficult.^{2,3}

CTB is prevalent in young adults and has a wide range of classifications as a result of the significant clinical polymorphism.⁴ Depending on the route of infection and the pathogen burden on the skin, CTB is classified as exogenous and endogenous or multibacillary and paucibacillary (Table 1).3 The most frequent manifestation of CTB, occurring in 59% of cases, is lupus vulgaris, followed by scrofuloderma.5 We first described a case of TVC, the most common paucibacillary variant in healthcare professionals and farmers (sensitized immunocompetent individuals) due to exogenous inoculation.¹² As differential diagnosis, leishmaniasis, keratoacanthoma centrifugam, verruca vulgaris, hypertrophic lichen planus, and sporotrichosis were considered.13 The histology of skin lesions showed typical granulomas with necrotic areas and positive Ziehl- Neelsen staining demonstrating the presence of AFB in the biological material. We were able to highly suspect (pre-test likelihood) CTB thanks to the microscopic identification of the bacillus in the skin and the clinical presentation. As a result, we started the therapy according to the WHO recommendation, which worked satisfactorily. In the second patient, the combination of clinical signs, dermoscopic examination (classic "apple-jelly" appearance), and the evidence of high prevalence of lupus vulgaris (59%) made us suspect of CTB disease.13 The positive clinical response to antituberculosis medication further confirmed the diagnosis in this case. Therapeutic trials with antituberculosis therapy are justified if clinical suspicion is strong.14

 Table 1. Clinical classification of cutaneous tuberculosis according to infection mechanism and pathogen load.

Clinical presentation			
Tuberculosis verrucosa cutis Tuberculosis chancre Lupus vulgaris			
Lupus vulgaris			
Acute miliary tuberculosis			
Tuberculous gumma Lupus vulgaris			
Scrofuloderma Orificial tuberculosis			
Clinical presentation			
Tuberculosis verrucosa cutis Lupus vulgaris Tuberculoid (Papulonecrotic tuberculid, Lichen scrofulosorum, Erythema induratum of Bazin)			
Tuberculous chancre Scrofuloderma Orificial tuberculosis Acute miliary tuberculosis Tuberculous gumma			

Table 2. Schematic information on the diagnosis test used for cutaneous tuberculosis.

	Age gender	RX	BAAR	TST	Zielh-Neelsen	PCR	Histology	Diagnosis
Case 1	44/M	-	-	-	+	N/A	Pseudoepitheliomatous hyperplasia, hyperkeratosis with granulomas, necrosis areas. Presence of tubercle bacilli.	Tuberculosis verrucosa cutis
Case 2	50/F	-	-	-	-	N/A	Diffuse dermal lymphocytic infiltrate, granulomas with multinucleated giant cells.	Lupus vulgaris
Case 3	23/M	+	-	-	-	+	Granulomas with Langhans-type giant cells, surrounded by lymphocytes crown and foci necrosis	Scrofuloderma

RX, radiography; BAAR, bacilloscopy; TST, tuberculin skin test; PCR, polymerase chain reaction; N/A, not available. + positive; - negative.



Due to the limitation of diagnostic tests for MTB, the WHO has recently updated the guidelines for the management of smearnegative and extrapulmonary TB. Hence, expanded clinical case definitions are used to circumvent the use of laboratory-based tests encouraging to use clinical case definitions.¹¹ LV is a paucibacillary form that may arise as a result of direct inoculation or hematogenous spread from a primary infection in sensitive individuals, being the head and neck the common sites of lesions.³

The third case describes a multibacillary form of CTB known as scrofuloderma, the most prevalent form of extrapulmonary TB in children and HIV-positive patients.15 This case presents an immunosuppressed patient due to alcoholism and drug abuse, HIV negative with high constitutional and nutritional impact, and multiple organ TB involvement (pulmonary, ganglion, and intestine). The diagnosis tests showed granulomas in histopathology and direct evidence of TB bacilli in tissue (positive PCR) (Table 2). The high pre-test probability combined with the 100% sensitivity and specificity of the PCR in this multibacillary form makes it possible to diagnose the disease with confidence (99% post-test probability).16 Tertiary syphilis, paracoccidioidomycosis, actinomycosis, hidradenitis suppurativa and lymphogranuloma venereum were all taken into consideration as differential diagnoses.¹⁷ As seen by the three cases presented in this report, practically all established laboratory tests revealed CTB diagnosis limitations. Depending on the setting, conventional microscopy's sensitivity for the direct detection of MTB ranges from 20 to 80%: however, it is described that fluorescence-based technique can increase the detection of paucibacillary infection.¹⁸ Conventional solid-phase cultures often appear positive after 21 days, while more recent, less complex automated liquid colorimetric culture techniques have the potential to diagnose illnesses in as little as 7 days.18 To maximize the culture diagnosis, the Center for Disease Control advice combining liquid and solid-phase cultures. The new serologic and genotyping methods could open new diagnostic possibilities to detect this ambiguous disease with high sensitivity and specificity, which associated with the pre-test probabilities, will determine its diagnosis or exclusion. As an example, IFN-g release assays (QuantiFERON-TB Gold and T-SPOT) have high sensitivity and specificity (from 89% to 100%) and have the advantage of determining whether a patient has latent or active infection since only T cells stimulated with ESAT-6 and/or CFP-10 release IFN-g which is specific for active MTB.5,19 In paucibacillary TB cases, nucleic acid amplification assays (PCR) are less sensitive (from 55% to 73%) and unable to distinguish living from dead mycobacteria.20 Additionally, other genotyping methods like RFLP and MIRU-VNTR demonstrated to have sufficient discriminatory power to in tracing transmission and determine the phylogenetic of MTB.² Nevertheless, the use of new diagnostic methods is still restricted especially in developing countries due to the high running costs, the requirement for large amounts of genetic material, and the necessity of well-equipped laboratory facilities.2

Conclusions

A thorough history and meticulous physical examination in immunocompromised and high-risk patients with atypical lesions is required to diagnose cutaneous TB. Pre-test probability and new lab technology may help to address the existing inaccuracy of tests to identify CTB in underdeveloped countries, which usually results in delayed treatment.

References

- World Health Organization. Global Tuberculosis Report 2021. 2021:7. Available from: https://www.who.int/publications/ i/item/9789240037021
- Khadka P, Koirala S, Thapaliya J. Cutaneous tuberculosis: clinicopathologic arrays and diagnostic challenges. Dermatol Res Pract 2018;2018.
- Vignesh N, Sangaiah S, Kumar AN, Salam A. Cutaneous tuberculosis- one diagnosis, a plethora of differentials. J Clin Diagnostic Res 2022;16:1-5.
- 4. Afsar I, Afsar FS. Evaluation of laboratory diagnosis for cutaneous tuberculosis. Indian J Pathol Microbiol 2016;59:274-8.
- 5. Pebriany D, Anwar AI, Djamaludin W, et al. Successful diagnosis and management of tuberculosis verrucosa cutis using antituberculosis therapy trial approach. Pan Afr Med J 2020;37:1-8.
- Kocagoz T, O'Brien R, Perkins M, Baylan O. A new colorimetric culture system for the diagnosis of tuberculosis [3] (multiple letters). Int J Tuberc Lung Dis 2004;8.
- de Brito AC, de Oliveira CMM, Unger DAA, de Bittencourt MJS. Cutaneous tuberculosis: epidemiological, clinical, diagnostic and therapeutic update. An Bras Dermatol 2022; 97:129-44.
- Connell TG, Rangaka MX, Curtis N, Wilkinson RJ. QuantiFERON-TB Gold: State of the art for the diagnosis of tuberculosis infection? Expert Rev Mol Diagn 2006;6.
- Jusuf Fantoni OJ, Ary. ani IA. Histopathological Features of Cutaneous Tuberculoid Granuloma Disorders. Biosci Med J Biomed Transl Res 2021;5:825-36.
- Ministerio de Salud Pública del Ecuador. Prevención, diagnóstico, tratamiento y control de la tuberculosis. Guia de Práctica Clínica. 2018.
- 11. World Health Organization. Improving the diagnosis and treatment of smear-negative pulmonary and extrapulmonary tuberculosis among adults and adolescents. Recommendations for HIVprevalent and resource-constrained settings. 2007. Available from: https://iris.who.int/handle/10665/69463
- Van Zyl L, Du Plessis J, Viljoen J. Cutaneous tuberculosis overview and current treatment 238 regimens. Tuberculosis 2015;95.
- Pai V, Naveen K, Athanikar S, et al. A clinico-histopathological study of lupus vulgaris: a 3 year experience at a tertiary care centre. Indian Dermatol Online J 2014;5.
- Vural S, Unlu E, Karaosmanoglu N, et al. A giant mass on the scalp: an unusual presentation of lupus vulgaris. Int J Dermatol 2019;58.
- Behar SM, Martin CJ, Booty MG, et al. Apoptosis is an innate defense function of macrophages against Mycobacterium tuberculosis. Mucosal Immunol 2011;4.
- Frankel A, Penrose C, Emer J. Cutaneous tuberculosis: a practical case report and review for the dermatologist. J Clin Aesthet Dermatol 2009;2.
- Gunawan H, Achdiat PA, Hindritiani R, et al. Various cutaneous tuberculosis with rare clinical manifestations: A case series. Int J Mycobacteriol 2018;7.
- Behr MA, Warren SA, Salamon H, et al. Transmission of Mycobacterium tuberculosis from patients smear-negative for acid-fast bacilli. Lancet 1999;353.
- Sester M, Sotgiu G, Lange C, et al. Interferon-γ release assays for the diagnosis of active tuberculosis: a systematic review and meta-analysis. Eur Respir J 2011;37.
- Sarmiento OL, Weigle KA, Alexander J, et al. Assessment by meta-analysis of PCR for diagnosis of smear-negative pulmonary tuberculosis. J Clin Microbiol 2003;41.