SPECIAL ARTICLE

Psychiatric neuroimaging research in Brazil: historical overview, current challenges, and future opportunities

Geraldo Busatto Filho, in Pedro G. Rosa, Mauricio H. Serpa, Paula Squarzoni, Fabio L. Duran

Laboratório de Neuroimagem em Psiquiatria (LIM 21), Departamento e Instituto de Psiquiatria, Hospital das Clínicas, Faculdade de Medicina, Universidade de São Paulo, São Paulo, SP, Brazil.

The last four decades have witnessed tremendous growth in research studies applying neuroimaging methods to evaluate pathophysiological and treatment aspects of psychiatric disorders around the world. This article provides a brief history of psychiatric neuroimaging research in Brazil, including quantitative information about the growth of this field in the country over the past 20 years. Also described are the various methodologies used, the wealth of scientific questions investigated, and the strength of international collaborations established. Finally, examples of the many methodological advances that have emerged in the field of *in vivo* neuroimaging are provided, with discussion of the challenges faced by psychiatric research groups in Brazil, a country of limited resources, to continue incorporating such innovations to generate novel scientific data of local and global relevance.

Keywords: Brain imaging; magnetic resonance; PET; SPECT; Brazil

Introduction

In the past few decades, Brazilian psychiatry research has taken a leading role among medical specialties in the country¹ and achieved international recognition.²⁻⁴ Since it was first introduced in the 1990s, psychiatric neuroimaging research has made important contributions to such growth, and is now established as a major field of neuroscientific investigation in psychiatry in Brazil.

Methodological advances relating to *in vivo* neuroimaging continuously emerge, and it is essential to incorporate such innovations to studies investigating questions of relevance to psychiatry. From that perspective, the present article provides a historical overview of psychiatric neuroimaging research in Brazil, followed by a discussion of the challenges and opportunities that lie ahead.

The concept of neuroimaging as a subspecialty in psychiatric research and the establishment of psychiatric neuroimaging research teams

Over the past 40 years, a growing number of studies worldwide have applied neuroimaging methods to evaluate pathophysiological and treatment aspects of psychiatric disorders.^{5,6} First, the field has benefited from its access to mainstream neuroradiological techniques, including structural magnetic resonance imaging (MRI), which is used to evaluate brain volumes and macroscopic lesions,⁷ as well as positron emission tomography (PET) and single-photon emission computed tomography (SPECT), which are used for the assessment of brain metabolism with ¹⁸F-fluorodeoxyglucose (¹⁸F-FDG PET) and regional cerebral blood flow (rCBF SPECT) respectively.^{8,9} Moreover, leading research institutions worldwide have also gained access to increasingly more sophisticated imaging methods for dynamic brain activity mapping during cognitive, emotion-provoking, or motor tasks using functional MRI (fMRI),⁷ and to molecular imaging using PET, SPECT, and magnetic resonance spectroscopy (MRS).^{8,10} Although routine diagnostic applications of neuroradiological methods in clinical psychiatry have not yet emerged (a topic that is outside the scope of this article), brain imaging has become an essential field of psychiatry research.

In addition to the usual methodological planning associated with scientific investigation (i.e., study design, power calculations, definition of criteria for sample recruitment, choice of symptom assessment scales, etc.), neuroimaging research involves 1) choosing suitable equipment and defining strict protocols for data acquisition, quality control, and storage; 2) preprocessing routines using computational methods (for instance, removal of extracerebral tissue from structural MRI datasets and image inhomogeneity correction); 3) image processing steps, such as spatial normalization of datasets to anatomical templates, smoothing, correction for partial volume effects (in the case of PET or SPECT datasets), among others; 4) extraction of quantitative indices from images, such as regional brain volumes (in case of structural MRI), quantification of interregional correlations and anticorrelations (in case of connectivity

How to cite this article: Busatto Filho G, Rosa PG, Serpa MH, Squarzoni P, Duran FL. Psychiatric neuroimaging research in Brazil: historical overview, current challenges, and future opportunities. Braz J Psychiatry. 2021;43:83-101. http://dx.doi.org/10.1590/1516-4446-2019-0757

Correspondence: Geraldo Busatto Filho, Universidade de São Paulo, Faculdade de Medicina, Hospital das Clínicas, Instituto de Psiquiatria, Rua Dr. Ovídio Pires de Campos, 785, Cerqueira César, CEP 05403-903, São Paulo, SP, Brazil. E-mail: geraldo.busatto@hc.fm.usp.br

Submitted Oct 18 2019, accepted Feb 03 2020, Epub Jun 08 2020.

investigations using fMRI), etc.; and finally, 5) applying contemporary, well-validated statistical approaches for data inference at both the individual and group levels.¹¹

Following the steps described above, two main paths have been used by researchers worldwide in their efforts to generate relevant, novel data from neuroimaging investigations in psychiatry, both of which are being applied not only in large academic health centers, but also in specialized research institutes dedicated to the study of brain disorders. In the first of these two models, knowledgeable clinical research groups interested in questions pertaining to a specific area of psychiatry (e.g., mood or anxiety disorders, psychosis, etc.) use their expertise to devise original hypotheses that are best testable with neuroimaging methods. To achieve their goals, such psychiatric research groups typically liaise with teams of imaging experts from the same or other academic environments (neuroradiologists, physicists, and nuclear medicine physicians).^{12,13}

In the second model, psychiatrists, psychologists, and other mental health professionals develop a deeper and broader interest in neuroimaging research, and they themselves establish specialized groups dedicated to brain imaging.¹⁴⁻¹⁶ Most of these psychiatric neuroimaging research groups worldwide have focused on the systematic investigation of a few disorders of interest, while a minority has explored psychiatry more broadly. Close and fruitful collaboration with neuroradiology experts, physicists, radiopharmacists, and other imaging professionals is still crucial in this model to ensure access to imaging equipment and state-of-the-art methods for acquisition of brain data; however, study design, appropriate selection of data acquisition and image processing methods for the specific guestions being asked, and interpretation of research results in light of previous neuroimaging knowledge that cuts across boundaries of different fields of psychiatry are typically reserved for the group of mental health researchers. In Brazil, there have been a few such initiatives to date, which will be described in the next section of this article.

Whichever of these two paths is chosen, the inclusion of computer scientists in the teams is absolutely essential, either as full-time investigators hired to work specifically in the psychiatric neuroimaging lab or as collaborators based in external academic computer science departments. Such professionals master the use of the software suites most commonly used in brain image processing (several of which are available as freeware but relatively complex), implement the information technology infrastructure necessary to run such software, propose innovative image analysis methods, and provide support to psychiatrists and other mental health researchers after they have been trained to use software to process data from their own studies. It should be noted that the wealth of neuroimaging research applications has driven the establishment of entire computer science groups or departments entirely devoted to this field in academic institutions.¹⁷

A concise history of psychiatric neuroimaging research in Brazil and its impact

During the late 1980s and 1990s, a number of Brazilian psychiatrists working abroad led the development of

several quantitative, controlled psychiatric neuroimaging investigations using computed tomography,^{18,19} structural MRI,²⁰ rCBF SPECT,^{21,22} task-related fMRI,²³ and molecular imaging with SPECT.^{24,25}

In regard to controlled studies carried out entirely in Brazil involving samples affected by psychiatric disorders, the first quantitative neuroimaging publications in international peer-reviewed journals date from the early 2000s (Figure 1).²⁶⁻²⁹ These papers reported the findings of studies carried out at the Laboratory of Psychiatric Neuroimaging housed in the Clinics Hospital, University of São Paulo Medical School (HCFMUSP), set up in 1997. Supported by a state funding agency (Fundação de Amparo à Pesquisa do Estado de São Paulo, FAPESP), this laboratory was established by the Institute of Psychiatry at HCFMUSP (IPq-HCFMUSP) in partnership with the nuclear medicine division and the neuroradiology research group at the HCFMUSP Institute of Radiology (InRad-HCFMUSP).³⁰ In 2003, the Laboratory of Psychiatric Neuroimaging was incorporated as one of the 62 official facilities participating in the HCFMUSP network of Laboratories of Medical Investigation (LIM 21), and has since performed its activities following the second model described in the previous section of this article (Figure 2A for number of publications from 2000 to the present date). Table 1 shows how LIM 21 uses MRI, PET, and SPECT technologies to investigate pathophysiological and treatment aspects of several psychiatric conditions. Such broadness stemmed from a vision that, given the large size of the University of São Paulo (USP), a lab dedicated to a subspecialty of key relevance to psychiatry should not be limited to support research performed by the laboratory's leaders, but rather should serve as a platform for collaborations with other research groups. Additionally, it should be noted that other leaders at IPq-HCFMUSP have coordinated neuroimaging research initiatives independently from LIM 21 in areas of MRS applied to mood disorders and psychosis,³¹⁻³⁴ morphometric MRI in mood disorders, obsessive-compulsive disorder, and psychosis,³⁵⁻³⁷ functional imaging studies in obsessivecompulsive disorder,³⁸⁻⁴⁰ and psychiatric manifestations of neurological disorders.⁴¹⁻⁴³

A specialized psychiatric neuroimaging lab was also set up at the Federal University of São Paulo (UNIFESP) in 2004, with support from FAPESP and other funding agencies. Since then, this group has conducted a significant number of SPECT and MRI studies evaluating samples of patients with psychiatric conditions including psycho-sis,^{44,45} mood disorders,⁴⁶ post-traumatic stress disorder (PTSD),^{47,48} personality disorders,⁴⁹ and neuropsychiatric features associated with Parkinson's disease, 50,51 as well as more recently leading large-scale studies of childhood/adolescent brain development (Table 1).52-54 This group is a branch of the Interdisciplinary Laboratory of Clinical Neuroscience (LiNC), a broader neuroscience initiative at UNIFESP devoted to the application of neuroscientific techniques in psychiatric research. This effort has provided impetus to a number of innovative neuroimaging studies at the interface with other neuroscience areas, mainly molecular genetics.55

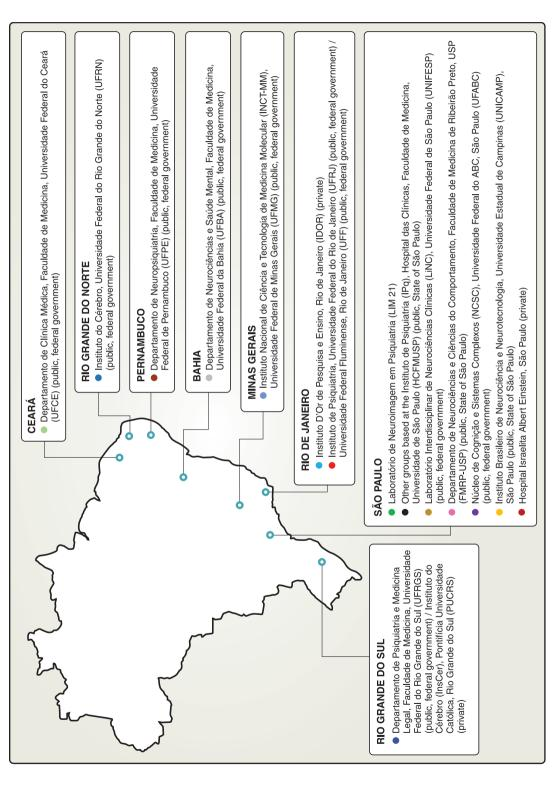

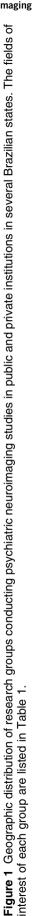

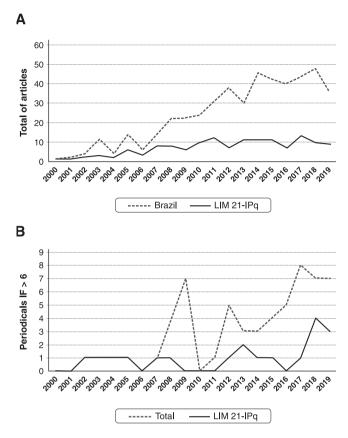

Figure 2 A) Total number of PubMed neuroimaging papers related to psychiatry published from the year 2000 onwards with participation of researchers based in all centers in Brazil (dotted line) and specifically Laboratory of Psychiatric Neuroimaging (LIM 21) at HCFMUSP (solid line), which contributed to 29.5% of the overall articles published to date. Details for the types of publications are provided in Table 2. The methods used to select publications (up until September 2019) are outlined in the online-only supplementary material. Neuroimaging papers published when researchers were working as members of research groups based in other countries were excluded, as were nonneuroimaging papers. B) Yearly number of papers published in the fields of psychiatry or neuroscience in journals with the highest impact factors (IF) (greater than 6, as calculated by Clarivate Analytics) by Brazilian groups (dotted line) and specifically by LIM 21 at the HCFMUSP (solid line). Journals were as follows: American Journal of Psychiatry (n=10); Biological Psychiatry (n=7); British Journal of Psychiatry (n=3); Cerebral Cortex (n=4); JAMA Psychiatry (formerly known as Archives of General Psychiatry) (n=6); Journal of Neurology, Neurosurgery and Psychiatry (n=1); Journal of Neuroscience (n=2); Lancet Psychiatry (n=1); Molecular Psychiatry (n=4); Neuropsychopharmacology (n=10); Neuroscience and Biobehavioural Reviews (n=6); and Schizophrenia Bulletin (n=3).

At the Department of Neuroscience and Behavioral Sciences at USP's Medical School at Ribeirão Preto (FMRP-USP), current leaders in psychiatry were trained in neuroimaging research during their doctoral studies⁵⁶ and as postdoctoral fellows in Brazil⁵⁷ or abroad.^{58,59} With links to the local Center of Imaging Sciences and Medical Physics at FMRP-USP, this multidisciplinary team has since conducted neuroimaging investigations,

with leadership in the following topics: frequency and clinical correlates of neurodevelopmental markers in neuropsychiatric disorders⁶⁰; MRI studies in anxiety disorders⁶¹⁻⁶³ and postpartum depression^{64,65}; neuropsychiatric features associated with neurological disorders^{66,67}; and pharmacological studies evaluating brain functional and structural imaging correlates of the use of cannabinoids⁶⁸ and a number of other drugs (Table 1).^{69,70}

Still in São Paulo, computer scientists and research associates founded the Center for Cognition and Complex Systems (NCSC) at the ABC Federal University (UFABC) in 2009. This prolific computer science group focuses almost entirely on innovative image processing and statistical methods applied to the analysis of neuroimaging data across several fields of interest to psychiatry (Table 1), working in collaboration with clinical psychiatrists from other Brazilian centers.⁷¹⁻⁷⁴

Outside São Paulo, scientists based at the Federal University of Minas Gerais (UFMG) Department of Mental Health led the establishment of a PET imaging lab – the main facility at the National Institute of Molecular Medicine funded by the National Research and Technology Council (Conselho Nacional de Desenvolvimento Científico e Tecnológico, CNPq) in the context of the Brazilian National Institutes of Science and Health (Institutos Nacionais de Ciência e Tecnologia) in 2008. This team has since conducted a number of ¹⁸F-FDG PET studies,^{75,76} as well as structural MRI investigations of bipolar disorders in collaboration with LIM 21 in São Paulo (Table 1).^{77,78}

In the state of Rio Grande do Sul, knowledgeable clinical and basic science research groups based at the Federal University of Rio Grande do Sul (UFRGS) and the Pontifical Catholic University (PUC) have adopted the first model outlined in the previous section of this article, testing original hypotheses in a number of psychiatric neuroimaging studies carried out in collaboration with teams of imaging experts either from the local Clinics Hospital of Porto Alegre (HCPA), the PUC-based Brain Institute (InsCer), or São Paulo-based centers. These groups have contributed to the development of the field of psychiatric neuroimaging in Brazil by leading studies on attention-deficit/hyperactivity disorder (ADHD),⁷⁹⁻⁸¹ child and adolescent development,^{82,83} psychosis,⁸⁴ mood and anxiety disorders,⁸⁵⁻⁸⁷ and autism (Table 1).⁸⁸

The same collaborative model has been applied by research groups based at other universities in Brazil. In the state of Rio de Janeiro, notably, psychiatrists based at the Federal University of Rio de Janeiro (UFRJ) have been involved in a number of original MRI studies on psychiatric disorders including PTSD,⁸⁹ obsessive-compulsive disorder,⁹⁰⁻⁹² and ADHD,⁹³ often in collaboration with radiologists and basic neuroscientists from the privately funded D'Or Institute of Research and Education (IDOR). The IDOR group pioneered the use of task-related fMRI in studies performed entirely in Brazil in the early 2000s.^{94,95} They have since led a series of sophisticated studies in healthy subjects evaluating aspects of emotional processing and social behavior,^{96,97} as well as MRI studies on samples of subjects with major

Morp interest Mort in youth in adults and old age		White matter	, le e F		L			N A - I I	A doloonlou	
and old age			I ask-	Hesting-	, , ,			INIOIECUIAL	Molecular	
		hyperintensity/other brain DTI lesions	in related fMRI	state fMRI	FDG PET	rCBF SPECT	MRS	imaging – PET*	imaging – SPECT⁺	Pattern classification
			•	•		•	•		:	
	-		•							•••••
	:		:	•			•			•
Autism				•						•
Drug abuse and dependence				•						
Gender identity										
Impulse control and gambling										
disorders										
Mood disorders - youth	-			•						
Mood disorders – adults		•	•	•		•			•	•
Mood disorders – old age	ě	•								
Obsessive-compulsive disorder		:	•	•		•	•			•
Personality disorders	•									•
Post-traumatic stress disorder	_		•						•	
Psychotic disorders		•	•				•			•
Psychiatric symptoms in	•		:	•		•	•		•	
neurological disorders										
Pharmacological studies (cannabinoids,			:			•	•			
antidepressants, BDZ)										
Psychedelics			•	•		•	•			
Brain development in youth			•	•						••••
Brain aging and dementia		•••	:	•	:	:	•	•		•
Emotional processing and				•						
social behavior in healthy										
subjects										
Yoga and meditation			:	•						

··· F-ι-UG = ···F-fluorodeoxyglucose; ΑUHU = attention-deficit/hyperactivity disorder; BUZ = benzodiazepines; U11 = diffusion-tensor imaging; tMHI = functional magnetic resonance imaging; MRI = magnetic resonance imaging; MRS = magnetic resonance spectroscopy; PET = positron emission tomography; rCBF = regional cerebral blood flow; SPECT = single-photon emission computed tomography

* Studies using carbor-11 labeled Pittsburgh compound B (¹¹C-PiB) for the visualization of cortical amyloid plaques. [†] Studies using technetium-99m labeled TRODAT (^{99m}Tc-TRODAT) for the visualization of striatal dopaminergic terminals. • Laboratório de Neuroimagem em Psiquiatria (LIM 21), Instituto de Psiquiatria (IPq), Hospital das Clínicas, Faculdade de Medicina, Universidade de São Paulo (HCFMUSP).

Other research groups based at HCFMUSP, São Paúlo (IPq and others). Laboratório Interdisciplinar de Neurociências Clínicas (LINC), Universidade Federal de São Paulo (UNIFESP)

Departamento de Neurociências e Ciências do Comportamento, Faculdade de Medicina de Ribeirão Preto, ÚSP (FMRP-USP).

Núcleo de Cognição e Sistemas Complexos (NCSC), Universidade Federal do ABC, São Paulo (UFABC)

Departamento de Psiquiatria e Medicina Legal, Universidade Federal do Rio Grande do Sul (UFRGS) / Instituto de Cérebro (InsCer), Pontificia Universidade Católica, Rio Grande do Sul (PUCRS)

Instituto D'Or de Ensino e Pesquisa, Rio de Janeiro (IDOR).

Instituto de Psiquiatria, Universidade Federal do Rio de Janeiro (UFRJ) / Universidade Federal Fluminense, Rio de Janeiro (UFF).

Instituto Nacional de Ciência e Tecnologia de Medicina Molecular (INCT-MM), Universidade Federal de Minas Gerais (UFMG). Departamento de Neurociências e Saúde Mental, Universidade Federal da Bahia (UFBA).

Departamento de Clínica Médica, Universidade Federal do Ceará (UFCE). Instituto do Cérebro, Universidade Federal do Rio Grande do Norte (UFRN).

Departamento de Neuropsiquiatria, Universidade Federal de Pernambuco (ÚFPE). Instituto Brasileiro de Neurociência e Neurotecnologia, Universidade Estadual de Campinas (UNICAMP), São Paulo.

Hospital Israelita Albert Einstein, São Paulo.

87

depression⁹⁸ and personality disorders.^{99,100} Additionally, in Rio de Janeiro, neuroscientists from the Fluminense Federal University (UFF) have conducted studies investigating neuroimaging features associated with emotional processing in healthy humans¹⁰¹⁻¹⁰³ and subjects with psychiatric disorders,¹⁰⁴ often in collaboration with colleagues from the IDOR and UFRJ. In regard to other Brazilian states, a group from the Federal University of Bahia (UFBA) undertook MRI studies of bipolar disorder in collaboration with other centers.¹⁰⁵⁻¹⁰⁷ At the Federal University of Rio Grande do Norte (UFRN) Brain Institute, physicists and neuroscientists have pioneered neuroimaging investigations of humans using the psychedelic drug ayahuasca,^{108,109} and have established collaborations with other groups in Brazil¹¹⁰ and abroad.¹¹¹ Psychiatrists from the Federal University of Ceará (UFCE) have also collaborated in original studies of mood disorders with other groups in Brazil³⁴ and abroad.^{112,113} Finally, groups of psychiatrists based at other public universities in different states in Brazil have regularly published wellcited systematic reviews and meta-analyses on several neuroimaging topics.¹¹⁴⁻¹²⁵

There are two additional Brazilian research centers dedicated primarily to neurophysiology and neurology that deserve to be mentioned here. At the privately funded Albert Einstein Israelite Hospital in São Paulo, a group of neuroradiologists and neuroscientists has conducted a series of MRI investigations evaluating interventions of potential interest to psychiatry using yoga-based and other meditation methods.^{126,127} They have also performed fMRI studies on emotional processing¹²⁸⁻¹³⁰ and liased with psychiatrists from UNIFESP in SPECT investigations.⁵¹ Finally, the State University of Campinas (UNICAMP) in São Paulo houses the Brazilian Institute of Neuroscience and Nanotechnology, funded by FAPESP. With noteworthy scientific output in epilepsy, this group has also performed a few investigations on psychiatric disorders including autism¹³¹ and mood disorders¹³² in association with local groups of psychiatrists, and conducted several MRI studies on mild cognitive impairment (MCI) and Alzheimer's disease (AD).¹³³⁻¹³⁵ Studies of healthy aging, MCI, and AD are relevant in this context because they are at the interface between psychiatry and neurology; neuroimaging investigations in this field have been carried out by groups at HCFMUSP,¹³⁶⁻¹³⁸ FMRP-USP,¹³⁹ and UNIFESP^{140,141} in the state of São Paulo, as well at the UFMG,¹⁴² UFRJ,^{143,144} and the Federal University of Pernambuco (UFPE).¹⁴⁵

A map of Brazil showing the official names and location of each of the institutions cited above is provided in Figure 1.

Table 2 and the graph provided in Figure 2A show the growth of psychiatric neuroimaging studies in recent decades in Brazil, as expressed by the total number of publications from 2000 onwards (n=478). Of these papers, 61.3% directly addressed psychiatric disorders across the life span, with the remaining publications covering brain aging, AD, and MCI (21.1%), emotional processing and social behavior in healthy humans (6.9%), brain effects of drugs in healthy subjects (4.6%), brain development in children and adolescents (4.4%), and studies of yoga and meditation practices (1.7%). Table 2 also indicates the high proportion of original studies and meta-analyses relative to literature reviews. The methods that were used to identify those publications are outlined in the online-only supplementary material.

Most Brazilian research groups mentioned above have regularly collaborated with each other. Additionally, in many of their initiatives, international collaboration has been of critical relevance. As shown in Table 2, to date 50% of psychiatric neuroimaging publications involving Brazilian groups have co-authors from non-Brazilian institutions. Of 478 papers, over 70% were led by researchers based in Brazil (first or senior authors), while the remaining publications were led by scientists from foreign institutions with Brazilian co-authorship. Most international collaborations have been established with researchers from the United Kingdom (UK) and United States, but several other countries are represented, including Germany, Australia, Canada, the Netherlands, Spain, Italy, France, China, Japan, Turkey, Sweden, Denmark, and Switzerland, as well as Argentina and Chile in South America. Additionally. a Brazilian physician with undergraduate and psychiatric training at USP in the 1990s (Jair C. Soares) moved soon thereafter to the United States to become a world leader in psychiatric neuroimaging research. As such, he has opened the doors of his research labs to several Brazilian students over the years.¹⁴⁶⁻¹⁴⁸ Finally, other psychiatrists and computer scientists with doctoral or postdoctoral neuroimaging research training in Brazilian universities now hold academic positions in North America and Europe, providing additional opportunities for continued collaboration with scientists in Brazil.149-151

There is also evidence of a progressive increase in the international impact of psychiatric neuroimaging studies in Brazil. As shown in Figure 2B, the number of

Table 2 Characteristics of psychiatric neuroimaging publications from Brazilian research g	roups from the year 2000 onwards
Characteristic	n (9/)

	11 (/0)
Total number of papers	478 (100.0%)
Review papers vs. original publications and meta-analyses	69/409 (14.4%/85.6%)
Publications in international vs. Brazilian periodicals	428/50 (89.5%/10.5%)
International co-authorship: yes/no	248/230 (51.9%/48.1%)
Leadership by Brazilian scientists* vs. international leaders	346/132 (72.4%/27.6%)

Numbers reflect the total psychiatry-related neuroimaging papers available in PubMed published from 2000 onwards with the participation of researchers based in Brazil (up until September 2019). The methods used to select publications are outlined in the online-only supplementary material.

* Scientists based in Brazil placed as first or senior authors.

neuroimaging papers published in high-impact journals (i.e., impact factor above 6, as calculated by Clarivate Analytics) was higher in the 2010s than in the 2000s. As we discuss in subsequent sections of this article, such an increase is substantially explained by a growing number of local studies using large-sized samples and the recent participation of Brazilian groups in international consortia, in addition to the publication of expert reviews in highly cited periodicals.

The synthesis provided herein indicates that psychiatric neuroimaging research in Brazil has grown steadily over the past few decades, with a sizeable international impact. As a whole, the field has flourished to a relatively greater degree in the state of São Paulo than in other Brazilian states. This is possibly related to the existence of more funding opportunities in São Paulo (via FAPESP) and a relatively greater availability of in vivo imaging equipment for research applications. For instance, in four of the São Paulo-based academic institutions mentioned herein, new 3 Tesla MRI equipment were simultaneously installed in the context of a large-scale program launched by FAPESP in 2004.¹⁵² Additionally, the persistence of experienced São Paulo-based psychiatrists and other mental health professionals may have served to maintain a high level of motivation and nurture a local sense of empowerment to overcome technological challenges.

Recent neuroimaging advances applicable to psychiatric research

Technical neuroimaging developments are unfolding at the present time at a pace that is quicker than ever. This presses research groups to swiftly incorporate such innovations, providing exciting opportunities for novel investigations. Selected key examples of incremental innovation recently incorporated in MRI and PET research studies in Brazil are described below.

New approaches for the extraction of quantitative neuroimage indices

In conventional neuroimaging study designs, statistical tests are applied on mean group data after extracting quantitative information from individual imaging datasets (for instance, volumetric measures using structural MRI data or local brain uptake of radiotracers in PET or SPECT studies). Quantitative data from images are usually extracted with regions of interest of predefined anatomical borders placed on selected brain portions, or using automated voxel-based methods.

One fascinating aspect of brain research is the fastpaced incorporation of computational techniques capable of extracting novel and varied quantitative indices from neuroimaging datasets using traditional, readily applicable data acquisition protocols. One recent example is given by new, automatic processing methods for surfacebased analyses of structural MRI data, which allow for the decomposition of regional brain cortical volumes into its two components, namely, cortical thickness and cortical area. These two cortical surface phenotypes, which are not directly correlated with each other,¹⁵³ are formed over separate time frames and through different mechanisms during brain development¹⁵⁴ and have distinct patterns of genetic heritability.^{155,156} Recent automated MRI processing methods also allow reproducible measurements of the degree of local cortical gyrification (which is directly related to the development of neuronal connectivity at early periods of cortical maturation),¹⁵⁷ regional brain shape and texture,¹⁵⁸ and subfield volumes of brain structures of key relevance to psychiatry, such as the hippocampus.¹⁵⁹ The separate measurement of these MRI-based indices in neuroimaging studies opens exciting opportunities for the generation of data on the type and timing of structural brain abnormality associated with various psychiatric disorders and for the investigation of the correlations between brain imaging indices and genetic and environmental variables, history of treatment exposure, and other disease-related factors.

An increase in the number of neuroimaging investigations using the above-mentioned automated processing methods is expected, given their progressive availability. However, there is also a highly critical need to apply systematic quality control procedures in such MRI studies to detect occasional errors in cortical delineation and volume measurements that require either correction or the exclusion of participants.¹⁶⁰

Innovative methods of data acquisition

PET and SPECT devices are highly adaptable to incorporate image acquisition protocols to quantify the brain distribution of new radiopharmaceuticals of interest to psychiatry.¹⁶¹ In Brazilian facilities providing an on-site cyclotron together with experienced teams of radiopharmacists and physicists, new PET probes have been incorporated for research purposes in recent years, such as Pittsburgh compound B labeled with carbon-11 (¹¹C-PiB) for the mapping of extracellular amyloid plaques formed by amyloid β -peptide (A β) in the cerebral cortex (see Figure 3),¹⁶² and¹⁸F-FDG PET for the evaluation of brain metabolism. The LiNC group at UNIFESP has also pioneered studies using ^{99m}Tc-TRODAT to evaluate the density of striatal dopaminergic terminals with SPECT.⁸⁰

Concerning MRI, several new image acquisition methods of interest to psychiatry have been incorporated in studies led by Brazilian research groups in the past few years, including diffusion tensor imaging (DTI) for investigations of the microstructural integrity of white matter fibers and tracts, with acquisition of diffusion-weighted imaging (DWI) data (which measures the motion of water molecules within minute tissue portions),¹⁶³ and restingstate fMRI methods for the investigation of intra- and internetwork patterns of functional connectivity in the brain at rest.¹⁶⁴ There is continuous innovation in MRI acquisition methods. A very recent example is the acquisition of DWI data using a "multishell" imaging approach, which relies on a high angular resolution diffusion imaging (HARDI) protocol¹⁶⁵ combined with data acquisition with more than one electromagnetic field strength.¹⁶⁶ This allows the use of new mathematical models to generate quantitative indices of gray matter microstructure at the

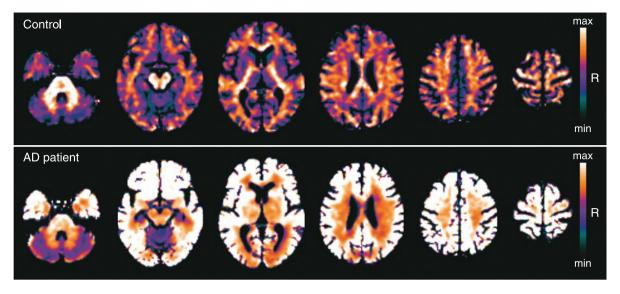

Figure 3 Positron emission tomography (PET) images acquired after intravenous injection of Pittsburgh compound B labeled with carbon-11 (^{11}C -PiB) to map the anomalous deposition of extracellular amyloid plaques formed by amyloid β -peptide (A β) in the cerebral cortex. Top panel: transaxial slices from a usual ^{11}C -PiB PET dataset obtained from a healthy elderly volunteer, with very low tracer uptake in the cortex relative to white matter uptake. Bottom panel: ^{11}C -PiB PET data from a patient suffering from dementia compatible with Alzheimer's disease (AD), with increased tracer uptake in the frontal, temporal, parietal, and cingulate cortices. Both datasets underwent automated processing typically employed in quantitative neuroimaging research studies, including spatial normalization to a standardized anatomical template (using the Statistical Parametric Mapping program) and correction for partial volume effects based on information from volumetric magnetic resonance imaging (MRI) datasets obtained from the same individuals. The original, preprocessed PET images were obtained in collaboration with scientists from the Centro de Medicina Nuclear, Instituto de Radiologia, Hospital de Clínicas, Faculdade de Medicina, Universidade de São Paulo, under the leadership of Dr. Daniele de Paula Faria and Prof. Carlos A. Buchpiguel.

level of axonal and dendritic projections (neurites) in techniques such as neurite orientation dispersion and density imaging (NODDI)¹⁶⁷ (Figure 4). MRI studies using NODDI now provide unique opportunities for the *in vivo* mapping of dendrite pathological changes and other neurite abnormalities that were only previously accessible using *post-mortem* histological techniques.¹⁶⁸

Finally, the applicability of other *in vivo* imaging methods is also growing, most notably functional near infrared spectroscopy (fNIRS). This method, which provides measures of cortical brain activity with superior temporal resolution, high portability and low cost, has been recently used by Brazilian groups in studies of affective processing¹⁷⁰ and other areas of potential interest to psychiatry.¹⁷¹ The fNIRS technique will probably become an important neuroimaging resource in environments with limited research funding opportunities. Additionally, it offers exciting opportunities by making use of reliable wireless devices that are suitable for implementing brain-computer interfaces and bedside investigations.

The need for large samples

In recent years, significant concerns have been raised regarding the validity and reproducibility of biomedical research.¹⁷² Particularly, it has been stressed that studies commonly have small sample sizes and consequently low statistical power, thus reducing the chance of detecting a true effect and reducing the probability that a statistically significant result has an accurate effect size.¹⁷³

Furthermore, replication studies are seldom performed and frequently have sample sizes similar to those of the original investigation, again jeopardizing the ability to determine whether a given finding is actually true or not. There is a frequent association between small-sized samples and inferior quality of study design, selective data analysis, inability to properly treat nuisance factors, and imprecise reporting of outcomes, with all these factors further undermining the validity and reproducibility of results.¹⁷³ Such fierce criticism has led to questions regarding the ethics of conducting studies with small samples,¹⁷³ since unreliable research may waste scarce resources and mostly produce false findings.¹⁷² Fortunately, recent guidelines have been published with the aim of maximizing the validity and reproducibility of the results of biomedical studies, which will hopefully lead to better-quality research.¹⁷³⁻¹⁷⁵

These considerations are also relevant to brain imaging research. It is currently clear whenever possible, psychiatric neuroimaging investigations should include large samples. In Brazil, the first initiative related to this issue consisted of a collaboration between neuroimaging researchers and epidemiologists from the USP and the UK in Europe, who conducted a population-based structural MRI investigation of first-episode psychosis (FEP) patients recruited by active surveillance of mental health services located in the city of São Paulo.^{176,177} In addition to allowing the identification of over 100 FEP patients with little exposure to psychopharmacological treatment in a relatively short period of time, the epidemiological design

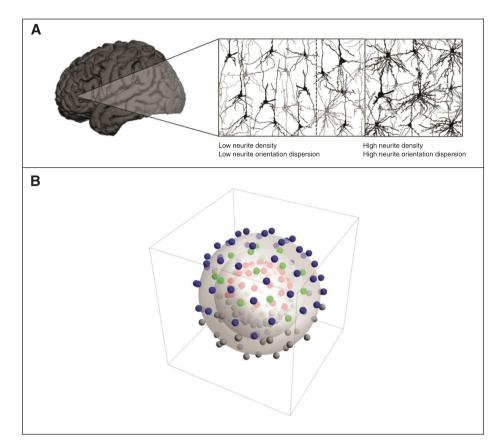

Figure 4 A) Illustrative depiction of neurite density and orientation dispersion (arborization) of dendritic trees within the cerebral cortex. Brain cortical variations in such microstructural gray matter indices, which may be present in patients with psychiatric disorders, can now be assessed using neurite orientation dispersion and density imaging (NODDI).¹⁶⁷ NODDI requires multishell/high angular resolution diffusion imaging (HARDI) acquisitions using magnetic resonance imaging (MRI). Please note that the figure is only meant for illustration and does not represent the actual spatial resolution achieved by NODDI (adapted from Genç et al.,¹⁶⁹ licensed under Creative Commons Attribution 4.0 International License). B) 3D schematic representation of a multishell encoding scheme generated using a gradient tool available at the Multiple Acquisitions for Standardization of Structural Imaging Validation and Evaluation (MASSIVE) website (http://www.massive-data.org/). The gradients (colored dots) are magnetic field pulses that sensitize diffusion in a particular direction; by doing this, MRI scans can obtain information related to the dispersion of water molecules for each voxel. The colored dots show each randomly defined gradient direction. For each shell, there is an operator-selected parameter called the b-factor that defines gradient strength and duration. In this example, each gray circumference represents one of the shells: the inner one has a b-value of 1,000 s/mm² (gradients represented in pink); the outermost one has a b-value of 3,000 s/mm² (dark blue gradients); and, in between, a shell with a b-value of 2,000 s/mm² (green gradients). The grey dots represent the diametrically opposite end of each gradient, i.e., the line (not shown) linking a colored dot to a grey dot is the gradient axis. This representation exemplifies how MRI acquisition protocols can be designed to measure the dispersion and orientation of water molecules to generate quantitative indices of gray matter microstructure at the level of neurites with NODDI.¹⁶⁷

of that study provided an opportunity for recruitment of next-door neighbors who were included in a healthy control group strictly matched for socioeconomic status with the FEP sample.¹⁷⁶ The strategy of recruiting large subject samples for neuroimaging studies has since become frequent in Brazil. In addition, MRI databanks are now available, acquired from large cohorts of schizophrenia patients,^{44,178} children and adolescents,⁵² and elderly subjects from circumscribed urban areas.¹⁷⁹

In addition to large-sized, single-site neuroimaging studies, the strategy of conducting mega-analyses of multisite neuroimaging data has also been explored in Brazil. Such initiatives combine data from multiple studies using uniform image preprocessing and analysis procedures. In the first effort of this kind in Brazil, our research group performed a voxel-based morphometry investigation of gray matter volume deficits in a sample of 161 schizophrenia patients and 151 healthy controls combining structural MRI data from four previous studies carried out at USP.¹⁸⁰ With the greater power afforded by combining data from several studies, we showed that FEP patients display only subtle volumetric deficits relative to controls in a circumscribed fronto-temporalstriatal network, while chronic schizophrenia patients present a much more extensive pattern of regional gray matter volume decrement relative to controls.¹⁸⁰

The combination of samples from several different Brazilian neuroimaging studies has also paved the way for exciting opportunities to take part in international consortia in recent years. The most notable of these

international consortia is Enhancing Neuro Imaging Genetics Through Meta-Analysis (ENIGMA) (http://enigma.ini. usc.edu), which brings together an international research network intended to produce meta- and mega-analyses of neuroimaging and genetic data evaluating dozens of psychiatric disorders and other medical conditions.¹⁸¹ Such a large-scale initiative inevitably leads to the inclusion of subjects with a much higher degree of clinical and demographic heterogeneity than single-site or local multiplesite collaborations. Prospective meta-analyses are carried out by ENIGMA teams in which cohorts, hypotheses, and analyses are selected based on certain criteria before any actual result is known.¹⁸² This flexibility in data analysis is suitable to address data heterogeneity and thus offers advantages over traditional meta-analyses based on previously published results. A series of recent ENIGMA papers including thousands of subjects have shed light on features of brain abnormalities associated with psychiatric disorders - including for instance widespread reductions in cortical thickness and area among (mostly chronic) schizophrenia subjects relative to controls,¹⁸³ thinner cortices in frontal, temporal, and parietal regions with no associated abnormalities in cortical areas of bipolar disorder patients relative to controls,¹⁸⁴ and cortical thickness changes in direct proportion to the use of psychopharmacological agents such as antipsychotics.¹⁸³ Brazilian research groups have recently taken part in ENIGMA studies on schizo-phrenia,¹⁸³ bipolar disorder,^{184,185} major depression,¹⁸⁶ ADHD,¹⁸⁷ obsessive-compulsive disorder,¹⁸⁸ autism,¹⁸⁹ and brain structural variations in normal individuals.¹⁹⁰

One final aspect related to the need for large samples in neuroimaging investigations regards the complex management of databases (not only for images but also for demographic data, clinical details, and neuropsychological characteristics of study subjects). It has become mandatory for neuroimaging research groups to incorporate the use of secure, open-source applications, such as Research Electronic Data Capture (REDCAP).¹⁹¹ to capture and manage clinical data, and XNAT to store and organize imaging data.¹⁹² Such aspects of data management are also critical to allow the necessary integration of imaging datasets with information on peripheral biomarkers acquired from the same subject samples. The adequate integration of neuroimaging and peripheral biomarker datasets is essential to support the testing of hypotheses evaluating the relationship between neuroanatomical and molecular abnormalities in mental disorders.

New statistical approaches

After the development of voxel-based image analysis methods, neuroimaging researchers have struggled with the statistical problems associated with multiple comparisons, given that the unbiased, whole-brain voxel approach involves up to thousands of statistical comparisons conducted on the same imaging databank, even when one single hypothesis is being tested. This problem has become more complex as a result of improvements in imaging equipment that allow acquisition of data with greater spatial resolution and voxels of reduced size

(but increased number), increased use of multimodal neuroimaging protocols (as discussed below), and planning of multiple hypotheses to be tested using the same databanks. Although the problem of multiple statistical testing may be minimized with data smoothing, specialized computer science groups have demonstrated that both traditional brain analysis methods (i.e., voxel-based morphometry)^{193,194} and techniques developed more recently (surface-based analyses) may still yield results with unacceptably high levels of false-positive results.¹⁹⁵ particularly with the use of small smoothing filters on phenotypes, such as cortical area and volume. This problem might be tackled with the use of more stringent statistical thresholds, but this conversely leads to higher and unacceptable false-negative rates (i.e., reduction in statistical power).

More recently, a promising strategy to overcome the multiple testing dilemma involves the use of nonparametric, permutation analysis methods.¹⁹⁵ These approaches, which demand few assumptions about the data,¹⁹⁶ involve in simple terms computer-based randomization of the actual study data over several times and subsequent testing of the probability that a true difference between groups or conditions is statistically greater than the randomized data distribution. This simple but elegant statistical approach accommodates study designs that include nuisance factors and offers an optimal control of false positives¹⁹⁶ without reducing study power, as it allows for the use of regular statistical thresholds with any smoothing filter.¹⁹⁵ Future studies will demonstrate whether earlier research findings in the psychiatric neuroimaging field obtained using conventional statistical testing methods with suboptimal control for false positives will be confirmed by strategies that are better suited to cope with multiple testing problems, such as permutation statistics.

Also aiming to overcome drawbacks of univariate and multiple statistical testing as well as to bring neuroscience findings to the level of individual subjects, other researchers in the field of neuroimaging have employed multivariate statistical models using artificial intelligence (AI) in the last decade.¹⁹⁷ AI could be roughly defined as the attempt to emulate natural human intelligence in computer systems, i.e., inserting higher-order cognitive functions (such as learning, reasoning, and self-correction) into machines. Such methods are of interest to psychiatry given their potential to inform individual diagnostic classification, as well as to predict clinical outcomes and responses to therapeutic interventions. In other words, in addition to being a robust means to help reveal neurobiological aspects of psychiatric disorders, AI methods might in the future be used in the development of clinical tools to aid mental health professionals in decisionmaking (e.g., improving diagnostic accuracy or choosing the right medication) based on reliable biological information. 197, 198

One of the branches of AI, machine learning (ML), has been intensely used in recent neuroimaging studies. ML consists of creating mathematical models sensitive to patterns in natural data that can be generalized. In other words, the main goal/focus of ML is to find patterns in data by training a computational model so that it can accurately predict outcomes when subsequently inputted with previously unseen data. Given a specific dataset, two main steps are involved in model generation: first, parameters are defined by training the model with part of the data; then, the model is tested against another sample from the original dataset.197 The most common ML methodology used in neuroimaging studies is support vector machine (SVM), which consists of a discriminative classifier defined by a hyperplane (multidimensional plane) that can differentiate groups; such a hyperplane is the output of an algorithm that has been presented to a training dataset.¹⁹⁹ In neuroimaging investigations, SVM is used as a classification tool to assign an individual to a specific category (for instance, to differentiate patients with a given psychiatric diagnosis from healthy controls or between patients with good vs. poor prognosis over time). The hyperplane is defined using information from one or multiple imaging modalities to generate a signature that differentiates groups with the greatest possible accuracy.^{198,200} Psychiatric neuroimaging groups in Brazil have been involved in ML studies of brain aging and dementia,^{151,199,201} mood disorders,²⁰⁰ ADHD,¹⁶³ personality disorders,²⁰² obsessive-compulsive disorder,²⁰³ autism,⁷⁴ and schizophrenia-spectrum disorders.^{177,204} In general, the neuroimaging signatures identified in ML studies evaluating psychiatric disorders have not produced clinically meaningful indices of diagnostic accuracy.^{163,177,200} However, some studies do indicate that objective, ML-based information may in the future be used to influence treatment decisions in some mental disorders if current findings are replicated and extended in future studies with large, population-based samples evaluated prospectively.¹⁶³ If used in large patient samples, ML-based analyses also allow the definition of neurobiological signatures that rely on imaging indices in combination with other sources of information, such as

Imaging multimodality as the rule

With the wealth of available imaging protocols and the relatively short times taken to acquire each type of MRIor PET-based information, multimodality is becoming the rule in psychiatric neuroimaging investigations.²⁰⁵ By combining different MRI and PET modalities, neuroimaging research groups now have the opportunity to document interrelationships (or independence) between different types of brain structural, functional, and molecular abnormalities in the same samples of subjects with psychiatric disorders and produce a hierarchical view of the features that most significantly discriminate subjects with a given psychiatric condition from unaffected controls.

peripheral biomarker data and neurocognitive test scores.

For instance, in a study led by our psychiatric neuroimaging group in which we acquired both morphometric MRI and DTI data from the same sample of adult ADHD subjects and healthy controls, the application of the same image processing and statistical inference methods to the two modalities revealed abnormalities in ADHD patients compared with controls mainly affecting white matter microstructure, involving fronto-parieto-temporal circuits.²⁰⁶ More recently, using an expanded sample evaluated with ML-based analysis methods, we confirmed that DTI indices were the features that contributed most prominently to the neuroanatomical signature that best discriminated ADHD patients from controls.¹⁶³

Challenges and opportunities in our low- to middle-income environment

As illustrated along this article, experienced research groups in Brazil must strive to keep up with the hectic pace of technological innovation in the field of neuroimaging. This is crucial to allow our psychiatric neuroimaging research labs to remain in a favorable position to contribute original investigations of potential impact.

Investment in highly innovative equipment for use in research (rather than clinically) is a complex endeavor which has been restricted almost entirely to a few centers in the Southeast and South of Brazil. At HCFMUSP in São Paulo, for instance, there has been recent investment in infrastructure and research staff to put to work an MRI system of ultrahigh magnetic field strength (7 Tesla) awarded by FAPESP as well as two PET systems for preclinical molecular imaging studies, awarded by the federal government-funded Financiadora de Estudos e Projetos (FINEP) and FAPESP.

However, it is reassuring to confirm that MRI and PET systems used predominantly for clinical purposes may be suitable for a number of state-of-the-art research applications in humans, with few adjustments. In recent years, such arrangements have been useful for imaging studies carried out in different Brazilian centers, where psychiatric neuroimaging groups have liaised with radiologists and nuclear medicine physicians who are open to allocating equipment time for research despite intense clinical demand. However, it will be challenging to keep up with the need to upgrade equipment for such research applications. For instance, the use of 3 Tesla MRI equipment is now almost the rule in brain imaging research. Even though brain MRI datasets acquired with 1.5 Tesla continue to be included in mega- and meta-analyses carried out by large consortia,¹⁸³⁻¹⁹⁰ it is progressively more difficult to publish single-site psychiatric neuroimaging studies in highly visible scientific journals with data acquired using equipment of such lower magnetic field strength (which is still the predominant kind of MRI system in most clinical radiology services in Brazil).

Additionally, from now onwards, it will not make sense to devise unimodal neuroimaging studies with modestly sized samples that simply attempt to replicate original findings from studies carried out in other countries. Careful definition of specific research objectives will acquire extreme importance, with the formulation of hypotheses that have never been proposed before or that would only be testable in specific populations that live in low-middle income environments. Even in such "environment-specific" neuroimaging studies, subject samples must be diligently recruited and examined in relatively short timeframes to minimize the risk of equipment and data acquisition protocols being considered of inferior quality by the time the results are submitted for publication. One particularly important strategy is to encourage close collaboration between neuroimaging labs and research groups with profound interest in specific areas of psychiatric care and privileged access to special patient populations. For instance, our psychiatric neuroimaging team was recently contacted by the specialized group dedicated to ADHD in adults also based at IPq-HCFMUSP (Programa de Deficit de Atenção e Hiperatividade no Adulto), which had started the recruitment of a unique cohort of nevertreated, elderly patients with ADHD symptoms but no other cognitive deficits. This collaboration led to the publication of the first neuroimaging study of elderly individuals with ADHD worldwide, in which we used structural MRI to document regional brain volume deficits in these ADHD patients relative to elderly controls, as well as significant correlations between ADHD symptoms and volume variations in cortico-striatal-cerebellar circuits.207

Brazilian neuroimaging research groups should also seize as many opportunities as possible to take part in international multigroup collaborations, as exemplified by the consortia mentioned in the previous section of this article. Our expertise to acquire and store neuroimaging databanks from large-sized samples places Brazilian groups in a privileged position to share unique data from low- and middle-income environments. Moreover, these collaborations may optimize the extraction of meaningful information from our samples, which are frequently submitted to a limited and insufficient number of analyses, thus remaining underused. Additionally, recent experience has shown that our participation in international, prospective meta-analytic investigations is a powerful means of further internationalizing research activities, fostering regular communication and networking with experts from other centers, and supplying high-quality online training for research staff. Specifically, such liaising offers vast opportunities for the assimilation of technology developed abroad, which can then be adapted and improved based on our own local needs. The open-source software ethos that is currently present in the neuroimaging community favors decentralized collaboration among researchers and may help biomedical publications to achieve a higher level of transparency, hopefully through auditability of both data and methods. Additionally, it is relevant to mention that organizers of international neuroimaging consortia are often keen to make way for Brazilian experts to share or take the lead on the testing of new hypotheses using large neuroimaging databanks acquired from subjects recruited in different parts of the world.²⁰⁸ Finally, the field of neuroimaging will rely increasingly more heavily on Albased methods, and recent initiatives to create centers of excellence in Al^{209,210} have the potential to further increase the relevance of neuroimaging research in Brazil.

One final point: we carry out research with populations frequently subjected to socioeconomic adversities

As in several other areas of neuroscience research, contemporary neuroimaging studies have provided compelling evidence that previous or current adversities, such

as low socioeconomic class, low levels of educational attainment, and history of childhood maltreatment, may all reflect on interindividual variations in brain imaging measurements.²¹¹ Investigations carried out in low- and middle-income environments must document individual information on such clinical and demographic variables, and there is a great need for neuroimaging studies evaluating specific populations subjected to adversities. These neuroimaging studies are relevant not only to increase global knowledge about the range of brain impacts derived from such conditions, but also to generate information that may be of local public health relevance.

Only a few structural MRI and fMRI investigations of this kind have been carried out in Brazil to date. One study mapped the effects of violence on anterior cingulate volumes in adults with PTSD,47 while one other documented abnormalities in regional brain activity and functional connectivity patterns in preadolescents exposed to violence in an urban environment.²¹² One additional structural MRI study of adults with bipolar disorder identified significant correlations between history of childhood maltreatment and lower volumes of brain regions that modulate emotional behavior.78 Finally, a recent fMRI investigation of a large-sized population-based sample of children and adolescents reported variations in restingstate functional connectivity as a function of the quality of the family environment, involving brain regions critical to emotional processing.213

Neuroimaging findings have also been reported from a community-based sample of cognitively unimpaired elderly individuals recruited in an economically disadvantaged catchment area of São Paulo. Reductions in both regional brain volumes¹⁷⁹ and glucose metabolism²¹⁴ were found in direct proportion to the degree of cardiovascular risk, which is known to be significantly greater in elderly subjects with disadvantageous socioeconomic backgrounds. Additionally, silent brain infarcts were highly frequent in that sample and significantly associated with lower levels of previous education.²¹⁵ In an additional MRI study on an expanded sample of cognitively healthy elderly individuals, variations in regional brain volumes were detected that depended on the level of previous educational attainment, supporting the notion that education may exert subtle protective effects against agingrelated brain changes, in accordance with the concept of cognitive reserve.216

The above concept of cognitive reserve is also usually invoked to explain interindividual differences in the degree of neuropathologic burden across individuals with amnestic MCI or mild AD who present comparable levels of cognitive impairment. Recent neuroimaging studies with AD and amnestic MCI samples carried out elsewhere have indicated that compensatory effects of cognitive reserve may be best documented when using sophisticated probes for specific AD-related molecular pathology indices (such as the accumulation of cortical amyloid plaques) rather than overall measures of advanced neurodegeneration (such as brain atrophy as detected with MRI).²¹⁷ However, it is interesting to note that all contemporary neuroimaging investigations of cognitive reserve performed in other environments have recruited AD or MCI patients with 6 years of education or above.²¹⁷ This is in contrast with our own experience of carrying out neuroimaging studies with elderly populations in Brazil, as a substantial proportion of our subjects have lower levels of educational attainment.²¹⁵ With our recent validation and implementation of PET imaging with ¹¹C-PiB for *in vivo* imaging of cortical A β plaques,¹⁶² it will be possible to assess groups of AD and MCI individuals with levels of education lower than those of all studies evaluating cognitive reserve in the international literature to date. This should allow us to directly ascertain in vivo whether elderly individuals with very low levels of education develop symptoms of dementia at a degree of cortical Aß load that is lower than those of groups with similar levels of cognitive decline but significantly higher educational attainment and therefore greater levels of cognitive reserve. Investigations of this kind may provide clues to explain how poor educational attainment may influence increased rates of AD and earlier emergence of clinical signs of dementia in low- and middle-income countries.²¹⁸

Concluding remarks

In this article, we aimed to demonstrate how Brazilian neuroimaging research in psychiatry has achieved worldclass excellence. Across various Brazilian academic centers, a number of multidisciplinary neuroimaging research teams have been formed, with the expertise to formulate and test hypotheses of worldwide and local interest in psychiatry. Liaising with radiologists, physicists, radiopharmacists, and computer data analysts, our psychiatric teams have gained access to sophisticated imaging technology, developed the capacity to acquire and analyze quality data from unique, large-sized populations, and established a tradition of collaboration both nationally and internationally with leading institutions. This has allowed our neuroimaging labs to make scientific contributions in several fronts over the past decades. including the reporting of original findings of brain changes in samples of subjects with prevalent psychiatric disorders recruited in our environment before any exposure to treatment^{26,79}; original findings of brain changes associated with subtypes of psychiatric disorders rarely or never previously evaluated in other countries^{28,207}; the use of cross-sectional and longitudinal epidemiological designs to assess specific populations and address relationships with relevant risk factors for mental disorders^{82,176,219}; development of novel intervention studies using imaging markers as outcome measures and predictors of treatment response^{220,221}; production of original findings evaluating brain effects of relevant psychopharmacological agents^{57,108}; the use of fMRI in studies applying innovative tasks of interest to psychiatry⁹⁵⁻⁹⁷; publishing well-cited reviews of neuroimaging issues in top international journals^{222,223}; and participation in worldwide consortia organized to analyze neuroimaging data from samples of unprecedented size.183,184

Additionally, we have developed awareness of the need to work in close collaboration with experts from other fields of neuroscience to devising studies that integrate neuroimaging indices with other biomarkers of interest to psychiatry. Finally, we now also work handin-hand with experts from computer support services in our academic centers to ensure implementation and upgrading of high-performance infrastructure for storing, transferring, and processing hundreds (or even thousands) of individual datasets, as needed to support contemporary research activities of local and interinstitutional neuroimaging consortia.

Working in a resource-limited country facing economic and political turmoil in recent years, Brazilian research groups have been under great strain, even more so in areas that depend on sophisticated technology that demands regular updating. Such a scenario is highly challenging for our neuroimaging research groups, which strive to maintain international relevance and aim to generate quality research data on the unique human populations to which we have access. In the coming years, therefore, it is of critical relevance that government funding agencies maintain their support for the research activities discussed in this paper. Also regarding funding, Brazilian groups should apply for research grants abroad more regularly, as international applications are accepted by institutions such as the National Institutes of Health, in the United States, 224 and private foundations such as the Brain & Behavior Research Foundation.²²⁵ Furthermore, nurturing a culture of private sector funding in Brazil is necessary, following, for instance, the successful example of neuroimaging research sponsored by the IDOR in Rio de Janeiro. Finally, and very importantly, our universities must be able to supply a continued flow of academic career opportunities for young talents working in the field of psychiatric neuroimaging. Under favorable conditions, it may be possible to remain optimistic about our prospects of not only surviving as a relevant psychiatry research subspecialty, but also seizing new opportunities for growth in the future.

Acknowledgements

Imaging data used to generate Figure 3 were acquired with support from FAPESP grant 12/50329-6. We thank Luciana Cristina Santos for continued administrative support to the activities carried out at the Laboratório de Neuroimagem em Psiquiatria (LIM 21, HCFMUSP).

References

- Martelli-Junior H, Martelli DR, Quirino IG, Oliveira MC, Lima LS, de Oliveira EA. CNPq-supported medical researchers: a comparative study of research areas. Rev Assoc Med Bras (1992). 2010;56:478-83.
- 2 Razzouk D, Zorzetto R, Dubugras MT, Gerolin J, Mari Jde J. Leading countries in mental health research in Latin America and the Caribbean. Braz J Psychiatry. 2007;29:118-22.
- 3 Gerolin J, Bressan RA, Pietrobon R, Mari Jde J. Ten-year growth in the scientific production of Brazilian psychiatry: the impact of the new evaluation policies. Braz J Psychiatry. 2010;32:6-10.
- 4 Moreira-Almeida A, E Oliveira FH. A brief panorama of Brazil's contributions to psychiatry. Int Rev Psychiatry. 2017;29:206-7.
- 5 Kotrla KJ, Weinberger DR. Brain imaging in schizophrenia. Annu Rev Med. 1995;46:113-22.
- 6 Silbersweig DA, Rauch SL. Neuroimaging in psychiatry: a quarter century of progress. Harv Rev Psychiatry. 2017;25:195-7.

96 G Busatto Filho et al.

- 7 Pearlson GD, Calhoun V. Structural and functional magnetic resonance imaging in psychiatric disorders. Can J Psychiatry. 2007; 52:158-66.
- 8 Ingvar DH. History of brain imaging in psychiatry. Dement Geriatr Cogn Disord. 1997;8:66-72.
- 9 Raichle ME. A brief history of human brain mapping. Trends Neurosci. 2009;32:118-26.
- 10 Malhi GS, Valenzuela M, Wen W, Sachdev P. Magnetic resonance spectroscopy and its applications in psychiatry. Aust N Z J Psychiatry. 2002;36:31-43.
- 11 Lindquist MA. The statistical analysis of fMRI data. Statist Sci. 2008;23:439-64.
- 12 UMGC: Nuclear Medicine and Molecular Imaging [Internet]. 2019 [cited 2019 Oct 03]. www.umcg.nl/EN/corporate/Departments/NGMB/ research/research_topics/Paginas/default.aspx
- 13 The University of British Columbia. Faculty of Medicine, Department of Radiology. Neurosciences Program [Internet]. 2019 [cited Oct 03]. https://radiology.med.ubc.ca/research/neurosciences-program/
- 14 Johns Hopkins Medicine, Division of Prychiatric Neuroimaging. Psychiatry and behavioral sciences [Internet]. 2019 [cited 2019 Oct 03]. www.hopkinsmedicine.org/psychiatry/research/neuroima ging/
- 15 Harvard Medical School, Psychiatry Neuroimaging Laboratory (PNL). Leanding the way to brain discorvery [Internet]. 2019 [cited 2019 Oct 03]. www.pnl.bwh.harvard.edu/
- 16 Phillips Neuroimaging Studies. Mood and brain lab [Internet]. 2019 [cited 2019 Oct 03]. www.phillips.pitt.edu/index.htm
- 17 Perelman School of Medicine University Pennsylvania. Section for biomedical image analysis (SBIA) [Internet]. 2019 [cited 2019 Oct 03]. www.med.upenn.edu/sbia/
- 18 Hübner CV, Gattaz WF. [Cerebral Computed Tomography and Schizophrenia: A Critical Review of the Literature]. Arq Neuropsiquiatr. 1988;46:320-9.
- 19 Dalgalarrondo P, Gattaz WF. Basal ganglia abnormalities in tardive dyskinesia. Possible relationship with duration of neuroleptic treatment. Eur Arch Psychiatry Clin Neurosci. 1994;244:272-7.
- 20 Elkis H, Friedman L, Wise A, Meltzer HY. Meta-analyses of studies of ventricular enlargement and cortical sulcal prominence in mood disorders. Comparisons with controls or patients with schizophrenia. Arch Gen Psychiatry. 1995;52:735-46.
- 21 Zilbovicius M, Garreau B, Samson Y, Remy P, Barthélémy C, Syrota A, et al. Delayed maturation of the frontal cortex in childhood autism. Am J Psychiatry. 1995;152:248-52.
- 22 Busatto GF, Costa DC, Ell PJ, Pilowsky LS, David AS, Kerwin RW. Regional cerebral blood flow (rCBF) in schizophrenia during verbal memory activation: a 99mTc-HMPAO single photon emission tomography (SPET) study. Psychol Med. 1994;24:463-72.
- 23 Busatto G, Howard RJ, Ha Y, Brammer M, Wright I, Woodruff PW, et al. A functional magnetic resonance imaging study of episodic memory. Neuroreport. 1997;8:2671-5.
- 24 Busatto GF, Pilowsky LS, Costa DC, Ell PJ, David AS, Lucey JV, et al. Correlation between reduced in vivo benzodiazepine receptor binding and severity of psychotic symptoms in schizophrenia. Am J Psychiatry. 1997;154:56-63. Erratum in: Am J Psychiatry 1997; 154:722.
- 25 Kapczinski F, Quevedo J, Curran HV, Fleminger S, Toone B, Cluckie A, et al. Brain uptake of iomazenil in cirrhotic patients: a single photon emission tomography study. J Psychopharmacol. 1999;13:219-25.
- 26 Busatto GF, Zamignani DR, Buchpiguel CA, Garrido GE, Glabus MF, Rocha ET, et al. A voxel-based investigation of regional cerebral blood flow abnormalities in obsessive-compulsive disorder using single photon emission computed tomography (SPECT). Psychiatry Res. 2000;99:15-27.
- 27 Busatto GF, Buchpiguel CA, Zamignani DR, Garrido GE, Glabus MF, Rosario-Campos MC, et al. Regional cerebral blood flow abnormalities in early-onset obsessive-compulsive disorder: an exploratory SPECT study. J Am Acad Child Adolesc Psychiatry. 2001;40:347-54.
- 28 Skaf CR, Yamada A, Garrido GE, Buchpiguel CA, Akamine S, Castro CC, et al. Psychotic symptoms in major depressive disorder are associated with reduced regional cerebral blood flow in the subgenual anterior cingulate cortex: a voxel-based single photon emission computed tomography (SPECT) study. J Affect Disord. 2002;68:295-305.

- 29 Garrido GE, Furuie SS, Buchpiguel CA, Bottino CM, Almeida OP, Cid CG, et al. Relation between medial temporal atrophy and functional brain activity during memory processing in Alzheimer's disease: a combined MRI and SPECT study. J Neurol Neurosurg Psychiatry. 2002;73:508-16.
- 30 Busatto Filho G. Estudo de alterações do funcionamento cerebral regional em distúrbios neuro-psiquiátricos utilizando tomografia computadorizada por emissão de fótons (SPET) [Internet]. 2019 [cited 2019 Oct 03]. www.bv.fapesp.br/pt/auxilios/3222/estudo-dealteracoes-do-funcionamento-cerebral-regional-em-disturbios-neuropsiquiatricos-utilizando/
- 31 Yacubian J, de Castro CC, Ometto M, Barbosa E, de Camargo CP, Tavares H, et al. 31P-spectroscopy of frontal lobe in schizophrenia: alterations in phospholipid and high-energy phosphate metabolism. Schizophr Res. 2002;58:117-22.
- 32 Amaral JA, Tamada RS, Issler CK, Caetano SC, Cerri GG, de Castro CC, et al. A 1HMRS study of the anterior cingulate gyrus in euthymic bipolar patients. Hum Psychopharmacol. 2006;21:215-20.
- 33 Soeiro-de-Souza MG, Salvadore G, Moreno RA, Otaduy MC, Chaim KT, Gattaz WF, et al. Bcl-2 rs956572 polymorphism is associated with increased anterior cingulate cortical glutamate in euthymic bipolar I disorder. Neuropsychopharmacology. 2013;38:468-75.
- 34 Machado-Vieira R, Zanetti MV, Otaduy MC, De Sousa RT, Soeirode-Souza MG, Costa AC, et al. Increased brain lactate during depressive episodes and reversal effects by lithium monotherapy in drug-naive bipolar disorder: a 3-T 1H-MRS study. J Clin Psychopharmacol. 2017;37:40-5.
- 35 Gregório SP, Sallet PC, Do KA, Lin E, Gattaz WF, Dias-Neto E. Polymorphisms in genes involved in neurodevelopment may be associated with altered brain morphology in schizophrenia: preliminary evidence. Psychiatry Res. 2009;165:1-9.
- 36 Soeiro-de-Souza MG, Lafer B, Moreno RA, Nery FG, Chile T, Chaim K, et al. The CACNA1C risk allele rs1006737 is associated with age-related prefrontal cortical thinning in bipolar I disorder. Transl Psychiatry. 2017;7:e1086.
- 37 Vattimo EF, Barros VB, Requena G, Sato JR, Fatori D, Miguel EC, et al. Caudate volume differences among treatment responders, non-responders and controls in children with obsessive-compulsive disorder. Eur Child Adolesc Psychiatry. 2019;28:1607-17.
- 38 Castillo AR, Buchpiguel CA, de Araújo LA, Castillo JC, Asbahr FR, Maia AK, et al. Brain SPECT imaging in children and adolescents with obsessive-compulsive disorder. J Neural Transm (Vienna). 2005;112:1115-29.
- 39 Hoexter MQ, Biazoli CE Jr, Alvarenga PG, Batistuzzo MC, Salum GA, Gadelha A, et al. Low frequency fluctuation of brain spontaneous activity and obsessive-compulsive symptoms in a large school-age sample. J Psychiatr Res. 2018;96:224-30.
- 40 Batistuzzo MC, Balardin JB, Martin Mda G, Hoexter MQ, Bernardes ET, Borcato S, et al. Reduced prefrontal activation in pediatric patients with obsessive-compulsive disorder during verbal episodic memory encoding. J Am Acad Child Adolesc Psychiatry. 2015; 54:849-58.
- 41 Marchetti RL, Azevedo D Jr, de Campos Bottino CM, Kurcgant D, de Fátima Horvath Marques A, Marie SK, et al. Volumetric evidence of a left laterality effect in epileptic psychosis. Epilepsy Behav. 2003; 4:234-40.
- 42 Cardoso EF, Maia FM, Fregni F, Myczkowski ML, Melo LM, Sato JR, et al. Depression in Parkinson's disease: convergence from voxel-based morphometry and functional magnetic resonance imaging in the limbic thalamus. Neuroimage. 2009;47:467-72.
- 43 Terroni L, Amaro E Jr, Iosifescu DV, Mattos P, Yamamoto FI, Tinone G, et al. The association of post-stroke anhedonia with salivary cortisol levels and stroke lesion in hippocampal/parahippocampal region. Neuropsychiatr Dis Treat. 2015;11:233-42.
- 44 Zugman A, Pedrini M, Gadelha A, Kempton MJ, Noto CS, Mansur RB, et al. Serum brain-derived neurotrophic factor and cortical thickness are differently related in patients with schizophrenia and controls. Psychiatry Res. 2015;234:84-9.
- 45 Leme IB, Gadelha A, Sato JR, Ota VK, Mari JJ, Melaragno MI, et al. Is there an association between cortical thickness, age of onset, and duration of illness in schizophrenia? CNS Spectr. 2013;18:315-21.
- 46 Baldaçara L, Nery-Fernandes F, Rocha M, Quarantini LC, Rocha GG, Guimarães JL, et al. Is cerebellar volume related to bipolar disorder? J Affect Disord. 2011;135:305-9.

- 47 Baldaçara L, Zugman A, Araújo C, Cogo-Moreira H, Lacerda AL, Schoedl A, et al. Reduction of anterior cingulate in adults with urban violence-related PTSD. J Affect Disord. 2014;168:13-20.
- 48 Baldaçara L, Jackowski AP, Schoedl A, Pupo M, Andreoli SB, Mello MF, et al. Reduced cerebellar left hemisphere and vermal volume in adults with PTSD from a community sample. J Psychiatr Res. 2011; 45:1627-33.
- 49 Araujo TB, Araujo Filho GM, Sato JR, de Araújo CM, Lisondo CM, Carrete H Jr, et al. Cortical morphology changes in women with borderline personality disorder: a multimodal approach. Braz J Psychiatry. 2014;36:32-8.
- 50 Moriyama TS, Felicio AC, Chagas MH, Tardelli VS, Ferraz HB, Tumas V, et al. Increased dopamine transporter density in Parkinson's disease patients with social anxiety disorder. J Neurol Sci. 2011;310:53-7.
- 51 Felicio AC, Moriyama TS, Godeiro-Junior C, Shih MC, Hoexter MQ, Borges V, et al. Higher dopamine transporter density in Parkinson's disease patients with depression. Psychopharmacology (Berl). 2010;211:27-31.
- 52 Moura LM, Crossley NA, Zugman A, Pan PM, Gadelha A, Del Aquilla MA, et al. Coordinated brain development: exploring the synchrony between changes in grey and white matter during childhood maturation. Brain Imaging Behav. 2017;11:808-17.
- 53 Pan PM, Sato JR, Salum GA, Rohde LA, Gadelha A, Zugman A, et al. Ventral striatum functional connectivity as a predictor of adolescent depressive disorder in a longitudinal community-based sample. Am J Psychiatry. 2017;174:1112-9.
- 54 Moura LM, Kempton M, Barker G, Salum G, Gadelha A, Pan PM, et al. Age-effects in white matter using associated diffusion tensor imaging and magnetization transfer ratio during late childhood and early adolescence. Magn Reson Imaging. 2016;34:529-34.
- 55 Ota VK, Bellucco FT, Gadelha A, Santoro ML, Noto C, Christofolini DM, et al. PRODH polymorphisms, cortical volumes and thickness in schizophrenia. PLoS One. 2014;9:e87686.
- 56 Crippa JA, Zuardi AW, Busatto GF, Sanches RF, Santos AC, Araújo D, et al. Cavum septum pellucidum and adhesio interthalamica in schizophrenia: an MRI study. Eur Psychiatry. 2006;21:291-9.
- 57 Crippa JA, Zuardi AW, Garrido GE, Wichert-Ana L, Guarnieri R, Ferrari L, et al. Effects of cannabidiol (CBD) on regional cerebral blood flow. Neuropsychopharmacology. 2004;29:417-26.
- 58 Del-Ben CM, Deakin JF, McKie S, Delvai NA, Williams SR, Elliott R, et al. The effect of citalopram pretreatment on neuronal responses to neuropsychological tasks in normal volunteers: an FMRI study. Neuropsychopharmacology. 2005;30:1724-34.
- 59 Fusar-Poli P, Crippa JA, Bhattacharyya S, Borgwardt SJ, Allen P, Martin-Santos R, et al. Distinct effects of {delta}9-tetrahydrocannabinol and cannabidiol on neural activation during emotional processing. Arch Gen Psychiatry. 2009;66:95-105.
- 60 Crippa JA, Uchida R, Busatto GF, Guimarães FS, Del-Ben CM, Zuardi AW, et al. The size and prevalence of the cavum septum pellucidum are normal in subjects with panic disorder. Braz J Med Biol Res. 2004;37:371-4.
- 61 Uchida RR, Del-Ben CM, Busatto GF, Duran FL, Guimarães FS, Crippa JA, et al. Regional gray matter abnormalities in panic disorder: a voxel-based morphometry study. Psychiatry Res. 2008; 163:21-9.
- 62 Linares IM, Jackowski AP, Trzesniak CM, Arrais KC, Chagas MH, Sato JR, et al. Cortical thinning of the right anterior cingulate cortex in spider phobia: a magnetic resonance imaging and spectroscopy study. Brain Res. 2014;1576:35-42.
- 63 Machado-de-Sousa JP, Osório FL, Jackowski AP, Bressan RA, Chagas MH, Torro-Alves N, et al. Increased amygdalar and hippocampal volumes in young adults with social anxiety. PLoS One. 2014;9:e88523.
- 64 Rosa CE, Soares JC, Figueiredo FP, Cavalli RC, Barbieri MA, Schaufelberger MS, et al. Glutamatergic and neural dysfunction in postpartum depression using magnetic resonance spectroscopy. Psychiatry Res Neuroimaging. 2017;265:18-25.
- 65 Rezende MG, Rosa CE, Garcia-Leal C, Figueiredo FP, Cavalli RC, Bettiol H, et al. Correlations between changes in the hypothalamicpituitary-adrenal axis and neurochemistry of the anterior cingulate gyrus in postpartum depression. J Affect Disord. 2018;239:274-81.
- 66 Guarnieri R, Wichert-Ana L, Hallak JE, Velasco TR, Walz R, Kato M, et al. Interictal SPECT in patients with mesial temporal lobe epilepsy

and psychosis: a case-control study. Psychiatry Res. 2005;138: 75-84.

- 67 Chagas MH, Tumas V, Pena-Pereira MA, Machado-de-Sousa JP, Dos Santos AC, Sanches RF, et al. Neuroimaging of major depression in Parkinson's disease: Cortical thickness, cortical and subcortical volume, and spectroscopy findings. J Psychiatr Res. 2017;90:40-5.
- 68 Crippa JA, Derenusson GN, Ferrari TB, Wichert-Ana L, Duran FL, Martin-Santos R, et al. Neural basis of anxiolytic effects of cannabidiol (CBD) in generalized social anxiety disorder: a preliminary report. J Psychopharmacol. 2011;25:121-30.
- 69 Del-Ben CM, Ferreira CA, Sanchez TA, Alves-Neto WC, Guapo VG, de Araujo DB, et al. Effects of diazepam on BOLD activation during the processing of aversive faces. J Psychopharmacol. 2012;26:443-51.
- 70 Chaves C, Marque CR, Maia-de-Oliveira JP, Wichert-Ana L, Ferrari TB, Santos AC, et al. Effects of minocycline add-on treatment on brain morphometry and cerebral perfusion in recent-onset schizophrenia. Schizophr Res. 2015;161:439-45.
- 71 Sato JR, Biazoli CE Jr, Salum GA, Gadelha A, Crossley N, Vieira G, et al. Association between abnormal brain functional connectivity in children and psychopathology: a study based on graph theory and machine learning. World J Biol Psychiatry. 2018;19:119-29.
- 72 Trambaiolli LR, Biazoli CE Jr, Balardin JB, Hoexter MQ, Sato JR. The relevance of feature selection methods to the classification of obsessive-compulsive disorder based on volumetric measures. J Affect Disord. 2017;222:49-56.
- 73 Rebello K, Moura LM, Xavier G, Spindola LM, Carvalho CM, Hoexter MQ, et al. Association between spontaneous activity of the default mode network hubs and leukocyte telomere length in late childhood and early adolescence. J Psychosom Res. 2019;127: 109864.
- 74 Sato JR, Hoexter MQ, Oliveira PP Jr, Brammer MJ, MRC AIMS Consortium, Murphy D, et al. Inter-regional cortical thickness correlations are associated with autistic symptoms: a machine-learning approach. J Psychiatr Res. 2013;47:453-9.
- 75 Schütze M, Costa DS, Paula JJ, Malloy-Diniz LF, Malamut C, Mamede M, et al. Use of machine learning to predict cognitive performance based on brain metabolism in Neurofibromatosis type 1. PLoS One. 2018;13:e0203520.
- 76 Schütze M, Romanelli LC, Rosa DV, Carneiro-Proietti AB, Nicolato R, Romano-Silva MA, et al. Brain metabolism changes in patients infected with HTLV-1. Front Mol Neurosci. 2017;10:52.
- 77 Neves MC, Albuquerque MR, Malloy-Diniz L, Nicolato R, Neves FS, Souza-Duran FL, et al. A voxel-based morphometry study of gray matter correlates of facial emotion recognition in bipolar disorder. Psychiatry Res. 2015;233:158-64.
- 78 Duarte DG, Neves Mde C, Albuquerque MR, de Souza-Duran FL, Busatto G, Corrêa H. Gray matter brain volumes in childhoodmaltreated patients with bipolar disorder type I: a voxel-based morphometric study. J Affect Disord. 2016;197:74-80.
- 79 Picon FA, Sato JR, Anés M, Vedolin LM, Mazzola AA, Valentini BB, et al. Methylphenidate alters functional connectivity of default mode network in drug-naive male adults with ADHD. J Atten Disord. 2020; 24:447-55.
- 80 Silva N Jr, Szobot CM, Shih MC, Hoexter MQ, Anselmi CE, Pechansky F, et al. Searching for a neurobiological basis for selfmedication theory in ADHD comorbid with substance use disorders: an in vivo study of dopamine transporters using (99m)Tc-TRODAT-1 SPECT. Clin Nucl Med. 2014;39:e129-34.
- 81 de Oliveira Rosa V, Franco AR, Salum Júnior GA, Moreira-Maia CR, Wagner F, Simioni A, et al. Effects of computerized cognitive training as add-on treatment to stimulants in ADHD: a pilot fMRI study. Brain Imaging Behav. 2019 Jun 19 [Online ahead of print]
- 82 Axelrud LK, Santoro ML, Pine DS, Talarico F, Gadelha A, Manfro GG, et al. Polygenic risk score for Alzheimer's disease: implications for memory performance and hippocampal volumes in early life. Am J Psychiatry. 2018;175:555-63.
- 83 Miguel PM, Pereira LO, Barth B, de Mendonça Filho EJ, Pokhvisneva I, Nguyen TT, et al. Prefrontal cortex dopamine transporter gene network moderates the effect of perinatal hypoxic-ischemic conditions on cognitive flexibility and brain gray matter density in children. Biol Psychiatry. 2019;86:621-30.
- 84 Czepielewski LS, Massuda R, Panizzutti B, Grun LK, Barbé-Tuana FM, Teixeira AL, et al. Telomere Length and CCL11 Levels are

98 G Busatto Filho et al.

associated with gray matter volume and episodic memory performance in schizophrenia: evidence of pathological accelerated aging. Schizophr Bull. 2018;44:158-67.

- 85 Duarte JA, Massuda R, Goi PD, Vianna-Sulzbach M, Colombo R, Kapczinski F, et al. White matter volume is decreased in bipolar disorder at early and late stages. Trends Psychiatry Psychother. 2018;40:277-84.
- 86 Toazza R, Franco AR, Buchweitz A, Molle RD, Rodrigues DM, Reis RS, et al. Amygdala-based intrinsic functional connectivity and anxiety disorders in adolescents and young adults. Psychiatry Res Neuroimaging. 2016;257:11-6.
- 87 Sartori JM, Reckziegel R, Passos IC, Czepielewski LS, Fijtman A, Sodré LA, et al. Volumetric brain magnetic resonance imaging predicts functioning in bipolar disorder: a machine learning approach. J Psychiatr Res. 2018;103:237-43.
- 88 Heinsfeld AS, Franco AR, Craddock RC, Buchweitz A, Meneguzzi F. Identification of autism spectrum disorder using deep learning and the ABIDE dataset. Neuroimage Clin. 2017;17:16-23.
- 89 Rocha-Rego V, Pereira MG, Oliveira L, Mendlowicz MV, Fiszman A, Marques-Portella C, et al. Decreased premotor cortex volume in victims of urban violence with posttraumatic stress disorder. PLoS One. 2012;7:e42560.
- 90 Fontenelle LF, Bramati IE, Moll J, Mendlowicz MV, de Oliveira-Souza R, Tovar-Moll F. White matter changes in OCD revealed by diffusion tensor imaging. CNS Spectr. 2011;16:101-9.
- 91 Fontenelle LF, Frydman I, Hoefle S, Oliveira-Souza R, Vigne P, Bortolini TS, et al. Decoding moral emotions in obsessive-compulsive disorder. Neuroimage Clin. 2018;19:82-9.
- 92 Andrade JB, Ferreira FM, Suo C, Yücel M, Frydman I, Monteiro M, et al. An MRI study of the metabolic and structural abnormalities in obsessive-compulsive disorder. Front Hum Neurosci. 2019; 13:186.
- 93 Cocchi L, Bramati IE, Zalesky A, Furukawa E, Fontenelle LF, Moll J, et al. Altered functional brain connectivity in a non-clinical sample of young adults with attention-deficit/hyperactivity disorder. J Neurosci. 2012;32:17753-61.
- 94 Moll J, de Oliveira-Souza R, Passman LJ, Cunha FC, Souza-Lima F, Andreiuolo PA. Functional MRI correlates of real and imagined tooluse pantomimes. Neurology. 2000;54:1331-6.
- 95 Moll J, de Oliveira-Souza R, Bramati IE, Grafman J. Functional networks in emotional moral and nonmoral social judgments. Neuroimage. 2002;16:696-703.
- 96 Moll J, Bado P, de Oliveira-Souza R, Bramati IE, Lima DO, Paiva FF, et al. A neural signature of affiliative emotion in the human septohypothalamic area. J Neurosci. 2012;32:12499-505.
- 97 Zahn R, Moll J, Paiva M, Garrido G, Krueger F, Huey ED, et al. The neural basis of human social values: evidence from functional MRI. Cereb Cortex. 2009;19:276-83.
- 98 Workman CI, Lythe KE, McKie S, Moll J, Gethin JA, Deakin JF, et al. Subgenual cingulate-amygdala functional disconnection and vulnerability to melancholic depression. Neuropsychopharmacology. 2016;41:2082-90.
- 99 de Oliveira-Souza R, Hare RD, Bramati IE, Garrido GJ, Ignácio FA, Tovar-Moll F, et al. Psychopathy as a disorder of the moral brain: fronto-temporo-limbic grey matter reductions demonstrated by voxel-based morphometry. Neuroimage. 2008;40:1202-13.
- 100 Sato JR, de Oliveira-Souza R, Thomaz CE, Basílio R, Bramati IE, Amaro E Jr, et al. Identification of psychopathic individuals using pattern classification of MRI images. Soc Neurosci. 2011;6:627-39.
- 101 Lobo I, David IA, Figueira I, Campagnoli RR, Volchan E, Pereira MG, et al. Brain reactivity to unpleasant stimuli is associated with severity of posttraumatic stress symptoms. Biol Psychol. 2014; 103:233-41.
- 102 Mourão-Miranda J, Volchan E, Moll J, de Oliveira-Souza R, Oliveira L, Bramati I, et al. Contributions of stimulus valence and arousal to visual activation during emotional perception. Neuroimage. 2003; 20:1955-63.
- 103 Sanchez TA, Mocaiber I, Erthal FS, Joffily M, Volchan E, Pereira MG, et al. Amygdala responses to unpleasant pictures are influenced by task demands and positive affect trait. Front Hum Neurosci. 2015;9:107.
- 104 Mocaiber I, Sanchez TA, Pereira MG, Erthal FS, Joffily M, Araujo DB, et al. Antecedent descriptions change brain reactivity to emotional stimuli: a functional magnetic resonance imaging study of an

extrinsic and incidental reappraisal strategy. Neuroscience. 2011; 193:241-8.

- 105 Miranda-Scippa AM, Pires ML, Handfas BW, Marie SK, Calil HM. Pituitary volume and the effects of phototherapy in patients with seasonal winter depression: a controlled study. Braz J Psychiatry. 2008;30:50-4.
- 106 Nery-Fernandes F, Rocha MV, Jackowski A, Ladeia G, Guimarães JL, Quarantini LC, et al. Reduced posterior corpus callosum area in suicidal and non-suicidal patients with bipolar disorder. J Affect Disord. 2012;142:150-5.
- 107 Rocha MV, Nery-Fernandes F, Guimarães JL, Quarantini Lde C, de Oliveira IR, Ladeia-Rocha GG, et al. Normal metabolic levels in prefrontal cortex in euthymic bipolar I patients with and without suicide attempts. Neural Plast. 2015;2015:165180.
- 108 de Araujo DB, Ribeiro S, Cecchi GA, Carvalho FM, Sanchez TA, Pinto JP, et al. Seeing with the eyes shut: neural basis of enhanced imagery following Ayahuasca ingestion. Hum Brain Mapp. 2012;33:2550-60.
- 109 Viol A, Palhano-Fontes F, Onias H, de Araujo DB, Viswanathan GM. Shannon entropy of brain functional complex networks under the influence of the psychedelic Ayahuasca. Sci Rep. 2017;7:7388.
- 110 Sanches RF, de Lima Osório F, Dos Santos RG, Macedo LR, Maia-de-Oliveira JP, Wichert-Ana L, et al. Antidepressant effects of a single dose of Ayahuasca in patients with recurrent depression: a SPECT study. J Clin Psychopharmacol. 2016;36:77-81.
- 111 Palaniyappan L, Mota NB, Oowise S, Balain V, Copelli M, Ribeiro S, et al. Speech structure links the neural and socio-behavioural correlates of psychotic disorders. Prog Neuropsychopharmacol Biol Psychiatry. 2019;88:112-20.
- 112 Knöchel C, Schmied C, Linden DE, Stäblein M, Prvulovic D, de Carvalho LA, et al. White matter abnormalities in the fornix are linked to cognitive performance in SZ but not in BD disorder: an exploratory analysis with DTI deterministic tractography. J Affect Disord. 2016;201:64-78.
- 113 Alves GS, Knöchel C, Paulitsch MA, Reinke B, Carvalho AF, Feddern R, et al. White matter microstructural changes and episodic memory disturbances in late-onset bipolar disorder. Front Psychiatry. 2018;9:480.
- 114 Milani AC, Hoffmann EV, Fossaluza V, Jackowski AP, Mello MF. Does pediatric post-traumatic stress disorder alter the brain? Systematic review and meta-analysis of structural and functional magnetic resonance imaging studies. Psychiatry Clin Neurosci. 2017; 71:154-69.
- 115 Pereira LP, Köhler CA, de Sousa RT, Solmi M, de Freitas BP, Fornaro M, et al. The relationship between genetic risk variants with brain structure and function in bipolar disorder: a systematic review of geneticneuroimaging studies. Neurosci Biobehav Rev. 2017;79:87-109.
- 116 Dos Santos RG, Osório FL, Crippa JA, Hallak JE. Classical hallucinogens and neuroimaging: a systematic review of human studies: hallucinogens and neuroimaging. Neurosci Biobehav Rev. 2016;71: 715-28.
- 117 Frydman I, Andrade JB, Vigne P, Fontenelle LF. Can neuroimaging provide reliable biomarkers for Obsessive-Compulsive disorder? A narrative review. Curr Psychiatry Rep. 2016;18:90-90.
- 118 Mochcovitch MD, Freire RC, Garcia RF, Nardi AE. A systematic review of fMRI studies in generalized anxiety disorder: evaluating its neural and cognitive basis. J Affect Disord. 2014;167:336-42.
- 119 Busatto GF. Structural and functional neuroimaging studies in major depressive disorder with psychotic features: a critical review. Schizophr Bull. 2013;39:776-86.
- 120 Gonzalez MO, Goudriaan AE, Périco CA, Campos MW, de Andrade AG, Bhugra D, et al. Neural correlates of depressive symptoms in smokers – a systematic review of imaging studies. Subst Use Misuse. 2017;52:1809-22.
- 121 de-Almeida CP, Wenzel A, de-Carvalho CS, Powell VB, Araújo-Neto C, Quarantini LC, et al. Amygdalar volume in borderline personality disorder with and without comorbid post-traumatic stress disorder: a meta-analysis. CNS Spectr2012;17:70-5.
- 122 Porto PR, Oliveira L, Mari J, Volchan E, Figueira I, Ventura P. Does cognitive behavioral therapy change the brain? A systematic review of neuroimaging in anxiety disorders. J Neuropsychiatry Clin Neurosci. 2009;21:114-25.
- 123 Magalhaes AA, Oliveira L, Pereira MG, Menezes CB. Does meditation alter brain responses to negative stimuli? A systematic review. Front Hum Neurosci. 2018;12:448.

99

- 124 Grangeon MC, Seixas C, Quarantini LC, Miranda-Scippa A, Pompili M, Steffens DC, et al. White matter hyperintensities and their association with suicidality in major affective disorders: a metaanalysis of magnetic resonance imaging studies. CNS Spectr. 2010;15:375-81.
- 125 Beraldi GH, Prado KS, Amann BL, Radua J, Friedman L, Elkis H. Meta-analyses of cavum septum pellucidum in mood disorders in comparison with healthy controls or schizophrenia. Eur Neuropsychopharmacol. 2018;28:1325-38.
- 126 Kozasa EH, Sato JR, Lacerda SS, Barreiros MA, Radvany J, Russell TA, et al. Meditation training increases brain efficiency in an attention task. Neuroimage. 2012;59:745-9.
- 127 Rodrigues DB, Lacerda SS, Balardin JB, Chaim KT, Portes B, Sanches-Rocha LG, et al. Posterior cingulate cortex/precuneus blood oxygen-level dependent signal changes during the repetition of an attention task in meditators and nonmeditators. Neuroreport. 2018;29:1463-7.
- 128 Kraff I, Balardin JB, Sato JR, Sommer J, Tobo P, Barrichello C, et al. Quality of life is related to the functional connectivity of the default mode network at rest. Brain Imaging Behav. 2019;13:1418-26.
- 129 Caous CA, Tobo PR, Talarico VH, Gonçales LR, Yoshimine E, Cruz AC Jr, et al. Modulation of cerebral haemodynamic response to olfactory stimuli by emotional valence detected by functional magnetic resonance imaging. Dement Neuropsychol. 2015;9:405-12.
- 130 Pires FB, Lacerda SS, Balardin JB, Portes B, Tobo PR, Barrichello CR, et al. Self-compassion is associated with less stress and depression and greater attention and brain response to affective stimuli in women managers. BMC Womens Health. 2018;18:195.
- 131 Pereira AM, Campos BM, Coan AC, Pegoraro LF, de Rezende TJ, Obeso I, et al. Differences in cortical structure and functional MRI connectivity in high functioning autism. Front Neurol. 2018;9:539.
- 132 Garcia DS, Polydoro MS, Alvim MK, Ishikawa A, Moreira JC, Nogueira MH, et al. Anxiety and depression symptoms disrupt resting state connectivity in patients with genetic generalized epilepsies. Epilepsia. 2019;60:679-88.
- 133 Balthazar ML, de Campos BM, Franco AR, Damasceno BP, Cendes F. Whole cortical and default mode network mean functional connectivity as potential biomarkers for mild Alzheimer's disease. Psychiatry Res. 2014;221:37-42.
- 134 Balthazar ML, Pereira FR, Lopes TM, da Silva EL, Coan AC, Campos BM, et al. Neuropsychiatric symptoms in Alzheimer's disease are related to functional connectivity alterations in the salience network. Hum Brain Mapp. 2014;35:1237-46.
- 135 Teixeira CV, Rezende TJ, Weiler M, Magalhães TN, Carletti-Cassani AF, Silva TQ, et al. Cognitive and structural cerebral changes in amnestic mild cognitive impairment due to Alzheimer's disease after multicomponent training. Alzheimers Dement (N Y). 2018;4:473-80.
- 136 Busatto GF, Garrido GE, Almeida OP, Castro CC, Camargo CH, Cid CG, et al. A voxel-based morphometry study of temporal lobe gray matter reductions in Alzheimer's disease. Neurobiol Aging. 2003; 24:221-31.
- 137 Bottino CM, Castro CC, Gomes RL, Buchpiguel CA, Marchetti RL, Neto MR. Volumetric MRI measurements can differentiate Alzheimer's disease, mild cognitive impairment, and normal aging. Int Psychogeriatr. 2002;14:59-72.
- 138 Porto FH, Coutinho AM, Pinto AL, Gualano B, Duran FL, Prando S, et al. Effects of aerobic training on cognition and brain glucose metabolism in subjects with mild cognitive impairment. J Alzheimers Dis. 2015;46:747-60.
- 139 da Silva Filho SR, Barbosa JH, Rondinoni C, Dos Santos AC, Salmon CE, da Costa Lima NK, et al. Neuro-degeneration profile of Alzheimer's patients: a brain morphometry study. Neuroimage Clin. 2017;15:15-24.
- 140 Baldaçara L, Borgio JG, Moraes WA, Lacerda AL, Montaño MB, Tufik S, et al. Cerebellar volume in patients with dementia. Braz J Psychiatry. 2011;33:122-9.
- 141 Vasconcelos LG, Jackowski AP, Oliveira MO, Flor YM, Souza AA, Bueno OF, et al. The thickness of posterior cortical areas is related to executive dysfunction in Alzheimer's disease. Clinics (Sao Paulo). 2014;69:28-37.
- 142 Resende EP, Rosen HJ, Chiang K, Staffaroni AM, Allen I, Grinberg LT, et al. Primary school education may be sufficient to moderate a memory-hippocampal relationship. Front Aging Neurosci. 2018; 10:381.

- 143 Engelhardt E, Moreira DM, Laks J, Marinho VM, Rozenthal M, Oliveira AC Jr. [Alzheimer's disease and magnetic resonance spectroscopy of the hippocampus]. Arq Neuropsiquiatr. 2001; 59:865-70.
- 144 Sudo FK, Alves CE, Alves GS, Ericeira-Valente L, Tiel C, Moreira DM, et al. White matter hyperintensities, executive function and global cognitive performance in vascular mild cognitive impairment. Arq Neuropsiquiatr. 2013;71:431-6.
- 145 Menezes TL, Andrade-Valença LP, Valença MM. Magnetic resonance imaging study cannot individually distinguish individuals with mild cognitive impairment, mild Alzheimer's disease, and normal aging. Arq Neuropsiquiatr. 2013;71:207-12.
- 146 Caetano SC, Olvera RL, Hatch JP, Sanches M, Chen HH, Nicoletti M, et al. Lower N-acetyl-aspartate levels in prefrontal cortices in pediatric bipolar disorder: a ¹H magnetic resonance spectroscopy study. J Am Acad Child Adolesc Psychiatry. 2011;50:85-94.
- 147 Nery FG, Hatch JP, Nicoletti MA, Monkul ES, Najt P, Matsuo K, et al. Temperament and character traits in major depressive disorder: influence of mood state and recurrence of episodes. Depress Anxiety. 2009;26:382-8.
- 148 Zanetti MV, Soloff PH, Nicoletti MA, Hatch JP, Brambilla P, Keshavan MS, et al. MRI study of corpus callosum in patients with borderline personality disorder: a pilot study. Prog Neuropsychopharmacol Biol Psychiatry. 2007;31:1519-25.
- 149 Almeida JR, Greenberg T, Lu H, Chase HW, Fournier JC, Cooper CM, et al. Test-retest reliability of cerebral blood flow in healthy individuals using arterial spin labeling: findings from the EMBARC study. Magn Reson Imaging. 2018;45:26-33.
- 150 Fernandes O Jr, Portugal LC, Alves RC, Arruda-Sanchez T, Rao A, Volchan E, et al. Decoding negative affect personality trait from patterns of brain activation to threat stimuli. Neuroimage. 2017; 145:337-45.
- 151 Ferreira LK, Rondina JM, Kubo R, Ono CR, Leite CC, Smid J, et al. Support vector machine-based classification of neuroimages in Alzheimer's disease: direct comparison of FDG-PET, rCBF-SPECT and MRI data acquired from the same individuals. Braz J Psychiatry. 2017;40:181-91.
- 152 Cooperação Interinstitucional de Apoio a Pesquisas sobre o Cérebro (CInAPCe) da FAPESP[Internet].2019 [cited 2019 Oct 3]. www. fapesp.br/1896
- 153 Winkler AM, Kochunov P, Blangero J, Almasy L, Zilles K, Fox PT, et al. Cortical thickness or grey matter volume? The importance of selecting the phenotype for imaging genetics studies. Neuroimage. 2010;53:1135-46.
- 154 Budday S, Steinmann P, Kuhl E. Physical biology of human brain development. Front Cell Neurosci. 2015;9:257.
- 155 Blokland GA, de Zubicaray GI, McMahon KL, Wright MJ. Genetic and environmental influences on neuroimaging phenotypes: a metaanalytical perspective on twin imaging studies. Twin Res Hum Genet. 2012;15:351-71.
- 156 Panizzon MS, Fennema-Notestine C, Eyler LT, Jernigan TL, Prom-Wormley E, Neale M, et al. Distinct genetic influences on cortical surface area and cortical thickness. Cereb Cortex. 2009;19:2728-35.
- 157 Ronan L, Fletcher PC. From genes to folds: a review of cortical gyrification theory. Brain Struct Funct. 2015;220:2475-83.
- 158 Gryglewski G, Baldinger-Melich P, Seiger R, Godbersen GM, Michenthaler P, Klöbl M, et al. Structural changes in amygdala nuclei, hippocampal subfields and cortical thickness following electroconvulsive therapy in treatment-resistant depression: longitudinal analysis. Br J Psychiatry. 2019;214:159-67.
- 159 Iglesias JE, Augustinack JC, Nguyen K, Player CM, Player A, Wright M, et al. Alzheimer's Disease Neuroimaging Initiative. A computational atlas of the hippocampal formation using ex vivo, ultra-high resolution MRI: application to adaptive segmentation of in vivo MRI. Neuroimage. 2015;115:117-37.
- 160 Ducharme S, Albaugh MD, Nguyen TV, Hudziak JJ, Mateos-Pérez JM, Labbe A, et al. Brain Development Cooperative Group. Trajectories of cortical thickness maturation in normal brain development--the importance of quality control procedures. Neuroimage. 2016;125:267-79.
- 161 Benadiba M, Luurtsema G, Wichert-Ana L, Buchpigel CA, Busatto Filho G. New molecular targets for PET and SPECT imaging in neurodegenerative diseases. Braz J Psychiatry. 2012;34 Suppl 2: S125-36.

100 G Busatto Filho et al.

- 162 Faria DP, Duran FL, Squarzoni P, Coutinho AM, Garcez AT, Santos PP, et al. Topography of 11C-Pittsburgh compound B uptake in Alzheimer's disease: a voxel-based investigation of cortical and white matter regions. Braz J Psychiatry. 2019;41:101-11.
- 163 Chaim-Avancini TM, Doshi J, Zanetti MV, Erus G, Silva MA, Duran FL, et al. Neurobiological support to the diagnosis of ADHD in stimulant-naïve adults: pattern recognition analyses of MRI data. Acta Psychiatr Scand. 2017;136:623-36.
- 164 Ferreira LK, Regina AC, Kovacevic N, Martin Mda G, Santos PP, Carneiro Cde G, et al. Aging effects on whole-brain functional connectivity in adults free of cognitive and psychiatric disorders. Cereb Cortex. 2016;26:3851-65.
- 165 Tuch DS, Reese TG, Wiegell MR, Makris N, Belliveau JW, Wedeen VJ. High angular resolution diffusion imaging reveals intravoxel white matter fiber heterogeneity. Magn Reson Med. 2002;48:577-82.
- 166 Cheng J, Shen D, Yap PT, Basser PJ. Novel single and multiple shell uniform sampling schemes for diffusion MRI using spherical codes. Med Image Comput Comput Assist Interv. 2015;9349:28-36.
- 167 Zhang H, Schneider T, Wheeler-Kingshott CA, Alexander DC. NODDI: practical in vivo neurite orientation dispersion and density imaging of the human brain. Neuroimage. 2012;61:1000-16.
- 168 Nazeri A, Mulsant BH, Rajji TK, Levesque ML, Pipitone J, Stefanik L, et al. Gray matter neuritic microstructure deficits in schizophrenia and bipolar disorder. Biol Psychiatry. 2017;82:726-36.
- 169 Genç E, Fraenz C, Schlüter C, Friedrich P, Hossiep R, Voelkle MC, et al. Diffusion markers of dendritic density and arborization in gray matter predict differences in intelligence. Nat Commun. 2018;9: 1905.
- 170 Trambaiolli LR, Biazoli CE Jr, Cravo AM, Falk TH, Sato JR. Functional near-infrared spectroscopy-based affective neurofeedback: feedback effect, illiteracy phenomena, and whole-connectivity profiles. Neurophotonics. 2018;5:035009.
- 171 Bandeira JS, Antunes LC, Soldatelli MD, Sato JR, Fregni F, Caumo W. Functional spectroscopy mapping of pain processing cortical areas during non-painful peripheral electrical stimulation of the accessory spinal nerve. Front Hum Neurosci. 2019;13:200.
- 172 Ioannidis JP. Why most published research findings are false. PLoS Med. 2005;2:e124.
- 173 Button KS, Ioannidis JP, Mokrysz C, Nosek BA, Flint J, Robinson ES, et al. Power failure: why small sample size undermines the reliability of neuroscience. Nat Rev Neurosci. 2013;14:365-76. Review. Erratum 2013;14:451.
- 174 Ioannidis JP, Fanelli D, Dunne DD, Goodman SN. Meta-research: evaluation and improvement of research methods and practices. PLoS Biol. 2015;13:e1002264.
- 175 Müller VI, Cieslik EC, Laird AR, Fox PT, Radua J, Mataix-Cols D, et al. Ten simple rules for neuroimaging meta-analysis. Neurosci Biobehav Rev. 2018;84:151-61.
- 176 Schaufelberger MS, Duran FL, Lappin JM, Scazufca M, Amaro E Jr, Leite CC, et al. Grey matter abnormalities in Brazilians with firstepisode psychosis. Br J Psychiatry Suppl. 2007;51:s117-22.
- 177 Zanetti MV, Schaufelberger MS, Doshi J, Ou Y, Ferreira LK, Menezes PR, et al. Neuroanatomical pattern classification in a population-based sample of first-episode schizophrenia. Prog Neuropsychopharmacol Biol Psychiatry. 2013;43:116-25.
- 178 Leme IB, Gadelha A, Sato JR, Ota VK, Mari JJ, Melaragno MI, et al. Is there an association between cortical thickness, age of onset, and duration of illness in schizophrenia? CNS Spectr. 2013;18:315-21.
- 179 Alves TC, Scazufca M, Squarzoni P, Duran FL, Tamashiro-Duran JH, Vallada HP, et al. Subtle gray matter changes in temporo-parietal cortex associated with cardiovascular risk factors. J Alzheimers Dis. 2011;27:575-89.
- 180 Torres US, Duran FL, Schaufelberger MS, Crippa JA, Louzã MR, Sallet PC, et al. Patterns of regional gray matter loss at different stages of schizophrenia: a multisite, cross-sectional VBM study in first-episode and chronic illness. Neuroimage Clin. 2016;12:1-15.
- 181 Thompson PM, Stein JL, Medland SE, Hibar DP, Vasquez AA, Renteria ME, et al. The ENIGMA consortium: large-scale collaborative analyses of neuroimaging and genetic data. Brain Imaging Behav. 2014;8:153-82.
- 182 Higgins JPT, Thomas J, Chandler J, Cumpston M, Li T, Page MJ, Welch VA, eds. Cochrane Handbook for Systematic Reviews of Interventions version 6.0 (updated July 2019) [Internet]. 2019 [cited 2019 Oct 03]. http://training.cochrane.org/handbook

- 183 van Erp TG, Walton E, Hibar DP, Schmaal L, Jiang W, Glahn DC, et al. Cortical brain abnormalities in 4474 individuals with schizophrenia and 5098 control subjects via the enhancing neuro imaging genetics through meta analysis (ENIGMA) consortium. Biol Psychiatry. 2018;84:644-54.
- 184 Hibar DP, Westlye LT, Doan NT, Jahanshad N, Cheung JW, Ching CR, et al. Cortical abnormalities in bipolar disorder: an MRI analysis of 6503 individuals from the ENIGMA Bipolar Disorder Working Group. Mol Psychiatry. 2018;23:932-42.
- 185 Favre P, Pauling M, Stout J, Hozer F, Sarrazin S, Abé C, et al. Widespread white matter microstructural abnormalities in bipolar disorder: evidence from mega- and meta-analyses across 3033 individuals. Neuropsychopharmacology. 2019;44:2285-93.
- 186 de Kovel CG, Aftanas L, Aleman A, Alexander-Bloch AF, Baune BT, Brack I, et al. No alterations of brain structural asymmetry in major depressive disorder: an ENIGMA consortium analysis. Am J Psychiatry. 2019;176:1039-49.
- 187 Hoogman M, Muetzel R, Guimaraes JP, Shumskaya E, Mennes M, Zwiers MP, et al. Brain imaging of the cortex in ADHD: a coordinated analysis of large-scale clinical and population-based samples. Am J Psychiatry. 2019;176:531-42.
- 188 Boedhoe PS, Schmaal L, Abe Y, Ameis SH, Arnold PD, Batistuzzo MC, et al. Distinct subcortical volume alterations in pediatric and adult OCD: a worldwide meta- and mega-analysis. Am J Psychiatry. 2017;174:60-9.
- 189 van Rooij D, Anagnostou E, Arango C, Auzias G, Behrmann M, Busatto GF, et al. Cortical and subcortical brain morphometry differences between patients with autism spectrum disorder and healthy individuals across the lifespan: results from the ENIGMA ASD working group. Am J Psychiatry. 2018;175:359-69.
- 190 Kong XZ, Mathias SR, Guadalupe TENIGMA Laterality Working Group, Glahn DC, Franke B, et al. Mapping cortical brain asymmetry in 17,141 healthy individuals worldwide via the ENIGMA consortium. Proc Natl Acad Sci U S A. 2018;115:E5154-63.
- 191 Harris PA, Taylor R, Thielke R, Payne J, Gonzalez N, Conde JG. Research electronic data capture (REDCap) – a metadata-driven methodology and workflow process for providing translational research informatics support. J Biomed Inform. 2009;42:377-81.
- 192 Rotenberg DJ, Chang Q, Potapova N, Wang A, Hon M, Sanches M, et al. The CAMH neuroinformatics platform: a hospital-focused Brain-CODE implementation. Front Neuroinform. 2018;12:77-77.
- 193 Davatzikos C. Why voxel-based morphometric analysis should be used with great caution when characterizing group differences. Neuroimage. 2004;23:17-20.
- 194 Ioannidis JP. Excess significance bias in the literature on brain volume abnormalities. Arch Gen Psychiatry. 2011;68:773-80.
- 195 Greve DN, Fischl B. False positive rates in surface-based anatomical analysis. Neuroimage. 2018;171:6-14.
- 196 Winkler AM, Ridgway GR, Webster MA, Smith SM, Nichols TE. Permutation inference for the general linear model. Neuroimage. 2014;92:381-97.
- 197 Klöppel S, Abdulkadir A, Jack CR Jr, Koutsouleris N, Mourão-Miranda J, Vemuri P. Diagnostic neuroimaging across diseases. Neuroimage. 2012;61:457-63.
- 198 Schrouff J, Rosa MJ, Rondina JM, Marquand AF, Chu C, Ashburner J, et al. PRoNTo: pattern recognition for neuroimaging toolbox. Neuroinformatics. 2013;11:319-37.
- 199 Thomaz CE, Duran FL, Busatto GF, Gillies DF, Rueckert D. Multivariate statistical differences of MRI samples of the human brain. J Math Imaging Vis. 2007;29:95-106.
- 200 Serpa MH, Ou Y, Schaufelberger MS, Doshi J, Ferreira LK, Machado-Vieira R, et al. Neuroanatomical classification in a population-based sample of psychotic major depression and bipolar I disorder with 1 year of diagnostic stability. Biomed Res Int. 2014;2014:706157.
- 201 de Oliveira AA, Carthery-Goulart MT, Oliveira Júnior PP, Carrettiero DC, Sato JR. Defining multivariate normative rules for healthy aging using neuroimaging and machine learning: an application to Alzheimer's disease. J Alzheimers Dis. 2015;43:201-12.
- 202 Sato JR, de Araujo Filho GM, de Araujo TB, Bressan RA, de Oliveira PP, Jackowski AP. Can neuroimaging be used as a support to diagnosis of borderline personality disorder? An approach based on computational neuroanatomy and machine learning. J Psychiatr Res. 2012;46:1126-32.

- 203 Hoexter MQ, Miguel EC, Diniz JB, Shavitt RG, Busatto GF, Sato JR. Predicting obsessive-compulsive disorder severity combining neuroimaging and machine learning methods. J Affect Disord. 2013;150: 1213-6.
- 204 de Moura AM, Pinaya WH, Gadelha A, Zugman A, Noto C, Cordeiro Q, et al. Investigating brain structural patterns in first episode psychosis and schizophrenia using MRI and a machine learning approach. Psychiatry Res Neuroimaging. 2018;275:14-20.
- 205 Johnston JA, Wang F, Liu J, Blond BN, Wallace A, Liu J, et al. Multimodal neuroimaging of frontolimbic structure and function associated with suicide attempts in adolescents and young adults with bipolar disorder. Am J Psychiatry. 2017;174:667-75.
- 206 Chaim TM, Zhang T, Zanetti MV, da Silva MA, Louzã MR, Doshi J, et al. Multimodal magnetic resonance imaging study of treatmentnaïve adults with attention-deficit/hyperactivity disorder. PLoS One. 2014;9:e110199.
- 207 Klein M, Souza-Duran FL, Menezes AK, Alves TM, Busatto G, Louzã MR. Gray matter volume in elderly adults with ADHD: associations of symptoms and comorbidities with brain structures. J Atten Disord. 1087054719855683. 2019 Jul 2 [Online ahead of print]
- 208 Ma Q, Zhang T, Zanetti MV, Shen H, Satterthwaite TD, Wolf DH, et al. Classification of multi-site MR images in the presence of heterogeneity using multi-task learning. Neuroimage Clin. 2018; 19:476-86.
- 209 FAPESP e IBM selecionam novo Centro de Inteligência Artificial [Internet]. 2019 [cited 2019 Dec 18]. www.fapesp.br/13576
- 210 Governo criará 8 laboratórios de inteligência artificial, diz Pontes [Internet]. 2019 [cited 2019 Dec 18]. www.poder360.com.br/governo/governo-criara-8-laboratorios-de-inteligencia-artificial-diz-pontes/
- 211 Gur RE, Moore TM, Rosen AF, Barzilay R, Roalf DR, Calkins ME, et al. Burden of environmental adversity associated with psychopathology, maturation, and brain behavior parameters in youths. JAMA Psychiatry. 2019;76:966-75.
- 212 Buchweitz A, de Azeredo LA, Sanvicente-Vieira B, Cará VM, Esper NB, Soder RB, et al. Violence and Latin-American preadolescents: a study of social brain function and cortisol levels. Dev Sci. 2019;22: e12799.
- 213 Sato JR, Biazoli CE Jr, Salum GA, Gadelha A, Crossley N, Vieira G, et al. Associations between children's family environment, spontaneous brain oscillations, and emotional and behavioral problems. Eur Child Adolesc Psychiatry. 2019;28:835-45.
- 214 Tamashiro-Duran JH, Squarzoni P, Duran FL, Curiati PK, Vallada HP, Buchpiguel CA, et al. Cardiovascular risk in cognitively preserved elderlies is associated with glucose hypometabolism in the

posterior cingulate cortex and precuneus regardless of brain atrophy and apolipoprotein gene variations. Age (Dordr). 2013;35:777-92.

- 215 Squarzoni P, Tamashiro-Duran JH, Duran FL, Leite CC, Wajngarten M, Scazufca M, et al. High frequency of silent brain infarcts associated with cognitive deficits in an economically disadvantaged population. Clinics (Sao Paulo). 2017;72:474-80.
- 216 Rzezak P, Squarzoni P, Duran FL, Alves TT, Tamashiro-Duran J, Bottino CM, et al. Relationship between brain age-related reduction in gray matter and educational attainment. PLoS One. 2015;10: e0140945.
- 217 Arenaza-Urquijo EM, Bejanin A, Gonneaud J, Wirth M, La Joie R, Mutlu J, et al. Association between educational attainment and amyloid deposition across the spectrum from normal cognition to dementia: neuroimaging evidence for protection and compensation. Neurobiol Aging. 2017;59:72-9.
- 218 Nitrini R, Bottino CM, Albala C, Capuñay NS, Ketzoian C, Rodriguez JJ, et al. Prevalence of dementia in Latin America: a collaborative study of population-based cohorts. Int Psychogeriatr. 2009;21: 622-30.
- 219 Schaufelberger MS, Lappin JM, Duran FL, Rosa PG, Uchida RR, Santos LC, et al. Lack of progression of brain abnormalities in firstepisode psychosis: a longitudinal magnetic resonance imaging study. Psychol Med. 2011;41:1677-89.
- 220 Hoexter MQ, Duran FL, D'Alcante CC, Dougherty DD, Shavitt RG, Lopes AC, et al. Gray matter volumes in obsessive-compulsive disorder before and after fluoxetine or cognitive-behavior therapy: a randomized clinical trial. Neuropsychopharmacology. 2012;37: 734-45.
- 221 Bulubas L, Padberg F, Bueno PV, Duran F, Busatto G, Amaro E Jr, et al. Antidepressant effects of tDCS are associated with prefrontal gray matter volumes at baseline: evidence from the ELECT-TDCS trial. Brain Stimul. 2019;12:1197-204.
- 222 Freitas-Ferrari MC, Hallak JE, Trzesniak C, Santos Filho A, Machado-de-Sousa JP, Chagas MH, et al. Neuroimaging in social anxiety disorder: a systematic review of the literature. Prog Neuropsychopharmacol Biol Psychiatry. 2010;34:565-80.
- 223 Ferreira LK, Busatto GF. Resting-state functional connectivity in normal brain aging. Neurosci Biobehav Rev. 2013;37:384-400.
- 224 National Institutes of Health (NIH), Fogarty International Center. Information for foreign grants [Internet]. 2019 [cited 2019 Dec 20]. https://grants.nih.gov/grants/foreign/index.htm
- 225 Brain & Behavior Research Foundation. Listing of grantees [Internet]. 2019 [cited 2019 dec 20]. https://www.bbrfoundation.org/about/ our-people/listing-grantees