

Received: 2020.09.06

Accepted: 2020.12.19

Available online: 2021.01.25

Published: 2021.03.05

# A 50-Year-Old Man with Fulminant Alpha-Fetoprotein-Producing Gastric Carcinoma and Disseminated Intravascular Coagulation

## Authors' Contribution:

Study Design A  
Data Collection B  
Statistical Analysis C  
Data Interpretation D  
Manuscript Preparation E  
Literature Search F  
Funds Collection G

ABCDEF 1 **Raffaele Longo**  
ACDE 2 **Philippe Carassou**  
ABCDE 1 **Cassandre Leguay**  
ABCDEF 1 **Sarah Basin**  
ABDEF 1 **Victoire Thiebaut**  
BDE 3 **Elena-Adinisia Paraschiv**  
ABCDEF 4 **Ana-Maria Enea**

1 Division of Medical Oncology, Metz Thionville Regional Hospital, Ars-Laquenexy, France

2 Division of Hematology, Metz Thionville Regional Hospital, Ars-Laquenexy, France

3 Division of Pathology, Metz Thionville Regional Hospital, Ars-Laquenexy, France

4 Division of Neurology, Metz Thionville Regional Hospital, Ars-Laquenexy, France

**Corresponding Author:** Raffaele Longo, e-mail: [r.longo@chr-metz-thionville.fr](mailto:r.longo@chr-metz-thionville.fr)

**Conflict of interest:** None declared

**Patient:** Male, 50-year-old  
**Final Diagnosis:** Disseminated intravascular coagulatio • gastric cancer  
**Symptoms:** Paralysis  
**Medication:** —  
**Clinical Procedure:** —  
**Specialty:** Oncology

**Objective:** Rare disease

**Background:** Alpha-fetoprotein-producing gastric carcinoma (AFP GC) is a rare but aggressive cancer with a poor prognosis. Disseminated intravascular coagulation (DIC) is usually associated with several tumors, including gastric cancer, but only a few cases have been reported in patients with AFP GC. This report describes a case of advanced-stage AFP GC associated with DIC in a 50-year-old White man.

**Case Report:** A 50-year-old, White, non-smoker man was hospitalized for a recent left hemiparesis associated with anorexia and loss of weigh. Clinically, we had multiple, hard, irregular, subcutaneous nodules, left supraclavicular lymph nodes, and a left, complete hemiparesis. Laboratory tests showed a DIC. A whole-body CT scan documented multiple lymph node, liver, subcutaneous, bone, and muscular metastases, a right femoral venous thrombosis, a left popliteal arterial thrombosis, and splenic and renal infarcts. The patient underwent an excisional biopsy of a subcutaneous lesion. Histology and immunohistochemistry confirmed the diagnosis of a metastasis from a high-grade AFP GC. Before starting any systemic treatment, the patient presented a massive intraventricular brain hemorrhage, quickly leading to his death.

**Conclusions:** We report a case of metastatic AFP GC associated with a DIC and multiple venous and arterial thromboses resulting in a fatal intracerebral hemorrhage. AFP GC is a distinctive and very difficult to diagnose tumor showing aggressive behavior and poor prognosis.

**Keywords:** alpha-Fetoproteins • Antineoplastic Agents • Stomach Neoplasms

**Full-text PDF:** <https://www.amjcaserep.com/abstract/index/idArt/928369>



1522



1



29



## Background

Alpha-fetoprotein-producing gastric cancer (AFPGC) is a rare tumor needing an accurate histological diagnosis [1,2]. It is a very aggressive cancer usually associated with lymph node and liver metastases at diagnosis and a poor prognosis [2,3].

The diagnosis of AFPGC commonly refers to a gastric cancer (GC) positive for AFP on immunohistochemistry, often associated with increased AFP plasma levels, but a few cases with a negative serological AFP have also been described [4].

Presently, there is no a standard treatment, and systemic chemotherapy remains the only validated opportunity for metastatic patients [1-26].

The overall incidence of tumor-associated disseminated intravascular coagulation (DIC) is 6.8%, the most common cancers being lung, breast, and prostate tumors [27]. The reported incidence rate for GC is ~1.6% [27,28]. Only a few cases have been reported in patients with AFPGC [29]. In the absence of treatment, the prognosis of these patients is poor [27].

We report a case of a patient with a metastatic AFPGC presenting an acute DIC leading to a severe brain hemorrhage that quickly caused his death.

## Case Report

A 50-year-old, White, non-smoker man was hospitalized in the Neurology Division for a recent left hemiparesis. He described a generalized osteo-articular pain and anorexia with a loss of weight of 10 kg, starting several weeks before. He had no relevant comorbidities. At the clinical examination, we found multiple, hard, irregular, subcutaneous nodules, left supraclavicular lymph nodes, and a left hemiparesis. Biological tests revealed a moderate normocytic-normochromic anemia (8.5 g/dL) and thrombocytopenia (70 G/L), low fibrinogen levels (0.6 g/L; 2 g/L < NV > 4 g/L), a prolonged prothrombin time at 28.8 seconds (NV < 13.4 seconds), elevated D-dimer (> 20.000 ng/ml; NV < 500 ng/ml) and fibrin degradation products levels (> 150 µg/ml), a perturbation of the liver function with transaminases (sGOT: 74 UI/L; NV < 45 UI/L; sGPT: 47 UI/L; NV < 45 UI/L), γ-GT (153 UI/L; NV < 55 UI/L) and alkaline phosphatases (166 UI/L; NV < 120 UI/L) augmentation, increased levels of LDH (3240 UI/L; NV < 250 UI/L), troponin I (451.6 pg/mL; NV < 19.8 pg/mL), and myoglobin (239 µg/L; 17 µg/L < NV < 106 µg/L). Hemostatic factors II and VII were normal but factors V and X were abnormally low at 34% (70% < NV < 150%) and 35% (70% < NV < 150%), respectively. According to the International Society of Thrombosis and Hemostasis DIC [27], a laboratory diagnosis of acute DIC was

made with a score > 5. Autoantibodies (anti-cardiolipin, anti-β<sub>2</sub>glycoprotein, anti-DNA, anti-nuclear, anti-cytoplasmic and ANCA) were in the normal range. The serology for Lyme disease, syphilis, hepatitis, and HIV was negative. Tumor marker analysis documented high levels of the CA 19.9, CEA, and AFP, at 4751 UI/ml (NV < 46 UI/ml), 209 ng/ml (NV < 5 ng/ml), and 304 ng/ml (NV < 9 ng/ml), respectively. Brain magnetic resonance imaging (MRI) showed multiple ischemic lesions (Figure 1A, red arrows). The whole-body computed tomography (CT) scan revealed multiple lymph node, liver, subcutaneous (Figure 1B, red arrows), bone, and muscular metastases, a right femoral venous thrombosis, a left popliteal arterial thrombosis (Figure 1C, red circle), and splenic (Figure 1D, red circle) and renal infarcts (Figure 1E, red circle).

The patient underwent an excisional biopsy of a subcutaneous lesion. Subcutaneous nodules are easier to analyze than left supraclavicular lymph nodes and have a lower risk of complications. Histology showed a massive tumor infiltration with mixed, pleomorphic, and “signet ring” cells (Figure 1F). Immunohistochemistry showed tumor cells positive for CK7 and CK20 and focally positive for AFP (Figure 1G), and negative for TTF-1 and CDX2 according to the diagnosis of a metastasis from a high-grade AFPGC.

Before starting any systemic treatment, the patient presented a focal, partial, epileptic crisis with confusion. The brain CT scan confirmed the presence of a massive intraventricular brain hemorrhage (Figure 1H) quickly leading to the patient's death.

The patient did not receive any symptomatic treatment such as fresh frozen plasma or cryoprecipitate because his clinical condition quickly worsened. Based on the brain MRI showing multiple ischemic lesions and considering the high risk of bleeding, no anticoagulant treatment was administered during his stay in the Neurology Department.

## Discussion

AFP is an oncofetal glycoprotein that is often increased in hepatocellular carcinoma, yolk sac tumor, and teratoma, and in liver diseases, including hepatitis and cirrhosis [1].

AFPGC is a very uncommon tumor accounting for 1.5-7.1% of all GCs [2]. The first case was reported in the literature by Bourreille et al in 1970 [3].

The diagnosis of AFPGC is a challenge and it is based on the immunohistochemical positivity of GC cells for AFP [1-3]. High AFP plasma levels are often documented but a few cases with a negative serological AFP have also been described [4].



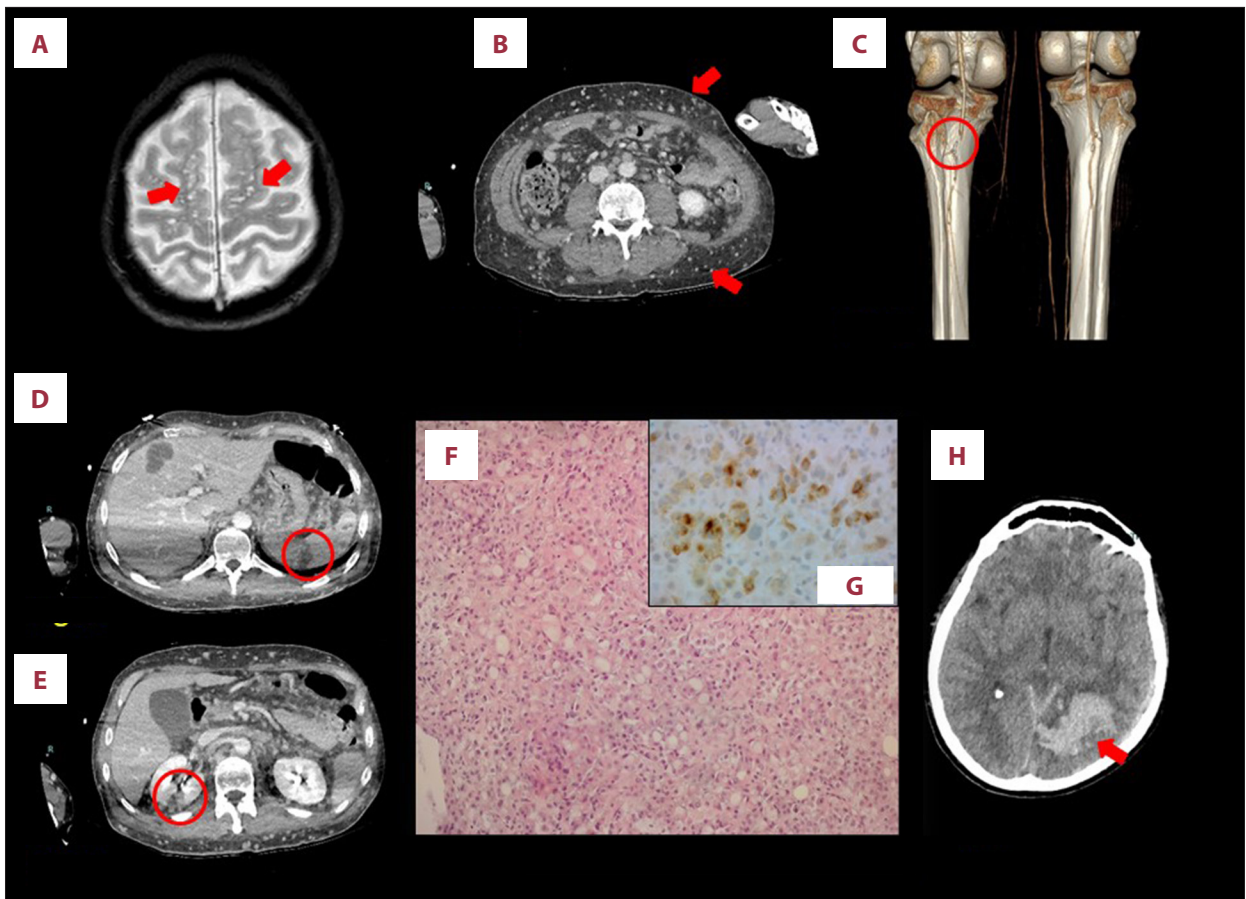

**Figure 1.** Magnetic resonance imaging (MRI), computed tomography (CT), histopathology, and immunohistochemistry in the diagnosis of a fulminant AFPGC in a 50-year-old man. **(A)** Brain MRI shows multiple ischemic lesions (red arrows). **(B)** CT imaging documents multiple and disseminated subcutaneous metastases (red arrows). **(C)** Computed tomography angiography (CTA) confirms a left popliteal artery thrombosis (red circle). **(D)** Abdominal CT imaging shows an infarction of the spleen (red circle). **(E)** Abdominal CT imaging shows a renal infarct (red circle). **(F)** Photomicrograph of the tumor histology reports pleomorphic malignant cells with ‘hepatoid’ appearance. Hematoxylin and eosin (H&E). Magnification  $\times 10$ . **(G)** Photomicrograph of the immunohistochemistry for alpha-fetoprotein (AFP) shows focally positive staining of malignant cells. Magnification  $\times 40$ . **(H)** Brain CT documents a massive intraventricular brain hemorrhage (red arrows).

Two hypotheses have been postulated to explain this entity [5-9]. The first is based on the de-differentiation of gastric tumor cells in fetal gut and yolk sac cells with the overexpression of some oncofetal genes, such as SALL4, that is closely associated with AFP expression in AFPGC [7]. Other authors suggest a potential role of the regeneration or proliferation of liver cells around liver metastases producing AFP, but this process is not exclusive of AFPGC [5-9].

Histologically, Motoyama et al proposed 3 different sub-types: the hepatoid (the most common type), the fetal gastrointestinal, and the yolk sac-like tumor [10]. However, in addition to these 3 sub-types, another classification highlights a fourth mixed type [11].

The hepatoid and the yolk sac tumor-like type are supposed to derive from a metaplastic transformation of a common poorly

differentiated medullary adenocarcinoma, whereas the fetal gastrointestinal type probably represents a common tubular adenocarcinoma imitating a fetal gastrointestinal epithelium [10].

In a recent Chinese study, 9 patients showed serum levels of AFP  $< 100 \mu\text{g/L}$  and 29 (64.4%) had a tumor positive for AFP at immunohistochemistry [12]. Histologically, there were 25 (55.6%) cases of hepatoid type, 12 (26.7%) of fetal gastrointestinal type, 2 (4.4%) of yolk sac tumor type, and 6 (13.3%) of mixed type. Serum AFP levels were not significantly correlated with the histologic type. AFPGC patients often showed an advanced tumor stage and a poorer prognosis as compared to negative GC ones [12].

AFPGC presents a biological and clinical aggressiveness and it is usually associated with liver and lymph node metastases [2-12]. The poorly differentiated sub-type is commonly diagnosed in

the antrum and in younger patients [13]. Histologically, AFPGC shows an increased proliferation index, neovascularization, and less cell apoptosis compared with AFP-negative GC [13].

The prognosis remains extremely poor [2-12]. The median overall survival (OS) is significantly shorter as compared to other GCs [10-12]. Liver metastases are usually diffuse and associated with an OS of less than 1 year [2-12]. The prognosis of AFPGC is strictly related to the tumor size and infiltration, the presence of lymphatic/vascular tumor invasion [14] and liver metastases, the pathological stage, and the expression of p21 [15].

In a recent study evaluating 82 AFPGC patients, a synchronous metastatic cancer was found in 29.27% of patients at diagnosis and the serum AFP level was significantly associated with tumor differentiation [1]. Histologically, 34.55% of these patients presented a hepatoid type, 58.18% had a fetal gastrointestinal type, 9.09% had a yolk sac tumor-like type, and 14.55% had a mixed type. The OS was 42.02 months and the 3-year cumulative survival rate was 53.13%. The prognosis was associated with age, TNM staging classification, serum AFP level, and surgical treatment [1].

Even if several molecular factors such as Ki-67, c-Mesenchymal-to-Epithelial transition (c-MET), Vascular Endothelial Growth Factor-C (VEGF-C), Signal Transducer and Activator of transcription 3 (STAT3), and Hepatocyte Growth Factor (HGF) seem to play an important role in the biological aggressiveness of this tumor [16-18], the exact mechanism is still unclear.

He et al found a strong correlation between tumor overexpression of X-linked Inhibitor of Apoptosis (XIAP) and Insulin-like Growth Factor (IGF)-I $\beta$  and poor prognosis in AFPGC patients [19]. Based on a risk model including XIAP and IGF-I $\beta$  tumor expression and TNM stage, AFPGC was classified into 2 subgroups with a different prognosis [19].

## References:

1. He R, Yang Q, Dong X, et al. Clinicopathologic and prognostic characteristics of alpha-fetoprotein-producing gastric cancer. *Oncotarget*, 2017;8(14):23817-30
2. Gong W, Su Y, Liu A, et al. Clinical characteristics and treatments of patients with alpha-fetoprotein producing gastric carcinoma. *Neoplasia*, 2018;65(3):326-30
3. Bourreille J, Metayer P, Sauger F, et al. Existence of alpha fetoprotein during gastric-origin secondary cancer of the liver. *Presse Med*, 1970;78:1277-78
4. Hirasaki S, Tanimizu M, Tsuzuki T, et al. Seronegative alphafetoprotein-producing early gastric cancer treated with endoscopic mucosal resection and additional surgery. *Intern Med*, 2004;43:926-30
5. Xie Y, Zhao Z, Li P, et al. Hepatoid adenocarcinoma of the stomach is a special and easily misdiagnosed or missed diagnosed subtype of gastric cancer with poor prognosis but curative for patients of pN0/1: The experience of a single center. *Int J Clin Exp Med*, 2015;8:6762-72
6. Liu X, Cheng Y, Sheng W, et al. Analysis of clinicopathologic features and prognostic factors in hepatoid adenocarcinoma of the stomach. *Am J Surg Pathol*, 2010;34:1465-71
7. Ushiku T, Shinozaki A, Shibahara J, et al. Sall4 represents fetal gut differentiation of gastric cancer, and is diagnostically useful in distinguishing hepatoid gastric carcinoma from hepatocellular carcinoma. *Am J Surg Pathol*, 2010;34:533-40
8. Shibata Y, Sato K, Kodama M, Nanjyo H. Alpha-fetoprotein-producing early gastric cancer of the remnant stomach: Report of a case. *Surg Today*, 2007;37:995-99
9. Lew DH, Jung WT, Kim HJ, et al. Clinicopathological characteristics and prognosis of alpha-fetoprotein producing gastric cancer. *Korean J Gastroenterol*, 2013;62:327-35
10. Motoyama T, Aizawa K, Watanabe H, et al.  $\alpha$ -Fetoprotein producing gastric carcinomas: A comparative study of three different subtypes. *Acta Pathol Jpn*, 1993;43:654-61
11. Liu X, Cheng Y, Sheng W, et al. Clinicopathologic features and prognostic factors in alpha-fetoprotein-producing gastric cancers: Analysis of 104 cases. *J Surg Oncol*, 2010;102:249-55

In case of serological AFP overexpression, this marker could be useful for evaluating response to treatment and tumor recurrence [2].

Presently, in the absence of a validated standard treatment, the systemic chemotherapy used for the average GC patient is usually administered [2]. Radical surgery is the standard treatment for resectable patients [20]. Several studies confirmed a potential efficacy of the adjuvant chemotherapy regardless of the stage [2]. In addition to the usual protocols including 5-fluorouracil, cisplatin and irinotecan, S-1 showed promising results in Asian patients [21]. The efficacy of chemotherapy is probably related to the different sub-type [2]. Diffuse AFPGC seems to benefit more from paclitaxel, S-1, and irinotecan [2]. Several case reports showed moderate activity of sorafenib, afatinib, and trastuzumab [22-25]. Considering the different tumor expression of the Solute Carrier Transporters (SLC) of AFTGC compared to conventional GC, Shimakata et al hypothesized a potential activity of a gemcitabine/fluoropyrimidine combination chemotherapy [26].

## Conclusions

In our case, the patient presented with a metastatic AFPGC associated with a DIC causing multiple venous/arterial thromboses and massive brain bleeding, quickly leading to his death. AFPGC is a distinctive and very difficult to diagnose tumor showing an aggressive behavior and a poor prognosis.

## Conflict of Interest

None.

12. Liu X, Yang M, Gao J, et al. [Clinicopathologic features and prognosis of 51 patients with alpha-fetoprotein-producing gastric cancer.] *Zhonghua Zhong Liu Za Zhi*, 2015;3:231-34 [in Chinese]
13. Koide N, Nishio A, Igarashi J, et al. Alpha-fetoprotein-producing gastric cancer: Histochemical analysis of cell proliferation, apoptosis and angiogenesis. *Am J Gastroenterol*, 1999;94:1658-63
14. Wen S, Liu Z, Hu X. [Clinical features and prognostic analysis of  $\alpha$ -fetoprotein positive gastric cancer.] *Zhonghua Wei Chang Wai Ke Za Zhi*, 2016;19:67-70 [in Chinese]
15. Liu X, Yu H, Cai H, Wang Y. Expression of CD24, p21, p53, and c-myc in alpha-fetoprotein-producing gastric cancer: Correlation with clinicopathologic characteristics and survival. *J Surg Oncol*, 2014;109:859-64
16. Kamei S, Kono K, Amemiya H, et al. Evaluation of VEGF and VEGF-C expression in gastric cancer cells producing alpha-fetoprotein. *J Gastroenterol*, 2003;38:540-47
17. Amemiya H, Kono K, Takahashi A, et al. c-Met expression in a gastric cancer cell line producing alpha-fetoprotein. *Surg Today*, 2004;34:115-22
18. Jia Y, Liu D, Xiao D, et al. Expression of AFP and STAT3 is involved in arsenic trioxide-induced apoptosis and inhibition of proliferation in AFP-producing gastric cancer cells. *PLoS One*, 2013;8:e54774
19. He L, Ye F, Qu L, et al. Protein profiling of alpha-fetoprotein producing gastric adenocarcinoma. *Oncotarget*, 2016;7:28448-59
20. Baek SK, Han SW, Oh DY, et al. Clinicopathologic characteristics and treatment outcomes of hepatoid adenocarcinoma of the stomach, a rare but unique subtype of gastric cancer. *BMC Gastroenterol*, 2011;11:56-62
21. Fang Y, Wang L, Yang NR, et al. Successful multimodal therapy for an  $\alpha$ -fetoprotein-producing gastric cancer patient with simultaneous liver metastases. *Oncol Lett*, 2015;10:3021-25
22. Nishiwada S, Watanabe A, Yoshikawa T, et al. [A case of AFP-producing gastric cancer with peritoneal metastasis treated effectively with chemotherapy, mainly using S-1 and trastuzumab.] *Gan To Kagaku Ryoho*, 2013;40:511-14 [in Japanese]
23. Kim C, Lee JL, Choi YH, et al. Phase I dose-finding study of sorafenib in combination with capecitabine and cisplatin as a first-line treatment in patients with advanced gastric cancer. *Invest New Drugs*, 2012;30:306-15
24. Li J, Qin S, Xu J, et al. Apatinib for chemotherapy refractory advanced metastatic gastric cancer: Results from a randomized, placebo controlled, parallel arm, phase II trial. *J Clin Oncol*, 2013;31:3219-25
25. Amano L, Sawai N, Mizuno C, et al. [A case of HER-2-positive and AFP-producing gastric cancer successfully treated by trastuzumab/docetaxel/S-1 combination therapy.] *Gan To Kagaku Ryoho*, 2012;39:2541-44 [in Japanese]
26. Shimakata T, Kamoshida S, Kawamura J, et al. Immunohistochemical expression profiles of solute carrier transporters in alpha-fetoprotein-producing gastric cancer. *Histopathology*, 2016;69:812-21
27. Wada H, Thachil J, Di Nisio M et al, The Scientific Standardization Committee on DIC of the International Society on Thrombosis Haemostasis: Guidance for diagnosis and treatment of DIC from harmonization of the recommendations from three guidelines. *J Thromb Haemost*. 2013;11:761-67
28. Sallah S, Wan JY, Nguyen NP, et al. Disseminated intravascular coagulation in solid tumors: Clinical and pathologic study. *Thromb Haemost*, 2001;86:828-33
29. Foo KF, Tan CK, Wong KK, et al. A case of alpha-fetoprotein-producing gastric cancer. *Ann Acad Med Singap*, 2001;30(1):58-61