

Variation and significance of secretory immunoglobulin A, interleukin 6 and dendritic cells in oral cancer

SUXIN ZHANG, XIN ZHANG, KE YIN, TIANKE LI, YANG BAO and ZHONG CHEN

Department of Stomatology, The Fourth Hospital of Hebei Medical University, Shijiazhuang, Hebei 050011, P.R. China

Received March 7, 2016; Accepted December 2, 2016

DOI: 10.3892/ol.2017.5703

Abstract. The present study aimed to determine changes in the concentration of secretory immunoglobulin A (SIgA) and interleukin 6 (IL-6) in the saliva of patients with oral cancer, to evaluate the abnormal expression of cluster of differentiation (CD) 1a, CD83, CD80 and CD86 on dendritic cells (DCs) of oral cancer tissues and to discuss the interaction between SIgA, IL-6 and DCs in oral cancer. A total of 40 patients between 27 and 70 years of age, median age 52 years, with primary oral cancer were enrolled in the present study, and a group of 20 healthy male and female volunteers was used as the control group. The concentration of SIgA and IL-6 in the saliva of the preoperative patients was determined by ELISA. The expression levels of CD1a, CD83, CD80 and CD86 were detected by immunohistochemistry and flow cytometry, which was performed on histopathological sections from paraffin-embedded tumor and corresponding adjacent control tissues. The specimens were assessed using the semi-quantitative immunoreactive score (IRS). The concentration of SIgA in the saliva from patients with oral cancer decreased, whereas the IL-6 level significantly increased compared with the control subjects ($P < 0.05$). In addition, the decrease of SIgA level and increase of IL-6 level exhibited a negative correlation ($r = -0.543$, $P < 0.05$). According to the IRS score, the expression levels of CD1a, CD83, CD80 and CD86 in the cancer tissue were lower than the expression levels of the control group ($P < 0.05$). Furthermore, the expression of CD80 and CD86 exhibited no correlation with histological grade or pathological type ($P > 0.05$), but exhibited a negative correlation with clinical stage and lymph node metastasis ($P < 0.05$). The concentration of SIgA and IL-6 in saliva may be used as an auxiliary diagnostic indicator for oral cancer. The detection of CD80 and CD86 expressed on DCs in oral cancer tissue may be useful for the diagnosis and evaluation of the prognosis of tumors. The present study hypothesized that the use of SIgA

vaccines or IL-6 inhibitors may be useful for reversing the immune deficiency associated with DCs in oral cancer.

Introduction

Oral cancer is the sixth most common type of human cancer in the world, with an incidence of ~300,300 per year (1). Although significant progress has been made on multidisciplinary collaboration and systemic treatment, the long-term survival rates and quality of life of patients remain poor (2). The main cause for the poor prognosis of oral cancer is the high local recurrence rate associated with this type of cancer (3). The development of effective methods to prevent the repeated invasion of cancer cells, inhibiting the proliferative phase is therefore required. Immune status has been revealed to serve an important role in interfering with tumor progression, and dendritic cells (DCs), the most efficient type of antigen presenting cells, have become the focus of investigation into immune regulation (4). The regulatory cytokines of DCs, such as interleukin (IL)-6, IL-2 and IL-10, serve important roles in maintaining mucosal homeostasis (5).

Human saliva may be used for the diagnosis of various pathological states. Secretory immunoglobulin A (SIgA), as a prominent antibody in saliva, possesses an important reference value in local mucosal immunity. The SIgA molecule, a heterodimer, is composed of 2 IgA monomers, each containing 2 light chains and 2 heavy chains, 1 J chain and 1 secretory component (SC) (6). SIgA exhibits the characteristics of long stability and high detection rate in saliva, which can reflect the immune state of the oral cavity (7). As the main factor in the process of mucosal response (8), SIgA has been found to exhibit cooperation with DCs *in vitro*, and IL-6 may be associated with the changes of SIgA and DCs (9).

The present study investigated the levels of SIgA and IL-6 and changes with respect to DC surface markers during tumor mass formation, and explored the association between the aforementioned changes and the clinical and pathological features of oral tumors. The association between SIgA and IL-6 in the saliva of patients with oral cancer was examined, and the influence of SIgA and IL-6 on DCs was suggested.

Materials and methods

Patients and tissues. The patients with oral cancer were all inpatients for surgical treatment in the Fourth Hospital

Correspondence to: Dr Zhong Chen, Department of Stomatology, The Fourth Hospital of Hebei Medical University, 361 Zhongshan E Road, Shijiazhuang, Hebei 050011, P.R. China
E-mail: 649589734@qq.com

Key words: oral cancer, salivary secretory immunoglobulin A, interleukin 6, dendritic cell, tumor immunity

of Hebei Medical University, Hebei, China, between June 2010 and December 2011. The characteristics of the patients are shown in Table I. Unstimulated saliva (3 ml) from each patient was collected prior to therapy. The saliva was centrifuged at 1,500 x g for 30 min at 4°C, and the supernatant was preserved in a refrigerator at -80°C. The cancer and corresponding adjacent control tissues were obtained from the surgery. The tissues were divided into two parallel sections. The first section was immediately ground into single-celled levitation liquid according to previous protocol (10) until flow cytometry detection. The other section was fixed in formalin and embedded into paraffin. Histological typing of the tumor tissues was carried out on the basis of resected specimens in the Department of Pathology, Hebei Medical University, Shijiazhuang, China. The present study was approved by the Ethics Committee of Hebei Cancer Institute, Hebei, China, and informed consent was obtained from all the recruited patients.

SigA and IL-6 immunoassay. The concentration of SIgA and IL-6 in saliva was measured with the SIgA and IL-6 Quantikine ELISA (DB-100; R&D Systems, Inc., Minneapolis, MN, USA) following the protocol of the manufacturer. The samples were incubated in duplicate on microtiter plates coated with anti-SIgA monoclonal antibody (cat. no. 11137A12) or anti-IL-6 (cat. no. 11134A09) antibodies (both R&D Systems, Inc.) for 2 h at room temperature. The plates were then washed with the washing buffer of the ELISA kit to remove the unbound antibodies. Subsequent to the incubation at 25°C for 60 min of the conjugate solution, horseradish peroxidase-conjugated reagent, and the biotin solution of the ELISA kit was added. Color development was stopped subsequent to 20-25 min, depending on the assay (11). The ELISA assay results were read using a VersaMax microplate spectrophotometer (Molecular Devices, LLC, Sunnyvale, CA, USA) set at 450 nm.

Immunohistochemical staining (IHC). The expression levels of cluster of differentiation (CD)1a, CD83, CD80, and CD86 were determined by the immunostaining method, which was performed on parallel histopathological sections from paraffin-embedded tumor sections and corresponding adjacent control tissues. The tissue sections were deparaffinized in xylene, rehydrated in graded alcohol and washed in water. Endogenous peroxidase activity was blocked with H₂O₂ treatment. Antigen retrieval was achieved by incubation in 10 mM boiling sodium citrate buffer for 15 min and non-specific binding was blocked by treating the sections with 1.5% horse serum (cat. no. 13011-8611; Hangzhou Biotechnology Co., Ltd., Hangzhou, China) for 10 min. Monoclonal antibodies specific for CD1a (cat. no. BA-2731; dilution, 1:100), CD83 (cat. no. BS-2519R; dilution, 1:100), CD80 (cat. no. BS-1479R; dilution, 1:100), and CD86 (cat. no. BS-1035R; dilution, 1:100) were obtained from Beckman Coulter, Inc., Brea, CA, USA. The slides were incubated with primary antibodies at 4°C overnight. The VECTASTAIN ABC kit was used for the final staining (cat. no. 948868A; Vector Laboratories, Inc., Beijing, China). The compound 3,3'-diaminobenzidine (Sigma-Aldrich; Merck Millipore, Billerica, MA, USA) was used as the chromogen. The slides were counterstained with hematoxylin. For the negative control, the primary antibody was replaced with mouse IgG (Beckman Coulter, Inc.), and slides with control

Table I. Characteristics of the patients.

Clinical feature	No. of patients
Gender	
Male	18
Female	22
Age (years)	
Maximum	70
Minimum	27
Median	52
Clinical stages	
Phases I, II	26
Phase III, IV	14
Pathological type	
Squamous cell carcinoma	30
Adenocarcinoma	10
Lymphatic metastasis	
Yes	11
No	29

oral mucosa were used as the positive control. Each immunoreactive endothelial cell cluster in contact with the selected field was counted as an individual vessel. The specimens were assessed using the semi-quantitative immunoreactive score (IRS). The IRS was calculated by multiplying the staining intensity (0, no staining; 1, weak staining; 2, moderate staining; and 3, strong staining) by the percentage of positively stained cells (0, <10% cells stained; 1, 11-50% cells stained; 2, 51-80% of cells stained; and 3, >81% cells stained). The criterion for positive staining was an IRS score of ≥ 2 (12).

Flow cytometry. Formalin-fixed and fresh tissues were cut into sections, rubbed gently with plastic forceps and rinsed with physiological saline. The suspension was filtered with a 300-mesh copper grid to remove the block, and the cell suspension was centrifuged at 150 x g for 2 min. The cells (1x10⁶/ml) were collected and washed twice in PBS. A flow cytometer (Epics-XL II; Beckman Coulter, Inc.) was used to determine the cell surface expression of CD1a, CD83, CD86 and CD80 according to previous protocol (13,14). Briefly, mononuclear cells were stained using monoclonal antibodies to CD1a, CD83, CD86, CD80 (Beckman Coulter, Inc., Brea, CA, USA) and appropriate IgG isotype controls. Cells were kept at 4°C for 30 min, and filtered using a 500-mesh copper grid. The samples were analyzed using a FACSCalibur cytometer and CellQuest Pro software (version 5.1; BD Biosciences, Franklin Lakes, NJ, USA).

Statistical analysis. Statistical analysis was performed using SPSS 13.0 software (SPSS, Inc., Chicago, IL, USA). χ^2 , Fisher's exact and unpaired *t*-tests were performed according to the data to assess the statistical significance of differences and compare categorical associations. A two-sided *t*-test was used to determine the significance, with *P*<0.05 considered to indicate a statistically significant difference.

Table II. Expression of CD1a, CD83, CD80 and CD86 in oral cancer and control tissues.

Surface molecule	Oral tissue			Control tissue			χ^2	P-value
	-n	+n	Positive rate %	-n	+n	Positive rate %		
CD1a	17	23	57.5	2	18	90.0	6.508	0.011
CD83	19	21	52.5	4	16	80.0	4.266	0.039
CD80	18	22	55.0	2	18	90.0	7.35	0.007
CD86	17	23	57.5	3	17	85.0	4.538	0.033

CD, cluster of differentiation.

Results

Levels of SIgA and IL-6 in the saliva. The concentration of SIgA in the saliva of patients with oral cancer was significantly lower than the concentration of the control group (83.40 ± 8.25 vs. $97.47 \pm 5.10 \mu\text{g/l}$; $t = -6.875$, $P < 0.01$). By contrast, the concentration of IL-6 in the saliva of patients with oral cancer was significantly higher than the concentration of the control group (4.86 ± 1.02 vs. $1.33 \pm 0.05 \mu\text{g/l}$; $t = 15.422$, $P < 0.01$). Furthermore, the concentration of SIgA in the saliva of patients exhibited a negative correlation with the concentration of IL-6 ($r = -0.543$, $P < 0.01$). The present study found no correlation between the concentrations of SIgA and IL-6 and patient-associated parameters such as clinical stage, pathological type, histological grade and lymph node metastasis prior to treatment (Fig. 1).

Expression of CD1a, CD83, CD80 and CD86 on DCs. The DCs exhibited irregular shapes and contained dendritic processes, and staining of the surface molecules CD1a, CD83, CD80 and CD86 was detected in the cytoplasm and nuclei. The DCs were mainly located in the basal and spine layers and were distributed uniformly in the control oral mucosa epithelium, whereas the DCs scattered in the cancer tissue and numerous dendritic processes were communicating with the cancer cells (Fig. 2). The frequency of positive expression of CD1a and CD83 in the tumor tissue was 57.5% (23/40) and 52.5% (21/40), respectively, whereas 90.0% (18/20) and 80.0% (16/20) corresponding control tissue showed a positive expression of CD1a and CD83 (both $P < 0.05$). The frequency of positive expression of CD80 and CD86 in the tumor tissue was 55.0% (22/40) and 57.5% (23/40), respectively, whereas 90.0% (18/20) and 85.0% (17/20) corresponding control tissues showed positive expression of CD80 and CD86 (both $P < 0.05$; Table II).

Expression of DCs markers and their correlation with clinicopathological parameters. As assessed by flow cytometry, the percentages of CD1a and CD83 positive cells in the tumor tissue were 22.28 ± 7.93 and $2.09 \pm 1.18\%$, respectively, a significant decrease compared with the controls (30.46 ± 6.79 and $10.13 \pm 5.99\%$, respectively; both $P < 0.05$). The percentages of CD80 and CD86 positive cells in the tumor tissue were 6.37 ± 3.23 and $18.35 \pm 6.02\%$, respectively, which was also a significant decrease compared with the controls (15.17 ± 4.94 and $31.77 \pm 5.23\%$, respectively; both $P < 0.05$; Fig. 3).

Fig. 4 shows that there was no significant correlation between tumor characteristics such as the clinical stage, pathological type, histological grade and lymph node metastasis and the expression of CD1a and CD83 in the tumor tissue (both $P > 0.05$). However, although the expression of CD80 and CD86 exhibited no association with the pathological type and histological grade of the tumor tissue (both $P > 0.05$), the expression of CD80 and CD86 was associated with the clinical stage ($r = -0.625$ and $P = 0.020$, $r = -0.610$ and $P = 0.041$, respectively) and lymph node metastasis ($r = -0.613$ and $P = 0.036$, $r = -0.594$ and $P = 0.024$, respectively) of the tumor tissue. Thus, as the correlation analysis illustrated, the expression of CD80 and CD86 was negatively correlated with the lymph node metastasis and clinical stage of the tumor tissue (Fig. 4).

Discussion

Oral cancer is one of the common malignant types of tumor in the head and neck, which includes tongue, gum, buccal, mouth and palate carcinoma (15). Oral tumors are characterized by a high degree of malignancy, infiltration into adjacent tissues, lymph node metastasis and high recurrence rates (16). Although the current multidisciplinary collaborative therapy is progressing, the long-term survival rate of patients with oral cancer and the quality of life subsequent to treatment remain poor (17,18). The 5-year survival rate of patients with cervical lymph node metastasis is $< 40\%$ (19). Therefore, early diagnosis and screening of tumor markers requires investigation, with the present study providing preliminary data.

The results of the present study have demonstrated that the concentration of SIgA markedly decreased in the saliva of patients with oral cancer, while the concentration of IL-6 clearly increased, which exhibited no association with the clinical stage, histological grade, pathological type and lymph node metastasis. Shpitzer *et al* (20) reached a similar conclusion with respect to the reduction of SIgA in patients with cancer, revealing that the level of SIgA decreased by 45% in mixed saliva from patients with oral squamous cell carcinoma. SIgA is considered to be an exocrine secretion of the IgA antibody and serves a crucial role in mucosal immune system (21). The incidence of malignant tumors in patients with the congenital lack of SIgA has been found to be 20- to 50-fold higher compared with individuals that do not exhibit the congenital abnormality (22). The mucous membrane of the small intestine exhibits rare malignant tumors, of which

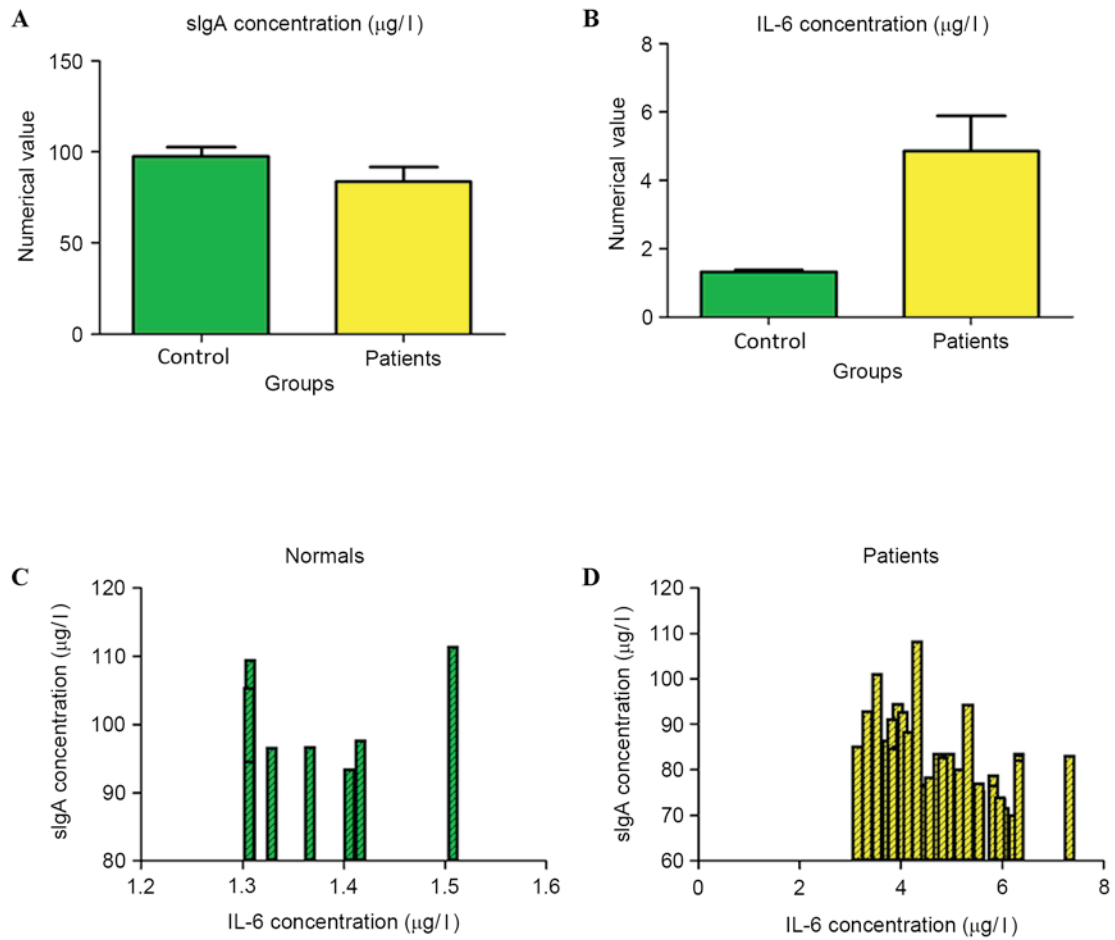

Figure 1. Comparison of SIgA and IL-6 levels in the saliva of control subjects and patients with oral cancer. (A) The concentration of SIgA in the saliva of patients with oral cancer was significantly lower compared with the control group. (B) The concentration of IL-6 in the saliva of patients with oral cancer was significantly higher compared with the control group. The association between SIgA and IL-6 concentration in the saliva of the (C) control group and (D) patients. The concentration of SIgA in the saliva of patients exhibited a negative correlation with the concentration of IL-6. SIgA, secretory immunoglobulin A; IL-6, interleukin 6.

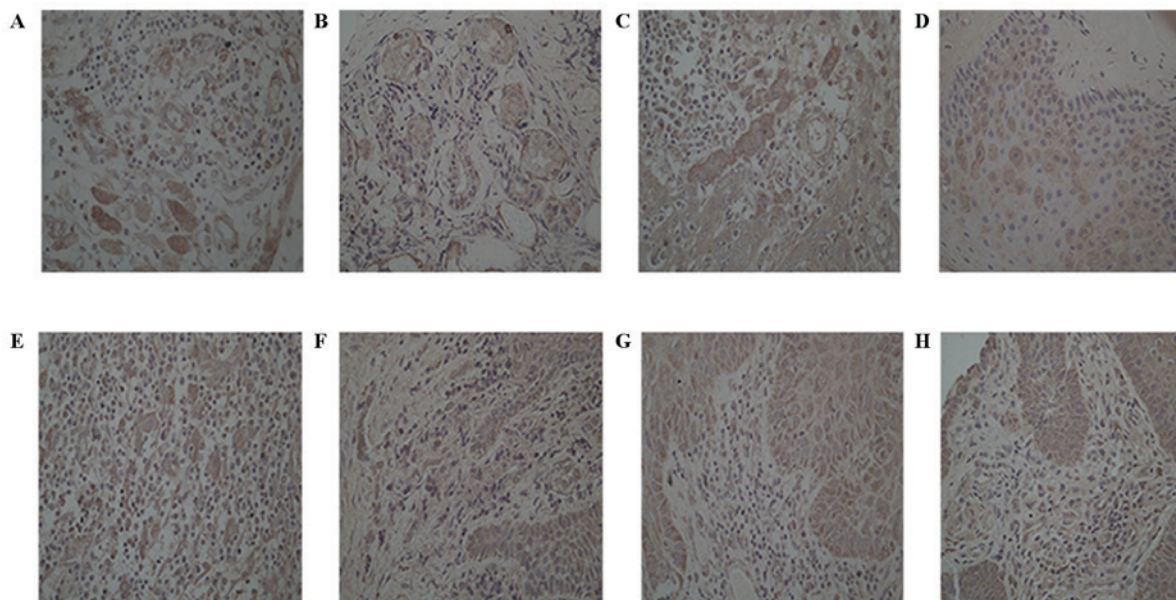

Figure 2. Staining of (A) CD1a in cancer tissue, (B) CD1a in control tissue, (C) CD83 in cancer tissue, (D) CD83 in control tissue, (E) CD80 in cancer tissue, (F) CD80 in control tissue (G) CD86 in cancer tissue and (H) CD86 in control tissue (magnification, $\times 400$). The majority of DCs were located in the basal and spinal layers and were distributed uniformly in control oral mucosa epithelium, whereas in the cancer tissue the DCs were scattered irregularly and numerous dendritic processes were communicating with cancer cells. CD80 and CD86 were stained brown in the cytoplasm and nuclei. CD, cluster of differentiation; DCs, dendritic cells.

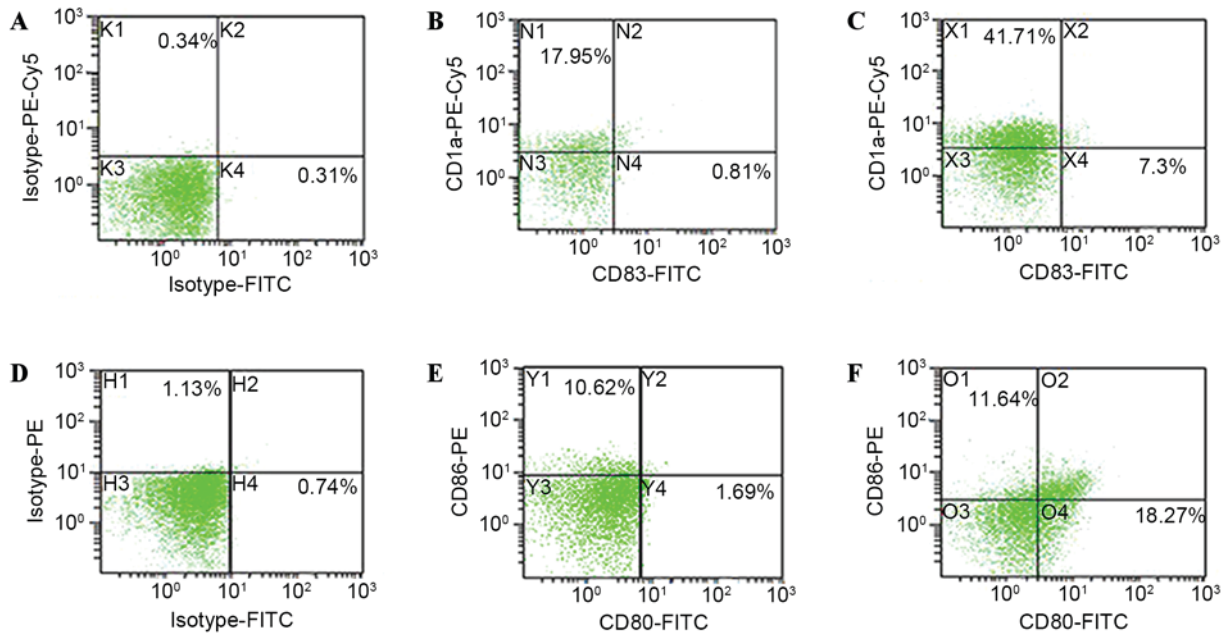

Figure 3. Expression of CD1a, CD83, CD80 and CD86 in control and oral cancer tissues. Flow cytometry analysis showed that percentage of CD1a, CD83, CD80 and CD86 positive cells was significantly lower in the cancer tissue compared with the control ($P < 0.05$). (A) CD1a and CD83 percentages of negative controls, (B) CD1a and CD83 percentages of patients, (C) CD1a and CD83 percentages of healthy individuals, (D) CD80 and CD86 percentages of negative controls, (E) CD80 and CD86 percentages of patients, (F) CD80 and CD86 percentages of healthy individuals. CD, cluster of differentiation; PE, phycoerythrin; FITC, fluorescein isothiocyanate; Cy5, cyanine.

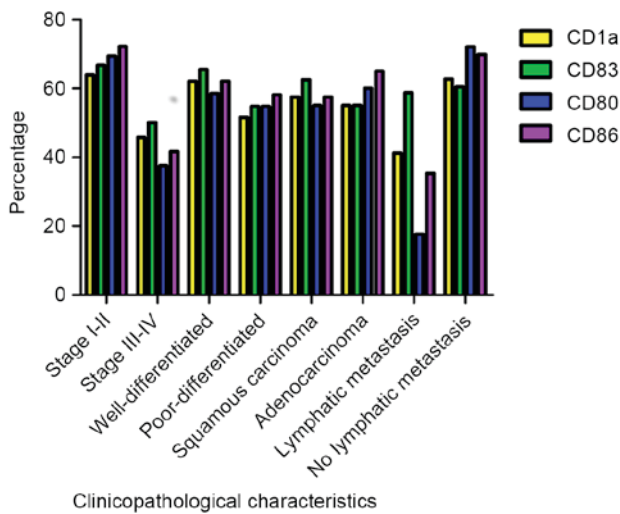

Figure 4. Association between the expression of CD1a, CD83, CD80 and CD86 in oral cancer tissues and different clinical pathological characteristics. No significant correlation was identified between tumor characteristics such as clinical stage, pathological type, histological grade and lymph node metastasis and the expression of CD1a and CD83. The expression of CD80 and CD86 was negatively correlated with lymph node metastasis and clinical stage, but exhibited no correlation with pathological type and histological grade. CD, cluster of differentiation.

one of the important factors is the secretion of IgA by >85% of the cells of the small intestine (23). The reduction in the level of SIgA in saliva subsequent to the occurrence of malignant tumors is not fully understood. The present study proposes that the extracellular hydrolysis of polymeric immunoglobulin receptor (PIgR) may be inhibited when tumors occur, and it is difficult for the SC of SIgA to connect with the

corresponding ligand. Therefore, the concentration of SIgA declines. The hypothesis of the present study is based on the findings of Johansen *et al* (24), who reported that PIgA secretion decreased in PIgR knockout mice, and as a result the level of SIgA in external secretions was significantly reduced. The mechanism for the decrease in the level of SIgA requires additional investigation.

IL-6 is a multifunctional cytokine, which serves different roles in different target cells, affecting the proliferation and differentiation of malignant cells during the occurrence and development of tumors (25-27). The data of the present study showed that the concentration of IL-6 in saliva increased markedly, consistent with the results from a multiplexed immunobead-based assay by Arellano-Garcia *et al* (28). Sato *et al* (29) proposed that IL-6 inactivates p53 by inhibiting p53 promoter activity, thereby affecting cell proliferation and apoptosis. Notably, the present study found a negative correlation between the level of SIgA and IL-6 in the saliva of patients with oral cancer, which indicates that during oral cancer occurrence and proliferation, the ability of abnormal cells to synthesize and secrete IL-6 is enhanced, whereas the ability to synthesize and secrete SIgA is inhibited. Previous studies also stated that IL-6 serves a key role in the localization of the effector site, terminal differentiation and the proliferation of plasma cells that secrete IgA in mucosal surfaces (30,31). A reduction in the level of SIgA weakens the ability of the protein to restrain and block antigens (32-34), therefore mucosal immunity is reduced and tumors appear. Additionally, the continuous production of IL-6 by the tumor cells accelerated abnormal proliferation and differentiation, thus the number of neoplasms increased. Therefore, it is theorized that SIgA and IL-6 may be used as auxiliary diagnostic indicators for oral cancer.

The second finding of the present study is associated with the immunodeficiency of DCs in oral cancer tissue and the abnormal expression of CD1a, CD83, CD80, and CD86. Among these markers, the expression of CD80 and CD86 exhibited a negative association with clinical stage and lymph node metastasis, which indicated that CD80 and CD86 detection may be useful for diagnosing and evaluating the prognosis of oral cancer. DCs, as the most potent type of antigen-presenting cell, express major histocompatibility complex (MHC) molecules and costimulatory molecules by capturing and processing antigens, prime initial T cells, initiate and regulate the immune response, and serve a key role in the induction of the antitumor response (35,36). The abnormal number and function of DCs in neoplasms is regarded as an important factor in the immune evasion of tumors (37). Being members of the immunoglobulin superfamily, CD80 and CD86 are present on DCs in the form of oligomers (38). When the T-cell receptor-CD3 on T cells binds to the MHC class II antigen peptide of DCs, the T cells become stimulated and activated via the participation of costimulatory molecules in the immune response (39). In the absence of costimulatory molecules such as CD86 and CD80, DCs cannot deliver antigens effectively to T cells, leading to immune tolerance (35). The present study demonstrated that the expression levels of CD80 and CD86 were lower in the tissues of patients with advanced-stage cancer, which indicates that the lack of costimulatory molecules may provide a key mechanism for tumor immune evasion. Additionally, the abnormal differentiation of antigen-presenting cells and the accumulation of tolerant DCs may be the foundation of immune deficiency. According to Soloff and Barratt-Boyes (40), the influence of mucosal DCs on the formation of IgA in B cells is one of the causes of immune tolerance.

The present study identified a deficiency of DCs in tumors and the accumulation of IL-6 in saliva. A previous study supports the hypothesis that the abnormal quantity and function of DCs are closely associated with the excessive secretion of IL-6 by tumor cells (41). When the body is in a pathological state, excessive IL-6 is secreted into the blood and body fluid, which inhibits the differentiation and maturation of DCs and maintains their immature state (42). When IL-6-specific monoclonal antibodies are neutralized, the function of DCs is restored (43).

The association between SIgA and DCs has been reported. The results of Bessa *et al* (44) indicated that lung mucosal DCs induce B cells to undergo a phenotypic conversion from IgM to IgA. DCs co-cultured with B and T cells promote the formation of SIgA (45). Mora *et al* (45) revealed that Peyer's patch DCs induce B cells to change the type of antibody they produce to IgA by secreting cytokines without relying on T cells. Therefore, it can be concluded that local DCs serve a unique role in the process of promoting the production of IgA.

Based on the results of present and previous studies, tumor cells and the associated cytokines such as IL-6 are hypothesized to inhibit the function of DCs via autocrine or paracrine signaling when cancer occurs, thus it is difficult for DCs to promote the generation of SIgA by inducing the B cell phenotype conversion, and subsequently immune evasion arises. If the concentration of SIgA the oral cancer environment is increased via the administration of sustained-release tablets or injecting a submucosal SIgA vaccine, IL-6 production may be suppressed and DC immune deficiency may be

partially reversed, thus preventing neoplasm development. Furthermore, neutralizing or reducing the concentration of IL-6 in the saliva may increase the level of SIgA and restore the function of DCs, therefore controlling the tumor. Although this hypothesis requires verification by additional studies, it provides a novel approach for clinical treatment.

However, certain issues remain. Although there are numerous advantages of biological indicators from saliva such as the stable composition, easy availability, noninvasive collection and repeated implementation (46), the detection index can be easily disturbed by factors such as inflammation, trauma, infection or mucosal lesion, which make clinical trials difficult to standardize and generate false positive results (47,48).

In conclusion, the present study has shown that the concentrations of SIgA and IL-6 in the saliva may be used as auxiliary diagnostic indicators for oral cancer. The detection of CD80 and CD86 in tissues contributed to diagnosis and evaluation of the prognosis of tumors. Additional studies are required to test and verify that a SIgA vaccine or IL-6 inhibitor can be useful in reversing DC immune deficiency in oral cancer.

Acknowledgements

The present study was supported by the Key Technology Research Program of the Health Department of Hebei (grant no., 20100127) and the Science and Technology Planning Project of Hebei (grant no., 11276103D-71).

References

1. Warnakulasuriya S: Global epidemiology of oral and oropharyngeal cancer. *Oral Oncol* 45: 309-316, 2009.
2. Casto BC, Sharma S, Fisher JL, Knobloch TJ, Agrawal A and Weghorst CM: Oral cancer in Appalachia. *J Health Care Poor Underserved* 20: 274-285, 2009.
3. Ogbureke KU, Weinberger PM, Looney SW, Li L and Fisher LW: Expressions of matrix metalloproteinase-9 (MMP-9), dentin sialophosphoprotein (DSPP), and osteopontin (OPN) at histologically negative surgical margins may predict recurrence of oral squamous cell carcinoma. *Oncotarget* 3: 286-298, 2012.
4. Reizis B: Classical dendritic cells as a unique immune cell lineage. *J Exp Med* 209: 1053-1056, 2012.
5. Nudel I, Elnekave M, Furmanov K, Arizon M, Clausen BE, Wilensky A and Hovav AH: Dendritic cells in distinct oral mucosal tissues engage different mechanisms to prime CD8 + T cells. *J Immunol* 186: 891-900, 2011.
6. Corthesy B: Recombinant immunoglobulin A: Powerful tools for fundamental and applied research. *Trends Biotechnol* 20: 65-71, 2002.
7. Zhongying Niu: Basal and clinical of Oral Immunology. World Book Inc 98-136, 2001.
8. Kotani Y, Shinkai S, Okamatsu H, Toba M, Ogawa K, Yoshida H, Fukaya T, Fujiwara Y, Chaves PH, Kakumoto K and Kohda N: Oral intake of *Lactobacillus pentosus* strain b240 accelerates salivary immunoglobulin A secretion in the elderly: A randomized, placebo-controlled, double-blind trial. *Immun Ageing* 7: 11, 2010.
9. Sato A, Hashiguchi M, Toda E, Iwasaki A, Hachimura S and Kaminogawa S: CD11b+ Peyer's patch dendritic cells secrete IL-6 and induce IgA secretion from naive B cells. *J Immunol* 171: 3684-3690, 2003.
10. Bin G, Kewu H and Jiajia L: Preparation of single cell suspension from r- abbit muscle VX2 tumor with scissors versus homogenate method. *Zhongguo zuzhi gongcheng yanjiu yu linchuang kangfu* 11: 8315-8317, 2007.
11. De Schutter H, Landuyt W, Verbeken E, Goethals L, Hermans R and Nuyts S: The prognostic value of the hypoxia markers CA IX and GLUT 1 and the cytokines VEGF and IL 6 in head and neck squamous cell carcinoma treated by radiotherapy+/-chemotherapy. *BMC Cancer* 5: 42, 2005.

12. Chen MF, Chen PT, Lu MS, Lin PY, Chen WC and Lee KD: IL-6 expression predicts treatment response and outcome in squamous cell carcinoma of the esophagus. *Mol Cancer* 12: 26, 2013.
13. Guo W, Dong Z, He M, Guo Y, Guo J, Chen Z, Yang Z and Kuang G: Aberrant methylation of thrombospondin-1 and its association with reduced expression in gastric cardia adenocarcinoma. *J Biomed Biotechnol* 2010: 721485, 2010.
14. Zhao Q, Zhang H, Li Y, Liu J, Hu X and Fan L: Anti-tumor effects of CIK combined with oxaliplatin in human oxaliplatin resistant gastric cancer cells in vivo and in vitro. *J Exp Clin Cancer Res* 29: 118, 2010.
15. Division of Oral and Maxillofacial Oncology; Chinese Society of Oral and Maxillofacial Surgery. The protocol of treatment guideline of oral and maxillofacial malignant neoplasms. *China J Oral Practical Stomatology* 8: 98-106, 2010.
16. Zhong LP, Zhang CP, Zhang ZY, *et al*: Survival analysis of 256 patients with oral cancer. *Chin J Clin Oncol* 42: 217-221, 2015.
17. Shin YS, Koh YW, Kim SH and Choi EC: Selective neck dissection for clinically node-positive oral cavity squamous cell carcinoma. *Yonsei Med J* 54: 139-144, 2013.
18. Reis PP, Waldron L, Perez-Ordóñez B, Pintilie M, Galloni NN, Xuan Y, Cervigne NK, Warner GC, Makitie AA, Simpson C, *et al*: A gene signature in histologically normal surgical margins is predictive of oralcarcinoma recurrence. *BMC Cancer* 11: 437, 2011.
19. Arellano-Garcia ME, Li R, Liu X, Xie Y, Yan X, Loo JA and Hu S: Identification of tetranectin as a potential biomarker for metastatic oral cancer. *Int J Mol Sci* 11: 3106-3121, 2010.
20. Shpitzer T, Bahar G, Feinmesser R and Nagler RM: A comprehensive salivary analysis for oral cancer diagnosis. *J Cancer Res Clin Oncol* 133: 613-617, 2007.
21. Brandtzaeg P: Role of secretory antibodies in the defence against infections. *Int J Med Microbiol* 293: 3-15, 2003.
22. Cai WQ and Wang BY: Digestive secretory IgA Practical immunocytochemis- and nucleic acid molecule hybridization techniques. Sichuan Science and Technology Publishing House, Chengdu, China, pp 190-230, 1994.
23. Cai WQ: Practical immunocytochemistry and nucleic acid molecule hybridization techniques. Sichuan Science and Technology Press, Chengdu, China, pp150-190, 1994.
24. Johansen FE, Braathen R and Brandtzaeg P: Role of j chain in secretory immunoglobulin formation. *Scand J Immunol* 52: 240-248, 2000.
25. Meng F, Yamagiwa Y, Ueno Y and Patel T: Over-expression of interleukin-6 enhances cell survival and transformed cell growth in human malignant cholangiocytes. *J Hepatol* 44: 1055-1065, 2006.
26. Wei LH, Kuo ML, Chen CA, Cheng WF, Cheng SP, Hsieh FJ and Hsieh CY: Interleukin-6 in cervical cancer: The relationship with vascular endothelial growth factor. *Gynecol Oncol* 82: 49-56, 2001.
27. Spiotto MT and Chung TD: STAT3 mediates IL-6-induced growth inhibition in the human prostate cancer cell line LNCap. *Prostate* 42: 88-89, 2000.
28. Arellano-Garcia ME, Hu S, Wang J, Henson B, Zhou H, Chia D and Wong DT: Multiplexed immunobead-based assay for detection of oral cancer protein biomarkers in saliva. *Oral Dis* 14: 705-712, 2008.
29. Sato J, Goto J, Murata T, Kitamori S, Yamazaki Y, Satoh A and Kitagawa Y: Changes in saliva interleukin-6 levels in patients with oral squamous cell carcinoma. *Oral Surg Oral Med Oral Pathol Oral Radiol Endod* 110: 330-336, 2010.
30. Ramsay AJ, Husband AJ, Ramshaw IA, Bao S, Matthaei KI, Koehler G and Kopf M: The role of interleukin-6 in mucosal IgA antibody responses in vivo. *Science* 264: 561-563, 1994.
31. Beagley KW, Bao S, Ramsay AJ, Eldridge JH and Husband AJ: IgA production by peritoneal cavity B cells is IL-6 independent: Implication for intestinal IgA responses. *Eur J Immunol* 25: 2123-2126, 1995.
32. Strugnell RA and Wijburg OL: The role of secretory antibodies in infection immunity. *Nat Rev Microbiol* 8: 656-667, 2010.
33. Mantis NJ and Forbes SJ: Secretory IgA: Arresting microbial pathogens at epithelial borders. *Immunol Invest* 39: 383-406, 2010.
34. Corthésy B: Secretory immunoglobulin A: Well beyond immune exclusion at mucosal surfaces. *Immunopharmacol Immunotoxicol* 3: 174-179, 2009.
35. Zou W: Immunosuppressive networks in the tumor environment and their therapeutic relevance. *Nat Rev Cancer* 5: 263-274, 2005.
36. Hao S, Bai O, Yuan J, Qureshi M and Xiang J: Dendritic cell-derived exosomes stimulate stronger CD8+CTL responses and antitumor immunity than tumor cell-derived exosomes. *Cell Mol Immunol* 3: 205-211, 2006.
37. Rutella S and Locatelli F: Targeting multiple-myeloma-induced immune dysfunction to improve immunotherapy outcomes. *Clin Dev Immunol* 2012: 196063, 2012.
38. Zhai SJ and Su CH: Immunomodulatory function and clinical application of B7-CD28 family. *Journal of Radiolimmunology* 21: 575 -578, 2008.
39. Li YK, Du JX, Lv ZH, *et al*: Research progress of CD80 and CD86 in tumor tissues and cells. *Journal of Chinese Physician* 17: 627-630, 2015.
40. Soloff AC and Barratt-Boyes SM: Enemy at the gates: Dendritic cells and immunity to mucosal pathogens. *Cell Res* 20: 872-885, 2010.
41. Ratta M, Fagnoni F, Curti A, Vescovini R, Sansoni P, Oliviero B, Fogli M, Ferri E, Della Cuna GR, Tura S, *et al*: Dendritic cells are functionally defective in multiple myeloma: The role of interleukin-6. *Blood* 100: 230-237, 2002.
42. Park SJ, Nakagawa T, Kitamura H, Atsumi T, Kamon H, Sawa S, Kamimura D, Ueda N, Iwakura Y, Ishihara K, *et al*: IL-6 regulates in vivo dendritic cell differentiation through STAT3 activation. *J Immunol* 173: 3844-3854, 2004.
43. Wang S, Hong S, Yang J, Qian J, Zhang X, Shpall E, Kwak LW and Yi Q: Optimizing immunotherapy in multiple myeloma: Restoring the function of patients' monocyte-derived dendritic cells by inhibiting p38 or activating MEK/ERK MAPK and neutralizing interleukin-6 in progenitor cells. *Blood* 108: 4071-4077, 2006.
44. Bessa J, Jegerlehner A, Hinton HJ, Pumpens P, Saudan P, Schneider P and Bachmann MF: Alveolar macrophages and lung dendritic cells sense RNA and drive mucosal IgA responses. *J Immunol* 183: 3788-3799, 2009.
45. Mora JR, Iwata M, Eksteen B, Song SY, Junt T, Senman B, Otipoby KL, Yokota A, Takeuchi H, Ricciardi-Castagnoli P, *et al*: Generation of gut-homing IgA-secreting B cells by intestinal dendritic cell. *Science* 314: 1157-1160, 2006.
46. Cheng B, Rhodus NL, Williams B and Griffin RJ: Detection of apoptotic cells in whole saliva of patients with oral premalignant and malignant lesions: A preliminary study. *Oral Surg Oral Med Oral Pathol Oral Radiol Endod* 97: 465-470, 2004.
47. Fraser CG: Inherent biological variation and reference values. *Clin Chem Lab Med* 42: 758-764, 2004.
48. Mankan AK, Lawless MW, Gray SG, Kelleher D and McManus R: NF-kappaB regulation: The nuclear response. *J Cell Mol Med* 13: 631-643, 2009.