# Access to the Skull Base - Maxillary Swing Procedure - Long Term Analysis

Gurudayal Singh Kalra, Manojit Midya, Mitesh Bedi

Department of Burns, Plastic and Reconstructive Surgery, SMS Medical College, Jaipur, Rajasthan, India

## **Abstract**

**Background:** Skull base is difficult to approach surgically due to its complex anatomy. A number of procedures that is endoscopic, microscopic, and open approaches have been used. The maxillary swing approach provides a wide exposure to the surgeon for better oncological clearance. **Patients and Methods:** A total of 62 patients with varied etiologies involving the skull base region were operated with maxillary swing procedure over a period of 15 years from 2001 to 2016 in plastic surgery department at a single institution. **Results:** There was no recurrence in the follow-up period. One patient had palatal fistula and one patient had mild nasal mucosal atrophy. None of the patients had malocclusion in the postoperative period. The minimum follow-up period was 24 months. **Conclusion:** Maxillary swing procedure provides excellent exposure to skull base, and most of the tumors involving this region can be effectively excised with minimal morbidity to the patient.

Keywords: Maxillary swing, skull base tumor, transfacial approach

## **B**ACKGROUND

Skull base is a region heralded by complex anatomy. The heterogeneity of tissues of the skull base makes it a bed for wide spectrum of benign and malignant lesions with variable prognoses.<sup>[1]</sup>

Anterior skull base is commonly involved with tumors due to its proximity to orbit, paranasal sinuses, and nasopharynx. Tumors arising from maxilla, nasopharynx, and ethmoid can easily involve the anterior skull base. In the middle skull base, tumors around the sphenoid are common. The main surgical methods of skull base access can be broadly described as pterional, frontolateral, transsphenoidal, and suboccipital lateral approaches. These surgical approaches mentioned here cover almost 95% of all skull base tumors. [2]

Combined craniofacial techniques for the resection of tumors of the anterior skull base was first described in 1963 by Ketcham *et al.*<sup>[3]</sup> As many of the skull base malignancies arise primarily from the nasal and paranasal regions, combined intracranial and extracranial access performed through transfacial incisions have gained popularity.<sup>[4]</sup>

Access this article online

Quick Response Code:

Website:

www.amsjournal.com

DOI:

10.4103/ams.ams\_5\_18

Despite the development of lesser invasive endoscopic techniques, [5] traditional open methods continue to be the cornerstone strategy in the extirpation of anterior and anterolateral skull base malignancies.

This article describes our experience with the zygomatico-maxillary osteotomy, often referred to as the maxillary swing procedure in accessing lesions at various levels of the cranial base and the parapharyngeal regions.

# PATIENTS AND METHODS

Between 2001 and 2016, 62 patients underwent resection of tumors located either in the cranial base or the parapharyngeal area through zygomatico-maxillary osteotomies, in the Department of Plastic Surgery, SMS Medical College and Hospital, Jaipur (Rajasthan, India). The surgical approach

Address for correspondence: Dr. Manojit Midya, F-27, Resident's Doctors Hostel, SMS Medical College, Jaipur - 302 004, Rajasthan, India. E-mail: manojitmidya@yahoo.com

This is an open access journal, and articles are distributed under the terms of the Creative Commons Attribution-NonCommercial-ShareAlike 4.0 License, which allows others to remix, tweak, and build upon the work non-commercially, as long as appropriate credit is given and the new creations are licensed under the identical terms.

For reprints contact: reprints@medknow.com

**How to cite this article:** Kalra GS, Midya M, Bedi M. Access to the skull base - Maxillary swing procedure - Long term analysis. Ann Maxillofac Surg 2018;8:86-90.

was decided after evaluation of tumor size, location, and the possibility of tumor resectability. The senior author (GSK) performed the transfacial approach in all cases, and the tumor resection was done.

### Surgical technique

A representative case example of left sided nasopharyngeal angiofibroma is described to elaborate the surgical technique. [Figures 1-4]. A Weber–Ferguson incision is given. Incision is deepened up to bone, and no elevation of skin flap is done from anterior maxillary wall. In orbit, dissection is done up to the infraorbital rim, and the periorbita of the floor of the orbit is elevated. Medially, lateral wall of nose is separated up to the bone. Extension to the nasal cavity is done as per requirement. Laterally, zygomatic arch and lateral orbital wall are exposed with the orbital contents separated from orbital wall, medial, and lateral orbital wall. The incision is continued to the midline of the upper lip and then to the midline gingiva between the central incisors. The mucoperiosteal incision on the hard palate is then made either in the midline (as practiced by the senior author in the initial 10 cases) or along the inner alveolar ridge in the subsequent cases till date [Figure 5]. The incision is extended till the junction of the hard and soft palates then it is turns laterally to run behind the maxillary tuberosity.

In the author's technique, drill holes are made, and preplating is done before doing the osteotomy to make refixation quick and accurate.

The osteotomies are planned so that:

- Osteotomy cuts do not damage vital structures
- Blood supply to the soft tissues remains intact

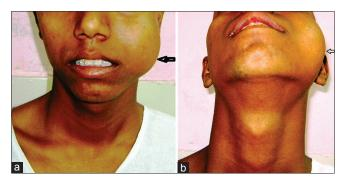

Figure 1: (a) Preoperative (Frontal view):- mass on the left cheek. (b) Preoperative (inferior view)

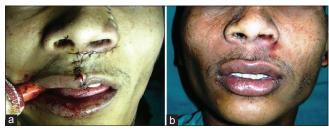

**Figure 3:** (a) Postoperative with skin sutures *in situ.* (b) Follow-up with nicely healed suture line

- Postoperative occlusion is maintained
- Technique is safe and repeatable and
- Refixation is stable.

## Osteotomy sites

Using an oscillating or reciprocating saw osteotomy is done at the following sites: [Figure 6]

• Just below the zygomatic frontal suture

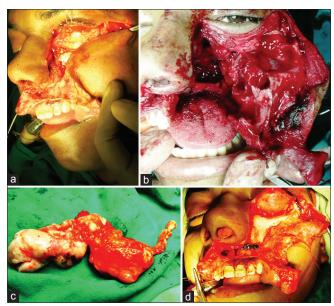

**Figure 2:** (a) Skin incision and soft-tissue dissection. (b) The complete maxillary swing. (c) Specimen. (d) Facial bone approximation with miniplates after completion of procedure

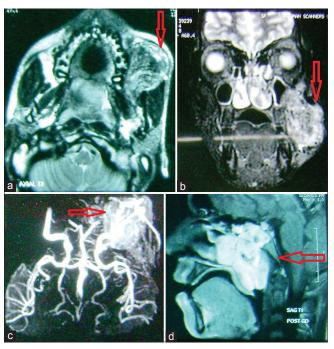

**Figure 4:** (a) Magnetic resonance imaging scan (axial section). (b) Magnetic resonance imaging scan (coronal section). (c) Magnetic resonance imaging angiography showing tumor blush. (d) Magnetic resonance imaging scan (sagittal section)

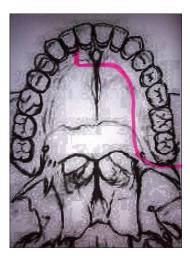

Figure 5: Palatal mucoperiosteal incision

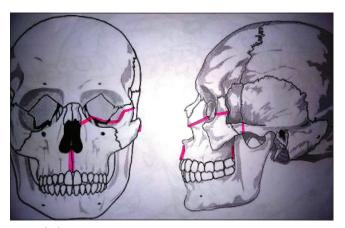

Figure 6: Osteotomy cuts

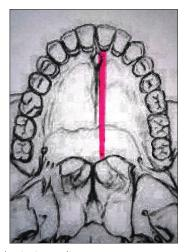

Figure 7: Palatal osteotomy site

- Zygomatic arch near the zygoma
- In the floor of the orbit extending to lateral orbital wall similar to Le-Fort III osteotomy
- Frontal process of maxilla below the lacrimal sac
- Upper alveolus between the central incisors/lateral and central incisor

Table 1: Tumor etiology	
Etiology	Number of patients
Angiofibroma	49
Nasopharyngeal carcinoma	5
Craniopharyngioma	4
Giant cell tumor	2
Tuberculoma	2

Table 2: Postoperative complications	
Complication	Number of patients
Infection	Nil
Occlusal disturbance	Nil
Mild atrophy of nasal mucosa	1
Bony absorption	Nil
Palatal fistula	1

• Palate in the center or paramedian, at a distance of 1 cm from the alveolar margin.

Bony cuts are made, and maxilla is separated from the pterygoid plates. Hard palate is cut in the center or along the alveolar margin [Figure 7]. It is to be emphasized that the mucoperiosteal incision on the hard palate and the osteotomy cut on the bony hard palate do not coincide for better flap approximation and augment wound healing.

Now, maxilla and zygoma can be mobilized laterally keeping skin and muscle attachments intact. This approach gives a good visualization of any pathology in the paranasal sinuses, ethmoid and sphenoid sinuses, and the nasopharynx. This approach enables the highly vascular tumors in this region to be excised with minimal blood loss due to excellent access.

After removal of the tumor, maxilla and zygoma are replaced to their original position and fixed with miniplates in the predrilled holes. The palatal incision is closed with absorbable sutures.

#### Fixation of osteotomy

Fixation is done using 2 mm titanium miniplates. Miniplates are used on.

- 1. Lateral wall of the orbit
- 2. Zygomatic arch
- 3. Upper alveolus
- 4. Nasomaxillary buttress.

Soft palate is repaired if divided and the skin and soft tissue incisions are closed in layers.

# RESULTS

A total of 62 patients were operated for various etiologies [Table 1] over a period of 15 years from 2001 to 2016. There were 54 male and 8 female patients in the age range of 15–49 years. The follow-up period was 24 months.

Postoperative complications included mild atrophy of nasal mucosa in one patient and one patient developed palatal fistula. None of the patients had any postoperative occlusal disturbance as per the Angle's classification of malocclusion criteria [Table 2].

### DISCUSSION

The location and nature of the tumor are the most important determinants in deciding the surgical approach to the tumor. The tumors involving the anterior skull base region could be intracranial or extracranial with intracranial extension.<sup>[5,6]</sup> Despite the significant advances in both radiation and oncology, resection remains the mainstay of effective curative or palliative treatment of many of these tumors.<sup>[6]</sup>

The documented origin of Skull base surgery was in the late 19<sup>th</sup> century when Harvey Cushing and his contemporaries popularized the transnasal approaches to the pituitary gland. [7,8]

A number of approaches have been described for approach to the skull base. Broadly, approaches can be open or endoscopic. Although technological advances have expanded the use of endoscopic techniques to include endonasal approaches to skull base lesions, its scope has been limited.<sup>[9]</sup>

The regular transfacial approaches include transnasal, transeptal, transsphenoidal, and intraoral (Le Fort I) approaches. These approaches have limitations because the access here is through a small window with limited surgical field, which may preclude the wide exposure required for complete clearance of oncological lesions.<sup>[9]</sup>

In selecting a complex approach for tumor removal, it is important to consider both the degree and quality of exposure to know the anatomical location of the tumor and its extension, and then to obtain vascular access both proximally and distally.<sup>[10,11]</sup>

Transfacial swing approaches maximize access with minimal morbidity and add a great degree of flexibility of tissue dissection. They provide the possibility of extension of dissection superiorly and inferiorly and thus can be considered for extradural and intradural lesions in this compartment. They also allow excellent exposure of the midline compartment of the cranial base, with a short distance to the target, which facilitates precise tumor resection. [12]

Based on the path chosen and bones mobilized, transfacial swing osteotomies can be transmandibular, transmaxillary, zygomaticotemporal, fronto-orbital (glabellar) approach, and combination approaches including zygomaticomaxillary, nasomaxillary, and nasozygomaticomaxillary. The approach may be tailored according to the requirements of the lesion in the individual patient.

Wei *et al.* first described the maxillary swing as an approach to the surgical management of postradiotherapy recurrent nasopharyngeal and paranasopharyngeal carcinomas.<sup>[13]</sup> In postradiotherapy cases in this region, bone healing is hampered

by the damage to the bone morphogenetic proteins and decreased microcirculation in the bone.<sup>[14]</sup> This approach is more advantageous than other anterior approaches to the central skull base lesions, especially in postradiotherapy cases due to markedly reduced incidences of bone flap necrosis.<sup>[15]</sup>

Wei *et al.* in their original description had placed the hard palatal mucosal incision in the midline,<sup>[14]</sup> but the incidence of postoperative palatal fistula ranged from 20% to 25% in these cases, especially in cases in which the patients had radiotherapy before the surgery.<sup>[16,17]</sup>

To overcome this problem, Ng and Wei modified their incision by placing the incision in the hard palate mucosa from the opposite lateral incisor and continuing along the inner margin of the upper alveolus on the side of the maxilla that was to be swung, keeping 3 mm intact mucosa from the inner border of the gingival and elevating a mucoperiosteal flap 1 cm across the midline. The authors reported an uneventful healing of the palatal wound in 14 of 15 consecutive patients with the modified technique.

The senior author (GSK) in the initial 10 cases followed the midline approach, and palatal fistula was formed in one of these. In the subsequent cases, the lateral approach (along the alveolus) was followed, and none of the patients had any palatal complication.

Although a number of complications have been described in literature associated with the procedure, [19,20] it is imperative to comprehend that the patient's outcome is more significantly related to complete resection of the lesion, and this should not be compromised by inappropriate exposure. [12]

## CONCLUSION

The maxillary swing is an excellent procedure providing wide exposure for complete oncological clearance of lesions. With a combined approach of a craniofacial and skull base surgeon, the procedure provides good long-term functional and esthetic results with low tumor recurrence rates.

#### **Declaration of patient consent**

The authors certify that they have obtained all appropriate patient consent forms. In the form the patient(s) has/have given his/her/their consent for his/her/their images and other clinical information to be reported in the journal. The patients understand that their names and initials will not be published and due efforts will be made to conceal their identity, but anonymity cannot be guaranteed.

# Financial support and sponsorship

Nil.

## **Conflicts of interest**

There are no conflicts of interest.

## REFERENCES

1. Richardson MS. Pathology of skull base tumors. Otolaryngol Clin North

- Am 2001:34:1025-42, vii.
- Scholz M, Parvin R, Thissen J, Löhnert C, Harders A, Blaeser K, et al. Skull base approaches in neurosurgery. Head Neck Oncol 2010;2:16.
- Ketcham AS, Wilkins RH, Vanburen JM, Smith RR. A combined intracranial facial approach to the paranasal sinuses. Am J Surg 1963:106:698-703.
- Jackson IT, Hide TA. A systematic approach to tumours of the base of the skull. J Maxillofac Surg 1982;10:92-8.
- Krischek B, Carvalho FG, Godoy BL, Kiehl R, Zadeh G, Gentili F, et al. From craniofacial resection to endonasal endoscopic removal of malignant tumors of the anterior skull base. World Neurosurg 2014:82:S59-65.
- Pieper DR, LaRouere M, Jackson IT. Operative management of skull base malignancies: Choosing the appropriate approach. Neurosurg Focus 2002;12:e6.
- 7. Donald PJ. History of skull base surgery. Skull Base Surg 1991:1:1-3
- Pendleton C, Adams H, Salvatori R, Wand G, Quiñones-Hinojosa A. On the shoulders of giants: Harvey Cushing's experience with acromegaly and gigantism at the johns Hopkins hospital, 1896-1912. Pituitary 2011;14:53-60.
- Khanna JN, Natrajan S, Galinde J. Skull base tumors: A kaleidoscope of challenge. J Neurol Surg Rep 2014;75:e11-21.
- Ammirati M, Bernardo A. Analytical evaluation of complex anterior approaches to the cranial base: An anatomic study. Neurosurgery 1998;43:1398-407.
- 11. Ammirati M, Ma J, Cheatham ML, Mei ZT, Bloch J, Becker DP,

- *et al.* The mandibular swing-transcervical approach to the skull base: Anatomical study. Technical note. J Neurosurg 1993;78:673-81.
- Moreira-Gonzalez A, Pieper DR, Cambra JB, Simman R, Jackson IT. Skull base tumors: A comprehensive review of transfacial swing osteotomy approaches. Plast Reconstr Surg 2005;115:711-20.
- Wei WI, Ho CM, Yuen PW, Fung CF, Sham JS, Lam KH, et al. Maxillary swing approach for resection of tumors in and around the nasopharynx. Arch Otolaryngol Head Neck Surg 1995;121:638-42.
- Wei WI, Lam KH, Sham JS. New approach to the nasopharynx: The maxillary swing approach. Head Neck 1991;13:200-7.
- Suárez C, Llorente JL, Muñoz C, García LA, Rodrigo JP. Facial translocation approach in the management of central skull base and infratemporal tumors. Laryngoscope 2004;114:1047-51.
- King WW, Ku PK, Mok CO, Teo PM. Nasopharyngectomy in the treatment of recurrent nasopharyngeal carcinoma: A twelve-year experience. Head Neck 2000;22:215-22.
- 17. Hao SP, Tsang NM, Chang CN. Salvage surgery for recurrent nasopharyngeal carcinoma. Arch Otolaryngol Head Neck Surg 2002;128:63-7.
- Ng RW, Wei WI. Elimination of palatal fistula after the maxillary swing procedure. Head Neck 2005;27:608-12.
- Chan JY, Tsang RK, Wei WI. Morbidities after maxillary swing nasopharyngectomy for recurrent nasopharyngeal carcinoma. Head Neck 2015;37:487-92.
- Roy Chowdhury S, Rajkumar K, Deshmukh T. Complications of midface swing for management of juvenile nasopharyngeal angiofibroma. J Maxillofac Oral Surg 2017;16:96-100.