



The Road to Survival for Haemodynamically Unstable Patients With Open Pelvic Fractures

Rachel J. Watkins^{1*} and Jeremy M. Hsu^{1,2}

¹ Trauma Service, Westmead Hospital, Westmead, NSW, Australia, ² Discipline of Surgery, University of Sydney, Sydney, NSW, Australia

Management of haemodynamically unstable pelvic ring injuries has been simplified into treatment algorithms to streamline care and emergent decision making in order to improve patient outcomes whilst decreasing mortality and morbidity. Pelvic ring injuries are most commonly a result of high-velocity and energy forces that exert trauma to the pelvic bones causing not only damage to the bone but the surrounding soft-tissue, organs, and other structures and are usually accompanied by injuries to other parts of the body resulting in a polytraumatised patient. Open pelvic fractures are a rare subset of pelvic ring fractures that are on the more severe end of the pelvic fracture continuum and usually produce uncontrolled haemorrhage from fractured bone, retroperitoneal haematomas, intraabdominal bleeding from bowel injury, soft tissue injuries to the anus, perineum, and genitals, fractures of the pelvic bones, causing bleeding from cancellous bone, venous, and arterial injuries combined with bleeding from concomitant injuries. This is a very complex and challenging clinical situation and timely and appropriate decisions and action are paramount for a positive outcome. Consequently, open pelvic fractures have an extremely high rate of mortality and morbidity and outcomes remain poor, despite evidence-based improvements in treatment, knowledge, and identification of haemorrhage; in the pre-hospital, critical care, and operative settings. In the future utilisation of haemostatic drugs, dressings, devices, and procedures may aid in the time to haemorrhage control.

OPEN ACCESS

Edited by:

Zsolt J. Balogh, The University of Newcastle, Australia

Reviewed by:

Matthias Klemens Russ, Monash University, Australia Kieran Michael Hirpara, Rockhampton Hospital, Australia

*Correspondence: Rachel J. Watkins rachel.watkins@health.nsw.gov.au

Specialty section:

This article was submitted to Orthopedic Surgery, a section of the journal Frontiers in Surgery

Received: 28 May 2020 Accepted: 21 July 2020 Published: 02 September 2020

Citation:

Watkins RJ and Hsu JM (2020) The Road to Survival for Haemodynamically Unstable Patients With Open Pelvic Fractures. Front. Surg. 7:58. doi: 10.3389/fsurg.2020.00058 Keywords: open pelvic fracture, perineal injury, pelvic ring fracture, haemodynamic instability, rectal injury, urogenital injuries, extraperitoneal packing, trauma

INTRODUCTION

Open pelvic fractures are a rare subset of pelvic ring fractures, comprising 2–4% of all pelvic ring fractures (1, 2), that are the most severe, debilitating, and life-threatening of all the pelvic ring injuries. There is considerably high but also variable mortality reported with open pelvic fractures, between 4 and 41.8% (3–5). High-energy trauma is required to produce open pelvic fractures. These patients are more likely to be haemodynamically unstable, as they are often polytraumatised, with multiple concomitant injuries that are challenging to collectively manage.

Open pelvic fractures, defined as a fracture of the pelvic bones that communicates with the external environment, through a wound in the adjacent soft tissue; skin, mucosa, vagina, or rectum (1, 3). Bladder and urethral injuries are very common in patients with open pelvic fractures (6)

1

however, associated injuries to the; thoracic spine, abdomen, head, and extremities are also likely (1, 3, 6, 7). Age >65 (1, 7-10), fracture instability (1, 8, 10), revised trauma score (RTS) <8 (7, 8, 11, 12), hypotension and shock on arrival (7, 9, 12), large wounds and contamination (1, 10), Glasgow Coma Scale (GCS) <8 (7, 8), rectal injury (1, 10, 11, 13), and the amount of blood transfused in the first 24 h (1, 7, 8) were identified in the literature as factors that contribute to mortality in these patients.

Open pelvic fractures most frequently affect; previously healthy young males, causing chronic functional impairment and reduced quality of life (QOL) (14). The average Injury Severity Score (ISS) reportedly ranges from 21 to 46, demonstrating the presence of multiple severe injuries (1, 3, 4, 7, 8, 13). Collisions involving; motor bikes, motor vehicles, and pedestrian, are responsible for most open pelvic fractures, with motor bike collisions being the most common mechanism (3, 4, 6, 7, 10, 11, 14, 15). Significantly more males were reported to have open pelvic fractures (3, 4, 6–8, 10, 13, 15), with hospital length of stay (LOS) averages of between 44.1 and 60 days (4, 8).

Mortality occurs early in the acute phase due to exsanguination from uncontrolled haemorrhage (6, 9, 10, 16–20) or later from sepsis causing multi-organ failure (MOF) due to pelvic infection from contaminated perineal and rectal wounds (4, 6, 9, 11, 13, 18). The Western Trauma Association (WTA) algorithm for the management of pelvic fractures with haemodynamic instability was published in 2008 and has become the mainstay for management of these patients. This modern evidence-based approach encompasses a multidisciplinary team approach involving input from trauma surgeons, orthopaedic surgeons, wound-care nurses, and rehabilitation physicians to optimise outcome through the co-ordination and prioritisation of care, from evaluation, to stabilisation and treatment of the polytraumatised patient (21, 22).

MANAGEMENT

The management of a haemodynamically unstable patient with open pelvic fractures focuses on identifying the source of bleeding, followed by haemorrhage control. This is subsequently followed by definitive management and repair. A systematic and controlled method of assessing, diagnosing, and prioritising treatment should be adhered to prevent missed injuries and guide the multidisciplinary team. Grotz et al. (1) proposed that management of open pelvic fractures should be divided into five phases: (1) Haemorrhagic phase; (2) Diagnostic phase; (3) Early Treatment phase; (4) Definitive Treatment phase; (5) Recovery phase. For the purpose of reviewing the management of haemodynamically unstable patients we will examine the first three phases; haemorrhagic, diagnostic, and early treatment phases. These phases are not exclusive as they often occur simultaneously in the hospital setting.

Haemorrhagic Phase

In the last decade advancement in systems and technology to identify and treat life-threatening pelvic bleeding and associated injuries has improved the survivability of open pelvic fractures (23). Reducing time to treatment through hospital bypass and rapid transport to level 1 trauma hospitals, and improved pre-hospital protocols, enables the haemodynamically unstable patient with open pelvic fracture to reach the hospital alive (16).

Prehospital treatment has become more sophisticated and methodical, addressing the haemorrhagic phase and preventing early mortality due to exsanguination prior to hospital admission. Time is critical and rapid identification and treatment of haemorrhagic shock with the activation of medical retrieval teams and aeromedical transport to a level 1 trauma centre that is equipped to treat these extensive and resource intensive injuries is essential (16, 24). The availability of pre-hospital blood products and tranexamic acid (TXA), and the adoption of principles such as permissive hypotension (to avoid clot disruption prior to bleeding control), and avoidance of haemodilution by minimising crystalloid infusion [to prevent trauma induced coagulopathy (TIC) through haemodilution of clotting factors], has been adopted as the standard treatment of these patients enabling them to tolerate being transported to a level 1 trauma centre (25). Other treatments that have been widely implemented and have shown benefit include; preventing the lethal triad of coagulopathy and haemorrhage by reducing the patients exposure and preventing hypothermia (26). Temporary pelvic stabilisation using a pelvic binder to reduce and stabilise the fractured pelvic bones, preventing movement, and bleeding from the fracture sites, can aid in haemorrhage control. Controversy surrounds the use of pelvic binding on lateral compression type injuries as they can become more haemodynamically unstable with the application of a binder due to the pelvis effectively collapsing inwards (27) and open pelvic fractures may also pose an impediment to binder application depending on the degree of soft tissue disruption. There are also a variety of haemostatic agents that can be used pre-hospital and during surgery to arrest bleeding including; systemic and topical haemostatic agents (24, 28). Systemic haemostatic agents including; intravenous infusion of blood products, coagulation factors, and TXA, have become widely accepted, along with the guidance of a Haematologist to manage blood product administration in the haemorrhaging patient. Topical haemostatics are used more in combat situations, these are more useful prehospital and are not as commonly employed as part of the surgical management of these patients. They include; dressings impregnated with haemostatic agents (Chitosan, Zeolite, Combat gauze, Quickclot, Kaolin impregnated gauze) and injectable and self-expanding sponges (Xstat-multiple radiopaque expanding mini-sponges) (24, 28).

Diagnostic Phase

Advances in emergency critical care, a multidisciplinary team response and the adoption of new principles and technology have improved the in-hospital mortality rates in patients with open pelvic fractures moving them from the life-threating haemorrhagic phase to the diagnostic and early treatment phases. Massive transfusion protocols (MTP) and changes to blood product ratios (closer to that of whole blood) encourage blood product administration in the haemodynamically unstable patient allowing quick and readily available blood product administration (29, 30). The use of new technology such as viscoelastic coagulation testing Thromboelastography (TEG) and thromboelastometry (ROTEM) to guide blood product administration and the adoption of TEG/ROTEM guided MTP algorithms to identify TIC are becoming more popular in major trauma centres (31, 32).

Potential sources of bleeding must be identified, as many of these patients are polytraumatized and therefore may have multiple sites of haemorrhage. Assessment of the source of bleeding is essential in haemodynamically unstable patients to guide treatment in our institution. Ruling out abdominal bleeding quickly with an extended focused assessment with sonography for trauma (e-FAST) or Diagnostic Peritoneal Aspirate (DPA) in haemodynamically unstable patients is common practice guiding rapid decision-making regarding patient destination from the Emergency Department and the need for a trauma laparotomy (33, 34). A chest x-ray or e-FAST should be performed to assess for intrathoracic bleeding.

A pelvic x-ray should be performed in the emergency room (as an adjunct to the primary survey) to identify the type and severity of the pelvic fractures, which will help guide critical decision making in the haemodynamically unstable patient (**Figure 1**). Pelvic fractures are classified according to the Tile or Young and Burgess classification systems. The Tile classification system is based on the stability of the pelvis; A-stable, B-rotationally unstable, or C- rotationally and vertically unstable. The Young and Burgess classifies pelvic fractures according to the MOI; lateral compression (LC), anteroposterior compression (AP), or vertical shear (VS). Both have similar predictive value for significant bleeding and mortality (35).

A thorough physical examination should be conducted including; inspection of the patient's genitals, perineum, and buttocks (1). In the haemodynamically unstable patient this will be performed in the operating room. A digital rectal exam (DRE), and a vaginal exam (PV) in females, should also be performed to identify rectal, bowel, and other communicating pelvic wounds (1). DRE to check for a high-riding prostate in males is thought to be obsolete as this assessment has been found to be unreliable for evaluation of urethral disruption in males (36). Blood at the external urethral meatus, gross haematuria, or in femalesvaginal lacerations or bleeding, increases suspicion for bladder or urethral injuries and a suprapubic catheter (SPC) can be inserted in the operating theatre, to drain the bladder (1, 37). The associated soft tissue injuries (STI) are classified according to the Faringer or the Jones-Powell classification systems (Table 1). The zones were considered a guide for faecal diversion surgery and the wounds were also described in terms of their depthsuperficial, deep, and avulsions or degloving (15). Grading of open pelvic fractures according to the Jones-Powell classification combined pelvic ring stability and the presence/absence of perineal and rectal wounds. Cannada et al. (13) reported an increased mortality of 38% for class 3 open pelvic fractures compared to an overall mortality of 23% (13). Thus, classification of STI is important for understanding the severity and extent of injury, the need for faecal diversion and potential outcome and mortality (1, 13, 15). Figure 2 demonstrates the perineal injury associated with a major open pelvic fracture.

Computerised tomography (CT) is also useful to determine bone, organ, soft tissue injury, and active bleeding shown as "blush" using CT angiogram with contrast, but should be avoided in a patient who is in extremis and should be performed after the patient has been stabilised (1, 4, 7, 16, 21, 22, 32, 38).

Early Treatment Phase

The use of resuscitative endovascular balloon occlusion of the aorta (REBOA) is also a controversial temporising measure to manage haemorrhagic shock prior to gaining definitive haemostasis which requires access to the operating theatre and interventional radiology (which can sometimes take time to activate) (32, 39). Temporary fracture stabilisation, angioembolisation, and extraperitoneal packing (EPP) are used to manage the haemorrhagic phase for patients with pelvic ring fractures (22, 32-34, 40-42), however the technique and the order in which they are applied is determined by the surgeon, resources, and institution. In addition to these management options soft tissue injuries to the perineum, genitals, bladder, and bowel need to be considered and managed in patients with open pelvic fractures, complicating the treatment, and decision making in this group of patients. In open pelvic fractures fracture stabilisation and angioembolisation remain relevant, however open pelvic ring fractures are not always amenable to EPP as the retroperitoneal space is open and hence a tamponade effect would be difficult to obtain due to extensive soft tissue injury and pelvic floor deformity. Packing points of haemorrhage externally may be more successful in stemming haemorrhage. Therefore, it may be more useful in the case of extensive open pelvic fractures, to pack from the outside-in for these wounds rather than in the extraperitoneal space, to provide the required pressure and desired tamponade effect to stop haemorrhage (Figure 2). Packing may also be modified by inserting pads into the prevesical and presacral spaces (1, 42, 43).

Success in the diagnostic and early treatment phases has been influenced by the recognition of the systemic inflammatory response syndrome (SIRS) and the implementation of damage control surgery (DCS). Early acute temporary skeletal orthopaedic fixation is undertaken to stop bleeding from fractured cancellous bone. To minimise bone-bleeding the fractures should be realigned through the use of external fixation (EXFIX), skeletal traction, C-clamp, and percutaneous screws according to the fracture pattern (18, 38). In patients that had fractures amenable to minimally invasive internal fixation an early open reduction and internal fixation (ORIF) can be attempted, these include an iliosacral screw fixation or symphyseal plating, although choice of stabilisation technique is determined by the availability of resources and the training of the orthopaedic surgeon (44, 45).

Emergency trauma laparotomy is performed if there is a concern for intraabdominal bleeding (positive eFAST/DPA or continued haemodynamic instability). DCS to stop haemorrhage, eliminate contamination and stabilise the patient. Faecal diversion surgery may be required to prevent wound contamination (excluding any colon/rectal injury through stapling bowel proximal to injury) (16, 18, 23). An SPC can also be inserted during this initial operation, as definitive management of urogenital injuries is often delayed. An indwelling catheter (IDC) may also be required however this should only be attempted by an experienced practitioner

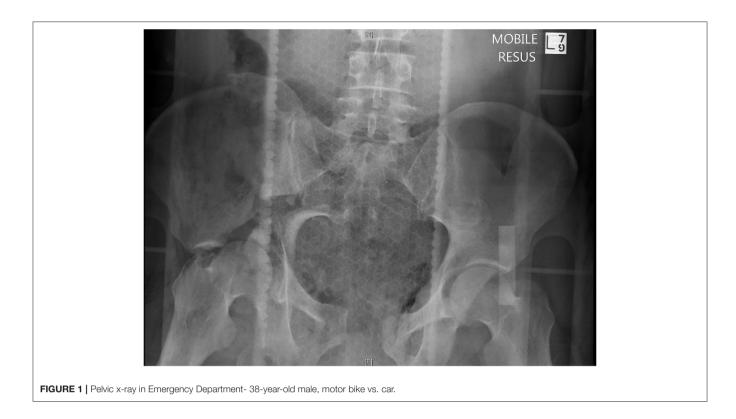

TABLE 1	Classification	systems for	open	pelvic	fractures.

Zone	e Anatomical region			
l	Anteriorly from the pubis, perineum-bordered by the inguinal crease: the posterior sacrum including the medial aspect of the buttocks bilaterally.			
II	Medial thighs, including the groin creases, bounded laterally on the anterior thigh by a line drawn between the anterior superior iliac spine to the medial patella inferiorly and posteriorly by the mid-thigh.			
III	Posterolateral buttock, iliac crest buttock inferior to the iliac crest.			
Class	Description			
1	Stable pelvic ring			
2	Pelvic ring unstable- no rectal or perineal wound			
3	Pelvic ring unstable- rectal and/or perineal wound			

Faringer (15) and Jones-Powell (19).

(Urologist) if urethral injury is suspected and is usually done in conjunction with a retrograde cystoscopy and urethrogram in the definitive treatment phase (1). Advances in complex wound management with the use of vacuum-assisted closure (VAC) dressings (2, 46), and infection prevention (antibiotics, wound debridement, and irrigation). Angiography is also important to control arterial bleeding and if not immediately available then post DCS the patient may require further angiographic intervention. These measures have all contributed to the survivability of open pelvic fractures preventing late deaths due to sepsis. Interventional angiography is becoming more popular as a treatment modality and remains dependent on the availability and training of the interventional radiologists and the time to mobilise this service impact its use. Ideally the advent of the hybrid operating suite allows for simultaneous operative and angiography interventions, reducing the time to haemorrhage control and preventing further complications associated with TIC, allowing simultaneous diagnosis and treatment.

Definitive Treatment Phase

Once the life-threatening haemorrhage has been arrested and the patient's physiology has been restored, definitive surgical treatments can be commenced. This is where co-ordination of sub-specialty individualised and needs based care becomes crucial to good patient outcomes, and this process should be adapted according to the patient's injuries and needs. These include; reconstructive procedures to provide soft tissue coverage including skin grafting and flaps, formal bowel diversion surgery (stoma for a colostomy) (15, 47–50), assessment of urethral injury (cystography and insertion of an IDC for urethral realignment, often definitive repair is delayed) (37), continued wound management with washouts and surgical debridement's of wounds and wound management using VAC dressings and instillation VAC therapy (VERAFLO) as required (2, 46, 51, 52).

Despite these advances, outcomes remain pessimistic as patients are left with life-altering consequences such as; chronic pain, physical disability, incontinence, sexual dysfunction, post-traumatic stress disorder (PTSD), and chronic infections (1, 3).

RESEARCH GAPS

Less clear are specific management factors associated with morbidity and mortality in patients with open pelvic fractures and there is very little data available describing open pelvic

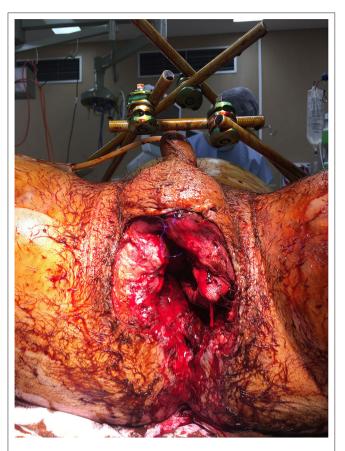

FIGURE 2 | Intraoperative photo showing massive pelvic floor and perianal disruption from open pelvic fractures.

fractures. Research to identify these factors has the potential to improve outcome for patients with this challenging clinical problem. The impact of advances in systems and technology to treat open pelvic fractures and the impact on morbidity and mortality warrants further exploration. A proposed management algorithm for open pelvic fractures based on existing literature is shown in **Figure 3**. Standard pelvic fracture and exsanguinating pelvic fracture algorithms do not sufficiently address the differences, priorities, and critical decision points associated with the acute management of open pelvic fractures.

To date, published studies on outcomes associated with open pelvic fractures have explored small heterogeneous samples in international settings with variously reported mortality rates. These studies report inconsistent approaches to each phase of open pelvic fractures management. Early and definitive treatments have contributed to improved survivability of open pelvic fractures although outcomes associated with the recovery phase are less optimistic. Chronic pain, physical disability, incontinence, sexual dysfunction, PTSD, and chronic infections are the unfortunate morbidity associated with open pelvic fractures. Scrutiny of factors linked to each phase of management

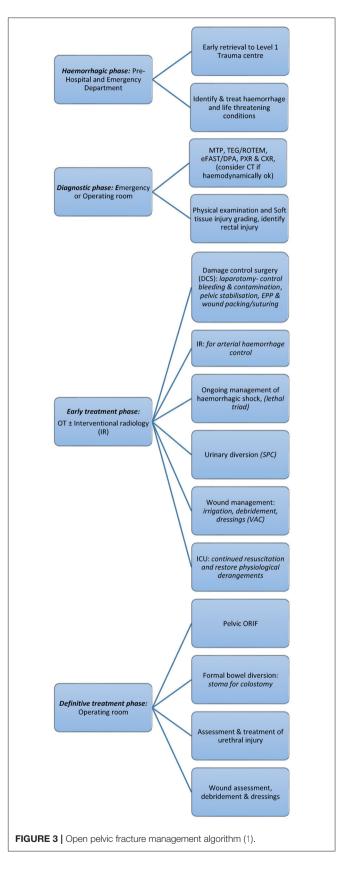

is required to identify areas of variability in practice and benchmark best practice (1, 3).

FUTURE DEVELOPMENTS

There is promise in the development of tissue engineering technology for application in the management of traumatic pelvic wounds to repair skin defects unable to be repaired using traditional techniques such as; autogenous flaps and bone, skin, and vessel grafts. Artificial skin, dermal substitutes, bioactive glasses, stem cell technology, and advanced wound dressings may bring hope to those suffering from chronic wounds and may prevent the formation of scar tissue during the healing process, promoting faster more effective wound coverage (24, 28, 46). This may also reduce morbidity from prolonged wound healing and infection causing sepsis.

The development of three-dimensional (3D) printing is also an area of interest as currently implants are widely used to repair bony defects of the pelvis and acetabulum especially in tumour surgery and revision hip surgery. Customisable bone replacements can be used to restore a bony defect to the correct anatomical position, size, and strength. However, the use of implants in open pelvic fractures carries significant risk of infection, due to contamination and tissue loss, and is not a good choice at present in this group of patients. Future developments, such as the use of antibiotic impregnated demineralised bone matrix may increase the application of implants in patients with

REFERENCES

- Grotz MRW, Allami MK, Harwood P, Pape HC, Krettek C, Giannoudis PV. Open pelvic fractures: epidemiology, current concepts of management and outcome. *Injury*. (2005) 36:1–13. doi: 10.1016/j.injury.2004.05.029
- Labler L, Trentz O. The use of vacuum assisted closure (VAC) in soft tissue injuries after high energy pelvic trauma. *Langenbecks Arch Surg.* (2007) 392:601–9. doi: 10.1007/s00423-006-0090-0
- Giordano V, Koch HA, Gasparini S, Serrão de Souza F, Labronici PJ, do Amaral NP. Open pelvic fractures: review of 30 cases. *Open Orthop J.* (2016) 10:772–8. doi: 10.2174/1874325001610010772
- Hermans E, Edwards MJR, Goslings JC, Biert J. Open pelvic fracture: the killing fracture? J Orthop Surg Res. (2018) 13:83. doi: 10.1186/s13018-018-0793-2
- Zheng-hao W, Kai-nan L. Regional injury classification and treatment of open pelvic fractures. Orthop Surg. (2019) 11:1064–71. doi: 10.1111/os.12554
- Davidson BS, Simmons GT, Williamson PR, Buerk CA. Pelvic fractures associated with open perineal wounds: a survivable injury. *J Trauma*. (1993) 35:36–9. doi: 10.1097/00005373-199307000-00006
- Black EA, Lawson CM, Smith S, Daley BJ. Open pelvic fractures: the University of Tennessee Medical Center at Knoxville experience over ten years. *Iowa Orthop J.* (2011) 31:193–8.
- Dong J-l, Zhou D-s. Management and outcome of open pelvic fractures: a retrospective study of 41 cases. *Injury*. (2011) 42:1003–7. doi: 10.1016/j.injury.2011.01.032
- Giannoudis PV, Grotz MRW, Tzioupis C, Dinopoulos H, Wells GE, Bouamra O, et al. Prevalence of pelvic fractures, associated injuries, and mortality: the United Kingdom perspective. J Trauma Acute Care Surg. (2007) 63:875–83. doi: 10.1097/01.ta.0000242259.67486.15
- Hanson PB, Milne JC, Chapman MW. Open fractures of the pelvis. Review of 43 cases. J Bone Joint Surg Br. (1991) 73-B:325–9. doi: 10.1302/0301-620X.73B2.2005166
- Song W, Zhou D, Xu W, Zhang G, Wang C, Qiu D, et al. Factors of pelvic infection and death in patients with open pelvic fractures and rectal injuries. *Surg Infect.* (2017) 18:711–5. doi: 10.1089/sur.2017.083

open fractures (53). Research into the use of 3D printed scaffolds embedded with tissue growth factors to promote regeneration and tissue growth combines the tissue engineering technology with the 3D printing to produce faster healing that would be both functional and cosmetically acceptable (54, 55). However, there are currently many challenges with controlling the growth of the new tissue to obtain acceptable coverage of wounds without infection.

Wound management techniques also continue to develop and advances in machine technology, wound cleansing and infection prevention has also shown to promote wound healing leading to improved patient outcomes. This is an area of continued research and development that will provide new technology for wound management into the future.

Further developments can be expected from research into haemorrhage control in trauma including; TEG guided transfusion protocols, changes to haemostatic products such as blood substitutes and blood products for administration, drugs to combat TIC and advances in surgical techniques for early definitive fracture stabilisation.

AUTHOR CONTRIBUTIONS

RW was responsible for the literature review and formulation of the manuscript. JH was responsible for reviewing and revising the manuscript. All authors contributed to the article and approved the submitted version.

- Starr AJ, Griffin DR, Reinert CM, Frawley WH, Walker J, Whitlock SN, et al. Pelvic ring disruptions: prediction of associated injuries, transfusion requirement, pelvic arteriography, complications, and mortality. J Orthop Trauma. (2002) 16:553–61. doi: 10.1097/00005131-200209000-00003
- Cannada LK, Taylor RM, Reddix R, Mullis B, Moghadamian E, Erickson M, et al. The Jones-Powell classification of open pelvic fractures: a multicenter study evaluating mortality rates. *J Trauma Acute Care Surg.* (2013) 74:901–6. doi: 10.1097/TA.0b013e3182827496
- Brenneman FD, Katyal D, Boulanger BR, Tile M, Redelmeier DA. Long-term outcomes in open pelvic fractures. J Trauma Acute Care Surg. (1997) 42:773–7. doi: 10.1097/00005373-199705000-00003
- Faringer PD, Mullins RJ, Feliciano PD, Duwelius PJ, Trunkey DD. Selective fecal diversion in complex open pelvic fractures from blunt trauma. *JAMA Surg.* (1994) 129:958–64. doi: 10.1001/archsurg.1994.014203300 72014
- Abrassart S, Stern R, Peter R. Unstable pelvic ring injury with hemodynamic instability: what seems the best procedure choice and sequence in the initial management? Orthopaed Traumatol Surg Res. (2013) 99:175–82. doi: 10.1016/j.otsr.2012.12.014
- Dente CJ, Feliciano DV, Rozycki GS, Wyrzykowski AD, Nicholas JM, Salomone JP, et al. The outcome of open pelvic fractures in the modern era. *Am J Surg.* (2005) 190:830–5. doi: 10.1016/j.amjsurg.2005.05.050
- Giannoudis PV, Pape HC. Damage control orthopaedics in unstable pelvic ring injuries. *Injury*. (2004) 35:671–7. doi: 10.1016/j.injury.2004.03.003
- Jones AL, Powell JN, Kellam JF, McCormack RG, Dust W, Wimmer P. Open pelvic fractures: a multicenter retrospective analysis. *Orthoped Clin.* (1997) 28:345–50. doi: 10.1016/S0030-5898(05)70293-5
- Poole GV, Ward EF, Muakkassa FF, Hsu HS, Griswold JA, Rhodes RS. Pelvic fracture from major blunt trauma. Outcome is determined by associated injuries. *Ann Surg.* (1991) 213:532–9. doi: 10.1097/00000658-199106000-00002
- Davis JW MF, McIntyre RC Jr, Cocanour CS, Moore EE, West MA. Western Trauma Association critical decisions in trauma: management of pelvic fracture with hemodynamic instability. *J Trauma*. (2008) 65:1012–5. doi: 10.1097/TA.0b013e318189a836

- 22. Tran TLN, Brasel KJ, Karmy-Jones R, Rowell S, Schreiber MA, Shatz DV, et al. Western Trauma Association critical decisions in trauma: management of pelvic fracture with hemodynamic instability—2016 updates. *J Trauma Acute Care Surg.* (2016) 81:711–5. doi: 10.1097/TA.00000000001230
- Wong JM-L, Bucknill A. Fractures of the pelvic ring. *Injury*. (2017) 48:795– 802. doi: 10.1016/j.injury.2013.11.021
- Polytrauma Guideline Update G. Level 3 guideline on the treatment of patients with severe/multiple injuries: AWMF Register-Nr. 012/019. Eur J Trauma Emerg Surg. (2018) 44(Suppl. 1):3–271. doi: 10.1007/s00068-018-0922-y
- Briggs A, Askari R. Damage control resuscitation. Int J Surg. (2016) 33:218–21. doi: 10.1016/j.ijsu.2016.03.064
- Shaz BH, Dente CJ, Harris RS, MacLeod JB, Hillyer CD. Transfusion management of trauma patients. *Anesth Analg.* (2009) 108:1760–8. doi: 10.1213/ane.0b013e3181a0b6c6
- Garner AA, Hsu J, McShane A, Sroor A. Hemodynamic deterioration in lateral compression pelvic fracture after prehospital pelvic circumferential compression device application. *Air Med J.* (2017) 36:272–4. doi: 10.1016/j.amj.2017.05.006
- Peng HT. Hemostatic agents for prehospital hemorrhage control: a narrative review. *Military Med Res.* (2020) 7:13. doi: 10.1186/s40779-020-00241-z
- 29. Holcomb JB, Tilley BC, Baraniuk S, Fox EE, Wade CE, Podbielski JM, et al. Transfusion of plasma, platelets, and red blood cells in a 1:1:1 vs a 1:1:2 ratio and mortality in patients with severe trauma: the PROPPR randomized clinical trialtransfusion in patients with severe traumatransfusion in patients with severe traumatransfusion in patients with severe trauma. *JAMA*. (2015) 313:471–82. doi: 10.1001/jama.2015.12
- Siada SS, Davis JW, Kaups KL, Dirks RC, Grannis KA. Current outcomes of blunt open pelvic fractures: how modern advances in trauma care may decrease mortality. *Trauma Surg Acute Care Open*. (2017) 2:e000136. doi: 10.1136/tsaco-2017-000136
- Gonzalez E, Moore EE, Moore HB, Chapman MP, Chin TL, Ghasabyan A, et al. Goal-directed hemostatic resuscitation of trauma-induced coagulopathy: a pragmatic randomized clinical trial comparing a viscoelastic assay to conventional coagulation assays. *Ann Surg.* (2016) 263:1051–9. doi: 10.1097/SLA.00000000001608
- Stahel PF, Burlew CC, Moore EE. Current trends in the management of hemodynamically unstable pelvic ring injuries. *Curr Opin Crit Care*. (2017) 23:511–9. doi: 10.1097/MCC.00000000000454
- 33. Fu C-Y, Chan SY, Wang S-Y, Hsieh C-H, Liao C-H, Huang J-F, et al. The effect of angioembolization for life-threatening retroperitoneal hemorrhage in patients with pelvic fracture. *Am J Emerg Med.* (2019) 37:603–7. doi: 10.1016/j.ajem.2018.06.043
- Matsushima K, Piccinini A, Schellenberg M, Cheng V, Heindel P, Strumwasser A, et al. Effect of door-to-angioembolization time on mortality in pelvic fracture. J Trauma Acute Care Surg. (2018) 84:685–92. doi: 10.1097/TA.00000000001803
- 35. Agri F, Bourgeat M, Becce F, Moerenhout K, Pasquier M, Borens O, et al. Association of pelvic fracture patterns, pelvic binder use and arterial angio-embolization with transfusion requirements and mortality rates; a 7-year retrospective cohort study. *BMC Surg.* (2017) 17:104. doi: 10.1186/s12893-017-0299-6
- 36. Johnson MH, Chang A, Brandes SB. The value of digital rectal examination in assessing for pelvic fracture-associated urethral injury: what defines a highriding or nonpalpable prostate? *J Trauma Acute Care Surg.* (2013) 75:913–5. doi: 10.1097/TA.0b013e3182a68668
- Ter-Grigorian AA, Kasyan GR, Pushkar DY. Urogenital disorders after pelvic ring injuries. *Cent European J Urol.* (2013) 66:352–6. doi: 10.5173/ceju.2013.03.art28
- Balogh Z, Caldwell E, Heetveld M, D'Amours S, Schlaphoff G, Harris I, et al. Institutional practice guidelines on management of pelvic fracturerelated hemodynamic instability: do they make a difference? *J Trauma Acute Care Surg.* (2005) 58:778–82. doi: 10.1097/01.TA.0000158251.4 0760.B2
- 39. Jarvis S, Kelly M, Mains C, Corrigan C, Patel N, Carrick M, et al. A descriptive survey on the use of resuscitative endovascular balloon occlusion of the aorta

(REBOA) for pelvic fractures at US level I trauma centers. *Patient Saf Surg.* (2019) 13:43. doi: 10.1186/s13037-019-0223-3

- Filiberto DM, Fox AD. Preperitoneal pelvic packing: technique and outcomes. *Int J Surg.* (2016) 33:222–4. doi: 10.1016/j.ijsu.2016.05.072
- Frassini S, Gupta S, Granieri S, Cimbanassi S, Sammartano F, Scalea TM, et al. Extraperitoneal packing in unstable blunt pelvic trauma. J Trauma Acute Care Surg. (2020) 88:597–606. doi: 10.1097/TA.000000000002618
- Moskowitz EE, Burlew CC, Moore EE, Pieracci FM, Fox CJ, Campion EM, et al. Preperitoneal pelvic packing is effective for hemorrhage control in open pelvic fractures. *Am J Surg.* (2018) 215:675–7. doi: 10.1016/j.amjsurg.2017.11.024
- 43. Burlew CC, Moore EE, Stahel PF, Geddes AE, Wagenaar AE, Pieracci FM, et al. Preperitoneal pelvic packing reduces mortality in patients with life-threatening hemorrhage due to unstable pelvic fractures. J Trauma Acute Care Surg. (2017) 82:233–42. doi: 10.1097/TA.0000000000 01324
- 44. Enninghorst N, Toth L, King KL, McDougall D, Mackenzie S, Balogh ZJ. Acute definitive internal fixation of pelvic ring fractures in polytrauma patients: a feasible option. *J Trauma Acute Care Surg.* (2010) 68:935–41. doi: 10.1097/TA.0b013e3181d27b48
- 45. Chen L, Zhang G, Wu Y, Guo X, Yuan W. Percutaneous limited internal fixation combined with external fixation to treat open pelvic fractures concomitant with perineal lacerations. *Orthopedics*. (2011) 34:e827–31. doi: 10.3928/01477447-20111021-10
- Su L, Zheng J, Wang Y, Zhang W, Hu D. Emerging progress on the mechanism and technology in wound repair. *Biomed Pharmacother*. (2019) 117:109191. doi: 10.1016/j.biopha.2019.109191
- Fitzgerald CA, Moore TJ Jr, Morse BC, Subramanian A, Dente CJ, Patel DC, et al. The role of diverting colostomy in traumatic blunt open pelvic fractures. *Am Surg.* (2017) 83:e280–2. doi: 10.1177/000313481708300805
- Govaert G, Siriwardhane M, Hatzifotis M, Malisano L, Schuetz M. Prevention of pelvic sepsis in major open pelviperineal injury. *Injury*. (2012) 43:533–6. doi: 10.1016/j.injury.2011.12.002
- Lunsjo K, Abu-Zidan FM. Does colostomy prevent infection in open blunt pelvic fractures? A systematic review. J Trauma. (2006) 60:1145–8. doi: 10.1097/01.ta.0000197615.31553.1e
- Pell M, Flynn WJ Jr, Seibel RW. Is colostomy always necessary in the treatment of open pelvic fractures? J Trauma. (1998) 45:371–3. doi: 10.1097/00005373-199808000-00029
- Blome-Eberwein SA. Morel-Lavallée lesion with friction burn: management using veraflo vac dressing, preserving body contour. *Plastic Reconstr Surg Glob Open*. (2020) 8:e2747. doi: 10.1097/GOX.00000000002747
- Matthews MR, Hechtman A, Quan AN, Foster KN, Fernandez LG. The use of V.A.C. Veraflo Cleanse Choice in the burn population. *Cureus*. (2018) 10:e3632. doi: 10.7759/cureus.3632
- Lewis CS, Supronowicz PR, Zhukauskas RM, Gill E, Cobb RR. Local antibiotic delivery with demineralized bone matrix. *Cell Tissue Bank*. (2012) 13:119–27. doi: 10.1007/s10561-010-9236-y
- Koons GL, Mikos AG. Progress in three-dimensional printing with growth factors. J Control Release. (2019) 295:50–9. doi: 10.1016/j.jconrel.2018.12.035
- Zeng C, Xiao J, Wu Z, Huang W. Evaluation of three-dimensional printing for internal fixation of unstable pelvic fracture from minimal invasive pararectus abdominis approach: a preliminary report. *Int J Clin Exp Med.* (2015) 8:13039–44.

Conflict of Interest: The authors declare that the research was conducted in the absence of any commercial or financial relationships that could be construed as a potential conflict of interest.

Copyright © 2020 Watkins and Hsu. This is an open-access article distributed under the terms of the Creative Commons Attribution License (CC BY). The use, distribution or reproduction in other forums is permitted, provided the original author(s) and the copyright owner(s) are credited and that the original publication in this journal is cited, in accordance with accepted academic practice. No use, distribution or reproduction is permitted which does not comply with these terms.