Respirology Case Reports OPEN CACCESS





Pseudoaneurysm after total arch replacement mimicking malignant lymphadenopathy

Yosuke Chiba , Kei Yamasaki, Hiroaki Ikegami & Kazuhiro Yatera

Department of Respiratory Medicine, University of Occupational and Environmental Health, Japan, Kitakyushu, Japan.

Keywords

Lymphadenopathy, pseudoaneurysm, total arch replacement.

Correspondence

Kei Yamasaki, Department of Respiratory Medicine, University of Occupational and Environmental Health, Japan, 1-1 Iseigaoka, Yahatanishiku, Kitakyushu City, Fukuoka 807-8555, Japan. E-mail: yamasaki@med. uoeh-u.ac.jp

Received: 2 July 2020; Revised: 31 July 2020; Accepted: 4 August 2020; Associate Editor: Stephen Lam.

Respirology Case Reports, 8 (8), 2020, e00645

doi: 10.1002/rcr2.645

Key message

Pseudoaneurysm should be considered in the differential diagnosis when the computed tomography (CT) findings show a mediastinal mass in patients with a history of cardiovascular surgery even if such surgery occurred over two decades previously.

Clinical Image

A 68-year-old Japanese woman with a surgical history of total aortic arch replacement for a distal aortic arch aneurysm 20 years earlier visited our hospital because of back pain for three days and haemoptysis. Chest non-contrast computed tomography (NCCT) was performed because of a contrast agent allergy and showed an abnormal mediastinal mass-like lesion in the subaortic region (Fig. 1). The radiologist and pulmonologist were unable to definitively diagnose the mediastinal mass as a neoplastic or vascular abnormality, so computed tomography (CT) angiography was performed after pre-medication, which revealed

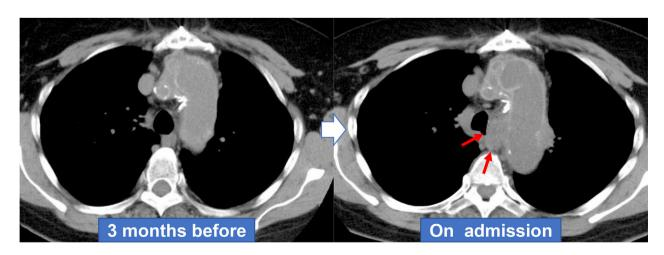

Figure 1. An abnormal mediastinal mass-like lesion is observed in the para-tracheal region on non-contrast computed tomography (NCCT).

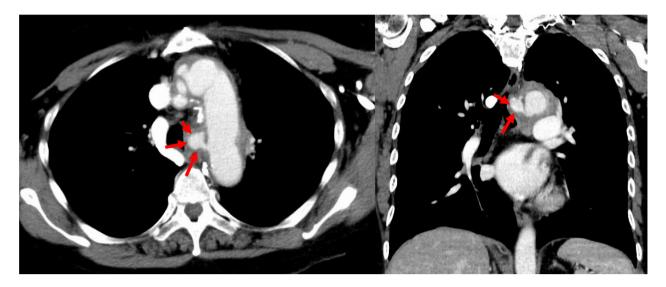

Figure 2. Contrast medium extravasation from the artificial blood vessel of the aortic arch on chest tomography angiography (6 sec after the contrast agent bolus injection).

contrast medium extravasation from the vicinity of the anastomotic site of the artificial blood vessel of the aortic arch, suggestive of pseudoaneurysm in the mediastinal area (Fig. 2). She was immediately transferred to the cardiovascular surgery department and underwent emergency stent graft insertion. A pseudoaneurysm occurring a long time after thoracic replacement is extremely rare, and only one case has been previously reported in which the patient developed a pseudoaneurysm more than 20 years after undergoing cardiac surgery [1]. In this patient, CT angiography should have been performed according to the chest CT protocol [2] because of her symptoms of haemoptysis and back pain. With the growing diversity in chest CT protocols, physicians need to choose the recommended protocols for individual indications.

Disclosure Statement

Appropriate written informed consent was obtained for publication of this case report and accompanying images.

References

- 1. Gomibuchi T, Takano T, Wada Y, et al. 2015. Pseudoaneurysm of graft-graft anastomosis of a hand-sewn branched graft: a case report. J. Cardiothorac. Surg. 10:152.
- 2. Bhalla AS, Das A, Naranje P, et al. 2019. Imaging protocols for CT chest: a recommendation. Indian J. Radiol. Imaging 29:236–246.