https://doi.org/10.3348/kjr.2018.19.5.957 pISSN 1229-6929 · eISSN 2005-8330 Korean J Radiol 2018;19(5):957-964



# Contrast-Enhanced CT with Knowledge-Based Iterative Model Reconstruction for the Evaluation of Parotid Gland Tumors: A Feasibility Study

Chae Jung Park, MD, Ki Wook Kim, MD, Ho-Joon Lee, MD, Myeong-Jin Kim, MD, PhD, Jinna Kim, MD, PhD

All authors: Department of Radiology, Yonsei University College of Medicine, Seoul 03722, Korea

**Objective:** The purpose of this study was to determine the diagnostic utility of low-dose CT with knowledge-based iterative model reconstruction (IMR) for the evaluation of parotid gland tumors.

**Materials and Methods:** This prospective study included 42 consecutive patients who had undergone low-dose contrastenhanced CT for the evaluation of suspected parotid gland tumors. Prior or subsequent non-low-dose CT scans within 12 months were available in 10 of the participants. Background noise (BN), signal-to-noise ratio (SNR), and contrast-to-noise ratio (CNR) were compared between non-low-dose CT images and images generated using filtered back projection (FBP), hybrid iterative reconstruction (iDose<sup>4</sup>; Philips Healthcare), and knowledge-based IMR. Subjective image quality was rated by two radiologists using five-point grading scales to assess the overall image quality, delineation of lesion contour, image sharpness, and noise.

**Results:** With the IMR algorithm, background noise (IMR,  $4.24 \pm 3.77$ ; iDose<sup>4</sup>,  $8.77 \pm 3.85$ ; FBP,  $11.73 \pm 4.06$ ; p = 0.037 [IMR vs. iDose<sup>4</sup>] and p < 0.001 [IMR vs. FBP]) was significantly lower and SNR (IMR,  $23.93 \pm 7.49$ ; iDose<sup>4</sup>,  $10.20 \pm 3.29$ ; FBP,  $7.33 \pm 2.03$ ; p = 0.011 [IMR vs. iDose<sup>4</sup>] and p < 0.001 [IMR vs. FBP]) was significantly higher compared with the other two algorithms. The CNR was also significantly higher with the IMR compared with the FBP ( $25.76 \pm 11.88$  vs.  $9.02 \pm 3.18$ , p < 0.001]. There was no significant difference in BN, SNR, and CNR between low-dose CT with the IMR algorithm and non-low-dose CT. Subjective image analysis revealed that IMR-generated low-dose CT images showed significantly better overall image quality and delineation of lesion contour with lesser noise, compared with those generated using FBP by both reviewers 1 and 2 (4 vs. 3; 4 vs. 3; and 3–4 vs. 2; p < 0.05 for all pairs), although there was no significant difference in subjective image quality scores between IMR-generated low-dose CT and non-low-dose CT images.

**Conclusion:** Iterative model reconstruction-generated low-dose CT is an alternative to standard non-low-dose CT without significantly affecting image quality for the evaluation of parotid gland tumors.

**Keywords:** Knowledge-based iterative reconstruction; Filtered back projection; Computed tomography; Parotid tumor; Parotid gland; Radiation dosage; Image reconstruction; Image quality

Received September 9, 2017; accepted after revision February 10, 2018.

This study was supported by a faculty research grant of Yonsei University College of Medicine (6-2015-0091).

**Corresponding author:** Jinna Kim, MD, PhD, Department of Radiology, Severance Hospital, Yonsei University College of Medicine, 50-1 Yonsei-ro, Seodaemun-gu, Seoul 03722, Korea.

• Tel: (822) 2228-2392 • Fax: (822) 393-3035

## **INTRODUCTION**

Parotid gland tumors constitute approximately 3% of all head and neck tumors (1), with a majority of patients presenting with a palpable mass in the pre-auricular region. For patients with suspected parotid gland tumors, CT can easily confirm the presence of a parotid mass and assess the extent of tumor to facilitate the determination of benign or malignant nature of the tumor for appropriate treatment selection. However, streak artifacts caused by various dental restorations on CT often interfere with the evaluation of

<sup>•</sup> E-mail: jinna@yuhs.ac

This is an Open Access article distributed under the terms of the Creative Commons Attribution Non-Commercial License (https://creativecommons.org/licenses/by-nc/4.0) which permits unrestricted non-commercial use, distribution, and reproduction in any medium, provided the original work is properly cited.

#### Park et al.

# Korean Journal of Radiology

the parotid gland and Stensen duct. Furthermore, they increase the difficulty of evaluation of masses originating in the deep lobe of the gland, which lies anterior to the styloid process of the temporal bone and lateral to the parapharyngeal fat (2).

Technological advances have continued to improve the quality of CT images, with a noticeable progression in CT reconstruction algorithms, particularly iterative reconstruction techniques (3). The most recently introduced knowledge-based iterative model reconstruction (IMR) system has been used for CT imaging of various body parts, with several advantages such as better image quality and decreased noise and radiation dose, compared with previous CT reconstruction algorithms (4-7).

The purpose of this study was to assess the diagnostic utility of low-dose CT using the IMR algorithm in patients with parotid gland tumors and compare the CT images with those obtained via other reconstruction algorithms and with non-low-dose CT.

## **MATERIALS AND METHODS**

#### Patients

This prospective clinical study was approved by our Institutional Review Board, and informed consent was obtained from each patient. Between November 2015 and July 2016, 42 consecutive patients (16 males and 26 females) with suspected parotid gland tumors who were scheduled to undergo contrast-enhanced CT were enrolled in this study. In addition, after retrospective review of these patients, prior or subsequent non-low-dose CT images within 12 months were available in 10 patients (5 males and 5 females), who were included for the comparison of imaging parameters using the reconstruction methods and non-low-dose CT images. However, subsequent non-lowdose CT images after surgery were not included. The median patient age was 50.5 years (range, 20–78 years), and the median body mass index (BMI) was 23.4 kg/m<sup>2</sup> (range, 18.9-35.3 kg/m<sup>2</sup>).

Overall, 36 patients underwent surgical excision or biopsy for their parotid gland masses, and the final histopathological diagnoses were: benign non-neoplastic lesions in two, benign neoplasms in 28, and malignancy in 6. The specific histological types included lymphoepithelial cyst (n = 1), branchial cleft cyst (n = 1), pleomorphic adenoma (n = 23), Warthin tumor (n = 3), basal cell adenoma (n = 1), myoepithelioma (n = 1), mucoepidermoid carcinoma (n = 1), salivary duct carcinoma (n = 1), and lymphoma (n = 4). The remaining six patients were diagnosed with acute parotitis (n = 3), pneumoparotid (n = 1), and lipoma (n = 2) on the basis of imaging findings without further diagnostic or therapeutic procedures. The mean size of the 38 measurable masses on CT images was 22.6  $\pm$  9.6 mm (range, 8.1–51.0 mm).

#### **Image Acquisition and Reconstruction**

All studies were performed using a 256-row multidetector CT scanner (Brilliance iCT scanner; Philips Healthcare, Cleveland, OH, USA) at our institution. CT images were acquired at a manually fixed peak tube voltage of 100 kVp, with automated Z-axis dose modulation using a scout image (DoseRight; Philips Healthcare). The maximal tube current was limited to 150 mAs, and the effective mAs ranged from 77 mAs to 131 mAs. The field of view was 180 mm, with a matrix of 512 x 512. Other scanning parameters were as follows: detector configuration, 128 x 0.625 mm; pitch, 0.601; tube rotation time, 0.5 seconds; and acquisition mode, helical.

All patients underwent contrast-enhanced CT in the supine position using a neck CT protocol. Contiguous images of the neck were acquired in the axial plane from the orbital floor to the suprasternal notch. A total of 80–100 mL of the iodinated contrast medium iobitridol (Xenetix 300; Guerbet, Roissy, France) was intravenously administered at a flow rate of 2 mL/s using an automated injector, followed by injection of 40 mL of 0.9% saline solution at the same flow rate. Contrast-enhanced CT scans were obtained at 40–60 seconds after the initiation of contrast agent administration.

Three axial image datasets were created by reconstructing the identical raw projection dataset using three different algorithms, namely filtered back projection (FBP), iDose<sup>4</sup> level 3 (a fourth-generation hybrid iterative reconstruction algorithm supplied by Philips Healthcare), and IMR level 1. The iDose<sup>4</sup> and IMR algorithms include levels 1–7 and levels 1–3, respectively, with a higher level providing greater noise reduction. All reconstructed section thicknesses were 3 mm.

Concurrent non-low-dose CT images in 10 patients were obtained with various scanners and vendors, suggesting variation in parameters. They consisted of a helical scan at a tube voltage of 120 kVP and mAs ranging from 90 mAs to 150 mAs. FBP reconstruction algorithms were used.

To evaluate the radiation dose, the CT dose index volume (CTDI $_{vol}$ , described in mGy) and dose length product (DLP,

# Korean Journal of Radiology

described in mGy-cm) were recorded, according to the dose report (8).

#### **Objective Image Analyses**

Objective image assessment was conducted by measuring the background noise (BN), signal-to-noise ratio (SNR), and contrast-to-noise ratio (CNR) as quantitative image parameters on a Picture Archiving and Communication System (PACS) workstation (Centricity RA 1000; GE Healthcare, Chicago, IL, USA). A head and neck radiologist with 6 years of experience recorded the average attenuation values (V) and standard deviation (SD) of Hounsfield units (HU) by placing a circular or ovoid region of interest measuring approximately 10 mm in diameter in the two empty spaces bilaterally on the head (Air), masseter muscle (MM), and internal jugular vein (IJV) at the same level of the parotid gland mass (Fig. 1). The measurement was repeatedly conducted for each of the three image datasets, and BN, SNR, and CNR were calculated using the following formulae:

$$BN = \frac{SD_{Air right} + SD_{Air left}}{2}$$

$$SNR = \frac{V_{MM}}{BN}$$

$$CNR = \frac{V_{IJV} - V_{MM}}{SD_{MM}}$$

#### **Subjective Image Analyses**

Using a PACS workstation, two radiologists with 15 years and 4 years of experience, respectively, independently assessed 4 axial image sets displayed on 4 monitors concurrently in 10 patients for whom non-low-dose CT was available. Three axial image sets displayed on 3 monitors were also assessed in the remaining 32 patients for whom non-low-dose CT was not available. In addition to the default preselected window settings (window width of 350 HU, window level of 60 HU), the radiologists were allowed to change the window width and level for optimal viewing conditions. The image sets of each patient were displayed randomly to each radiologist. Both radiologists were blinded to the patient data, clinical information, and image reconstruction technique.

For each image dataset, each radiologist graded the overall image quality (1 = non-diagnostic, 2 = poor, 3 =

sufficient, 4 = good, 5 = excellent), delineation of tumor (ranging from 1 = no visual delineation to 5 = perfect delineation of tumor), image sharpness (ranging from 1 = distinct blurring to 5 = no apparent image blurring), and image artifact and noise (ranging from 1 = extensive image artifact and noise to 5 = no apparent artifact and noise) (9).

#### **Statistical Analysis**

All statistical analyses were performed using SPSS version 20.0 (IBM Corp., Armonk, NY, USA). All recorded data were presented as means  $\pm$  SDs. Quantitative imaging parameters (BN, SNR, and CNR) and subjective image assessment for the low-dose CT with three reconstruction algorithms and non-low-dose CT were compared using Friedman tests, followed by Wilcoxon signed-rank tests. Interobserver agreement for the subjective image analyses was calculated using Cohen's kappa statistics with quadratic weighting, and estimation of the overall kappa was based on the study of Landis and Koch (10) as follows: slight agreement (0.41–0.60), substantial agreement (0.61–0.80), and almost perfect agreement (0.81–1.00) (10). A p value of <

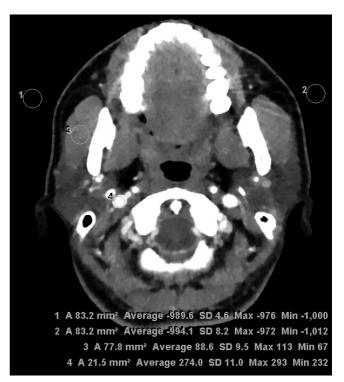

**Fig. 1. Assessment of objective image quality at parotid gland level.** Regions of interest were drawn to bilaterally measure SD of air (background noise) and attenuation of masseter muscle and internal jugular vein for estimation of signal-to-noise ratio and contrast-tonoise ratio. SD = standard deviation

# Korean Journal of Radiology

BN	SNR <sup>†</sup>	CNR <sup>‡</sup>
$11.73 \pm 4.06$	7.33 ± 2.03	$9.02 \pm 3.18$
8.77 ± 3.85	10.20 ± 3.29	$16.62 \pm 6.54$
4.24 ± 3.77	23.93 ± 7.49	25.76 ± 11.88
$9.4 \pm 12.75$	$14.36 \pm 6.66$	$19.51 \pm 11.23$
0.602	0.865	0.064
< 0.001*	< 0.001*	< 0.001*
0.106	0.106	0.011*
0.037*	0.011*	0.602
1.000	1.000	1.000
0.268	0.171	1.000
	11.73 ± 4.06 8.77 ± 3.85 4.24 ± 3.77 9.4 ± 12.75 0.602 < 0.001* 0.106 0.037* 1.000	$\begin{array}{cccccccccccccccccccccccccccccccccccc$

Table 1. Results of Objective Analyses of Reconstruction Techniques for CT in Evaluation of Parotid Gland Masses

\*p < 0.05, <sup>†</sup>SNR measured at MM, <sup>‡</sup>CNR between MM and internal jugular vein. BN = background noise, CNR = contrast-to-noise ratio, FBP = filtered back projection, iDose<sup>4</sup> = hybrid iterative reconstruction, IMR = knowledge-based iterative model reconstruction, MM = masseter muscle, SNR = signal-to-noise ratio

0.05 was considered statistically significant.

### RESULTS

The results of the objective image analyses are summarized in Table 1. The mean BN value was significantly lower with the IMR algorithm than with the FBP (4.24  $\pm$ 3.77 vs. 11.73  $\pm$  4.06, *p* < 0.001) and iDose<sup>4</sup> algorithm  $(4.24 \pm 3.77 \text{ vs. } 8.77 \pm 3.85, p = 0.037)$ , while the mean SNR value was significantly higher with the IMR algorithm than with the FBP (23.93  $\pm$  7.49 vs. 7.33  $\pm$  2.03, p < 0.001) and iDose<sup>4</sup> algorithms  $(23.93 \pm 7.49 \text{ vs. } 10.20 \pm 3.29, p =$ 0.011). The mean CNR value was significantly higher with the IMR algorithm, compared with that of FBP (25.76  $\pm$ 11.88 vs. 9.02  $\pm$  3.18, p < 0.001), although there was no significant difference in the CNR value between the IMR and iDose<sup>4</sup> algorithms (25.76  $\pm$  11.88 vs. 16.62  $\pm$  6.54, p = 0.602). Furthermore, while lower BN and higher SNR and CNR values were obtained in IMR-generated low-dose CT, compared with non-low-dose CT, there were no statistically significant differences between them (9.4  $\pm$  12.75, p =0.268; 14.36  $\pm$  6.66, p = 0.171; and 19.51  $\pm$  11.23, p = 1.000, respectively).

The results of subjective image analyses are shown in Table 2. The four groups were compared using Friedman test, with similar or better subjective image quality scores for low-dose CT using an IMR algorithm compared with those obtained with low-dose CT using FBP and iDose<sup>4</sup> algorithms, as well as with non-low-dose CT, with regard to overall image quality, delineation of tumor, and image artifact and noise (IMR vs. other three algorithms, 4 vs. 3–4, 4 vs. 3–4, and 3–4 vs. 2–3) (Figs. 2, 3). However, there was no significant difference in subjective image quality scores for all pairs among the four groups, except in the comparison of FBP vs. IMR algorithms, according to Wilcoxon signed-rank tests following Friedman tests (p = 0.028, 0.002, and 0.001 for reader 1 and p = 0.021, 0.011, and 0.008 for reader 2, respectively). Meanwhile, according to only reader 2, the score for image sharpness was significantly lower for the low-dose CT with IMR and iDose<sup>4</sup> algorithm than for FBP (p = 0.002 and p = 0.021, respectively), although there was no significant difference in the score for image sharpness between low-dose CT using the three reconstruction algorithms and non-low-dose CT images for reader 1.

Interobserver agreements for the subjective image analyses were moderate to substantial for all parameters (overall image quality:  $\kappa = 0.46$ , delineation of the tumor contour:  $\kappa = 0.58$ , image sharpness:  $\kappa = 0.67$ , and artifact and noise:  $\kappa = 0.57$ ).

The average CTDI<sub>vol</sub> and DLP values with low-dose CT were  $3.78 \pm 0.94$  mGy and  $149.22 \pm 40.69$  mGy-cm, respectively. The average CTDI<sub>vol</sub> was 73.71% lower (3.78 mGy vs. 14.38 mGy) for low-dose CT than for non-low-dose CT with various scanners (Table 3).

## **DISCUSSION**

In the present study, we compared the image quality of low-dose CT with IMR and non-low-dose CT with conventional reconstruction in patients with parotid gland masses. Our results demonstrated that low-dose CT with

		Ĺ	Low-Dose CT*	*					Compari	Comparison 2 ( <i>P</i> ) <sup>‡</sup>			
Parameters	Readers	FBP	iDose <sup>4</sup>	IMR	Non-Low- Dose CT*	Comparison 1 ( <i>P</i> )⁺	FBP vs. iDose⁴	FBP vs. IMR	FBP vs. Non-Low- Dose CT	iDose <sup>4</sup> vs. IMR	iDose <sup>4</sup> vs. Non-Low- Dose CT	IMR vs. Non-Low- Dose CT	Interobserver Agreement <sup>§</sup>
Overall image	R1	3 (2–4)	3 (2-4) 4 (3-4) 4 (3-4)	4 (3–4)	4 (2–5)	0.009	0.215	0.028	0.268	1.000	1.000	1.000	0.46
quality	R2	3 (2–3)	3 (2-3) 4 (3-4) 4 (3-4)	4 (3–4)	4 (2–5)	0.002	0.021	0.021	0.064	1.000	1.000	1.000	
Delineation of	R1	3 (2–4)	3 (2-4) 4 (4-5)	4 (4–5)	3 (2–5)	0.001	0.497	0.002	0.602	0.407	1.000	0.331	0.58
tumor	R2	3 (2–4)	4 (3–5)	4 (4–5)	4 (1–5)	< 0.001	0.011	0.011	0.064	1.000	1.000	1.000	
Tmonorado oscur	R1	4 (2–4)	3 (2–4)	2 (2–4)	3 (1–5)	0.240	0.215	0.064	0.268	1.000	1.000	1.000	0.67
umage snarpness	R2	4 (3–4)	3 (3–4)	2 (2–3)	4 (1–5)	0.001	0.021	0.002	0.171	1.000	1.000	0.865	
Noise and	R1	2 (1–4)	3 (2–3) 4 (2–4)	4 (2–4)	3 (1–4)	0.006	0.331	0.001	1.000	1.000	1.000	0.331	0.57
artifacts	R2	2 (1–2)	2 (1–2) 3 (2–4) 3 (2–4)	3 (2–4)	3 (2–3)	0.001	0.049	0.008	0.064	1.000	1.000	1.000	
*Values indicate median (range), $^{\dagger}p$ < 0.05 indicates that there was/were pair/pairs showing significant difference for six pairs in four different data sets according to Friedman test, $^{\circ}$ Values indicate comparison results for six pairs in four different data sets according to Wilcoxon signed-rank tests following Friedman tests, $^{\circ}$ Values indicate kappa scores.	median (ran comparisol	ige), $^{\dagger}p < 0$ n results fo	.05 indicate r six pairs ii	s that ther four diffen	e was/were p rent data set:	air/pairs showin s according to W	g significan ilcoxon sigr	t difference red-rank tes	for six pairs ts following	in four diffe Friedman tes	rent data sei ts, <sup>§</sup> Values ii	ts according t dicate kappa	to Friedman a scores.

kjronline.org

knowledge-based IMR yielded comparable objective and subjective measures of image quality, compared with nonlow-dose CT as well as other reconstruction algorithms, and this finding was consistent with the results of previous studies (4-7).

Recently, several studies have reported the advantages of the IMR algorithm for CT evaluation of other body parts (11,12). We decided to assess the utility of this technique for parotid gland imaging, which is susceptible to interference by streak artifacts derived from dental amalgam restorations that are frequently observed on CT images reconstructed with FBP algorithms (2). Furthermore, image contrast is another important parameter to determine the precise extent of the mass on CT, because the majority of parotid gland tumors are pleomorphic adenomas, which show poor contrast enhancement on CT images obtained 30 seconds after contrast administration and are difficult to detect against the background of parotid gland tissue (13).

Although the conventional FBP technique is the most widely used CT reconstruction algorithm because of fast and efficient reconstruction, it can result in image deterioration due to systemic geometric distortion and streak artifacts with insufficient data collection (14). With rapid advances in computer technologies, iterative reconstruction algorithms represent an innovation characterized by repeated modification processes with multiple iteration correction steps. This technique has dramatically improved the overall image guality through noise reduction and adequate resolution (3, 15). IMR is the latest knowledgebased or model-based iterative reconstruction algorithm offered by Philips Healthcare. It optimizes the image reconstruction process by reflecting image and data statistics and systemic models. Therefore, the IMR algorithm requires a longer reconstruction time. However, we used the latest processors with greater computational capacity in the present study, which vielded an average reconstruction time of approximately 5 minutes only, which is acceptable for clinical use.

In the present study, we performed objective and subjective image analyses using several imaging parameters. Among the quantitative imaging parameters, CNR describes the extent to which differences in attenuation between two different regions increase above the pixel-to-pixel variations (16). Thus, CNR represents an excellent image quality parameter for the detection of low-contrast lesions. In the present study, CNR was significantly higher for low-dose CT with IMR algorithm compared with FBP reconstruction, and





greatly aids the detection and characterization of parotid masses, considering that different tumors with different cell types and enhancement patterns develop in the parotid gland. In addition, we assessed artifacts and noise together, and found that low-dose CT with IMR resulted in significantly lesser overall noise and artifacts, compared

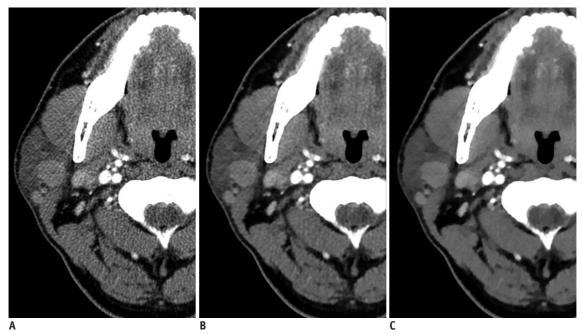

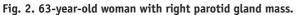

Three axial image sets reconstructed using FBP (A), iDose<sup>4</sup> (B), and IMR (C) algorithms. Compared with FBP- and iDose<sup>4</sup>-reconstructed images, significant decrease in streak artifacts related to dental amalgam was observed in parotid area with better conspicuity and definition of tumor margins in iterative model-reconstructed image. However, iterative model-reconstructed image showed relatively poor image sharpness, compared with FBP- and iDose<sup>4</sup>-reconstructed images. FBP = filtered back projection, iDose<sup>4</sup> = hybrid iterative reconstruction, IMR = knowledge-based iterative model reconstruction

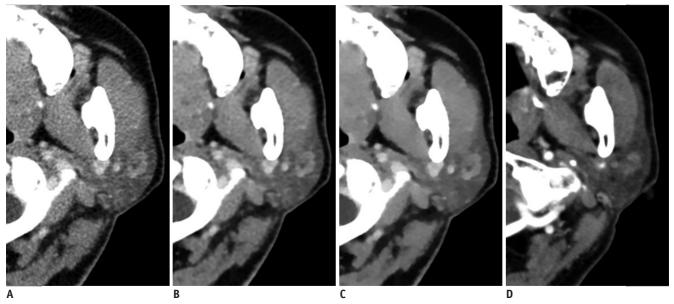

Fig. 3. 68-year-old man with left parotid gland mass.

Four axial image sets of low-dose CT reconstructed using FBP (A), iDose<sup>4</sup> (B), and knowledge-based IMR (C) algorithms and non-low-dose CT (D). Compared with FBP- and iDose<sup>4</sup>-reconstructed images as well as non-low-dose CT, there is significant decrease in noise associated with parotid region and significantly better contrast and characterization of tumor in iterative model-reconstructed image. Parotid tissue appears blotchy and pixelated in iterative model-reconstructed image.



Parameters	Low-Dose CT	Non-Low-Dose CT	
CTDI <sub>vol</sub> (mGy)	3.78 ± 0.94	$14.38 \pm 6.43$	
DLP (mGy-cm)	$149.22 \pm 40.69$	466.99 ± 189.67	
CTDL - CT dose index volume. DLP - dose longth product			

 $CTDI_{vol} = CT$  dose index volume, DLP = dose length product

with other reconstruction algorithms and non-low-dose CT, which was especially apparent with streak artifacts caused by dental amalgam restorations interfering with the evaluation of the parotid gland and Stensen duct.

While the average score of subjective imaging parameters for overall image quality and delineation of the parotid mass was significantly higher with IMR compared with FBP, probably due to significant noise reduction, image sharpness was worse in CT with the IMR algorithm, compared with FBP and non-low-dose CT in the present study. This result might be associated with distinct image features obtained using iterative reconstruction techniques, such as a unique plastic texture and a blotchy, pixelated appearance, as reported previously (17). Among the various image quality optimization methods applied for iterative reconstruction, the total variation minimization method has been widely used (18). However, it inevitably results in excessive smoothing of images because of its basic assumption. Therefore, a characteristic texture of CT images reconstructed using iterative reconstruction techniques may be observed in the form of oversmoothing in edge regions and a blotchy, pixelated appearance in nonedge regions (19), which might affect the image sharpness. Nevertheless, we believe that the unique image texture obtained with IMR might not affect or may only slightly affect the accurate diagnosis of parotid galnd masses with IMR in this study.

Previous phantom studies demonstrated that IMR enables a dose reduction of 60–80%, compared with FBP (20). In the present study, the mean DLP for CT performed at 100 kVp with the IMR algorithm was  $149.22 \pm 40.69$ mGy-cm, and this was approximately 74% lower than the values obtained for CT performed at 120 kVp with the FBP algorithm at our institution. This result indicates that IMR undoubtedly offers further radiation dose reduction, compared with other reconstruction techniques, without severely compromising the image guality.

This study has several limitations. First, the image quality was analyzed on the basis of semiquantitative and qualitative parameters, and phantom experiments provide more accurate and comprehensive information about the image quality using various physical metrics, such as the

modulation transfer function, section sensitivity profile, and noise power spectrum (21, 22). Second, although reviewers were blinded during subjective image analyses, they may be able to distinguish the four image sets because of the unique image texture obtained with IMR, resulting in assessment bias. Third, we failed to compare the diagnostic performance indicators (such as sensitivity and specificity) for the reconstruction algorithms because all patients carried parotid gland masses. Finally, only 42 patients were included in the study and non-low-dose CT was available only in 10 patients. Future studies with larger sample sizes determined by statistical power analysis are necessary to elucidate our findings.

In conclusion, despite unique plastic texture and blotchy pixelated appearance of images with IMR algorithm, CT evaluation with knowledge-based IMR is a feasible alternative to non-low-dose CT, without significantly affecting image quality in patients with parotid gland tumors.

# REFERENCES

- 1. Lin CC, Tsai MH, Huang CC, Hua CH, Tseng HC, Huang ST. Parotid tumors: a 10-year experience. Am J Otolaryngol 2008:29:94-100
- 2. Barrett JF, Keat N. Artifacts in CT: recognition and avoidance. Radiographics 2004;24:1679-1691
- 3. Geyer LL, Schoepf UJ, Meinel FG, Nance JW Jr, Bastarrika G, Leipsic JA, et al. State of the art: iterative CT reconstruction techniques. Radiology 2015;276:339-357
- 4. Halpern EJ, Gingold EL, White H, Read K. Evaluation of coronary artery image quality with knowledge-based iterative model reconstruction. Acad Radiol 2014;21:805-811
- 5. Khawaja RDA, Singh S, Blake M, Harisinghani M, Choy G, Karaosmanoqlu A, et al. Ultra-low dose abdominal MDCT: using a knowledge-based iterative model reconstruction technique for substantial dose reduction in a prospective clinical study. Eur J Radiol 2015;84:2-10
- 6. Park SB, Kim YS, Lee JB, Park HJ. Knowledge-based iterative model reconstruction (IMR) algorithm in ultralow-dose CT for evaluation of urolithiasis: evaluation of radiation dose reduction, image quality, and diagnostic performance. Abdom Imaging 2015;40:3137-3146
- 7. Ryu YJ, Choi YH, Cheon JE, Ha S, Kim WS, Kim IO. Knowledgebased iterative model reconstruction: comparative image quality and radiation dose with a pediatric computed tomography phantom. Pediatr Radiol 2016;46:303-315
- 8. Shrimpton PC, Hillier MC, Lewis MA, Dunn M. National survey of doses from CT in the UK: 2003. Br J Radiol 2006;79:968-980
- 9. Jessen KA, Panzer W, Shrimpton PC, Bongartz G, Gelejins J, Tosi G, et al. EUR 16262: European guidelines on quality



*criteria for computed tomography*. Luxembourg: Office for Official Publications of the European Communities, 2000

- 10. Landis JR, Koch GG. The measurement of observer agreement for categorical data. *Biometrics* 1977;33:159-174
- 11. Hu Y, Pan S, Zhao X, Guo W, He M, Guo Q. Value and clinical application of orthopedic metal artifact reduction algorithm in CT scans after orthopedic metal implantation. *Korean J Radiol* 2017;18:526-535
- Lim HJ, Chung MJ, Shin KE, Hwang HS, Lee KS. The impact of iterative reconstruction in low-dose computed tomography on the evaluation of diffuse interstitial lung disease. *Korean J Radiol* 2016;17:950-960
- 13. Choi DS, Na DG, Byun HS, Ko YH, Kim CK, Cho JM, et al. Salivary gland tumors: evaluation with two-phase helical CT. *Radiology* 2000;214:231-236
- 14. Shepp LA, Logan BF. The Fourier reconstruction of a head section. *IEEE Trans Nucl Sci* 1974;21:21-43
- 15. Seibert JA. Iterative reconstruction: how it works, how to apply it. *Pediatr Radiol* 2014;44 Suppl 3:431-439
- 16. Hendrick RE. Breast MRI: fundamentals and technical aspects.

New York, NY: Springer Science & Business Media, 2007

- Yasaka K, Katsura M, Akahane M, Sato J, Matsuda I, Ohtomo K. Model-based iterative reconstruction for reduction of radiation dose in abdominopelvic CT: comparison to adaptive statistical iterative reconstruction. *Springerplus* 2013;2:209
- Sidky EY, Pan X. Image reconstruction in circular conebeam computed tomography by constrained, total-variation minimization. *Phys Med Biol* 2008;53:4777-4807
- 19. Qi H, Chen Z, Zhou L. CT image reconstruction from sparse projections using adaptive TpV regularization. *Comput Math Methods Med* 2015;2015:354869
- Mehta D, Thompson R, Morton T, Dhanantwari A, Shefer E. Iterative model reconstruction: simultaneously lowered computed tomography radiation dose and improved image quality. *Med Phys Int J* 2013;2:147-155
- 21. Boone JM. Determination of the presampled MTF in computed tomography. *Med Phys* 2001;28:356-360
- Siewerdsen JH, Cunningham IA, Jaffray DA. A framework for noise-power spectrum analysis of multidimensional images. *Med Phys* 2002;29:2655-2671