www.surgicalneurologyint.com



Surgical Neurology International

Editor-in-Chief: Nancy E. Epstein, MD, Clinical Professor of Neurological Surgery, School of Medicine, State U. of NY at Stony Brook.

SNI: Pediatric Neurosurgery

Editor Frank Van Calenbergh, MD University Hospitals; Leuven, Belgium



Case Report

Neurosurgical aspects and clinical outcomes on the treatment of Cushing disease in pediatric patients: Case series and literature review

Nicole M. Castillo-Huerta¹, Joanna I. Carassa de la Cruz¹, Luz Quispe-Garate², María A. Lévano-Martínez¹, Bianca Miranda Cabrera³, Erick Custodio Sheen⁴

¹School of Medicine, Universidad Peruana Cayetano Heredia, Lima, Peru, ²School of Medicine, Universidad Nacional Mayor de San Marcos, Lima, Peru, Departments of ³Pediatric Endocrinology and ⁴Pediatric Neurosurgery, Hospital Nacional Edgardo Rebagliati Martins, Lima, Peru.

E-mail: *Nicole M. Castillo-Huerta - nicole.castillo@upch.pe; Joanna I. Carassa de la Cruz - joanna.carassa@upch.pe; Luz Quispe-Garate - luz.quispe4@unmsm.edu.pe; María A. Lévano-Martínez - maria.levano.m@upch.pe; Bianca Miranda Cabrera - bianca.miranda.c@upch.pe; Erick Custodio Sheen - javiercustodiosheen@gmail.com



***Corresponding author:** Nicole M. Castillo-Huerta, School of Medicine, Universidad Peruana Cayetano Heredia, Lima, Peru.

nicole.castillo@upch.pe

Received : 19 January 2023 Accepted : 16 March 2023 Published : 07 April 2023

DOI 10.25259/SNI_64_2023

Quick Response Code:



ABSTRACT

Background: Cushing disease (CD) is a state of hypercortisolism caused by an adrenocorticotropic hormone-(ACTH) producing pituitary adenoma which rarely occurs in pediatric patients. The outstanding features are weight gain and growth retardation. However, the insidious onset and rarity of the disease in children and adolescents often result in delayed diagnosis.

Case Description: We present five patients <14 years of age who underwent neurosurgical treatment for CD at the Department of Neurosurgery of a public referral hospital in Lima, Peru. Age at diagnosis ranged from 5.5 to 12.5 years with a history of disease from 9 months to 3.5 years of moderate to severe stunting and obesity, among other features of Cushing syndrome (CS). Although biochemical tests and cerebral imaging were crucial for the diagnosis, confirmation was made by bilateral petrosal sinuous sampling. Regarding treatment, three patients underwent transcranial surgery, one patient underwent endoscopic transsphenoidal surgery, and one patient underwent microscopic transsphenoidal surgery. None of the patients underwent radiotherapy or pharmacological treatment. Only one patient had a recurrence and achieved remission until an endoscopic transsphenoidal approach was performed. Short- and long-term endocrinologic follow-up is also described in detail.

Conclusion: CD is a heterogeneous disorder that requires multidisciplinary diagnosis and management. Transsphenoidal selective adenomectomy is the optimal treatment because of its higher remission rates. However, technical and anatomic aspects should be considered in pediatric patients.

Keywords: Pediatric, Pituitary adrenocorticotropic hormone hypersecretion, Transcranial surgery, Transsphenoidal surgery, Treatment outcome

INTRODUCTION

Cushing syndrome is a hormonal disorder due to prolonged cortisol exposure. The most common cause in the pediatric population, as at any age, is exogenous administration of glucocorticoids. On the other hand, endogenous hypercortisolism is a rare condition in children, but when it occurs, an ACTH-secreting pituitary adenoma, known as Cushing disease, is the most common finding.^[22] The clinical manifestations are typical of hypercortisolism, but in children and

This is an open-access article distributed under the terms of the Creative Commons Attribution-Non Commercial-Share Alike 4.0 License, which allows others to remix, transform, and build upon the work non-commercially, as long as the author is credited and the new creations are licensed under the identical terms. ©2023 Published by Scientific Scholar on behalf of Surgical Neurology International

adolescents, weight gain and growth disturbances are the prominent features.^[30] The insidious onset of signs and symptoms, together with the rarity of the disease in pediatric patients often leads to delayed diagnosis.^[29] The first-line neurosurgical treatment is removal of the adenoma through a transsphenoidal approach, which may also be accompanied by radiotherapy.^[11] Endoscopic transsphenoidal surgery has been shown to be more efficient compared with microscopic transsphenoidal and transcranial surgery.^[11,32] After successful treatment, parameters for growth, weight, and sexual development usually improve, but residual defects remain in some children.^[38] This study aims to describe the neurosurgical aspects of treatment and endocrinologic parameters during follow-up of five children with CD. A review of the literature on updates in neurosurgical treatment and clinical parameters after surgery in pediatric patients with CD is provided.

RESULTS

Five patients aged <14 years underwent neurosurgery for CD in the Department of Pediatric Neurosurgery at the "Hospital Nacional Edgardo Rebagliati Martins" in Lima, Peru, between 2016 and 2022. Age at diagnosis ranged from 5.5 to 12.5 years with a history of disease from 9 months to 3.5 years of moderate to severe stunting and obesity, among other features associated with CS, such as cushingoid facies, cervical hump, and acanthosis nigricans [Table 1]. A series of biochemical tests and cerebral imaging exams were performed according to an institutional algorithm for the diagnosis of CD in children [Figure 1 and Table 2]. Confirmation was performed in each patient by bilateral petrosal sinus sampling (BPSS). For treatment, three patients underwent transcranial surgery, one patient underwent endoscopic transsphenoidal surgery, and one patient underwent microscopic transsphenoidal surgery [Table 3]. Neither radiotherapy nor medical treatment was applied. Annual follow-up showed improvement in parameters related to growth, weight, sexual development, and other features [Table 4]. Exemplary cases are shown photographically in Figures 2 and 3

CASE 1

A 13-year-old male child presented to the outpatient consultation because he had been ill for 3 years. His mother reported weight gain, darkening of the posterior neck, the appearance of a cervical hump, and episodic headaches that were later accompanied by tinnitus. His clinical presentation consisted of a cushingoid facies, hair proliferation, acanthosis nigricans, a cervical hump, lipomastia, central obesity, headache, tinnitus, abdominal stretch marks, and hypertension. Serologic testing confirmed endogenous hypercortisolism, although magnetic resonance imaging (MRI) was found to be normal. Subsequently, the petrosal sinus sampling revealed a right-sided pituitary adenoma. Two years after diagnosis, a complete resection of a microadenoma through an endoscopic transsphenoidal approach. Apart from an increase in mean arterial blood pressure, which was

Table 1: Clinical asp	pects at diagnosis.				
Aspect	Patient 1	Patient 2	Patient 3	Patient 4	Patient 5
Sex Presentation	M Cushingoid facies, cervical hump, headache, acanthosis nigricans lipomastia, central obesity, stretch marks, hair increase, emotional lability, hypertension	F Cushingoid facies, cervical hump, axillary odor, gynecomastia, pubic hair, central obesity, hypertension	M Cushingoid facies, cervical hump, acne, facial flushing, acanthosis nigricans, central obesity, stretch marks, hirsutism, hypertension	F Cushingoid facies, tendency to sleep, central obesity	M Cushingoid facies, cervical hump, acne, headache, acanthosis nigricans, hirsutism, central obesity
Age at diagnosis (years)	12.2	5.5	8.4	12	12.5
Time until diagnosis (years)	3	3	0.75	2.5	3.5
Height (SDS)	-1.72	-3.43	-2.15	-2.66	-2.42
Weight (SDS)	1.92	1.81	1.95	1.52	1.15
BMI (SDS)	2.82	3.82	2.98	0.06	2.50
Tanner stage	G2 PH 1	B1 PH 3	G1 PH 1	B1 PH 3	G1 PH 1
Bone age (months*)	NA	9	16	14	11

BMI: Body mass index, B: Breast, F: Female, G: Genitalia, M: Male, NA: Not available, PH: Pubic hair, SDS: Standard deviation score. *Delta of true bone age and reported bone age by Greulich and Pyle.

T-11-2 Conformation of diamonia					
Table 2: Confirmation of diagnosis.					
Aspect	Patient 1	Patient 2	Patient 3	Patient 4	Patient 5
Urine free cortisol (µg/24 h)	464.3	299.7	1754.3	536	262.3
Serum cortisol 8 am–4 pm–11 pm (µg/dL)	18.10-12.90-12.10	27.9-16.9-17.8	24.80-29.10-22.40	19.7-6.6-4.3	16.4-16-14.10
DST 1 mg (cortisol µg/dL)	NA	10.1	28.3	NA	NA
Serum ACTH (pg/mL)	42.8	37.28	37.8	30.7	136
DST 8 mg					
Basal cortisol (µg/dL)	17.40	27.9	28.4	17.7	16.2
Cortisol after suppression (µg/dL)	1.39	2.34	2.46	1.1	0.3.08
Basal ACTH (pg/mL)	29.80	37.28	57.8	NA	NA
ACTH after suppression (pg/mL)	7.45	8.96	13.1	NA	NA
TSH (Uui/mL)	2.46	0.962	0.987	1.04	1.62
Free T4 (ng/dL)	1.19	1.2	1.08	1.1	1.21
Size	Microadenoma	Microadenoma	Microadenoma	Microadenoma	Microadenoma
Location					
MRI	Ν	Ν	R	R	L, ML
BPSS	L	L	R	R, ML	L, ML
Histology	No	Yes	Yes	No	No

ACTH: Adrenocorticotropic hormone, BPSS: Bilateral petrosal sinuous sampling, DST: Dexamethasone supression text, L: Left, ML: Midline, MRI: Magnetic resonance imaging, NA: Not available, N: Normal, R: Right, T4: Thyroxine, TSH: Thyroid-stimulating hormone.

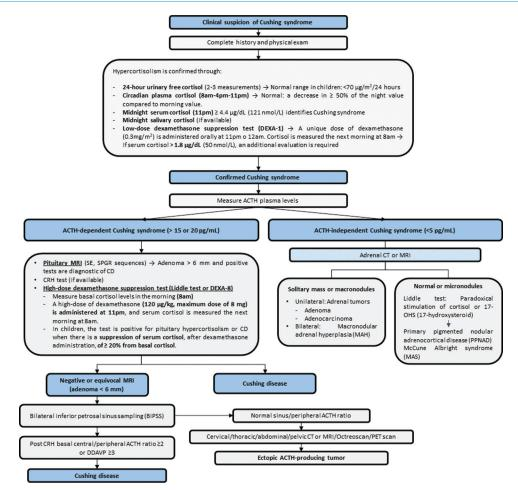

Figure 1: Diagnostic algorithm for Cushing disease in pediatric patients. ACTH: Adrenocorticotropic hormone, CD: Cushing disease, CRH: Corticotropin-releasing hormone, CT: Computed tomography, DDAVP: desmopressin, MRI: Magnetic resonance imaging, PET: Positron emission tomography, SE: Spin echo, SPGR: Spoiled gradient-recalled acquisition.

Table 3: Neurosurgical asp	pects.				
Aspect	Patient 1	Patient 2	Patient 3	Patient 4	Patient 5
Number of surgeries Surgery	1	1	1	3	1
Туре	ETS@#	TC	TC	1° TC 2° MTS 3° ETS	MTS
Complications	Increased MAP after placement of adrenaline in nostrils	No	No	2° Massive bleeding	No
Recurrence (months)	No	No	No	3	No
Cortisol 8 am (μ g/dL)					
Immediate	NA	35.8	84.7	5.48	<1.00
Week	NA	4.75	<1.00	19.1	<1.00
ACTH 8 am (µg/dL)					
Immediate	NA	<5	15.4	17.9	12.8
Week	NA	<5	6.72	48.4	8.37

ACTH: Adrenocorticotropic hormone, ETS: Endoscopic Transsphenoidal surgery, MAP: Mean arterial pressure, MTS: Microscopic transsphenoidal surgery, NA: Not available, TC: Transcranial surgery

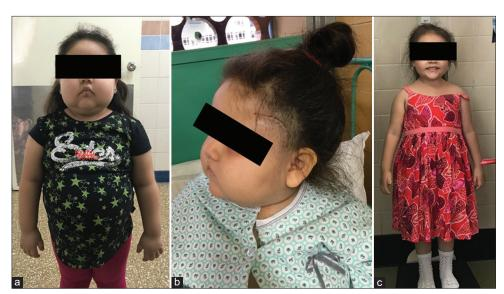

Figure 2: Patient before surgery (a), after transcranial surgery through mini-pterional approach (b), and at 1-year follow-up. No intraoperative or postoperative complications occurred.

satisfactorily treated, no complications occurred. The patient progressed favorably and is currently under endocrinological monitoring. Since surgery was recently performed, follow-up after 1 month is offered [Table 4].

CASE 2

A 5-year-old female child presented to the outpatient clinic because she had been ill for 3 years. The mother reported having noticing body and facial changes, and axillary odor. On physical examination, the child presented cushingoid facies, facial flushing, a cervical hump, gynecomastia, pubic hair, central obesity, short stature, and hypertension.

In suspicion of hypercortisolism, the complete blood test algorithm was held and CD was diagnosed. The MRI was interpreted as normal. The diagnosis was definitively confirmed through the petrosal sinus sampling, which demonstrated a left-sided pituitary corticotroph adenoma. One month after diagnosis, a complete excision of the pituitary gland was performed via a transcranial approach (mini-pterional craniotomy). The patient did not have a recurrence, and she continues her follow-up visitis with the pediatric endocrinologist for postsurgical hypopituitarism. After 2 years, due to the patient's persistent short stature, growth hormone therapy was initiated.

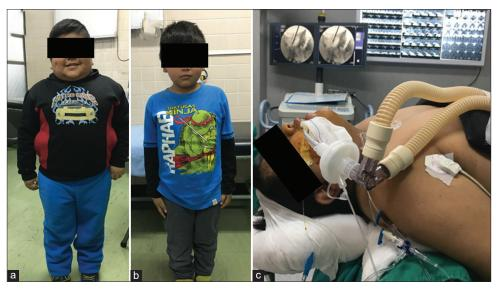

Figure 3: Patient before transcranial surgery through mini-pterional approach (a) and at 1-year follow-up (b). Another patient in position for microscope-guided endonasal transsphenoidal surgery (c).

CASE 3

An 8-year-old male child presented to the outpatient consultation with a 2-year history of illness. The mother reported weight gain, hair growth, facial acne, and axillary odor. On physical examination, the child showed central obesity, cushingoid facies, a cervical hump, facial flushing, acne, acanthosis nigricans, hirsutism, abdominal stretch marks, and hypertension. Laboratory tests confirmed endogenous hypercortisolism. The MRI revealed a rightsided pituitary microadenoma. The petrosal sinus sampling confirmed the location of the adenoma, and a diagnosis of CD was established. The patient underwent transcranial surgery (mini-pterional craniotomy) with total exeresis of the pituitary gland. The child did not present recurrence.

CASE 4

A 12-year-old female adolescent presented to the outpatient consultation with an illness history of 2.5 years. The father stated that he noticed a short stature for her age, increased body and facial hair, and a round face. He also reported her child was forgetful and tired. On physical examination, the child had cushingoid facies, short stature, hirsutism, and central obesity. Laboratory tests confirmed endogenous hypercortisolism. The MRI showed a microadenoma on the right side and midline, which was later confirmed by petrosal sinus sampling test. Initially, a selective adenomectomy through a transcranial approach was performed. However, due to persistent hypercortisolism, a hypophysectomy through a microscopic transsphenoidal approach was then intended after 6 months. Unfortunately, a neoformation of the intercavernous sinus in the sellar diaphragm provoked abundant bleeding when opening it, and the operation was aborted. A third and definitive procedure was performed through an endoscopic transsphenoidal approach. The patient continues her control queries with the pediatric endocrinologist for postsurgical hypopituitarism.

CASE 5

A 12-year-old male adolescent presented to the outpatient consultation with an illness history of 4 years. The mother stated that she noticed weight gain and short stature. She also reported hyperpigmentation of the skin and acne. Two years earlier, hair began to appear on her face and body. An MRI showed an intrasellar pituitary expansion process, located inferomedially in the adenohypophysis. The patient denied impaired vision and nausea but reported joint pain in the knees, and lumbar region. Laboratory tests revealed endogenous hypercortisolism. Physical examination, confirmed the presence of facial acne, acanthosis nigricans, dry skin, hypertrichosis, and cushingoid facies. At other consultations, the patient reported occasional headache and mild fatigue. He was referred to the Department of Pediatric Neurosurgery for microscopic transsphenoidal surgery. The patient has been following her control queries with the pediatric endocrinologist for 2 years.

DISCUSSION

Clinical presentation

CD has an insidious onset in most children and is usually manifested by gain, lack of height gain, and changes in facial

Table 4: Postoperative outcomes.	ve outcomes.														
Aspect	Patient 1			Patient 2					Patient 3	nt 3			Patient 4	Patient 5	int 5
	1 month	1 year	2 year	3 year	5 year	6 year	1 year	2 year	3 year	4 year	5 year	6 year	1 year	1 year	2 year
Height (SDS)	-2.63	-3.85	-4.87	-3.56	-2.85	-2.35	NA	-2.57	-2.59	NA	-1.8	-2.04	-3.49	-2.31	-2.1
Weight (SDS)	1.02	-0.01	-0.18	-0.24	0.17	-0.35	NA	-1.07	-1	NA	-0.35	-0.84	-0.46	0.95	0.34
Tanner stage	G3 PH 3	B1 PH	B1 PH	B1 PH	B1 PH	B2 PH	G1 PH	G1 PH	G1 PH	G1 PH	G1 PH	NA	B4 PH 4	G1 PH	G2 PH
•		с	ю	с	ю	ю	1	1	1	1	1			1	2
BMI (SDS)	2.62	2.30	2.71	2.27	2.95	2.34	NA	0.80	0.81	NA	1.02	NA	1.74	2.07	1.32
Pituitary function profile	rofile														
Cortisol (µg/dL)	<1	14.3*	\leq	13.7*	29.2	12.5*	$^{<1}$	\sim	5.92	\sim	2.91	$\stackrel{<}{\sim}$	\sim	\leq	\sim
ACTH (pg/mL)	NA	$\stackrel{<}{\sim}$	~ 5	<5	<5	<5	21.4	13.4	12.5	<5	NA	<5	13.3	8.37	20.70
Free T4 (ng/dL)	0.75	1.54	1.4	1.06	1.15	1.04	0.721	0.95	1.14	1.19	0.478	0.407	1.39	1.280	0.804
TSH (uUI/mL)	5.38	<0.004	0.007	0.005	<0.004	<0.004	0.07	NA	0.013	NA	NA	0.936	0.005	3.640	5.880
FSH (mUI/mL)	NA	<0.1	<0.1	NA	NA	NA	NA	0.7	1.22	NA	1.17	1.71	4.99	4.45	NA
LH (mUI/mL)	NA	0.11	<0.1	NA	NA	NA	NA	NA	0.7	NA	NA	0.57	5.39	2.19	NA
Estradiol (pg/mL)	NA	25	41.1	NA	<20	NA	NA	NA	NA	NA	NA	NA	35.1	NA	NA
Prolactina (ng/mL)	NA	<0.5	<0.5	NA	NA	NA	NA	<0.5	<0.5	<0.5	NA	<0.5	0.62	NA	11.40
IGF-1 (ng/mL)	243	34.3	41	255	343	362	41.4	27.6	44.8	198	383	117	96.1	255	189
ACTH: Adrenocorticotropic hormone, B: Breast, BMI: Body available, PH: Pubic hair, SDS: Standard deviation score, T4:	tropic hormon ir, SDS: Stands	ne, B: Breas ard deviatio	t, BMI: Bod on score, T4	~ *	x, FSH: Fol *Post-hid1	licle-stimul.	FSH: Follicle-stimulating hormone, Post-hidrocortisone administration	one, G: Geni ion	talia, IGF-1:	Insulin-like	growth fac	tor 1, LH:]	mass index, FSH: Follicle-stimulating hormone, G: Genitalia, IGF-1: Insulin-like growth factor 1, LH: Luteinizing hormone, NA: Not Ihvroxine. *Post-hidrocortisone administration	iormone, N/	A: Not
	(

appearance.^[30] Other common symptoms and signs are headache, emotional lability, hypertension, and hirsutism.^[30] It is also mildly common to see acne and striae on the skin. Striae are almost never present in children between the ages of 5 and 7, but they are more frequent in older patients.^[30,33] Furthermore, pubescent children may present with virilization, evidenced by an advanced in Tanner pubic hair stage compared with testicular volume or breast development.^[33]

It is important to add that subtle or subclinical presentation is uncommon. Nevertheless, parents and general practitioners fail to identify the pathological changes in the child's appearance. For this reason, the duration of symptoms until a diagnosis ranges from 0.5 to 3.5 years.^[38] Compared to adults with this disease, in children, symptoms such as sleep disturbances, memory problems, easy bruising, and muscle weakness are less common.^[30,33]

Regarding a gender-dependent analysis in the context of pediatric CD, contrary to the situation in adults, the distribution between males and females is equal, but male patients have higher body mass index, shorter stature, and higher elevated plasma ACTH levels.^[20] This suggests a possibly more aggressive presentation in boys.

Diagnosis

The diagnosis of CD is based on clinical suspicion, laboratory tests, and medical imaging. After excluding prolonged exogenous glucocorticoid intake, the first step is to measure cortisol levels by the following tests: 24-hour urinary free cortisol (UFC), dexamethasone suppression test (DST), or late-night salivary/serum cortisol. Two abnormal results are required to confirm hypercortisolism.^[10]

A 24 hour-UFC with a cut-off value of >193 nmoL/day has a sensitivity of 88% in the pediatric population and serial measurements are recommended to increase its accuracy.^[3] The DST is another screening test that can be evaluated by two techniques: Overnight DST and low-dose DST.^[10]

Once the diagnosis of hypercortisolism is established, morning plasma ACTH levels are assessed to determine the etiology. Levels higher than 29 pg/mL suggest ACTHdependent CS with a sensitivity of 70% and a specificity of 100%, while values <5 pg/mL indicate ACTH-independent CS.^[3] To differentiate between ectopic ACTH secretion and CD, children must undergo a corticotropin-releasing hormone (CRH) stimulation test. Pituitary tumors respond to intravenous administration of CRH, resulting in an increase in ACTH and cortisol levels, with a sensitivity of 74% when cortisol levels increase by >20% from baseline, and a sensitivity of 81% when ACTH levels increase by >35% from basal values.^[24] To localize the pituitary tumor, the standard medical imaging technique is MRI with contrast.^[22] However, a special sequence called Spoiled Gradient Recalled (SPGR) is the optimal modality for detecting pituitary microadenomas due to its higher sensitivity compared with conventional and dynamic contrast-enhanced MRI.^[13,27] In post-contrast SPGR scans, the adenoma shows up as a hypointense lesion, which can have a small hyperintense focus in the center.^[27] The diagnosis of CD is confirmed by the presence of an adenoma >6 mm and concordant positive laboratory tests.^[6] If the tumor's size is <6 mm, BPSS must be performed.^[6]

BPSS is a confirmatory procedure used when MRI does not show a pituitary adenoma, its size is <6 mm or tests are inconclusive.^[6] It distinguishes CD from ectopic ACTH production and allows accurate localization and lateralization of the pituitary adenoma. An ACTH ratio between the inferior petrosal sinus and the periphery (IPS/P) of >2 before desmopressin or CRH stimulation and >3 after stimulation confirms CD.^[7,37] CRH stimulation was found to have a sensitivity of 87.5%, whereas desmopressin stimulation reported 83.33%.^[7,37] In our case series, two patients had a MRI reported as normal, and BPSS established the definitive diagnosis.

Management

is a heterogeneous disorder that requires CD multidisciplinary management by pediatric neurosurgeons, pediatric endocrinologists, and radiologists. Therapeutic options include medical treatment, pituitary surgery, and radiotherapy. As it is a localized tumor, the ideal procedure is surgical resection by selective adenomectomy. Surgical approaches include transcranial surgery, and endoscopic or microscopic transsphenoidal surgery.^[23] In the 2015 Endocrine Society Clinical Practice Guidelines on the treatment of CD, initial resection through transsphenoidal selective adenomectomy by an experienced pituitary surgeon is considered the optimal treatment for CD in children.^[23,32] In recent years, endoscopic transsphenoidal surgery has been preferred over microscopic transsphenoidal surgery due to its higher remission rates after the procedure, ranging from 65% to 90% in patients with microadenomas.^[5,17] Secondline treatments for patients who have undergone an initial noncurative surgery or for whom surgery is not feasible include a second transsphenoidal surgery, radiotherapy, medical therapy, and bilateral adrenalectomy.^[23]

Regarding transsphenoidal surgery, some technical and anatomical aspects, such as pneumatization of the sphenoid sinus and intercarotid distance, should be considered in pediatric patients. First, the surgical corridor is smaller in children due to their smaller nostrils, which makes maneuvering in the posterior fossa more difficult.^[34] In

addition, pneumatization of the sphenoid sinus is a process that begins at 2 years of age, so low pneumatization in children makes it difficult to identify bony landmarks and access the pituitary gland compared with adults.^[21] Likewise, the intercarotid distance and the piriform aperture width are both smaller before the age of 7 years of age.^[34] On the other hand, transcranial surgery is an alternative to the transsphenoidal approach that is indicated for dumbbell tumors with large suprasellar extension, multicompartmental tumors, and non-pneumatized sphenoid sinus.^[25]

Pituitary radiotherapy is a second-line treatment option following an unsuccessful surgery for pediatric CD and requires combination with pharmacological agents such as ketoconazole.^[18,28] To achieve remission, radiotherapy must be performed over several months; 87.5% of pediatric patients recover after 12 months of treatment.^[10] There are reports of long-term efficacy, which is more successful in children than in adults.^[1] Despite this, an important postoperative complication is growth hormone deficiency, which occurs in approximately more than 86% of patients, as well as permanent hypopituitarism.^[16,31]

Postoperative complications

Between transsphenoidal and transcranial approaches, the latter is associated with more postoperative complications.^[14] Although infrequent, complications of transsphenoidal procedures are more common in male patients under 10 years of age.^[14] These include diabetes insipidus (30.4%), panhypopituitarism (10.2%), visual disturbances (6.4%), brain bleeding, and CSF leakage (<5%).^[14] Other complications include persistence of high body mass index, growth hormone deficiency, and altered mental status (anxiety, depression, suicidal ideation, and mood disorders).^[10] Because of the higher incidence of visual deterioration and morbidity with transcranial surgery, transsphenoidal surgery is the preferred approach in children.^[25] In our case series, no patient experienced postoperative complications related to the transcranial or transsphenoidal approach, such as CSF leakage, infection, or optic nerve damage. On the other hand, radiotherapy remains a controversial treatment due to adverse consequences in children, such as impaired cognitive development.^[10]

Remission and recurrence

The goal of adenomectomy is remission or cure, although the term "remission" is more appropriate due to the high recurrence rate of CD. At present, there is no consensus on the definition of remission, but the main objectives are reversal of clinical features, normalization of biochemical changes with minimal morbidity, and long-term control without recurrence.^[4] Remission is generally defined as morning serum cortisol values <5 µg/dL (<138 nmoL/L) or UFC <28-56 nmoL/d (<10-20 µg/day) within 7 days adenomectomy.^[23] Preoperative biochemical of and imaging parameters are associated with remission rate. Predictive factors for remission include low cortisol levels immediately after surgery, identification of a microadenoma on preoperative imaging, and histologic confirmation of an ACTH-secreting adenoma.^[2,15] By contrast, higher preoperative ACTH levels and non-visualization of the tumor on MRI are predictive factors for recurrence.^[26,35] In our case series, one patient had clinical recurrence after 3 months after transcranial surgery for tumor exeresis; she achieved remission with a third definitive endoscopic transsphenoidal surgery.

Post-transsphenoidal surgery remission rate ranges from 70% to 100% over a median time of 7.2 years.^[9,10,19] Having negative MRI (non-visible tumor) has been associated with a lower probability of post-surgical remission.^[35] Likewise, remission rates after the first transsphenoidal surgery are poor in patients with macroadenomas and in patients undergoing a second transsphenoidal surgery.^[29] After surgery, a variable period of adrenal insufficiency (AI) can be expected, requiring several months of corticosteroid replacement with hydrocortisone 8-12 mg/m²/day, which is completed at a median time of 12.7 months.^[10,36] However, there is an association between early recovery of AI and a higher risk of recurrence, with the risk of recovery decreasing by 14% with each month.^[36] Finally, the contribution of race to disease prognosis has been reported. At a median followup of 2.3 years after surgery, the relative risk of persistent CD combined with recurrence is 2.8 times higher in Hispanic/ Latino or African-American children compared with white children.^[10,12]

Long-term outcomes

Each patient's catch-up growth depends on early identification of growth hormone deficiency and subsequent treatment after surgery or radiotherapy completion. Overall, patients treated with growth hormone therapy and those without the deficiency complication show improvement in standard deviation of height and attainment of target height in adulthood.^[10,18,28] Reported outcomes of height improvement have been established in previous studies; for example, pediatric patients cured from CD achieve a mean standard deviation of final height of -1.6, with a mean difference between the final deviation of final height and the target height of -1.2.^[8] In addition, patients may have vertebral fractures due to compression and/or scoliosis as a result of hypercortisolism, which may affect final height.^[8] On the other hand, in many patients, total body fat remains abnormally high, representing an increased body mass

index.^[28] In our case series, there was an improvement in height and weight at annual follow-up, although they continued with short stature and tendance to be overweight [Table 4].

CONCLUSION

CD in children is a heterogeneous disorder that requires multidisciplinary diagnosis and management by pediatric neurosurgeons, pediatric endocrinologists, and radiologists. It should be considered in the differential diagnosis of a child or adolescent who presents mainly with growth failure and obesity. Serial laboratory tests are crucial for diagnosis. Although the preferred imaging to localize the tumor is MRI with contrast, in some cases, no pituitary adenoma could be detected. Then, BPSS gives an accurate localization and lateralization of the adenoma. Regarding treatment, transsphenoidal selective adenomectomy is the optimal treatment due to its higher remission rates. However, technical and anatomical aspects, such as smaller operative corridors, little pneumatization of the sphenoid sinus, and smaller intercarotid distance and piriform distance, should be considered in pediatric patients. A close follow-up of growth, weight, sexual development, and pituitary function parameters is strictly necessary after surgery.

Declaration of patient consent

The authors certify that they have obtained all appropriate patient consent.

Financial support and sponsorship

Nil.

Conflicts of interest

There are no conflicts of interest.

REFERENCES

- 1. Acharya SV, Gopal RA, Goerge J, Menon PS, Bandgar TR, Shah NS. Radiotherapy in paediatric Cushing's disease: Efficacy and long term follow up of pituitary function. Pituitary 2010;13:293-7.
- 2. Batista DL, Oldfield EH, Keil MF, Stratakis CA. Postoperative testing to predict recurrent Cushing disease in children. J Clin Endocrinol Metab 2009;94:2757-65.
- 3. Batista DL, Riar J, Keil M, Stratakis CA. Diagnostic tests for children who are referred for the investigation of Cushing syndrome. Pediatrics 2007;120:e575-86.
- Biller BM, Grossman AB, Stewart PM, Melmed S, Bertagna X, Bertherat J, *et al.* Treatment of adrenocorticotropin-dependent Cushing's syndrome: A consensus statement. J Clin Endocrinol Metab 2008;93:2454-62.
- 5. Bora SK, Suri A, Khadgawat R, Tandon N, Suri V, Chand

Sharma M, *et al.* Management of Cushing's disease: Changing trend from microscopic to endoscopic surgery. World Neurosurg 2020;134:e46-54.

- 6. Castinetti F, Morange I, Conte-Devolx B, Brue T. Cushing's disease. Orphanet J Rare Dis 2012;7:41.
- 7. Chen S, Chen K, Lu L, Zhang X, Tong A, Pan H, *et al.* The effects of sampling lateralization on bilateral inferior petrosal sinus sampling and desmopressin stimulation test for pediatric Cushing's disease. Endocrine 2019;63:582-91.
- Davies JH, Storr HL, Davies K, Monson JP, Besser GM, Afshar F, *et al.* Final adult height and body mass index after cure of paediatric Cushing's disease. Clin Endocrinol (Oxf) 2005;62:466-72.
- Devoe DJ, Miller WL, Conte FA, Kaplan SL, Grumbach MM, Rosenthal SM, *et al.* Long-term outcome in children and adolescents after transsphenoidal surgery for Cushing's disease. J Clin Endocrinol Metab 1997;82:3196-202.
- Ferrigno R, Hasenmajer V, Caiulo S, Minnetti M, Mazzotta P, Storr HL, *et al.* Paediatric Cushing's disease: Epidemiology, pathogenesis, clinical management and outcome. Rev Endocr Metab Disord 2021;22:817-35.
- 11. Gazioglu N, Canaz H, Camlar M, Tanriöver N, Kocer N, Islak C, *et al.* Neurosurgical treatment of Cushing disease in pediatric patients: Case series and review of literature. Childs Nerv Syst 2019;35:2127-32.
- 12. Gkourogianni A, Sinaii N, Jackson SH, Karageorgiadis AS, Lyssikatos C, Belyavskaya E, *et al.* Pediatric Cushing disease: Disparities in disease severity and outcomes in the Hispanic and African-American populations. Pediatr Res 2017;82:272-7.
- 13. Grober Y, Grober H, Wintermark M, Jane JA, Oldfield EH. Comparison of MRI techniques for detecting microadenomas in Cushing's disease. J Neurosurg 2018;128:1051-7.
- 14. Hanba C, Svider PF, Shkoukani MA, Sheyn A, Jacob JT, Eloy JA, *et al.* Pediatric pituitary resection: Characterizing surgical approaches and complications. Int Forum Allergy Rhinol 2017;7:72-9.
- 15. Ioachimescu AG. Prognostic factors of long-term remission after surgical treatment of Cushing's disease. Endocrinol Metab Clin North Am 2018;47:335-47.
- 16. Joshi SM, Hewitt RJ, Storr HL, Rezajooi K, Ellamushi H, Grossman AB, *et al.* Cushing's disease in children and adolescents: 20 years of experience in a single neurosurgical center. Neurosurgery 2005;57:281-5; discussion 281-5.
- 17. Juszczak A, Ertorer ME, Grossman A. The therapy of Cushing's disease in adults and children: An update. Horm Metab Res 2013;45:109-17.
- Lebrethon MC, Grossman AB, Afshar F, Plowman PN, Besser GM, Savage MO. Linear growth and final height after treatment for Cushing's disease in childhood. J Clin Endocrinol Metab 2000;85:3262-5.
- 19. Leinung MC, Kane LA, Scheithauer BW, Carpenter PC, Laws ER Jr., Zimmerman D. Long term follow-up of transsphenoidal surgery for the treatment of Cushing's disease in childhood. J Clin Endocrinol Metab 1995;80:2475-9.
- Libuit LG, Karageorgiadis AS, Sinaii N, Nguyen May NM, Keil MF, Lodish MB, *et al.* A gender-dependent analysis of Cushing's disease in childhood: Pre-and postoperative followup. Clin Endocrinol (Oxf) 2015;83:72-7.

- 21. Marino AC, Taylor DG, Desai B, Jane JA Jr. Surgery for pediatric pituitary adenomas. Neurosurg Clin N Am 2019;30:465-71.
- 22. Nayak S, Dabadghao P, Dixit P, Dwivedi V, Srivastava AK, Behari S. Cushing's disease in children: A review. Neurology India 2020;68:S52-65.
- 23. Nieman LK, Biller BM, Findling JW, Murad MH, Newell-Price J, Savage MO, *et al.* Treatment of Cushing's syndrome: An endocrine society clinical practice guideline. J Clin Endocrinol Metab 2015;100:2807-31.
- 24. Nieman LK, Oldfield EH, Wesley R, Chrousos GP, Loriaux DL, Cutler GB Jr. A simplified morning ovine corticotropinreleasing hormone stimulation test for the differential diagnosis of adrenocorticotropin-dependent Cushing's syndrome. J Clin Endocrinol Metab 1993;77:1308-12.
- 25. Pandey P, Ojha BK, Mahapatra AK. Pediatric pituitary adenoma: A series of 42 patients. J Clin Neurosci 2005;12: 124-7.
- Pasternak-Pietrzak K, Moszczyńska E, Roszkowski M, Szalecki M. Predictive factors for the recurrence of Cushing's disease after surgical treatment in childhood. Endokrynol Pol 2020;71:313-8.
- 27. Patronas N, Bulakbasi N, Stratakis CA, Lafferty A, Oldfield EH, Doppman J, *et al.* Spoiled gradient recalled acquisition in the steady state technique is superior to conventional postcontrast spin echo technique for magnetic resonance imaging detection of adrenocorticotropin-secreting pituitary tumors. J Clin Endocrinol Metab 2003;88:1565-9.
- 28. Savage MO, Chan LF, Grossman AB, Storr HL. Work-up and management of paediatric Cushing's syndrome. Curr Opin Endocrinol Diabetes Obes 2008;15:346-51.
- 29. Shah NS, George J, Acharya SV, Lila AR, Sarathi V, Bandgar TR, *et al.* Cushing disease in children and adolescents: Twenty years' experience in a tertiary care center in India. Endocr Pract 2011;17:369-76.
- Storr HL, Chan LF, Grossman AB, Savage MO. Paediatric Cushing's syndrome: Epidemiology, investigation and therapeutic advances. Trends Endocrinol Metab 2007;18: 167-74.
- 31. Storr HL, Plowman PN, Carroll PV, François I, Krassas GE, Afshar F, *et al.* Clinical and endocrine responses to pituitary radiotherapy in pediatric Cushing's disease: An effective second-line treatment. J Clin Endocrinol Metab 2003;88:34-7.
- Storr HL, Savage MO. Management of endocrine disease: Paediatric Cushing's disease. Eur J Endocrinol 2015;173: R35-45.
- 33. Stratakis CA. An update on Cushing syndrome in pediatrics. Ann Endocrinol (Paris) 2018;79:125-31.
- 34. Tatreau JR, Patel MR, Shah RN, McKinney KA, Zanation AM. Anatomical limitations for endoscopic endonasal skull base surgery in pediatric patients. Laryngoscope 2010;120 Suppl 4:S229.
- 35. Tatsi C, Bompou ME, Flippo C, Keil M, Chittiboina P, Stratakis CA. Paediatric patients with Cushing disease and negative pituitary MRI have a higher risk of nonremission after transsphenoidal surgery. Clin Endocrinol (Oxf) 2021;95: 856-62.
- 36. Tatsi C, Neely M, Flippo C, Bompou ME, Keil M, Stratakis CA. Recovery of hypothalamic-pituitary-adrenal axis in paediatric

Cushing disease. Clin Endocrinol (Oxf) 2021;94:40-7.

- Turan H, Çatlı G, Kardelen AD, Böber E, Akıncı A, Çetinkaya S, *et al.* Diagnostic value of bilateral petrosal sinus sampling in children with Cushing disease: A multi-center study. J Clin Res Pediatr Endocrinol 2022;14:29-36.
- 38. Yordanova G, Martin L, Afshar F, Sabin I, Alusi G, Plowman NP, et al. Long-term outcomes of children treated

Disclaimer

for Cushing's disease: A single center experience. Pituitary 2016;19:612-24.

How to cite this article: Castillo-Huerta NM, Carassa de la Cruz JI, Quispe-Garate L, Lévano-Martínez MA, Cabrera BM, Sheen EC. Neurosurgical aspects and clinical outcomes on the treatment of Cushing disease in pediatric patients: Case series and literature review. Surg Neurol Int 2023;14:123.

The views and opinions expressed in this article are those of the authors and do not necessarily reflect the official policy or position of the Journal or its management. The information contained in this article should not be considered to be medical advice; patients should consult their own physicians for advice as to their specific medical needs.