CLINICAL IMAGE

Superficial Siderosis Associated with a Spinal Dural Defect

Toshitada Hiraka^{1*}, Masafumi Kanoto¹, Yuki Toyoguchi¹, Ryousuke Igari², Takeo Kato², and Takaaki Hosoya¹

Keywords: superficial siderosis, dural defect, spine, normal cerebral spinal fluid pressure

Superficial siderosis of the central nervous system is a rare chronic progressive disease caused by continuous repeated hemorrhage in the subarachnoid space. The ability of the brain to biosynthesize ferritin in response to prolonged contact with hemoglobin iron is important in the pathogenesis of superficial siderosis. This frequently results in cerebellar ataxia and sensorineural deafness. Causes of superficial siderosis include head or back injury, brachial plexus or nerve root injury, dural defect, tumors, vascular disease such as anteriovenous malformation/fistula, and prior intradural surgery.¹ Some reports have described superficial siderosis due to spinal dural defect with fluid collection in the spinal canal, and also the surgical closure of dural defects for treatment of superficial siderosis associated with abnormal communication between the subarachnoid space and epidural fluid collection. Thus, it is important to detect dural defects by imaging examination.

A 58-year-old man was admitted to our hospital for further examination of an unsteady gait. Screening brain MRI had revealed superficial siderosis (Fig. 1A). Audiometry revealed bilateral sensorineural hearing impairment that the patient was not aware of in daily life. Lumbar puncture indicated an opening pressure of 130 mm H₂O. Cerebral spinal fluid (CSF) was clear and colorless, and CSF examination revealed elevated protein (72 mg/dl) but no other abnormalities.

©2017 Japanese Society for Magnetic Resonance in Medicine

Received: January 16, 2017 | Accepted: August 10, 2017

The patient underwent brain and spinal MR imaging using a 3 Tesla unit (MRI Signa HDxt 3.0T; General Electric medical Systems, USA), which showed no tumor or vascular disease. Axial T₂-weighted spinal imaging showed epidural fluid collection from C3 to Th10 (Fig. 1B), and axial Cube T₂ of the spine revealed a dural defect at the ventral dural sac at the Th1 level (Fig. 1C). Sagittal T₁-weighted images with fat suppression after gadolinium administration (T₁WI-Gd) showed dilation of the anterior spinal vein (Fig. 1D). CT myelography was performed and confirmed a CSF leak around the dural defect (Fig. 1E and 1F). The patient was diagnosed with superficial siderosis due to spinal dural defect. He decided against surgery and was kept under observation.

In cases of superficial siderosis with dural defect, it is often difficult to detect the location of the dural defect. Highresolution constructive interference in steady-state (CISS) MR images were reported to be useful in detecting the dural defect preoperatively.² We also successfully identified dural defect sites in a superficial siderosis case by Cube T₂ and CT myelography. Cube is a relatively new 3D fast spin-echo pulse sequence with parallel imaging and extended echo train acquisition that can be reformatted into any plane to visualize even small and low-contrast lesions without a partial-volume effect. Imaging of the cervical spine using the 3D T₂-weighted technique reportedly conferred superior delineation of anatomical structure compared to 2D T₂-weighted sequences.³ Although CT myelography is needed to confirm the site of dural defect in preoperative or follow-up cases, Cube T₂ is very useful in detecting the suspected site of dural defect compared with other 2D sequences prior to CT myelography.

Conflicts of Interest

The authors declare that they have no conflict of interest in this manuscript.

¹Department of Diagnostic Radiology, Yamagata University Faculty of Medicine, 2-2-2 lida-nishi, Yamagata, Yamagata 990-9585, Japan

²Department of Neurology, Hematology, Metabolism, Endocrinology, and Diabetology, Yamagata University Faculty of Medicine, Yamagata, Japan

^{*}Corresponding author, Phone: +81-23-628-5386, Fax: +81-23-638-5389, E-mail: hirakatoshitada@gmail.com

This work is licensed under a Creative Commons Attribution-NonCommercial-NoDerivatives International License.

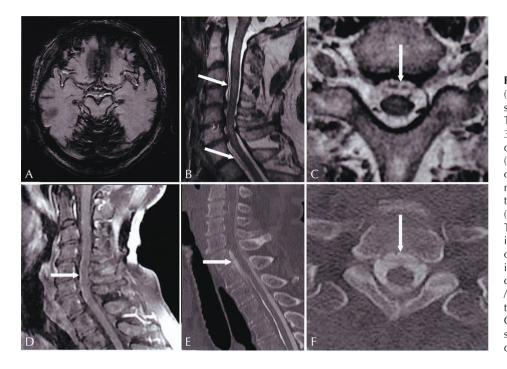

Fig. 1 (A) Axial gradient echo image (TR / TE, 660.00 ms / 20.00 ms) shows superficial siderosis. (B) Sagittal T₂-weighted spinal image (TR / TE, 3320.00 ms / 124.70 ms) shows epidural fluid collection from C3 to Th10. (C) Axial 3D T_2 -weighted images obtained with Cube (Cube T2, 1.4 mm, TR / TE, 1820 ms / 92.87 ms) of the spine demonstrates a dural defect (arrow) at the ventral dural sac at the Th1 level. (**D**) Sagittal T_1 -weighted images with fat suppression after gadolinium administration (T₁-weighted images with fat suppression after gadolinium administration [T₁WI-Gd], TR / TE, 540.00 ms / 7.96 ms) show dilation of the anterior spinal vein. (E-F) CT myelography confirms cerebral spinal fluid (CSF) leak around the dural defect.

References

- 1. Kumar N. Neuroimaging in superficial siderosis: an indepth look. AJNR Am J Neuroradiol 2010; 31:5–14.
- 2. Egawa S, Yoshii T, Sakaki K, et al. Dural closure for the treatment of superficial siderosis. J Neurosurg Spine 2013; 18:388–393.
- 3. Meindl T, Wirth S, Weckbach S, Dietrich O, Reiser M, Schoenberg SO. Magnetic resonance imaging of the cervical spine: comparison of 2D T2-weighted turbo spin echo, 2D T2* weighted gradient-recalled echo and 3D T2weighted variable flip-angle turbo spine echo sequences. Eur Radiol 2009; 19:713–721.