

Journal of Bone and Joint Infection 2019; 4(4): 194-197. doi: 10.7150/jbji.35703

Case Report

Mycobacterium Avium Prosthetic Hip Infection on Abatacept Presenting as Fever of Unknown Origin

Rachel Sigler^{1⊠}, Jessica R. Newman²

1. Department of Internal Medicine, University of Kansas Medical Center;

2. Division of Infectious Diseases, University of Kansas Medical Center.

 $\boxtimes Corresponding \ author: rsigler@kumc.edu$

© The author(s). This is an open access article distributed under the terms of the Creative Commons Attribution License (https://creativecommons.org/licenses/by/4.0/). See http://ivyspring.com/terms for full terms and conditions.

Received: 2019.04.12; Accepted: 2019.05.15; Published: 2019.08.06

Abstract

Non-tuberculous mycobacteria (NTM) are well-described pulmonary pathogens in patients with underlying lung disease. Extra-pulmonary infections with NTM are rare. We describe a prosthetic hip infection with Mycobacterium avium complex. Increased immunosuppressing medications and number of total joint replacements are expected to increase the prevalence of NTM infections in the future.

Key words: MAC, joint infection, immunosuppression, prosthetic joint

Introduction

Non-tuberculous mycobacteria (NTM) are abundant in the environment, present in soil and worldwide. There are both water sources rapidly-growing and slow-growing species. Mycobacterium avium complex (MAC) is the most common slow-growing NTM infection, with many asymptomatic carriers. NTM are commonly pathogenic in the HIV/AIDS population and in patients with chronic lung diseases including cystic fibrosis and bronchiectasis [4]. Though septic arthritis and osteomyelitis is well described in Mycobacterium *tuberculosis*, joint disease with NTM is less common. Prosthetic joint infections (PJI) have rates following total hip arthroplasty (THA) of around 0.7%-2.4% [7] and are unusual to occur with NTM [1]. They are even more rare with MAC. We present a case of an immunocompromised patient with MAC infection of a prosthetic hip joint. This case illustrates an infrequent complication of immunosuppressive therapy and the challenges of treating joint infection with NTM.

Case Report

A 56-year-old male with a past medical history

of seronegative rheumatoid arthritis (treated with abatacept 1000 mg every 4 weeks and sulfasalazine), neuropathy, obstructive sleep apnea and prior right hip arthroplasty completed 9 years previously in the setting of avascular necrosis, presented to clinic with a 3-month history of malaise and low-grade temperature of 99°F. He had returned from a mission trip to Honduras 3 months previously. He initially developed a low-grade temperature 1 month after returning, which was followed by unintentional weight loss and night sweats. He had mild congestion and took a course of amoxicillin without improvement in temperature or night sweats. Subsequently, he developed progressive right hip pain. A bone scan was unremarkable. A fever of 103°F prompted hospital admission for evaluation.

The patient reported no additional symptoms at the time of admission and his abatacept was held. He reported drinking only bottled water in Honduras with no adventurous eating. He was born in California but had lived in the Midwest United States much of his life. He is married, monogamous, and had no history of tobacco or recreational drug use. He had traveled to Mexico previously but denied other recent travel. He reported no tuberculosis or animal exposures.

On examination, extremities were atraumatic without synovitis. He had mild discomfort with internal rotation of the right hip. The examination was otherwise unremarkable. Laboratory evaluation revealed a white blood cell count (WBC) of 6.3 K/UL (normal 4.5 - 11.0 K/UL) and hemoglobin of 12.4 grams (normal 13.5 - 16.5 gm/dL). Erythrocyte sedimentation rate (ESR) was 25 mm/h (normal < 20 mm/hr). Liver transaminases were normal. The following infection diagnostics were negative: malaria smear and Ag, HIV ag/Ab, Syphilis Ab, Histoplasma and Ab, serum Ag Coccidiodes serology, Cryptococcal serum Ag, Bartonella and Brucella IgG/IgM, T spot TB, Chikungunya IgG and 2 sets of blood cultures. А chest radiograph and echocardiogram were unremarkable. A 2-view hip radiograph demonstrated right hip arthroplasty without periprosthetic lucency or fracture. The patient underwent a tagged white blood cell scan, which did not demonstrate any increased uptake (Figure 1). An MRI scan of the right hip joint without contrast demonstrated fluid collections medial to the lesser trochanter, consistent with hematoma or pseudotumor (Figure 2). Joint aspirate was grossly purulent. The patient was taken to the operating room for prosthetic explant with antibiotic spacer placement. Antibiotic spacer was ceramic total hip was cemented system, which in with antibiotic-impregnated cement with 5g of

Vancomycin and 1.2g of Gentamicin.

Testing from the operated room revealed that the joint aspirate cell count was unreadable as the cells were degenerated. Gram stain of the aspirate was negative for microorganisms. Aspirate routine culture was negative, with no growth at 5 days on aerobic and anaerobic culture. Aspirate grew acid-fast bacteria at 10 days, identified later as MAC. Fungal cultures remained negative. Tissue cultures including femoral head component had negative routine culture and fungal culture. AFB culture of the tissue grew MAC. Blood cultures were negative for mycobacteria at 6 weeks. Macrolide sensitivities were performed and the isolate was found to be clarithromycin susceptible.

Initial broad-spectrum antibiotics were adjusted and he was discharged on intravenous amikacin three times weekly with oral rifampin, ethambutol, and azithromycin. Amikacin was discontinued after 4 weeks of treatment. The remainder of antimicrobial therapy was continued for 12 months. The patient's rheumatoid arthritis treatment included sulfasalazine and hydroxychloroquine, resumed after 3 months of antimicrobial treatment. He started methotrexate treatment 6 months after starting antimicrobial therapy for better joint pain control. Eleven months after treatment initiation, repeat joint aspiration culture was negative. He underwent repeat right THA and tissue cultures were negative. One year following the revision THA he remains free of infection. To date, he remains off biologic immunosuppression.

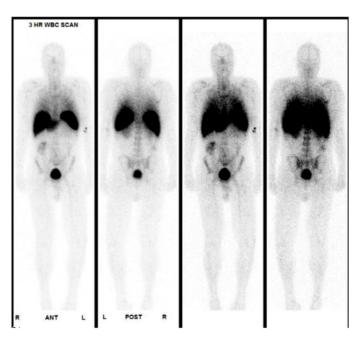

Figure 1. Tagged WBC scan

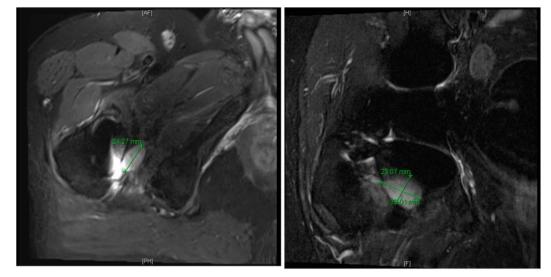

Figure 2. MRI right hip with findings of pseudotumor.

Discussion

Mycobacterium avium complex is the most common NTM infection in the United States, with many asymptomatic carriers [4] and prevalence higher that than tuberculosis. Mycobacterium avium complex is a slow-growing NTM species, most commonly pathogenic in the HIV/AIDS population as disseminated disease or lymphadenitis. It can also colonize the lungs of those with chronic lung diseases such as cystic fibrosis and bronchiectasis, later causing infection characterized by patchy interstitial infiltrates and cavitary lesions. Non-tuberculous prosthetic joint infections uncommon. are Slow-growing NTM infections such as MAC are rare. At the time of writing, only a few case reports of MAC PJI were found in the literature. Most cases occurred in an immunosuppressed patient due to transplant, both renal and cardiac [2,5,6,9]. One episode was reported in a patient similar to this patient, who was immunosuppressed due to chronic steroid use for rheumatoid arthritis [6]. The patient in the aforementioned case report was also on abatacept for six months prior to presentation. While this patient was initiated on similar antimicrobial regimen (rifampin, ethambutol, and clarithromycin) no surgical explantation was feasible and the patient expired six months after presentation.

With the expanded use of biologics and other immune-modulating therapy in inflammatory diseases and malignancy, the incidence of NTM prosthetic joint infection may increase. Identifying an NTM PJI requires a high index of suspicion for this possibility, as specific mycobacterial cultures are required from tissue/bone in a patient deemed at risk for NTM infection (including use of prednisone, TNF antagonists, tofacitinib and other immunosuppressive therapies) [8]. Though MAC infection has not been reported specifically with abatacept (ORENCIA®) screening for latent Mycobacterium tuberculosis is recommended prior to treatment initiation given the risk for infection. The pathogenesis of infection for the patient in this case appears to be a late manifestation of possible surgical site infection that occurred secondary to the immunosuppression. Though dissemination via hematogenous spread is a possible mechanism for infection in this case, the patient had no underlying structural pulmonary disease that may have provided a nidus for MAC infection.

There is a lack of consensus on best practices or optimal duration of therapy for NTM PJI, as much must be extrapolated from treatment of pulmonary disease. Susceptibilities for NTM should be obtained. Recommended treatment per guidelines based on limited evidence is use of triple antibiotic therapy (azithromycin/clarithromycin, ethambutol, rifampin) for 6-12 months [4] though guidelines note it is not clear if either three drugs or this time interval is adequate. Evaluation of the response to treatment in localized prosthetic joint infection is invasive, making determinations on appropriate length of treatment arduous. Our patient was monitored routinely with clinic visits and laboratory testing for toxicity to the antibiotic regimen, and re-cultured at the time of definitive surgery, approximately 11 months after starting treatment. His treatment duration was 12 months in total.

Conclusion

For NTM prosthetic joint infections, recommendations regarding treatment regimens are

limited and based upon experiences and outcomes in treating pulmonary and soft tissue infections. As the population ages and more patients undergo treatment with biologics and other immunosuppressing therapies, presumably more patients will be at risk for these types of NTM infections. Increasing numbers of joint replacement procedures will increase potential for PJI. Further investigations into optimal antibacterial therapy choice, intervals, and durations of treatment for NTM, particularly MAC prosthetic joint infections are imperative.

Acknowledgments

The authors would like to thank Kelly Hendricks, MD for surgical assistance in this case.

Ethics Committee Approval and Patient Consent

This case report was brought to the Institutional Review Board. Official review was not required as it was a case study of a single patient. Subject has provided specific written consent for images used in this case report.

Funding

No additional sources of funding were used in this case report.

Authors Contributions

Rachel Sigler performed writing original draft and conceptualization.

Jessica Newman performed writing – review and editing; conceptualization.

Competing Interests

The authors have declared that no competing interest exists.

References

- Aggarwal VK, Bakhshi H, Ecker NU, Parvizi J, Gehrke T, Kendoff D. Organism profile in periprosthetic joint infection: pathogens differ at two arthroplasty infection referral centers in Europe and in the United States. J Knee Surg. 2014;27(5):399-406.
- Eid AJ, Berbari EF, Sia IG, Wengenack NL, Osmon DR, Razonable RR. Prosthetic joint infection due to rapidly growing mycobacteria: report of 8 cases and review of the literature. Clin Infect Dis. 2007;45(6):687-94.
- Fairchok MP, Rouse JH, Morris SL. Age-dependent humoral responses of children to mycobacterial antigens. Clin Diagn Lab Immunol. 1995;2(4):443-7. PMID: 7583921
- Griffith DE, Aksamit T, Brown-Elliott BA, et al. An official ATS/IDSA statement: diagnosis, treatment, and prevention of nontuberculous mycobacterial diseases. Am J Respir Crit Care Med. 2007;175(4):367-416.
- Gupta A, Clauss H. Prosthetic joint infection with Mycobacterium avium complex in a solid organ transplant recipient. Transpl Infect Dis. 2009;11(6):537-40. doi: 10.1111/j.1399-3062.2009.00433.x. Epub 2009 Jul 28. PMID:19656344
- Ingraham NE, Schneider B, Alpern JD. Prosthetic Joint Infection due to in a Patient with Rheumatoid Arthritis: A Case Report and Review of the Literature. Case Rep Infect Dis. 2017;2017:8682354. doi:10.1155/2017/8682354. PMID: 28280641
- Shuman EK, Urquhart A, Malani PN. Management and prevention of prosthetic joint infection. Infect Dis Clin North Am. 2012;26(1):29-39. doi:10.1016/j.idc.2011.09.011.

- Wallace RJ, Brown BA, Griffith DE. Drug intolerance to high-dose clarithromycin among elderly patients. Diagn Microbiol Infect Dis. 1993;16(3):215-21. PMID: 8477575
- Weinstock DM, Feinstein MB, Sepkowitz KA, Jakubowski A. High rates of infection and colonization by nontuberculous mycobacteria after allogeneic hematopoietic stem cell transplantation. Bone Marrow Transplant. 2003;31(11):1015-21. PMID:12774053
- 10. Winthrop KL, Iseman M. Bedfellows: mycobacteria and rheumatoid arthritis in the era of biologic therapy. Nat Rev Rheumatol. 2013;9(9):524-31.