Check for updates

OPEN ACCESS

EDITED BY Jun-ichi Abe, University of Texas MD Anderson Cancer Center, United States

REVIEWED BY Amy Kirkham,

University of Toronto, Canada Lauren Baldassarre, Yale University, United States Eric H. Yang, University of California, Los Angeles, United States

*CORRESPONDENCE W. Gregory Hundley Greg.Hundley@vcuhealth.org

SPECIALTY SECTION

This article was submitted to Cardio-Oncology, a section of the journal Frontiers in Cardiovascular Medicine

RECEIVED 24 March 2022 ACCEPTED 06 September 2022 PUBLISHED 27 September 2022

CITATION

Mabudian L, Jordan JH, Bottinor W and Hundley WG (2022) Cardiac MRI assessment of anthracycline-induced cardiotoxicity. *Front. Cardiovasc. Med.* 9:903719.

doi: 10.3389/fcvm.2022.903719

COPYRIGHT

© 2022 Mabudian, Jordan, Bottinor and Hundley. This is an open-access article distributed under the terms of the Creative Commons Attribution License (CC BY). The use, distribution or reproduction in other forums is permitted, provided the original author(s) and the copyright owner(s) are credited and that the original publication in this journal is cited, in accordance with accepted academic practice. No use, distribution or reproduction is permitted which does not comply with these terms.

Cardiac MRI assessment of anthracycline-induced cardiotoxicity

Leila Mabudian¹, Jennifer H. Jordan^{1,2}, Wendy Bottinor¹ and W. Gregory Hundley^{1*}

¹Division of Cardiology, Department of Internal Medicine, VCU School of Medicine, Richmond, VA, United States, ²Department of Biomedical Engineering, Virginia Commonwealth University, Richmond, VA, United States

The objective of this review article is to discuss how cardiovascular magnetic resonance (CMR) imaging measures left ventricular (LV) function, characterizes tissue, and identifies myocardial fibrosis in patients receiving anthracycline-based chemotherapy (Anth-bC). Specifically, CMR can measure LV ejection fraction (EF), volumes at end-diastole (LVEDV), and end-systole (LVESV), LV strain, and LV mass. Tissue characterization is accomplished through T1/T2-mapping, late gadolinium enhancement (LGE), and CMR perfusion imaging. Despite CMR's accuracy and efficiency in collecting data about the myocardium, there are challenges that persist while monitoring a cardio-oncology patient undergoing Anth-bC, such as the presence of other cardiovascular risk factors and utility controversies. Furthermore, CMR can be a useful adjunct during cardiopulmonary exercise testing to pinpoint cardiovascular mediated exercise limitations, as well as to assess myocardial microcirculatory damage in patients undergoing Anth-bC.

KEYWORDS

cardiac MRI, anthracycline, cardiotoxicity, cardiac assessment, cancer treatment

Introduction

Cardiovascular magnetic resonance (CMR) is a non-invasive imaging method that produces 3-dimensional images without using ionizing radiation and may accurately assess left ventricular (LV) myocardial structure, function (strain, volumes, ejection fraction), perfusion, and tissue characteristics across a variety of disease processes including heart failure, ischemic heart disease, non-ischemic cardiomyopathy, myocarditis, pericardial disease, and congenital heart disease (1).

Recently, CMR has been used to assess LV myocardial injury and identify cardiotoxicity in patients receiving anthracycline-based chemotherapy (Anth-bC) for the treatment of various cancers including breast, leukemia, lymphoma, bladder, and ovarian cancer (2). Cardiotoxicity is a condition defined as change in LV performance which can be assessed through CMR and is most commonly identified as a left

ventricular ejection fraction (LVEF) absolute decline of \geq 10%, or a decline to a value < 50% (3–6). CMR can determine LVEF and extracellular volume fraction (ECVF) and assess LV myocardial injury, helping to identify cardiotoxicity. Furthermore, CMR tissue-based characterization, such as late gadolinium enhancement (LGE) imaging, detects myocardial fibrosis, which can be indicative of LV injury, and T1/T2 mapping with CMR allows for accurate spatial visualization while assessing for cardiotoxicity.

This article will review the utilization of CMR for identifying cardiotoxicity in patients receiving Anth-bC, discuss recent clinical data and parameters that can be detected *via* CMR, address challenges, and finally, consider recent breakthroughs and new frontiers of research.

Anthracyclines and cardiotoxicity

Anthracyclines are a class of anti-tumor agents including daunorubicin, doxorubicin, epirubicin, idarubicin, and valrubicin (2). Anthracyclines are commonly used as components of curative therapy for various types of cancers (2). For example, adjuvant chemotherapy containing anthracyclines decrease the 10-year risk of breast cancer recurrence from 47.4 to 39.4% when compared to breast cancer patients who received no chemotherapy (7), and increase overall survival among patients with Non-Hodgkin's lymphoma (112 months, on average) when compared to lymphoma cancer patients who received a non-anthracycline regimen (94 months, on average; p = 0.0004) (8).

Although effective in eradicating tumors in breast, lymphoma, and soft tissue sarcoma cancers, anthracyclinerelated treatments may have a negative impact on LV function and promote heart failure (HF) (7, 9, 10). The mechanism by which anthracycline-induced LV myocardial injury occurs is multi-factorial and includes (a) inhibition of topoisomerase (Top) 2 β , (b) generation of reactive oxygen species (ROS) (11), (c) downregulation of adiponectin (12), (d) promoting LV myocardial fibrosis (13), (e) promoting mitochondrial toxicity (14), and (f) promoting microvascular disease (15).

What is cardiac magnetic resonance imaging and how can it assess anthracycline-induced cardiotoxicity?

Mechanistically, CMRs are based on the detection of signals from hydrogen nuclei (1). When a patient enters a scanner, hydrogen nuclei align with, and "precess" about the axis of the magnetic field and small magnetic pulses are delivered. Cine images used to evaluate cardiac volumes are acquired using steady state free precession (SSFP) pulse sequences, which allows for signals to be received and processed to produce an image of the spatial distribution of the spins of protons within the body (16). CMR is unique in its use of various imaging sequences: cine imaging determines morphology, T2-weighted imaging describes myocardial edema, perfusion characterizes ischemia, and LGE is used for scar and tagging for myocardial strain imaging (17). While CMR imaging techniques can identify cardiac structure, measure cardiovascular function, and characterize tissue, these techniques do not use ionizing radiation, which is particularly advantageous for use in oncology patients.

Measuring left ventricular ejection fraction with cardiovascular magnetic resonance

Two common techniques to determine LVEF with CMR are the Simpson's rule technique and the area-length technique (18). The Simpson's rule technique (19, Figure 1) uses multiple short axial slices from the base to the apex of the myocardium. Next, the endocardial border is identified, and each intraventricular area is multiplied by slice thickness to determine LV volumes which are summed to calculate total LV volume without requiring assumptions about LV shape. Therefore, this method is especially useful among patients who exhibit cardiomyopathy or similar abnormalities of the myocardium. In situations in which the left ventricle assumes the shape of a prolate ellipsoid, the area-length technique may be used, as it encompasses only two slice acquisitions in LV apical views. Once LV volumes are determined, LVEF is calculated with the following formula: ([left ventricular end-diastolic volume (LVEDV)-left ventricular end-systolic volume (LVESV)]/LVEDV) *100. LVESV is the LV volume at the end of systole, with an average indexed value of $26\pm 6\ mL/m^2$ for males and $24\pm 5\ mL/m^2$ for females, whereas LVEDV is the LV volume at the end of diastole, with an average indexed value of 81 \pm 12 mL/m² for males and 76 \pm 10 mL/m² for females (19).

In 53 men and women with breast cancer, leukemia, or lymphoma, LVEF decreased within 6 months after low to moderate doses of Anth-bC (10) (Table 1). Moreover, Ferreira de Souza et al. (20) used CMR to determine that among 27 women with breast cancer, the average LVEF declined by 12 absolute LVEF units (p < 0.001) at 351–700 days after anthracycline therapy of 240 mg/m² (20). Additionally, the average LV mass index decreased by 19 g/m², from 51.4 ± 8.0 to 36 ± 6 g/m² (p < 0.001), and cardiac troponin T significantly increased (p < 0.001). Therefore, based on these studies, patients being treated with Anth-bC obtained CMRs before, 6, 12, and/or 24 months after anthracycline treatment.

Furthermore, a study by Melendez et al. (21) used CMR to determine that among 112 cancer patients (72% of whom received anthracyclines), 26 patients developed significant declines in LVEF of > 10% or to values < 50% at 3 months

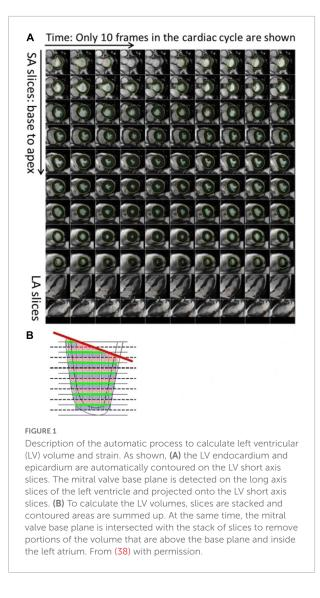

(21). Among these 26 patients, 19% were determined to have a decline in LVEF due to a decline in LVEDV, whereas 60% were determined to have a decline in LVEF due to an increase in LVESV. Systolic heart failure is associated with LVEF drops given by LVESV changes, but changes in LVEDV may be due to volume depletion, which is a common occurrence in cancer patients. Thus, the LVEF may decrease due to a decline in LVEDV or an increase in LVESV, and CMR allows for clinical determination of which case is present in a patient (**Figure 2**).

Measuring left ventricular mass with cardiovascular magnetic resonance

In cancer patients, LV mass may decrease and result in greater end systolic wall stress, known as the Grinch Syndrome. Typically, indexed LV mass ranges from 50 to 86 g/m^2 for

males and 36–72 g/m² for females (22) and can be determined by CMR, but in patients with the Grinch Syndrome, these values can decline and adversely affect the myocardium. The mechanism of cardiac atrophy involves suppression of pro-growth pathways, such as signaling events controlled by myocyte-enriched calcineurin-interacting protein-1 (hMCIP1) or Thioredoxin1 (Trx1), or direct stimulation of protein degradation (23–27).

LV mass can be calculated by subtracting LVEDV from epicardial volume and multiplying by 1.05 g/mL (28). The Grinch Syndrome has been observed in patients receiving AnthbC as early as 1 (29) and 6 months (31, Figure 3) after initiating treatment (30). Specifically, researchers conducted a cohort analysis with 61 cancer patients initiating Anth-bC, and assessed their cardiac function with CMR before and 6 months after initiating chemotherapy (31). The researchers observed a 5% decline in LV mass (p = 0.03) and LVEF (p < 0.0001) but did not observe this decline in patients receiving non-Anth-bC (n = 15) or control patients (n = 24). Additionally, patients receiving Anth-bC experienced a decline in Minnesota Living with Heart Failure Questionnaire scores over the 6month period, which was associated with LV mass declines (r = -0.27; p < 0.01), yet not with LVEF declines (r = 0.11;p = 0.45), thus indicating that patients with declining LV mass while undergoing treatment with Anth-bC may experience worsening heart failure symptomatology that's independent of LVEF (31).

Furthermore, in a study with 91 patients receiving Anth-bC, researchers found an inverse association between anthracycline dose and indexed LV mass (r = -0.67, p < 0.001; 32). The researchers also determined if patients experienced a major adverse cardiovascular event (MACE), which was defined as cardiovascular death, implantable cardioverter defibrillator therapy, and admission for heart failure (30). Among patients who experienced a MACE during the 27-month study period, indexed LV mass and glomerular filtration rate were lower while anthracycline dose was higher (30). Additionally, indexed LV mass had the strongest association with MACE (HR = 0.89, chi-squared = 26, p < 0.001) in a multivariable model (30). Therefore, determination of LV mass by CMR may be a predictor of adverse cardiovascular events (30).

However, LV mass has been shown to decrease in conditions of weightlessness, bed rest, and other situations of ventricular unloading. For example, LV mass index decreased by 15% after 12 weeks of bed rest in healthy individuals (32), and another study by de Groot et al. (33) reported a 25% decrease in LV mass in patients with spinal cord injury who did not exercise (27, 33). Therefore, both general status and Anth-bC may affect LV mass, so general status may be a confounding factor while observing LV mass decline in patients treated with Anth-bC. TABLE 1 Summarizes the number of cancer patients, cancer type, chemotherapy, techniques to measure LVEF and/or LV mass, and the outcome of each study cited in this manuscript.

References	Number of cancer patients (male/female)	Cancer type	Chemotherapy	Techniques to measure LVEF and/or LV Mass	Outcome
Drafts et al. (10)	53 (31/22)	Breast cancer, leukemia, or lymphoma	50–375 mg/m ² of doxorubicin equivalent chemotherapy	CMR: cine white blood steady state free precession techniques with 256×128 matrix; 40 cm field of view; 10-ms repetition time; 4-ms echo time; 20-degree flip angle; 8 mm thick slice; 40-ms temporal resolution	LVEF decline from 58 ± 1 to $53 \pm 1\%$ in 6 months ($p = 0.0002$)
Ferreira de et al. (20)	27 (0/27)	Breast cancer	Anthracycline therapy of 240 mg/m ²	CMR: cine imaging (steady-state free precession with TR 3.4 ms, echo time 1.2 ms, and in-plane spatial resolution 1.5 mm)	Mean LVEF decline by 12% to 58 \pm 6% (p < 0.001) at 351–700 days after anthracycline therapy LV mass index decreased by 19 g/m ² , from 51.4 \pm 8.0 g/m ² to 36 \pm 6 g/m ² (p < 0.001)
Melendez et al. (21)	112 (78/34)	Breast cancer, Leukemia, Lymphoma, Renal Cell, or Sarcoma	Mixture of anthracyclines (72%), antimicrotubule agents (60%), alkylating agents (74%), and tyrosine-kinase inhibitors (51%)	CMR: cine white blood steady-state free precession techniques with a 256 × 128 matrix; 40-cm field of view; 10-ms repetition time; 4-ms echo time; 20-degree flip angle; slice 8-mm thick; 40-ms temporal resolution	26 patients developed significant declines in LVEF of >10% or to values <50% at 3 months Participants who dropped their LVEF due to decreases in LVEDV lost more LV mass than those who dropped their LVEF due to an increase in LVESV ($p = 0.03$)
Jordan et al. (31)	61 (19/42)	Breast cancer, hematologic malignancies, or sarcomas	Average cumulative doxorubicin dose equivalent of 232 ± 103 mg/m ²	CMR: cine short-axis white-blood steady-state free precession images were acquired encompassing the LV in 8-mm thick planes separated by 2-mm gaps; 40-cm field of view, 192 × 109 matrix, 10-ms repetition time, 1.12-ms echo time, 20° flip angle, 930 Hz/pixel bandwidth, and 40-ms temporal resolution	5% decline in both LVEF (<i>P</i> < 0.0001) and LV mass (<i>P</i> = 0.03)
Neilan et al. (30)	91 (53/38)	Not reported	Anthracycline dose of 276 \pm 82 mg/m²	CMR: successive short-axis cine images at end-diastole and systole LV mass by CMR was derived by the summation of discs method by multiplying myocardial muscle volume by 1.05 g/cm ³	Inverse association between anthracycline dose and indexed LV mass ($r = -0.67$, $p < 0.001$) Indexed LV mass had the strongest association with MACE (HR = 0.89, chi-squared = 26, $p < 0.001$)
Sawaya et al. (36)	43 (0/43)	Breast cancer	Doxorubicin (240 mg/m²), Epirubicin (300 mg/m²)	Transthoracic echocardiography using the Vivid 7 or E9 LVEF calculated from apical 4- and 2-chamber views using a modified Simpson's biplane method	LVEF change from 0.65 ± 0.06 at baseline to 0.63 ± 0.06 at 3 months, 0.59 ± 0.05 at 6 months (p < 0.0001) Circumferential strain (%) from 18 ± 4 at baseline to 15 ± 4 at 3 months, 14 ± 3 at 6 months $(p = 0.001)$
Jolly et al. (38)	72 (24/48)	Breast cancer (39%), lymphoma (49%), or sarcoma (12%)	Anthracycline (68%), Antimicrotubular agents (67%), Alkylating agents (78%), Tyrosine-kinase inhibitors (39%), Antimetabolites (6%)	Cine balanced steady state free precession (bSSFP) imaging was performed using breath-hold retrospective ECG gating to acquire a stack of short axis slices as well as 2 long axis views (2-chamber and 4-chamber)	The LVEF declined from $65 \pm 7\%$ at baseline to $62 \pm 7\%$ at 3 months ($p = 0.0002$). LV Strain changed from -18.81 ± 2.89 at baseline to -17.58 ± 3.08 at 3 months ($p = 0.001$) The correlation between LV strain from cine imaging and LVEF was r = -0.61 ($p < 0.0001$), and the 3-month changes in each measurement also correlated ($r =$ -0.49, $p < 0.0001$)

(Continued)

References Number of Cancer type Chemotherapy Techniques to measure LVEF Outcome cancer patients and/or LV Mass (male/female) Higgins et al. 20 (15/5) Lung cancer (30%), Nivolumab (50%), CMR: Steady state free precession (SSFP) LV strain was negatively cine imaging (repetition time = 3 ms, renal cell carcinoma pembrolizumab correlated with LVEF ($r_s = -0.64$, (42)(25%), melanoma (40%), ipilimumab echo time = 1.5 ms, flip angle = 60° , 30 p < 0.002)(15%), other (30%) (30%)cardiac phases, $1.4\times1.4\times8~mm^3$ resolution) with retrospective ECG gating was acquired in the two-chamber, three-chamber, and four-chamber views and in contiguous short axis slices of the left ventricle de Barros et al. 112 (1/111) Breast cancer Doxorubicin and Transthoracic echocardiogram, including LVWMA (OR = 6.25 [CI 95%: 1.03; 37.95], *p* < 0,05), LV (47)Cyclophosphamide, longitudinal strain assessment with 2D Paclitaxel, systolic dimension (1.34 [CI 95%: speckle-tracking echocardiography 1.01; 1.79], *p* < 0,05) and global Trastuzumab longitudinal strain by speckle tracking (1.48 [CI 95%: 1.02; 2.12], p < 0.05) were strongly associated with cardiotoxicity Tahir et al (49) 39(0/39)Breast Cancer T1/T2 myocardial relaxation Epirubicin-based CMR: T2 mapping was performed using a chemotherapy free-breathing navigator-gated times increased at therapy black-blood prepared gradient and completion when compared to spin-echo (GraSE) hybrid sequence in baseline, thus indicating three short-axis slices; T1 mapping myocardial injury, and when performed using a 5 s (3 s) 3 s MOLLI assessed with other CMR sequence with parameters: voxel size 2 × parameters (LVEF), this 2×10 mm³, echo time=0.7 ms, time to predicted anthracycline-induced repetition=2.3 ms, partial echo factor cardiotoxicity [sensitivity (78%, =0.8, flip angle =35°, SENSE factor =2, 44-95%) and specificity (84%, linear phase encoding. 72-92%)] Toro-Salazar 46 (33/13) Acute myelogenous Average total CMR: standard multislice, multiphase Post contrast T1 values of cancer et al. (51) leukemia (21.7%), cumulative dose of cine imaging using a steady-state patients were significantly lower anthracyclines of than control patients (458 \pm 69 osteosarcoma (13%). free-precession acquisition technique Hodgkin lymphoma 328 mg/m² (fast imaging employing steady-state versus 487 \pm 44 milliseconds; P = (10.9%), Ewing acquisition [FIESTA]) in the 2-chamber, 0.01)sarcoma (10.9%) 4-chamber, and contiguous short-axis planes T1 mapping using modified Look-Locker with saturation recovery sequence (MLLSR Modi et al. (54) 298 (108/190) Breast cancer Anthracyclines or Cine CMR images were acquired in 31 patients (10.4%) had LGE that ranged from 3.9-34.7% in extent, (38.6%), lymphoma trastuzumab short-axis (every 10mm to cover the entire LV from the mitral valve plane (95%), leukemia and an ischemic pattern was (55%), sarcoma through the apex) and three long-axis present in 20 (64.5%) of the 31 (21%), or other (4%) views using a steady-state free precession patients, yet these were no sequence different in age-matched control LGE CMR was performed 10-15min after patients administration of gadolinium contrast (0.1-0.15mmol/kg), using 2D segmented inversion-recovery gradient-echo sequence in identical views as cine CMR Jordan et al. (56) 37 (8/29) Breast cancer (57%), CMR: Cine imaging parameters included T1 and ECVF remain elevated 3 Anthracyclines hematologic (43%) a 360-400 mm field of view collected with vears after anthracycline-based a 256 \times 160 matrix, a 20° flip angle, a 6 treatment, independent of mm slice thickness with 4 mm slice gap, a cardiovascular comorbidities or 3-5 ms echo time, and an 8-10 ms underlying cancer repetition time T2 mapping: 360 \times 360 field of view, 192 \times 60 matrix, 70° flip angle, 6 mm slice thickness, acceleration factor of 2, T2 preparation pulses of 0, 24, 55 ms T1 mapping: Look-Locker inversion recovery sequence in mid-cavity short-axis slice pre-contrast and again at 12 and 25 min after contrast administration in contrast eligible participants

TABLE 1 (Continued)

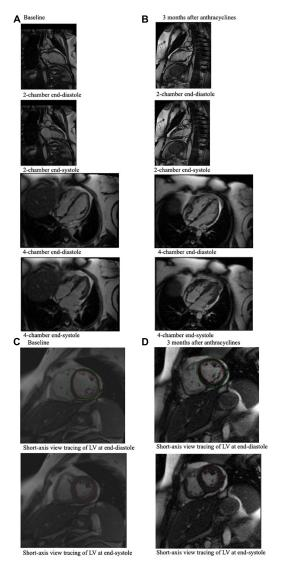

FIGURE 2

CMR end-diastole and end-systole frames from a cine loop for a 49-year-old breast cancer patient who experienced an associated LVEF decline from 61% at baseline (A) to 43% 3 months after anthracycline-based chemotherapy (B), which was measured using these CMR images. (A) Shows 4-chamber and 2-chamber view CMR imaging of the cancer patient prechemotherapy, and (B) shows CMR imaging of the same cancer patient 3 months after chemotherapy. (C) Shows the short-axis view tracing of the LV at end-diastole and at end-systole at baseline, which can be compared to (D) which shows short-axis view tracings of the LV at end-diastole and end-systole of this patient at 3 months after chemotherapy. In these tracings, the red tracing outlines the blood pool in the left ventricle, and the green tracing outlines the left ventricle. These tracings, which indicate LVEDV and LVESV, are used to calculate LVEF.

Measuring left ventricular strain with cardiovascular magnetic resonance

LV strain is the percent change in length per unit of initial length (18). Two techniques are typically used to assess LV strain: Strain Encoding magnetic resonance imaging (SENC) and Displacement Encoding with Stimulated Echos (DENSE) (34). SENC imaging uses tagging of short-axis images with different z phases to calculate longitudinal strain, and DENSE imaging relies on tagging of short-axis images acquired with echoes to modulate pixels to their position in space. Both techniques have high spatial resolution and fast post-processing, but low temporal resolution. Both measure contraction in the longitudinal, circumferential, and radial directions (35). A study by Sawaya et al. (36) determined that an early decrease in longitudinal strain from baseline to 3 months among chemotherapy-treated breast cancer patients was an independent predictor of cardiotoxicity development at 6 months (36). As a decrease in LVEDV may lead to a decline in LV strain (37) (Figure 4), LV strain may also be affected by changes in LV volume. A study by Jolly et al. (38) determined that the correlation between LV strain from cine imaging and LVEF was r = -0.61 (p < 0.0001), and the 3-month changes in each measurement also correlated (r = -0.49, p < 0.0001) (38). Moreover, in a study by Houbois et al. (39), the authors suggest that feature-tracking strain can function as a confirmatory prognostic measure in addition to LVEF measurements when assessing for cardiotoxicity (39).

Tissue tracking

LV strain can also be quantified and tracked with postprocessing semi-automated methods, such as tissue tracking. Specifically, LV strain can be tracked over time with CMR feature tracking (CMR-FT), as CMR-FT follows myocardial boundaries and automates strain calculation. The tracked features are anatomic elements along the cavity-myocardial interface and throughout the cardiac cycle, and each feature is tracked by algorithms (40). Tissue tracking technology depends on a post-processing method known as optical flow, which recognizes features in an image to track and follow in a sequence of successive images (41). A comparable technique for image tracking is known as speckle tracking echocardiography (STE), which is used when the ventricular myocardium has a speckled appearance.

Tissue tracking methods initially identify a small window on an image, and the search for the most comparable image pattern in the subsequent frame (41). Any displacement that's determined between the two tissue patterns is considered the local displacement (41). Typically, the minimum window dimension used in cardiology is 8 by 8 pixels, and it's essential to optimize image quality, temporal resolution, and speed and magnitude of displacement while performing tissue tracking (41). Furthermore, circumferential strain has been shown to have better reproducibility in CMR-FT than STE, but STE produces more accurate results for longitudinal strain due to the high echogenicity of the fibrous annulus (41). A study by Higgins et al. (42) measured LV strain, *via* CMR-FT, and LVEF of 20 patients undergoing cardiotoxic chemotherapy, and

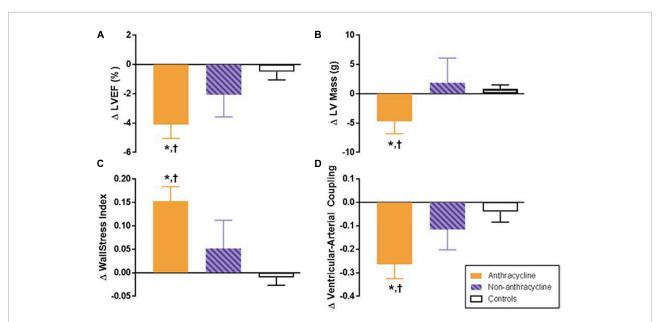

FIGURE 3

Six-month change in cardiovascular magnetic resonance (CMR)-derived left ventricular (LV) remodeling measurements after anthracycline-based chemotherapy. Six-month change in CMR-derived measurements of left ventricular remodeling in adults treated with anthracycline-based chemotherapy (Anth-bC, orange), non-Anth-bC (purple) for breast cancer or hematologic malignancy and cancer-free comparators of similar age (white). Compared with cancer-free comparators, those receiving Anth-bC had a significant decrease in LV ejection fraction (LVEF; A P < 0.01) and LV myocardial mass (B; P = 0.03) that occurred concurrently with increased end-systolic wall stress index (C; P < 0.01) and reduced ventricular-arterial coupling (D; P < 0.01). Changes among patients with cancer who received non-Anth-bC were not statistically different than those observed in non-cancer comparators (P > 0.15 for all). Data shown as mean \pm SEM. *P < 0.05 for change from baseline. *P < 0.05 vs. change in control. From Jordan et al. (31) with permission.

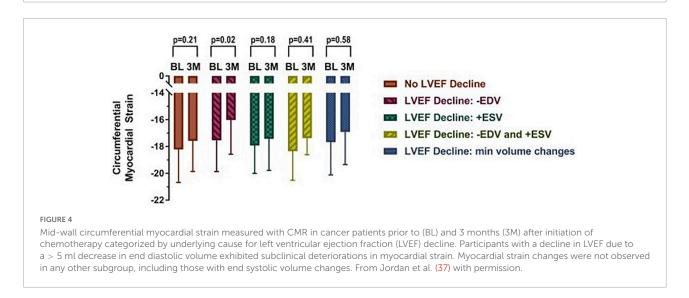

among these patients, LV strain was negatively correlated with LVEF ($r_s = -0.64, p < 0.002$) (42).

The reproducibility and validity of CMR-FT have been assessed extensively (43). For example, CMR-FT was used to assess LV radial and circumferential strain in patients 5 years after undergoing Anth-bC, and it was found that circumferential strain was a reliable and reproducible measure of myocardial deformation, whereas radial strain measurement were unreliable (44).

Measuring left ventricular wall motion with cardiovascular magnetic resonance

Because cine loops can be acquired during breath holding from nearly any tomographic plane, CMR also allows for visualization of LV wall motion (18). Moreover, LV wall thickening may be assessed using the center line method and myocardial tissue tagging. The center line technique creates a line down the center of the myocardium and draws evenly distributed perpendicular chords, where the length of each chord corresponds to the local wall thickness. However, when an imaging slice is not positioned perpendicular to the long axis of the left ventricle, the center line method may overestimate wall thickness. Tagging, on the other hand, can determine wall thickness across the LV myocardium by accounting for separation or intersections of tag lines.

Peak radial, longitudinal, and circumferential velocities are some of the parameters of LV wall motion (45). Typically, LV wall thickness is greater in males and younger patients, and systolic wall thickening (SWT) is highest in the lateral and apical myocardium, while wall motion (WM) is greatest in the lateral and basal myocardium (46). Additionally, if there is a wall motion abnormality in greater than two of seven parameters, then alterations to treatment progression may be recommended.

In a study by de Barros et al. (47), the LV wall motion of 112 cancer patients was analyzed to determine cardiotoxicity. Patients with LV segmental wall motion abnormalities (LVSWMA) were strongly associated with cardiotoxicity (47). Additionally, in a study by Jordan et al. (31), end-systolic wall stress index increased in cancer patients treated with anth-bC (p < 0.01; Figure 3) (31). LV wall motion abnormalities continue to be analyzed with CMR in cancer patients treated with anth-bC, and this remains an area of active study.

Tissue characterization

While CMR provides data regarding LV function, such as EF, strain, volume, and mass, it also provides tissue characterization data to assess myocardial fibrosis through methods that utilize gadolinium contrast and methods that do not use gadolinium contrast (native T1), such as T1 and T2 mapping. Longitudinal relaxation time (T1) and transverse relaxation time (T2) are properties determined by a tissue's molecular composition (Figure 5). Thus, changes in T1 and T2 relaxation times, when compared to a healthy myocardium, may indicate cardiovascular injury such as edema and fibrosis. T1 and T2 measures have been validated by histological analysis to represent myocardial injury, interstitial fibrosis, inflammation, and edema of myocardial biopsy with anthracycline-induced cardiotoxicity (48). For example, a study by Tahir et al. (49) determined that among 39 women receiving chemotherapy, T1/T2 myocardial relaxation times increased, thus indicating myocardial injury, and when assessed with other CMR parameters, this predicted anthracycline-induced cardiotoxicity (49). Thus, T1/T2 mapping have clinical implications in potentially predicting cardiotoxicity following anthracycline treatment. Furthermore, Galan-Arriola et al. (50) found that in 20 pigs, T2 mapping during doxorubicin treatment detects intra-cardiomyocyte edema at 6 weeks, which is earlier than T1

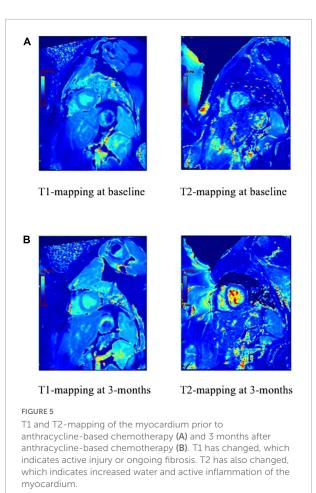

mapping, LV motion, and extracellular volume quantification (50). A study by Toro-Salazar et al. (51) determined that among 46 long-term childhood cancer survivors who received cumulative anthracycline dose $\geq 200 \text{ mg/m}^2$ and exhibited normal systolic function, post contrast T1 values were significantly lower than control patients (458 ± 69 vs. 487 ± 44 ms; P = 0.01) (51).

One CMR technique that assesses myocardial fibrosis using gadolinium contrast is LGE, and inversion recovery (IR) with magnitude reconstruction is the pulse sequence most widely used for LGE (52). Roughly 10 min after gadolinium contrast injection, it is evenly distributed, and fibrosis will show with high signal intensity due to the increase in stroma. Anthracycline use has been associated with LGE in some studies, yet the extent of this association is still being researched. For example, in an animal model of doxorubicin cardiotoxicity, greater LGE signal intensity in the myocardium was associated with future LV systolic dysfunction, vacuolization, and extracellular volume (53) (**Figure 6**). However, Modi et al. (54) determined that among 298 patients receiving anthracyclines or trastuzumab, 31 (10.4%) had LGE that ranged from 3.9 to 34.7% in extent, and

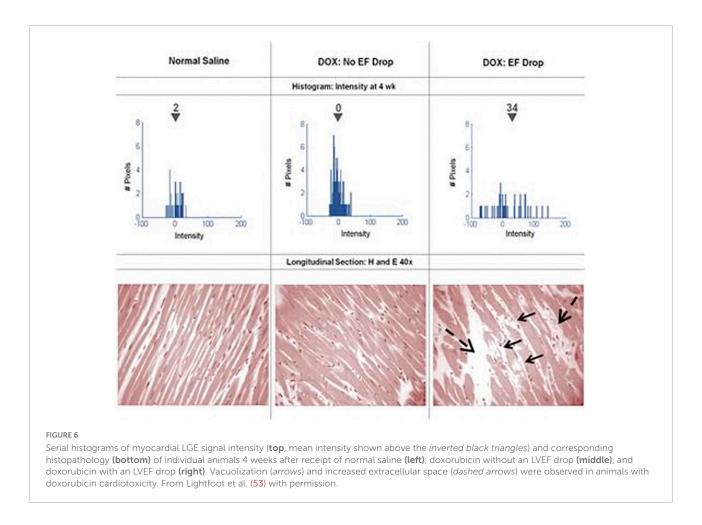

an ischemic pattern was present in 20 (64.5%) of the 31 patients, yet these were no different in age-matched control patients (54).

When T1-maps are collected both with and without contrast in a patient, the extracellular volume fraction (ECVF) can be calculated by first determining the partition coefficient from the slope of $1/T_{myocardium}$ vs. $1/T1_{blood}$, and then using the following formula: $ECVF = (1 - hematocrit) \frac{(\frac{1}{T_{1myo post}} - \frac{1}{T_{1myo pre}})}{(\frac{1}{T_{1blood post}} - \frac{1}{T_{1blood pre}})}$ A blinded CMR analysis of T1 and ECVF was conducted among 327 individuals (37 breast cancer patients, 54 cancer survivors, and 236 cancer-free patients) by Jordan et al. (56). Figure 7 (56) shows T1 images and ECVF measurements from a participant in each of the three study groups (no cancer, cancer pre-treatment, and cancer post-treatment). The researchers determined that T1 (56) (Figure 8) and ECVF (56) (Figure 9) remain elevated 3 years after anthracyclinebased treatment, independent of cardiovascular comorbidities or underlying cancer, thus indicating that this T1 and ECVF elevation are related to receipt of anthracyclines.

CMR perfusion imaging can further characterize tissue (57). Perfusion defects can identify coronary artery disease (CAD), which shares many risk factors with cardiotoxicity (58, 59). Additionally, a retrospective study by Li et al. (60) determined that patients with cancer have higher risk of developing CAD when compared to non-cancer patients (OR: 2.024, 95% CI: 1.475–2.778, p < 0.001; 60). Perfusion imaging may also allow for assessment of myocardial perfusion reserve (MPR), which is the maximum increase in myocardial blood flow above baseline conditions, by quantifying myocardial blood flow at rest and during stress. Changes in MPR may elucidate the underlying pathophysiology of cardiomyopathies, such as coronary microvascular dysfunction and CAD, which increases risk of cardiotoxicity for patients undergoing potentially cardiotoxic chemotherapy.

Clinical decision-making

CMR accurately assesses LV function and structure, and this allows for physicians to use findings in clinical decisionmaking. Cardiotoxicity is defined as a decline in LVEF by > 10% to a value < 50% while undergoing cancer treatment (59). Probable subclinical cardiotoxicity is defined as an LVEF decline by > 10% to a value \geq 50% with a fall in global longitudinal strain (GLS) > 15% while undergoing cancer treatment (61). Possible subclinical cardiotoxicity is defined

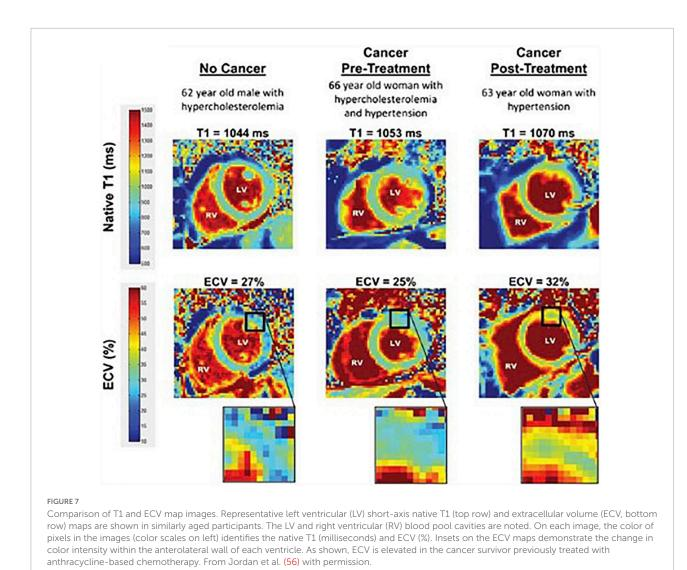

as an LVEF decline by < 10% to a value < 50% or a relative percentage reduction in GLS by > 15% from baseline while undergoing cancer treatment (61). If a patient falls into the cardiotoxicity, probably subclinical cardiotoxicity, or possible subclinical cardiotoxicity categories, as defined above, then a referral to cardio-oncology should be considered (61). However, if they do not fall into these categories, then treatment may continue as planned and surveillance imaging should be maintained (61). It's important to note that clinical suggestions may vary depending upon consensus statements. Generally, in clinical practice, echocardiography remains the first line myocardial imaging technique due to access and affordability.

Challenges

Although CMR is the gold standard for assessing myocardial function, challenges persist. CMR availability and portability

are limited, which may contribute to less widespread use of CMR. A CMR scanner is 4–10 times the cost of a standard 3D echocardiography system (62). However, a retrospective study with 361 patients indicated that the use of CMR to assess myocardial function and structure saved roughly \$2,308/patient due to avoidance of invasive procedures and further diagnostic testing (63). Additionally, CMR exams may take up to an hour longer than echocardiography exams. Thus, cost, accessibility, and time are all factors that may affect a patient's decision to proceed with CMR imaging.

Feasibility to perform CMR on all patients must also be considered. Specifically, some patients require anxiolytics for claustrophobia while undergoing CMR, which may lower their heart rate and blood pressure during the exam, and thus affect findings. Additionally, patients with certain implants may not undergo magnetic resonance imaging, as artifacts can affect imaging outcome.

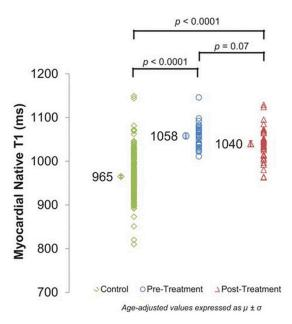

FIGURE 8

Cardiovascular magnetic resonance (CMR) assessments of myocardial T1. Myocardial native T1 of control participants without cancer (965 \pm 3 ms) and cancer pretreatment participants (1,058 \pm 7 ms) compared with cancer survivors treated with anthracycline chemotherapy (1,040 \pm 7 ms). Myocardial T1 is elevated in both cancer groups, reflecting potential myocardial fibrosis compared with cancer-free control participants (P < 0.0001 for both). From Jordan et al. (56) with permission.

New frontiers and next avenue of research

As CMR continues to serve as a robust and reliable tool for monitoring a patient's progression through cardiotoxic treatment, as well as other myocardial injuries, the imaging modality continues to improve. Artificial intelligence (AI) and machine learning (ML) have become increasingly prominent in the field of CMR, improving the efficiency and accuracy of assessing cardiac function (64). A deep learning algorithm was developed to automatically segment right and left ventricular endocardium and epicardium to measure mass and function- a process that is often time-consuming and challenging to perfect (65-67). The algorithm was tested on various datasets, and it was found that measurements acquired by the algorithm were comparable to those of human experts in the field. Automating segmentation would save time and resources while assessing CMRs for cardiotoxic changes in cancer patients, and this would be especially useful in a clinical setting.

Moreover, the applications of CMR expand well beyond the field of cardio-oncology. Stress CMR images may be obtained to assess patients' heart function under myocardial stress, which provides prognostic insight. Specifically, a retrospective cohort

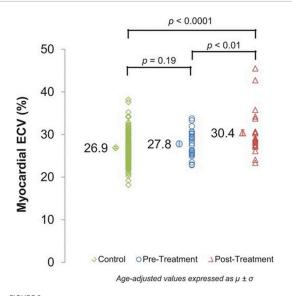

FIGURE 9

Cardiovascular magnetic resonance (CMR) assessments of myocardial extracellular volume (ECV). Myocardial ECV measured by cardiovascular magnetic resonance in controls ($26.9 \pm 0.2\%$) and cancer pretreatment participants ($27.8 \pm 0.7\%$) compared with cancer survivors treated with anthracycline chemotherapy ($30.4 \pm 0.7\%$). ECV incrementally increases across the groups (P < 0.0001) with a significant increase in post-treatment ECV values compared with pretreatment ECV values (P < 0.01). From Jordan et al. (56) with permission.

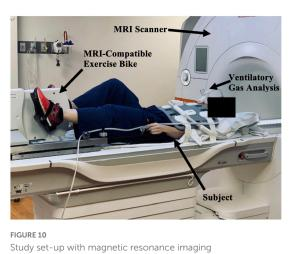

Study set-up with magnetic resonance imaging (MRI)-compatible exercise bike positioned in CMR imaging scanner. The subject, MRI scanner, MRI-compatible exercise bike, and ventilatory gas analysis are indicated by black arrows. The subject lies outside the MRI scanner and will pedal on an exercise bike as they move through the scanner. Ventilatory gas analysis is simultaneously performed while a cardiac MRI is obtained.

study by Antiochos et al. (68) obtained vasodilator stress perfusion CMRs in 1,698 patients without a history of coronary artery disease (CAD) (68). Stress CMR perfusion imaging reclassified 60.3% of patients who were in the intermediate Example Rest Condition: Workload= 0 watts HR= 50 bpm RR= 11 breaths/min

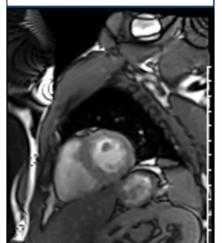

FIGURE 11

Cine image at rest. One image of a cine loop at the end short-axis view of the myocardium. The left ventricle is gray, while the blood pool is white. At rest, the workload is 0 w, and the patient's heart rate is 50 bpm and respiratory rate is 11 breaths/min.

pretest risk category, thus indicating that stress CMR imaging provides valuable information beyond clinical factors in risk stratifying patients at intermediate risk for cardiovascular death and non-fatal myocardial infarction (69). Additionally, CMR stress perfusion imaging, which allows for quantification of myocardial blood flow at rest and during stress, may help with identifying early vascular changes following Anth-bC (57). Myocardial perfusion defects have been detected 6-24 months post-radiation therapy in 40% of cancer patients using nuclear SPECT imaging, which were found to be associated with corresponding wall-motion abnormalities (70). Furthermore, Sioka et al. (71) conducted a multiple regression analysis which showed more abnormalities in myocardial perfusion imaging of left breast cancer patients who underwent radiation therapy when compared to controls (p = 0.0001); (71). Thus, analysis of CMR stress perfusion imaging may help refine clinical practice of radiation therapy in cancer patients.

Moreover, CMR can be used to assess cardiac function during exercise testing (72) and has even been utilized in hematologic cancer survivors by placing an exercise bike in the magnetic resonance imaging (MRI) scanner (Figure 10). Cine images at rest and during exercise are depicted (Figures 11, 12), as this technology allows for myocardial function to be compared at baseline and during exercise (73).

Another new application of CMR in oncology patients may be to evaluate microcirculatory damage, as one of the effects of cardiotoxic chemotherapy is microcirculatory damage Example Exercise Condition: Workload= 110 watts HR= 101 bpm RR= 21 breaths/min

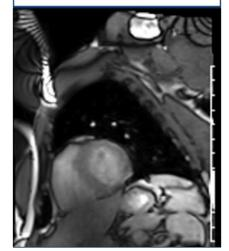

FIGURE 12

Cine image during exercise. One image of cine loop at the end short-axis view of the myocardium. The left ventricle is gray, while the blood pool is white. During exercise, the workload is 110 w, and the patient's heart rate is 101 bpm and respiratory rate is 21 breaths/min.

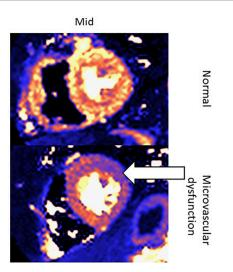

FIGURE 13

Quantitative perfusion CMR assessment of myocardial microcirculatory damage in a normal patient vs. cancer patient undergoing cardiotoxic chemotherapy. These are two left ventricular short-axis images of the mid-segment myocardium. The top row contains an image from a healthy patient, whereas the bottom row contains an image from a patient with microvascular dysfunction due to chemotherapy. The white arrow indicates the area of the left ventricle with the greatest microvascular dysfunction.

to the myocardium (74). Studies have shown that cardiotoxic chemotherapies lead to a decrease in nitric oxide-mediated dilation in endothelial cells, which is associated with increased

risk of various cardiovascular risk factors, such as heart failure and hypertension (75). One study assessing the direct effect of doxorubicin on human coronary microvascular function *ex vivo* found that among adult human coronary microvessels treated with doxorubicin, flow-mediated dilation (FMD) and coronary arteriolar function were significantly impaired (76). Moreover, CMR has been used to assess microcirculatory damage, as seen in **Figure 13** (76–79).

With the development of real-time (RT) CMR, advances are also being made in CMR efficiency. By allowing for high spatial and temporal resolution during free breathing and without ECG synchronization, RT CMR reduces the total exam time from 12 to 15 min for SSFP to evaluate LV function in under 2 min. Although there have not been many studies assessing the accuracy of SSFP vs. RT CMR among cancer patients, the RT CMR technique may be useful in improving efficient resource utilization.

Discussion and conclusion

As a non-invasive cardiac imaging technique, CMR assesses LV function, tissue characterization, and myocardial injury. LV function is accurately assessed through determination of LVEF, volumes at end-diastole (LVEDV), and end-systole (LVESV), strain, mass, and wall motion. Various techniques may be used for tissue characterization, some of which use gadolinium contrast (LGE and T1-mapping), and some of which are non-contrast methods (T1/T2 mapping). Significant clinical changes in LV function may correlate with cardiotoxicity, and CMR is especially useful in monitoring cardiac function throughout treatment with potentially cardiotoxic chemotherapy.

When compared to other modalities, CMR provides a variety of information while being non-ionizing, non-invasive,

and accurate, thus making it advantageous for routine cardiac monitoring among oncology patients in a clinical setting. Additionally, CMR assesses LV volumes and can characterize tissue to assess myocardial fibrosis. Challenges persist, however, while using CMR in cancer patients, such as cost, efficiency, and accessibility. As new frontiers of research with CMR are constantly discovered, its applications and techniques continue to expand and improve, respectively.

Author contributions

LM drafted the initial manuscript. WH, WB, and JJ critically reviewed the manuscript. All authors approved the final manuscript.

Conflict of interest

The authors declare that the research was conducted in the absence of any commercial or financial relationships that could be construed as a potential conflict of interest.

Publisher's note

All claims expressed in this article are solely those of the authors and do not necessarily represent those of their affiliated organizations, or those of the publisher, the editors and the reviewers. Any product that may be evaluated in this article, or claim that may be made by its manufacturer, is not guaranteed or endorsed by the publisher.

References

1. American College of Cardiology Foundation Task Force on Expert Consensus Documents, Hundley WG, Bluemke DA, Finn JP, Flamm SD, Fogel MA, et al. ACCF/ACR/AHA/NASCI/SCMR 2010 expert consensus document on cardiovascular magnetic resonance: a report of the American College of Cardiology Foundation Task Force on Expert Consensus Documents. *Circulation*. (2010) 121:2462–508. doi: 10.1161/CIR.0b013e3181d44a8f

2. Venkatesh P, Kasi A. Anthracyclines. Treasure Island, FL: StatPearls (2022).

3. Curigliano G, Lenihan D, Fradley M, Ganatra S, Barac A, Blaes A, et al. Management of cardiac disease in cancer patients throughout oncological treatment: ESMO consensus recommendations. *Ann Oncol.* (2020) 31:171–90.

4. Armenian SH, Lacchetti C, Barac A, Carver J, Constine LS, Denduluri N, et al. Prevention and monitoring of cardiac dysfunction in survivors of adult cancers: American society of clinical oncology clinical practice guideline. *J Clin Oncol.* (2017) 35:893–911. doi: 10.1200/JCO.2016.70.5400

5. Zamorano JL, Lancellotti P, Rodriguez Munoz D, Aboyans V, Asteggiano R, Galderisi M, et al. 2016 ESC Position Paper on cancer treatments and cardiovascular toxicity developed under the auspices of the ESC Committee for Practice Guidelines: the Task Force for cancer treatments and cardiovascular toxicity of the European Society of Cardiology (ESC). *Eur Heart J.* (2016) 37:2768–801. doi: 10.1093/eurheartj/ehw211

6. Ezekowitz JA, O'Meara E, McDonald MA, Abrams H, Chan M, Ducharme A, et al. 2017 comprehensive update of the canadian cardiovascular society guidelines for the management of heart failure. *Can J Cardiol.* (2017) 33: 1342–433.

7. Shah AN, Gradishar WJ. Adjuvant anthracyclines in breast cancer: what is their role? *Oncologist*. (2018) 23:1153–61. doi: 10.1634/theoncologist.2017-0672

8. Luminari S, Montanini A, Federico M. Anthracyclines: a cornerstone in the management of non-Hodgkin's lymphoma. *Hematol Rep.* (2011) 3:e4. doi: 10.4081/hr.2011.s3.e4

 Mehta LS, Watson KE, Barac A, Beckie TM, Bittner V, Cruz-Flores S, et al. Cardiovascular disease and breast cancer: where these entities intersect: a scientific statement from the American Heart Association. *Circulation*. (2018) 137:e30–66. doi: 10.1161/CIR.00000000000556

10. Drafts BC, Twomley KM, D'Agostino R Jr., Lawrence J, Avis N, Ellis LR, et al. Low to moderate dose anthracycline-based chemotherapy is associated with early noninvasive imaging evidence of subclinical cardiovascular disease. *JACC Cardiovasc Imaging*. (2013) 6:877–85. doi: 10.1016/j.jcmg.2012.11.017

11. Cardinale D, Iacopo F, Cipolla CM. Cardiotoxicity of anthracyclines. Front Cardiovasc Med. (2020) 7:26. doi: 10.3389/fcvm.2020.00026

12. Guenancia C, Lefebvre A, Cardinale D, Yu AF, Ladoire S, Ghiringhelli F, et al. Obesity as a risk factor for anthracyclines and trastuzumab cardiotoxicity in breast cancer: a systematic review and meta-analysis. *J Clin Oncol.* (2016) 34:3157–65. doi: 10.1200/JCO.2016.67.4846

13. Levick SP, Soto-Pantoja DR, Bi J, Hundley WG, Widiapradja A, Manteufel EJ, et al. Doxorubicin-induced myocardial fibrosis involves the neurokinin-1 receptor and direct effects on cardiac fibroblasts. *Heart Lung Circ.* (2019) 28:1598–605. doi: 10.1016/j.hlc.2018.08.003

14. Murabito A, Hirsch E, Ghigo A. Mechanisms of anthracycline-induced cardiotoxicity: is mitochondrial dysfunction the answer? *Front Cardiovasc Med.* (2020) 7:35. doi: 10.3389/fcvm.2020.00035

15. Galan-Arriola C, Vilchez-Tschischke JP, Lobo M, Lopez GJ, de Molina-Iracheta A, Perez-Martinez C, et al. Coronary microcirculation damage in anthracycline cardiotoxicity. *Cardiovasc Res.* (2022) 118:531–41. doi: 10.1093/cvr/ cvab053

16. Sarwar A, Shapiro MD, Abbara S, Cury RC. Cardiac magnetic resonance imaging for the evaluation of ventricular function. *Semin Roentgenol.* (2008) 43:183–92. doi: 10.1053/j.ro.2008.02.004

17. Ferreira de Souza T, Quinaglia T, Neilan TG, Coelho-Filho OR. Assessment of cardiotoxicity of cancer chemotherapy: the value of cardiac MR imaging. *Magn Reson Imaging Clin N Am.* (2019) 27:533–44. doi: 10.1016/j.mric.2019.04.001

18. Walsh TF, Hundley WG. Assessment of ventricular function with cardiovascular magnetic resonance. *Cardiol Clin.* (2007) 25:15–33. doi: 10.1016/j. ccl.2007.01.002

19. Kawel-Boehm N, Maceira A, Valsangiacomo-Buechel ER, Vogel-Claussen J, Turkbey EB, Williams R, et al. Normal values for cardiovascular magnetic resonance in adults and children. *J Cardiovasc Magn Reson.* (2015) 17:29. doi: 10.1186/s12968-015-0111-7

20. Ferreira de Souza T, Quinaglia ACST, Osorio Costa F, Shah R, Neilan TG, Velloso L, et al. Anthracycline therapy is associated with cardiomyocyte atrophy and preclinical manifestations of heart disease. *JACC Cardiovasc Imaging.* (2018) 11:1045–55. doi: 10.1016/j.jcmg.2018.05.012

21. Melendez GC, Sukpraphrute B, D'Agostino RB Jr., Jordan JH, Klepin HD, Ellis L, et al. Frequency of left ventricular end-diastolic volume-mediated declines in ejection fraction in patients receiving potentially cardiotoxic cancer treatment. *Am J Cardiol.* (2017) 119:1637–42. doi: 10.1016/j.amjcard.2017.02. 008

22. Clay S, Alfakih K, Radjenovic A, Jones T, Ridgway JP, Sinvananthan MU. Normal range of human left ventricular volumes and mass using steady state free precession MRI in the radial long axis orientation. *MAGMA*. (2006) 19:41–5. doi: 10.1007/s10334-005-0025-8

23. Rothermel BA, McKinsey TA, Vega RB, Nicol RL, Mammen P, Yang J, et al. Myocyte-enriched calcineurin-interacting protein, MCIP1, inhibits cardiac hypertrophy *in vivo*. *Proc Natl Acad Sci U S A*. (2001) 98:3328–33. doi: 10.1073/ pnas.041614798

24. Kerkela R, Woulfe K, Force T. Glycogen synthase kinase-3beta – actively inhibiting hypertrophy. *Trends Cardiovasc Med.* (2007) 17:91–6. doi: 10.1016/j.tcm. 2007.01.004

25. Ago T, Sadoshima J. Thioredoxin1 as a negative regulator of cardiac hypertrophy. *Antioxid Redox Signal.* (2007) 9:679-87. doi: 10.1089/ars.2007.1529

26. Hardt SE, Sadoshima J. Negative regulators of cardiac hypertrophy. Cardiovasc Res. (2004) 63:500-9. doi: 10.1016/j.cardiores.2004.03.015

27. Hill JA, Olson EN. Cardiac plasticity. N Engl J Med. (2008) 358:1370-80. doi: 10.1056/NEJMra072139

28. Suinesiaputra A, Bluemke DA, Cowan BR, Friedrich MG, Kramer CM, Kwong R, et al. Quantification of LV function and mass by cardiovascular magnetic resonance: multi-center variability and consensus contours. *J Cardiovasc Magn Reson.* (2015) 17:63. doi: 10.1186/s12968-015-0170-9

29. Willis MS, Parry TL, Brown DI, Mota RI, Huang W, Beak JY, et al. Doxorubicin exposure causes subacute cardiac atrophy dependent on the striated muscle-specific ubiquitin ligase MuRF1. *Circ Heart Fail.* (2019) 12:e005234. doi: 10.1161/CIRCHEARTFAILURE.118.005234

30. Neilan TG, Coelho-Filho OR, Pena-Herrera D, Shah RV, Jerosch-Herold M, Francis SA, et al. Left ventricular mass in patients with a cardiomyopathy after treatment with anthracyclines. *Am J Cardiol.* (2012) 110:1679–86. doi: 10.1016/j. amjcard.2012.07.040

31. Jordan JH, Castellino SM, Melendez GC, Klepin HD, Ellis LR, Lamar Z, et al. Left ventricular mass change after anthracycline chemotherapy. *Circ Heart Fail.* (2018) 11:e004560. doi: 10.1161/CIRCHEARTFAILURE.117.004560

32. Perhonen MA, Franco F, Lane LD, Buckey JC, Blomqvist CG, Zerwekh JE, et al. Cardiac atrophy after bed rest and spaceflight. *J Appl Physiol.* (2001) 91:645–53. doi: 10.1152/jappl.2001.91.2.645

33. de Groot PC, van Dijk A, Dijk E, Hopman MT. Preserved cardiac function after chronic spinal cord injury. *Arch Phys Med Rehabil.* (2006) 87:1195–200. doi: 10.1016/j.apmr.2006.05.023

34. Amzulescu MS, De Craene M, Langet H, Pasquet A, Vancraeynest D, Pouleur AC, et al. Myocardial strain imaging: review of general principles, validation, and sources of discrepancies. *Eur Heart J Cardiovasc Imaging*. (2019) 20:605–19. doi: 10.1093/ehjci/jez041

35. Bottinor W, Trankle CR, Hundley WG. The role of cardiovascular MRI in cardio-oncology. *Heart Fail Clin.* (2021) 17:121–33. doi: 10.1016/j.hfc.2020.08.009

36. Sawaya H, Sebag IA, Plana JC, Januzzi JL, Ky B, Cohen V, et al. Early detection and prediction of cardiotoxicity in chemotherapy-treated patients. *Am J Cardiol.* (2011) 107:1375–80. doi: 10.1016/j.amjcard.2011.01.006

37. Jordan JH, Sukpraphrute B, Melendez GC, Jolly MP, D'Agostino RB Jr., Hundley WG. Early myocardial strain changes during potentially cardiotoxic chemotherapy may occur as a result of reductions in left ventricular end-diastolic volume: the need to interpret left ventricular strain with volumes. *Circulation.* (2017) 135:2575–7. doi: 10.1161/CIRCULATIONAHA.117.027930

38. Jolly MP, Jordan JH, Melendez GC, McNeal GR, D'Agostino RB Jr., Hundley WG. Automated assessments of circumferential strain from cine CMR correlate with LVEF declines in cancer patients early after receipt of cardio-toxic chemotherapy. *J Cardiovasc Magn Reson.* (2017) 19:59. doi: 10.1186/s12968-017-0373-3

39. Houbois CP, Nolan M, Somerset E, Shalmon T, Esmaeilzadeh M, Lamacie MM, et al. Serial cardiovascular magnetic resonance strain measurements to identify cardiotoxicity in breast cancer: comparison with echocardiography. *JACC Cardiovasc Imaging*. (2021) 14:962–74. doi: 10.1016/j.jcmg.2020.09.039

40. Muser D, Castro SA, Santangeli P, Nucifora G. Clinical applications of feature-tracking cardiac magnetic resonance imaging. *World J Cardiol.* (2018) 10:210–21. doi: 10.4330/wjc.v10.i11.210

41. Pedrizzetti G, Claus P, Kilner PJ, Nagel E. Principles of cardiovascular magnetic resonance feature tracking and echocardiographic speckle tracking for informed clinical use. J Cardiovasc Magn Resonan. (2016) 18:51. doi: 10.1186/ s12968-016-0269-7

42. Higgins AY, Arbune A, Soufer A, Ragheb E, Kwan JM, Lamy J, et al. Left ventricular myocardial strain and tissue characterization by cardiac magnetic resonance imaging in immune checkpoint inhibitor associated cardiotoxicity. *PLoS One.* (2021) 16:e0246764. doi: 10.1371/journal.pone.0246764

43. Rahman ZU, Sethi P, Murtaza G, Virk HUH, Rai A, Mahmod M, et al. Feature tracking cardiac magnetic resonance imaging: a review of a novel non-invasive cardiac imaging technique. *World J Cardiol.* (2017) 9:312–9. doi: 10.4330/wjc.v9. i4.312

44. Lu JC, Connelly JA, Zhao L, Agarwal PP, Dorfman AL. Strain measurement by cardiovascular magnetic resonance in pediatric cancer survivors: validation of feature tracking against harmonic phase imaging. *Pediatr Radiol.* (2014) 44:1070–6. doi: 10.1007/s00247-014-2992-2

45. Codreanu I, Pegg TJ, Selvanayagam JB, Robson MD, Rider OJ, Dasanu CA, et al. Normal values of regional and global myocardial wall motion in young and elderly individuals using navigator gated tissue phase mapping. *Age.* (2014) 36:231–41. doi: 10.1007/s11357-013-9535-x

46. Cho YH, Kang JW, Choi SH, Yang DH, Anh TTX, Shin ES, et al. Reference parameters for left ventricular wall thickness, thickening, and motion in stress myocardial perfusion CT: global and regional assessment. *Clin Imaging*. (2019) 56:81–7. doi: 10.1016/j.clinimag.2019.04.002

47. de Barros MVL, Macedo AVS, Sarvari SI, Faleiros MH, Felipe PT, Silva JLP, et al. Left ventricular regional wall motion abnormality is a strong predictor of cardiotoxicity in breast cancer patients undergoing chemotherapy. *Arq Bras Cardiol.* (2019) 112:50–6. doi: 10.5935/abc.20180220

48. Park HS, Hong YJ, Han K, Kim PK, An E, Lee JY, et al. Ultrahigh-field cardiovascular magnetic resonance T1 and T2 mapping for the assessment of anthracycline-induced cardiotoxicity in rat models: validation against histopathologic changes. *J Cardiovasc Magn Reson.* (2021) 23:76. doi: 10.1186/s12968-021-00767-8

49. Tahir E, Azar M, Shihada S, Seiffert K, Goy Y, Beitzen-Heineke A, et al. Myocardial injury detected by T1 and T2 mapping on CMR predicts subsequent cancer therapy-related cardiac dysfunction in patients with breast cancer treated by epirubicin-based chemotherapy or left-sided RT. *Eur Radiol.* (2022) 32:1853–65. doi: 10.1007/s00330-021-08260-7

50. Galan-Arriola C, Lobo M, Vilchez-Tschischke JP, Lopez GJ, de Molina-Iracheta A, Perez-Martinez C, et al. Serial magnetic resonance imaging to identify early stages of anthracycline-induced cardiotoxicity. *J Am Coll Cardiol.* (2019) 73:779–91. doi: 10.1016/j.jacc.2018.11.046

51. Toro-Salazar OH, Gillan E, O'Loughlin MT, Burke GS, Ferranti J, Stainsby J, et al. Occult cardiotoxicity in childhood cancer survivors exposed to anthracycline

therapy. Circ Cardiovasc Imaging. (2013) 6:873-80. doi: 10.1161/CIRCIMAGING. 113.000798

52. Nakamura M, Kido T, Hirai K, Tabo K, Tanabe Y, Kawaguchi N, et al. What is the mid-wall linear high intensity "lesion" on cardiovascular magnetic resonance late gadolinium enhancement? *J Cardiovasc Magn Reson.* (2020) 22:66. doi: 10.1186/s12968-020-00665-5

53. Lightfoot JC, D'Agostino RB Jr., Hamilton CA, Jordan J, Torti FM, Kock ND, et al. Novel approach to early detection of doxorubicin cardiotoxicity by gadolinium-enhanced cardiovascular magnetic resonance imaging in an experimental model. *Circ Cardiovasc Imaging.* (2010) 3:550–8. doi: 10.1161/ CIRCIMAGING.109.918540

54. Modi K, Joppa S, Chen KA, Athwal PSS, Okasha O, Velangi PS, et al. Myocardial damage assessed by late gadolinium enhancement on cardiovascular magnetic resonance imaging in cancer patients treated with anthracyclines and/or trastuzumab. *Eur Heart J Cardiovasc Imaging*. (2021) 22:427–34. doi: 10.1093/ehjci/jeaa279

55. Liu CY, Liu YC, Wu C, Armstrong A, Volpe GJ, van der Geest RJ, et al. Evaluation of age-related interstitial myocardial fibrosis with cardiac magnetic resonance contrast-enhanced T1 mapping: MESA (Multi-Ethnic Study of Atherosclerosis). *J Am Coll Cardiol.* (2013) 62:1280–7. doi: 10.1016/j.jacc.2013. 05.078

56. Jordan JH, Vasu S, Morgan TM, D'Agostino RB Jr., Melendez GC, Hamilton CA, et al. Anthracycline-associated T1 mapping characteristics are elevated independent of the presence of cardiovascular comorbidities in cancer survivors. *Circ Cardiovasc Imaging*. (2016) 9:e004325. doi: 10.1161/CIRCIMAGING.115. 004325

57. Burrage MK, Ferreira VM. The use of cardiovascular magnetic resonance as an early non-invasive biomarker for cardiotoxicity in cardio-oncology. *Cardiovasc Diagn Ther.* (2020) 10:610–24. doi: 10.21037/cdt-20-165

58. Greenwood JP, Ripley DP, Berry C, McCann GP, Plein S, Bucciarelli-Ducci C, et al. Effect of care guided by cardiovascular magnetic resonance, myocardial perfusion scintigraphy, or NICE guidelines on subsequent unnecessary angiography rates: the CE-MARC 2 randomized clinical trial. *JAMA*. (2016) 316:1051–60. doi: 10.1001/jama.2016.12680

59. Schwitter J, Wacker CM, van Rossum AC, Lombardi M, Al-Saadi N, Ahlstrom H, et al. MR-IMPACT: comparison of perfusion-cardiac magnetic resonance with single-photon emission computed tomography for the detection of coronary artery disease in a multicentre, multivendor, randomized trial. *Eur Heart J*, (2008) 29:480–9. doi: 10.1093/eurhearti/ehm617

60. Li J, Zhao J, Lei Y, Chen Y, Cheng M, Wei X, et al. Coronary atherosclerotic disease and cancer: risk factors and interrelation. *Front Cardiovasc Med.* (2022) 9:821267. doi: 10.3389/fcvm.2022.821267

61. Dobson R, Ghosh AK, Ky B, Marwick T, Stout M, Harkness A, et al. British society for echocardiography and british cardio-oncology society guideline for transthoracic echocardiographic assessment of adult cancer patients receiving anthracyclines and/or trastuzumab. *Echo Res Pract.* (2021) 8:G1–18. doi: 10.1530/ ERP-21-0001

62. Marwick TH, Neubauer S, Petersen SE. Use of cardiac magnetic resonance and echocardiography in population-based studies. *Circulation.* (2013) 6:590–6. doi: 10.1161/CIRCIMAGING.113.000498

63. Hegde VA, Biederman RW, Mikolich JR. Cardiovascular magnetic resonance imaging-incremental value in a series of 361 patients demonstrating cost savings and clinical benefits: an outcome-based study. *Clin Med Insights Cardiol.* (2017) 11:1179546817710026. doi: 10.1177/1179546817710026

64. Seetharam K, Lerakis S. Cardiac magnetic resonance imaging: the future is bright. *F1000Res* (2019) 8:F1000FacultyRev-1636. doi: 10.12688/f1000research. 19721.1

65. Winther HB, Hundt C, Schmidt B, Czerner C, Bauersachs J, Wacker F, et al. ν-net: deep learning for generalized biventricular mass and function parameters

using multicenter cardiac MRI data. JACC Cardiovasc Imaging. (2018) 11:1036-8. doi: 10.1016/j.jcmg.2017.11.013

66. Tan LK, Liew YM, Lim E, McLaughlin RA. Convolutional neural network regression for short-axis left ventricle segmentation in cardiac cine MR sequences. *Med Image Anal.* (2017) 39:78–86. doi: 10.1016/j.media.2017.04.002

67. Bai W, Sinclair M, Tarroni G, Oktay O, Rajchl M, Vaillant G, et al. Automated cardiovascular magnetic resonance image analysis with fully convolutional networks. *J Cardiovasc Magn Reson*. (2018) 20:65. doi: 10.1186/s12968-018-0471-x

68. Antiochos P, Ge Y, Steel K, Chen YY, Bingham S, Abdullah S, et al. Evaluation of stress cardiac magnetic resonance imaging in risk reclassification of patients with suspected coronary artery disease. *JAMA Cardiol.* (2020) 5:1401–9. doi: 10.1001/jamacardio.2020.2834

69. Gulati M, Levy PD, Mukherjee D, Amsterdam E, Bhatt DL, Birtcher KK, et al. 2021 AHA/ACC/ASE/CHEST/SAEM/SCCT/SCMR Guideline for the evaluation and diagnosis of chest pain: a report of the American College of Cardiology/American Heart Association Joint Committee on Clinical Practice Guidelines. *Circulation*. (2021) 144:e368–454. doi: 10.1161/CIR.000000000000 1029

70. Marks LB, Yu X, Prosnitz RG, Zhou SM, Hardenbergh PH, Blazing M, et al. The incidence and functional consequences of RT-associated cardiac perfusion defects. *Int J Radiat Oncol Biol Phys.* (2005) 63:214–23. doi: 10.1016/j.ijrobp.2005. 01.029

71. Sioka C, Exarchopoulos T, Tasiou I, Tzima E, Fotou N, Capizzello A, et al. Myocardial perfusion imaging with (99 m)Tc-tetrofosmin SPECT in breast cancer patients that received postoperative radiotherapy: a case-control study. *Radiat Oncol.* (2011) 6:151. doi: 10.1186/1748-717X-6-151

72. Trankle CR, Canada JM, Jordan JH, Truong U, Hundley WG. Exercise cardiovascular magnetic resonance: a review. *J Magn Reson Imaging*. (2022) 55:720–54. doi: 10.1002/jmri.27580

73. Craven TP, Tsao CW, La Gerche A, Simonetti OP, Greenwood JP. Exercise cardiovascular magnetic resonance: development, current utility and future applications. *J Cardiovasc Magn Resonan.* (2020) 22:65. doi: 10.1186/s12968-020-00652-w

74. Knott KD, Seraphim A, Augusto JB, Xue H, Chacko L, Aung N, et al. The prognostic significance of quantitative myocardial perfusion: an artificial intelligence-based approach using perfusion mapping. *Circulation.* (2020) 141:1282–91. doi: 10.1161/CIRCULATIONAHA.119.044666

75. Hader SN, Zinkevich N, Norwood Toro LE, Kriegel AJ, Kong A, Freed JK, et al. Detrimental effects of chemotherapy on human coronary microvascular function. *Am J Physiol Heart Circ Physiol.* (2019) 317:H705–10. doi: 10.1152/ajpheart.00370.2019

76. Kotecha T, Martinez-Naharro A, Boldrini M, Knight D, Hawkins P, Kalra S, et al. Automated pixel-wise quantitative myocardial perfusion mapping by cmr to detect obstructive coronary artery disease and coronary microvascular dysfunction: validation against invasive coronary physiology. *JACC Cardiovasc Imaging.* (2019) 12:1958–69. doi: 10.1016/j.jcmg.2018.12.022

77. Mordini FE, Haddad T, Hsu LY, Kellman P, Lowrey TB, Aletras AH, et al. Diagnostic accuracy of stress perfusion CMR in comparison with quantitative coronary angiography: fully quantitative, semiquantitative, and qualitative assessment. *JACC Cardiovasc Imaging*. (2014) 7:14–22. doi: 10.1016/j. jcmg.2013.08.014

78. Knott KD, Camaioni C, Ramasamy A, Augusto JA, Bhuva AN, Xue H, et al. Quantitative myocardial perfusion in coronary artery disease: a perfusion mapping study. *J Magn Reson Imaging*. (2019) 50:756–62. doi: 10.1002/jmri.26668

79. Kotecha T, Chacko L, Chehab O, O'Reilly N, Martinez-Naharro A, Lazari J, et al. Assessment of multivessel coronary artery disease using cardiovascular magnetic resonance pixelwise quantitative perfusion mapping. *JACC Cardiovasc Imaging.* (2020) 13:2546–57. doi: 10.1016/j.jcmg.2020.06.041