Clinical Medicine Insights: Pathology



OPEN ACCESS

Full open access to this and thousands of other papers at http://www.la-press.com.

CONCISE REVIEW

Clinical Features and Differential Diagnoses in Laryngeal Mucoepidermoid Carcinoma

Sepideh Mokhtari¹ and Saeedeh Mokhtari²

¹Department of Oral and Maxillofacial Pathology, Shahid Beheshti University of Medical Sciences, Tehran, Iran.

Corresponding author email: s.mokhtari@dent.sbmu.ac.ir

Abstract: Mucoepidermoid carcinoma is the most common malignant tumor of salivary glands. However, it is a rare entity in larynx. Laryngeal cases are frequently misdiagnosed with other malignancies and they are under-reported. So, recognizing the clinical and histological features of this tumor is essential. Laryngeal mucoepidermoid carcinoma can arise in supraglottis, glottis and subglottis. Generally, it presents as a submucosal mass; therefore, progressive symptoms without any identifiable lesion in laryngoscopy must be well considered. The prognosis is somehow dependent on the histological features. In high-grade tumors, recurrence is more common and radical surgery with radiotherapy is recommended. In this paper, we provide a thorough literature review on mucoepidermoid carcinoma in the larynx. The most important distinguishing features of mucoepidermoid carcinoma and its two major differential diagnoses (squamous cell carcinoma and adenosquamous carcinoma) are clearly stated and pitfalls in true diagnosis of this tumor are discussed.

Keywords: laryngeal, mucoepidermoid carcinoma, Histopathology, diagnosis

Clinical Medicine Insights: Pathology 2012:5 1-6

doi: 10.4137/CPath.S8435

This article is available from http://www.la-press.com.

© the author(s), publisher and licensee Libertas Academica Ltd.

This is an open access article. Unrestricted non-commercial use is permitted provided the original work is properly cited.

²Department of Pediatric Dentistry, Faculty of Dentistry, Azad University of Medical Sciences, Tehran, Iran.



Introduction

Mucoepidermoid carcinoma (MEC) is the most common malignant tumor of salivary glands and comprises approximately 5% of all salivary gland tumors. Laryngeal cases comprise one third of malignant laryngeal salivary-type tumors. However, it is a rare entity in the larynx and is frequently misdiagnosed as other laryngeal tumors. Therefore, recognizing its clinical and histological features and distinguishing it from other common laryngeal malignancies are essential.

Methodology

We performed a thorough review of literature on mucoepidermoid carcinoma in larynx. The main concepts in the literature and reported cases are summarized. In addition, the most distinctive histological and clinical features of mucoepidermoid carcinoma are clearly stated in Tables 1 and 2, respectively. For comparison, histological and clinical features of two major differential diagnoses, squamous cell carcinoma (SCC) and adenosquamous carcinoma (ASC), are also presented. Pitfalls in true diagnosis of this tumor are also discussed.

Clinical Features

Laryngeal mucoepidermoid carcinoma develops from the reserve cells in excretory ducts of submucosal glands² or from squamous cells in the surface epithelium.² This tumor was first described by Arcidiacono and Loineo in 1963, as a rare entity.³ The majority of laryngeal cases occur in supraglottis (61%), but they have also been described in glottis (26%) and subglottis (13%) as well as in hypopharynx (Fig. 1). This tendency differs from squamous cell carcinoma of larynx, which most frequently affects the glottis. 4,5 Ho et al argued that this tendency is due to the abundance of laryngeal glands, histologically identical to the minor salivary glands, in the submucosal region of larynx. Mucoepidermoid carcinoma of larynx originates from the intercalated cells which are one part of these glands; therefore mucoepidermoid carcinoma is likely to develop at supraglottis where the laryngeal glands are most frequently distributed.^{6,7}

The infrequency of reports on laryngeal mucoepidermoid carcinoma could be attributable to difficult recognition of this tumor type when it occurs outside the salivary glands. In addition to the possibility

Table 1. Distinguishing histological features of MEC and its two main differential diagnoses

Histologic type	Keratin pearl formation	Mucocytes	Mucin stain	Anaplastic nuclear features	Demonstrable intercellular bridges	Carcinoma in situ Intermediate of the overlying cells mucosa	Intermediate cells
Mucoepidermoid Carcinoma	Rarely	Present	Positive	Absent¹	Absent	Usually absent	Present
Adenosquamous Carcinoma	Present	Absent	Positive	Present	Present	Mostly present	Absent
Squamous Cell Carcinoma	Present	Absent	Negative	Present	Present	Present	Absent

Note: 1Except in high grade tumors.



survival rate Fumor grade¹ Depends on %09 Male/ Female Male Male Male the laryngeal site 50% of patients 75% of patients depends upon ymph node metastasis Frequency Cervical More aggressive Wide spectrum and metastatic Local invasion of behavior than SCC capability behavior Tobacco and Tobacco and investigated Risk factor alcohol alcohol Frequently Overlying Frequently ulcerated ulcerated Often not ulcerated mucosa malignancies less than 1% in laryngeal Prevalence %9.0 95% Supraglottis Supraglottis Common Glottis 5th decade Common 6th & 7th decades 6th & 7th decades Histologic MEC SCC ASC

Notes: 10%-43%, high-grades; 62%-92%, intermediate-grades; 92%-100%, low-grade

Supraglottis
61%

False
vocal fold

Subglottis
13%

Figure 1. Anatomical distribution of mucoepidermoid carcinoma in the larynx.

of sampling errors, interpretative errors of tumor specimens have been reported.8

Laryngeal MECs occur in people of all ages (peak incidence in the 6th decade) and rare cases have been reported in children and adolescents. 9,10 This tumor has a definite male predominance and has a wide spectrum of clinical behavior from locally invasive to highly malignant. 11,12 Nearly half of the cases develop cervical lymph node involvement; 10,13,14 and the lungs are the most frequent site for distant metastasis. 12 An extremely rare case of metastatic laryngeal mucoepidermoid carcinoma in the temporal bone has also been reported. 15

Histopathology

Microscopically, these tumors, similar to mucoepidermoid carcinomas in other sites, are composed of varying proportions of mucous, epidermoid, and intermediate-type cells. ¹⁶ Thay are classified as low, intermediate, and high grade (Figs. 2–4). In general, low-grade tumors are predominantly cystic with few mitotic figures and no cellular anaplasia. Intermediate-grade tumors are usually more solid and have cellular

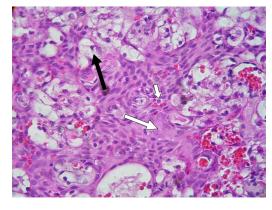

Figure 2. Low-grade mucoepidermoid carcinoma with cystic spaces and mucous tumor cells. Short and long white arrows indicate intermediate and epidermoid cells, respectively. Black arrow shows mucus cells.

able 2. Clinical features of MEC, SCC and ASC in the larynx.



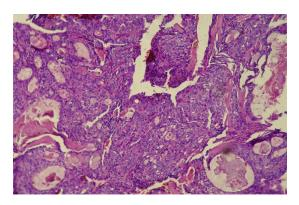

Figure 3. Intermediate-grade mucoepidermoid carcinoma with few mucus cells and prominent population of intermediate and epidermoid cells.

anaplasia; high-grade tumors typically have solid growth, anaplasia, and a high mitotic rate.¹⁷

Diagnosis

There are pitfalls not only in early detection but also in true histopathologic diagnosis of these lesions. Tumors often spread submucosally with an intact surface. As a result, primary lesions are not detected by larvngoscopy and most patients are diagnosed in the advanced stages. Therefore, progressive hoarseness and dyspnea, which indicate glottic involvement, as well as stridor and airway obstruction, which imply subglottic lesions, should be taken into consideration. 18 When a laryngeal tumor is detected, its true histological diagnosis is essential. SCC and MEC have similar histopathologic features and presence of intermediate and mucus cells are the only key for differentiation. 19 Since they have different prognosis and treatment modalities, this differentiation is important. Low-grade MECs have better prognosis in adults than SCCs²⁰ whereas high-grade tumors are associated with a lower survival rate, even lower than the survival rates of SCC.¹⁹

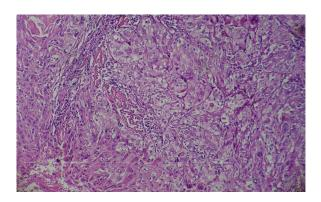

Figure 4. High-grade mucoepidermoid carcinoma with poorly differentiated, irregular nests of tumor cells and very focal mucinous differentiation.

Moreover, many early SCCs of larynx are best treated by irradiation whereas MECs are successfully treated by surgical excision.²¹ Despite of all these differences, these tumors are vastly misdiagnosed with each other histologically. 19 Some cases have been reported in the literature that were initially diagnosed as SCC but the presence of glandular structures in metastatic lymph nodes and positive mucicarmine stain changed the final diagnosis to MEC. For that reason, some authors recommend to apply mucicarmine stain to all mistakable cases except for obvious squamous cell carcinomas arising from the surface mucosa.²² As well, some recent studies have focused on distinctive immunohistochemical expression of MUC-type mucin family in salivary gland tumors and head and neck SCCs.23 Distinguishing high-grade MEC and SCC by different expressions of Cytokeratins (CKs), especially CK14, has also been suggested.24

On the other hand, presentation of tumor in metastatic lymph nodes could be helpful in establishing a true diagnosis in high grade tumors. Therefore, careful exploration of metastatic lymph nodes for cystic features and mucus cells in any laryngeal tumor with diagnosis of SCC is recommended.

Distinguishing ASC from MEC is more difficult. A significant number of tumors originally diagnosed as high-grade MEC are ASC, which has more aggressive behavior and shorter overall survival.²⁵ Chenevert et al stated that 22 of 100 alleged MECs in their research study were ASC.²⁶ Both neoplasms could be of ductal or surface mucosa origin and share some similar cell types. Mucoepidermoid carcinoma does not usually exhibit anaplastic nuclear features and is not associated with carcinoma in situ of the overlying mucosa. ASC, in contrast to mucoepidermoid carcinoma has tendency to demonstrate intercellular bridges, keratin pearl formation and distinct areas of adenocarcinoma.²⁷ The main histological and clinical features of MEC, ASC and SCC are presented in Tables 1 and 2.

Prognosis

The prognosis is somehow dependent on the histological features; high-grade tumors have a higher risk of death than low-grade tumors. Pires et al reviewed the literature and reported that overall 5-year survival rates ranged from 0% to 43% for patients with high-grade mucoepidermoid carcinomas, 62% to 92% for patients with interme-



diate-grade tumors, and 92% to 100% for patients with low-grade tumors.²⁹ It has been stated that in patients with tracheobronchial MEC, the proportion of squamoid cells in tumor histology may be an indicator of tumor malignancy and lymph node metastases.30 The prognosis is not, however, fully dependent on the pathological features. Low to intermediate grade tumors may behave poorly³¹; even, patients with low-grade MECs have occasionally developed distant metastases at early stages.^{2,32} The ability to achieve complete surgical resection is one of important prognostic factors and patients who do not achieve complete surgical resection will have a poor prognosis.¹² Clinical studies of patients with head and neck mucoepidermoid carcinomas have also revealed that patients over 56 years of age are significantly associated with decreased survival rate.² As a result, considerable note must be taken of the clinical course and both histological classification and clinical behavior, are essential elements to make appropriate therapeutic decisions.^{2,14}

Management

As the main method for therapy, most agree on wide excision; however, radiotherapy or conservative surgery has been used for low grade tumors.³³ The extent of excision is comparable to that of squamous cell carcinoma and extensive tumors require total laryngectomy.¹⁹ The necessity of radical neck dissection is controversial and is usually performed when lymphadenopathy is present;³⁴ however, it is highly recommended to do elective dissection for all high-grade tumors.

Radical surgery followed by radiotherapy has improved local control in salivary gland malignancies.³⁵ In addition, postoperative irradiation for MEC patients with positive surgical margin has been reported to be effective.³⁶ Since high grade MECs have a high incidence of local recurrence (up to 50 percent), postoperative radiotherapy is recommended in these cases.

Nevertheless, recent studies support the elective neck dissection and postoperative radiotherapy not only for high-grade tumors but also for low-grade histologies with positive margins or extracapsular spread.³⁷

Conclusion

Mucoepidermoid carcinoma is a rare entity in the larynx and is frequently misdiagnosed with other laryngeal malignancies especially squamous cell carcinoma and adenosquamous carcinoma. Therefore, recognizing the distinct clinical and histological features of this tumor is essential. Progressive hoarseness and dyspnea without any identifiable lesion in laryngoscopy may implicate a submucosal mass like mucoepidermoid carcinoma. Histological classification and clinical behavior, are both essential elements to make appropriate therapeutic decisions in these tumors. In the case of high-grade histologies, recurrence must be considered and combination of radical surgery, radical neck dissection and postoperative radiotherapy is recommended.

Disclosures

Author(s) have provided signed confirmations to the publisher of their compliance with all applicable legal and ethical obligations in respect to declaration of conflicts of interest, funding, authorship and contributorship, and compliance with ethical requirements in respect to treatment of human and animal test subjects. If this article contains identifiable human subject(s) author(s) were required to supply signed patient consent prior to publication. Author(s) have confirmed that the published article is unique and not under consideration nor published by any other publication and that they have consent to reproduce any copyrighted material. The peer reviewers declared no conflicts of interest.

References

- Mahlstedt K, Ussmuller J, Donath K. Malignant sialogenic tumors of the larynx. J Laryngol Otol. 2002;116:119–22.
- Ozawa H, Tomita T, Sakamoto K, et al. Mucoepidermoid Carcinoma of the Head and Neck: Clinical Analysis of 43 Patients. *Jpn J Clin Oncol*. 2008;38(6):414–18.
- Arcidiacono D, Loineo DG. Tumori muco epidermoidali salivari. Clin Otorhinolaryngol. 1963;15:95–108.
- 4. Shonai T, Hareyama M, Sakata K, et al. Mucoepidermoid Carcinoma of the Larynx: a Case which Responded Completely to Radiotherapy and a Review of the Literature. *Jpn J clin Oncol*. 1998;28(5):339–42.
- Slootweg PJ, Richardson M. Squamous cell carcinoma of the upper aerodigestive system. In: Gnepp DR, editor. *Diagnostic surgical pathology of the head and neck*. Philadelphia: Saunders Elsevier; 2009:61–4.
- Arslan M, Eroğlu S, Akin I, Akçayöz N, Saka C. Mucoepidermoid carcinoma of the larynx: a case report. Kulak Burun Bogaz Ihtis Derg. 2004;12(1–2): 48–50.
- Zvrko E, Golubovic M. Laryngeal adenoid cystic carcinoma. Acta Otorhinolaryngol Ital. 2009;29(5):279–82.
- Monin DL, Sparano A, Litzky LA, Weinstein GS. Low-grade mucoepidermoid carcinoma of the subglottis treated with organ-preservation surgery. *Ear Nose Throat J.* 2006;85(5):332–6.
- 9. Mitchell DB, Humphreys S, Kearns DB. Mucoepidermoid carcinoma of the larynx in a child. *Int J Pediatr Otorhinolaryngol*. 1988;15:211–5.
- Tanaka H, Kohno A, Kawabata K, Sato Y. Mucoepidermoid carcinoma of an adolescent epiglottis. *Jpn J Radiol*. 2010;28(9):692–4.



- Nance MA, Seethala RR, Wang Y, et al. Treatment and survival outcomes based on histologic grading in patients with head and neck mucoepidermoid. *Cancer*. 2008;113:2082–9.
- Chin CH, Huang CC, Lin MC, Chao TY, Liu SF. Prognostic factors of tracheobronchial mucoepidermoid carcinoma—15 years experience. *Respirology*. 2008;13:275–80.
- Ghosh-Laskar S, Murthy V, Wadasadawala T, et al. Mucoepidermoid carcinoma of the parotid gland: factors affecting outcome. *Head Neck*. 2011;33(4):497–503.
- Wang MC, Liu CY, Li WY, Chang SY, Chu PY. Salivary Gland Carcinoma of the Larynx. J Chin Med Assoc. 2006;69(7):322–5.
- Nomiya S, Nomiya R, Paparella MM. Temporal Bone Histopathology Case of the Month Laryngeal Carcinoma of the Temporal Bone. *Otology & Neurotology*. 2008;29(8):1207–8.
- Regezi JA, Sciubba J, Jordan RCK. Oral Pathology. Clinical—Pathologic Correlations. Philadelphia: W.B. Saunders Elsevier, 2008.
- Neville B, Damm D, Allen C, Bouquot J. Oral and Maxillofacial Pathology.
 ed. Saunders; 2008.
- Damiani JM, Damiani KK, Hauck K, Hyams VJ. Mucoepidermoid adenosquamous carcinoma of the larynx and hypopharynx: a report of 21 cases and a review of the literature. Otolaryngol Head Neck Surg. 1981;89:235–43.
- Calis AB, Coskun BU, Seven H, Sayin I, Basak T. Laryngeal mucoepidermoid carcinoma: Report of two cases. Auris Nasus Larynx. 2006;33:211–4.
- Madani Kermani SZ. Mucoepidermoid carcinoma of the larynx: report of a rare laryngeal tumor. Acta Medica Irani. 2004;42:149–50.
- Gale N, Cardesa A, Zidar N, Larynx and Hypopharynx. In: Cardesa A, Slootweg PJ, editors. *Pathology of the Head and Neck*. Springer, Berlin; 2006:222–3.
- Taxy JB. Squamous carcinoma in a major salivary gland: a review of the diagnostic considerations. Arch Pathol Lab Med. 2001;125(6):740–5.
- Mahomed F. Recent advances in mucin immunohistochemistry in salivary gland tumors and head and neck squamous cell carcinoma. *Oral Oncol*. 2011;47(9):797–803.
- Sobral AP, Loducca SV, Kowalski LP, et al. Immunohistochemical distinction of high-grade mucoepidermoid carcinoma and epidermoid carcinoma of the parotid region. *Oral Oncol.* 2002;38(5):437–40.
- Eveson JW. Pathology and genetics of head and neck tumors. World health organization classification of tumors. Barnes L, Eveson JW, Reichart P, Sidransky D, editors. IARC Press, Lyon; 2005:134.
- Chenevert J, Barnes LE, Chiosea SI. Mucoepidermoid carcinoma: a five-decade journey. Virchows Arch. 2011;458(2):133–40.
- Martinez-Madrigal F, Baden E, Casiraghi O, Micheau C. Oral and pharyngeal adenosquamous carcinoma, a report of four cases with immunohislochemical studies. Eur Arch Otorhinolaryngol. 1991;248:255–8.

- 28. Kokemueller H, Brueggemann N, Swennen G, Eckardt A. Mucoepidermoid carcinoma of the salivary glands—clinical review of 42 cases. *Oral Oncol.* 2005;41:3–10.
- Pires FR, do Almeida OP, de Araujo VC, Kowalski LR. Prognostic factors in head and neck mucoepidermoid carcinoma. *Arch Otolaryngol Head Neck Surg.* 2004;130:174–80.
- Luna-Ortiz K, Cano-Valdez AM, Chacón AP, Gómez AH. Horizontal partial laryngectomy in mucoepidermoid carcinoma of the larynx after failure of laser surgery followed by radiotherapy: a case report. *Cases Journal*. 2009; 2:8421.
- Chiosea SI, Barnes EL, Lai SY, et al. Mucoepidermoid carcinoma of upper aerodigestive tract: clinicopathologic study of 78 cases with immunohistochemical analysis of dicer expression. *Virchows Arch.* 2008;452(6): 629–35.
- Kolokythas A, Connor S, Kimgsoo D, Fernandes RP, Ord RA. Low-grade mucoepidermoid carcinoma of the intraoral minor salivary glands with cervical metastasis: report of 2 cases and review of the literature. *J Oral Maxillofac Surg*. 2010;68(6):1396–9.
- 33. Prgomet D, Bilic M, Bumber Z, Manojlovic S. Mucoepidermoid carcinoma of the larynx: report of three cases. *J Laryngol Otol*. 2003;117(12):998–1000.
- 34. Cumberworth VL, Narula A, MacLennan KA, Bradley PJ. Mucoepidermoid carcinoma of the larynx. *J Laryngol Otol*. 1989;103:420–3.
- Mendenhall WM, Morris CG, Amdur RJ, Werning JW, Villaret DB. Radiotherapy alone or combined with surgery for salivary gland carcinoma. *Cancer*. 2005;103:2544–50.
- 36. Rapidis AD, Givalos N, Gakiopoulou H, et al. Mucoepidermoid carcinoma of the salivary glands. Review of the literature and clinicopathological analysis of 18 patients. *Oral Oncol.* 2007;43:130–6.
- Walvekar RR, Andrade Filho PA, Seethala RR, et al. Clinicopathologic features as stronger prognostic factors than histology or grade in risk stratification of primary parotid malignancies. *Head Neck.* 2011;33(2):225–31.

Publish with Libertas Academica and every scientist working in your field can read your article

"I would like to say that this is the most author-friendly editing process I have experienced in over 150 publications. Thank you most sincerely."

"The communication between your staff and me has been terrific. Whenever progress is made with the manuscript, I receive notice. Quite honestly, I've never had such complete communication with a journal."

"LA is different, and hopefully represents a kind of scientific publication machinery that removes the hurdles from free flow of scientific thought."

Your paper will be:

- Available to your entire community free of charge
- Fairly and quickly peer reviewed
- Yours! You retain copyright

http://www.la-press.com