THE PLACENTA, TROPICAL DISEASES, AND PREGNANCIES (D SCHWARTZ, SECTION EDITOR)

Placental Malaria

Arthurine K. Zakama¹ · Nida Ozarslan² · Stephanie L. Gaw¹

Accepted: 10 September 2020 / Published online: 16 September 2020 C Springer Nature Switzerland AG 2020

Abstract



Purpose of Review Placental malaria is the primary mechanism through which malaria in pregnancy causes adverse perinatal outcomes. This review summarizes recent work on the significance, pathogenesis, diagnosis, and prevention of placental malaria. **Recent Findings** Placental malaria, characterized by the accumulation of *Plasmodium*-infected red blood cells in the placental intervillous space, leads to adverse perinatal outcomes such as stillbirth, low birth weight, preterm birth, and small-forgestational-age neonates. Placental inflammatory responses may be primary drivers of these complications. Associated factors contributing to adverse outcomes include maternal gravidity, timing of perinatal infection, and parasite burden.

Summary Placental malaria is an important cause of adverse birth outcomes in endemic regions. The main strategy to combat this is intermittent preventative treatment in pregnancy; however, increasing drug resistance threatens the efficacy of this approach. There are studies dissecting the inflammatory response to placental malaria, alternative preventative treatments, and in developing a vaccine for placental malaria.

Keywords Placental malaria · Malaria in pregnancy · Pathogenesis of placental malaria · Prevention of placental malaria · Obstetrical outcomes of placental malaria · Plasmodium infection

Introduction

Malaria in pregnancy is an important global health issue. The World Health Organization (WHO) reports that 11 million pregnancies in sub-Saharan Africa were at risk of malaria in 2018 alone [1]. During pregnancy, the burden of adverse obstetrical and neonatal outcomes occurs as a result of placental malaria, when the parasite-infected red blood cells sequester in the intervillous spaces of the placenta. In endemic regions, placental malaria may be present in up to 63% of pregnant women, irrespective of malaria infection symptomatology [2–4].

Arthurine K. Zakama and Nida Ozarslan contributed equally to this work.

This article is part of the Topical Collection on *The Placenta*, *Tropical Diseases*, and *Pregnancies*

Stephanie L. Gaw stephanie.gaw@ucsf.edu

The global burden of malaria infection is primarily in lowand middle-income countries. The World Health Organization (WHO) reported in 2018 there were 228 million cases; 93% of cases occurred in Africa, followed by Southeast Asia (3.4%) and the Eastern Mediterranean Region (2.1%) [5]. Of note, sub-Saharan Africa and India carried 85% of all cases [5]. While cases in 2018 were lower than 2010 (251 million cases), the incidence rate has been relatively stable since 2014 at 57 cases per 1000 population at risk, demonstrating a slowing of the rate of change in addressing malaria infection [5](Fig. 1). Additionally, as the overall number of endemic regions decreases [5], studies are finding that malarial immunity in previously endemic regions are dropping, leading to more adverse pregnancy outcomes in women who become infected [6•, 7].

Here, we review the recent literature on the pathogenesis, diagnosis, and outcomes from placental malaria, with a focus on human studies. We also discuss current concepts in treatment and strategies for prevention.

Pathogenesis

Malaria infection occurs due to the protozoan parasite *Plasmodium* which has five species that infect humans:

¹ Division of Maternal-Fetal Medicine, Department of Obstetrics, Gynecology, and Reproductive Sciences, University of California, San Francisco, 513 Parnassus Ave, Box 0556, San Francisco, CA 94143, USA

² Marmara University School of Medicine, Istanbul, Turkey

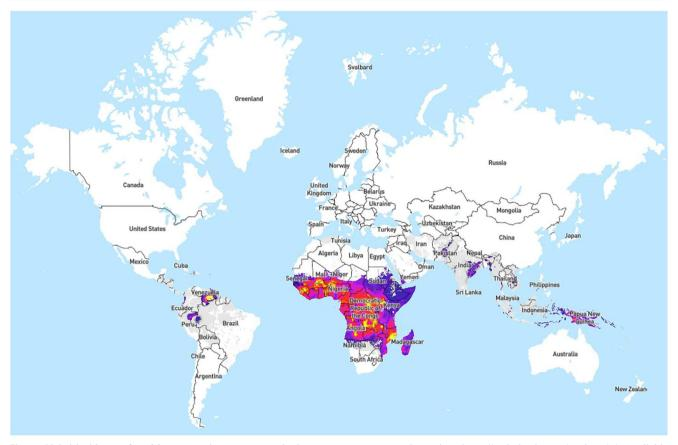

Fig. 1 Global incidence of *P. falciparum*. Time-aware mosaic data set showing predicted all-age incidence rate (clinical cases per 1000 population per annum) of *Plasmodium falciparum* malaria for each year. Colors: one linear scale between rates of zero and 10 cases per 1000 (gray shades) and a second linear scale between 10 and 1000 (colors from purple to yellow). Malaria Atlas Project: WHO Collaborating Centre. *Explorer Map - Plasmodium falciparum Incidence*. No changes made to the map. Legend represented as is from

P. falciparum, *P. malariae*, *P. ovale*, *P. vivax*, and *P. knowlesi* [1]. Of these, *P. falciparum* and *P. vivax* are the most prevalent [1, 5]. *P. falciparum* causes the highest rates of complications and mortality while *P. vivax* causes a less fatal but relapsing infection [1, 8–10].

Humans acquire the *Plasmodium* parasite via the bite of an infected *Anopheles* mosquito [11]. After the pre-erythrocytic liver stage, plasmodium parasites invade red blood cells (RBCs) and start to circulate in the bloodstream [12]. Differing from the other species, *P. falciparum* parasites express the *P. falciparum* erythrocyte membrane protein 1 (PfEMP1) receptor on infected RBC membranes [11]. During pregnancy, infected RBCs express a variant PfEMP1 receptor called VAR2CSA receptor that has an active Duffy-binding-like γ domain, which enables adherence and sequestration of infected RBCs in the intervillous spaces of the placenta [13, 14].

Placental malaria is thought to occur via *Plasmodium* avoidance of spleen clearance through expression of the

map. Image located at: https://malariaatlas.org/explorer/#/. Available through open access via the Creative Commons Attribution 3.0 Unported License accessible through: creativecommons.org/licenses/by/ 3.0/. Disclaimer: Authors of this paper were not involved in the making of this map. This image was made through the Malaria Atlas Project. See open access attribution information above for details on accessing the map

VAR2CSA protein that binds to the chondroitin sulfate A (CSA) in the placental intervillous space [15, 16•]. Placental malaria is characterized by the accumulation of these infected RBCs in the intervillous space and subsequent infiltration of maternal monocytes/macrophages [17]. Prominent inflammatory infiltration by monocytes/macrophages causing massive chronic intervillositis is related to severe placental malaria [18]. Inflammatory response to placental malaria inhibits mTOR signaling which is key [19]. Intervillositis due to placental malaria was found to be associated with increased autophagosome formation but decreased autophagosome/ lysosome fusion leading to autophagosome accumulation in syncytiotrophoblasts blocking placental amino acid uptake [20•]. In mothers with placental malaria, autophagy-related genes were downregulated leading to autophagy dysregulation and thereby impairment of transplacental amino acid transport [21]. Also, blockage of mTOR signaling due to placental malaria leads to decreased placental amino acid uptake [20•]. Recently, it was found that placental malaria stimulates

placental expression of inflammasomes which are linked to placental secretion and maturation of IL-1ß, a proinflammatory cytokine that causes diminished nutrient transporter expression [19]. Thus, during placental malaria, the usually anti-inflammatory placental environment evolves into a pro-inflammatory state. Gravidity is an important factor that alters fetal and maternal responses during placental malaria [22]. In primigravid women, proportion of anti-inflammatory maternal vs fetal macrophages showed opposite trends in the setting of placental malaria [23]. On the other hand, compared with primigravid women, multigravid women had higher levels of IL-27 and IL-28A that induce secretion of protective cytokines against malaria [24]. The influence of timing of infection changes according to gravidity, as primigravidas with early asymptomatic infection and contrarily multigravidas experiencing parasitemia later in pregnancy have higher rates of placental malaria [25]. Other than these, a study in Sudan proposed the carriage of female fetus as a novel risk factor for placental malaria [26].

Increased levels of pro-inflammatory cytokines, oxidative stress [27], and apoptosis lead to pathological changes in the placenta and poor pregnancy outcomes [28]. It has been shown that histopathological changes and placental malaria enhance the risk of preeclampsia in pregnant women, especially in primigravidas [29]. Histopathological changes during placental malaria include presence of hemozoin, perivillous fibrin deposition [30, 31], syncytial knot formation [32], and decrease in villous surface area (Fig. 2). These pathologic alterations in the placenta may limit exchange of nutrients between mother and fetus, increasing risk for fetal growth restriction and low birth weight babies [16•, 33]. Placental malaria decreases the abundance of megalin and DAB2 in syncytiotrophoblasts, which may be associated with low birth weight [34]. In Papua, increased placental mitochondrial DNA copy number demonstrated a relationship with reduced birth weight [35]. Malaria infection during early pregnancy leads to alterations in the vascular structure of the placenta, such as decrease of transport villi volume and increase of diffusion distance and diffusion vessel surface, which influence birth weight and gestational length [36]. Even so, Plasmodium infection mid-pregnancy has been linked increased risk of preterm birth, possibly due to the changes in angiogenic, metabolic, and inflammatory states [37].

Risk Factors

In endemic regions, infection is more common in younger women and in primigravidas or secundigravidas compared with women who have been pregnant more than twice [1, 4, 38–40] with primigravidas having nearly three times the risk of placental malaria as multigravidas [41]. This is thought to occur because VAR2CSA is functionally and antigenically distinct from all other PfEMP1 types, so that a woman is unlikely to have acquired protective immunity to prior to the first pregnancy [42]. A significant mediator of reduced risk in later pregnancies is through the development of antibodies against VAR2CSA [43, 44]. However, in regions with low transmission rates, all pregnancies are at increased risk of for placental malaria given the lower immunity within the population [7].

Maternal HIV infection increases susceptibility to and severity of placental malaria by impairing antibody development to variant surface antigens expressed by malariainfected erythrocytes, dysregulating cytokine production, and reducing protective interferon-gamma (IFN-g) responses [45]. A systematic review found that malaria incidence is decreased in the setting of antiretroviral treatments, particularly protease inhibitors [4]. However, a recent randomized controlled trial tested this hypothesis in HIV-positive pregnant woman and found no decrease in placental malaria with the protease inhibitors [46]. Therefore, antiretrovirals may not play a protective role in placental malaria infection.

Additional risk factors for placental malaria include low maternal socioeconomic status and antenatal stress and mental health disorders. Low socioeconomic status is associated with poor-quality housing, making it easier for mosquitos to enter, inability to afford protective insecticide-treated bed nets, and lack of access to antimalarials and malaria preventative tools [4, 5]. Even after controlling for malaria prevention medications, poverty has been shown to have an independent association with malaria infection [41]. Additionally, women in lowand middle-income countries where poverty is rampant also have higher rates of antenatal depression [47]. Antenatal depression is significantly associated with bed net non-use during pregnancy [48]. The impact of antenatal stress and mental health and how that interacts with the social and economic stressors women in low- and middle-income countries endure are critical factors to addressing malaria in pregnancy as a whole and placental malaria specifically.

Obstetrical Outcomes

Placental malaria is thought to be the mechanism through which malaria exerts its poor obstetrical outcomes. These negative effects occur through the disruption of the maternal-fetal nutrient exchange and the inflammatory response in the placenta as detailed above. Recent studies of pregnant women with and without placental malaria demonstrated that placental malaria had a significant association with low birth weight (< 2500 g) (relative risk (RR) 3.45, 95% CI 1.44–8.23, p = 0.005; adjusted relative risk (aRR) 3.42, p = 0.02), preterm birth (RR 7.52, 95% confidence interval (CI) 1.72–32.8, p = 0.007), small for gestational age (RR 2.30, 95% CI 1.10–4.80, p = 0.03; aRR 4.24, p < 0.001), stillbirth (odds ratio (OR) 1.95, 95% CI 1.48–2.57), and higher rates maternal anemia (aOR 2.22, 95% CI 1.02–4.84; p = 0.045) [16•, 49•, 50•, 51•], confirming that the

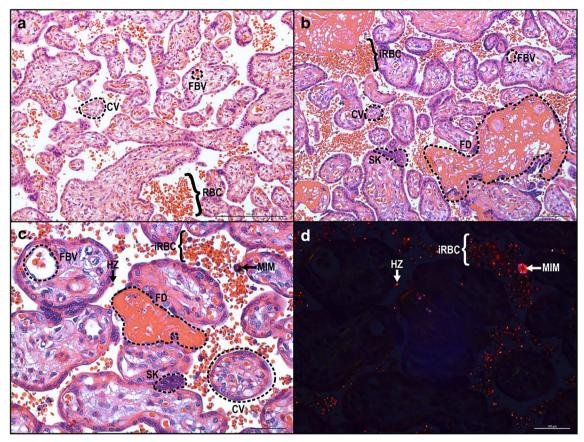

Fig. 2 Histological cross section of chorionic villi. (a) Chorionic villi (CV) have a continuous layer of syncytiotrophoblasts separating fetal and maternal cells. Fetal blood vessels (FBV) are located within the CV whereas maternal red blood cells (RBC) are circulating in the intervillous space (IVS). (b) During placental malaria, infected red blood cells (iRBC)

pathological process occurring in the placenta is the likely source of these adverse obstetrical outcomes (Table 1). Longitudinal studies of malaria during pregnancy suggest that the total number of infections over pregnancy, and the parasitemia burden (measured by quantitative PCR), have the

 Table 1
 Obstetrical outcomes

 associated with placental malaria

accumulate within the IVS and lead to fibrin deposition (FD) and syncytial knot (SK) formation. Normal light (c) and polarized light (d) microscopy of malaria-infected placenta demonstrating hemozoin (HZ), dark-brown pigment in normal light and red in polarized light, accumulation within iRBC, and maternal intervillous monocyte (MIM)

greatest association with placental malaria [25, 52]. The impact on timing of infections during pregnancy on the development of placental malaria is dependent on maternal gravidity, with earlier infections having a greater impact in primigravidas compared with later infections in multigravidas [25].

Outcome Preterm birth	Relative risk (RR) (95% CI; p value) RR 7.52 (1.72–32.8, p = 0.007)		
Maternal anemia Stillbirth	*aOR 2.22, 95% CI 1.02–4.84; <i>p</i> = 0.045 *OR 1.95, 95% CI 1.48–2.57		

Data from Kapisi [16•], Lufele [42], Ategeka [43], and Moore [51]. Low birth weight represents neonates weight less than 2500 g

CI confidence interval

[#]Adjusted relative risk (aRR)

* Maternal anemia presented as adjusted odds ratio (aOR)

⁺ Stillbirth presents as odds ratio.

The low birth weight associated with placental malaria is a significant global public health concern. Neonates and infants with low birth weight have increased risk of death in the first year of life [53] with 200,000 infant deaths a year as a result of maternal malaria [54]. Additionally, these infants are at increased risk for poor developmental outcomes through childhood and beyond [55]. This is of major concern as low birth weight is a placental malaria outcome that remains persistent in areas with low malaria transmission rates and is predicted to increase as malaria endemicity decreases globally [7, 55].

The higher rates of maternal anemia with placental malaria tend to be more severe, with hemoglobin < 7 [40]. Severe anemia during pregnancy not only increases the risk of low birth weight infants but also increases the risk of death from postpartum hemorrhage, a common obstetrical complication independent of malaria [1, 39, 40]. This again highlights the important and devastating impact of placental malaria on pregnant women.

Over 200,000 stillbirths in sub-Saharan Africa are attributed to malarial infection, making malaria one of the most preventable infectious causes of stillbirth worldwide [3, 51, 56]. Acute or chronic placental malaria infection is associated with a 2-fold increase in stillbirth risk [3] and is thought to be the link between malarial infection and stillbirth. This association between malarial infection and stillbirth was two times higher in low-to-intermediate endemicity areas than in areas of high endemicity [51•], further highlighting the complex relationship between decreasing malaria transmission rates and pregnancy outcomes.

Malaria in infancy and congenital malaria as a result of placental malaria has been actively evaluated. One study demonstrated that children born to mothers with placental malaria had a significantly higher odds of clinical malaria (OR, 4.1; 95% CI, 1.3–13.1) in the first year of life [54]. Another study found that clinical malaria episodes occurred earlier in children born to women with placental malaria than women with no placental malaria [57]. Congenital malaria, while rare, has been associated with placental malaria. A recent study demonstrated significant increased odds of this outcome in neonates born to women with placental malaria [58]. Yet, a systematic review of 14 studies found that there was insufficient evidence to confirm or exclude the causal association between malaria in pregnancy and malaria in infancy. Additionally, there is not clear evidence of vertical transmission [40, 59] and the outcome of congenital malaria is rare, making it a challenge to study.

Diagnosis and Management

Diagnosis of Placental Malaria

Placental malaria is difficult to diagnose during pregnancy. Peripheral blood smear, the classic diagnostic tool during clinical practice, is usually negative because parasitized RBCs sequester in the placenta. However, even submicroscopic peripheral infection or parasitemia before 3rd trimester is still a risk factor for developing placental malaria [60]. Rapid diagnostic tests (RDTs) are successfully used to diagnose non-pregnant individuals with malaria; however, this technique is less efficient for the diagnosis of placental malaria. A newer version of RDT called highly sensitive rapid diagnostic test (HS-RDT) had higher sensitivity compared with light microscopy and conventional RDTs in placental blood samples when nested PCR was used as reference test [61]. Even though PCR is a more reliable technique for placental malaria diagnosis, it is inconvenient to use in primary care facilities and largely unavailable in low resource settings. Loop-mediated isothermal amplification (LAMP) is an alternative nucleic acid amplification technique that can be used outside a reference laboratory for molecular detection of placental malaria by analyzing placental blood that is quick, easy, and as accurate as nested PCR [62]. Nonetheless, the gold standard for placental malaria diagnosis is via placental histology, although it cannot be applied during ongoing pregnancies. The pathological classification system has been first described by Bulmer et al. in 1993 [63], then further modified by Rogerson et al. [15] and named as Rogerson Criteria. They categorized the placentas into four groups: (1) active infection, (2) active-chronic infection, (3) past-chronic infection, (4) not infected (Table 2). Active infection is characterized by the presence of parasitized RBCs in the intervillous space, malaria pigment in RBCs, and monocytes in the intervillous space but no pigment in fibrin. If a pigment accumulation in fibrin/ fibrin-containing cells/syncytiotrophoblasts/stroma accompanies the previous findings, then it is called active-chronic phase. Past-chronic infection is identified as malaria pigment confined to fibrin or cells within fibrin in the absence of parasites. Another novel histological grading scheme for placental malaria was proposed by Muehlenbachs et al. [64]. They separately quantified degree of inflammation and pigment deposition and calculated a score for each feature. Inflammation score is (I) for minimal inflammation, (II) for present inflammation, and (III) for massive intervillositis. Pigment deposition score is assessed by calculating the percentage of highpower fields that are positive for pigment in fibrin in intervillous spaces, excluding erythrocytes and monocytes. Pigment deposition score is (I) for $\leq 10\%$, (II) for 10-40%, and (III) for >40% pigment deposition per high-power field. Despite these instructions, there are some challenges for histologic diagnosis. Due to improper fixation of placental tissue, unbuffered formalin pigment can accumulate and resemble malaria pigment, making it difficult to distinguish them from each other for a correct diagnosis [65], and fixation with buffered formalin preparation is important for accurate diagnosis by histopathology. Placental impression smear has been proposed as an easier and cheaper method compared with

Table 2 Rogerson criteria for histopathologic diagnosis of placental malaria

Active infection	Active-chronic infection	Past-chronic infection	Not infected
Presence of parasitized RBCs in the intervillous space with malaria pigment in RBCs and monocytes in the intervillous space; no pigment in fibrin	Pigment accumulation in fibrin, fibrin-containing cells, syncytiotrophoblasts, stroma accompanies the previous findings	Malaria pigment confined to fibrin or cells within fibrin in the absence of parasites	placental RBCs

Data from Rogerson [15]

placental histology, and may be useful in settings where histopathology cannot be performed [66]. However, histopathology is likely to remain the gold standard for the most sensitive diagnosis of clinically relevant placental malaria [49•].

Treatment

Because placental malaria can only be diagnosed postpartum by assessing the placenta, treatment is primarily preventative. There are two main approaches to prevention in areas with active transmission: intermittent preventive treatment in pregnancy (IPTp) and intermittent screening and treatment in pregnancy (ISTp). These two approaches are active areas of research given the ongoing changes in malaria endemicity and *Plasmodium* drug resistance.

In endemic regions, the WHO recommends IPTp with sulfadoxine-pyrimethamine (SP) [5]. However, in sub-Saharan Africa, where the bulk of malarial infections occur, P. falciparum has developed sequential mutations in the dihydrofolate reductase (dhfr) and dihydropteroate synthase (dhps) genes, which confer resistance to pyrimethamine and sulfadoxine, respectively [55]. The efficacy of SP is lower in areas with high frequency of the quintuple mutant (triple dhfr mutation and double mutation at dhps) [55]. In regions where >90% of parasites have the quintuple mutant, up to 40% of asymptomatic parasitemic women who receive SP for IPTp are parasitemic again by day 42, reflecting the failure of SP to clear existing P. falciparum infections and prevent new infection [67]. Additionally, the efficacy of SP is completely lost in the event of sextuple mutant (when an additional mutation in dhps is present) [55].

To combat the developing resistance, the WHO made recommendations for three or more doses of SP during pregnancy starting in the second trimester [5]. However, this method may not be effective in regions where resistance is rising, such as East Africa. Recently in Uganda, a randomized controlled trial compared SP with dihydroartemisinin–piperaquine (an artemisinin-based treatment [DP]) given for three doses or every 4 weeks. They found that the prevalence of moderateto-high-grade pigment deposition was significantly higher in the SP group than the monthly DP group (55.6% vs. 20.6%, p = 0.003), and that the risk of any adverse birth outcome (low birth weight, preterm delivery, stillbirth, and spontaneous abortions) was significantly lower in the monthly DP (9.2%) than in the three-dose DP group (21.3%, p = 0.02) [68••]. A Kenyan trial demonstrated similar findings with IPTp with DP having significantly lower prevalence of malaria infection during pregnancy and at delivery when compared with those receiving IPTp with SP [69]. A population pharmacokinetics/ pharmacodynamics model of the Ugandan trial found that the optimal dosing DP is 3 days of administration as a loading dose followed by either single daily or weekly dosage [70]. They found that lower amounts of medication were required with more frequent dosing, leading to less adverse side effects and increased time above target concentrations of DP leading to less placental malaria [70].

The efficacy and safety of DP has also been seen in West Africa. A trial that compared four artemisinin-based treatments (artemether–lumefantrine, amodiaquine–artesunate, mefloquine–artesunate, and dihydroartemisinin–piperaquine) in pregnant women in Burkina Faso, Ghana, Malawi, and Zambia with malaria infection had similar findings. They found that DP had the best efficacy, an acceptable safety profile, and the additional benefit of a longer post-treatment prophylactic effect, further supporting its suitability as chemoprophylaxis or chemoprevention agent for Africa and not just East Africa [71••].

ISTp, the intermittent screening for malaria during antenatal visits using a rapid diagnostic test and treating test-positive women with an effective antimalarial drug [72], has been studied as a potential alternative to IPTp both in areas of SP and areas of low transmission where IPTp is not a recommendation. The results have been unfavorable. On study in a low transmission setting found no additional benefit in placental malaria to ISTp in comparison with treating symptomatic patients [72]. Another study in an endemic region demonstrated that ISTp with DP when compared with IPTp with SP had higher levels of placental malaria and adverse obstetrical outcomes [67]. These findings highlight that in endemic regions, IPTp with SP is more effective, even in SP-resistant areas, than ISTp. Additionally, in low transmission regions, preventing placental malaria through ISTp may not be effective and alternative methods need to be evaluated.

Vaccination

P. falciparum-derived VAR2CSA receptor is the main molecule facilitating the binding of infected RBCs to CSA in the intervillous space. Formation of antibodies against VAR2CSA inhibits binding of infected RBCs to CSA, thereby preventing complications related to placental malaria [40]. VAR2CSA is a large and diverse protein that has six Duffybinding-like (DBL) domains and four interdomain (ID) regions making it hard to produce an efficient vaccine. However, a certain region of this protein called as minimum binding domain (MBD) has been identified as the critical region sufficient for the induction of antibody response [73]. Two vaccines called PRIMVAC and PAMVAC have been developed based on the MBDs of 3D7 and FCR3 parasite lines respectively [74]. Antibodies generated by PRIMVAC recognized homologous and two heterologous strains but their ability to inhibit adhesion was not as successful in heterologous strains as it was in the homologous one [75]. Recently, a first-in-human, randomized, double-blind, placebo-controlled, dose escalation trial conducted in both malaria naïve and P. falciparum-exposed non-pregnant women showed that PRIMVAC adjuvanted with either Alhydrogel or glucopyranosyl lipid adjuvant in stable emulsion (GLA-SE) had acceptable safety profiles and induced the production of functional antibodies against its homologous strain, however had limited cross reactivity against heterologous variants only if higher doses applied [76..]. Likewise, PAMVAC resulted in the production of inhibitory antibodies against its homologous strain [77]. Overall, we can say that both of these vaccines mainly function against their homologous parasites. Still, there is insufficient evidence in terms of protection from placental malaria and its adverse outcomes, and the vaccinerelated antibody formation [78..]. Rather than protection, presence of antibodies has been linked to placental and peripheral infection [78••]. Another challenge for successful vaccine development is the presence of global genetic varieties of VAR2CSA, especially in African populations, leading to potential variation in vaccine efficiency [79]. Sequencing of MBD of VAR2CSA can be separated into four or five clades, including FCR3-like variant and 3D7-like variant which is linked to increased risk of low birth weight [79]. Notably, it was also shown that binding inhibition and opsonizing function of antibodies changes according to parasite variant and geographical location besides gravidity [80•].

Further Investigation

Since the exact pathogenesis and maternal and fetal immune response regarding placental malaria are still unclear, there are gaps in terms of prevention, diagnosis, and treatment of placental malaria. As mentioned before, diagnosis of placental malaria is very challenging. Accurate, cost-effective, and easily applicable tools for identification of placental malaria should be developed to decrease the burden of the disease on both mother and fetus. It is important that those tools aim to make the diagnosis before delivery without need of placental specimens, as pathologic changes occur during early pregnancy. For treatment, there needs to be further studies evaluating the optimal regimen for IPTp alternatives in regions with ongoing SP resistance and the development of standardized regimens in low transmission regions where placental malaria is still common. In terms of protection, the exact protective and functional mechanism of naturally acquired antibodies in pregnant women against placental malaria is not fully understood and requires advanced research. Although two preventive vaccines against P. falciparum for placental malaria (PRIMVAC and PAMVAC) are under development, they are not applied routinely yet. Further investigations regarding their safety and efficacy, also considering population dependent variances in protectivity, need to be conducted. Additionally, an interesting new area of research is the recently reviewed fetal in utero immune response against malaria, its effect during childhood, and differences based on sex [22, 30].

Funding SLG is supported by the National Institutes of Health (NIAID K08AI141728).

Compliance with Ethical Standards

Conflict of Interest The authors declare that they have no conflict of interest.

Human and Animal Rights and Informed Consent This article does not contain any studies with human or animal subjects performed by any of the authors.

References

Papers of particular interest, published recently, have been highlighted as:

- Of importance
- •• Of major importance
- Zakama AK, Gaw SL. Malaria in pregnancy: what the obstetric provider in nonendemic areas needs to know. Obstet Gynecol Surv. 2019;74:546–56. https://doi.org/10.1097/OGX. 000000000000704.
- Feleke DG, Adamu A, Gebreweld A, Tesfaye M, Demisiss W, Molla G. Asymptomatic malaria infection among pregnant women attending antenatal care in malaria endemic areas of North-Shoa, Ethiopia: a cross-sectional study. Malar J. 2020;19:1–6. https://doi. org/10.1186/s12936-020-3152-9.
- Ismail MR, Ordi J, Menendez C, Ventura PJ, Aponte JJ, Kahigwa E, et al. Placental pathology in malaria: a histological, immunohistochemical, and quantitative study. Hum Pathol. 2000;31:85–93. https://doi.org/10.1016/S0046-8177(00)80203-8.
- Lawford HLS, Lee AC, Kumar S, Liley HG, Bora S. Establishing a conceptual framework of the impact of placental malaria on infant neurodevelopment. Int J Infect Dis. 2019;84:54–65. https://doi.org/ 10.1016/j.ijid.2019.04.019.

- 6.• Mayor A, Bardají A, Macete E, Nhampossa T, Fonseca AM, González R, et al. Changing trends in *P. falciparum* burden, immunity, and disease in pregnancy. N Engl J Med. 2015. https://doi.org/ 10.1056/NEJMoa1406459 This study showed that as immunity decreases, adverse outcomes from malaria in pregnancy increased.
- Odongo CO, Odida M, Wabinga H, Obua C, Byamugisha J. Burden of placental malaria among pregnant women who use or do not use intermittent preventive treatment at Mulago hospital, Kampala. Malar Res Treat. 2016;2016:1–7. https://doi.org/10. 1155/2016/1839795.
- Mace KE, Arguin PM, Tan KR. Malaria surveillance United States, 2015. MMWR Surveill Summ. 2018;67:1–28. https://doi. org/10.15585/mmwr.ss6707a1.
- World Health Organization. Malaria. Int Travel Heal. 2016:1–23 Available: http://www.who.int/ith/ITH_chapter_7.pdf. Accessed 1 May 2020.
- Cdc CFDC and P. Treatment of malaria (guidelines for clinicians). Treat Malar (Guidelines Clin.). 2013:1–8. https://doi.org/10.1016/ S0140-6736(05)66420-3.
- Phillips MA, Burrows JN, Manyando C, Van Huijsduijnen RH, Van Voorhis WC, Wells TNC. Malaria. Nat Rev Dis Prim. 2017;3. https://doi.org/10.1038/nrdp.2017.50.
- Ashley EA, Pyae Phyo A, Woodrow CJ. Malaria. Lancet. 2018;391:1608–21. https://doi.org/10.1016/S0140-6736(18) 30324-6.
- Wahlgren M, Goel S, Akhouri RR. Variant surface antigens of Plasmodium falciparum and their roles in severe malaria. Nat Rev Microbiol. 2017;15:479–91. https://doi.org/10.1038/nrmicro.2017. 47.
- Clark RL. Genesis of placental sequestration in malaria and possible targets for drugs for placental malaria. Birth Defects Research. 2019;111:569–83. https://doi.org/10.1002/bdr2.1496.
- Rogerson SJ, Hviid L, Taylor DW, Rogerson SJ, Hviid L, Duff PE, et al. Malaria in pregnancy : pathogenesis and immunity. Malaria in pregnancy : pathogenesis and immunity. 2007;3099:105–17. https://doi.org/10.1016/S1473-3099(07)70022-1.
- 16.• Kapisi J, Kakuru A, Jagannathan P, Muhindo MK, Natureeba P, Awori P, et al. Relationships between infection with Plasmodium falciparum during pregnancy, measures of placental malaria, and adverse birth outcomes NCT02163447 NCT. Malar J. 2017;16:1–11. https://doi.org/10.1186/s12936-017-2040-4 This study provided longitudinal data demonstrating that higher malaria burden in pregnancy was associated with placental malaria and that placental malaria was associated with higher risk of adverse birth outcomes.
- McDonald CR, Tran V, Kain KC. Complement activation in placental malaria. Front Microbiol. 2015;6. https://doi.org/10.3389/ fmicb.2015.01460.
- Pehrson C, Salanti A, Theander TG, Nielsen MA. Pre-clinical and clinical development of the first placental malaria vaccine. Expert Review of Vaccines. 2017;16:613–24. https://doi.org/10.1080/ 14760584.2017.1322512.
- Reis AS, Barboza R, Murillo O, Barateiro A, Peixoto EPM, Lima FA, et al. Inflammasome activation and IL-1 signaling during placental malaria induce poor pregnancy outcomes. Sci Adv. 2020;6: eaax6346. https://doi.org/10.1126/sciadv.aax6346.
- 20. Dimasuay KG, Gong L, Rosario F, McBryde E, Spelman T, Glazier J, et al. Impaired placental autophagy in placental malaria. PLoS One. 2017. https://doi.org/10.1371/journal.pone.0187291 Placental malaria is associated with dysregulation of placental autophagy and this is possibly impairing placental amino acid transfer to the fetus. Therefore, this may be the underlying

mechanism of low birth weight due to placental malaria, especially with intervillositis.

- Lima FA, Barateiro A, Dombrowski JG, de Souza RM, de Sousa CD, Murillo O, et al. Plasmodium falciparum infection dysregulates placental autophagy. PLoS One. 2019;14:e0226117. https://doi. org/10.1371/journal.pone.0226117.
- Feeney ME. The immune response to malaria in utero. Immunol Rev. 2020;293:216–29. https://doi.org/10.1111/imr.12806.
- Gaw SL, Hromatka BS, Ngeleza S, Buarpung S, Ozarslan N, Tshefu A, et al. Differential activation of fetal Hofbauer cells in Primigravidas is associated with decreased birth weight in symptomatic placental malaria. Malar Res Treat. 2019;2019:1–10. https://doi.org/10.1155/2019/1378174.
- Djontu JC, Siewe Siewe S, Mpeke Edene YD, Nana BC, Chomga Foko EV, Bigoga JD, et al. Impact of placental Plasmodium falciparum malaria infection on the Cameroonian maternal and neonate's plasma levels of some cytokines known to regulate T cells differentiation and function. Malar J. 2016;15:561. https://doi.org/ 10.1186/s12936-016-1611-0.
- Tran EE, Cheeks ML, Kakuru A, Muhindo MK, Natureeba P, Nakalembe M, et al. The impact of gravidity, symptomatology and timing of infection on placental malaria. Malar J. 2020;19: 227. https://doi.org/10.1186/s12936-020-03297-3.
- Adam I, Salih MM, Mohmmed AA, Rayis DA, Elbashir MI. Pregnant women carrying female fetuses are at higher risk of placental malaria infection. PLoS One. 2017;12:e0182394. https://doi. org/10.1371/journal.pone.0182394.
- Megnekou R, Djontu JC, Bigoga JD, Medou FM, Tenou S, Lissom A. Impact of placental Plasmodium falciparum malaria on the profile of some oxidative stress biomarkers in women living in Yaoundé, Cameroon. PLoS One. 2015;10:e0134633. https://doi. org/10.1371/journal.pone.0134633.
- Sharma L, Shukla G. Placental malaria: a new insight into the pathophysiology. Frontiers in Medicine. 2017;4. https://doi.org/10. 3389/fmed.2017.00117.
- Obiri D, Erskine IJ, Oduro D, Kusi KA, Amponsah J, Gyan BA, et al. Histopathological lesions and exposure to Plasmodium falciparum infections in the placenta increases the risk of preeclampsia among pregnant women. Sci Rep. 2020;10:8280. https://doi.org/10.1038/s41598-020-64736-4.
- Odorizzi PM, Feeney ME. Impact of in utero exposure to malaria on fetal T cell immunity. Trends Mol Med. 2016;22:877–88. https://doi.org/10.1016/j.molmed.2016.08.005.
- Imamura T, Sugiyama T, Cuevas LE, Makunde R, Nakamura S. Expression of tissue factor, the clotting initiator, on macrophages in Plasmodium falciparum –infected placentas. J Infect Dis. 2002;186: 436–40. https://doi.org/10.1086/341507.
- Ahenkorah J, Tetteh-Quarcoo PB, Nuamah MA, Kwansa-Bentum B, Nuamah HG, Hottor B, et al. The impact of Plasmodium infection on placental histomorphology: a stereological preliminary study. Infect Dis Obstet Gynecol. 2019;2019:1–8. https://doi.org/ 10.1155/2019/2094560.
- Kidima WB. Syncytiotrophoblast functions and fetal growth restriction during placental malaria: updates and implication for future interventions. Biomed Res Int. 2015;2015:1–9. https://doi.org/ 10.1155/2015/451735.
- Lybbert J, Gullingsrud J, Chesnokov O, Turyakira E, Dhorda M, Guerin PJ, et al. Abundance of megalin and Dab2 is reduced in syncytiotrophoblast during placental malaria, which may contribute to low birth weight. Sci Rep. 2016;6. https://doi.org/10.1038/ srep24508.
- Oktavianthi S, Fauzi M, Trianty L, Trimarsanto H, Bowolaksono A, Noviyanti R, et al. Placental mitochondrial DNA copy number is associated with reduced birth weight in women with placental malaria. Placenta. 2019;80:1–3. https://doi.org/10.1016/j.placenta. 2019.03.005.

- Moeller SL, Nyengaard JR, Larsen LG, Nielsen K, Bygbjerg IC, Msemo OA, et al. Malaria in early pregnancy and the development of the placental vasculature. J Infect Dis. 2020;220:1425–34. https://doi.org/10.1093/infdis/jiy735.
- Elphinstone RE, Weckman AM, McDonald CR, Tran V, Zhong K, Madanitsa M, et al. Early malaria infection, dysregulation of angiogenesis, metabolism and inflammation across pregnancy, and risk of preterm birth in Malawi: a cohort study. PLoS Med. 2019;16. https://doi.org/10.1371/journal.pmed.1002914.
- Omer SA, Idress HE, Adam I, Abdelrahim M, Noureldein AN, Abdelrazig AM, et al. Placental malaria and its effect on pregnancy outcomes in Sudanese women from Blue Nile state. Malar J. 2017;16:374. https://doi.org/10.1186/s12936-017-2028-0.
- Fried M, Duffy PE. Malaria during pregnancy. Cold Spring Harb Perspect Med. 2017;7. https://doi.org/10.1101/cshperspect. a025551.
- Rogerson SJ, Desai M, Mayor A, Sicuri E, Taylor SM, van Eijk AM. Burden, pathology, and costs of malaria in pregnancy: new developments for an old problem. Lancet Infect Dis. 2018;18:e107– 18. https://doi.org/10.1016/S1473-3099(18)30066-5.
- Okiring J, Olwoch P, Kakuru A, Okou J, Ochokoru H, Ochieng TA, et al. Household and maternal risk factors for malaria in pregnancy in a highly endemic area of Uganda: a prospective cohort study. Malar J. 2019;18:1–9. https://doi.org/10.1186/s12936-019-2779-x.
- Ofori MF, Lamptey H, Dickson EK, Kyei-Baafour E, Hviid L. Etiology of placental plasmodium falciparum malaria in African women. J Infect Dis. 2018;218:277–81. https://doi.org/10.1093/ infdis/jiy168.
- O'Neil-Dunne I, Achur RN, Agbor-Enoh ST, Valiyaveettil M, Naik RS, Ockenhouse CF, et al. Gravidity-dependent production of antibodies that inhibit binding of Plasmodium falciparum-infected erythrocytes to placental chondroitin sulfate proteoglycan during pregnancy. Infect Immun. 2001;69:7487–92. https://doi.org/10. 1128/IAI.69.12.7487-7492.2001.
- Duffy PE. Plasmodium in the placenta: parasites, parity, protection, prevention and possibly preeclampsia. Parasitology. 2007;134: 1877–81. https://doi.org/10.1017/S0031182007000170.
- 45. Steketee RW, Wirima JJ, Bloland PB, Chilima B, Mermin JH, Chitsulo L, et al. Impairment of a pregnant woman's acquired ability to limit Plasmodium falciparum by infection with human immunodeficiency virus type-1. Am J Trop Med Hyg. 1996;55:42–9. https://doi.org/10.4269/ajtmh.1996.55.42.
- 46. Natureeba P, Ades V, Luwedde F, Mwesigwa J, Plenty A, Okong P, et al. Lopinavir/ritonavir-based antiretroviral treatment (ART) versus efavirenz-based ART for the prevention of malaria among HIV-infected pregnant women. J Infect Dis. 2014;210:1938–45. https://doi.org/10.1093/infdis/jiu346.
- Gelaye B, Rondon MB, Araya R, Williams MA. Epidemiology of maternal depression, risk factors, and child outcomes in lowincome and middle-income countries. Lancet Psychiatry. 2016;3: 973–82. https://doi.org/10.1016/S2215-0366(16)30284-X.
- 48. Weobong B, Ten Asbroek AHA, Soremekun S, Manu AA, Owusu-Agyei S, Prince M, et al. Association of antenatal depression with adverse consequences for the mother and newborn in rural Ghana: findings from the DON population-based cohort study. PLoS One. 2014;9:e116333. https://doi.org/10.1371/journal.pone.0116333.
- 49.• Ategeka J, Kakuru A, Kajubi R, Wasswa R, Ochokoru H, Arinaitwe E, et al. Relationships between measures of malaria at delivery and adverse birth outcomes in a high-transmission area of Uganda. J Infect Dis. 2020. https://doi.org/10.1093/infdis/jiaa156 This study investigated the association between various measurements of malaria at delivery (placental blood microscopy, LAMP, and histopathology) and adverse birth outcomes. Placental histopathology detected more malarial infection and was associated with small for gestational age.

- Lufele E, Umbers A, Ordi J, Ome-Kaius M, Wangnapi R, Unger H, et al. Risk factors and pregnancy outcomes associated with placental malaria in a prospective cohort of Papua New Guinean women. Malar J. 2017;16:427. https://doi.org/10.1186/s12936-017-2077-4.
- 51.• Moore KA, Simpson JA, Scoullar MJL, McGready R, Fowkes FJI. Quantification of the association between malaria in pregnancy and stillbirth: a systematic review and meta-analysis. Lancet Glob Heal. 2017;5:e1101–12. https://doi.org/10.1016/S2214-109X(17)30340-6 Study found that P. falciparum and P. vivax malaria in pregnancy both increase stillbirth risk. The risk of malariaassociated stillbirth is likely to increase as endemicity declines.
- Briggs J, Ategeka J, Kajubi R, Ochieng T, Kakuru A, Ssemanda C, et al. Impact of microscopic and submicroscopic parasitemia during pregnancy on placental malaria in a high-transmission setting in Uganda. J Infect Dis. 2019;220:457–66. https://doi.org/10.1093/ infdis/jiz130.
- Nambozi M, Tinto H, Mwapasa V, Tagbor H, Kabuya JBB, Hachizovu S, et al. Artemisinin-based combination therapy during pregnancy: outcome of pregnancy and infant mortality: a cohort study. Malar J. 2019;18:1–8. https://doi.org/10.1186/s12936-019-2737-7.
- Boudová S, Divala T, Mungwira R, Mawindo P, Tomoka T, Laufer MK. Placental but not peripheral Plasmodium falciparum infection during pregnancy is associated with increased risk of malaria in infancy. J Infect Dis. 2017;216:732–5. https://doi.org/10.1093/ infdis/jix372.
- Walker PGT, Floyd J, ter Kuile F, Cairns M. Estimated impact on birth weight of scaling up intermittent preventive treatment of malaria in pregnancy given sulphadoxine-pyrimethamine resistance in Africa: a mathematical model. PLoS Med. 2017;14:1–19. https:// doi.org/10.1371/journal.pmed.1002243.
- Del Castillo M, Szymanski AM, Slovin A, Wong ECC, De Biasi RL. Case report: congenital Plasmodium falciparum malaria in Washington, DC. Am J Trop Med Hyg. 2017;96:167–9. https:// doi.org/10.4269/ajtmh.15-0630.
- Tassi Yunga S, Fouda GG, Sama G, Ngu JB, Leke RGF, Taylor DW. Increased susceptibility to Plasmodium falciparum in infants is associated with low, not high, placental malaria parasitemia. Sci Rep. 2018;8:1–10. https://doi.org/10.1038/s41598-017-18574-6.
- Hangi M, Achan J, Saruti A, Quinlan J, Idro R. Congenital malaria in newborns presented at Tororo General Hospital in Uganda: a cross-sectional study. Am J Trop Med Hyg. 2019;100:1158–63. https://doi.org/10.4269/ajtmh.17-0341.
- Adam I, Elhassan EM, Haggaz AED, Ali AAA, Adam GK. A perspective of the epidemiology of malaria and anaemia and their impact on maternal and perinatal outcomes in Sudan. J Infect Dev Ctries. 2011. https://doi.org/10.3855/jidc.1282.
- Briggs J, Ategeka J, Kajubi R, Ochieng T, Kakuru A, Ssemanda C, et al. Impact of microscopic and submicroscopic parasitemia during pregnancy on placental malaria in a high-transmission setting in Uganda. J Infect Dis. 2019;220:457–66. https://doi.org/10.1093/ infdis/jiz130.
- Vásquez AM, Medina AC, Tobón-Castaño A, Posada M, Vélez GJ, Campillo A, et al. Performance of a highly sensitive rapid diagnostic test (HS-RDT) for detecting malaria in peripheral and placental blood samples from pregnant women in Colombia. PLoS One. 2018;13:e0201769. https://doi.org/10.1371/journal.pone.0201769.
- 62. Vásquez AM, Zuluaga L, Tobón A, Posada M, Vélez G, González IJ, et al. Diagnostic accuracy of loop-mediated isothermal amplification (LAMP) for screening malaria in peripheral and placental blood samples from pregnant women in Colombia. Malar J. 2018;17:262. https://doi.org/10.1186/s12936-018-2403-5.
- Bulmer JN, Rasheed FN, Francis N, Morrison L, Greenwood BM. Placental malaria. I Pathological classification. Histopathology. 1993;22:211–8. https://doi.org/10.1111/j.1365-2559.1993. tb00110.x.

- Muehlenbachs A, Fried M, McGready R, Harrington WE, Mutabingwa TK, Nosten F, et al. A novel histological grading scheme for placental malaria applied in areas of high and low malaria transmission. J Infect Dis. 2010;202:1608–16. https://doi.org/ 10.1086/656723.
- Liu Y, Griffin JB, Muehlenbachs A, Rogerson SJ, Bailis AJ, Sharma R, et al. Diagnosis of placental malaria in poorly fixed and processed placental tissue. Malar J. 2016;15:272. https://doi. org/10.1186/s12936-016-1314-6.
- Ouédraogo S, Accrombessi M, Diallo I, Codo R, Ouattara A, Ouédraogo L, et al. Placental impression smears is a good indicator of placental malaria in sub-saharan Africa. Pan Afr Med J. 2019. https://doi.org/10.11604/pamj.2019.34.30.20013.
- 67. Madanitsa M, Kalilani L, Mwapasa V, van Eijk AM, Khairallah C, Ali D, et al. Scheduled intermittent screening with rapid diagnostic tests and treatment with dihydroartemisinin-piperaquine versus intermittent preventive therapy with sulfadoxine-pyrimethamine for malaria in pregnancy in Malawi: an open-label randomized controlled Tr. PLoS Med. 2016;13:1–19. https://doi.org/10.1371/ journal.pmed.1002124.
- 68.•• Kakuru A, Jagannathan P, Muhindo MK, Natureeba P, Awori P, Nakalembe M, et al. Dihydroartemisinin-piperaquine for the prevention of malaria in pregnancy. N Engl J Med. 2016;374:928–39. https://doi.org/10.1056/NEJMoa1509150 This study demonstrated that intermittent preventive treatment with dihydroartemisinin-piperaquine is a safe and efficacious alternative to intermittent preventive treatment with sulfadoxine-pyrimethamine which has growing resistance in endemic sub-Saharan Africa.
- 69. Desai M, Gutman J, L'Lanziva A, Otieno K, Juma E, Kariuki S, et al. Intermittent screening and treatment or intermittent preventive treatment with dihydroartemisinin-piperaquine versus intermittent preventive treatment with sulfadoxine-pyrimethamine for the control of malaria during pregnancy in western Kenya: an open-lab. Lancet. 2015;386:2507–19. https://doi.org/10.1016/S0140-6736(15)00310-4.
- Savic RM, Jagannathan P, Kajubi R, Huang L, Zhang N, Were M, et al. Intermittent preventive treatment for malaria in pregnancy: optimization of target concentrations of dihydroartemisininpiperaquine. Clin Infect Dis. 2018;67:1079–88. https://doi.org/10. 1093/cid/ciy218.
- 71... Group TPS. Four artemisinin-based treatments in African pregnant women with malaria. 2016. https://doi.org/10.1056/ NEJMoa1508606, https://doi.org/10.1056/NEJMoa1508606 Before this study, there was limited information in on the safety and efficacy of artemisinin combination treatments for malaria in pregnant women. This study demonstrated that out of four artemisinin-based options, dihydroartemisininpiperaquine had the best efficacy and an acceptable safety profile.
- Kuepfer I, Mishra N, Bruce J, Mishra V, Anvikar AR, Satpathi S, et al. Effectiveness of intermittent screening and treatment for the control of malaria in pregnancy: a cluster randomised trial in India. BMJ Glob Heal. 2019;4:e001399. https://doi.org/10.1136/bmjgh-2019-001399.

- Patel JC, Hathaway NJ, Parobek CM, Thwai KL, Madanitsa M, Khairallah C, et al. Increased risk of low birth weight in women with placental malaria associated with P. falciparum VAR2CSA clade. Sci Rep. 2017;7:1–12. https://doi.org/10.1038/s41598-017-04737-y.
- Rogerson SJ, Aitken EH. Progress towards vaccines to protect pregnant women from malaria. EBioMedicine. 2019;42:12–3. https:// doi.org/10.1016/j.ebiom.2019.03.042.
- Chêne A, Gangnard S, Guadall A, Ginisty H, Leroy O, Havelange N, et al. Preclinical immunogenicity and safety of the cGMP-grade placental malaria vaccine PRIMVAC. EBioMedicine. 2019;42: 145–56. https://doi.org/10.1016/j.ebiom.2019.03.010.
- 76.•• Sirima SB, Richert L, Chêne A, Konate AT, Campion C, Dechavanne S, et al. PRIMVAC vaccine adjuvanted with Alhydrogel or GLA-SE to prevent placental malaria: a first-in-human, randomised, double-blind, placebo-controlled study. Lancet Infect Dis. 2020. https://doi.org/10.1016/S1473-3099(19)30739-X This study investigated the safety and immunogenity of PRIMVAC vaccine among two different women populations from France and Burkina Faso. They showed that PRIMVAC was safe and immunogenic and induced functional antibodies against homologous VAR2CSA variant and with higher doses also against heterologous variants.
- Mordmüller B, Sulyok M, Egger-Adam D, Resende M, De Jongh WA, Jensen MH, et al. First-in-human, randomized, double-blind clinical trial of differentially adjuvanted PAMVAC, a vaccine candidate to prevent pregnancy-associated malaria. Clin Infect Dis. 2019;69:1509–16. https://doi.org/10.1093/cid/ciy1140.
- 78.•• Cutts JC, Agius PA, Lin Z, Powell R, Moore K, Draper B, et al. Pregnancy-specific malarial immunity and risk of malaria in pregnancy and adverse birth outcomes: a systematic review. BMC Med. 2020;18:1–21. https://doi.org/10.1186/s12916-019-1467-6 This systemic review emphasized the shortage of evidence concerning protective relationship of antibodies generated against vaccines and placental malaria. It also endorses that antibodies against *P. falciparum* function as placental infection markers rather than protecting from placental malaria.
- Benavente ED, Oresegun DR, de Sessions PF, Walker EM, Roper C, Dombrowski JG, et al. Global genetic diversity of var2csa in Plasmodium falciparum with implications for malaria in pregnancy and vaccine development. Sci Rep. 2018;8:15429. https://doi.org/ 10.1038/s41598-018-33767-3.
- 80.• Doritchamou J, Teo A, Morrison R, Arora G, Kwan J, Manzella-Lapeira J, et al. Functional antibodies against placental malaria parasites are variant dependent and differ by geographic region. Infect Immun. 2019;87:1–14. https://doi.org/10.1128/IAI.00865-18 In addition to the well-known influence of gravidity on placental malaria, it was also shown that both parasite variant and geographical location effect binding inhibition and opsonizing function of antibodies generated against *P. falciparum*.

Publisher's Note Springer Nature remains neutral with regard to jurisdictional claims in published maps and institutional affiliations.