

Modeling Infection and Tropism of Human Parainfluenza Virus Type 3 in Ferrets

[®]Laurine C. Rijsbergen,ª Katharina S. Schmitz,ª Lineke Begeman,ª Jennifer Drew-Bear,^{b,c} Lennert Gommers,ª Mart M. Lamers,ª ◎Alexander L. Greninger,^{d,e} ®Bart L. Haagmans,ª ®Matteo Porotto,^{b,c,f} ®Rik L. de Swart,ª Anne Moscona,^{b,c,g,h} Rory D. de Vriesª

^aDepartment of Viroscience, Erasmus MC, University Medical Centre, Rotterdam, the Netherlands

^bCenter for Host-Pathogen Interaction, Columbia University Vagelos College of Physicians and Surgeons, New York, New York, USA

^cDepartment of Pediatrics, Columbia University Vagelos College of Physicians and Surgeons, New York, New York, USA

^dDepartment of Laboratory Medicine and Pathology, University of Washington, Seattle, Washington, USA

eVaccine and Infectious Disease Division, Fred Hutchinson Cancer Research Center, Seattle, Washington, USA

^fDepartment of Experimental Medicine, University of Campania "Luigi Vanvitelli," Caserta, Italy

PDepartment of Physiology and Cellular Biophysics, Columbia University Vagelos College of Physicians and Surgeons, New York, New York, USA

^hDepartment of Microbiology and Immunology, Columbia University Vagelos College of Physicians and Surgeons, New York, New York, USA

Anne Moscona and Rory D. de Vries are co-corresponding authors.

AMERICAN SOCIETY FOR MICROBIOLOGY

ABSTRACT Human parainfluenza virus type 3 (HPIV-3) is a significant cause of lower respiratory tract infections, with the most severe disease in young infants, immunocompromised individuals, and the elderly. HPIV-3 infections are currently untreatable with licensed therapeutics, and prophylactic and therapeutic options are needed for patients at risk. To complement existing human airway models of HPIV-3 infection and develop an animal model to assess novel intervention strategies, we evaluated infection and transmission of HPIV-3 in ferrets. A well-characterized human clinical isolate (CI) of HPIV-3 engineered to express enhanced green fluorescent protein (rHPIV-3 CI-1-EGFP) was passaged on primary human airway epithelial cells (HAE) or airway organoids (AO) to avoid tissue culture adaptations. rHPIV3 CI-1-EGFP infection was assessed in vitro in ferret AO and in ferrets in vivo. Undifferentiated and differentiated ferret AO cultures supported rHPIV-3 CI-1-EGFP replication, but the ferret primary airway cells from AO were less susceptible and permissive than HAE. In vivo rHPIV-3 CI-1-EGFP replicated in the upper and lower airways of ferrets and targeted respiratory epithelial cells, olfactory epithelial cells, type I pneumocytes, and type II pneumocytes. The infection efficiently induced specific antibody responses. Taken together, ferrets are naturally susceptible to HPIV-3 infection; however, limited replication was observed that led to neither overt clinical signs nor ferret-to-ferret transmission. However, in combination with ferret AO, the ferret model of HPIV-3 infection, tissue tropism, and neutralizing antibodies complements human ex vivo lung models and can be used as a platform for prevention and treatment studies for this important respiratory pathogen.

IMPORTANCE HPIV-3 is an important cause of pediatric disease and significantly impacts the elderly. Increasing numbers of immunocompromised patients suffer from HPIV-3 infections, often related to problems with viral clearance. There is a need to model HPIV-3 infections *in vitro* and *in vivo* to evaluate novel prophylaxis and treatment options. Currently existing animal models lack the potential for studying animal-to-animal transmission or the effect of immunosuppressive therapy. Here, we describe the use of the ferret model in combination with authentic clinical viruses to further complement human *ex vivo* models, providing a platform to study approaches to prevent and treat HPIV-3 infection. Although we did not detect ferret-to-ferret transmission in our studies, these studies lay the groundwork for further refinement of the ferret model to immunocompromised ferrets, allowing for studies of severe HPIV-3-associated disease. Such models

Editor Carolyn B. Coyne, Duke University School of Medicine

Copyright © 2022 Rijsbergen et al. This is an open-access article distributed under the terms of the Creative Commons Attribution 4.0 International license.

Address correspondence to Anne Moscona, am939@cumc.columbia.edu, or Rory D. de Vries, r.d.devries@erasmusmc.nl.

The authors declare no conflict of interest.

This article is a direct contribution from Anne Moscona, a Fellow of the American Academy of Microbiology, who arranged for and secured reviews by John Williams, Children's Hospital of Pittsburgh and University of Pittsburgh Medical Center, and Fernando Polack, Vanderbilt University School of Medicine.

Received 4 January 2022 Accepted 25 January 2022 Published 15 February 2022 for preclinical evaluation of prophylaxis and antivirals can contribute to reducing the global health burden of HPIV-3.

KEYWORDS animal models, parainfluenza virus, viral pathogenesis

espiratory viruses affect millions of children globally each year, are an important cause of mortality in the elderly, and are a growing problem in the immunocompromised (1–4). However, for most of these viruses no specific vaccines or treatments are available. Human parainfluenza virus (HPIVs) types 1, 2, 3, and 4, human metapneumovirus (5), rhinovirus (6), and human respiratory syncytial virus (HRSV) cause the majority of childhood lower respiratory tract diseases (1, 7–10). The most common manifestations of acute respiratory infections in young infants (croup, bronchiolitis, and pneumonia) are caused by HPIV-3 and HRSV, with human metapneumovirus being important in older infants (11). Vaccines for HPIV-3 are under investigation; however, these vaccines are not yet close to implementation, and the most vulnerable populations are unlikely to be protected by any vaccine (12-23). While the use of corticosteroids has decreased hospitalizations for HPIV-1-associated croup (24), HPIV-2, HPIV-3, and HPIV-4 infections lack licensed therapeutics (9, 10, 14, 25–27). HPIV-3 is responsible for more hospitalizations than HPIV-1 and -2 combined (8, 28, 29). HPIV-3 transmission occurs via the respiratory route, and inpatient nosocomial outbreaks are common, causing considerable morbidity and mortality in high-risk groups (2, 30-35). Academic hospitals have seen a shift in the profile of HPIV-3 patients, resulting in an increased number of immunocompromised patients with severe comorbidities. This all points to the need to accurately model these viral infections and address prevention and treatment.

The parainfluenza virus types 1 and 3 belong to the *Respirovirus* genus within the *Paramyxoviridae* family, while HPIV-2 belongs to the *Rubulavirus* genus. HPIVs contain single-stranded negative-sense RNA and a lipoprotein envelope derived from infected cells (36). HPIV enters cells by fusing directly with the cell membrane in a process mediated by the two surface glycoprotein spikes, the receptor-binding protein hemagglutinin-neuraminidase (HN) and the fusion (F) protein. Ciliated epithelial cells in the respiratory tract are the main site of viral entry. Initial virus replication occurs in the upper respiratory tract (URT; nasal cavity and nasopharynx), after which the virus can disseminate to the lower respiratory tract (LRT; bronchi and bronchioles). Viral loads peak between 2 and 5 days after infection according to data from both *in vitro* and *in vivo* studies (37, 38). Despite the development of neutralizing antibodies in response to HPIV-3 infection in immunocompetent individuals, reinfections are a hallmark of HPIV-3 in children (3, 37).

Mechanisms that affect HPIV-3–host cell interplay are finely tuned to the host environment, and clinical isolates differ significantly from laboratory viruses in terms of receptor interaction and viral fusion properties that govern entry and fitness *in vivo* (39–42). Growing HPIV-3 in standard cell culture leads to immediate adaptations in the fusion/entry complex and the characteristics that confer viral fitness. However, in human airway epithelial (HAE) cells and human lung organoid models (airway organoids [AO]), clinical strains of HPIV-3 grow and spread without adaptation (43). Such human airway models permit the study of HPIV-3 tropism and pathogenesis in the human respiratory epithelium in the absence of an adaptive immune response (39–45). In *ex vivo* human lung tissue, HPIV-3 primarily infects ciliated epithelial cells and type II pneumocytes (43, 46). Several hallmarks of HPIV-3-associated disease were demonstrated in AO, including viral shedding without cytopathology or epithelial cell sloughing (43). In HAE, infection occurs at the apical surface and HPIV-3 replicates in the absence of gross cytopathology (43, 46), in both cases similar to observations in humans infected with HPIV-3.

A number of animal species have been evaluated as *in vivo* models for HPIV-3 infection: cotton rats, hamsters, guinea pigs, nonhuman primates, mice, and ferrets (47–49). In most studies, animals were inoculated intranasally (i.n.) with 10⁵ to 10⁶ 50% tissue

culture infectious doses (TCID₅₀), but limited information is available on the passage history of the virus used in these studies. Based on recent findings regarding rapid viral adaptation, the virus stocks were likely to be tissue culture adapted. Few animals developed clinical signs, with the exception of newborn ferrets, in which HPIV-3 infection was lethal, and African Green monkeys, which developed nasal discharge. The peak of infection was, on average, between 2 and 5 days postinoculation (dpi), similar to the peak of shedding in humans (38, 50-56). Animal-to-animal transmission was exclusively demonstrated in guinea pigs (57). Limited histological data about HPIV-3 infection exists for either humans or animals; infection of the LRT was demonstrated in cotton rats and hamsters, but involvement of the URT has not been described. Typical signs of viral respiratory disease were observed in cotton rats, including peribronchiolitis, alveolar wall thickening, lymphocyte influx, and mild epithelial cell degeneration (38, 54, 56). HPIV-3 infected mainly ciliated epithelial cells in the cotton rat bronchi and bronchioles but was also detected in type II pneumocytes and alveolar macrophages (38, 56). Cotton rats, hamsters, and guinea pigs usually recovered from HPIV-3 infection and developed robust antibody responses (38, 50, 54, 56).

To develop an animal model that is fit for the purpose of studying HPIV-3 infection, tropism, transmission, and virus-specific immune responses to test intervention strategies, we combined a recombinant HPIV-3, based on a well-characterized clinical isolate (Cl) (41) and engineered to express enhanced green fluorescent protein (EGFP), with the ferret model. Ferrets are naturally susceptible to human respiratory viruses, including influenza virus, HRSV, and severe acute respiratory syndrome coronavirus 2 (SARS-CoV-2) (58, 59). We first established ferret AO, characterized rHPIV-3 Cl-1-EGFP replication *in vitro*, and directly compared HPIV-3 replication kinetics to those of human AO. Next, we studied infection, tropism, and transmission of HPIV-3 in ferrets after i.n. and intratracheal (i.t.) inoculation with different concentrations of virus. This study establishes an infection model for this important pediatric pathogen and lays the groundwork for further prevention and treatment studies in a model that complements human *ex vivo* lung models and existing HPIV-3 animal models (40–43).

RESULTS

Ferret AO cultures support rHPIV-3 CI-1-EGFP replication. To determine whether primary respiratory epithelial cells from ferrets are susceptible and permissive to HPIV-3 infection, we inoculated undifferentiated ferret AO with rHPIV-3 CI-1-EGFP. The virus infected undifferentiated ferret AO at all tested concentrations, although infection was less efficient than that in undifferentiated AO of human origin (Fig. 1A). We further assessed replication kinetics in differentiated ferret epithelial cell cultures from AO at airliquid interface (ALI) using three doses of rHPIV-3 CI-1-EGFP (500, 5,000, or 50,000 TCID₅₀). Although ferret AO at ALI were infected, as assessed by fluorescent surface area and infectious virus titer, infection was less efficient than that of human AO at ALI (Fig. 1B). To study the tropism of HPIV-3 in ferret AO at ALI, we counterstained filters for tight junctions (ZO-1) and cilia (acetylated α -tubulin). We observed that rHPIV-3 CI-1-EGFP mainly infected ciliated cells in human AO at ALI but both ciliated and nonciliated cells in ferret AO at ALI (Fig. 1C). However, compared to human AO at ALI, the ferret AO at ALI contained fewer ciliated cells; only 1 to 2 cell layers (compared to 3 to 5 cell layers in human AO at ALI) were observed, and the morphology of the cells was less cuboidal. Combined, while ferret primary airway cells were susceptible and permissive to rHPIV-3 CI-1-EGFP, there was measurably less infection and replication than for human primary airway cells.

rHPIV-3 CI-1-EGFP replicates in ferrets but does not lead to clinical signs or transmission. After confirming that undifferentiated and differentiated primary ferret respiratory epithelial cells are susceptible and permissive for HPIV-3 infection, we studied clinical signs, infection, tropism, transmission, and virus-specific antibody responses in ferrets *in vivo*. After i.n. or i.t. inoculation, ferrets did not develop clinical signs such as fever or weight loss (Fig. 2B and C). Furthermore, no direct-contact transmission was observed from inoculated to naive recipient ferrets, assessed by absence of viral genomes in throat and nose swabs and absence of neutralizing antibodies (Fig. 2D and data not shown). In

Rijsbergen et al.

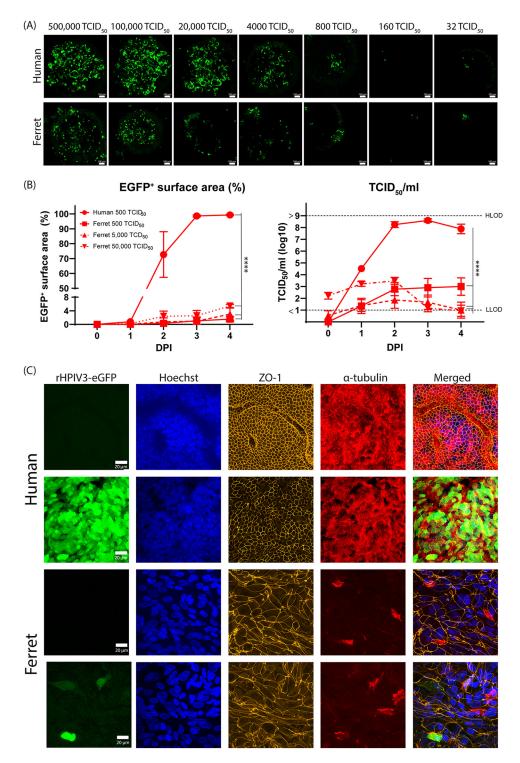

FIG 1 rHPIV-3 CI-1-EGFP replication kinetics in ferret AO and AO at ALI. (A) Undifferentiated ferret and human AO were inoculated with rHPIV-3 CI-1-EGFP at the indicated dose and monitored for 3 days. Representative images at 3 dpi are shown. (B) Ferret and human AO at ALI were inoculated with 500, 5,000, or 50,000 TCID₅₀ rHPIV-3 CI-1-EGFP and monitored until 4 dpi. The EGFP⁺ surface area was determined by tile scans based on fluorescence, and viral titers were determined by endpoint titrations of apical washes (TCID₅₀/mL). (C) Ferret and human AO at ALI were fixed in 4% paraformaldehyde (PFA) at 4 dpi and used for indirect immunofluorescence using antibodies against zona occludens-1 (tight junctions, orange), acetylated α -tubulin (cilia, red), and Hoechst (nuclei, blue). Representative images are shown. Two independent experiments are shown, and all experiments were performed in triplicate. Differences between the growth curves were statistically analyzed by two-way analysis of variance (*, P = 0.05; **, P = 0.01; ****, P = 0.001; ****, P < 0.0001). Means and individual replicates are shown.

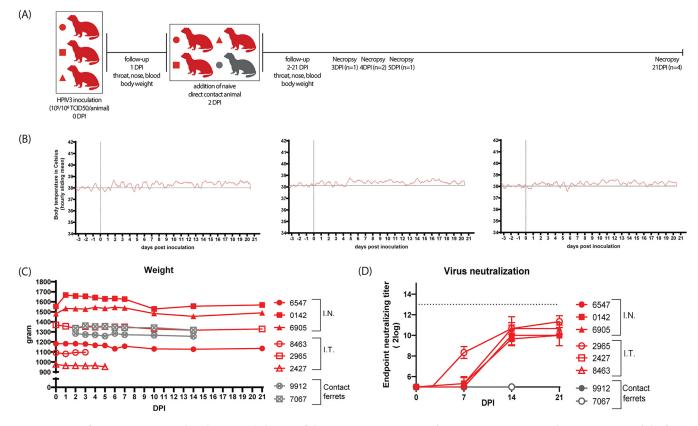

FIG 2 Design of *in vivo* experiment, clinical signs, and absence of direct contact transmission after rHPIV-3 CI-1-EGFP inoculation. (A) Design of the ferret experiment. The red symbols represent experimentally inoculated ferrets, either intranasal (i.n.) or intratracheal (i.t.), and the contact ferrets are represented by the gray symbols. (B) Body temperature of 3 ferrets that were inoculated intranasally with 10^5 TCID₅₀ rHPIV-3 CI-1-EGFP. The hourly sliding mean is shown, and the vertical line represents the day of inoculation. (C) Body weights, in grams, of experimentally inoculated ferrets during the course of the experiment (red lines and symbols) and contact ferrets (gray lines and symbols). (D) Endpoint neutralizing titers measured on Vero cells of both the experimentally inoculated and contact ferrets following rHPIV-3 CI-1-EGFP inoculation (bottom horizontal line represents the lower limit of detection).

the absence of clinical signs and transmission, all inoculated ferrets developed neutralizing antibody responses at 14 dpi, evidence of productive HPIV-3 replication (Fig. 2D).

We monitored viral loads in throat and nose swabs obtained from 8 ferrets at the indicated time points postinoculation, N = 3 i.n. inoculated and N = 3 i.t. inoculated, and because the N = 2 direct-contact ferrets were not infected with HPIV-3 by transmission, we experimentally inoculated these naive animals i.n. and i.t. Viral RNA was detected in nose swabs collected from three animals between 4 and 7 dpi for all three inoculation methods (Fig. 3). In throat swabs we detected viral RNA in all eight animals and could detect virus as early as 1 dpi (in 3 animals that were inoculated i.t.), with the peak of infection at 4 to 8 dpi. We additionally obtained bronchoalveolar lavage (BAL) samples from 4 ferrets sacrificed around the hypothesized peak of infection and found HPIV-3-infected cells in these samples by flow cytometry (data not shown). These cells were productively infected, as virus could be isolated on human AO at ALI (data not shown). No EGFP⁺ cells were detected in the blood (measured in all 8 animals), indicating the absence of viremia. These results combined indicate that rHPIV-3 CI-1-EGFP replicates in the upper and lower respiratory tract of ferrets (with more virus detected in the lower respiratory tract), but replication does not result in overt disease or directcontact transmission to naive cage mates.

Cells in the URT and LRT of ferrets are targeted by rHPIV-3 CI-1-EGFP. To study the presence of rHPIV-3 CI-1-EGFP-infected cells in the URT, we screened the nasal septum and nasal concha obtained at necropsy by confocal microscopy. We detected single EGFP⁺ cells in the nasal concha (4 out of 4 ferrets sacrificed at the peak of infection, both i.n. and i.t. inoculation) and nasal septum (2 out of 4 ferrets, only i.n. inoculation)

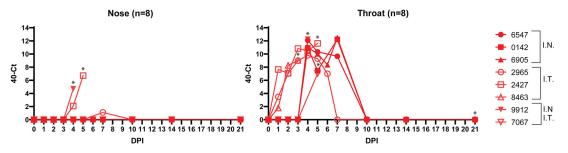

FIG 3 rHPIV-3 CI-1-EGFP replication kinetics in nose and throat swabs. Viral loads were detected in nose (left) and throat (right) swabs by RT-qPCR following i.n. and/or i.t. inoculation of ferrets. Asterisks indicate the date of euthanization of each animal. *y* axis = 40 minus the cycle threshold (40-Ct).

(representative images are in Fig. 4A). To further phenotype HPIV-3-infected cells in the nasal cavity and their potential association with lesions, we prepared tissue sections for histological analysis of the ferrets' heads; this method completely preserved the architecture of the nasal concha (Fig. 4B). Similar to the concha obtained during necropsy, we detected EGFP⁺ cells in all animals sacrificed at the likely peak of infection (n = 4). In this analysis, both based on anatomical location and phenotype, we determined that both ciliated respiratory epithelial cells and olfactory cells were infected, and infected cells were predominantly located in the distal part of the nose. There were no associated histological lesions present in the areas with EGFP⁺ cells.

To study the presence of HPIV-3-infected cells in the LRT, we screened trachea rings and agarose-inflated lung slices collected from infected ferrets sacrificed at the peak of infection for EGFP. Although we rarely detected EGFP⁺ cells in the trachea of either i.n.- or i.t.-inoculated animals, we observed numerous clusters of fluorescent cells in the lungs of all animals. Studying both direct fluorescence in agarose-inflated lung slices and histology in formalin inflated lungs, we concluded that EGFP⁺ cells had a phenotype indicative of primarily type I and type II pneumocytes throughout the lungs without histological abnormalities (Fig. 5A and B). Both cell types contained a homogenously dispersed cytoplasmic brown staining. In one animal, dosed i.t. with 10⁶ TCID₅₀ and sacrificed at 5 dpi, we additionally observed foci of EGFP⁺ cells in the peribronchial glands (Fig. 5C). EGFP⁺ cells showed necroses, and periglandular tissue showed infiltration of lymphocytes, plasma cells, and a few macrophages and neutrophils. Finally, we also discerned occasional EGFP⁺ alveolar macrophages in the lungs, although it is difficult to distinguish between direct infection or clearing of infected cells in these macrophages (data not shown).

DISCUSSION

Comprehensive animal models for HPIV-3 that can be used to study hypotheses about infection, tropism, virus-specific immunity, transmission, prevention, and treatment of this prevalent pathogen in infants are needed to complement studies in human *ex vivo* models. Since ferrets are known to be naturally susceptible to most human respiratory viruses and HPIV-3 is known to rapidly adapt to cell culture, we modeled the course of infection with a validated clinical isolate-based HPIV-3 in ferrets and show that this offers a potentially useful approach for evaluating viral replication and development of antibody responses *in vivo* (58–60). We show that a clinical isolate-based HPIV-3 replicated in ferret AO at ALI and caused productive infection of ferrets *in vivo* with replication in both the URT and LRT. Respiratory epithelial cells, olfactory cells, and type I and type II pneumocytes were targeted. The productive infection, however, did not lead to overt disease or ferret-to-ferret transmission, but infected ferrets developed high neutralizing antibody titers.

To support *in vivo* ferret studies, we were the first to establish ferret AO and differentiate these at ALI. Though useful, these AO can be further optimized to perform combined *in vitro* and *in vivo* studies about HPIV-3 infectivity and to assess (B)



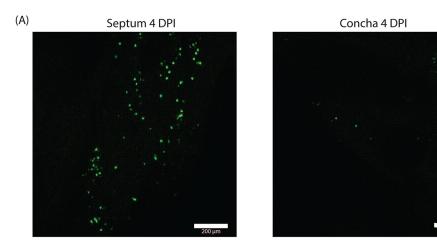

Whole-head 5 DPI



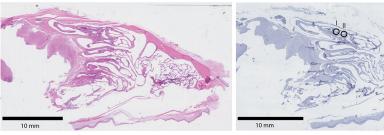

Infected respiratory epithelial cells



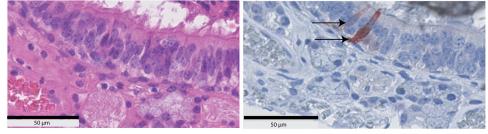

Infected olfactory epithelial cells

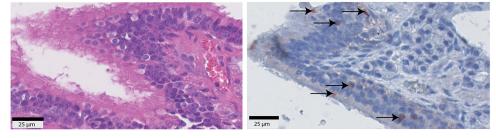

FIG 4 rHPIV-3 CI-1-EGFP dissemination and tropism in the upper respiratory tract of ferrets. (A) The nasal septum (4 dpi) and nasal concha (4 dpi) of rHPIV-3 CI-1-EGFP-inoculated ferrets were directly screened for fluorescence by confocal microscopy after necropsy, and representative images are shown. (B) Representative H&E and IHC images of a formalin-fixed whole head of a ferret inoculated with rHPIV-3 CI-1-EGFP (5 dpi). The whole heads are depicted in the top panels, while two areas with EGFP⁺ cells are shown enlarged in the bottom panels. Arrows in the enlargements indicate infected cells, and the EGFP⁺ cells are visible by homogenous to fine granular brown cytoplasmic staining.

intervention strategies. The finding that primary ferret respiratory epithelial cells are less susceptible and permissive for rHPIV-3 CI-1-EGFP infection and replication than human respiratory epithelial cells is in line with our understanding of HPIV3's fine specificity for specific host environments (39–42, 44, 45). While neonatal ferrets had been shown to be infectible by HPIV-3 that was almost certainly laboratory adapted (51, 52),

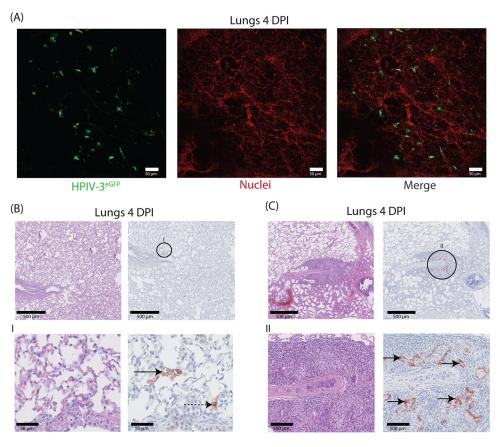

FIG 5 rHPIV-3 CI-1-EGFP dissemination and tropism in the lower respiratory tract of ferrets. (A) Lung slices from agarose-inflated lungs of rHPIV-3 CI-1-EGFP-infected ferrets (4 dpi) were fixed in 2% PFA and Hoechst stained for nuclei before imaging on a confocal microscope. Representative images are shown. (B and C) Representative hematoxylin and eosin and IHC images of formalin-inflated and formalin-fixed lungs from inoculated ferrets (4 dpi). The insets show areas with EGFP⁺ cells that are enlarged in the panels below, and rHPIV-3 CI-1-EGFP-infected cells are indicated by the arrows. (B) Infected type I (boldface arrow) and type II pneumocytes (dashed arrow). (C) Examples of rHPIV-3 CI-1-EGFP-infected bronchial glandular epithelial cells.

we now show that clinical, nonadapted HPIV-3 strains infect ferrets *in vivo*. Future studies will determine whether viral evolution occurs toward adaptation to ferret cells and will identify the responsible genetic and functional changes. It will be of interest to note whether adaptation to ferret AO correlates with a concomitant decrease in growth in human cells and to identify the responsible changes. Ferret airway-adapted rHPIV-3 based on rHPIV-3 CI-1-EGFP may offer an alternative for use in this model, with the disadvantage of being less representative of the human clinical strain.

Combining the data from the different experiments, the peak of replication in ferrets as determined by viral genomes detected in the throat occurred between 4 and 8 dpi, which reflects replication in humans and other animal models (37, 38, 50, 53, 55, 56). We rarely detected viral RNA in the nose, likely due to a combination of minimal viral replication in the URT, as confirmed by immunohistochemistry (IHC), and sampling difficulties of the nasal cavity of ferrets. Our findings differ somewhat from those in ferrets infected with influenza virus, where the nasopharynx was a major site of viral replication, possibly due to the predominance of specific sialic acid-containing receptors (61), a question that will be addressed in future work. We did not observe weight loss or fever in HPIV-3-infected ferrets, in agreement with observations in cotton rats (38, 50–54, 56); only in neonatal ferrets and African green monkeys have clinical signs and/or lethality been observed (55). The age of ferrets may affect components of the response, and older ferrets may be important in the future for studying respiratory viral pathogenesis; for example, for SARS-CoV-2, more viral replication and viral shedding was seen in older ferrets than young

ferrets (62). The absence of overt clinical signs in our model reflects HPIV-3 infection in humans to a certain extent, where severe disease is almost exclusively observed in young infants, immunocompromised, or the elderly, likely reflecting the presence or absence of neutralizing antibodies. The lack of direct-contact HPIV-3 transmission between ferrets is a disadvantage of the model, and we hypothesize this is due to the limited virus replication in the URT combined with the lack of clinical signs and therefore a lack of behaviors conducive to spreading infection (cough, coryza, etc). Transmission of HPIV-3 between animals has not been described, with the possible exception of a zoonotic HPIV-3 infection in guinea pig breeding units where HPIV-3-positive animals transmitted the virus to sentinel animals; in that case, the animals remained asymptomatic and proof of transmission was detected by serological testing (57). Inoculated ferrets similarly had high levels of neutralizing antibodies.

In humans, HPIV-3 initially replicates in the URT and subsequently disseminates to the LRT (37). Studies of human tissue have focused on the LRT and detected HPIV-3 mainly in ciliated epithelial cells of the bronchi and bronchioles, and occasionally in type II pneumocytes and alveolar macrophages (38, 43, 46, 56); pathological or histological evidence from infected children or adults is lacking. In this study, we examined both the URT and LRT and identified infected ciliated respiratory epithelial cells in the nasal concha but also observed infected olfactory epithelial cells. This is not unique to HPIV-3; other respiratory viruses, including SARS-CoV-2, influenza virus, and HRSV, also infect the olfactory cells (63–67). However, HPIV-3 infection in the URT of ferrets did not produce inflammation or cytopathology, as observed with other respiratory viruses (68). Surprisingly, in contrast to previous studies in cotton rats (38, 54, 56), we did not find infected cells at the apical side of the bronchi and bronchioles in the LRT. However, we observed that HPIV-3 infects type I and type II pneumocytes in the ferrets without cytopathology.

The ferret model we present here helps to set the platform for development of both antiviral therapeutics and vaccines. Although we did not detect ferret-to-ferret transmission, the model is an accurate reflection of HPIV-3 infections in humans: using a non-cell culture-adapted virus, we (i) observed limited clinical signs in immunocompetent animals, (ii) demonstrated similar tropism for ciliated epithelial cells as in humans with the potential to spread to the LRT, and (iii) detected a strong virus-specific immune response. Future development of the model will include methods for assessing lung function in these ferrets; airways resistance, airway hyperresponsiveness, and lung compliance among other assessments will complement the model's value if we can detect subtle changes in lung function, even in the context of a less permissive host. The studies presented here lay an important foundation for further refinement of the model using immunocompromised ferrets, which was useful for the study of influenza virus and HRSV infections (60, 69, 70). In immunocompromised ferrets, the impact of interventions on HPIV-3 viral load, transmission, viral shedding, respiratory disease, and even the development of antiviral resistance can be further evaluated (70, 71). Additionally, there are currently several live-attenuated vaccines in development for HPIV-3 (13-22, 26, 72, 73), and immunogenicity and protective efficacy could be further evaluated in both immunocompetent and immunocompromised ferrets.

MATERIALS AND METHODS

Ethics statement. Influenza virus, SARS-CoV-2, and Aleutian disease virus seronegative male ferrets (*Mustela putorius furo*) were obtained from a commercial breeder (Triple F Farms, PA). Animals were housed and experiments were performed in compliance with the Dutch legislation for protection of animals used for scientific purposes (2014; implementing EU Directive 2010/63). Research was conducted under a project license from the Dutch competent authority (license number AVD10100202011006), and the study protocol was approved by the institutional Animal Welfare Body (Erasmus MC permit number 20–11006-01). Animal welfare was monitored on a daily basis.

Viruses and cells. The generation of the rHPIV-3 clinical isolate 1 (Cl-1)-EGFP (rHPIV-3 Cl-1-EGFP) was previously described (40, 41). Virus stocks were grown on either HAE at ALI or AO at ALI by inoculating cells with 500 to 5,000 TClD₅₀ and harvesting in Dulbecco's phosphate-buffered saline (DPBS)

supplemented with Ca and Mg (0.9 mM MgCl₂ and 0.49 mM CaCl₂) at 2 to 4 dpi. Viral stocks were titrated on Vero cells, and the TCID₅₀/mL was calculated according to the Reed and Muench method (74).

Airway organoid cultures. Human AO cultures were generated based on published protocols (43, 63, 75–77). Ferret airway organoids were generated with minor adaptations to these protocols. Lung tissue obtained from uninfected ferrets euthanized in the course of other studies was used to obtain ferret lung stem cells from the distal airways. Undifferentiated human or ferret AOs were cultured in Matrigel (Corning) droplets (\sim 30 µL) with 250 µL AO medium and split every 10 to 14 days. To obtain differentiated organoid-derived cultures at ALI, organoids were disrupted into a single-cell suspension with TrypLE Express and seeded on Transwell membranes (Corning) coated with rat tail collagen type I (Fisher Scientific) in AO medium and complete base medium (CBM; PneumaCult-ALI; Stemcell Technologies) at a 1:1 ratio. When the monolayer was confluent (2 to 4 days), the cultures were placed on ALI in CBM. Cultures were differentiated for 4 to 6 weeks for human cultures and 2 to 4 weeks for ferret cultures with fresh medium every 5 days. Differentiation was confirmed by visualization of cilia and/ or antibody staining for tight junctions (zona occludens-1) and cilia (acetylated α -tubulin).

HPIV-3 growth kinetics in AO. Infection of undifferentiated ferret and human AO was performed by inoculation with different inocula (500,000 to 32 TCID₅₀ in 120 μ I) of rHPIV-3 CI-1-EGFP without washing, and growth kinetics were assessed by fluorescence microscopy. Growth kinetics of rHPIV-3 CI-1-EGFP in differentiated human and ferret AO at ALI were assessed as follows. Cultures were washed apically with DPBS supplemented with Ca and Mg and inoculated apically with 500, 5,000, or 50,000 TCID₅₀ rHPIV-3 CI-1-EGFP per filter. AO at ALI were submerged in the inoculum for 1 to 2 h at 37°C and 5% (vol/vol) CO₂. After inoculation, cultures were washed twice with DPBS supplemented with Ca and Mg. To study replication kinetics, supernatant fluid from the apical side was collected by adding 200 μ L DPBS supplemented with Ca and Mg, incubating for 10 min at 37°C and 5% (vol/vol) CO₂, harvesting, and freezing at -80° C. The titer of virus in supernatant fluid was subsequently determined on Vero cells. The percentage of EGFP⁺ surface area was determined by imaging complete filters on an Amersham Typhoon and calculating the EGFP⁺ surface area using Fiji (78).

Infection and transmission experiments in ferrets. In vivo experiments were performed using ferrets that had no detectable HPIV-3-specific neutralizing antibodies (Fig. 2A). In the first experiment, three ferrets were inoculated i.n. with 1 \times 10⁵ TCID₅₀ rHPIV-3 CI-1-EGFP in 450 μI (225 μI instilled dropwise in each nostril) and housed together in a negatively pressurized HEPA-filtered animal biosafety level 3 (ABSL-3) isolator. In the second experiment, three ferrets were inoculated i.t. (3.5 mL via tracheal intubation) with 1×10^{6} TCID₅₀ rHPIV-3 CI-1-EGFP and housed together in a negatively pressurized HEPA-filtered ABSL-3 isolator. Inoculation was considered the start of the experiment (0 dpi). In both experiments, at 2 dpi, a contact ferret was placed in the same isolator to study direct-contact transmission. Body weights were monitored, clinical scoring was performed, nasal and throat swabs were obtained daily from 0 to 7 dpi and at 10, 14, and 21 dpi, and blood samples were obtained at 0, 3, 5, 7, 14, and 21 dpi. Swabs were stored at -80°C in virus transport medium (minimum essential medium Eagle with Hank's balanced salt solution [Lonza], 5 g/liter lactalbumin enzymatic hydrolysate, 10% glycerol [Sigma-Aldrich], 200 U/mL penicillin, 200 mg/mL streptomycin, 100 U/mL polymyxin B sulfate [Sigma-Aldrich], and 250 mg/mL gentamicin [Life Technologies]) and used for reverse transcription-quantitative PCR (RTqPCR) to determine viral loads. Blood was collected in serum-separating tubes, and the serum was processed, heat inactivated, stored at -20° C, and used to measure neutralizing antibodies against rHPIV-3 CI-1-EGFP. Whole white blood cells were run on a flow cytometer (FACSLyric; BD) to count EGFP⁺ cells. Since we could not detect HPIV-3 transmission to the contact animal after 12 days of cohousing (14 dpi, absence of transmission demonstrated by negative RT-qPCR and no seroconversion), contact animals were inoculated with 1 \times 10⁶ TCID₅₀ i.n. (225 μ l per nostril) and i.t. (3.5 mL). Ferrets were euthanized at 3 dpi (n = 1), 4 dpi (n = 2), 5 dpi (n = 1), or 21 dpi (n = 4) via exsanguination following anesthesia. In 4 ferrets that were inoculated i.n., a temperature probe was implanted intraperitoneally to measure body temperature over the course of the experiment. All animal handling was performed under anesthesia using ketamine and medetomidine (100 mg/kg of body weight and 10 mg/kg, respectively).

At necropsy the respiratory tract was sampled. We obtained BAL fluid as well as trachea, lung, TB-LN tissues, and whole heads for further analysis. The lungs were either inflated with agarose (4 % [wt/vol] low-melting-point agarose) to prepare lung slices to screen for EGFP⁺ cells and perform counter staining with Hoechst (1:10.000) (79) or with formalin to screen for EGFP⁺ cells as well as lesions with light microscopy. The nasal concha, nasal septum, and tracheal rings were directly screened for fluorescence on a confocal laser scanning microscope (Zeiss LSM700). The TB-LN and BAL fluid were disrupted to generate single-cell suspensions and acquired on a flow cytometer (FACSLyric; BD). Both the supernatant fluid and the BAL cells were used for infectious virus isolation on AO at ALI. All tissues (whole head, septum, concha, TB-LN, trachea, and formalin-inflated lungs) were stored in formalin for histology.

RNA isolation and RT-qPCR on throat and nose swabs. From the throat and nose swabs viral RNA was isolated as described previously (59). RNA was directly used for RT-qPCR using primers and probes for HPIV-3 (80).

IHC and dual indirect immunofluorescence assay of formalin-fixed tissues and cells. Lungs, concha, and lymph nodes were stored in formalin and directly embedded in paraffin as described previously (67). Whole heads, nasal septa, and trachea were decalcified in 10% (wt/vol) EDTA for at least 4 weeks before paraffin embedding. Thin sections (3 μ m) were prepared from the formalin-fixed, paraffin-embedded tissues and stained using hematoxylin and eosin. rHPIV-3 CI-1-EGFP distribution and tropism in the whole heads, nasal septa, concha, TB-LN, and lungs was assessed by immunohistochemistry using a polyclonal rabbit anti-GFP antibody as described previously (67, 81). The human and ferret AO were fixed in 4% paraformaldehyde and stained with antibodies for ZO-1, acetylated α -tubulin, and with Hoechst as described previously (75).

Detection of HPIV-3-EGFP neutralizing antibodies. Virus neutralizing antibodies at -4, 0, 7, 14, and 21 dpi were detected by an endpoint titration assay. Triplicates of ferret sera were incubated with 100 TCID₅₀ rHPIV-3 CI-1-EGFP in a 2-fold dilution series starting at a concentration of 1:8 for 2 h at 37°C. The virus-serum mixture was added to Vero cells and incubated for 2 to 3 days at 37°C and 5% (vol/vol) CO₂. Green fluorescence was used as a readout to determine the minimal serum concentration required to inhibit viral replication (59). Additionally, a selection of samples and serum dilutions was overlaid on AO to confirm virus neutralization in primary cells.

ACKNOWLEDGMENTS

This work was supported by National Institute of Allergy and Infectious Diseases (NIAID), NIH, grant R01 Al114736 to A.M.

We acknowledge Ingeborg van Middelkoop-van den Berg, Vincent Vaes, Rianne van Hulst, and Dennis de Meulder for help with animal experiments and Sander van Boheemen for next-generation sequencing of viral stocks.

REFERENCES

- Nair H, Nokes DJ, Gessner BD, Dherani M, Madhi SA, Singleton RJ, O'Brien KL, Roca A, Wright PF, Bruce N, Chandran A, Theodoratou E, Sutanto A, Sedyaningsih ER, Ngama M, Munywoki PK, Kartasasmita C, Simões EA, Rudan I, Weber MW, Campbell H. 2010. Global burden of acute lower respiratory infections due to respiratory syncytial virus in young children: a systematic review and meta-analysis. Lancet (London, England) 375: 1545–1555. https://doi.org/10.1016/S0140-6736(10)60206-1.
- 2. Wang X, Li Y, Deloria-Knoll M, Madhi SA, Cohen C, Arguelles VL, Basnet S, Bassat Q, Brooks WA, Echavarria M, Fasce RA, Gentile A, Goswami D, Homaira N, Howie SRC, Kotloff KL, Khuri-Bulos N, Krishnan A, Lucero MG, Lupisan S, Mathisen M, McLean KA, Mira-Iglesias A, Moraleda C, Okamoto M, Oshitani H, O'Brien KL, Owor BE, Rasmussen ZA, Rath BA, Salimi V, Sawatwong P, Scott JAG, Simões EAF, Sotomayor V, Thea DM, Treurnicht FK, Yoshida L-M, Zar HJ, Campbell H, Nair H. 2021. Global burden of acute lower respiratory infection associated with human parainfluenza virus in children younger than 5 years for 2018: a systematic review and meta-analysis. Lancet Glob Heal 9:e1077–e1087. https://doi.org/10.1016/S2214 -109X(21)00218-7.
- Glezen W, Greenberg S, Atmar R, Piedra P, Couch R. 2000. Impact of respiratory virus infections on persons with chronic underlying conditions. JAMA 283:499–505. https://doi.org/10.1001/jama.283.4.499.
- Whimbey E, Englund JA, Couch RB. 1997. Community respiratory virus infections in immunocompromised patients with cancer. Am J Med 102: 10. https://doi.org/10.1016/s0002-9343(97)80004-6.
- Williams JV, Harris PA, Tollefson SJ, Halburnt-Rush LL, Pingsterhaus JM, Edwards KM, Wright PF, Crowe JE, Jr. 2004. Human metapneumovirus and lower respiratory tract disease in otherwise healthy infants and children. N Engl J Med 350:443–450. https://doi.org/10.1056/NEJMoa025472.
- Miller EK, Lu X, Erdman DD, Poehling KA, Zhu Y, Griffin MR, Hartert TV, Anderson LJ, Weinberg GA, Hall CB, Iwane MK, Edwards KM, New Vaccine Surveillance Network. 2007. Rhinovirus-associated hospitalizations in young children. J Infect Dis 195:773–781. https://doi.org/10.1086/511821.
- Henrickson KJ, Hoover S, Kehl KS, Hua W. 2004. National disease burden of respiratory viruses detected in children by polymerase chain reaction. Pediatr Infect Dis J 23:S11–S18. https://doi.org/10.1097/01.inf.0000108188 .37237.48.
- Weinberg GA, Hall CB, Iwane MK, Poehling KA, Edwards KM, Griffin MR, Staat MA, Curns AT, Erdman DD, Szilagyi PG. 2009. Parainfluenza virus infection of young children: estimates of the population-based burden of hospitalization. J Pediatr 154:694–699. https://doi.org/10.1016/j.jpeds.2008 .11.034.
- Frost HM, Robinson CC, Dominguez SR. 2014. Epidemiology and clinical presentation of parainfluenza type 4 in children: a 3-year comparative study to parainfluenza types 1–3. J Infect Dis 209:695–702. https://doi .org/10.1093/infdis/jit552.
- Fm P, Martin ET, Kuypers J, Englund JA. 2011. A prospective study of parainfluenza virus type 4 infections in children attending daycare. Pediatr Infect Dis J 30:716–718. https://doi.org/10.1097/INF.0b013e3182113989.
- Edwards KM, Zhu Y, Griffin MR, Weinberg GA, Hall CB, Szilagyi PG, Staat MA, Iwane M, Prill MM, Williams JV, New Vaccine Surveillance Network.

2013. Burden of human metapneumovirus infection in young children. N Engl J Med 368:633–643. https://doi.org/10.1056/NEJMoa1204630.

- Russell CJ, Simões EAF, Hurwitz JL. 2018. Vaccines for the paramyxoviruses and pneumoviruses: successes, candidates, and hurdles. Viral Immunol 31:133–141. https://doi.org/10.1089/vim.2017.0137.
- Karron RA, Makhene M, Gay K, Wilson MH, Lou Clements M, Murphy BR. 1996. Evaluation of a live attenuated bovine parainfluenza type 3 vaccine in two- to six-month-old infants. Pediatr Infect Dis J 15:650–654. https:// doi.org/10.1097/00006454-199608000-00003.
- Schmidt AC, Schaap-Nutt A, Bartlett EJ, Schomacker H, Boonyaratanakornkit J, Karron RA, Collins PL. 2011. Progress in the development of human parainfluenza virus vaccines. Expert Rev Respir Med 5:515–526. https://doi.org/ 10.1586/ers.11.32.
- 15. Liang B, Matsuoka Y, Le Nouën C, Liu X, Herbert R, Swerczek J, Santos C, Paneru M, Collins PL, Buchholz UJ, Munir S. 2020. A parainfluenza virus vector expressing the respiratory syncytial virus (RSV) prefusion F protein is more effective than RSV for boosting a primary immunization with RSV. J Virol 95:e01512-20. https://doi.org/10.1128/JVI.01512-20.
- 16. Karron RA, Ruth A, Belshe R, Wright P, Thumar B, Burns B, Newman F, Cannon J, Thompson J, Tsai T, Paschalis M, Wu S-L, Hackell M, Murphy B, Tatem J. 2003. A live human parainfluenza type 3 virus vaccine is attenuated and immunogenic in young infants. Pediatr Infect Dis J 22:394–405. https://doi.org/10.1097/01.inf.0000066244.31769.83.
- 17. Belshe RB, Newman FK, Tsai TF, Karron RA, Reisinger K, Roberton D, Marshall H, Schwartz R, King J, Henderson FW, Rodriguez W, Severs JM, Wright PF, Keyserling H, Weinberg GA, Bromberg K, Loh R, Sly P, McIntyre P, Ziegler JB, Hackell J, Deatly A, Georgiu A, Paschalis M, Wu SL, Tatem JM, Murphy B, Anderson E. 2004. Phase 2 evaluation of parainfluenza type 3 cold passage mutant 45 live attenuated vaccine in healthy children 6-18 months old. J Infect Dis 189:462–470. https://doi.org/10.1086/381184.
- Belshe RB, Newman FK, Anderson EL, Wright PF, Karron RA, Tollefson S, Henderson FW, Meissner HC, Madhi S, Roberton D, Marshall H, Loh R, Sly P, Murphy B, Tatem JM, Randolph V, Hackell J, Gruber W, Tsai TF. 2004. Evaluation of combined live, attenuated respiratory syncytial virus and parainfluenza 3 virus vaccines in infants and young children. J Infect Dis 190:2096–2103. https://doi.org/10.1086/425981.
- Greenberg DP, Walker RE, Lee MS, Reisinger KS, Ward JI, Yogev R, Blatter MM, Yeh SH, Karron RA, Sangli C, Eubank L, Coelingh KL, Cordova JM, August MJ, Mehta HB, Chen W, Mendelman PM. 2005. A bovine parainfluenza virus type 3 vaccine is safe and immunogenic in early infancy. J Infect Dis 191:1116–1122. https://doi.org/10.1086/428092.
- Madhi SA, Cutland C, Zhu Y, Hackell JG, Newman F, Blackburn N, Murphy BR, Belshe RB, Karron RA, Deatly AM, Gruber WC, Bernstein DI, Wright PF. 2006. Transmissibility, infectivity and immunogenicity of a live human parainfluenza type 3 virus vaccine (HPIV3cp45) among susceptible infants and toddlers. Vaccine 24:2432–2439. https://doi.org/10.1016/j.vaccine .2005.12.002.
- Karron RA, Thumar B, Schappell E, Surman S, Murphy BR, Collins PL, Schmidt AC. 2012. Evaluation of two chimeric bovine-human parainfluenza virus type 3 vaccines in infants and young children. Vaccine 30: 3975–3981. https://doi.org/10.1016/j.vaccine.2011.12.022.

- Bernstein DI, Falloon J, Yi T. 2011. A randomized, double-blind, placebocontrolled, phase 1/2a study of the safety and immunogenicity of a live, attenuated human parainfluenza virus type 3 vaccine in healthy infants. Vaccine 29:7042–7048. https://doi.org/10.1016/j.vaccine.2011.07.031.
- 23. Yang CF, Wang CK, Malkin E, Schickli JH, Shambaugh C, Zuo F, Galinski MS, Dubovsky F, Tang RS. 2013. Implication of respiratory syncytial virus (RSV) F transgene sequence heterogeneity observed in phase 1 evaluation of MEDI-534, a live attenuated parainfluenza type 3 vectored RSV vaccine. Vaccine 31:2822–2827. https://doi.org/10.1016/j.vaccine.2013.04.006.
- 24. Bjornson CL, Johnson DW. 2008. Croup. Lancet 371:329–339. https://doi .org/10.1016/S0140-6736(08)60170-1.
- Schomacker H, Schaap-Nutt A, Collins PL, Schmidt AC. 2012. Pathogenesis of acute respiratory illness caused by human parainfluenza viruses. Curr Opin Virol 2:294–299. https://doi.org/10.1016/j.coviro.2012.02.001.
- 26. Englund JA, Karron RA, Cunningham CK, La Russa P, Melvin A, Yogev R, Handelsman E, Siberry GK, Thumar B, Schappell E, Bull CV, Chu HY, Schaap-Nutt A, Buchholz U, Collins PL, Schmidt AC, Melvin AJ, Marillo L, Petzold E, Sato P, Thomas J, Dragavon J, International Maternal Pediatric Adolescent AIDS Clinical Trials (IMPAACT) P1096 Study Group. 2013. Safety and infectivity of two doses of live-attenuated recombinant coldpassaged human parainfluenza type 3 virus vaccine rHPIV3cp45 in HPIV3seronegative young children. Vaccine 31:5706–5712. https://doi.org/10 .1016/j.vaccine.2013.09.046.
- 27. Van Asten L, Van Den Wijngaard C, Van Pelt W, Van De Kassteele J, Meijer A, Van Der Hoek W, Kretzschmar M, Koopmans M. 2012. Mortality attributable to 9 common infections: significant effect of influenza A, respiratory syncytial virus, influenza B, norovirus, and parainfluenza in elderly persons. J Infect Dis 206:628–639. https://doi.org/10.1093/infdis/jis415.
- Loughlin GM, Moscona A. 2006. The cell biology of acute childhood respiratory disease: therapeutic implications. Pediatr Clin North Am 53: 929–959. https://doi.org/10.1016/j.pcl.2006.08.004.
- Moscona A. 2005. Entry of parainfluenza virus into cells as a target for interrupting childhood respiratory disease. J Clin Invest 115:1688–1698. https://doi.org/10.1172/JCl25669.
- Ansari S, Springthorpe V, Sattar S, Rivard S, Rahman M. 1991. Potential role of hands in the spread of respiratory viral infections: studies with human parainfluenza virus 3 and rhinovirus 14. J Clin Microbiol 29: 2115–2119. https://doi.org/10.1128/jcm.29.10.2115-2119.1991.
- Civljak R, Kosutic-Gulija T, Slovic A, Huljev E, Turcic N, Mestrovic T, Vranes J, Ljubin-Sternak S. 2019. An outbreak of human parainfluenza virus 3 (phylogenetic subcluster C5) infection among adults at a residential care facility for the disabled in Croatia, 2018. Intervirology 62:174–181. https://doi.org/10.1159/000503630.
- Cortez KK, Erdman DD, Peret TCT, Gill VJ, Childs R, Barrett JA, Bennett JE. 2001. Outbreak of human parainfluenza virus 3 infections in a hematopoietic stem cell transplant population. J Infect Dis 184:1093–1097. https:// doi.org/10.1086/322041.
- Fontana L, Strasfeld L. 2019. Respiratory virus infections of the stem cell transplant recipient and the hematologic malignancy patient. Infect Dis Clin North Am 33:523–544. https://doi.org/10.1016/j.idc.2019.02.004.
- 34. Lo MS, Lee GM, Gunawardane N, Burchett SK, Lachenauer CS, Lehmann LE. 2013. The impact of RSV, adenovirus, influenza, and parainfluenza infection in pediatric patients receiving stem cell transplant, solid organ transplant, or cancer chemotherapy. Pediatr Transplant 17:133–143. https://doi.org/10 .1111/petr.12022.
- Nichols WG, Corey L, Gooley T, Davis C, Boeckh M. 2001. Parainfluenza virus infections after hematopoietic stem cell transplantation: risk factors, response to antiviral therapy, and effect on transplant outcome. Blood 98:573–578. https://doi.org/10.1182/blood.v98.3.573.
- Jackson GG, Muldoon RL. 1973. Viruses causing common respiratory infection in man. IV. Reoviruses and adenoviruses. J Infect Dis 128: 811–866. https://doi.org/10.1093/infdis/128.6.811.
- Branche AR, Falsey AR. 2016. Respiratory Viral infections: parainfluenza virus infection. Semin Respir Crit Care Med 37:538–554. https://doi.org/10 .1055/s-0036-1584798.
- Porter D, Prince G, Hemming V, Porter H. 1991. Pathogenesis of human parainfluenza virus 3 infection in two species of cotton rats: Sigmodon hispidus develops bronchiolitis, while Sigmodon fulviventer develops interstitial pneumonia. J Virol 65:103–111. https://doi.org/10.1128/JVI.65.1 .103-111.1991.
- Palermo LM, Uppal M, Skrabanek L, Zumbo P, Germer S, Toussaint NC, Rima BK, Huey D, Niewiesk S, Porotto M, Moscona A. 2016. Features of circulating parainfluenza virus required for growth in human airway. mBio 7:e00235. https://doi.org/10.1128/mBio.00235-16.

- Greninger AL, Rybkina K, Lin MJ, Drew-Bear J, Marcink TC, Shean RC, Makhsous N, Boeckh M, Harder O, Bovier F, Burstein SR, Niewiesk S, Rima BK, Porotto M, Moscona A. 2021. Human parainfluenza virus evolution during lung infection of immunocompromised individuals promotes viral persistence. J Clin Invest 131:e150506. https://doi.org/10.1172/JCI150506.
- Iketani S, Shean RC, Ferren M, Makhsous N, Aquino DB, Des Georges A, Rima B, Mathieu C, Porotto M, Moscona A, Greninger AL. 2018. Viral entry properties required for fitness in humans are lost through rapid genomic change during viral isolation. mBio 9:e00898-18. https://doi.org/10.1128/ mBio.00898-18.
- Palmer SG, DeVito I, Jenkins SG, Niewiesk S, Porotto M, Moscona A. 2014. Circulating clinical strains of human parainfluenza virus reveal viral entry requirements for in vivo infection. J Virol 88:13495–13502. https://doi .org/10.1128/JVI.01965-14.
- Porotto M, Ferren M, Chen Y-W, Siu Y, Makhsous N, Rima B, Briese T, Greninger AL, Snoeck H-W, Moscona A. 2019. Authentic modeling of human respiratory virus infection in human pluripotent stem cell-derived lung organoids. mBio 10:e00723-19. https://doi.org/10.1128/mBio.00723-19.
- 44. Palermo LM, Porotto M, Yokoyama CC, Palmer SG, Mungall BA, Greengard O, Niewiesk S, Moscona A. 2009. Human parainfluenza virus infection of the airway epithelium: viral hemagglutinin-neuraminidase regulates fusion protein activation and modulates infectivity. J Virol 83:6900–6908. https://doi.org/10.1128/JVI.00475-09.
- 45. Xu R, Palmer SG, Porotto M, Palermo LM, Niewiesk S, Wilson IA, Moscona A. 2013. Interaction between the hemagglutinin-neuraminidase and fusion glycoproteins of human parainfluenza virus type III regulates viral growth in vivo. mBio 4:e00803-13. https://doi.org/10.1128/mBio.00803-13.
- 46. Zhang L, Bukreyev A, Thompson CI, Watson B, Peeples ME, Collins PL, Pickles RJ. 2005. Infection of ciliated cells by human parainfluenza virus type 3 in an in vitro model of human airway epithelium. J Virol 79: 1113–1124. https://doi.org/10.1128/JVI.79.2.1113-1124.2005.
- Henrickson KJ. 2003. Parainfluenza viruses. Clin Microbiol Rev 16: 242–264. https://doi.org/10.1128/CMR.16.2.242-264.2003.
- Green MG, Huey D, Niewiesk S. 2013. The cotton rat (Sigmodon hispidus) as an animal model for respiratory tract infections with human pathogens. Lab Anim (NY) 42:170–176. https://doi.org/10.1038/laban.188.
- Niewiesk S. 2009. Current animal models: cotton rat animal model. Curr Top Microbiol Immunol 330:89–110. https://doi.org/10.1007/978-3-540 -70617-5_5.
- Johnson D, Green R. 1973. Viremia during parainfluenza type 3 virus infection of hamsters. Proc Soc Exp Biol Med 144:745–748. https://doi.org/10 .3181/00379727-144-37673.
- Mascoli C, Metzgar D, Larson E, Fuscaldo A, Gower T. 1975. An animal model for studying infection and immunity to and attenuation of human parainfluenza viruses. Dev Biol Stand 28:414–421.
- Mascoli C, Gower T, Capilupo F, Metzgar D. 1976. Further studies on the neonatal ferret model of infection and immunity to and attenuation of human parainfluenza viruses. Dev Biol Stand 33:384–390.
- Ottolini MG, Porter DD, Blanco JCG, Prince GA. 2002. A cotton rat model of human parainfluenza 3 laryngotracheitis: virus growth, pathology, and therapy. J Infect Dis 186:1713–1717. https://doi.org/10.1086/345834.
- Murphy T, Dubovi E, Clyde W. 1981. The cotton rat as an experimental model of human parainfluenza virus type 3 disease. Exp Lung Res 2: 97–109. https://doi.org/10.3109/01902148109052306.
- Durbin AP, Elkins WR, Murphy BR. 2000. African green monkeys provide a useful nonhuman primate model for the study of human parainfluenza virus types-1, -2, and -3 infection. Vaccine 18:2462–2469. https://doi.org/ 10.1016/s0264-410x(99)00575-7.
- Prince GA, Ottolini MG, Moscona A. 2001. Contribution of the human parainfluenza virus type 3 HN-receptor interaction to pathogenesis in vivo. J Virol 75:12446–12451. https://doi.org/10.1128/JVI.75.24.12446-12451.2001.
- Blomqvist GAM, Martin K, Morein B. 2002. Transmission pattern of parainfluenza 3 virus in guinea pig breeding herds. Contemp Top Lab Anim Sci 41:53–57.
- Enkirch T, von Messling V. 2015. Ferret models of viral pathogenesis. Virology 479–480:259–270. https://doi.org/10.1016/j.virol.2015.03.017.
- de Vries RD, Schmitz KS, Bovier FT, Predella C, Khao J, Noack D, Haagmans BL, Herfst S, Stearns KN, Drew-Bear J, Biswas S, Rockx B, McGill G, Dorrello NV, Gellman SH, Alabi CA, de Swart RL, Moscona A, Porotto M. 2021. Intranasal fusion inhibitory lipopeptide prevents direct-contact SARS-CoV-2 transmission in ferrets. Science 371:1379–1382. https://doi.org/10.1126/ science.abf4896.
- 60. Stittelaar KJ, de Waal L, van Amerongen G, Veldhuis Kroeze EJB, Fraaij PLA, van Baalen CA, van Kampen JJA, van der Vries E, Osterhaus ADME,

de Swart RL. 2016. Ferrets as a novel animal model for studying human respiratory syncytial virus infections in immunocompetent and immunocompromised hosts. Viruses 8:168. https://doi.org/10.3390/v8060168.

- 61. Lakdawala SS, Jayaraman A, Halpin RA, Lamirande EW, Shih AR, Stockwell TB, Lin X, Simenauer A, Hanson CT, Vogel L, Paskel M, Minai M, Moore I, Orandle M, Das SR, Wentworth DE, Sasisekharan R, Subbarao K. 2015. The soft palate is an important site of adaptation for transmissible influenza viruses. Nat 526:122–125. https://doi.org/10.1038/nature15379.
- 62. Kim Y-I, Yu K-M, Koh J-Y, Kim E-H, Kim S-M, Kim EJ, Casel MA, Rollon R, Jang S-G, Song M-S, Park S-J, Jeong HW, Kim E-G, Lee O-J, Choi Y, Lee S-A, Park S-H, Jung JU, Choi YK. 2021. Age-dependent pathogenic characteristics of SARS-CoV-2 infection in ferrets. Nat Commun 13:21. https://doi .org/10.1038/s41467-021-27717-3.
- 63. Chen YW, Huang SX, De Carvalho ALRT, Ho SH, Islam MN, Volpi S, Notarangelo LD, Ciancanelli M, Casanova JL, Bhattacharya J, Liang AF, Palermo LM, Porotto M, Moscona A, Snoeck HW. 2017. A three-dimensional model of human lung development and disease from pluripotent stem cells. Nat Cell Biol 19:542–549. https://doi.org/10.1038/ncb3510.
- Klingenstein M, Klingenstein S, Neckel PH, Mack AF, Wagner AP, Kleger A, Liebau S, Milazzo A. 2020. Evidence of SARS-CoV2 entry protein ACE2 in the human nose and olfactory bulb. Cells Tissues Organs 209:155–164. https://doi.org/10.1159/000513040.
- 65. Ye Q, Zhou J, He Q, Li RT, Yang G, Zhang Y, Wu SJ, Chen Q, Shi JH, Zhang RR, Zhu HM, Qiu HY, Zhang T, Deng YQ, Li XF, Liu JF, Xu P, Yang X, Qin CF. 2021. SARS-CoV-2 infection in the mouse olfactory system. Cell Discov 7: 1–13. https://doi.org/10.1038/s41421-021-00290-1.
- Bryche B, Frétaud M, Saint-Albin Deliot A, Galloux M, Sedano L, Langevin C, Descamps D, Rameix-Welti MA, Eléouët JF, Le Goffic R, Meunier N. 2020. Respiratory syncytial virus tropism for olfactory sensory neurons in mice. J Neurochem 155:137–153. https://doi.org/10.1111/jnc.14936.
- 67. Rijsbergen LC, Rennick LJ, Laksono BM, van Run PRWA, Kuiken T, Duprex WP, de Swart RL, de Vries RD. 2020. In vivo comparison of a laboratory-adapted and clinical-isolate-based recombinant human respiratory syncytial virus. J Gen Virol 101:1037–1046. https://doi.org/10.1099/jgv.0.001468.
- 68. Ryan KA, Bewley KR, Fotheringham SA, Slack GS, Brown P, Hall Y, Wand NI, Marriott AC, Cavell BE, Tree JA, Allen L, Aram MJ, Bean TJ, Brunt E, Buttigieg KR, Carter DP, Cobb R, Coombes NS, Findlay-Wilson SJ, Godwin KJ, Gooch KE, Gouriet J, Halkerston R, Harris DJ, Hender TH, Humphries HE, Hunter L, Ho CMK, Kennard CL, Leung S, Longet S, Ngabo D, Osman KL, Paterson J, Penn EJ, Pullan ST, Rayner E, Skinner O, Steeds K, Taylor I, Tipton T, Thomas S, Turner C, Watson RJ, Wiblin NR, Charlton S, Hallis B, Hiscox JA, Funnell S, Dennis MJ, Whittaker CJ, et al. 2021. Dose-dependent response to infection with SARS-CoV-2 in the ferret model and evidence of protective immunity. Nat Commun 12:1–13. https://doi.org/10.1038/s41467-020-20439-y.
- de Waal L, Smits SL, Veldhuis Kroeze EJB, van Amerongen G, Pohl MO, Osterhaus ADME, Stittelaar KJ. 2018. Transmission of human respiratory syncytial virus in the immunocompromised ferret model. Viruses 10:18. https://doi.org/10.3390/v10010018.
- van der Vries E, Stittelaar KJ, van Amerongen G, Veldhuis Kroeze EJB, de Waal L, Fraaij PLA, Meesters RJ, Luider TM, van der Nagel B, Koch B, Vulto AG, Schutten M, Osterhaus ADME. 2013. Prolonged influenza virus shedding and emergence of antiviral resistance in immunocompromised patients and ferrets. PLoS Pathog 9:e1003343. https://doi.org/10.1371/journal.ppat .1003343.

- Roosenhoff R, Van Der Vries E, Van Der Linden A, Van Amerongen G, Stittelaar KJ, Smits SL, Schutten M, Fouchier RAM. 2018. Influenza A/H3N2 virus infection in immunocompromised ferrets and emergence of antiviral resistance. PLoS One 13:e0200849. https://doi.org/10.1371/journal.pone .0200849.
- Russell CD, Unger SA, Walton M, Schwarze J. 2017. The human immune response to respiratory syncytial virus infection. Clin Microbiol Rev 30: 481–502. https://doi.org/10.1128/CMR.00090-16.
- 73. Yang G, Li S, Blackmon S, Ye J, Bradley KC, Cooley J, Smith D, Hanson L, Cardona C, Steinhauer DA, Webby R, Liao M, Wan XF. 2013. Mutation tryptophan to leucine at position 222 of haemagglutinin could facilitate H3N2 influenza A virus infection in dogs. J Gen Virol 94:2599–2608. https://doi.org/10.1099/vir.0.054692-0.
- Reed LJ, Muench H. 1938. A simple method of estimating fifty per cent endpoints. Am J Hyg 27:493–497. https://doi.org/10.1093/oxfordjournals .aje.a118408.
- 75. Rijsbergen LC, Lamers MM, Comvalius AD, Koutstaal RW, Schipper D, Duprex WP, Haagmans BL, de Vries RD, de Swart RL. 2021. Human respiratory syncytial virus subgroup A and B infections in nasal, bronchial, smallairway, and organoid-derived respiratory cultures. mSphere 6:e00237-21. https://doi.org/10.1128/mSphere.00237-21.
- 76. Lamers MM, Beumer J, van der Vaart J, Knoops K, Puschhof J, Breugem TI, Ravelli RBG, Paul van Schayck J, Mykytyn AZ, Duimel HQ, van Donselaar E, Riesebosch S, Kuijpers HJH, Schipper D, van de Wetering WJ, de Graaf M, Koopmans M, Cuppen E, Peters PJ, Haagmans BL, Clevers H. 2020. SARS-CoV-2 productively infects human gut enterocytes. Science 369:50–54. https://doi.org/10.1126/science.abc1669.
- 77. Sachs N, Papaspyropoulos A, Zomer-van Ommen DD, Heo I, Böttinger L, Klay D, Weeber F, Huelsz-Prince G, lakobachvili N, Amatngalim GD, Ligt J, Hoeck A, Proost N, Viveen MC, Lyubimova A, Teeven L, Derakhshan S, Korving J, Begthel H, Dekkers JF, Kumawat K, Ramos E, Oosterhout MF, Offerhaus GJ, Wiener DJ, Olimpio EP, Dijkstra KK, Smit EF, Linden M, Jaksani S, Ven M, Jonkers J, Rios AC, Voest EE, Moorsel CH, Ent CK, Cuppen E, Oudenaarden A, Coenjaerts FE, Meyaard L, Bont LJ, Peters PJ, Tans SJ, Zon JS, Boj SF, Vries RG, Beekman JM, Clevers H. 2019. Long-term expanding human airway organoids for disease modeling. EMBO J 38:e100300. https://doi.org/10.15252/embj.2018100300.
- Schindelin J, Arganda-Carreras I, Frise E, Kaynig V, Longair M, Pietzsch T, Preibisch S, Rueden C, Saalfeld S, Schmid B, Tinevez JY, White DJ, Hartenstein V, Eliceiri K, Tomancak P, Cardona A. 2012. Fiji: an opensource platform for biological-image analysis. Nat Methods 9:676–682. https://doi.org/10.1038/nmeth.2019.
- de Vries RD, Rennick LJ, Duprex WP, de Swart RL. 2018. Paramyxovirus infections in ex vivo lung slice cultures of different host species. Methods Protoc 1:12. https://doi.org/10.3390/mps1020012.
- Hoek RAS, Paats MS, Pas SD, Bakker M, Hoogsteden HC, Boucher CAB, van der Eerden MM. 2013. Incidence of viral respiratory pathogens causing exacerbations in adult cystic fibrosis patients. Scand J Infect Dis 45:65–69. https://doi.org/10.3109/00365548.2012.708942.
- 81. de Vries RD, Ludlow M, de Jong A, Rennick LJ, Verburgh RJ, van Amerongen G, van Riel D, van Run PRWA, Herfst S, Kuiken T, Fouchier RAM, Osterhaus ADME, de Swart RL, Duprex WP. 2017. Delineating morbillivirus entry, dissemination and airborne transmission by studying in vivo competition of multicolor canine distemper viruses in ferrets. PLoS Pathog 13:e1006371. https://doi.org/10.1371/journal.ppat.1006371.