Case report

DOI: 10.3345/kjp.2011.54.3.137 Korean J Pediatr 2011;54(3):137-140



Testicular adrenal rest tumors in a patient with untreated congenital adrenal hyperplasia

Hye Young Jin, M.D.¹, Jin Ho Choi, M.D.¹, Gu Hwan Kim, M.D.², Chung Sik Lee, M.D.³, and Han Wook Yoo, M.D.^{1,2}

Division of Pediatric Endocrinology and Metabolism¹, Department of Pediatrics, Medical Genetics Clinic and Laboratory², Asan Medical Center Children's Hospital, University of Ulsan College of Medicine, Seoul, Korea Department of Pathology³, Chungnam National University Hospital, Chungnam National University College of Medicine, Daejeon, Korea

Received: 20 September 2010, Revised: 10 October 2010 Accepted: 29 October 2010 Corresponding author: Jin Ho Choi, M.D. Division of Pediatric Endocrinology and Metabolism, Department of Pediatrics, Asan Medical Center Children's Hospital, University of Ulsan College of Medicine, 388-1, Pungnap-dong, Songpa-gu, Seoul 138-736, Korea Tel: +82.2-3010-3388, Fax: +82.2-473-3725 E-mail: jhc@amc.seoul.kr

Copyright © 2011 by The Korean Pediatric Society

Testicular adrenal rest tumors (TARTs) are considered to be formed from aberrant adrenal tissue that has become hyperplastic because of elevated adrenocorticotropic hormone (ACTH) in male patients with congenital adrenal hyperplasia (CAH). A 6-year-old boy presented with testicular enlargement and pubic hair. He was diagnosed with CAH complicated by precocious puberty. However, he was not followed-up. At the age of 17, he visited the outpatient clinic because of testicular enlargement and short stature. His right and left testicles were 10×6 cm and 7.5×4.5 cm, respectively. His height was 155.1 cm (standard deviation score [SDS], -2.90). The diagnosis of CAH due to 21 hydroxylase deficiency was confirmed by mutation analysis of CYP21A2. Histological examination of the testes showed large, polygonal, eosinophilic cells with round nuclei and prominent nucleoli, which were suggestive of TARTs. He was treated with dexamethasone for 3 weeks and tumors regressed. Subsequently, dexamethasone was replaced by prednisolone and 9a-fludrocortisone; thereafter, the reduced testis size has been maintained.

Key words: Congenital adrenal hyperplasia, Testicular adrenal rest tumors, Precocious puberty, Child

This is an open-access article distributed under the terms of the Creative Commons Attribution Non-Commercial License (http://creativecommons.org/licenses/bync/3.0/) which permits unrestricted non-commercial use, distribution, and reproduction in any medium, provided the original work is properly cited.

Introduction

Congenital adrenal hyperplasia (CAH) is an autosomal recessively inherited disorder of adrenal steroid synthesis, in which glucocorticoid and mineralocorticoid deficiencies lead to a compensatory increase in adrenocorticotropic hormone (ACTH) secretion, which in turn causes adrenocortical hyperplasia and overproduction of intermediate metabolites and adrenal androgens¹⁾. Testicular adrenal rest tumors (TARTs) are important complications of CAH, resulting in infertility, and were first described in 1940²⁾. TARTs have been observed in 0–94% of CAH patients, dependent on patient selection and the method of tumor detection³⁾. TARTs are thought to arise from aberrant adrenal cells that migrate to the scrotum during the descent of the testes or from pluripotent stem cells in the testes⁴⁾. The growth of these cells in patients with CAH may be caused by the chronically elevated levels of ACTH or other, as yet unknown, growth promoting factors⁵⁾. In patients with CAH, poor compliance with treatment increases plasma ACTH levels, accelerating the development of TART. Although TARTs are usually benign, they may obstruct the seminiferous tubule, leading to possible gonadal dysfunction⁵⁾. Intensive glucocorticoid therapy, which suppresses ACTH secretion, leads to regression of the tumors. If glucocorticoid

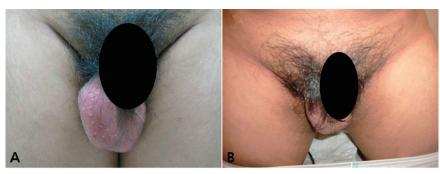

Fig. 1. Testicular examination before and after dexamethasone treatment. (A) Before treatment. Both testes were enlarged, with the right testis measuring 10×6 cm and the left testis measuring 7.5×4.5 cm. (B) After 3 weeks of dexamethasone therapy, the volume of each testis was 25 mL.

treatment is ineffective, however, surgical intervention should be considered. We describe here a patient with untreated CAH who presented with huge TARTs, which regressed with dexamethasone therapy.

Case report

A 2-month old boy was admitted to our primary clinic because of poor weight gain, hyponatremia, and hyperkalemia. Initially, he was thought to have electrolyte abnormalities caused by dehydration and discharged without an exact diagnosis. When he was 6 years old, he manifested voice change, acne, testicular enlargement, and premature pubarche. His height and weight were 124 cm (2.31 SDS) and 27 kg (2.63 SDS), respectively. The volume of each testis was 7 mL, the stretched penile length was 7 cm, and his bone age was 13 years by Greulich and Pyle's method, which was remarkably advanced for his chronological age. His serum 17-hydroxypregnenolone (17-OHP) and testosterone levels were elevated to 480 ng/mL (normal range: 0.32-3 ng/mL) and 2.0 ng/mL (normal range: 0.03-0.1 ng/mL), respectively. He was diagnosed with precocious puberty caused by CAH. He was treated with hydrocortisone (15 mg/m²/ day) and 9α -fludrocortisone (0.1 mg/day). However, he did not take medicine after 11 months of treatment. At age 17 years, he visited our outpatient clinic because of bilateral testicular enlargement and short stature. He was scheduled to be treated by surgical resection of testicular tumors because testicular biopsy demonstrated large, polygonal, and eosinophilic cells with round nuclei and prominent nucleoli, which are consistent findings with Leydig cell tumors (Fig. 2). His height and weight were 155.1 cm (-2.90 SDS) and 68 kg (0.49 SDS), respectively, and body mass index (BMI) was 30.2 (>97th percentile). He was normotensive (110/70 mmHg). His right and left testicles measured 10×6 cm, 7.5×4.5 cm, respectively (Fig. 1), with both being of firm consistency. His pubic hair Tanner stage was grade V. Gynecomastia and skin hyperpigmentation were noted. Radiography of left hand and wrist showed a closed epiphyseal plate.

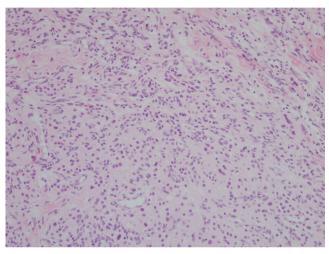

Fig 2. Histopathological examination of a testicular biopsy sample. Large polygonal cells with abundant eosinophilic cytoplasm and separated by fibrous tissue strands were observed. No Reinke crystalloids were observed (Hematoxylin–eosin staining, ×200).

His serum 17-OHP concentration was 506.20 ng/mL (normal range: 0.32-3 ng/mL), ACTH level was 187.6 pg/mL (normal range: 2-49 pg/mL), plasma renin activity was 20.0 ng/mL/h (normal range: 0.4-8.8 ng/mL/h), and dehydroepiandrosterone sulfate (DHEA-S) level was 270.6 µg/dL (normal range: 30-555 µg/dL). He had an androstenedione level of 18.0 ng/mL (normal range: 0.57-1.5 ng/ mL), a luteinizing hormone (LH) concentration of 0.23 mIU/mL (normal range: 1.54-7.0 mIU/mL), a follicle-stimulating hormone (FSH) level of 1.6 mIU/mL (normal range: 1.54-7.0 mIU/mL) and a testosterone level of 6.13 ng/mL (normal range: 3.5-9.7 ng/mL). His serum sodium and potassium concentrations were 141 mmol/L and 4.1 mmol/L, respectively, and serum α -fetoprotein and β -hCG levels were 1.4 ng/mL (normal range <20 ng/mL) and 1.0 mIU/mL (normal range <5 mIU/mL), respectively. Abdominal computerized tomography revealed a 1.5 cm-sized adrenal adenoma on the left side and focal adrenal hyperplasia on the right side. Mutation analysis of CYP21A2 revealed a compound heterozygote, c.293-13A>G and c.1066C>T (p.R356W). To reduce the size of his tumors and to

improve his hormonal profile, he was prescribed ACTH suppressive therapy with dexamethasone (0.25 mg tid). After 3 weeks, the tumors markedly regressed. The volume of each testis estimated using a Prader orchidometer was 25 mL (Fig. 1). His serum 17-OHP and ACTH concentrations had decreased to 1.0 ng/mL and 9.4 pg/mL, respectively, and serum testosterone concentration was reduced to 0.05 ng/mL (normal range: 3.5–9.7 ng/mL). He was switched from dexamethasone to prednisolone (5 mg twice a day) for maintenance, which had no effect on the volume of his testes. Following the switch, 17-OHP concentration was 19.8 ng/mL, ACTH concentration was 45.3 pg/mL, plasma renin activity was 20.0 ng/mL/h, and testosterone level was 3.0 ng/mL.

Discussion

TARTs can be the first manifestation of CAH and have been reported in 18% of undiagnosed CAH patients²⁰. TARTs usually develop in untreated or inadequately treated patients with CAH because of chronically elevated ACTH levels. In addition, increased levels of LH during the pubertal period has been found to stimulate tumor growth by binding of LH to receptors located in tumor tissues. Therefore, TARTs are usually detected in adolescence and young adulthood, even in adequately treated patients.

TARTs are usually nodular, firm, well delineated, and separated by fibrous bands. Because of their histopathologic resemblance on microscopy, it is difficult to differentiate TARTs from Leydig cell tumors⁶⁾. Both tumors contain polygonal cells with abundant eosinophilic or granular cytoplasm in cord-like arrangements separated by dense fibrotic tissue⁴⁾. TARTs, however, never contain the cytoplasmic rod-like crystalloids termed Reinke crystals, a pathognomonic finding of Leydig cell tumors found in 20-40% of patients with the latter condition⁷⁾. Several clinical characteristics can be used to differentiate TARTs from Leydig cell tumors. For example, Leydig cell tumors can appear at any age, and only 3% are bilateral⁸⁾. In contrast, TARTs are more common during adolescence and young adulthood, and are usually bilateral⁹⁾. Thus, bilateral testicular masses in adolescents should be suspected of having TARTs with CAH although the histologic findings are consistent with Leydig cell tumors. TARTs are benign and reversible without surgical intervention if the tumors are found before stage IV by classification proposed by Claahsen-van der Grinten HL et al.³⁾. No cases of metastatic TARTs have been reported and tumors shrink after highdose glucocorticoid therapy²⁾. In our patient, TARTs could not be clearly differentiated from Leydig cell tumors histopathologically, but the marked reduction in testicular size following high-dose glucocorticoid therapy suggested that the tumors were TARTs,

not Leydig cell tumors. Although TARTs have no malignant features, they can cause severe testicular damage by compressing the seminiferous tubules. Chronic obstruction of the tubules has been found to cause peritubular fibrosis and tubular hyalinization, leading to irreversible testicular damage¹⁰. In addition to their mechanical effects, adrenal androgens produced by such tumors may be toxic to Leydig cells and germ cells¹¹. Therefore, early recognition and treatment is required for better prognosis. Because TARTs are located adjacent to the mediastinum testis, only tumors of >2 cm are detectable by palpation. To find small-sized tumors, ultrasonography should be performed in addition to regular digital palpation. Ultrasonography has been found to be as sensitive as magnetic resonance imaging in detecting small TARTs¹².

Several treatment modalities have been described that reduce tumor size and improve gonadal function. Because these tumors result from elevated ACTH concentration, intensive glucocorticoid therapy, which suppresses ACTH secretion and leads to regression of tumors, has been found effective. Dexamethasone has a longer half-life than has hydrocortisone (36 to 54 hours vs. 8 to 12 hours) and more effectively suppresses the hypothalamic-pituitary axis¹³⁾. If the tumors do not respond to dexamethasone, surgical intervention should be considered. Testis-sparing surgery is preferred for prepubertal tumors, with psychological and cosmetic advantages. However, in the case of longstanding tumors in patients with poorly controlled CAH, irreversible testicular damage may persist after surgery¹⁰⁾.

Molecular analysis of *CYP21A2* in our patient revealed mutations common in CAH of the salt-wasting type, but our patient had not shown any symptoms of adrenal crisis during childhood. This may have been because his TARTs had some features of adrenal cells because of the presence of *CYP11B1* and *CYP11B2* in tumor tissue¹⁴⁾. It is unusual to find a CAH patient of the salt-wasting type who in the absence of treatment, did not present with salt-wasting symptoms. Because TARTs may cause deterioration in semen production as well as testosterone secretion, semen analysis may help to evaluate gonadal function in adults. As poor compliance with medication can aggravate TARTs, patients should be regularly followed-up and controlled with appropriate medication, to prevent residual tumor regrowth.

In conclusion, early detection of TARTs is important in preventing irreversible testicular damage. Patients with CAH should be regularly examined by digital palpation and radiological methods such as ultrasonography, to detect small-sized tumors.

Acknowledgements

This study was supported by a grant (A080588) from the Korean Ministry of Health and Welfare.

References

- Speiser PW, White PC. Congenital adrenal hyperplasia. N Engl J Med 2003;349:776-88.
- 2) Stikkelbroeck NM, Otten BJ, Pasic A, Jager GJ, Sweep CG, Noordam K, et al. High prevalence of testicular adrenal rest tumors, impaired spermatogenesis, and Leydig cell failure in adolescent and adult males with congenital adrenal hyperplasia. J Clin Endocrinol Metab 2001; 86:5721-8.
- Claahsen-van der Grinten HL, Otten BJ, Stikkelbroeck MM, Sweep FC, Hermus AR. Testicular adrenal rest tumours in congenital adrenal hyperplasia. Best Pract Res Clin Endocrinol Metab 2009;23:209-20.
- Rich MA, Keating MA. Leydig cell tumors and tumors associated with congenital adrenal hyperplasia. Urol Clin North Am 2000;27:519-28.
- Claahsen-van der Grinten HL, Sweep FC, Blickman JG, Hermus AR, Otten BJ. Prevalence of testicular adrenal rest tumours in male children with congenital adrenal hyperplasia due to 21-hydroxylase deficiency. Eur J Endocrinol 2007;157:339-44.
- 6) Tiryaki T, Aycan Z, Hucumenoglu S, Atayurt H. Testis sparing surgery for steroid unresponsive testicular tumors of the congenital adrenal hyperplasia. Pediatr Surg Int 2005;21:853-5.

- Walker BR, Skoog SJ, Winslow BH, Canning DA, Tank ES. Testis sparing surgery for steroid unresponsive testicular tumors of the adrenogenital syndrome. J Urol 1997;157:1460-3.
- Leotta A, Lio SG. Bilateral interstitial cell tumor of the testis: a report of a case in an adult. Pathologica 1994;86:557-9.
- Battaglia M, Ditonno P, Palazzo S, Bettocchi C, Selvaggio O, Garofalo L, et al. Bilateral tumors of the testis in 21-alpha hydroxylase deficiency without adrenal hyperplasia. Urol Oncol 2005;23:178-80.
- Claahsen-van der Grinten HL, Otten BJ, Hermus AR, Sweep FC, Hulsbergen-van de Kaa CA. Testicular adrenal rest tumors in patients with congenital adrenal hyperplasia can cause severe testicular damage. Fertil Steril 2008;89:597-601.
- Murphy H, George C, de Kretser D, Judd S. Successful treatment with ICSI of infertility caused by azoospermia associated with adrenal rests in the testes: case report. Hum Reprod 2001;16:263-7.
- 12) Stikkelbroeck NM, Suliman HM, Otten BJ, Hermus AR, Blickman JG, Jager GJ. Testicular adrenal rest tumours in postpubertal males with congenital adrenal hyperplasia: sonographic and MR features. Eur Radiol 2003;13:1597-603.
- 13) Claahsen-van der Grinten HL, Otten BJ, Sweep FC, Hermus AR. Repeated successful induction of fertility after replacing hydrocortisone with dexamethasone in a patient with congenital adrenal hyperplasia and testicular adrenal rest tumors. Fertil Steril 2007;88:705.e5-8.
- 14) Martinez-Aguayo A, Rocha A, Rojas N, Garcia C, Parra R, Lagos M, et al. Testicular adrenal rest tumors and Leydig and Sertoli cell function in boys with classical congenital adrenal hyperplasia. J Clin Endocrinol Metab 2007;92:4583-9.