REVIEW ARTICLE



Diagnosis, treatment, and prevention of severe acute hepatitis of unknown etiology in children

Ying-Hu Chen¹ · Jin-Gan Lou² · Zi-Hao Yang³ · Qing-Jiang Chen⁴ · Chun-Zhen Hua¹ · Sheng Ye³ · Chen-Mei Zhang³ · Jie Chen² · Zong-Wei Huang⁴ · Jin-Dan Yu² · Zhi-Gang Gao⁴ · Qiang Shu⁴

Received: 28 May 2022 / Accepted: 6 June 2022 / Published online: 30 June 2022 © The Author(s) 2022

Abstract

Background Severe acute hepatitis of unknown etiology in children has recently exhibited a global trend of concentrated occurrence. This review aimed to summarize the current available information regarding the outbreak of severe acute hepatitis and introduce our hospital's previous experiences with the diagnosis and treatment of severe acute hepatitis for reference. **Data sources** Websites including the UK Health Security Agency, European Centre for Disease Prevention and Control,

CDC, WHO, and databases including PubMed/Medline, Cochrane Library, Embase and Web of Science were searched for articles on severe acute hepatitis in children.

Results As of May 26, 2022, a total of 650 cases have been reported in 33 countries; at least 38 (6%) children required liver transplantation, and nine (1%) died. Cases are predominantly aged between 3 and 5 years old, and there are no epidemio-logical links among them. The common manifestations are jaundice, vomiting and pale stools. Adenovirus tested positive in most cases, and SARS-CoV-2 and other viruses were detected in a few cases, but virus particles were not found in liver tissue. Adenovirus immunohistochemistry showed immunoreactivity in the intrasinusoidal lumen from some liver samples. The hierarchical treatment includes symptomatic and supportive therapy, management of coagulation disorders and hepatic encephalopathy, artificial liver support, and liver transplantation (approximately 6%–10% of cases require liver transplant). **Conclusions** The etiology of this severe acute hepatitis in children is not clear. The clinical features are severe acute hepatitis with significantly elevated liver enzymes. Clinicians need to be alert to children with hepatitis.

Keywords Acute Hepatitis · Diagnosis · Epidemiology · Pediatrics · Treatment

Zhi-Gang Gao ebwk@zju.edu.cn

Qiang Shu shuqiang@zju.edu.cn

- ¹ Infectious Disease Department, National Clinical Research Center for Child Health, Children's Hospital, Zhejiang University School of Medicine, Hangzhou 310052, China
- ² Gastroenterology Department, National Clinical Research Center for Child Health, Children's Hospital, Zhejiang University School of Medicine, Hangzhou 310052, China
- ³ PICU, National Clinical Research Center for Child Health, Children's Hospital, Zhejiang University School of Medicine, Hangzhou 310052, China
- ⁴ General Surgery Department, National Clinical Research Center for Child Health, Children's Hospital, Zhejiang University School of Medicine, Binsheng Road 3333, Hangzhou 310052, China

Introduction

In early April 2022, Marsh et al. reported five children with severe acute hepatitis of unknown etiology who were admitted to the Royal Hospital for Children, Glasgow, Scotland within March 2022 [1]. The number of cases has exceeded that of the whole year in previous years [1]. Meanwhile, 9 cases were retrospectively identified from October 2021 to February 2022 at a children's hospital in Alabama, USA [2]. As of April 18, 2022, the number of cases reported by 6 of the 24 countries around the world is at least 3 times higher than the annual average number of cases in the previous 5 years [3]. On April 23, the WHO reported 169 cases in Europe, America and Asia; 17 cases (10%) needed liver transplantation (LT), and at least one patient died [4]. As of May 26, 650 cases have been reported in 33 countries

[5], including 222 cases in Britain, 216 in the USA, 31 in Japan, 29 in Spain, 27 in Italy, 14 in Belgium, 14 in the Netherlands, and 12 in Israel. At least 38 (6%) children have required transplants, and nine (1%) deaths. No cases were reported in the Mainland of China until June 2, 2022.

The UK Health Security Agency (UKHSA), European Centre for Disease Prevention and Control, CDC and WHO have issued a warning and provided case definitions, investigation methods, reporting systems, prevention and control advice [3, 4, 6-8]. This review summarizes the current available information regarding the outbreak of severe acute hepatitis and introduces our hospital's previous experiences with the diagnosis and treatment of severe acute hepatitis for reference.

Epidemiological characteristics of reported cases

The reported cases have the following epidemiological characteristics [1, 5–7, 9]: (1) children who are healthy previously, aged from 1 month to 16 years old (predominantly 3–5 years), and mainly of White ethnicity; (2) no epidemiological link except for the first reported cases had a history of close contact; (3) no association with travel, family structure, parents' occupation, diet, water sources, potential exposure to animals or toxicants, or immunosuppression status, and (4) not related to COVID-19 vaccination.

Hypothesized etiologies

The etiologies of the current outbreak of severe acute hepatitis are still unknown and under investigation. All etiologies reported by the literature and listed here are still hypothesized and need to be further comprehensively studied.

Adenovirus infection

UKHSA indicated the leading hypotheses remaining to be involved in adenovirus. However, researchers are still continuing to investigate the potential role of other viruses [7]. Nucleic acids or adenovirus antibodies were detectable in most cases. UKHSA reported that adenovirus was detected in 75% of all 131 patients, and 27 (77%) of 35 cases were infected with adenovirus 41F [9]. Adenovirus 41F usually causes gastrointestinal infection with self-limited infection in children. Disseminated infection complicated with liver inflammation rarely occurs. Some serotypes of adenovirus can cause hepatitis in patients who have received LT or bone marrow transplantation or had ongoing chemotherapy for malignant tumors [10–12]. Adenovirus immunohistochemistry has shown immunoreactivity in the intrasinusoidal lumen from liver samples [7], indicating that immunologic injury induced by adenovirus might be associated with this disease. A novel variant adenovirus with abnormal susceptibility to the liver might be considered to cause viral hepatitis directly [7]; however, no adenovirus particles in the liver tissue were found [2].

SARS-CoV-2 infection

This outbreak occurred during the COVID-19 pandemic, and more patients were found in countries with a high burden of Omicron variant infection [13]. UKHSA reported that more than 10% of patients had SARS-CoV-2 infection on admission or prior to admission [9]. SARS-CoV-2 superantigen was supposed to be a causal mechanism of multisystem inflammatory syndrome in children [14, 15]. Both SARS-CoV-2 and adenovirus were detected in a few patients [7], and in these patients, adenovirus infection in the intestine might induce a SARS-CoV-2 superantigen reaction and cause immunopathological hepatitis [16].

Other virus or multivirus infection

Other viruses, occasionally two kinds of viruses, were detected in a few patients [7]. Based on metagenomic sequencing, adeno-associated virus 2 (AAV2) was detected in liver tissue or other samples collected from patients in several laboratories. UKHSA reported that when 19 specimens from 11 patients were detected, 9 samples from 8 patients had positive results for AAV2 [7, 9]. There are other possibilities that an unknown virus, or more than one kind of virus, may have infected the host and caused this disease [7, 9].

Others

A drug, toxin or environmental exposure should be investigated and ruled out [7, 9].

Clinical manifestations of reported cases

The clinical manifestations of reported cases are acute hepatitis with markedly increased aspartate transaminase (AST > 500 U/L) or alanine transaminase (ALT > 500 U/L). The disease tends to progress rapidly. The most common manifestations are jaundice (71%), vomiting (63%), and pale stools (50%). Most patients have gastrointestinal symptoms in the early stages, including diarrhea (45%), abdominal pain (42%), and nausea (31%). Some present with fever (31%) and respiratory symptoms (19%) [1, 3]. Hepatomegaly is common, but splenomegaly is rare. Hepatic encephalopathy may occur on admission [2].

Diagnosis

Based on the characteristics of the reported cases and our experiences in managing hepatitis in children. We recommend using the following modalities for diagnosis.

Laboratory tests

Whole blood, serum, respiratory secretions, feces, urine or other body fluid samples can be sampled according to pathogens, and metagenomic sequencing can be performed if available.

Blood ALT, AST, total bilirubin, direct bilirubin, albumin, glutamyltransferase, prothrombin time, activated partial thrombin time, international standardized ratio (INR), fibrinogen and serum ammonia might be tested to assess the severity. C-reactive protein, procalcitonin, blood gas electrolytes, cytokines, serum ferritin, blood glucose, renal function and myocardial enzymes are helpful for evaluating related complications [2, 17].

Hepatitis viruses A, B, C, D and E, adenovirus, Epstein–Barr virus, cytomegalovirus, SARS-CoV-2, enterovirus, human herpesvirus-6 and 7, parvovirus B19, herpes simplex virus types 1 and 2, etc. Bacteria: *Brucella* spp, *Bartonella henselae*, *Borrelia burgdorferi*, etc. Other pathogenic microorganisms included Mycoplasma pneumoniae, Chlamydia, Leptospirosis, Plasmodium, and Entamoeba. Anti-nuclear antibodies, autoimmune hepatitis antibodies, gamma globulins, etc.

Serum ceruloplasmin, blood genetic metabolic spectrum screening, urine organic acid, etc., and whole-exome and mitochondrial gene examination are feasible if available to exclude inborn errors of metabolism-related liver injury. Blood and urine samples can be analyzed by mass spectrometry to search for possible toxic substances.

Hematoxylin and eosin staining of liver samples, adenovirus immunohistochemistry, Epstein-bar encoding region in situ hybridization, PCR or metagenomic sequencing can be performed.

Imaging examinations

Abdominal ultrasonography and magnetic resonance imaging (MRI) examinations are performed to assess liver profile, size, and bile duct structure and to identify liver and vascular anatomy and abnormalities in preparation for LT. For patients with symptoms of hepatic encephalopathy, an electroencephalogram is feasible. If necessary, head computed tomography (CT) or MRI can be used to evaluate cerebral edema and exclude cerebrovascular accidents.

Diagnosis criteria and flow diagram

According to the case definition issued by the WHO on 23 April 2022 [4], Table 1 shows diagnostic criteria for acute hepatitis of unknown etiology in children. Fig. 1 shows the diagnostic flow diagram for reference. A diagnostic flowchart is shown in fig 1. AST aspartate transaminase, ALT alanine transaminase, PT prothrombin time, APTT activated partial thrombin time, INR international standardized ratio, CBC complete blood count, CRP, c-reactive protein, PCT procalcitonin, CK creatine kinase, CT computer tomography, MRI magnetic resonance imaging, EBV Epstein–Barr virus, CMV cytomegalovirus, HHV-6 human herpesvirus-6, HHV-7 human herpesvirus-7, HSV-1 herpes simplex virus type 1, HSV-2 herpes simplex virus type 2, ANA antinuclear antibody

Differential diagnosis

(1) *Acute viral hepatitis* Caused by hepatitis A-E virus, can be diagnosed by hepatitis virus serology and/or PCR test.

(2) Other infectious diseases ① Viruses: enterovirus, cytomegalovirus, Epstein–Barr virus, herpes simplex virus-1 and 2, human herpes virus-6 and 7, respiratory syncytial virus, parvovirus B19, influenza virus, human immunodeficiency virus, etc. [7, 9]; other pathogens: leptospirosis, plasmodium, amoeba, etc. Identification of pathogens should be based on epidemiological surveys, clinical manifestations and detection of pathogenic organisms.

(3) Medicine or toxicant-related hepatitis [18–20] Acetaminophen is the most common cause of drug-induced hepatitis in children. Nonacetaminophen drugs, such as antibiotics, antiepileptic drugs or herbal medicines, are also related to liver damage. A history of exposure to medicine or toxicants is an important clue to diagnose. A test for serum concentrations is helpful for confirmation of identification.

 Table 1
 Diagnostic criteria for acute hepatitis of unknown etiology in children [4]

- 1. Confirmed: not applicable at present;
- 2. Probable: child with acute hepatitis (non-Hepatitis A, B, C, D, and E virus infection^a) and serum transaminase (ALT or AST) > 500 IU/L, age ≤ 16 years old, since 1 October 2021
- 3. Epi-linked: A person of any age with acute hepatitis (non-Hepatitis A, B, C, D and E virus infection^a) who had close contact with the probable case since 1 October 2021

^aIf a patient is waiting for hepatitis A, B, C, D and E test results but meets other criteria, he can be reported and classified as "pending classification". Cases with other explanations for hepatitis are ruled out [4]

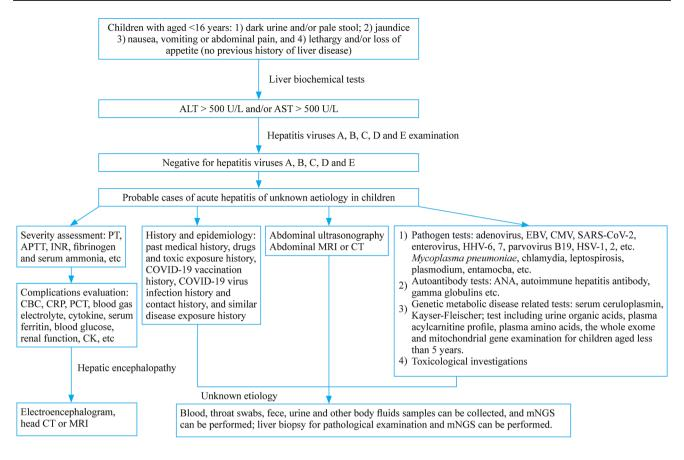

Fig. 1 A diagnostic flowchart for reference. AST aspartate transaminase, ALT alanine transaminase, PT prothrombin time, APTT activated partial thrombin time, INR international standardized ratio, CBC complete blood count, CRP, c-reactive protein, PCT procalcitonin, CK creatine

(4) Autoimmune diseases Autoimmune hepatitis (AIH) [21]: the characteristics of AIH include elevated serum transaminase, hypergammaglobulinemia, and the presence of autoantibodies. The histological feature of AIH is interfacial hepatitis dominated by infiltration of lymphocytes and plasma cells. Severe cases will quickly progress to cirrhosis and liver failure. Hemophagocytic lymphohistiocytosis (HLH) [22], including familial HLH and secondary HLH. Secondary HLH can be caused by infection, tumors and other factors. In addition to increased transaminases, the diagnosis of HLH includes high persistent fever, blood cytopenia, hepatosplenomegaly, elevated ferritin, coagulation dysfunction and hemophagocytosis in bone marrow.

(5) Secondary to underlying diseases Shock, cardiac insufficiency, drug-induced hypotension and sepsis can lead to ischemic liver disease for hepatic hypoperfusion [19]. Ischemic liver disease can also be identified in Budd-Chiari syndrome and hepatic veno-occlusive disease, and imaging examination is helpful for diagnosis.

kinase, *CT* computer tomography, *MRI* magnetic resonance imaging, *EBV* Epstein–Barr virus, *CMV* cytomegalovirus, *HHV-6* human herpesvirus-6, *HHV-7* human herpesvirus-7, *HSV-1* herpes simplex virus type 1, *HSV-2* herpes simplex virus type 2, *ANA* anti-nuclear antibody

Treatment

Information on treatment strategies is still lacking. The following treatment strategy is a comprehensive summary of the current literature combined with our hospital's experiences in managing children with severe hepatitis.

Symptomatic and supportive therapy

The mainstay of treatment for severe acute hepatitis of unknown etiology in children is supporting therapy [4], including adequate rest, avoiding excessive protein intake, and preventing complications. Patient consciousness, volume status, urine volume, blood electrolytes, liver function and coagulation function should be closely monitored during the entire treatment period, as should maintaining water, electrolyte and acid–base balance. Subsequent symptoms, such as hypovolemia, hypoproteinemia, gastrointestinal bleeding, infection, electrolyte imbalance, hypoglycemia, and constipation, should be actively treated to prevent serious complications, such as hepatic encephalopathy and hepatorenal syndrome.

Etiological therapy

To date, the etiology of severe acute hepatitis in children is still under investigation. For those positive for adenovirus infection, supportive care is mainly recommended. Although cidofovir has been reported to be effective against adenovirus in solid organ transplant recipients [23] and children with severe viremia [24], more studies are required to approve the benefits in immunecompetent individuals. Only case reports indicated the efficacy of ribavirin [25] for adenovirus infection.

Management of coagulation disorders

If acute liver failure (ALF) occurs, various factors, such as decreased coagulation factor synthesis, decreased hepatic thrombopoietin, and secondary bacterial infection, may lead to coagulation disorders [26]. Prothrombin activity (PTA) and INR can be used to evaluate coagulation function in clinical practice. Newer techniques, such as thromboelastography (TEG), are also recommended [27]. Currently, there are no blood transfusion guidelines for children with ALF. Mass transfusion of plasma during treatment will confuse the INR trend of ALF. Therefore, fresh frozen plasma or platelets are not recommended for prophylactic correction of coagulation abnormalities [28]. Vitamin K should be administered when combined with vitamin K deficiency [29]; the cryoprecipitate dosage can be adjusted according to the TEG value to keep fibrinogen in the normal range [30].

Management of hepatic encephalopathy

General treatment

The supine position was recommended, with the head of the bed raised by 20–30 °C, to avoid unnecessary interference. Assessment of hepatic encephalopathy grading should be performed regularly. For children with hepatic encephalopathy of grades III and IV, endotracheal intubation is recommended to protect the airway and control ventilation [31] to ensure effective ventilation and adequate oxygenation. Vasoactive drugs were used to maintain normal mean arterial pressure to ensure effective cerebral perfusion pressure. Mild hypothermia and prophylactic antiepileptic therapy have been used in adults to control cerebral edema, but studies in children are still lacking.

Serum ammonia-lowering therapy

Lactulose and lactitol can be taken orally to promote intestinal peristalsis and reduce the absorption of intestinal-derived ammonia and toxins [32]. According to the patient's internal environment, such as electrolytes and acid–base conditions, ammonia-lowering drugs such as arginine can be used, as appropriate [33].

Treatment for intracranial hypertension

Hypertonic saline, mannitol and furosemide are the main therapeutic drugs for reducing intracranial pressure. When using hypertonic saline, it is recommended to maintain serum sodium at 145–150 mmol/L [31]. Mannitol is often used to control a sharp rise in intracranial pressure. It is not recommended in renal failure, hypovolemia, serum osmolality > 320 mOsm/L [34], or prophylactic use.

Artificial liver support

Artificial liver support is an important therapy for ALF. The artificial liver support systems suitable for children include continuous blood purification, plasma exchange (PE), and molecular adsorption recycling systems. The timing of artificial liver therapy should be determined in combination with the pathophysiological characteristics of the patient's disease, the principle of the artificial liver model, and treatment goals. When liver failure is complicated by severe hyperbilirubinemia, sepsis, or multiple organ failure, early application can be considered [35]. As a transitional treatment modality before LT, artificial liver therapy is suitable for those patients with INR > 3, accompanied by more than one of the following conditions: hepatic encephalopathy of grade II or above, creatinine value > 3.5 mg/dL, and anuria (< 0.5 mL/kg/h) [36, 37]. PE can be used alone or in combination with other modalities in the treatment of ALF.

Liver transplantation

Some patients have a poor prognosis, and approximately 6–10% of them need LT [5, 38]. Urgent LT is necessary for children with ALF who experience no improvement or even continuous progress after active comprehensive medical treatment [2, 6, 17, 20]. Unfortunately, there are no well-defined and universally consistent indications for LT in ALF children. The following criteria were adopted by Nadalin S et al. [17, 37]: HE \geq grade III; INR > 2, or INR > 1.5 and associated with HE; bilirubin > 18 mg/dL; increased tendency to hypoglycemia; decreased liver size monitored by sonography (i.e., liver getting smaller because of necrosis). Irreversible serious neurologic damage, uncontrolled sepsis

and uncontrolled multiorgan failure are considered contraindications for LT.

Various transplantation techniques should be applied to shorten the waiting time as much as possible in cases of ALF. Cadaveric donor LT (whole, split or reduced-size), living donor LT and even domino transplantation are applicable LT techniques [39]. With emergency LT, living donor LT may be the only option to save a patient's life because of the lack of suitable donors [40]. Auxiliary LT can provide emergent support for native liver failure, offering a bridge to the potential spontaneous recovery of the native liver [41].

Prevention

The etiology of severe acute hepatitis in children is unknown. At present, it is recommended to adopt routine prevention methods for adenovirus and respiratory viruses, such as hand hygiene and respiratory hygiene [4]. Clinicians are asked to be alert to children presenting with symptoms and signs of hepatitis that may require serum transaminase testing and are encouraged to diagnose, investigate and report potential cases [4].

Conclusions

The outbreak has a global trend of concentrated occurrence without epidemiological links. The etiology is not clear and may be related to adenovirus, but there is no direct evidence. The clinical features are severe acute hepatitis with significantly elevated liver enzymes. The hierarchical treatment strategy is recommended according to the severity of the disease.

Author contributions CYH, LJG, YZH, COJ, HCZ, YS, ZCM, CJ, HZW and YJD contributed equally to this paper. CYH contributed to conceptualization, data curation, formal analysis, investigation, methodology, project administration, writing of the original draft, reviewing and editing. LJG contributed to data curation, investigation, supervision, validation, writing of the original draft, reviewing and editing. YZH contributed to formal analysis, investigation, methodology, validation, visualization, and writing of the original draft. CQJ contributed to formal analysis, investigation, methodology, visualization, and writing of the original draft. HCZ contributed to investigation, supervision, validation, writing of the original draft, reviewing and editing. YS contributed to investigation, supervision, validation, writing of the original draft, reviewing and editing. ZCM contributed to investigation, supervision, validation, writing of the original draft, reviewing and editing. CJ contributed to investigation, supervision, validation, writing of the original draft, reviewing and editing. HCZ contributed to investigation, supervision, validation, writing of the original draft, reviewing and editing. YJD contributed to investigation, supervision, validation, writing of the original draft, reviewing and editing. GZG contributed to investigation, supervision, validation, reviewing and editing. All the authors approved the final version of the manuscript. SQ contributed to investigation, supervision, validation, reviewing and editing. All the authors approved the final version of the manuscript.

Funding Fundamental Research Funds for the Central Universities (+226-2022-00060) and the National Science Foundation of China (82071812).

Declarations

Conflict of interest No financial or non-financial benefits have been received or will be received from any party related directly or indirectly to the subject of this article. The authors have no conflict of interest to declare. Jie Chen is a member of the Editorial Board for *World Journal of Pediatrics*. Qiang Shu is the chief editor of the journal. The paper was handled by the other Editors and has undergone a rigorous peer-review process. Authors Jie Chen and Qiang Shu were not involved in the journal's review or decisions making of this manuscript.

Ethical approval Not applicable.

Open Access This article is licensed under a Creative Commons Attribution 4.0 International License, which permits use, sharing, adaptation, distribution and reproduction in any medium or format, as long as you give appropriate credit to the original author(s) and the source, provide a link to the Creative Commons licence, and indicate if changes were made. The images or other third party material in this article are included in the article's Creative Commons licence, unless indicated otherwise in a credit line to the material. If material is not included in the article's Creative Commons licence and your intended use is not permitted by statutory regulation or exceeds the permitted use, you will need to obtain permission directly from the copyright holder. To view a copy of this licence, visit http://creativecommons.org/licenses/by/4.0/.

References

- Marsh K, Tayler R, Pollock L, Roy K, Lakha F, Ho A, et al. Investigation into cases of hepatitis of unknown aetiology among young children, Scotland, 1 January 2022 to 12 April 2022. Euro Surveill. 2022;27:2200318.
- Baker JM, Buchfellner M, Britt W, Sanchez V, Potter JL, Ingram LA, et al. Acute hepatitis and adenovirus infection among children—Alabama, October 2021-February 2022. MMWR Morb Mortal Wkly Rep. 2022;71:638–40.
- van Beek J, Fraaij P, Giaquinto C, Shingadia D, Horby P, Indolfi G, et al. Case numbers of acute hepatitis of unknown aetiology among children in 24 countries up to 18 April 2022 compared to the previous 5 years. Euro Surveill. 2022;27:2200370.
- World Health Organization. Disease outbreak news; multicountryacute, severe hepatitis of unknown origin in children. https://www. who.int/emergencies/disease-outbreak-news/item/2022-DON376_ Accessed 23 Apr 2022.
- World Health Organization. Acute hepatitis of unknown aetiology in children - Multi-country. https://www.who.int/emerg encies/disease-outbreak-news/item/DON-389. Accessed 27 May 2022.
- 6. UK Health Security Agency. Technical briefing 1: investigation into acute hepatitis of unknown aetiology in children in England. https://assets.publishing.service.gov.uk/government/uploads/system/uploads/attachment_data/file/1071198/acute-hepatitis-techn ical-briefing-1_4_.pdf_ Accessed 25 Apr 2022.
- 7. UK Health Security Agency. Technical briefing 2: investigation into acute hepatitis of unknown aetiology in children in England.

https://assets.publishing.service.gov.uk/government/uploads/system/uploads/attachment_data/file/1073704/acute-hepatitis-techn ical-briefing-2.pdf_Accessed 6 May 2022.

- Centers for Disease Control and Prevention. Children with Hepatitis of Unknown Cause. https://www.cdc.gov/ncird/investigation/ hepatitis-unknown-cause/overview-what-to-know.html. Accessed 6 May 2022.
- 9. UK Health Security Agency. Technical briefing 3: investigation into acute hepatitis of unknown aetiology in children in England. https://assets.publishing.service.gov.uk/government/uploads/system/uploads/attachment_data/file/1077027/acute-hepatitis-techn ical-briefing_3.pdf_Accessed 19 May 2022.
- Zheng N, Wang Y, Rong H, Wang K, Huang X. Human adenovirus associated hepatic injury. Front Public Health. 2022;10:878161.
- 11. Onda Y, Kanda J, Sakamoto S, Okada M, Anzai N, Umadome H, et al. Detection of adenovirus hepatitis and acute liver failure in allogeneic hematopoietic stem cell transplant patients. Transpl Infect Dis. 2021;23:e13496.
- Ronan BA, Agrwal N, Carey EJ, De Petris G, Kusne S, Seville MT, et al. Fulminant hepatitis due to human adenovirus. Infection. 2014;42:105–11.
- Nishiura H, Jung SM, Hayashi K. High population burden of Omicron variant (B.1.1.529) is associated with the emergence of severe hepatitis of unknown etiology in children. Int J Infect Dis. 2022;122:30–2.
- Cantor A, Miller J, Zachariah P, DaSilva B, Margolis K, Martinez M. Acute hepatitis is a prominent presentation of the multisystem inflammatory syndrome in children: a single-center report. Hepatology. 2020;72:1522–7.
- 15. Brodin P. SARS-CoV-2 infections in children: understanding diverse outcomes. Immunity. 2022;55:201–9.
- Brodin P, Arditi M. Severe acute hepatitis in children: investigate SARS-CoV-2 superantigens. Lancet Gastroenterol Hepatol. 2022;S2468–1253:00166–72.
- de Kleine RH, Lexmond WS, Buescher G, Sturm E, Kelly D, Lohse AW, et al. Severe acute hepatitis and acute liver failure of unknown origin in children: a questionnaire-based study within 34 paediatric liver centres in 22 European countries and Israel, April 2022. Euro Surveill. 2022;27:2200369.
- Berardi G, Tuckfield L, DelVecchio MT, Aronoff S. Differential diagnosis of acute liver failure in children: a systematic review. Pediatr Gastroenterol Hepatol Nutr. 2020;23:501–10.
- 19. Squires JE, McKiernan P, Squires RH. Acute liver failure: an update. Clin Liver Dis. 2018;22:773–805.
- Squires JE, Alonso EM, Ibrahim SH, Kasper V, Kehar M, Martinez M, et al. North American Society for pediatric gastroenterology, hepatology, and nutrition position paper on the diagnosis and management of pediatric acute liver failure. J Pediatr Gastroenterol Nutr. 2022;74:138–58.
- 21. Pathak S, Kamat D. Autoimmune hepatitis in children. Pediatr Ann. 2018;47:e81-6.
- 22. Griffin G, Shenoi S, Hughes GC. Hemophagocytic lymphohistiocytosis: an update on pathogenesis, diagnosis, and therapy. Best Pract Res Clin Rheumatol. 2020;34:101515.
- Florescu DF, Schaenman JM, AST Infectious Diseases Community of Practice. Adenovirus in solid organ transplant recipients: Guidelines from the American Society of Transplantation Infectious Diseases Community of Practice. Clin Transplant. 2019;33:e13527.
- Siew JX, Seah XFV, Chew YR, Thoon KC, Chong CY, Yung CF, et al. Epidemiology of adenovirus infections and outcomes of cidofovir treatment in severely ill children. Pediatr Infect Dis J. 2020;39:907–13.
- 25. Park UJ, Hyun SK, Kim HT, Cho WH, Han SY. Successful treatment of disseminated adenovirus infection with ribavirin and

intravenous immunoglobulin in an adult renal transplant recipient: a case report. Transplant Proc. 2015;47:791–3.

- 26. Bulut Y, Sapru A, Roach GD. Hemostatic balance in pediatric acute liver failure: epidemiology of bleeding and thrombosis, physiology, and current strategies. Front Pediatr. 2020;8:618119.
- Hum J, Amador D, Shatzel JJ, Naugler WE, Ahn J, Zaman A, et al. Thromboelastography better reflects hemostatic abnormalities in cirrhotics compared with the international normalized ratio. J Clin Gastroenterol. 2020;54:741–6.
- Munoz SJ, Stravitz RT, Gabriel DA. Coagulopathy of acute liver failure. Clin Liver Dis. 2019;13:95–107.
- O'Leary JG, Greenberg CS, Patton HM, Caldwell SH. AGA clinical practice update: coagulation in cirrhosis. Gastroenterology. 2019;157:34-43.e1.
- Stravitz RT, Ellerbe C, Durkalski V, Schilsky M, Fontana RJ, Peterseim C, et al. Bleeding complications in acute liver failure. Hepatology. 2018;67:1931–42.
- Lutfi R, Abulebda K, Nitu ME, Molleston JP, Bozic MA, Subbarao G. Intensive care management of pediatric acute liver failure. J Pediatr Gastroenterol Nutr. 2017;64:660–70.
- Nath A, Haktanirlar G, Varga Á, Molnár MA, Albert K, Galambos I, et al. Biological activities of lactose-derived prebiotics and symbiotic with probiotics on gastrointestinal system. Medicina (Kaunas). 2018;54:18.
- 33. Liver Failure and Artificial Liver Group, Chinese Society of Infectious Diseases, Chinese Medical Association, Severe Liver Disease and Artificial Liver Group, Chinese Society of Hepatology, Chinese Medical Association. Guideline for diagnosis and treatment of liver failure (2018). J Clin Hepatol. 2019;35:38–44.
- Schizodimos T, Soulountsi V, Iasonidou C, Kapravelos N. An overview of management of intracranial hypertension in the intensive care unit. J Anesth. 2020;34:741–57.
- 35. Severe Liver Disease and Artificial Liver Group, Chinese Society of Hepatology, Chinese Medical Association. Expert consensus on clinical application of artificial liver and blood purification (2022 edition). J Clin Hepatol. 2022;2022:767–75.
- Squires JE, Alonso EM, Ibrahim SH, Kasper V, Kehar M, et al. North American Society for pediatric gastroenterology, hepatology, and nutrition position paper on the diagnosis and management of pediatric acute liver failure. J Pediatr Gastroenterol Nutr. 2022;74:138–58.
- Nadalin S, Heuer M, Wallot M, Auth M, Schaffer R, Sotiropoulos GC, et al. Paediatric acute liver failure and transplantation: the University of Essen experience. Transpl Int. 2007;20:519–27.
- Khan YH, Mallhi TH, Alanazi AS, Butt MH, Khan A, Salman M. Outbreak of acute hepatitis of unknown etiology in children: the critical role of healthcare professionals in neutralizing misleading narratives during the COVID-19 pandemic. J Med Virol. 2022. https://doi.org/10.1002/jmv.27819.
- 39. Squires RH, Ng V, Romero R, Ekong U, Hardikar W, Emre S, Mazariegos GV, American Society of Transplantation and the North American Society for Pediatric Gastroenterology, Hepatology and Nutrition. Evaluation of the pediatric patient for liver transplantation: 2014 practice guideline by the American Association for the Study of Liver Diseases. Hepatology. 2014;60:362–98.
- Pamecha V, Vagadiya A, Sinha PK, Sandhyav R, Parthasarathy K, Sasturkar S, et al. living donor liver transplantation for acute liver failure: donor safety and recipient outcome. Liver Transpl. 2019;25:1408–21.
- 41. Quadros J, Piedade C, Lopes MF. Auxiliary liver transplantation for management of acute liver failure in children – Systematic review. Transplant Rev (Orlando). 2021;35:100631.

Publisher's Note Springer Nature remains neutral with regard to jurisdictional claims in published maps and institutional affiliations.