

Since January 2020 Elsevier has created a COVID-19 resource centre with free information in English and Mandarin on the novel coronavirus COVID-19. The COVID-19 resource centre is hosted on Elsevier Connect, the company's public news and information website.

Elsevier hereby grants permission to make all its COVID-19-related research that is available on the COVID-19 resource centre - including this research content - immediately available in PubMed Central and other publicly funded repositories, such as the WHO COVID database with rights for unrestricted research re-use and analyses in any form or by any means with acknowledgement of the original source. These permissions are granted for free by Elsevier for as long as the COVID-19 resource centre remains active.



Correspondence Edited by Stephen P. Stone, MD

Eruption as a clinical manifestation of COVID-19: photographs of a patient



As noted by Darlenski and Tsankov, no specific skin changes had been described at the time of this letter due to COVID-19.¹ A nonspecific viral eruption, however, can occur as the following case illustrates.

Case presentation

A 26-year-old American graduate student receiving adalimumab biweekly (at a dose of 40 mg, citrate-free, with the pen kit and no other medications) for Crohn's disease in remission had close contact with persons documented to be infected with SARS-CoV-2. On March 13, 2020, he complained of a sore throat followed several days later by malaise, aches, and a mild nonproductive cough, plus loss of taste and smell. There was minimal chest congestion. Thirteen days after the onset of these findings, he developed for the first time a fever of 101°F (38.3°C). The next morning (day 14) he awoke with an asymptomatic facial eruption and consulted both of us through telemedicine.

Examination of the facial photographs (Figures 1, 2, and 3) showed an erythematous, slightly edematous, malar eruption. No epidermal changes were noted. By day 15, the malar eruption had lightened, only to have spread to the temples (Figures 4 and 5). There was a low-grade fever, along with mildly tender cervical lymphadenopathy. The next day, the involved areas had become red, swollen, and tender (Figure 6). On day 18, the fever was gone, the malar eruption had resolved with slight skin peeling, the redness on the temples was fading, and the right ear had slightly lightened except for the ear lobe, which remained swollen with a slight exudate. The eruption had now spread to the right side of the neck (Figures 7 and 8). By day 20, the patient was asymptomatic, and the cervical nodes were no longer tender. The right ear was minimally tender, and the erythema was subsiding from the right ear and neck area.

0738-081X/© 2020 Elsevier Inc. All rights reserved.

Clinics in Dermatology

Discussion

In our opinion, the patient's eruption was part of his presumptive diagnosis of COVID-19 infection. Due to shortages of SARS-CoV-2 testing kits, the patient has not as yet been tested and has been self-quarantining. He was advised to apply cool, wet compresses and reassured that once he was better, the eruption would go away.

Eruption associated with COVID-19 was found to occur in 2 out of 1099 (0.2%) patients in a study of patients of mainland China.² The eruption, in another report, was described as being "faint."3 In a case report from Thailand, a patient presented with a skin eruption, petechiae, and thrombocytopenia, for which he was initially misdiagnosed as having dengue but ultimately found to have COVID-19.4 In our case, the patient's facial eruption was suggestive of pernio. A pernio-like lesion of the toes has been reported as a manifestation of COVID-19 [5]. The facial lesions in our patient have a distinctly violaceous color typical of pernio, and pernio is known to occur on the face, not just the distal extremities. It is possible that the patient's ongoing treatment with adalimumab may have modified in some way the clinical presentation. The adalimumab treatments are currently on hold until the patient fully recovers from the viral infection.

As the SARS-CoV-2 pandemic intensifies in the United States and worldwide, dermatologists may increasingly be consulted on COVID-19 patients presenting with an eruption. Cutaneous manifestations of COVID-19 include erythematous eruptions, urticarial lesions, pernio and chicken-pox like vesicles [5], These skin findings may cause diagnostic confusion between COVID-19 and other viral infections having fever and eruption, such as dengue.

Conclusions

The sudden appearance of such an eruption may also alarm patients infected with SARS-CoV-2, who may not be aware that a viral eruption can be a part of the findings of COVID-19. Education of the public on COVID-19 should include mention that some patients may develop such an eruption, which will resolve.

Correspondence

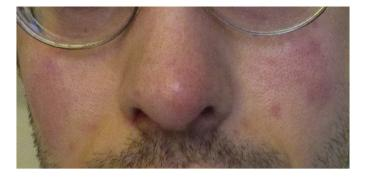

Fig. 1 The patient's mid-face on the first day of his eruption, front view.

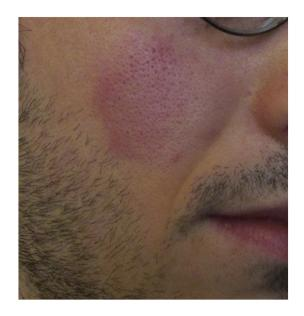

Fig. 2 The patient's right face on the first day of his eruption.

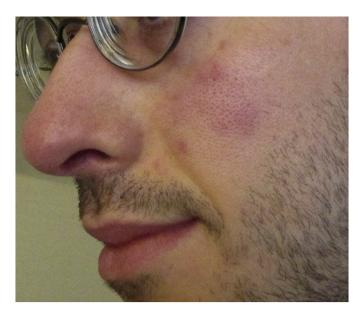

Fig. 3 The patient's left face on the first day of his eruption.

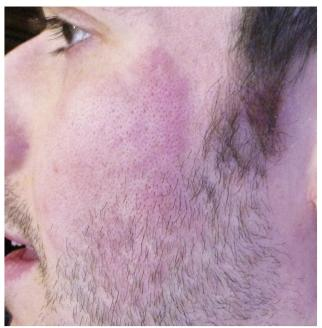

Fig. 4 The patient's left temple on the second day of his eruption.

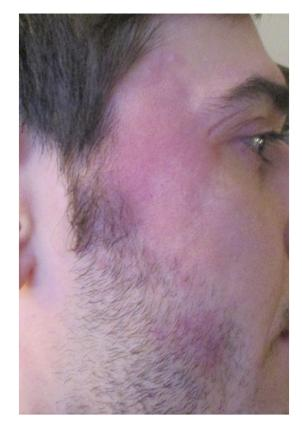

Fig. 5 The patient's right temple on the second day of his eruption.

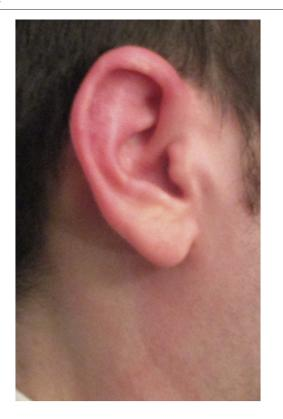

Fig. 6 Day three of the patient's eruption, now involving his right ear.

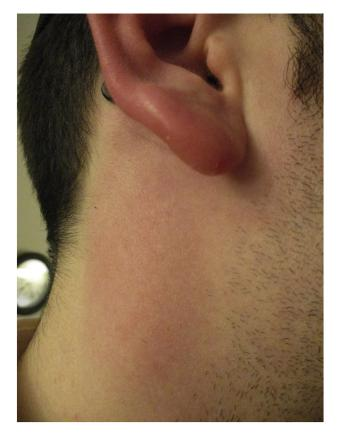

Fig. 7 Day five of the patient's eruption, now involving his right neck.

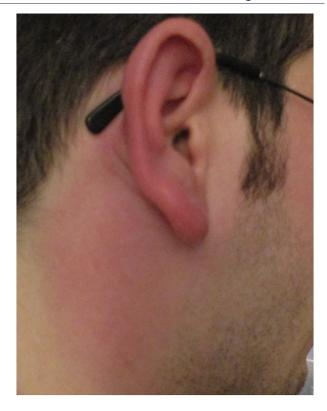

Fig. 8 Day five of the patient's eruption, now involving his right neck.

Leonard J. Hoenig, MD Private Practice, Hollywood, Florida, USA Corresponding author. E-mail address: gooddocljh@gmail.com

Frederick A. Pereira, MD Icahn School of Medicine at Mount Sinai, New York New York, USA New York Medical College School of Medicine Touro College and University System, Valhalla New York, USA

https://doi.org/10.1016/j.clindermatol.2020.04.001

References

- Darlenski R, Tsankov N. Covid-19 pandemic and the skin what should dermatologists know? *Clin Dermatol* 2020https://doi.org/10.1016/j.clindermatol.2020.03.012. (in press).
- Guan WJ, Ni ZY, Hu Y, et al. Clinical characteristics of coronavirus disease 2019 in China. *N Engl J Med* Feb 28, 2020https://doi.org/10.1056/ NEJMoa2002032. (in press).
- European Centre for Disease Prevention and Control. Novel coronavirus (SARS-CoV-2): discharge criteria for confirmed COVID-19 cases – when is it safe to discharge COVID-19 cases from the hospital or end home isolation? Available at: https://www.ecdc.europa.eu/

sites/default/files/documents/COVID-19-Discharge-criteria.pdf. Accessed March 30, 2020.

- 4. Job B, Wiwanitkit V. COVID-19 can present with a rash and be mistaken for Dengue. *J Am Acad Dermatol* May 2020;82(5)https://doi. org/10.1016/j.jaad.2020.03.036. e177.
- Communique de presse Le 6 avril. Le Syndicat National des Dermatologues-Venereologues (SNDV) alerte sur les manifestations du COVID-19. 2020. (accessed April 13, 2020). www. syndicatdermatos.org/wp-content/uploads/2020/04/cp-covid-peau-6-avril.