# **Open Access**



# Does Weaver–Dunn procedure have a role in chronic acromioclavicular dislocations? A meta-analysis

Hao-Ming Chang<sup>1</sup>, Chi-Hsiu Wang<sup>2</sup>, Kai-Lan Hsu<sup>3,4</sup>, Fa-Chuan Kuan<sup>3</sup>, Yueh Chen<sup>5</sup>, Wei-Ren Su<sup>3,6,7</sup> and Chih-Kai Hong<sup>3\*</sup>

## Abstract

**Background:** In treatment of chronic acromioclavicular (AC) joint dislocations, both the Weaver–Dunn procedure (WD) and CC ligament reconstruction (CCR) are recommended options due to the low possibility of healing of the coracoclavicular (CC) ligaments. The aim of this review was to determine whether CCR will yield favorable clinical and radiographic outcomes in the treatment of chronic AC dislocations.

**Method:** The Cochrane Library, EMBASE, and PubMed databases were searched for literature on chronic AC dislocations from data inception to June 30, 2021. Patient data were pooled using standard meta-analytic approaches. The Cochrane-Mantel–Haenszel method and variance-weighted means were used to analyze the outcomes. The Review Manager version 5.3 software (The Nordic Cochrane Centre, The Cochrane Collaboration, Copenhagen, Denmark) was used to calculate the heterogenicity, mean difference, and relative risk (RR) for all outcomes in the meta-analysis.

**Results:** The current analysis included four trials on this topic, and all AC joint dislocations were classified as Rockwood types III to VI. The pooled data showed that the CCR group had significantly better post-operative American Shoulder and Elbow Surgeons Shoulder (ASES) scores, Oxford Shoulder Scores (OSSs), and Nottingham Clavicle Scores (NCSs) than the WD group, with a significant difference (p < 0.001, p = 0.020, and p < 0.001, respectively). In terms of the post-operative Constant-Murley Scores (CMSs), there were no significant differences between the CCR group and the WD group (p = 0.100). The CCR group had significantly better post-operative abduction and flexion of the index shoulder than the WD group (p < 0.001 and p < 0.001, respectively). In terms of radiological outcomes, the postoperative coracoclavicular distance (CCD) with a 10 kg load was smaller in the CCR group compared to that in the WD group (p < 0.001). The overall surgical wound infection rate was 11.6% in the WD group and 12.9% in the CCR, respectively (p = 0.82).

**Conclusion:** The CCR group had better clinical outcome scores in the ASES, OOS, NCS, abduction, flexion, and external rotation than the WD group. In terms of radiological outcomes, the CCR group showed less displacement in weight-loaded post-CCD than the WD group, which indicated that the CCR provided more stability and resistance to deformation forces.

Keywords: Weaver–Dunn, Acromioclavicular joint, Reconstruction

\*Correspondence: yayahong@gmail.com <sup>3</sup> Department of Orthopaedic Surgery, National Cheng Kung University Hospital, College of Medicine, National Cheng Kung University, No. 138, Sheng-Li Road, Tainan City 70428, Taiwan Full list of author information is available at the end of the article



# Introduction

There are numerous variations in surgical techniques when treating symptomatic chronic acromioclavicular (AC) joint dislocations after failure of conservative

© The Author(s) 2022. **Open Access** This article is licensed under a Creative Commons Attribution 4.0 International License, which permits use, sharing, adaptation, distribution and reproduction in any medium or format, as long as you give appropriate credit to the original author(s) and the source, provide a link to the Creative Commons licence, and indicate if changes were made. The images or other third party material in this article are included in the article's Creative Commons licence, unless indicated otherwise in a credit line to the material. If material is not included in the article's Creative Commons licence and your intended use is not permitted by statutory regulation or exceeds the permitted use, you will need to obtain permission directly from the copyright holder. To view a copy of this licence, wisit http://creativecommons.org/licenses/by/4.0/. The Creative Commons Public Domain Dedication waiver (http://creativecommons.org/publicdomain/zero/1.0/) applies to the data made available in this article, unless otherwise stated in a credit line to the data.

treatment, each with their own respective advantages and disadvantages. The surgical techniques include AC and coracoclavicular reconstruction (CCR), with either biological or artificial grafts [1-4]), ligament transfers, such as coracoaromial ligament transfers, the Weaver–Dunn (WD) procedure [2, 5, 6], conjoined tendon transfers [7]), and various fixation techniques [8–12].

The Weaver-Dunn technique and CC ligament reconstruction are recommended options for treatment of chronic AC dislocations due to the low possibility of healing of the CC ligaments in chronic AC dislocations [13]. The WD procedure with several modifications including combined augmentation techniques is popular and widely accepted, as reported by previous studies due to favorable outcomes and low-to-moderate complications for treating chronic AC joint dislocations [2, 14, 15]. In addition, CC ligament reconstruction restores anatomical structure, and based on biomechanical studies, can provide more AC joint stability [16-18] and may lead to better clinical outcomes [19-22]. Recently, some studies compared the clinical and radiographic outcomes between the Weaver–Dunn procedure and CC ligament reconstruction in treatment of chronic AC dislocations, for which the findings indicated superior outcomes with CC ligament reconstruction [2, 5, 6, 23]. However, various assessments of clinical and radiological outcome measures were used in aforementioned studies, which lead to a lack of integration.

Therefore, the purpose of this meta-analysis was to comprehensively assess and compare clinical and radiographic outcomes for the WD procedure and CC ligament reconstruction in treatment of chronic AC dislocations. It is hypothesized that CC ligament reconstruction will yield favorable clinical and radiographic outcomes in the treatment of chronic AC dislocation.

#### Method

## Search strategy

Three online databases (PUBMED, EMBASE, and Cochane) were searched for literature on chronic AC dislocations from data inception to June 30, 2021. The search terms included "acromioclavicular joint," "reconstruction," "Weaver–Dunn," and similar phrases (Fig. 1). After the database search, the keywords were then entered into the Google Scholar website to determine if some articles had been missed. The inclusion criteria included (1) chronic AC dislocation using either the WD procedure or CC reconstruction, (2) human studies, (3) English language. The exclusion criteria included (1) acute AC injury (<4 weeks), (2) review article, (3) non-surgical treatment, (4) fixation treatment, (5) cadaver/ non-human studies.

#### Study screening

A systematic screening approach based on the preferred Reporting Items for Systematic Reviews and Meta-analyses (PRISMA) [24] from title to full-text screening stages in duplicate was used by two independent reviewers (H-M C and C-K H). The third reviewer (F-C K) evaluated the possible discrepancies and decided if the studies should be included after comprehensive discussion. The references of the included studies were re-screened again using the same systematic approach to prevent missing any additional associated articles.

### **Quality assessment**

Two authors (H-M C and C-K H) evaluated the study quality and risk of bias using the STrengthening the Reporting of OBservational studies in Epidemiology (STROBE) guidelines for rating included studies [25]. The STROBE rating score of the included studies is shown in Table 1. The studies achieved high STROBE rating scores, thus indicating a low risk of bias.

## **Data abstraction**

Demographic data are shown in Table 1 and include the author, year, publication, sample size, study design, and patient demographics. We evaluated all preoperative and postoperative outcomes (including clinical and radiographic outcomes), and complications were also documented.

## Statistical analysis

We used the Cochrane-Mantel–Haenszel method and variance-weighted means to analyze the outcomes. The effects of heterogeneity were evaluated using the  $I^2$  value (ranging from 0 to 100%), where  $I^2 > 50\%$  indicated obvious heterogeneity [26, 27]. If studies showed heterogeneity, a random-effects analysis was used to compare groups [28]. Otherwise, a fixed-effects analysis was used for comparing studies without obvious heterogeneity [29]. Review Manager version 5.3 software (The Nordic Cochrane Centre, The Cochrane Collaboration, Copenhagen, Denmark) was used to calculate the heterogeneicity, mean difference, and relative risk (RR) of all outcomes in the meta-analysis.

## Results

#### Study characteristics

Initially, a total of 65 articles was found using the search strategy discussed above. After excluding 22 duplicates, 49 studies were included. After applying the inclusion and exclusion criteria, a systemic screening process enrolled four studies that met the inclusion

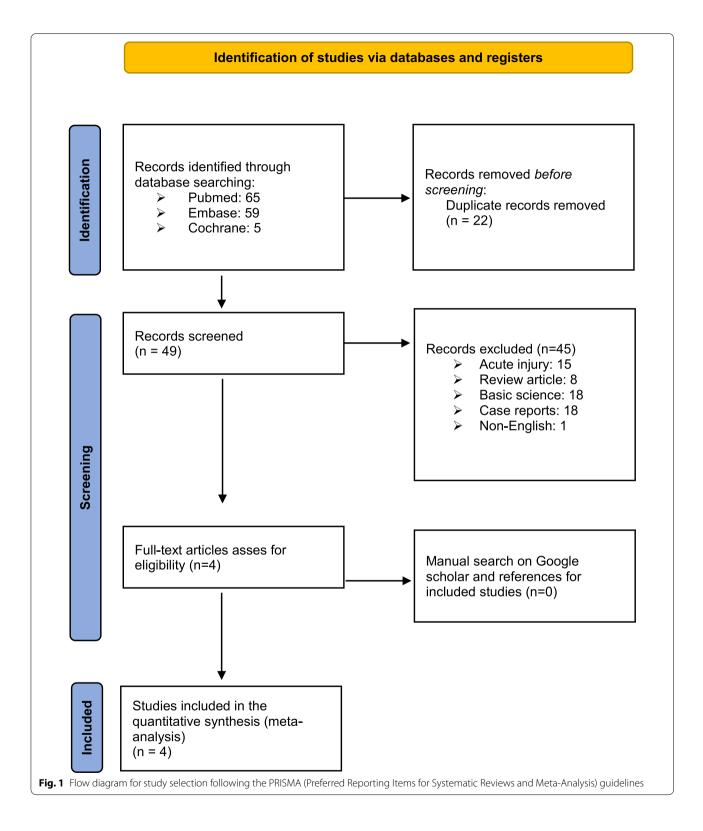

criteria, which included two prospective cohort studies (Level II) and two retrospective cohort studies (Level III) (Fig. 1).

## **Patient characteristics**

A total of 69 patients receiving the WD procedure and 62 patients receiving CCR were included in the

Study	Study design, level of evidence	Mean injury to surgery (Mo)	Follow-up duration (Mo)	Subgroup	Patients, N	Mean age, Y	Gender M/F	Fracture type	Complication	STROBE
Tauber, 2009	Prospective cohort study, II	24 (6–144)	37 (24–58)	QM	12	42.6 ±10.1	8/4	Type III: 7 Type IV: 2 Type V: 3	Superficial SWI: 1	21/22
				CCR with autogenous STG	12	41.6 ±10.5	6/6	Type III: 5 Type IV: 3 Type V: 4	Superficial SWI: 0	
Kumar, 2014	Retrospective cohort study, III	68	40	DW	31	42 (1 9–72)*	N/A	Type III: 38 Type IV: 8 Type V: 9	Superficial SWI: 3 LOR: 3	18/22
				CCR with Surgilig synthetic ligament	24		N/A	N/A	Superficial SWI:4 LOR: 1	
Hegazy, 2016	Prospective cohort study, II	18.2(9–28)	27.8 (24–32)	DM	10	40.3土13.6	1/6	Type III: 10	Superficial SWI: 3 LOR: 3	17/22
				CCR with autogenous STG	10	37.9±9.6	8/2	Type III: 10	Superficial SWI:4 LOR: 0	
Kocaoglu, 2017	Retrospective cohort study, III	N/A	44.9 (29-60)	WD with dynamic TightRope system	16	37.9±10.5	14/2	Type III:13 Type IV: 2 Type V: 1	Superficial SWI: 1	19/22
				CCR with autologous PLG	16	41.4±8.3	13/3	Type III: 12 Type IV: 2 Type V: 1 Type VI: 1	Superficial SWI: 0	

5 2 5 ŝ 5 WU, Upen modified Weaver-Dunn procedure, Ucit, coracoclavicul \*Mean age with range in all patients, subgroups data not provide meta-analysis. The characteristics of the patients in the four studies are summarized in Table 1. Among the studies, all AC joint dislocations were classified as Rockwood types III to VI. In the Weaver–Dunn procedure, all included studies used an open modified method [2, 5, 6, 23]. In the CCR group, in two of the studies, autogenous semitendinosus grafts (STG) were used [2, 5]; one used an allogenous peroneal longus graft (PLG), and another one used a synthetic ligament [6].

## Meta-analysis

The pooled data showed that the CCR group had significantly better post-operative American Shoulder and Elbow Surgeons Shoulder Scores (ASESs), Oxford Shoulder Scores (OSSs), and Nottingham Clavicle Scores (NCSs) than the WD group, with a significant difference (post-ASES, 95.1 versus 87.9, 95% CI 1.90– 11.89, p=0.0007; post-OOS, 46.5 versus 42.0, 95% CI 1.13–10.77, p=0.02; post-NCS, 93.6 versus 81.7, 95% CI 5.09–17.78, p=0.0004) (Figs. 2, 3, 4). In terms of the post-operative Constant-Murley Scores (CMSs), the CCR group had a trend toward a better CMS compared to the WD in the pooled data, but it did not achieve a statistically significant difference (Fig. 5) (post-CMS, 92.9 versus 86.2, 95% CI - 1.42-15.74, p = 0.10).

In terms of range of motion, the CCR group showed better post-operative abduction (post-ABD), flexion (post-FLEX), and external rotation (post-ER) of the index shoulder than the WD group with a statistical difference (post-ABD, 176.9 versus 172.4 degree, 95% CI 1.90–6.64, p=0.0004; post-FLEX, 177.9 versus 171.8 degree, 95% CI 2.91–9.36, p=0.0002; post-ER, 64.4 versus 56.5 degree, 95% CI 3.31–12.26, p=0.0007) (Figs. 6, 7, 8).

In terms of the radiological outcomes, the mean of the post-operative CCD showed no statistical between-group differences (11.5 mm in CCR group versus 12.8 mm in WD group, 95% CI – 3.2–0.65, p=0.19). However, in the post-operative CCD with a 10 kg load, the CCR group had less post-CCD distance than the WD group, with significant between-group differences (12.8 mm and 15.45 mm, respectively, 95% CI –  $4.02 \sim -0.91$ , p=0.0002) (Figs. 9, 10).

		CCR			WD			Mean Difference	Mean Difference
Study or Subgroup	Mean	SD	Total	Mean	SD	Total	Weight	IV, Random, 95% CI	IV, Random, 95% CI
Kocaoglu 2017	94.5	3.1	16	89.7	5	16	59.7%	4.80 [1.92, 7.68]	
Tauber 2009	96	5	12	86	8	12	40.3%	10.00 [4.66, 15.34]	
Total (95% CI)			28			28	100.0%	6.89 [1.90, 11.89]	
Heterogeneity: Tau <sup>2</sup> = Test for overall effect:					(P =	0.09);	l <sup>2</sup> = 65%		-20 -10 0 10 20 Favours [Weaver-Dunn] Favours [CC Recon]
•								2	noulder (ASES) scores for the Weaver–Dunn procedure 95% CI confidence interval)

	(	CCR			WD			Mean Difference	Mean Difference
Study or Subgroup	Mean	SD	Total	Mean	SD	Total	Weight	IV, Random, 95% CI	IV, Random, 95% CI
Hegazy 2016	50	2	10	42	2	10	58.9%	8.00 [6.25, 9.75]	
Kumar 2014	45 7 24 42 10 31 41.1% 3.00 [-1.50, 7.5								
Total (95% CI)			34			41	100.0%	5.95 [1.13, 10.77]	
Heterogeneity: Tau <sup>2</sup> = Test for overall effect:					(P =	0.04);	l <sup>2</sup> = 76%		-10 -5 0 5 10 Favours [Weaver-Dunn] Favours [CC Recon]
ig. 3 Comparison of	the me	an p	ostope	erative	Oxfc	ord Sho	ulder Sco	ores for the Weaver–D	unn procedure (WD) and coracoclavicular reconstruction

(CCR) in chronic acromioclavicular dislocations. (95% CI confidence interval)

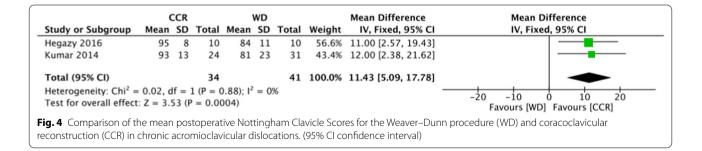

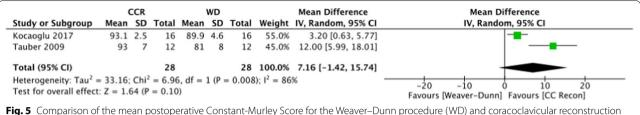

Fig. 5 Comparison of the mean postoperative Constant-Murley Score for the Weaver–Dunn procedure (WD) and coracoclavicular reconstr (CCR) in chronic acromioclavicular dislocations. (95% CI confidence interval)

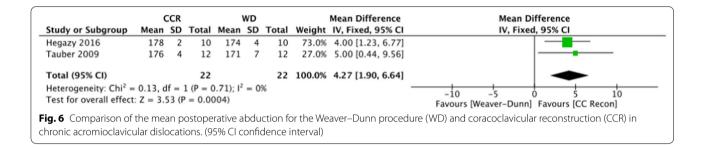

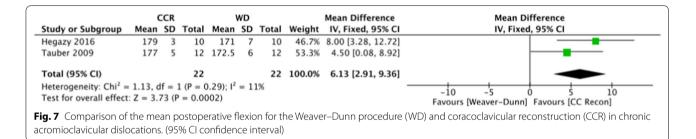

	(	CCR			WD			Mean Difference	Mean Difference
Study or Subgroup	Mean	SD	Total	Mean	SD	Total	Weight	IV, Fixed, 95% CI	IV, Fixed, 95% CI
Hegazy 2016	66	6	10	56	9	10	44.6%	10.00 [3.30, 16.70]	<b>_</b>
Tauber 2009	63	8	12	57	7	12	55.4%	6.00 [-0.01, 12.01]	
Total (95% CI)			22			22	100.0%	7.78 [3.31, 12.26]	
Heterogeneity: Chi <sup>2</sup> =					= 0	-20 -10 0 10 20			
Test for overall effect	: Z = 3.4	41 (P	9 = 0.00	007)					Favours [Weaver-Dunn] Favours [CC Recon]
Fig. 8 Comparison of	the me	an p	ostope	erative	exte	rnal rot	tation for	the Weaver–Dunn p	procedure (WD) and coracoclavicular reconstruction (CCR) in
chronic acromioclavic	ular disl	ocat	ions. (9	95% CI	conf	idence	interval)		

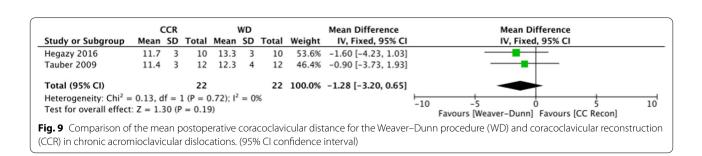

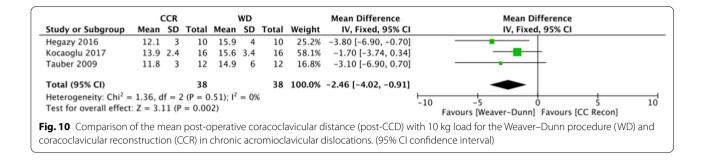

No major complications were noted in the included studies. The overall surgical wound infection rate was 12.2%, with 11.6% in the WD group and 12.9% in the CCR group, respectively. The pooled data showed no significant between-group differences in the rate of surgical wound infection (RR 1.10; 95% CI 0.49–2.51, p=0.81) (Fig. 11).

#### Discussion

Both the WD procedure and the CCR procedure achieved satisfactory outcomes in terms of treating chronic AC dislocations [2, 23, 30, 31]. Some studies supported the use of the WD procedure [14, 15, 30–32] whereas others favored CCR techniques [2, 5, 6, 23]. A meta-analysis was further conducted to compare the outcomes for the WD procedure and CCR in the treatment of chronic AC dislocations. The results showed that CCR led to better functional outcomes and appeared to provide better stability in terms of maintaining reduction than the WD procedure.

The original WD procedure included a lateral clavicle resection, reduction of the dislocated clavicle, and transfer of the coracoacromial ligament to the lateral clavicle without additional fixation [33]. Later, numerous studies discussed modified WD procedures using various additional fixation devices intended to provide further stability and maintain reduction of the AC joint, in which satisfactory clinical and radiological outcomes were achieved [32, 34–36]. One study reported that 75% of the modified WD procedures had good to excellent results [36, 37]. However, the disadvantages of the WD procedure included the fact that the initial strength of the transferred CA ligament was 25% weaker than the normal CC ligament, and it was impossible to control horizontal stability, which suggests recurrent subluxation and dislocation [37, 38]. The results from the current study suggest that although there were between-group differences in the post-CCD distance for the WD and CCR groups, the WD group had a greater post-CCD distance than the CCR group with weight loading. This finding may indicate that the WD procedure led to recurrent subluxation and dislocation during follow-up, which concurred with previous findings.

In the last 10 years, treating chronic AC dislocations with the CCR procedure has become increasingly more popular [31, 39]. Many studies have introduced the use of autogenous, allogenic free tissue grafts, or synthetic grafts to reconstruct CC ligaments anatomically, which has become a trend in the treatment of chronic AC joint dislocations [1, 9, 23]. In previous biomechanical studies, anatomical CCR reconstruction was shown to more closely resemble the original stiffness of the native CC ligaments and to provide more AC joint stability than the WD procedure [40, 41]. However, the disadvantages of CCR include distal clavicle fractures, coracoid fractures, graft ruptures, and donor site morbidity if an autogenous

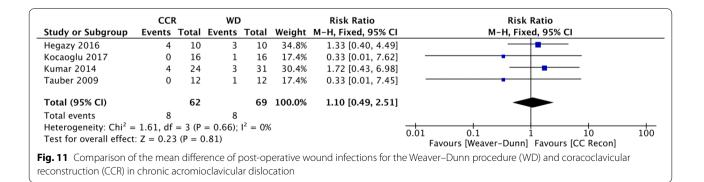

grafts was selected [42, 43]. In the present study, the CCR group had better clinical outcome scores in the ASES, OOS, NCS, abduction, flexion, and external rotation, with the exception of the CMSs. In terms of radiological outcomes, post-CCD showed no between-group differences, but the CCR group showed less displacement in the weight-loaded post-CCD than the WD groups, which indicated that the CCR provided more stability and better resistance to deformation forces.

Common postoperative complications of the WD procedure included recurrent instability (especially in the anteroposterior direction), loss of reduction, augmented implant failures, surgical site infections, foreign body reactions, higher unplanned reoperation rates, and heterotopic calcification [31, 44–46]. In the CCR procedure, common postoperative complications included donor site morbidity for tendon autografts, clavicle or coracoid fractures, heterotopic calcification, AC joint arthritis/ osteolysis, adhesive capsulitis, surgical site infections, loss of reduction, clavicular bone tunnel widening, and implant failures [2, 44, 47, 48]. In the present meta-analysis, the postoperative complications in the WD and CCR procedures were compared and analyzed, where it was found that the CCR group had less post-CCD distance than the WD group with statically significant betweengroup differences, which concurred with the findings of previous studies. Hence, surgeons should be aware of the potential for postoperative losses in reduction after performing a WD procedure.

## Limitations

There were several limitations in this meta-analysis. First, the sample sizes in the enrolled studies were relatively small. In addition, two of the enrolled studies were retrospective designs, which could have had some potential biases. Therefore, more large-scale, prospective randomized studies may be needed in the future to provide evidence in the treatment outcomes for chronic AC dislocation. Second, there is no homogenous consensus about the definition of a "chronic" AC dislocation in terms of the time from injury to surgery among the searched studies, where the duration ranged from three weeks to six months [1, 3, 5, 10, 49]. This heterogenicity may contribute to bias in these types of meta-analyses. However, a recent study showed a high degree of consensus suggesting that the separation line between acute and chronic cases could be set at three weeks, and all studies included in the present study met this criteria [39]. Third, in the CCR article, different types of ligament grafts were included among the articles reviewed in this study, which may have led to within-group differences. A recent systemic review revealed that allo- and autografts had comparable outcomes in chronic acromioclavicular joint reconstruction [50], and another study revealed comparable functional results between anatomical synthetic and biologic reconstructions [51].

## Conclusion

In this meta-analysis, both the WD procedure and CCR achieved satisfactory results in treatment of chronic AC dislocations. The CCR group yielded better clinical outcome scores in the ASES, OOS, NCS, abduction, flexion, and external rotation than the WD group. In terms of radiological outcomes, the CCR group showed less displacement in weight-loaded post-CCD than the WD group, which indicated that the CCR provides more stability and resistance to deformation force.

#### Abbreviations

ACJ: Acromioclavicular joint; ASES: American shoulder and elbow surgeons shoulder scores; CC: Coracoclavicular; CCD: Coracoclavicular distance; CCR : Coracoclavicular ligament reconstruction; CMSs: Constant-Murley scores; CI: Confidence interval; NCSs: Nottingham Clavicle scores; OSSs: Oxford Shoulder Scores; PRISMA: Preferred reporting items for systematic reviews and metaanalyses; RR: Relative risk; STROBE: Strengthening the reporting of observational studies in epidemiology; WD: Weaver–Dunn procedure.

#### Authors' contributions

HMC and CHW conceived and designed the study. HMC, KLH and FCK searched and selected relevant studies. HMC, YC and CKH extracted and interpreted data. HMC analyzed the data. HMC and CKH wrote the paper. WRS revised the manuscript. All authors critically reviewed and approved the final manuscript.

#### Funding

This study was funded by Show Chwan Medical Care Corporation (RD-110026) and National Cheng Kung University Hospital, Tainan, Taiwan (NCKUH-11107005).

#### Availability of data and materials

The datasets used and analyzed during the current study are available from the public online database.

## Declarations

#### Ethics approval and consent to participate Not applicable.

Competing interests

The authors declare that they have no competing interests.

#### Author details

<sup>1</sup> Department of Orthopaedics, Tainan Municipal Hospital (Managed By Show Chwan Medical Care Corporation), Tainan, Taiwan. <sup>2</sup>Department of Nursing, National Cheng Kung University Hospital, College of Medicine, National Cheng Kung University, Tainan, Taiwan. <sup>3</sup>Department of Orthopaedic Surgery, National Cheng Kung University Hospital, College of Medicine, National Cheng Kung University, No. 138, Sheng-Li Road, Tainan City 70428, Taiwan. <sup>4</sup>Department of Biomedical Engineering, National Cheng Kung University, Tainan, Taiwan. <sup>5</sup>Department of Orthopaedic Surgery, Sin Lau Hospital, Tainan, Taiwan. <sup>6</sup>Skeleton Materials and Bio-Compatibility Core Lab, Research Center of Clinical Medicine, National Cheng Kung University Hospital, College of Medicine, National Cheng Kung University, Tainan, Taiwan. <sup>7</sup>Musculoskeletal Research Center, Innovation Headquarter, National Cheng Kung University, Tainan, Taiwan.

Received: 18 November 2021 Accepted: 4 February 2022 Published online: 15 February 2022

#### References

- Fauci F, Merolla G, Paladini P, Campi F, Porcellini G. Surgical treatment of chronic acromioclavicular dislocation with biologic graft vs synthetic ligament: a prospective randomized comparative study. J Orthop Traumatol. 2013;14:283–90.
- Tauber M, Gordon K, Koller H, Fox M, Resch H. Semitendinosus tendon graft versus a modified Weaver–Dunn procedure for acromioclavicular joint reconstruction in chronic cases: a prospective comparative study. Am J Sports Med. 2009;37:181–90.
- Kibler WB, Sciascia AD, Morris BJ, Dome DC. Treatment of symptomatic acromioclavicular joint instability by a docking technique: clinical indications, surgical technique, and outcomes. Arthroscopy. 2017;33:696-7082e2.
- Parnes N, Friedman D, Phillips C, Carey P. Outcome after arthroscopic reconstruction of the coracoclavicular ligaments using a double-bundle coracoid cerclage technique. Arthroscopy. 2015;31:1933–40.
- Hegazy G, Safwat H, Seddik M, Al-Shal EA, Al-Sebai I, Negm M. Modified Weaver–Dunn procedure versus the use of semitendinosus autogenous tendon graft for acromioclavicular joint reconstruction. Open Orthop J. 2016;10:166–78.
- Kumar V, Garg S, Elzein I, Lawrence T, Manning P, Wallace WA. Modified Weaver–Dunn procedure versus the use of a synthetic ligament for acromioclavicular joint reconstruction. J Orthop Surg (Hong Kong). 2014;22:199–203.
- Kim SH, Lee YH, Shin SH, Lee YH, Baek GH. Outcome of conjoined tendon and coracoacromial ligament transfer for the treatment of chronic type V acromioclavicular joint separation. Injury. 2012;43:213–8.
- Romano AM, Casillo P, De Simone M, Nastrucci G, Risorto D, Susanna M, et al. The infinity-lock system for chronic grade III AC joint dislocation: a novel technique, rehabilitation protocol and short term results. J Clin Med. 2020;9.
- Wang G, Xie R, Mao T, Xing S. Treatment of AC dislocation by reconstructing CC and AC ligaments with allogenic tendons compared with hook plates. J Orthop Surg Res. 2018;13:175.
- Jensen G, Katthagen JC, Alvarado L, Lill H, Voigt C. Arthroscopically assisted stabilization of chronic AC-joint instabilities in GraftRope technique with an additive horizontal tendon augmentation. Arch Orthop Trauma Surg. 2013;133:841–51.
- Li H, Wang C, Wang J, Wu K, Hang D. Restoration of horizontal stability in complete acromioclavicular joint separations: surgical technique and preliminary results. Eur J Med Res. 2013;18:42.
- Longo UG, Ciuffreda M, Rizzello G, Mannering N, Maffulli N, Denaro V. Surgical versus conservative management of Type III acromioclavicular dislocation: a systematic review. Br Med Bull. 2017;122:31–49.
- Borbas P, Churchill J, Ek ET. Surgical management of chronic high-grade acromioclavicular joint dislocations: a systematic review. J Shoulder Elbow Surg. 2019;28:2031–8.
- Bircher HP, Julke M, Thur C. Reconstruction of chronic symptomatic acromioclavicular joint dislocation (Rockwood III-V) using the modified Weaver–Dunn method. 24 operated patients (1988–95), surgical technique, results. Swiss Surg. 1996;2:46.
- Pavlik A, Csepai D, Hidas P. Surgical treatment of chronic acromioclavicular joint dislocation by modified Weaver–Dunn procedure. Knee Surg Sports Traumatol Arthrosc. 2001;9:307–12.
- Deshmukh AV, Wilson DR, Zilberfarb JL, Perlmutter GS. Stability of acromioclavicular joint reconstruction: biomechanical testing of various surgical techniques in a cadaveric model. Am J Sports Med. 2004;32:1492–8.
- Fukuda K, Craig EV, An KN, Cofield RH, Chao EY. Biomechanical study of the ligamentous system of the acromioclavicular joint. J Bone Joint Surg Am. 1986;68:434–40.
- Jari R, Costic RS, Rodosky MW, Debski RE. Biomechanical function of surgical procedures for acromioclavicular joint dislocations. Arthroscopy. 2004;20:237–45.

- Zhu Y, Hsueh P, Zeng B, Chai Y, Zhang C, Chen Y, et al. A prospective study of coracoclavicular ligament reconstruction with autogenous peroneus longus tendon for acromioclavicular joint dislocations. J Shoulder Elbow Surg. 2018;27:e178–88.
- Carofino BC, Mazzocca AD. The anatomic coracoclavicular ligament reconstruction: surgical technique and indications. J Shoulder Elbow Surg. 2010;19:37–46.
- 21. Virtanen KJ, Savolainen V, Tulikoura I, Remes V, Haapamaki V, Pajarinen J, et al. Surgical treatment of chronic acromioclavicular joint dislocation with autogenous tendon grafts. Springerplus. 2014;3:420.
- 22. Garofalo R, Ceccarelli E, Castagna A, Calvisi V, Flanagin B, Conti M, et al. Open capsular and ligament reconstruction with semitendinosus hamstring autograft successfully controls superior and posterior translation for type V acromioclavicular joint dislocation. Knee Surg Sports Traumatol Arthrosc. 2017;25:1989–94.
- Kocaoglu B, Ulku TK, Gereli A, Karahan M, Turkmen M. Palmaris longus tendon graft versus modified Weaver–Dunn procedure via dynamic button system for acromioclavicular joint reconstruction in chronic cases. J Shoulder Elbow Surg. 2017;26:1546–52.
- Moher D, Liberati A, Tetzlaff J, Altman DG, Group P. Preferred reporting items for systematic reviews and meta-analyses: the PRISMA statement. PLoS Med. 2009;6:e1000097.
- Vandenbroucke JP, von Elm E, Altman DG, Gotzsche PC, Mulrow CD, Pocock SJ, et al. Strengthening the reporting of observational studies in epidemiology (STROBE): explanation and elaboration. Epidemiology. 2007;18:805–35.
- Higgins JP, Thompson SG, Deeks JJ, Altman DG. Measuring inconsistency in meta-analyses. BMJ. 2003;327:557–60.
- Higgins JP, Thompson SG. Quantifying heterogeneity in a meta-analysis. Stat Med. 2002;21:1539–58.
- DerSimonian R, Laird N. Meta-analysis in clinical trials. Control Clin Trials. 1986;7:177–88.
- Lau J, Ioannidis JP, Schmid CH. Quantitative synthesis in systematic reviews. Ann Intern Med. 1997;127:820–6.
- 30. Rokito AS, Oh YH, Zuckerman JD. Modified Weaver–Dunn procedure for acromioclavicular joint dislocations. Orthopedics. 2004;27:21–8.
- Verstift DE, Somford MP, van Deurzen DFP, van den Bekerom MPJ. Review of Weaver and Dunn on treatment of acromioclavicular injuries, especially complete acromioclavicular separation. J ISAKOS. 2021;6:116–9.
- Galasso O, Tarducci L, De Benedetto M, Orlando N, Mercurio M, Gasparini G, et al. Modified Weaver–Dunn procedure for type 3 acromioclavicular joint dislocation: functional and radiological outcomes. Orthop J Sports Med. 2020;8:2325967120905022.
- Weaver JK, Dunn HK. Treatment of acromioclavicular injuries, especially complete acromioclavicular separation. J Bone Joint Surg Am. 1972;54:1187–94.
- Banerjee R, Waterman B, Padalecki J, Robertson W. Management of distal clavicle fractures. J Am Acad Orthop Surg. 2011;19:392–401.
- Gupta R, Sood M, Malhotra A, Masih GD, Khanna T, Raghav M. Functional outcome of modified weaver dunn technique for acromioclavicular joint dislocation. Indian J Orthop. 2018;52:418–22.
- Payvandi S, Jeong J, Seitz WH Jr. Treatment of complete acromioclavicular separations with a modified Weaver and Dunn technique. Tech Hand Up Extrem Surg. 2008;12:59–64.
- Lee SJ, Nicholas SJ, Akizuki KH, McHugh MP, Kremenic IJ, Ben-Avi S. Reconstruction of the coracoclavicular ligaments with tendon grafts: a comparative biomechanical study. Am J Sports Med. 2003;31:648–55.
- Harris RI, Wallace AL, Harper GD, Goldberg JA, Sonnabend DH, Walsh WR. Structural properties of the intact and the reconstructed coracoclavicular ligament complex. Am J Sports Med. 2000;28:103–8.
- Rosso C, Martetschlager F, Saccomanno MF, Voss A, Lacheta L, Panel EDC, et al. High degree of consensus achieved regarding diagnosis and treatment of acromioclavicular joint instability among ESA-ESSKA members. Knee Surg Sports Traumatol Arthrosc. 2021;29:2325–32.
- Michlitsch MG, Adamson GJ, Pink M, Estess A, Shankwiler JA, Lee TQ. Biomechanical comparison of a modified Weaver–Dunn and a free-tissue graft reconstruction of the acromioclavicular joint complex. Am J Sports Med. 2010;38:1196–203.
- 41. Costic RS, Labriola JE, Rodosky MW, Debski RE. Biomechanical rationale for development of anatomical reconstructions of coracoclavicular

ligaments after complete acromioclavicular joint dislocations. Am J Sports Med. 2004;32:1929–36.

- Milewski MD, Tompkins M, Giugale JM, Carson EW, Miller MD, Diduch DR. Complications related to anatomic reconstruction of the coracoclavicular ligaments. Am J Sports Med. 2012;40:1628–34.
- Martetschlager F, Horan MP, Warth RJ, Millett PJ. Complications after anatomic fixation and reconstruction of the coracoclavicular ligaments. Am J Sports Med. 2013;41:2896–903.
- Kani KK, Porrino JA, Mulcahy H, Chew FS. Surgical techniques for management of acromioclavicular joint separations: review and update for radiologists. Skeletal Radiol. 2020;49:1195–206.
- Lee S, Bedi A. Shoulder acromioclavicular joint reconstruction options and outcomes. Curr Rev Musculoskelet Med. 2016;9:368–77.
- Sood A, Wallwork N, Bain GI. Clinical results of coracoacromial ligament transfer in acromioclavicular dislocations: a review of published literature. Int J Shoulder Surg. 2008;2:13–21.
- Berthold DP, Muench LN, Dyrna F, Uyeki CL, Cote MP, Imhoff AB, et al. Radiographic alterations in clavicular bone tunnel width following anatomic coracoclavicular ligament reconstruction (ACCR) for chronic acromioclavicular joint injuries. Knee Surg Sports Traumatol Arthrosc. 2021;29:2046–54.
- Kennedy BP, Rosenberg ZS, Alaia MJ, Samim M, Alaia EF. Radiographic features and complications following coracoclavicular ligament reconstruction. Skeletal Radiol. 2020;49:955–65.
- Singh B, Mohanlal P, Bawale R. Early failure of coracoclavicular ligament reconstruction using TightRope system. Acta Orthop Belg. 2016;82:119–23.
- Eigenschink M, Heuberer PR, Pauzenberger L, Garrigues GE, Achenbach L, Dimmen S, et al. Allo- and autografts show comparable outcomes in chronic acromioclavicular joint reconstruction: a systematic review. Knee Surg Sports Traumatol Arthrosc. 2021;29:2202–11.
- 51. Sircana G, Saccomanno MF, Mocini F, Campana V, Messinese P, Monteleone A, et al. Anatomic reconstruction of the acromioclavicular joint provides the best functional outcomes in the treatment of chronic instability. Knee Surg Sports Traumatol Arthrosc. 2021;29:2237–48.

#### **Publisher's Note**

Springer Nature remains neutral with regard to jurisdictional claims in published maps and institutional affiliations.

#### Page 10 of 10

#### Ready to submit your research? Choose BMC and benefit from:

- fast, convenient online submission
- thorough peer review by experienced researchers in your field
- rapid publication on acceptance
- support for research data, including large and complex data types
- gold Open Access which fosters wider collaboration and increased citations
- maximum visibility for your research: over 100M website views per year

#### At BMC, research is always in progress.

Learn more biomedcentral.com/submissions

