



# Safe Delivery of Postoperative Radiotherapy for Thymic Carcinoma Located on the Outflow Graft of a Left Ventricular Assist Device

Genki Edward Sato, MD,<sup>a,b</sup> Yukinori Matsuo, MD, PhD,<sup>a,\*</sup> Hideo Kanemitsu, MD, PhD,<sup>c</sup> Kenji Minatoya, MD, PhD,<sup>c</sup> Daisuke Nakajima, MD, PhD,<sup>d</sup> Hiroshi Date, MD, PhD,<sup>d</sup> Yasuaki Nakagawa, MD, PhD,<sup>e</sup> Takashi Mizowaki, MD, PhD<sup>a</sup>

<sup>a</sup>Department of Radiation Oncology and Image-Applied Therapy, Graduate School of Medicine, Kyoto University, Sakyo-ku, Kyoto, Japan

<sup>b</sup>Department of Radiation Oncology, Shiga General Hospital, Moriyama City, Shiga, Japan

<sup>c</sup>Department of Cardiovascular Surgery, Graduate School of Medicine, Kyoto University, Sakyo-ku, Kyoto, Japan

<sup>d</sup>Department of Thoracic Surgery, Graduate School of Medicine, Kyoto University, Sakyo-ku, Kyoto, Japan

<sup>e</sup>Department of Cardiovascular Medicine, Graduate School of Medicine, Kyoto University, Sakyo-ku, Kyoto, Japan

Received 25 February 2020; revised 11 September 2020; accepted 16 September 2020

Available online - 05 October 2020

## Introduction

Implantation of a left ventricular assist device (LVAD) improves survival rates for patients with severe heart failure.<sup>1</sup> Because cancer incidence increases with age,<sup>2</sup> there is a risk of developing cancer subsequent to the implantation surgery. Therefore, safe treatment of cancer in patients with LVAD is an important concern for thoracic oncologists. Several reports have assessed the feasibility of treatments for cancers distant from the LVAD graft site.<sup>3–5</sup> However, treatment of cancers directly involving the LVAD graft has not been addressed. Here, we report the first case of postoperative radiotherapy (PORT) for thymic squamous cell carcinoma located on the outflow graft of an LVAD.

## Case Report

A 69-year-old man, implanted with a cardiac resynchronization therapy defibrillator (CRT-D) for arterial fibrillation 8 years ago, exhibited dilated-phase hypertrophic cardiomyopathy and was fitted with an LVAD as a bridge to the transplant 4 years ago. During follow-up, he was diagnosed with a thymus tumor on the outflow graft of the LVAD by computed tomography (CT) (Fig. 1A–C). The clinical diagnosis of the tumor was thymoma, and he underwent surgery for total resection by a median sternotomy. The tumor was resected with a sufficient safety margin to the naked eye, and the intraoperative frozen section confirmed malignant thymoma and tumor-free resection lines. However, the final pathologic diagnosis was thymic squamous cell carcinoma with a microscopically positive margin (R1

resection), which was classified as pT1aN0M0 stage I according to the guidelines of the Union for International Cancer Control version 8. As the surgical margin was positive at the outflow graft of the LVAD, PORT was indicated. This decision was made by a multidisciplinary thoracic oncology team, including thoracic surgeons, pulmonologists, diagnostic radiologists, and radiation oncologists. Written informed consent was obtained from the patient.

A total dose of 66 Gy in 33 fractions with 6-MV photons was administered: 50 Gy in 25 fractions for the tumor bed and an additional 16 Gy in eight fractions at the surgical margin (Fig. 2A and B). The LVAD controller and CRT-D were placed outside the radiation field. Maximum doses were calculated as 68.3, 0.00, and 0.99 Gy for the graft, LVAD pump, and CRT-D, respectively. PORT was completed without device errors; the

\*Corresponding author.

Disclosure: The authors declare no conflict of interest.

Address for correspondence: Yukinori Matsuo, MD, PhD, Department of Radiation Oncology and Image-Applied Therapy, Graduate School of Medicine, Kyoto University, 54 Shogoin Kawahara-cho, Sakyo-ku, Kyoto 606-8507, Japan. E-mail: [ymatsuo@kuhp.kyoto-u.ac.jp](mailto:ymatsuo@kuhp.kyoto-u.ac.jp)

Cite this article as: Sato GE, et al. Safe Delivery of Postoperative Radiotherapy for Thymic Carcinoma Located on the Outflow Graft of a Left Ventricular Assist Device. *JTO Clin Res Rep* 2:100101

© 2020 The Authors. Published by Elsevier Inc. on behalf of the International Association for the Study of Lung Cancer. This is an open access article under the CC BY-NC-ND license (<http://creativecommons.org/licenses/by-nc-nd/4.0/>).

ISSN: 2666-3643

<https://doi.org/10.1016/j.jtocrr.2020.100101>



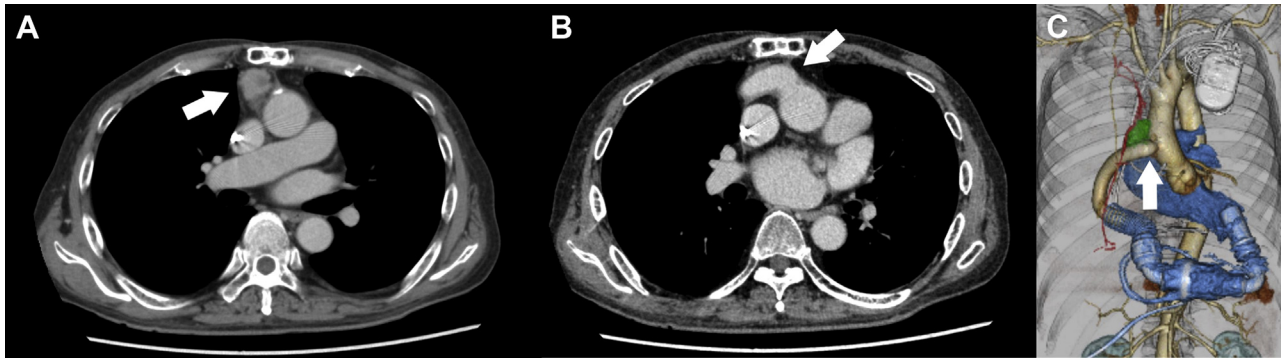

**Figure 1.** Diagnostic CT images before the surgery. (A) Axial view of CT (white arrow, thymic carcinoma). (B) Axial view of CT revealing the graft and anastomotic region (white arrow). (C) Reconstructed image of CT (green object, thymic carcinoma on the outflow graft of the LVAD; white arrow, the anastomotic region between the outflow graft and ascending aorta). CT, computed tomography; LVAD, left ventricular assist device.

settings of the LVAD and CRT-D were confirmed to be unchanged. Both warfarin and aspirin were used as antithrombotic therapy in peri- and post-PORT periods with a target international normalized ratio of 2 to 2.5. After the completion of PORT, the graft and anastomotic region were assessed by CT every few months. In the 13-month follow-up period, no evidence of cancer recurrence and no radiological change in the graft or anastomotic region were observed (Fig. 3A and B). However, the patient suddenly died at 18 months after PORT. LVAD was checked, and no problems were noted. An autopsy and a clinicopathologic conference were conducted to ascertain the cause of death. No macroscopic thrombosis or hemorrhage was observed in any of the organs, including the thorax. Microscopic examination around the graft and anastomotic region revealed only fibrosis without recurrence of malignancy, owing to the surgery and PORT for thymic carcinoma. The autopsy

did not suggest any cause of death. Ultimately, it was concluded that no association existed between the death of the patient and PORT.

## Discussion

Several studies have reported that electrical devices such as LVADs should be placed outside the radiation field during PORT and that lower-energy photon beams ( $\leq 10$  MV) should be used to prevent device errors induced by the photons and photoneutrons generated by the linear accelerator.<sup>5</sup> On the basis of this recommendation, we successfully performed PORT without any induced device errors.

The effect of PORT on the stability of device grafts and anastomotic regions was previously untested in humans. The material of the outflow graft is Dacron, reported to be tolerant of radiotherapy; 80-Gy irradiation did not affect the nature of the



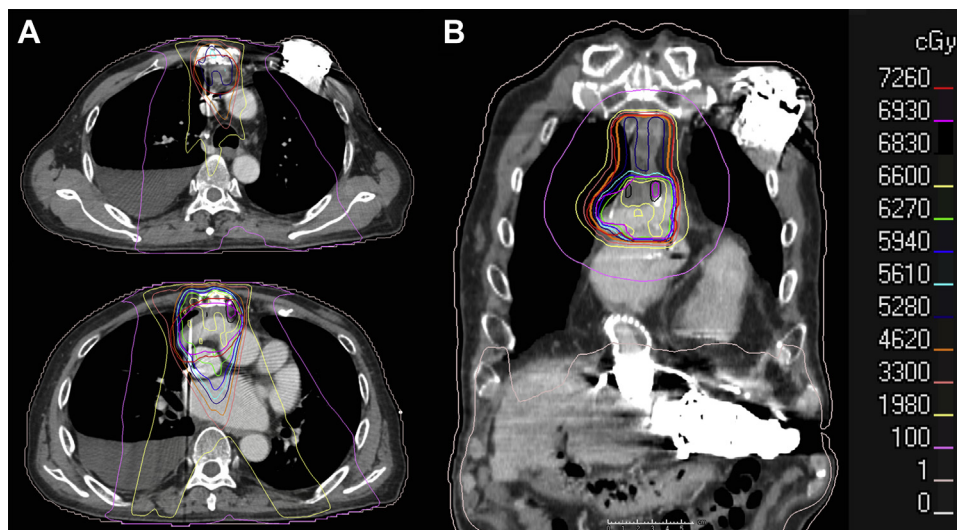

**Figure 2.** Dose distribution of PORT in (A) axial view and (B) coronal view. PORT, postoperative radiotherapy.



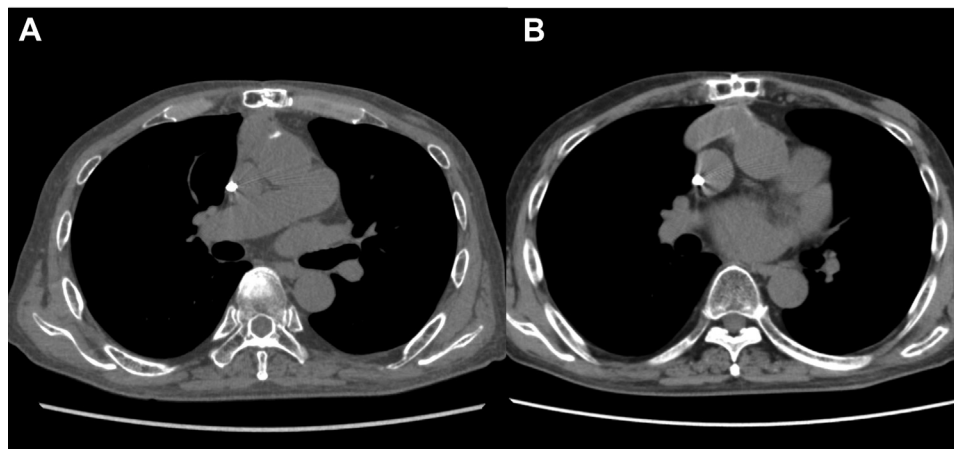

**Figure 3.** Follow-up CT images at 13 months after the initiation of PORT. (A) No evidence of cancer recurrence was observed. A soft tissue mass can be noted in the tumor bed. This mass revealed no change in size from immediately after the surgery until this CT, leading to its diagnosis as a postoperative scar. (B) No significant change was noted around the graft or anastomotic region. CT, computed tomography; PORT, postoperative radiotherapy.

Dacron tube.<sup>6</sup> Regarding irradiation to the anastomotic regions, a study in canines revealed that PORT for the anastomotic region of an abdominal aortic graft was feasible; the patency rate of the grafts was 100%, and no disunion, rupture, or aneurysm was observed.<sup>7</sup> However, minor thrombosis in the luminal surface was noted in one case, suggesting the irradiated graft and anastomotic regions should be closely monitored. In our study, the graft and anastomotic region of the LVAD were inevitably included in the radiation field owing to the location of the tumor. As thrombosis in the graft and extravasation from the anastomotic region are lethal events, these regions were closely monitored by CT for early detection and confirmed to be stable. Standard antithrombotic therapy could be given during that period. On the basis of the results of the autopsy and the clinicopathologic conference, PORT for the graft and anastomotic region was confirmed to be feasible in this case. Although it is difficult to come to a definitive conclusion regarding the safety of PORT, our study reveals that definitive cancer treatment by PORT may be feasible even if the tumor is located on the graft or anastomotic region.

## Declarations

### *Ethics Approval and Consent to Participate*

This study followed all dictates of the Helsinki Declaration.

### *Consent for Publication*

Written consent was obtained from the patient for publication of this report and any accompanying images.

## Acknowledgments

The English in this document has been checked by Editage (<https://www.editage.jp/>). Dr. Sato contributed to writing—original draft of the manuscript, Dr. Matsuo contributed to supervision of the manuscript. Drs. Kanemitsu, Minatoya, Nakajima, Date, Nakagawa, and Mizowaki contributed to writing—review and editing of the manuscript.

## References

1. Kirklin JK, Pagani FD, Kormos RL, et al. Eighth annual INTERMACS report: special focus on framing the impact of adverse events. *J Heart Lung Transplant.* 2017;36:1080-1086.
2. Thakkar JP, McCarthy BJ, Villano JL. Age-specific cancer incidence rates increase through the oldest age groups. *Am J Med Sci.* 2014;348:65-70.
3. Spano G, Stutz E, Elicin O, et al. Is it safe to irradiate the newest generation of ventricular assist devices? A case report and systematic literature review. *Artif Organs.* 2020;44:449-456.
4. Loyaga-Rendon RY, Inampudi C, Tallaj JA, Acharya D, Pamboukian SV. Cancer in end-stage heart failure patients supported by left ventricular assist devices. *ASAIO J.* 2014;60:609-612.
5. Emerson LY, Deek MP, Almendral J, Jabbour SK. Radiation therapy in patients with left ventricular assist device: a case report and literature review. *Pract Radiat Oncol.* 2016;6:e145-e147.
6. Seydel HG, Loomus MG, Krohmer JS, MacLean CJ. The effect of irradiation in the therapeutic dose range on vascular-graft material. *Radiology.* 1983;146:815-816.
7. Shu C, Guo Y, Zhou X, Wan H, Yan J, Yuan L. Effect of postoperative fractionated radiotherapy on canine ePTFE graft neointima and anastomotic stoma healing: a preliminary experimental study. *Asian J Surg.* 2011;34:121-127.