



Published in final edited form as:

Mod Pathol. 2012 February ; 25(2): 212–221. doi:10.1038/modpathol.2011.148.

Involvement of the PI3K/Akt Pathway in Myxoid/Round Cell Liposarcoma

Elizabeth G. Demicco¹, Keila E. Torres², Markus Ghadimi², Chiara Colombo², Svetlana Bolshakov², Aviad Hoffman², Tingsheng Peng², Judith V. M. G. Bovée³, Wei-lien Wang¹, Dina Lev², and Alexander J. Lazar^{1,2}

¹Department of Pathology, The University of Texas M. D. Anderson Cancer Center, Houston TX, U.S.A ²Sarcoma Research Center, The University of Texas M. D. Anderson Cancer Center, Houston TX, U.S.A ³Department of Pathology, Leiden University Medical Center, Leiden, The Netherlands

Abstract

The molecular determinates involved in the progression of myxoid liposarcoma to increased cellularity/round cell change are poorly understood. We studied the PI3K/Akt pathway in myxoid and round cell liposarcomas using a tissue microarray composed of 165 tumors from 111 patients, and mutational analysis of *PIK3CA* in 44 cases. Activating *PIK3CA* mutations were found in 6/44 cases, 14%; mutations were more frequent in round cell vs. myxoid tumors (5/15, 33% vs. 1/29, 3%; $p=0.013$). Complete loss of PTEN, an alternative mechanism for PI3K/Akt activation, was found in 13/111 (12%) cases and was mutually exclusive with *PIK3CA* mutation. Strong IGF1R expression was demonstrated in 14/39 (36%) of round cell and 11/58 (19%) of myxoid tumors ($p=0.062$). Activation of the PI3K pathway was confirmed using immunohistochemical analysis for downstream targets phospho-S6 ribosomal protein and phospho-4EBP1. Phospho-4EBP1 was increased in round cell tumors compared to myxoid tumors (24/30, 80% vs. 25/44, 57%; $p=0.038$) or tumors with treatment effect (10/24, 42%; $p=0.02$). Phospho-S6 was highly expressed in both myxoid and round cell tumors (29/47, 62% and 14/30, 47%, respectively; $p=0.2$). In tumors with *PIK3CA* mutation, any IGF1R expression, or loss of PTEN expression, phospho-4EBP1 was more frequently elevated compared to tumors without a known activating event in the PI3K pathway (55/72; 76% vs. 3/8, 38%; $p=0.033$). These findings suggest that activation of the PI3K/Akt pathway via activating mutation of *PIK3CA*, loss of PTEN, or IGF1R expression play a role in round cell transformation. The PI3K/Akt pathway may therefore provide a therapeutic target in round cell liposarcoma.

Keywords

Myxoid liposarcoma; round cell liposarcoma; PI3K; PTEN; IGF1R

Users may view, print, copy, download and text and data-mine the content in such documents, for the purposes of academic research, subject always to the full Conditions of use: http://www.nature.com/authors/editorial_policies/license.html#terms

Correspondence: Alexander J. Lazar MD/PhD, The University of Texas M. D. Anderson Cancer Center, Sarcoma Research Center, 1515 Holcombe Blvd, Unit 085, Houston, TX 77030-4009, Tel: (713)563-1843, Fax: (713)563-1848, alazar@mdanderson.org.

Disclosure/Conflict of interest: None of the authors have conflicts of interest.

Introduction

Myxoid liposarcoma is one of the more common soft tissue sarcomas, comprising ~33% of all liposarcomas and ~10% of all adult soft tissue sarcomas.(1) Tumors fall along a morphologic spectrum from paucicellular purely myxoid tumors to the more aggressive highly cellular round cell liposarcomas.(2–5) Both myxoid and round cell liposarcoma are characterized by chromosomal translocation, most frequently t(12;16) (*FUS-DDIT3*) or less commonly t(12;22) (*EWSR1-DDIT3*). (2, 6) The fusion oncoproteins thus created are thought to play a role in tumor initiation.(7–9) However, molecular factors associated with tumor progression, in particular round cell transformation, are poorly understood.

Recently, evidence has indicated a role for the PI3K/Akt pathway in myxoid to round cell progression. In carcinomas, the PI3K/Akt pathway is well characterized (Fig. 1), and is known to be positively regulated by increased expression of the tyrosine kinase growth factor receptor IGF1R,(10) activating mutations in *PIK3CA*,(11, 12) as well as by loss of PTEN, a lipid and protein phosphatase serving as an inhibitory factor.(13) Signaling through tyrosine kinase growth factor receptors via PI3K leads to phosphorylation of downstream intermediaries, including Akt and mTOR, and subsequent phosphorylation of targets such as S6 ribosomal protein and 4EBP1.(14)

In myxoid liposarcoma, overexpression of IGF1R has been reported to be associated with aggressive behavior and poor prognosis.(15) While Akt is constitutively expressed in both myxoid and round cell liposarcoma, it was more frequently found in its activated (phosphorylated) form in round cell tumors.(16) Moreover, *PIK3CA* mutations have recently been reported in 18% of myxoid and round cell liposarcoma; these mutations were associated with poor outcome.(17) *PIK3CA* mutations most frequently involved hotspots in the helical and kinase domains, specifically in exons 9 and 20. These same mutations are also seen in a variety of carcinomas,(12) where they are associated with activation of the PI3K/Akt pathway.(18, 19)

We hypothesized that activation of the PI3K/Akt pathway could be an important factor in progression of myxoid to round cell liposarcoma. We therefore used immunohistochemistry on a myxoid liposarcoma tissue microarray and *PIK3CA* mutational analysis to assess functional activation of the PI3K/Akt pathway, as well as the possible mechanism of this activation.

Materials and Methods

Patients and Tumor Tissues

Acquisition of tissue specimens and clinical information were approved by the Institutional Review Board (IRB) of The University of Texas M. D. Anderson Cancer Center (UTMDACC), and performed in accordance with Health Insurance Portability and Accountability Act (HIPAA) regulations.

Formalin-fixed, paraffin-embedded myxoid and round cell liposarcoma specimens with available tissue blocks collected between 1987 and 2009 were retrieved from UTMDACC

pathology archives, amounting to 165 unique tumors from 111 patients. All specimens were screened by at least two experienced soft tissue pathologists (Wang and/or Lazar as well as the primary clinical diagnosis). Only cases with classical histologic features of myxoid liposarcoma, consisting of small ovoid to round cells embedded in a prominent myxoid stroma characterized by a delicate plexiform vascular network, or round cell liposarcoma, with back to back primitive round cells with high nuclear: cytoplasmic ratios comprising >5% of tissue volume were included. (1) Treated cases with no areas of classic histology were included only if diagnosis was confirmed by prior biopsy or recurrent disease. For the purposes of this study, tumors were classified as (1) purely myxoid, (2) containing areas of increased cellularity (round cell) change, or (3) showing therapeutic effect in the form of either adipocytic maturation, or extensive hyalinization with scattered residual tumor cells. Only those with confirmed myxoid or round cell histology and containing tissue adequate for analytic purposes were included. These specimens comprised 43 biopsies and 127 resection specimens. An additional 18 tumors with unusual morphology (marked spindling, pleomorphism)(20), or where the diagnosis could not be definitively made on histologic review were excluded from the study, as were 10 cases with no viable tumor. Clinical information including demographic, tumor and therapeutic information was retrieved from patient medical records and from the UTMDACC soft tissue tumor database, and tabulated for correlative analysis. Sites of primary and metastatic tumors were categorized as extremity (leg or arm), superficial trunk (chest wall, back, buttock, flank), retroperitoneum/ intraabdominal, lung, bone, or paraspinal.

Tissue Microarray Construction

Hematoxylin and eosin (H&E)-stained sections were reviewed to define areas of pure myxoid or round cell change. An automated tissue microarray apparatus (ATA-27, Beecher Instruments, Sun Prairie, WI) was used, and 0.2 cm punch samples (two per case, 330 total) were obtained from the tumor blocks and formatted into 4 recipient blocks. In addition, 6 cases (2 paired punches/case) of normal fat, 3 atypical lipomatous tumors, 2 myxomas, and 2 pleomorphic liposarcomas were included for comparison. H&E staining of 4 μ m tissue microarray sections was used to verify all samples.

Immunohistochemical Analysis

Immunohistochemical staining was performed on tissue microarray sections, using 4- μ m-thick sections. Antigen retrieval was performed with 10mM sodium citrate buffer, pH6.0, for 10 minutes at 98° Celsius. An automated stainer (Ventana Medical Systems, Tucson, AZ) was used following the manufacturer's instructions, and commercially available antibodies against PTEN (clone 6H2.1, Dako, Carpinteria, CA; dilution 1:100), IGF1R (clone G11, Ventana; dilution 1:2 (prediluted)), phosphorylated 4EBP1 (p4EBP1) (Thr⁷⁰, 9455, Cell Signaling, Danvers, MA; dilution 1:100–1:200), phosphorylated S6 ribosomal protein (pS6) (Ser²³⁵/Ser²³⁶, 2211, Cell Signaling; dilution 1:100–1:200). Positive and negative controls were run in parallel. Sections were counterstained with hematoxylin. Labeling intensity for phosphorylated proteins was graded as high when tumor cells demonstrated diffuse, intense positive staining, and low when only weak staining was present. PTEN was considered to be negative when there was no staining in any tumor cells or weakly present only in rare tumor cells (constituting less than 10% of tumor mass), and

positive if there was expression in 10% of cells (the staining was most often uniformly positive or negative). Tumor-associated vessel endothelium was used as an internal positive control. IGF1R staining was graded as negative (staining in <10% of tumor cells)=0, weak, predominately cytoplasmic=1, or strong, predominately membranous=2. P4EBP1 and pS6 were graded as negative=0, weak=1, moderate=2, strong=3.

PIK3CA Genotyping

DNA was extracted from two 20- μ m-thick formalin-fixed paraffin-embedded tissue rolls cut from blocks with at least 80% tumor, using the QIamp DNA mini kit DNA isolation kit (Qiagen, Valencia, CA). Polymerase Chain Reaction (PCR) used primers PIK3CAex9F 5'-TGACAAAGAACAGCTCAAAGC-3', PIK3CAex9R 5'-TTAGCACTTACCTGTGACTCCA-3', PIK3CAex20F 5'-TGATGACATTGCATACATTCG-3' and PIK3CA20R 5'-TGTGTGGAAGATCCAATCCA-3' with appropriate controls. PCR products (exon 9, 98 base pairs; exon 20, 136 base pairs) were detected by gel electrophoresis in 2% agarose and amplicon bands purified using QIAquick gel extraction kit (Qiagen). Direct sequencing used the above primers for exons 9 or 20, respectively, ABI Prism dye terminator sequence ready reaction kit, and ABI prism 3100-Avant genetic analyzer (Applied Biosystems, Foster City, CA).

Cell Culture and Mutational Analysis

Myxoid liposarcoma cell lines 402-91 and 1765-92 and primary cell cultures L1187, L1357, L1434, and L2187, derived from 2 round cell and 2 myxoid liposarcomas, respectively were cultured as previously described. (21) Mutation analysis was performed on DNA extracted from cell lines as well as from corresponding frozen tumor tissue for primary cultures. Mutation analysis was performed for H1047R, E545K, and E542K in *PIK3CA* using TaqMan assay as previously described.(22) PTEN immunohistochemistry was performed using whole sections of the corresponding paraffin blocks of the primary cultures.

Statistical methods

Associations between histopathological features and immunophenotype were examined using the χ^2 test or Fisher's exact test where appropriate.

Results

Demographics

The study population consisted of 111 patients, including 68 men and 43 women (Table 1). Age at presentation ranged from 17 to 79 years (median 42). Primary tumors mainly occurred in the lower extremity (84%), with trunk (12%) and upper extremity (4%) comprising the remainder. Metastatic disease most frequently occurred in the retroperitoneum (34%), while other sites of metastasis included chest wall (20%), lung (16%), bone (14%), paraspinal area (13%), and flank (5%). 74 tumors were resected after treatment with either chemotherapy (n=35), radiation therapy (n=13), or both chemotherapy and radiotherapy (n=26).

Histopathological characteristics

165 tumors were included in the study, comprising 82 primary tumors, 56 metastases and 27 recurrent tumors (Table 2). There were 75 purely myxoid tumors, 43 tumors with areas of increased cellularity (round cell liposarcoma), and 45 tumors with histologic evidence of response to prior therapy in the form of adipocytic maturation or extensive hyalinization. Tumors represented on core biopsy tissue was more frequently from primary (29/43, 67% vs. 54/127, 43%, $p=0.0047$) and untreated tumors (40/43, 93% vs. 53/127, 42%, $p<0.0001$) compared to resection specimens. Complete or partial immunohistochemical profiles following tissue microarray analysis were compiled for 58 myxoid tumors, 36 round cell tumors and 37 tumors with therapy effect. Loss of tissue on the tissue microarray, uninterpretable staining artifact, or poor fixation, resulting in failure of internal controls to stain was most frequently seen in tissue core samples obtained from core needle biopsies and in older tissue specimens. These cases ($n=34$) were excluded from subsequent analyses.

PIK3CA mutation status

We first sought to confirm the prevalence of the most commonly reported point mutations in *PIK3CA*. Adequate tissue was available in 45 cases, including 18 myxoid, 10 round cell, and 17 tumors with treatment effect. Mutation status of two myxoid liposarcoma cell lines (402-91 and 1765-92), and 4 primary cell cultures was also investigated. Sufficient DNA was extracted in all but one case of myxoid liposarcoma. Mutations were found in 6/44, 14% of cases (Figure 2), and most frequently involved exon 20 (H1047R, 4 cases; G1049R, one case) (Table 3). One mutation in exon 9, E542K was identified. Four mutations involved round cell tumors and 2 involved treated cases. No mutations were found in myxoid tumors ($p=0.012$). We then reclassified treated tumors by their reported pretreatment histology as myxoid ($n=12$) or round cell ($n=5$). By this analysis, *PIK3CA* mutations were present in 1/29 (3%) of total myxoid tumors and 5/15 (33%) of round cell tumors ($p=0.013$). No mutation was identified in either myxoid liposarcoma cell line, or any of the 4 primary cell cultures.

Loss of PTEN

An alternative mechanism of activation of the PI3K/Akt pathway is loss of PTEN. Immunohistochemical studies were used to assess for the presence or absence of PTEN protein (Figure 3). There was complete loss of PTEN in 13/111, 12% of all cases. While no loss of PTEN was seen in tumors exhibiting treatment effect (0%, $p=0.0376$ vs. tumors without treatment effect) complete loss of PTEN was seen in 6/33, 18% of round cell tumors and 7/49 (14%) of myxoid tumors. Also, one of the primary cultures (L1434) demonstrated loss of PTEN protein expression.

IGF1R Expression

To determine if IGF1R could be involved in round cell transformation, we assessed IGF1R protein expression using immunohistochemistry (Figure 4). Strong staining was more frequent in round cell tumors compared to myxoid tumors and trended toward significance (14/39, 38% vs. 11/58, 19%; $p=0.062$). However, weak staining was present in both round cell and myxoid tumors (13/39, 33% vs. 25/58, 43%; $p=0.33$). In contrast, tumors with

treatment effect were less likely to have either strong (1/34, 3%; $p=0.004$) or weak staining (3/34, 9%; $p=0.001$) compared to tumors without treatment effect.

Phosphorylation of downstream targets of PI3K pathway

In order to confirm activation of the PI3K/Akt pathway, we next assessed levels of two phosphorylated downstream targets of the PI3K pathway, 4EBP1 and S6 ribosomal protein (Figure 5). pS6 ribosomal protein and p4EBP1 were present in 67/107 (63%) and 59/99 (60%) of all cases, respectively. High expression of pS6 was seen in 29/47 (62%) of myxoid tumors, 14/30 (47%) of round cell tumors, and 24/30 (80%) of tumors with evidence of treatment effect. There was no significant difference in pS6 expression between myxoid and round cell tumors.

In contrast, high levels of p4EBP1 were more frequently found in round cell liposarcoma compared to myxoid liposarcoma (24/30, 80% vs. 25/44, 57%; $p = 0.038$), while tumors with treatment effect were least likely to demonstrate high levels of p4EBP1 (10/24, 42%; $p=0.021$). Of note, there were no significant differences in either pS6 or p4EBP1 expression between treated myxoid or round cell tumors in areas without marked histologic evidence of response when compared to untreated tumors (data not shown).

Correlation of IGF1R expression, PIK3CA mutation and PTEN status with pS6 and p4EBP1

There were 31 cases with complete data on *PIK3CA* mutational status, PTEN loss, and IGF1R expression. No cases with *PIK3CA* mutation also had loss of PTEN. In contrast, weak cytoplasmic IGF1R expression was seen in 2 cases with loss of PTEN and 1 case with *PIK3CA* mutation, and strong IGF1R expression in 1 case with *PIK3CA* mutation.

There were 72 cases with any activating event in the PI3K/Akt pathway (PTEN loss, *PIK3CA* mutation, IGF1R expression) and 9 cases with no activating event (and complete data on all 3 activating factors.) In cases with an activating event, 55/72, 76% had high p4EBP1, vs. 3/8, 38% of cases with no activating event ($p=0.033$), while 43/72, 60% had high pS6 vs. 6/9, 67% of cases with no activating event ($p=0.74$).

In order to adjust for confounding effects of treatment response, we then excluded tumors with treatment effect and compared tumors with myxoid or round cell histology only and no hyalinization or adipocytic maturation. Unfortunately, complete data on all three activating events was not available in many cases, therefore, for the purposes of this analysis, tumors with known negativity in 2/3 factors, with the third (usually *PIK3CA* mutational status) unknown, were considered to be negative for an activating event. In these cases, presence of an activating event was significantly associated with high p4EBP1 (51/67, 76%, vs. 5/14, 36% $p=0.005$), but not with high pS6 (39/67, 58% vs. 5/14, 36% $p=0.12$). Thus, even in the absence of treatment effect, high pS6 was not significantly associated with activation of the PI3K pathway.

Discussion

We demonstrated that while evidence of PI3K pathway activation is seen in both myxoid and round cell liposarcoma, such activation is significantly associated with round cell

change. Tumors with round cell change were more likely to have strong membranous IGF1R expression or an activating mutation in *PIK3CA* than purely myxoid tumors. Moreover, activation of the PI3K/Akt pathway in round cell tumors was verified by the increased expression of p4EBP1 compared to myxoid tumors. Increased p4EBP1 in both myxoid and round cell tumors was significantly associated with activating events upstream in the PI3K/Akt pathway (IGF1R expression, PTEN loss, or *PIK3CA* mutation). Moreover, *PIK3CA* mutation and PTEN loss are mutually exclusive events, and were usually not seen in conjunction with increased IGF1R expression. Taken together, these findings support a role for increased flux through the PI3K/Akt pathway in round cell change, a form of tumor progression in myxoid liposarcoma. Our findings confirm and expand upon the findings of a previous high-throughput study demonstrating *PIK3CA* mutations and activation of the PI3K/Akt pathway in myxoid and round cell liposarcoma.(17)

In addition, we found differences in IGF1R, PTEN, p4EBP1, and pS6 expression between tumors with treatment response and tumors with myxoid or round cell morphology. One limitation of this finding is the paucity of viable tumor cells in treated tumors with extensive hyalinization. Interpretation may have been skewed by the presence of non-viable tumor cells or infiltrating cells such as histiocytes mimicking tumor cells. Nevertheless, the difference in p4EBP1 expression remained significant even when comparing only treated tumors with adipocytic maturation versus myxoid/round cell tumors. This suggests that the PI3K/Akt pathway is down-regulated in maturing tumor cells in response to therapy. However, residual foci of myxoid or round cell histology within treated tumors showed no significant difference in expression of pS6 or p4EBP1 compared to untreated tumors. The driving forces behind the response to therapy or lack thereof have yet to be elucidated.

Previously, Barretina *et al.* described the clustering of *PIK3CA* mutations in myxoid liposarcoma in exons 9 and 20, around codons 542, 545, and 1047, with mutations appearing in 13/71 (18%) of tumors.(17). We found a similar percentage of mutations in our cohort (6/44, (13%)), although our analysis was limited to the 2 hotspots in exons 9 and 20 and could not identify the remainder of the reported rare mutations elsewhere in the gene. Our cohort possessed less frequent mutations in the helical domain (exon 9) and more in the kinase domain (exon 20) than were previously described. Of note, in the prior study of myxoid liposarcoma, H1047R mutations were reportedly not associated with increased pAkt; this was postulated to be due to high level PTEN expression in these tumors.(17) We were unable to directly assess Akt phosphorylation status, as it was not robustly detectable in the formalin-fixed paraffin-embedded tissues used in this study. Nor did we find higher PTEN levels in tumors with H1047R mutation. This discrepancy may be due to the method of analysis (tissue immunohistochemistry vs. western blot). Nevertheless, the functionality of *PIK3CA* mutations in our cohort is supported by elevated levels of p4EBP1 in these cases.

PIK3CA mutation was previously reported to be associated with shortened disease specific survival. While the authors did not report on myxoid vs. round cell histology,(17) their finding would be in keeping with our discovery that *PIK3CA* mutations are more frequent in the more aggressive round cell tumors. Increased pAkt has also been reported in round cell

tumors,(16) lending additional support to a role for the PI3K pathway in driving round cell transformation and tumor aggression.

We assessed two downstream targets of the PI3K pathway in order to confirm pathway activation. 4EBP1 is a translational repressor, known to be a direct target of the mTOR complex, and is inactivated by phosphorylation, (14, 23) while phosphorylation of S6 ribosomal protein is thought to regulate protein translation.(24, 25) Previous reports have indicated that S6 and 4EBP1 are equivalent markers of PI3K activation.(26–28) However, we found that only p4EBP1 was associated with round cell liposarcoma or activating event in the PI3K/Akt pathway, while pS6 was only slightly elevated in these tumors. In fact, pS6 was most frequently seen at high levels in tumors with treatment effect, which were least likely to have evidence of an activating event in the PI3K pathway. One possible explanation for this finding is that S6 may be phosphorylated in tumors with treatment effect as part of the anti-apoptotic role of the PI3K pathway – a role that is known to involve the p70 S6 kinase responsible for the majority of S6 phosphorylation.(29, 30) Thus, elevated pS6 in treated tumors could represent cellular response to stress with activation of survival factors rather than an indicator of proliferation and transformation. Consistent with this theory, high levels of pS6 and p4EBP2 were each seen in 36% of tumors in our cohort without evidence of treatment effect and no known activating event in the PI3K pathway. Increased levels of both pS6 and p4EBP1 were then seen in tumors with activating events, although the change in expression only reached significance with p4EBP1. These findings suggest that in tumors without treatment effect, phosphorylation of S6 and 4EBP1 are both mediated by the PI3K pathway. However, the presence of phosphorylated S6 and 4EBP1 in 36% of tumors without IGF1R/*PIK3CA* mutation/*PTEN* loss suggests that additional mechanisms of increased flux through the PI3K/Akt pathway are present in myxoid and round cell liposarcoma. Other activated receptor tyrosine kinases, including PDGFRB and EGFR, have been identified in myxoid liposarcoma,(16) which may also lead to increased PI3K signaling. Additional studies are needed to further elucidate the myriad mechanisms by which PI3K/Akt signaling may be activated in these tumors.

No *PIK3CA* mutations were identified in 2 cell lines or 4 primary cell cultures from myxoid and round cell liposarcomas, although 1 of 4 primary cultures was found to have loss of *PTEN* expression. These cell lines and primary cultures could be used to model the role of the PI3K/Akt pathway in round cell transformation in myxoid liposarcoma, and to better understand the potential role of this pathway in tumor proliferation and invasion. Moreover, the primary cell culture with *PTEN* loss, and therefore activation of the PI3K pathway, may represent a valuable model in which to assess the efficacy of PI3K/Akt pathway inhibitors such as rapamycin or temsirolimus in treating these tumors. Additional study is needed to determine if the other cell lines and primary cultures may have other activating events in the PI3K pathway.

In summary, our findings posit a role for activation of the PI3K/Akt pathway in round cell transformation of myxoid liposarcoma. Mechanisms of activation include increased IGF1R, activating mutations in *PIK3CA*, as well as loss of *PTEN*. Preferentially increased levels of p4EBP1 are seen in round cell tumors, while pS6 may be affected by additional factors. Additional studies are needed to further elucidate the role of PI3K pathway activation in

driving round cell transformation. If our data are confirmed, they suggest that targeted therapy against factors involved in the PI3K/Akt pathway, such as mTOR, could someday play a role in treatment of aggressive round cell liposarcoma.

Acknowledgments

This work was supported in part by National Cancer Institute at the National Institutes of Health [RO1CA138345 grant to D.L.] and the M. D. Anderson Physician-Scientist Program (A.J.L.). We greatly appreciate the philanthropic support of the Lobo, Margolis, and Jackson families towards our liposarcoma research program. The authors are grateful to Prof. Dr. Pierre Aman (Lundberg Laboratory for Cancer Research (LLCR), Department of Pathology, Sahlgrenska Academy at University of Gothenburg, Gothenburg, Sweden) for providing myxoid liposarcoma cell lines 402-91 and 1765-92.

References

1. Antonescu, C.; Ladanyi, M. Myxoid Liposarcoma. In: Fletcher, CDM.; Unni, KK.; Mertens, F., editors. Pathology and Genetics of Tumors of Soft Tissue and Bone. IARC Press; Lyon: 2002. p. 40-3.
2. Antonescu CR, Tschernyavsky SJ, Decuseara R, et al. Prognostic impact of P53 status, TLS-CHOP fusion transcript structure, and histological grade in myxoid liposarcoma: a molecular and clinicopathologic study of 82 cases. Clin Cancer Res. 2001; 7:3977-87. [PubMed: 11751490]
3. Evans HL. Liposarcoma: a study of 55 cases with a reassessment of its classification. Am J Surg Pathol. 1979; 3:507-23. [PubMed: 534388]
4. Smith TA, Easley KA, Goldblum JR. Myxoid/round cell liposarcoma of the extremities. A clinicopathologic study of 29 cases with particular attention to extent of round cell liposarcoma. Am J Surg Pathol. 1996; 20:171-80. [PubMed: 8554106]
5. Kilpatrick SE, Doyon J, Choong PF, Sim FH, Nascimento AG. The clinicopathologic spectrum of myxoid and round cell liposarcoma. A study of 95 cases. Cancer. 1996; 77:1450-8. [PubMed: 8608528]
6. ten Heuvel SE, Hoekstra HJ, van Ginkel RJ, Bastiaannet E, Suurmeijer AJ. Clinicopathologic prognostic factors in myxoid liposarcoma: a retrospective study of 49 patients with long-term follow-up. Ann Surg Oncol. 2007; 14:222-9. [PubMed: 17058128]
7. Riggi N, Cironi L, Provero P, et al. Expression of the FUS-CHOP fusion protein in primary mesenchymal progenitor cells gives rise to a model of myxoid liposarcoma. Cancer Res. 2006; 66:7016-23. [PubMed: 16849546]
8. Kuroda M, Ishida T, Takanashi M, et al. Oncogenic transformation and inhibition of adipocytic conversion of preadipocytes by TLS/FUS-CHOP type II chimeric protein. Am J Pathol. 1997; 151:735-44. [PubMed: 9284822]
9. Perez-Losada J, Sanchez-Martin M, Rodriguez-Garcia MA, et al. Liposarcoma initiated by FUS/TLS-CHOP: the FUS/TLS domain plays a critical role in the pathogenesis of liposarcoma. Oncogene. 2000; 19:6015-22. [PubMed: 11146553]
10. Tao Y, Pinzi V, Bourhis J, Deutsch E. Mechanisms of disease: signaling of the insulin-like growth factor 1 receptor pathway--therapeutic perspectives in cancer. Nat Clin Pract Oncol. 2007; 4:591-602. [PubMed: 17898809]
11. Bachman KE, Argani P, Samuels Y, et al. The PIK3CA gene is mutated with high frequency in human breast cancers. Cancer Biol Ther. 2004; 3:772-5. [PubMed: 15254419]
12. Samuels Y, Velculescu VE. Oncogenic mutations of PIK3CA in human cancers. Cell Cycle. 2004; 3:1221-4. [PubMed: 15467468]
13. Vivanco I, Sawyers CL. The phosphatidylinositol 3-Kinase AKT pathway in human cancer. Nat Rev Cancer. 2002; 2:489-501. [PubMed: 12094235]
14. Carrera AC. TOR signaling in mammals. J Cell Sci. 2004; 117:4615-6. [PubMed: 15371520]
15. Cheng H, Dodge J, Mehl E, et al. Validation of immature adipogenic status and identification of prognostic biomarkers in myxoid liposarcoma using tissue microarrays. Hum Pathol. 2009; 40:1244-51. [PubMed: 19368956]

16. Negri T, Virdis E, Brich S, et al. Functional mapping of receptor tyrosine kinases in myxoid liposarcoma. *Clin Cancer Res*. 2010; 16:3581–93. [PubMed: 20522586]
17. Barretina J, Taylor BS, Banerji S, et al. Subtype-specific genomic alterations define new targets for soft-tissue sarcoma therapy. *Nat Genet*. 2010; 42:715–21. [PubMed: 20601955]
18. Yuan TL, Cantley LC. PI3K pathway alterations in cancer: variations on a theme. *Oncogene*. 2008; 27:5497–510. [PubMed: 18794884]
19. Miled N, Yan Y, Hon WC, et al. Mechanism of two classes of cancer mutations in the phosphoinositide 3-kinase catalytic subunit. *Science*. 2007; 317:239–42. [PubMed: 17626883]
20. Alaggio R, Coffin CM, Weiss SW, et al. Liposarcomas in young patients: a study of 82 cases occurring in patients younger than 22 years of age. *Am J Surg Pathol*. 2009; 33:645–58. [PubMed: 19194281]
21. Willems SM, Schrage YM, Bruijn IH, et al. Kinome profiling of myxoid liposarcoma reveals NF-kappaB-pathway kinase activity and casein kinase II inhibition as a potential treatment option. *Mol Cancer*. 2010; 9:257. [PubMed: 20863376]
22. van Eijk R, Licht J, Schrumpf M, et al. Rapid KRAS, EGFR, BRAF and PIK3CA mutation analysis of fine needle aspirates from non-small-cell lung cancer using allele-specific qPCR. *PLoS One*. 2011; 6:e17791. [PubMed: 21408138]
23. Gingras AC, Kennedy SG, O'Leary MA, Sonenberg N, Hay N. 4E-BP1, a repressor of mRNA translation, is phosphorylated and inactivated by the Akt(PKB) signaling pathway. *Genes Dev*. 1998; 12:502–13. [PubMed: 9472019]
24. Stewart MJ, Thomas G. Mitogenesis and protein synthesis: a role for ribosomal protein S6 phosphorylation? *Bioessays*. 1994; 16:809–15. [PubMed: 7840758]
25. Meyuhas O. Physiological roles of ribosomal protein S6: one of its kind. *Int Rev Cell Mol Biol*. 2008; 268:1–37. [PubMed: 18703402]
26. Iwenofu OH, Lackman RD, Staddon AP, et al. Phospho-S6 ribosomal protein: a potential new predictive sarcoma marker for targeted mTOR therapy. *Mod Pathol*. 2008; 21:231–7. [PubMed: 18157089]
27. Cen L, Arnoczky KJ, Hsieh FC, et al. Phosphorylation profiles of protein kinases in alveolar and embryonal rhabdomyosarcoma. *Mod Pathol*. 2007; 20:936–46. [PubMed: 17585318]
28. Dobashi Y, Suzuki S, Sato E, et al. EGFR-dependent and independent activation of Akt/mTOR cascade in bone and soft tissue tumors. *Mod Pathol*. 2009; 22:1328–40. [PubMed: 19648884]
29. Harada H, Andersen JS, Mann M, Terada N, Korsmeyer SJ. p70S6 kinase signals cell survival as well as growth, inactivating the pro-apoptotic molecule BAD. *Proc Natl Acad Sci U S A*. 2001; 98:9666–70. [PubMed: 11493700]
30. Downward J. PI 3-kinase, Akt and cell survival. *Semin Cell Dev Biol*. 2004; 15:177–82. [PubMed: 15209377]

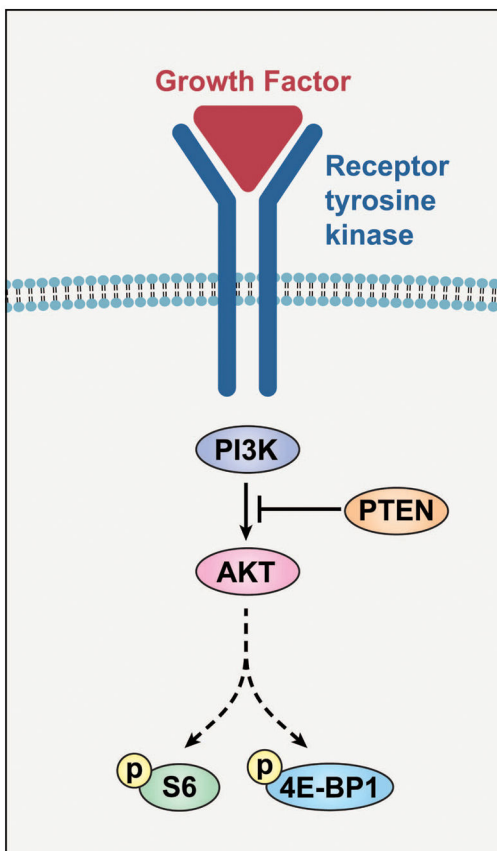

Figure 1.

PI3K/Akt pathway. Binding of growth factor to a receptor tyrosine kinase, such as IGF1R, activates PI3K, which phosphorylates a signaling molecule, phosphatidylinositol (PIP₂), to its active form (PIP₃). This in turn triggers a subsequent signaling cascade via Akt that results in phosphorylation of downstream targets such as S6 and 4EBP1. PI3K signaling is inhibited by PTEN, which dephosphorylates PIP₃ to PIP₂, thereby returning it to the inactive state.

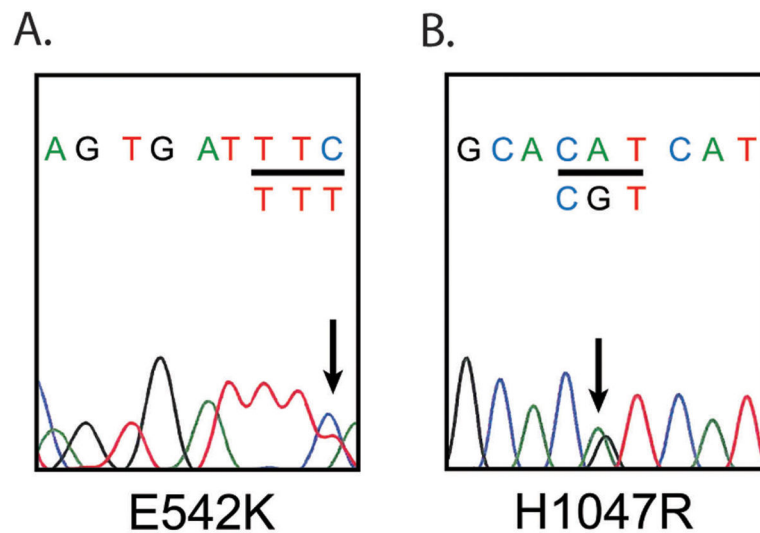

Figure 2.

PIK3CA exon 9 and 20 sequencing was performed in 44 patients on the TMA. Examples of Sanger sequencing for exon 9 and 20 mutations are displayed. A) Exon 9, E542K. B) Exon 20, H1047R. H1047R was the most frequently seen *PIK3CA* mutation in our cohort. The mutated base pair is denoted by black arrow on DNA sequence tracing, and codon change under affected codon (underlined in black). Reverse sequence pictured for (A), and forward sequence for (B). The non-mutated wild type allele serves as an internal control.

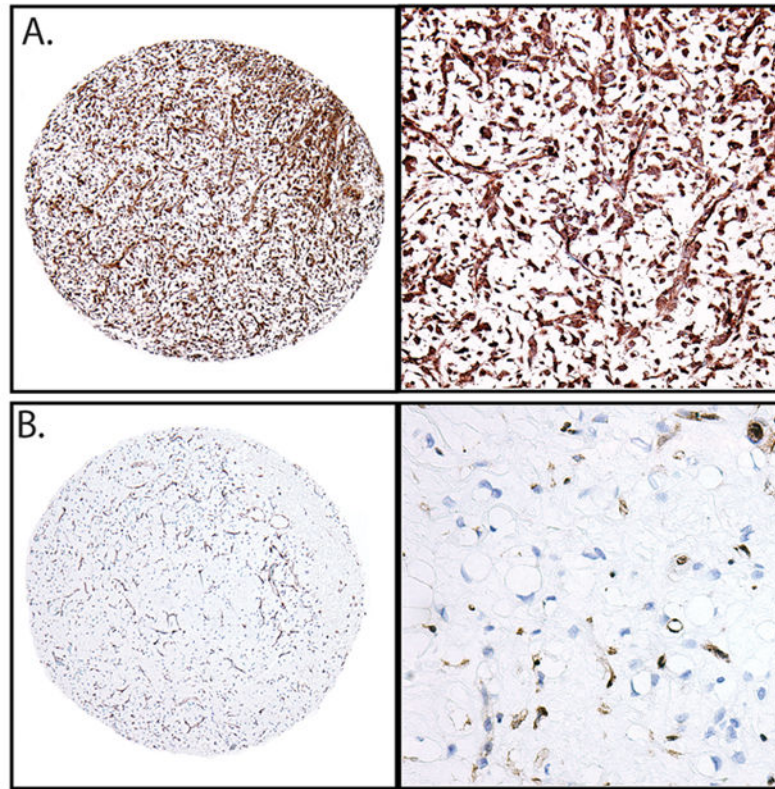

Figure 3. Immunohistochemical assessment of PTEN expression in myxoid and round cell liposarcoma. A) Round cell liposarcoma with retained expression. B) Myxoid liposarcoma with loss of PTEN. Vascular endothelium and scattered mast cells show retained PTEN expression, while tumor cells are negative. (Left, 40X, right 200X, original magnification).

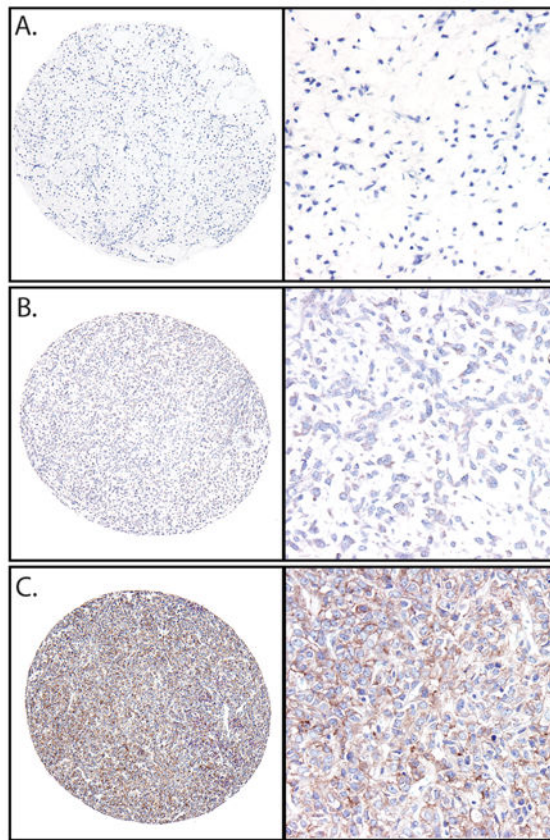

Figure 4. IGF1R in myxoid and round cell liposarcoma. A) Negative IGF1R immunohistochemical stain in myxoid liposarcoma. B) weak and C) strong IGF1R expression in round cell liposarcomas. (Left, 40X, right 200X, original magnification)

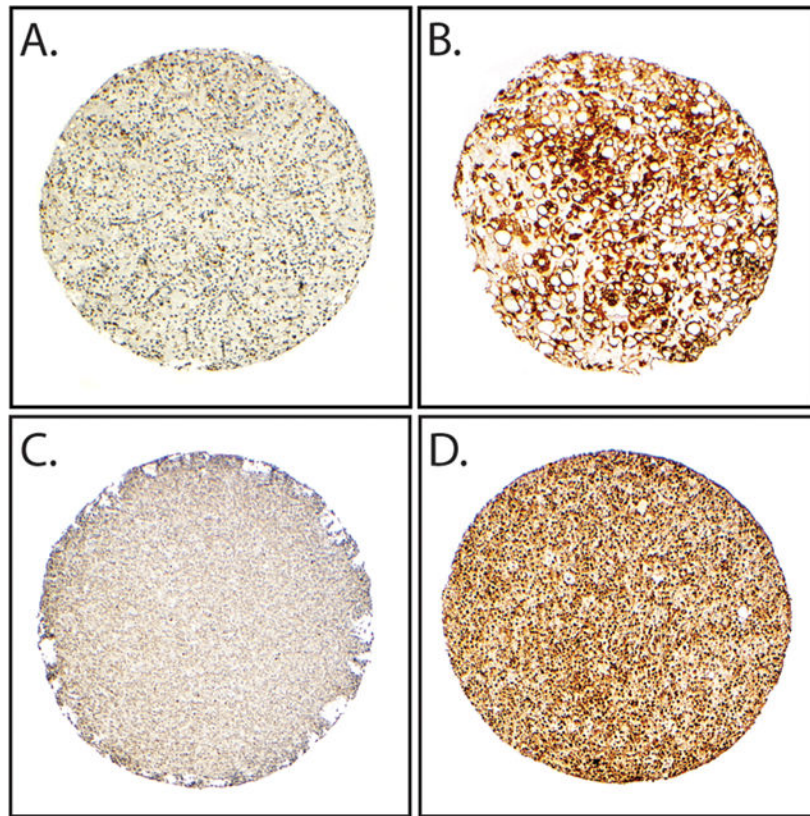

Figure 5. Phospho-S6 and 4EBP1 expression in myxoid and round cell liposarcoma. A and B) Immunohistochemical stains demonstrating low and high expression of pS6, respectively. C and D) low and high expression of p4EBP1, respectively. (40X, original magnification).

Table 1

Clinical features of myxoid liposarcoma cases included in tissue microarray

Age	42 (range 17–79)	
Gender	n	% Total cases
Male	68	61%
Female	43	39%
Primary tumor site		
Lower extremity	70	84%
Trunk	10	12%
Upper extremity	3	4%
Metastatic tumor site		
Retroperitoneum	19	34%
Chest wall	11	20%
Lung	9	16%
Bone	8	14%
Paraspinal	7	13%
Flank	3	5%
Pre-resection therapy		
None	91	55%
Chemotherapy	35	21%
Chemoradiation	26	16%
Radiation	13	8%

Table 2

Histologic features of myxoid liposarcoma cases included in tissue microarray

	Primary	Metastatic	Recurrent
Total (n = 165)	82	56	27
Myxoid	33	28	15
Round Cell	15	17	11
Adipocytic maturation/hyalinization	34	11	1

Author Manuscript

Author Manuscript

Author Manuscript

Author Manuscript

Table 3*PIK3CA* mutations in myxoid liposarcoma

Total (n = 44)	WT	Exon 9	Exon 20	
		E542K	H1047R	G1049R
Myxoid (n = 17)	17	0	0	0
Round cell (n = 10)	6	1	2	1
Adipocytic maturation/hyalinization (n = 17)	15	0	2	0

Author Manuscript

Author Manuscript

Author Manuscript

Author Manuscript