



# Case Report: BAF-Opathies/SSRIDDs Due to a *de novo* ACTL6A Variant, Previously Considered to Be Heart-Hand Syndrome

Zhuang-Zhuang Yuan<sup>1,2,3</sup>, Xiao-Hui Xie<sup>1</sup>, Heng Gu<sup>1</sup>, Wei-Zhi Zhang<sup>1</sup>, Yi-Qiao Hu<sup>2</sup>, Yi-Feng Yang<sup>1</sup> and Zhi-Ping Tan<sup>1\*</sup>

<sup>1</sup> Department of Cardiovascular Surgery, Clinical Center for Gene Diagnosis and Therapy, The Second Xiangya Hospital of Central South University, Changsha, China, <sup>2</sup> Department of Cell Biology, School of Life Sciences, Central South University, Changsha, China, <sup>3</sup> Hunan Key Laboratory of Animal Models for Human Diseases, School of Life Sciences, Central South University, Changsha, China

**Purpose:** This study aims to identify genetic lesions in patients with congenital heart disease (CHD) with or without other phenotypes. In this study, over 400 patients were recruited and several novel variants in known causative genes were identified. A Chinese patient clinically diagnosed with HHS (patent ductus arteriosus, persistent left superior vena cava, and congenital absence of left arm radius) was included in the study cohort.

### **OPEN ACCESS**

## Edited by:

Binbin Wang, Chinese Academy of Sciences, China

### Reviewed by:

Qiji Liu, Shandong University, China Kun Sun, Shanghai Jiaotong University, China

> \*Correspondence: Zhi-Ping Tan zhipingtan@csu.edu.cn

#### Specialty section:

This article was submitted to Cardiovascular Genetics and Systems Medicine, a section of the journal Frontiers in Cardiovascular Medicine

> Received: 11 May 2021 Accepted: 14 July 2021 Published: 13 August 2021

#### Citation:

Yuan Z-Z, Xie X-H, Gu H, Zhang W-Z, Hu Y-Q, Yang Y-F and Tan Z-P (2021) Case Report: BAF-Opathies/SSRIDDs Due to a de novo ACTL6A Variant, Previously Considered to Be Heart-Hand Syndrome. Front. Cardiovasc. Med. 8:708033. doi: 10.3389/fcvm.2021.708033 **Methods:** Targeted, whole exome, and Sanger sequencing were performed to identify genetic lesions. The effects of the variant on ACTL6A RNA and protein were assessed using bioinformatics analysis.

**Results:** At the start of the study, no mutations in known and candidate causative genes associated with CHD were identified. Seven years later, we noticed craniofacial deformities and identified a *de novo* heterozygous deletion variant in ACTL6A (NM\_004301, c.478\_478delT; p.F160Lfs\*9). Intellectual disability and short stature were identified by a follow-up visit 10 years later. This variant leads to frameshift sequences and a premature termination codon and may affect the features of proteins. According to the nonsense-mediated mRNA decay theory, this variant may induce the decay of ACTL6A mRNA in patients.

**Conclusion:** Our study reported the first ACTL6A variant in a Chinese individual, providing further evidence that ACTL6A is involved in heart and upper limb skeletal and intellectual development, thereby expanding the spectrum of ACTL6A variants. Thus, mutation analysis of the ACTL6A gene should be considered in patients with BAF-opathies or heart-hand syndromes due to potential misdiagnosis. Craniofacial dysmorphisms and intellectual disability are key to distinguishing these two diseases clinically, and attention to developmental delay/intellectual disability and craniofacial deformities will contribute to the diagnosis of BAF-opathies.

Keywords: heart-hand syndromes, BAF-opathies, SSRIDDs, Actl6a, craniofacial dysmorphisms, intellectual disability

1

# INTRODUCTION

Heart-hand syndrome (HHS) is a class of autosomal dominant hereditary diseases characterized by upper limb skeletal deformities and congenital cardiac defects. According to the different combinations of heart and upper limb defects, heart-hand syndromes can be classified roughly into four categories (1).

The most common type is Holt-Oram syndrome (MIM# 142900), which is composed of skeletal radial ray abnormalities and cardiac malformations that mainly include atrial and/or ventricular septal defects. The skeletal defects may be unilateral and asymmetrical and vary from subtle to frank phocomelia. Incidence is estimated to be around 1 in 100,000 individuals (2). Deleterious mutations in TBX5 and SALL4 are the genetic lesions of Holt-Oram syndrome (3).

HHS II (Tabatznik's syndrome) is rare and characterized by upper limb malformations (hypoplastic deltoids; skeletal anomalies in the humeri, radius, ulnae, and thenar bones; and brachydactyly type D) and congenital cardiac arrhythmias (1).

HHS III (Spanish type) is poorly understood and characterized by cardiac conduction diseases and brachydactyly type C (4).

The potential HHS IV (Slovenian type) was first proposed in 2005 and characterized by arrhythmia, dilated cardiomyopathy (DCM), and a unique type of brachydactyly with mild hand and severe foot malformations (5).

BRG1-associated factor chromatin remodeling complex (BAF complex, or SWI/SNF) disorder is a specific group of developmental delay (DD)/intellectual disability (ID) syndromes with distinctive craniofacial dysmorphisms, variable congenital anomalies, and acral defects, also termed "BAF-opathies" and "SWI/SNF-related intellectual disability disorders" (SSRIDDs), such as Coffin-Siris syndrome (6, 7). Actin-like 6A (ACTL6A, MIM# 604958), members of BAF complex, have been reported as causative genes in four BAF-opathy individuals (8, 9).

# MATERIALS AND METHODS

Whole peripheral blood samples from the patient and his family were obtained and stored in ethylenediaminetetraacetic acid tubes. Genomic DNA was extracted using the QIAamp DNA Blood Mini Kit (250) (Qiagen, Valencia, CA, USA).

The primers were designed using PrimerQuest and NCBI-Primer design tools. PCR conditions consisted of 94°C for 30 s,  $55^{\circ}C$  for 30 s, and 72°C for 1 min, for a total of 35 cycles using 2× Power Taq PCR MasterMix (BioTeke, Beijing, China). PCR products were electrophoresed on a 1% agarose gel. The PCR fragment was subsequently cut, and the purified fragments were sequenced on a 3730XL sequencer (Applied Biosystems).

Targeted sequencing and whole-exome sequencing (WES) were mainly conducted by the BerryGenomics Bioinformatics Institute. The gene panel of targeted sequencing contained a series of known and candidate genes associated with congenital heart disease. Exomes were captured using Agilent SureSelect Human All Exon V6 kits and sequenced on an Illumina NovaSeq6000 (Illumina Inc., San Diego, USA). The WES

data filtration strategy was based on previously published literature (10).

# RESULTS

## **Clinical Phenotypes**

The proband was born in 2007, weighing 2,600 g with 49 cm in length after a gestation period of 39 weeks. The patient was weak and susceptible to illness as a child. A heart murmur was detected in the patient at a local hospital at the age of 1. For further treatment, his family requested hospitalization when he was 3 years old. After examination, he was diagnosed with HHS (patent ductus arteriosus, persistent left superior vena cava, and congenital absence of left arm radius) (Figures 1A, 2A). PDA ligation under general anesthesia was performed in the patient, and the procedure was successful (Figure 1B). After obtaining consent from the patient's parents, we recruited their blood and inquired about their family and previous medical history (Figure 3A). In addition, craniofacial dysmorphisms were observed in the patient. Ten years later, we visited the patient and inquired about his physical and study conditions in detail. At the time of the visit, the patient was 152 cm tall, weighed 42 kg, and was able to communicate normally. His grades were between 20 and 40 in all subjects (total score 100-120/subject), near the bottom of his class. According to the latest version of "the height and weight percentile table of Chinese people aged 0-18 years" released by the Capital Pediatric Research Institute, the height and weight of the proband were lower than 90 and 80% of the same age group (13.5 years old), respectively. Mild intellectual disability (IQ 59) was detected using the Wechsler Intelligence Scale. An imbalance of the dorsal muscles was observed (Figure 2B). Combined with sequencing results, we concluded that the proband had BAF-opathies.

## **Genetics Analysis**

Given that the patient's clinical diagnosis was heart-hand syndrome, we screened the *TBX5*, *SALL4*, and *LMNA* genes, but no deleterious variation was found. Subsequently, targeted sequencing, including a panel of genes associated with congenital heart disease, was performed on the patient.

Whole-exome sequencing was conducted to generate 12.4 GB data with 99% coverage and a depth of  $>100\times$  in this patient. After data filtration, a novel heterozygous variant of ACTL6A (NM\_004301, c.478\_478delT; p.F160Lfs\*9) was identified. This variant led to frameshift sequences and a premature termination codon, potentially affecting the features of the resulting proteins. According to the nonsense-mediated mRNA decay theory, this variant may induce the decay of ACTL6A mRNA in patients. Bioinformatics analysis predicted that this variant was deleterious.

Sanger sequencing was performed to validate this variant (**Figure 3B**). Cosegregation analysis showed that this is a *de novo* variant and does not exist in the 1,000 Genome Browser, ExAC Browser, Exome Variant Server, gnomAD browser, or 200 unrelated ethnically matched healthy controls. The amino acid sequence was highly conserved (**Figure 3C**). There is a large

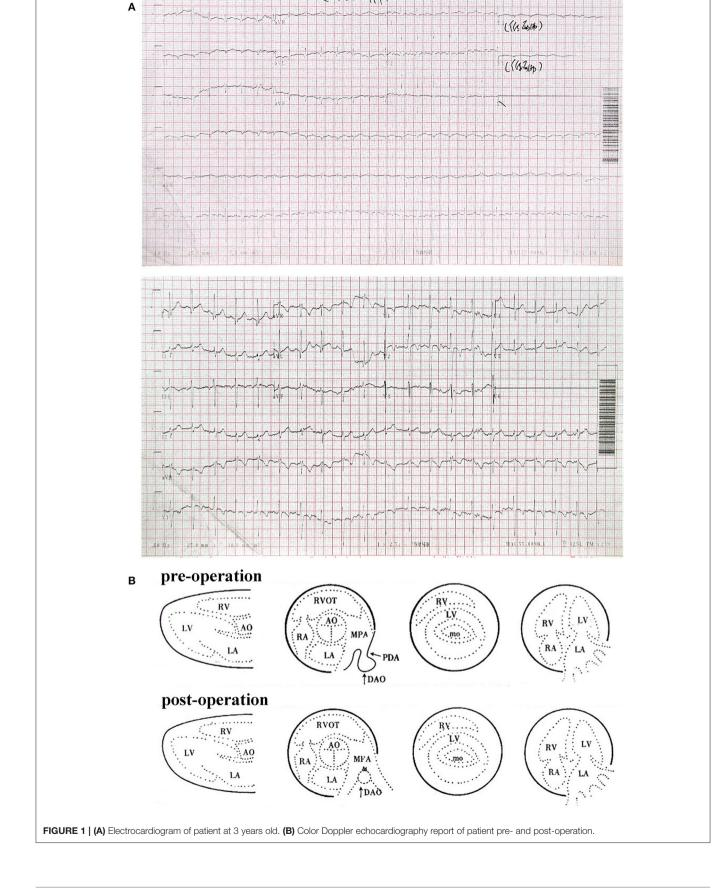

M.117

×.....

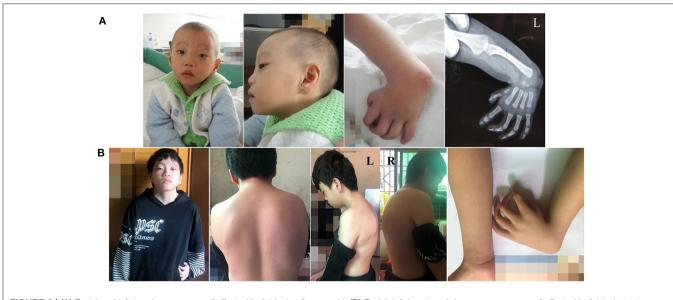

FIGURE 2 | (A) Facial and left-hand appearance of affected individual at 3 years old. (B) Facial, left-hand, and dorsum appearance of affected individual at 14 years old.

distinction between the standard and mutant protein models constructed with SWISS-MODEL, which may affect the assembly of the BAF complex (11) (**Figure 3D**).

## DISCUSSION

Clinical diagnosis is crucial for etiology and genetic counseling. In this study, based on patent ductus arteriosus, persistent left superior vena cava and congenital absence of left arm radius, the proband was diagnosed with HHS, while craniofacial deformities and ID were ignored. Seven years later, combined with sequencing results, we initially diagnosed the patient with a new and recently reported BAF-opathy and confirmed ID and imbalance of dorsal muscles at a follow-up visit (8, 9).

To the best of our knowledge, two studies involving four patients with ACTL6A variants have been previously reported. The variants included p.Arg377Trp (two patients), p.Glu227Gln, and r.1134\_1221del. DD/ID is a common phenotype in all cases; only two individuals with the p.Arg377Trp variant manifest heart defects and hernias (8). Craniofacial dysmorphisms are also common but may be mild and nonspecific. In addition, other congenital defects, such as toes and finger syndactyly/clinodactyly/overriding, hypospadias, laryngomalacia, and renal alterations were observed (9).

Mutations in genes encoding components of the BAF complex, such as ARID1B, ARID1A, ARID2, SMARCA2, SMARCA4, SMARCB1, SMARCC2, SMARCE1, SOX11, DPF2, and BICRA, cause a range of disorders, including syndromic intellectual disability, Coffin-Siris syndrome (CSS), and Nicolaides-Baraitser syndrome (NCBRS) (6, 12–18). Two terms, "SWI/SNF related intellectual disability disorders" (SSRIDDs) and "BAF-opathies," have been proposed to represent the full range of these diseases (8, 10).

In conclusion, we identified a novel deletion variant that caused a truncated sequence and may induce the decay of ACTL6A mRNA, according to the nonsense-mediated mRNA decay theory. The symptoms of our patient were highly consistent with BAF-opathies and had a more severe acral phenotype. As common phenotypes of BAF-opathies and hearthand syndrome, congenital heart defect and acral deformity are more noticeable, making it easier to diagnose this syndrome. Thus, a focus on DD/ID and craniofacial deformities is likely to contribute to the diagnosis of BAF-opathies and SSRIDDs.

# DATA AVAILABILITY STATEMENT

The datasets presented in this study can be found in online repositories. The names of the repository/repositories and accession number(s) can be found below: The Sequence Read Archive (SRA).

# **ETHICS STATEMENT**

The studies involving human participants were reviewed and approved by Ethics Committee of the Second Xiangya Hospital of the Central South University. Written informed consent to participate in this study was provided by the participants' legal guardian/next of kin. Written informed consent was obtained from the minor(s)' legal guardian/next of kin for the publication of any potentially identifiable images or data included in this article.

# AUTHOR CONTRIBUTIONS

Z-PT: conceptualization. Z-PT and Z-ZY: data curation and formal analysis. Z-PT and Y-FY: funding acquisition. Z-ZY

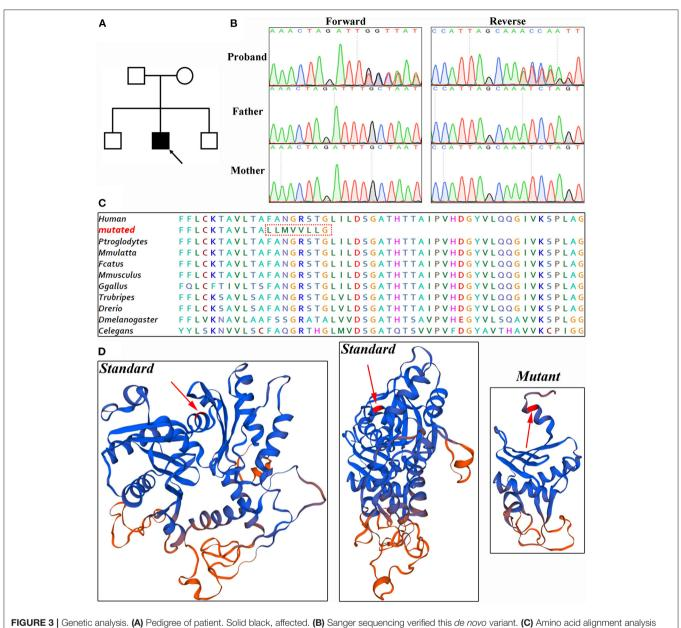

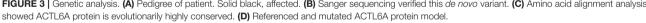

and X-HX: investigation. Z-ZY, HG, and Y-QH: validation and methodology. Z-ZY: writing—original draft. Z-PT, Z-ZY, X-HX, HG, W-ZZ, Y-QH, and Y-FY: writing—review and editing. All authors contributed to the article and approved the submitted version.

# FUNDING

The study was supported by grants from the National Natural Science Foundation of China (Grant Number: 81970268, 81470445, and 81570288).

# ACKNOWLEDGMENTS

We thank the patient, his family members, and control subjects who provided samples and clinical information for this study.

# SUPPLEMENTARY MATERIAL

The Supplementary Material for this article can be found online at: https://www.frontiersin.org/articles/10.3389/fcvm. 2021.708033/full#supplementary-material

# REFERENCES

- Basson CT, Solomon SD, Weissman B, MacRae CA, Poznanski AK, Prieto F, et al. Genetic heterogeneity of heart-hand syndromes. *Circulation (New York,* N.Y.). (1995) 91:1326-9. doi: 10.1161/01.CIR.91.5.1326
- 2. Basson CT. Holt-Oram syndrome vs. heart-hand syndrome. *Circulation*. (2000) 101:E191. doi: 10.1161/01.CIR.101.18.e191
- 3. Vanlerberghe C, Jourdain A-S, Ghoumid J, Frenois F, Mezel A, Vaksmann G, et al. Holt-Oram syndrome: clinical and molecular description of 78 patients with TBX5 variants. *Eur J Hum Genet.* (2019) 27:360-8. doi: 10.1038/s41431-018-0303-3
- 4. Šinkovec M, Petrovič D, Volk M, Peterlin B. Familial progressive sinoatrial and atrioventricular conduction disease of adult onset with sudden death, dilated cardiomyopathy, and brachydactyly. a new type of heart-hand syndrome? *Clin Genet.* (2005) 68:155-60. doi: 10.1111/j.1399-0004.2005.00476.x
- Zaragoza MV, Hakim SA, Hoang V, Elliott AM. Heart-hand syndrome IV: a second family with LMNA-related cardiomyopathy and brachydactyly. *Clin Genet*. (2016) 91:499-500. doi: 10.1111/cge.12870
- Santen GWE, Aten E, Sun Y, Almomani R, Gilissen C, Nielsen M, et al. Mutations in SWI/SNF chromatin remodeling complex gene ARID1B cause Coffin-Siris syndrome. *Nat Genet.* (2012) 44:379-80. doi: 10.1038/ng.2217
- Bögershausen N, Wollnik B. Mutational landscapes and phenotypic spectrum of SWI/SNF-related intellectual disability disorders. *Front Mol Neurosci.* (2018) 11:252. doi: 10.3389/fnmol.2018.00252
- Pascolini G, Agolini E, Novelli A, Majore S, Grammatico P. The p.Arg377Trp variant in ACTL6A underlines a recognizable BAF-opathy phenotype. *Clin Genet.* (2020) 97:672-4. doi: 10.1111/cge.13682
- Marom R, Jain M, Burrage LC, Song I-W, Graham BH, Brown CW, et al. Heterozygous variants in ACTL6A, encoding a component of the BAF complex, are associated with intellectual disability. *Hum Mutat.* (2017) 38:1365-71. doi: 10.1002/humu.23282
- Yuan ZZ, Fan LL, Jiang ZC, Yang YF, Tan ZP. A novel nonsense MMP21 variant causes dextrocardia and congenital heart disease in a han chinese patient. *Front Cardiovasc Med.* (2020) 7:582350. doi: 10.3389/fcvm.2020.582350
- Mashtalir N, Suzuki H, Farrell DP, Sankar A, Luo J, Filipovski M, et al. A structural model of the endogenous human BAF complex informs disease mechanisms. *Cell.* (2020) 183:802-17.e24. doi: 10.1016/j.cell.2020.09.051
- Barish S, Barakat TS, Michel BC, Mashtalir N, Phillips JB, Valencia AM, et al. BICRA, a SWI/SNF complex member, is associated with BAF-disorder related phenotypes in humans and model organisms. *Am J Hum Genet.* (2020) 107:1096-112. doi: 10.1016/j.ajhg.2020.11.003

- Machol K, Rousseau J, Ehresmann S, Garcia T, Nguyen TT, Spillmann RC, et al. Expanding the spectrum of BAF-related disorders: *de novo* variants in SMARCC2 cause a syndrome with intellectual disability and developmental delay. *Am J Hum Genet.* (2019) 104:164-78. doi: 10.1016/j.ajhg.2018. 11.007
- Vasileiou G, Vergarajauregui S, Endele S, Popp B, Büttner C, Ekici Ab, et al. Mutations in the BAF-complex subunit DPF2 are associated with Coffin-Siris syndrome. Am J Hum Genet. (2018) 102:468-79. doi: 10.1016/j.ajhg.2018.01.014
- Tsurusaki Y, Okamoto N, Ohashi H, Kosho T, Imai Y, Hibi-Ko Y, et al. Mutations affecting components of the SWI/SNF complex cause Coffin-Siris syndrome. *Nat Genet.* (2012) 44:376-8. doi: 10.1038/n g.2219
- Bowling KM, Thompson Ml, Amaral MD, Finnila CR, Hiatt SM, Engel KL, et al. Genomic diagnosis for children with intellectual disability and/or developmental delay. *Genome Med.* (2017) 9:43. doi: 10.1186/s13073-017-0433-1
- Van Houdt JK, Nowakowska BA, Sousa SB, van Schaik BDC, Seuntjens E, Avonce N, et al. Heterozygous missense mutations in SMARCA2 cause Nicolaides-Baraitser syndrome. *Nat Genet.* (2012) 44:445-9, S1. doi: 10.1038/ng.1105
- Tsurusaki Y, Koshimizu E, Ohashi H, Phadke S, Kou I, Shiina M, et al. *De novo* SOX11 mutations cause Coffin-Siris syndrome. *Nat Commun.* (2014) 5:4011. doi: 10.1038/ncomms5011

**Conflict of Interest:** The authors declare that the research was conducted in the absence of any commercial or financial relationships that could be construed as a potential conflict of interest.

**Publisher's Note:** All claims expressed in this article are solely those of the authors and do not necessarily represent those of their affiliated organizations, or those of the publisher, the editors and the reviewers. Any product that may be evaluated in this article, or claim that may be made by its manufacturer, is not guaranteed or endorsed by the publisher.

Copyright © 2021 Yuan, Xie, Gu, Zhang, Hu, Yang and Tan. This is an open-access article distributed under the terms of the Creative Commons Attribution License (CC BY). The use, distribution or reproduction in other forums is permitted, provided the original author(s) and the copyright owner(s) are credited and that the original publication in this journal is cited, in accordance with accepted academic practice. No use, distribution or reproduction is permitted which does not comply with these terms.