

CASE REPORT

Open Access

Delayed endovascular treatment of descending aorta stent graft collapse in a patient treated for post-traumatic aortic rupture: a case report

Giovanni Nano, Daniela Mazzaccaro*, Giovanni Malacrida, Maria Teresa Occhiuto, Silvia Stegher and Domenico G Tealdi

Abstract

Background: We report a case of delayed endovascular correction of graft collapse occurred after emergent Thoracic Endovascular Aortic Repair (TEVAR) for traumatic aortic isthmus rupture.

Case presentation: In 7th post-operative day after emergent TEVAR for traumatic aortic isthmus rupture (Gore TAG[®] 28-150), a partial collapse of the endoprosthesis at the descending tract occurred, with no signs of visceral ischemia. Considering patient's clinical conditions, the graft collapse wasn't treated at that time. When general conditions allowed reintervention, the patient refused any new treatment, so he was discharged. Four months later the patient complained for severe gluteal and sural claudication, erectile dysfunction and abdominal angina; endovascular correction was performed. At 18 months the graft was still patent.

Discussion and Conclusion: Graft collapse after TEVAR is a rare event, which should be detected and treated as soon as possible. Delayed correction of this complication can be lethal due to the risk of visceral ischemia and limbs loss.

Keywords: TEVAR traumatic aortic rupture, graft collapse

Introduction

Traumatic aortic isthmus rupture is the most common, life-threatening, thoracic aorta emergency in males in the fourth decade[1].

Endovascular technique is nowadays the gold standard treatment for this kind of lesion[2], but this approach may have some complications[3,4]. Graft collapse has been described in 33 cases in literature[5-18]; according to these reports, a reintervention is needed to correct this potentially lethal complication, either by open repair or with endovascular approach, as soon as the collapse is detected.

We report the case of an endovascular delayed repair of acute graft collapse occurred in a 40 years-old man who had been previously treated in emergency with TEVAR for traumatic isthmus rupture following a motocross accident.

Case presentation

A 40 years-old man was admitted to another hospital after a motocross accident. He had lung and liver contusion, right shoulder dislocation, multiple fractures of the right ribs and pneumo-hemothorax, and his blood pressure was 70/50 mmHg. A CT scan showed isthmus rupture with dissection of the thoracic aorta (Figure. 1). He was then transferred to our hospital, where he was immediately taken to operating room to perform an endovascular correction of the lesion: an endoprosthesis (Gore TAG[®] 28-150, W.L. Gore and Associates, Flagstaff, Ariz) was placed from the distal tract of the aortic arch to the middle part of the descending aorta, with preservation of antegrade left subclavian artery flow. Intraoperative angiograms showed correct apposition of the graft to the vessel wall, without any signs of endoleaks. The patient was then admitted to the Intensive Care Unit for close monitoring and establishment of respiratory and hemodynamic stability. He didn't

* Correspondence: danymazzak83@libero.it
University of Milan, Italy. 1st Unit of Vascular Surgery, IRCCS Policlinico San Donato, 20097 San Donato Milanese (MI), Italy

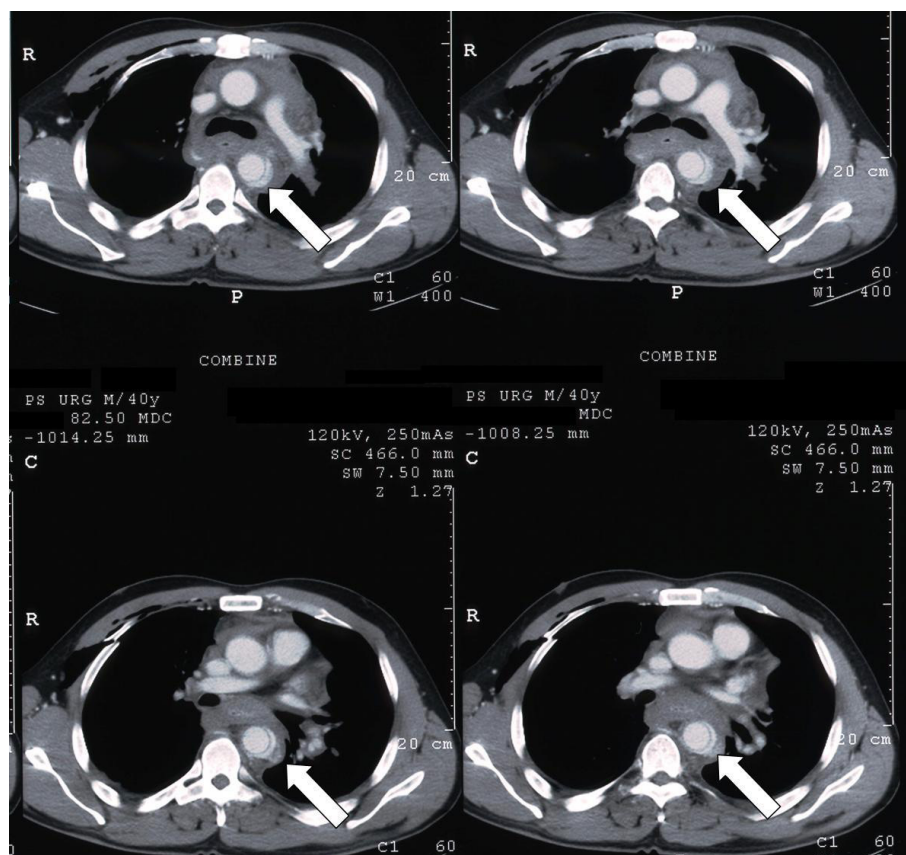

Figure 1 Pre-operative CT scan. Preoperative CT-scan showing isthmus rupture with dissection of the thoracic aorta.

undergo any further surgical procedures for the treatment of other non-vascular lesions.

Two days later a second CT scan was performed to control the correct placement of the graft, since the patient's hemodynamic condition was still unstable. The images showed right lung emphysema, enlargement of mediastinum, pericardial effusion, bilateral pleural effusions with pulmonary atelectasis due to compression of the parenchyma and an increase of the haematoma surrounding the aortic arch and subclavian artery; there weren't any signs of endoleak nor further bleeding (Figure. 2).

On the following week signs of aortic pseudocoarctation syndrome occurred, with no popliteal and tibial pulses; femoral pulses were decreased but still palpable. A new CT scan was then performed in 7th post-operative day: no signs of graft rupture were evident but there was a partial collapse of the endoprosthesis at the descending tract, with distal slow restoration of the blood flow throughout the right lumen (Figure. 3); the patient still had pulmonary atelectasis due to hemothorax and ribs fractures.

Considering patient's clinical conditions, the graft collapse wasn't treated at that time, waiting for hemodynamic

stability. Since then, the patient's general conditions progressively improved enough to allow reintervention, but the patient refused any new treatment, so he was discharged.

Four months after the procedure the patient came back to our Division. He complained for gluteal and sural claudication with pain-free walking interval of less than 40 meters and erectile dysfunction; a chest and abdominal radiography showed a subocclusion of the graft. A ultrasound duplex examination of abdominal aorta and lower limb arteries showed revascularization flows throughout splanchnic vessels and both common, internal and external iliac arteries. We thus decided to perform an angiography which demonstrated the increased collapse of the aortic graft, confirming the sub-occlusion of the central tract of its lumen, with a delayed flow in the abdominal aorta (Figure. 4).

A second graft (Bolton Relay™ 28-155, Bolton Medical, Barcelona, Spain) was then placed inside the previous one, with a bare-stent which landed proximally to the left subclavian artery (Figure. 5). As there were some difficulties in ascending the guidewire across the collapsed graft, it was balloon-dilated before introducing the new endograft.

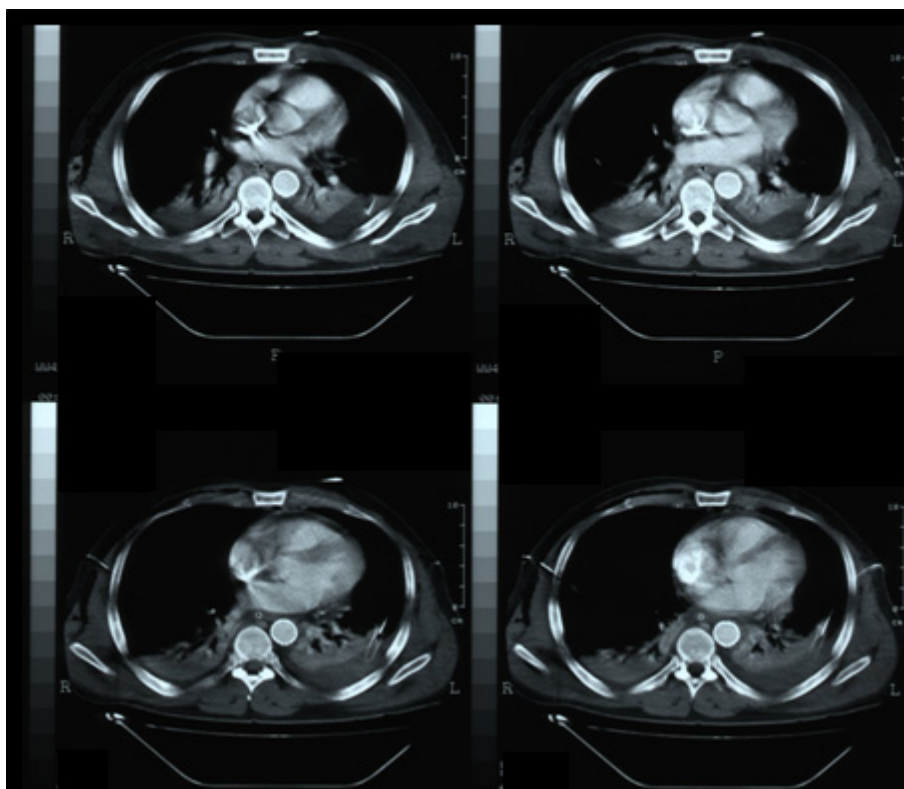

Figure 2 CT scan at 2nd postoperative day. The images show good apposition of the graft to the aortic wall, with no signs of endoleak.

No post-dilatation was necessary. A single inner lumen was restored to allow a continuous and valid blood flow to the descending aorta. The patient was discharged four days later in good clinical conditions. Peripheral pulses were all presents and palpable.

At the 18th month follow-up a CT scan showed regular diameter of the graft, normal renal perfusion, no signs of any endoleaks; the left subclavian artery remained patent at follow-up (Figure. 6). The patient returned to his previous daily activities; he didn't complain of claudication anymore and its erectile function had returned to normal.

Discussion and conclusion

There is no doubt that immediate diagnosis and treatment are mandatory to reduce mortality of traumatic thoracic aortic ruptures[19].

Since 1992 endovascular stent technology has been proposed as a valid alternative to surgery in the treatment of injured thoracic aorta[20]; endovascular repair represents a less invasive therapy for the treatment of all kinds of aortic diseases, including urgent management of polytraumatic patients affected by aortic dissection. Moreover, it carries encouraging early and medium-term outcomes[19].

Anyway it carries several possible complications[3]; in addition, endograft collapse was described mostly after TEVAR for traumatic aortic rupture[5].

Review of the literature suggests that the timing of collapse is highly variable and can occur from 3 days to 11 months[14]. It seemed to be significantly related with small (<23 mm) aortic diameters and second generation TAG device[5]. Current grafts in fact are designed to treat atherosclerotic diseases and they present greater diameters. An excessive oversizing, greater than 25% may cause wrinkling of the graft with a lack of apposition to the aortic wall. Moreover young patients present often acute angulated aortic necks with smaller radius of the lesser curvature of the aortic arch; this may represent an inadequate proximal landing zone for current grafts which have limited conformability and longitudinal flexibility.

In our case, the proximal aortic diameter was 21 mm and we used a 28 mm graft, with an oversizing of 33%. Probably this high oversizing was one of the causes of endograft collapse. Our main aim was however to save the patient's life, as the patient needed an emergent treatment; for logistic reasons the oversized stent grafts were the only type available in an emergency setting, and we didn't have the time to wait for the right graft.

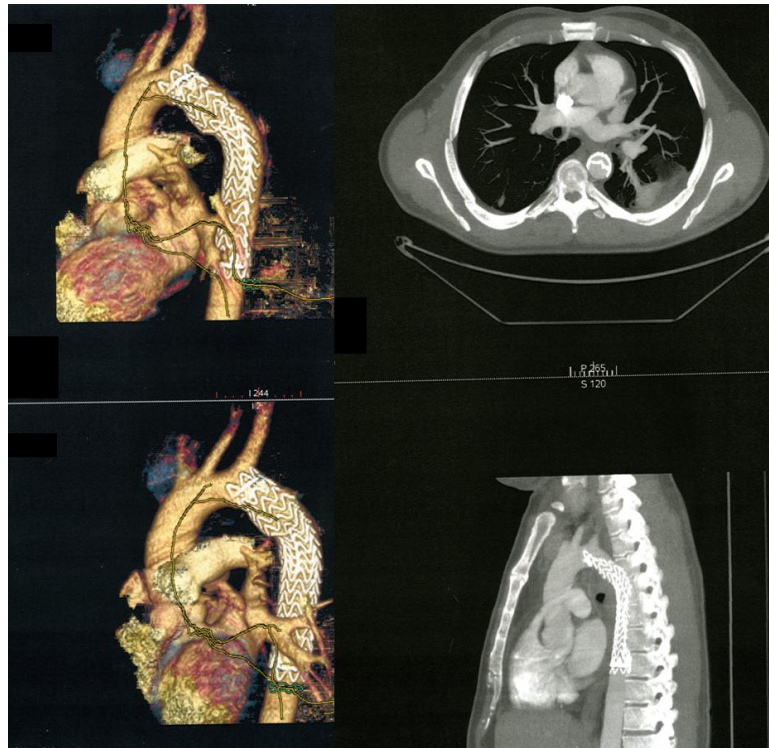

Figure 3 CT scan before discharge. Partial collapse of the endoprosthesis at the descending tract.

If we had had time we would have placed a smaller Bolton Relay graft immediately.

Moreover, to minimize the risk of vertebro-basilar insufficiency and paraplegia, we chose not to cover the patient's left subclavian artery, even if it would have ensured a better and longer proximal landing site. Young patients, in fact, are at risk of left arm

claudication, even though it has been shown that covering of the left subclavian artery can be performed without significant morbidity[21].

Natural history of stent-graft collapse is not fully understood; for this reason, all cases that are reported in literature were treated as soon as they were detected. To

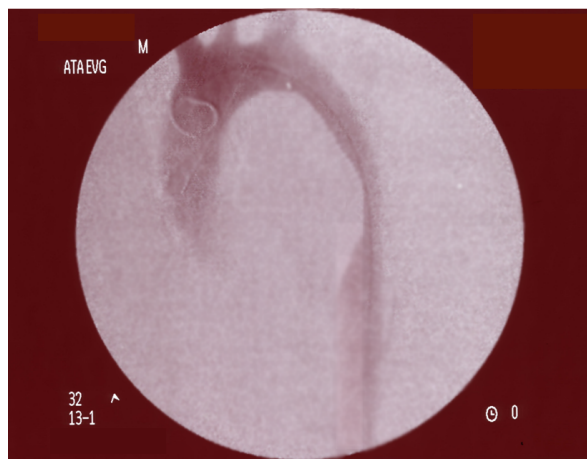

Figure 4 Angiogram during reintervention. The angiogram demonstrates the increased collapse of the aortic graft with a sub-occlusion of its lumen.

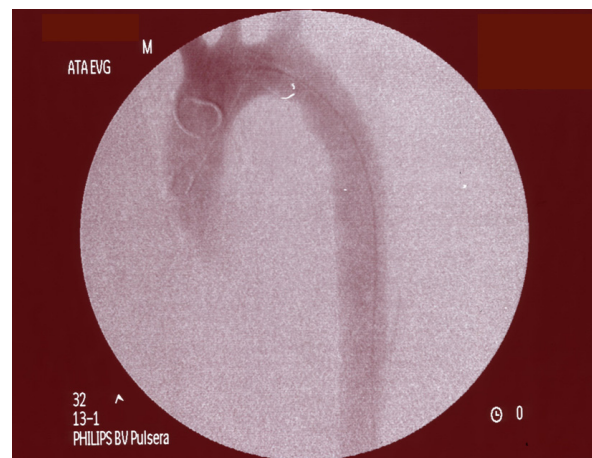

Figure 5 Correction of the lesion. A Bolton Relay™ 28-155 graft located inside the previous one, with a bare-stent at the left subclavian artery, restores a single inner lumen and allows a continuous and valid blood flow to the descending aorta.

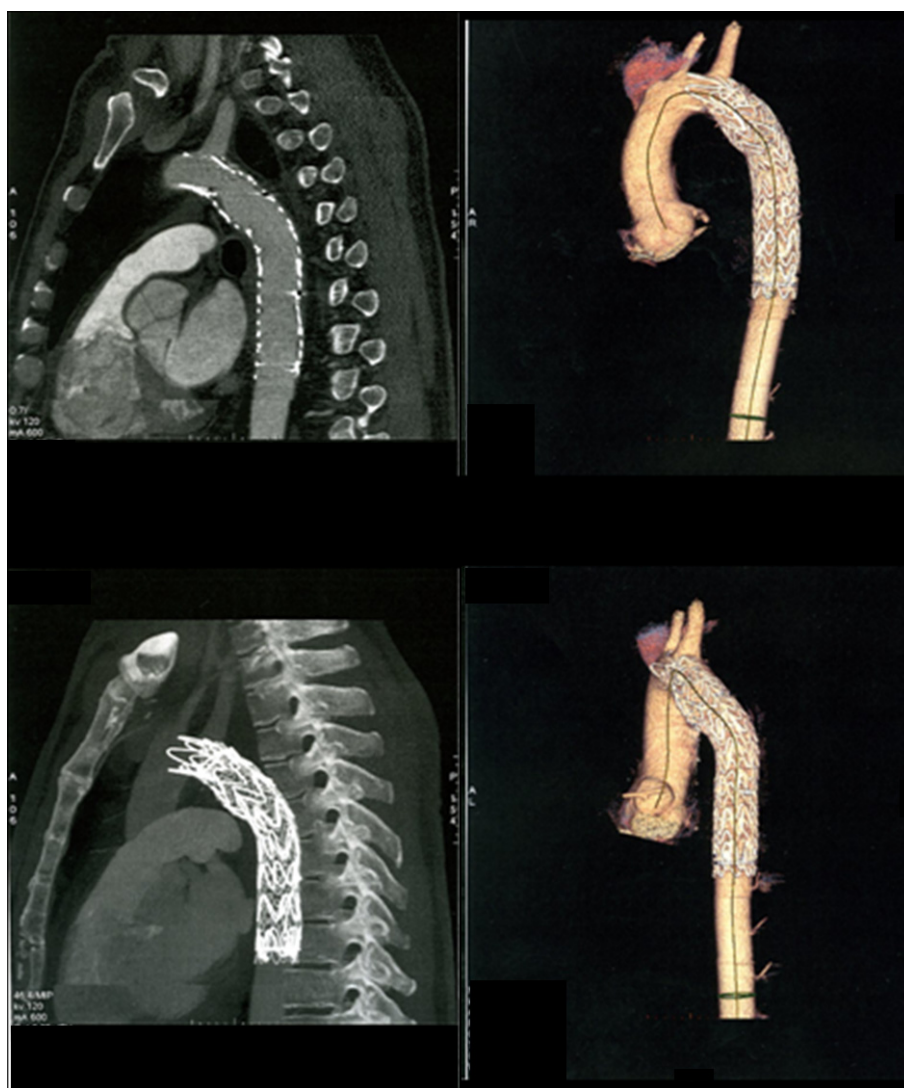

Figure 6 CT scan at 18 months. Regular diameter of the graft, normal renal perfusion, no signs of any endoleaks.

our knowledge, this report is the first case of delayed repair of graft collapse; the delay was due to the comorbid conditions and the need to establish hemodynamic stability. Moreover the patient didn't show any signs of visceral nor critical lower limb ischemia, so we opted for a strict surveillance until general condition could have improved and any new intervention could have been performed.

Unfortunately, when general conditions had improved enough to allow of a reintervention, the patient refused any new treatment. We feared the occurrence of lethal complications, such as visceral ischemia, and the impossibility to perform the future correction through endovascular approach: we aimed to avoid a thoracotomy in a patient who was recovering from rib fractures, pneumo-hemothorax and lung contusion.

Four months later, symptoms had become disabling, so the patient decided to undergo the reintervention; correction of the lesion was then performed using an additional endoprosthesis plus a bare stent deployed inside the collapsed graft, slightly proximally, with good clinical and technical results. We didn't use a single stent or a single endograft because we wanted to ensure a better proximal landing zone leaving the left subclavian artery still patent.

Discussion is still open about the best treatment of this kind of complications, especially in young patients. Nobody knows the potential risk of aorto-esophageal fistula[13].

In conclusion, TEVAR has significantly improved the treatment of thoracic aortic rupture. Graft collapse is a rare event, which should be detected and treated as

soon as possible. Delayed correction of this complication can be lethal due to the risk of visceral ischemia and limbs loss.

Further technical modifications of devices are necessary in order to minimize complications and improve clinical outcomes.

Consent

Written informed consent was obtained from the patient for publication of this case report and accompanying images. A copy of the written consent is available for review by the Editor-in-Chief of this journal.

IRB Approval

Our institution approved the report of this case.

Authors' contributions

GN designed the case report and performed the search in the literature. DM participated in the design of the report and performed the search in the literature. GM, MTO, SS, DGT participated in the design and coordination of the report. All authors read and approved the final manuscript.

Competing interests

The authors declare that they have no competing interests.

Received: 25 January 2011 Accepted: 24 May 2011

Published: 24 May 2011

References

- Bertrand S, Cuny S, Petit P, Trosseille X, Page Y, Guillemot H, Drazetic P: **Traumatic rupture of thoracic aorta in real-world motor vehicle crashes.** *Traffic Inj Prev*.
- Azizzadeh A, Keyhani K, Miller CC, Coogan SM, Safi HJ, Estrera AL: **Blunt traumatic aortic injury: initial experience with endovascular repair.** *J Vasc Surg* 2009, **49**(6):1403-8.
- Hansen CJ, Bui H, Donayre CE, Aziz I, Kim B, Kopchok G, Walot I, Lee J, Lippmann M, White RA: **Complications of endovascular repair of high-risk and emergent descending thoracic aortic aneurysms and dissections.** *J Vasc Surg* 2004, **40**:228-34.
- Rodrigues Alves CM, da Fonseca JH, de Souza JA, Camargo Carvalho AC, Buffolo E: **Endovascular treatment of thoracic disease: patient selection and a proposal of a risk score.** *Ann Thorac Surg* 2002, **73**:1143-8.
- Canaud L, Alric P, Desgranges P, Marzelle J, Marty-Ané C, Becquemin JP: **Factors favoring stent-graft collapse after thoracic endovascular aortic repair.** *J Thorac Cardiovasc Surg* 2010, **139**(5):1153-7.
- Melissano G, Tshomba Y, Civilini E, Chiesa R: **Disappointing results with a new commercially available thoracic endograft.** *J Vasc Surg* 2004, **39**:124-30.
- Idu MM, Reekers JA, Balm R, Ponsen KJ, de Mol BAJM, Legemate DA: **Collapse of a stent-graft following treatment of a traumatic thoracic aortic rupture.** *J Endovasc Ther* 2005, **12**:503-7.
- Mestres G, Maeso J, Fernandez V, Matas M: **Symptomatic collapse of a thoracic aorta endoprosthesis.** *J Vasc Surg* 2006, **43**:1270-3.
- Hoorweg LL, Dinkelman MK, Goslings JC, Reekers JA, Verhagen HJ, Verhoeven EL, Schurink GW, Balm R: **Endovascular management of traumatic ruptures of the thoracic aorta: a retrospective multicenter analysis of 28 cases in the Netherlands.** *J Vasc Surg* 2006, **43**:1096-102.
- Tehrani HY, Peterson BG, Katariya K, Morasch MD, Stevens R, DiLuozzo G, Salerno T, Maurici G, Eton D, Eskandari MK: **Endovascular repair of thoracic aortic tears.** *Ann Thorac Surg* 2006, **82**:873-8.
- Steinbauer MG, Stehr A, Pfister K, Herold T, Zorger N, Töpel I, Paetzel C, Kasprzak PM: **Endovascular repair of proximal endograft collapse after treatment for thoracic aortic disease.** *J Vasc Surg* 2006, **43**:609-12.
- Hinchliffe RJ, Krasznai A, Schultzekeool L, Blankensteijn JD, Falkenberg M, Lönn L, Hausegger K, de Blas M, Egana JM, Sonesson B, Ivancev K: **Observations on the failure of stent-grafts in the aortic arch.** *Eur J Vasc Endovasc Surg* 2007, **34**:451-6.
- Go MR, Barbato JE, Dillavou ED, Gupta N, Rhee RY, Makaroun MS, Cho JS: **Thoracic endovascular aortic repair for traumatic aortic transection.** *J Vasc Surg* 2007, **46**:928-33.
- Rodd CD, Desigan S, Hamady MS, Gibbs RG, Jenkins MP: **Salvage options after stent collapse in the thoracic aorta.** *J Vasc Surg* 2007, **46**:780-5.
- Muhs BE, Balm R, White GH, Verhagen HJ: **Anatomic factors associated with acute endograft collapse after Gore TAG treatment of thoracic aortic dissection or traumatic rupture.** *J Vasc Surg* 2007, **45**(4):655-61.
- Neschis DG, Moaine S, Gutta R, Charles K, Scalea TM, Flinn WR, Griffith BP: **Twenty consecutive cases of endograft repair of traumatic aortic disruption: Lessons learned.** *J Vasc Surg* 2007, **45**:487-92.
- Canaud L, Alric P, Branchereau P, Marty-Ané C, Berthet JP: **Lessons learned from midterm follow-up of endovascular repair for traumatic rupture of the aortic isthmus.** *J Vasc Surg* 2008, **47**:733-8.
- Leung DA, Davis I, Katlaps G, Tisnado J, Sydnor MK, Komorowski DJ, Brinster D: **Treatment of infolding related to the Gore TAG thoracic endoprosthesis.** *J Vasc Interv Radiol* 2008, **19**:600-5.
- Bortone A, De Cillis E, D'Agostino D, de Luca Tuppiti Schinosa L: **Endovascular treatment of thoracic aortic disease: four years of experience.** *Circulation* 2004, **110**(11 Suppl 1):I262-7.
- Semba CP, Kato N, Kee ST, Lee GK, Mitchell RS, Miller DC, Dake MD: **Acute rupture of the descending thoracic aorta: repair with use of endovascular stent-grafts.** *J Vasc Interv Radiol* 1997, **8**(3):337-42.
- Görich J, Asquan Y, Seifarth H, Krämer S, Kapfer X, Orend KH, Sunder-Plassmann L, Pamler R: **Initial experience with intentional stent-graft coverage of the subclavian artery during endovascular thoracic aortic repairs.** *J Endovasc Ther* 2002, **9**(suppl II):II-39-II-43.

doi:10.1186/1749-8090-6-76

Cite this article as: Nano *et al.*: Delayed endovascular treatment of descending aorta stent graft collapse in a patient treated for post-traumatic aortic rupture: a case report. *Journal of Cardiothoracic Surgery* 2011 **6**:76.

Submit your next manuscript to BioMed Central and take full advantage of:

- Convenient online submission
- Thorough peer review
- No space constraints or color figure charges
- Immediate publication on acceptance
- Inclusion in PubMed, CAS, Scopus and Google Scholar
- Research which is freely available for redistribution

Submit your manuscript at
www.biomedcentral.com/submit

