



Case Report Human Rabies by Secondary Transmission in Argentina, 2021

Soledad Firpo¹, María Guadalupe Piccirilli², Rogelio Urizar¹, Nicolas Vitta¹, Stella Maris Hirmas Riade², Constanza Leguizamón³, María Lorena Vico⁴, Gustavo Martínez⁴, Fernando J. Beltrán³ and Daniel M. Cisterna^{2,*}

- ¹ Hospital Municipal "Raúl Caccavo", Coronel Suárez B7540, Provincia de Buenos Aires, Argentina; soledadfirpo@hotmail.com (S.F.); rourizar@yahoo.com.ar (R.U.); nicovittal@gmail.com (N.V.)
- ² Servicio de Neurovirosis, Departamento de Virología, Instituto Nacional de Enfermedades Infecciosas, ANLIS "Carlos G. Malbran", Ciudad Autónoma de Buenos Aires 1282AFF, Argentina; piccirilli.guadalupe@gmail.com (M.G.P.); stellamh@gmail.com (S.M.H.R.)
- ³ Instituto de Zoonosis "Luis Pasteur", Ciudad Autónoma de Buenos Aires C1405DCD, Argentina; connieleguizamon@gmail.com (C.L.); ferbelt@hotmail.com (F.J.B.)
- ⁴ Departamento de Zoonosis Urbanas, Avellaneda B1870, Provincia de Buenos Aires, Argentina; lorenavico@yahoo.com.ar (M.L.V.); zoonosisurbanas@gmail.com (G.M.)
- * Correspondence: dcisterna@anlis.gob.ar

Abstract: Rabies is a zoonotic disease caused by the rabies virus (RABV) that causes fatal encephalitis in mammals. Bats can transmit the disease to urban canines and felines, which rarely infect humans, establishing a secondary link. The last case of human rabies in Argentina was transmitted by a dog in 2008. We present the first case of human rabies originating from an insectivorous bat, *Tadarida brasiliensis*, transmitted by a feral cat in Buenos Aires province, Argentina.

Keywords: human rabies; bats; feline rabies



Citation: Firpo, S.; Piccirilli, M.G.; Urizar, R.; Vitta, N.; Hirmas Riade, S.M.; Leguizamón, C.; Vico, M.L.; Martínez, G.; Beltrán, F.J.; Cisterna, D.M. Human Rabies by Secondary Transmission in Argentina, 2021. *Diseases* 2022, *10*, 17. https:// doi.org/10.3390/diseases10010017

Academic Editors: St Patrick Reid and Maurizio Battino

Received: 15 February 2022 Accepted: 11 March 2022 Published: 18 March 2022

Publisher's Note: MDPI stays neutral with regard to jurisdictional claims in published maps and institutional affiliations.



Copyright: © 2022 by the authors. Licensee MDPI, Basel, Switzerland. This article is an open access article distributed under the terms and conditions of the Creative Commons Attribution (CC BY) license (https:// creativecommons.org/licenses/by/ 4.0/).

1. Introduction

The rabies virus is an RNA virus (RABV) that belongs to the *Rhabdoviridae* family, genus *Lyssavirus*. It is the only one that has been detected in the American continent [1]. RABV circulates in several species of bats, in terrestrial mammals such as canids, felids, and mustelids, among others, and in primates of the species *Callithrix jacchus* [2]. Occasionally, aerial species can transmit the disease to terrestrial ones, an event that is known as a primary transmission or spillover, documented more frequently in the urban or peri-urban environment in cats and dogs, although it can also be detected in wild areas [3]. These animals are very rarely able to transmit the disease to humans, establishing a secondary link, which, if not treated promptly, will culminate in fatal encephalitis [4].

In countries where domestic rabies could be controlled by vaccination programs, bats have become an increasingly frequent source of infection. In Argentina, between 2013 and 2020, a total of 821 cases of animal rabies were notified to the National Epidemiological Surveillance System [5]: 82% of the cases corresponded to insectivorous bats, 12% were related to the hematophagous bat *Desmodus rotundus*, 5% to dogs and other terrestrial wild animals, and 1% to cats.

Human rabies transmitted by bats is very rare, so that healthcare workers and the general population may not be conscious of the risks of direct injury. Additionally, many people are unaware that they can acquire rabies through their pets that may be carrying the disease due to having had previous contact with one of these reservoir species. In this study, a case of human rabies of bat origin transmitted by a feral cat is described. The epidemiological and sanitary situation of rabies in the area of the case is discussed.

2. Case Report

A 33 year old patient was admitted to the "Dr. Raúl Caccavo" Municipal Hospital, Coronel Suárez, Buenos Aires province, on 22 April 2021 with paresthesias and loss of strength in both hands of four days of evolution. The previous day, she began with difficulty swallowing, and with a feeling of shortness of breath. At the time of the consultation, she presented muscle spasms in the upper limbs, chest, and face with constant movements and reactions to sound and light stimuli. The patient showed gait stability, without alterations in the lower limbs, no focal deficits, no meningeal signs. She had involuntary movements of the neck of the contorting type. A simple computed tomography of the brain (CT) was performed, which did not show alterations (Figure 1a). An examination of the cerebrospinal fluid (CSF) showed a clear, colorless fluid, normal glucose, elevated protein, and a normal white cell count.

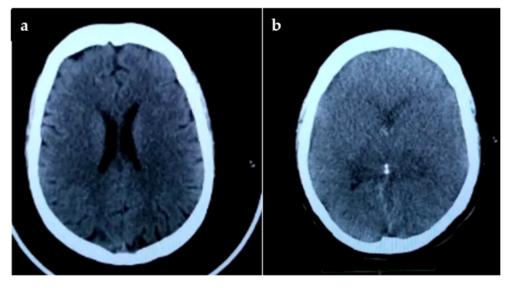

Figure 1. (a) Computed tomography does not show significant changes in the cerebral ventricles; (b) This image demonstrates frank cerebral edema with collapse of the ventricles and effacement of the fissures.

The next day, the patient presented gait disturbances, instability, urinary sphincter incontinence, and began with hypotension, intense sweating, fever and vomiting, and an episode of lividity. The patient was anuric with a need for dialysis and for the involuntary movements to be moderated. It was decided to transfer her to the Intensive Care Unit (ICU) and to perform sedation and motor respiratory assistance. Later, she began with a constant fever of 39–40 °C, and antibiotic treatment with Piperacillin-Tazobactam was indicated. Molecular tests in the CSF for herpes viruses 1, 2 and 6, cytomegalovirus, Epstein–Barr virus, and enterovirus were negative. Additionally, the culture for common bacterial pathogens in the CSF was also negative.

Twelve days after admission (4 May 2021), a second brain CT scan was performed and severe cerebral edema was observed (Figure 1b).

That same day, her husband remembers that the patient had been bitten by a street cat, which the patient wanted to feed, 42 days before the onset of symptoms (3 June 2021). The bite was on the right hand, on the index, and middle fingers. The patient did not consult the doctor for this bite because she only had signs of local phlogosis, little pain, and immediate healing. She did not receive post-exposure treatment for rabies, and the animal was never located. Given the suspicion of human rabies, on 05/10/21 samples of nuchal skin biopsy, CSF, saliva, and a conjunctival swab were taken to perform an LN34 pan-lyssavirus real-time assay (LN34 RT-qPCR) designed by the Centers for Disease Control and Prevention, Atlanta, USA [6] along with a serum to search for antibodies by ELISA test (Platelia Rabies II Kit, Bio Rad, Marnes La Coquette, France), all being negative for RABV. Nineteen days after her hospitalization, the patient died (13 May 2021). Necropsy samples were taken from the brain, Ammon's horn, and cerebellum. The RT-qPCR and direct fluorescent antibody test (dFA) [7] confirm the presence of rabies virus. Partial genetic

sequencing of the rabies virus nucleoprotein gene using primers 304 and 10G identified the variant of the insectivorous bat *Tadarida brasiliensis* (Figure 2) [8]. The local and regional Zoonosis Department carried out a ring rabies vaccination on 1417 felines and canines older than three months within a radius of 500 m from the patient's home. The timeline of the case is depicted in Supplementary Figure S1.

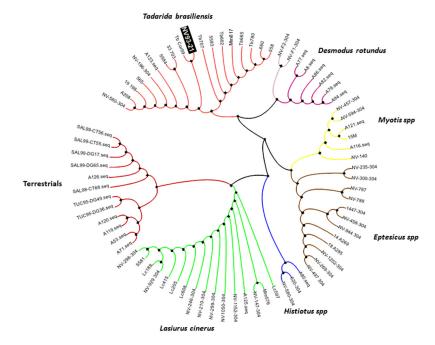

Figure 2. Genetic typing of partial nucleoprotein gene (264nt) from Argentinean rabies virus strain. The phylogenetic tree was constructed using the maximum-likelihood method, and bootstrap values were calculated from 1000 replicates with the software MEGA X (https://www.megasoftware.net/; Accessed: 15 May 2021). The tree obtained was edited using the online tool iTOL v6 (https://itol.embl. de/). Representative RABV sequences were included to define the groups of circulating reservoir species in Argentina [8]. The sample NV93-21 (underlined in the image) corresponds to the case under study (GenBank accession number OM909029).

There are previous reports of rabies detection in insectivorous bats in the province of Buenos Aires (Figure 3). Between 2014 and September 2020, rabies was detected in approximately 6% of the total chiropterans studied. In the municipality of Coronel Suárez, cases of rabies have been detected in *Tadarida brasiliensis* and *Myotis* sp. bats without interruption since 2018 [9]. According to available provincial information, the annual rate of veterinary rabies vaccination coverage achieved with public resources remained on average at 14.5–15.0% until 2019. In August 2020, there was a marked decrease (2.9%) attributable to movement restrictions and strict social isolation associated with the COVID-19 pandemic [9].

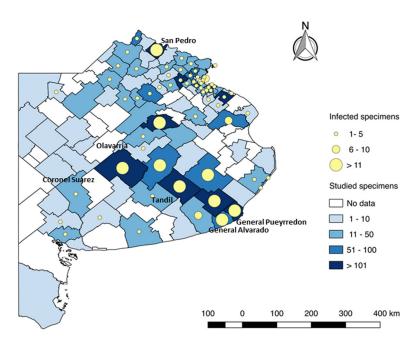

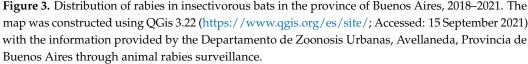

3. Discussion

Cases of human rabies with secondary transmission are not frequently reported. In Latin America, Kotait, et al. [10] have described only eight cases between 2001 and 2012. In each case, the vector identified was a cat, and a rabies variant associated with a local bat species was recognized. More recently, in Brazil, Colombia and Perú, the importance of the cat as an intermediate species in the transmission of rabies maintained by hematophagous bats has been highlighted [11].

Since the control of canine rabies in the USA, cats have become the most common domestic animal to contract rabies and even exceed the number of rabid dogs diagnosed. The role of free-roaming or feral cats in the transmission of rabies is unknown. Cases of feline rabies are usually associated with variants maintained by terrestrial wild species such as raccoons or skunks [12]. In contrast, in Brazil between 2002 and 2016, 24 positive cases were reported in the Sao Pablo State (eighteen dogs and 16 in cats), and genetic typing indicated that the disease had been transmitted by bats [13]. Similarly, in Argentina, the totality of feline rabies cases diagnosed between 2013 and 2020 originated in insectivorous bats. These data suggest that cats are likely to play an important role in the secondary transmission of bat-associated rabies variants to humans in Latin American countries. The predatory role of the domestic cat in urban and suburban areas in relation to small birds and mammals is known. Observational records of cat attacks and, more recently, traces of their DNA in uropatagium membrane lesions have been observed in bat rescue centers [14].

Carrying out a vaccination program in feral cats and dogs is difficult to implement, requiring the use of traps as well as physical and human resources. It is important to encourage responsible pet ownership by reducing the number of unwanted and abandoned cats, increasing the programs available for ethical adoption, and improving vaccination rates for all domestic animals. Another aspect to consider and publicize is the danger which the people who feed them are exposed to, people who, in the event of a bite episode, underestimate the need to consult medical services.

Fortunately, in Argentina, cases of human rabies are very rare today. However, without any close history of exposure and nonspecific symptoms, it is a real challenge to reach an early diagnosis. During the study of this patient, a wide variety of presumptive diagnoses were proposed, which involved carrying out a large number of studies and laboratory tests that did not have positive results: botulism, tetanus, Miller–Fisher syndrome, intoxication by drugs or toxic substances, metabolic diseases, autoimmune disease, and atypical presentation of COVID-19. Finally, the impact of the pandemic, which has produced an evident decrease in public and private vaccination and animal control mechanisms, should be highlighted.

4. Conclusions

A case of human rabies represents a weakness of the health system since the disease can be prevented. This must be addressed in an interdisciplinary and intersectoral manner with the "One Health" approach, which involves the human, animal and environmental disciplines and the public and private systems.

Supplementary Materials: The following supporting information can be downloaded at: https://www.mdpi.com/article/10.3390/diseases10010017/s1, Figure S1: Timeline of a case of human rabies that occurred in the province of Buenos Aires, Argentina, 2021.

Author Contributions: Conceptualization, D.M.C., S.F. and F.J.B.; methodology, M.G.P., R.U., N.V., S.M.H.R. and C.L.; investigation, M.L.V. and G.M.; resources, M.L.V. and G.M.; data curation, M.L.V.; writing—original draft preparation, S.F. and D.M.C.; writing—review and editing, D.M.C., S.F. and F.J.B.; visualization, D.M.C.; supervision, F.J.B. and D.M.C.; project administration, D.M.C.; funding acquisition, D.M.C. All authors have read and agreed to the published version of the manuscript.

Funding: This research received no external funding.

Institutional Review Board Statement: Written informed consent was obtained for the study of rabies virus in the patient's autopsy samples (No. HC46938).

Informed Consent Statement: Informed consent was obtained from all subjects involved in the study.

Data Availability Statement: The data that support the findings of this study are available on request to the corresponding author.

Acknowledgments: We thank Juan De Giuseppe for his technical assistance in preparing the map of rabies distribution in insectivorous bats in the province of Buenos Aires.

Conflicts of Interest: The authors declare no conflict of interest.

References

- 1. Markotter, W.; Coertse, J. Bat lyssaviruses. Rev. Sci. Tech. 2018, 37, 385–400. [CrossRef] [PubMed]
- Oliveira, R.N.; Freire, C.C.; Iamarino, A.; Zanotto, P.M.; Pessoa, R.; Sanabani, S.S.; De Souza, S.P.; Castilho, J.G.; Batista, H.B.C.R.; Carnieli, P., Jr.; et al. Rabies virus diversification in aerial and terrestrial mammals. *Genet. Mol. Biol.* 2020, 43, e20190370. [CrossRef] [PubMed]
- Fisher, C.R.; Streicker, D.G.; Schnell, M.J. The spread and evolution of rabies virus: Conquering new frontiers. *Nat. Rev. Microbiol.* 2018, 16, 241–255. [CrossRef] [PubMed]
- Dato, V.M.; Campagnolo, E.; Long, J.; Rupprecht, C.E. A Systematic Review of Human Bat Rabies Virus Variant Cases: Evaluating Unprotected Physical Contact with Claws and Teeth in Support of Accurate Risk Assessments. *PLoS ONE* 2016, 11, e0159443. [CrossRef] [PubMed]
- 5. Ministerio de Salud. Caso de rabia humana variante murciélago: Provincia de Buenos Aires. In *Alerta Epidemiologica;* Ministerio de Salud: Buenos Aires, Argentina, 2021; p. 10.
- Wadhwa, A.; Wilkins, K.; Gao, J.; Condori, R.E.C.; Gigante, C.M.; Zhao, H.; Ma, X.; Ellison, J.A.; Greenberg, L.; Velasco-Villa, A.; et al. A Pan-Lyssavirus Taqman Real-Time RT-PCR Assay for the Detection of Highly Variable Rabies virus and Other Lyssaviruses. *PLoS Negl. Trop. Dis.* 2017, 11, e0005258. [CrossRef] [PubMed]
- WHO. Diagnosis. In WHO Expert Consultation on Rabies; WHO Press, World Health Organization: Geneva, Switzerland, 2018; pp. 21–36.
- Pinero, C.; Dohmen, F.G.; Beltran, F.; Martinez, L.; Novaro, L.; Russo, S.; Palacios, G.; Cisterna, D.M. High diversity of rabies viruses associated with insectivorous bats in Argentina: Presence of several independent enzootics. *PLoS Negl. Trop. Dis.* 2012, 6, e1635. [CrossRef] [PubMed]
- Ministerio de Salud de la Provincia de Buenos Aires. Informe sobre situación del programa provincial del control de la rabia en pandemia COVID-19. In *Boletin Epidemiologico;* Ministerio de Salud Provincia de Buenos Aires: Buenos Aires, Argentina, 2020; p. 7.
- 10. Kotait, I.; Carrieri, M.L.; Rupprecht, C. Secondary transmission of rabies in Latin America. *Rev. Educ. Cont. Med. Vet. Zootec.* 2012, 10, 48–49.

- 11. Sanchez, M.P.; Sanmiguel, R.A.; Díaz Sanchez, O.A.; Ramirez, A.A.; Escobar, L. Rabies in the Americas, various challenges and «One Health»: Review article. *Rev. Inv. Vet. Perú.* 2019, *30*, 1361–1381.
- 12. Brunt, S.; Solomon, H.; Brown, K.; Davis, A. Feline and Canine Rabies in New York State, USA. *Viruses* **2021**, *13*, 450. [CrossRef] [PubMed]
- Castilho, J.G.; Achkar, S.M.; Oliveira, R.D.N.; Mori, E.; Carnieli, P.; Macedo, C.I. Analysis of rabies diagnosis in dogs and cats in the state of Sao Paulo, Brazil. Arch. Virol. 2018, 163, 2369–2376. [CrossRef] [PubMed]
- 14. Khayat, R.O.S.; Grant, R.A.; Ryan, H.; Melling, L.M.; Dougill, G.; Killick, D.R.; Shaw, K.J. Investigating cat predation as the cause of bat wing tears using forensic DNA analysis. *Ecol. Evol.* **2020**, *10*, 8368–8378. [CrossRef] [PubMed]