e-ISSN 1941-5923 © Am J Case Rep, 2020; 21: e923250 DOI: 10.12659/AJCR.923250



 Received:
 2020.02.03

 Accepted:
 2020.04.17

 Available online:
 2020.05.19

 Published:
 2020.06.25

Cirrhosis in a Young Child Due to Fatty Liver; Importance of Early Screening: A Case Report and Review of the Literature

Da Da Statis Data Ir Manuscrip Liter	s' Contribution: Study Design A ta Collection B tical Analysis C terpretation D t Preparation E rature Search F ds Collection G	BCDEF 1,2 ADEF 2,3	Hamza Hassan Khan Christine E. Klingert Sanjay Kumar Hernando Lyons	 Department of Pediatrics, Ascension St. John Children's Hospital, Detroit, MI, U.S.A. Wayne State University, School of Medicine, Detroit, MI, U.S.A. Department of Pediatric Gastroenterology, Ascension St. John Children's Hospital, Detroit, MI, U.S.A. 				
Corresponding Author: Conflict of interest:		-	Hamza Hassan Khan, e-mail: humzahassankhan@hotmai None declared	il.com				
Patient: Final Diagnosis: Symptoms: Medication: Clinical Procedure: Specialty:			Male, 9-year-old Liver cirrhosis Abdominal pain • vomiting — CT scan • fibroscan • liver biopsy • ultrasonography Laboratory Diagnostics • Gastroenterology and Hepatology • Pathology • Pediatrics and Neonatology					
Objective: Background:			Rare disease Non-alcoholic fatty liver disease (NAFLD) is the presence of chronic hepatic steatosis in the absence of infec- tions, steatogenic medication use, metabolic/genetic disorders, malnutrition, or ethanol consumption. NAFLD encompasses a spectrum of liver damage varying from non-alcoholic fatty liver (NAFL) on the most clinically					
	Cas	e Report:	benign end of the spectrum to cirrhosis on the op tality occurs. We report a case of a 9-year-old boy with history fatty liver disease, who was referred to our ped	of obesity (BMI 32.1 kg/m ² – 99 th percentile) and non-alcoholic iatric gastroenterology clinic with a 1-week history of vomit- review of the past medical history revealed transaminitis for				
			the last 4 years and a dietary regimen for the la workup revealed an SGPT of 327 unit/L, SGOT bolic, genetic, and autoimmune etiologies were was 14 kPa, consistent with F4 fibrosis, and the An ultrasound-guided core liver biopsy revealed s	est 2 years with poor compliance and follow-up. An extensive 186 unit/L, and triglycerides of 208 mg/dL; infectious, meta- ruled-out. The median liver stiffness measured by Fibroscan cap median value was 271 dB/mW, reflective of S2 steatosis. steatohepatitis with bridging and encircling fibrosis consistent				
	Cor	nclusions:	Fibroscan, a non-invasive imaging procedure, is a	tients with NAFLD, it should always be considered. Secondly, a useful tool to assess the level of fibrosis and steatosis in pa- nt could potentially have limited the progression to cirrhosis.				
	MeSH K	eywords:	Fatty Liver • Liver Cirrhosis • Pediatrics					
	Conclusions: MeSH Keywords: Full-text PDF:		https://www.amjcaserep.com/abstract/index/id	Art/923250				
			📑 2165 🏥 1 🂵 3	15				



e923250-1

Background

Non-alcoholic fatty liver disease (NAFLD) is a spectrum of liver diseases encompassing the accumulation of fatty acids and triglycerides in the liver (hepatocellular macrovesicular steatosis), in the absence of infections, steatogenic medication use, metabolic/genetic disorders, malnutrition, or ethanol consumption [1,2]. NAFLD is typically used to describe a relatively benign condition of steatosis without inflammation or necrosis. This can, however, progress to non-alcoholic steatohepatitis (NASH), which is characterized by inflammation, hepatocyte injury, and cell death [2]. NASH can progress to cirrhosis, a liver disease characterized by scar tissue, leading to liver function impairment, which is a main risk factor for hepatocellular carcinoma [2]. Cirrhosis resulting from NAFLD is uncommon in the pediatric population. Cirrhosis in young pediatric patients is usually a result of genetic abnormalities or biliary atresia [3]. In older children, the leading causes of cirrhosis are autoimmune hepatitis, Wilson's disease, alpha-1-antitrypsin deficiency, and primary sclerosing cholangitis [3]. The prevalence of NAFLD in the general pediatric population is 3-10% and in obese children it is 23-38% [4,5]. Although NAFLD is commonly recognized in children with obesity, metabolic syndrome, and type 2 diabetes mellitus, there have only been a handful of cases reported in which cirrhosis developed in young children as a result of NAFLD [2]. Progression to cirrhosis is estimated to occur in 6.9-9% of pediatric patients with NAFLD [5,6]. Here, we report a case of a 9-year-old boy with non-alcoholic fatty liver disease that progressed to cirrhosis, initially diagnosed by Fibroscan.

Case Report

A 9-year-old, white, obese boy was referred to our pediatric gastroenterology clinic with vomiting and lower abdominal pain. The symptoms started 1 week prior and included diffuse, crampy abdominal pain with prominence on the right side, intermittent with episodes every 30 minutes that would last for 1-2 minutes and resolved spontaneously. The patient had regular bowel movements with normal consistency and no stoolholding behaviour, dyschezia, or blood or mucus in the stool. The patient had decreased appetite but there was no report of dysphagia, heartburn, chest pain, relief of pain with the passage of a bowel movement, or change in urination. A review of the past medical history revealed transaminitis (initial values: SGPT of 193 unit/L and SGOT of 116 unit/L) for the last 4 years, treated with a dietary intervention (Mediterranean diet), consisting of decreased carbohydrate intake, for the last 2 years. The intervention was ineffective because of poor compliance and follow-up. The family history was significant for maternal history of ischemic heart disease and stage 4 breast cancer, paternal history of polygenic hypercholesterolemia, and the maternal grandfather had colon cancer. There was no family history of obesity, diabetes, or familial hypercholesterolemia.

Because of concerns for appendicitis, the mother took him to the Emergency Department (ED). His height was 1.51 m, weight 73.2 kg, and BMI 32.1 kg/m² (>99th percentile). The physical examination was unremarkable. An abdominal CT was obtained to rule out appendicitis, revealing decreased liver density compared to the spleen, splenomegaly, and mesenteric lymphadenitis (Figure 1). An ultrasound of the abdomen revealed increased echogenicity of the liver compared to the

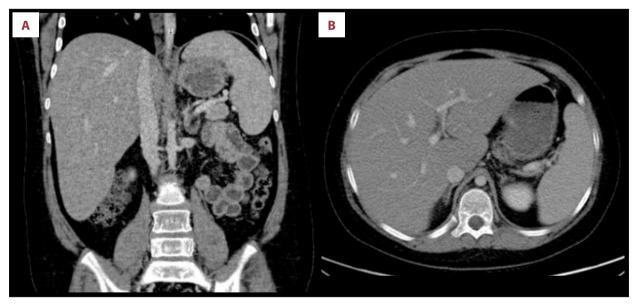

Figure 1. (A) CT scan abdomen (coronal plane) showing decreased liver density compared to spleen. (B) CT scan abdomen (axial plane) showing decreased liver density compared to spleen.

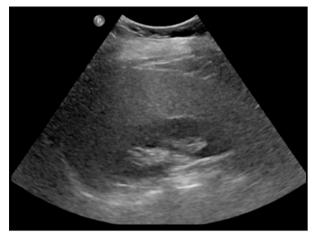

Figure 2. Ultrasound abdomen showing increased liver echogenicity compared to kidney.

kidneys (Figure 2). The patient was referred to a pediatric gastroenterologist due to the history of transaminitis and the imaging findings.

In the pediatric gastroenterology clinic, an extensive workup was performed to evaluate the etiology of transaminitis. Lab findings included an SGPT of 327 unit/L, SGOT 186 unit/L, triglycerides of 208 mg/dL, liver kidney microsomal antibody titers of <1: 20, negative antinuclear antibodies, negative smooth muscle antibody, alpha 1 antitrypsin phenotype M1S, alpha 1 antitrypsin level of 104 mgs/dl, serum ceruloplasmin 35 mgs/dL, negative hepatitis B and C screenings, total IgG of 557 mg/dL, negative lysosomal acid lipase deficiency screening, and prothrombin time of 12.9 s with INR of 0.96. After exclusion of other causes and because of the patient's history of obesity, a diagnosis of NAFLD was considered. Fibroscan was performed, revealing median liver stiffness of 14 kilopascal (kPa), consistent with stage F4 fibrosis, and the controlled attenuation parameter (CAP) median value was 271 decibels per meter (dB/m), reflective of grade S2 steatosis. An ultrasound-guided core liver biopsy was performed, which showed diffuse, prominent steatosis with associated ballooning degenerative changes of hepatocytes (activity score 2) with bridging and encircling fibrosis consistent with early/evolving cirrhosis (stage 4) (Figure 3).

The patient's presenting symptoms were initially managed with ondansetron, ketorolac, and hyoscyamine. He was started on vitamin E 800 units/day, and a multi-disciplinary approach was used for management of liver disease by involving a pediatric hepatologist and a nutritional consultation, in addition to the care provided by the pediatric gastroenterologist.

Discussion

The 2 major risk factors for NAFLD are type 2 diabetes and obesity [7], with an emphasis on fat distribution rather than total fat mass [4]. Other risk factors include ethnicity, sex, degree of obesity, insulin resistance, elevated ALT levels, AST/ALT ratio greater than 0.8, hypertension, hypertriglyceridemia, and high IR index [4,7,8]. Studies have shown Hispanic children to be at greater risk of NAFLD and NASH as compared to non-Hispanic children, presenting with higher rates of elevated ALT levels and more advanced fibrosis [4,7]. In adults, women are at increased risk for the development of NAFLD; however, pediatric NAFLD shows a male predominance, with a sex ratio of approximately 2: 1 [7]. Despite the many known factors that contribute to the development of NAFLD, the only variables linked to increased rates of progression to cirrhosis are an elevated ALT level and severe obesity (BMI >95th centile) [7,9].

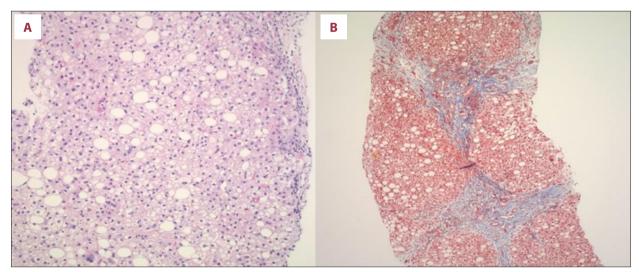

Figure 3. (A) High magnification (×40) H&E staining revealing steatohepatitis. (B) High magnification (×40) trichrome staining revealing bridging and encircling fibrosis consistent with evolving cirrhosis.

e923250-3

Hyperinsulinemia has been reported to be the most direct cause of elevated ALT levels in this population [4]. Furthermore, elevated fasting hyperinsulinemia is found in 75% of pediatric patients with NAFLD [4]. Studies have found insulin resistance to be predictive of steatosis, inflammation, and fibrosis [4].

The development of NASH is complex and poorly understood because of the many genetic and environmental factors involved and the lack of long-term studies assessing its pathogenesis [8]. The initial proposed mechanism is a two-hit theory process in which fatty infiltration of the liver resulting from obesity and insulin resistance leads to an increased vulnerability to hepatocyte injury, which is then exacerbated by inflammatory insults from oxidative stress [4,8]. Reactive oxygen species inhibit the mitochondrial respiratory enzymes and cause lipid peroxidation, which ultimately leads to hepatocyte membrane damage [8]. Another, newer, proposed theory involves a multi-hit process involving lipotoxicity, oxidative stress, gut dysbiosis, and endoplasmic reticulum stress pathways [8] and cross-talk between adipose tissue, the pancreas, gut, and liver [9]. Again, the first hit is believed to be a result of obesity and insulin resistance [9]. Liver damage then activates collagen-forming stellate cells, which are responsible for the formation of hepatic fibrosis, and, eventually, cirrhosis [8,9]. Adipose tissue produces many pro-inflammatory cytokines that are involved in the progression of NASH to cirrhosis, including the adipocytokines TNF-alpha, IL-6, leptin, and adiponectin [9]. Genetic factors have also been linked to the development and progression of NAFDL in children [8]. NAFLD shows familial aggregation, being 59% more common in siblings and 78% more common in parents of children with NAFLD [8]. NAFLD is associated with obesity and the PNPLA3 gene [8]. This gene, which makes the protein adiponutrin, is upregulated in states of overnutrition and is associated with fat accumulation and hepatic injury and inflammation [8]. The PNPLA3 gene is correlated with 2-fold higher hepatic fat levels and hepatic inflammation in homozygotes as compared to non-carriers [8]. Hereditability of the PNPLA3 gene has been shown to be around 20-70% [8].

NAFLD is now the most common cause of liver disease in children, mirroring the trend of increasing rates of childhood obesity [2]. To the best of our knowledge, only 6 pediatric patients with cirrhosis secondary to NAFLD have been reported in the literature (Table 1). A-Kader et al. reported 2 nine-year-old children with cirrhosis in their study; similar to our case, one of them had high levels of SGPT and one of them had a high BMI of 31.5 kg/m² at the time of diagnosis [7]. Both of the patients with liver cirrhosis in Feldstein et al's study required liver transplantation [5]; one of them was later diagnosed with cirrhosis in the graft accompanied by hepatopulmonary syndrome requiring re-transplantation at 2.3 years after initial transplant [5].

With cirrhosis being an uncommon condition in the pediatric population, it is oftentimes overlooked during the diagnostic workup. Moreover, with the increasing incidence of childhood obesity, we emphasize the importance of early screening, diagnosis, and prompt treatment. Early screening and diagnosis would help catch the disease at an early stage and thus prevent the progression to cirrhosis with appropriate treatment. Furthermore, if not screened early, an increasing number of children would need liver transplantation, burdening the health care economy of the country.

NAFLD has the same diagnostic criteria in children as adults primarily macrovesicular lipid accumulation present in greater than 5% of hepatocytes [2]. In the pediatric population, 2 forms of NASH exist. NASH 1 is more common in the white population, whereas NASH 2 is more common in males of Asian and Native American race and Hispanic ethnicity. NASH type 1 is the same as adult-type NASH and makes up about 17% of NASH cases in the pediatric population. The diagnostic criteria for NASH type 1 include steatosis, hepatocellular ballooning, and perivenular lobular inflammation [2]. The other form, NASH type 2, has a different set of histologic features unique to children. This form, pediatric NASH, represents 51% of NASH cases in the pediatric population. The histological diagnostic criteria for NASH type 2 include portal-based chronic inflammation and fibrosis, moderate to severe steatosis, and the absence of zone 3 lesions [2]. Pediatric patients with NASH may possess features of both NASH types 1 and 2 [2]. Both NASH types 1 and 2 can progress to fibrosis and then cirrhosis [2]. Our patient had NASH 1.

The traditional criterion standard for diagnosing cirrhosis has been liver biopsy, which is an invasive technique and is thus associated with significant risks of morbidity, mortality, and healthcare and economic burden. We utilized transient elastography (Fibroscan) in this patient's evaluation.

Fibroscan is based upon ultrasound technology that can measure the degree of steatosis and fibrosis of the liver [11]. Steatosis is measured in decibels/meter (dB/m) and ranges from 100 to 400 dB/m and is graded from S1 to S3. The grading is done as follows: 238–260 dB/m is graded S1, which is reflective of 11–33% fatty liver; S2 is graded 260–290 dB/m, which is reflective of 34–66% fatty liver, and values higher than 290 dB/m are graded S3, which correlates with 67% or more of fatty liver [11]. Our patient had grade 2 steatosis with a CAP median value of 271 dB/m.

The degree of fibrosis is measured in kilopascals (kPa) and normally ranges from 2–14 kPa. Fibrosis is graded F0–F4: F0 and F1 (no or mild liver scarring) are 2–7 kPa, F2 (moderate liver scarring) is 7.5–10 kPa, F3 (severe liver scarring) is 10–14 kPa, and F4 includes values of 14 kPa and above, which indicates

Table 1. Reported cases of NASH developing to liver cirrhosis in childhood.

Authors	Year		Presentation		Laboratory findings			Histo-		
		Patient age	BMI (kg/m²)	Clinical presentation	SGPT (IU/L)		Triglycerides	Hepatitis panel	pathological findings	Miscellaneous
Molleston et al. [10]	2002	10	32	Patient presented with mildright upper- quadrant tenderness and fatigue	367	285		Negative for Hepatitis A, B, and C	Needle liver biopsy: cirrhosis	Prominent spleen on abdominal ultrasound
Molleston et al. [10]	2002	13	37.9	Presented with weight gain and palpable hepatomegaly	88	66		Negative for Hepatitis A, B, and C	Needle liver biopsy: well- established, inactive cirrhosis	Hepatomegaly with steatosis on ultrasound Developed variceal bleeding, mild encephalopathy, and ascites at age 14
A-Kader et al. [7]	2008	9			Elevated				Cirrhosis	
A-Kader et al. [7]	2008	9	Increase from 27.5 to 31.2	Presented with significant weight gain: BMI from 27.5 → 31.2 in 25 months	Elevated	I			Progression from stage 1 fibrosis to cirrhosis	
Feldstein et al. [5]	2009	11	26.9	Biopsy done due to persistently elevated liver enzymes Grade 3 esophageal varices			Hyper- triglyceridemia hyper- cholesterolemia			Liver trans- plantation at age 20 due to end-stage liver disease and hepatopulmonary syndrome – Recurrent NASH at 9 months post- transplant
Feldstein et al. [5]	2009	18	33.6	Presented with low HDL cholesterol and hypoxemia from hepato- pulmonary syndrome					Cirrhotic stage NASH Macro- vesicular steatosis 14 days post- transplant	Required liver transplant at age 25 - 2 years post- transplant, diagnosed with cirrhotic stage NASH in graft and hepatopulmonary syndrome - Received 2 nd liver transplant 2.3 years after first - Died at age 27

advanced liver scarring (cirrhosis) [11]. Our patient had grade 4 fibrosis with a value of 14 kPa. According to the American Association for the Study of Liver Disease (AASLD), patients with grade F3 and F4 should undergo a liver biopsy; hence, our patient underwent an ultrasound-guided core liver biopsy.

Fibroscan is quick and non-invasive, making it a great tool for cirrhosis screening. Elzawawy et al. found Fibroscan to have high sensitivity and specificity for diagnosing cirrhosis [12]. As Fibroscan use becomes more widespread, the workup of cirrhosis in adults and children alike should become more reliable and less invasive, leading to quicker diagnosis and treatment.

The ultrasound-guided core liver biopsy revealed a NAFLD activity score of 2 and stage 4 NASH. Brunt et al. classified NASH histopathologically into 4 stages based upon the location and the degree of fibrosis: stage 1 is zone 3 perisinusoidal fibrosis, stage 2 is portal fibrosis in the presence of stage 1, stage 3 is bridging fibrosis in addition to stage 2, and stage 4 is cirrhosis [13,14]. The NASH Clinical Research Network (NASH CRN) designed an activity score for the full spectrum of NAFLD;

References:

- 1. Vos MB, Abrams SH, Barlow SE et al: NASPGHAN Clinical Practice Guideline for the Diagnosis and Treatment of Nonalcoholic Fatty Liver Disease in Children: Recommendations from the Expert Committee on NAFLD (ECON) and the North American Society of Pediatric Gastroenterology, Hepatology and Nutrition (NASPGHAN). J Pediatr Gastroenterol Nutr, 2017; 64(2): 319–34
- 2. Fleet SE, Lefkowitch JH, Lavine JE: Current concepts in pediatric nonalcoholic fatty liver disease. Gastroenterology Clin North Am, 2017; 46(2): 217–31
- 3. Pinto RB, Schneider AC, da Silveira TR: Cirrhosis in children and adolescents: An overview. World J Hepatol, 2015; 7(3): 392–405
- Patton HM, Sirlin C, Behling C et al: Pediatric nonalcoholic fatty liver disease: A critical appraisal of current data and implications for future research. J Pediatr Gastroenterol Nutr, 2006; 43(4): 413–27
- Feldstein AE, Charatcharoenwitthaya P, Treeprasertsuk S et al: the natural history of nonalcoholic fatty liver disease in children: A follow-up study for up to 20-years. Gut, 2009; 58(11): 1538–44
- 6. Kohli R, Boyd T, Lake K et al: Rapid progression of NASH in childhood. J Pediatr Gastroenterol Nutr, 2011; 50(4): 453–56
- A-Kader HH, Henderson J, Vanhoesen K et al: Nonalcoholic fatty liver disease in children: A single-center experience. Clin Gastroenterol Hepatol, 2008; 6(7): 799–802

steatosis is scored 0–3, with a score of 0 for <5% steatosis, a score of 1 for 5–33% steatosis, a score of 2 for >33-66% steatosis, and a score of 3 for steatosis >66% [14,15].

Conclusions

This case report demonstrates the rapid progression to cirrhosis in a young pediatric patient. The incidence of childhood obesity is on the rise, leading to growing numbers of children with NAFLD. With increasing liver disease, physicians need to be more aware of the potential for development of cirrhosis at younger ages. Physicians should also be aware of the utility of Fibroscan in the diagnostic workup of cirrhosis in pediatric patients to ensure prompt diagnosis and appropriate treatment.

Acknowledgements

We thank Susanna Szpunar, PhD, Director of Biomedical Investigations and Research, Ascension St. John Hospital, Detroit, Michigan, U.S.A.

- Bush H, Golabi P, Younossi ZM: Pediatric non-alcoholic fatty liver disease. Children (Basel), 2017; 4(6): E48
- 9. Temple JL, Cordero P, Li J et al: A Guide to non-alcoholic fatty liver disease in childhood and adolescence. Int J Mol Sci, 2016; 17(6): E947
- Molleston JP, White F, Teckman J, Fitzgerald JF: Obese children with steatohepatitis can develop cirrhosis in childhood. Am J Gastroenterol, 2002; 97(9): 2460–62
- Understanding your FibroScan® Results. Memorial Sloan Kettering Cancer Center 2018. https://www.mskcc.org/cancer-care/patient-education/ understanding-your-fibroscan-results
- 12. Elzawawy MS, Hassanein SA, Nomrosy RME: The role of fibroscan in assessment of liver cirrhosis in patients with chronic liver disease. Menoufia Medical Journal, 2018; 31(2): 520–24
- Brunt EM, Janney CG, Di Bisceglie AM et al: Nonalcoholic steatohepatitis: A proposal for grading and staging the histological lesions. Am J Gastroenterol, 1999; 94(9): 2467–74
- Takahashi Y, Fukusato T: Histopathology of nonalcoholic fatty liver disease/ nonalcoholic steatohepatitis. World J Gastroenterol, 2014; 20(42): 15539–48
- 15. Kleiner DE, Brunt EM, Van Natta M et al: Design and validation of a histological scoring system for nonalcoholic fatty liver disease. Hepatology, 2005; 41(6): 1313–21

e923250-6