# Balloon Pulmonary Angioplasty: State of the Art

John G Coghlan **©**,¹ Alexander MK Rothman² and Stephen P Hoole³

1. Royal Free Hospital, London, UK; 2. Sheffield Teaching Hospitals NHS Trust, Sheffield, UK; 3. Royal Papworth Hospital, Cambridge, UK

#### **Abstract**

Balloon pulmonary angioplasty (BPA) is a novel technique for the treatment of chronic thromboembolic pulmonary hypertension. While cardiologists need no introduction to the concept of balloon angioplasty, BPA has its own particular challenges. This article aims to provide the reader with an overview of BPA, starting with an introduction to chronic thromboembolic disease (CTED), the standard management of chronic thromboembolic pulmonary hypertension (CTEPH), technical challenges faced when performing BPA and the evidence base supporting its use. The second part of the article will focus on the future of BPA, in particular the areas where research is required to establish an evidence base to justify the role of BPA in CTEPH and CTED treatment.

#### **Keywords**

Thromboembolic, thromboembolism, pulmonary, angioplasty, riociquat, endarterectomy, complications

Disclosure: JC performs balloon pulmonary angioplasty at Royal Papworth Hospital. Unrelated to the current work he receives grants from Johnson & Johnson and Merck. He undertakes consultancy work and has received honoraria from Johnson & Johnson, GSK, Bayer and Endotronix. AR performs balloon pulmonary angioplasty at Royal Papworth Hospital. Unrelated to the current work he receives grants from Johnson & Johnson, Novartis, Medtronic and Abbott. He undertakes consultancy work and has received honoraria from Johnson & Johnson, SoniVie and Endotronix. SH performs balloon pulmonary angioplasty at Royal Papworth Hospital. Unrelated to the current work he has received research grants from AstraZeneca and Abbott Vascular. He undertakes consultancy work and has received honoraria from AstraZeneca, Bayer, Abbott Vascular and Boston Scientific.

Received: 22 April 2020 Accepted: 1 September 2020 Citation: Interventional Cardiology Review 2020;16:e02. DOI: https://doi.org/10.15420/icr.2020.14 Correspondence: JG Coghlan, Royal Free Hospital, Pond St, London NW3 2QG, UK. E: gerry.coghlan@nhs.net

Open Access: This work is open access under the CC-BY-NC 4.0 License which allows users to copy, redistribute and make derivative works for non-commercial purposes, provided the original work is cited correctly.

# Pathophysiology of Chronic Thromboembolic Pulmonary Hypertension and Chronic Thromboembolic Disease

Chronic thromboembolic disease (CTED) is believed to develop when acute pulmonary emboli (PE) fail to dissolve by autolysis after a 3-month period of anticoagulation. Residual defects can be identified in up to 50% of patients when studied using lung perfusion scintigraphy 3–12 months after an acute PE.  $^{1.2}$  The thromboembolic material is replaced by fibrotic material, develops an endothelial covering and cannot be cleared by anticoagulation or thrombolytic therapy.  $^3$  Despite the prevalence of residual intravascular material, the development of pulmonary hypertension is uncommon – reported to be <1% in clinical practice, and 2–3% in the prospectively followed Pulmonary Embolism Thrombolysis (PEITHO) study.  $^{4.5}$ 

Pulmonary hypertension in CTEPH does not necessarily correlate with the volume of obstructive material, but is augmented by an additional vasculopathy that develops months to years after the initial event.<sup>3,4</sup> Among those who develop CTEPH, pulmonary hypertension usually fails to resolve after an acute PE with breathlessness persisting and worsening over time as the associated vasculopathy progresses. In 23% of cases there is no obvious acute preceding event.<sup>7</sup> Whether this implies a subclinical initial event followed by progressive vasculopathy is not yet established.

# Management Options in Chronic Thromboembolic Pulmonary Hypertension

The established intervention for managing CTEPH is surgical pulmonary endarterectomy (PEA). This is technically feasible in 60% of patients with CTEPH and is associated with excellent symptomatic, haemodynamic and prognostic outcomes. In-hospital mortality has been reported at around in the international CTEPH registry, although the largest centres currently report a 30-day mortality of 2.2%. Three-year survival has been reported at 89% in operated patients versus 70% in unoperated patients. In patients deemed surgically operable but who declined intervention, only 55% survived to 5 years compared to 83% who underwent PEA.

In patients with inoperable or post-PEA CTEPH, medical therapy with riociguat has been shown to improve 6-minute walk distance and modestly reduce mPAP (<10%) and is the only licensed therapy for this condition.

Table 1: Overview of Studies Demonstrating Haemodynamic Response to Balloon Pulmonary Angioplasty

Author	Centre	Start Date	End Date	n	Age	In-hospital/ 30-day Mortality	Pre-BPA mPAP	Post-BPA mPAP	Pre-BPA PVR	Post-BPA PVR	Pre-BPA Cardiac Index	Post- BPA Cardiac Index
Feinstein et al. 2001 <sup>12</sup>	Boston	Oct 04	Jan 09	18	52.7	5.6%	42 ± 12	34 ± 10	NR	NR	2.0 ± 0.4	2.1 ± 0.6
Ogo et al. 2016 <sup>22</sup>	Osaka	Jun 11	Oct 15	80	68	0%	42 ± 11	26 ± 6	11 ± 5.3	5.1 ± 2.3	2.3 ± 0.6	2.6 ± 0.6
Tatabe et al. 2016 <sup>23</sup>	Tohoku	Mar 12	Dec 14	35*	63	0%	35 ± 9	24 ± 6	6 ± 2.8	3.2 ± 1	2.6 ± 0.6	2.7 ± 0.6
Broch et al. 2016 <sup>24</sup>	Oslo	2003	2014	32	59	6%	44 ± 11	33 ± 9	7.7 ± 3.5	4.7 ± 2.8	NR	NR
Ogawa et al. 2017 <sup>25</sup>	Japan × 7	Nov 04	Mar 13	380	61	2.6%	43 ± 11	24 ± 6	10.7 ± 5.6	4.5 ± 2.8	2.6 ± 0.7	2.9 ± 0.6
Yokoawa et al. 2017 <sup>26</sup>	Fukushima	Sep 12	Mar 18	22*	64	13.6%	45 ± 8	28 ± 7	NR	NR	2.4 ± 0.8	2.8 ± 0.8
Nagao et al. 2017 <sup>27</sup>	Kyushu	May 12	Dec 15	24	61	0%	NR	NR	NR	NR	NR	NR
Kreichbaum et al. 2018 <sup>28</sup>	Bad Nauheim	Mar 14	Mar 17	51	63	0%	39.5 ± 12	32.6 ± 13	6.5 ± 2.7	5 ± 2.5	2.5 ± 0.6	2.5 ± 0.5
Velazquez et al. 2019 <sup>29</sup>	Madrid	May 13	Feb 17	46	59	2.1%	49.5 ± 12	38 ± 9	10.1 ± 4.9	5.6 ± 2.2	2.3 ± 0.5	2.7 ± 0.5
Brenot et al. 2019 <sup>30</sup>	Paris	2014	2017	184	63	2.2%	44 ± 9.5	32 ± 9	7.5 ± 2.8	4.1 ± 2.2	2.7 ± 0.6	3.1 ± 0.8
Siennicka et al. 2019 <sup>31</sup>	EHC	Dec 15	Sep 18	58	63	1.7%	49 ± 11	NR	9.5 ± 4.3	NR	2.3 ± 0.7	NR
Maschke et al. 2019 <sup>32</sup>	Hannover	Aug 13	Jan 17	67	66	0%	42 ± 11.5	35 ± 12	NR	NR	NR	NR
Kimura et al. 2019 <sup>33</sup>	Keio	Nov 12	Sep 17	123	66	0%	36	20	6.8	3.4	NR	NR
Ikeda et al. 2019 <sup>34</sup>	Toho	May 14	Apr 17	30	67	0%	35 ± 10	22 ± 6	6.2 ± 3.1	2.9 ± 1.1	2.7 ± 0.8	2.9 ± 0.8
Godinas et al. 2019 <sup>35</sup>	Leuven	July 14	July 18	18	61	0%	44 ± 12	31 ± 12	8.4 ± 3.6	4.6 ± 3.3	2.3 ± 0.4	2.7 ± 0.6
Hoole et al. 2020 <sup>18</sup>	Papworth	Oct 15	Sep 18	30	63	0%	45 ± 11	34 ± 8	8.3 ± 3.5	5.5 ± 2.5	NR	NR
van Thor et al. 2020 <sup>36</sup>	The Netherlands	Jun 15	Feb 19	38	65	0%	40 ± 12	313 ± 8	6.1 ± 4.7	3.3 ± 2	2.9 ± 1.1	3.0 ± 0.8

\*For Tatabe et al., details on 35 of 55 patients studied provided and for Yokoawa et al. only details on 19 survivors reported. This table has been constructed from 42 studies. Where significant overlap between enrolment periods in the same institutions existed, the study with the larger number of patients has been selected. Some patients may therefore be missing or there may be some double counting. Marginal overlap has been accepted. BPA = balloon pulmonary angioplasty; EHC = European Health Centre; mPAP = mean pulmonary artery pressure; NR = not reported; PVR = pulmonary vascular resistance.

Long-term data suggesting prognostic benefit are based on open-label follow-up in the BAY63-2521 – Long-term Extension Study in Patients With Chronic Thromboembolic Pulmonary Hypertension (CHEST-2) trial with an estimated 93% 2-year survival rate among the 62% of the study population who continued therapy for at least 2 years. Unlicensed medical therapy (phosphodiesterase inhibitors and endothelin receptor antagonists) was not associated with improved survival in the international CTEPH registry.

The first series of balloon pulmonary angioplasty (BPA) was reported nearly 20 years ago by Feinstein et al.  $^{12}$  The technique has subsequently been refined in multiple centres in Japan and is now rapidly being adopted in Europe and the US.  $^{13-19}$ 

# **Balloon Pulmonary Angioplasty** Development

The first report of BPA for CTEPH was by Voorburg et al. in 1988, who dilated four lesions in a 30-year-old patient, reducing mPAP by 24% (from 46 to 35 mmHg).<sup>20</sup> Parallel work in animal models and patients with congenital stenoses provided insights into the required degree of stenosis dilation and maximum tolerated balloon diameter to vessel ratio.<sup>21</sup> Given this background, improvements in angioplasty equipment and the poor outcomes in patients who were not candidates for PEA surgery, Feinstein et al. performed BPA in 18 patients deemed either to have non-surgical

disease (n=16) or being unfit for surgery (n=2).<sup>12</sup> Patients underwent an average of 2.7 BPA sessions, targeting an average of six lesions per patient. Mean PAP fell by 9 mmHg without a change in cardiac index, symptoms (New York Heart Association score improved by 1.5) and walk distance improved by 288 m. However, adverse events were common. One patient died 7 days post procedure and 11 developed reperfusion oedema, three requiring mechanical ventilation.

In Europe and the US, the high complication rate associated with BPA led to a focus on refining PEA and developing medical therapies for CTEPH. However in Japan, work on refining BPA continued. A decade later, a number of publications from several centres demonstrated that BPA performed in a staged fashion reduced the risk of lung injury, was associated with significant haemodynamic and symptomatic benefit and appeared to improve survival.<sup>13</sup> By 2013, as progress with medical interventions was proving slow and approximately one-third of patients were still deemed to have surgical inaccessible disease, major European centres began to perform BPA. *Table 1* outlines the registries published to date (excluding, where possible, those covering the same population more than once).<sup>22–36</sup>

#### **Imaging Modalities**

Selective pulmonary angiography is an essential as part of the BPA procedure. However, selecting patients and target territories requires

familiarity with several other modalities. Most centres use a multimodal assessment, including lung scintigraphy, CT pulmonary angiography and high-quality invasive pulmonary angiography, to identify targets, with the latter providing information on the dynamic flow through target lesions, localised parenchymal perfusion and venous return. While useful for proximal disease, MR pulmonary angiography currently has a limited role in imaging the segmental and often subsegmental disease targeted in BPA, although cardiac MR to document the right ventricle (RV) state before and in response to BPA is clearly of value.

Dual energy CT scanning has the potential to combine the strengths of scintigraphy and CT scanning, providing anatomical and perfusion imaging with a single investigation.<sup>38</sup> However, this is an expensive modality with limited general applicability, and so single energy subtraction CT is being explored because it offers similar information without the need for dedicated equipment.<sup>39</sup> C-arm CT 3D subtracted imaging (cone beam CT) of the pulmonary arteries has also been reported. <sup>22,32</sup> The superior soft tissue imaging allows tracing of the course of occluded vessels and blending with fluoroscopic images allows tracing of the direction for guidewire advancement in three dimensions. In addition, superior resolution allows detail of the lesions to be resolved prior to intervention (webs, slits, subtotal and total occlusions) and allows accurate planning of required balloon size. While laborious, this has been associated with very low complication rates (no complications in 89% of 266 sessions and only 1.5% experiencing complications that required active management).32 Similar information is available non-invasively with a more readily available technique of ECG gated 320-row area detector CT scanning.<sup>22</sup>

Intravascular ultrasound (IVUS) has been used to accurately size vessels to be treated thus avoiding over-inflation and vascular damage, with virtual histology being explored to identify lesions most likely to respond to balloon dilation. 40,41 Optical coherence tomography (OCT) provides unparalleled detail of the lesions being treated but at the cost of substantially greater contrast administration. 42 From OCT studies we have learned that the standard ambition of dilating lesions to 0.8 of the reference vessel size is not currently achievable in most (70%) of lesions because of the complex nature of the lesions being treated (thick multihole webs) or elastic recoil (thick walled mono-hole). 42

#### **Procedural Details**

BPA is carried out via either the femoral or jugular route and guiding catheters passed to the pulmonary arteries. Buffeting of the catheter by the right ventricle and movement of the pulmonary vasculature with respiration is minimised by the use of a long (65–80 cm) sheath and instrumenting target vessels during breath-hold. Most operators have found that hydrophilic guidewires facilitate crossing of complex webs, but these need careful handling to minimise the most common complication — wire perforation (Table 1). Target vessels are segmental and subsegmental vessels, although lobar vessels (more usually a target for PEA) have been treated. How most common balloon sizes are 2–4 mm, although larger sizes (up to 14 mm) have been reported. How minimize the draining pulmonary veins, although pressure wire and microcatheters have been used to achieve a distal pressure of 0.75–0.8 of proximal pressure where mPAP is <35 mmHg. Hough is subsequently as the proximal pressure where mPAP is <35 mmHg. Hough pressure where mPAP is <35 mmHg. Hough pressure where mPAP is <35 mmHg.

Targets for treatment depend on lesion characteristics (webs, stenoses and tapered occlusions/subtotal occlusions in preference to abrupt occlusions; *Figures 1–3*) in areas of reduced parenchymal perfusion.<sup>19</sup> The success rate is highest (99%) and complication rate lowest (2%) for ring

Figure 1: Multiple Lesion Types on Pulmonary Angiogram

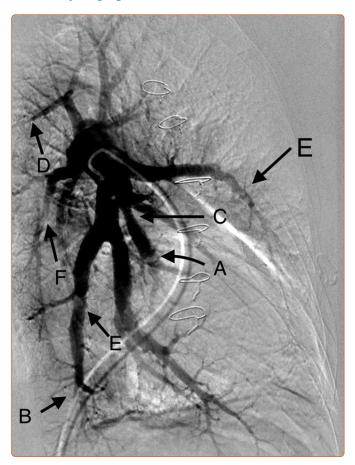

A: Pouch occlusion (partial filling of distal vessel seen to fill in this instance creating a potential target for wire access; B: tapered occlusive disease; C: Stenotic lesion; D: Tapered occlusion; E: Complex web disease; F: Web disease, with slit lesion. Note parenchymal perfusion is evident around the upper lobe vessels, much less so in the middle and lower lobes in this patient.

Figure 2: Occlusive Web Disease

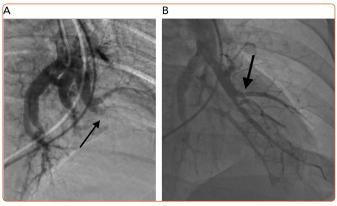

A: Occlusive web disease before (arrow) balloon dilation. B: Occlusive web disease after balloon dilation. Ring stenosis is clearly seen (arrow).

and web lesions, while the success rate is lowest for total occlusions (52%) and the complication rate highest in tortuous vessels (43%). In territories where perfusion is reduced but no lesion is visible at angiography, one may still encounter webs that require dilatation; thus perfusion defects are regarded as more important than angiographically visible lesions in choosing segments to interrogate. Because of the greater physiological impact, lower lobe vessels are prioritised and the right lung over the left lung. Guidewire support using a balloon or

Figure 3: Complex Web Disease

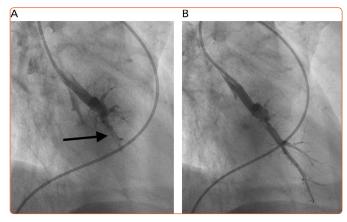

Complex web disease before (A; arrow) and after (B) balloon dilation.

microcatheter is not unusual, but more aggressive techniques such as wire escalation is avoided where possible as the risk of wire exit increases significantly.<sup>18</sup> Standard semi-compliant balloons are used for most procedures and cutting balloons are generally avoided — again to reduce complications in these thin-walled mobile vessels.<sup>19</sup>

Most patients require multiple BPA sessions (three to five being typical) and the interval between sessions varies from 3 days to 1 month or more (*Table 2*). <sup>18,19,46,47</sup> Individual procedures are limited by the volume of lung treated (usually one or two lobes, although more extensive has been described), radiation dose (<2 Gy) and contrast volume (<4–6 ml/kg). <sup>19</sup> Stenting is unnecessary as lesion recoil/recurrence is rare (three of 1,897 lesions restudied after >1 year had occluded). <sup>25</sup> The exception is covered stents for major vascular injury.

## **Efficacy**

A supportive evidence base is emerging for efficacy, including a metaanalysis suggesting superiority of BPA when compared to riociquat. 48 The recently completed randomised controlled Riociguat Versus Balloon Pulmonary Angioplasty in Non-operable Chronic Thrombombolic Pulmonary Hypertension (RACE) trial (ERS 2019 abstract), included 124 patients randomised 1:1 to either BPA or riociguat. After 6 months PVR fell by 60% in the BPA group and 32% in the medical therapy group (p<0.001).<sup>49</sup> The secondary endpoints change in mPAP, mean right atrial pressure, N-terminal pro-brain natriuretic peptide (NT-proBNP) and functional class (FC) showed greater improvement in the BPA group, although 6-minute walking distance (6MWD) was not significantly different between the two groups. Unsurprisingly, adverse events were significantly more common following BPA (50% versus 26%), although severe adverse events were less common (14% versus 9%) with haemoptysis and lung injury dominating in the BPA group and gastrointestinal adverse effects in the riociquat group. However, given their different sites of action, medical therapy and BPA are regarded as complementary.<sup>50</sup>

Registry data also support the role for BPA confirming a substantial reduction in mPAP, PVR and increase in cardiac index in patients undergoing BPA ( $Table\ 1$ ). The haemodynamic effects are not seen during the procedure, but rather documented at follow-up at  $52\pm81$  days. The actual timing of the benefit is unclear; however, among the 14 patients studied by Hosowaka et al, five were restudied within 1 month and pressures were already reduced. In another study, no further reductions were evident between 1 week after the final procedure and follow-up 2 years later.

FC is also consistently improved, with the vast majority of patients achieving FC I/II after BPA. The 6MWD improved by 50–100 m in almost all studies (*Table 2*). Most studies have included measurement of brain natriuretic peptides and all have reported substantial reductions in these markers of myocyte stretch.

As expected from PEA data, improvement but not normalisation of right ventricular function post BPA is consistently documented. 18,24,53,54

Although the evidence for mortality benefit is weak to date, there is some available. Siennicka et al. reported 58 patients undergoing BPA compared to 67 treated with medical therapy.<sup>31</sup> Survival was superior in the BPA population at 92% (95% CI [85–99%]) versus 79% (95% CI [69–90%]) in those randomised to medical therapy during 22 months of follow-up. In addition, Tanigushi et al. reported improved survival in the French cohort since the introduction of BPA and with current practice BPA, but not medical therapy, was an independent predictor of survival (HR 0.297; CI 95% [0.098–0.907]).<sup>55</sup>

The BPA treatment effect appears to be durable. Inami et al. reported that among 30 of 57 eligible patients who underwent follow-up catheterisation after 50.3 months (interquartile range 47.4–55.6 months), mPAP and PVR remained >50% lower than baseline values.  $^{56}$  Ogawa et al. identified 196 patients who had undergone follow-up catheterisation at 425  $\pm$  281 days after the last procedure.  $^{25}$  The authors reported near normal pressures and low rates of medical therapy usage (mPAP 22.5  $\pm$  5.4 mmHg; PVR 288  $\pm$  195 d.s.cm $^{-5}$ , 45% on medical therapy compared to 70% prior to BPA).

#### Safety

At the recent WSPH complications of BPA have been classified as shown in *Table 3.* $^6$  Lung injury is the main issue; while this was previously thought to be due to reperfusion oedema, more recent data suggest that vascular trauma is the more likely explanation. *Table 4* summarises the studies reporting adverse events in sufficient detail. In general, minor complications occur in 10–15% of sessions, but the largest study reported adverse events in 36%. <sup>25</sup> The long-term significance of minor adverse events is yet to be determined although serious adverse events appear to be uncommon (*Figures 4 and 5*).

Higher rates of lung complications are reported when using routine chest CT scanning after every procedure. Ikeda et al. reported on 30 patients whp underwent BPA to 879 lesions in 112 BPA sessions.34 Pulmonary artery perforations were identified in 21 lesions at angiography, but 93 hyperdense lesions (compatible with parenchymal haemorrhage) were observed at CT performed within 15 minutes of completion of BPA. Analysing by lesion showed that around 10% of web, ring and abrupt narrowing were associated with haemorrhage, while nearly 40% of occlusive lesions treated were associated with haemorrhage. Ejiri et al. confirmed these findings in a further CT study of 76 patients undergoing BPA to 1,247 vessels.<sup>57</sup> In this study, vessel injuries identified at angiography were the strongest predictor of lung injury identified on CT scanning performed within 24 hours of the procedure (33% versus 2.5%). Of note, there is a clear learning curve, with experienced centres observing a significant reduction in adverse event rates in more recently treated patients (complication rates falling from 11.2% in the first 1,006 sessions to 7.7% in the most recent 562 sessions).30 Newer centres are learning to avoid the initial high complication rates, with Godinas et al. reporting a 10% complication rate in the first 90 procedures, only one of which was severe.<sup>35</sup> Peri-procedural

Table 2: Overview of Studies Reporting Clinical and Biomarker Response to Balloon Pulmonary Angioplasty

Author	n	Sessions/ Patient	Women (%)	Follow-up (months)	Pre-BPA FC I/II (%)	Post-BPA FC I/II (%)	Pre-BPA 6MWD (m)*	Post-BPA 6MWD (m)*	Pre-BPA NT-proBNP/ BNP (ng/l)*	Post-BPA NT-proBNP/ BNP (ng/l)*
Feinstein et al. 2001 <sup>12</sup>	18	2.7	NR	34	0	88	209	497	NR	NR
Inami et al. 2014 <sup>43</sup>	103	3.4	80	14	13	NR	360 (280–430)	420 (350–510)	95 (42–270)	34 (16–59)
Kinutani et al. 2016 <sup>44</sup>	28	3	68	NR	29	96	303.0 ± 92	395 ± 124	160 ± 233	26.1 ± 30.5
Tatabe et al. 2016 <sup>23</sup>	35	3.5	74	15	63	100	408 ± 181	482 ± 146	252 ± 237	34 ± 23
Ogo et al. 2016 <sup>22</sup>	80	4.8	73	12	4	NR	372 ± 124	470 ± 99	227 ± 282	48 ± 57
Aoki et al. 2017 <sup>46</sup>	77	5	82	38	68	NR	380 ± 138	486 ± 112	55.8 (25–219)	25 (16-50)
Olsson et al. 2017 <sup>17</sup>	56	5	56	14	16	71	358 ± 108	391 ± 108	504 (233–1,676)	242 (109–555)
Yamasaki et al. 2017 <sup>47</sup>	20	2.7	80	5	10	79	396 ± 120	441 ± 104	NR	NR
Ogawa et al. 2017 <sup>25</sup>	380	4.6	70	18	19	96	318 ± 122	401 ± 105	240 ± 334	43 ± 76
Kreichbaum et al. 2018 <sup>28</sup>	51	5	55	6	4	88	375 (281–446)	NR	821 (153–1872)	257 (115–508)
Brenot et al. 2019 <sup>30</sup>	184	5.5	49	18	36	79	396 ± 120	441 ± 104	NR	NR
Hoole et al. 2020 <sup>18</sup>	30	3	27	3	20	90	366 ± 107	440 ± 104	442 (168–1,607)	202 (155–447)
Velazquez et al. 2019 <sup>29</sup>	46	3.4	70	15	12	88	395 ± 112	468 ± 103	1,233 ± 1,327	255 ± 318
Siennicka et al. 2019 <sup>31</sup>	58	4.4	57	22	19	55	342 ± 142	NR	3,005 ± 4,650	NR
van Thor et al. 2020 <sup>36</sup>	38	4.5	61	6	63	89	374 ± 124	422 ± 125	195 (96–1,812)	154 (71–387)

\*Data are presented as mean ± SD or median (IQR). 6MWD = 6-minute walking distance; BPA= balloon pulmonary angioplasty; FC = functional class; NT-proBNP = N-terminal pro-brain natriuretic peptide; NR = not reported.

mortality is generally reported to be approximately 2% per patient and is similar to PEA surgery in the best centres.<sup>58</sup>

## **Outstanding Issues**

Several remaining issues need to be resolved to improve the efficacy and safety of BPA.

## Pathophysiology of Chronic Thromboembolic Pulmonary Hypertension

From limited intravascular imaging and histology, we have a general sense of the nature of the lesions being treated and the mechanism of benefit. 42.59 The lesions being addressed are largely fibrotic webs and stenosis, and much of the increase in cross sectional area is achieved through expansion of the vessel rather than compression of the intraluminal material. 42.57,60,61 In a proportion, haemodynamics fail to improve despite clearing all the proximal disease. 62 Whether this is due to persistent microvascular disease or distal unseen lesions that might be a target for intervention is, as yet, unresolved. 63

The precise mechanism of benefit requires further evaluation. There is no immediate effect on pulmonary pressures – that appears later. S1,52 Yet simultaneous haemodynamic and IVUS interrogation shows that pulmonary artery compliance increases immediately with no impact on distensibility or compliance at the site of treatment. In addition, further enlargement of the vessel tends to occur in the weeks to months post BPA, presumably induced by flow-mediated dilatation. More detailed understanding of this process will clearly be important going forward, to enable titration of treatment to effect in real time.

# Table 3: World Symposium on Pulmonary Hypertension Classification of Complications of Balloon Pulmonary Angioplasty

Ouring the procedure	
Vascular injury* with/without haemoptysis	
Wire perforation	
Balloon overdilatation	
High-pressure contrast injection	
Vascular dissection	
Allergic reaction to contrast	
Adverse reaction to conscious sedation/local anaesthesia	
After the procedure	
Lung injury <sup>†</sup> (radiographic opacity with/without haemoptysis, with/without hypoxaemia)	
Renal dysfunction	
Access site problems	

\*Signs of vascular injury: extravasation of contrast, hypoxaemia, cough, tachycardia, increased pulmonary arterial pressure. \*Causes of lung injury: vascular injury much greater than reperfusion lung injury. Source: Jin et al. 2020. To Reproduced from Baishideng Publishing Group under a Creative Commons (CC BY-NC-ND 4.0) licence.

# Advances in Imaging Supporting Balloon Pulmonary Angioplasty

As mentioned above, several novel imaging techniques have the potential to improve outcomes in BPA. Subtraction CT by imaging diseased vessels supplying co-localised hypoperfused areas, could

Table 4: Overview of Studies Reporting Details of Complications Associated with Balloon Pulmonary Angioplasty

Author and Year	N	Sessions	Mortality	AE Rate	Wire Injury	PA Dissection or Perforation	Embolisation or Stent	Reperfusion or Lung Haemorrhage	Other
Feinstein et al. 2001 <sup>12</sup>	18	47	5.6%	47%	2%	2%	2%	23%	Femoral pseudoaneurysm × 3
Ogo et al. 2016 <sup>22</sup>	80	385	0%	16%	7.5%	0.3%	1.5%	4.7%	Haemoptysis 4.7%, Contrast allergy × 8
Ogawa et al. 2017 <sup>25</sup>	380	1,408	2.6%	36.3%	NR	3.4%	1.3%	17.8%	Haemoptysis 14%, intubation × 17, ECMO × 9
Velazquez et al. 2019 <sup>29</sup>	46	156	2.1%	28%	2.4%	6.4%	0.6%	5.8%	Haemoptysis 12.8%, intubation + ECMO × 1
Brenot et al. 2019 <sup>30</sup>	184	1,006	2.2%	11.2%	NR	3.7%	0.6%	9.1%	Haemoptysis 7.1%, NIV 3%, intubation with/ without ECMO × 4
Hoole et al. 2020 <sup>18</sup>	30	95	0%	10.5%	3.2%	NR	1%	3.2%	Haemoptyisis 5%, femoral pseudoaneurysm × 2
Maschke et al. 2019 <sup>32</sup>	67	266	0%	10.9%	NR	1.1%	0%	2.2%	Haemoptysis 3%, dry cough 4.1%, atrial tachycardia × 1
Godinas et al. 2019 <sup>35</sup>	18	91	0%	12%	3%	0%	1%	2%	Arrhythmia × 2, stress cardiomyopathy × 1
van Thor et al. 2020 <sup>36</sup>	38	172	0%	12%	8%	1.5%	0%	0%	Conduction disturbance arrhythmia 1.5%

 $AE = adverse\ event;\ ECMO = extracorporeal\ membrane\ oxygenation;\ NIV\ non-invasive\ ventilation;\ NR = not\ reported;\ PA = pulmonary\ artery.$ 

Figure 4: Wire Exit

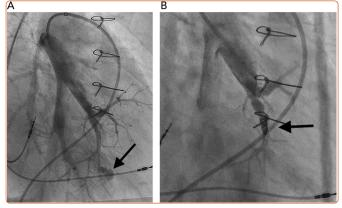

Local haemorrhage from wire exit (A; arrow) and post coil implantation (B; arrow).

facilitate differentiation between disease amenable to intervention and microvascular disease. ECG gated area CT or cone beamed CT may identify treatable disease inadequately resolved on pulmonary angiography. Developments in MR perfusion mapping may create a role for MR in selecting territories to target and in monitoring changes in lung perfusion in response to BPA, reducing total radiation dose associated with repeated scintigraphy or CT scanning. Further work is necessary to define which of these techniques add value and should be incorporated into routine clinical usage.

Virtual histology on IVUS or OCT add considerable complexity to the BPA procedure, but may provide insights into the optimal lesions to target, such information combined with improved non-invasive imaging may help further refine target lesion selection.

### The Optimal Interventional Approach

To achieve optimal results safely, two main approaches are currently practiced. Addressing all accessible segments in each lung initially using a small balloon (2 mm), returning to that lung after a week or more with optimally sized balloons.<sup>22</sup> The downside of this strategy is wiring large numbers of vessels at each session — wire trauma is thought to be the most common cause of lung injury.<sup>34,55</sup> The alternate approach is limiting treatment the number of segments treated until the mean PAP is below 35 mmHg when a more aggressive approach is tolerated. We need to determine which of these approaches is optimal.<sup>18</sup>

Dedicated equipment for BPA has not been a focus to date. Our industry partners are unlikely to invest resources unless the numbers of procedures performed increase significantly. Guide catheters, guide wires, intravascular imaging devices, etc., have all been borrowed from the coronary field and are not optimised for use in the larger, more mobile and thin-walled pulmonary vasculature.

Given the data that complications are more severe among patients with very high pulmonary pressures, there is a logic to optimising medical therapy prior to BPA.  $^{42}$  Studies are required to determine whether optimising haemodynamics before BPA reduces the risks of the procedure.  $^{64}$ 

# Novel Populations: Who Should be Offered Balloon Pulmonary Angioplasty?

The evidence base at present supports PEA surgery for proximal disease. However, registry data from Japan are beginning to suggest that BPA may eventually be in a position to challenge this orthodoxy (*Table 1*). A large international registry currently underway (NCT02656238) should provide evidence to allow planning of a BPA versus PEA trial in the next few years. The granularity of data in this registry will hopefully provide insights as to

whether there are subgroups (such as those with dominantly occlusive disease) that should not be randomised and whether equivalent haemodynamic and symptomatic outcomes can be achieved.

A second possible role of BPA is to lower the risk of intervention in patients where there are very adverse haemodynamic profiles or co-morbidities that render surgical risks unacceptable. <sup>65,66</sup> If we can determine from the registry that in very high-risk patients BPA is associated with lower risks than PEA and that BPA does not disrupt the dissection plane for the surgeon, then BPA may well facilitate lower risk PEA in those with adverse haemodynamics. In the frail population we will need to confirm that BPA still confers net benefit. <sup>67</sup>

It is evident from published registries that BPA is both safe and effective in at least a proportion of the post-PEA population. <sup>25,31</sup> However, this may depend on either inadequate initial clearance or recurrent disease. Where distal vasculopathy is the dominant driver for residual pulmonary hypertension, medical therapy may be the only effective option. <sup>56</sup> In addition, not all lesions are surgically accessible in any individual patient so a hybrid approach with the surgeon focusing on proximal lesions and BPA to clear distal disease has been reported. <sup>68</sup> Further work is required to fully characterise the population undergoing PEA and to understand where the risk benefit ratio favours a role for BPA either as part of a hybrid approach or for residual pulmonary hypertension post PEA.

Because of the low risk of complications associated with BPA, particularly in patients with near normal haemodynamics, some centres have performed BPA on patients with CTED without pulmonary hypertension. <sup>69,70</sup> Proving that the risk—benefit ratio is favourable in this population is fraught with difficulty — only with a sham control group can superiority be established, given the substantial placebo effect of intervention. <sup>71</sup>

## Agreeing the Goals of Treatment

The ultimate goal of any intervention must be to improve symptoms, effort tolerance and prognosis. The goals must be tailored to the individual. Elderly patients may be satisfied with modest improvements in effort tolerance, in young patients normalisation of prognosis and exercise capacity are important objectives, while in patients with co-morbidities there will be limits to that which can be achieved by addressing the pulmonary vasculature and a different risk benefit balance. The procedural objectives, which are surrogates for these objectives, have yet to be validated. The initial approach was simply to tackle all accessible lesions if the mPAP remained >30mmHg.<sup>9</sup> Variations are now emerging with some recommending a limited approach of predominantly targeting lower lobe vasculature (where the benefit is maximal and the risk lower). Most Japanese centres set a haemodynamic endpoint – typically an mPAP of <25 or even lower. 22.25 Mahmud et al. suggest targeting improved

Figure 5: CT Showing Pulmonary Haemorrhage

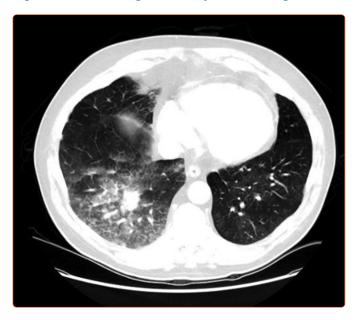

perfusion on scintigraphy.<sup>19</sup> Which of these approaches will yield the optimal risk–benefit ratio remains to be determined.

Another possible approach would be to target right ventricular recovery, since it is right ventricular failure that determines prognosis. Whether through simple assessments of RV size and systolic function or more logically aiming to normalise RV-PA coupling or energetics, remains unclear. 18.24.27

Initial studies from Japan have reported excellent haemodynamic outcomes while reducing adjuvant drug usage, following the example set in PEA surgery. 25,58 Yet it is clear that CTEPH is a complex disease process where patients have a vasculopathy as well as obstructive disease. It is reasonable to suggest that on-going medical therapy may have a role post BPA to ensure optimal durability of the clinical benefit, but this has yet to be investigated in controlled studies.

#### Conclusion

BPA is now an established treatment modality for patients with inoperable CTEPH that — like coronary angioplasty — is destined to become part of standard therapy for this condition. We need to learn from the experience in coronary angioplasty and ensure that we do not allow BPA practice to expand without an adequate evidence base. Adequately powered randomised controlled trials and strong guideline-based limitations on practice are essential to achieve the best BPA results and improve outcomes of patients with CTEPH.  $\square$ 

- D'Agostino C, Zonzin P, Enea I, et al. ANMCO Position paper: long-term follow-up of patients with pulmonary thromboembolism. Eur Heart J 2017;19(Suppl D):D309–32. https://doi.org/10.1093/eurheartj/sux030; PMID: 28751848.
- Stevens H, Fang W, Clements W, et al. Risk stratification of acute pulmonary embolism and determining the effect on chronic cardiopulmonary complications: the REACH Study. TH Open 2020;4:e45–50. https://doi. org/10.1055/s-0040-1708558; PMID: 32259012.
- Lang IM, Dorfmüller P, Vonk Noordegraaf A. The pathobiology of chronic thromboembolic pulmonary hypertension. Ann Am Thorac Soc 2016;13(Suppl 3):S215–21. https://doi.org/10.1513/AnnalsATS.201509-620AS; PMID: 27571003.
- 4. Kim NH, Delcroix M, Jais X, et al. Chronic thromboembolic pulmonary hypertension. *Eur Respir J* 2019;53:1801915.

- https://doi.org/10.1183/13993003.01915-2018; PMID: 30545969.
- Konstantinides SV, Vicaut E, Danays T, et al. Impact of thrombolytic therapy on the long-term outcome of intermediate-risk pulmonary embolism. J Am Coll Cardiol 2017;69:1536–44. https://doi.org/10.1016/j.jacc.2016.12.039; PMID: 28335835.
- Simonneau G, Montani D, Celermajer DS, et al. Haemodynamic definitions and updated clinical classification of pulmonary hypertension. *Eur Respir J* 2019;53:1801913. https://doi.org/10.1183/13993003.01913-2018; PMID: 30545968.
- Delcroix M, Lang I, Pepke-Zaba J, et al. Long-term outcome of patients with chronic thromboembolic pulmonary hypertension: results from an international prospective registry. Circulation 2016;133:859–71.

- https://doi.org/10.1161/CIRCULATIONAHA.115.016522; PMID: 26826181.
- Madani MM, Auger WR, Pretorius V, et al. Pulmonary endarter-ectomy: recent changes in a single institution's experience of more than 2,700 patients. *Ann Thorac Surg* 2012;94:97–103. https://doi.org/10.1016/j. athoracsur.2012.04.004; PMID: 22626752.
- Quadery SR, Swift AJ, Billings CG, et al. The impact of patient choice on survival in chronic thromboembolic pulmonary hypertension. Eur Respir J 2018;52:1800589. https://doi.org/10.1183/13993003.00589-2018; PMID: 30002102
- Ghofrani HA, D'Armini AM, Grimminger F, et al. Riociguat for the treatment of chronic thromboembolic pulmonary hypertension. N Engl J Med 2013;369:319

  –29. https://doi. org/10.1056/NEJMoa1209657; PMID: 23883377.

#### **Balloon Pulmonary Angioplasty**

- Simonneau G, D'Armini AM, Ghofrani HA, et al. Predictors of long-term outcomes in patients treated with riociguat for chronic thromboembolic pulmonary hypertension: data from the CHEST-2 open-label, randomised, long-term extension trial. Lancet Respir Med 2016;4:372–80. https://doi. org/10.1016/S2213-2600(16)30022-4; PMID: 27067478.
- Feinstein JA, Goldhaber SZ, Lock JE, et al. Balloon pulmonary angioplasty for treatment of chronic thromboembolic pulmonary hypertension. *Circulation* 2001;103:10–13. https://doi.org/10.1161/01.CIR.103.1.10; PMID: 11136677.
- Khan M, Amin E, Memon M, et al. Meta-analysis of use of balloon pulmonary angioplasty in patients with inoperable chronic thromboembolic pulmonary hypertension. Int J Cardiol 2019;291:134—9. https://doi.org/10.1016/j. ijcard.2019.02.051; PMID: 30850238.
- Ándreassen AK, Ragnarsson A, Gude E, et al. Balloon pulmonary angioplasty in patients with inoperable chronic thromboembolic pulmonary hypertension. Heart 2013;99:1415–20. https://doi.org/10.1136/ heartinl-2012-303549: PMID: 23846611.
- Bouvaist H, Thony F, Jondot M, et al. Balloon pulmonary angioplasty in a patient with chronic thromboembolic pulmonary hypertension. *Eur Respir Rev* 2014;23:393–5. https://doi.org/10.1183/09059180.00000514; PMID: 25176976.
- Roik M, Wretowski D, Rowinski O, et al. Refined balloon pulmonary angioplasty in inoperable chronic thromboembolic pulmonary hypertension – a multi-modality approach to the treated lesion. Int J Cardiol 2014;177:e139– 41. https://doi.org/10.1016/j.ijcard.2014.09.051; PMID: 25300656.
- Olsson KM, Wiedenroth CB, Kamp JC, et al. Balloon pulmonary angioplasty for inoperable patients with chronic thromboembolic pulmonary hypertension: the initial German experience. Eur Respir J 2017;49:1602409. https://doi. org/10.1183/13993003.02409-2016; PMID: 28596435.
- Hoole S, Coghlan J, Cannon J, et al. Balloon pulmonary angioplasty for chronic thromboembolic disease – the UK experience. *Open Heart* 2020;7:e001144. https://doi. org/10.1136/openhrt-2019-001144; PMID: 32180986.
- Mahmud E, Madani M, Kim N, et al. Chronic thromboembolic pulmonary hypertension: evolving therapeutic approaches for operable and inoperable disease. J Am Coll Cardiol 2018:71:2468–86. https://doi.org/10.1016/j.jacc.2018.04.009; PMID: 29793636.
- Voorburg JA, Cats VM, Buis B, et al. Balloon angioplasty in the treatment of pulmonary hypertension caused by pulmonary embolism. *Chest* 1988;94:1249–53. https://doi. org/10.1378/chest.94.6.1249; PMID: 2973404.
- Kreutzer J, Landzberg MJ, Preminger TJ, et al. Isolated peripheral pulmonary artery stenoses in the adult. Circulation 1996;93:1417–23. https://doi.org/10.1161/01.CIR.93.7.1417; PMID: 8641032.
- Ogo T, Fukuda T, Tsuji A, et al. Efficacy and safety of balloon pulmonary angioplasty for chronic thromboembolic pulmonary hypertension guided by cone-beam computed tomography and electrocardiogram-gated area detector computed tomography. *Eur J Radiol* 2017;89:270–6. https://doi.org/10.1016/j.ejrad.2016.12.013; PMID: 28034568.
   Tatabe S, Sugimura K, Aoki T, et al. Multiple beneficial
- Tatabe S, Sugimura K, Aoki T, et al. Multiple beneficial effects of balloon pulmonary angioplasty in patients with chronic thromboembolic pulmonary hypertension. *Circ J* 2016;80:980–8. https://doi.org/10.1253/circj.CJ-15-1212; PMID: 26911363.
- Broch K, Murbraech K, Ragnarsson A, et al.
   Echocardiographic evidence of right ventricular functional improvement after balloon pulmonary angioplasty in chronic thromboembolic pulmonary hypertension. J Heart Lung Transplant 2016;35:80–6. https://doi.org/10.1016/j. healun.2015.08.007; PMID: 26476768.
- Ogawa A, Satoh T, Fukuda T, et al. Balloon pulmonary angioplasty for chronic thromboembolic pulmonary hypertension: results of a multicenter registry. Circ Cardiovasc Qual Outcomes 2017;10:e004029. https://doi. org/10.1161/CIRCOUTCOMES.117.004029; PMID: 29101270.
- Yokokawa T, Sugimoto K, Nakazato K et al.
   Electrocardiographic criteria of right ventricular hypertrophy
  in patients with chronic thromboembolic pulmonary
  hypertension after balloon pulmonary angioplasty. *Intern*Med 2019;58:2139–44. https://doi.org/10.2169/
  internalmedicine.2320-18; PMID: 30996169.
- Nagao M, Yamasaki Y, Abe K, et al. Energy efficiency and pulmonary artery flow after balloon pulmonary angioplasty for inoperable, chronic thromboembolic pulmonary hypertension: analysis by phase-contrast MRI. Eur J Radiol 2017;87:99–104. https://doi.org/10.1016/j.ejrad.2016.12.015; PMID: 28065382
- 28. Kreichbaum SD, Wiedenroth CB, et al. N-terminal pro-B-type

- natriuretic peptide for monitoring after balloon pulmonary angioplasty for chronic thromboembolic pulmonary hypertension. *J Heart Lung Transplant* 2018;37:639–46. https://doi.org/10.1016/j.healun.2017.12.006; PMID: 29329761.
- VVelázquez M, Albarrán A, Hernández I, et al. Balloon pulmonary angioplasty for inoperable patients with chronic thromboembolic pulmonary hypertension. observational study in a referral unit. Rev Esp Cardiol (Engl Ed) 2019;72:224–32. https://doi.org/10.1016/j.rec.2018.02.020; PMID: 29857972.
- Brenot P, Jaïs X, Taniguchi Y, et al. French experience of balloon pulmonary angioplasty for chronic thromboembolic pulmonary hypertension. Eur Respir J 2019;53:1802095. https://doi.org/10.1183/13993003.02095-2018; PMID: 31023842.
- Siennicka A, Darocha S, Banaszkiewicz M et al. Treatment of chronic thromboembolic pulmonary hypertension in a multidisciplinary team. *Ther Adv Respir Dis* 2019;13:1753466619891529. https://doi. org/10.1177/1753466619891529. PMID: 31878837.
- Maschke S, Hinricks J, Renne J et al. C-Arm computed tomography (CACT)-guided balloon pulmonary angioplasty (BPA): evaluation of patient safety and peri- and postprocedural complications. Eur Radiol 2019;29:1276–84. https://doi.org/10.1007/s00330-018-5694-6; PMID: 30209593.
- Kimura M, Kohno T, Kawakami T, et al. Shortening hospital stay is feasible and safe in patients with chronic thromboembolic pulmonary hypertension treated with balloon pulmonary angioplasty. Can J Cardiol 2019;35:193–8. https://doi.org/10.1016/j.cjca.2018.12.001; PMID: 30760426.
- Ikeda N, Kubota S, Okazaki T, et al. The predictors of complications in balloon pulmonary angioplasty for chronic thromboembolic pulmonary hypertension. *Catheter Cardiovasc Interv* 2019;93:e349–56. https://doi.org/10.1002/ ccd.28133; PMID: 30773792.
- Godinas L, Bonne L, Budts W, et al. Balloon pulmonary angioplasty for the treatment of non-operable chronic thromboembolic pulmonary angioplasty: Single centre experience with low initial complication rate. J Vasc Interv Radiol 2019;30:1265–72. https://doi.org/10.1016/j. ivir.2019.03.023; PMID: 31349979.
- van Thor M, Lely R, Braams N et al. Safety and efficacy of balloon pulmonary angioplasty in chronic thromboembolic pulmonary hypertension in the Netherlands. *Neth Heart J* 2020;28:81–88. https://doi.org/10.1007/s12471-019-01352-6; PMID: 31782109.
- Johns CS, Swift AJ, Hughes PJC et al. Pulmonary MR angiography and perfusion imaging: a review of methods and applications. Eur J Radiol 2017;86:361–70. https://doi. org/10.1016/j.ejrad.2016.10.003; PMID: 28341390.
- Renapurkar RD, Bolen MA, Shrikanthan S, et al. Comparative assessment of qualitative and quantitative perfusion with dual-energy CT and planar and SPECT-CT V/Q scanning in patients with chronic thromboembolic pulmonary hypertension. Cardiovasc Diagn Ther 2018;8:414

  –22. https:// doi.org/10.21037/cdt.2018.05.07; PMID:30214856.
- Tamura M, Yamada Y, Kawakami T, et al. Diagnostic accuracy of lung subtraction iodine mapping CT for the evaluation of pulmonary perfusion in patients with chronic thromboembolic pulmonary hypertension: correlation with perfusion SPECT/CT. Int J Cardiol 2017;243:538–43. https:// doi.org/10.1016/j.ijicard.2017.05.006; PMID: 28526539
- Nagayoshi S, Fujii S, Nakajima T, Muto M. Intravenous ultrasound- guided balloon pulmonary angioplasty in the treatment of totally occluded chronic thromboembolic pulmonary hypertension. *EuroIntervention* 2018;14:234–5. https://doi.org/10.4244/EIJ-D-17-00770; PMID: 29061549.
- Kopec' G, Waligóra M, Sętpniewski J, et al. In vivo characterization of changes in composition of organized thrombus in patient with chronic thromboembolic pulmonary hypertension treated with balloon pulmonary angioplasty. *Int J Cardiol* 2015;186:279–81. https://doi.org/10.1016/j. ijcard.2015.03.203; PMID: 25828135.
- Inohara T, Kawakami T, Kataoka M, et al. Lesion morphological classification by OCT to predict therapeutic efficacy after balloon pulmonary angioplasty in CTEPH. Int J Cardiol 2015;197:23–25. https://doi.org/10.1016/j. ijcard.2015.06.036; PMID: 26142960.
- Ínami T, Kataoka M, Shimura N et al. Pressure-wire-guided percutaneous transluminal pulmonary angioplasty a breakthrough in catheter-interventional therapy for chronic thromboembolic pulmonary hypertension. *J Am Coll Cardiol Intv* 2014;7:1297–306. https://doi.org/10.1016/j. jcin.2014.06.010; PMID: 25459043.
- Kinutani H, Shinke T, Nakayama K et al. High perfusion pressure as a predictor of reperfusion pulmonary injury after balloon pulmonary angioplasty for chronic thromboembolic pulmonary hypertension. *Int J Cardiol Heart Vasc* 2016;11:1–6. https://doi.org/10.1016/j.

- iicha.2015.11.006; PMID: 28616517.
- Kawakami T, Ogawa A, Miyaji K, et al. Novel angiographic classification of each vascular lesion in chronic thromboembolic pulmonary hypertension based on selective angiogram and results of balloon pulmonary angioplasty. Circ Cardiovasc Interv 2016;9:e003318. https:// doi.org/10.1161/CIRCINTERVENTIONS.115.003318; PMID: 27729418.
- Aoki T, Sugimura K, Tatebe S, et al. Comprehensive evaluation of the effectiveness and safety of balloon pulmonary angioplasty for inoperable chronic thromboembolic pulmonary hypertension:long-term effects and procedure-related complications. *Eur Heart J* 2017;38:3152– 9. https://doi.org/10.1093/eurheartj/ehx530; PMID: 29029023.
- Yamasaki Y, Nagao M, Abe K, et al. Balloon pulmonary angioplasty improves interventricular dyssynchrony in patients with inoperable chronic thromboembolic pulmonary hypertension: a cardiac MR imaging study. Int J Cardiovasc Imaging 2017;33:229–39. https://doi.org/10.1007/s10554-016-0985-y; PMID: 27672065.
- Wang W, Wen L, Song Z, et al. Balloon pulmonary angioplasty vs riociguat in patients with inoperable chronic thromboembolic pulmonary hypertension: a systematic review and meta-analysis. Clin Cardiol 2019;42:741–52. https://doi.org/10.1002/clc.23212; PMID: 31188483.
- Bosworth T. Balloon pulmonary angioplasty beats riociguat in randomized CTEPH trial. MDedge News 18 October 2019. https://www.mdedge.com/chestphysician/article/210403/ cardiology/balloon-pulmonary-angioplasty-beats-riociguatrandomized (accessed 27 September 2020).
- Wiedenroth CB, Ghofrani HA, Adameit MSD, et al. Sequential treatment with riociguat and balloon pulmonary angioplasty for patients with inoperable chronic thromboembolic pulmonary hypertension. *Pulm Circ* 2018;8:2045894018783996; https://doi. org/10.1177/2045894018783996; PMID: 29939102.
- Hosokawa K, Abe K, Oi K, et al. Negative acute hemodynamic response to balloon pulmonary angioplasty does not predicate the longterm outcome in patients with chronic thromboembolic pulmonary hypertension. Int J Cardiol 2015;18:81–3. https://doi.org/10.1016/j. ijcard.2015.04.025; PMID: 25889333.
- Mizoguchi H, Ogawa A, Munemasa M, et al. Refined balloon pulmonary angioplasty for inoperable patients with chronic thromboembolic pulmonary hypertension, *Circ Cardiovasc Interv*. 2012;5:748–55. https://doi.org/10.1161/ CIRCINTERVENTIONS.112.971077; PMID: 23192917.
- Claessen G, La Gerche A, Dymarkowski S, et al. Pulmonary vascular and right ventricular reserve in patients with normalized resting hemodynamics after pulmonary endarterectomy. J Am Heart Assoc 2015;4:e001602. https:// doi.org/10.1161/JAHA.114.001602; PMID: 25801760.
- Sato H, Ota H, Sugimura K, et al. Balloon pulmonary angioplasty improves biventricular functions and pulmonary flow in chronic thromboembolic pulmonary hypertension. *Circ J* 2016;80:1470–7. https://doi.org/10.1253/circj.CJ-15-1187; PMID: 27097557.
- Taniguchi Y, Jaïs X, Jevnikar M, et al. Predictors of survival in patients with not-operated chronic thromboembolicpulmonary hypertension. J Heart Lung Transplant 2019;38:833–42. https://doi.org/10.1016/j. healun.2019.04.006; PMID: 31103383.
- Inami T, Kataoka M, Yanagisawa R, et al. Long-term outcomes after percutaneous transluminal pulmonary angioplasty for chronic thromboembolic pulmonary hypertension. Circulation 2016;134:2030–2. https://doi. org/10.1161/CIRCULATIONAHA.116.024201; PMID: 27956405.
- Ejiri K, Ogawa A, Fujii S, et al. Vascular injury is a major cause of lung injury after balloon pulmonary angioplasty in patients with chronic thromboembolic pulmonary hypertension. *Circ Cardiovasc Interv* 2018;11:e005884. https:// doi.org/10.1161/CIRCINTERVENTIONS.117.005884; PMID: 30545259.
- Cannon JE, Su L, Kiely DG, et al. Dynamic risk stratification of patient long-term outcome after pulmonary endarterectomy: results from the United Kingdom national cohort. Circulation 2016;133:1761–71. https://doi.org/10.1161/ CIRCULATIONAHA.115.019470; PMID: 27052413.
- Yao W, Firth AL, Sacks RS, et al. Identification of putative endothelial progenitor cells (CD34+CD133+FIk.1+) in endarterectomized tissue of patients with chronic thromboembolic pulmonary hypertension. Am J Physiol Lung Cell Mol Physiol 2009;296:L870–8. https://doi.org/10.1152/ ajplung.90413.2008; PMID: 19286928.
- Magoń W, Stępniewski J, Waligóra M, et al. Pulmonary artery elastic properties after balloon pulmonary angioplasty in patients with inoperable chronic thromboembolic pulmonary hypertension. Can J Cardiol 2019;35:422–9.

### **Balloon Pulmonary Angioplasty**

- https://doi.org/10.1016/j.cjca.2019.01.016; PMID: 30935632.
  61. Shimokawahara H, Ogawa A, Mizoguchi H, et al. Vessel stretching is a cause of lumen enlargement immediately after balloon pulmonary angioplasty: intravascular ultrasound analysis in patients with chronic thromboembolic pulmonary hypertension. Circ Cardiovasc Interv 2018;11:e006010. https://doi.org/10.1161/CIRCINTERVENTIONS.117.006010; PMID: 29643129.
- Taniguchi Y, Brenot P, Jais X, et al. Poor subpleural perfusion predicts failure after balloon pulmonary angioplasty for nonoperable chronic thromboembolic pulmonary hypertension. *Chest* 2018;154:521–31. https://doi.org/10.1016/j.chest.2018.03.059; PMID: 29730328.
   Fedullo P, Kerr KM, Kim NH, Auger WR. Chronic
- Fedullo P, Kerr KM, Kim NH, Auger WR. Chronic thromboembolic pulmonary hypertension. Am J Respir Crit Care Med 2011;183:1605–13. https://doi.org/10.1164/ rccm.201011-1854CI; PMID: 21330453.
- 64. Wiedenroth CB, Ghofrani HA, Adameit MSD, et al. Sequential treatment with riociguat and balloon pulmonary angioplasty for patients with inoperable chronic thromboembolic pulmonary hypertension. *Pulm Circ*

- 2018;8:2045894018783996. https://doi. org/10.1177/2045894018783996; PMID: 29939102.
- Mayer E, Jenkins D, Lindner J, et al. Surgical management and outcome of patients with chronic thromboembolic pulmonary hypertension: results from an international prospective registry. J Thorac Cardiovasc Surg 2011;141:702–10. https://doi.org/10.1016/j.jtcvs.2010.11.024; PMID: 21335128.
- 66. Nakamura M, Sunagawa O, Tsuchiya H, et al. Rescue balloon pulmonary angioplasty under veno-arterial extracorporeal membrane oxygenation in a patient with acute exacerbation of chronic thromboembolic pulmonary hypertension. Int Heart J 2015;56:116–20. https://doi. org/10.1536/ihj.14-257; PMID: 25742948.
- Yamagata Y, Ikeda S, Nakata T, et al. Balloon pulmonary angioplasty is effective for treating peripheral-type chronic thromboembolic pulmonary hypertension in elderly patients. *Geriatr Gerontol Int* 2018;18:678–84. https://doi.org/10.1111/ ggi.13224; PMID: 29278287.
- Yanaka K, Nakayama K, Shinke T, et al Sequential hybrid therapy with pulmonary endarterectomy and additional balloon pulmonary angioplasty for chronic thromboembolic

- pulmonary hypertension. *J Am Heart Assoc* 2018;7:e008838. https://doi.org/10.1161/JAHA.118.008838; PMID: 29929993.
- Wiedenroth CB, Olsson KM, Guth S, et al. Balloon pulmonary angioplasty for inoperable patients with chronic thromboembolic disease. *Pulm Circ* 2018;8:2045893217753122. https://doi. org/10.1177/2045893217753122; PMID: 29283044.
- Inami T, Kataoka M, Kikuchi H, et al. Balloon pulmonary angioplasty for symptomatic chronic thromboembolic disease without pulmonary hypertension at rest. *Int J Cardiol* 2019;289:116–8. https://doi.org/10.1016/j.ijcard.2019.04.080; PMID: 31060757.
- Coghlan JG. Balloon pulmonary angioplasty: does it have a role in CTED? *Pulm Circ* 2018;8:2045893218754887. https:// doi.org/10.1177/2045893218754887; PMID: 29309246.
- Jin Q, Zhao ZH, Luo Q, et al. Balloon pulmonary angioplasty for chronic thromboembolic pulmonary hypertension: state of the art. World J Clin Cases 2020;8:2679–702. https://doi. org/10.12998/wjcc.v8.113.2679; PMID: 32742980.