



Evaluation of white matter microstructural alterations in premature infants with necrotizing enterocolitis

Chunxiang Zhang^{1,2}, Xin Zhao^{1,2}, Zitao Zhu³, Kaiyu Wang⁴, Brianna F. Moon⁵, Bohao Zhang², Sayed Noman Sadat⁶, Jinxia Guo⁴, Jieoxue Bao^{1,2}, Ding Zhang^{1,2}, Xiaoan Zhang^{1,2}

¹Department of Radiology, The Third Affiliated Hospital of Zhengzhou University, Zhengzhou, China; ²Institute of Neuroscience, Zhengzhou University, Zhengzhou, China; ³Medical College, Wuhan University, Wuhan, China; ⁴GE HealthCare, MR Research China, Beijing, China; ⁵Institute for Innovation in Imaging, Department of Radiology, Massachusetts General Hospital, Boston, MA, USA; ⁶University of Central Lancashire, London, UK

Contributions: (I) Conception and design: C Zhang, X Zhao, Z Zhu; (II) Administrative support: X Zhang; (III) Provision of study materials or patients: B Zhang; (IV) Collection and assembly of data: J Bao, D Zhang; (V) Data analysis and interpretation: K Wang, BF Moon, SN Sadat, J Guo; (VI) Manuscript writing: All authors; (VII) Final approval of manuscript: All authors.

Correspondence to: Xiaoan Zhang, MD. Department of Radiology, The Third Affiliated Hospital of Zhengzhou University, Zhengzhou, China; Institute of Neuroscience, Zhengzhou University, No. 7 Kangfuqian Street, Zhengzhou 450015, China. Email: zxa@zzu.edu.cn.

Background: Preterm infants with necrotizing enterocolitis (NEC) are at high risk of adverse neurodevelopmental outcomes. The aim of this study was to explore the value of diffusion tensor imaging (DTI) combined with serum C-reactive protein (CRP) and procalcitonin (PCT) in evaluating alterations of white matter (WM) microstructure in preterm infants with NEC.

Methods: A retrospective cross-sectional study was conducted in which all participants were consecutively enrolled at The Third Affiliated Hospital of Zhengzhou University from June 2017 and October 2021. Data from 30 preterm infants with NEC [mean gestational age at birth 31.41±1.15 weeks; mean age at magnetic resonance imaging (MRI) 37.53±3.08 weeks] and 40 healthy preterm infants with no NEC were recorded (mean gestational age at birth 32.27±2.09 weeks; mean age at MRI 37.15±3.23 weeks). WM was used to obtain the fractional anisotropy (FA) and mean diffusivity (MD) values of the regions of interest (ROIs). Additionally, serum levels of CRP and PCT were determined. Spearman correlation analysis was performed between the WM-derived parameters, CRP level, and the PCT serum index.

Results: Preterm infants with NEC had reduced FA values and elevated MD values in WM regions [posterior limbs of the internal capsule (PLIC), lentiform nucleus (LN), frontal white matter (FWM)] compared to the control group ($P < 0.05$). Additionally, the FA of the PLIC was negatively correlated with serum CRP ($r = -0.846$; $P < 0.05$) and PCT ($r = -0.843$; $P < 0.05$). Meanwhile, the MD of PLIC was positively correlated with serum CRP ($r = 0.743$; $P < 0.05$) and PCT ($r = 0.743$; $P < 0.05$, respectively). The area under the curve (AUC) of FA and MD combined with CRP and PCT in the diagnosis of WM microstructure alterations with NEC was 0.968, representing a considerable improvement in predicted efficacy over single indicators, including FA [AUC: 0.938; 95% confidence interval (CI): 0.840–0.950], MD (AUC: 0.807; 95% CI: 0.722–0.838), CRP (AUC: 0.867; 95% CI: 0.822–0.889), and PCT (AUC: 0.706; 95% CI: 0.701–0.758).

Conclusions: WM can noninvasively and quantitatively assess the WM microstructure alterations in preterm infants with NEC. WM combined with serum CRP and PCT demonstrated superior performance in detecting and evaluating WM microstructure alterations in preterm infants with NEC.

Keywords: Necrotizing enterocolitis (NEC); white matter (WM); microstructure alterations; diffusion tensor imaging (DTI)

Submitted Feb 28, 2022. Accepted for publication Aug 16, 2023. Published online Sep 22, 2023.

doi: 10.21037/qims-22-195

View this article at: <https://dx.doi.org/10.21037/qims-22-195>

Introduction

Necrotizing enterocolitis (NEC) remains one of the most common complications of prematurity (1), with white matter (WM) microstructure alterations being common among survivors with NEC. In an acute process, intestinal barrier dysfunction and injury allow bacteria and inflammatory mediators to enter the systemic circulation. The cytokines which are produced in the acute phase may disrupt the development of the vulnerable preterm brain (2). Therefore, infants with NEC have a higher risk of WM microstructure alterations.

For infants with microstructure alterations, diffusion tensor imaging (DTI) is more helpful in investigating an underlying WM microstructure abnormality in comparison to conventional structural magnetic resonance imaging (MRI) scan protocols such as the T₁-weighted imaging (T₁WI), T₂-weighted imaging (T₂WI), and T₂-fluid attenuated inversion recovery (T₂-FLAIR) (3,4). Fractional anisotropy (FA) is derived from DTI and is a measurement of the anisotropy of water diffusion in fiber bundles and allows for the detection of the degree of fiber myelination. Furthermore, DTI can aid in identifying the location of WM microstructure alterations. Neuroinflammation causes disruption of the cell membrane, which leads to water flowing into the extracellular environment, thus directly increasing mean diffusivity (MD) values in the brain. Moreover, the inflammatory response causes myelin damage, which manifests as reduced diffusion heterogeneity, causing reduced FA. In a study of DTI, Barnett *et al.* report lower FA values in the posterior limbs of the internal capsule (PLIC) and the corpus callosum of preterm infants with NEC (5). DTI has also shown sensitivity in detecting delayed cerebral maturation, which appears more commonly in preterm infants with NEC (6). Known areas of aberrant development that have been assessed include the PLIC, frontal white matter (FWM), and parietal white matter (PWM), while suspected areas include the caudate nucleus (CN), thalamus (TH), and cerebral peduncle (CP) (7-9). In addition, the C-reactive protein (CRP) and procalcitonin (PCT) are sensitive and convenient indicators of inflammation (10,11). Various biomarkers for early diagnosis of NEC have been studied, including

inflammation and neutrophil biomarkers. A relationship between higher cytokine levels, such as CRP and PCT, and worse neurodevelopmental has also been demonstrated in neonates with NEC (12-14). These studies have illustrated that the inflammatory cascade plays an important role in the WM microstructure development of NEC. CRP is a sensitive marker of inflammation in preterm infants with NEC, and PCT is a biomarker that is elevated during a bacterial infection (15). A study conducted by Cetinkaya *et al.* found that white blood cell, CRP, and PCT levels are increased in infants with NEC (16). This suggests that CRP and PCT are valuable for detecting and monitoring NEC.

NEC survivors are at higher risk of WM microstructure alterations. Therefore, there is an urgent need to find effective methods to predict WM microstructure alterations at an early stage. Thus far, DTI, serum CRP, and PCT have been investigated as it relates to their efficacy in detecting WM microstructure alterations of premature infants with NEC (17,18). However, the value of their combination has not been extensively reported. The purpose of this study was thus to determine the value of DTI combined with serum CRP and PCT in assessing the alterations of WM microstructure in preterm infants with NEC. We present this article in accordance with the STROBE reporting checklist (available at <https://qims.amegroups.com/article/view/10.21037/qims-22-195/rc>).

Methods

Participants

This retrospective, cross-sectional study was conducted in accordance with the Declaration of Helsinki (as revised in 2013) and was approved by the Ethics Committee of the Third Affiliated Hospital of Zhengzhou University (No. 2022-253-01). Written informed consent was obtained from each participating infant's legal guardian. We collected imaging datasets from 250 infants between June 2017 and October 2021. The inclusion criteria for the preterm infants in the NEC group were the following: (I) with at least stage 2a of NEC (i.e., presence of pneumatosis intestinalis on abdominal X-ray films based on the

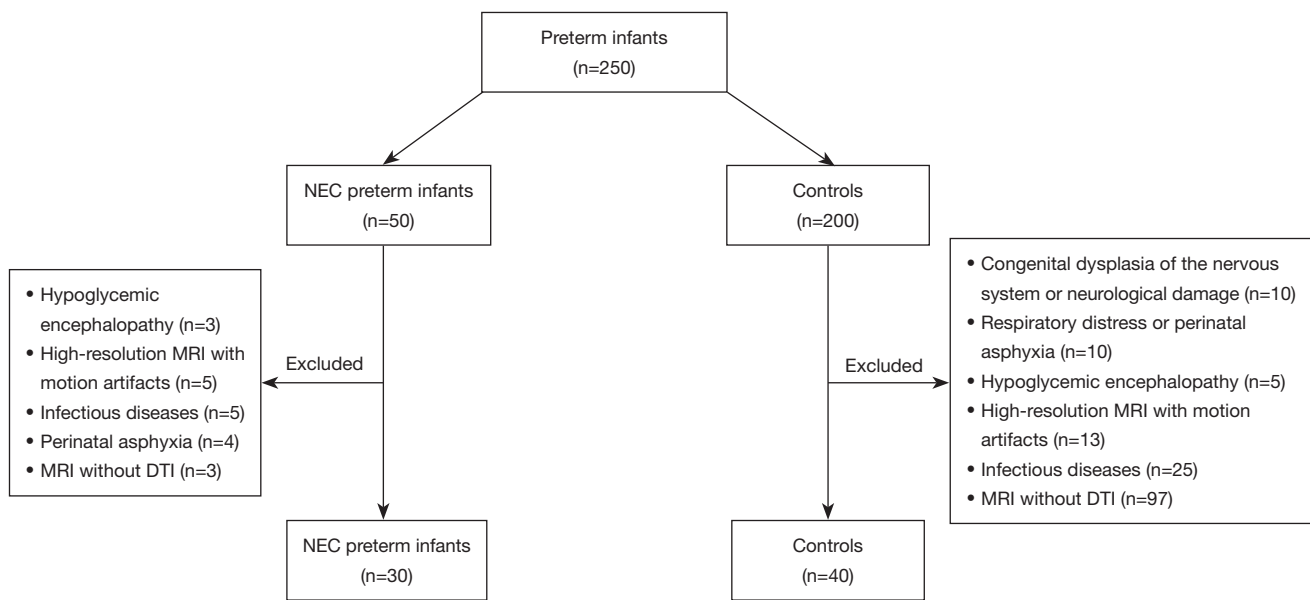

Figure 1 Flowchart of the study. NEC, necrotizing enterocolitis; MRI, magnetic resonance imaging; DTI, diffusion tensor imaging.

modified Bell's classification of NEC) (19); (II) absence of perinatal asphyxia, hypoglycemic encephalopathy, bilirubin encephalopathy, and other encephalopathy; and (III) high-resolution MRI without motion artifacts. Meanwhile, the exclusion criteria were the following: (I) chromosomal mutation or hypotension; (II) genetic or structural defects can be seen; (III) septicemia among newborn, neonatal infectious pneumonia, bronchopulmonary dysplasia, and other infectious diseases; (IV) MRI without DTI; and (V) an unstable clinical condition unsuitable for MRI. For the control group, the exclusion criteria were the following: (I) congenital dysplasia of the nervous system or neurological damage; (II) respiratory distress or perinatal asphyxia; (III) hypoglycemic encephalopathy; (IV) high-resolution MRI with motion artifacts; (V) with infectious diseases; (VI) MRI without DTI; and (VII) NEC. In total, a group of 70 preterm infants (39 boys and 31 girls) were recruited, including 30 preterm infants with NEC (mean gestational age at birth 31.41 ± 1.15 weeks; mean age at MRI 37.53 ± 3.08 weeks; birth weight $1,678.67 \pm 449.39$ g) and 40 healthy preterm infants with no NEC (mean gestational age at birth 32.27 ± 2.09 weeks; mean age at MRI 37.15 ± 3.23 weeks; birth weight $1,756.95 \pm 523.16$ g). MRI and serum examinations were collected from the recruited preterm infants (*Figure 1*).

MRI acquisition procedure

The MRI acquisition procedure began with an intravenous injection of 5 mg/kg of phenobarbital, an antiepileptic medicine that also helps patients with insomnia, thus, causing the infant to fall asleep, 30 minutes prior to the MRI scan. A neonatologist was present during each scan. A pulse oximeter was used to monitor heart rate and oxygen saturation throughout the scanning process. The infant was taken to the MRI scan bed, and cotton balls were placed in the external auditory canal to reduce the noise. Magnetic resonance (MR) images with a low signal to contrast ratio or artifacts were excluded from the study.

All MR scans were carried out on a 3.0 T MR scanner with a 16-channel head coil and the infants in a supine position. The parameters for DTI sequence were as follows: repetition time (TR) = 2,000 ms, time to echo (TE) = 2.32 ms, directions = 25, b value = 0 and 1,000 s/mm²; slice thickness = 3.0 mm (without a gap), field of view = 256 mm × 256 mm, matrix = 256 × 256, and acquisition time = 20 min.

DTI data were analyzed in preprocessing with motion artifact-correction methods. FMRIB's Diffusion Toolbox (FDT; FMRIB Analysis Group, University of Oxford, Oxford, UK) module was used for eddy current correction and parameter calculation to obtain the FA and MD. Then, 10 regions of interest (ROIs) were manually outlined, including the splenium of the corpus callosum (SCC), lentiform nucleus (LN), CN, TH, FWM, PWM, occipital

Table 1 Demographic and baseline characteristics of neonates

Characteristic	NEC group (n=30)	Control group (n=40)	P value
GA (weeks)	31.41±1.15	32.27±2.09	0.051
PMA at MRI (weeks)	37.53±3.08	37.15±3.23	0.106
Birth weight (g)	1,678.67±449.39	1,756.95±523.16	0.513
Birth weight at MRI (g)	2,520.11±120.22	2,690.71±630.08	0.193
Apgar score (1 min)	7.10±1.729	7.75±1.515	0.099
Apgar score (5 min)	7.67±1.52	8.38±1.51	0.057
Male	20 (66.7)	19 (47.5)	0.110
Cesarean delivery	14 (46.7)	21 (52.5)	0.285

Data are expressed as the mean ± SD and n (%). There were no significant differences between the 2 groups ($P>0.05$). NEC, necrotizing enterocolitis; GA, gestational age; PMA, postmenstrual age; MRI, magnetic resonance imaging; SD, standard deviation.

Table 2 Interobserver consistency of measurements

Parameter	Intraclass correlation coefficient (95% CI)
FA	0.926 (0.814–0.972)
MD	0.862 (0.620–0.932)

CI, confidence interval; FA, fractional anisotropy; MD, mean diffusivity.

white matter (OWM), cerebellum (CERE), PLIC, and CP. The area of each ROI was 10 ± 2 mm², and the ROI outlines were independently assessed by 2 radiologists (one with 8 years of experience in radiology and another with 7 years of experience in radiology). The results were reviewed by a third radiologist with over 15 years of experience in neuroradiology.

Serum CRP and PCT detection

To detect serum CRP and PCT levels, 5 mL of peripheral venous blood was collected from each infant and was analyzed with enzyme-linked immunosorbent assay method. All tests were safely conducted according to the operating procedures of the test kit to ensure test results were precise.

Statistical analysis

Statistical analysis was performed on SPSS 26.0 software (IBM Corp., Armonk, NY, USA). Results are reported as the mean ± standard deviation (SD). After the normality of the datasets was assessed, either an independent samples *t*-test or Mann-Whitney test was used for comparison between the 2 groups.

Intraclass correlation coefficients (ICCs) were calculated to assess the interobserver reliability of DTI measurements. The relationships between DTI-derived parameters, CRP levels, and the PCT serum index were analyzed using Spearman correlation analysis. A logistic regression model was then built to test the ability of the combined indicators (FA + MD + CRP + PCT) in diagnosing preterm infants with NEC. The established Logistic regression model is shown as: $\text{Logit}(p) = 23.605 + 35.469 \times \text{FA} + 5.694 \times \text{MD} + 12.581 \times \text{CRP} - 1.508 \times \text{PCT}$.

Receiver operating characteristic (ROC) curve was used to evaluate the diagnostic value of each indicator for alterations of WM structure. Statistical significance was set a $P<0.05$.

Results

Study participants

This study included 70 preterm infants, and details of the demographic and baseline neonate characteristics are shown in *Table 1*. There was no statistically significant difference in baseline neonate characteristics between the 2 groups. The DTI parameter value of ROIs measured by the 2 radiologists showed good consistency. For FA, the ICC was 0.926 [95% confidence interval (CI): 0.814–0.972], while for MD it was 0.862 (95% CI: 0.620–0.932) (*Table 2*).

Measurement of DTI parameters in cerebral WM

An image sample of a patient with NEC is shown in *Figure 2*. ROIs among the selected patients for SCC, LN, CN, TH, FWM, PWM, OWM, CERE, PLIC, and CP in the FA and MD maps were measured, and the ROI measurements

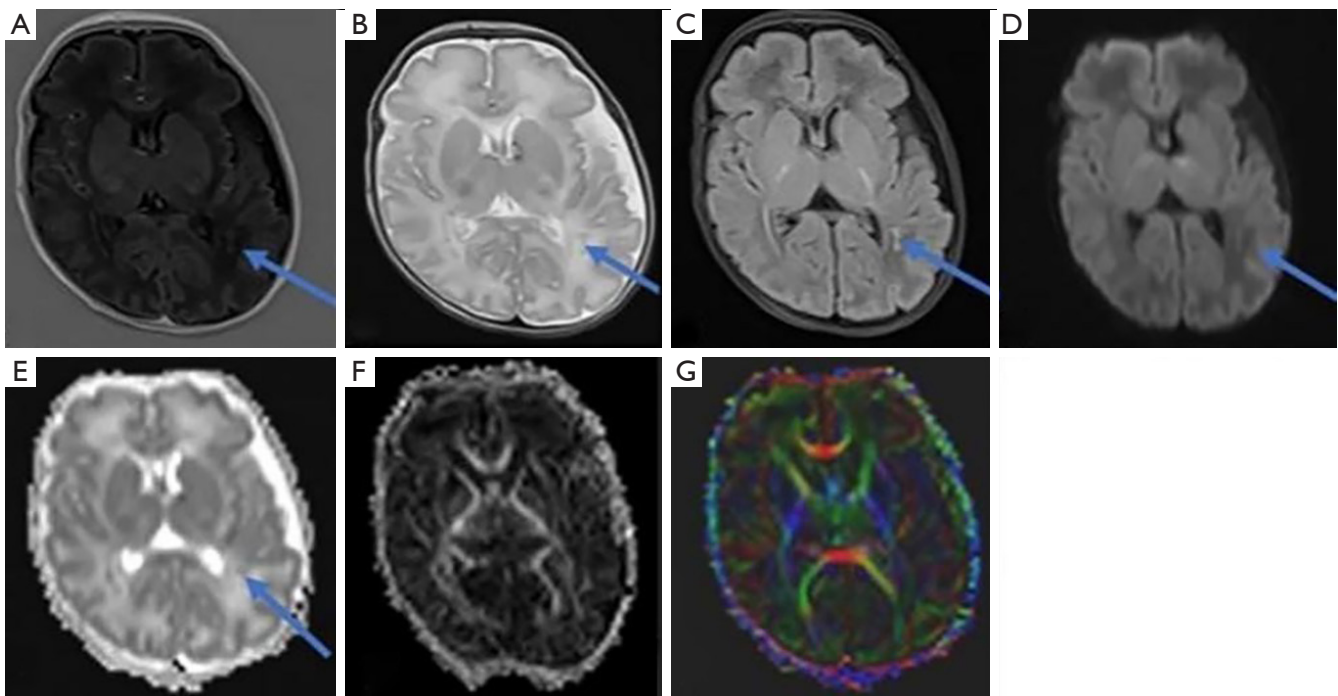

Figure 2 Male, premature infant with necrotizing enterocolitis and a corrected gestational age of 34 weeks. There is punctate lesion near the posterior corner of the left lateral ventricle (blue arrows). (A) T₁WI shows a slightly high signal. (B) T₂WI shows a slightly low signal. (C) T₂-FLAIR shows a slightly high signal. (D) DWI shows a slightly high signal shadow. (E) The MD map is a low signal, (F,G) FA image and color FA image. T₁WI, T₁-weighted image; T₂WI, T₂-weighted image; T₂-FLAIR, T₂ fluid-attenuated inversion recovery; DWI, diffusion-weighted imaging; MD, mean diffusivity; FA, fractional anisotropy.

were compared between the group of preterm infants with NEC and the control group, as shown in *Table 3*. In comparison with the control group, the NEC group had significantly lower FA values for the SCC ($P < 0.001$), PLIC ($P < 0.001$), LN ($P < 0.001$), FWM ($P = 0.005$), and CP ($P = 0.047$). Meanwhile, the MD values for the LN ($P = 0.028$), FWM ($P = 0.040$), and PLIC ($P < 0.001$) were significantly higher in the NEC group than in the control group.

Diagnostic performance of DTI parameters in different ROIs

The ROC analysis of DTI parameters in differentiating between the preterm infants with NEC and those without NEC are shown in *Figure 3*, and the area under the curve (AUC) was calculated (*Table 4*). FA for the PLIC showed the best performance, while FA and MD for the PLIC and FA for the SCC showed higher AUC values. The ability to diagnose NEC in preterm infants using DTI measurements

(FA, MD) was assessed using AUC, with AUC values of 0.920, 0.938, and 0.807 for FA for the SCC, FA for the PLIC, and MD for the PLIC, respectively.

Comparison of CRP and PCT levels between the 2 groups

The CRP ($P = 0.038$) and PCT ($P = 0.046$) levels for the premature infants in the NEC group were all significantly higher than those in the control group (*Figure 4*).

Comparison of the AUC between single indicator and combined indicators

Between-group comparisons of FA and MD in the PLIC were significantly different, and the PLIC was selected as a representative region for preterm infants with NEC (*Figure 3*). The AUC of the model with combined indicators (FA + MD + CRP + PCT) for the diagnosis of preterm infants with NEC was 0.968, representing a considerable improvement in predicted efficacy over single indicators,

Table 3 Comparison of FA and MD values between the 2 groups

ROI	Parameter	NEC group (n=30)	Control group (n=40)	t or Z value	P value	Q value
SCC	FA	0.44±0.07	0.62±0.07	-8.214	<0.001*	0.02**
	MD	1.102±0.076	1.074±0.080	-1.482	0.143	0.26
LN	FA	0.09±0.02	0.14±0.04	-4.932	<0.001*	0.01**
	MD	1.059±0.112	0.999±0.108	2.246	0.028*	0.093**
CN	FA	0.05±0.02	0.06±0.02	-1.908	0.063	0.14
	MD	1.148±0.133	1.114±0.155	-0.984	0.329	0.47
TH	FA	0.16±0.02	0.17±0.04	-0.792	0.443	0.554
	MD	1.062±0.084	1.045±0.084	-0.826	0.412	0.549
FWM	FA	0.06±0.02	0.08±0.03	-2.965	0.005*	0.02**
	MD	1.194±0.115	1.138±0.108	-2.090	0.040*	0.114
PWM	FA	0.10±0.03	0.11±0.04	-0.691	0.493	0.548
	MD	1.187±0.236	1.053±0.538	-1.278	0.209	0.322
OWM	FA	0.11±0.03	0.11±0.03	-0.176	0.861	0.861
	MD	1.299±0.251	1.218±0.216	1.453	0.151	0.252
CERE	FA	0.09±0.02	0.11±0.03	-1.539	0.131	0.262
	MD	0.944±0.273	0.912±0.962	-0.692	0.492	0.579
PLIC	FA	0.37 (0.31–0.48)	0.56 (0.52–0.61)	-5.071	<0.001*	0.01**
	MD	1.182±0.116	1.017±0.179	4.394	<0.001*	0.005**
CP	FA	0.13 (0.10–0.17)	0.16 (0.14–0.18)	-1.987	0.047*	0.1175
	MD	1.083±0.121	1.072±0.277	0.229	0.820	0.863

Data are expressed as the mean ± SD or median (range). The NEC group had significantly lower FA values for the SCC ($P<0.001$), PLIC ($P<0.001$), LN ($P<0.001$), FWM ($P=0.005$), and CP ($P=0.047$). *, P value <0.05 ; **, Q value <0.1 . FA, fractional anisotropy; MD, mean diffusivity; ROI, region of interest; NEC, necrotizing enterocolitis; SCC, splenium of the corpus callosum; LN, lentiform nucleus; CN, caudate nucleus; TH, thalamus; FWM, frontal white matter; PWM, parietal white matter; OWM, occipital white matter; CERE, cerebellum; PLIC, posterior limbs of the internal capsule; CP, cerebral peduncle; SD, standard deviation.

including FA (AUC: 0.938; 95% CI: 0.840–0.950), MD (AUC: 0.807; 95% CI: 0.722–0.838), CRP (AUC: 0.867; 95% CI: 0.822–0.889), and PCT (AUC: 0.706; 95% CI: 0.701–0.758).

Correlation between DTI quantifications and serum indicators in the NEC group

In the ROC analysis, the regions (PLIC, LN, SCC, CP, FWM) and parameters (FA, MD) demonstrated the diagnostic value for NEC differentiation. The Spearman correlation analysis was based on these regions, and the correlation between the parameters and serum indicators was also examined. The parameters that negatively

correlated with serum CRP and PCT included the FA value of the PLIC (CRP: $r=-0.846$; PCT: $r=-0.843$; $P<0.05$) and the FA value of the LN (CRP: $r=-0.549$; PCT: $r=-0.634$; $P<0.05$). Meanwhile, the parameters that positively correlated with serum CRP and PCT included the MD value of PLIC (CRP: $r=0.743$; PCT: $r=0.743$; $P<0.05$) and the MD value of the LN (CRP: $r=0.605$; PCT: $r=0.711$; $P<0.05$). Additionally, the FA value of the SCC was negatively correlated with serum CRP and serum PCT (CRP: $r=-0.464$; PCT: $r=-0.483$; $P<0.05$). The FA and MD for the PLIC, LN, and SCC regions all showed moderate correlations with serum indicators. Other brain regions were not correlated with serum markers or DTI parameters (Figure 5).

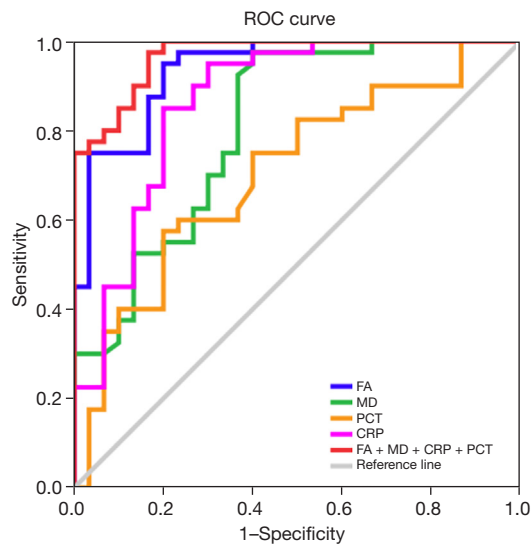

Figure 3 Diagnostic manifestations of different parameters. ROC curve analyses of FA + MD + CRP + PCT combined and each of FA, MD, CRP, and PCT alone in the diagnosis of premature infants with NEC yielded AUCs of 0.968, 0.938, 0.807, 0.867, and 0.706, respectively. The differences were statistically significant. ROC, receiver operating characteristic; FA, fractional anisotropy; MD, mean diffusivity; PCT, procalcitonin; CRP, C-reactive protein; NEC, necrotizing enterocolitis; AUCs, areas under the curve.

Table 4 Diagnostic performance of DTI parameters in different ROIs

ROI	Parameter	AUC	95% CI
SCC	FA	0.920	0.823–0.934
LN	FA	0.571	0.530–0.612
	MD	0.742	0.702–0.784
FWM	FA	0.581	0.551–0.611
	MD	0.762	0.744–0.791
PLIC	FA	0.938	0.840–0.950
	MD	0.807	0.722–0.838
CP	FA	0.601	0.591–0.611

The AUCs of FA in the SCC, LN, FWM, PLIC, and CP were 0.920, 0.571, 0.581, 0.938, and 0.601. The AUCs of MD in the LN, FWM, and PLIC were 0.742, 0.762, and 0.807. DTI, diffusion tensor imaging; ROIs, regions of interest; AUC, area under the curve; CI, confidence interval; SCC, splenium of the corpus callosum; FA, fractional anisotropy; LN, lentiform nucleus; MD, mean diffusivity; FWM, frontal white matter; PLIC, posterior limbs of the internal capsule; CP, cerebral peduncle.

Discussion

There is a higher risk of WM microstructure alterations in premature infants with a history of NEC. Our study found that the FA values of SCC, PLIC, LN, PWM, and CP of preterm infants with NEC were significantly lower than those of the control group. Meanwhile, the MD values of PLIC, LN, and PWM in preterm infants with NEC were higher than those of the control group. It was also discovered that the levels of CRP and PCT inflammation indicators in preterm infants with NEC were significantly increased. In the NEC group, the FA and MD values of PLIC were correlated with CRP and PCT level. The combination of FA and MD combined with serum CRP and PCT levels was more effective than was a single indicator in evaluating the WM microstructure alterations in preterm infants with NEC.

NEC is a relatively common disease among premature infants and is characterized by inflammation, degeneration, and necrosis of the deep intestinal mucosa (20,21). Intestinal injury and intestinal mucosal dysfunction allow the inflammatory mediators to enter into the systemic circulation, resulting in a systemic inflammatory response. Consequently, inflammatory cells or cytokines enter the brain through the blood, which leads to an inflammatory response in the brain and the disruption of WM microstructures (22–25). Near-term infants have progressive fibrosis of the WM fibers, which inhibits water diffusion. However, the inflammatory state of the brain leads to abnormal myelination, which reduces diffusion restriction (26). The FWM develops in the late period and is easily damaged by an inflammatory reaction (27). In addition, research suggests that the inflammatory response in the brain causes the cell membrane to rupture, leading water to flow into the extracellular environment (28), thus directly increasing the MD values in the brain (29–31). Moreover, the inflammatory response causes myelin damage, which manifests as reduced diffusion heterogeneity or even reduced FA (32). Our study revealed that the changes of FA and MD were consistent with the WM microstructure alterations in preterm infants with NEC.

In addition, CRP and PCT levels were examined in all participants. Both of these inflammation indicators were significantly increased in the preterm infants with NEC. Moreover, blood testing revealed elevated white blood cell, CRP, and PCT levels. These findings are in line with those from animal experiments. For instance, in a mouse model of NEC, levels of tumor necrosis factor (TNF)- α and platelet

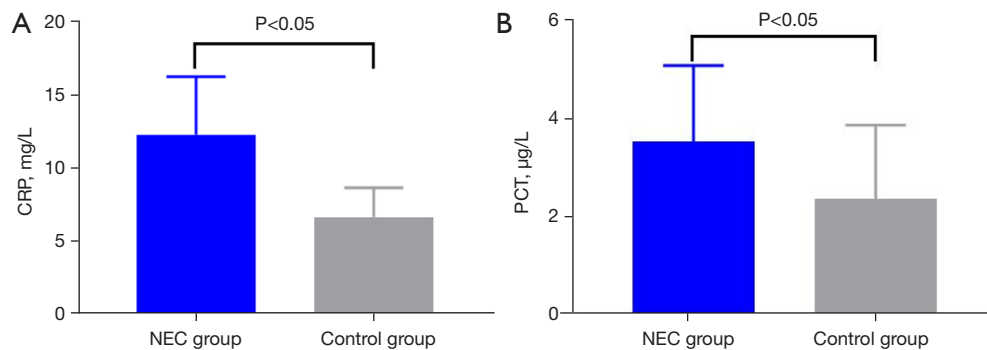

Figure 4 The comparison of the CRP and PCT levels between the between the 2 groups. (A) The CRP levels of the preterm infants with the necrotizing enterocolitis were significantly higher than those in the controls ($P=0.038$). (B) The PCT levels of the preterm infants with the necrotizing enterocolitis were significantly higher than those in the controls ($P=0.046$). NEC, necrotizing enterocolitis; CRP, C-reactive protein; PCT, procalcitonin.

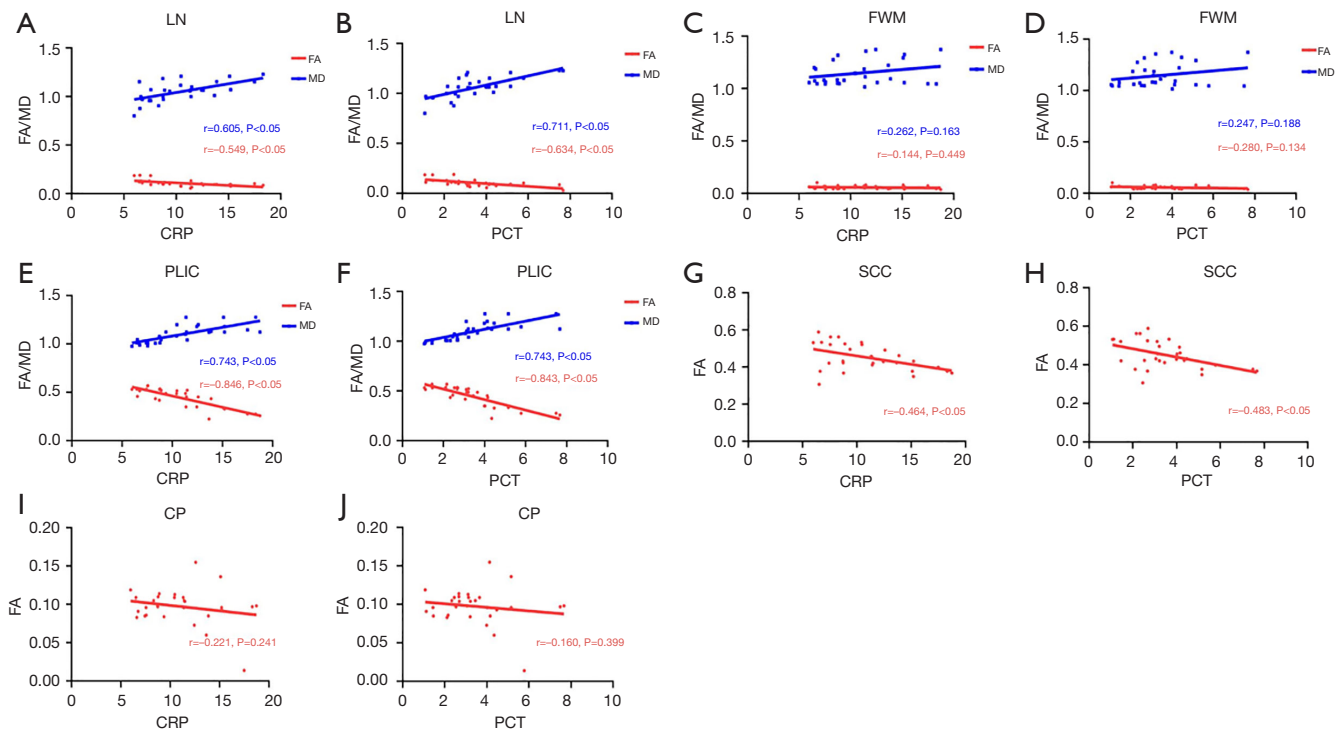

Figure 5 Correlation between DTI parameters and serum indicators. (A) The FA value of the LN was negatively correlated with the serum CRP level ($r=-0.549$; $P<0.05$); the MD value of the LN was positively correlated with the serum CRP level ($r=0.605$; $P<0.05$). (B) The FA value of the LN was negatively correlated with serum the PCT level ($r=-0.634$; $P<0.05$); the MD value of the LN was positively correlated with serum the PCT level ($r=0.711$; $P<0.05$). (C,D) There was no correlation in CRP with FA/MD and PCT with FA/MD ($P>0.05$). (E) The FA value of the PLIC was negatively correlated with serum CRP ($r=-0.846$; $P<0.05$); the MD value of the PLIC was positively correlated with the serum CRP level ($r=0.743$; $P<0.05$). (F) The FA value of the PLIC was negatively correlated with the serum PCT level ($r=-0.843$; $P<0.05$); the MD value of the PLIC was positively correlated with the serum PCT level ($r=0.743$; $P<0.05$). (G) The FA value of SCC was negatively correlated with the serum CRP level ($r=-0.464$; $P<0.05$). (H) The FA value of SCC was negatively correlated with the serum PCT level ($r=-0.483$; $P<0.05$). (I,J) There was no correlation in CRP with FA and PCT with FA ($P>0.05$). LN, lentiform nucleus; CRP, C-reactive protein; FA, fractional anisotropy; MD, mean diffusivity; PCT, procalcitonin; FWM, frontal white matter; PLIC, posterior limbs of the internal capsule; SCC, splenium of the corpus callosum; CP, cerebral peduncle; DTI, diffusion tensor imaging.

excitons were found to be elevated, with their interaction promoting intestinal mucosal damage (33) and subsequently leading to an increase in the level of inflammatory mediators [interleukin (IL)-6, IL-8, and IL-11]. In another study, the degree of ileum damage in mice with NEC was found to be correlated with the level of inflammatory cells in the brain (34). Piglet studies revealed that NEC could precipitate systemic inflammation, leading to blood-brain barrier disruption and region-specific neuronal degeneration (35). We believe that the systemic inflammatory response of NEC may lead to damage in specific neurons and may therefore change the dispersion characteristics of water molecules in brain.

In neonatal infections, such as early-onset sepsis and NEC, there is an association between elevated levels of inflammatory cytokines and WM microstructure alterations (36). As FA and MD values of PLIC were found to have diagnostic significance, FA and MD values of PLIC and serum inflammatory levels were selected for a correlation study (6). Our results showed that the FA value of PLIC was negatively correlated with serum CRP and PCT levels, while the MD value of the PLIC was positively correlated with CRP and PCT levels. Brunse *et al.* reported that systemic inflammation leads to the destruction of the blood-brain barrier, thus causing WM microstructure alterations (37). As the serum CRP and PCT levels increase, the FA value decreases and the MD value increases. The increase in serum CRP levels in preterm infants with NEC causes neurodevelopmental abnormalities (38). In a recent study, it was reported that the increase of intestinal proinflammatory cytokine was correlated with WM microstructure alterations in the mice with NEC (39). Therefore, we can conclude that the values of FA, MD, CRP, and PCT may have a certain predictive value for WM microstructure alterations.

DTI imaging has been previously used to detect the alterations of WM microstructures (40), while the inflammatory indicators have been used to reflect the level of systemic inflammation (41). The present study analyzed the value of combining these indicators in the evaluation of WM microstructure alterations. It was found that the diagnostic specificity of FA and MD combined with CRP and PCT was higher than that of any single indicator used alone. We found the alterations of WM microstructures in preterm infants with NEC were affected by the systemic inflammatory response. The model of FA and MD combined with CRP and PCT may serve as an early biomarker for WM microstructure alterations in preterm

infants with NEC and may thus help clinicians improve the early detection and intervention of WM microstructure alterations in preterm infants with NEC.

Some limitations of this study should be noted. First, the results were derived from a small sample size from a single hospital. To mitigate the effect of this, we completed calibration curves with bootstrapping (1,000 resamplings; Figure S1), and the curves indicated the stability of the established regression model with DTI parameters and the blood inflammatory indicators. However, it is still necessary to collect additional data to confirm the generalizability of our results. Another limitation would be the use of a single system, and it is necessary to collect data from different systems and time points in the future and to increase the data volume and variety. Following this, we can combine these approaches, which could minimize batch variation and increase the robustness and generalization of the results (39). We also need to consider the feasibility of collecting data from multiple sites and potentially use variable data collection systems in future research. Finally, the manual extraction of brain areas is time-consuming, so we will consider machine learning segmentation to delineate the ROIs in subsequent studies.

Conclusions

NEC infection after birth in premature infants may cause inflammation-mediated WM microstructure alterations. DTI can noninvasively and quantitatively assess the abnormal change of the WM in preterm infants with NEC. Serum CRP and PCT levels can reflect the systemic inflammation of preterm infants with NEC. The combination of DTI, PCT, and CRP markers improves the ability to detect the WM microstructure alterations in preterm infants with NEC.

Acknowledgments

Funding: This research was funded by The National Natural Science Foundation of China (No. 81870983) and Scientific and Technological Key Project of Henan Province (No. 212102310742).

Footnote

Reporting Checklist: The authors have completed the STROBE reporting checklist. Available at <https://qims.amegroups.com/article/view/10.21037/qims-22-195/rc>

Conflicts of Interest: All authors have completed the ICMJE uniform disclosure form (available at <https://qims.amegroups.com/article/view/10.21037/qims-22-195/coif>). KW and JG are employed by GE HealthCare. The other authors have no conflicts of interest to declare.

Ethical Statement: The authors are accountable for all aspects of the work in ensuring that questions related to the accuracy or integrity of any part of the work are appropriately investigated and resolved. This study was conducted in accordance with the Declaration of Helsinki (as revised in 2013) and was approved by the Ethics Committee of the Third Affiliated Hospital of Zhengzhou University (No. 2022-253-01). Written informed consent was obtained from each participating infant's legal guardian.

Open Access Statement: This is an Open Access article distributed in accordance with the Creative Commons Attribution-NonCommercial-NoDerivs 4.0 International License (CC BY-NC-ND 4.0), which permits the non-commercial replication and distribution of the article with the strict proviso that no changes or edits are made and the original work is properly cited (including links to both the formal publication through the relevant DOI and the license). See: <https://creativecommons.org/licenses/by-nc-nd/4.0/>.

References

1. Caplan MS, Fanaroff A. Necrotizing: A historical perspective. *Semin Perinatol* 2017;41:2-6.
2. Niemarkt HJ, De Meij TG, van Ganzewinkel CJ, de Boer NKH, Andriessen P, Hütten MC, Kramer BW. Necrotizing Enterocolitis, Gut Microbiota, and Brain Development: Role of the Brain-Gut Axis. *Neonatology* 2019;115:423-31.
3. Maheshwari A, Schelonka RL, Dimmitt RA, Carlo WA, Munoz-Hernandez B, Das A, McDonald SA, Thorsen P, Skogstrand K, Hougaard DM, Higgins RD; Eunice Kennedy Shriver National Institute of Child Health and Human Development Neonatal Research Network. Cytokines associated with necrotizing enterocolitis in extremely-low-birth-weight infants. *Pediatr Res* 2014;76:100-8.
4. Leviton A, Dammann O, Engelke S, Allred E, Kuban KC, O'Shea TM, Paneth N; ELGAN study investigators. The clustering of disorders in infants born before the 28th week of gestation. *Acta Paediatr* 2010;99:1795-800.
5. Barnett ML, Tusor N, Ball G, Chew A, Falconer S, Aljabar P, Kimpton JA, Kennea N, Rutherford M, David Edwards A, Counsell SJ. Exploring the multiple-hit hypothesis of preterm white matter damage using diffusion MRI. *Neuroimage Clin* 2018;17:596-606.
6. Cha JH, Lim JS, Jang YH, Hwang JK, Na JY, Lee JM, Lee HJ, Ahn JH. Altered microstructure of the splenium of corpus callosum is associated with neurodevelopmental impairment in preterm infants with necrotizing enterocolitis. *Ital J Pediatr* 2022;48:6.
7. Elfaragy MS, El Faragy MS, Atef MM, El-Deeb OS, Elsharaby RM, Elhady HAE. Early Biomarkers in Neonatal Necrotizing Enterocolitis: A Pilot Study. *J Popul Ther Clin Pharmacol* 2019;26:e1-8.
8. Pogribna U, Yu X, Burson K, Zhou Y, Lasky RE, Narayana PA, Parikh NA. Perinatal clinical antecedents of white matter microstructural abnormalities on diffusion tensor imaging in extremely preterm infants. *PLoS One* 2013;8:e72974.
9. Brossard-Racine M, Poretti A, Murnick J, Bouyssi-Kobar M, McCarter R, du Plessis AJ, Limperopoulos C. Cerebellar Microstructural Organization is Altered by Complications of Premature Birth: A Case-Control Study. *J Pediatr* 2017;182:28-33.e1.
10. Adams-Chapman I, Bann CM, Das A, Goldberg RN, Stoll BJ, Walsh MC, et al. Neurodevelopmental outcome of extremely low birth weight infants with Candida infection. *J Pediatr* 2013;163:961-7.e3.
11. Soraisham AS, Amin HJ, Al-Hindi MY, Singhal N, Sauve RS. Does necrotising enterocolitis impact the neurodevelopmental and growth outcomes in preterm infants with birthweight ≤ 1250 g? *J Paediatr Child Health* 2006;42:499-504.
12. Berken JA, Chang J. Neurologic Consequences of Neonatal Necrotizing Enterocolitis. *Dev Neurosci* 2022;44:295-308.
13. Pappas A, Adams-Chapman I, Shankaran S, McDonald SA, Stoll BJ, Laptook AR, Carlo WA, Van Meurs KP, Hintz SR, Carlson MD, Brumbaugh JE, Walsh MC, Wyckoff MH, Das A, Higgins RD; Eunice Kennedy Shriver National Institute of Child Health and Human Development Neonatal Research Network. Neurodevelopmental and Behavioral Outcomes in Extremely Premature Neonates With Ventriculomegaly in the Absence of Periventricular-Intraventricular Hemorrhage. *JAMA Pediatr* 2018;172:32-42.
14. Martin CR, Dammann O, Allred EN, Patel S, O'Shea TM, Kuban KC, Leviton A. Neurodevelopment of extremely preterm infants who had necrotizing enterocolitis with or

- without late bacteremia. *J Pediatr* 2010;157:751-6.e1.
15. Mohd Amin AT, Zaki RA, Friedmacher F, Sharif SP. C-reactive protein/albumin ratio is a prognostic indicator for predicting surgical intervention and mortality in neonates with necrotizing enterocolitis. *Pediatr Surg Int* 2021;37:881-6.
 16. Cetinkaya M, Ozkan H, Köksal N, Akaci O, Ozgür T. Comparison of the efficacy of serum amyloid A, C-reactive protein, and procalcitonin in the diagnosis and follow-up of necrotizing enterocolitis in premature infants. *J Pediatr Surg* 2011;46:1482-9.
 17. Thuijls G, Derikx JP, van Wijck K, Zimmermann LJ, Degraeuwe PL, Mulder TL, Van der Zee DC, Brouwers HA, Verhoeven BH, van Heurn LW, Kramer BW, Buurman WA, Heineman E. Non-invasive markers for early diagnosis and determination of the severity of necrotizing enterocolitis. *Ann Surg* 2010;251:1174-80.
 18. Shi J, Chang L, Wang J, Zhang S, Yao Y, Zhang S, Jiang R, Guo L, Guan H, Zhu W. Initial Application of Diffusional Kurtosis Imaging in Evaluating Brain Development of Healthy Preterm Infants. *PLoS One* 2016;11:e0154146.
 19. Bell MJ, Ternberg JL, Feigin RD, Keating JP, Marshall R, Barton L, Brotherton T. Neonatal necrotizing enterocolitis. Therapeutic decisions based upon clinical staging. *Ann Surg* 1978;187:1-7.
 20. Feng K, Rowell AC, Andres A, Bellando BJ, Lou X, Glasier CM, Ramakrishnaiah RH, Badger TM, Ou X. Diffusion Tensor MRI of White Matter of Healthy Full-term Newborns: Relationship to Neurodevelopmental Outcomes. *Radiology* 2019;292:179-87.
 21. Stewart CJ, Embleton ND, Marrs ECL, Smith DP, Fofanova T, Nelson A, Skeath T, Perry JD, Petrosino JF, Berrington JE, Cummings SP. Longitudinal development of the gut microbiome and metabolome in preterm neonates with late onset sepsis and healthy controls. *Microbiome* 2017;5:75.
 22. Silveira RC, Procianoy RS. High plasma cytokine levels, white matter injury and neurodevelopment of high risk preterm infants: assessment at two years. *Early Hum Dev* 2011;87:433-7.
 23. Dibble M, O'Dea MI, Hurley T, Byrne A, Colleran G, Molloy EJ, Bokde ALW. Diffusion tensor imaging in neonatal encephalopathy: a systematic review. *Arch Dis Child Fetal Neonatal Ed* 2020;105:480-8.
 24. Mustafi D, Shiou SR, Fan X, Markiewicz E, Karczmar GS, Claud EC. MRI of neonatal necrotizing enterocolitis in a rodent model. *NMR Biomed* 2014;27:272-9.
 25. Kennedy E, Poppe T, Tottman A, Harding J. Neurodevelopmental impairment is associated with altered white matter development in a cohort of school-aged children born very preterm. *Neuroimage Clin* 2021;31:102730.
 26. Fan X, Huang L, Li S, Yang S, Song Y, Chen Q, Xiong Y, Peng Q, Ma W, Hu D, Li P. Clinical evaluation of acute necrotizing encephalopathy in children. *Front Pediatr* 2022;10:947693.
 27. Wu D, Chang L, Ernst TM, Caffo BS, Oishi K. Developmental score of the infant brain: characterizing diffusion MRI in term- and preterm-born infants. *Brain Struct Funct* 2020;225:2431-45.
 28. Duchon J, Barbian ME, Denning PW. Necrotizing Enterocolitis. *Clin Perinatol* 2021;48:229-50.
 29. Fung SH, Roccatagliata L, Gonzalez RG, Schaefer PW. MR diffusion imaging in ischemic stroke. *Neuroimaging Clin N Am* 2011;21:345-77, xi.
 30. Winston GP. The physical and biological basis of quantitative parameters derived from diffusion MRI. *Quant Imaging Med Surg* 2012;2:254-65.
 31. Ontaneda D, Sakaie K, Lin J, Wang X, Lowe MJ, Phillips MD, Fox RJ. Identifying the start of multiple sclerosis injury: a serial DTI study. *J Neuroimaging* 2014;24:569-76.
 32. Hasegawa T, Yamada K, Tozawa T, Chiyonobu T, Tokuda S, Nishimura A, Hosoi H, Morimoto M. Cerebellar peduncle injury predicts motor impairments in preterm infants: A quantitative tractography study at term-equivalent age. *Brain Dev* 2018;40:743-52.
 33. Zhou Q, Niño DF, Yamaguchi Y, Wang S, Fulton WB, Jia H, Lu P, Prindle T Jr, Pamies D, Morris M, Chen LL, Sodhi CP, Hackam DJ. Necrotizing enterocolitis induces T lymphocyte-mediated injury in the developing mammalian brain. *Sci Transl Med* 2021;13:eaay6621.
 34. Niño DF, Zhou Q, Yamaguchi Y, Martin LY, Wang S, Fulton WB, et al. Cognitive impairments induced by necrotizing enterocolitis can be prevented by inhibiting microglial activation in mouse brain. *Sci Transl Med* 2018;10:eaan0237.
 35. Zhu F, Wang L, Gong Z, Wang Y, Gao Y, Cai W, Wu J. Blockage of NLRP3 inflammasome activation ameliorates acute inflammatory injury and long-term cognitive impairment induced by necrotizing enterocolitis in mice. *J Neuroinflammation* 2021;18:66.
 36. Neu J, Pammi M. Necrotizing enterocolitis: The intestinal microbiome, metabolome and inflammatory mediators. *Semin Fetal Neonatal Med* 2018;23:400-5.
 37. Brunse A, Abbaspour A, Sangild PT. Brain Barrier Disruption and Region-Specific Neuronal Degeneration

- during Necrotizing Enterocolitis in Preterm Pigs. *Dev Neurosci* 2018;40:198-208.
38. Matei A, Montalva L, Goodbaum A, Lauriti G, Zani A. Neurodevelopmental impairment in necrotising enterocolitis survivors: systematic review and meta-analysis. *Arch Dis Child Fetal Neonatal Ed* 2020;105:432-9.
39. Seo YM, Lin YK, Im SA, Sung IK, Youn YA; Department of Pediatrics, Seoul St. Interleukin 8 may predict surgical necrotizing enterocolitis in infants born less than 1500 g. *Cytokine* 2021;137:155343.
40. Law JB, Comstock BA, Richards TL, Traudt CM, Wood TR, Mayock DE, Heagerty PJ, Juul SE. Diffusion Tensor Imaging Changes Do Not Affect Long-Term Neurodevelopment following Early Erythropoietin among Extremely Preterm Infants in the Preterm Erythropoietin Neuroprotection Trial. *Brain Sci* 2021;11:1360.
41. Peyton C, Yang E, Msall ME, Adde L, Støen R, Fjørtoft T, Bos AF, Einspieler C, Zhou Y, Schreiber MD, Marks JD, Drobyshevsky A. White Matter Injury and General Movements in High-Risk Preterm Infants. *AJNR Am J Neuroradiol* 2017;38:162-9.

Cite this article as: Zhang C, Zhao X, Zhu Z, Wang K, Moon BF, Zhang B, Sadat SN, Guo J, Bao J, Zhang D, Zhang X. Evaluation of white matter microstructural alterations in premature infants with necrotizing enterocolitis. *Quant Imaging Med Surg* 2023;13(10):6412-6423. doi: 10.21037/qims-22-195