

SCIENTIFIC REPORTS



OPEN

Vaginal Dysbiosis from an Evolutionary Perspective

Natalia Schlabritz-Loutsevitch¹, Scott E Gyga², Edward Dick Jr.³, William L. Smith², Cathy Snider³, Gene Hubbard⁴ & Gary Ventolini¹

Received: 04 January 2016

Accepted: 09 May 2016

Published: 26 May 2016

Evolutionary approaches are powerful tools for understanding human disorders. The composition of vaginal microbiome is important for reproductive success and has not yet been characterized in the contexts of social structure and vaginal pathology in non-human primates (NHPs). We investigated vaginal size, vulvovaginal pathology and the presence of the main human subtypes of *Lactobacillus* spp./BV-related species in the vaginal microflora of baboons (*Papio* spp.). We performed morphometric measurements of external and internal genitalia (group I, n = 47), analyzed pathology records of animals from 1999–2015 (group II, n = 64 from a total of 12,776), and evaluated vaginal swabs using polymerase chain reaction (PCR) (group III, n = 14). A total of 68 lesions were identified in 64 baboons. *Lactobacillus iners*, *Gardnerella vaginalis*, *Atopobium vaginae*, *Megasphaera I*, and *Megasphaera II* were not detected. *L. jensenii*, *L. crispatus*, and *L. gasseri* were detected in 2/14 (14.2%), 1/14 (7.1%), and 1/14 (7.1%) samples, respectively. BVAB2 was detected in 5/14 (35.7%) samples. The differences in the vaginal milieu between NHP and humans might be the factor associated with human-specific pattern of placental development and should be taken in consideration in NHP models of human pharmacology and microbiology.

Microbial involvement is essential for the reproductive success of the host¹. The composition of the human vaginal microbiome is critical for maintaining the first line of defense against pathogens². The landscape of the vaginal microbiome depends on socio-economic conditions, country of origin, promiscuity, hormonal status, and other factors³. An abnormal microbiome composition is associated with such pathological conditions as bacterial vaginosis, vulvar pain⁴, susceptibility to sexually transmitted diseases (STD) and non-sexually transmitted diseases, infertility and adverse pregnancy outcomes⁵.

Evolutionary approaches are powerful tools for understanding human disorders. Baboons (*Papio* spp., an Old World non-human primate (NHP)) are extensively evaluated and used in reproductive research^{6,7}. A key difference between the vaginal microbiomes of human and NHPs is the universal dominance of lactobacilli in humans, in contrast to the relative paucity of these species in NHPs^{8,9}. However, the subtypes of the vaginal microbiome have not yet been characterized in the contexts of social family structure and vaginal pathology in *Papio* spp. This information is essential to understanding the pathophysiology of human disorders and to develop effective treatment strategies. Although one of the important factors influencing microbial diversity is vaginal size^{8,10}, there have been no reports on this parameter in baboons. In the present study, we aimed to investigate vaginal size, vulvovaginal pathology and the presence of the main human subtypes of *Lactobacillus* spp.—*L. crispatus*, *L. gasseri*, *L. jensenii* and *L. iners*¹¹—in the vaginal microflora of baboons.

Results

Morphometry of baboon external genitalia. The mean diameter of the introitus was 1.33 ± 0.6 cm, the mean distance from the cervix to the introitus was 6.88 ± 1.7 cm, and the mean distance from the introitus to the fornix was 7.45 ± 1.7 cm. The mean ano-genital distance was 2.38 ± 1.2 cm (all data are presented as the mean \pm SEM).

Pathology of the vagina and vulva. A total of 68 lesions were observed in 64 baboons (from total n = 12,776, where “n” is the total number of morphological diagnoses in baboons at Texas Biomedical Research

¹Texas Tech University Health Sciences Center at the Permian Basin, Odessa, Texas, USA. ²Femeris Women’s Health Research Center, Genesis Biotechnology Group - Hamilton, New Jersey, USA. ³Southwest National Primate Research Center, San Antonio, Texas, USA. ⁴University of Texas Health Sciences Center, San Antonio, Texas, USA. Correspondence and requests for materials should be addressed to N.S.-L. (email: natalia.schlabritz-lutsevich@ttuhsc.edu)

Organ	No. cases	% of cases
Vagina		
Constriction/Stenosis/Stricture	19	45.24
Vaginitis	11	26.19
Ulcer	4	9.52
Hyperplasia	2	4.76
Papilloma	2	4.76
Prolapse	2	4.76
Adenosis	1	2.38
Myxoma	1	2.38
Total	42	100
Vulva		
Ulcer	17	65.38
Vulvitis	6	23.08
<i>Histoplasma duboisii</i>	1	3.85
Squamous cell carcinoma	1	3.85
Stricture	1	3.85
Total	26	100

Table 1. Lesions of the vulva and vagina in the baboon colony housed at the Southwest National Primate Research Center (1999–2015). Note: With the exception of a single biopsy (vaginal papilloma), all diagnoses were made at necropsy. Four animals had two diagnoses each at necropsy: two baboons had vaginitis and vulvitis, one animal had a vaginal ulcer and a vulvar ulcer, and one had vaginitis and vaginal stenosis.

institute from 1999 through 2015.) (Table 1). The most common pathological findings were vaginal stenosis (n = 19), vulvar ulcers (n = 19) and inflammatory changes (vaginitis (n = 11) and vulvitis (n = 6)). Vaginal stenosis, vulvar ulcers, vulvitis, vaginal ulcers, and vulvar strictures were presumed to be sequelae of *Herpesvirus papio* 2 (HPV2) infection^{12–15} and combined represented 69% (n = 47) of total lesions observed. Only one case of vaginitis was cultured and yielded beta-hemolytic *Streptococcus* spp. Four neoplasms were identified: two papillomas and one myxoma in the vagina and a squamous cell carcinoma involving the vulva.

Lactobacillus and *Bacteroides* species. The age, reproductive history, housing, and PCR findings for the baboons from which vaginal swabs were collected and evaluated by PCR analysis for lactobacilli and pathological bacterial subspecies are summarized in Table 2. *L. iners*, *Gardnerella vaginalis*, *Atopobium vaginae*, *Megasphaera I* and *Megasphaera II* were not detected in the specimens studied. *L. jensenii*, *L. crispatus*, and *L. gasseri* were detected in 2/14 (14.2%), 1/14 (7.1%), and 1/14 (7.1%) samples, respectively. BVAB2 was detected in 5/14 (35.7%) samples. Four BVAB2-positive animals were housed in the same harem cage. The tuf PCR was negative for other *Lactobacilli* spp.

Discussion

Host-microbiome interactions are critical for host development. The reproductive evolution of the host is accompanied by microbial evolution and vice versa¹⁶. Numerous examples of this microbial evolution have recently been reported for baboons and include Papio-unique *Brucella* sub-species^{17,18} and papilloma and HPV2¹⁹. The definition of “normal” vaginal microbial communities differs among species. A healthy human vaginal environment is characterized by the dominance of lactobacilli^{20,21}. These lactobacilli transform glycogen into lactic acid, generating an acidic environment²² and forming protective biofilms²³ that prevent the colonization and proliferation of potentially pathogenic organisms.

NHPs may rely on different defense mechanisms for protection against sexually transmitted diseases. The differences between humans and NHPs include the vaginal pH (acidic in humans (pH < 4.5)²² and acidic-alkaline in baboons (pH = 5.5–6.5²⁴), the anatomy of the utero-cervical junction (sharp anterflexio in women compared to “scarcely noticeable” ventroflexio in baboons)²⁵, and increased diversity of microbial communities in baboons compared to humans²⁴. Interestingly, microbial diversity in primates is determined by the size of the vagina (or baculum length)⁸. The length of the vagina is 10–12 cm in humans²⁶ and approximately 7 cm in baboons in our study. The discrepancies between published observations (decreased microbial diversity despite increased vaginal size in humans) could be explained, among others things, by the great ability for the vagina to stretch²⁵ and increase vaginal size due to sexual swelling²⁷ in baboons. Additionally, social structure and copulative behavior of baboons and humans also differ²⁸. Baboons live in harem communities (one male and typically 10–15 females), and males require several vaginal introductions before ejaculation. In general, the specific social structure and higher promiscuity might have been important for promoting species development^{29,30}. A comparison of the general distribution of parasites between NHP and humans revealed a relative abundance of fungi and bacteria (22% and 38%, respectively) in humans compared to NHPs (3% and 10%, respectively)³¹. These differences in the overall microbial landscape may be responsible for the development of specific local, including vaginal, protective

	Age (years)	Number of pregnancies/stillbirths	Number of females in the group at the time of analysis ¹	Pregnant (yes/no)	<i>Lactobacillus</i> spp. ^{***}	Human BV associated species ^{****}
1	6	1/0	11*	yes	none	none
2	16	4/0	11*	no	<i>L. crispatus</i>	none
3	12	6/0	11*	yes	none	none
4	12	7/0	11*	yes	none	none
5	9	5/0	11*	no	none	none
6	15	2/0	11*	no	<i>L. jensenii</i> , <i>L. gasseri</i>	BVAB2
7	5	0/0	16**	no	none	BVAB2
8	12	3/0	16**	no	none	none
9	15	6/0	16**	n/a	none	BVAB2
10	16	6/2	16**	yes	<i>L. gasseri</i>	none
11	14	2/0	16**	no	none	BVAB2
12	11	5/0	16**	no	none	none
13	17	6/0	N/A	Yes, early abortion	none	none
14	14	4/0	N/A	yes	none	BVAB2

Table 2. Age, reproductive history, housing, and PCR findings for baboons with vaginal swabs. ¹The animal population was split between two harem cages, animals marked * were housed in one cage, animals marked ** were housed in another cage. ****L. crispatus*, *L. gasseri*, *L. jensenii*, *L. iners*. ****BV– bacterial vaginosis associated bacteria. *Gardnerella vaginalis*, *Atopobium vaginae*, *Megasphaera type I*, *Megasphaera type II*, and *Bacterial Vaginosis Associated Bacterium 2* (BVAB2).

mechanisms. Interestingly, the differences in vaginal lactobacilli between baboons and humans are not accompanied by differences in vaginal fungal composition³².

The histological and cytological changes of the vagina during the menstrual cycle are similar in humans and baboons³³, including an increased level of glycogen-enriched cells during ovulation^{33,34}. Differences in the structural morphology of the vagina include epithelial maturation (which occurs in the early proliferative phase in baboons but the ovulation phase in humans), the absence of erythrocytes in the vaginal smear around ovulation³⁵ and the presence of cornification of the vaginal epithelium in 10% of baboon specimens³⁶; in humans, hyperkeratosis represents a metaplastic change³⁷. In *Papio* spp. the microbial milieu does not change upon the administration of exogenous progestins and is independent of menstrual cycle phases^{9,24}, whereas levonorgestrel therapy and menstrual cycle phases are associated with changes in microbial communities in humans^{38,39}. Evolutionary pressure may have resulted in the formation of hormone-sensitive microbial communities.

The frequencies of vaginal and vulvar pathologies among all pathological diagnoses in baboons are 0.6% and 0.04% (respectively)⁴⁰. In our study, the most common pathology was vaginal stricture (45%), presumably associated with HPV2 (Simian agent 8)¹². The disease, which is the most common STD in captive baboons, has devastating consequences in *Papio* spp., preventing intercoitus¹⁴. However, recent publications have suggested that these lesions may also be associated with *Treponema* infection^{41,42}. The course of infection with herpesvirus simplex is not as devastating in humans⁴³, possibly due to the protective role of *L. crispatus* during viral infection. Conversely, the clinical course of infection with *Treponema pallidum* in baboons^{41,44,45} is mild compared to that in humans. Baboons have not been reported to have STDs caused by *Ureaplasma*, *Gardnerella vaginalis*, *Atopobium vaginae*, or *Megasphaera I*. In agreement with this observation, we did not detect these four species in our sample set. Interestingly, in contrast to humans, baboons do not exhibit increased numbers of infection-related stillbirths and preterm births^{25,46}.

The abundance of lactobacilli in our study (21.5%) is in agreement with a previous report⁹ in which lactobacilli were detected in 16% of wild-caught baboons but lower than the rate reported by Skangalis *et al.* (47.4%)⁴⁷. *L. crispatus* is one of the most frequently detected phylotypes in the human vaginal microbiome (85%)¹¹, but is among the lactobacilli with the lowest abundances in baboons⁸. In agreement with this observation, *L. crispatus* was detected in only one animal in our study (7.1%), a young female in a harem cage of 11 females. Yildirim *et al.* detected *L. crispatus* in olive but not yellow baboons⁸. The species in our study are hybrids of yellow, olive, and hamadryas baboons; therefore, it is difficult to draw conclusions regarding the specificity of subspecies. In Rhesus macaques (another Old World NHP), the abundance of *L. crispatus* is much lower (0.65%)⁴⁸, and *L. johnsonii*⁴⁹ and *L. reuteri*⁴⁸ are predominant. In humans, *L. crispatus* protects against *G. vaginalis*⁵⁰, which has not been detected in the baboon vaginal microbiome. Remarkably, the genome of *G. vaginalis* includes the tetracycline resistance gene (tet(M)). This gene is also detected in *N. gonorrhoeae* and *U. urealyticum*, vaginal microbial species that are present in humans but absent in baboons⁵¹. However, the tetM gene was the most abundant gene in vaginal swabs of wild and captive baboons⁵². The source of this gene remains to be elucidated. *L. crispatus* protects against viral infection^{50,53}. Viral infection of cytotrophoblasts decrease their invasive capacity⁵⁴, leading to shallow trophoblast invasion. Trophoblast invasion in baboons is shallow in contrast to deep invasion in humans⁵⁵. In humans, the abundance of *L. crispatus* may decrease the viral load and thus promote trophoblast invasion (Fig. 1).

According to a phylogenetic tree, *L. iners* and *L. gasseri* are related species⁵⁶; however, *L. iners* was not detected in the samples in our study, whereas *L. gasseri* was present in 2/14 samples. In macaques, *L. iners* was not detected,

Figure 1. Comparison of the vaginal environment and selected reproductive differences between baboons (*Papio spp.*) and humans. Blue represents an acidic and red represents an alkaline environment (modified from⁶³).

but *L. gasseri* was present in 2/304 samples, and the most common was *L. johnsonii* (85/304⁴⁸), which is related to *L. iners* and *L. gasseri*. *L. iners* has the shortest genome⁵⁷ and is dominant in Caucasian/Asian women (34.1%)⁵⁸, whereas *L. gasseri* is present at a much lower abundance (6.3%)⁵⁸. Considering the evolution of macaques, baboons and hominids^{59,60}, the absence of *L. iners* might be the result of intra-species evolution.

In humans, bacterial vaginosis is associated with an abundance of *Megasphaera* type I, BVAB2, *Gardnerella vaginalis* and *Atopobium vaginae*⁶¹. *Megasphaera* type I, BVAB2, and *G. vaginalis* are rare or absent in sexually unexposed women. In our study, we did not detect *G. vaginalis*, *Atopobium vaginae*, and *Megasphaera* type I in baboons. In agreement with observations in humans, the majority of BVAB2-positive animals (four out of five) were multiparous 14- to 15-year-old animals, an age comparable to perimenopause in humans⁶². Only one nulliparous young animal was BVAB2-positive, which was attributed to the housing of this baboon in the harem cage with the other BVAB2-positive animals. The diagnosis of BV is non-existent in NHPs. Interestingly, the majority of the vaginal anaerobic flora in baboons is represented by the common species of BV in humans (*Sneathia* from the phylum Fusobacteria²⁴). These microbes produce short chain fatty acids (SCFAs)⁶³, volatile substances, which stimulate the mating behavior of NHPs⁶⁴. Lactobacilli and an acidic environment in the vagina may be predisposing factors for the acquisition of BV in baboons.

In conclusion: our study confirmed the low abundance of human-specific *Lactobacillus* spp. in baboons. The absence of *L. iners*, *Gardnerella vaginalis*, *Atopobium vaginae*, and *Megasphaera I* in the vaginal microflora of *Papio* spp. is a novel finding. The presence of lactobacilli might indicate a predisposition to BV in NHPs.

Materials and Methods

Animal characteristics, housing and handling. *Overall study design.* This study included three groups of baboon, hybrids of yellow, olive, and hamadryas baboons (*Papio spp.*). In group I, morphometric measurements of external and internal external genitalia were obtained during bi-annual health checks (n = 16) or necropsy (n = 31). In group II, animals with available pathology records on pathological vulvar and vaginal changes were retrospectively analyzed (n = 64). In group III, vaginal swabs from baboons obtained during health exams were analyzed by polymerase chain reaction (PCR) (n = 14).

Group composition and animal housing. **Group I.** Baboons were housed in two open-top 6-acre metal and concrete corrals with dirt floors and gang cages with concrete floors at the SNPRC (Southwest National Primate Research Center, Texas Biomedical Research Institute) as previously described⁶⁵ **Group II.** Pathology records

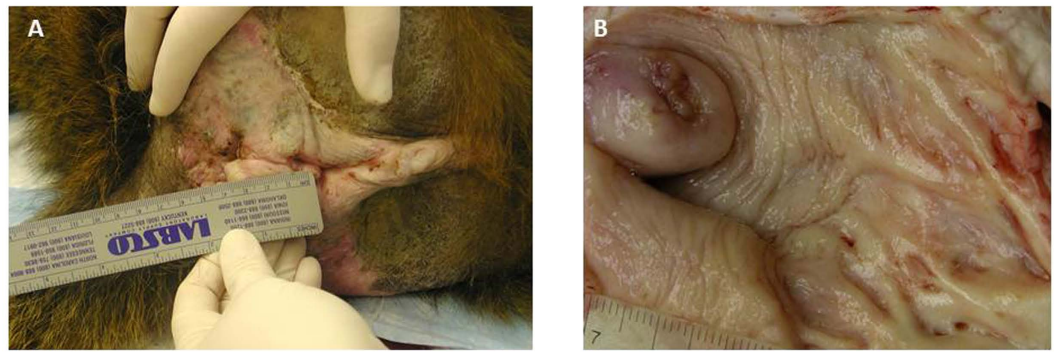

Figure 2. External (A) and internal (B) measurements, performed in baboons (*Papio spp.*).

of animals housed at SNPRC from 1999–2015 were retrospectively analyzed. **Group III.** Vaginal swabs of 14 baboons (*Papio spp.*) housed in harem cages at the SNPRC were collected during routine reproductive examinations (n = 12) or necropsy (n = 2). All animal care procedures were approved by the Animal Care and Use Committee of the Texas Biomedical Research Institute, which is accredited by the International Association for the Assessment and Accreditation of Laboratory Animal Care, in accordance with the approved guidelines.

Morphometry of external genitalia. Animals were sedated via intramuscular injection of ketamine (10 mg/kg) as described previously⁶⁵. The ano-genital distance was measured with a measuring tape from the middle of the anus to the middle of the introitus. The diameter of the introitus was measured from the upper to the lower pole (Fig. 2A). During necropsy, the length of the vagina was measured using a ruler from the introitus to the cervix (introitus to cervix distance) and to the left fornix (introitus to fornix distance) (Fig. 2B).

Collection of vaginal specimens. Vaginal specimens were collected using sterile cotton swabs after the perineal skin was cleaned with Betadine solution and rinsed several times with sterile saline solution. Specimens were stored at -80°C until further evaluation (8–9 years).

Polymerase chain reaction. A real-time PCR (qPCR) assay was used to detect and determine the relative concentrations of the vaginal flora as described previously^{66,67}. The qPCR assays identified vaginal *Lactobacillus* spp., including *L. crispatus*, *L. gasseri*, *L. iners*, and *L. jensenii*. The assays also detected facultative anaerobic bacteria (*Gardnerella vaginalis*, *Atopobium vaginae* (AV), bacterial vaginosis-associated bacteria (BVAB2), and *Megasphaera* I and II). qPCR analysis of gene transcripts was performed using a Bio-Rad iCycler RealTime PCR machine and 2× Taqman Master Mix. RNA was extracted using TRIzol (Invitrogen, Carlsbad, CA). Primer probe sets were designed in-house using the software packages Primer Express™ v2.0 (Applied Biosystems) and Beacon Designer v2.0 (PREMIER Biosoft International). Additionally PCR, detecting *tuf* gene, encoding elongation factor Tu, from 33 strains representing 17 *Lactobacillus* gene target was performed⁶⁸.

References

- Haahr, T. *et al.* Abnormal vaginal microbiota may be associated with poor reproductive outcomes: A prospective study in IVF patients. *Hum Reprod* (Oxford, England), doi: 10.1093/humrep/dew026 (2016).
- Boskey, E. R., Telsch, K. M., Whaley, K. J., Moench, T. R. & Cone, R. A. Acid production by vaginal flora *in vitro* is consistent with the rate and extent of vaginal acidification. *Infect Immun.* **67**, 5170–5175 (1999).
- Koren, O. *et al.* A guide to enterotypes across the human body: meta-analysis of microbial community structures in human microbiome datasets. *PLoS Comput Biol* **9**, e1002863, doi: 10.1371/journal.pcbi.1002863 (2013).
- Ventolini, G. Vulvar pain: Anatomic and recent pathophysiologic considerations. *Clin Anat* **26**, 130–133, doi: 10.1002/ca.22160 (2013).
- Ganu, R. S., Ma, J. & Aagaard, K. M. The role of microbial communities in parturition: is there evidence of association with preterm birth and perinatal morbidity and mortality? *Am J Perinatol* **30**, 613–624, doi: 10.1055/s-0032-1329693 (2013).
- Lapin, B. A. e. *Obez'iana-ob'ekt meditsinskikh i biologicheskikh eksperimentov.*, (Sukhumi, Akademiia meditsinskikh nauk SSSR, 1963).
- VandeBerg, J. L., Williams-Blangero, Sarah & Tardif, Suzette. *The baboon in biomedical research.* (Springer New York, 2009).
- Yildirim, S. *et al.* Primate vaginal microbiomes exhibit species specificity without universal *Lactobacillus* dominance. *ISME J* **8**, 2431–2444, doi: 10.1038/ismej.2014.90 (2014).
- Uchihashi, M. *et al.* Influence of age, reproductive cycling status, and menstruation on the vaginal microbiome in baboons (*Papio anubis*). *Am J Primatol* **77**, 563–578, doi: 10.1002/ajp.22378 (2015).
- Bruce D. Patterson & Charles S. Thaler, J. The Mammalian Baculum: Hypotheses on the Nature of Bacular Variability *J Mammal* **63**, 1–15 (1982).
- Yan, D. H., Lu, Z. & Su, J. R. Comparison of main lactobacillus species between healthy women and women with bacterial vaginosis. *Chin Med J* **122**, 2748–2751 (2009).
- Martino, M. A., Hubbard, G. B., Butler, T. M. & Hilliard, J. K. Clinical disease associated with simian agent 8 infection in the baboon. *Lab Anim Sci* **48**, 18–22 (1998).
- Dick, E. J. *et al.* Mortality in captive baboons (*Papio spp.*): a 23-year study. *J Med Primatol* **43**, 169–196, doi: 10.1111/jmp.12101 (2014).
- Singleton, W. L. *et al.* Surgical correction of severe vaginal introital stenosis in female baboons (*Papio sp.*) infected with simian agent 8. *Lab Anim Sci* **45**, 628–630 (1995).

15. Tyler, S. D. & Severini, A. The complete genome sequence of herpesvirus papio 2 (Cercopithecine herpesvirus 16) shows evidence of recombination events among various progenitor herpesviruses. *J Virol* **80**, 1214–1221, doi: 10.1128/jvi.80.3.1214-1221.2006 (2006).
16. Stumpf, R. M. *et al.* The primate vaginal microbiome: comparative context and implications for human health and disease. *Am J Physiol A* **152** Suppl 57, 119–134, doi: 10.1002/ajpa.22395 (2013).
17. Whatmore, A. M. *et al.* *Brucella papionis* sp. nov., isolated from baboons (*Papio* spp.). *Int J Syst Evol* **64**, 4120–4128, doi: 10.1099/ijso.0.065482-0 (2014).
18. Schlabritz-Loutsevitch, N. E. *et al.* A novel *Brucella* isolate in association with two cases of stillbirth in non-human primates - first report. *J Med Primatol* **38**, 70–73, doi: 10.1111/j.1600-0684.2008.00314.x (2009).
19. Bergin, I. L. *et al.* Novel genital alphapapillomaviruses in baboons (*Papio hamadryas anubis*) with cervical dysplasia. *Vet Pathol* **50**, 200–208, doi: 10.1177/0300985812439725 (2013).
20. Ventolini, G., Mitchell, E. & Salazar, M. Biofilm formation by vaginal *Lactobacillus in vivo*. *Med Hypotheses* **84**, 417–420, doi: 10.1016/j.mehy.2014.12.020 (2015).
21. Makarova, K. *et al.* Comparative genomics of the lactic acid bacteria. *Proc Natl Acad Sci USA* **103**, 15611–15616, doi: 10.1073/pnas.0607117103 (2006).
22. Hickey, R. J., Zhou, X., Pierson, J. D., Ravel, J. & Forney, L. J. Understanding vaginal microbiome complexity from an ecological perspective. *Transl Res* **160**, 267–282, doi: 10.1016/j.trsl.2012.02.008 (2012).
23. Ventolini, G. Vaginal *Lactobacillus*: biofilm formation *in vivo* - clinical implications. *Int J Womens Health* **7**, 243–247, doi: 10.2147/ijwh.s77956 (2015).
24. Hashway, S. A. *et al.* Impact of a hormone-releasing intrauterine system on the vaginal microbiome: a prospective baboon model. *J Med Primatol* **43**, 89–99, doi: 10.1111/jmp.12090 (2014).
25. Yeligulashvili, L. S. Gestation and Parturition in apes and monkeys (Beremmenstj i rodu u obezajni), (1955).
26. Bruner, D. W. *et al.* Vaginal stenosis and sexual function following intracavitary radiation for the treatment of cervical and endometrial carcinoma. *Int J Radiat Oncol Biol Phys* **27**, 825–830 (1993).
27. Domb, L. G. & Pagel, M. Sexual swellings advertise female quality in wild baboons. *Nature* **410**, 204–206, doi: 10.1038/35065597 (2001).
28. Nitsch, F., Stueckle, S., Stahl, D. & Zinner, D. Copulation patterns in captive hamadryas baboons: a quantitative analysis. *Primates* **52**, 373–383, doi: 10.1007/s10329-011-0258-2 (2011).
29. Pedersen, A. B., Altizer, S., Poss, M., Cunningham, A. A. & Nunn, C. L. Patterns of host specificity and transmission among parasites of wild primates. *Int J Parasitol* **35**, 647–657, doi: 10.1016/j.ijpara.2005.01.005 (2005).
30. Smith, C. C. & Mueller, U. G. Sexual transmission of beneficial microbes. *Trends Ecol Evolut* **30**, 438–440, doi: 10.1016/j.tree.2015.05.006 (2015).
31. Cleaveland, S., Laurenson, M. K. & Taylor, L. H. Diseases of humans and their domestic mammals: pathogen characteristics, host range and the risk of emergence. *Phil Trans R Soc A* **356**, 991–999, doi: 10.1098/rstb.2001.0889 (2001).
32. al-Doory, Y., Kalter, S. S. & Frederickson, M. The mycoflora of the subhuman primates. II. The flora of the rectum and vagina of the baboon in captivity. *Mycopathol Mycol Appl* **31**, 332–336 (1967).
33. Nyachio, A., Kiulia, N. M., Arimi, M. M., Chai, D. C. & Mwenda, J. M. Vaginal histological changes of the baboon during the normal menstrual cycle and pregnancy. *East Afr Med J* **86**, 166–172 (2009).
34. Felding, C., Mikkelsen, A. L., Clausen, H. V., Loft, A. & Larsen, L. G. Preoperative treatment with oestradiol in women scheduled for vaginal operation for genital prolapse. A randomised, double-blind trial. *Maturitas* **15**, 241–249 (1992).
35. MacLennan, A. H. & Wynn, R. M. Menstrual cycle of the baboon: I. clinical features, vaginal cytology and endometrial histology. *Obstet Gynecol* **38**, 350–358 (1971).
36. Yakovleva, B. A. L. a. L. A. In *Comparative Pathology in Monkeys*. (ed William, F Windle) (Thomas, Springfield, III., 1963).
37. Rosa, M. & Moore, G. Epidermalization of cervix and vagina: an unsolved dilemma. *J Low Genit Tract Dis* **12**, 217–219, doi: 10.1097/LGT.0b013e318162013e (2008).
38. Jacobson, J. C., Turok, D. K., Dermish, A. I., Nygaard, I. E. & Settles, M. L. Vaginal microbiome changes with levonorgestrel intrauterine system placement. *Contraception* **90**, 130–135, doi: 10.1016/j.contraception.2014.04.006 (2014).
39. Gajer, P. *et al.* Temporal dynamics of the human vaginal microbiota. *Sci Transl Med* **4**, 132ra152, doi: 10.1126/scitranslmed.3003605 (2012).
40. Bommineni, Y. R., Dick, E. J. Jr., Malapati, A. R., Owston, M. A. & Hubbard, G. B. Natural pathology of the Baboon (*Papio* spp.). *J Med Primatol* **40**, 142–155, doi: 10.1111/j.1600-0684.2010.00463.x (2011).
41. Harper, K. N. *et al.* *Treponema pallidum* infection in the wild baboons of East Africa: distribution and genetic characterization of the strains responsible. *PLoS One* **7**, e50882, doi: 10.1371/journal.pone.0050882 (2012).
42. Knauf, S. *et al.* *Treponema* infection associated with genital ulceration in wild baboons. *Vet Pathol* **49**, 292–303, doi: 10.1177/0300985811402839 (2012).
43. Pinninti, S. G. & Kimberlin, D. W. Maternal and neonatal herpes simplex virus infections. *Am J Perinatol* **30**, 113–119, doi: 10.1055/s-0032-1332802 (2013).
44. Knauf, S., Dahlmann, E., Batamuzi, E. K., Frischmann, S. & Liu, H. Validation of serological tests for the detection of antibodies against *Treponema pallidum* in nonhuman primates. *PLoS Negl Trop Dis* **9**, e0003637, doi: 10.1371/journal.pntd.0003637 (2015).
45. Baylet, R., Thivolet, J., Sepetjian, M., Nouhouay, Y. & Baylet, M. [Natural open treponematoses in the *Papio papio* baboon in Casamance]. *Bull Soc Pathol Exot* **64**, 842–846 (1971).
46. Schlabritz-Loutsevitch, N. E. *et al.* The baboon model (*Papio hamadryas*) of fetal loss: maternal weight, age, reproductive history and pregnancy outcome. *J Med Primatol* **37**, 337–345, doi: 10.1111/j.1600-0684.2008.00297.x (2008).
47. Skangalis, M., Swenson, C. E., Mahoney, C. J. & O'Leary, W. M. The normal microbial flora of the baboon vagina. *J Med Primatol* **8**, 289–297 (1979).
48. Gravett, M. G., Jin, L., Pavlova, S. I. & Tao, L. *Lactobacillus* and *Pediococcus* species richness and relative abundance in the vagina of rhesus monkeys (*Macaca mulatta*). *J Med Primatol* **41**, 183–190, doi: 10.1111/j.1600-0684.2012.00537.x (2012).
49. Yu, R. R. *et al.* A Chinese rhesus macaque (*Macaca mulatta*) model for vaginal *Lactobacillus* colonization and live microbicide development. *J Med Primatol* **38**, 125–136 (2009).
50. Ojala, T. *et al.* Comparative genomics of *Lactobacillus crispatus* suggests novel mechanisms for the competitive exclusion of *Gardnerella vaginalis*. *BMC genomics* **15**, 1070, doi: 10.1186/1471-2164-15-1070 (2014).
51. Huang, R. *et al.* Molecular evolution of the tet(M) gene in *Gardnerella vaginalis*. *J Antimicrob Chemother* **40**, 561–565 (1997).
52. Jeters, R. T. *et al.* Antibiotic resistance genes in the vaginal microbiota of primates not normally exposed to antibiotics. *Microb Drug Resist (Larchmont, N.Y.)* **15**, 309–315, doi: 10.1089/mdr.2009.0052 (2009).
53. Borgdorff, H. *et al.* *Lactobacillus*-dominated cervicovaginal microbiota associated with reduced HIV/STI prevalence and genital HIV viral load in African women. *ISME J* **8**, 1781–1793, doi: 10.1038/ismej.2014.26 (2014).
54. Yamamoto-Tabata, T., McDonagh, S., Chang, H. T., Fisher, S. & Pereira, L. Human cytomegalovirus interleukin-10 downregulates metalloproteinase activity and impairs endothelial cell migration and placental cytotrophoblast invasiveness *in vitro*. *J Virol* **78**, 2831–2840 (2004).
55. Carter, A. M., Enders, A. C. & Pijnenborg, R. The role of invasive trophoblast in implantation and placentation of primates. *Phil Trans R Soc A* **370**, 20140070, doi: 10.1098/rstb.2014.0070 (2015).

56. Macklaim, J. M., Gloor, G. B., Anukam, K. C., Cribby, S. & Reid, G. At the crossroads of vaginal health and disease, the genome sequence of *Lactobacillus iners* AB-1. *Proc Natl Acad Sci USA* **108** Suppl 1, 4688–4695, doi: 10.1073/pnas.1000086107 (2011).
57. Mendes-Soares, H., Suzuki, H., Hickey, R. J. & Forney, L. J. Comparative functional genomics of *Lactobacillus* spp. reveals possible mechanisms for specialization of vaginal lactobacilli to their environment. *J Bacteriol* **196**, 1458–1470, doi: 10.1128/jb.01439-13 (2014).
58. Petrova, M. I., Lievens, E., Malik, S., Imholz, N. & Lebeer, S. *Lactobacillus* species as biomarkers and agents that can promote various aspects of vaginal health. *Front Physiol* **6**, 81, doi: 10.3389/fphys.2015.00081 (2015).
59. Jolly, C. J. A proper study for mankind: Analogies from the Papionin monkeys and their implications for human evolution. *Am J Phys Anthropol* Suppl **33**, 177–204 (2001).
60. Newman, T. K., Jolly, C. J. & Rogers, J. Mitochondrial phylogeny and systematics of baboons (Papio). *Am J Phys Anthropol* **124**, 17–27, doi: 10.1002/ajpa.10340 (2004).
61. Fethers, K. *et al.* Bacterial vaginosis (BV) candidate bacteria: associations with BV and behavioural practices in sexually-experienced and inexperienced women. *PLoS One* **7**, e30633, doi: 10.1371/journal.pone.0030633 (2012).
62. Martin, L. J., Carey, K. D. & Comuzzie, A. G. Variation in menstrual cycle length and cessation of menstruation in captive raised baboons. *Mech Ageing Dev* **124**, 865–871 (2003).
63. Aldunate, M. *et al.* Antimicrobial and immune modulatory effects of lactic acid and short chain fatty acids produced by vaginal microbiota associated with eubiosis and bacterial vaginosis. *Front Physiol* **6**, 164, doi: 10.3389/fphys.2015.00164 (2015).
64. Bonsall, R. W. & Michael, R. P. Volatile constituents of primate vaginal secretions. *J Reprod Fertil* **27**, 478–479 (1971).
65. Frost, P. A. *et al.* White monkey syndrome in infant baboons (Papio species). *J Med Primatol* **33**, 197–213, doi: 10.1111/j.1600-0684.2004.00071.x (2004).
66. Ventolini, G., Gygas, S. E., Adelson, M. E. & Cool, D. R. Vulvodynia and fungal association: a preliminary report. *Med Hypotheses* **81**, 228–230, doi: 10.1016/j.mehy.2013.04.043 (2013).
67. Balashov, S. V., Mordechai, E., Adelson, M. E., Sobel, J. D. & Gygas, S. E. Multiplex quantitative polymerase chain reaction assay for the identification and quantitation of major vaginal lactobacilli. *Diagn Microbiol Infect Dis* **78**, 321–327, doi: 10.1016/j.diagmicrobio.2013.08.004 (2014).
68. Ventura, M., Canchaya, C., Meylan, V., Klaenhammer, T. R. & Zink, R. Analysis, characterization, and loci of the *tuf* genes in *Lactobacillus* and *Bifidobacterium* species and their direct application for species identification. *Appl Environ Microbiol* **69**, 6908–6922 (2003).

Acknowledgements

We acknowledge the help and dedication of the many excellent animal caretakers, technicians, and veterinarians of the Southwest National Primate Center. This investigation was supported by Southwest National Primate Research Center grant P51 RR013986 from the National Center for Research Resources and the National Institutes of Health, which are currently supported by the Office of Research Infrastructure Programs through P51 OD011133. This investigation was conducted in facilities constructed with support from the Office of Research Infrastructure Programs (ORIP) of the National Institutes of Health through grant numbers C06 RR015456 and C06 RR014578. The research was also supported by a New Investigator (UTHSCSA) grant and Southwest National Primate Center Pilot study grant to N.S.-L., NIH grant HD21350 to Dr. Peter Nathanielsz (UTHSC—San Antonio) and start-up funds to N.S.-L and G.V.

Author Contributions

N.S.-L. designed the study, preformed morphometric measurements, specimen collection, and wrote the manuscript. S.E.G. and W.L.S. performed molecular biology analyses and participated in writing the manuscript. E.D. and G.H. performed pathology evaluation, prepared figures, and participated in writing the manuscript. C.S. performed pathology work, analysed animals' history and husbandry, and edited the manuscript. G.V. designed the study and participated in writing the manuscript. All authors reviewed and approved the manuscript.

Additional Information

Competing financial interests: The authors declare no competing financial interests.

How to cite this article: Schlabritz-Loutsevitch, N. *et al.* Vaginal Dysbiosis from an Evolutionary Perspective. *Sci. Rep.* **6**, 26817; doi: 10.1038/srep26817 (2016).



This work is licensed under a Creative Commons Attribution 4.0 International License. The images or other third party material in this article are included in the article's Creative Commons license, unless indicated otherwise in the credit line; if the material is not included under the Creative Commons license, users will need to obtain permission from the license holder to reproduce the material. To view a copy of this license, visit <http://creativecommons.org/licenses/by/4.0/>