

# Pulmonary Arterial Thrombosis in COVID-19 With Fatal Outcome: Results From a Prospective, Single-Center, Clinicopathologic Case Series

Sigurd F. Lax, MD, PhD; Kristijan Skok, MD; Peter Zechner, MD; Harald H. Kessler, MD, PhD; Norbert Kaufmann, MD; Camillo Koelblinger, MD; Klaus Vander, MD; Ute Bargfrieder, MD; and Michael Trauner, MD, PhD

**Background:** Coronavirus disease 2019 (COVID-19) caused by the novel severe acute respiratory syndrome coronavirus 2 (SARS-CoV-2) has rapidly become pandemic, with substantial mortality.

**Objective:** To evaluate the pathologic changes of organ systems and the clinicopathologic basis for severe and fatal outcomes.

**Design:** Prospective autopsy study.

**Setting:** Single pathology department.

**Participants:** 11 deceased patients with COVID-19 (10 of whom were selected at random for autopsy).

**Measurements:** Systematic macroscopic, histopathologic, and viral analysis (SARS-CoV-2 on real-time polymerase chain reaction assay), with correlation of pathologic and clinical features, including comorbidities, comedication, and laboratory values.

**Results:** Patients' age ranged from 66 to 91 years (mean, 80.5 years; 8 men, 3 women). Ten of the 11 patients received prophylactic anticoagulant therapy; venous thromboembolism was not clinically suspected antemortem in any of the patients. Both lungs showed various stages of diffuse alveolar damage (DAD), including edema, hyaline membranes, and proliferation of pneumocytes and fibroblasts. Thrombosis of small and mid-sized pulmonary arteries was found in various degrees in all 11 patients

and was associated with infarction in 8 patients and bronchopneumonia in 6 patients. Kupffer cell proliferation was seen in all patients, and chronic hepatic congestion in 8 patients. Other changes in the liver included hepatic steatosis, portal fibrosis, lymphocytic infiltrates and ductular proliferation, lobular cholestasis, and acute liver cell necrosis, together with central vein thrombosis. Additional frequent findings included renal proximal tubular injury, focal pancreatitis, adrenocortical hyperplasia, and lymphocyte depletion of spleen and lymph nodes. Viral RNA was detectable in pharyngeal, bronchial, and colonic mucosa but not bile.

**Limitation:** The sample was small.

**Conclusion:** COVID-19 predominantly involves the lungs, causing DAD and leading to acute respiratory insufficiency. Death may be caused by the thrombosis observed in segmental and subsegmental pulmonary arterial vessels despite the use of prophylactic anticoagulation. Studies are needed to further understand the thrombotic complications of COVID-19, together with the roles for strict thrombosis prophylaxis, laboratory, and imaging studies and early anticoagulant therapy for suspected pulmonary arterial thrombosis or thromboembolism.

**Primary Funding Source:** None.

*Ann Intern Med.* doi:10.7326/M20-2566

For author, article, and disclosure information, see end of text.

This article was published at Annals.org on 14 May 2020.

Annals.org

The pandemic spread of the severe acute respiratory syndrome coronavirus 2 (SARS-CoV-2) causing coronavirus disease 2019 (COVID-19) has, within a few months, led to a global health and economic crisis (1-3). COVID-19 is usually characterized by symptoms of acute respiratory infection, such as fever, headache, dry cough, and shortness of breath, but may show further symptoms involving the gastrointestinal tract (gastroenteritis-like, with vomiting and diarrhea, or a hepatitis-like picture) and the central nervous system (most notably anosmia) (4-8). Only a small subset of infected individuals becomes severely ill, requiring intensive care and with risk for death, but this number may increase dramatically through the high transmission rate of the virus (8-10). Although advanced age and certain comorbid conditions, such as diabetes mellitus and cardiovascular diseases, have been identified as risk factors for adverse outcome and death, the individual clinical course can be highly unpredictable and dynamic, with rapid deterioration of the respiratory and hemodynamic condition (10-14).

So far, very little is known about the pathologic findings underlying the clinical presentation of severe

COVID-19. Only a few reports on surgical specimens and autopsy cases have been published over the past few months, and detailed information is still limited (15-17) and was in part obtained by postmortem core biopsies (18, 19). More insights from autopsies have become available from the 2003 SARS-CoV-1 epidemic, showing that patients with fatal outcome predominantly had diffuse alveolar damage characterized by edema, hyaline membranes, and proliferation of pneumocytes and fibroblasts (20). Nevertheless, the pattern of organ damage caused by SARS-CoV-2 and occurring in patients with COVID-19 is still incompletely understood. In light of the currently limited options for effective antiviral treatment, it may be critical to better understand the morphologic basis for severe and fatal COVID-19 outcomes (21).

The aim of this detailed autopsy study was to unravel the clinicopathologic basis for adverse outcomes in patients with a fatal course of COVID-19 by evaluating the gross and microscopic findings in correlation with their clinical phenotypes. We used a prospectively designed systematic approach to perform the autop-

**Table 1. Clinical and Laboratory Characteristics**

Characteristic	Patient											Summary
	1	2	3	4	5	6	7	8	9	10	11	
<b>Clinical</b>												
Age group, y*	80-89	80-89	80-89	80-89	80-89	80-89	80-89	70-79	60-69	90-99	70-79	Mean, 80.55 y
Sex	M	M	F	M	M	M	F	F	M	M	M	8:3 (M:F)
Site of transmission	Hospital	Home	Home	Hospital	Home	Home	Nursing home	Hospital	Nursing home	Home	Home	
Onset of symptoms to admission, d	0	0	0	4	5	2	0	1	0	1	7	Mean, 2 d
Onset of symptoms to death, d	4	9	6	11	11	10	4	6	5	10	18	Mean, 8.54 d
Duration of hospitalization, d	4	9	6	7	6	8	4	5	6	9	11	Mean, 6.82 d
Chronic medical illness												
Arterial hypertension	Yes	Yes	Yes	Yes	No	Yes	Yes	Yes	No	Yes	Yes	9/11
Diabetes mellitus	Yes	Yes	No	No	No	No	Yes	Yes	No	Yes	No	5/11
Coronary artery disease	Yes	No	No	Yes	No	Yes	No	No	No	No	No	3/11
Previous malignant disease	No	No	No	Yes	Yes	No	No	No	No	No	No	2/11
COPD	No	No	No	No	No	Yes	Yes	No	No	No	No	2/11
Cerebrovascular disease	Yes	Yes	Yes	No	No	Yes	No	No	No	No	No	4/11
Dementia	No	No	No	No	No	No	Yes	Yes	Yes	Yes	No	4/11
<b>Laboratory</b>												
Leukocyte count, × 10 <sup>9</sup> cells/L (normal range, 4-9 × 10 <sup>9</sup> /L)	5.4	5.9	8.1	9.1	12.3	6.26	3.65	21.4	2.9	4.22	7.03	
Abnormal leukocyte count	No	No	No	Yes	Yes	No	Yes	Yes	Yes	No	No	5/11
Neutrophils, % (normal range, 34%-68%)	82	72	84	86	57	86	61	86	65	76	73	
Elevated neutrophil level	Yes	Yes	Yes	Yes	No	Yes	No	Yes	No	Yes	Yes	8/11
Lymphocytes, % (normal range, 22%-53%)	11	19	15	6	12	9	26	12	25	17	14	
Low lymphocyte level	Yes	Yes	Yes	Yes	Yes	Yes	No	Yes	No	Yes	Yes	9/11
Monocytes, % (normal range, 5%-13%)	4	9	2	6	31	4	13	4	10	11	6	
Abnormal monocyte level	Yes	No	Yes	No	Yes	Yes	No	Yes	No	No	No	5/11
Eosinophils, % (normal range, 1%-7%)	2	1	0	1	0	0	0	0	0	0	7	
Abnormal eosinophil level	No	No	Yes	No	Yes	Yes	Yes	Yes	Yes	Yes	No	7/11
Erythrocyte count, × 10 <sup>12</sup> cells/L (normal range, 4.6-6.1 × 10 <sup>12</sup> cells/L)	4.79	3.94	4.46	3.49	4.38	4.13	4.08	4.57	5.7	4.26	3.66	
Low erythrocyte count	No	Yes	Yes	Yes	Yes	Yes	Yes	Yes	No	Yes	Yes	9/11
Hemoglobin level, g/L (normal range, 130-180 g/L)	135	124	126	107	134	127	130	132	164	125	108	
Low hemoglobin level	No	Yes	Yes	Yes	No	Yes	No	No	No	Yes	Yes	6/11
Hematocrit, % (normal range, 40%-51%)	38	38	39	30	40	38	39	38	51	38	34	
Low hematocrit	Yes	Yes	Yes	Yes	No	Yes	Yes	Yes	No	Yes	Yes	9/11
Platelet count, × 10 <sup>9</sup> cells/L (normal range, 150-370 × 10 <sup>9</sup> cells/L)	130	158	251	338	209	223	211	351	173	152	172	
Low platelet count	Yes	No	No	No	No	No	No	No	No	No	No	1/11
LDH level, U/L (normal range, 120-240 U/L)	454	NA	502	609	363	634	294	442	407	719	308	
Elevated LDH level	Yes	NA	Yes	Yes	Yes	Yes	Yes	Yes	Yes	Yes	Yes	10/11
AST level, U/L (normal range, 10-50 U/L)	76	NA	51	17	42	148	25	32	78	189	56	
Elevated AST level	Yes	NA	Yes	No	No	Yes	No	No	Yes	Yes	Yes	6/10
ALT level, U/L (normal range, 10-50 U/L)	60	56	23	24	19	98	22	20	31	55	43	
Elevated ALT level	Yes	Yes	No	No	No	Yes	No	No	No	Yes	No	4/11
GGT level, U/L (normal range, 10-71 U/L)	191	142	342	39	275	240	21	18	23	212	116	
Elevated GGT level	Yes	Yes	Yes	No	Yes	Yes	No	No	No	Yes	Yes	7/11
Bilirubin level												
μmol/L (normal range, 5.1-20.5 μmol/L)	5.1	11.9	6.8	5.1	23.9	8.5	8.5	15.3	6.8	11.8	15.3	
mg/dL (normal range, 0.30-1.20 mg/dL)	0.3	0.7	0.4	0.3	1.4	0.5	0.5	0.9	0.4	0.69	0.9	
Elevated bilirubin level	No	No	No	No	Yes	No	No	No	No	No	No	1/11
Troponin level, ng/L (normal range, 0-34.2 ng/L)	NA	NA	24	NA	86	NA	NA	7.4	NA	1264	3	
Elevated troponin level	NA	NA	No	NA	Yes	NA	NA	No	NA	Yes	No	2/5

Continued on following page

Table 1—Continued

Characteristic	Patient											Summary
	1	2	3	4	5	6	7	8	9	10	11	
CRP level, nmol/L (normal range, 0-47.6 nmol/L)	1371.4	342.9	2361.9	1600.0	3466.7	1000.0	238.1	1190.5	809.5	1028.6	2581.0	
Elevated CRP level	Yes	Yes	Yes	Yes	Yes	Yes	Yes	Yes	Yes	Yes	Yes	11/11
Ferritin level, µg/L (normal range, 22.0-275.0 µg/L)	NA	NA	NA	NA	3585.24	1799.42	501.65	566.3	269.23	554.1	3277.1	
Elevated ferritin level	NA	NA	NA	NA	Yes	Yes	Yes	Yes	No	Yes	Yes	6/7
Procalcitonin level, µg/L (normal range, 0.00-0.05 µg/L)	0.02	0.02	NA	0.05	12.6	2.26	0.03	3.71	NA	0.24	3.29	
Elevated procalcitonin level	No	No	NA	No	Yes	Yes	No	Yes	NA	Yes	Yes	5/9
INR	NA	1.1	0.9	1.2	2.2	1.1	1.2	1.1	1.2	1.1	1.2	
Quick value, % (normal range, 70%-130%)	NA	79	119	77	49	78	71	80	74	85	68	
Abnormal value	NA	No	No	No	Yes	No	No	No	No	No	Yes	2/10
APTT, s (normal range, 25.1-36.5 s)	34	NA	26.6	32.6	32	38	30.1	24.7	31	32.2	79.5	
Abnormal APTT	No	NA	No	No	No	No	No	No	No	No	Yes	1/11
D-dimer level, µg/L (normal range, 0-500 µg/L)	NA	NA	NA	NA	15 532	1331	3580	3927	439	1013	6466	
Elevated D-dimer level	NA	NA	NA	NA	Yes	Yes	Yes	Yes	No	Yes	Yes	6/7
Fibrinogen level, µmol/L (normal range, 5.8-11.6 µmol/L)	14.6	NA	14.6	8.3	21.4	NA	NA	6.9	NA	NA	14.3	
Elevated fibrinogen level	Yes	NA	Yes	No	Yes	NA	NA	No	NA	NA	Yes	4/7
Urea nitrogen level												
mmol/L (normal range, 3.57-17.85 mmol/L)	16.07	11.43	18.21	11.43	54.99	41.42	NA	32.85	NA	26.07	34.28	
mg/dL (normal range, 10-50 mg/dL)	45	32	51	32	154	116	NA	92	NA	73	96	
Elevated urea level	No	No	Yes	No	Yes	Yes	NA	Yes	NA	Yes	Yes	6/9
Creatinine level												
µmol/L (normal range, 62-106 µmol/L)	87	71	80	50	219	218	50	128	103	86	156	
mg/dL (normal range, 0.70-1.20 mg/dL)	0.98	0.8	0.9	0.57	2.48	2.47	0.56	1.45	1.17	0.97	1.77	
Abnormal creatinine level	No	No	No	Yes	Yes	Yes	Yes	Yes	No	No	Yes	6/11
eGFR (normal range, 90.0-120.0 mL/min per 1.73 m <sup>2</sup> )	72.5	85	58.9	97	22.9	23.7	87.7	34.3	65	68	36.2	
Low eGFR	Yes	Yes	Yes	No	Yes	Yes	Yes	Yes	Yes	Yes	Yes	10/11

ALT = alanine aminotransferase; APTT = activated partial thromboplastin time; AST = aspartate aminotransferase; COPD = chronic obstructive pulmonary disease; CRP = C-reactive protein; CVD = cerebrovascular disease; eGFR = estimated glomerular filtration rate; GGT =  $\gamma$ -glutamyltransferase; INR = international normalized ratio; LDH = lactate dehydrogenase; NA = not assessed.

\* To prevent identification of individual patients, the age group is reported in decades.

sies and to study organ changes macro- and microscopically and relate them to key clinical features. Moreover, we provide a comprehensive and systematic clinicopathologic evaluation of key multiorgan involvement and failure in COVID-19.

## METHODS

### Case Selection and Autopsy Material

The study was prospectively designed, and all autopsies on patients with COVID-19 in our hospital were done according to the same protocol.

The Hospital Graz II is the second largest public and academic teaching hospital in the region of Styria, Austria (1.2 million inhabitants) and was designated the COVID-19 center of the region at the beginning of the

outbreak of the pandemic. From 28 February to 14 April 2020, 242 patients with COVID-19 were treated in our hospital, of whom 48 died. Autopsy was performed in 11 of the 48 deceased patients (23%), of whom 10 were selected at random; in 1 case, the treating intensive care specialist requested autopsy. The number of patients randomly selected for autopsy was influenced by the daily number of deceased patients, together with our infrastructural, time, and personnel constraints. There were no medical exclusion criteria. According to federal Austrian hospital law, an autopsy in a public hospital is mandatory without requirement of an informed consent by the relatives when the cause of death is unclear, scientific or public interest is present, or health authorities or a court order the autopsy. Never-

**Table 2.** Pathologic Findings

Pathologic Findings	Patient					
	1	2	3	4	5	6
<b>Lungs</b>						
Edema	Yes	Yes	No	Yes	Yes	Yes
Hyaline membranes	Yes	Yes	Yes	Yes	Yes	No
Proliferation*	No	Yes	Yes	Yes	Yes	No
Pulmonary artery thrombosis	Yes	Yes	Yes	Yes	Yes	Yes
Infarction	Yes	Yes	Yes	Yes	Yes	Yes
Pneumonia	No	Yes	No	No	Yes	Yes
Emphysema	+ / ++	++	++	+++	+++	++
<b>Liver</b>						
Steatosis	++	+++	+++	++	++	+
Chronic congestion	No	No	Yes	Yes	Yes	Yes
Hepatocyte necrosis	No	Single cells	Massive	Single cells	Single cells	No
Kupffer cell proliferation	Nodular	Nodular	NA	Nodular	Nodular	Nodular
Cholestasis	Yes	Yes	Yes	No	No	Yes
Fibrosis	No	No	No	Portal	No	No
Other portal changes	No	Lymphocytic infiltrate, ductular proliferation	No	Lymphocytic infiltrate, ductular proliferation	Lymphocytic infiltrate, ductular proliferation	Lymphocytic infiltrate, ductular proliferation
<b>Heart</b>						
Myocardial hypertrophy	Yes	Yes	Yes	Yes	Yes	Yes
Coronary small vessel disease	No	Yes	Yes	Yes	No	No
Myocardial fibrosis	Yes	Yes	Yes	Yes	Yes	Yes
Other cardiac changes	Endocardial thrombi left ventricle	No	Thrombosis of a myocardial vein	No	No	No
<b>Kidneys</b>						
Nodular glomerulosclerosis	Yes	No	Yes	No	No	No
Benign nephrosclerosis	Yes	Yes	Yes	Yes	Yes	Yes
Acute tubular injury (necrosis)	Yes	Yes	Yes	Yes	Yes	Yes
Other renal changes	No	Cortical fibrosis	No	No	No	No
<b>Other organs</b>						
Pancreatitis (focal)	Yes	No	Yes	No	No	No
Adrenal cortical hyperplasia	NA	NA	Nodular	Diffuse	No	Nodular
Lymphocyte depletion, spleen	Yes	Yes	Yes	Yes	Yes	Yes
Lymphocyte depletion, lymph node	Yes	Yes	Yes	Yes	Yes	Yes

NA = not assessed.

\* Proliferation of pneumocytes and fibroblasts.

theless, religious reasons or an explicit wish from the patients' relatives to abstain from autopsy would be respected, if possible. In this study, autopsy was performed in accordance with the law owing to the unknown cause of death, and to both scientific and public interest in a novel disease. No informed consent was obtained from the families. All performed procedures and investigations were in accordance with the ethical standards of the institutional research committee and with the 1964 Declaration of Helsinki and its later amendments.

All patients fulfilled the World Health Organization criteria for COVID-19 ([www.who.int](http://www.who.int)) and presented with fever and acute respiratory symptoms, including cough, dyspnea, and hypoxia on pulse oximetry. All tested positively for SARS-CoV-2 RNA by polymerase chain reaction (PCR) assay either before or at admission to our hospital. The clinical information was retrieved from the electronic files of the hospital information system (MEDOCS) of the Styrian hospital corporation and was carefully reviewed by 2 of the treating specialists for internal medicine.

Swabs were collected by using the Copan ESwab collection system containing 1 mL of transport medium. Samples were tested for SARS-CoV-2 RNA at the Molecular Diagnostics Laboratory, Medical University of Graz, within 12 hours of arrival. Presence of SARS-CoV-2 RNA was determined by real-time PCR using the in vitro diagnostics/Conformité Européenne-labeled Cobas SARS-CoV-2 Test (Roche) for use on the Cobas 6800/8800 Systems (Roche Molecular Diagnostics) (22, 23). Selective amplification of target nucleic acid from the sample was achieved by the use of target-specific forward and reverse primers for ORF1a/b nonstructural region that is unique to SARS-CoV-2. In addition, a conserved region in the structural protein envelope E-gene was chosen for pan-*Sarbecovirus* detection. The pan-*Sarbecovirus* detection sets also detect SARS-CoV-2 virus.

### Autopsy Procedure

To reduce the probability of transmission of active virus, the autopsies were performed at earliest 48 hours after death. For the autopsies, we used protective mea-

Table 2—Continued

Pathologic Findings	Patient					n/N
	7	8	9	10	11	
<b>Lungs</b>						
Edema	Yes	Yes	Yes	Yes	Yes	10/11
Hyaline membranes	Yes	Yes	Yes	Yes	Yes	10/11
Proliferation*	Yes	Yes	Yes	Yes	9/11	
Pulmonary artery thrombosis	Yes	Yes	Yes	Yes	Yes	11/11
Infarction	No	No	Yes	Yes	Yes	9/11
Pneumonia	No	Yes	No	Yes	Yes	6/11
Emphysema	+	++	++	+ / ++	+++	11/11
<b>Liver</b>						
Steatosis	++	+++	+++	+	++	11/11
Chronic congestion	Yes	Yes	No	Yes	Yes	8/11
Hepatocyte necrosis	No	No	Single cells	Focal	Focal	7/11
Kupffer cell proliferation	Nodular	Nodular	Diffuse	Nodular	Nodular	10/10
Cholestasis	Yes	Yes	Yes	Yes	No	8/11
Fibrosis	Portal	Portal, incomplete septal	Portal	Portal, incomplete septal	Portal, incomplete septal	6/11
Other portal changes	Lymphocytic infiltrate, ductular proliferation	Lymphocytic infiltrate, ductular proliferation	Ductular proliferation	Lymphocytic infiltrate	Lymphocytic infiltrate, ductular proliferation	9/11
<b>Heart</b>						
Myocardial hypertrophy	Yes	Yes	Yes	Yes	Yes	11/11
Coronary small vessel disease	Yes	Yes	No	Yes	No	6/11
Myocardial fibrosis	Yes	Yes	No	Yes	Yes	10/11
Other cardiac changes	No	No	No	Amyloidosis	Focal lymphocytic infiltrate	
<b>Kidneys</b>						
Nodular glomerulosclerosis	No	Yes	Yes	No	No	4/11
Benign nephrosclerosis	Yes	Yes	No	Yes	Yes	10/11
Acute tubular injury (necrosis)	Yes	Yes	Yes	Yes	Yes	11/11
Other renal changes	Angiomyolipoma of the left kidney	Chronic interstitial nephritis	No	No	Chronic interstitial nephritis	
<b>Other organs</b>						
Pancreatitis (focal)	No	Yes	No	Yes	Yes	5/11
Adrenal cortical hyperplasia	Diffuse	NA	Nodular	Diffuse	No	6/8
Lymphocyte depletion, spleen	No	Yes	Yes	Yes	Yes	10/11
Lymphocyte depletion, lymph node	Yes	Yes	Yes	Yes	Yes	11/11

tures similar to those used when caring for our patients with COVID-19, according to World Health Organization guidelines (<https://app.who.int>). The same team carried out all autopsies. The autopsy procedure was consistent for all cases and consisted of removal of the thoracic situs and a modified in situ technique for the abdominal situs. The brain was dissected in only 1 patient, in whom a cerebral insult was suspected. During the autopsy, swabs for SARS-CoV-2 RNA testing were taken from the pharynx and both lungs (bronchial system) as well as the gallbladder and the colon.

### Tissue Processing for Histopathologic Examination

The lungs in total and tissue samples from other organs (heart, kidneys, liver, pancreas, spleen, thyroid, submandibular glands, adrenals, gallbladder, small and large intestine) were fixed in 4% buffered formalin for histopathologic examination. After fixation, the lungs were dissected systematically from the apex to the basis and multiple samples were processed for his-

topathologic examination (hematoxylin and eosin and special stains). Immunohistochemistry was performed on a Ventana BenchMark Ultra system.

### Role of the Funding Source

The study did not receive funding.

## RESULTS

### Clinical Findings

Key clinical findings are summarized in Table 1. The age of the patients undergoing autopsy ranged from 75 to 91 years (median, 80.5 years; mean, 81.5 years); 8 patients were male, and 3 were female. The duration of COVID-19 disease ranged from 4 to 18 days (mean, 8.5 days). Among coexisting diseases, arterial hypertension (9 patients) and type 2 diabetes mellitus (5 patients) were most common, followed by cerebrovascular disease (history of ischemic stroke in 4 patients) and dementia (4 patients). Chronic obstructive

pulmonary disease (COPD), coronary heart disease, history of malignant disease (Hodgkin lymphoma and transitional cell carcinoma of the urinary bladder) were also present; 1 patient had a history of pulmonary embolism. Body mass index (BMI) could only be assessed in 3 of the 11 patients, but nutritional status was routinely assessed during the inspection of the corps before the autopsy. Two patients were considered obese, of whom 1 had a BMI of 33 kg/m<sup>2</sup>; the other 9 were considered in good nutritional status, 2 of whom had a BMI of 27 kg/m<sup>2</sup> and 30 kg/m<sup>2</sup>.

Of the whole group of 48 deceased patients (all of whom were white), 30 were male and 18 female, with a mean age of 81.75 years (range, 66 to 94 years); 14 had a history of a cerebrovascular stroke, 14 had coronary artery disease, 21 had a history of diabetes, 36 had arterial hypertension, 11 had chronic respiratory diseases (COPD), 7 had pulmonary embolism, and 12 had a history of previous malignant diseases.

Because of severe comorbidities, 2 of the patients were treated in the intensive care unit, including invasive mechanical ventilation; the others were treated in a dedicated hospital ward for infectious diseases, where they received oxygen and nasal high-flow therapy using the AIRVO 2 system (Fisher & Paykel Healthcare Systems). The selection of patients for intensive care was discussed daily by an institutional review board, including 2 intensivists and the attending physician of the special ward.

Clinical laboratory data after admission are shown in **Table 1**. Frequent findings were lymphopenia; low eosinophil and monocyte values; and reduced erythrocyte count, hemoglobin, and hematocrit. Levels of C-reactive protein, ferritin, procalcitonin, liver enzymes, and lactate dehydrogenase were frequently elevated. Renal function was frequently abnormal. Fibrinogen and D-dimer levels were also frequently elevated, but the Quick value, international normalized ratio, and activated partial thromboplastin time were rarely abnormal.

Chest radiography was performed in 9 patients and showed features of bilateral (5 of 8 patients) or unilateral (3 of 8 patients) pneumonia; 1 patient showed no clear pneumonic changes. Echocardiograms were normal or had nonspecific findings; 2 patients had left bundle branch block, and no patient showed signs of cardiac ischemia. Venous thromboembolic disease was not suspected antemortem in any of the patients.

Concomitant medication use is shown in **Appendix Table 1** (available at [Annals.org](https://www.annals.org)). Notably, all patients received either anticoagulant or antiaggregant therapy or a combination of both. Two patients received anticoagulant therapy before admission because of history of pulmonary embolism (1 patient) and recent orthopedic surgery (1 patient). Antiaggregant therapy was given in 7 patients before admission because of cardiovascular or cerebrovascular disorders. The anticoagulants received before or after admission were exclusively at prophylactic doses. Individual treatment of preexisting chronic medical illnesses before acquisition of COVID-19 included ACE inhibitors or AT<sub>1</sub>-receptor blockers or sartans, antidiabetic drugs or insulin, statins, and xanthine oxidase inhibitors. **Appendix Table**

**1** also shows the medications patients received during hospitalization on a COVID-19 ward or in the intensive care unit: antipyretics, antimicrobials (mostly  $\beta$ -lactams, carbapenems, and macrolides, as well as hydroxychloroquine in 3 patients), sedatives or muscle relaxants, and vasopressors, among others.

## Pathologic Findings

**Table 2** shows the key pathologic findings.

### Lungs

Weight ranged from 420 g to 1460 g (mean, 998 g) for the right lung and from 340g to 1200 g (mean, 795 g) for the left lung (normal weights for each lung lobe are 180 g  $\pm$  57 g, as determined radiologically and postoperatively) (24). Macroscopically, we found a similar appearance in 9 of the patients, showing massive bilateral congestion and hypostasis with reddish-blue surface and cut surface except for the anterior and apical segments as well parts of the medium lobe and the lingula, which were grayish-red and better ventilated. In the 2 remaining patients, the lungs were well ventilated, except for atelectasis and mild hypostasis in the dorsobasal segments. Moderate emphysematous changes were seen diffusely in all lungs, with severe emphysema in 3 patients. The bronchial system contained in most cases viscous mucus. The pleura was inconspicuous except for fibrous adhesions in 7 patients, pleural effusion was absent in all but 1 patient which showed 20 mL of serous effusion. The most striking feature was the presence of thrombotic material in branches of the pulmonary arteries in all cases. These findings varied in extent from focal to extensive (**Figure 1, A**), and pulmonary infarctions were present in all but 3 patients (**Figure 1, B**). Vessels of all size were involved, and the thrombotic material was often grossly visible, particularly after formalin fixation of the lung tissue (**Figure 1, A and B**).

Histologically, the lungs showed a heterogeneous pattern of changes, with different stages of diffuse alveolar damage with edema, hyaline membranes, and proliferation of pneumocytes and fibroblasts (**Figure 2, A to C**). Hyaline membranes were found in all cases, and in areas of proliferation admixed with proliferated pneumocytes, macrophages, lymphocytes, plasma cells, neutrophils, fibroblasts, and collagen (**Figure 2, B and C**). The degree of organization was more intense after a longer duration of disease. Extensive corpora amyloacea were found in 4 patients (**Figure 2, C**). Multiple thrombi were present in small to mid-sized pulmonary arteries, and the vessel wall was partially infiltrated by neutrophils (**Figure 3, A and B**). In 8 patients, the adjacent lung tissue showed hemorrhage and infarction (**Figure 3, C**). In 1 of these patients, who was cared for in the intensive care unit, the infarction showed recognizable demarcation on gross examination. Because the thrombotic material filled out the lumen of the affected pulmonary arteries (**Figure 1, A and B**), it was considered thrombotic rather than embolic. Some of the thrombi were neither fixed to the arterial wall nor histologically organized by macrophages or granulation tissue and, therefore, were no older than a few hours. Others showed reactive neutrophil infiltrates (**Figure 3, A and B**). Thrombi in small arteries were also

**Figure 1.** Pulmonary thrombosis.

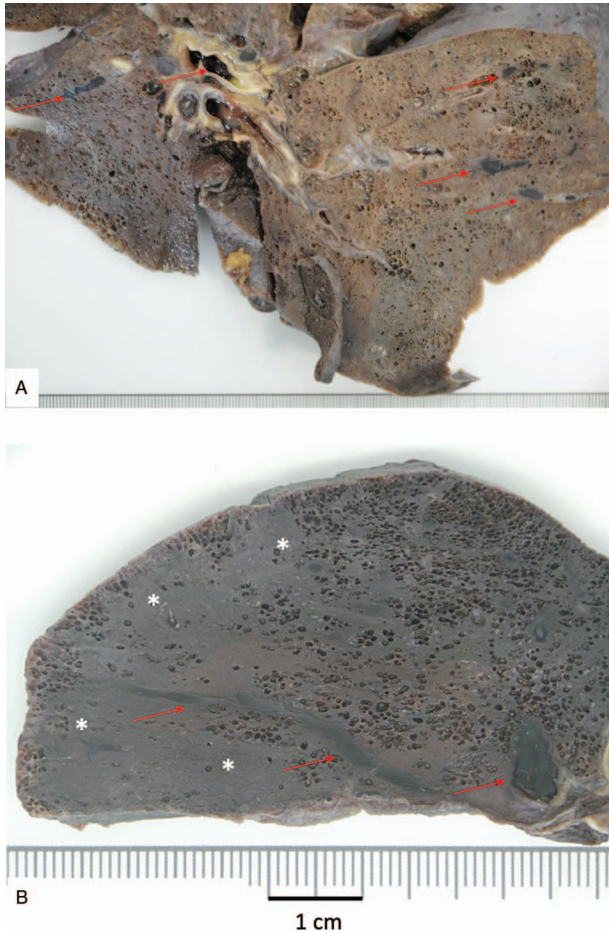

A. A cross-section through the lung shows massive thrombosis of medium-sized to large arteries (*arrows*). B. A peripheral artery and its branches (*arrows*) are obliterated by thrombosis, and the supplied region is infarcted (*asterisks*). Note the emphysematous changes in both lungs (formalin-fixed specimens).

found close to or within areas of organization (Figure 3, D). In 1 patient with multiple infarctions, we could not exclude the possibility that the thrombus observed in a branch of the right pulmonary artery was embolic. We excluded a putative embolic source from the pelvic and large femoral veins but did not dissect the veins of the lower leg. Bronchopneumonia associated with infarction was found in 6 patients, ranging from focal to confluent (Figure 3, C).

### Heart

The weight of the heart ranged from 280 g to 690 g (mean, 483 g; normal weight, 250 to 350 g). All patients had hypertrophy of both ventricles, with predominance of left ventricular hypertrophy, showing a wall thickness measured 1 cm beneath the mitral valve ranging from 14 to 22 mm. The myocardial hypertrophy was reflected histologically by enlargement of myocytes with nuclear polymorphism. In 10 patients, both ventricles were massively dilated. Patchy myocardial fibrosis of

**Figure 2.** Stages of diffuse alveolar damage.

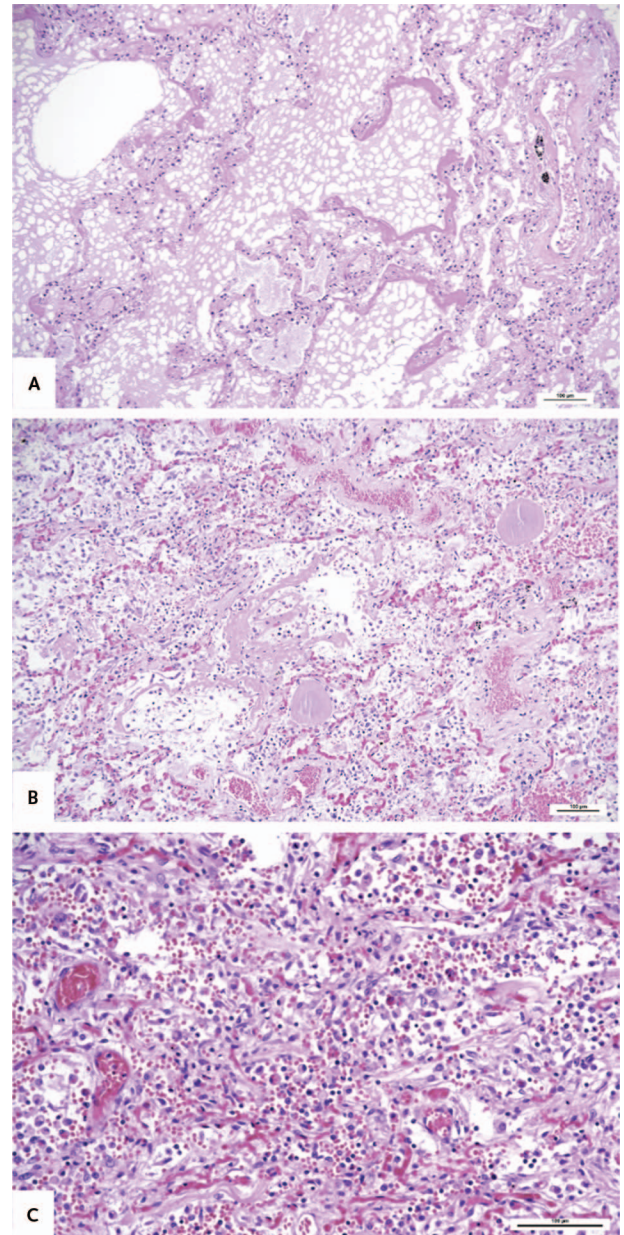

A. Early, with edema and hyaline membranes (original magnification,  $\times 100$ ). B. Intermediate, with proliferation of pneumocytes admixed with lymphocytes and neutrophils, organizing a residual hyaline membrane (original magnification,  $\times 100$ ). C. Late, with proliferation of fibroblasts (original magnification,  $\times 200$ ). Hematoxylin-eosin staining.

various extent in 10 patients. In 1 patient, intraventricular endocardial mural thrombi were found, but without ischemic changes of the adjacent myocardium. Neither acute myocardial necrosis nor inflammatory changes were found, except in 1 patient with a focus of fragmented cardiomyocytes with lymphocytic and granulocytic reaction. Isolated massive cardiac amyloidosis was incidentally found in a 91-year-old man and was confirmed by positive Congo red stain and immunoreactivity for amyloid P.

**Figure 3.** Thrombosis of pulmonary arteries of various size.

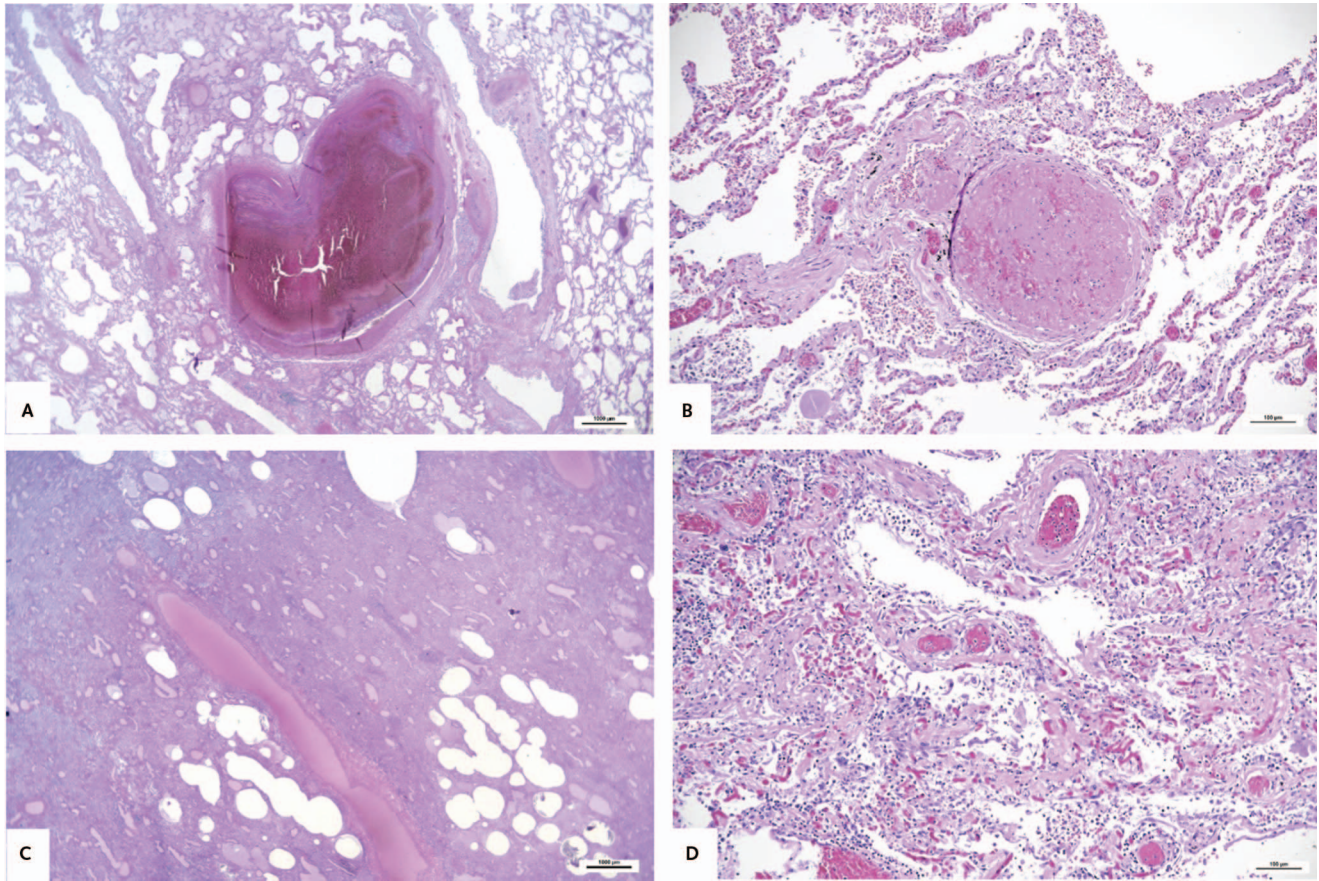

A. Thrombosis of a dilated mid-sized pulmonary artery without subsequent infarction. The surrounding lung tissue is in part edematous (original magnification,  $\times 10$ ). B. A small pulmonary artery is obliterated by a thrombus, which is infiltrated by neutrophils (original magnification,  $\times 100$ ). C. Pulmonary artery with thrombosis and infarction and pneumonia of the surrounding lung tissue (original magnification,  $\times 10$ ; corresponding histology to Figure 1, B). D. Microthrombi of small arteries in areas of diffuse alveolar damage (original magnification,  $\times 100$ ). Hematoxylin-eosin staining.

### Peritoneal Cavity

The peritoneal cavity was inconspicuous and free of ascites in all patients. The small and large bowel and the gallbladder were also histologically normal. Focal pancreatitis was found in 4 patients, with necrosis of pancreatic parenchyma and adjacent adipose tissue and calcifications.

### Liver

Steatosis was found in all patients, involving 5% to 60% of the hepatocytes, predominantly macrovesicular; in 1 patient, it was microvesicular and predominantly located pericentrally but also periportal. Chronic congestion was detected in 8 patients (73%). Hepatocyte necrosis was massive confluent and panlobular in 1 patient, focal in 2 patients (and associated with central vein thrombosis in 1 patient [Figure 4, A]), and in single cells in 4 patients with a predominant pericentral location. Kupffer cells were activated in all patients and showed nodular proliferation in 70%. Cholestasis with canalicular bile plugs was found in 7 patients. Portal changes were present in 9 patients and included a mild

to moderate lymphocytic infiltrate, mild nuclear pleomorphism of cholangiocytes, and ductular proliferation with portal or incomplete septal fibrosis.

### Kidneys

The most frequent findings were alterations of the proximal tubules ranging from swelling of the tubular epithelium to necrosis and regenerating changes with flattened tubular epithelium (Figure 4, B). Focally, the tubules were filled with proteinaceous masses. Benign nephrosclerosis was found in all patients and nodular glomerulosclerosis (Kimmelstiel-Wilson syndrome) in 4 patients, of whom 3 had type 2 diabetes mellitus.

### Other Organs

The hilar and posterior mediastinal lymph nodes were enlarged and anthracotic in all cases, but histologically, they showed lymphocyte depletion with complete absence of germinal centers (Figure 4, C). This was associated with dilation of sinuses and vessels and partially with bleeding. The spleen showed white pulp



atrophy due to lymphocyte depletion in 10 patients. In addition, areas of hemorrhage with acute or chronic congestion were noted, the latter with fibrosis. The submandibular glands showed a mild to moderate degree of lipomatosis. The thyroid was normal in 8 patients; 3 had nodular goiter. The adrenal cortex, in particular the zona fasciculata, was hyperplastic in 6 patients (86%), of whom 2 showed a slightly nodular pattern (Figure 4, D). The bone marrow showed normal hemopoiesis, with a reactive lymphocytic infiltrate in 1 patient. The brain was analyzed in 1 patient only and showed atrophy and arteriosclerotic changes but no acute alterations.

### Microbiological Findings

Results of PCR are shown in Appendix Table 2 (available at Annals.org). Testing detected SARS-CoV-2 RNA on the pharyngeal swabs from 10 patients and on the bronchial system swabs from all patients. In addition, SARS-CoV-2 RNA was found in 1 patient on a swab from the colon mucosa; on 2 other swabs from the colon, the assay was inconclusive owing to assay interference by inhibitors. No SARS-CoV-2 RNA was found in bile obtained from the gallbladder in 4 patients.

### DISCUSSION

Autopsy rapidly regains its importance when novel diseases arise, but access may be limited during a pandemic (20). In this study, we performed autopsies on 11 of 48 deceased patients with COVID-19, 10 of whom were randomly selected over 5 weeks, and we systematically analyzed the pathologic findings in correlation with the clinical features. The pathologic findings showed a peculiar pattern of distribution, which predominantly affected the lungs but also involved the kidneys, the liver, and the lymphatic system.

Human cells are infected by SARS-CoV-2 through angiotensin-converting enzyme-2 (ACE-2) receptors, which are localized in such cell types as alveolar epithelium, renal tubular epithelium, hepatocytes, biliary epithelium, and enterocytes (25-27). A similar mechanism was proposed for SARS-1, which could be detected particularly in lungs, kidneys, and the gastrointestinal tract (28). Of note, the pattern of pathologic changes found in our study includes profound acute changes in lung and kidney but not in the gastrointestinal tract and the heart, which is similar to the findings of SARS-1

**Figure 4.** Other involved organs.



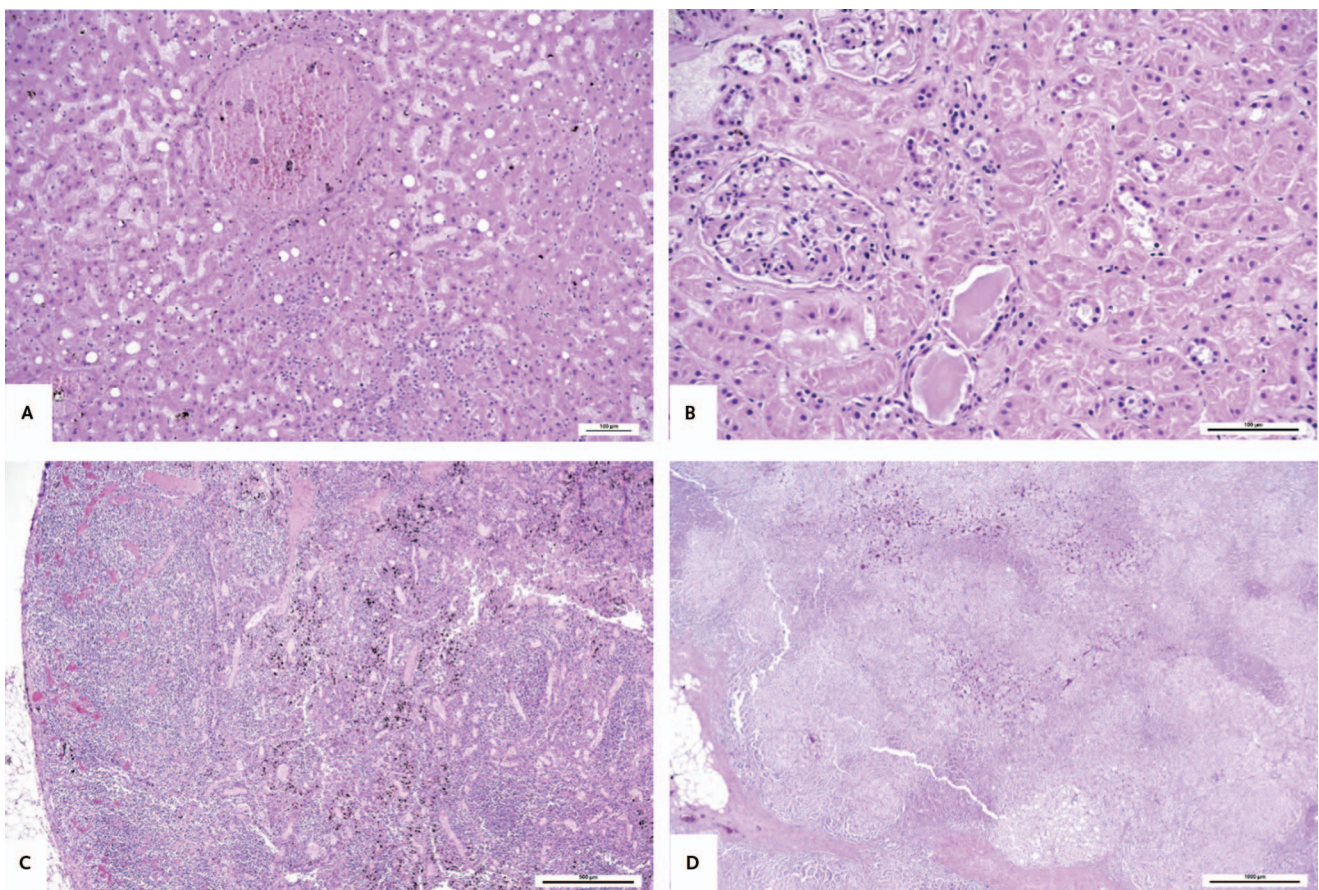

A. Thrombosis of a central vein with focal necrosis of liver cells at 6 hours. Macrovesicular steatosis and focal canalicular bile plugs (original magnification,  $\times 100$ ). B. Acute tubular injury showing necrosis and regeneration of the proximal tubules. Some tubules contain proteinaceous material (original magnification,  $\times 200$ ). C. Lymphocyte depletion of a hilar lymph node, with absence of germinal centers and dilated vessels and sinuses (original magnification,  $\times 40$ ). D. The same patient showed adrenocortical hyperplasia with a nodular pattern (original magnification,  $\times 20$ ). Hematoxylin-eosin staining.

studies. Moreover, it is important to distinguish acute pathologic changes (attributed to COVID-19) from chronic underlying changes (potentially predisposing to a fatal course of COVID-19) and nonspecific secondary changes related to hypotension or sepsis.

A major acute pathologic finding was bilateral diffuse alveolar damage (DAD), characterized by alveolar edema, hyaline membranes, and proliferation of pneumocytes and fibroblasts in a heterogeneous distribution. This pattern of reaction of the alveolar system can be caused by various pathogenic agents, such as hypoxia; toxic inhalants; drugs; and infection, including with such viruses as SARS-1 (29). Early changes of DAD were recently reported for COVID-19 (16, 17). Notably, the most striking and unexpected finding was the obstruction of pulmonary arteries by thrombotic material present at both the macroscopic and microscopic level in all cases. In most of the cases, this key finding was associated with lung parenchymal bleeding and hemorrhagic infarction. Pulmonary infarction was complicated by bronchopneumonia in almost one half of the cases, although it was mostly focal. It is very likely that emphysema, which was found in all patients to some degree, may have aggravated the course of COVID-19. Of note, the combination of both alveolar and vascular changes could explain the rapid and sometimes unpredictable clinical deterioration seen in some severe COVID-19 cases (14).

The key finding of thrombosis in small to mid-sized pulmonary arteries was unexpected. On the basis of the occurrence of this finding in all patients, we assume that these thrombotic events were disease-related and were the immediate cause of death, through acute pulmonary hypertension and cessation of pulmonary circulation. Notably, pulmonary thrombosis and thromboembolisms have been reported from autopsies of patients with SARS-1 (29), but until now, not of patients with COVID-19 (15, 19). A recent autopsy study by Wichmann and colleagues (30) reported a high incidence of venous thrombosis and found pulmonary embolism as the cause of death in one third of the cases. However, we consider our findings to be caused by thrombosis rather than by thromboembolism, because most vessels were completely occluded by thrombotic material and small arteries were involved, with a diameter less than 1 mm. Our observation became apparent only by careful and systematic dissection of the formalin-fixed lungs and subsequent histologic examination of numerous samples, which might not have been performed by other researchers. Notably, pulmonary microthrombosis was observed in all cases in Wichmann and colleagues' study (30).

However, the mechanisms leading to pulmonary arterial thrombosis and coagulopathy in COVID-19 are not yet completely understood. There appears to be a causal relationship with the inflammatory and reparative processes involving DAD, because thrombi are frequently detected in small pulmonary arteries, most likely secondary to endothelial damage (31). The endothelial damage could also be related to direct viral infection of the endothelial cells, which express ACE-2

receptors, or to a host response, as recently proposed (32). Furthermore, the alveolar fibrin deposition in DAD may affect the delicate local balance of fibrinolysis and coagulation (33). A combination of alveolar and endothelial damage of smaller vessels may be followed by microvascular pulmonary thrombosis, which could then extend to larger vessels. Microthrombi in small pulmonary arterioles have been reported in recent COVID-19 cases, but large-vessel involvement has so far been only reported in rare cases diagnosed radiologically by using CT angiography (13, 34, 35). Elevated D-dimer levels greater than 2500 µg/L were determined to detect all patients with pulmonary embolism and might be a valuable selection criterion for CT angiography to detect thrombosis of segmental or subsegmental pulmonary arteries, leading to efficient treatment (36). Recently, "MicroCLOTS" (microvascular COVID-19 lung vessels obstructive thromboinflammatory syndrome) was proposed as a new name for severe pulmonary COVID-19, but this term does not acknowledge the clinically important feature of mid-sized and larger pulmonary vessel involvement revealed by our study, with all hemodynamic and respiratory consequences (37).

Patients with severe COVID-19 can develop COVID-19-associated coagulopathy (CAC), with features of both disseminated intravascular coagulation and thrombotic microangiopathy, resulting in widespread microvascular thrombosis that may involve the liver (as in 1 of our patients) and consumption of coagulation factors (38). Moreover, antiphospholipid antibodies (not tested in our patients) may also contribute to CAC (39). Recent data suggest that abnormal coagulation variables are associated with poor prognosis in patients with COVID-19 pneumonia, whereas anticoagulant treatment is associated with decreased mortality (40, 41). Notably, our patients experienced thrombosis despite prophylactic anticoagulant treatment.

Chronic organ changes of the kidneys and the liver may have contributed to fatal outcomes. These were related to preexisting arteriosclerosis and arterial hypertension and included benign nephrosclerosis; diabetes mellitus type 2; and metabolic disorders, such as nodular glomerulosclerosis and hepatic steatosis with and without fibrosis and ductular proliferation. In contrast to previous reports, severe obesity was not characteristic in our cohort (42). Acute renal tubular injury, which was also reported with SARS-1, seems to be related to hypoxia and causal for terminal renal failure rather than viral induced through the high expression of ACE-2 receptors in the epithelium of the tubules (25, 28). Acute hepatocyte necrosis as well as cholestasis should be more likely attributed to hypoxia or sepsis, also caused by central vein thrombosis and systemic inflammation rather than to a direct viral effect (43). As in the systemic inflammatory response syndrome and sepsis, liver involvement (frequently seen in our patients) could have an independent prognostic role by altering the secretion of acute phase reactant, cytokines or other inflammatory mediators, and coagulation factors and could subsequently contribute to thrombo-

sis of subsegmental and segmental pulmonary arteries (44, 45).

The intestine was not altered in our patients, although we detected viral RNA in a swab from normal colonic mucosa. Focal pancreatic involvement appeared without clinical symptoms in about one third of our cases. The frequent depletion of lymphocytes in lymph nodes and spleen as reported in SARS-1 concurs with lymphopenia and may be similar to that in SARS-1, caused by at least in part by increased endogenous secretion of cortisol through the hypothalamic-pituitary-adrenal axis, associated with hyperplasia of the adrenal cortex (29, 46).

In conclusion, the lungs can be considered the major target organ of severe COVID-19, reacting with DAD and affected by thrombosis in subsegmental and segmental pulmonary arteries. The combination of both of these phenomena could explain the rapid clinical deterioration in severe COVID-19 and may call for more proactive expansion of current anticoagulation strategies that also consider therapeutic doses or even thrombolytic therapy (47-49). Subsequently, these severe pulmonary changes seem to lead to multiorgan failure involving especially the kidneys and, less frequently, the liver. Strict thrombosis prophylaxis, close laboratory and imaging studies, and early anticoagulant therapy for suspected cases of pulmonary arterial thrombosis or venous thromboembolism should be considered. Further studies are needed to confirm these findings and to unravel the detailed mechanisms involved in this broad spectrum of organ damage caused by SARS-CoV-2.

From Hospital Graz II, Academic Teaching Hospital of the Medical University of Graz, Graz, Austria (K.S., P.Z., N.K., C.K., U.B.), and Institute of Pathology, School of Medicine, Johannes Kepler University, Linz, Austria (S.F.L.); Hospital Graz II, Academic Teaching Hospital of the Medical University of Graz, Graz, Austria; Diagnostic & Research Institute of Hygiene, Microbiology and Environmental Medicine, Medical University of Graz, Graz, Austria (H.H.K.); Institute of Hospital Hygiene and Microbiology, Styrian Hospital Corporation, Graz, Austria (K.V.); and Medical University of Vienna, Vienna, Austria (M.T.).

**Acknowledgment:** The authors thank Mr. Helmut Adler for his diligent autopsy assistance and Mrs. Stephanie Rinner and her biomedical analyst team for their skilled laboratory work. Above all, they dedicate this study to all fellow physicians and nurses fighting for the lives of their patients with COVID-19.

**Disclosures:** Dr. Lax reports personal fees from Roche, AstraZeneca, Novartis, and Biogena outside the submitted work. Dr. Koelblinger reports personal fees from CSL Behring and Eumedics outside the submitted work. Dr. Trauner reports personal fees from BiomX, Boehringer Ingelheim, Genfit, Novartis, and Regulus; grants, personal fees, and other from Falk; grants, personal fees, and other from Gilead and Intercept; other from AbbVie and Shire; and grants from Cymabay and Takeda outside the submitted work. Authors not named here have disclosed no conflicts of interest. Disclosures can also be viewed at [www.acponline.org/authors/icmje/ConflictOfInterestForms.do?msNum=M20-2566](http://www.acponline.org/authors/icmje/ConflictOfInterestForms.do?msNum=M20-2566).

**Reproducible Research Statement:** Study protocol and statistical code: Not available. Data set: Available from Dr. Lax (e-mail, [sigurd.lax@kages.at](mailto:sigurd.lax@kages.at) or [sigurd.lax@jku.at](mailto:sigurd.lax@jku.at)) on reasonable request.

**Corresponding Author:** Sigurd F. Lax, MD, PhD, Department of Pathology, Hospital Graz II, Goestingstrasse 22, AT-8020 Graz, and Institute of Pathology and Molecular Pathology, Johannes Kepler University, Huemerstrasse 3-5, AT-4020 Linz, Austria; e-mail, [sigurd.lax@kages.at](mailto:sigurd.lax@kages.at) or [sigurd.lax@jku.at](mailto:sigurd.lax@jku.at).

Current author addresses and author contributions are available at [Annals.org](http://Annals.org).

## References

- Cunningham CO, Diaz C, Slawek DE. COVID-19: the worst days of our careers. *Ann Intern Med*. 2020. [PMID: 32282870] doi:10.7326/M20-1715
- Zhou P, Yang XL, Wang XG, et al. A pneumonia outbreak associated with a new coronavirus of probable bat origin. *Nature*. 2020; 579:270-273. [PMID: 32015507] doi:10.1038/s41586-020-2012-7
- Zhu N, Zhang D, Wang W, et al; China Novel Coronavirus Investigating and Research Team. A novel coronavirus from patients with pneumonia in China, 2019. *N Engl J Med*. 2020;382:727-733. [PMID: 31978945] doi:10.1056/NEJMoa2001017
- Jin X, Lian JS, Hu JH, et al. Epidemiological, clinical and virological characteristics of 74 cases of coronavirus-infected disease 2019 (COVID-19) with gastrointestinal symptoms. *Gut*. 2020;69:1002-1009. [PMID: 32213556] doi:10.1136/gutjnl-2020-320926
- Lin L, Jiang X, Zhang Z, et al. Gastrointestinal symptoms of 95 cases with SARS-CoV-2 infection. *Gut*. 2020;69:997-1001. [PMID: 32241899] doi:10.1136/gutjnl-2020-321013
- Mao L, Jin H, Wang M, et al. Neurologic manifestations of hospitalized patients with coronavirus disease 2019 in Wuhan, China. *JAMA Neurol*. 2020. [PMID: 32275288] doi:10.1001/jamaneurol.2020.1127
- Zhang Y, Zheng L, Liu L, et al. Liver impairment in COVID-19 patients: a retrospective analysis of 115 cases from a single centre in Wuhan city, China. *Liver Int*. 2020. [PMID: 32239796] doi:10.1111/liv.14455
- Zou L, Ruan F, Huang M, et al. SARS-CoV-2 viral load in upper respiratory specimens of infected patients [Letter]. *N Engl J Med*. 2020;382:1177-1179. [PMID: 32074444] doi:10.1056/NEJMc2001737
- Matheny Antommara AH, Gibb TS, McGuire AL, et al; for a Task Force of the Association of Bioethics Program Directors. Ventilator triage policies during the COVID-19 pandemic at U.S. hospitals associated with members of the Association of Bioethics Program Directors. *Ann Intern Med*. 2020. [PMID: 32330224] doi:10.7326/M20-1738
- Wu C, Chen X, Cai Y, et al. Risk factors associated with acute respiratory distress syndrome and death in patients with coronavirus disease 2019 pneumonia in Wuhan, China. *JAMA Intern Med*. 2020. [PMID: 32167524] doi:10.1001/jamainternmed.2020.0994
- Phua J, Weng L, Ling L, et al; Asian Critical Care Clinical Trials Group. Intensive care management of coronavirus disease 2019 (COVID-19): challenges and recommendations. *Lancet Respir Med*. 2020;8:506-517. [PMID: 32272080] doi:10.1016/S2213-2600(20)30161-2
- Wolf MS, Serper M, Opsasnick L, et al. Awareness, attitudes, and actions related to COVID-19 among adults with chronic conditions at the onset of the U.S. outbreak: a cross-sectional survey. *Ann Intern Med*. 2020. [PMID: 32271861] doi:10.7326/M20-1239
- Xie Y, Wang X, Yang P, et al. COVID-19 complicated by acute pulmonary embolism. *Radiol Cardiothorac Imaging*. 2020. doi:10.1148/ryct.2020200067
- Zhou F, Yu T, Du R, et al. Clinical course and risk factors for mortality of adult inpatients with COVID-19 in Wuhan, China: a ret-

- rospective cohort study. *Lancet*. 2020;395:1054-1062. [PMID: 32171076] doi:10.1016/S0140-6736(20)30566-3
15. Barton LM, Duval EJ, Stroberg E, et al. COVID-19 autopsies, Oklahoma, USA. *Am J Clin Pathol*. 2020;153:725-733. [PMID: 32275742] doi:10.1093/ajcp/aqaa062
  16. Tian S, Hu W, Niu L, et al. Pulmonary pathology of early-phase 2019 novel coronavirus (COVID-19) pneumonia in two patients with lung cancer. *J Thorac Oncol*. 2020;15:700-704. [PMID: 32114094] doi:10.1016/j.jtho.2020.02.010
  17. Xu Z, Shi L, Wang Y, et al. Pathological findings of COVID-19 associated with acute respiratory distress syndrome. *Lancet Respir Med*. 2020;8:420-422. [PMID: 32085846] doi:10.1016/S2213-2600(20)30076-X
  18. Zhang H, Zhou P, Wei Y, et al. Histopathologic changes and SARS-CoV-2 immunostaining in the lung of a patient with COVID-19 [Letter]. *Ann Intern Med*. 2020;172:629-632. [PMID: 32163542] doi:10.7326/M20-0533
  19. Tian S, Xiong Y, Liu H, et al. Pathological study of the 2019 novel coronavirus disease (COVID-19) through postmortem core biopsies. *Mod Pathol*. 2020. [PMID: 32291399] doi:10.1038/s41379-020-0536-x
  20. Nicholls JM, Poon LL, Lee KC, et al. Lung pathology of fatal severe acute respiratory syndrome. *Lancet*. 2003;361:1773-8. [PMID: 12781536]
  21. Sanders JM, Monogue ML, Jodlowski TZ, et al. Pharmacologic treatments for coronavirus disease 2019 (COVID-19): a review. *JAMA*. 2020. [PMID: 32282022] doi:10.1001/jama.2020.6019
  22. Pfeferle S, Reucher S, Nörz D, et al. Evaluation of a quantitative RT-PCR assay for the detection of the emerging coronavirus SARS-CoV-2 using a high throughput system. *Euro Surveill*. 2020;25. [PMID: 32156329] doi:10.2807/1560-7917.ES.2020.25.9.2000152
  23. Poljak M, Korva M, Knap Gašper N, et al. Clinical evaluation of the cobas SARS-CoV-2 test and a diagnostic platform switch during 48 hours in the midst of the COVID-19 pandemic. *J Clin Microbiol*. 2020. [PMID: 32277022] doi:10.1128/JCM.00599-20
  24. Sverzellati N, Kuhnigk JM, Furla S, et al. CT-based weight assessment of lung lobes: comparison with ex vivo measurements. *Diagn Interv Radiol*. 2013;19:355-9. [PMID: 23748036] doi:10.5152/dir.2013.149
  25. Harmer D, Gilbert M, Borman R, et al. Quantitative mRNA expression profiling of ACE 2, a novel homologue of angiotensin converting enzyme. *FEBS Lett*. 2002;532:107-10. [PMID: 12459472]
  26. Hoffmann M, Kleine-Weber H, Schroeder S, et al. SARS-CoV-2 cell entry depends on ACE2 and TMPRSS2 and is blocked by a clinically proven protease inhibitor. *Cell*. 2020;181:271-280.e8. [PMID: 32142651] doi:10.1016/j.cell.2020.02.052
  27. Lu R, Zhao X, Li J, et al. Genomic characterisation and epidemiology of 2019 novel coronavirus: implications for virus origins and receptor binding. *Lancet*. 2020;395:565-574. [PMID: 32007145] doi:10.1016/S0140-6736(20)30251-8
  28. Ding Y, He L, Zhang Q, et al. Organ distribution of severe acute respiratory syndrome (SARS) associated coronavirus (SARS-CoV) in SARS patients: implications for pathogenesis and virus transmission pathways. *J Pathol*. 2004;203:622-30. [PMID: 15141376]
  29. Chong PY, Chui P, Ling AE, et al. Analysis of deaths during the severe acute respiratory syndrome (SARS) epidemic in Singapore: challenges in determining a SARS diagnosis. *Arch Pathol Lab Med*. 2004;128:195-204. [PMID: 14736283]
  30. Wichmann D, Sperhake JP, Lütgehetmann M, et al. Autopsy findings and venous thromboembolism in patients with COVID-19: a prospective cohort study. *Ann Intern Med*. 2020. [PMID: 32374815] doi:10.7326/M20-2003
  31. Tomaszewski JF Jr, Davies P, Boggis C, et al. The pulmonary vascular lesions of the adult respiratory distress syndrome. *Am J Pathol*. 1983;112:112-26. [PMID: 6859225]
  32. Varga Z, Flammer AJ, Steiger P, et al. Endothelial cell infection and endotheliitis in COVID-19 [Letter]. *Lancet*. 2020;395:1417-1418. [PMID: 32325026] doi:10.1016/S0140-6736(20)30937-5
  33. Idell S. Coagulation, fibrinolysis, and fibrin deposition in acute lung injury. *Crit Care Med*. 2003;31:S213-20. [PMID: 12682443]
  34. Dolhnikoff M, Duarte-Neto AN, de Almeida Monteiro RA, et al. Pathological evidence of pulmonary thrombotic phenomena in severe COVID-19 [Letter]. *J Thromb Haemost*. 2020. [PMID: 32294295] doi:10.1111/jth.14844
  35. Grillet F, Behr J, Calame P, et al. Acute pulmonary embolism associated with COVID-19 pneumonia detected by pulmonary CT angiography. *Radiology*. 2020:201544. [PMID: 32324103] doi:10.1148/radiol.2020201544
  36. Leonard-Lorant I, Delabranche X, Severac F, et al. Acute pulmonary embolism in COVID-19 patients on CT angiography and relationship to D-dimer levels. *Radiology*. 2020:201561. [PMID: 32324102] doi:10.1148/radiol.2020201561
  37. Ciceri F, Beretta L, Scandroglio AM, et al. Microvascular COVID-19 lung vessels obstructive thromboinflammatory syndrome (MicroCLOTS): an atypical acute respiratory distress syndrome working hypothesis. *Crit Care Resusc*. 2020. [PMID: 32294809]
  38. Thachil J, Tang N, Gando S, et al. ISTH interim guidance on recognition and management of coagulopathy in COVID-19. *J Thromb Haemost*. 2020;18:1023-1026. [PMID: 32338827] doi:10.1111/jth.14810
  39. Zhang Y, Xiao M, Zhang S, et al. Coagulopathy and antiphospholipid antibodies in patients with Covid-19 [Letter]. *N Engl J Med*. 2020;382:e38. [PMID: 32268022] doi:10.1056/NEJMc2007575
  40. Tang N, Bai H, Chen X, et al. Anticoagulant treatment is associated with decreased mortality in severe coronavirus disease 2019 patients with coagulopathy. *J Thromb Haemost*. 2020;18:1094-1099. [PMID: 32220112] doi:10.1111/jth.14817
  41. Tang N, Li D, Wang X, et al. Abnormal coagulation parameters are associated with poor prognosis in patients with novel coronavirus pneumonia. *J Thromb Haemost*. 2020;18:844-847. [PMID: 32073213] doi:10.1111/jth.14768
  42. Simonnet A, Chetboun M, Poissy J, et al; Lille Intensive Care COVID-19 and Obesity study group. High prevalence of obesity in severe acute respiratory syndrome coronavirus-2 (SARS-CoV-2) requiring invasive mechanical ventilation. *Obesity (Silver Spring)*. 2020. [PMID: 32271993] doi:10.1002/oby.22831
  43. Horvatits T, Drolz A, Trauner M, et al. Liver injury and failure in critical illness. *Hepatology*. 2019;70:2204-2215. [PMID: 31215660] doi:10.1002/hep.30824
  44. Jiang X, Coffee M, Bari A, et al. Towards an artificial intelligence framework for data-driven prediction of coronavirus clinical severity. *CMC: Computers, Materials & Continua*. 2020;63:537-51. doi:10.32604/cmc.2020.010691
  45. Sun J, Aghemo A, Forner A, et al. COVID-19 and liver disease. *Liver Int*. 2020. [PMID: 32251539] doi:10.1111/liv.14470
  46. Panesar NS. What caused lymphopenia in SARS and how reliable is the lymphokine status in glucocorticoid-treated patients? *Med Hypotheses*. 2008;71:298-301. [PMID: 18448259] doi:10.1016/j.mehy.2008.03.019
  47. Barrett CD, Moore HB, Yaffe MB, et al. ISTH interim guidance on recognition and management of coagulopathy in COVID-19: a comment [Letter]. *J Thromb Haemost*. 2020. [PMID: 32302462] doi:10.1111/jth.14860
  48. Bikdeli B, Madhavan MV, Jimenez D, et al. COVID-19 and thrombotic or thromboembolic disease: implications for prevention, anti-thrombotic therapy, and follow-up. *J Am Coll Cardiol*. 2020. [PMID: 32311448] doi:10.1016/j.jacc.2020.04.031
  49. Wang J, Hajizadeh N, Moore EE, et al. Tissue plasminogen activator (tPA) treatment for COVID-19 associated acute respiratory distress syndrome (ARDS): a case series. *J Thromb Haemost*. 2020. [PMID: 32267998] doi:10.1111/jth.14828

**Current Author Addresses:** Drs. Lax, Skok, and Bargfrieder: Department of Pathology, Hospital Graz II, Goestingstrasse 22, AT-8020 Graz, Austria.

Drs. Zechner and Kaufmann: Department of Internal Medicine, Hospital Graz II, Academic Teaching Hospital of the Medical University of Graz, Goestingstrasse 22, AT-8020 Graz, Austria.

Dr. Kessler: Diagnostic & Research Institute of Hygiene, Microbiology and Environmental Medicine, Medical University of Graz, Neue Stiftingtalstrasse 6, AT-8010 Graz, Austria.

Dr. Koelblinger: Department of Anesthesiology, Hospital Graz II, Academic Teaching Hospital of the Medical University of Graz, Goestingstrasse 22, AT-8020 Graz, Austria.

Dr. Vander: Institute of Hospital Hygiene and Microbiology, Styrian Hospital Corporation, Stiftingtalstrasse 14, AT-8010 Graz, Austria.

Dr. Trauner: Division of Gastroenterology and Hepatology with Intensive Care 13H1, Department of Internal Medicine III, Vienna General Hospital, Medical University of Vienna, Waehringerguertel 18-20, AT-1090 Vienna, Austria.

**Author Contributions:** Conception and design: S.F. Lax, K. Skok, M. Trauner.

Analysis and interpretation of the data: S.F. Lax, K. Skok, P.M. Zechner, H.H. Kessler, N. Kaufmann, C. Koelblinger, K. Vander, U. Bargfrieder, M. Trauner.

Drafting of the article: S.F. Lax, K. Skok, M. Trauner.

Critical revision for important intellectual content: S.F. Lax, P.M. Zechner, M. Trauner.

Final approval of the article: S.F. Lax, K. Skok, P.M. Zechner, H.H. Kessler, N. Kaufmann, C. Koelblinger, K. Vander, U. Bargfrieder, M. Trauner.

Provision of study materials or patients: S.F. Lax, K. Vander.

Administrative, technical, or logistic support: S.F. Lax, K. Skok, P.M. Zechner, H.H. Kessler.

Collection and assembly of data: S.F. Lax, K. Skok, P.M. Zechner, N. Kaufmann, C. Koelblinger, U. Bargfrieder, M. Trauner.

**Appendix Table 1. Use of Concomitant and COVID-19-Related Medications**

Medication	Patient and Hospital Setting					
	1	2	3	4	5	6
	COVID-19 Ward	COVID-19 Ward	COVID-19 Ward	COVID-19 Ward	ICU	COVID-19 Ward
Anticoagulants	0	Enoxaparin, 40 mg	Rivaroxaban, 15 mg*	Enoxaparin, 40 mg	Enoxaparin, 40 mg	Enoxaparin, 20 mg
Antiplatelet agents	Acetylsalicylic acid, 100 mg*†; clopidogrel, 75 mg	Clopidogrel, 75 mg*	Acetylsalicylic acid, 100 mg*	Acetylsalicylic acid, 100 mg*	Acetylsalicylic acid, 100 mg*	Acetylsalicylic acid, 100 mg*
Antipyretics	Metamizole, paracetamol	Metamizole	Metamizole,* paracetamol,* prednisolone*	Metamizole*	0	Paracetamol, metamizole*
Antibiotics and other antimicrobial agents	Piperacillin-tazobactam	None	Clarithromycin, piperacillin-tazobactam	Moxifloxacin	Amoxicillin-clavulanic acid,* clarithromycin,* piperacillin-tazobactam, azithromycin, meropenem, hydroxychloroquine	Ceftriaxone
ACE inhibitors or AT <sub>1</sub> -receptor antagonists	Valsartan-hydrochlorothiazide (combination)*	None	Lisinopril*	Imidapril*	None	Amlodipine-valsartan (combination)*
Other relevant comedication	Atorvastatin,* allopurinol*† bisoprolol,* furosemide, ipratropium bromide-salbutamol, esomeprazole,* L-thyroxine,* insulin lispro*† L-dopa,* mirtazapine,* triazolam	Simvastatin,* allopurinol,* amlodipine,* pantoprazole,* silibinin, tamsulosin,* trazodone,* venlafaxine*	Amlodipine,* hydrochlorothiazide,* pantoprazole,* L-thyroxine,* vitamin D,* donepezil,* duloxetine,* morphine, fentanyl*	Simvastatin, allopurinol,* furosemide,* vitamin B complex,* tamsulosin,* simeticone, pregabalin*†	Carvedilol*† furosemide, OM-85*† pantoprazole, midazolam, cis-atracurium, ketamine, sufentanil, norepinephrine	Simvastatin,* allopurinol,* furosemide,* pantoprazole,* tamsulosin,* vitamin D,* alprazolam, hydromorphone*

ACE = angiotensin-converting enzyme; COVID-19 = coronavirus disease 2019; ICU = intensive care unit.

\* Received preadmission.

† Discontinued at admission.

**Appendix Table 1—Continued**

Medication	Patient and Hospital Setting					n/N
	7	8	9	10	11	
	COVID-19 Ward	COVID-19 Ward	COVID-19 Ward	COVID-19 Ward	ICU	
Anticoagulants	Enoxaparin, 40 mg*	Enoxaparin, 40 mg	Enoxaparin, 40 mg	Enoxaparin, 40 mg	Enoxaparin, 4-80 mg	10/11 (2/11)*
Antiplatelet agents	Acetylsalicylic acid, 100 mg*	None	None	None	7/11 (7/11)*	
Antipyretics	None	None	Paracetamol, metamizole	None	Paracetamol	7/11(3/11)*
Antibiotics and other antimicrobial agents	Ceftriaxone	Amoxicillin-clavulanic acid	Amoxicillin-clavulanic acid, erythromycin, meropenem, caspofungin, anidulafungin, hydroxychloroquine	9/11 (2/11)*		
ACE inhibitors or AT <sub>1</sub> -receptor antagonists	None	Lisinopril-hydrochlorothiazide (combination)*	None	Ramipril*	None	6/11 (6/11)*
Other relevant comedication	Amlodipine, carvedilol,* esomeprazole*† metformin, lorazepam, risperidone	Amlodipine,* carvedilol,* linagliptin,* metformin,* L-thyroxine,* pantoprazole,* rilmenidine,* oxazepam,* venlafaxine,* trazodone,*zinc	L-thyroxine,* donepezil,* levomepromazine,* lorazepam,* olanzapine,* quetiapine*	Allopurinol*† donepezil,* risperidone,* morphine, zinc, vitamin C	Amlodipine,*† bisoprolol, esmolol, clonidine, furosemide, xipamide, metoclopramide, mometasone, insulin, midazolam, ketamine, propofol, rocuronium, sufentanil, dobutamine, zinc	

**Appendix Table 2. Postmortem Microbiology: Results of Polymerase Chain Reaction Assay for SARS-CoV-2**

Variable	Patient											Tested Positive, n/N
	1	2	3	4	5	6	7	8	9	10	11	
Time of swab after death, h	64	55	56	39	26	79	28	36	79	45	94	–
Location of swab												
Throat	Positive	Negative	Positive	Positive	Positive	Positive	Positive	Positive	Positive	Positive	Positive	10/11
Right bronchus	NA	Positive	Positive	Positive	Positive	Positive	Positive	Positive	Positive	Positive	Positive	10/10
Left bronchus	Positive	NA	Positive	Positive	Positive	Positive	Positive	Positive	Positive	Positive	Positive	10/10
Gallbladder	NA	NA	NA	Negative	NA	Negative	Negative	Negative	NA	NA	NA	0/3
Colon	NA	NA	NA	NA	NA	NA	NA	NA	Inhibited*	Inhibited*	Positive	1/3

NA = not assessed; SARS-CoV-2 = severe acute respiratory syndrome coronavirus 2.

\* Failure of detection of internal control owing to interference with inhibitors (such as bile, salts, feces, complex polysaccharides).