## Current Journal of Neurology

### **Neurological Images**

Curr J Neurol 2021; 20(2): 118-9

# Imaging highlights of anterior spinal cord infarction: Owl's eye sign

Received: 03 Dec. 2020 Accepted: 25 Jan. 2021

Kiran Kumar Ramineni<sup>1</sup>, Sai Satish Kandraju<sup>1</sup>, Ravi Kanth Jakkani<sup>2</sup>, Surender Alwala<sup>2</sup>

<sup>1</sup> Department of Neurology, Yashoda Superspeciality Hospital, Malakpet, Hyderabad, India

<sup>2</sup> Department of Radiology, Yashoda Superspeciality Hospital, Malakpet, Hyderabad, India

#### **Keywords**

Magnetic Resonance Imaging; Spinal Cord; Infarction; Acute Myelopathy; Diffusion; Restriction

A 31-year-old man without any premorbid illness was brought to the emergency department with the history of acute onset weakness of all four limbs with urinary retention following lifting of heavy weight above shoulder level. He had neck pain, upper backache, and deficits reached nadir in less than one hour of onset.

Neurological examination revealed flaccid quadriparesis with grade 0 power in both lower limbs and grade 3 in upper limbs. Sensory level was observed over upper chest with impaired pin prick and temperature, and normal proprioception and vibration. Cardiovascular system and other general examination was unremarkable.

Magnetic resonance imaging (MRI) of spine revealed features of spinal cord infarction in anterior spinal cord extending from C6 to D4. Sagittal diffusion weighted and apparent diffusion coefficient (ADC) sequences showed diffusion restriction (Figure 1, A and B). Corresponding axial images revealed hyperintensity with restricted diffusion in the anterior spinal cord depicting Owl's eye sign (Figure 1, C and D). Short Tau Inversion Recovery (STIR) sequence sagittal and axial (Figure 1, E and F) images revealed subtle hyperintensity.

Extensive etiological work-ups including prothrombotic profile, cardiac evaluation, and cerebrospinal fluid analysis was normal. Fasting lipid profile revealed dyslipidemia. In addition to good supportive care, he received deep vein thrombosis prophylaxis, ecosprin 150 mg daily, and atorvastatin 80 mg daily, as well as physiotherapy. Spinal cord infarction is an uncommon cause of acute myelopathy with significant morbidity. Among spontaneous spinal cord infarctions, the majority are idiopathic.<sup>1</sup> History of preceding weight lifting makes the possibility of fibrocartilaginous embolism or arterial dissection more likely. Hyperacute onset, pain at onset, anterior central pattern, owl's eye sign on MRI, vertebral body infarction, diffusion restriction without enhancement on contrast, and normal

**How to cite this article:** Ramineni KK, Kandraju SS, Jakkani RK, Alwala S. Imaging highlights of anterior spinal cord infarction: Owl's eye sign. Curr J Neurol 2021; 20(2): 118-9.

Corresponding Author: Ravi Kanth Jakkani Email: ravikanthjakkani@gmail.com

Copyright © 2021 Iranian Neurological Association, and Tehran University of Medical Sciences Published by Tehran University of Medical Sciences

This work is licensed under a Creative Commons Attribution-NonCommercial 4.0 international license (http://creativecommons.org/licenses/by-nc/4.0/). Non-commercial purposes uses of the work are permitted, provided the original work is properly cited.

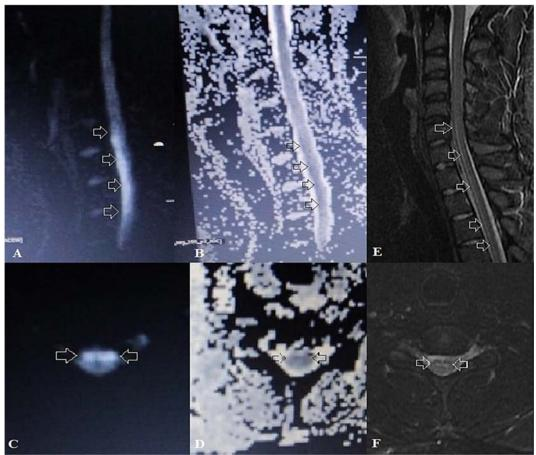

**Figure 1.** Magnetic resonance imaging (MRI) spine sagittal, diffusion weighted (A), and apparent diffusion coefficient (ADC) (B) sequences show long segment signal change in anterior spinal cord extending from C6 to D4 level with restricted diffusion. Corresponding axial images (C and D) depict diffusion restriction in anterior horns of spinal cord suggesting owl's eye sign. Sagittal and axial short tau inversion recovery (STIR) (E and F) images show subtle hyperintensity.

cerebrospinal fluid (CSF) cell count makes spinal cord infarction more likely than demyelination.<sup>2</sup>

Owl's eye sign and pencil-like T2 hyperintensities are described in anterior spinal artery syndrome; however, they are not very specific or mandatory for the diagnosis.<sup>1,3</sup> Rarely, in slowly progressive disorders like flail arm syndrome, owl's eye sign is observed, too.<sup>4</sup> In conjunction with typical clinical features, these classical imaging findings help in timely diagnosis of spinal cord infarction.

#### **Conflict of Interests**

The authors declare no conflict of interest in this study.

#### Acknowledgments

None.

#### References

- Zalewski NL, Rabinstein AA, Krecke KN, Brown RD, Wijdicks EFM, Weinshenker BG, et al. Characteristics of spontaneous spinal cord infarction and proposed diagnostic criteria. JAMA Neurol 2019; 76(1): 56-63.
- 2. Hsu JL, Cheng MY, Liao MF, Hsu HC, Weng YC, Chang KH, et al. A

comparison between spinal cord infarction and neuromyelitis optica spectrum disorders: Clinical and MRI studies. Sci Rep 2019; 9(1): 7435.

 Vargas MI, Gariani J, Sztajzel R, Barnaure-Nachbar I, Delattre BM, Lovblad KO, et al. Spinal cord ischemia: Practical imaging tips, pearls, and pitfalls. AJNR Am J Neuroradiol 2015; 36(5): 825-30.

 Kumar S, Mehta VK, Shukla R. Owl's eye sign: A rare neuroimaging finding in flail arm syndrome. Neurology 2015; 84(14): 1500.