

RESEARCH

Open Access

Glial cells in familial amyloidotic polyneuropathy

N?dia Pereira Gon?alves^{1,2}, Susete Costelha¹ and Maria Jo?o Saraiva^{1,2*}

Abstract

Introduction: Transthyretin V30M mutation is the most common variant leading to Familial Amyloidotic Polyneuropathy. In this genetic disorder, Transthyretin accumulates preferentially in the extracellular matrix of peripheral and autonomic nervous systems leading to cell death and dysfunction. Thus, knowledge regarding important biological systems for Transthyretin clearance might unravel novel insights into Familial Amyloidotic Polyneuropathy pathophysiology. Herein, our aim was to evaluate the ability of glial cells from peripheral and autonomic nervous systems in Transthyretin uptake and degradation. We assessed the role of glial cells in Familial Amyloidotic Polyneuropathy pathogenesis with real-time polymerase chain reaction, immunohistochemistry, interference RNA and confocal microscopy.

Results: Histological examination revealed that Schwann cells and satellite cells, from an Familial Amyloidotic Polyneuropathy mouse model, internalize and degrade non-fibrillar Transthyretin. Immunohistochemical studies of human nerve biopsies from V30M patients and disease controls showed intracellular Transthyretin immunoreactivity in Schwann cells, corroborating animal data. Additionally, we found Transthyretin expression in colon of this Familial Amyloidotic Polyneuropathy mouse model, probably being synthesized by satellite cells of the myenteric plexus.

Conclusions: Glial cells from the peripheral and autonomic nervous systems are able to internalize Transthyretin. Overall, these findings bring to light the closest relationship between Transthyretin burden and clearance from the nervous system extracellular milieu.

Keywords: Transthyretin, Internalization, Glial cells, Familial amyloidotic polyneuropathy, Peripheral nervous system, Myenteric plexus

Introduction

Familial Amyloidotic Polyneuropathy (FAP) is a rare but fulminant and life-threatening neurodegenerative disorder. Approximately ten thousand patients are affected worldwide with endemic foci in Portugal, Japan and Sweden [1]. Major neuropathological and neurochemical hallmarks of this autosomal dominant hereditary disease included extracellular accumulation of mutated transthyretin (TTR) aggregates and amyloid fibers, particularly in autonomic and peripheral nervous systems (ANS and PNS, respectively), leading to sensorimotor, motor and autonomic neuropathy [2].

Transthyretin is a tetramer of identical subunits of 127 amino acid residues each [3]. It is primarily synthesized by the liver and the choroid plexus of the brain [4,5] and functions as a protein carrier for thyroxin and retinol

[6,7]. More than 100 single point TTR mutations have been discovered, being the exchange of a methionine for a valine at position 30 (V30M) the most common in FAP [8]. TTR is mainly produced by the liver as a monomer that assembles into a tetramer and is efficiently secreted. This process occurs in most FAP associated mutations, including carriers of the V30M mutation [9]. Particular high amyloidogenic mutations, such as the L12P associated with leptomeningeal amyloidosis, form intracellular aggregates that are transported into liver lysosomes [10] and thus these mutants are poorly secreted. Contrarily to other TTR amyloidoses, L12P cases present liver TTR deposition [11].

The original amyloid cascade hypothesis proposed that circulating TTR dissociation into non-native monomers is a determining step for misfolding. Thus, monomers with low conformational stability self-assemble forming non-fibrillar oligomers, protofibrils and mature amyloid fibers [12,13] that accumulate in the extracellular matrix of the gastrointestinal tract, skin, heart, kidney and PNS [14].

* Correspondence: mjsaraiv@ibmc.up.pt

¹Molecular Neurobiology, Instituto de Biologia Molecular e Celular - IBMC, Rua do Campo Alegre 823, Porto 4150-180, Portugal

²Instituto de Ci?ncias Biom?dicas de Abel Salazar (ICBAS), Universidade do Porto, Porto 4050-313, Portugal

A particular feature of FAP is organ and tissue tropism for TTR deposition. The mechanistic and functional principles that underlie this fact are not fully understood. Hence, converging evidence revealed the importance of a dynamic balance between formation and clearance of extracellular deposited TTR [15,16]. Cellular uptake of soluble TTR by hepatocytes, mouse embryonic fibroblasts, yolk sac cells and sensory neurons, was previously demonstrated *in vitro* [17-19]. More recently, intracellular material has been observed in fibroblasts and macrophages, through analysis of skin biopsies from FAP patients and TTR transgenic mice [20].

Since important target tissues of TTR load belong to the ANS and PNS, the aim of the present study was to investigate TTR localization in tissues and cells of these systems. To perform this work we take advantage of human nerve biopsies and tissues from a well-established FAP mouse model, carrying the human *TTR V30M* gene.

We analyzed *TTR* expression in the peripheral nerve of the FAP mouse model using real-time polymerase chain reaction (qPCR) analysis and determined the subcellular localization of TTR in satellite cells from mice dorsal root ganglia (DRG) and Schwann cells (SC). SC from patients and control subjects were also evaluated, through confocal double immunofluorescence. An interference RNA (RNAi) approach was used to study TTR expression/internalization by satellite cells from the myenteric plexus.

Materials and methods

Ethics statement

All mouse protocols followed the European Union Directive (2010/63/EU) and were previously approved by the Institutional and National General Veterinarian Board ethical committees. Human tissue biopsy was performed after informed consent and approval from the Ethics Committee of the Hospital Geral de Santo António (Porto, Portugal), following the declaration of Helsinki.

Human samples

Archival sural nerve biopsy samples obtained from FAP V30M patients ($n = 4$) and normal disease control subjects ($n = 4$) were previously characterized, after informed consent, for TTR and amyloid deposition, with immunohistochemistry and Congo red staining, respectively. Samples were kindly provided by the Hospital Geral de Santo António (Porto, Portugal). FAP samples analyzed in this study presented TTR amyloid deposition. Disease control patients were near-relatives of FAP patients who ultimately turned out not to have mutations in TTR. This material was obtained as part of the clinical diagnosis and evaluation of polyneuropathy, before the current use of less invasive methods, as previously described [21].

Animals

Six months transgenic mice for human *TTR V30M*, in the 129/Sv and endogenous *Ttr* null background, heterozygous for the heat shock factor-1 (*Hsf-1*), here designated as Hsf/V30M [22], were used for the experiments. Although not presenting amyloid fibers in PNS or ANS, non-fibrillar TTR material is widespread in the extracellular milieu of these systems at 6 months of age. Additionally, 6 months-old *Ttr* wild-type (WT) and TTR knockout (KO) mice [23], in a 129/Sv background were used as controls. Animals were housed in a controlled-temperature room, maintained under a 12 h light/dark cycle, with water and food *ad libitum* and euthanized with a lethal injection of a premixed solution containing ketamine (75 mg/kg) and medetomidine (1 mg/kg).

Liver TTR silencing *in vivo* with RNAi

For *TTR*-silencing studies, TTR or control siRNA (vehicle) were formulated into a lipid nanoparticle delivery system [24]. Five months-old Hsf/V30M mice were injected in the tail vein with human TTR siRNA ($n = 6$), at a concentration of 1 mg/kg. Untreated age-matched controls received vehicle intravenously ($n = 6$). One injection per week was performed during 4 weeks and animals were sacrificed 48 h after the last injection. Liver and colon were divided and collected to 10% formalin and frozen at -80°C .

Messenger RNA (mRNA) isolation, complementary DNA (cDNA) synthesis and real-time quantitative polymerase chain reaction (qPCR)

Liver and colon mRNA ($n = 6$ per group Hsf/V30M; $n = 5$ WT) was isolated using phenol extraction (Invitrogen, Carlsbad, CA, USA). Sciatic nerve from Hsf/V30M mice was dissected free from surrounding tissue ($n = 5$) and mRNA extraction performed using RNeasy Mini columns (Qiagen, Gaithersburg, MD, USA). cDNA was synthesized with the SuperScript double-stranded cDNA Kit (Invitrogen). The quality of extracted RNA was assessed with Experion RNA StdSens Analysis Kit (Bio-Rad, Hercules, CA, USA); qPCR was performed in duplicates using iQ Syber Green Super Mix (Bio-Rad) and reactions were run on an Bio-Rad iQ5 software.

Primer sequences were designed using Beacon Designer 8 (Premier Biosoft, Palo Alto, CA, USA) for *TTR* (Forward: 5-ATTCTTGGCAGGATGGCTTC-3, Reverse: 5-CAGAGGACACTTGGATTACC-3); *Ttr* (Forward: 5-AGCCCTTGCCTCTGGGAAGAC-3, Reverse: 5-TGCGATGGTGTAGTGGCGATGG-3); glyceraldehyde 3-phosphate dehydrogenase (*Gapdh*) (Forward: 5-GCCTTC CGTGTTCCTACC-3, Reverse: 5-AGAGTGGGAGTTG CTGTTG-3) and *18S* (Forward: 5-AAATCAGTTATG GTTCCTTTGGTC-3, Reverse: 5-GCTCTAGAATTACC

ACAGTTATCCAA-3). Differential expression was determined by the $2^{-\Delta\Delta CT}$ method.

Immunohistochemistry

Liver and colon from animals subjected to TTR siRNA treatment and respective controls were excised, post-fixed in 10% formalin, embedded in paraffin and cut longitudinally at 3 μ m. Colon from WT and KO mice was used as controls ($n = 4$). Histoclear (National Diagnostics, Atlanta, GA, USA) was used to deparaffinate sections that were thereafter hydrated in a descent alcohol series. Endogenous peroxidase activity was inhibited with 3% hydrogen peroxide in methanol and sections were blocked with 10% fetal bovine serum and 0.5% Triton x-100, in phosphate buffer saline. Primary antibodies against human TTR (1:600, rabbit polyclonal, DAKO, Glostrup, Denmark) and mouse Ttr (1:1500, rabbit polyclonal, Q-Biogen llkirch Cedex, France) were used. After incubation with secondary antibody (anti-rabbit IgG, 1:200, Vector, Burlingame, CA, USA), slides were incubated with avidin-biotin-peroxidase complex (ABC Elite, Vector) and visualized using 3,3'-diaminobenzidine as a chromogen.

Immunofluorescent double labeling

For double immunofluorescence analyses, sciatic nerve, DRG and colon from Hsf/V30M animals were excised and processed as described above. Human sural nerve biopsies were also used. Rabbit polyclonal anti-human TTR (1:100, DAKO), sheep polyclonal anti-human TTR (1:100, Abcam, Cambridge, UK), mouse monoclonal anti-heparan sulfate proteoglycans (1:100, Amsbio, Tokyo, Japan), goat polyclonal anti-Octamer transcription factor 6 (Oct-6, 1:25, Santa Cruz Biotechnology, Santa Cruz, CA, USA), rabbit polyclonal anti-S100 (1:100, DAKO), rabbit polyclonal anti-early endosome antigen 1 (EEA1, 1:100, Sigma-Aldrich, St. Louis, MO, USA) and mouse monoclonal anti-lysosomal-associated membrane protein 1 (Lamp1, 1:75, Abcam) were used as primary antibodies. Secondary antibodies included donkey anti-rabbit Alexa Fluor 488, donkey anti-goat Alexa Fluor 568, donkey anti-sheep Alexa Fluor 488, goat anti-rabbit Alexa Fluor 568, goat anti-mouse Alexa Fluor 568 and 488 (1:1,000 Molecular Probes, Oregon, USA). Slides were mounted with Vectashield containing 4,6-diamino-2-phenylindole (DAPI) (Vector) and visualized in a laser scanning Confocal Microscope Leica TCS SP5 II (Leica Microsystems, Heidelberg, Germany).

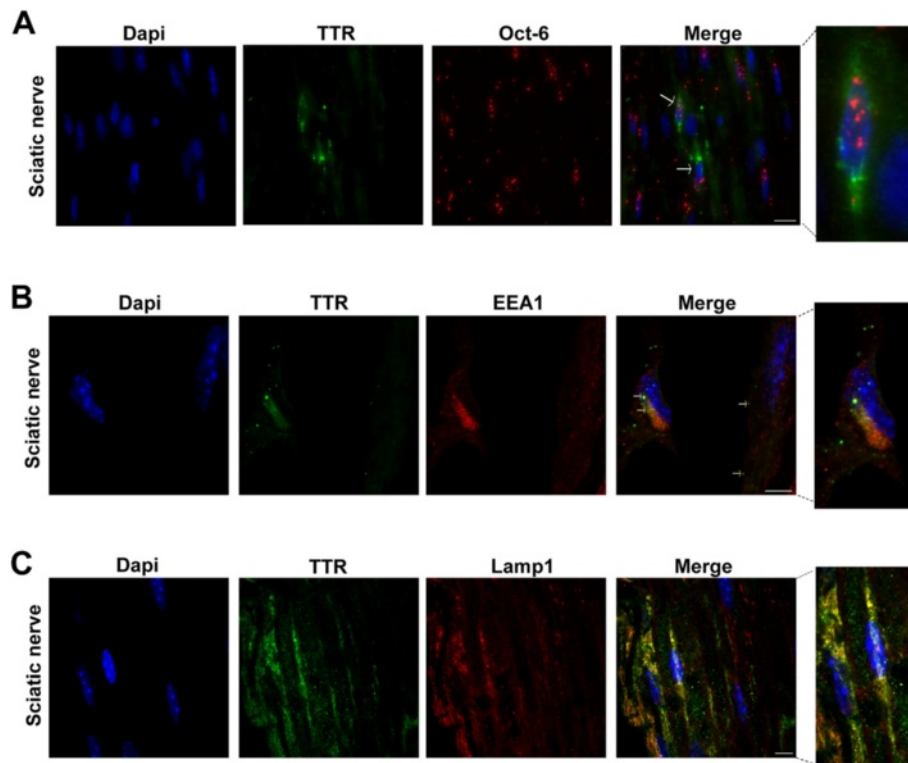

Figure 1 SC express and internalize TTR in the Hsf/V30M FAP mouse model. **A**) Representative picture of double immunofluorescence between TTR (green) and Oct-6 (red) in Hsf/V30M nerves, demonstrating TTR intracellular staining in SC (arrows). Superposition of the labels, with DAPI (blue), is shown (merge, $n = 4$). Scale bar 10 μ m. **B**) Double immunofluorescence of TTR (green) and EEA1 (red) demonstrating colocalization between the 2 proteins in SC of Hsf/V30M mice (arrows). Scale bar 5 μ m. **C**) Confocal representative image of a sciatic nerve section stained with anti-TTR antibody (green) and a lysosome marker (Lamp1; red). Colocalization between both markers was noticed in yellow; scale bar 5 μ m.

TTR-immunopositive SC in human sural nerve biopsies were detected by merged images with anti-TTR antibody and a SC marker (Oct-6). The number of TTR-immunopositive SC in each group was calculated as an average of 5 visual fields ($447.63 \mu\text{m} \times 335.40 \mu\text{m}$) per sample ($n = 4$ per group) at an original magnification of 20x, in a Axio Imager (Zeiss, Hertfordshire, UK).

Statistical analysis

Two or three groups comparison was performed with Student T-test or One-way ANOVA, respectively. For One-way ANOVA, Bonferroni was used as the post test. Data are expressed as mean values standard error of the mean (SEM) and p -values of less than 0.05 were considered to be significant ($p^* < 0.05$, $p^{**} < 0.01$ and $p^{***} < 0.001$).

Results

Non-fibrillar TTR is produced and degraded by Schwann cells in the FAP mouse model Hsf/V30M

Expression of *TTR* by SC of sciatic nerve in a mouse model carrying the TTR V30M mutation but missing TTR deposition in the PNS and ANS was previously described [25]. Thus, we questioned whether this feature is recapitulated in an FAP mouse model deficient for the *Hsf-1* (*Hsf/V30M*). In this model, non-fibrillar TTR deposition is

widespread along the gastrointestinal tract since the first month of age. Furthermore regarding the nervous system, TTR deposits are found in the extracellular matrix of sciatic nerve, DRG and parasympathetic ganglia approximately at 6 months of age [22]. For this reason, animals with 6 months-old were chosen for subsequent analyses.

Using qPCR, *TTR* expression by the sciatic nerve of *Hsf/V30M* mice was found (61.7 units ratio of *TTR* mRNA and *Gapdh* mRNA 16.2 SEM). With double immunofluorescence between TTR and Oct-6, a SC marker, TTR intracellular staining in these cells was noticed (Figure 1A, arrows), suggesting them as the primary source of *TTR* in nerve, in accordance with previous results from other FAP mouse models [25,26].

To localize TTR within SC, additional studies were performed using double immunofluorescence between TTR and a marker for early endosome antigen 1 (EEA1). Looking for cells previously stained with Oct-6, consecutive cross-sectional images revealed that indeed SC presented intracellular punctuate material, visible in higher magnification, that colocalize with EEA1 (Figure 1B, arrows). Further labeling with TTR and Lamp1 demonstrated colocalization of V30M TTR with lysosomes (Figure 1C), indicating that SC, might also be important for TTR clearance.

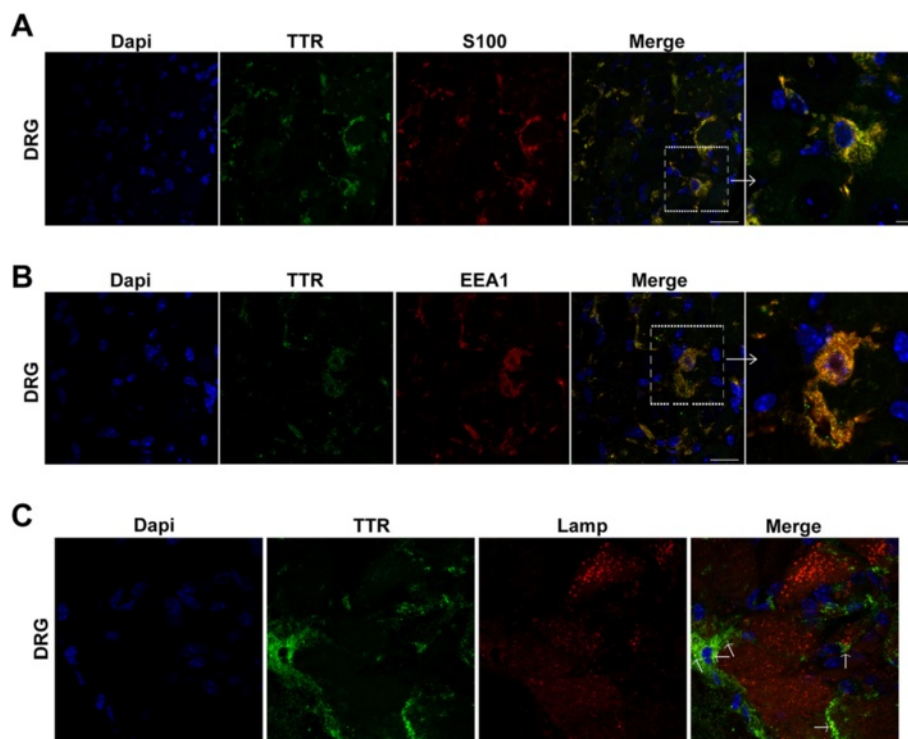

Figure 2 Glial cells from DRG internalize TTR, in a mouse model of FAP. **A)** Double immunofluorescence of TTR (green) and S100 (red), a marker for glial cells, in DRG of *Hsf/V30M* mice, showing TTR localized inside satellite cells. Scale bar 20 μm ; higher magnification 5 μm . **B)** TTR colocalizing with EEA1 in satellite cells from DRG of *Hsf/V30M* animals. Scale bar 20 μm ; higher magnification 5 μm . **C)** Representative confocal image demonstrating colocalization between TTR (green) and lysosomes (Lamp1; red) in satellite cells from DRG (arrows). Scale bar 8 μm .

Non-fibrillar TTR is internalized by glial cells of sensory ganglia

Data reported so far indicate that SC, besides being a source of *TTR* might also be important for TTR clearance in the sciatic nerve. We next investigated TTR immunoreactive glial cells from DRG of Hsf/V30M mice. In fact, with double immunofluorescence between TTR and S100, TTR intracellular staining was found in glial cells of DRG (possible satellite cells; Figure 2A). Since it was previously shown that *TTR* is not synthesized by cells of DRG [27] and in this work we found colocalization of TTR with EEA1 (Figure 2B), we hypothesized that satellite cells have an active role in TTR internalization. Moreover, we found TTR signal partially colocalized with lysosomes (Figure 2C);

therefore we can conclude that these cells participate in TTR clearance in this animal model.

Intracellular TTR in human Schwann cells

It was previously found that TTR fibril extracts contain heparan sulfate proteoglycans [28,29]. Thus, we started by characterizing TTR deposits on sural nerve biopsies from FAP patients regarding this glycosaminoglycan. As illustrated in merged panel of Figure 3A, heparan sulfate colocalized with TTR deposits, demonstrating that heparan sulfate is present in TTR deposits as co-localized molecules. Following the previous results with the FAP mouse model, we wondered if intracellular TTR could also be observed in nerves from FAP patients. To address this

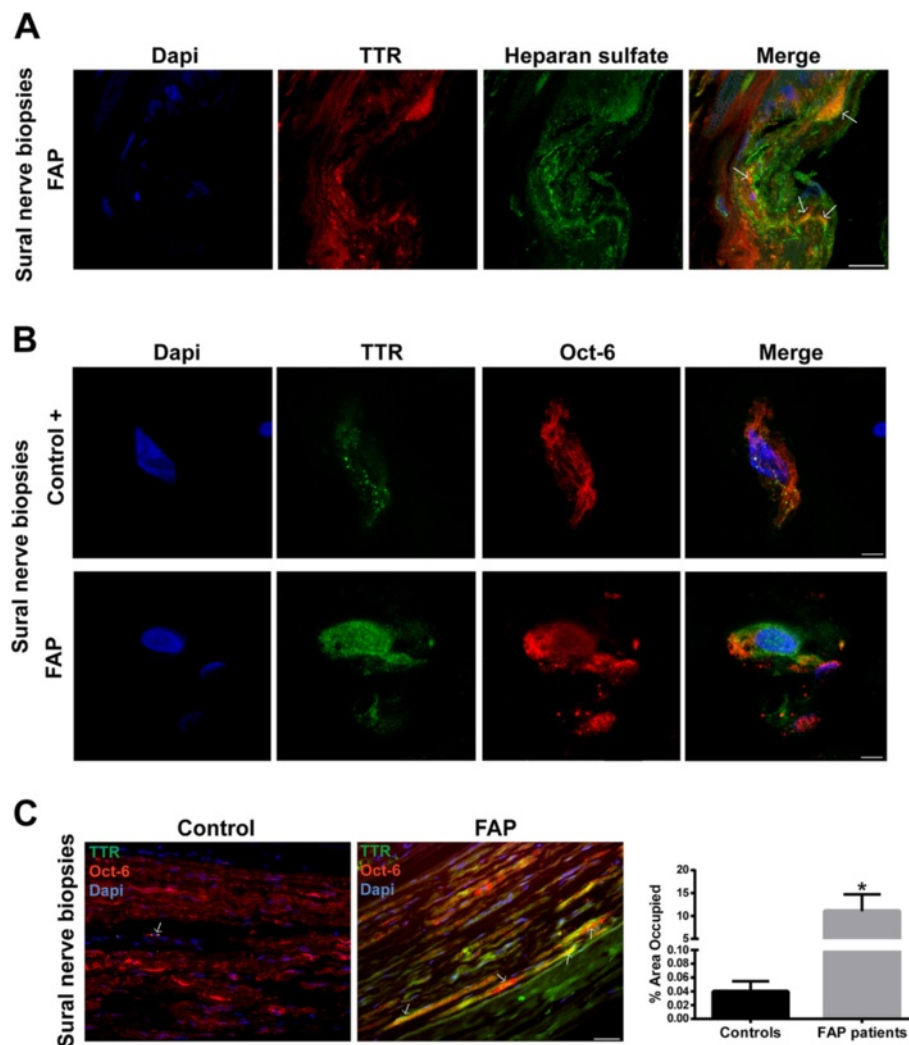

Figure 3 Intracellular TTR in SC of human nerve biopsies. **A)** Representative photomicrographs obtained with confocal microscopy showing colocalization (yellow and orange in merged panel) between TTR (red) and heparan sulfate (green) in sural nerve biopsies from FAP patients. Scale bar 15 μm . **B)** Representative images from double immunofluorescence between TTR (green) and Oct-6 (red) in sural nerve biopsies from disease control individuals and FAP patients, demonstrating TTR intracellular staining in SC. Superposition of the labels, with DAPI (blue), is shown (merge, $n = 4$). Scale bar 4 μm . **C)** Low magnification images from longitudinal sections of human sural nerves showing colocalization between TTR and Oct-6 (arrows); scale bar 40 μm . Chart represents quantification of TTR positive SC, related to total SC in nerve sections. Results are presented as means \pm SEM ($p^* < 0.05$).

issue, we also used sural nerve biopsies from normal individuals (disease free) as controls. In disease control individuals, the majority of SC were negative for WT TTR intracellular staining; surprisingly, few positive cells presented WT TTR immunoreactive punctuate material (Figure 3B, top panel, and 3C), suggesting that SC might have an important role for uptake and degradation of WT TTR reaching the nerve through the blood stream. In FAP carriers, some SC had generalized V30M TTR intracellular staining (Figure 3B, bottom panel, and 3C) and the percentage of TTR positive SC was significantly higher than for disease control patients (Figure 3C). TTR colocalization with EEA1 was observed in both cases (Figure 4A, arrows), corroborating the notion that punctuate intracellular material arise from TTR internalization and not from cell synthesis. Colocalization between TTR and lysosomes was scarce (Figure 4B, arrow), most likely related to sample storage and processing.

Intracellular TTR in satellite cells from the myenteric plexus

In FAP disease, ANS is severely affected by TTR deposition ultimately leading to bladder dysfunction, diarrhea, malabsorption and motility disturbances [14]. Thus, we questioned whether satellite cells from the myenteric plexus may also be able to internalize TTR in FAP. By histological analysis of Hsf/V30M mice colon, non-fibrillar TTR

immunostaining was found in Auerbach plexus (myenteric plexus) especially inside smaller cells surrounding the nerve cell bodies (compatible with satellite cells), in contrast with WT and TTR KO animals that were negative for TTR (Figure 5A). Following these results, we performed double immunofluorescence between TTR and S100 in colon sections of Hsf/V30M animals. Colocalization between the two proteins was observed (Figure 5B). Since the TTR staining present in these cells partially colocalized with EEA1 (Figure 5C, arrows) and Lamp1 (Figure 5D, arrows), it is reasonable to suggest that satellite cells have an important role in non-fibrillar TTR uptake and internalization. However, we could not discard the possibility of *TTR* synthesis by these cells of myenteric plexus, especially when *TTR* production in colon was already previously suggested [30]. To address this question we treated 5 months-old Hsf/V30M mice with TTR siRNA, to inhibit TTR deposition in the gastrointestinal tract. With this treatment we were able to silence 92% *TTR* expression by the liver (Figure 6A and B), avoiding TTR circulation in plasma and burden in tissues, as previously described [31]. Nevertheless, TTR immunostaining in satellite cells from myenteric plexus was equally observed in animals treated with TTR siRNA or controls (vehicle treated mice) (Figure 6C). By qPCR we found *TTR* expression in colon of Hsf/V30M mice,

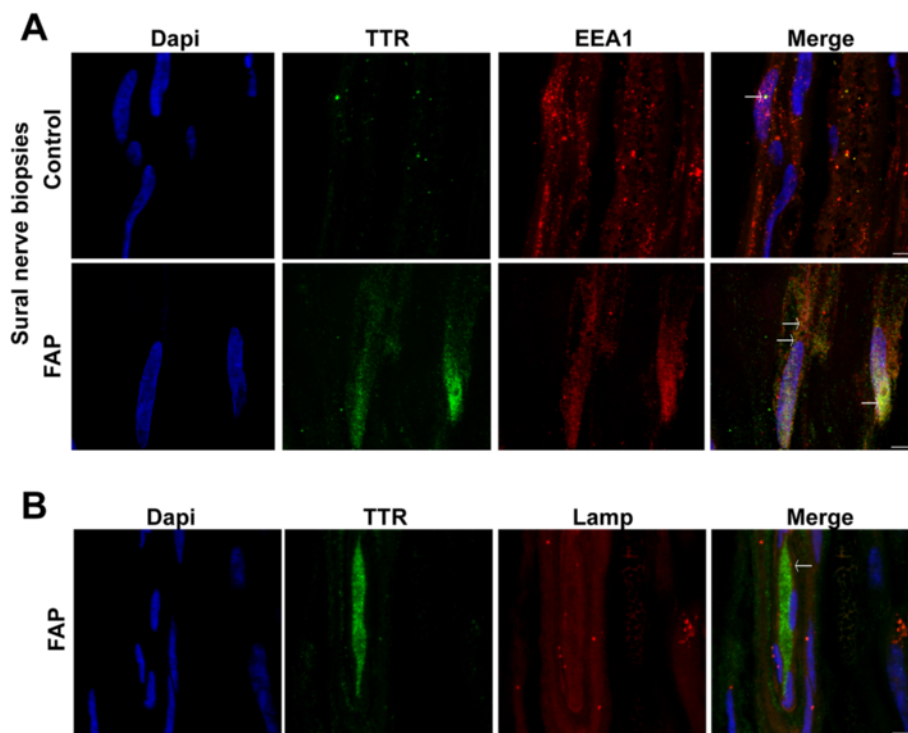

Figure 4 TTR is internalized by human SC. **A)** Double immunofluorescence of TTR (green) and EEA1 (red) showing colocalization spots between the 2 proteins in SC of FAP patients and normal control individuals (arrows). Scale bar 4 μ m. **B)** Confocal representative image showing scarce colocalization between TTR (green) and lysosomes (red). Scale bar 3 μ m.

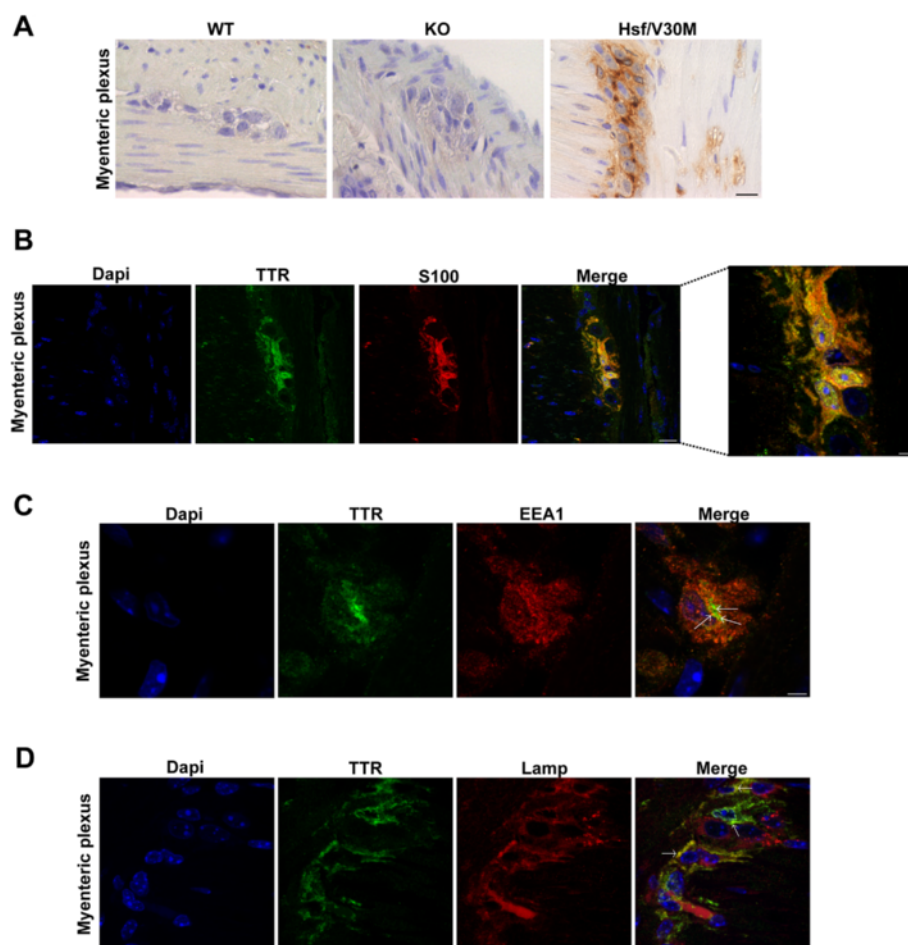

Figure 5 TTR is internalized by satellite cells from the myenteric plexus. A) TTR immunohistochemical staining on colon myenteric plexus from WT, TTR KO and Hsf/V30M animals. Scale bar 20 μm . **B)** Double immunofluorescence between TTR (green) and S100 (red), a satellite cell marker, showing TTR inside these cells. Scale bar 14 μm ; higher magnification 5 μm . **C)** Representative confocal image of myenteric plexus section showing a satellite cell with intracellular TTR staining (green) colocalizing with EEA1 (red) (arrows). Scale bar 4 μm . **D)** Confocal microscopy image with anti-TTR antibody (green) and lysosome marker (Lamp1; red). Nuclei stained blue with DAPI. Arrows indicate colocalization of TTR with lysosomes. Scale bar 5 μm .

with similar levels of relative expression between siRNA and vehicle treated mice (Figure 6D). Additionally, *Ttr* expression in colon from WT mice was considerably lower than in Hsf/V30M mice (Figure 6D). This, together with the fact that no TTR reactivity was found in satellite cells from myenteric plexus in WT mice, suggests that FAP colonic myenteric plexus might be able to synthesize and clear TTR.

Discussion

FAP is a peculiar form of neuropathy with clinical symptoms generally occurring in the second or third decade of life. However, a late-onset form of disease has also been described, affecting individuals over 50 years of age and characterized by low penetrance rate and different pathological presentations [32]. Sensory impairment, wasting and weakness results from neuronal and axonal loss

consequent to obliteration/dysfunction of small vessels supplying the nerve tissue, nerve fiber compression by TTR deposits or toxic effects of amyloid precursors [32,33]. Additionally, motor sensory type is often found in FAP, characterized by muscle atrophy with distal predominance and decreased motor conduction velocity [34].

In peripheral nerve, TTR deposits are predominantly found in the endoneurium, in close contact with SC and collagen fibrils [2]. Thus, an impairment of axon-SC interaction due to SC dysfunction might contribute to axonopathy. Similarly, in nervous ganglia, TTR deposition occurs in the stroma in close association to satellite cells [35-37]. Satellite cells covering sensory neurons are similar to the SC of peripheral nerve as they are both derived from the neural crest of the embryo during development [38]. They are known as glial supporting cells of the nervous system and have important roles on mechanical support to

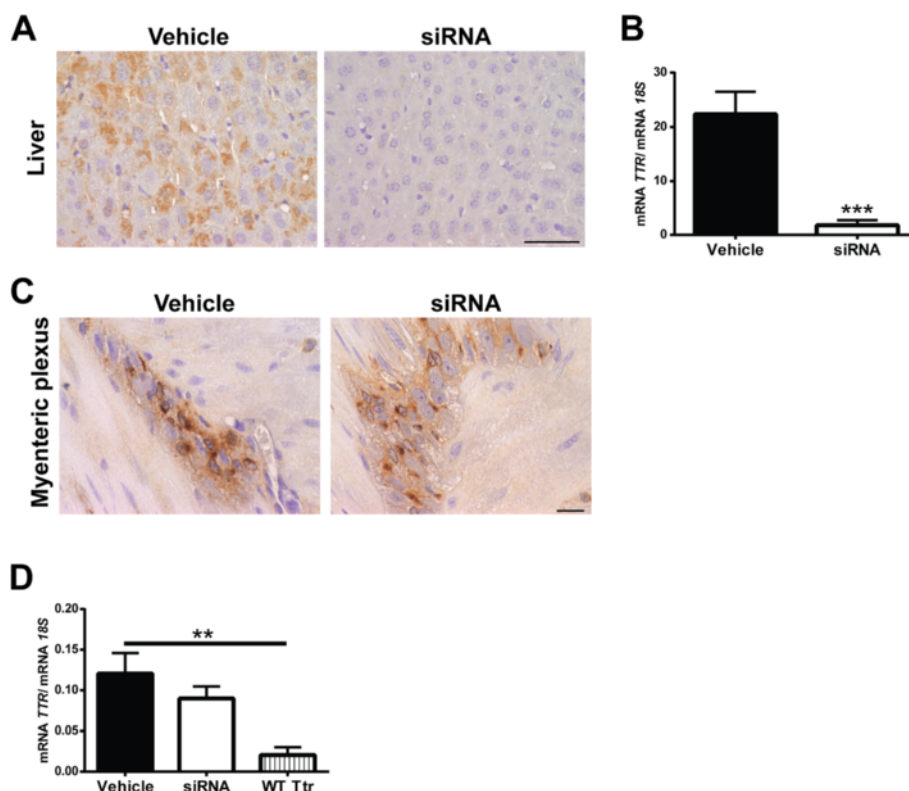

Figure 6 *TTR* is expressed by colon of the Hsf/V30M FAP mouse model. **A)** Photomicrographs illustrating *TTR* staining in liver of Hsf/V30M mice, treated with *TTR* siRNA or vehicle; scale bar 50 μ m. **B)** Histogram represents *TTR* mRNA levels in liver of Hsf/V30M mice treated with *TTR* siRNA as compared with control animals receiving only vehicle. Data was normalized using *18S* as the housekeeping gene ($p^{***} < 0.001$). **C)** Histological images of colonic myenteric plexus from Hsf/V30M mice treated with *TTR* siRNA as compared with vehicle treated animals. Scale bar 20 μ m. **D)** Histogram denoting *TTR* mRNA expression in colon from Hsf/V30M mice treated with vehicle or siRNA and *Ttr* mRNA from WT animals. Data was normalized using *18S* as the housekeeping gene ($p^{**} < 0.01$).

neurons, nutrients/oxygen supply and removal of cell debris [39]. *TTR* expression by glial cells of sensory neurons was previously suggested [40]. However, this hypothesis was later disputed and the results were attributed to *TTR* contamination by the meninges [27]. Recently, *TTR* gene expression by SC of peripheral nerve was reported [25]. Accordingly, in the present study, we also observed *TTR* expression in the peripheral nerve of Hsf/V30M mice, corroborating the previous data.

Glial cells regulate neurons microenvironment and appear to be actively engaged in the control of extracellular matrix composition [39]. Thus, several studies indicate the ability of these cells in the uptake of different substances [41-45]. Since *TTR* non-fibrillar deposits are found in the extracellular matrix in close association with glial cells, we decided to investigate whether these cells in sensory neurons and peripheral nerve might be important for *TTR* uptake *in vivo*. In fact we found immunoreactive *TTR* in satellite and SC, both in the Hsf/V30M transgenic model and in tissues from FAP patients. Occasionally, the observed intracellular *TTR* presented a punctate-like pattern, compatible with its presence within vesicles. Once in

the cell, endocytic vesicles are rapidly targeted to the early endosomes. Thus, despite the existence of numerous internalization routes, early endosomes are a focal point of the endocytic pathway [46,47]. EEA1 is a widely used marker for early endosomes due to its colocalization with the transferrin receptor [48]. In this work, *TTR* colocalization with EEA1 and a lysosome marker (Lamp1) in glial cells of peripheral nerve and sensory ganglia indicate internalization and consequent vesicular transport of *TTR* through early endosomes for degradation.

In Alzheimer's disease, $A\beta$ internalization by glia has been observed *in vitro* and *in vivo* [43,49] suggesting an important role for these cells in Alzheimer pathology. Nevertheless, exposure of glial cells to $A\beta$ aggregates could have detrimental consequences with upregulation of inflammatory mediators and nitric oxide, resulting in glia and neuron cell death [50].

Another striking feature of FAP is severe autonomic nervous dysfunction, affecting particularly the gastrointestinal tract [14,32]. Initial gastrointestinal symptoms are severe constipation alternating with periods of diarrhea, nausea and vomiting [51]. Evidence suggests that

environmental and genetic factors have impact on the clinical pattern of FAP [52]. For instance, in Japanese FAP patients no significant destruction of the enteric nervous system is observed [53] while Portuguese FAP patients present infiltration of amyloid material in the space between two adjacent ganglia, accompanied by different degrees of neuronal loss [54]. However, the mechanisms leading to neuron cell death remain poorly understood. Some factors that have been associated with the pathogenesis of gastrointestinal dysfunction are a depletion of neuroendocrine cells, such as serotonin, somatostatin or PYY immunoreactive cells [55], accumulation of advanced glycation end products [56], loss of interstitial cells of Cajal [57] and amyloid deposition in sympathetic ganglia [58]. Although amyloid deposits have not been found in the myenteric plexus of Hsf/V30M FAP mouse model, this was the first animal model presenting non-fibrillar TTR deposition in the autonomic nervous system of the GI tract [22]. Therefore, we next investigated whether satellite cells were able to internalize TTR, also in this system. TTR colocalization with EEA1 and lysosomes indicated that endocytic trafficking pathways are activated in satellite cells from the myenteric plexus of Hsf/V30M mice. Importantly, this is the first study showing *TTR* synthesis by the enteric tissue, in this FAP mouse model. Therefore, it is reasonable to suggest that satellite cells may also be synthesizing mutated *TTR* which in turn might contribute for the non-fibrillar TTR deposition. It would be interesting to confirm these results in biopsy colon specimens from FAP patients, however such specimens are very difficult to obtain since the conditions of these patients not often calls for colonoscopy.

Overall, the present study brings to light new insights into the FAP pathophysiology. Besides TTR endocytosis by fibroblasts demonstrated both *in vitro* and *in vivo* [20], TTR internalization *in vivo* by glial cells of peripheral nerve, sensory ganglia and myenteric plexus was here demonstrated. However, whether TTR uptake by these cells is neuroprotective or neurotoxic leading to glial and neuronal cell death with autonomic dysfunction needs further investigation. Furthermore, additional studies are needed to clarify the molecular mechanisms and signaling platforms involved in these particular systems.

Conclusions

The results presented in the current study confirm previous findings that *TTR* is expressed on peripheral nerve and colon, possibly by glial cells. SC and satellite cells from sciatic nerve, DRG and myenteric plexus are able to internalize and degrade TTR in the Hsf/V30M mouse model, contributing for TTR extracellular clearance. Additionally, TTR colocalization with EEA1 was found in SC from human patients, suggesting a dual role for these cells

in FAP. Therefore, an imbalance of this system might trigger or accelerate TTR aggregates deposition in target tissues. These novel data regarding the physiopathology of FAP might open new windows of action in the design of new therapeutic targets.

Abbreviations

ANS: Autonomic nervous system; DRG: Dorsal root ganglia; EEA1: Early endosome antigen-1; FAP: Familial amyloidotic polyneuropathy; Gapdh: Glyceraldehyde 3-phosphate dehydrogenase; Hsf-1: Heat shock factor 1; KO: Knockout; Lamp1: Lysosomal-associated membrane protein 1; PNS: Peripheral nervous system; qPCR: Real-time polymerase chain reaction; SC: Schwann cells; SEM: Standard error of the mean; TTR: Transthyretin; WT: Wild-type; RNAi: Interference RNA.

Competing interests

The authors declare that they have no competing interests.

Authors contributions

NPG performed confocal microscopy, immunohistochemistry, treatment with RNAi and statistical analysis. SC carried out the qPCR. MJS provided reagents and helped for interpretation of data. NPG and MJS performed study design and wrote the manuscript. All authors read and approved the final manuscript.

Acknowledgements

We would like to thank Paula Gonçaves from IBMC for paraffin tissue processing and Alnylam Pharmaceuticals (Boston) for the kind supply of siRNA reagents. This work was funded by FEDER funds through the Operational Competitiveness Program COMPETE and by National Funds through FCT Fundação para a Ciência e a Tecnologia under the project FCOMP-01-0124-FEDER-028406 (PTDC/BIM-MEC/0282/2012) and fellowship to NPG (SFRH/BD/74304/2010). The present work was sponsored by POPH/FSE QREN program and also financed by a grant from Cordex.

Received: 9 October 2014 Accepted: 8 December 2014

Published online: 18 December 2014

References

- Said G, Grippon S, Kirkpatrick P (2012) Tafamidis. *Nat Rev Drug Discov* 11:185–186
- Coimbra A, Andrade C (1971) Familial amyloid polyneuropathy: an electron microscope study of peripheral nerve in five cases. II. nerve fibril changes. *Brain* 94:207–212
- Blake CC, Geisow MJ, Oatley SJ, Rat B, Rat C (1978) Structure of prealbumin: secondary, tertiary and quaternary interactions determined by Fourier refinement at 1.8. *J Mol Biol* 121:339–356
- Aleshire SL, Bradley CA, Richardson LD, Parl FF (1983) Localization of human prealbumin in choroid plexus epithelium. *J Histochem Cytochem* 31:608–612
- Soprano DR, Herbert J, Soprano KJ, Schon EA, Goodman DS (1985) Demonstration of transthyretin mRNA in the brain and other extrahepatic tissues in the rat. *J Biol Chem* 260:11793–11798
- Kanai M, Raz A, Goodman DS (1968) Retinol-binding protein: the transport protein for vitamin A in human plasma. *J Clin Invest* 47:2025–2044
- Woeber KA, Ingbar SH (1968) The contribution of thyroxine-binding prealbumin to the binding of thyroxine in human serum, as assessed by immunoadsorption. *J Clin Invest* 47:1710–1721
- Saraiva MJ, Birken S, Costa PP, Goodman DS (1984) Amyloid fibril protein in familial amyloidotic polyneuropathy, Portuguese type. definition of molecular abnormality in transthyretin (prealbumin). *J Clin Invest* 74:104–119
- Sekijima Y, Wiseman RL, Matteson J, Hammarström P, Miller SR, Sawkar AR, Balch WE, Kelly JW (2005) The biological and chemical basis for tissue-selective amyloid disease. *Cell* 121:73–85
- Batista AR, Sena-Esteves M, Saraiva MJ (2013) Hepatic production of transthyretin L12P leads to intracellular lysosomal aggregates in a new somatic transgenic mouse model. *Biochim Biophys Acta* 1832:1183–1193
- Brett M, Persey MR, Reilly MM, Revesz T, Booth DR, Booth SE, Hawkins PN, Pepys MB, Morgan-Hughes JA (1999) Transthyretin Leu12Pro is associated with systemic, neuropathic and leptomeningeal amyloidosis. *Brain* 122:183–190

12. McCutchen SL, Lai Z, Mirov GJ, Kelly JW, Col'n W (1995) Comparison of lethal and nonlethal transthyretin variants and their relationship to amyloid disease. *Biochemistry* 34:13527-13536
13. Quintas A, Vaz DC, Cardoso I, Saraiva MJ, Brito RM (2001) Tetramer dissociation and monomer partial unfolding precedes protofibril formation in amyloidogenic transthyretin variants. *J Biol Chem* 276:27207-27213
14. Sousa MM, Saraiva MJ (2003) Neurodegeneration in familial amyloid polyneuropathy: from pathology to molecular signaling. *Prog Neurobiol* 71:385-400
15. Tsuchiya A, Yazaki M, Kametani F, Takei Y, Ikeda S (2008) Marked regression of abdominal fat amyloid in patients with familial amyloid polyneuropathy during long-term follow-up after liver transplantation. *Liver Transpl* 14:563-570
16. Tsuchiya-Suzuki A, Yazaki M, Kametani F, Sekijima Y, Ikeda S (2011) Wild-type transthyretin significantly contributes to the formation of amyloid fibrils in familial amyloid polyneuropathy patients with amyloidogenic transthyretin Val30Met. *Hum Pathol* 42:236-243
17. Sousa MM, Norden AG, Jacobsen C, Willnow TE, Christensen EI, Thakker RV, Verroust PJ, Moestrup SK, Saraiva MJ (2000) Evidence for the role of megalin in renal uptake of transthyretin. *J Biol Chem* 275:38176-38181
18. Sousa MM, Saraiva MJ (2001) Internalization of transthyretin: evidence of a novel yet unidentified receptor-associated protein (RAP)-sensitive receptor. *J Biol Chem* 276:14420-14425
19. Fleming CE, Mar FM, Franquinho F, Saraiva MJ, Sousa MM (2009) Transthyretin internalization by sensory neurons is megalin mediated and necessary for its neurotogenic activity. *J Neurosci* 29:3220-3232
20. Misumi Y, Ando Y, Goncalves NP, Saraiva MJ (2013) Fibroblasts endocytose and degrade transthyretin aggregates in transthyretin related amyloidosis. *Lab Invest* 93:911-920
21. Sousa MM, Du Yan S, Fernandes R, Guimaraes A, Stern D, Saraiva MJ (2001) Familial amyloid polyneuropathy: receptor for advanced glycation end products-dependent triggering of neuronal inflammatory and apoptotic pathways. *J Neurosci* 21:7576-7586
22. Santos SD, Fernandes R, Saraiva MJ (2010) The heat shock response modulates transthyretin deposition in the peripheral and autonomic nervous systems. *Neurobiol Aging* 31:280-289
23. Episkopou V, Maeda S, Nishiguchi S, Shimada K, Gaitanaris GA, Gottesman ME, Robertson EJ (1993) Disruption of the transthyretin gene results in mice with depressed levels of plasma retinol and thyroid hormone. *Proc Natl Acad Sci U S A* 90:2375-2379
24. Semple SC, Akinc A, Chen J, Sandhu AP, Mui BL, Cho CK, Sah DW, Stebbing D, Crosley EJ, Yaworski E, Hafez IM, Dorkin JR, Qin J, Lam K, Rajeev KG, Wong KF, Jeffs LB, Nechev L, Eisenhardt ML, Jayaraman M, Kazem M, Maier MA, Srinivasulu M, Weinstein MJ, Chen Q, Alvarez R, Barros SA, De S, Klimuk SK, Borland T et al (2010) Rational design of cationic lipids for siRNA delivery. *Nat Biotechnol* 28:172-176
25. Murakami T, Ohsawa Y, Zhenghua L, Yamamura K, Sunada Y (2010) The transthyretin gene is expressed in Schwann cells of peripheral nerves. *Brain Res* 1348:222-225
26. Goncalves NP, Teixeira-Coelho M, Saraiva MJ (2014) The inflammatory response to sciatic nerve injury in a Familial Amyloidotic Polyneuropathy mouse model. *Exp Neurol* 257:76-87
27. Sousa MM, Saraiva MJ (2008) Transthyretin is not expressed by dorsal root ganglia cells. *Exp Neurol* 214:362-365
28. Noborn F, O'Callaghan P, Hermansson E, Zhang X, Ancsin JB, Damas AM, Dacklin I, Presto J, Johansson J, Saraiva MJ, Lundgren E, Kisilevsky R, Westermark P, Li JP (2011) Heparan sulfate/heparin promotes transthyretin fibrillization through selective binding to a basic motif in the protein. *Proc Natl Acad Sci U S A* 108:5584-5589
29. Bourgault S, Solomon JP, Reixach N, Kelly JW (2011) Sulfated glycosaminoglycans accelerate transthyretin amyloidogenesis by quaternary structural conversion. *Biochemistry* 50:1001-1015
30. Loughna S, Bennett P, Moore G (1995) Molecular analysis of the expression of transthyretin in intestine and liver from trisomy 18 fetuses. *Hum Genet* 95:89-95
31. Alvarez R, Borland T, Chen Q, Milstein S, Nguyen T, Hinkle G, Kuchimanchi S, Costigan J, Ristoiu V, Wang G, Cole G, Dorkin R, Akinc A, Nechev L, Kosovrasti V, Tchavong L, Tracy M, Jeffs L, MacLachlan I, Lutwyche P, Martins D, Costelha S, Saraiva MJ, Sah DWY (2010) ALN-TTR, an RNAi therapeutic for the treatment of transthyretin-mediated Amyloidosis. In: Abstracts of the XIIth International Symposium on Amyloidosis, Rome, Italy, 18-21 April 2010
32. Koike H, Misu K, Sugiura M, Iijima M, Mori K, Yamamoto M, Hattori N, Mukai E, Ando Y, Ikeda S, Sobue G (2004) Pathology of early- vs late-onset TTR Met30 familial amyloid polyneuropathy. *Neurology* 63:129-138
33. Sousa MM, Cardoso I, Fernandes R, Guimaraes A, Saraiva MJ (2001) Deposition of transthyretin in early stages of familial amyloidotic polyneuropathy: evidence for toxicity of nonfibrillar aggregates. *Am J Pathol* 159:1993-2000
34. Yoshioka A, Yamaya Y, Saiki S, Hirose G, Shimazaki K, Nakamura M, Ando Y (2001) A case of familial amyloid polyneuropathy homozygous for the transthyretin Val30Met gene with motor-dominant sensorimotor polyneuropathy and unusual sural nerve pathological findings. *Arch Neurol* 58:1914-1918
35. Hofer PA, Anderson R (1975) Postmortem findings in primary familial amyloidosis with polyneuropathy. *Acta Pathol Microbiol Scand* 83:309-322
36. Ikeda S, Yanagisawa N, Hongo M, Ito N (1987) Vagus nerve and celiac ganglion lesions in generalized amyloidosis: a correlative study of familial amyloid polyneuropathy and AL-amyloidosis. *J Neurol Sci* 79:129-139
37. Sobue G, Nakao N, Murakami K, Yasuda T, Sahashi K, Mitsuma T, Sasaki H (1990) Type I familial amyloid polyneuropathy: a pathological study of the peripheral nervous system. *Brain* 113:903-919
38. Hall AK, Landis SC (1992) Division and migration of satellite glia in the embryonic rat superior cervical ganglion. *J Neurocytol* 21:635-647
39. Hanani M (2005) Satellite glial cells in sensory ganglia: from form to function. *Brain Res Brain Res Rev* 48:457-476
40. Murakami T, Ohsawa Y, Sunada Y (2008) The transthyretin gene is expressed in human and rodent dorsal root ganglia. *Neurosci Lett* 436:335-339
41. Schlaepfer WW (1969) Experimental lead neuropathy: a disease of the supporting cells in the peripheral nervous system. *J Neuropathol Exp Neurol* 28:401-418
42. Kumamoto T, Fukuhara N, Miyatake T, Araki K, Takahashi Y, Araki S (1986) Experimental neuropathy induced by methyl mercury compounds: autoradiographic study of GABA uptake by dorsal root ganglia. *Eur Neurol* 25:269-277
43. Paresce DM, Ghosh RN, Maxfield FR (1996) Microglial cells internalize aggregates of the Alzheimer's disease amyloid beta-protein via a scavenger receptor. *Neuron* 17:553-565
44. Schionning JD, Danscher G (1999) Autometallographic mercury correlates with degenerative changes in dorsal root ganglia of rats intoxicated with organic mercury. *APMIS* 107:303-310
45. Pannese E, Procacci P (2002) Ultrastructural localization of NGF receptors in satellite cells of the rat spinal ganglia. *J Neurocytol* 31:755-763
46. Sorkin A, von Zastrow M (2009) Endocytosis and signalling: intertwining molecular networks. *Nat Rev Mol Cell Biol* 10:609-622
47. Jovic M, Sharma M, Rahajeng J, Caplan S (2010) The early endosome: a busy sorting station for proteins at the crossroads. *Histol Histopathol* 25:99-112
48. Mu FT, Callaghan JM, Steele-Mortimer O, Stenmark H, Parton RG, Campbell PL, McCluskey J, Yeo JP, Tock EP, Toh BH (1995) EEA1, an early endosome associated protein. EEA1 is a conserved alpha-helical peripheral membrane protein flanked by cysteine fingers and contains a calmodulin-binding IQ motif. *J Biol Chem* 270:13503-13511
49. Wyss-Coray T, Loike JD, Brionne TC, Lu E, Anankov R, Yan F, Silverstein SC, Husemann J (2003) Adult mouse astrocytes degrade amyloid-beta in vitro and in situ. *Nat Med* 9:453-457
50. Mohamed A, Posse de Chaves E (2011) Aβ Internalization by neurons and glia. *Int J Alzheimers Dis*. doi: 10.4061/2011/127984
51. Suhr O, Danielsson A, Steen L (1992) Bile acid malabsorption caused by gastrointestinal motility dysfunction? an investigation of gastrointestinal disturbances in familial amyloidosis with polyneuropathy. *Scand J Gastroenterol* 27:201-207
52. Ando Y, Ohtsu Y, Terazaki H, Kibayashi K, Nakamura M, Ando E, Matsunaga N, Obayashi K, Uchino M, Ando M, Tsunenari S (2000) Japanese monozygotic twins with familial amyloidotic polyneuropathy (FAP) (ATTR Val30Met). *Amyloid* 7:133-136
53. Anan I, El-salhy M, Ando Y, Terazaki H, Suhr OB (2001) Comparison of amyloid deposits and infiltration of enteric nervous system in the upper with those in the lower gastrointestinal tract in patients with familial amyloidotic polyneuropathy. *Acta Neuropathol* 102:227-232
54. Guimaraes A, Monteiro L, Coutinho P (1980) Pathology of the autonomic nervous system in andrade type of familial amyloidotic polyneuropathy. In: Glenner GG, Costa PP, de Freitas AF (eds) *Amyloid and Amyloidosis*. Excerpta Medica, Amsterdam, pp 88-98

55. Anan I, El-Salhy M, Ando Y, Forsgren S, Nyhlin N, Terazaki H, Sakashita N, Suhr OB (1999) Colonic enteric nervous system in patients with familial amyloidotic neuropathy. *Acta Neuropathol* 98:48-54
56. Matsunaga N, Anan I, Forsgren S, Nagai R, Rosenberg P, Horiuchi S, Ando Y, Suhr OB (2002) Advanced glycation end products (AGE) and the receptor for AGE are present in gastrointestinal tract of familial amyloidotic polyneuropathy patients but do not induce NF-kappaB activation. *Acta Neuropathol* 104:441-447
57. Wixner J, Obayashi K, Ando Y, Karling P, Anan I (2013) Loss of gastric interstitial cells of Cajal in patients with hereditary transthyretin amyloidosis. *Amyloid* 20:99-106
58. Koike H, Kiuchi T, Iijima M, Ueda M, Ando Y, Morozumi S, Tomita M, Kawagashira Y, Watanabe H, Katsuno M, Shimoyama Y, Okazaki Y, Kamei H, Sobue G (2011) Systemic but asymptomatic transthyretin amyloidosis 8 years after domino liver transplantation. *J Neurol Neurosurg Psychiatry* 82:1287-1290

**Submit your next manuscript to BioMed Central
and take full advantage of:**

- ☑ Convenient online submission
- ☑ Thorough peer review
- ☑ No space constraints or color figure charges
- ☑ Immediate publication on acceptance
- ☑ Inclusion in PubMed, CAS, Scopus and Google Scholar
- ☑ Research which is freely available for redistribution

Submit your manuscript at
www.biomedcentral.com/submit

